

Digitized by Illinois College of Optometry

Digitized by Illinois College of Optometry

Digitized by Illinois College of Optometry

ILLINOIS COLLEGE OF OPTOMETRY

CHICAGO, ILL. 60607

Digitized by Illinois College of Optometry

DISEASES
OF
THE EYE

A Handbook of Ophthalmic Practice

FOR
STUDENTS AND PRACTITIONERS

BY
G. E. DE SCHWEINITZ, A.M., M.D.
Professor of Ophthalmology in the University of Pennsylvania and Ophthalmic Surgeon
to the University Hospital; Consulting Ophthalmic Surgeon to the Philadelphia
Polyclinic; Ophthalmic Surgeon to the Philadelphia Hospital;
Ophthalmologist to the Orthopaedic Hospital and
Infirmary for Nervous Diseases

With 313 Illustrations and Six Chromo-lithographic Plates

FIFTH EDITION, THOROUGHLY REVISED

PHILADELPHIA AND LONDON
W. B. SAUNDERS COMPANY

1906

Set up, electrotyped, printed, and copyrighted February, 1892. Reprinted January, 1893, and August, 1893. Revised, reprinted and recopyrighted May, 1896. Reprinted August, 1897. Revised, reprinted and recopyrighted January, 1899. Revised, entirely reset, electrotyped, reprinted and recopyrighted October, 1902. Revised, reprinted and recopyrighted January, 1906.

Copyright, 1906, by W. B. Saunders Company.

Carl F. Shepard Memorial Library
Illinois College of Optometry
3241 S. Michigan Ave.
Chicago, Ill. 60616

1832

PRESS OF
W. B. SAUNDERS COMPANY
PHILADELPHIA.

617
.7
D45

2832

PREFACE TO THE FIFTH EDITION.

THE fifth edition of this text-book has been revised thoroughly and much new matter has been incorporated. Again the author desires to record an expression of his high appreciation of the cordial reception which has thus far been accorded to the work, and to hope that the revision has enhanced its value.

Special paragraphs on the following subjects appear for the first time: Solid Edema of the Eyelids; Noma of the Eyelids; Blastomycosis of the Eyelids; Herpes Facialis of the Eyelids; X-Ray Treatment of Epithelioma; Xeroderma Pigmentosum; Influenza Bacillus Conjunctivitis; Catarrhal Epidemic Conjunctivitis; Purulent Conjunctivitis in Young Girls; Non-specific Purulent Conjunctivitis; Jequiritol and Jequiritoi Serum; X-Ray Treatment of Trachoma; Conjunctivitis Nodosa; Serum Treatment of Infected Corneal Ulcers; Infected Marginal Ulcer (Zur Nedden); Keratitis Marginalis Superficialis (Fuchs); Keratitis Punctata Syphilitica (Mauthner); Peripheral Annular Infiltration of the Cornea; Annular Scleritis; Uveitis and Its Varieties; Circumscribed Plastic Choroiditis; Fatigue Contractions of the Visual Field; Eye-ground Lesions of Hereditary Syphilis; Macular Atrophy of the Retina; Congenital Total Color-blindness; Congenital Word-blindness; Methyl-alcohol Blindness; Training of the Fusion-sense with Worth's Amblyoscope; Stovain, Alynin; Motais's Operation for Ptosis; Kuhnt-Müller's Operation for Ectropion; Haab's Method of Removing Metallic Foreign Bodies from the Interior of the Eye; and Sweet's Method of Localizing Foreign Bodies within the Eyeball with the Röntgen Rays.

Certain portions of the book have been rewritten, for example: The Pupil and its Anomalies; the Varieties of Con-

junctivitis and Their Treatment; Tumors and Cysts of the Conjunctiva; Unusual Forms of Keratitis, viz.: Keratitis Disciformis, Grill-like Keratitis or Corneal Opacity and Family Punctate Degeneration of the Cornea; Injuries of the Sclera and the Detection of Foreign Bodies within the Eyeball; the Varieties and Pathology of Iritis and Cyclitis; the Pathogenesis and Pathology of Sympathetic Ophthalmitis; and the Pathogenesis of Glaucoma.

The chapter on the Shadow-test and its Application, as in former editions, is by Dr. Edward Jackson, of Denver, Colorado, and is therefore an authoritative account of this subject. A number of new illustrations have been added.

PREFACE TO THE FIRST EDITION.

THIS book has been written in the hope that it may prove of service to students and practitioners who desire to begin the study of ophthalmology.

The methods of examining eyes, and the symptoms, diagnosis, and treatment of ocular diseases have received the largest share of attention. The subject-matter has been given in greater detail than is customary in books written for students, because the author has been led to believe by those whom he has had the privilege of instructing in the Medical Department of the University of Pennsylvania, in the Philadelphia Polyclinic, and in the wards of the Philadelphia Hospital, that this presentation of the practice of ophthalmic science and the systematic examination of cases would be acceptable.

Certain illustrations, descriptions, and classifications taken from standard text-books and monographs, which have proved of special service in teaching students, have also been incorporated. These are properly acknowledged in the text, and a list of the books and brochures which have been constantly consulted during the preparation of these pages is also appended. Some previous writings of the author—*Affections of the Eyelids, Lacrimal Apparatus, Conjunctiva, and Cornea*, in Keating's *Cyclopædia of Diseases of Children*, Vol. IV.; *Congenital Anomalies of the Eye*, in Hirst's *System of Obstetrics*, Vol. II.; and *Diseases of the Eye* (Revision of the chapter) in Ashhurst's *Principles and Practice of Surgery* (Fifth Edition)—have also been utilized.

Dr. JAMES WALLACE, Chief of the Eye Dispensary of the University Hospital, has written Chapters I. and IV.; that portion of Chapter III. which relates to reflection, the ophthalmoscope and its theory, and the explanation of the direct and indirect method; and that part of Chapter XIX. which describes the mechanism of diplopia, the rotation of the eyeball around the visual line, and the causes of concomitant convergent and divergent squint. He has also given valuable advice and assistance in reading the sheets for the press. Dr. EDWARD JACKSON, Professor of Ophthalmology in the Philadelphia Polyclinic, has written the section on Retinoscopy. The author is indebted to these gentlemen for their aid, and for the presentation of the subjects entrusted to them in a manner which, he feels sure, will be satisfactory to students.

Messrs. J. H. GEMRIG and SON have very kindly furnished the cuts of the instruments which illustrate the chapter on Operations.

CONTENTS.

CHAPTER I.

	PAGE
GENERAL OPTICAL PRINCIPLES	17

Transmission of Light, 17—Refraction, 17—Index of Refraction, 18—Prisms, 19—Refraction through a Prism, 19—Angle of Deviation, 20—Numbering Prisms, 20—Dennett's Method, 20—Prentice's Method, 20—Rays of Light, 22—Lenses, 24—Foci of Convex Lenses, 25—Foci of Concave Lenses, 27—Formation of Images by Lenses, 28—Focal Distance of a Lens, 31—Numeration of Lenses, 31—The Diopter, 32—Spheric Lenses, 34—Cylindric Lenses, 34—Toric Lenses, 36—Combination of Lenses, 36—Visual Angle, 39—Visual Acuteness, 40—Limit of Perception, 40—Normal Acuteness of Vision, 40—Accommodation, 41—Angle Gamma, 47—Angle Alpha, 47—Convergence, 50—Meter Angle, 52.

CHAPTER II.

EXAMINATION OF THE PATIENT AND EXTERNAL EXAMINATION OF THE EYE—FUNCTIONAL TESTING	55
---	----

Direct Inspection of the Eye, 56—Blood-vessels of the Conjunctiva, 58—Temperature of Conjunctiva, 59—Inspection of the Cornea, 59—Diameter of Cornea, 60—Sensibility of Cornea, 60—Oblique Illumination, 61—The Corneal Loupe, 62—The Color of the Iris, 62—The Pupil, 63—Measurement of the Pupil, 64—Mobility of the Iris, 65—Pupil-reflexes, 65—Innervation of the Iris and Explanation of the Pupil-reflexes, 68—Dilatation of the Pupil, 72—Contraction of the Pupil, 73—Convergence Anomalies of the Pupils, 75—Unequal Pupils, 76—Special and Paradoxical Pupil-phenomena, 76—Testing Acuteness of Vision, 77—Light-sense, 78—Color-sense, 79—Method of Holmgren, 80—Method of Thomson, 81—Lantern-test, 82—Pseudo-isochromatic Plates of Stilling, 83—Special Tests, 84—Accommodation, 89—Mobility of the Eyes, 85—Balance of the External Eye Muscles, 85—Orthophoria, 86—Heterophoria, 86—Heterotropia, 86—Esophoria, 86—Exophoria, 86—Hyperphoria, 86—Cyclophoria, 86—The Screen (Cover) and Parallax Tests, 87—Prism Tests, 87—Equilibrium Test, 88—Obtuse-angled Prism Test, 91—Insufficiency of the Oblique Muscles (Cyclophoria), 92—Cobalt Test, 92—The Rod Test, 93—Power of Convergence, 96—Field of Vision, 97—Bi-

nocular Field of Vision, 102—Abnormalities of Visual Field and Scotomas, 105—Tension, 106—Proptosis, 107—Position of the Eyes, 108. PAGE

CHAPTER III.

REFLECTION. THE OPHTHALMOSCOPE AND ITS THEORY. OPHTHALMOSCOPY AND SKIASCOPY..... 109

Reflection, 109—The Ophthalmoscope, 112—Direct Method, 113—Size of the Image, 116—Indirect Method, 116—Size of the Image, 118—Ophthalmoscopy, 119—Direct Method of Ophthalmoscopy, 119—Examination of the Cornea and Lens by Transmitted Light, 121—Examination of the Vitreous, 122—Location of Opacities in the Transparent Media, 122—The Optic Nerve, 123—The Blood-vessels, 124—Physiologic Variations, 126—The Retina, 128—Macula Lutea, 128—The Choroid, 130—Determination of Refraction by the Ophthalmoscope, 131—Ophthalmoscopy by the Indirect Method, 135—Estimation of Refraction by the Indirect Method, 138—Ophthalmometry, 139—Optometry, 140—Skiascopy, 140—The Use of Mydriatics, 148.

CHAPTER IV.

NORMAL AND ABNORMAL REFRACTION..... 152

Emmetropia, 152—Ametropia, 153—Hyperopia, 153—Determination and Correction of Hyperopia, 156—Ordering of Glasses, 160—Myopia, 162—Determination and Correction of Myopia, 169—Treatment of Myopia, 171—Ordering of Glasses, 173—Astigmatism, 175—Seat of Astigmatism, 176—Regular Astigmatism, 181—Recognition of Astigmatism, 182—Correction of Astigmatism, 183—Ordering of Glasses, 187—Irregular Astigmatism, 188—Surgical Treatment of Astigmatism, 188—Anisometropia, 189—Presbyopia, 189—Correction of Presbyopia, 190—Bifocal Lenses, 197—Spectacles and their Adjustment, 198.

CHAPTER V.

DISEASES OF THE EYELIDS..... 202

Congenital Anomalies, 202—Edema of the Lids, 205—Erythema of Lids, 205—Urticaria, 205—Erysipelas, 206—Abscess of the Lid, 206—Furuncle of the Lid, 206—Blastomycosis of the Eyelid, 207—Hordeolum, 207—Exanthematous Eruptions, 208—Eczema of the Lids, 208—Herpes Zoster Ophthalmicus, 209—Herpes Facialis of the Lids, 211—Blepharitis, 211—Phthiriasis, 215—Syphilis of the Lids, 215—Tumors and Hypertrophies, 216—Xanthelasma, 219—Chalazion, 219—Sarcoma, 221—Carcinoma, 221—Lupus Vulgaris, 224—Lepra, 224—Xeroderma Pigmentosum, 225—Elephantiasis Arabum, 225—Tarsitis, 225—Blepharospasm, 226—Ptosis, 228—Blepharochalasis,

Contents

II

	PAGE
229—Lagophthalmos, 229—Symblepharon, 229—Ankyloblepharon,	
229—Blepharophimosis, 230—Trichiasis and Distichiasis, 230—	
Alopecia of the Eyelids, 231—Entropion, 231—Ectropion, 232—	
Seborrhea, 234—Milium, 234—Molluscum Contagiosum, 234—	
Ephidrosis, 235—Chromidrosis, 235—Sebaceous Cysts, 235—In-	
juries, 235.	

CHAPTER VI.

DISEASES OF THE CONJUNCTIVA.....	238
----------------------------------	-----

Congenital Anomalies, 238—Hyperemia, 238—Conjunctivitis (Ophthalmia), 240—Simple or Catarrhal Conjunctivitis, 240—Acute Contagious Conjunctivitis, 241—Influenza Bacillus Conjunctivitis, 244—Diplobacillus Conjunctivitis, 244—Catarrhal Epidemic Conjunctivitis, 247—Exanthematous Conjunctivitis, 248—Purulent Conjunctivitis, 249—Conjunctivitis Neonatorum, 249—Purulent Conjunctivitis in Young Girls, 259—Gonorrheal Conjunctivitis, 260—Metastatic Gonorrheal Conjunctivitis, 265—Non-specific Purulent Conjunctivitis, 266—Croupous Conjunctivitis, 266—Diphtheritic Conjunctivitis, 268—Phlyctenular Conjunctivitis, 270—Vernal Conjunctivitis, 272—Follicular Conjunctivitis, 274—Granular Conjunctivitis (Trachoma), 276—Sequels of Granular Lids, 283—Parinaud's Conjunctivitis, 290—Chronic Conjunctivitis, 291—Egyptian and Military Conjunctivitis, 292—Lacrimal Conjunctivitis, 292—Lithiasis Conjunctivæ, 292—Toxic Conjunctivitis, 293—Atropin Conjunctivitis, 293—Conjunctivitis Nodosa, 294—Xerophthalmos, 294—Amyloid Disease of the Conjunctiva, 295—Conjunctivitis Petrificans, 296—Pterygium, 296—Pinguecula, 297—Abscess of the Conjunctiva, 297—Ecchymosis of the Conjunctiva, 297—Chemosis, 298—Emphysema, 298—Lymphangiectasis, 298—Syphilis, 298—Tumors and Cysts, 299—Lepra, 303—Lupus, 304—Tubercle, 304—Pemphigus, 305—Injuries, 306—Affections of the Caruncle, 307—Argyria Conjunctivæ, 308.

CHAPTER VII.

DISEASES OF THE CORNEA.....	309
-----------------------------	-----

Keratitis, 309—Phlyctenular Keratitis, 309—Ulcers of the Cornea, 314—Results of Corneal Ulceration, 332—Staphyloma, 331—Xerotic Keratitis, 335—Neuroparalytic Keratitis, 336—Herpetic Keratitis, 337—Keratitis Bullosa, 338—Vascular Keratitis, 339—Interstitial Keratitis, 340—Keratitis Punctata Syphilitica, 347—Keratitis Punctata, 348—Keratitis Profunda, 348—Keratitis Superficialis Punctata, 349—Keratitis Marginalis Profunda, 350—Keratitis Disciformis, 350—Grill-like Keratitis, 351—Filamentous Keratitis, 353—Ribband-like Keratitis, 353—Blood-staining of the Cornea, 354—Arcus Senilis, 354—Conical Cornea, 355—Hydrophthalmos, 356—Injuries, 357—Traumatic Keratitis, 357—Foreign Bodies, 357—Relapsing

Traumatic Keratitis Bullosa, 358—Wounds, 359—Burns and Scalds, 360—Peripheral Annular Infiltration of the Cornea, 361—Traumatic Striped Keratitis, 361—Tumors and Cysts, 361—Congenital Anomalies, 363.	PAGE 365
---	-------------

CHAPTER VIII.

DISEASES OF THE SCLERA.....	365
-----------------------------	-----

Episcleritis, 365—Fugacious Periodic Episcleritis, 366—Scleritis, 367—Sclerokerato-iritis, 368—Annular Scleritis, 369—Staphyloma, 370—Abscess and Ulcers, 371—Tumors, 371—Injuries, 371—Foreign Bodies, 373—Congenital Pigmentation, 378.

CHAPTER IX.

DISEASES OF THE IRIS.....	379
---------------------------	-----

Congenital Anomalies, 379—Functional Motor Disorders, 382—Hyperemia, 382—Iritis, 383—Primary Iritis, 389—Syphilitic Iritis, 389—Rheumatic Iritis, 393—Gouty Iritis, 395—Gonorrheal Iritis, 395—Diabetic Iritis, 396—Scrofulous Iritis, 396—Infectious Disease Iritis, 396—Idiopathic Iritis, 397—Traumatic Iritis, 397—Sympathetic Iritis, 397—Secondary Iritis, 397—Serous Iritis, 397—Chronic Iritis, 398—Operations for Iritis, 398—Tumors, 399—Tubercle, 400—Sarcoma, 401—Injuries, 402—Foreign Bodies, 402—Iridodialysis, 403—Rupture of the Sphincter, 403—Displacement of the Iris, 404—Anomalies of the Anterior Chamber, 404.

CHAPTER X.

DISEASES OF THE CILIARY BODY AND SYMPATHETIC IRRITATION AND INFLAMMATION.....	406
---	-----

Cyclitis, 406—Plastic Cyclitis, 407—Purulent Cyclitis, 407—Uveitis or Serous Cyclitis, 408—Injuries of the Ciliary Body, 415—Syphilis of the Ciliary Body, 415—Tumors of the Ciliary Body, 417—Sympathetic Irritation, 418—Sympathetic Inflammation (Ophthalmitis), 418.

CHAPTER XI.

DISEASES OF THE CHOROID.....	431
------------------------------	-----

Congenital Anomalies, 431—Hyperemia, 433—Choroiditis, 434—Superficial, 436—Deep, 437—Diffuse Exudative Choroiditis, 437—Disseminated, 439—Circumscribed Plastic, 440—Central, 441—Unclassified Forms of Choroiditis, 444—Myopic, 445—Suppurative Choroiditis and Iridochoroiditis, 446—Panophthalmitis, 447—Tumors (Sarcoma), 450—Carcinoma, 456—Tubercle, 456—Injuries, 458—Foreign Bodies, 458—Rupture, 458—Hemorrhage, 459—Detachment,

Contents

13

PAGE

459—Ossification, 459—Atrophy of the Eyeball, 460—Essential
Phthisis Bulbi (Ophthalmomalacia), 460.

CHAPTER XII.

GLAUCOMA..... 461

Varieties of Glaucoma, 461—Acute Glaucoma, 471—Subacute
Glaucoma, 473—Chronic Glaucoma, 473—Treatment, 484—Sec-
ondary Glaucoma, 491—Hemorrhagic Glaucoma, 491—Complicated
Glaucoma, 492.

CHAPTER XIII.

DISEASES OF THE CRYSTALLINE LENS 494

Congenital Anomalies, 494—Coloboma, 494—Lenticonus, 494—Cata-
ract, 495—Varieties of Cataract, 495—Senile Cataract, 503—Juvenile
or Congenital Cataract, 504—Complicated or Secondary Cataract, 507
—Traumatic Cataract, 508—After-cataract, 508—Capsular Cataract,
509—Capsulo-lenticular Cataract, 509—Artificial Ripening, 512—
Treatment of Immature Cataract, 513—Treatment of Mature and
Complete Cataract, 514—Treatment of Partial Congenital Cataract,
514—Dislocation of the Crystalline Lens, 516—Foreign Bodies in
the Lens, 518.

CHAPTER XIV.

DISEASES OF THE VITREOUS..... 520

Hyalitis, 520—Purulent Inflammation, 520—Opacities, 522—Musca
Volitantes, 525—Hemorrhage, 526—Synchysis, 527—Synchysis Scin-
tillans, 527—Blood-vessel Formation, 527—Foreign Bodies, 528—
Entozoa, 528—Detachment, 529—Persistent Hyaloid Artery, 529.

CHAPTER XV.

DISEASES OF THE RETINA..... 531

Hyperemia, 531—Anemia, 532—Hyperesthesia, 533—Anesthesia, 534
—Retinitis, 536—Types of Retinitis, 540—Serous, 540—Parenchy-
matous, 540—Syphilitic, 542—Hereditary Syphilitic Choroidoretinitis,
545—Metastatic, 546—Hemorrhagic, 547—Albuminuric, 548—
Diabetic, 553—Leukocythemc, 584—Proliferating, 555—Circinate,
555—Central Punctate, 556—Striated Retinitis, 557—Pigmentary De-
generation, 557—Detachment, 561—Hemorrhages, 566—Changes
in the Retinal Vessels, 568—Angioid Streaks in the Retina, 570—
Aneurysms, 570—Embolism of the Central Artery, 570—Thrombo-
sis of the Retinal Artery, 574—Thrombosis of the Central Vein, 575—
Traumatisms, 576—Retinal Changes from the Effect of Sunlight and
Electric Light, 578—Glioma, 578—Subretinal Cysticercus, 582—
Symmetric Changes at the Macula Lutea in Infancy, 582—Macular
Atrophy of the Retina, 582.

CHAPTER XVI.

	PAGE
DISEASES OF THE OPTIC NERVE	584
Congenital Anomalies, 584—Hyperemia, 585—Anemia, 586—Intraocular Optic Neuritis (Papillitis; Choked Disc), 587—Atrophy of the Optic Nerve, 597—Varieties of Optic-nerve Atrophy, 601—Primary Atrophy, 601—Secondary Atrophy, 602—Consecutive Atrophy, 602—Retinitic and Choroiditic Atrophy, 602—Hereditary Optic-nerve Atrophy, 603—Orbital Optic Neuritis (Retrobulbar Neuritis; Central Amblyopia), 606—Injury of the Optic Nerve, 611—Tumors, 611—Hyaline Bodies (Drusen) in the Papilla, 613.	

CHAPTER XVII.

AMBLYOPIA, AMAUROSIS, AND DISTURBANCES OF VISION WITHOUT OPHTHALMOSCOPIC CHANGES	614
Congenital Amblyopia, 614—Congenital Amblyopia for Colors (Color-blindness), 615—Congenital Total Color-blindness, 617—Congenital Word-blindness, 617—Reflex Amblyopia, 618—Traumatic Amblyopia, 618—Uremic Amblyopia, 619—Glycosuric Amblyopia, 619—Malarial Amblyopia, 620—Amblyopia from Loss of Blood, 620—Amblyopia from the Abuse of Drugs, 621—Methyl-alcohol Blindness or Amaurosis, 623—Hysterical Amblyopia, 624—Pretended Amblyopia, 625—Night-blindness, 626—Day-blindness, 627—Snow-blindness, 628—Erythropsia, 628—Micropsia, 628—Megalopsia, 628.	

CHAPTER XVIII.

AMBLYOPIA OF THE VISUAL FIELD, SCOTOMAS, AND HEMIANOPSIA.....	629
Partial Fugacious Amaurosis, 629—Amblyopia of the Visual Field, 629—Scotomas, 630—Hemianopsia, 632—Visual Tract, 632—Varieties of Hemianopsia, 634—Peculiarities of the Dividing Line, 637—Significance of Hemianopsia, 638—The Pupil in Hemianopsia, 639.	

CHAPTER XIX.

MOVEMENTS OF THE EYEBALLS AND THEIR ANOMALIES.....	641
Anatomy and Physiologic Action of the Ocular Muscles, 641—Rotation of the Eyeball around the Visual Line, 643—Associated Movements, 646—Binocular Vision, 646—Overcoming Prisms, 648—Field of Fixation, 648—Strabismus, Squint, or Heterotropia, 649—Paralysis of the External Ocular Muscles, 652—Varieties of Diplopia, 654—Paralysis of the External Rectus, 655—Paralysis of the Internal Rectus, 656—Paralysis of the Superior Rectus, 657—Paralysis of the Inferior Oblique, 658—Paralysis of the Inferior Rectus, 659—Paralysis of the Superior Oblique, 660—Oculomotor Paralysis, 661—Method of Examination and Diagnosis of the Affected Eye, 661—Recurrent Oculo-	

motor Paralysis, 667—Retraction Movements of the Eyeball Associated with Congenital Defects in the External Ocular Muscles, 667—Divergence Paralysis, 668—Relative Frequency of Paralysis of the Orbital Muscles, 669—Ophthalmoplegia, 670—Associated Ocular Paralysis, 672—Paralysis of the Internal Ocular Muscles, 673—Concomitant Squint, 674—Varieties and Causes of Concomitant Squint, 674—Single Vision in Concomitant Squint, 678—Measurement of Squint, 680—Treatment of Concomitant Squint, 682—Results of Tenotomy in Convergent Squint, 690—Spastic Strabismus, 691—Abnormal Balance of the Ocular Muscles (Heterophoria), 691—Difference between Heterophoria and Heterotropia, 695—Nystagmus, 702—Monocular Diplopia, 703.

CHAPTER XX.

DISEASES OF THE LACRIMAL APPARATUS..... 704

Dacryo-adenitis, 704—Hypertrophy of the Lacrimal Gland, 705—Atrophy of the Lacrimal Gland, 705—Spontaneous Prolapse of the Lacrimal Gland, 705—Traumatic Dislocation of the Lacrimal Gland, 705—Fistula of the Lacrimal Gland, 706—Syphilis of the Lacrimal Gland, 706—Dacryops, 706—Tumors of the Lacrimal Gland, 706—Anomalies of the Puncta Lachrymalia and Canaliculi, 707—Anomalies of the Lacrimal Sac and Nasal Duct, 708—Dacryocystitis, 708—Pre-lacrimal Sac Abscess, 709—Fistula of the Lacrimal Sac, 709—Obstruction of the Nasal Duct, 710—Cause of Disease of the Lacrimal Sac and Nasal Duct, 710—Character of the Lacrimal Secretion under Pathologic Conditions, 712.

CHAPTER XXI.

DISEASES OF THE ORBIT..... 717

Congenital Anomalies, 717—Periostitis, 718—Caries and Necrosis, 719—Cellulitis, 721—Inflammation of the Oculo-orbital Fascia, 723—Thrombosis of the Cavernous Sinus, 723—Tumors of the Orbit, 724—Pulsating Exophthalmos, 729—Exophthalmic Goiter, 730—Affections or Diseases of the Sinuses, 732—Diseases of the Frontal Sinus, 732—Diseases of the Ethmoid, 733—Diseases of the Sphenoid, 734—Diseases of the Antrum, 734—Injuries, 736—Dislocation of the Eyeball, 736—Enophthalmos, 736.

CHAPTER XXII.

OPERATIONS..... 738

Preparation of the Hands of the Operator, 738—Preparation of the Skin of the Region of Operation, 738—Preparation of the Instruments, 738—Dressings, 740—Sutures, 740—General and Local Anesthesia, 741—Infiltration Anesthesia, 744—Local Hemostasis, 745—Oper-

	PAGE
ations upon the Eyelids, 746—Epilation of the Eyelashes, 746—Removal of a Meibomian Cyst, 746—Operations for Ptosis, 748—Tarsorrhaphy, 752—Canthoplasty, 753—Operations for Trichiasis, 753—Operation for Artificial Lid-border, 754—Operations for Entropion, 756—Operations for Ectropion, 754—Blepharoplasty, 760—Transplantation without a Pedicle, 764—Thiersch's Method of Skin-grafting, 746—Operations on the Conjunctiva, 765—Operations for Pterygium, 765—Operations for Symblepharon, 766—Transplantation of Rabbit's Conjunctiva, 767—Operations for Trachoma, 768—Grattage, 769—Subconjunctival Injections, 770—Operations on the Cornea, 771—Paracentesis Corneæ, 771—Application of the Actual Cautery, 771—Saemisch's Section, 772—Operations for Staphyloma, 772—Tattooing the Cornea, 773—Operations upon the Iris, 774—Iridectomy, 774—Iridotomy, 778—Iridocystectomy, 779—Operations upon the Sclera, 780—Sclerotomy, 780—Enucleation of the Eyeball, 781—Insertion of Artificial Eyes, 784—Evisceration of the Eyeball, 785—Mules's Operation, 786—Implantation of an Artificial Globe in Tenon's Capsule after Removal of the Eyeball, 787—Removal of Metallic Foreign Bodies from the Interior of the Eye, 788—Extirpation of the Whole Contents of the Orbit, 790—Removal of Tumors of the Orbit, 790—Operations for Cataract, 791—Needle Operation (Discission), 792—Suction Method, 792—Linear Extraction, 792—Extraction of Hard Cataract, 795—Extraction without Iridectomy, 795—Extraction with Iridectomy, 796—Extraction without Capsulotomy, 797—Preparation of the Patient and the Eye, 797—Position of the Patient, 799—Instruments, Solutions, and Dressings, 799—After-treatment, 805—Accidents during Cataract Extraction, 806—Anomalies in the Healing Process, 808—Choice of an Operation, 814—Preliminary Iridectomy, 814—Operations for After-cataract (Secondary Cataract), 815—Operations upon the Eye Muscles, 817—Complete Tenotomy, 817—Partial or Graduated Tenotomy, 820—Advancement or Readjustment, 821—Operation for Shortening the Tendon, 825—Advancement of the Capsule of Tenon, 826—Operations upon the Lacrimal Apparatus, 826—Slitting the Canaliculus, 826—Introduction of the Lacrimal Probe, 826—Incision of a Stricture, 827—Introduction of the Lacrimal Syringe, 828—Excision of the Lacrimal Sac, 828—Extirpation of the Lacrimal Gland, 829—Extirpation of the Palpebral Portion of the Lacrimal Gland, 830.	

APPENDIX.

The Use of the Ophthalmometer, 831—The Use of the Tropometer, 835—Localization of Foreign Bodies in the Eyeball with the Röntgen Rays, 837.

DISEASES OF THE EYE

CHAPTER I

GENERAL OPTICAL PRINCIPLES

Transmission of Light.—By light is meant that physical force or form of energy which, acting on the sentient elements of the retina, causes the mental perception of the specific energy, that is *sight* or *vision*.

From each point of the surface of a luminous body *light* or *rays of light* proceed in straight lines in all directions, and in

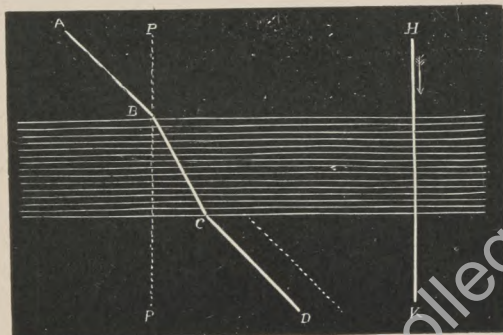

FIG. 1.—Refraction of light through a plate of glass bounded by plane surfaces which are parallel. *AB* is the incident ray; *BC*, the same ray, refracted by the first surface, nearer to the perpendicular, *PP'*. *CD*, the same ray, refracted by the second surface, becomes parallel to *AB*, its original direction. The ray *HK*, perpendicular to the surfaces *B* and *C*, undergoes no refraction.

order to explain the transmission of light it is assumed that throughout the universe there exists an exceedingly tenuous matter to which the term *ether* is applied (see page 22). Exactly what the vibrating disturbances are which constitute light is not certainly known.

Refraction.—By refraction of light is meant the altera-

tion which takes place in the direction of luminous rays, which pass obliquely from one medium into another of different density.

A ray of light passing through air keeps the same direction until it strikes obliquely the surface of a denser medium, when its course is changed toward the perpendicular to that surface. If this denser medium is a piece of glass bounded by parallel sides, the ray, as it passes through the second surface, is bent back again into the rarer medium.

Rays passing from a denser into a rarer medium are deviated from the perpendicular. The ray now has a direction parallel to its original course; the sides being parallel, the deviation at each surface is equal in extent, but opposite in direction (Fig. 1).

If the denser medium is bounded by oblique surfaces, the deviation at the second surface does not restore the ray to its original direction, but it still more increases the alteration of its direction (Fig. 2).

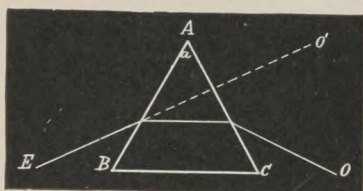

FIG. 2.—Refraction through a denser medium having oblique surfaces. At each surface the ray is bent toward the base of the figure.

Index of Refraction.—

The deviation of the ray from its course depends upon the difference in the density of the two media.

A ray passing obliquely from one medium into another of the *same* density is not bent from its course. The relative resistance of a substance to the passage of light is expressed by its *index of refraction*.

The absolute index of refraction is its resistance as compared with vacuum; but as there is very little difference between the indices of refraction of air and of vacuum, air is considered as 1 for all calculations in lenses.

As the difference in the density of the two media increases, the ray is bent more sharply from its course, and the angle it forms with the perpendicular after refraction by a denser medium is proportionably smaller than the angle formed by the ray before refraction.

The angle formed by the ray with the perpendicular to the surface of the second medium is called *the angle of incidence*—angle *I*. The angle formed by the ray with the perpendicular after refraction is called *the angle of refraction*—angle *R*. The sine of the angle of incidence, divided by the sine of the angle of refraction, gives the index of refraction. Glass used in the manufacture of spectacles has an index of refraction of about 1.53.

Prisms.—A *prism* is a portion of glass or other refracting substance bounded by two plane surfaces which are inclined to each other, forming an angle, which is called the *refracting angle*, or simply the *angle* of the prism (Fig. 2, *a*), and is expressed in degrees. Prisms are often designated by the numbers of degrees in the refracting angle.

The sides of the prism converge to a thin edge at one extremity, called the *apex* (Fig. 2, *A*); at the other extremity they diverge from each other and form the *base* (Fig. 2, *B-C*).

Refraction Through a Prism.—If a ray of light from an object (Fig. 2, *O*) passes through a prism the refractive index of which is greater than air, the deviation is always from the apex toward the base of the prism.

To the eye of an observer placed at the other side of the prism (Fig. 2, *E*) the refracted ray seems to come from the direction of the apex (Fig. 2, *O'*), since a ray is projected backward over the course given to it by its last refraction, and a single object appears double if, with both eyes open, a prism of sufficient strength is placed before one of them. The angle which the ray in this last direction forms with the ray in its original direction is called the *angle of deviation*.

When one eye, on account of muscular weakness, is unable to direct its visual line to the point of fixation, a prism will alter the direction of the ray from the point of fixation so that it coincides with the visual line of the weaker eye. The refractive properties of a prism are further utilized to test the strength of the ocular muscles (see page 89), to neutralize the diplopia caused by abnormal deviation of the visual line—for example, in strabismus and to detect malingerers who feign monocular blindness (see page 625).

Angle of Deviation.—The angle of deviation is the angle formed by the incident ray with the refracted ray. The amount of this angle is somewhat more than one-half of the refracting angle of the prism for all prisms between 1° and 10° , but for practical purposes the two may be considered equal. Above this the deviation rapidly increases.

When the angle of incidence, formed by a ray in the interior of a prism, amounts to $40^\circ 49'$, the angle of refraction equals 90° ; the angle of deviation, the difference between the two, then equals $49^\circ 11'$. When the refraction which takes place at each surface of a prism is equal, the minimum amount of deviation is present. When the ray is perpendicular to one surface, the angle of incidence at the second surface equals the angle of the prism; the deviation is greater in this case, as all the refraction takes place at one surface. A table of the minimum deviation of prisms is given on page 21.

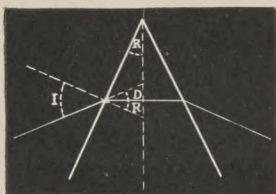

FIG. 3.—Deviation produced by a prism: I , Angle of incidence; R , angle of refraction; D , angle of deviation; $R + D = I$; D equals in weak prisms about $\frac{1}{2}$ of R (Jackson).

Numbering of Prisms.—The designation of prisms by their angular deviation, instead of by their refracting angles, was urged by Dr. Edward Jackson, of Denver, before the Ninth International Medical Congress. Two methods of accomplishing this have been proposed:

Dennett's Method; The Centrad.—Dr. William S. Dennett's calculation has for its base an arc called the *radian*, whose length equals the radius of its curvature. Such an arc equals 57.295° . A prism which will produce an angular deviation of the one-hundredth part of this arc is called *one centrad*. The deviation of such a prism would, therefore, be 0.57295° . The merit of this method consists in the uniformity of the deviation, 10 centrads having exactly 10 times the deviation of 1 centrad. The deviations are so many hundredths of the radius measured on the arc.

Prentice's Method; The Prism-diopter.—Mr. Charles F.

Prentice proposes, as the standard of deviation, a prism which shall deflect a ray of light 1 centimeter at a plane 1 meter distant—that is, the hundredth part of the radius measured on the tangent. This he calls the *prism-diopter*. The value of the centrad and prism-diopter are given below (see table).

There are two practical advantages connected with the method of Mr. Prentice which also can be applied to the centrad. The prismatic deviation of a decentered lens may be very readily found, as Prentice has shown by the following rule: If a lens be decentered 1 centimeter, the prismatic deviation of the lens will be equal to as many prism-diopters as the number of diopters in the lens. Thus, if a 4-diopter lens be decentered 1 centimeter, the prismatic deviation will be 4 prism-diopters, or 4 centrads, since centrad and prism-diopter almost exactly equal each other. The same lens decentered $\frac{1}{2}$ centimeter would produce 2 prism-diopters or centrads of deviation.

*Table of relative values of centrads and prism-diopters,
prepared by James Wallace.*

Centrads.	Prism-diopters.	Refracting angle of prism required.
1	1	1.06°
2	2.0001	2.16°
3	3.0013	3.24°
4	4.0028	4.32°
5	5.0045	5.40°
6	6.0063	6.47°
7	7.0115	7.54°
8	8.0172	8.62°
9	9.0244	9.68°
10	10.0333	10.73°
15	15.114	16.1°
20	20.270	21.13°
40	42.288	39.0073°

The prisms represent the minimum deviation with an index of refraction of 1.53.

The relation to the meter angle (page 51) is also very simple. One-half the interpupillary distance is the sine of the meter angle. The ratio of this to the point of fixation

in hundredths gives nearly the number of prism-diopters, or centrad of deviation, embraced in any number of meter angles. For example, if the interpupillary distance is 60 mm., one-half of this is 30; assuming the amount of convergence to be 4 meter angles, 25 centimeters, or 250 mm., is the distance of the point of fixation. The deviation of the visual line then is 30 in 250, or 12 in 100 = 12 centrad, or 12 P. D. For small arcs the tangent and the sine agree very closely with the arc. Four meter angles of convergence then represent 12 centrad of deviation, or 12 prism-diopters.

Rays of Light.—Any luminous point diffuses light in all directions in straight lines called *rays*. As the rays proceed

FIG. 4.—Divergence of rays from a luminous source (Loring).

from the luminous source, those which diverge from one another become more widely separated (Fig. 4).

If a circular aperture 1 centimeter in diameter be made in a metal plate and a luminous point be placed at different distances from it,—for example, at 1 meter and at 10 meters,—the rays coming from 10 meters, which pass through the aperture, will be less diverging than those which come from 1 meter. A cone of light will pass through the aperture in each case, but the shape of it will be different according to the distance of the light from the aperture in the screen. When the round hole, 1 centimeter in diameter, is 1 meter distant from the point of light, the cone has a base 1 centimeter in diameter, and the apex is situated in the luminous point 100 centimeters distant. The rays have diverged 1

centimeter in traveling 100; the metal plate has cut off all other rays having a greater divergence. If the cone of light passes through the aperture and falls upon a distant wall, the cone will preserve the same proportions—viz., the base will be $\frac{1}{100}$ of the altitude. If the wall be 5 times the distance of the screen from the light, a luminous circle 5 centimeters in diameter will be formed upon the wall. If, now, the light is removed to a point 10 meters from the screen (1000 centimeters), a cone of light is formed whose base is 1 centimeter and whose altitude is 1000. The rays which pass through the aperture have now only $\frac{1}{10}$ of the divergence of the rays in the former case; the base of the cone is $\frac{1}{1000}$ of the altitude. The cone of light will now form a circle on the wall 5 meters beyond the aperture, only 1.5 centimeters in diameter. If the point of light be at a very great distance, there will be

FIG. 5.—Rays diverging from the candle *A* pass through the aperture in the screen *S*, and form the cone of light whose base is the distance *a a'*. Rays from a more distant candle, *B*, having a greater divergence than *b b'*, are intercepted by the screen *S* (Wallace).

no difference in the size of the luminous circle and the aperture in the screen; the size of the circle remains about 1 centimeter on the wall at 5 meters from the screen. The rays, therefore, have a nearly parallel direction. This is shown in Fig. 5.

Rays which enter the pupil of the eye from a point 6 meters distant have so little divergence that they may be considered parallel. The average size of the pupil being 4 mm., the divergence is only $\frac{1}{6000}$. All rays diverging more widely than this are excluded by this width of the pupil.

The relation to the eye of rays diverging from 6 meters or coming from an infinite distance is practically identical, but

for lenses of long focal distance and large aperture an infinite distance is required in order to obtain parallel rays. Thus the sun and stars are so remote that the rays coming from them have no appreciable divergence, and they are considered parallel.

Parallel Rays.—Parallel rays must emanate, as has been explained before, from a distant object. They are brought together by a lens at its principal focus. Conversely, rays which diverge from the principal focus of a lens are parallel to one another after being refracted by the lens.

Divergent Rays.—Divergent rays emanate from an object nearer than infinity. A greater refractive power must be exercised to bring them together at the same distance behind a lens than is required for rays which are parallel; consequently, divergent rays are united at a point farther than the principal focus. The nearer the point of divergence lies to the lens, the farther away from the lens is the point where the rays converge to a focus.

Convergent Rays.—Convergent rays do not exist in nature. Only such rays are convergent which have passed through a convex lens or have been reflected from a concave mirror.

Significance of the Different Rays.—The refraction of the eye is determined by the character which the rays must have in order to be brought to a focus on the retina.

An *emmetropic eye*, with relaxed accommodation, requires rays to be parallel in order that they shall meet on the retina.

A *myopic eye* requires the rays to diverge from some near point in order to meet on its retina.

A *hyperopic eye* requires rays which already have convergence to some point in order to unite them on its retina.

An emmetropic eye emits parallel rays.

A myopic eye emits convergent rays.

A hyperopic eye emits divergent rays.

Lenses.—A lens is a portion of glass or other transparent substance bounded by two curved surfaces, or by one curved surface and one plane surface. The curved surfaces are

convex, elevated in the center, and thin at the edge; and the concave, hollowed out in the center and thick at the edge.

A lens may be regarded as a series of prisms with the refracting angles increasing in value from the center toward the periphery.

In a *convex lens* the bases of the prisms are directed toward the center of the lens, and rays, therefore, are refracted toward the axis which passes through the center. In a *concave lens* the bases of the prisms are directed away from the center, and rays, therefore, are refracted away from the axis. As the angles increase from the center outward, the peripheral rays will be refracted more than the central rays. The result of

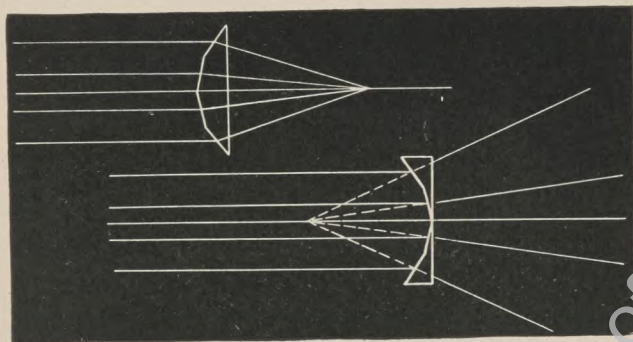

FIG. 6.—Lenses as prisms.

this is that in a convex lens the rays after refraction converge to the same point, the increased bending of the more peripheral rays just sufficing to compensate for their greater distance from the axis. In a concave lens the rays diverge more widely as they pass through the peripheral parts of the lens, with the result of making them appear to have diverged from a common point.

Focus of a Convex Lens.—The point to which rays converge after refraction by a convex lens is called its *focus*.

Principal Focus of a Convex Lens.—The principal focus of a lens is the focus for parallel rays. As the most distant rays are only parallel, never convergent, the principal focus is the shortest focus, unless the lens be combined with

another convex lens or concave mirror. Rays diverging from the principal focus of a lens are rendered parallel after passing through the lens, and come to a focus at an infinite distance.

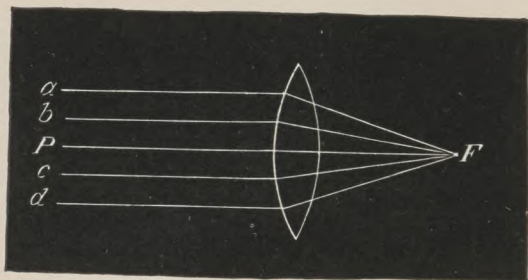

FIG. 7.—Principal focus of a convex lens. The parallel rays a, b, c, d are refracted by the lens so as to unite at the point F on the axis P ; the ray P undergoes no refraction. F is the principal focus.

Conjugate Focus of a Convex Lens.—When rays diverge from any point nearer than infinity, they are brought together at a point on the other side of the lens farther than the principal focus. The point from which rays diverge and the point to which they converge are called *conjugate foci*. As the point of divergence approaches the lens the point of convergence recedes; when the point of divergence is at twice the focal distance of the lens, the point of convergence is at

FIG. 8.—Conjugate focus of a convex lens. The two dots in the axis represent the principal foci, one being marked F . Rays diverging from O converge after refraction to the point F' , farther than the principal focus. Rays from F' also converge after refraction to O . O and F are conjugate foci.

an equal distance on the other side. The *conjugate foci* are now equal.

As the point of divergence approaches still closer the point

of convergence is at a greater distance, until, when the point from which the rays diverge is at the principal focus, the rays converge at an infinite distance.

Rays diverging from either of these points converge toward the other. When rays diverge from a point whose distance is equal to, or greater than, the principal focus, the conjugate focus is *positive*. When the distance is less than the principal focus, the conjugate focus is *negative*.

Virtual Focus of a Convex Lens.—When rays diverge from some point nearer to a lens than its principal focus, the rays after refraction still continue divergent. These divergent rays, if traced backward, would meet in a point on the same side of the lens from which they diverged. This point is called

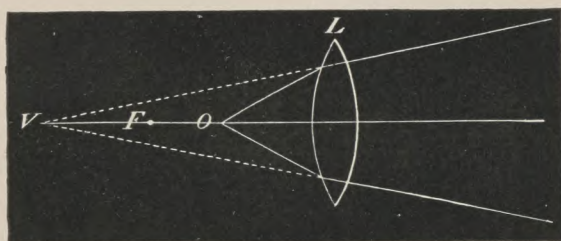

FIG. 9.—Virtual focus of a convex lens. Rays from the point O , less than the principal focal distance, diverge after refraction as if they came from the point V . V is the virtual focus of O .

a *negative*, or *virtual*, focus, because the rays do not really meet here, but are given a direction by the lens as if they had diverged from this point (Fig. 9). Therefore the point from which rays diverge and the point to which they converge are focal points.

Foci of Concave Lenses.—The foci of concave lenses for parallel or divergent rays are *virtual*, or *negative*. They are the points from which the rays seem to diverge after passing through the lens.

Principal Focus of a Concave Lens.—When parallel rays fall upon a concave lens they are rendered divergent. If these rays be traced backward, they will seem to have diverged from a point near the lens. This point is the *principal focus* (Fig. 10).

Conjugate foci of concave lenses are also virtual and found in a similar manner.

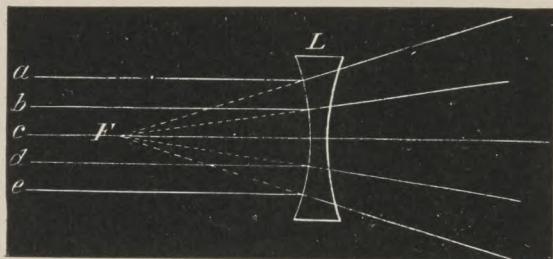

FIG. 10.—Principal focus of a concave lens. Parallel rays a, b, d, e , after refraction by the concave lens L , are rendered divergent as if they came from the point F on the axis c . The ray c is not refracted. F , the principal focus of a concave lens, is virtual.

Formation of Images by a Lens : Optical Center.—

In the lens (Fig. 11) the point O on the axis is called the

FIG. 11.— O , Optical center of lens. The point C'' is the center of curvature for the surface S'' . The point C' is the center of curvature for the surface S' . A ray passing from C'' to C' would be perpendicular to both surfaces. It would pass through without deviation. This ray is called the *axial ray*, or *axis*.

The radii $C''J''$ and $C'J'$, being parallel, a ray in the lens passing in the direction $J'J''$ must form equal angles at the two surfaces. The point where this ray intersects the axis is the *optical center* (Landolt).

optical center. Any ray passing through this point is refracted equally at both surfaces, since it forms equal angles with the

radii of the two surfaces. The direction of the ray is, therefore, the same after refraction by the second surface as it was before refraction by the first. For thin lenses it may be said that any ray directed to the optical center passes through without deviation. These rays are called *secondary axes*.

The ray drawn from any point in an object to the optical center of a lens gives the line on which the image of the point is to be found. A ray from the same point in the object, passing parallel to the axis of the lens, would be refracted

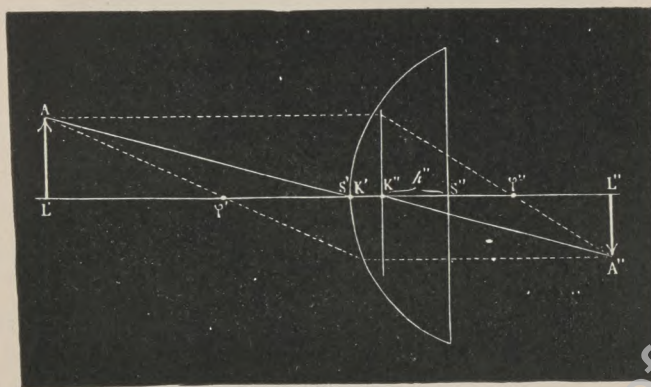

FIG. 12.—Position and size of image formed by convex lens. The ray A, K' , from the point A , being directed to the optical center of the lens, continues its course in a parallel direction, $K'' A''$. Another ray passing from A parallel to the axis L', L'' , is refracted through ϕ'' , the principal focus, and, intersecting the ray $A K'' A''$, determines the position of the image of the point A . Still another ray passing from A through the anterior principal focus ϕ' , after refraction, is parallel with the axis $L' L''$, and meets the other rays in the point A'' (Landolt).

through the principal focus of the lens, since the principal focus is the focus for parallel rays (Fig. 12).

In order to find the position and size of an image formed by a lens it is only necessary to draw two lines from each extremity of the object: one passes through the optical center of the lens, and the other, parallel with the axis of the lens, would be refracted to the principal focus. The *position of the image* is found at the points where these lines intersect.

The size of the image is proportional to the size of the object as the distance of the image from the optical center is

to the distance of the object from the optical center. When the object is situated at a greater distance from the lens than its principal focus, the image is a real, inverted one.

In the figure (Fig. 13) OB is the object; the rays diverg

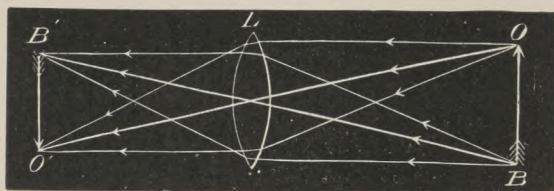

FIG. 13.—Image formed by a convex lens: OB is the object; $O'B'$ is the inverted image.

ing from O intersect in O' , which is the position of the image of the point O . Similarly the rays from B unite in B' , the position of the image of the point B ; $B'O'$ is the image of OB .

When the object is situated nearer to the lens than its principal focus, the image is a virtual, erect one.

The *virtual* image of a *convex* lens appears to be at the

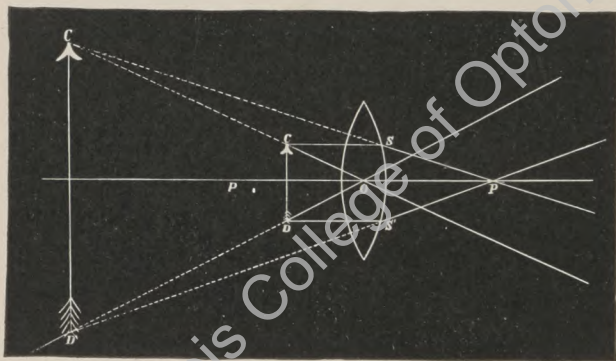

FIG. 14.—Virtual image of a convex lens: CD is the object; $C'D'$ is the virtual image, erect and magnified.

point from which the rays refracted by the lens seem to have diverged (Fig. 14). From the point C , of the object CD , the ray CS is parallel to the axis. It, therefore, is refracted to the principal focus, P . The ray CO passes through un-

changed. By projecting these rays backward they meet in C' , the image of the point C . The rays from the point D seem to have diverged from D' . An enlarged, *erect* image is thus formed in $C' D'$.

The image formed by a *concave* lens is mostly *virtual* and diminished. Two rays, proceeding from a point O , in the object, one parallel to the axis, which seems, after refraction, to have diverged from the principal focus, and is traced backward, and the other, which is directed to the optical center, at their intersection, denote the position of this point in the image (Fig. 15).

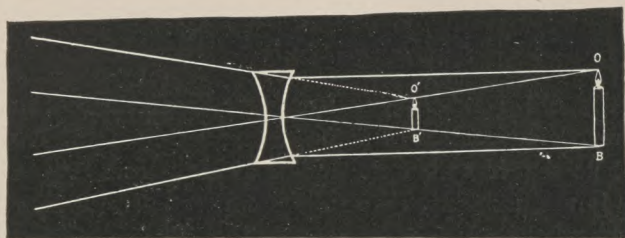

FIG. 15.—Virtual image of a concave lens: $O' B'$ is the virtual image of the candle, $O B$, erect and diminished in size.

Focal Distance of a Lens.—The distance from the optical center of a lens to the focal point is called the *focal distance*.

The length of this depends upon the radii of curvature of the surfaces of the lens and on its index of refraction. Representing the radius by r , the index of refraction of the lens by n , that of air being 1, $F = \frac{r}{2(n-1)}$ is the formula for obtaining the focus of a bispheric convex or concave lens. The formula for a planospheric lens is $F = \frac{r}{n-1}$, as the refraction is effected at one surface.

Numeration of Lenses.—The refractive power of a lens is the inverse of its focal distance. If the refractive power of a lens whose focal distance is 1 meter is represented by 1, then a lens whose focal distance is 2 meters has only one-half the refractive power of the first, since the rays are not bent so

sharply by the second lens. Again, if a lens bends rays so sharply that they meet the axis at $\frac{1}{2}$ meter distance, its refractive power is twice that of a lens of 1 meter focus.

The focus of a biconvex lens (with equal radii), made of glass with an index of 1.50, has the same length as the radius of curvature.

$$F = \frac{r}{2(n-1)} = \frac{r}{2(1.50-1)}$$

$$F = r.$$

Glass used in spectacle lenses has an index of 1.53, consequently—

$$F = \frac{r}{1.06}$$

$$r = 1.06 F.$$

In the old system the lenses were marked according to their radii of curvature in Paris inches, and the focal distance was somewhat less than the radius of curvature. As all the lenses in use had longer focal distances than 1 inch, they were fractions of the refractive power of a lens of 1 inch focus—viz., $\frac{1}{2}$, $\frac{1}{4}$, $\frac{1}{8}$, $\frac{1}{16}$, etc.

In 1867 Nagel proposed to number lenses by their refractive power. By adopting as a standard a lens of longer focal distance than 1 inch,—viz., 1 meter (40 inches),—the greater number of lenses are made multiples of refractive power of the standard, and are based on their focal lengths in meters and fractions of a meter, instead of being based on their radii of curvature.

The term *dioptr* was proposed by Monoyer for a lens of 1 meter focus. A lens of 2 meters focus is only $\frac{1}{2}$ the refractive power, or 0.50 D. The present scale of lenses comprises a series from 0.12 D to 22 D. Between 0.12 D and 1.25 D the lenses have an interval of 0.12 D. From 1.25 D to 5 D the interval is 0.25 D; from 5 to 8 D an interval of 0.50 D; from 8 to 18 D an interval of 1 D; and from 18 to 22 D the interval is 2 D. This uniformity in the intervals between the lenses is an important advantage over the old system, in which the lack of uniformity in this respect was a conspicuous feature.

To find the focal length of any lens in the dioptric system

divide 1 meter, or 100 centimeters, by the number of diopters :

thus the focal length of a lens of 5 D is $\frac{100}{5} = 20$ cm.

	No. of lens in diopters.	Focal distance in millimeters.	Focal distance in English inches.	Nearest corre- sponding lens in old system.
Interval of 0.12 D.	0.12	8000	314.96	
	0.25	4000	157.48	144
	0.37	2666	104.99	
	0.50	2000	78.74	72
	0.62	1600	62.99	60
	0.75	1333	52.5	48
	0.87	1143	44.99	42
	1	1000	39.37	36
	1.12	888	34.99	
	1.25	800	31.5	30
	1.5	666	26.22	24
	1.75	571	22.48	
	2	500	19.69	20
	2.25	444	17.48	18
Interval of 0.25 D.	2.50	400	15.75	16
	2.75	363	14.31	15 or 14
	3	333	13.12	13
	3.25	308	12.11	12
	3.50	285	11.25	11
	3.75	267	10.49	10
	4	250	9.84	9
	4.25	235	9.26	
	4.50	222	8.74	8
	4.75	210	8.20	
	5	200	7.87	
	5.50	182	7.16	7
	6	166	6.54	
	6.50	154	6.06	6
Interval of 0.5 D.	7	143	5.63	5
	7.50	133	5.25	
	8	125	4.92	
	9	111	4.37	4.5
	10	100	3.94	4
	11	91	3.58	3.5
	12	83	3.27	3.25
	13	77	3.03	3
	14	71	2.8	2.75
	15	66	2.64	
	16	62	2.44	2.5
	17	59	2.32	2.25
	18	55	2.17	
	20	50	1.97	2
Interval of 2 D.	22	45	1.79	

In the old system the lenses are ground with a radius of curvature in Paris inches. The focal length is almost exactly the same in English inches as the radius of curvature is in

French inches. The English inch = 25.4 mm.; the French inch = 27.07 mm.; $25.4 \times 1.06 = 26.92$.

In column 3 of the table the focus is given in English inches, as it is customary to compare the French lenses with the diopters by their focal length in English inches. A lens of 1 diopter has a focal length of 39.37 English inches. There is no lens in the old system which corresponds to it exactly. The nearest equivalent would be a lens of 40 inches.

The lenses used for spectacles are spheric and cylindric.

Spheric Lenses.—A spheric lens is represented by a section of a sphere, or of two sections of a sphere placed together

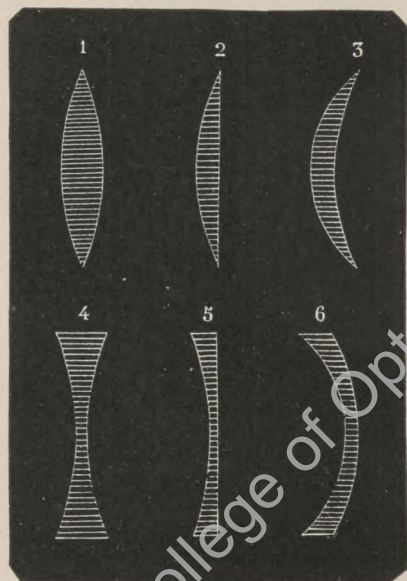

FIG. 16.—1. Biconvex lens. 2. Planoconvex lens. 3. Concavoconvex lens, convergent meniscus. 4. Biconcave lens. 5. Planoconcave lens. 6. Convexoconcave lens, divergent meniscus.

by their plane surfaces. Light passing through a spheric lens is refracted equally in all planes.

Cylindric Lenses.—A cylindric lens is a section of a cylinder parallel to its axis. Light passing through a cylindric lens is not refracted in a plane parallel to its axis, but in a plane perpendicular to the axis; rays are rendered conver-

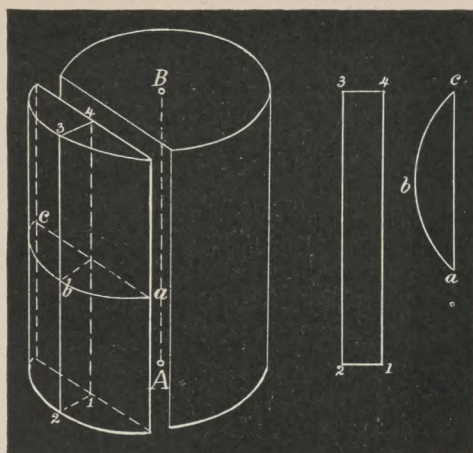

FIG. 17.—Convex cylindric lens, formed by a section of a cylinder parallel to its axis, which acts like a plane lens ($1, 2, 3, 4$), in a direction parallel to the axis of the cylinder (A, B), and like a convex lens (a, b, c), in a direction perpendicular to the axis (Elschnig).

gent or divergent according as the cylinder is convex or concave (Figs. 17, 18).

Convex lenses are designated +; concave lenses, —.

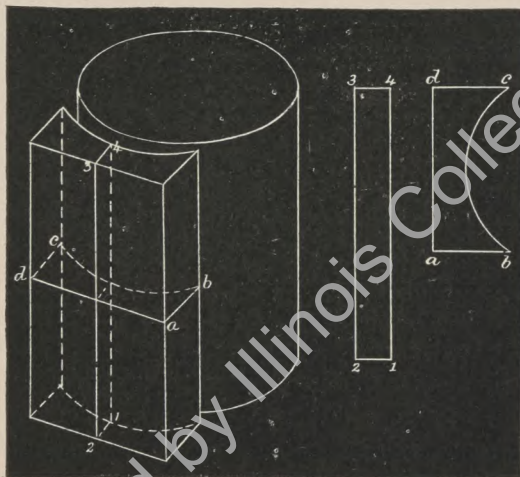

FIG. 18.—Concave cylindric lens, formed from a solid cylinder; in a plane parallel to the axis it acts like a plane lens ($1, 2, 3, 4$), but in a plane perpendicular to the axis like a concave lens (a, b, c, d) (Elschnig).

Toric Lenses.—A solid developed by the revolution of a circle about any axis other than its diameter is known as a *torus*. A *toric lens* may be described as one which is cut from a toric surface by a plane parallel to its axis of development. The optical centering of such a lens requires that both its centers, the center of its circle and the center about which in its development the circle revolves, shall be on the axis of the system (W. S. Dennett).

Combination of Lenses.—If two or more lenses are placed together, for example, + 2 diopters + 3 diopters, and + 4 diopters, the combination forms a dioptric power equal to their sum—viz., 9 diopters; such a combination has, if composed of thin lenses, a focal distance of $\frac{100}{9} = 11$ centimeters. If these lenses are placed at their focal distance from an object, the rays coming from the object, after passing through the lenses, are parallel.

Two or more concave lenses placed together likewise produce a dioptric effect equal to their sum.

Combination of Convex and Concave Lenses.—If a concave and a convex lens of equal strength are placed together, they will neutralize each other so exactly that a distant object viewed through them will appear neither enlarged nor diminished, and there will be no prismatic deviation on gently shaking the lenses in a direction parallel to the surface.

Should they be unequal in strength, on shaking them an object (the edge of a wall or window frame is suitable) will be displaced toward the center of the lens if the concave is stronger, and away from the center if the convex is stronger. The value of the combination will be the difference between the strength of the two. For instance, a + 3 diopter and a - 2 diopter equal + 1 diopter; a + 2 diopter and a - 4 diopter = - 2 diopter.

A - 2-diopter lens gives to parallel rays a direction as if they came from a point 50 cm. away. Conversely, rays diverging from any near point may be represented by a concave lens, the principal focus of which equals that distance. Let rays, for example, diverge from a point 15 cm. away; they evidently are similar to parallel rays which have passed

Combination of Cylindric with Spheric Lenses 37

through a concave lens of 15 cm. local distance, $\frac{100}{18} = 6.66$ diopters.

If it is desired to find the conjugate focal distance of any lens for rays which diverge from 15 cm., 6.66 should be subtracted from the dioptric power of the lens; the remainder gives a lens the focal distance of which is the conjugate desired. If it is desired to find the conjugate focal distance of a 12-diopter lens for rays which diverge from 15 cm., 6.66 should be subtracted from 12 = 5.33 diopters; 18.8 cm. is the conjugate focal distance.

Combination of Cylindric Lenses with Spheric Lenses.—A cylindric lens is curved only in the direction *perpendicular to its axis*; rays which enter the lens are refracted in this plane to the focus of the lens exactly as in the case of a spheric lens.

In the opposite direction, that is, *parallel to its axis*, the surface of a cylindric lens is flat; rays entering are not refracted in this plane, but pass through unchanged. The effect of a cylindric lens placed in front of the eye is to increase or diminish its refraction in the direction at right angles to its axis, but in the opposite direction the refractive power is unchanged (see Figs. 17 and 18).

A convex 4-diopter cylindric lens, with its axis in a vertical direction (written + 4 D cyl., axis 90°), increases the refraction in the horizontal direction 4 diopters, but does not alter the refraction in the vertical direction. The horizontal plane is expressed by the term *horizontal meridian*; the vertical plane by the term *vertical meridian*.

A concave cylindric lens of 4 diopters, with its axis horizontal (written - 4 D cyl., axis 180°), diminishes the refraction of the vertical meridian 4 diopters, but does not affect the refraction of the horizontal meridian.

A convex lens of 3 diopters, combined with a convex cylindric lens of 2 diopters, with its axis vertical (written + 3 D \bigcirc + 2 D cyl., axis 90°), adds to the horizontal meridian + 5 diopters, but to the vertical meridian only 3 diopters.

The combination of a convex spheric lens with a concave cylindric lens has the following effect: In the direction parallel

to the axis of the cylinder the combination equals the full refraction of the spheric; in the direction at right angles to the axis of the cylinder the refraction is equal to the difference between the two lenses. If the convex spheric is stronger than the concave cylinder, the difference is still represented by a convex glass. For example, $+2\text{ D sph.}, \ominus -1.50\text{ D cyl., axis } 180^\circ = +0.50\text{ D sph.}, \ominus +1.50\text{ D cyl., axis } 90^\circ$, because $+2\text{ D}$ in the meridian of 180° is not diminished, but in the meridian of 90° it is reduced to $+0.50\text{ D}$. Now, $+0.50\text{ D sph.}$ produces this amount of refraction at 90° , and supplies $+0.50\text{ D}$ of the requisite $+2\text{ D}$ at 180° , leaving $+1.50\text{ D}$ to be supplemented by a cylindric lens with its axis at 90° .

In place of writing $+2\text{ D sph.}, \ominus -1.50\text{ D cyl., axis } 180^\circ$, a more simple expression would be $+0.50\text{ D sph.}, \ominus +1.50\text{ D cyl., axis } 90^\circ$.

When, however, the concave cylindric lens is stronger than the convex spheric, the difference is represented by a concave lens, thus $+3\text{ D sph.}, \ominus -6.50\text{ D cyl., axis } 180^\circ$, signifies in the horizontal meridian convex 3 D , and in the vertical meridian concave 3.50 D . It is necessary to combine a convex with a concave lens in order to obtain this effect. The refractive power of this combination can be expressed in three different ways:

$+3\text{ D sph.}, \ominus -6.50\text{ D cyl., axis } 180^\circ$.

$-3.50\text{ D sph.}, \ominus +6.50\text{ D cyl., axis } 90^\circ$.

$+3\text{ D cyl., axis } 90^\circ \ominus -3.50\text{ D cyl., axis } 180^\circ$.

In the first combination $+3\text{ D sph.}$ gives the $+3\text{ D}$ necessary for the horizontal meridian, but increases the refraction of the vertical meridian 3 D instead of diminishing it; therefore the $-6.50\text{ D cyl., axis } 180^\circ$, expends 3 D of its refractive power in neutralizing the effect of the $+3\text{ D sph.}$, and with the remainder diminishes the refraction of the vertical meridian 3.50 D .

In the second combination, $-3.50\text{ D sph.}, \ominus +6.50\text{ D cyl., axis } 90^\circ$, the concave spheric lens diminishes the refraction of the vertical meridian 3.50 D , but also diminishes the refraction of the horizontal meridian 3.50 D ; as this already requires $+3\text{ D}$, we must add $+3.50\text{ D}$ more to compensate for the concave spheric, making $+6.50\text{ D cyl., axis } 90^\circ$.

In the third combination, $+3$ D cyl., axis 90° \ominus -3.50 D cyl., axis 180° , $+3$ D cyl., axis 90° increases the refraction of the horizontal meridian without altering the refraction of the vertical meridian, and the -3.50 D cyl., axis 180° diminishes the refraction of the vertical meridian without affecting the refraction of the horizontal.

With the combination of a convex spheric and cylindric lens, *e. g.*, $+3$ D sph., \ominus $+2$ D cyl., axis 90° , a concave 0.50 D cylinder with its axis at right angles to the axis of the convex cylinder, in this case at 180° , diminishes the refraction of the vertical meridian 0.50 D, the combination then equals $+2.50$ D in the vertical meridian and $+5$ D in the horizontal $= +2.50$ D sph., \ominus $+2.50$ D cyl., axis 90° .

A convex cylinder $+0.50$ D added to the same combination, with its axis at right angles to the axis of the first cylinder, that is, $+0.50$ D cyl., axis 180° with $+3$ D sph., \ominus $+2$ D cyl., axis 90° , increases the refraction in the vertical meridian $+0.50$ D. The combination then equals $+3.50$ D in the vertical meridian, $+5$ D in the horizontal. This is obtained by $+3.50$ D sph., \ominus $+1.50$ D cyl., axis 90° .

Visual Angle.—The apparent size of an object depends upon the size of the *visual angle*.

The visual angle is the angle formed by the lines drawn from the two extremities of an object to the nodal point of

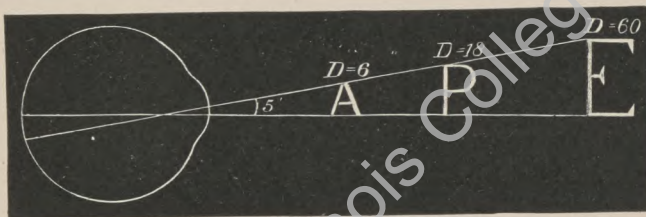

FIG. 19.—The visual angle.

the eye. The *nodal point* of the eye is analogous to the optical center of a lens. It is situated 15 mm. in front of the retina, and 7 mm. behind the cornea. Rays directed to this point pass through without deviation.

As the rays directed to the nodal point of the eye are not

refracted, but continue the same course until they strike the retina, if lines are drawn from the extremities of an object through the nodal point of the eye, and continued until they fall upon the retina, the size of the retinal image of the object is obtained.

The figure shows that the object, in order to subtend the same angle, must be larger the farther it is removed from the eye. The letter *A*, seen clearly at 6 meters, would have to be three times as large in order to be seen distinctly at 18 meters, and ten times as large in order to be seen clearly at 60 meters. The visual angle in the three cases remains the same.

Retinal Image in Emmetropia.—In the emmetropic eye the *nodal point* is situated 7 mm. behind the cornea and 15 mm. in front of the retina. The size of the retinal image is to the size of the object as the distance from the retina to the nodal point (15 mm.) is to the distance from the nodal point to the object. Therefore, if an object is situated at 1 meter distance (1000 mm.), its image will be $\frac{15}{1000}$ of the size of the object.

Retinal Image in Ametropia.—In the hyperopic eye, the axis of which is shorter than that of the emmetropic eye, the retina is situated nearer the nodal point; the image is therefore smaller. In myopia the axis of the eye is longer; the retinal image is, therefore, larger.

Visual Acuteness; Limit of Perception.—An object 1 cm. in size, placed 1 meter distant from a normal emmetropic eye (that is, an eye without any error of refraction), is plainly visible. If this object is moved farther and farther away, it forms a progressively smaller visual angle, until a point is reached beyond which it cannot be perceived, owing to the diminutive size of the visual angle. The *limit of perception* has now been reached.

The angle which the object subtends at this distance from the eye represents the maximum *acuteness of vision*. An object twice the size would be seen distinctly at twice this distance. An object one-half the size could not be distinctly seen at more than half this distance. In general terms the size of

the object denoting the acuteness of vision is always proportional to the distance.

Normal Acuteness of Vision.—Snellen determined the normal acuteness of vision to be the power of distinguishing letters subtending an angle of $5'$. These letters are formed of strokes whose width is $\frac{1}{5}$ the size of each letter; consequently they are seen under an angle of only $1'$. The openings in the letters and the spaces between contiguous strokes, as nearly as possible, are made to conform to the same angle.

FIG. 20.—Two of Snellen's test-types.

The relation of the size of the letter to the distance at which it should be discerned by a normal eye is expressed by twice the tangent of half the angle of $5' = 0.001425$. The size of a letter the perception of which constitutes normal vision at a given distance may be obtained by multiplying the distance by 0.001425 . At the distance of 1 meter the size of this standard letter is 1.42 mm. (0.001425×1000 mm.). At a distance of 6 meters the size of the letter required is 8.5 mm. (1.425×6). The size of the retinal image of a standard letter of 6 meters $= \frac{15}{6000}$ of 8.5 = 0.02124 mm., and the strokes, or openings, being $\frac{1}{5}$ the size, have an image of 0.00425 mm. A large number of people, after correction of their ametropia, have a visual acuity of 1.25 of normal, and therefore letters constructed on an angle of $4'$ have been used for testing visual acuity. The retinal images of the strokes of such letters are $\frac{4}{5}$ of $0.00425 = 0.00341$ mm. The size of the cones of the macular region varies from 0.0033 to 0.0036 mm., showing a most interesting relation between the limit of perception and the anatomic structure of the retina.

ACCOMMODATION.

Mechanism of Accommodation.—Inasmuch as the eye is inextensible, it cannot adapt itself for the perception of objects situated at different distances by increasing the length

of its axis, but only by increasing the refractive power of its lens. Rays diverging from near objects are thus brought to a focus at the same distance as the rays diverging from remote objects. This power the eye possesses of adapting its refraction for different distances is called *accommodation*, and the change required in its optical adjustment is effected by the ciliary muscle in the following manner: The ciliary muscle, which lies between the sclera and the ciliary processes, and which is attached posteriorly to the choroid tract by fibers known as the *tensor choroideæ*, contracts. This contraction

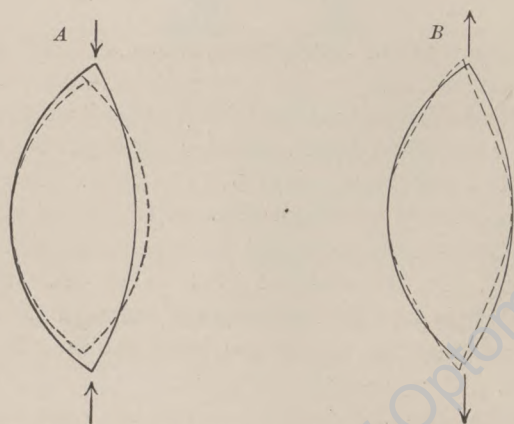

FIG. 21.—*A*, Accommodation according to Helmholtz. The dotted line represents the thicker form assumed by the lens when the traction of the zonula is diminished by the contraction of the ciliary muscle. *B*, Accommodation according to Tscherning. The unbroken lines show the lens at rest. The dotted lines show the change occurring during accommodation, supposed to be due to the traction of the zonula being increased by the contraction of the ciliary muscle (Cutler).

draws forward the choroid and ciliary processes, to which is attached the suspensory ligament of the lens or zonula of Zinn. Hence the zonula is relaxed, and the tension which it has exerted on the lens capsule is removed. The crystalline lens, a soft and elastic body, thus freed from compression, tends to assume a spheric shape, bulges forward, and becomes more convex. It has, in effect, added to its anterior surface another convex lens. As the ciliary muscle contracts more vigorously, this added convex lens becomes stronger. This is the Helm-

holtz theory, and attempts to disprove it have not been successful, as has been ably shown by C. Hess.

Tscherning holds a different view of the mechanism of accommodation, thus expressed by Colman Ward Cutler: Accommodation does not depend on a relaxation of the zonula of Zinn, but on its tension through the agency of the ciliary muscle, whereby the peripheral portion of the lens is flattened and the curve of the anterior surface, from an approximately spheric, approaches a hyperboloid form.

Karl Grossmann's careful investigation of a case of congenital aniridia indicates that the following changes occur during

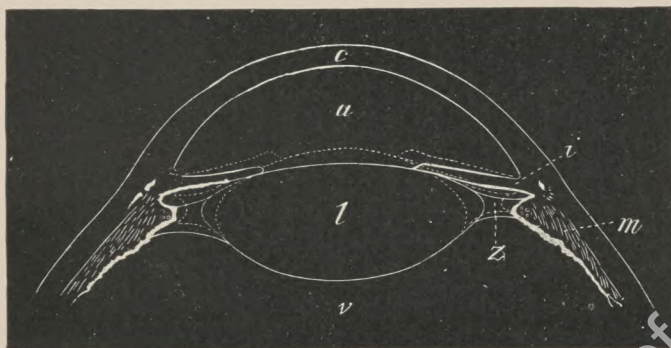

FIG. 22.—Increased convexity of the lens during accommodation. The solid white outline of the lens, *l*, shows its form when relaxed. The dotted line shows the increased curvature of the anterior surface during accommodation, and its advancement forward into the anterior chamber, *a*. *Z* is the suspensory ligament; *m*, the ciliary muscle; and *i*, the iris (Landolt).

accommodation: The diameter of the lens equator becomes smaller; the antero-posterior diameter of the lens increases; the anterior pole of the lens moves forward, and its posterior pole backward; both the anterior and posterior surfaces of the lens form a lenticonus; the lens *in toto* moves upward and inward.

Exercise of Accommodation.—If an emmetropic individual wishes to see an object situated, for example, 25 cm. distant, he must exercise his power of accommodation to such a degree that in effect he adds to his crystalline lens another lens of 4 diopters—*i. e.*, one having a focal length of 25 cm. Rays diverging from 25 cm. are thus given a parallel direc-

tion and are brought to a focus on the retina by the original refractive power of the eye.

The degree of accommodation varies according to the distance of the object; it is not possible for an eye to be adapted for two different distances at one time. By means of the accommodation the eye is adjusted for all distances between its farthest and nearest point of distinct vision.

The **far point** of an eye, *punctum remotum*, is the point from which come rays having the least divergence, or toward which go rays having the greatest convergence that allows their focusing on the retina. From this point rays are focused on the retina with the ciliary muscle entirely relaxed, the refraction of the eye being at its minimum, R . This point, or its distance from the eye, is designated r .

The **near point** of an eye, *punctum proximum*, or p , is the point from which come the most divergent rays that can be focused on the retina. These are focused with the ciliary muscle contracted to its fullest extent, and the eye in its condition of maximum refraction, expressed by P .

The **range of accommodation**, likewise denominated the *power* or *amplitude of accommodation*, is the difference between the refractive power of the eye accommodated for its far point and accommodated for its near point. This is expressed by A . $A = P - R$.

As the refractive power is the inverse of the focal distance, the refractive power of the eye, when accommodated for its far point r , is $R = \frac{1}{r}$. If we express the value of r in meters, we shall then have the refractive power of the eye expressed in diopters, a diopter being a lens of 1 meter focus. If $r = 1$ meter, $R = \frac{1}{1} = 1$ diopter = 1 D. If r is infinitely distant, $R = \frac{1}{\infty} = 0$.

In the same manner $\frac{1}{p} = P$, the refractive power of the eye when accommodated for its nearest point. If we obtain the value of p in centimeters and wish to know how many diopters

it equals, we must divide 100 by the number of centimeters equal to p . Let $p = 10$ cm., then $P = \frac{100}{10} = 10$ D. If p is expressed in fractions of a meter, we obtain the same result: by dividing 1 by the value of p , in meters, 10 cm. $= \frac{1}{10}$ of a m. $P = \frac{1}{\frac{1}{10}} = 10$ D, or, in decimals, $1 \div 0.1$ m. $= 10$ D—that is, in order to focus rays from 10 cm., we require 10 times as much accommodation as is necessary to focus rays from 1 meter, and since an eye adapted to a distance of 1 meter exerts 1 diopter of accommodation, at a distance of $\frac{1}{10}$ m., or 10 centimeters, it must exert 10 diopters of accommodation.

To find the range of accommodation we must first determine the far point. This is accomplished by means of test-letters held in front of the patient. If the patient has maximum acuity of distant vision, r is infinite [when $R = \frac{1}{\infty} = 0$] or negative. If vision is less than normal at 6 meters, but is normal at 1.5 meters, $r = 1.5$ meters; R then $= \frac{1}{1.5} = 0.66$ D.

If distant vision becomes or remains distinct when a convex glass of 2 D is placed before the eye, then $R = -2$ D; that is, the far point of such an eye is negative, a point behind the retina toward which rays converge. This condition is further discussed on page 157.

The *near point* is found by holding in front of the patient finely printed reading-matter, and measuring the nearest distance to his eye at which this is distinct. For this purpose large print may be reduced by photolithographing, so as to subtend the standard angle of 5' at a distance of 25 cm. or less, and is usually arranged on suitably shaped cards.

The *formula for obtaining the range of accommodation* is $A = P - R$. If p is at 20 cm., $P = \frac{100}{20} = 5$ D, and r is at infinity, $R = 0$, then $A = P = 5$ D. This is the case in emmetropia.

If p is at 10 cm., $P = \frac{100}{10} = 10$ D, and r is at 25 cm., $R =$

$\frac{100}{25} = 4$ D, then $A = 10 \text{ D} - 4 \text{ D} = 6 \text{ D}$. This is the case in myopia of 4 D. P is greater than A .

If p is at 50 cm., $P = \frac{100}{50} = 2 \text{ D}$, and r is negative, -25 cm. $R = \frac{100}{-25} = -4 \text{ D}$. $A = 2 - (-4) = 2 + 4 = 6 \text{ D}$. This

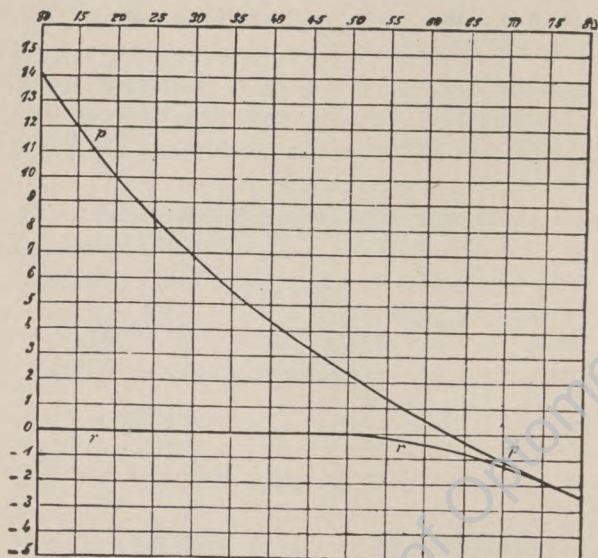

FIG. 23.—Diagram of the range of accommodation. The vertical column of figures on the left hand side indicates the diopters of accommodation. The horizontal line of figures at the top represents the ages. The curved line, $p p$, represents the refractive power of the eye at different ages, when accommodated for its near point. The line $r r$ represents the refraction of the eye when relaxed for its far point. At fifty-five years it is supposed to become hyperopic; r then becomes negative (Landolt).

is the range of accommodation in a hyperope of 4 D, and equals the sum of P and R .¹

The near point is closer to the eye in young life, while the

¹ p refers to the distance of the near point in centimeters. P refers to the refractive power of the eye in accommodation for p . r refers to the distance of the far point. R refers to the refraction of the eye when accommodated for r .

lens is soft; as age advances the lens becomes harder and the near point gradually recedes until, at about the age of seventy, the near point has reached infinity, and p and r then coincide, and there is no range of accommodation.

The failure of the accommodation due to age is termed *presbyopia*. This is more fully described under Presbyopia (see page 189).

The *range of accommodation* is nearly constant for the same age, so that if p is nearer than it should be, myopia may be suspected, or if it is farther away than the average, hyperopia (Fig. 23). For this purpose the table given below is used, which records the average of P in diopters and p in centimeters for the different ages.

TABLE OF THE RANGE OF ACCOMMODATION.

10 years	14 diopters	$p = 7$ cm.
15 "	12 "	" = 8.3 "
20 "	10 "	" = 10 "
25 "	8.5 "	" = 12 "
30 "	7 "	" = 14 "
35 "	5.5 "	" = 18 "
40 "	4.5 "	" = 22 "
45 "	3.5 "	" = 28 "
50 "	2.5 "	" = 40 "
55 "	1.75 "	" = 55 "
60 "	1 "	" = 100 "
65 "	0.75 "	" = 133 "
70 "	0.25 "	" = 400 "
75 "	0 "	" = ∞ "

Angle Gamma: Angle Alpha.—The eye, in looking at any object, is directed forward in such a manner that the image is formed on the *macula lutea*. The eye is now said to "fix" the object. A line drawn from the object thus fixed to the macula lutea is called the *visual line*, or *visual axis*.

The point about which the eye revolves, in order to be brought into this position, is called the *center of rotation*, and has its position 14 mm. back of the cornea. The line which connects the object with the center of rotation is designated the *line of fixation*.

The *optic axis* is an imaginary line, passing through the

center of the cornea and lens and the point of rotation, to the posterior pole of the eye—*i. e.*, a point usually between the macula and optic papilla.

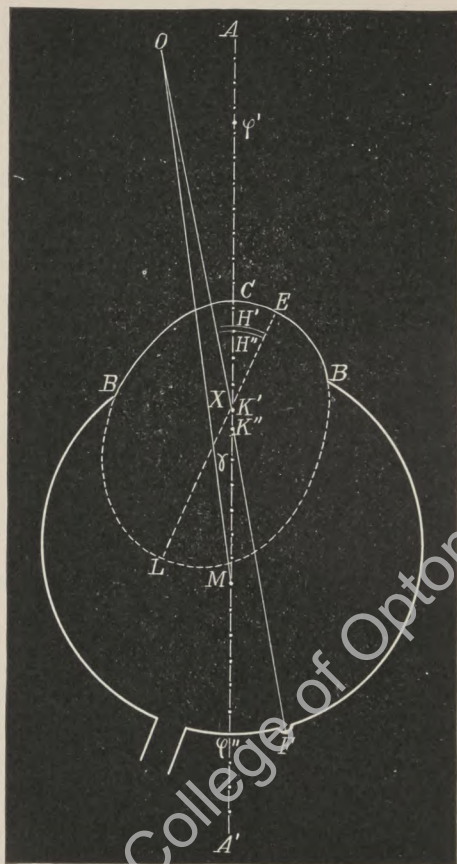

FIG. 24.—Angle alpha and angle gamma: AA' , Optic axis; OE , visual line; OM , line of fixation; EL , major axis of corneal ellipse. The line of fixation does not correspond with the optic axis, but forms the angle OMA , angle gamma nearly equal to the angle OXA , formed by the visual line with the optic axis. OXA may be considered as the angle gamma. The visual line does not pass through the summit of the corneal curve, E , but forms with the axis of the cornea, EL , the angle OXE , the angle alpha (Landolt).

If the macula lutea coincided with the posterior extremity of the optic axis, the visual line, line of fixation, and optic axis

would also coincide. Generally, this coincidence does not exist. In emmetropia and hyperopia the optic axis passes to the inner side of the macula lutea, and the visual line and line of fixation then form angles with the optic axis. In Fig. 24 AA' is the optic axis passing through the center of the cornea, C , the nodal points of the eye, $K'K''$, and the center of rotation, M . OF is the visual line connecting the object, O , with the fovea, F . OM is the line of fixation, drawn from O to the center of rotation, M . The eye, in order to fix O , has its optic axis, AA' , deviated outward. The angle formed by the line of fixation, OM , with the optic axis AA' , is called the *angle gamma*, γ , or the angle formed by the visual line with the optic axis may be considered as the angle gamma.

The significance of this angle is that a person, while really fixing an object, seems to have a divergence of the visual lines—divergent squint. In estimating the degree of a divergent strabismus it is necessary to consider the value of this angle. The amount of the angle gamma is usually 5° , but it may reach as much as 10° . When the anterior extremity of the visual line passes to the inner side of the optic axis, the angle gamma is positive, or $+$; this is the usual condition in emmetropia and hyperopia. The convergence of the visual line exceeds the convergence of the optic axis by the amount of this angle. When the visual line coincides with the optic axis, there is no angle gamma. The visual line in high myopia sometimes passes to the outer side of the optic axis. The eyeball must then be deviated inward in order to fix on the object. This produces the effect of a convergent squint. It must be distinguished from squint; and if convergent strabismus also exists, the value of this angle must be deducted from the apparent squint. In this latter form of the angle gamma, where the anterior extremity of the visual line passes to the outside of the optic axis, the angle is negative, or $-$. The convergence of the visual line is less than the convergence of the optic axis by the amount of this angle.

The amount of this angle may be measured by placing the patient before the perimeter as if his field were to be taken (see page 681). The eye is fixed on the central point, and a

lighted candle is moved along the arc in a horizontal direction until its reflection is obtained from the portion of the cornea corresponding to the center of the pupil. The position of the candle may now be read from the arc in degrees, and represents the size of the angle gamma.

The apex of the cornea does not generally coincide with the center of the cornea, but is displaced laterally. The major axis of the corneal ellipse, represented in the figure by EL , therefore forms an angle with the visual line. The *angle alpha* is the angle formed by the visual line with the major axis of the corneal ellipse. It is *positive* when the major axis of the cornea passes to the outer side of the visual line; if the corneal axis passes to the inner side of the visual line, the angle alpha is *negative*. In the figure the angle OXA is the *angle gamma*; the angle OXE is the *angle alpha*.

From what has been said it will be seen that the visual line is a secondary axis to the optical system of the eye. The oblique position of the refracting surfaces to the visual line may be the cause of an increased refraction in the horizontal meridian constituting astigmatism.

CONVERGENCE.

In the visual act of one eye the sensation conveyed to the brain is projected outward over the same course by which it arrived—that is, the object is referred to a position in the field of vision which it actually occupies. If the projection outward of the images of the two eyes is such that they overlies each other, the person will have single vision; if, however, they are projected in different positions, double vision is the result.

The images are projected in different positions when they are not formed on *identical points* of the two retinas. The *fovea centralis* being the most sensitive portion of the retina, the eye is naturally so directed toward an object that the image is formed upon it. The eye is then said to *fix* the object. The foveæ of the two eyes are identical points, and images formed on them are projected outward so as to overlies or fuse into each other; points at a corresponding distance to the right of each fovea, or to the left, or upward or downward,

are also identical, and images formed on them produce but a single impression. Objects in the field of vision to the right of the point of fixation form a retinal image to the left of the fovea. Objects to the left of the point of fixation form an image to the right of the fovea (see Figs. 195, 196). All images formed on the retina to the right of the fovea are projected outward to the left. Those formed on the left of the fovea are projected to the right; in the same way those formed on the upper part of the retina are projected downward, and those formed on the lower part of the retina are projected upward.

The eyeballs are separated laterally, on the average, 64 mm. in adult eyes. In looking at a distant object, if the axes of the eye are parallel, the images are formed on corresponding points of the retinas, but when the object is at some nearer point, the eyes must be turned inward in fixing the object, to compensate for their lateral separation. This function of the eyes is termed *convergence*.

The eyeball is rotated inward by the internal rectus muscle, so that its visual line is directed toward the object. This function is very closely associated with that of *accommodation*; one cannot act in any very great degree without the other also coming into play. The movement inward of the eye is measured by the angular deviation of the visual line, termed the *angle of convergence*.

The unit of convergence is the angle through which the visual axis moves to fix on a point 1 meter distant. This is termed *1-meter angle of convergence* (Nagel) (Fig. 25). If the object



FIG. 25.—Meter angles of convergence (Landolt).

fixed is only $\frac{1}{2}$ meter distant, the movement will be twice as great; it is then 2-meter angles. A point $\frac{1}{3}$ of a meter would require 3-meter angles, and so on. Ten-meter angles of convergence mean that the eye is directed to a point only $\frac{1}{10}$ of a meter distant.

Meter Angle.—In the figure, O and O' represent the centers of rotation of the two eyes; OO' is the distance between these points, termed the interocular distance. It is measured by the distance between the pupils during fixation for remote objects. OM is one-half this distance.

The line CM is perpendicular to OO' . When the object is situated on the line CM , the convergence of each eye is equal. When the visual lines JO and $J'O'$ are parallel, the angle of convergence is *nil*; when, however, the visual lines are directed to C' , 1 meter distant, OJ has deviated to OC' . $JO C'$ is the angle through which the visual line has moved to fix on C' . This is 1-meter angle of convergence.

CM being parallel to JO , $OC'M$ is equal to $JO C'$.

In the right-angled triangle $OC'M$, OM equals one-half the interocular distance.

OC' = the distance of the point of fixation.

OM

OC' = the sine of the angle $OC'M$.

The average interocular distance is 64 mm. $OM = \frac{1}{2}$ of 64, or 32 mm. OC' is 1 meter distant.

$\frac{OM}{OC'} = \frac{32}{1000}$

$= 0.32$ = the sine of 1-meter angle. This corresponds to $1^\circ 50'$.

If the eye is directed to a point $\frac{1}{2}$ meter distant, C'' , the visual line will deviate twice as much—that is, it deviates 32 mm. at $\frac{1}{2}$ meter distance. If the point of fixation is only $\frac{1}{10}$ of a meter distant, the amount of convergence will equal 10-meter angles.

To find the value of this in degrees we employ the same formula as above:

OM

OC^{10}

= sine of angle $OC^{10}M$. $OM = 32$. $OC^{10} = \frac{1}{10}$

meter = 100 mm. $\frac{32}{100} = 0.32$, the sine of angle of convergence, = $18^\circ 40'$.

The value of the meter angles in degrees is obtained very nearly by multiplying $1^\circ 50'$ by the number of meter angles. The value of the meter angle varies with the interocular distance, and as there is considerable difference in this distance, a separate calculation is necessary for each individual.

A more simple method of determining the value of the meter angle is to find its relation to the centrad. The centrad

is a prism which deviates a ray the $\frac{1}{100}$ part of the radius, measured on the arc (see page 20). The deviation of the meter angle is measured on the sine. For the angles obtained, the sine and arc are almost equal.

One-meter angle equals a deviation of 32 mm. (the average distance between the centers of rotation of the eyes being 64 mm.) at 1 meter distance = 32 in 1000 mm., or 3.2 in 100 = 3.2 centrad. One centrad = 0.57295° ; 3.2 centrad = $1^\circ 50'$. Ten-meter angles equal a deviation of 32 mm. in $\frac{1}{10}$ meter, 100 mm., 32 in 100, or 32 centrad = $18^\circ 20'$. A 32-centrad prism not only gives us the value of 10-meter angles of convergence, but, placed before the eye with the base inward, it takes the place of 10-meter angles of convergence, so that the eye, without any convergence, would see an object on the line $C'M$, 10 centimeters distant, as if it were situated at a remote distance.

The convergence becomes *greater* as the point of fixation approaches *nearer*. The number of meter angles is, therefore, inversely proportional to the distance expressed in meters. We thus designate the convergence in terms which indicate the same number of units of convergence as the diopters of accommodation necessary for the same distance. An emmetrope, in looking at an object $\frac{1}{4}$ meter distant, would employ 4-meter angles of convergence and 4 diopters of accommodation.

The **amplitude of convergence** is the number of meter angles of convergence which the eyes can call into action. It is measured from the *far point of convergence* to the *near point of convergence*.

The far point of convergence is the point to which the visual lines are directed when the convergence is relaxed to its utmost; the near point of convergence is the point to which the visual lines are directed when the convergence is at its maximum. If in the minimum degree of convergence the visual lines are parallel, the far point of convergence will be at an infinite distance. Usually the visual lines actually diverge forward at the minimum of convergence, constituting an outward squint, and converge by their posterior extremities toward a point behind the eyes. When this is the case, the far point and a portion of the amplitude of convergence are

negative. In some cases, with the convergence relaxed to its fullest extent, the visual lines still deviate inward, constituting an internal squint. The convergence will in such a case always be entirely positive.

Relation between Accommodation and Convergence: Relative Accommodation.—While the two functions of convergence and accommodation, as has already been stated, are closely associated, there is still some independence of action. In other words, it is possible to accommodate several diopters without any convergence and to converge several meter-angles without accommodation. If the visual axes converge to a given point, the accommodation may be increased to a certain limit. The increased amount of accommodation exercised under these circumstances is measured by the ability to overcome concave glasses while the object still remains distinctly in view, and is denominated *the positive part of the relative accommodation*. It is also possible, while the visual lines converge for a given near point, to relax the accommodation from its association with that degree of convergence by placing convex glasses before the eyes, the object still remaining distinctly in view. This relatively diminished amount of accommodation is called *the negative part of the relative accommodation*. That convergence may be altered while the same effort of accommodation is maintained is demonstrable by placing a prism with its base inward before one eye, which then rotates outward, in order that the object may be seen singly, this object at the same time being perfectly distinct. Evidently the same effort of accommodation has been maintained, although the convergence of the visual axes is altered. At the far point of accommodation and convergence the accommodation has somewhat more play; at the near point, however, convergence has much the larger movement. The amplitude of convergence does not always diminish with age, as does the accommodation. Some persons, however, have a diminished convergence power or endurance, owing to changes in the ocular muscles similar in kind, though less in degree, to the senile changes which usually occur in other parts of the muscular system.

CHAPTER II.

EXAMINATION OF THE PATIENT AND EXTERNAL EXAMINATION OF THE EYE; FUNCTIONAL TESTING.

A SYSTEMATIC method of examination of each case should be practised in order to secure the preservation of careful records. For this purpose the following order of examination may be used:¹

Name and residence.

Age, sex, race, married, single, or widowed.

Family history: hereditary tendencies; general and ocular health of parents, brothers, sisters, etc.

Personal history: children, their general and ocular health; miscarriages; menopause; former illnesses; syphilis; gonorrhea; injuries.

Occupation: relation of work to present indisposition.

Habits: brain use; tobacco; alcohol; narcotics; sexual.

Date and mode of onset and supposed cause of present trouble; outline of its course.

Organs of digestion: teeth; tongue; stomach; bowels.

Organs of respiration: nose; throat; lungs.

Organs of circulation: heart; pulse; blood.

Kidneys: examination of urine.

Abdominal organs: liver; spleen.

Organs of generation; menses; leukorrhea; uterine disease.

Nervous system; intelligence; evidences of hysteria; hallucinations; sleep; vertigo; gait; station; tendon- and muscle-jerks; paralysis; tremor; pain; subjective sensations; convulsions; headaches and their position.

Eyes: previous attacks of inflammation; injuries; infections; ocular palsy or squint; amblyopia; previous use of glasses; ability to use eyes.

Direct inspection and examination of eyes: inspection of the skull and orbits (symmetry or asymmetry); ciliary borders; puncta lachrymalia; upper and lower cul-de-sacs; conjunctivæ; caruncles; corneæ (oblique illumination and loupe); irides (mobility and color); anterior chambers (depth and character of contents); vision; accommodation; balance external eye muscles; adduction, abduction, sursumduction; position of eyes; mobility of globe;

¹ This order of examination is modified from the one employed by Dr. Weir Mitchell in the Infirmary for Nervous Diseases.

tension; light-sense; color-sense; fields of vision; field of fixation; ophthalmoscope; ophthalmometer; retinoscope: test-lenses.

This schedule of examination must be modified to suit individual cases, as these present trivial local lesions directly discoverable by inspection, or forms of disease requiring detailed study for their proper interpretation.

Direct Inspection of the Eye.—After the preliminary examination which the case demands, the surgeon proceeds to the direct inspection of the eye. The surfaces of the lids should be examined for swollen superficial veins, a common



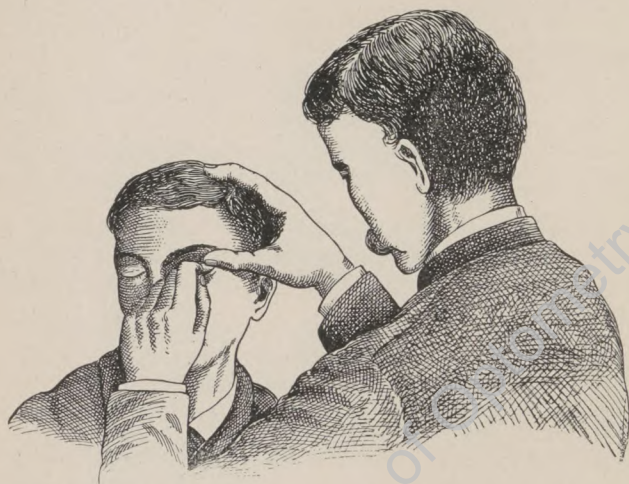

FIG. 26.—Position of hands in the act of everting the eyelid.

index of inflammation of the globe; their edges for inflammation, parasites, and misplaced cilia; the puncta for permeability, pressure at the same time being made over the lacrimal sac in order to express from it through the puncta any contained fluid; the upper and the lower conjunctival cul-de-sac for accumulated secretion, granulations, and foreign bodies; the palpebral conjunctiva for hardened secretion in glands; the caruncles for swelling, attached foreign bodies, and irritation by incurved cilia; and the conjunctiva for the information to be derived from its blood-vessels.

In order to evert the lid, observe the following rules: Require the patient to turn the eye strongly downward, seize gently the central eyelashes of the upper lid between the index-finger and thumb of the left hand, draw the lid downward and away from the ball, place the point of the thumb of the right hand above the tarsal cartilage of the lid which is to be everted, the remaining fingers being steadied on the brow, and, by a quick movement, turn the edge of the lid over the point of the thumb, while this is simultaneously depressed.



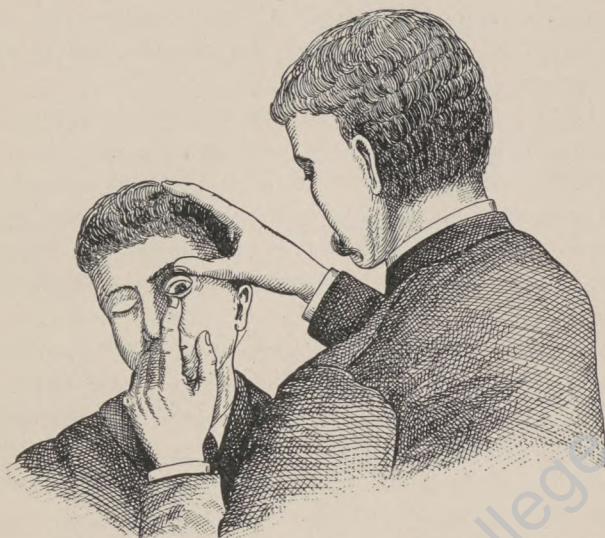

FIG. 27.—Eyelid everted for examination of its under surface and the upper part of globe.

During the entire manœuver insist upon the downward direction of the patient's eyes; otherwise the lid cannot be turned without undue force and pain. When there are no lashes on the upper ciliary margin, the lower lid should be pushed beneath the edge of the upper in such a manner that it acts as a wedge on which the superior lid is then everted.

The surgeon should inspect the skin of the face and forehead, examine the orbits by palpation, ascertain the action of the orbicularis by causing the patient to close his eyes as if

in sleep, and study the length, width, and symmetry of the palpebral fissures and the condition of the commissural angles.

Blood-vessels of the Conjunctiva.—In health only a few conspicuous blood-vessels are to be observed; in inflammation many more become visible. The arteries of the conjunctiva are derived from the palpebral and lacrimal branches of the ophthalmic; those of the episcleral tissue arise from the anterior ciliary branches of the ophthalmic, while the border of the cornea is surrounded by a plexus of capillary loops derived from the anterior ciliary vessels. This blood-supply may be conveniently divided, as Mr. Nettleship has done, into three systems:

System I.—Posterior conjunctival vessels, whose congestion produces a bright red, velvety color, moving, on pressure of the eyelids, with the shifting of the conjunctiva, usually associated with mucopurulent secretion, and indicating conjunctivitis. Conjunctival congestion is most intense at the fornix and in its neighborhood, and decreases as the corneal margin is approached.

System II.—Anterior ciliary vessels, composed of perforating and non-perforating arteries and veins. The perforating arteries, which supply the sclerotic, iris, and ciliary bodies, are the branches seen in health entering about 5 mm. from the corneal margin, their points of entrance, in dark-complexioned people, often being distinctly tinted.

The non-perforating (episcleral) branches, invisible in the normal eye, produce, when congested, a pink zone surrounding the cornea ("ciliary congestion," "circumcorneal zone"), not moving on pressure of the lids with the shifting of the conjunctiva, unassociated with purulent discharge, and one indication of iritis. Ciliary congestion is most distinct around the corneal margin and lessens as the fornix is approached. As Haab remarks, the most congested circumcorneal zone is least involved in pure conjunctival congestion.

The perforating veins and their non-perforating (episcleral) twigs, when congested, create a zone of dusky hue, often a symptom of glaucoma, or appear in unequal, deep-seated

patches of lilac or violaceous color, pointing to cyclitis or scleritis.

System III.—Anterior conjunctival vessels and the plexus of capillaries surrounding the cornea, derived from anterior ciliary vessels through whose numerous small branches anastomosis between System I. and II. takes place. Their congestion produces a circle of bright-red injection, often partly on the cornea, a sign of inflammation of this membrane, and typified in the early vascular stages of interstitial keratitis (see page 341).

In addition to these three varieties of congestion, numerous departures are noticeable, making it impossible to separate the form and specify the individual system involved. In these types is found a definite local injection, as the leash of vessels passing to a corneal ulcer; or all the systems are commingled in a general inflammation.

Temperature of the Conjunctival Sac.—According to Silex, the temperature of the lower human conjunctival fold is 35.55°C . (95.99°F .)—*i. e.*, about 2°C . lower than that of the rectum. There is an average increase of 0.98°C . in inflamed eyes, the highest temperature being found in acute iritis. The temperature of the cornea is about 29°C . (Leber).

Inspection of the cornea reveals inflammation, vascularization, ulceration, opacities, and foreign bodies. Slight irregularities are detected by placing the patient before a window, while the eyes are made to follow the uplifted finger held about one foot from the face, and moved in various directions. The image of the window-bars reflected from the cornea will be broken as it crosses the spot of inequality.

A more accurate method is to employ a *keratoscope* (Placido's disc). This instrument consists of a disc shaped like a target, upon which are drawn concentric black circles, a sight-hole being in the center. The patient is placed with his back to the window, while the surgeon holds the instrument in front of the eye, and, looking through the central aperture, observes the reflections of the circles from the cornea. If these are broken or distorted, the indications of irregularity in the surface are present.

Minute abrasions and ulcers, if suspected, and yet not determined, may be found by dropping on the eye a concentrated alkaline solution of *fluorescin* (Gruebler's fluorescin, 2 per cent.; carbonate of soda, 3.5 per cent.), which colors green that portion of the cornea deprived of its epithelium, or in which the corneal epithelium is diseased, while the healthy epithelium remains unaffected. Epithelium in the immediate neighborhood of a corneal ulcer, although apparently not involved in the process, will also take the stain, as pointed out by Benson. Cocain solution instilled prior to or after the application of fluorescin distinctly enhances its staining properties, and the epithelium of the cornea, which has been softened by repeated instillations of cocain, will take on the fluorescin stain. When the lesion is not very recent, or when it is covered with necrotic tissue, the coloration will be yellowish or yellowish-green. This substance also reveals defects of the endothelium of the cornea, and E. von Hippel maintains that it produces a deep-seated coloration of the cornea only when the endothelium is absent or diseased (see page 422). Toluidin-blue, as suggested by Veasey, and eosin may likewise be used as coloring agents.

The Width of the Cornea.—This may be measured approximately by holding before it a rule marked in millimeters, and noting the number of spaces its width occupies, or with Priestley Smith's *keratometer*, which consists of a scale situated between two planoconvex lenses. The average horizontal diameter of the normal cornea is 11.6 mm. (Priestley Smith).

The Sensibility of the Cornea.—This may be tested by gently touching the surface of this membrane with a wisp of cotton twisted to a fine point. If sensation is normal, the touch should be instantly followed by the reflex act of winking (*palpebral reflex*), although even when the cornea is insensitive closure of the lid may occur if the test-object comes into the field of the pupil. This is not due to contact, but represents the *retinal lid-closure reflex*. In organic anesthesia the *lacrimal reflex* is wanting, but is present in hysteric anesthesia. The opposite eye should always be tested as a control.

Oblique illumination is a method of examination by which the cornea, the anterior chamber, the iris, and, if the pupil is dilated, the lens and even the anterior layers of the vitreous, may be studied. The surgeon places the patient two feet from the source of illumination, and focuses a beam of light with a two-inch or three-inch lens upon the cornea, at the same time observing the surface under examination through a lens of the same focal distance, held between the thumb and forefinger, the disengaged fingers being utilized to elevate the upper lid (Fig. 28).

The distance of the lens must be varied slightly, according as the cornea, iris, or crystalline lens is brought within its focus, the patient being required to look up, down, and to either side, while all the anterior surfaces and media of the eye are illuminated. In order to detect foreign bodies in the

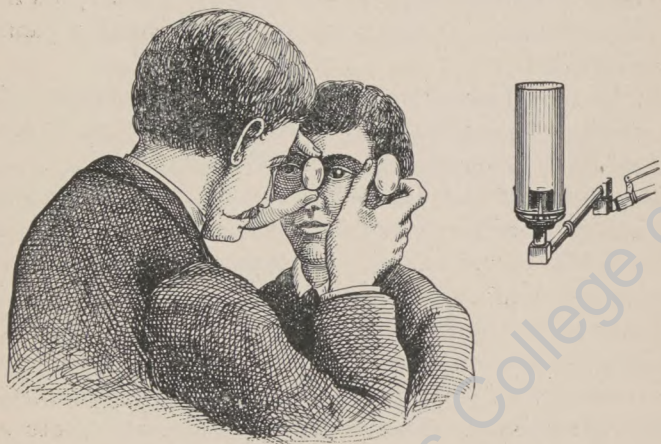

FIG. 28.—Method of oblique illumination.

cornea, the light should be directed at an acute angle. If the posterior pole of the lens is to be examined, the light is thrown perpendicularly into the pupil, the surgeon placing his eye in the same direction without interfering with the light.

By this method minute abrasions, previously undetected foreign bodies, channels of old vessels, and other corneal changes may be examined. The character of the aqueous

humor, the depth of the anterior chamber, the surface of the iris, the presence of synechia, small tumors, atrophic fibers, and persisting pupillary membrane are evident, and, finally, opacities in the anterior capsule and axis of the lens are discoverable.

The routine examination by means of lateral illumination, provided the eye is unaffected with an inflammation associated with so much photophobia that this is not possible, will often afford information unattainable by other methods.

The Corneal Loupe.—This is a lens, properly mounted, by which the cornea is strongly magnified, and which should be employed with oblique illumination. A "corneal microscope" or a specially prepared lens of high power permits the study of minute changes in this membrane, and is utilized for the examination of the traces of former vascularization, particularly after interstitial keratitis (see page 342), and by its help even the circulation of the blood in the vessels of a pannus may be studied.

Dr. Edward Jackson has designed a *binocular magnifying lens* which possesses material advantages, and Berger has constructed on the same principle a useful corneal loupe.

The Color of the Iris.—The color of the irides varies: blue and gray are the predominating hues in northern countries; brown occurs next in frequency, while the various admixtures produce yellow and green shades. Black irides are never seen; but dark irides, taking into account the whole population of the world, are of the most frequent occurrence. The color of the iris depends upon the amount and location of the pigment in it. Thus, if the coloring-matter does not exist in the stroma, but only in the posterior layer, the blue iris is evident, but if there is much pigment in the stroma, the brown or dark-brown iris appears. The color of the iris of all new-born children is of a light grayish-blue; the stromal pigment is developed subsequently.¹

Slight differences in shade between the two irides are not uncommon; more rarely, even in health, the irides differ in

¹ Ely records two dark irides in more than 1000 newly born children; one child was a negro.

color (chromatic asymmetry), one being brown or greenish, the other blue or gray. Almost invariably, in cases of this sort, one iris corresponds in color with the irides of one parent, and the remaining iris with those of the other parent. Instead of uniform pigmentation, a single triangular patch, or several irregular spots of dark color, may appear upon one or both irides (piebald irides). This condition is sometimes temporary. Chromatic asymmetry, while perfectly compatible with health, has been observed in patients with neuropathic tendencies—chorea and epilepsy (Féré); in other instances there is liability to disease on the part of the lighter eye (cataract). This phenomenon may be present in several members of the same family.

Discoloration from disease results in one iris being green, that of the fellow being blue, and indicates iritis or cyclitis; it is often an early symptom of inflammation of the iris, and should be looked for in every inflamed eye. When the dark segments seen in a piebald iris are small, they have been mistaken by incautious observers for foreign bodies.

The Pupil.—The size of the pupil in health varies with exposure to light and with accommodation and convergence. Changes in its width also depend upon the quantity of blood in the vessels of the iris, the elasticity of the iris-tissue, and certain mechanical conditions.

Under normal conditions the pupils—subject as they are to many influences—manifest certain fluctuations, amounting, according to Schwarz, to 0.3 mm., even when the chief factors are practically constant. The pupil is generally small in old age, in the new-born, and in eyes with hyperopic refraction; it is larger in youth, and in eyes with myopic refraction. Women are apt to have wider pupils than men. Exceptions to these statements are not infrequent, especially in so far as the relation of errors of refraction to pupil-width is concerned. Usually it is stated that the pupil is smaller in blue irides than in dark ones. Some recent investigations indicate that this is not the case. With the accommodation at rest, the diameter of the pupil varies in daylight from 2.44 to 5.82 mm., the average diameter being 4.14 mm. (Woinow). The

position of the pupil is a little to the nasal side of the center of the cornea, and, under similar illumination, the pupils should be round and of equal size (see also page 66). Slight inequality of the pupils is sometimes seen in healthy persons, and may be a congenital condition.

In addition to the factors already detailed which influence the size of the pupil, the *adaptation of the retina* to light must be taken into account, as Schirmer has shown. The pupil is exposed to clear daylight coming through a large window one meter distant, and the eye is permitted an adaptation of three minutes. Under such conditions a difference in width of 0.25 mm. has been determined. For the physiological size of the pupil thus obtained Schwarz prefers the term *adapted width of the pupil*.

It is much to be regretted that the recorded variations in the diameter of the pupil are commonly imperfect, and that the loose statements, "pupils dilated," "pupils contracted," "pupils medium-sized," have crept into many reports.

Measurement of the Pupil.—The pupil can be measured approximately by holding before it a rule, marked in millimeters, and noting the number of spaces its width occupies. The chief objection to this method is that the distance subtended on the rule is less than the diameter of the pupil, in proportion as the distance from the observer's eye is less to the rule than to the pupil (Jackson).

A great variety of instruments, known as *pupillometers*, have been devised for the accurate measurement of the width of the pupil. A simple and serviceable device is an instrument which consists of a scale of circles held close to the observed eye, the scale being rotated until that circle which matches the pupil in size is reached (Fig. 29). Priestley Smith's *keratometer* (page 60) may be used for the same purpose. Haab's pupillometer, which consists of a number of black disks, varying from 1.5 to 8 mm. in diameter, arranged in a perpendicular row, with which the pupil is compared, is a useful instrument. Care must be taken that the hand using these instruments does not cast a shadow on the examined eye. Such examinations suffice for ordinary clinical work. For

more exact determinations the photographic method of pupillometry is employed.

All examinations should be made under a uniformly strong light, and the character of light should be stated.

Mobility of the Iris.—Pupil-reflexes.—The mobility of the iris is tested to find the presence of attachments between the iris and the lens (*synechiæ*), or atrophy of the iris, or to ascertain the sensitiveness to light of the retina or visual center.

Variations in the size of the pupil depend upon variations in the contractility of the iris and upon alterations in the lumen of its blood-vessels. These pupillary movements¹ are often called *pupil-reactions* or *pupil-reflexes*. They are as follows :

FIG. 29.—Simple pupillometer.

1. *The direct light-reflex of the pupil*—that is, the contraction of the pupil obtained by illuminating the pupillary area. It may be tested as follows: The patient is placed before a window in diffuse daylight, and one eye is carefully excluded. He is directed to look into the distance with the exposed eye, which is then shaded, and, if it is normal, a considerable dilatation of the pupil will occur. On removing the covering hand or card, contraction to the same size as that which existed before the test was applied takes place. The test may also be conducted in the following manner: The patient is seated as before described, and *both* eyes, which gaze steadily in the direction of the light, are covered with the examiner's hand or a card, and after a few seconds the cover is removed

¹ This term is so well established and so commonly employed by clinicians that, in spite of the objections to it which have been urged, it should be retained.

from one eye and the initial width and the rapidity and completeness of the contraction of the exposed pupil is observed. The same procedure is repeated with the other eye. Again, inasmuch as a properly lighted window is not always available, the test should be made with artificial illumination. The patient is seated in a dark room in front of the source of illumination (Argand burner, Welsbach light, lamp, or electric light), and looks over the observer's head into distance. Convergence and accommodation are relaxed, and the diameter of the pupil is measured with a pupillometer. Next, light is reflected into the eye with the ophthalmoscope mirror and the pupil reaction noted. Finally, the patient is required to face the light and the pupil area is subjected to oblique illumination (page 61) and the effects observed. This is the method recommended by Bach.

2. *The consensual light-reflex, or indirect reflex action of the pupil*—that is, the contraction of the pupil of one eye, which is evident when the pupillary area of the opposite eye is illuminated. The test is made as follows: One eye is completely excluded from the source of illumination, and the other shaded in such a manner that the pupil can be observed beneath the cover. The completely excluded eye is now uncovered and the light directed into its pupil, the reaction which occurs in the shaded pupil being at the same time observed. Although the pupil of one eye acts under normal conditions in unison with its fellow, the direct and indirect reactions are not equal in intensity. The statement, often made, that in normal eyes the pupils should be equal, not only with both eyes open but with one eye shaded, is not strictly correct, and usually the difference in width may be demonstrated by allowing for some seconds the stronger illumination to fall on one pupil (Bach).

3. *The accommodation- and convergence-reaction*, called also the *associated action of the pupil*—that is, the contraction of the pupil which takes place when the visual axes converge upon a near point. Usually the test is made as follows: The patient is required to look into distance and then quickly direct his eyes at a near object—for example, the point of a pencil held at a distance of about 10 cm. Under normal conditions a con-

traction of the pupils will occur—that is, the sphincter of the iris contracts in association with the ciliary muscle and the internal recti. Bach's procedure is the following: The patient, seated facing a wall between two windows, is required to observe for twenty seconds a small white button placed 50 cm. from his eyes. The button is then gradually approached. No change in the pupil is observed until the object reaches a distance of 40 cm. from the eye, as it is usually gradual at first. When a distance of 20–15 cm. is reached the contraction is stronger and may occur suddenly, associated with a strong convergence impulse. The amplitude of contraction, which is less marked than that which follows the action of light, varies between $\frac{1}{4}$ and $\frac{3}{4}$ mm.; exceptionally it is greater. Generally it is less marked in old than in young persons. Refraction anomalies, according to Bach, produce no marked difference in the degree of contraction during convergence, except that in high myopia the reaction is sometimes delayed and less in amplitude. The associated movement of the pupil is much more closely connected with convergence than with accommodation; indeed, it is chiefly due to the impulse of convergence.

4. *The sensory reflex of the pupil*, sometimes called the *skin-reflex*, or the *pain-reaction*—that is, a slight dilatation of the pupil which occurs on stimulating sensory nerves. It may be tested by pinching the skin of the neck, or, better, by applying to it a faradic brush.

5. *The cerebral cortex reflex of the pupil* is thus described by its discoverer, Dr. Haab: "If in a room illuminated only by a lamp or candle-flame, the light is placed so that it will shine laterally into a person's eyes while they look directly forward into the darkness, a marked contraction of both pupils takes place whenever the attention is directed toward the light, with no change in the position of the eyes. As long as the attention is directed to the light and fixation of the eyes on the dark wall is maintained the pupils remain contracted, but as soon as the attention is transferred to the point of fixation they dilate, although the quantity of light entering the eye has remained constant and all movements of accommodation and convergence are excluded."

The clinical significance of this reflex has not been ascertained, although Haab believes it may have some important bearing on the theory of attention, and that it should be investigated in all cases submitted to neurological examination.

The observation of Piltz that in some persons the pupils contract or dilate when they call up a vivid mental picture of a bright or dark object has given rise to the term *imagination reflex of the pupils*.

6. *The palpebral (lid-closure) reflex of the pupil*, also denominated the orbicularis pupillary reaction, the Gifford-Galassi reflex, and the Westphal-Piltz reaction, was discovered by Von Graefe. It consists of a contraction of the pupil which occurs when a forcible effort is made to close the lids. It has been explained by assuming that an associated stimulation of the sphincter nucleus takes place during closure of the lid, or that it is due to the mechanical effect produced by strong contraction of the orbicularis.

When a pupil has been contracted under the influence of light, convergence, or accommodation, and the stimulus is withdrawn, the pupil will return to the size it had before the stimulus was applied, if the conditions remain the same. This return or relaxation has been called by Walter Jessop *the dilation- or relaxation-reflex of the pupil*.

Innervation of the Iris and Explanation of the Pupil-reflexes.—The muscular tissue of the iris is divided into the *sphincter pupillæ*, a well-marked circular band of involuntary muscle surrounding the pupillary margin of the iris, and certain radially placed fibers, much less clearly marked, situated near the posterior surface, called the *dilatator pupillæ*.¹ These two muscles are called the pupillary muscles, and each has a separate and independent motor-nerve supply which constitute the *myotic* and *mydriatic* nerves.

The third (oculomotor) nerve innervates the sphincter of the pupil, and contains the pupillo-constricting fibers which arise from its nucleus in the aqueduct of Sylvius. From this point

¹ The existence of a dilatator muscle in the iris is denied by some authors, but the combined anatomic and physiologic evidence of its presence seems to be conclusive.

the fibers proceed in the main trunk of the nerve to the orbit, and pass into the branch which supplies the inferior oblique, which they leave by way of the twig which constitutes the short root of the ciliary ganglion,¹ and finally arrive at the sphincter by the short ciliary nerves which penetrate the sclerotic around the optic nerve, and pass forward in the choroid and ciliary body to their destination in the iris. This line of communication between the nucleus of the third nerve and the sphincter of the pupil is called the *myotic* tract or *efferent* path, and is also known as the *centrifugal* pathway of the pupil reflex. Stimulation of it produces contraction of the pupil; section of it, moderate dilatation.

The cervical sympathetic innervates the dilator of the pupil. The dilator tract proceeds from a center in the medulla (or from a point in the aqueduct) into the lateral columns of the spinal cord as far as the third dorsal nerve. The pupillo-dilating fibers leave the cord by the ventral roots of the first, second, and third dorsal nerves and follow their communicating branches to the superior cervical ganglion. They pass upward in the ascending or carotid branch of the first cervical ganglion and arrive at the plexus around the internal carotid and the Gasserian ganglion. They reach the eyeball through the nasal branch of the ophthalmic nerve and its long ciliary nerves which perforate the sclerotic, and are distributed to the ciliary muscle and iris. The tract just described is called the *mydriatic* tract. Stimulation of it causes dilatation of the pupil; section of it, moderate contraction.

Inasmuch as the iris is not under the control of the will, the contraction of the pupil which occurs when the eye is exposed to the source of light in the manner described is a reflex—that is, its motor nerves are excited to action indirectly by the reflex stimulus of light. This light reflex is under the control of the constrictor center, which the stimuli reach by passing along a tract which is known as the *afferent pathway*,

¹ As Langley and Anderson have shown, there is a cell-station in the ciliary ganglion. The root-fibers which belong to the oculomotor end in the ganglion, and with the cells of the ciliary ganglion a new neuron begins for the fibers which pass to the ciliary muscle and the sphincter of the pupil.

the exact course of which is as yet uncertain, but it is probably somewhat as follows: The fibers of the pupil-reflex tract begin in the retina and arise from all parts of it and proceed in the optic nerves, and are in all probability to be histologically differentiated from those which are concerned with vision. In the chiasm these pupillary fibers undergo partial decussation and enter the optic tracts, which they leave just in advance of the external (lateral) geniculate body, and reach the third nerve nucleus. From a special part of this nucleus, probably the small-celled median nuclei, the pupillo-constrictor fibers arise and reach the sphincter of the iris, constituting the efferent, myotic or centrifugal pathway already described.¹

The direct light reflex of the pupil is the result of an active constrictor effect, the stimuli passing along the afferent pathway to the sphincter center in the third nucleus, and from there by the efferent pathway to the termination of the myotic fibers in the iris.

The consensual or indirect light reflex of the pupil occurs because the stimulus passes to the opposite eye, either by reason of the decussation of the fibers in the chiasm or because of its transference from one nucleus to the other.

The sensory reflex of the pupil is a dilator reflex called into existence by various sensory stimuli. According to Parsons, it is due in part to augmentation of the dilator tone through the sympathetic, and in part to inhibition of the constrictor tone.

The convergence and accommodation reaction of the pupil is not a reflex, but an associated movement, and has been ascribed to the effect of a stimulus which reaches the conver-

¹ The path by which the pupillary fibers leave the optic tract to reach the third nucleus, in the language of Parsons, is as yet conjectural. This author, referring to the pupillo-constrictor path, thinks it is probable that the fibers pass through the superior brachium of the quadrigeminal body to the superior colliculus, there making new connections with the cells which convey the impulses to the third nucleus of the same and also the opposite side. Von Hippel states that after the pupil fibers leave a tract in advance of the external geniculate body, they run up and in toward the median line, and as they enter the white substance of the corpora quadrigemina, they radiate, part of them going to the roof, and another part, under the aqueduct, toward the sphincter nucleus. It is probable that there is a connection between the two sphincter nuclei over the median line through the ganglion-cell processes.

gence center in the third nucleus, and is diffused to the cells which innervate the ciliary muscle. According to Schwarz, it is possible that a single cerebral impulse to accommodate both eyes to near vision stimulates simultaneously the nuclei which regulate convergence, accommodation, and pupil contraction.

The cerebral cortical reflex or, better, reaction of the pupil, is of complex nature and results from psychic stimuli. The explanation of the lid-closure reflex of the pupil has been given (page 68).

Not only may constriction of the iris, and therefore contraction of the pupil, be due to contraction of the constrictor (sphincter) muscle, but it also may be caused by relaxation of the dilator muscle and dilatation of the blood-vessels of the iris. As before stated, the evidence strongly indicates that the light reflex is an active constrictor effect, although some writers maintain that it should be explained by an inhibitory dilator influence. Instead of locating the center for the light reflex of the pupil in the small cells which occupy the median part of the third nucleus, Marina has placed it in the ciliary ganglion. Bach has described an inhibitory constrictor and an inhibitory dilator center in the spinal end of the floor of the fourth ventricle, and, according to him, irritation of these centers will lead either to dilatation or contraction of the pupil. The presence of these centers is denied by a number of observers.

Not only may dilatation of the pupil be due to contraction of the dilatator muscle (dilatator pupillæ), but may also be caused by relaxation of the constrictor (sphincter) muscle and to constriction of the blood-vessels in the iris. The dilatator pathway has been described (page 69). Budge and Waller believed that the origin of the pupil-dilating fibers should be referred to the spinal cord in a region between the exits of the sixth cervical and fourth dorsal or thoracic nerve (probably opposite the seventh cervical and first thoracic), which is known as *Budge's ciliospinal center*. Although certain clinical and experimental evidence is in favor of this center, its existence has not been proved. Not only is the sympathetic pathway of the pupils concerned with maintaining a certain tone in the dilatator

muscle of the iris, but it is also capable of being actively awakened by various sensory stimuli.

Dilatation of the Pupil occurs in glaucoma, in optic-nerve atrophy, in orbital disease, and under the influence of mydriatics. It is further seen in fright, emotion, anemia, in depressed nervous tone, aortic insufficiency, cutaneous stimulation (*skin-reflex*), and irritation of the cervical sympathetic.

In diseases of the nervous system, dilatation of the pupil, when of cerebral origin, indicates extensive lesion; when of spinal origin, irritation of the part (McEwen). Systematic writers have divided dilatation into *irritation mydriasis*, caused by irritation of the pupil-dilating center or fibers, and *paralytic mydriasis* (iridoplegia), caused by paralysis of the pupil-contracting center or fibers.

In *irritation* or *spastic mydriasis* the pupil may be moderately or widely dilated. It reacts somewhat to light, accommodation, and convergence if the dilatation is not extreme; but if it is, these reactions may be lacking. Cocain usually produces no further dilatation of such a pupil, nor is it readily contracted by pilocarpin, and sometimes not at all. It is seen in hyperemia and irritation of the cervical part of the spinal cord, in spinal meningitis, in tumor of the cord, sometimes in tumor of the cerebrum, in acute mania, and in early tabes dorsalis and paretic dementia.

In *paralytic mydriasis* (*sphincter paralysis*) the pupil is dilated, but not necessarily *ad maximum*. It does not react to light, accommodation, and convergence, and the condition is sometimes described as *pupillary rigidity*. If there is only paresis and not paralysis of the sphincter, a sluggish reaction to light, accommodation, and convergence may be obtained. Cocain still further dilates a pupil of this character, and it is contracted by the action of pilocarpin.

Paralytic mydriasis may be caused by a lesion in the sphincter, the sphincter nucleus, or the centrifugal tract. It is seen in disease of the base of the brain affecting the third nerve or its nucleus, in pressure on the cerebrum great in degree, in late stages of meningitis, in edema of the cortex, in

cerebral softening, in hemorrhage of the centrum ovale, and cerebral peduncles.

In *medicinal mydriasis*—i. e., one caused by atropin or a similar drug or by certain toxins—there is paralysis of accommodation, and the pupil is unaffected by pilocarpin.

Contraction of the Pupil (*myosis*) appears in congestions of the iris, in traumatism of the iris (traumatic myosis), in certain fevers, in plethora, venous obstruction, mitral disease, pulmonary congestion, paralysis of the sympathetic, and under the influence of myotics.

If the myosis is of cerebral origin, it indicates an early irritative stage of the affection (meningitis, etc.); if of spinal origin, a depression, paralysis, or even destruction of the part (McEwen).

Systematic writers have divided contraction of the pupil into *irritation myosis*, caused by irritation of the pupil-contracting center or fibers, and *paralytic myosis*, caused by paralysis of the pupil-dilating center or fibers. The same factors which cause myosis may cause mydriasis, the determining factor being the degree and the duration of the lesion.

In *irritation* or *spastic myosis* the pupil is contracted, in medium degree if one etiologic factor is active, *ad maximum* if both are concerned. Such a pupil dilates little or not at all in the dark, and usually is unaffected by the action of light. It is readily dilated by a mydriatic (atropin), and still further contracted by pilocarpin. The active lesion may reside in the iris, in the sphincter nucleus, or in the centrifugal pathway. According to some authors spastic myosis may be indirectly caused by failure of the inhibitory influences to act on the sphincter nucleus (Schwarz).

Irritation or spastic myosis may be caused by inflammatory affections of the base of the brain and the meninges in their early stages, by brain abscess, by beginning sinus disease, in the early period of cerebral neoplasms, in small hemorrhages in the cerebellum, at the onset of cerebral apoplexy, and in apoplexy of the pons. It is also seen in hysteria, at the beginning of epileptic attacks, in certain toxemias, in tobacco amblyopia, and under the influence of long-sustained efforts of accommodation.

In *paralytic myosis* (*dilatator paralysis*) the pupil is contracted, but its motility is preserved in that it reacts to light and the impulse of convergence. In the dark it dilates, but less perfectly than a normal pupil. Such a pupil is dilated by mydriatics, but only partially; it is contracted still further by myotics.

Paralytic myosis may be caused by lesions in the cord above the dorsal vertebra, and is especially noteworthy in *tabes dorsalis* (*spinal myosis*). It is also seen in paralysis of the insane, pseudodementia paralytica of syphilitic origin, in some forms of bulbar paralysis, and in some varieties of multiple neuritis (Mills). It is caused also by injury to the cervical sympathetic, or by pressure, for example, from enlarged cervical glands or an aneurism. If the cervical sympathetic is paralyzed, with the myosis there is enophthalmos and ptosis (*sympathetic ptosis*).

A pupil which does not react, either directly or indirectly (consensually), to the influence of light, but contracts promptly on convergence of the visual axes, exhibits the condition to which the term *reflex immobility of the pupil* is applied, and which also is known as the *Argyll-Robertson pupil*. Usually the condition is bilateral, but unilateral reflex immobility is also seen, and even when the failure of light reaction is bilateral, one pupil may be smaller than the other, although both are myotic pupils. Sometimes the same reflex immobility is present when the pupils are dilated. Frequently the affected pupils are not round, but slightly oval or pointed. The seat of the lesion under these circumstances is not certainly known. It has been placed in the fibers which pass from the proximal end of the optic nerve to the oculomotor nuclei by some authors, and by others is considered to be nuclear. Bach believes that it should be located in the spinal end of the sinus rhomboidalis.

Reflex immobile pupils are especially noteworthy in *tabes dorsalis* and *paretic dementia*, and, as is well known, may precede the general signs of these diseases by many years. The myosis usually, although not always, present in these pupils has been attributed to a sympathetic affection and to tonic contraction of the sphincter, but Bach thinks that it depends

upon an irritation of the reflex inhibitory center which he believes he has discovered.

The reverse of the Argyll-Robertson symptom has been observed, that is to say, the pupil reacts to light, but fails to react to convergence, and has been ascribed to disease in a special part of the oculomotor nucleus.

Unilateral reflex iridoplegia, or a condition in which one pupil is unaffected by varying degrees of illumination of both eyes, but reacts to accommodation, while the pupil of the other eye responds to a separate light stimulus of either eye, and which is seen in tabes dorsalis and syphilitic cases, should be distinguished from *unilateral reflex blindness*, caused, for example, by interruption of the conducting power of one optic nerve. In unilateral reflex blindness illumination of the pupil area on that side fails to elicit either the direct or the indirect pupil-reflex.

Convergence Anomalies of the Pupils.—As already noted, in complete rigidity of the pupil, such as occurs with total paralysis of the sphincter, there is no convergence reaction, but it is conceivable, as Schwarz points out, that a common disturbance of convergence reaction and light reaction, due to interruption of the corresponding pathways leading to the sphincter nucleus, may occur without paralysis of the sphincter.

Occasionally a pupil which is inactive to light stimulus, but which contracts on convergence, will remain in this contracted condition for a considerable length of time before it slowly returns to its original size. This phenomenon has been called the *myotonic pupil movement* by Sanger, and *neurotonic convergence reaction* by Piltz. Failure of the convergence reaction of the pupil, unassociated with disturbances of the light reflex, although rare, may occur. It may be complete or incomplete, and the convergence rigidity may be associated with paralysis of accommodation, or this may be absent.

The *palpebral reflex of the pupil*, according to Bach, may be seen in normal eyes, and is perhaps accountable for some of the contradictory observations which have been made on the pupil reflexes. If there is sphincter paralysis it is abolished,

but sometimes it appears, although light reaction and convergence reaction are absent, when it must be assumed that the sphincter itself is not paralyzed, or, at least, not completely disabled.

Unequal pupils (*anisocoria*) are rarely seen in health. If there is recent wide dilatation of one pupil and no disease of the eye, the instillation of a mydriatic may be suspected. Unequal pupils occur in eyes with widely dissimilar refraction, if one eye is blind, in aneurysm, dental disease, traumatism, and in diseases of the nervous system. If the disease is cerebral, the inequality denotes unilateral or focal brain disease. Anisocoria is not uncommon in tabes, disseminated sclerosis, and parietic dementia.

Varying inequality of the pupils (*springing* or *alternating mydriasis*) or a one-sided mydriasis, now occurring on the one side and now on the other, is a serious premonitory symptom of insanity, and has been noted in general paralysis and locomotor ataxia. It is doubtful if it occurs in healthy persons, but the so-called false alternating mydriasis, according to Piltz and Frenkel, may be due to an inequality in the reflex excitability to light of the two eyes, or to inequality in the response to accommodation or spasm of the orbicularis muscles.

Special and Paradoxical Pupillary Phenomena.—The *hemipic pupillary inaction* is referred to on page 639. Dilatation of the pupil under the influence of light stimulus and contraction when it has been shaded have been described in cases of meningitis as *paradoxical pupillary reactions*.

The phenomenon has been explained by assuming a reflex stimulation of the dilator by a psychic influence, or that the action of the dilator is indirectly increased because there is rapid exhaustion of the sphincter (Silex). The opposite condition, *paradoxical pupil dilatation*, is the antithesis of the condition just described, and has been observed frequently in experimental work in connection with the relation of the sympathetic to the eye. Paradoxical convergence reaction—that is, a dilatation of the pupil on convergence of the visual axes—has been described.

Hippus is a rhythmic contraction and dilatation of the pupil

occurring without alteration of illumination or fixation. It is a normal phenomenon, but occurs in exaggerated degree in hysteria, mania, meningitis, and other diseases of the nervous mechanism.

Testing Acuteness of Vision.—The acuity of vision is the power of distinguishing form and size, and is a function of the macula lutea, the peripheral portions of the retina having only indifferent ability to distinguish form and size.

In order to determine the acuity of sight, test-types are employed, in which the letters are of various sizes, and constructed according to the methods described on page 41.

When it is desired to test the acuity of vision, the patient is placed 6 meters from the type-card, in a well-lighted room, and each eye is tried separately. If the letters of No. 6 (20 feet approximately) are read, vision is normal, or 1, but if, at the same distance, no smaller letters than those numbered 18 (60 feet) can be discerned, vision is $\frac{1}{3}$. It is usual to express

these results according to the formula $V = \frac{d}{D}$, in which V stands for visual acuteness, d for the distance of the patient from the card, and D for the distance at which the type should be read; so that in these instances the vision would

be recorded $\frac{6}{6}$ and $\frac{6}{18}$, or in feet, $\frac{20}{XX}$ and $\frac{20}{LX}$. The rays coming from the letters at 6 meters' distance have so little divergence when they reach the eye that they are usually considered parallel. Hence if the patient sees distinctly at this distance, his vision is perfect at the longest range (see also page 45). In point of fact, however, there is an appreciable divergence of the rays from the distance mentioned, equivalent to one-sixth of a diopter, and in the final adjustment of glasses this divergence should be recognized. Any other distance may be chosen, provided it does not place the patient closer to the test-card than 3 meters, at which close range the function of accommodation would introduce an element of inaccuracy. Thus, the scale made use of by de Wecker, and elaborated by

Oliver, assumes $\frac{5}{5} \left(\frac{15}{XV} \text{ approximately} \right)$ instead of $\frac{6}{6}$, as $\frac{1}{1}$. In

like manner, a 4-meter distance may be utilized, as has been done by Edward Jackson.

The acuity of sight, as tested with types constructed on the basis of an angle of $5'$, does not always yield accurately the highest vision attainable; indeed, many good eyes possess a vision of $\frac{5}{4}$ of the standard angle. For this reason Dr. James Wallace has arranged a series of test-types in which an angle of $4'$ has been substituted as the basis of each letter.

For the purpose of a control test, and also for determining visual acuity of illiterate persons, cards are employed on which a number of differently arranged dots are placed, of sizes which should be counted at different distances, and among these Burchardt's international tests are the most useful. For the same purpose incomplete squares corresponding in size to the test-letters have been constructed, the incomplete sides being turned successively in different directions. Wolffberg has designed a useful test which consists of small pictures of well-known objects, which in size approximately conform to the standard angle.

If the patient fails to decipher the largest letters at the distance employed, he should be moved closer to the card; thus, he may be unable to read the type numbered 60 at 6 meters,

but may discern this at 4 meters, $V = \frac{4}{60}$ or $\frac{1}{15}$ of normal.

Still further depreciation of visual acuity is recorded by requiring the subject to count the outstretched fingers at various distances, 2, 3, or 6 feet, $V =$ counting fingers at 2 feet. For determining the lower degrees of sharpness of vision by a method more precise than the one just described, Landolt's *optotypes* may be employed.¹ When the ability to distinguish form (*qualitative light perception*) no longer exists, the perception of light should be tried by alternately screening and shading the eye, or by illuminating the eye with light reflected from a mirror.

Light-sense.—Having determined the acuity of vision by means of the test-letters, the examiner has ascertained the *form-sense*, and may proceed to try a second subdivision of

¹ *Ophthalmic Record*, 1899, vol. viii., p. 624.

the sense of sight, the *light-sense*, which is the power possessed by the retina, or center of vision, of appreciating variations in the intensity of the source of illumination.

An instrument called a *photometer* is employed for this purpose, and consists essentially of an apparatus—for example, the one designed by Izard and Chibret—by which the intensity of two sources of light may be compared. The patient, looking into the instrument, sees two equally bright discs. One disc is now made darker, and the power of the eye to perceive the difference in the illumination of the two discs ascertained; or one disc is made entirely dark, and then gradually illuminated, and the smallest degree of light noted by which the patient can perceive the disc coming from the darkness. The former is called the *light-difference* (L. D.), and the latter the *light-minimum* (L. M.). In more exact language, to quote Percival Hay,¹ who has designed a new photometer, by light-difference is meant the minimal difference capable of being perceived—the threshold of discrimination, and by light-minimum is meant the minimal stimulus capable of being perceived—the threshold of sensibility. By means of Förster's photometer the lowest limit of illumination with which an object is still visible (the *minimum stimulus*) is ascertained. The light-sense may also be tested with gray letters on a white ground, those of Bjerrum being constructed on the same principle as Snellen's types. For determining the "light-minimum" R. Wallace Henry's photometer is very useful. Some information in regard to the light-sense may be obtained by testing the acuity of vision on two cards, under a different degree of illumination, and by comparing the results with a similar examination of a subject believed to have normal power of appreciating different degrees of illumination. De Wecker's *photometric types* may also be employed. These consist of white letters placed upon gray backgrounds of different intensities.

Color-sense.—A third subdivision of the sense of sight is the *color-sense*, or the power which the retina has of perceiving color, or that sensation which results from the impression of

¹ *Archives of Ophthalmology*, 1905, vol. xxxiv., p. 160.

light-waves having a certain refrangibility. This examination is of especial interest in the detection of *color-blindness* (see page 615).

1. Method of Holmgren.—This consists in testing the power of a person to match various colors, conveniently used in the form of colored yarns. The set of worsteds contains 3 large test-skeins, namely: (1) *light pure green*, (2) *rose-purple*, (3) *red*; and 150 small skeins of the following colors: red, orange, yellow, yellow-green, pure green, blue-green, blue, violet, purple, pink, brown, and gray. In addition there are several shades of each color, and a number of gradations of each tint, from the deepest to the lightest. According to Holmgren, the method of examination should be as follows:

“The wools are placed in a heap on a large table, covered by a light cloth and in broad daylight. A skein of the test-color is taken from the pile and laid far enough away from the others not to be confounded with them during the examination. The person examined is required to select other skeins from the pile nearly resembling it in color, and to place them by the side of the sample. He is made thoroughly to understand that he is required to search the heap for the skeins which make an impression on his chromatic sense, and quite independently of any name he may give the color similar to that made by the test-skein. The examiner should explain that resemblance in every respect is not necessary; that there are no two specimens exactly alike; that the only question is the resemblance of the color, and that, consequently, the candidate must endeavor to find something similar in shade, something lighter and darker of the same color, etc.

“TEST I.—The green test-skein is presented. The examination must continue until the candidate has placed near the test-skein all the other skeins of the same color; or else, with these or separately, one or more of the skeins of the class of confusion colors, or until he has sufficiently proved, by his manner, that he can easily and unerringly distinguish the confusion colors, or gives unmistakable proof of a difficulty in accomplishing it. The candidate who places with the test-skein confusion colors (gray, drab, fawn, light pink or yellow)

—that is to say, finds that they resemble the test-color—is *color-blind*; while if he evinces a manifest disposition to do so, though he does not absolutely do so, he has a *feeble chromatic sense*.

“TEST II.—The rose-purple skein is presented. The examination must continue until the candidate has placed all or the greater part of the skeins of the same shade near the sample; or else, simultaneously or separately, one or more skeins of the confusion colors. If he confuses the colors, he will select either the light or deep shades of blue and violet, especially the deep, or the light and deep shades of one kind of green, or gray inclining to blue. A candidate who is proven color-blind by the first test, and who in the second test selects only purple skeins, is *incompletely color-blind*. If in the second test he selects with the purple blue or violet, or one of them, he is *completely red-blind*. If in the second test he selects with purple only green or gray, or one of them, he is *completely green-blind*. The red-blind never select the colors taken by the green-blind, and *vice versa*. The green-blind will often place a violet or blue skein by the side of the green, but it will then only be the brightest of these colors.

“TEST III.—The red skein is presented. The test, which is applied to those completely color-blind, should be continued until the person examined has placed beside the test-skein all the skeins belonging to this hue, or the greater part, or else one or more confusion colors. The red-blind chooses besides the red, green and shades of brown, which, to the normal sense, seem darker than red. On the other hand, the green-blind selects shades of these colors which appear lighter than red.

“The absence of all except one color sensation (*monochromatic vision*) will be recognized by confusion of every hue having the same intensity of light. *Violet-blindness* will be recognized by a genuine confusion of purple, red, and orange in the second test.”

2. Method of Thomson.—Dr. William Thomson has devised the following arrangement of the yarns: The set consists of a large green and a large rose test-skein, and 40 small skeins, each marked with a bangle having a concealed number,

extending from 1 to 40, placed in a double box, so arranged as to keep the two series apart.

The large green skein being placed near by, the small skeins from 1 to 20 are placed in good daylight, and the employé under examination is directed to select 10 shades of the same color as the test-skein. One with normal vision will choose promptly the 10 greens with odd numbers.

A color-blind person will hesitate, and his selections will contain some even numbers, and the confusion colors will be shades of brown, etc., containing some red, or shades of gray, and will indicate the color defect. These figures are to be recorded on a blank, and the 20 skeins are to be removed. The large rose skein is then used, and the examination repeated in like manner with skeins numbered from 21 to 40, and the result recorded. The confusion skeins, which have even numbers, are blue, green, and gray. From the selections made by the man found color defective by the green test we are able to decide the character of his color-blindness. Those selecting blues are red-blind, those taking greens and grays are green-blind, according to the nomenclature of Holmgren. There are 10 roses and 10 confusion colors in the second series.

3. The Lantern Test.—To control and also to substitute the various wool-tests, lanterns for detecting color-blindness are employed. Useful models have been designed by William Thomson, Charles H. Williams, and Edridge-Green. Concerning lantern tests, Dr. Thomson writes as follows: "Whilst the wool-tests have been accepted universally as requisite for the detection of color defects, the employés of railroads and their friends have always objected to their use as having no relation to their daily duties, and have demanded such colors as are employed as signals. Furthermore, for two-fifths of the time during the night of an employé's life he is expected to govern his actions by colored lights, and hence a lantern which can imitate the night signals in form, color, intensity, and size, as they appear under all obstructions caused by rain, snow, fog, and smoke, is desirable. Its power over the wools to detect the central amblyopias of tobacco, alcohol, drugs, and disease, that would not be revealed by the skeins, makes it a necessity."

The Pseudo-isochromatic Plates of Stilling 83

Dr. Thomson describes his lantern as follows: "It consists of an asbestos chimney, which can be placed on the kerosene lamp in universal use on railroads, or over an Argand or other gas light, electric lamp, or spring candle-stick. Two discs, four inches in diameter, are so placed upon the chimney as to permit of their being superimposed partly. The lower disc contains seven glasses in apertures $\frac{1}{2}$ inch in diameter, having the white, red, green, and blue colors in general use on railroads. This may be considered the 'examination in chief,' whilst the upper disc, when combined with the lower by turning one or both, furnishes the 'cross-examination.' The upper disc has two apertures, one $\frac{1}{2}$ of an inch, the other $\frac{1}{2}$ inch with white glass. The other five have one white ground glass, one deep London smoke, one pink, one green, and one cobalt-blue glass.

"The combination of the white ground and the smoke glass with the reds and greens of the lower disc enables all atmospheric conditions to be imitated, and the lights to be diminished in brightness and tint. The use of the small opening enables size and distance of signals to be imitated.

"The standard for color-sense is taken as an opening of $\frac{1}{12}$ inch at 20 feet. A man failing to see the colored light at this distance may have it increased ten times = $\frac{20}{200}$ by using the large openings. Again failing, he may approach to one foot and reveal a color-sense equal to $\frac{1}{200}$ only. The resemblance to the tests for form by Snellen's letter is to be noted. Since the color-blind depend alone on intensity of brightness to distinguish the white, green, and red signals, the diminishing effect of the ground glass and of the London smoke often reveals the defect. The cobalt, transmitting blue and red both, is usually described by the color-blind as blue, which color they always see well, being blind for red. The cobalt, combined with the lower reds, gives a very deep red color, which, when compared with the usual red, may induce the color-blind to name one red, the other green. Combined with the lower blue it gives a deep pink, called blue by the color-blind.

"In the pink, London smoke, and light green glasses in the upper disc I have imitated the 'confusion colors.' The pink looks cherry red to the normal eye, but it transmits both red and blue by the spectroscope, hence the color-blind pronounce it blue, or, when backed by a yellow flame, white. The light green is also called white, as is also the light gray of the London smoke. Hence we have in these three glasses tints which the color-blind name white, and reveal their defect thereby.

"The upper disc has its seven openings marked by the letters of the alphabet, and the lower by the numerals from one to seven. The examination should be made in a darkened room, and the results reported on a blank, the details being used when requisite. The man examined is expected to call or name the colors and to recognize them when being seen at 1 minute at 20 feet."

4. The Pseudo-isochromatic Plates of Stilling.—

These consist of a series of plates (10 in number), each plate

containing 4 squares filled by small, irregular, colored spots, among which other spots in a confusion color, made to conform to an Arabic figure, are placed. The test-plate is held in a good light, and the examiner requires the subject to distinguish the tracings. These plates are said to be of practical use.

5. Special Tests.—These include the use of the *spectroscope* and various forms of *chromatometers*, the chromatophotometer of Chibret being the instrument that is perhaps most valuable.

Direct vision for colors may be studied by placing the patient at a given distance from a chart or disc of graduated colors, and noting the amount of surface exposure which is required for the color to be properly recognized. In the scale of De Wecker and Masselon the colored surface, 2 cm. square, should be recognized at 5 m.; that is, the chromatic vision or V. C. or C. = 1; if a colored test must be four times this size in order to be recognized, C. = $\frac{1}{4}$, etc.

Accommodation has been defined to be those changes in the optical adjustment of the eye effected by the ciliary muscle, and in practice is measured by finding the nearest point at which fine print can be clearly deciphered. The type usually adopted is that known as Snellen's 0.5 or Jäger's 1.

In order to study the phenomena of accommodation the student should record: (1) The nearest point of perfectly distinct vision attainable with the smallest readable type, or the *punctum proximum* (abbreviated *p. p.*, or simply *p.*). (2) The farthest point of distinct vision, or *punctum remotum* (abbreviated *p. r.*, or simply *r.*). (3) The *range, amplitude* of accommodation, or the expression of the amount of accommodative effort of which the eye is capable. This is expressed in the number of that convex lens, placed close to the cornea, whose focal length equals the distance from the near point to the cornea, and which gives rays a direction as if they had come from the far point; thus, if the near point be 7 cm., the lens which expresses the amplitude of accommodation is $+14 \text{ D } \frac{100}{7} = 14$. (4) *Relative accommodation*, or that independent portion of this function which can be exercised with-

out alteration in a given amount of convergence, and which is divided into a *negative* portion, or that portion which is already in use, and a *positive* portion, or that portion which is not in use (see also pages 41 and 54).

Mobility of the Eyes.—This is tested by causing the patient to follow, with his eyes, the head remaining stationary, the movements of the uplifted finger, which is directed to the right, to the left, upward and downward; or, better, a small electric light, the reflections of which from the corneas can be noted. Both eyes must be observed, and note made of any lagging in their movements, or of the failure of either eye readily to turn into the nasal or temporal canthus. At the same time the relation of the movements of the upper lid to those of the eyeball is recorded. The attention of the patient must be centered upon the moving test, and allowance should be made for the imperfect mobility of highly myopic eyes. Any asymmetry of the skull or difference in the level of the two orbital margins may be observed, because such conditions are not infrequently associated with ametropic eyes, especially when the two eyes possess great inequality in refractive conditions.

Balance of the External Eye Muscles.—Under normal conditions perfect equilibrium of the external eye muscles is present, and there is no interference with binocular fixation and binocular single vision (see page 647). Under abnormal conditions the movements of the eyes may be deranged so that one eye deviates, or tends to deviate, from the point of fixation—that is, from the object which it is regarding. These deviations may be classified thus:

1. *Manifest deviation*—that is, a deviation of an eye which the patient cannot overcome. This is known as *strabismus*, *squint*, or *heterotropia*, and is fully considered on pages 649 and 652.

2. *Latent deviation*—that is, a tendency of the visual line to deviate from the point of fixation. This tendency, however, is overcome by a muscular effort, owing to the stimulus which the eyes always have to maintain binocular single vision. It is generally described by the term *latent squint*, *suppressed squint*, or *heterophoria*. It is frequently designated *insuf-*

iciency of the ocular muscles, and was called by von Graefe *dynamic strabismus* (see page 691).

According to G. T. Stevens,¹ the various conditions of equilibrium or variation from it may be arranged in four classes:

1. *Orthophoria*, a tending of the visual lines in parallelism.
2. *Heterophoria*, a tending of the visual lines in some other direction, but with ability to adjust them habitually for single vision.
3. *Heterotropia*, a deviation of the visual lines from parallelism in such manner that they cannot habitually be united at the same point of fixation.
4. *Anotropia*, *katotropia*; or *anophoria*, *katophoria*—variations from equilibrium which may or may not be consistent with parallelism of the visual lines, but in which, with the least innervation of the eye muscles, the visual lines of both eyes would fall below (*katotropia*) or rise above (*anotropia*) the most favorable plane for the minimum effort. Thus with *an-* or *katotropia* there may be associated *heterophoria* or *heterotropia*.

Heterophoria may be divided into the following specific conditions:

1. *Esophoria*, a tending of the visual lines inward.
2. *Exophoria*, a tending of the visual lines outward.
3. *Hyperphoria* (right or left), a tending of the visual line of one eye (right or left) in a direction above its fellow, constituting, as the case may be, right or left *hyperphoria*.

The term does not imply that the line to which it is referred is too high, but that it tends higher than the other, without indicating which may be at fault.

The compound tendencies are:

1. *Hyperesophoria* (right or left), a tendency of one visual line above the other, with a tendency also of the lines inward.
2. *Hyperexophoria* (right or left), a tendency for one visual line to rise above the other, with a tendency also outward.

Heterotropia may be divided into two subclasses:

- (a) Deviations consistent with a physiologic state of the muscles and nerves, as in the ordinary concomitant squint.
- (b) Deviations resulting from pathologic conditions—as, for example, deviations from paralysis or from mechanical causes.

The specific divisions of the subclass (a) are:

1. *Esotropia*, a deviation of the visual lines inward.
 2. *Exotropia*, a deviation of the visual lines outward.
 3. *Hypertropia* (right or left), a deviation of one visual line above the other.
 4. *Hyperesotropia* and *hyperexotropia* are the compound deviations.
- Cyclophoria* is a term introduced by Savage to describe want of equilibrium of the oblique muscles.

¹ *A System of Diseases of the Eye*, edited by Norris and Oliver, vol. ii., p. 171.

In order to ascertain the condition of the ocular muscles the following tests are employed :

1. The Screen (Cover) and Parallax Tests.—Require the patient to regard a small point of light upon a black background 5 or 6 meters distant, or a round black spot 1 inch in diameter in the center of a white card-board at a similar distance. Cover the left eye with a screen, making sure that the patient is fixing the test-object with his right eye. Pass the screen rapidly from the left to the right, and observe the movements of the eye which take place behind the cover. Outward deviation indicates exophoria, inward deviation esophoria, vertical deviation hyperphoria. The prism, placed base inward, which neutralizes the outward deviation is a measure of the exophoria; the prism, placed base outward, which neutralizes the inward deviation, is a measure of the esophoria; the prism, placed base up or base down, which neutralizes the vertical deviation, is a measure of the hyperphoria.

While the screen is being moved rapidly from one eye to the other request the patient to describe the apparent movement of the test-object. If this moves in the same direction in which the cover is moved, exophoria is indicated; if in the opposite direction, esophoria; if upward or downward, hyperphoria. These apparent movements may be neutralized as before with appropriately placed prisms.

Require the patient to fix upon a fine object, as a pencil-point, held below the horizontal, 20 or 25 cm. from the eye, and, in order to remove the control of binocular vision, cover one eye with a card or the hand, and observe whether the eye under cover deviates inward or outward, upward or downward, and returns to fixation when the cover is removed, and neutralize the movement with appropriately placed prisms.

2. Prism Tests.—A small flame is placed against a dark background at 5 or 6 meters from the patient, and on a level with his eyes. In an accurately adjusted trial-frame a prism of 7° is inserted, base down, before one eye—for example, the right. Vertical diplopia is induced, and the upper image belongs to the right eye. If the flames stand one directly over the other, there is no inclination to divergence or con-

vergence. If the upper image stands to the left, there is exophoria; if to the right, esophoria. That prism placed with its base in or out before the left eye, according to circumstances, which brings the two images into a vertical line, measures the degree of the deviation.

In order to test the functions of the vertical muscles at a distance of 6 meters the patient is seated as before, and a prism of sufficient strength to induce homonymous diplopia is placed before one eye,—for example, the right,—*i. e.*, with its base toward the nose. If the images are on the same level, no deviating tendency is present. If, for example, the right image rises higher than the other, the visual line of the right eye tends to be lower than that of its fellow, and there is hyperphoria. That prism, placed with its base down before the left eye, which restores the images to the horizontal level, measures the degree of deviation.

3. Equilibrium Test.—In order to test the functions of the lateral muscles at the ordinary working distance, or 30 cm., it is customary to employ the equilibrium test of von Graefe, in which a card, having upon it a large dot, through which a fine line is drawn, is held 25 or 30 cm. from the eyes, diplopia being induced by means of a prism of 10° , base up or down, before one eye. A more accurate test-object is a small dot and fine line, or a single word printed in fine type, requiring accurate fixation and a sustained effort of accommodation. If, the prism being placed base down before the right eye, the images stand exactly one above the other, equilibrium is evident; if the upper image (image of the right eye) stands to the left of the lower image, there is *crossed lateral deviation*; and that prism, placed before the left eye with its base toward the nose, which restores the images to a vertical line, measures the tendency to divergence or exophoria. If the upper image stands to the right of the lower, there is *homonymous lateral deviation*; and that prism, placed before the left eye with its base toward the temple, which restores the images to a vertical line, measures the tendency to convergence or esophoria. The vertical muscles should also be tested at the ordinary working distance with a prism placed before one

eye, with the base before the nose, as already described above.

Edward Jackson's test for muscle balance at the working distance is useful. It consists of a small white square on a black ground, which is held at a distance of 33 cm. from the eyes, and which is regarded through a strong convex cylinder (10 or 12 D) placed before one eye. The white spot appears as a gray streak, which seems to pass through the spot if there is orthophoria, but to one or other side of it, or above or below it, if there is heterophoria. The axis of the cylinder must be vertical to test the vertical balance, and horizontal to test the lateral balance. The Maddox rod test (see page 93) has also been adapted to the working distance, the test-object being a small illuminated square on a black ground, which is viewed at the near point through a Maddox rod. Schild and B. F. Baer, Jr., have designed useful instruments.

4. In order to test the **convergence near point**, approach a finger or pencil to the nearest point upon which the eyes can converge. This should be situated at no greater distance than 8 cm. ($3\frac{1}{2}$ inches) from the eyes—that is, 2.5 to 4.5 cm. ($1-1\frac{3}{4}$ inches) from the nose. If, before this point is reached, outward deviation of one eye occurs, the amount of convergence is deficient.

5. In order to ascertain the power of **adduction** (properly *prism-convergence*), **abduction** (properly *prism-divergence*), and **sursumduction** (*sursumvergence*), the strongest prism which the lateral and vertical muscles can overcome is found (see page 648).¹

Beginning with *adduction* (*prism-convergence*), find the strongest prism placed before one eye, with its base toward the temple, through which the flame still remains single. The test should begin with a weak prism, the strength of which

¹ According to Duane, the term "adduction" is properly applied only to the amount (40° – 50°) by which each eye can turn inward when moving parallel with its fellow (*associated adduction*, or adduction proper); "abduction" to the absolute degree of rotation of each eye outward in performing associated parallel movements, which is 40° – 50° ; "sursumduction," to the absolute degree of movement of either eye upward—a movement of some 40° in extent.

is gradually increased until the limit is ascertained. This varies from 30° to 60° , the higher degrees, however, in most instances being attained only after a reasonable degree of practice.

In like manner *abduction* (*prism-divergence*) is tested, the prism now being turned with its base toward the nose; 6° to 8° of prism should be overcome. The ratio between adduction and abduction should be 6 to 1 (Stevens)—*i. e.*, if adduction is 48° , abduction should be 8° ; but, according to Risley, in carefully corrected or emmetropic eyes, the ratio is 3 to 1. Banister found the primary adduction for 6 meters to be only 14° . As Hansell and Reber properly observe, no arbitrary standard of the ratio between prism-convergence and prism-divergence can be given, although the latter is fairly constant under normal conditions.

Sursumduction (*sursumvergence*), or the power of uniting the image of the candle-flame, seen through a prism placed with its base downward before one eye, with the image of the same object as seen by the other eye, is ascertained by beginning the trial with a weak prism, $\frac{1}{2}^{\circ}$ or 1° , and gradually increasing its strength. The limit is usually 2° , but may be as high as 6° or 8° . *Right sursumvergence* is equivalent to



FIG. 30.—Risley's rotary prism.

the degree of that prism placed base down before the right eye (or base up before the left), and *left sursumvergence* to the degree of that prism placed base down before the left eye (base up before the right) through which the test-object still remains single. Right and left sursumvergence are normally equal.

If the eyes of the patient under examination are ametropic, the proper correcting lenses should be placed before them, and the examination for the various forms of heterophoria made through this glass, which should be accurately centered.

Practically, all the examinations for muscular errors can be made with a series of prisms and a trial-frame, but they are facilitated by the use of certain instruments of precision, especially some form of Herschel or *revolving prism*, the one devised by Risley being the best. The latter consists of two prisms, superimposed with their bases in opposite directions, constituting a total value of 45° . They are mounted in a cell which has a delicately milled edge, and fits in the ordinary trial-frame. The milled edge permits convenient turning in the frame, so that the base or apex of the prisms can be readily placed in any desired direction. The prisms are caused to rotate in opposite directions by means of a milled screw-head, projecting from the front of the cell. With this rotary prism the strength of the abducting, adducting, and supra- and infra-

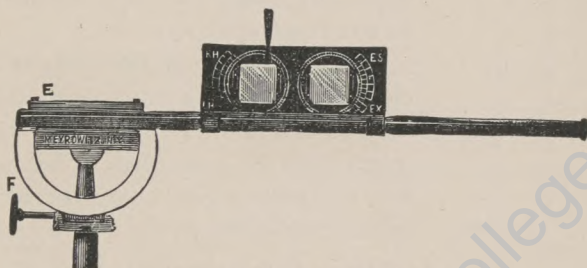

FIG. 31.—Stevens's phorometer.

ducting muscles can be measured. If the rotary prism is placed before the left eye with the zero mark vertical and the screw turned to the right or left, it will cause the base of the resulting prisms to be either inward or outward—that is, toward the nose or temple, as may be desired; or it may be placed with the zero mark horizontal, and the base turned upward or downward. All examinations for muscular defects may be ascertained with Dr. G. T. Stevens's *phorometer*.

6. Obtuse-angled Prism Test.—One of the simplest tests of the ocular muscles is the *obtuse-angled prism* of Maddox.

This is composed of "two weak prisms of 3° united by their bases. On looking through the line thus formed at a distant flame, two false images of it are seen, one higher and one lower than the real image seen by the other eye, the position of which, to the right or the left of the line between the

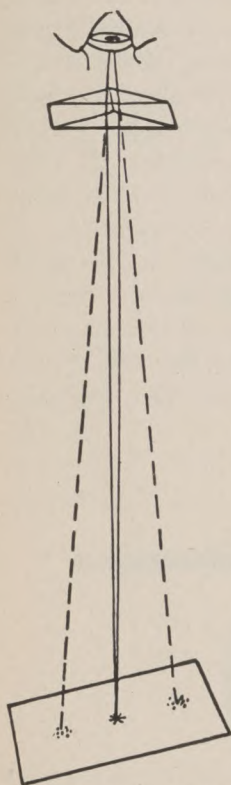

FIG. 32.—Position of the images as seen through the obtuse-angled prism of Maddox.

false images, indicates the equilibrium of the eye. A faint band of light, of the same breadth as the two false images, is seen extended between them" (Fig. 32). The answers of the patient may be materially assisted by placing a red glass before one eye, and thus tinting the real image. If this stands directly in the center between the two false images, all forms of latent deviation are eliminated; if it stands to the right or to the left, there is exophoria or esophoria; if it stands above or below the center, or is fused with either the upper or the lower image, there is hyperphoria.

7. Insufficiency of the oblique muscles (*cyclophoria*), according to Savage, may be detected "by placing a Maddox prism, with its axis vertical, before one eye, the other being covered, which regards a horizontal line on a card 18 inches distant. This line appears to be two, each parallel with the other. The other eye is now uncovered, and a third line is seen between the other two, with which it should be parallel. Want of harmony in the oblique muscles is shown by want of parallelism of the middle with the

other two lines, the right end of the middle line pointing toward the bottom and the left end toward the top line, or *vice versa*, depending upon the nature of the case" (Fig. 33).

8. Cobalt Test.—A trial-frame armed on one side—for example, the right—with a piece of *cobalt glass* is placed in posi-

tion and the patient required to regard the test-light. The right image will be smaller than the left, and have a blue center and a red border if the patient is hyperopic or emmetropic, and a red center with a blue border if the patient is myopic. Suitably placed prisms, which unite the images, are the measures of the deviation. This test is commended by Dr. William Thomson.

9. The Rod Test.—This test was designed by Maddox, and depends upon the property of transparent cylinders to cause

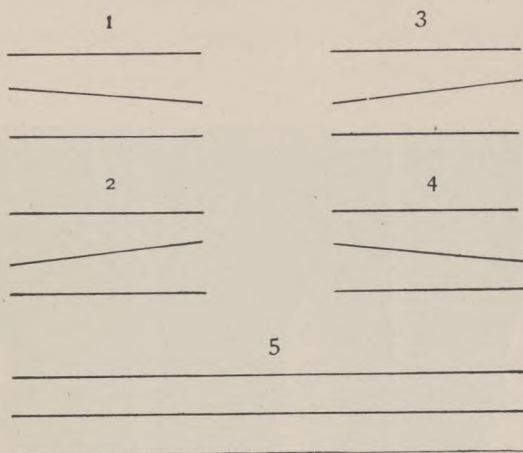

FIG. 33.—Tests for insufficiency of oblique muscles: 1, Insufficiency of left superior oblique; 2, insufficiency of left inferior oblique; 3, insufficiency of right superior oblique; 4, insufficiency of right inferior oblique; 5, equilibrium of oblique muscles (Savage).

apparent elongation of an object viewed through them, so that a point of light becomes a line of light so dissimilar from the test-light that the images are not united. It may be suitably employed by having mounted in a cell, which will fit in the trial-frame, a transparent glass rod colored red, $\frac{3}{4}$ of an inch long, and about the thickness of the ordinary stirring rod used by chemists, or a series of glass rods placed one above the other (Fig. 34).

The examination for *horizontal deviation* is thus described: "Seat the patient at 6 meters from a small flame, placed against a dark background, and place the rod horizontally

FIG. 34.—Maddox multiple rod.

before one eye. If the line passes through the flame, there is orthophoria (equipoise), as far as the horizontal movements

FIG. 35.—Maddox's rod test for horizontal deviation. The rod is before the right eye. *A*, The line passes through the flame—orthophoria. *B*, The line passes to the right of the flame—latent convergence, or esophoria. *C*, The line passes to the left of the flame—latent divergence, or exophoria.

of the eyes are concerned. Should the line lie to either side of the flame, as in most people it will, there is either latent convergence or latent divergence; the former, if the line is on

the same side as the rod (homonymous diplopia); the latter, if on the other side (crossed diplopia)."

In order to test the *vertical deviation*, the rod is placed vertically before the eye; a horizontal line of light appears, and the patient is asked if the line passes directly through the flame or if it appears above or below it. The following rule, quoted from Maddox, will suffice to indicate the "hyperphoric" eye: "If the flame is lowest, there is a tendency to upward deviation of the naked eye; if the line is lowest, of the eye before which the rod is placed."¹

The measurement of the extent of the deviation may be

FIG. 36.—Maddox's rod test for vertical deviation. The rod is before the right eye. *A*, The line passes through the flame—orthophoria. *B*, The line passes below the flame. The upper image belongs to the left eye—right hyperphoria. *C*, The line passes above the flame. The upper image belongs to the right eye—left hyperphoria.

made in the ordinary way, by finding that prism, placed before the naked eye (preferably with the rotary prism of Risley), which brings the line and flame together.

Of the various tests described, the Maddox rod is simple, and for all practical purposes accurate, especially when it is employed to estimate vertical deviations. According to Duane,

¹ Dr. Swan M. Burnett substitutes for the Maddox rod a 6 D cylinder.

it is apt to indicate an excess of deviation, particularly in esophoria. Hansell and Reber doubt if the prism-test reveals the true state of the muscle balance. They have found distinct contradictions between its results and those of the Maddox rod and other tests, and this is a matter of common experience. It is probable that the screen and parallax tests, if carefully and repeatedly performed, give, as Duane believes, most trustworthy information.

Power of Convergence.—In order to determine the maximum of convergence, an instrument known as an *ophthalmodynamometer* may be employed. The best one has been devised by Landolt,¹ and consists of a metallic cylinder, blackened on the outside, placed over a candle-flame. The cylinder contains a vertical slit, 0.3 mm. wide, covered by ground glass. The luminous vertical line thus produced is the object of fixation. Beneath the cylinder is attached a tape-measure graduated on one side in centimeters, and on the other in the corresponding number of meter angles. The fixation object is gradually approached in the median line toward the patient, until that point where double vision occurs is reached, or the nearest point (*punctum proximum*) of convergence, and the distance in centimeters read from one side of the tape, and the corresponding maximum of convergence in meter angles on the other.

The minimum of convergence may also be ascertained with the instrument, but when this is *negative* it is determined by finding the strongest abducting prism—that is, base in before one eye—which will not cause diplopia while the patient is fixing a candle-flame at 6 meters. If the number of the prism is divided by 7, the quotient will approximately give in meter angles the amount of deviation of each eye when the prism is placed before one. The amplitude of convergence is equivalent to the difference between the maximum and minimum of convergence—that is, $a = p - r$. Thus, if the normal average of maximum convergence is 9.5 meter angles and the average

¹ Landolt's *Refraction and Accommodation of the Eye*, page 283.

minimum of convergence is -1 meter angle, the amplitude of convergence would be $a = 9.5 - (-1) = 10.5$ meter angles (see Meter Angles, page 52).

The Field of Vision.—When the visual axis of one eye is directed to a stationary point, not only is the object thus “fixed” visible, but also all other objects contained within a given space, which is large or small, in proportion to the distance of the fixation point from the eye. This space is the *field of vision*, and the objects within it imprint their images upon the peripheral portions of the retina, or those which are independent of the macula lutea. In contradistinction to visual acuity and refraction, which pertain to the macula in the act of *direct vision*, the function of sight capable of being performed by the rest of the retina is called *indirect vision*.

The limits of the visual field may be roughly ascertained in the following manner: Place the patient with his back to the source of light, and have him fix the eye under examination, the other being covered, upon the center of the face of the observer or upon the eye of the observer which is directly opposite his own, at a distance of two feet. Then let the surgeon move his fingers in various directions midway between himself and the patient, on a plane with his own face, until the limits of indirect vision are determined, controlling at the same time the extent and direction of the movements by his own field of vision. This method suffices to discover any considerable limitation, and, in the event of such discovery, should be supplemented by a more exact procedure.

If it is desired to have a map of the field not larger than 45° in extent, let the patient be placed 25 cm. from a black-board, which may be conveniently ruled in squares, and fix the eye under observation upon a small white mark. The observer then moves the test-object—a piece of white paper 1 cm. square, affixed to a black handle—from the periphery toward fixation, until the object is seen. If eight peripheral points are marked and afterward joined by a line,

a fair map of the field of vision will be obtained,¹ which may be transcribed upon a chart, like the one originally suggested by Joy Jeffries (Fig. 37). In like manner the *campimeter* of de Wecker may be employed.

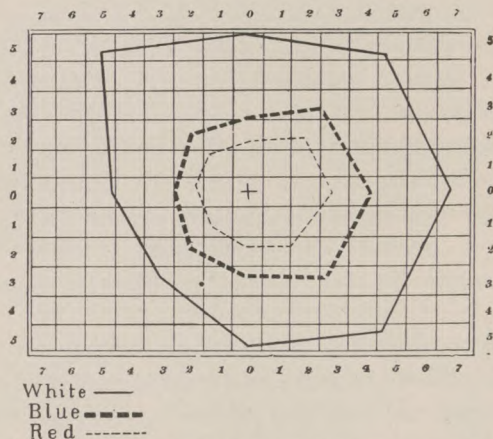

FIG. 37.—Limits of the normal field for white, blue, and red, transcribed upon a blackboard (after Norris).

Beyond 45° this method ceases to be accurate, because on a flat surface the object is too far away from the eye; rays perpendicular to the visual line coming from a peripheral object would be parallel to the blackboard, and could not arise from it, or any object passed across its surface.

¹ The value in degrees of the squares on the blackboard may be ascertained by the following table, provided the eye is placed exactly at 25 cm. from the fixation point:

2.2 cm.	=	5°	in the perimeter semicircle.
4.4 "	=	10°	" " "
6.7 "	=	15°	" " "
9.1 "	=	20°	" " "
11.7 "	=	25°	" " "
14.4 "	=	30°	" " "
17.5 "	=	35°	" " "
21 "	=	40°	" " "
25 "	=	45°	" " "
30 "	=	50°	" " "
36.7 "	=	55°	" " "
43.3 "	=	60°	" " "

Hence, the investigation of the periphery of the retina requires the use of an instrument known as a *perimeter*. This

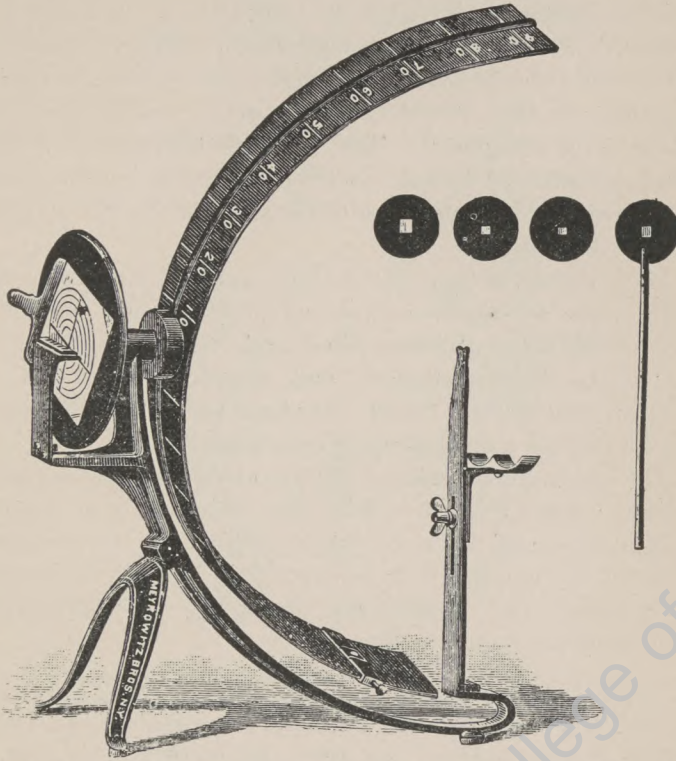

FIG. 38.—Perimeter. The examination may be made with the carrier which moves along the semicircle, or the test-objects may be carried along this by means of dark discs attached to a long handle, each disc containing in its center the test-object. The patient's chin is placed in the curved chin-rest; the notched end of the upright bar is brought in contact with the face, directly beneath the eye to be examined, which attentively fixes the center of the semicircle. The other eye should be covered, preferably with a neatly adjusted bandage. The record chart is inserted at the back of the instrument, and, by means of an ivory vernier, the examiner is enabled to mark exactly with a pencil the point on the chart corresponding to the position on the semicircle, at which the patient sees the test-object. The various marks are then joined by a continuous line, and a map of the field is obtained (see Fig. 39).

consists essentially of an arc marked in degrees, which rotates around a central pivot, that at the same time may be the

fixing-point of the patient's eye, which is placed 30 cm. distant (the center of curvature of the perimeter arc), or the eye may be directed upon a porcelain button on a bar, placed 15° from the center, to the left, if the right eye is to be examined; *vice versa*, if the left is under observation. The test-object, 1 to 2 centimeters in diameter, affixed upon a carrier, is moved from without inward, and the point noted on each meridian where it is recognized. The result is transcribed upon a chart, prepared by having ruled upon it radial lines to correspond to the various positions of the arc, and concentric circles to note the degrees.

Many ingenious instruments have been devised, especially such as are self-registering, among which may be mentioned those of McHardy, Stevens, Skeel, and Priestley Smith. Useful "electric light perimeters" have been constructed by C. H. Williams and William Sweet. The hand perimeter of Schweigger for bedside examinations is convenient.

The physiologic limits of the form field, or, what is practically the same thing, the field when this has been mapped with a square of white $1\frac{1}{2}$ cm. in width, are: outward, 90° ; outward and upward, 70° ; upward, 50° ; upward and inward, 55° ; inward, 60° ; inward and downward, 55° ; downward, 72° ; downward and outward, 85° .¹

¹ These limits, which form a good working field, are somewhat exceeded by the mean limits resulting from the examination of a number of normal eyes, as recorded by Foerster, Landolt, and Baas. The last-named author finds the average result of ten observers as follows: Outward, 99° ; upward, 65° ; inward, 63° ; downward, 76° . Figures indicating a *minimal field*, or *smallest physiologic field*, have been recorded, varying from 90° (Foerster) to 50° (Treitel) outward; 55° to 21° upward; 60° to 40° inward; 70° to 40° downward. The smaller of these limits cannot be regarded as physiologic, and the greater is about equal to the average working field. As Wolffberg properly insists, a field obtained under ordinary daylight illumination should be controlled by one obtained with reduced illumination. He further maintains that a field found to be "normal" in good daylight must, under reduced illumination, so long as the fixation spot remains visible, suffer no change in its outer limits and normal continuity.

Bjerrum proposes an addition to the usual method of examining the field of vision, a description of which is condensed from Berry's translation of the original paper. The addition consists in making use of white objects which subtend a very small visual angle. The examinations are made at a distance of 2 meters, using a large black screen 2 meters in breadth, which can be let down from the

physical obstacles afforded by the cranial bones, the eye should be made to fix an object in each meridian 30° in the direction opposite to that under measurement.

Binocular Field of Vision.—The field of vision for each eye having been defined, it remains to point out that the field of vision which pertains to the two eyes, or that portion in which binocular vision is possible, constitutes only the area where the central and inner parts overlap. This is evident from the diagram. The continuous line *L* bounds the field of vision of the left eye, and the dotted line *R* the visual field of the right eye. The central white area corresponds to the portion common to both eyes, or to that area in which all objects are seen at the same time with both eyes; the shaded areas correspond to the portions in which binocular vision is wanting. In the middle of the white area lies the fixation point *f*, and on each side of it the blind spots of the right and left eye, *r* and *l*.

Having thus determined the *limits* and *continuity* of the

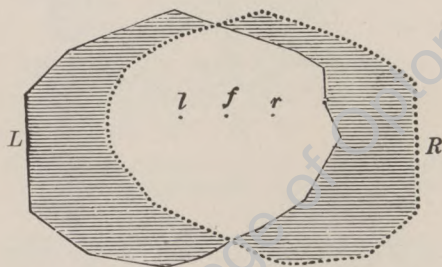

FIG. 40.—Binocular field of vision (Möser).

visual field, the functions of the peripheral parts of the retina in regard to perception of colors, acuity of vision, and appreciation of light should be investigated.

The *color-field* is mapped in the manner described in connection with the general visual field, the squares of white in the carrier of the instrument being replaced by pieces of colored paper 1 cm. in diameter.

The order in which the colors are recognized from without inward is: (1) Blue; (2) yellow; (3) orange; (4) red; (5) green;

(6) violet. In practical work, blue, red, and green are the colors employed, red and green being the color-sense most usually affected in pathologic cases. Non-saturated colors are not correctly recognized when the test-object is first seen. Thus, yellow at first appears white; orange, yellow; red, brown; green, white, gray, or gray-blue; and violet, blue. The physiologic limits of the color-fields, which, like those of the general field, are subject to variations, when estimated with 1 cm. square test-object correspond closely to the following:

	Blue.	Red.	Green
Outward	80	65	50
Outward and upward	60	45	40
Upward	40	33	27
Upward and inward	45	30	25
Inward	45	30	25
Inward and downward	50	35	27
Downward	58	45	30
Downward and outward	75	55	45

These, when transcribed upon a chart, are represented in Fig. 41.

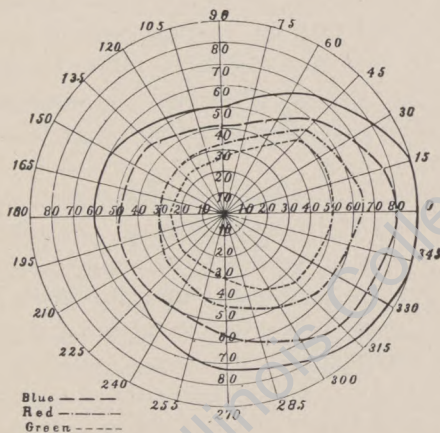

FIG. 41.—Diagram of the field of vision for blue, red, and green. The outer continuous line indicates the limit of the form-field; the broken lines the limits of the color-fields.

The numbers represent the usual limits at which the color-test 1 cm. square is recognized as such. They do not indicate its

greatest intensity, which is perceived only at the fixation point. In order to avoid discrepancies, the character of the light, the nature and saturation of the color, and its distance from the eye should be carefully stated in describing examinations.

It should be remembered that the boundaries of the color-field which have been described result from examination with test-objects not greater than 1 or $1\frac{1}{2}$ cm. square. With larger areas of color it will be found, as Gowers and others have shown, that the color-fields differ in extent very little from the fields for white.

According to Wolffberg, the color-limits contract concentrically as the illumination is reduced, but if the photochemical and neuroptic apparatus is normal, there will be no change in the normal sequence of the color-limits. Blue should be employed in investigating defects in the photochemical apparatus, as it is the color first to disappear in reduced illumination; red suffers promptly in reduced excitability of the neuroptic apparatus.

The *acuity of the vision of the peripheral parts of the retina* may be tested with small squares of black paper (6, 5.3, and 2 mm. black quadrants on a white ground), separated from one another by their own width, by noting the point in each meridian where they are recognized as separate objects; or with gray patches of different intensity on a white ground (Ward Holden).

The *light-sense of the periphery of the retina* may be tested conveniently with Ward Holden's tests. One card has a 1 mm. black point on one side and a 15 mm. quadrant of light gray, having four-fifths of the intensity of white, on the other. With a perimeter of 30 cm. radius the black point and gray patch are each seen by a normal eye outward, 45° ; upward, 30° ; inward, 35° ; downward, 35° . The second card has a 3 mm. black point on one side and a darker gray patch, having three-fifths of the intensity of white, on the other. Each is seen on the perimeter arc outward, 70° ; upward, 45° ; inward, 55° ; downward, 55° . Card 2 will reveal slight disturbances of light-sense near the periphery and card 1 in the intermediate and central zones.

The *perception of light*, according to the experiments of

Landolt, is the most constant function of the healthy retina, and remains nearly the same throughout its surface, while the color- and form-sense rapidly lessen toward the periphery. For practical purposes, a candle-flame passed along the arm of the perimeter may be used as a test-object; and, if vision is very defective, a second candle is made the point of fixation. Progressive diminution of light-sense from center to periphery will be found if test-objects of varying luminous intensity, with the illumination of ordinary daylight, are employed.

The *adaptation of the retina* may be estimated according to Wilbrand's method by investigating the visual field in a dark room with test-object and fixation-point streaked with luminous paint. The examination is made as soon as the patient enters the dark room and again in ten minutes. This interval is sufficient to enable the normal eye to adapt itself so that the extent of the visual field corresponds to that of a white object in diffuse daylight. Delayed adaptation is a phenomenon found in many pathologic conditions.

Abnormalities of Visual Field and Scotomas.—The most frequent departures from those limits of the visual field assumed to be normal are general or concentric contraction; contraction limited especially to one or the other side; peripheral defects in the form of reentering angles; absence of one segment or quadrant; and absence of the entire right or left half of the field.

In addition to these defects, search should be made for dark areas within the limits of the visual field, or *scotomas*. These are distinguished as *positive* when they are perceived by the patient in his visual field, and *negative* when within the confines of a portion of the visual field the image of an external object is not perceived, but the affected area is not discovered until the field is examined. Negative scotomas are further divided into *absolute* and *relative*. Within an absolute scotoma all perception of light is wanting, while within the confines of a relative scotoma the perception of light is merely diminished. The latter are *color scotomas*, usually for red and green. Scotomas are further subdivided, according to their situation and form, into *central*, *paracentral*, *ring*, and *peripheral*.

In every normal eye there is a physiologic scotoma, corresponding to the position of the optic nerve entrance, which usually may be found 15° to the outer side of, and 3° below, the point of fixation; the interval, according to Landolt, being greater in hyperopic than in myopic eyes. This is known as *Mariotte's blind spot*. According to Hansell, the average distance of the center of the blind spot from fixation point is almost identical in emmetropia and hyperopia, but in myopia is about 5 mm. greater.

For the detection of scotomas, small test-objects, white or colored, $\frac{1}{4}$ of a centimeter square, are employed, which are moved in different directions from the point which the eye under observation attentively fixes, and the spot marked where the object begins to disappear or change its color. The arm of the perimeter is usually marked near the center in half degrees for this purpose. All examinations around the center of the field of vision, and hence the examination for scotomas, are readily made upon the blackboard.

Berry urges that the ordinary test for scotomas be supplemented by making an examination of the particular area of the field at a distance of 2 meters or more, so as to obtain a larger projection of the blind portion, and to be able to work with smaller retinal images, without necessitating the use of very small objects.

Tension.—This term indicates the intra-ocular resistance, and is clinically demonstrable by palpating the globe with the finger-tips. The middle and ring-fingers are placed upon the brow of the patient, the tips of the index-fingers upon the eyeball, and gentle to-and-fro pressure made, the eyes being directed downward. This pressure must be made in such a manner as not to push the ball into the orbit; otherwise no information of its true resistance is obtained. The tension of one eye must always be compared with that of its fellow, and, in any doubtful case, the results may be contrasted with those obtained by examining an eye known to be normal in another patient of similar age.

Normal tension is expressed by the sign Tn, and the departures from it by the symbols +?, +1, +2, +3, and −?, −1,

—2, —3; the plus signs indicate increased, and the minus signs decreased, resistance. In physiologic experiments, various kinds of apparatus, constructed upon the principle of the manometer, are employed, and for clinical purposes instruments known as *tonometers* have been devised. In practical work, however, sufficiently accurate data are obtainable by a careful use of the educated finger-tips, which, under some conditions, should be placed, as Schweigger advises, directly upon the sclera (see page 461).



FIG. 42.—Position of hands in determining the tension of an eyeball.

Proptosis, or protrusion of the eye, may be caused by orbital diseases, tenotomy, paralysis of the ocular muscles, and Graves's disease; while enlargement of the ball is the result of various conditions residing within the globe—myopia, buphthalmos, intra-ocular tumor, and staphyloma. If the cause is unilateral, the resulting condition is asymmetric, and the two eyes may be compared by observing the relative positions of the apices of the corneæ with each other and with the line of the brows. For measuring the degree of exoph-

thalmus Edward Jackson has devised a simple scale or *proptometer*. A slight protrusion of the eyeball takes place when the palpebral opening is voluntarily decidedly widened.

The eyeball is apparently sunken (*enophthalmos*) in some cases of ptosis and in wasting of the orbital fat, and is diminished in size in high grades of hyperopia and congenital failures of development. As Nettleship has pointed out, the amount of exposed sclera decides the apparent protrusion or recession of the eyeball.

Position of the Eyes.—Instead of presenting parallel visual axes, one eye may be deviated inward, outward, downward, or upward, constituting one of the various types of strabismus (see page 649), a condition which may or may not be associated with diplopia (page 654).

CHAPTER III.

REFLECTION. THE OPHTHALMOSCOPE AND ITS THEORY. OPHTHALMOSCOPY AND SKIASCOPY.

Reflection.—When light falls upon a polished surface a portion of it is reflected. The angle of reflection is always equal to the angle of incidence. A polished surface, capable of reflecting light, is called a *mirror*. Mirrors are *plane*, *concave*, or *convex*.

A plane mirror reflects the rays falling upon it, so that they seem to come from a point as far back of the mirror as the object lies in front of it. It does not render the rays either convergent or divergent, nor does it lessen their convergence or divergence. Rays parallel before reflection are parallel after reflection. Rays convergent or divergent before reflection maintain the same relation after reflection. In the figure, rays from the object

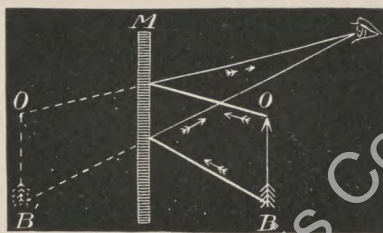

FIG. 43.—Reflection from a plane mirror.

OB , falling upon the mirror M , are reflected so that they enter the observer's eye, and seem to him to come from $O'B'$, situated as far back of the mirror as OB is in front of it. The image is not inverted. The rays have a divergence from a point whose distance is equal to the sum of the distance from the light to the mirror, and of the distance from the mirror to the eye (compare Skiascopy).

A concave mirror converges parallel rays of light to its principal focus, and forms a real, inverted image in front of the mirror.

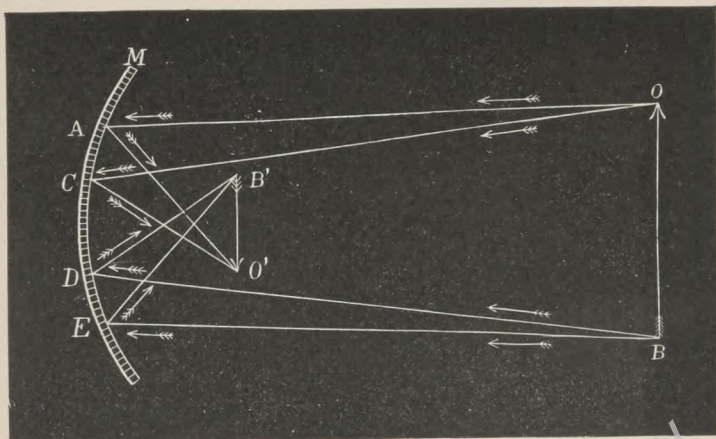

FIG. 44.—Reflection from a concave mirror.

The principal focus of a concave mirror is equal to one-half the length of its radius of curvature, $F = \frac{r}{2}$.

The conjugate focal distance for any point greater than the principal focus may be found by the following formula: f' represents the distance from which the rays diverge (the lamp or candle); f'' is the distance of the conjugate focus.

$$\frac{1}{f'} + \frac{1}{f''} = \frac{1}{F}$$

$$\frac{1}{f''} = \frac{1}{F} - \frac{1}{f'}$$

This is understood by recollecting that F is the focus for parallel rays, and that the focus is the inverse of the reflective or catoptric power of the mirror. The rays which diverge from f' require $\frac{1}{f'}$ of catoptric power to render them parallel. This diminishes the catoptric power of the mirror to $\frac{1}{f''}$.

$\frac{1}{F} - \frac{1}{f'} = \frac{1}{f''}$, the focal length of f'' is the conjugate focal distance required.

Example.—The ophthalmoscopic mirror has a focus of 20 cm., its radius of curvature being 40 cm. A candle is situated at 30 cm. in front of it, and we wish to know the conjugate focal distance :

$$F = 20 \text{ cm. } f' = 30 \text{ cm. } \frac{1}{20} - \frac{1}{30} = \frac{1}{f''}, \quad \frac{1}{f''} = \frac{1}{20} - \frac{1}{30} = \frac{1}{60}, \quad f'' = 60 \text{ cm.}$$

The rays of the candle would be rendered convergent to a point 60 cm. in front of the mirror. The light being placed at a greater distance than the principal focus, the rays are convergent.

A convex mirror renders parallel rays divergent as if they came from its principal focus, which is *negative*, situated behind the mirror, at a distance equal to one-half the radius of curvature. The image is erect and small.

The conjugate focal distances for convex mirrors are obtained by the same formula as for concave mirrors, the sign — being prefixed to F and f'' .

The cornea, by reflecting light, corresponds to a convex mirror, and in this relation is important in ophthalmometry. The principal focus of the corneal mirror is about 4 mm., the radius of curvature being 7.829 mm. The size of the image reflected from the cornea is proportional to the size of the object as the focus of the corneal mirror, 4 mm., is to the distance of the object. A candle-flame 20 mm. in diameter, situated at 100 mm., gives a corneal image whose size is found in

this manner: Image: 20 :: 4 : 100. $\frac{\text{Image}}{20} = \frac{4}{100}$. Image =

0.8 mm. If the radius of curvature is greater, the image is also greater; if the radius of curvature is smaller, the image is smaller. By this means curvature ametropia may be measured.

The size of the corneal image is so very small that it would not be feasible to attempt direct measurement of it. If two candles which are separated some distance are employed as an object, each candle represents one extremity of the object. The size of the object is, then, the distance between the two candles; the size of the image is the distance between the reflected images of the candles. Suppose this distance to be 3 mm. and by

means of a double refracting prism two images of each candle are seen; if they are displaced by the prism exactly 3 mm., so that a straight line passes through all the images, two of them must overlies, as the images are 3 mm. apart. Small variations in curvature will now be manifest if the two images, which should overlies exactly, shoot past each other or fail to come together. The change of form in the crystalline lens during accommodation is proved by this experiment.

THE OPHTHALMOSCOPE.

In order to study the interior of the living eye an instrument known as the *ophthalmoscope*, the invention of which, in 1851, we owe to the genius of von Helmholtz, must be employed. The original Helmholtz ophthalmoscope was composed, in general terms, of three thin glass plates, set in a suitable frame at an angle of 56° to the line of sight, by means of which the light was reflected into the observed eye. With this instrument the details of the eye-ground can be studied under a weak illumination.

The modern ophthalmoscope consists essentially of a concave silvered mirror for illuminating the eye, and of lenses for measuring and modifying its refraction ("*refraction-ophthalmoscope*"). The mirror is perforated, as originally suggested by Reute, and swings to either side, so that the obliquely incident rays may be reflected into the eye, without having to tilt the entire instrument, and thus narrow the aperture and render the lenses astigmatic. The lenses are inserted in a disc, invented by Rekoss, which can be rotated in front of the sight-hole. A plane mirror, which can be substituted for the concave mirror, is a valuable addition. Many ophthalmoscopes contain two discs, which can be used either singly or in combination. This arrangement affords a series of lenses from 0.50 D to 24 D concave, and from 0.50 D to 23 D convex, with which the observer is enabled to view distinctly the details of the eye-ground in all forms of ametropia. A lens varying from 13 to 20 D accompanies the instrument for focal illumination of the cornea and lens, and for use in the indirect method of ophthalmoscopy. Among the many ophthalmoscopes at the student's disposal, in the author's opinion none is better than the Loring instrument. Excellent

models have been designed by Edward Jackson, B. A. Randall, and A. S. Morton.

Electric ophthalmoscopes are much employed and are very useful, especially in the examination of bedridden patients. The source of illumination consists of an electric bulb in the end of the handle, the light of which is condensed by a lens on a suitably tilted mirror which reflects it into the eye.

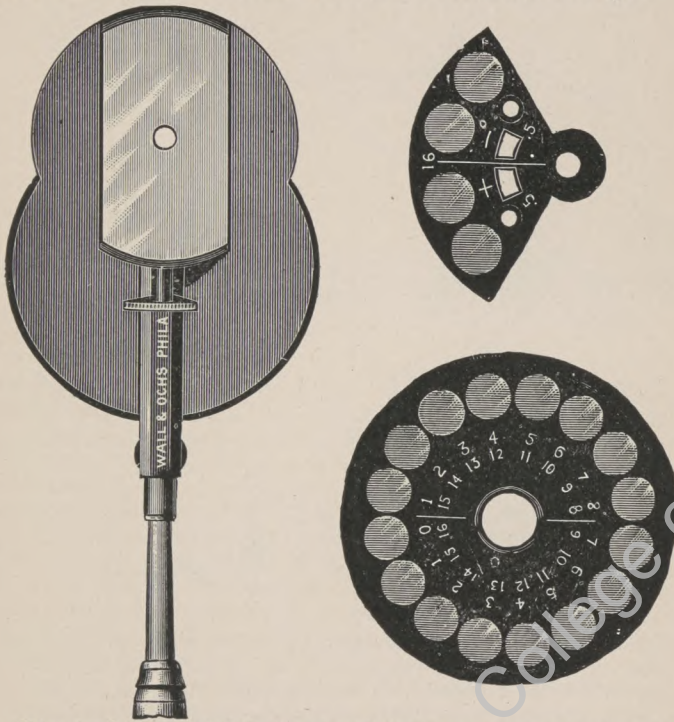

FIG. 45.—Loring's ophthalmoscope, with tilting mirror, complete disc of lenses from -1 to -8 and 0 to $+7$, and supplemental quadrant containing ± 0.5 and ± 16 D. This affords 66 glasses or combinations from $+23$ to -24 D.

Direct Method.—The rays from the concave mirror, somewhat converging, enter the pupil and are brought to a focus in the vitreous humor. After reaching their focus the rays diverge again and spread out on the retina into a circle of diffusion. The portion of the retina thus illuminated sends rays back again, which pass through the dioptric media of the eye and are refracted to its far point—that is, if the eye is

emmetropic, they emerge parallel and would meet at an infinite distance; if the eye is myopic, they converge to their far point in front of the eye; if the eye is hyperopic, they diverge from their far point back of the eye (see also page 132).

An observer's eye, in order to focus these rays, must be

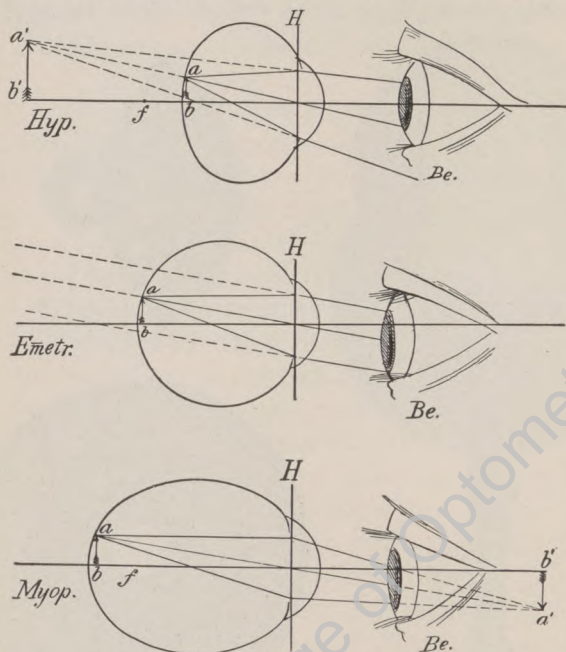

FIG. 46.—Examination in the erect image when the eye examined is hyperopic, emmetropic, or myopic. In each figure three rays are shown emanating from a luminous point on the eye-ground. In hyperopia they diverge after leaving the eye; in emmetropia, they are parallel; in myopia, they converge. *f*, The posterior focus; *H*, principal plane of the dioptric system of the examined eye; *Be.*, observer. The ophthalmoscope is not shown (Haab).

adapted to them. If the patient is emmetropic, the observer's eye must also be rendered emmetropic. If the patient is hyperopic, the emmetropic observer must add a convex glass to his eye, or use his accommodation, in order to make the divergent rays parallel. If the patient's eye is myopic, the emmetropic observer must place a concave glass before his eye to render the convergent rays parallel. If the observer

is ametropic, he must first correct his ametropia with suitable lenses (see also page 133). A hyperopic observer might see distinctly the eye of a myopic patient, or a myopic observer might see the eye of a hyperope. In either case the hyperopia must at least be as great as the myopia.

In this method the observer sees the eye just as he would see an object through a convex glass or simple microscope.

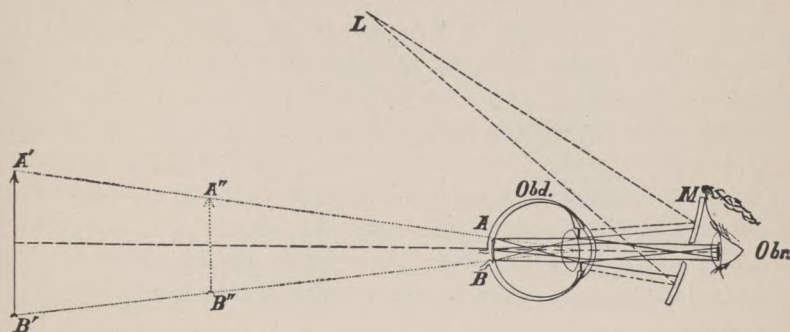

FIG. 47.—Diagram of the direct method with the formation of an upright image: rays from the source of light L are received upon the concave mirror M , and converged upon the observed eye Obd , within which they cross and illuminate an area of its fundus. From an area AB thus lighted, rays pass out of the pupil (parallel if it be emmetropic, as here represented) through the sight-hole of the mirror, and, entering the observer's eye, Obn , are focused upon his retina. An image is there formed as though the object seen were at a great distance, and the perceptive centers project it into space as though the object were at some arbitrary distance (e. g., 25 cm.). By the laws of magnification by a simple lens the image is embraced between the lines passing from the optical center of the magnifying lens (the refracting system of the observed eye), through the extremities of the object, and has the size $A'B'$, $A''B''$, etc., according to the distance of projection. In hyperopia rays from A and B would be divergent, and the observer would have to render these rays parallel by a convex glass or by using his accommodation. In myopia these rays would be convergent, and a concave glass would be required to neutralize their convergence and render them parallel (B. A. Randall).

The image of the eye-ground is a virtual one—that is, it seems to be behind the eye. It is magnified and erect.

The formation of the image in the direct method may be understood by examining figure 47.

Divergent rays and convergent rays have been described, but always in relation to one point. It is now necessary to consider their meaning in reference to an image.

An image is composed of a succession of points; each one of these points represents a point in the object. From the point in the object one ray passes to the optical center of the lens or lenses, and maintains the same direction after passing through it. This ray is called the *axial ray*; it passes to the corresponding point in the image. Other rays from the same point in the object diverge from the axial ray at various angles; a bundle of these rays is called a *pencil*. The size of a pencil is determined by the diameter of a lens or the aperture of the pupil. The lens gives these unequally diverging rays a direction to a common point or focus. From each point in the illuminated part of the retina a pencil of rays falls upon the crystalline lens and cornea. The size of this pencil equals the diameter of the pupil; to form an image each pencil of rays must be concentrated into one point. By diverging and converging rays is meant the relation the rays from each point bear to each other, not the relation of rays from different points.

Size of the Image.—The details of the eye-ground are considerably magnified in the direct method of examination. The optic disc, which measures about 1.5 mm. in diameter, will seem 24 mm. broad, or nearly the size of a twenty-five-cent piece, when projected to 25 cm.

In the emmetropic eye the enlargement is found by the following formula: The distance of the retina from the nodal point (optical center) of the eye is 15 mm. The observer projects the image which he sees to the point at which small objects are usually held, say 250 mm. The enlargement of the disc is proportional to these two distances, $15 : 250 :: 1.5 \text{ mm.} : 25 \text{ mm.}$ $16.6 =$ the enlargement. It is comparable to looking at the disc through a lens of 15 mm. focus, 66 diopters.

It is to be remembered that the farther this image is projected, the larger it appears. In hyperopia the enlargement is less than this. In myopia, on the contrary, it is greater.¹

Indirect Method.—In the indirect method of ophthalmoscopy a real, inverted image of the interior of the eye is

¹ For a further consideration of this subject, the student may consult Helmholtz, *Physiolog. Optics*, p. 216.

obtained by means of a strong convex lens (object-lens), the principle involved being similar to that of a compound microscope.

The observer holds the object-lens (a convex lens of about 20 diopters) close to the patient's eye, and, placing a convex lens of 5 diopters (eye-piece) behind the ophthalmoscope, throws the light into the pupil and moves his eye nearer to or farther from the patient's eye until he distinctly sees a vessel or a portion of the nerve—that is, a real image of the eye-ground is formed by the object-lens at its focal distance in front of the eye. The observer sees this image, in which all the relations of objects are reversed. His eye is at a distance from the image equal to the focus of the lens in the ophthalmoscope—viz., 20 cm.

The image being inverted, the lower portion of it corresponds to the upper part of the eye-ground, and the right side of the image corresponds to the left side of the eye. If the observer moves upward, the image moves downward; if the observer moves to the right, the image moves to the left. Consequently, the upper part of the image must be viewed if it is desired to see the lower part of the eye-ground, and the right side of the image if parts of the fundus to the left are to be examined.

A comparison between the images as seen by the direct and indirect method may be stated thus: If, in the *direct method* with the disc in view, the observer moves his head to the right, he brings into view a portion of the retina to the left of the disc. The disc now moves out of the field toward the right, and disappears behind the right edge of the pupil. The image, therefore, moves with the observer. If, in the *indirect method* with the image of the disc in view, the observer also moves his head to the right, he sees the image of the same portion of the retina as in the direct method; but this being to the left of the disc, its image occupies a point to the right of that of the disc. The disc thus appears to have moved toward the left. The image, therefore, moves contrary to the movement of the observer's head. Movements in other directions are explained in the same way.

The *formation* of the *inverted image* in ophthalmoscopy may be understood by examining Fig. 48.

In hyperopia and emmetropia a convex lens is necessary to render the rays convergent. In myopia the rays emerge convergent, and the convex lens may be dispensed with in the higher grades, though it is still an advantage because it increases the area of the fundus visible at one time.

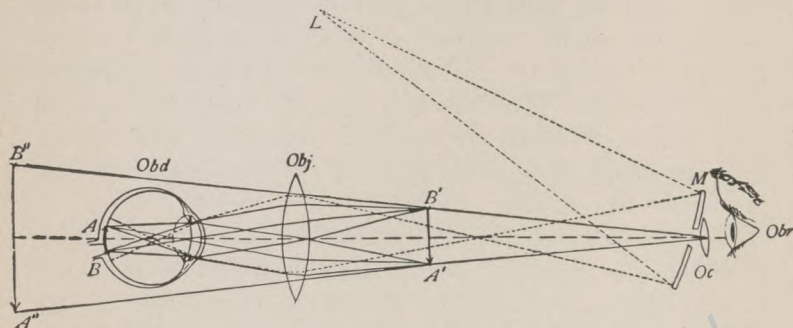

FIG. 48.—Diagram of the indirect method giving an inverted image; rays from the source of light L , converged toward the observed eye Obd by the concave mirror M , are intercepted by the lens Obj , and after coming to a focus diverge again and light up the fundus. From a part of the illuminated fundus AB rays pass out of the pupil to be again intercepted by the lens O and form an inverted real image at its anterior focus $A' B'$. This real image is viewed by the observer's eye behind the sight-hole of the mirror with the aid of a magnifying lens Oc , and is seen enlarged, as at $A'' B''$ (B. A. Randall).

Size of the Image.—The enlargement of the image in this method is less than it is in the direct method, but a larger portion of the eye-ground is visible at one time.

The size of the real image of the eye-ground of an emmetropic eye formed by the convex object-lens held at its own focal length from the eye is determined by the following formula: The size of the disc is to the size of the image as the distance from the retina to the nodal point (15 mm.) is to the focal length of the object-glass. If the lens has a focal length of 75 mm., the ratio is 15 : 75; the enlargement is then 5 diameters. A lens of 60 mm. focus would equal an enlargement of 4 diameters—15 : 60.

The observer will see this image under a higher angle in proportion as he comes closer; it will then appear larger. To

do this, he must either use his accommodation or place a convex lens (eye-piece) behind the ophthalmoscope. When the eye-piece is used, a virtual image of the aërial image, still more enlarged, is produced, just as in the compound microscope. If the object-lens is withdrawn farther than its focal length from the observed eye, the image in myopia becomes larger, in hyperopia smaller, and in emmetropia remains the same. If the lens is brought closer to the eye, the image becomes smaller in myopia and larger in hyperopia.

Ophthalmoscopy.—The investigation of the deeper structures and interior of the eye by means of the ophthalmoscope may, therefore, be practised with (1) the direct, and (2) the indirect method.

1. The Direct Method (Method of the Erect or Upright Image).—The patient should be seated in a darkened room with his back to the source of illumination,—an Argand burner or properly constructed and shaded electric light being suitable,—which is placed behind and to the side of his head, on a level with the ear, the face being in shadow, while the rays of light just fall upon the outer canthus of the eye. This will enable the observer to come quite close to the eye without interfering with the path of the illuminating beam. The surgeon sits at that side of the patient which corresponds to the eye under examination—for example, the right—his position being preferably on a slightly higher level than that of the subject. He now takes the ophthalmoscope in his right hand, looks through the sight-hole with his right eye, at a distance of about 50 cm. from the observed eye (the convex border of the instrument being in contact with the concave margin of his brow), meanwhile keeping the other eye open, and reflects the light into the right eye of the patient. If the left eye is to be examined, the ophthalmoscope is held in the left hand.

If the patient looks directly into the light thus transmitted, the pupil, provided this is not dilated with a mydriatic, will contract, and no view is possible. He must hence be directed to turn the head slightly to the right, and gaze into vacancy in the farthest limit of the room, when the pupil will be seen illuminated by a red glare—the reflection from the choroid

coat—bright, if the pupil is large, and dull if it is small. No details of the fundus are as yet visible at this distance (50 cm.) unless a certain grade of myopia is present or a considerable degree of hyperopia (see page 131).

The beginner should now practise keeping the light steadily in position, and may estimate the success of his endeavor by observing the glare in the pupil. If this changes in color or disappears, the light has shifted from its proper position, because the examiner has failed to retain his elbow in close con-



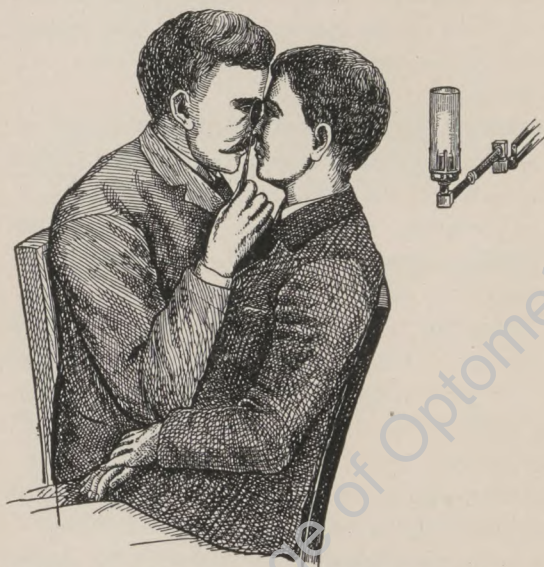

FIG. 49.—Ophthalmoscopic examination. Method of the upright image. Observer and patient in the correct position.

tact with his side, and allowed it to move outward and away from his body, the head meanwhile being bent to one or the other side of the vertical position it should assume in a direct line with that of the subject—feature to feature. This may be understood by observing the two accompanying illustrations (Figs. 49 and 50).

Having gained control of the light, the observer gradually approaches the eye of the patient, taking care that the red glare, which is tinted slightly yellow on the nasal side, marking

the position of the optic papilla, remains unaltered, and comes as close as possible—within one inch, or even nearer. If the manœuvre has been successful, and the light directed slightly toward the nasal side, the most prominent feature in the eye-ground—the optic nerve—will come into view; or a retinal vessel may first be manifest, and should be followed to the papilla as a stream would be to its source.



FIG. 50.—Ophthalmoscopic examination. Method of the upright image. Observer in an incorrect position.

Before proceeding to study the details of the fundus the student should make certain preliminary examinations.

(a) **Examination of the cornea and lens by transmitted light** is made by placing a $+7$ D or 16 D lens behind the mirror, coming close to the eye—that is, until the object to be examined is within the focal distance of the lens employed, and reflecting the light into the eye in the manner already described.

A foreign body on the cornea, a macula, a deposit on the posterior layer of the cornea, or an opacity in the lens appears as a black object against the red background, in contradis-

tion to its appearance in its true color under oblique illumination (page 61).

At the same time the mobility of the iris should be tested, and an observation made as to whether the iris reacts promptly and evenly under the influence of the light directed into the pupil at various angles.

(*b*) **Examination of the vitreous** is made by reflecting the light with the concave or, better, the plane ophthalmoscopic mirror, from a distance of 30 cm. into the eye, while this is moved in various directions so as to bring into view opacities which have a lateral situation or which have sunk to the bottom of the vitreous chamber.

Vitreous opacities and detached retina are seen in the erect position if the observer is sufficiently far away, because they are within his range of accommodation. Small vitreous opacities appear dark; larger ones have a grayish appearance. If he approaches closely, he must place behind the mirror a convex lens, in the manner just described, to bring them into focus, and should always use this method.

(*c*) **Location of Opacities in the Transparent Media.**—If, the observer using the ophthalmoscopic mirror in the manner described in the previous paragraph, an opacity is seen to be freely movable, it must be in the vitreous. Should the opacity move only with the movement of the eye, but not spontaneously, it probably is situated in the cornea or in the lens, although it may be present in the vitreous in the form of a fixed opacity. Under these circumstances a differential diagnosis can frequently be made by means of oblique illumination. Should this method prove insufficient, the situation of the opacity may be ascertained by means of its parallactic movement in relation to the border of the pupil. Fuchs states the rule as follows:

The observer looks directly forward into the eye and notes the position of an opacity within the pupillary space. Next, while the patient keeps his eye entirely quiet, the examiner slowly moves from side to side and observes if the opacity retains or does not retain the same position in the pupillary space. If the opacity retains its position unchanged, it lies in

PLATE I.



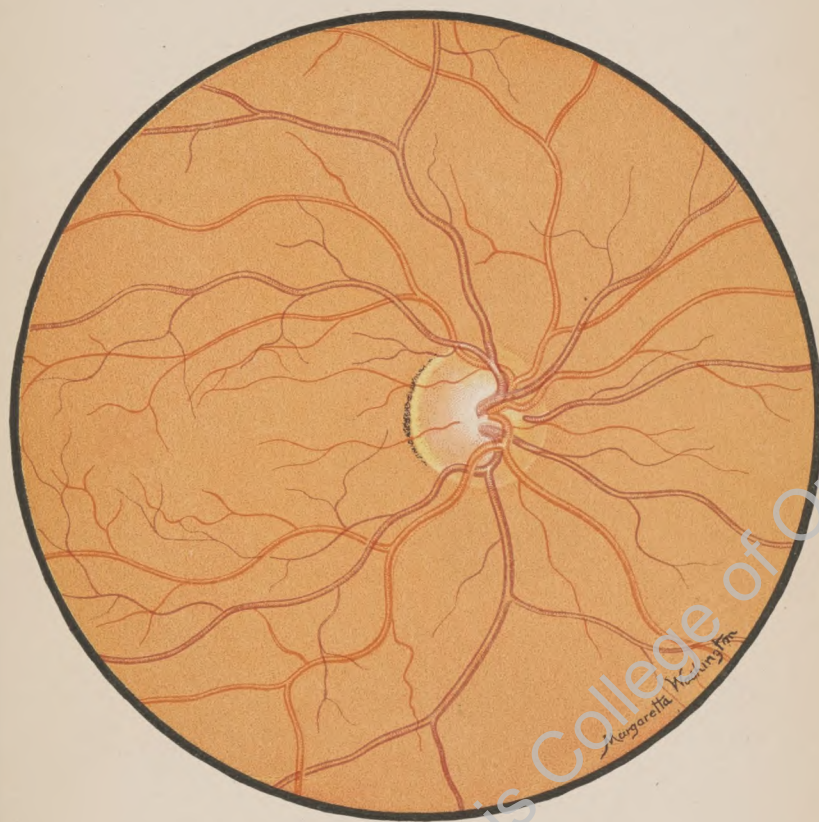

The normal fundus of the right eye examined by the direct method of ophthalmoscopy.

Digitized by Illinois College of Optometry

the pupillary plane upon or immediately under the anterior capsule of the lens. If it does not retain its original position, it is situated in front of or behind this plane—in front of the plane if the opacity moves in a direction opposite to the direction of the movement of the observing eye, and behind the plane if the opacity moves in the same direction as the observing eye. The quicker the change of position takes place, the farther is the opacity removed from the pupillary plane.

Instead of proceeding in this manner, the observer may retain his position unaltered and cause the patient to move his eye in various directions (see page 122).

When an opacity is far back in close relation with the retina, its location may be judged by noting its relation to the movement of the retinal vessels. How far forward it lies in the vitreous may be accurately measured by means of convex lenses (see page 133).

Having ascertained that the media are clear, and having approached sufficiently close, the details of the fundus oculi are brought into view and studied *seriatim*.

If either surgeon or patient is myopic, the necessary concave lens which corrects the error must first be placed in position; while, if hyperopia exists, the fundus is visible without the aid of a glass, provided the hyperopia is not in excess of the power of accommodation.

Failure to see any details, or seeing them as a blurred picture, naturally leads to the supposition that either myopia or hyperopia beyond the power of accommodation is present. Beginners, however, often fail to obtain an image of sharp definition, owing to inability to relax accommodation, and succeed in seeing the details clearly only through a concave glass. The power of relaxing the accommodation comes with practice.

The optic nerve appears as a nearly round or slightly oval disc, situated toward the nasal side, varying in color from a grayish-pink to a more decided red, the tint being most marked upon the nasal half, while the center is occupied by a whiter patch—the “light spot”—marking the position of the entrance and emergence of the retinal vessels. The general tint of the optic disc varies with the age and complexion of the patient

and with the intensity of the color of the surrounding eye-ground.

The papilla is bounded by two rings. The outer one, dark-colored, usually incomplete or existing only as a slight crescent of pigment upon one or the other side, is the "*choroidal ring*," and represents the border of the choroidal coat, where this is pierced by the optic nerve. Within this is a faint white stripe, more distinct in elderly people, the "*scleral ring*," which indicates the rim of the sclerotic coat, or, according to Loring, the connective-tissue elements of the inner sheath of the nerve ("*connective-tissue ring*"). The choroidal ring is often absent.

The central white patch may be noticeable only by contrasting it with the color of its surroundings, or it may be a distinct excavation, occupying the center of the disc, and having sharp borders, one of which often shelves slightly outward. This is the "*physiologic cup*," and is the space left by the radiation of the nerve-fibers toward the retina, having a floor of white color, because it is composed of the interlacing opaque fibrous tissue, or *lamina cribrosa*, which underlies the optic papilla. It is often stippled in appearance, owing to the lack of light reflected by the non-medullated nerve-fibers, which pass through the spaces of the lamina. According to Schoen, the so-called physiologic excavations are due to dragging of the vaginal processes of the optic nerve and lamina cribrosa from overexertion of the accommodation, and hence are found in adult eyes more commonly than in the eyes of children. They are usually, but not always, bilateral, and one may be larger than the other. Schweigger has traced hereditary transmission in some large physiologic excavations, but doubts if they are associated with any particular refractive condition of the eye.

The Blood-vessels.—From the central light-spot the *principal retinal arteries* emerge, and into it the *chief venous trunks* empty. Usually one venous and one arterial stem pass directly upward and downward, and on the edge of the disc, or a short distance from it, each divides into two branches. Sometimes this division has taken place in the axis of the

nerve behind the lamina, and two arteries and two veins appear directly in the central opening of the papilla, or *porus opticus*. The arteries traverse the surface of the eye-ground, dividing dichotomously into numerous branches, and, passing above and below, spread in greater size and number over the temporal half of the retina, sending small branches toward the macula; and in smaller size and less number over the nasal side. Fine branches arising from the central large trunks, or springing directly from the nerve, pass outward and inward, and also undergo numerous divisions.

The veins pass over the eye-ground in the same general direction as the arteries, and in close relation to them, emptying usually by means of two large branches into the center of the disc.

According to the situation of the vessels, they are named, respectively, upper and lower temporal artery and vein, upper and lower nasal artery and vein, and macular and nasal arteries and veins.

The veins are dark red in color, contrasting with the bright, natural, blood-red color of the arteries. They are slightly tortuous, and larger than the arteries in the proportion of 3 to 2. The difference in color between veins and arteries is most marked in the major branches. In the finer twigs, after four or five divisions, the distinction between arteries and veins is often possible only by tracing them to their source.

Each vessel usually presents a double contour, owing to a bright stripe which passes along the center, leaving a red line on either side. This so-called "*light-reflex*" has been ascribed to a condensation by the refractive action of the blood column of the rays of light which have passed through the vessel from in front, and have been reflected back slightly from the posterior wall, but chiefly from the underlying tissues.¹ It is more marked

¹ The cause of the light streak was usually attributed to reflection from the anterior surface of the vessel-wall or the anterior surface of the blood column, until Loring maintained that the *refraction of light* was the chief cause of the phenomenon. A. E. Davis endeavored experimentally to confirm Loring's conclusion. Story rejects Loring's theory, and assumes that the reflex comes from the vessel-walls. Dimmer ascribes the retinal reflex to the axial blood stream in the arteries and in the veins to the surface of the blood stream. Elschnig believes that both in arteries and veins it is the surface of the blood column which causes the reflex.

upon the arteries than upon the veins, and, indeed, is often absent as the latter cross the disc, being visible in a minor degree when they lie at some distance in the retina.

Pulsation—that is, alternate expansion and contraction of the vessels—does not occur in the retinal arteries under normal circumstances. It may be called into existence by pressing lightly with the finger on the globe, and is seen under pathologic conditions—for example, in glaucoma and heart disease.

Pulsatory locomotion—that is, the bulging of the arch of a sharply curved large retinal artery in the region of the papilla with the heart systole—may be seen in normal eyes, as Haab has pointed out.

Spontaneous pulsation in the veins is a frequent phenomenon. Lang and Barrett found it in 73.8 per cent., Veasey in 58.3, and the author in 62.1 per cent. of the cases examined. It may be produced by a slight pressure upon the globe. The spontaneous pulse is due to a communication of the arterial pulsation to the vein, as these vessels lie side by side in the optic nerve, or may be explained by the theory of Donders, that during the systole of the heart (diastole of the retinal arteries), an increased tension in the vitreous is communicated to the walls of the retinal veins, especially the larger ones, at their exit from the eye where the least resistance is offered, obstructing the flow of blood and compressing their lumen. The blood coming from the capillaries overcomes this resistance and the vessels regain their caliber, alternate collapse and distention thus being produced. According to Türk, the venous pulse is due to a continuation of the arterial pulse-wave through the capillaries into the veins.

Physiologic Variations.—The *papilla*, instead of being round or slightly oval, with a vertical long axis, is often distinctly irregular in outline, or has its long axis in a horizontal or oblique direction. Its outer half may be embraced by a crescent of greater or less choroidal-changes, the so-called *conus*. A congenital crescent of white appearance, the *underlying conus*, may sometimes be seen below (see page 585).

The *physiologic cup* varies in size, area, and depth. Normally situated on the temporal side, it may be a deep pit,

funnel shaped, with overhanging margins over which the vessels sharply bend, or very shallow and dish-like, sloping to the temporal side, or deep and sharply marked on its inner side, but shading outward.

The *distribution of the vessels* is subject to numerous variations—so much so that it would be difficult to find it the same in any two eyes. The usual departure from the ordinary type is the one already referred to, in which four major branches (two arteries and two veins) appear at the center of the porus, instead of two large branches which later divide at or near the margin of the disc. Anomalies of the veins upon the disc, in the form of unusual bifurcations, are occasionally seen. Divisions of the vein just before entering the disc; division at the margin; the formation of a vascular circle and final reunion in a single vessel; and anastomosis of the central vein with an aberrant vein, or one which has penetrated the inner side of the disc, have been described (Randall). The veins are normally more tortuous than the arteries. Both sets of vessels present this appearance in marked degree as symptoms in certain pathologic conditions, but also occasionally as an anomaly without such significance (Nettleship). Again, the vessels may stand forward from the disc in a high curve, or twine around each other, as we sometimes see two stems on a vine.

An anomaly of not infrequent occurrence (7 to 10 per cent. of examined eyes) is a *cilioretinal vessel*, usually, according to Elschnig, an artery, which appears at the temporal border of the disc, then arches outward or away from the papilla, enters the retina, and pursues a general course toward the macula. A large cilioretinal vessel may take the place of one of the temporal arteries. According to Elschnig, a cilioretinal vessel may be a primary branch of a ciliary artery which pierces the sclera obliquely, without sending a branch to the choroid, and then enters the intrascleral or intrachoroidal part of the optic nerve, or an offset of a ciliary vessel which primarily enters the choroid, where it divides, and one branch passes on into the retina and produces the anomaly in question. *Optico-*

ciliary vessels do not reach the retina, but disappear at the disc's border.

The Retina.—Inasmuch as the retina is practically transparent, a study of this membrane is hardly possible without a consideration of the underlying choroid and even the sclera.

In certain persons, especially of dark complexion, the retina assumes a grayish tint in the neighborhood of the papilla, most marked upon its nasal half. This faint opacity is slightly streaked, the striations indirectly corresponding to the expansion of the optic nerve-fibers. Eyes long subjected to the strain of uncorrected ametropia furnish an exaggerated picture of this appearance, which, if at all extensive and associated with similar opacities along the lines of the vessels, assumes pathologic importance (see Retinitis).

In the eye-ground of young subjects, particularly along the line of the vessels, numerous wave-like, glistening reflexes may be seen to follow one after another with the slightest movements of the ophthalmoscopic mirror. The effect is similar to the shimmer seen on the surface of certain silks, and has been designated by English writers "*shot-silk retina*." It is unusual to find the phenomenon in individuals over thirty, its occurrence being marked in direct proportion to the youth of the subject.

Macula Lutea.—About two discs' diameter to the outer side of the papilla, and slightly below the horizontal meridian, there is a circular, or slightly oval spot, equal in area to the end of the optic nerve, darker in color than the surrounding fundus, uncrossed by any visible retinal vessel, but toward which the finer twigs of the major branches radiate, fringing its boundary. This region is the *macula lutea*, or *yellow spot*, and is that portion of the eye-ground concerned with the functions of direct vision.

Its center is occupied by the *foveal reflex*, which marks the edge of the *fovea centralis*, and which may appear as a spot of light, a small circle with reddish center, a shifting crescent, or a shining line. This, in turn, is surrounded by a dark area (the dark spot of the macula), sometimes containing a number of brownish-black or light-colored or even glistening granules,

often called *Gunn's dots*, which have no pathologic significance. Finally, the margin of the macula is bounded by a glistening, *whitish ring or halo* (macular reflex).

The method of examination determines whether all these characteristics of the macula lutea can be observed. They are fairly constant, however, with the exception of the halo, and are notable in young children. Ordinarily the macular ring is best seen with the indirect image in young eyes, when it is apt to assume an oval shape; but according to Lindsay Johnson, even with the upright image, if the source of illumination be gradually lowered, a time is arrived at when more light is reflected from the macula than from the general fundus, and at that moment the ring appears. In elderly people the region usually cannot be well recognized except by the absence of vessels and its darker color, but even in them careful focusing will not infrequently reveal the foveal reflex. In albinos it is still more difficult to define this area.

Although no vessels visible to the ophthalmoscope cross the macula, except as an anomaly (Randall, Johnson), the region is abundantly supplied with capillaries, which can be shown by artificial injection, which surround the fovea in a close loop, but do not occupy it. The student may find the region difficult to study because the light falling upon it causes the pupil to contract, the view being further hindered by the corneal reflex. Hence the pupil should be dilated, when the macula may be brought into view by requiring the patient to look directly into the ophthalmoscopic mirror, or may be found by turning the light outward from the lower edge of the disc. The region should always be studied with the utmost care.

The appearances in the macula depend partly upon the disposition of the layers of the retina in this region. At its margin the retina is much increased in thickness by an extra development of the layer of the ganglion cells, while the fovea is produced by the hollowing out of the center of the macular region. The macular reflex, or ring, therefore, may be considered as a reflection arising from the thickened macular circumference, and the foveal reflex as a reflection from the edge of the fovea. The

variations, according to Johnson, are due to the direction and the shape of the sloping sides of the pit, but, according to Dimmer, depend upon the kind of ophthalmoscopic mirror which is employed, the reflex being the inverted image of the center of the mirror. According to Piersol, the color of the macula depends upon the presence of a yellowish pigment within the layers internal to the visual cells, the latter elements remaining colorless; in consequence of this arrangement the fovea, in which the neuro-epithelium alone exists, is devoid of pigment, and, therefore, appears as a light spot within the colored area. The dark-brown spot of the macula is generally believed to depend upon the thinning of the retina at this spot, with a more decided pigmentation in the epithelium. Dimmer, however, thinks that it is also produced by absence of the slight veiling of the retina at this point, which is manifest in the surrounding more compact layers.

The Choroid.—The bright glare which illuminates the pupil when the light is thrown into it from the ophthalmoscopic mirror, and develops into the uniform red color of the fundus, when this is brought into view, arises from the choroid. The rays of light pass through the transparent retina to its pigment epithelium, which in ophthalmoscopic work is accredited to the choroid, and in part are absorbed and in part reflected. The greater the quantity of the pigment, the greater the amount of absorption, so that the color of the eye-ground depends upon the degree of saturation in this epithelium, and varies from an almost slaty color in the dark-skinned races to a dark red in persons of blonde complexion. A light yellowish-red or brownish color is often evident.

In very fair people the imperfect development of pigment-cells of the choroid exposes the larger choroid vessels, which are evident as a meshwork of tortuous red bands with intervening spaces of lighter or darker color, and which are distinguishable from the retinal arteries and veins by their flat appearance and absence of the light streak. The most nearly perfect exposure of the choroidal vessels is seen in albinos. It is not usually possible with the ophthalmoscope to differentiate the arteries and veins of this system, although the latter are of

Determination of Refraction by Ophthalmoscope 131

greater size, and, near the equator of the eye, converge toward the venæ vorticosæ, being separated by larger and longer spaces. In decided brunettes these spaces are more deeply tinted than the vessels which appear "like light streams separated by dark islands" (Nettleship). A fair general idea of what tint may be expected in the fundus may be obtained by observing the color of the patient's hair.

All the details of the eye-ground may be studied with greater ease through a dilated pupil, and, on beginning his studies, the student may with propriety employ a mydriatic, euphthalmin, cocain, or homatropin, not atropin, provided no signs of glaucoma are present. Having acquired knowledge of the normal appearance thus seen, he must now practise with the undilated pupil.

The disc and macula having been studied, the peripheral parts of the eye-ground should be examined by throwing the light inward, upward, and downward, the head of the observer being moved correspondingly to comply with the changed direction of the mirror. Even when the central part of the fundus presents the usual characteristic red tint, the choroidal vessels are frequently exposed in the periphery, presenting the appearance just described, and having no pathologic significance.

Determination of Refraction by the Ophthalmoscope.—The estimation of the refraction of the eye by means of the ophthalmoscope results in either a *qualitative* or a *quantitative* determination.

The former is obtained in the following manner: Hold the ophthalmoscope 30 to 50 cm. from the patient's eye, and, looking through the central aperture of the mirror, unaided by a glass, observe if any vessels come into view. Their appearance means that the eye is either hyperopic or myopic. Now move the head from side to side, and note if the vessels move apparently in the same or in a direction opposite to the movements of the head. If the former, the eye is hyperopic; if the latter, myopic. Inasmuch as the image of the vessels in low degrees of myopia would be formed only at a considerable distance from the observed eye (30 to 120 cm.), and since no

sharp image would be obtained in either emmetropia or low degrees of hyperopia farther away than 30 cm., any considerable degree of ametropia may be excluded by failure to obtain a direct image except at a long range or a very short distance from the patient's eye.

Before attempting a *quantitative* estimation of the refraction by means of the ophthalmoscope, certain fundamental rules must be observed:

1. Both surgeon and patient must have relaxed accommodation.
2. A certain definite spot in the eye-ground upon which to focus should be selected.
3. The observer should approach as close as possible to the eye under observation.
4. In order to ascertain correctly the refraction error, the observer must be emmetropic, or, if not, render his eye emmetropic by using the proper correcting lens, in the form either of spectacles or of an equivalent glass placed behind the sight-hole of the ophthalmoscope.

The emmetropic observer can see the details of the myopic eye-ground only dimly without the aid of a correcting glass, and not at all if the myopia is of high degree. By placing concave glasses behind the sight-hole of the ophthalmoscope, the convergent rays which leave the observed eye are rendered less and less convergent, until that glass is reached which just yields a distinct image—*i. e.*, one which has rendered the convergent rays parallel.

The emmetropic observer can see the details of a hyperopic eye-ground distinctly without the aid of a correcting glass, unless the hyperopia is of very high degree, by an effort of accommodation which renders his crystalline lens more convex, and thus causes the divergent rays which leave a hyperopic eye to become parallel. But, with accommodation relaxed, he sees distinctly the details of the fundus through a convex lens placed behind the ophthalmoscope; this should be substituted for other stronger convex lenses until the strongest one is reached with which a clear image is still possible—*i. e.*, one which has rendered the divergent rays parallel, while the

Determination of Refraction by Ophthalmoscope 133

next highest number creates a blur over the details of the eye-ground.

From what has been said it follows that the strongest convex lens, placed in position in the ophthalmoscope, with which the emmetropic observer can still see the details of the fundus at the point selected measures the degree of hyperopia; the weakest concave lens, the degree of myopia. The hyperopia usually is somewhat greater, and the myopia somewhat less, than the result obtained by ophthalmoscopic examination.

In order to estimate the refraction of the eye examined, the hyperopic observer must subtract from the convex, or add to the concave, lens, which yields him a sharp image of the fundus, the amount of his own error, while the myopic observer must add to the convex, or subtract from the concave, lens, with which he sees by the eye-ground the degree of his own near-sightedness.

In order to calculate the amount of lengthening or shortening of the eye equal to a lens which neutralizes the myopia or hyperopia in any given case, and provided the distance between the surgeon's eye and that of the patient is not more than 2.5 cm., the following table, which is taken from Nettleship, and which he has altered from Knapp, is useful:

Hyperopia of	1 D	represents a shortening of	. . . . .	0.3 mm.
"	2	"	"	" 0.5 "
"	3	"	"	" 1 "
"	5	"	"	" 1.5 "
"	6	"	"	" 2 "
"	9	"	"	" 3 "
"	12	"	"	" 4 "
"	18	"	"	" 6 "
Myopia of	1 D	represents a lengthening of	. . . . .	0.3 "
"	2	"	"	" 0.5 "
"	3	"	"	" 0.9 "
"	5	"	"	" 1.3 "
"	6	"	"	" 1.75 "
"	9	"	"	" 2.6 "
"	12	"	"	" 3.5 "
"	18	"	"	" 5 "

By this table the depth of an excavation in the papilla may be measured. For instance, if the bottom of the pit required

— 5 D for its sharp examination, and the margin of the nerve was seen without any glass, the depth of the excavation would be 1.3 mm.

The presence of *astigmatism* may be ascertained by means of the ophthalmoscope and the upright image, and, in skilled hands, its amount measured with reasonable accuracy.

In all such examinations the instrument must be close to the eye and in an exact perpendicular line, and the following points observed:

(a) The optic disc is an ellipse, its long axis corresponding with the meridian of the greatest refraction, and its short axis with the meridian of least refraction. When the principal meridians are vertical and horizontal, the disc usually is a vertical oval, more rarely a horizontal oval.

When the principal meridians are inclined, they sometimes correspond to the direction of the long and short axes of the ellipse assumed by the nerve-head. As, however, the disc is often oval in non-astigmatic eyes, this evidence is not satisfactory.

(b) All points of the portion of the fundus under examination are not in focus at the same time—*e. g.*, the retinal vessels running in the directions which correspond to the principal meridians.

Thus, when two vessels cross each other at right angles, the vertical branch may be sharply seen, while the horizontal one presents a blurred image, or the upper and lower margins of the disc may be clear, but the lateral borders indistinct. The amount of hyperopia or myopia of the *vertical* meridian is equal to the strongest convex, or weakest concave, glass which makes distinct the vessels running in a *horizontal* direction. The refraction of the *horizontal* meridian is determined by the glass which yields a clear image of the vessels running in a *vertical* direction. As the vessels do not correspond to the layer of the rods and cones, the measurement is an approximation.

Compound astigmatism is determined by finding, in hyperopia, the strongest convex lens which the vessels in each meridian will bear with the preservation of a distinct image,

and subtracting the one from the other, thus finding the difference between the meridians—*i. e.*, the amount of astigmatism.

The measurement of astigmatism in this manner, with any degree of accuracy, requires much practice, a perfect control of the accommodation, and even then must never be employed to the exclusion of other and more trustworthy methods.

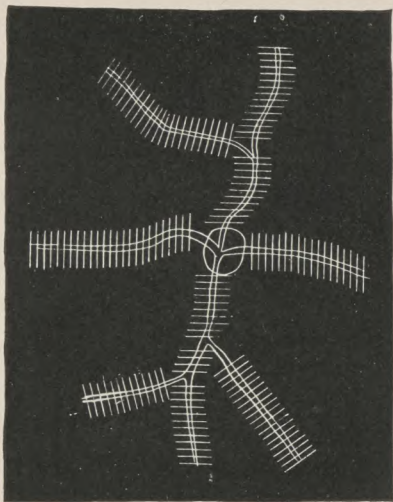

FIG. 51.—Focusing of the vessels by the meridians of an astigmatic eye; the parallel lines on each vessel represent the direction of the meridians through which a distinct image of the vessel is obtained.

2. The Indirect Method (Method of the Inverted Image).—

The patient and surgeon are seated in the same relative positions as have already been described in connection with the direct method, and, if the right eye is to be examined, the ophthalmoscope is held in the right hand at a distance of 30 cm. from the patient, who is instructed to look at the right ear of the examiner. A convex lens of 20 D, held between the surgeon's left thumb and index-finger, while the remaining fingers are rested upon the brow to steady the hand, is placed at about its own focal length in front of the patient's eye, directly in the path of the rays returning from the fundus, which are thus brought to a focus and form an aerial image between the observer and the glass.

If the left eye is to be examined, the ophthalmoscope is held in the left hand, and the patient instructed to look at the surgeon's left ear, while the lens, grasped in the fingers of the right hand in the manner just described, is placed in position.

Much practice is required to gain perfect control of the illumination, and at the same time to keep the ophthalmoscope, lens, and patient's eye in proper relation. This is largely due to the difficulty of securing perfect accord between the relative positions of the two hands. While the beginner endeavors with one hand to place the lens properly before the patient's eye, his attention for the moment is distracted from the other hand, which holds the ophthalmoscope, and this becomes unsteady and permits the light to shift from the pupillary area.

This difficulty having been overcome, facility in using the supplementary lens, or, as it is often called, the object-glass,



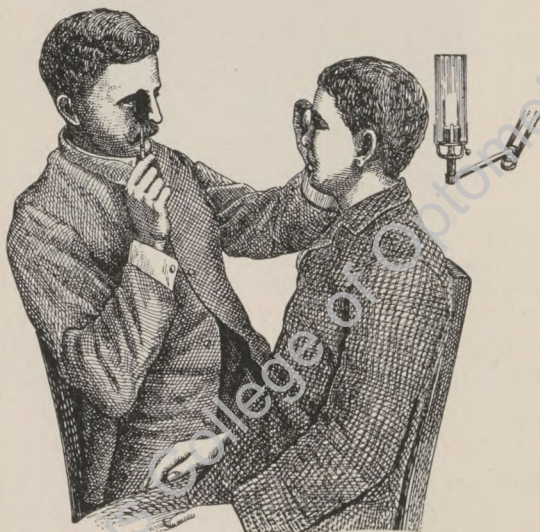

FIG. 52.—Method of an indirect examination with the ophthalmoscope.

must be acquired, especially to avoid the confusing reflexes from its surfaces and the magnified image of the iris. This is best accomplished by holding it in a slightly oblique direction, and at a point a little farther away from the cornea than its own focal length. The glass should now be moved up and

down, back and forth, to obtain alterations in focus and displacements of the image from side to side, and a parallax between points situated at different levels in the eye-ground.

The image which is found at a certain distance in front of the object-glass may not present itself to the observer as a distinct picture, owing to his inability to accommodate for the point of its formation. This accommodative strain may be relieved, and the image magnified by placing behind the ophthalmoscope a convex glass of 5 D, which adapts the emmetropic observer, with relaxed accommodation, for a point 20 cm. distant. If the observer is presbyopic, or has a deficient amplitude of accommodation, this additional lens is absolutely necessary; while if he is hyperopic, the degree of his hyperopia should be added to the glass used as a magnifier. The observer possessing a moderate degree of myopia requires no lens in the ophthalmoscope, because he views the aerial image at his far point, while if his myopia is of high grade, he will need a weak concave glass.

If, then, the examiner, having illuminated the pupil from a distance of 30 to 50 cm., finds the slightly yellowish area in the general red glare, indicating the position of the optic papilla, and places the convex lens (object-glass) in position and the second convex lens (eye-piece) behind the ophthalmoscope and secures an aerial image, he will observe the following characteristics in contrast with the appearances seen by the direct method; always remembering that the picture is inverted, and that what apparently is on the nasal or inner side really belongs to the outer or temporal side; that what apparently is below really is above:

1. The field is larger.

Not merely the object—the optic nerve, for example—comes into view, but also a portion of the surrounding eye-ground, precisely as a more extensive portion of the field of the microscope is obtained through an objective of low power than through one of high power.

2. The individual objects in the field are smaller and more sharply defined, but the finer details are less perfectly revealed, because seen under a lower magnifying power.

The relation between the extent of the fundus visible and the size of the details depends upon the strength of the supplementary convex lens (object-glass). If this is strong, the expanse of the field brought into view will be greater, while the component parts will be smaller (Loring). Hence if it is desired to enlarge the image of the fundus at the expense of its extent seen at one time, instead of a 20 D convex glass, one of 10 D should be employed.

3. *The differentiation between objects of similar appearance—e. g., the vessels—is less perfect.*

Working under these conditions, the student will observe that the optic papilla is smaller, its edges more sharply defined, and the faint veiling of the nasal margins caused by the striation of the surrounding retina less noticeable.

The difference between veins and arteries is not so marked as with the direct method, and it may be well-nigh impossible to distinguish from each other the finer twigs of each system. As a rule, the veins, being larger and darker, present a more distinct image than the arteries, which are slightly blurred in outline. The light streak, so noticeable in the upright image, is frequently wanting.

The macular region, especially if the pupil is not dilated, presents unusual difficulties in its study. If the patient is required to look directly into the ophthalmoscope, this illumination of the macula causes a contraction of the pupil (if the iris is not under the influence of a mydriatic), and brings into existence confusing reflections. It is best brought into view by first finding the papilla and then moving the object-glass horizontally across the line of vision until its inner margin corresponds with the outer border of the pupil. In young subjects a bright reflex encircles an elliptic dark area containing in its center a reddish or, less frequently, a bright point surrounded by a small brilliant ring. These characteristics are sometimes lacking in adults, and may not be present in children. Under these circumstances the macula is distinguishable only by the ill-defined appearances of a darker tint and an absence of vessels (see page 128).

Estimation of Refraction by the Indirect Method.

—A *qualitative* estimation of the refraction may be ascertained with the mirror alone, in the manner already described (page 131). Furthermore, ametropia of high degree may be recognized by varying the distance of the object-lens from the eye. Withdrawal of the lens from the eye causes the image to appear smaller in hyperopia, larger in myopia.

The measurement of the degree or quantity of the refraction by the indirect method may be attempted by ascertaining the exact distance of the image from the object-lens, a screen being placed at that point where the inverted image is most distinct, but the method does not yield results of practical value.

Schmidt-Rimpler has devised a means for measuring the refraction by the indirect method in which the position of the inverted image of the eye-ground—that is, the distance of the image from the auxiliary lens—is ascertained by means of a special apparatus.

The existence of *astigmatism* may be determined with the indirect method by observing the changes which take place in the shape of the optic nerve, as the refractive condition of the eye varies in its different parts. In the direction of least refraction the image of the nerve contracts as the lens is withdrawn; in the direction of greatest refraction the image of the nerve expands; in the absence of astigmatism the round or oval shape of the nerve is not altered, whether the lens is held close to the eye or is removed from it. For practical purposes, however, the methods of determining the refraction of the eye with the aid of the inverted image do not enjoy material advantages, and the accuracy of the results cannot be compared with those obtained by skiascopy, the trial-lenses, and ophthalmometry.

Ophthalmometry.—This term indicates mensuration of the eye, and, as usually employed, is limited in its application to the measurement of the radius of curvature of the cornea (*keratometry*). In order to practise ophthalmometry, instruments for taking the measurement of the radius of curvature of cornea have been devised, and are known as *ophthalmometers*. The ophthalmometer most in use is the one devised by Javal and Schiötz.

Other instruments are those designed by Leroy and Dubois, Reid, and Hardy. In the opinion of the author, the ophthalmometer of Javal and Schiötz or the new model of Hardy is of the greatest service in determining the refraction of the cornea and the direction of its principal meridians. Neither of these instruments should be used to the exclusion of other methods, especially the employment of mydriatics and skiascopy. (For a full description of the method of using the ophthalmometer see Appendix, page 831.)

Optometry is a term which indicates the principles involved in the measurement of the refraction of an eye by its limits of distinct vision. The instrument which thus serves to determine the refraction of the eye is called an *optometer*.

Optometers are based upon a number of principles. For instance, a single convex lens by which the direction of the luminous rays emanating from an object is changed, and consequently the determination of the refraction of the eye rendered possible, constitutes an optometer. Other optometers are based upon the principle of a telescope; still others upon the measurement of circles of diffusion, upon Scheiner's experiment, and upon the chromatic aberration of the eye. It would not be possible, in the limits of this manual, to describe in detail the principles involved or the various forms of apparatus which have been employed. Should the student desire to pursue the subject, he may with advantage consult the chapter devoted to this method found in Landolt's *Refraction and Accommodation of the Eye*.

Of the many instruments constructed in recent times for the purpose of estimating the refraction of the eye, and to which the name "*refractometer*" is usually applied, the best is the one devised by Dr. William Thomson.¹

Skiascopy, or the Shadow-test (Retinoscopy).²—

This is a method of determining the refraction of the eye by observing the direction in which the light appears to move across the pupil, when it is made to move back and forth across the face by rotation of the mirror which reflects it to the eye.

¹ *Transactions of the American Ophthalmological Society*, 1902, vol. ix.

² This section has been prepared and revised by Dr. Edward Jackson.

With the ophthalmoscope, as has already been explained, the observer may look into a myopic eye from close in front of it and see an erect image of the fundus, which he can render clear by the proper concave lens; or, in the same eye, from a greater distance, he can view an inverted image of the fundus, with or without the intervention of a convex lens. The point at which the change from the erect to the inverted image occurs has been called the *point of reversal*. It is the point for which the eye is focused, and is the far point of distinct vision. Skiascopy is simply an accurate method of determining this point of reversal.

To apply the test with the plane mirror the surgeon faces the patient at a distance of about 1 meter or less; and, holding the mirror to his own eye, reflects on the patient's face the light from a lamp placed near the mirror, and covered with an opaque shade having an aperture 5 to 8 mm. in diameter. By rotating the mirror the area of light it throws on the face is made to move up and down, or from side to side, or obliquely. The part of the light that falls on the patient's pupil is condensed on his retina, forming there a small light area which also moves as the mirror is rotated; for the plane mirror this retinal light area always moves in the same direction as, or "with," the light on the face.

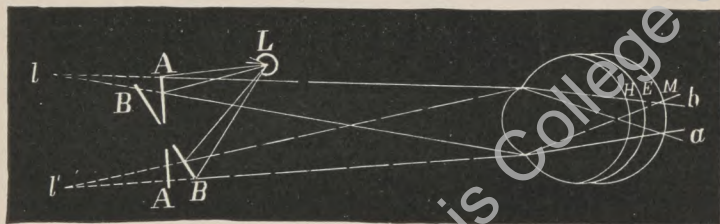

FIG. 53.—Skiascopy with the plane mirror.

In Fig. 53 *L* represents the lamp-flame, screened from the patient; and *A* and *B* two positions of the plane mirror. When the mirror is at *A*, the light that enters the eye will come as though from a flame at *l*, and will be condensed toward *a*, on the lower part of the retina. At this time the light falls on the lower part of the face. But when the mirror is rotated to *B*, the light entering the eye comes from the

direction l' , and is condensed toward b , on the upper part of the retina. At the same time the light on the face moves upward. The positions of the retina in hyperopia, emmetropia, and myopia are shown at H , E , and M . It will be noted that in all these forms of ametropia the movement of the light on the retina is *with* the light on the face. When

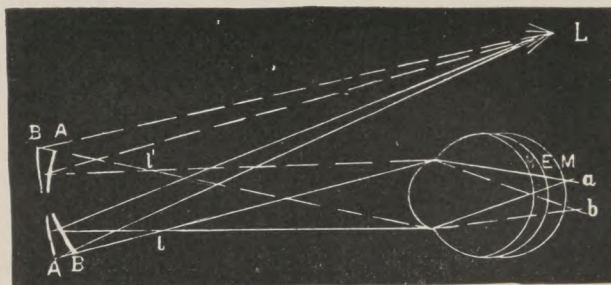

FIG. 54.—Skiascopy with the concave mirror.

skiascopy is practised with a concave mirror, the lamp-flame which serves as a source of light must be placed behind the patient; and the light area on the retina moves in an opposite direction "against" the light on the face, "against" the movement of the mirror.

In Fig. 54 the action of the concave mirror is represented. When the mirror is at A , the light that enters the eye comes from the focus of the mirror at l , conjugate to the position of the lamp-flame, and is condensed toward a , on the upper part of the retina; and when the mirror is at B the light enters from l' , the new position of this conjugate focus, to be condensed toward b , on the lower part of the retina—that is, as the light has moved upward on the face, it has moved downward on the retina, and this is true for either H , E , or M .

The following account assumes the use of the plane mirror, but will apply equally for the concave mirror, if one bears in mind that with the latter the movement in the pupil is always in the opposite direction, and that the lens before the patient's eye must be changed, instead of changing the surgeon's distance from the patient (see page 148).

We have thus seen what is the *real* movement of the light on the retina, as it would appear in the back of an enucleated eye with the sclera and choroid removed, but the surgeon does not see it in that way; he can only watch the *apparent* movement as seen through the pupil. This will be the same as the real movement, with the light on the face [plane mirror] when he sees an erect image, and in the opposite direction when he sees an inverted image.

In Fig. 55 *M* represents a myopic eyeball, from the retina

FIG. 55.—Rays coming from a myopic eyeball.

of which rays come out and are focused at *B*, the *point of reversal*. Anywhere closer to the eye than this, as at *A*, an erect image is seen; the light in the pupil seems to move *with* the light on the face. Anywhere beyond the point of reversal, as at *C*, an inverted image will be seen, and the light in the pupil will appear to move *against* the light on the face (see page 163). Just at the point of reversal *B* it is impossible to see which way the light moves, and the illumination of the pupil is very feeble.

At one or two diopters from the point of reversal the light is comparatively bright. As the examiner goes farther than this from the point of reversal, it becomes more and more feeble. With the same movement of the mirror the apparent movement of the light in the pupil is quicker as the point of reversal is approached. These variations in the degree of illumination and rapidity of movement may aid the expert in choosing the lens to be next placed before the eye, but the thing mainly depended on is the direction of the movement.

Application in Myopia.—If the surgeon, on throwing the light into the eye, finds that its apparent movement in the

pupil is *against* the light on the face, he must be farther from the eye than the point of reversal (*B*, Fig. 55). He should then slowly approach the patient, still rotating the mirror and watching the apparent movement of the light, until he finds this apparent movement is *with* the light on the face, as at *A*. He is now closer to the patient than the point of reversal, and should draw back and observe the greatest distance (*A*) at which this movement with the light on the face can be distinguished; then, drawing farther back, he observes the nearest point to the eye (*C*) at which the inverted movement can be seen, and the point *B*, half-way between *A* and *C*, is to be taken as the point of reversal. These observations should be repeated until the exact position of *B* is established. The distance from *B* to the eye is then measured; it is the focal distance of the glass required to correct the myopia. For instance, if the erect movement is seen as far as 55 cm. from the eye, and the reversed movement as near as 80 cm., the point of reversal will be about 67 cm., and the myopia, therefore, 1.50 D.

If the myopia thus discovered is high, its amount can be most accurately determined by putting on a concave lens that will correct all of it but 1 or 2 D, measuring what is left by skiascopy, and adding this to the strength of the lens used to get the total myopia.

If, on the other hand, the myopia is very low, the point of reversal may be at so great a distance that when near it one cannot see which way the light is moving in the pupil. In this case a weak convex lens must be placed before the eye, the point of reversal found with the lens, and then the strength of the lens deducted from the myopia which this indicates in order to find the myopia of the eye.

Application in Hyperopia.—Here the rays from the retina emerge divergent, as shown by the broken lines in Fig. 56, and there can be no point of reversal anywhere in front of the eye. The surgeon finds the apparent movement of the light in the pupil is *with* the light on the face, and it continues to be so, no matter how far he draws back. It is necessary, then, to place a convex lens *L* before the eye, strong enough to ren-

der the rays convergent, and so to make a point of reversal, a convenient distance in front of the eye. This lens does two things: First, it overcomes the divergence of the rays; this takes part of its power. Second, the remainder of its power makes the rays converge, causing a sort of artificial myopia. The point of reversal (*B*) obtained is the point of reversal for this artificial myopia. It is to be determined as for natural myopia, and the amount of myopia it represents deducted from the total strength of the lens. The remainder will be the power required to overcome the divergence of the rays, or the strength of lens needed to correct the hyperopia.

For example, suppose the movement of the light in the pupil is found at all distances to be *with* the movement of the light on the face, and on placing a 5 D convex lens before the eye it is found to be still *with* the movement of the light on the face when the examiner approaches to a little within 1 meter, but appears reversed if looked at from a distance slightly greater than 1 meter. The point of reversal then is at 1 meter; 1 D of the strength of the lens is making the rays convergent, while the other 4 D have been used to overcome the divergence of the rays as they came from the eye. Therefore the eye must be 4 D hyperopic. For accuracy it is better here, as in the case of natural myopia, to make the final determina-

FIG. 56.—Rays emerging from a hyperopic eye.

tion with a lens that brings the point of reversal $\frac{1}{2}$ to 1 meter from the eye.

Application in Emmetropia.—The application of skiascopy for emmetropia is precisely the same as for hyperopia; but it is found that the artificial myopia caused by the convex lens equals the full strength of the lens, proving that the rays must have emerged from the eye parallel.

Application in Regular Astigmatism.—The principles involved and the methods to be employed are essentially the same as in myopia or hyperopia; but the refraction has to be determined in the two principal meridians, instead of in any meridian indifferently, as it can be where all meridians are alike. To determine the refraction in a certain meridian the light must be made to move back and forth in that particular meridian, by rotating the mirror about an axis at right angles to it.

The direction of either of these principal meridians is revealed by the area of light in the pupil assuming the form of a more or less distinct *band of light*, extending across the pupil in the direction of this meridian, when its point of reversal is approached. This band can be clearly distinguished only when the surgeon's eye is much nearer to the point of reversal for one principal meridian, than to the point of reversal for the other principal meridian. In such a position this band is, for the higher degrees of astigmatism, very noticeable, and fixes with the greatest accuracy the direction of the principal meridian. When the band-like appearance is most noticeable, it is easy to cause its apparent movement from side to side; but it is more difficult to distinguish the movement in the direction of the length of the band. Still, this latter movement is the one that must be especially watched, and its reversal point determined.

When the astigmatism is very low, the appearance of a band may be very indistinct, or not at all perceptible. But in such cases it will be found that when the surgeon has reached the point of reversal for movement of the light in one direction, there is still distinct movement, either direct or inverted, in the direction at right angles to this; and he will thus know he has tested one meridian of an astigmatism, and must in the same way ascertain the point of reversal for the other at right angles to it. When the surgeon is closer to the eye than the point of reversal for either meridian, the movement will be *with the light on the face in all directions*. When he is at the point of reversal for the meridian which has its point the nearer to the eye, there will be *no distinguishable movement in*

the direction of the band here visible, but still a movement with at right angles to it. When he is between the two points of reversal, there will, in the direction of the nearer meridian, be an inverted movement of the light (*movement against*), but in the other meridian a direct movement (*movement with*). When the farther point of reversal is reached, the *direct movement* in its meridian *ceases*, while the movement in the other meridian continues inverted (*against*). When the surgeon has drawn back beyond both points of reversal, the movement is reversed, *against the light on the face in all directions.*

Having determined the amount of myopia, natural or artificial, in both principal meridians, the strength of the cylinder required to correct the astigmatism will, of course, be the difference between the refraction for the two meridians. Having thus ascertained it, it is well to put this cylinder before the eye and to see if it does accurately correct the astigmatism, giving the same point of reversal for all meridians of the cornea; and, for accuracy, the spheric lens which will bring this point of reversal to the distance of $\frac{1}{2}$ to 1 meter should be used with it.

Application in Irregular Astigmatism.—If the pupil is dilated, it will always be found that the refraction of the eye varies in different parts of it, so that points of reversal for different parts of the pupil lie at different distances in front of the eye; and at the point of reversal and near it, both direct and reversed movements of the light are visible at the same time in these different parts of the pupil. Usually there is at the center of the pupil a considerable area that has about the same point of reversal, called the *visual zone*. This is the part through which light will come to be focused on the retina when the eye is in use. For practical purposes it is to the refraction of the visual zone that attention should be paid, the refraction in the other parts of the pupil being of little practical importance. On account of the small size of the visual zone in many eyes it is best to apply skiascopy from a distance of less than 1 meter from the patient's eye.

When the visual zone of the pupil differs materially in refraction from the part of the pupil that surrounds it, the eye

is said to present *aberration*. This is called *positive* when the center of the pupil is more hyperopic or less myopic, and *negative* when the opposite is the case. When the aberration is high, on examining it from near the point of reversal of the margin of the pupil, the movement of the light will be swift at the margin and slow in the center, making it look as if the light in the pupil were wheeling around a fixed point at the center. This appearance is marked in conical cornea. Aberration of moderate degree causes the appearance of a ring of light at the margin of the pupil, which has a very distinct movement when the point of reversal for the center of the pupil has been reached.

The Concave Mirror.—With the concave mirror the movement in the pupil is reversed (see page 142); and one cannot vary much the distance of the mirror from the patient's eye, but must keep a fixed distance (usually somewhat less than 1 meter), and bring the reversal to this point by changing the lenses used before the eye.

The Use of Mydriatics.¹—In addition to the local medicinal value of the mydriatics in the treatment of diseases of the eye—*e. g.*, iritis—these drugs are employed as aids of an accurate determination of ametropia. With the ophthalmometer, without the aid of mydriatics, and with the method of skiascopy, in the absence of prolonged mydriasis, good results are obtained; but it is a safe rule in all cases of suitable age, and in the absence of contraindicating symptoms, to employ an active mydriatic before attempting to select correcting lenses. This remark applies particularly to cases of astigmatism. The mydriatic accomplishes three purposes:

1. It dilates the pupil, and permits a thorough exploration of the interior of the eye, as well as a more perfect examination of the lens and vitreous humor than could be obtained without its aid. The student should not, of course, think it necessary to dilate the pupil of each eye which he subjects to an ophthalmoscopic examination; but glasses should never be adjusted without a thorough knowledge on the part of the

¹ In place of the term "mydriatic" the word "cycloplegic" is sometimes employed if, in addition to the mydriasis, there is paralysis of accommodation.

examiner of all the details of the eye-ground and the transparent media.

2. It paralyzes the action of the ciliary muscle and places the accommodation in abeyance, rendering manifest types of ametropia which otherwise would remain latent.

3. It fulfils the important function of giving, during the time of its action, physiologic rest to the eye that is under its influence, and consequently helps to subdue any retino-choroidal disturbance or other congestive condition that pre-existing eye-strain may have originated. No matter how nearly perfect the correction of an optical error may be, if the coats of the eye are not in a healthy condition, or have not received a tendency to reach such a state, the correcting lenses will not be comfortable.

In practice, various mydriatic (cycloplegic) drugs are employed, the most common being the sulphates of atropin, hyoscyamin, and duboisin, and the hydrobromate of homatropin and scopolamin.

(a) *Atropin*.—Atropin is usually employed in a strength of four grains to the ounce. A drop of such a solution dilates the pupil in about fifteen minutes, and a very few moments later begins to paralyze the accommodation, which sustains a full paralysis in about two hours. The effect of atropin upon the accommodation remains for a week, but if, as is commonly the case, the drug is used for several days at a time, this influence is much prolonged, and full return to the previous power of accommodation is not secured for about twelve or fourteen days.

In using atropin for the purpose of correcting errors of refraction, a solution of the strength given above should be instilled into the eye, one drop at a time, three times for at least a day, preparatory to the determination, and in young subjects possessing hyperopic eyes, with active ciliary muscles, especially if there is associated spasm of accommodation, the drug must be continued for several days, or even longer, before the desired result is reached.

(b) *Hyoscyamin* is usually employed in the strength of two grains to the ounce, in the same manner. It produces wide

dilatation of the pupil and complete ciliary paralysis, the effect of which is from six to seven days in duration. Many surgeons prefer this drug to atropin, and believe that its effects are equally good, while it enjoys the advantage of a much more temporary action upon the function of the ciliary muscle. The salt must be neutral, and the solution filtered through neutral paper (Risley).

(c) *Hyoscin* and *duboisin* in similar strength have similar actions, the latter drug being even more transitory than hyoscyamin in its effect, return to accommodative power occurring in from four to five days. Both of them have the disadvantage of producing marked constitutional disturbances, at times rendering their employment disadvantageous. Hyoscin is chemically and physiologically identical with scopolamin.

(d) *Homatropin* is a drug which produces a transitory effect upon the ciliary muscle, full return of accommodation occurring in about fifty hours after the last instillation.

To use this drug properly it must be employed by cumulative instillations in the strength of eight to sixteen grains to the ounce, one drop of such solution being used every ten or fifteen minutes for an hour and a half preceding the determination, and then waiting forty minutes. At the end of this time the maximum effect of the drug upon the accommodation is secured. In the opinion of some surgeons this drug is an insufficient paralyzer of accommodation, but if caution in regard to the cumulative instillations is observed, and the rule given above carefully followed, entirely satisfactory results may be obtained. Its influence may be neutralized by eserine.

Scopolamin, introduced by Raehlmann, may be employed in the strength of two grains to the ounce. Two instillations of one drop each forty-five minutes apart are sufficient. Mydriasis begins in twelve, and is complete in thirty, minutes; cycloplegia occurs in about forty-five minutes. Full return of accommodation may be expected in from five to six days. Toxic symptoms—staggering, vertigo, and dryness of the throat—may develop. Scopolamin is said to be more valuable than atropin in inflammatory affections of the eye, and not to increase intra-ocular tension (Raehlmann).

It is not safe to use strong mydriatics in elderly persons, and they must never be employed if there is any symptom of glaucoma. It is unnecessary to use them when that age has been reached after which the accommodation is so weakened that hyperopia ceases to be latent; indeed, it is rarely necessary to employ them after the forty-fifth year.

Euphthalmin is an active mydriatic in a 5 to 10 per cent. solution. It produces maximum dilatation of the pupil in about fifteen or twenty minutes, and the pupil returns to its normal size in five to six hours. Its influence on accommodation is so slight that it has no practical value as a cycloplegic. It is an admirable agent for producing brief dilatation of the pupil, and, fortunately, it has no perceptible effect upon the cornea. It may be combined with cocaine, 1 per cent. of each, and its mydriatic efficiency thereby enhanced.

Hydrochlorate of cocaine, in addition to its anesthetic action, is, in 2 to 4 per cent. solution, an excellent mydriatic, but its effect upon the accommodation is so slight that it is valueless for the purpose of preparing an eye for the estimation of any error of refraction.

Other mydriatic drugs which may be mentioned are *ephedrin homatropin*, 1 : 10 (Groenouw); *mydrol*, 10 per cent., *methyl-atropin*, 5 per cent., and *atropin*. The last-named drug is similar to scopolamin in its action.

CHAPTER IV.

NORMAL AND ABNORMAL REFRACTION.

THE cornea, aqueous humor, crystalline lens, and vitreous body are the media by which rays of light passing into the eye are refracted and brought to a focus with the production of an image on the retina. Because the two surfaces of the cornea are practically parallel and the index of refraction of the cornea and the aqueous humor are the same, the *dioptric apparatus* may be reduced to the anterior surface of the cornea and the anterior and posterior surfaces of the crystalline lens. The cornea is the principal lens when the eye is at rest, and it has a higher refractive power than the crystalline lens; but during maximum accommodative effort the refractive power of the crystalline lens approaches that of the cornea. The formation of a distinct retinal image requires that the curvature of the corneal meridians shall be symmetric, that the plane of the lens shall be perpendicular to the visual line, that its sectors shall have a uniform density in corresponding layers, and that the focal length of the dioptric apparatus shall correspond with the length of the visual axis.

Emmetropia.—To the normal eye, which produces a distinct image of distant objects on the retina, without accommodative effort, the term *emmetropic* is applied, and the condition may be defined as follows:

Emmetropia is that refractive condition of the eye in which the visual axis corresponds exactly with the focal length of the dioptric apparatus when at rest; the far point lies at infinity, and the eye, in its condition of minimum refraction, is adapted to focus parallel rays on the retina. The principal focus lies on the retina.

The emmetropic eye has an average length of about 22 mm., although emmetropia is still possible with a longer or shorter axis, if the curvature of the ocular lenses varies in

proportion. Emmetropia, as Edward Jackson tersely puts it, is the ideal state of refraction. Such an eye has a range of vision from infinity to its near point (see table, page 47). Glasses are not required for distant vision, neither are they needed for reading or close work until that age is reached when the accommodative power begins to decline—*i. e.*, about the forty-fifth year. No great departure from emmetropia can long exist without producing more or less disturbance of the function of vision and of the nutrition of the ocular tissues, and without originating the numerous and complex general and reflex symptoms which arise from the “eye-strain.” To restore the eye, the refraction of which is abnormal, to a condition of emmetropia, or at least one approaching it, constitutes a most important part of the practice of ophthalmology. This will be more readily conceded when it is remembered that emmetropia is comparatively rare, occurring in not more than 1.5 to 2 per cent. of properly examined eyes.

Ametropia.—To the eye which fails in the requirements just described the term *ametropia* is applied, and the condition may be defined as follows:

Ametropia is any departure from the normal optical condition—that is, from an exact correspondence between the visual axis and the focal length of the dioptric apparatus when at rest. The principal focus is not a point or does not lie on the retina.

Ametropia is denominated *axial* when the length of the eyeball is increased or diminished, and *curvature* when, the axis remaining unchanged, the curvature of lenses of the eye undergoes variations. Ametropia presents itself under three conditions: (1) *Hypermetropia, hyperopia, far-sightedness, or oversightedness*; (2) *myopia, short-sightedness, or near-sightedness*; (3) *astigmatism*.

It is convenient to distinguish the first two classes of ametropia by the relative position of the principal focus to the retina.

Hyperopia.—*Hyperopia is that form of ametropia in which the retina is situated in front of the principal focus of the eye. The visual axis of the eye is shorter than the focal length of the dioptric apparatus when at rest.*

The far point of the eye is negative, and is represented by the point behind the eye to which rays must converge before entering the eye, in order to be united on the retina. The refractive apparatus of the hyperopic eye, in a condition of minimum refraction, is adapted to bring rays converging to this point to a focus on its retina. Rays passing out of a hyperopic eye have a divergence as if they came from this point.

Causes and Varieties.—The eyeball may be abnormally short, constituting *axial hyperopia*; a deficiency of 1 mm. in the length of the optic axis produces 3 diopters of hyperopia; or its refractive power may be deficient, *curvature-hyperopia*; an increase of 1 mm. in the length of the radius of curvature of the cornea produces a hyperopia of 6 diopters; or the crystalline lens may be absent, *aphakial hyperopia*.

Hyperopia is further divided into: (1) *Manifest*; (2) *latent*; (3) *total*. Manifest hyperopia (H. m.) is represented by the strongest convex lens through which an eye with perfectly intact accommodative power retains distinct distant vision; latent hyperopia (H. l.) is the amount in excess of the manifest which can be developed by the use of a cycloplegic—for example, atropin; total hyperopia (H. t.) is the sum of the manifest and the latent—that is, the entire amount of the hyperopia which is developed after paralysis of accommodation or complete relaxation of the ciliary muscle. Evidently latent hyperopia is the difference between the manifest and the total. Manifest hyperopia is either *facultative* or *absolute*—facultative when it can be overcome by an effort of accommodation, absolute when it cannot be overcome by an effort of accommodation.

Hyperopia is nearly always *congenital*, and is often *hereditary*, especially its high grades. In some senses it may be regarded as due to an imperfect development of the eyeball, which, however, may increase its length with the growth of the rest of the body, and this refractive condition may diminish, pass into emmetropia, or, more rarely, into myopia. An apparent increase of hyperopia due to failure of accommodation caused by advancing years is often seen—that is, latent hyperopia becomes

manifest. A real tendency to slow increase of hyperopia is due to gradual increase of the size of the crystalline lens (Jackson). In early life none of the existing hyperopia is absolute unless it is of high degree; after fifty-five practically all of it becomes absolute.

Symptoms.—Hyperopia renders it difficult to maintain a distinct image of small objects—*e. g.*, printed matter—for prolonged periods of time. If the effort is persisted in, the accommodation becomes exhausted, aching of the eyes and head—in short, the result of *eye-strain*—appears, and finally the work must be discontinued (*accommodative asthenopia*). Sudden failure of accommodation, with consequent blurring of vision, is frequent, and often first appears if the patient has been weakened by illness. Hyperopes often place a book or small objects in a strong light in order to contract the pupil and thus render vision clearer.

Hyperopia frequently gives rise to *spasm of the accommodation*, owing to the persistent contraction of the ciliary muscle necessary to overcome this error of refraction, and then simulates myopia, distant vision becoming indistinct. Under these circumstances concave lenses may improve vision, and, in ignorance of the true state of affairs, are sometimes prescribed, much to the detriment of the patient. A mydriatic will reveal the real condition of the refraction. Spasm is prone to occur in individuals of neurasthenic condition; it bears no relation to the vigor of the accommodation. The reverse is often true—that persons of relatively feeble accommodation have a marked cramp of the ciliary muscle. Spasm of accommodation is not, however, limited to hyperopia.

Convergent strabismus is often the earliest symptom of hyperopia in childhood; it arises in connection with efforts of accommodation. When the hyperopia is too great to be managed by the accommodation, the affected children frequently hold their books close to their eyes, and, by contracting the palpebral fissures, are enabled to see better than with the book at a greater distance, because the object is seen under a larger visual angle, and the narrow slit between the lids cuts off the more divergent rays. These children are often erroneously

supposed to be near-sighted, and concave glasses are given to them, which increase, instead of mitigating, the trouble.

As a result of hyperopia the coats of the eye become inflamed. Conjunctivitis, blepharitis, styes, and congestion of the retina and choroid are very frequent complications. *Persistent headache*, aggravated by using the eyes, various nervous symptoms, reflex in their nature, as well as disturbances in the visual function, are the common results of hyperopia (see also page 180).

Determination of Hyperopia.—Hyperopia always exists : When distant vision is improved by a convex glass ; when the patient can read fine print through a convex glass at a greater distance than its focal length ; when with the ophthalmoscope the interior of the eye, otherwise normal, is seen distinctly with

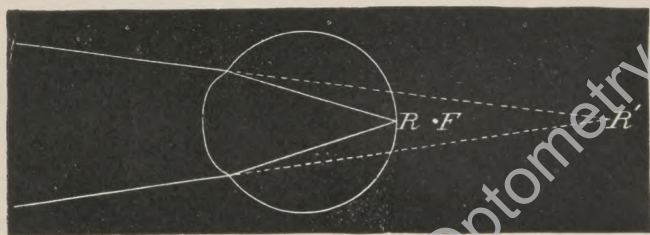

FIG. 57.—Far point of a hyperopic eye. Rays from R on the retina of the hyperopic eye after refraction diverge; these rays, prolonged backward, would unite at the point R' . R' is the far point.

a convex lens ; usually when the near point lies at a greater distance from the eye than is proper for the age ; and when the phenomena described in connection with the shadow-test on page 144 are present. To ascertain the presence of latent hyperopia a mydriatic should be employed. Its use is imperative in the presence of spasm of accommodation. The ciliary muscle is fully developed in hyperopic eyes, especially the circular fibers, which may be overdeveloped.

Correction of Hyperopia.—The principal focus, F , of the hyperopic eye lies behind the retina. Consequently the retina R is situated within the principal focus, and its conjugate focus or far point R' is virtual (Fig. 57). Rays from R seem, after refraction by the eye, to have come from R' ; conversely rays

converging to R' , after refraction by the eye, unite in R on the retina. The rays which come from the retina, R , of such an eye, after emerging from the eye are divergent, and, prolonged backward, would unite in the point R' . The distance of this point from the cornea is the focal length of the glass which corrects the hyperopia. The amount of divergence of the emergent rays is dependent on the degree of the hyperopia—that is, the distance R lies in front of F . The higher the degree of hyperopia is, the farther R lies in front of F , and the nearer the point of divergence R' lies to R ; conversely, the lower the degree of hyperopia is, the nearer the point R lies to F , and the farther back the point R' lies. The distance of R' must be less than infinity; otherwise, the eye would be emmetropic.

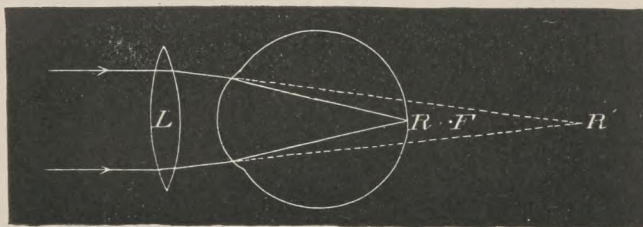

FIG. 58.—Correction of hyperopia by a convex glass. The lens L gives to parallel rays a convergence toward the point R' ; they will consequently be united on the retina R . R' is the virtual conjugate focus of R .

If parallel rays are given a convergence to the point R' by a convex lens placed before the eye, the rays will come to a focus at the point R on the retina, since the path of the rays passing into the eye after refraction by a convex lens (Fig. 58) is exactly the same as that of the rays diverging from the retina and passing outward (Fig. 57), only the direction is reversed. The far point R' of the hyperopic eye is the point to which parallel rays must be given a convergence by a convex lens in order to come to a focus on the retina. The amount of this necessary convergence represents the deficiency between the refraction of the hyperopic and that of the emmetropic eye; the degree of hyperopia is, therefore, in an inverse ratio to the distance of R' .

To correct hyperopia the refraction of the eye must be increased by a convex lens of sufficient strength to bring F on the retina. This glass corrects the hyperopia by shortening the focal length of the dioptric apparatus to correspond exactly with the length of the visual axis. The far point R' is removed to infinity. Parallel rays come to a focus on the retina without any effort of accommodation, and rays emerging from the eye are rendered parallel.

In order to neutralize the hyperopia that convex glass must be selected which gives the greatest visual acuity. As the greatest visual acuity is obtained when the retinal image is sharply formed, and as this occurs when rays are brought to an exact focus on the layer of rods and cones, the maximum visual acuity is the most satisfactory evidence that rays are exactly focused on the retina. If these rays are parallel, the glass which brings them to a focus on the retina corrects the hyperopia. Rays from objects at 6 meters' distance are sufficiently parallel for this purpose.

Correction of Hyperopia with Test-types and Trial-lenses.

—The card of test-letters, in good illumination,—either artificial light or ample daylight,—is hung on a wall, at 4 to 6 meters from the patient. A pair of trial-frames is placed before the patient's eyes and one eye at a time examined, the other being screened by an opaque disc. The patient is supposed to have his accommodation paralyzed by a mydriatic, or to be beyond forty-five years of age. He is required to read the smallest letters which he can see distinctly on the card. The resulting sharpness of vision is noted. A convex glass is now placed before the eye. If this glass improves vision, but does not raise it to normal, stronger lenses are tried until the one is obtained which yields the maximum visual acuity; or, if the stronger glasses do not improve the vision, successively weaker ones are tried until that glass is found which gives the greatest sharpness of sight. This is the lens which corrects the hyperopia. If the acuity of vision is raised to normal by a convex spheric lens, it is not likely that astigmatism is present, but every case should be examined with a view to discover any

astigmatism. If none exists, the convex glass is all that is required to correct the ametropia.

In the absence of a mydriatic and the presence of some accommodative spasm, vision being equal in the two eyes, a more suitable glass may often be obtained by testing both eyes simultaneously, because with parallel axes the accommodation is more likely to undergo relaxation. This effect may be further increased by placing a prism of 2° or 3° (centrads) before one eye, with its base inward. The effect of this is to relax the internal recti muscles, and indirectly the accommodation. It is a good plan to begin by placing before the eyes a lens of stronger refraction than the one required, and gradually weakening it by concave glasses of successively higher numbers until normal vision is reached. The glass required is then the difference between the two.

The proof that the glass selected is the correct one depends upon the ability of the patient to focus parallel rays on the retina. Parallel rays may be obtained by placing an object at the principal focal distance of a convex lens. The principal focal distance of a 4 D lens is 25 cm. Therefore if the glass corrects the hyperopia, the patient should be able to read fine print at 25 cm. distance with + 4 D added to his correction. If he reads at a greater distance than 25 cm., some hyperopia is still uncorrected. If he reads at a shorter distance than 25 cm., the hyperopia is probably overcorrected.

The degree of hyperopia may also be determined by placing a convex lens before an eye the accommodation of which is paralyzed, and by finding the distance at which small type appears most distinct. Suppose the lens selected is 4 D (focal distance = 25 cm.), and that the patient reads best at 33 cm. Now 33 cm. is farther than the principal focus, and the rays therefore are convergent after passing through the lens, since a 3 D lens would render them parallel; $4\text{ D} = 3 + 1$ would give them a convergence of 1 D to the conjugate focus, 1 meter back of the eye; 1 D therefore represents the amount of the hyperopia (see page 158).

Rule.—Subtract from the lens employed the lens whose focal

distance equals the distance at which the patient reads. The difference is the degree of hyperopia.

Correction of Hyperopia with the Ophthalmoscope and Shadow-test.—To correct hyperopia in children before they are old enough to read, the ophthalmoscope and skiascopy are the means upon which reliance is placed, but these methods should also be employed in adults. They are explained on pages 131 and 140.

Ordering of Glasses.—After the degree of the hyperopia has been determined, the very important question presents itself, What glass shall be ordered? While the eye is under the influence of the cycloplegic, distant vision is distinct with the full correction; after the effects of the drug have disappeared, it is often dim with the full correction, and a haze seems to lie over all distant objects, which disappears when the glasses are removed. On the other hand, the headache, asthenopia, and congestive troubles return if the hyperopia remains uncorrected. Spasm of accommodation is the disturbing factor in this problem, and it is so variable in different individuals that no precise rule can be given. Many persons wear a full correction with comfort, and do not need any modification; others will tolerate only a small part of the full correcting glass.

There are two methods of dealing with this difficulty: first, to order full correction while the eye is still under the influence of the mydriatic, and to insist that this shall be worn constantly during the time that the accommodation is returning to its normal state. If distant vision remains dim, after full accommodative power has returned, the glasses may be weakened sufficiently to secure normal acuity of sight for long ranges. The instillation of a weak solution of eserine (gr. $\frac{1}{40}$ –f $\frac{3}{j}$) will sometimes assist in soothing the irritability of the ciliary muscle.

It should be borne in mind, as Jackson insists, that the glass which gives the best correction at 4 or 6 meters is not the correcting glass for the total H, but in reality is an overcorrection of $\frac{1}{4}$ to $\frac{1}{6}$ D. Strictly speaking, rays coming from these distances are not parallel, and the glass which focuses them perfectly on the retina will not perfectly focus parallel rays. Hence,

in ordering a full correction, the glass which gives the best vision at 4 or 6 meters must be weakened by $\frac{1}{4}$ or $\frac{1}{6}$ D. If this fact were more often remembered, less difficulty would be experienced in inducing patients to wear a full correction.

Second, the eyes are first allowed to regain their full power of accommodation before the final glass is prescribed, and this is the plan which should be pursued. If vision is normal with the full strength of the glass, it may be ordered; if not, it should be reduced to that number with which full visual acuity is obtained. This may be only one-half, one-fourth, or even less, of the full amount. It is necessary in these cases to increase the strength of the glass from time to time as symptoms of fatigue manifest themselves. When the glass ordered for distance is only a small part of the full correction, it is very often necessary to order another pair of lenses for reading which embodies nearly or quite the full amount of correction.

A frequent cause of inability to wear a full correction depends upon the development of convergence insufficiency, causing an associated action of accommodation with the muscular effort necessary to bring the visual axes into a parallel condition (see page 694).

Some surgeons, instead of ordering the glass nearest in strength to the full correction, with which the patient still has normal visual acuity, in each case systematically weaken the lens which neutralizes the total hyperopia by a given amount, usually 0.75 D. Donders advised a glass based upon the manifest H, to which one-quarter of the latent H was added. Macnamara recommends, in absolute hyperopia, the use of a convex glass, the strength of which shall be equal to one-half of the sum of the manifest and total hyperopia—*e. g.*, manifest H = 1.5 D; total H = 3.5 D. H. m. + H. t. = 5 D; ordered + 2.5 D. The author, if convergence is ample, usually orders the full correction of H less 0.25 D. If there is exophoria, this plan must be modified, or the defect remedied by prisms or by prismatic exercises. The indistinct vision, caused by full correction of H, due to a disturbance of the relative range of accommodation and convergence, may be overcome by

systematically training the convergence (see page 698). Whether a glass shall be worn constantly or not depends upon the symptoms which the hyperopia has produced and the character of the patient's work. Frequently hyperopes are entirely comfortable if reading-glasses alone are used. Finally, glasses need not be ordered simply because hyperopia exists; but only when it gives rise to the symptoms which have been described. Thus one person may easily manage one or more diopters of H without glasses; another may have all manner of asthenopic and reflex nervous symptoms produced by 1 D of H or even less.

The visual line is often very much displaced to the inner

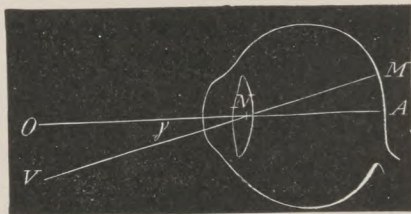

FIG. 59.—Angle gamma in hyperopia. OA , The optic axis; N , the nodal point of lens; VM , the visual line, cuts the cornea at inner side of optic axis; ONV , the angle gamma, in this case is positive; M , the macula.

side of the cornea in hyperopia, causing a very large value of the angle gamma.

Myopia.—*Myopia is that form of ametropia in which the retina is situated behind the principal focus of the eye, and only those rays which diverge from some point nearer than infinity can come to a focus on the retina. This point is the far point of the myopic eye.*

The far point, therefore, is limited by the amount of divergence necessary to bring the focus of the rays on the retina. The higher the degree of myopia is, the closer will the far point lie to the eye. Rays coming from the retina converge to the far point and form there an image (Fig. 60). This image can be seen by the ophthalmoscope. The far point and the retina are conjugate foci (see page 143).

Cause and Varieties.—Myopia may be produced by in-

creased refraction of the cornea or crystalline lens, *curvature-myopia*, or by too great a length of the optic axis, *axial myopia*. In the great majority of cases myopia is due to elongation of the optic axis, often the result of pathologic changes in the coats of the eye.

Myopia may also be occasioned by changes in the shape of the cornea as a result of disease—for example, conical cornea. *Corneal opacities* are a frequent cause of myopia. According to Frenkel, bilateral opacities usually produce bilateral myopia, while unilateral opacities more frequently give rise to unilateral myopia, which may affect either eye, according as the one or other eye is most used for near vision. The myopia thus caused appears to be an axial and not a curvature-myopia. Myopia, unlike hyperopia, is rarely congenital. It usually makes its appearance from the eighth to the tenth year, and tends to be progressive, especially during the early school years. Sometimes it is the continuation of a process started in hyperopic eyes, especially in those with astigmatism, and the gradual transition from hyperopia to myopia is not infre-

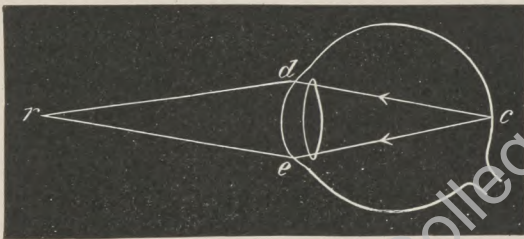

FIG. 60.—Far point of a myopic eye. Rays diverging from the retina c will, after refraction, converge to r ; conversely, rays diverging from r will, after refraction, converge to c ; r is the far point; r and c are also conjugate foci.

quently seen among patients who return for examination. According to Risley, there may be an arrest of the increase of myopia as the result of treatment and the optical correction of ametropia.

Myopia is more prevalent in some countries than in others, and is especially frequent in Germany, in the higher classes of the schools, reaching, according to Cohn, 60 per cent. Myopia is said to be more common among Jews than among

Christians of the same social class (Sydney Stephenson). Although the largest number of myopes is found among the upper classes,—that is, among those upon whom the demands of modern civilization fall most heavily, and among artisans whose work demands close inspection,—high grades of this refractive defect may also be found among those who do not use their eyes for close work, and occasionally among children who have not yet been subjected to the influence of school life.

Myopia is frequently hereditary, and may occur in several members of one family.

An acute posterior scleroticchoroiditis may occasion myopia in any eye. Alteration of the refractive power of the lens as the result of beginning cataract may cause myopia, the so-called *second sight* (see page 496), and, according to Hirschberg, the late development of myopia—that is, after the fortieth year, unassociated with cataract formation—is not an uncommon sign of diabetes. The author has seen several such cases.

In normal eyes the sclera does not yield to the intra-ocular pressure, but if from any cause its resisting power is reduced, distention takes place and the anteroposterior axis of the eyeball is elongated. Among the causes which have been invoked to explain the elongation of this axis of the eye—*i. e.*, the production of myopia—are the following: The incentive given by the shape and size of the orbit to greater development of the eyeball; the compression of the eyeball by the external muscles, causing distention of its coats backward on account of the excessive convergence rendered necessary by the close range at which myopes are obliged to work;¹ the strain of accommodation; racial peculiarities; inflammatory

¹ Compression of the eyeball under these circumstances may be caused by the external rectus. According to Stilling, however, the superior oblique is the principal compressing muscle in myopia, the low position of the trochlea increasing the amount of force which this muscle exercises on the globe. This position occurs because there is, according to this author, a diminished vertical diameter of the orbits in myopes, and therefore he believes he can detect those children who will become myopic. Schmidt-Rimpler, however, rejects Stilling's conclusions and states that the vertical diameter of the orbit is higher in myopia than in

changes within the eye—for example, scleroticchoroiditis, induced by habits of life which promote fulness of the veins of the head and neck and hinder the egress of the blood from the eye or are set up by eye-strain itself induced by excessive study, bad ocular hygiene, imperfect illumination, etc.; and an inherited tendency, the commencement and increase of the myopia being caused by general and local vascular congestion, which are the result of constitutional disturbance—for example, cardiovascular disease (Batten).

Although prolonged use of the eyes at near work necessitating excessive convergence explains the acquisition of myopia in many cases, only a portion of those subjected to such a strain become myopic. Therefore in this number, as Fuchs remarks, special additional factors must be present: predisposition, too great approximation of the work, and improper ocular and general hygiene, exophoria, and spasm of accommodation.

Among other causes of less significance may be mentioned an unusually great distance between the pupils, rendering convergence more difficult, a divergent squint, and a large size of the angle gamma (in this case negative), demanding more strain on the part of the eye muscles in the efforts of convergence. After myopia is once produced the eyeball, by its oval shape and greater size, may act as a cause of the further development of this refractive defect by reason of the increased muscular effort which is required to rotate such a globe inward during convergence, and the compressing effect of the external recti muscles on the increased posterior segment of the eyeball.

At first probably all cases of myopia are *progressive*, but many are checked because the eyes are removed from the strain of close work or are placed under better hygienic surroundings. Other cases may progress until the increased effort of convergence demanded by the increased myopia becomes too difficult to sustain, one eye deviates outward and hyperopia. Recently, Stilling has again advanced his theory that myopia is due to pressure of the tendon of the superior oblique muscle upon the eyeball; but Hamberger's measurements do not confirm his contentions, especially in so far as the height of the orbit is concerned.

there is produced a *divergent strabismus*. Then further increase of myopia may stop, or the inflammatory changes already set up within the eye may continue, the distention of the ocular coats increases, and the most serious organic lesions arise; in other words, there is *malignant* or *pernicious myopia*.

Symptoms.—The symptoms of myopia naturally range themselves under the two classes, subjective and objective.

The *subjective symptoms* are those which arise because the range of vision is limited by a radius of a few centimeters. Distant objects are not clearly perceived by the myopic patient, because as soon as an object passes beyond his far point it becomes indistinct. According to Seggel, the *light-sense* diminishes with an increase of myopia. Percival Hay finds that if refractive errors are low, they do not affect the light-sense, but if they are high they tend to increase the light difference.

Many myopes have an inclination to avoid outdoor sports on account of their poor vision, and exhibit a greater fondness for occupations which come within their range—*e. g.*, reading, drawing, etc.—than for others which require good distant vision. The prolonged congestion of the eyes which such habits entail tends to increase the myopia. Headache and reflex phenomena are unusual accompaniments of myopia unless complicated with *astigmatism*, which is an important factor in the further increase of the refraction. Myopia, however, frequently causes aching of the eyeballs, very imperfect ocular endurance, congestion of the conjunctiva—indeed, many of the symptoms which are strictly asthenopic, especially when the choroid is undergoing the changes which are determining the increase in the refractive power. That the full enjoyment of outdoor sports is not at all incompatible with the existence of myopia properly corrected is well known, and it is an interesting fact, pointed out by Goldberg, that many excellent marksmen are myopic.

The *objective symptoms* of high myopia may embrace: (1) A notably prominent and elongated eyeball, with a large and somewhat sluggish pupil; (2) a rather stupid expression of the countenance from inability to note the expression in the

face of others; (3) a peculiar manner of reading—the book is held stationary and the face is moved from side to side, following each line; (4) certain characteristic ophthalmoscopic appearances. With the direct method the optic disc appears enlarged; at its outer side there often is a crescentic area of whitish hue, depending upon alterations in the choroid, known as a *conus* or *myopic crescent*. This area may begin next to the disc with a space of complete atrophy, succeeded by a rim of partial atrophy and pigment disturbance, which in its turns merges into a patch of choroidal congestion. Sometimes the entire disc is surrounded by areas of choroidal disturbance, and the general choroid may exhibit many alterations depending on congestion, edema, rarefaction, atrophy, and pigment accumulation (see also page 168 and Fig. 62). Weiss and B. Alex. Randall have described a curvilinear reflex, generally at

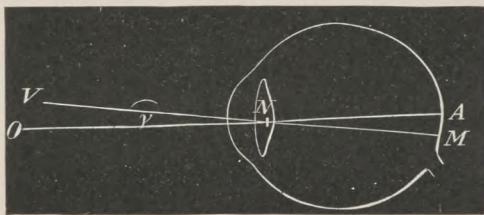

FIG. 61.—Angle gamma in myopia which is negative.

the nasal side of the disc, as a prodromal sign of myopia. (5) Divergent squint. The squinting eye is often amblyopic. Binocular vision does not exist in such a case; the good eye, freed from the necessity of convergence, reads at the far point without any effort, and glasses for reading are sometimes unsatisfactory because the print appears smaller on account of its removal to a distance greater than the far point of the eye.

The visual axis in myopia sometimes passes through the cornea at the outer side of the optic axis; the *angle gamma* is then *negative*, and the eye in looking at a distant object turns inward in order to bring the visual line to fix on it, giving rise to an apparent convergent squint (Fig. 61). This renders necessary a greater degree of convergence.

Myopic eyes are popularly considered as strong eyes,

because they see fine print at close ranges. This is true only in those cases in which the tunics of the eye have suffered no injury—where, for example, the myopia is of moderate degree and not due to disease.

Myopia does not usually decrease with age, but, on the contrary, tends to increase up to adult life or later.

Very high (10 D and higher) degrees of myopia (*malignant* or *pernicious myopia*) are often marked by ravages in the structure of the choroid and retina. The pigment-cells wander off in some places and accumulate in others, producing marked contrasts in the appearance of the eye-ground. Large areas of atrophy, glistening white in color, alternate with black blotches, and at times hemorrhages occur. The macular region is especially prone to degenerative, atrophic, and hemorrhagic changes. The disc is often surrounded by an atrophic area, the *posterior staphyloma*, which represents an area of thinned and distended sclera.

Posterior staphyloma should not be confused with the conus or myopic crescent, and, according to Schnabel, who accepts von Jaeger's view, it should be regarded as an anomaly in the form of the eye—that is, a malformation and not the result of disease. He believes that there is a connection between retinochoroiditis and posterior staphyloma, but that "the primarily emmetropic or hyperopic eye will not become affected with retinochoroiditis of the macula in consequence of acquired myopia; only eyes with posterior staphyloma resulting from congenital malformation have, in addition to excessive myopia, an especial predisposition to that grave disorder."¹ The vitreous humor is semifluid, and floating opacities are often visible, sometimes being so large as to obscure vision. Owing to the intimate relation between retinal nutrition and the pigmented epithelium of the retina, the loss of the latter is followed by diminution in the visual acuity. In high grades of myopia—15 to 20 D, and sometimes still higher—the condition of the eye is desperate, and the morbid processes may culminate in detachment of the retina and complete blindness (see also

¹ "Relationship of Staphyloma Posticum to Myopia," I. Schnabel, *System of Diseases of the Eye*, edited by Norris and Oliver, vol. iii.

page 167). Occasionally, in the macular region of myopic eyes may be seen an intensely black area, about the size of the nerve-head, with a slightly grayish center, and surrounded by a lighter ring. It stands out well-defined. This is the so-called "*black spot of the macula in myopia*." It is interpreted in the visual field by a scotoma. The prognosis is unfavorable and the disease may be progressive.

Not only is corneal astigmatism a potent factor in the in-

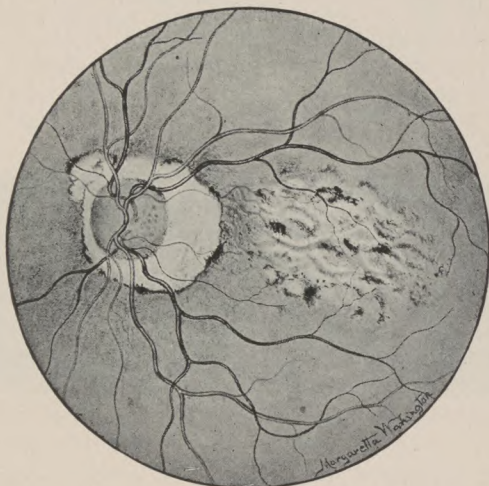

FIG. 62.—Eye-ground in progressive myopia. Large posterior staphyloma surrounding the nerve-head. Macular region occupied by an area of semi-atrophic retinochoroiditis.

crease of myopia, but, according to Senn, it bears an important relation to central choroiditis and destructive change in the fundus.

The ciliary body is feebly developed in myopia of considerable degree, as a result of which accommodation is often much diminished, and the anterior chamber is deep. For this reason the tendency to glaucoma in myopic eyes is said to be lessened.

Determination and Correction of Myopia.—Myopia may be determined: (1) By the position of the *punctum proximum* of accommodation, which is closer to the eye than is normal for

the age; (2) by the position of the farthest point of distinct vision obtained by test-types; (3) by the ophthalmoscope and retinoscope (page 143); (4) by the concave glass which gives distinct vision at a distance of 4 to 6 meters.

Only those rays which diverge from a distance not greater than the far point can be focused on the retina of the myopic eye. In order that it shall see at any greater distance than this the rays must be given a divergence as great as if they came from this point (Fig. 63). If the greatest distance at which a myopic eye can see fine print is 14 cm., in order to see at a still greater distance the eye would require a concave glass which would give rays a divergence as if they came from this point. By dividing 100 by 14 we obtain the number of diopters (7) necessary to produce this divergence. As the far

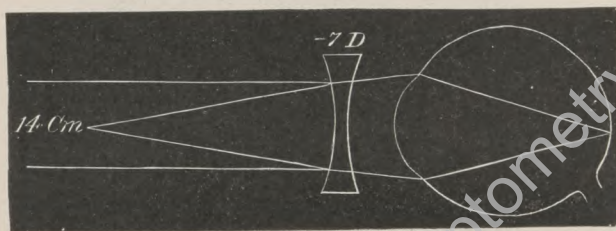

FIG. 63.—Manner in which concave lens causes rays to diverge from the far point of a myopic eye.

point is measured from the cornea, the glass must be placed close to the cornea; if the glass is removed 1 cm. from the cornea, it is plain that its focal point will also be 1 cm. farther away; therefore it is necessary to employ a glass of shorter focus.

Example.—Suppose it is desired to cause the rays to diverge from a point 14 cm. in front of the cornea, and the glass is to be placed at 1.5 cm. in front of the cornea; it is evident, under these circumstances, that the glass would require to have a focus of $14 - 1.50 = 12.5$ cm., or

$$\frac{100}{12.5} = 8 \text{ diopters.}$$

The usual position for a glass is about 13 mm. in front of the cornea.

In low degrees of myopia this does not affect appreciably the strength of the glass, but in the higher degrees it makes

a serious difference. The concave glass is therefore somewhat stronger than the actual myopia, especially in the higher grades.

The degree of myopia may be determined approximately by this method more rapidly than by beginning the trial at 6 meters with glasses (in this instance, concave) in the manner already described in connection with hyperopia (page 158). One example will suffice:

A patient reads fine print distinctly at 8 cm. from the cornea, but not at a greater distance, the eye being under the influence of a cycloplegic; this is its far point. In order that the patient may see at an infinite distance, parallel rays must be given a divergence as if they came from 8 cm. in front of the cornea. As the glass will be placed 13 mm. in front of the cornea, its focal length must be 8 cm. - 1.3 cm. = 6.7 cm., or 67 mm. $\frac{1000}{67}$ mm. equals 15 D, as the number of the concave lens required to permit distant vision. A lens of this number should be placed in the trial-frame, and the vision determined through it by means of test-types at the usual distance. Perhaps a weaker or a stronger lens may give better vision, and hence several numbers should be tried in succession, until that glass is selected with which the greatest acuity of vision is attained, and which then represents the correcting lens.

A patient often will select a glass of higher number than the one really required, because the letters have a blacker and sharper appearance when seen through concave lenses; but unless the stronger glass at the same time secures for the patient an increased acuity of vision it should be rejected, and the weaker lens adopted. If several lenses give equally good vision, the weakest one should be chosen.

The method of determining the correcting lens in myopia by means of ophthalmoscopy and skiascopy is elsewhere described (see pages 131 and 140).

Treatment of Myopia.—This should include *prophylactic measures* and the selection of suitable concave glasses. From the eighth to the eighteenth year—that is, during school life—myopia specially tends to appear and to progress; hence prophylactic means are urgently required during this period. No child should be permitted to begin school duties until the exact state of the refraction has been determined, and if vision

is deficient and eye-strain likely to develop, suitable lenses should be prescribed. Strict attention should be paid to the following conditions: A correct position of the head and body during study, secured by means of a suitable desk, the surface of which is so tilted that the page of the book lying on it is parallel to the scholar's face, and by a chair or stool of proper height both in relation to the desk and the floor; the employment of books with sufficiently large and distinctly printed type; good illumination coming from behind the scholar and preferably over the left shoulder; proper ventilation; restriction of the hours of study within reasonable limits, and plenty of outdoor exercise. These precautions apply with equal force to hours of study at home.

As Priestley Smith has well said, it is necessary "to suspect every myopia, and especially every youthful myopia, of a tendency to increase, until time has proved it to be stationary; to be doubly suspicious in the presence of congestion or atrophy of the eye-ground; and to reëxamine at intervals of six months, twelve months, or longer, according to the nature of the case." These examinations should be made with the help of mydriasis—if possible, with atropin. It is particularly important frequently to investigate the eyes of the children of myopic parents.

If a tendency to divergence exists in early life, it is sometimes proper to remove this by tenotomy of the external rectus as a preventive measure against the development of myopia.

Since Fukala's recommendation removal of the crystalline lens (discission, followed by extraction, or *phakolysis*) has been practised by a number of operators for the relief of high myopia (15 D or more). Improvement in vision and increase in the distance at which eyes can be used in near work are the results of successful operations, which, according to von Hippel, may not reach their best standard until a year after the operation—checking of the increase of the myopia.

The chief dangers of the operation are: Intra-ocular hemorrhage, detachment of the retina, secondary glaucoma from swelling of the lens, iritis, and infection of the corneal wound. The chief contraindications are: Extensive degeneration of

the choroid, retina, or vitreous, diminished intra-ocular tension, a tendency to intra-ocular hemorrhage, previous loss of one eye from any cause, and advanced age. As C. S. Bull puts them, the chief indications for the operation are: If the best possible correction with glasses does not give the patient sufficient vision for his needs or social position, and if there is a true progressive myopia which is already above 12 D. (For methods of operating see pages 792, 794). The author's experience with the operation has been very limited, but it has been favorable. He believes, however, that in the majority of cases correcting lenses, even in very high grades of myopia, can be made to serve a more useful purpose than operative interference, and has but rarely found it necessary to advise the operation. To compute the probable correcting glass after loss of the crystalline lens, according to Landolt, one should divide by 2 the number of diopters of the correcting glass of the complete eye, and when concave, subtract it from 11 D, and when convex, add it to 11 D.

Ordering of Glasses.—After the estimation of the degree of myopia, astigmatism having been excluded, or, if present, corrected, the strength of the glass suitable for constant use, reading, or other special work must be determined. This is decided by the visual acuity, the range of accommodation, the degree of the myopia, and the condition of the external ocular muscles.

Young people (under twenty) with good vision and a moderate degree of myopia (6 D and under) should wear the full correction constantly if the accommodation is ample and no signs of fatigue are evident.

Indeed, full correction is the object to be attained for young persons with normal visual acuity and binocular near vision, no matter how high their myopia (Jackson), provided the lens selected shall not be an overcorrection when brought close to the eye. The author is convinced from personal experience that full correction, other things being equal, yields the best results in the management of myopia, and especially in the prevention of its increase, and this conviction is strengthened by the abundant statistical information on this subject which

has been collected and analyzed by observers here and abroad. Naturally, there are exceptions to the rule, and each case requires thoughtful study.

When visual acuity is imperfect or binocular vision lost, it is usually better to order a partial correction for near work, and if the patient has attained those years when accommodation naturally fails, he must be provided with lenses for close ranges, or, if his myopia is of suitable degree, read without glasses. When wearing a partial correction the patient is tempted to improve distant vision by looking obliquely through the glass. But this gives it a cylindric effect, varying with the direction of the visual axis, and is always injurious.

In high grades of myopia associated with lowered vision it is often necessary to diminish the full correction from 1 to 3 D. It is evident that the greater the visual acuity, the farther away the same size of type can be seen; hence, the demand on accommodation is less as the visual acuity is greater.

When strong concave lenses are first worn, a lack of accommodation often appears, which is restored by a few months' use of the glasses. For the relief of this deficiency it is advisable to give a partial correction for near work until ample power of accommodation is gained, when the full correction may be used for all purposes.

As age advances an additional glass should be ordered for reading which will give the patient a far point of from 30 to 60 cm. In order to obtain this, the full correction must be diminished from 1.50 to 3 D.

The *position* of the lens used to correct high grades of myopia is of great importance. The nearer the lens is placed to the cornea, the stronger it becomes; conversely, the farther it is removed from the cornea, the weaker it is. The strong concave lenses necessary to correct high degrees of myopia in this way may sometimes be utilized by the patient to gain artificial accommodation. By bringing them close to the eye vision is adapted for distance; by pushing them from the eye, divergence is lessened and the eye is adapted for a closer point.

The visual acuity in high myopia is usually reduced, and in

those cases accompanied by changes in the retina and choroid this reduction assumes a considerable grade. Sometimes very slight improvement in distant vision is secured by concave glasses, and near vision may not be at all benefited. Under these circumstances patients see better by using one eye alone and bringing the print or other work close to the eye, because the enlarged retinal image compensates for the diminished visual acuity. These cases, however, are seldom encountered, and a concave lens, properly selected, almost always improves both near and distant vision.

Concave glasses diminish the size of the retinal image, especially when the glass is removed farther from the eye. The retinal image is larger in myopia than in emmetropia, but if the correcting lens is exactly 13 mm. in front of the cornea, the image is of the same size as in emmetropia.

Concave lenses act as prisms when the visual line passes through any portion except the optical center. The optical centers should always be separated by a space equal to, and never less than, the interpupillary distance, except in those cases of weakness of the internal rectus muscles where it is advisable to increase the distance between the centers. This produces the effect of a prism with its base inward—that is, it lessens the amount of convergence which otherwise would be required. The deviation may be calculated from the focal distance of the lens and the amount of decentering. The distance the optical center is displaced, divided by the focus, equals the tangent of the angle of deviation. Myopes with decided esophoria often read more comfortably without than with glasses.

The painful glare of light sometimes caused by wearing concave glasses may be modified by tinting them.

The reading-glasses for myopes are described under Presbyopia.

Astigmatism (Astignia).—In the preceding forms of ametropia, H. and M., the cornea has been considered as an ellipsoid of revolution, so that planes passing through it in various directions, vertical, horizontal, and oblique, produce sections having an equal curvature. Equal refraction, conse-

quently, takes place in these different planes. Variations in the curvature of the different meridians produce differences in their refractive power; in some of these meridians the eye must, therefore, be ametropic. Three conditions may arise:

1. The eye may be emmetropic in one meridian and ametropic (either H. or M.) in the others.
2. The eye may be ametropic (H. or M.) in all meridians, but in different degrees.
3. The eye may be ametropic in all meridians, but in some H. and in others M. (H. and M.).

It is convenient to designate the different parts of the eye by imaginary lines, similar to those employed in geography.

The *axis* of the eye is a line drawn from the center of the cornea through the center of the ball. Passing through the center of the lens and the center of rotation, it penetrates the sclerotic between the optic nerve entrance and the macula. The anterior and posterior extremities of this line are the *poles* of the eye.

A great circle extending round the ball perpendicularly to the axis, and at an equal distance from the two poles is called the *equator* of the eye; other great circles passing through the poles are called *meridians*.

The lens is described in a similar way by its axis, anterior and posterior poles, and equator.

When the meridians of the cornea have an equal curvature, the rays of light gather in one common focus. Frequently the cornea has meridians of unequal curvature producing greater refraction in some meridians and less in others. The rays passing through the meridians of highest refraction reach their focus soonest, while those passing through the less refracting meridians come to a focus farther back.

Definition.—*Astigmatism is an ametropia of curvature, and the term is applied to that refractive condition of the eye in which a luminous point—for example, a star—forms an image on the retina, the shape of which image is a line, an oval, or a circle, according to the situation of the retina, but never a point.*

Seat of Astigmatism.—Usually the cornea is the seat of astigmatism, but astigmatism may also be produced by an

oblique position of the lens, or by the visual line passing eccentrically through the cornea.

When the meridians of the cornea progress evenly in their refraction from the lowest to the highest, the astigmatism is termed *regular*. When the curvature in different parts of the same meridian varies,—and the meridians vary irregularly in their curvature as the result of cicatrices from ulcers or distention of the cornea from inflammation,—the astigmatism is called *irregular*.

Almost all eyes possess more or less *irregular astigmatism*. Usually it is only slight, and gives no serious inconvenience for ordinary vision, but all points of light, such as stars, distant street-lamps, etc., shoot out rays and twinkle as the result of the irregular astigmatism of the eye. The seat of this irregular astigmatism is in the crystalline lens. In the lenses of young people the union of the sectors is visible by three faint lines—the *lens star*; in the adult secondary rays are also visible. Slight differences in the density of the several sectors are sufficient to produce a distorted image of a luminous point.

Principal Meridians.—In regular astigmatism the cornea has one meridian with the shortest radius of curvature producing the highest refraction, and another meridian, at right angles to this, with the longest radius of curvature and the least refraction. These are called the *principal meridians*, and may be situated in any part of the cornea, but there is a disposition of the greatest refracting meridian to lie in or near a vertical direction, and of the least refracting meridian to lie in a horizontal direction.

When the meridian of greatest refraction is vertical or nearly so, the astigmatism is described as "*with the rule*"; when the meridian of greatest refraction is horizontal or nearly so, the astigmatism is spoken of as "*contrary to the rule*"; when the direction of the principal meridians approaches 45° and 135° , the astigmatism is often designated "*oblique*."

To simplify the phenomena of astigmatism the principal meridians will be considered as running vertically and horizontally with the greatest refraction in the vertical, and the least refraction in the horizontal, meridian.

Form of the Image of a Point Focused by an Astigmatic Eye.—The rays passing into an astigmatic eye, thus considered, are most sharply refracted by the vertical meridian. The bundle of rays, instead of having a round section, forms a horizontal oval, which becomes smaller as the rays travel farther backward; but the vertical diameter of the oval lessens most rapidly until, when the focus of the vertical meridian is reached, the figure becomes a horizontal line, because all the rays are brought to one level and remain diffused only in the horizontal direction.

Farther back the rays, after passing this focus and crossing, diverge again vertically, and the figure becomes once more a horizontal oval; but shorter because the horizontal diffusion is diminished.

Still farther the figure assumes the form of a circle; the diffusion of the horizontal rays has become less, and that of the vertical rays more. The figure becomes next a vertical oval, then a vertical line as the focus of the horizontal meridian is reached. Finally, the section is again a vertical oval,

FIG. 64.—Retinal images of a point in the different forms of astigmatism. *A*, compound hyperopic astigmatism. *B*, simple hyperopic astigmatism. *C D E*, mixed astigmatism. *F*, simple myopic astigmatism. *G*, compound myopic astigmatism.

the horizontal rays, having passed their focus, cross and begin to diverge (Fig. 64).

It is evident from this that no matter what position the retina may occupy, no distinct image can be formed upon it, but there must always be overlapping of the images of the different points of an object, causing a blur or a wrong impression of its outline.

Symptoms.—In this manner the acuteness of vision is diminished by astigmatism. Letters are not distinctly seen, some

letters being confused with others—H and N, B and S, F and P, K and X, V and Y. The overlapping of the diffusion areas in the retinal image produces, in high degrees of astigmatism, an apparent doubling of the object. The indistinctness of vision compels a closer approximation of the object, with a consequent strain upon the accommodation.

Astigmatic persons learn to overcome their refractive defect by contracting the lids close together in order to make a horizontal slit. The vertically divergent rays are thus excluded, and the eye, accommodated for the horizontally divergent rays, receives a more distinct though fainter image. There is an almost characteristic facial expression in astigmatism caused by contraction of the lids.

Astigmatism produces an indistinctness in the appearance of fine lines running in certain directions, the direction of the indistinct lines being determined by that meridian which has its focus on or nearest to the retina. This meridian, therefore, will most nearly approach emmetropia; the lines parallel to it will appear indistinct, while those parallel to the opposite

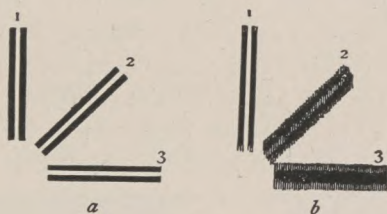

FIG. 65.—Illustrating the appearance of lines running in different directions as seen by (a) the normal eye and (b) the astigmatic eye (jackson).

meridian, or the one farthest removed from emmetropia, are most distinctly seen.

In those cases in which the horizontal meridian is emmetropic and the vertical meridian ametropic, fine parallel lines running in a horizontal direction will appear spread out into thick bars, while vertical lines will appear distinct.

To understand this, the student should remember that rays diverge from a horizontal line in all directions; those which pass through the horizontal meridian, if they are not exactly

focused, spread out in the direction of the line, causing its extremities to appear somewhat faint in outline, but do not blur its width. The rays which diverge in vertical planes from the different points in the line pass through the vertical meridian. If this is not emmetropic, the breadth of the line appears thicker; but if the vertical meridian is emmetropic, it forms a distinct point in the image, of each point in the object, by bringing the rays which pass through it to a focus. A horizontal line thus appears as a succession of distinct points when the vertical meridian is emmetropic. Vertical lines, in the same way, appear most distinct when the horizontal meridian is nearest to emmetropia, or if oblique lines appear most distinct, the meridian at right angles to their direction is the one nearest to emmetropia. Luminous points are drawn out in the direction of the ametropic meridian, and luminous circles become elongated into ovals.

Astigmatism may be responsible for the most aggravated types of *asthenopia* and most marked symptoms of *eye-strain*. Fully 60 per cent. of functional *headaches* are caused by this type of refractive error, either alone or in association with other forms of ametropia. The headache may vary from a moderate frontal distress to violent explosions of pain, and may be situated in any portion of the cranium. Furthermore, all manner of reflex nervous disturbances, vertigo, pseudo-chorea, habit-spasm, epileptiform convulsions, melancholia, neurasthenia, tachycardia, night-terrors, flatulent and other types of dyspepsia, indigestion, and even constipation are the frequent results of astigmatism, not only when the error is of high degree, but commonly, indeed more commonly, when it exists in low grade, and often unassociated with any symptoms which prominently direct attention to the eyes as the cause of the distress. Pains strangely and persistently situated in the nape of the neck, between and under the shoulder-blades, in the precordium, at the end of the spine, and deep in the mastoid may owe their origin to the same cause. Tilting of the head and shoulders is often the result of astigmatism, and it is probable that the same refractive anomaly may be the exciting cause of some of the cases of lateral curvature of the

spine so often seen in young subjects, as has been shown by G. M. Gould. (See also page 696.)

Regular Astigmatism.—Regular astigmatism is divided into five varieties, according to the relative position of the

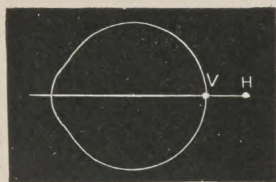

FIG. 66.—Foci of the principal meridians in simple hyperopic astigmatism.

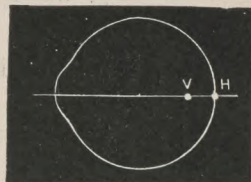

FIG. 67.—Foci of the principal meridians in simple myopic astigmatism.

retina to the foci of the two principal meridians. The focus of the horizontal meridian is represented by H., that of the vertical meridian by V.

1. Simple Hyperopic Astigmatism.—In this variety one meridian, usually the vertical, is emmetropic, and the horizontal meridian is hyperopic. The focus of the vertical meridian is on the retina; the focus of the horizontal meridian is behind the retina (Fig. 66); horizontal lines appear distinct.

2. Simple Myopic Astigmatism.—The focus of one meridian, usually the horizontal, is situated on the retina, while the focus of the vertical meridian lies in front of the retina. The

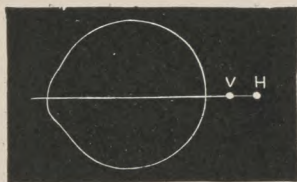

FIG. 68.—Foci of the principal meridians in compound hyperopic astigmatism.

FIG. 69.—Foci of the principal meridians in compound myopic astigmatism.

vertical meridian is myopic, and the horizontal meridian emmetropic (Fig. 67); vertical lines appear distinct.

3. Compound Hyperopic Astigmatism.—All meridians are hyperopic, but usually the horizontal presents the greatest

ametropia. The focus of each principal meridian is situated back of the retina, that of the vertical generally being nearest to it (Fig. 68); horizontal lines are usually most distinct.

4. Compound Myopic Astigmatism.—All meridians are myopic, but the vertical presents the greatest ametropia. Both principal meridians have their foci in front of the retina, that of the horizontal lying closer to the retina (Fig. 69); vertical lines are usually most distinct.

5. Mixed Astigmatism.—The retina lies between the foci of the two principal meridians. The horizontal meridian is hyperopic, and the vertical meridian is myopic (Fig. 70); no

FIG. 70.—Foci of the principal meridians in mixed astigmatism.

lines appear distinct unless the eye simulates myopic astigmatism; in this case the vertical lines appear distinct.

Recognition of Astigmatism.—Astigmatism is recognized *subjectively* by the greater distinctness of lines which run in one direction, and the blurring of those lines which run in a direction at right angles to this (Fig. 65). The vertical strokes of a letter may appear distinct, while the horizontal strokes are hazy.

A diminished visual acuity, unimproved by spheric lenses, in the absence of organic disease of the eye,—for example, opacity of the media or lesions of the fundus, or lesions of the visual centers,—usually is due to astigmatism. Patients frequently complain that letters have a streaked or smeared appearance; a small jet of flame seems to be drawn out in one direction.

Astigmatism is recognized *objectively*, and its degree very closely estimated, by the ophthalmoscope (pages 134–135 and page 139), the ophthalmometer (page 139 and appendix), and skiascopy (page 146).

Correction of Astigmatism.—Astigmatism may exist in a very low degree, associated with a much higher degree of hyperopia or myopia, or a marked astigmatism may exist alone, or with ametropia of the other meridians, or finally mixed astigmatism may be present. There are several methods by which astigmatism may be measured:

1. In all cases of hyperopia or myopia, after the highest visual acuity has been developed with spheric lenses, and even if the radiating lines on the dial appear equally distinct, a weak convex and a weak concave cylindric lens should be alternately placed in the trial-frame, in addition to the spheric lens, and their axes rotated through 180° .

If, by this manœuvre, vision is improved and the patient enabled to read another line of the test-letters, astigmatism is present. For example, if the vision of a case of hyperopia of 3 D is improved by placing in front of the spheric lens a convex 0.50 D cylinder, with its axis vertical, the glass required is + 3 D sph. \odot + 0.50 cyl., axis 90° or vertical; but if in the same case the maximum vision previously obtained by + 3 D sph. is not improved by the addition of a convex cylindric lens, a concave cylindric lens should be rotated through 180° in front of the spheric lens. If, under these circumstances, a concave cylinder of 0.50 D with its axis at 180° is found to improve vision and equalize the lines, the formula is + 3 D sph. \odot - 0.50 D cyl., axis 180° . This result may be expressed in a simpler form by the formula + 2.50 D sph. \odot + 0.50 D cyl., axis 90° (see page 37).

From this it is evident that any spherocylindric combination, in which the spheric is designated by a plus (+) and the cylinder by a minus (-) sign, unless the cylinder is stronger than the spheric, can be reduced to a simpler form, obtained by subtracting the value of the cylinder from that of the spheric lens; the difference is the strength of the required spheric lens. A cylinder of the same strength as the one first employed, with its sign changed to correspond to that of the spheric lens, and the axis reversed, completes the process. This method of correcting astigmatism is best adapted to those cases in which the degree is 0.75 D or less.

2. The position of the principal meridians is determined by means of the clock-face, Snellen's dial, or a series of lines, as is shown in figure 71.

The most distinct lines correspond to the most ametropic meridian; therefore a *stenopaic slit* is inserted in the trial-

FIG. 71.—Wallace's astigmatic chart reduced to one-sixth of its diameter.

frame, in a direction at right angles to this. If vision is normal in this direction, the meridian must be emmetropic and the astigmatism is simple. The slit is then turned at right angles to its previous direction, and the glass found which gives the highest vision. The astigmatism is represented by this glass. The following are examples :

Simple Hyperopic Astigmatism.—The patient sees horizontal lines most distinctly; the stenopaic slit is placed vertically in front of the eye: and through this $V = \frac{6}{6}$; with the stenopaic slit horizontally placed, $V = \frac{6}{9}$, with + 1 D added, $V = \frac{6}{6}$; hence + 1 D cyl., axis 90° , is the glass required.

Simple Myopic Astigmatism.—The patient sees vertical lines most

distinctly; the slit is placed horizontally: $V = \frac{6}{6}$; with the slit placed vertically: $V = \frac{6}{12}$; with -1.50 added, $V = \frac{6}{6}$; hence -1.50 cyl., axis 180° , is the glass required.

3. The patient may not perceive any difference in the distinctness of the radiating lines until a spheric lens is placed in front of the eye, when some of them become more distinct than the others. The slit is now introduced in a direction at right angles to the distinct lines. Vision is not normal, but a spheric lens improves it, and that lens which gives the best vision with the slit in this direction is selected. The slit is then reversed. The visual acuity is less through the slit in this position than in the previous one, and a higher lens is necessary to secure the best vision. The astigmatism is represented by the difference between the stronger and the weaker lens. This is an example of compound astigmatism, and is corrected by a spheric lens of the same strength as that which neutralizes the least ametropic meridian, and a cylindric lens equal to the difference between the two meridians. The following are examples:

Compound Hyperopic Astigmatism.—No lines appear distinct, or perhaps the horizontal ones only slightly more distinct than the others, but a convex glass makes the horizontal lines decidedly more distinct. The slit is introduced in a vertical direction: $V = \frac{6}{12}$;

with $+1.50$ spheric lens added, $V = \frac{6}{6}$. The slit is now turned in a horizontal direction: $V = \frac{6}{30}$; with $+3.50$ D sph. added, $V = \frac{6}{6}$. The glass required for such a case is $+1.50$ D sph. $\odot + 2$ D cyl., axis 90° .

Compound Myopic Astigmatism.—No lines are distinct, but a concave spheric lens possibly makes the vertical lines more distinct than the others, if the visual acuity is not too much lowered. The slit is introduced in the horizontal direction: $V = \frac{6}{60}$; with -5 D added, $V = \frac{6}{12}$. The slit is now placed vertically: $V = \frac{6}{60}$, -7 D is added, and V rises to $\frac{6}{12}$. The glass required is -5 D sph. $\odot - 2$ D cyl., axis 180° .

All that has been said in regard to the selection of glasses in myopia applies equally here. It is often impossible to correct the astigmatism accurately in the manner just described, and better results are obtained by the first method—that is, by developing the best possible vision with spheric lenses, and then adding cylinders to still further improve the visual acuity.

Mixed Astigmatism.—Hyperopia exists in one principal meridian, and myopia in the other. Usually no set of lines appears plainer than the rest, but the addition of a concave or convex spheric lens brings out some lines more distinctly than the others. Thus a clue to the principal meridians is obtained. With the slit before the eye, a convex spheric lens is placed in position and the slit rotated until the vision becomes more distinct. The hyperopic meridian has then been found.

Example.—Suppose the hyperopic meridian to be horizontal and V to be most improved by $+3$ D. The slit is turned to the vertical position, and it is found that a -4 D gives the best vision. The difference between these two meridians is 7 D. A $+7$ cylinder, axis 90° , placed before such an eye would produce a myopia of 4 D, while a -7 cylinder, axis 180° , would produce a hyperopia of 3 D, consequently with the $+7$ cylinder we must associate a -4 spheric lens, and with the -7 D cylinder a $+3$ D spheric lens. Such a case could be corrected by either of the following formulas: $+3$ D sph. $\odot -7$ D cyl., axis 180° ; or -4 D sph. $\odot +7$ D cyl., axis 90° ; or by means of two cylindric lenses with their axes at right angles to each other, viz., $+3$ D cyl., axis 90° $\odot -4$ D cyl., axis 180° .

Dr. J. S. Johnson,¹ of St. Paul, employs a method of determining astigmatism, which he calls “the reversal of the clock-dial chart” when it is viewed through successive spheric lenses. The first indication of such a change marks the dividing line between the hyperopia and the astigmatism and between the spheric and cylindric correction. If carried carefully to the point of complete reversal, it will also show the ametropia of highest degree and thus serve all the purposes of the stenopaic slit.

The following additional facts concerning lenses require mention: If a spherocylinder is in position before an eye, and vision is improved by placing before it another cylinder of the

¹ *Ophthalmic Record*, Oct., 1901.

same sign (+ or -), with its axis at right angles to that of the first, it shows that a stronger spheric and weaker cylinder are required.

If vision is improved by placing in position another cylinder of the same sign, with its axis parallel to the first, it shows that the same spheric with a stronger cylinder should be adopted.

If vision is improved by placing in position another cylinder of different sign, with its axis parallel to the first, it shows that a weaker cylinder with the same spheric lens is needed.

If vision is improved by placing in position a cylinder of different sign, with its axis at right angles to the first, it shows that a weaker spheric lens with a stronger cylinder must be employed.

4. Astigmatism is best estimated and the correcting glass determined by *objective methods*: skiascopy and the ophthalmometer. These have been referred to and are elsewhere explained (pages 139 and 140). All methods should be tried before the glass is finally ordered, and the highest visual acuity possible should be obtained.

Ordering of Glasses.—Glasses are ordered for astigmatic eyes according to the general rules already given. For distance, the full correction is ordered in myopic astigmatism and usually in mixed astigmatism; in compound hyperopic astigmatism the spheric lens is usually weakened to meet the requirements of accommodation, but the full cylindric lens should be ordered. In simple hyperopic astigmatism it may be necessary to add a concave spheric lens; thus, if the correction under full mydriasis at 4 meters should prove to be + 1.50 D cyl., axis 90° , the formula for the glass to be worn after return of accommodation would be - 0.25 D sph. \ominus + 1.50 D cyl., axis 90° . In compound myopic astigmatism the spheric lens is sometimes weakened for near work. Simple myopic astigmatism and mixed astigmatism give an opportunity for simplifying reading-glasses, as will be described under Presbyopia.

At present there is no uniform plan for the designation of the meridians in astigmatism, and consequently formulas for glasses intended to correct astigmatism do not have a uniform

meaning in all parts of the world. Drs. Thomson and Harlan¹ have conveniently summarized three systems as follows:

1. The zero is placed at the end of the horizontal meridian to the patient's left, and the degrees are counted on the upper semicircle to 180° at his right.

2. Zero is placed at the top of the vertical meridian, and the degrees are counted to the nasal and temporal sides to 90° at the horizontal meridian.

3. The zero mark is placed at the nasal extremity of the horizontal meridian in each eye, and the degrees are counted on the upper semicircle to 180° at the temporal extremity.

The first is the one in almost universal use in this country, the formula for the glasses being written in accordance with the markings on the trial-frame.

Irregular Astigmatism.—A low degree of this defect exists in nearly all eyes, but it does not interfere with good vision. When its degree is increased by irregularities of the corneal surface from ulcers and cicatrices, the vision is very much reduced, and when such lesions are extensive, optical therapeutics may be unavailing. Often, however, within the pupil space small areas may be found in which the refraction is tolerably uniform, and vision may be decidedly improved by lenses—spheric and cylindric. All such cases should be carefully studied by objective methods, and full trial with lenses should be made. Stenopaic spectacles render vision more distinct, but they embarrass the wearer by limiting the field of vision. An iridectomy sometimes improves vision very much by displacing the pupil toward a more regular portion of the cornea.

Surgical Treatment of Astigmatism.—It has been proposed to correct astigmatism by incising the cornea with a Graefe knife, or by producing a wound two-thirds of the depth of the cornea with the galvanocautery (Laus). The operation should be performed on the meridian of greatest refraction (Borsch). The author has no experience with these procedures.

¹ *Archives of Ophthalmology*, 1893, vol. xxii., pp. 251-261. This paper contains an excellent discussion of this subject and an analysis of the arguments for the various systems.

Anisometropia.¹—This term includes cases in which one eye is much more hyperopic or myopic than its fellow, or where one eye is astigmatic and the other not, or where myopia exists in one eye and hyperopia in the other. No general rule for the management of cases of this character can be given, but the author agrees with Duane that "in the majority of cases of anisometropia, even those in which the difference in refraction exceeds 2 D, the full correction can be applied with success." The patient, however, must be required to wear the glasses constantly, and must be willing to bear with temporary discomfort while the eyes are becoming accustomed to the lenses. The causes which give rise to discomfort may be summarized as follows: Diplopia and asthenopia from the unequal prismatic effect of the unequally strong lenses; diplopia from imbalance of the ocular muscles, with the full correcting lenses the double images being more manifest; and difficult binocular vision because the retinal images of the two eyes are of a different size, a cause, however, which is considered fallacious by Duane. Exophoria and hyperphoria are often associated with anisometropia; squint may be caused by this refractive condition and may be materially improved by the use of the correcting lenses. If discomfort ensues, success may follow the attempt to train the function of the more defective eye by temporarily excluding the other from vision.

Presbyopia.—The accommodation diminishes gradually from early life onward, and the near point recedes farther from the eye with each succeeding year. As long as it remains within or reaches 30 cm., no material inconvenience in reading is noticed; but when the near point is at a greater distance than this, it is usually not possible to read fine type without the aid of convex glasses. This condition is termed *presbyopia*, and is a normal result of growing old.

Causes.—The cause of presbyopia consists in loss of the elasticity of the crystalline lens, which is thus prevented from

¹ This term, according to Suter, is often inaccurately applied. He would employ it only to describe an unequal amount or degree of the same kind of refractive error in the two eyes. To describe a different kind of refraction in the two eyes he prefers the word *antimetropia*.

assuming the increased convexity which constitutes the essential factor of accommodation. This increase of convexity, necessary for seeing near objects, must be supplied to the eye by a suitable lens.

Presbyopia usually begins in emmetropic eyes at the age of forty-five. Unusual visual acuity, or vigor of accommodation, however, may enable a person to dispense with glasses for several years longer. A visual acuity of $\frac{6}{4}$ permits its possessor to see the same object distinctly at 30 cm., which another individual with an acuity of only $\frac{6}{6}$ would have to hold at 20 cm. Patients occasionally postpone the time of wearing reading-glasses by holding fine print in a bright light, the resulting contraction of the pupil rendering vision more distinct. Presbyopia is to be distinguished from hyperopia, which is often latent and confounded with it. Correction of hyperopia restores the far point of the eye to infinity.

Correction of Presbyopia.—In the first stages of presbyopia, while considerable accommodation still remains, a weak convex lens is required, which enables the person to see near objects by rendering the rays less divergent, as if they came from a somewhat greater distance.

There is still a range of vision from the focal distance of the glass to the near point. A person who has an accommodation of 3 D, and requires + 1.50 D in addition, will have a range from the focal distance of the glass $\frac{1 \text{ meter}}{1.50} = 66 \text{ cm.}$ to his near point through the glass; $3 \text{ D} + 1.50 \text{ D} = 4.50 \text{ D}$; $\frac{1 \text{ meter}}{4.50} = 22 \text{ cm.}$

When the accommodation is entirely obliterated at seventy-five years of age, the convex glass must be stronger. The rays are now rendered parallel, as if they came from an infinite distance, and the object must be held at the focus of the lens. There is, therefore, no range of vision.

The presbyopic glass is determined after the eye has been rendered emmetropic by neutralizing any hyperopia or astig-

matism which may be present (for the management of myopia and myopic astigmatism under these circumstances see page 193).

Then the *near point* of vision is carefully determined for each eye separately. The ability to read 1-meter type at 30 cm. is not equivalent to the act of accommodating for 30 cm.; in order fairly to accommodate for 30 cm. the patient should be able to read type which represents normal vision at 30 cm. (see page 45). If the accommodation is normal, the near point will correspond closely with the figures given in the table. The additional refractive power required may then be calculated. Unduly strong glasses should not be employed in approximating the near point, lest the far point be brought too close and serious discomfort ensue. Most persons read at an average distance of from 33 to 40 cm., and in early presbyopia considerable range of vision exists on either side of these points; but at sixty years and later there is little play—the near point and far point are close together. A glass with which the patient reads easily at 33 to 40 cm. may then be ordered, unless visual acuity is much diminished.

Table of the position of near point at different ages.

Age.	Accommodation.	Point.
45	3.50 diopters	29 cm.
50	2.50 "	40 "
55	1.75 "	57 "
60	1 "	100 "
65	0.50 "	200 "
70	0.25 "	400 "
75	00 "	∞

At the age of forty-five it is usually necessary to supply a + 1 D spheric lens for reading, provided the eye is emmetropic; if the eye is hyperopic, + 1 D + the correction for the hyperopia; if myopia exists, + 1 D is not required. Plus 1 D added to the 3.50 D of accommodation which the eye possesses at forty-five years = 4.50 D; this brings p to 22 cm. ($\frac{100}{4.50} = 22$), and r to 100 cm.

At fifty years of age + 2 D is usually required, with the same modifications in case of hyperopia or myopia. This glass,

added to the accommodation which the eye possesses at 50,—viz., 2.50 D,—also makes 4.50 D; this brings p to 22 cm., but r is now only 50 cm. distant.

At fifty-five years, + 2.50 D is the glass usually required, which, added to the accommodation (1.75), gives a refractive power of 4.25 D; $p = 23.5$ cm., $r = 40$ cm. If stronger lenses than this are used, r is brought still closer, and the patient is forced to hold the book near his face. So long as $V = \frac{6}{6}$, it is not necessary to order any stronger glass than this. Sometimes + 3 may be more satisfactory and may be ordered, but most persons prefer a glass which enables them to read, resting the book on the lap or the arm of a chair. It is once more reiterated that these glasses are for emmetropic eyes. In hyperopia with presbyopia they are to be added to the hyperopic correction.

As visual acuity diminishes a stronger lens is necessary to enable the object to be held closer, and thus subtend a larger visual angle. The glass may be increased to 4, 5, 6, or even 8 D. The strong glasses necessitate the close approximation of the object and a corresponding diminution in the field of vision. The only rule in the selection of such glasses is to give that glass which affords the necessary vision with the least inconvenience. With very great diminution of sight, requiring glasses of 8 or 10 D, binocular vision is impossible, and the better eye should be supplied with a correcting glass, and the other excluded from vision.

With binocular vision, the reading-glasses for the two eyes should be equal in strength; consequently, when a different degree of ametropia exists in the two eyes, a corresponding difference should be made in the reading-glasses. Occasionally, in the absence of ametropia, or even after its correction, when present, there is an inequality of the accommodative power in the two eyes. Thus, a patient of fifty years may have 2.50 D of accommodation in the right eye, and only 1.50 D of accommodation in the left. Under such conditions it is usually necessary to order a correspondingly stronger reading-glass for the eye with the weaker accommodation.

Frequently, modifications are required in the strength of the

glass to suit particular vocations—for example, reading music, reading in the pulpit, working at a bench, playing cards, etc. Under these circumstances it is necessary to ascertain the distance from the eye at which the work is placed, and to order a glass whose focal distance is not less, but, if possible, somewhat greater than the distance required. Not infrequently the patient must be provided with two sets of glasses—one pair for the ordinary reading distance and another of greater focal length for work which must be done at a longer range. Thus, a patient of fifty-five years may require $+2.25$ D for reading, but for playing the piano $+1.25$ D.

In myopia, myopic astigmatism, and mixed astigmatism, the rules for the selection of reading-glasses call for particular mention. Patients with low degrees of myopia, not higher than 2 D, do not require reading-glasses at as early an age as emmetropic or hyperopic subjects. The amount of myopia may be considered the equivalent of the convex glass suitable for the correction of the presbyopia. A myopia of 1 D, consequently, would enable a person to attain the age of fifty without the necessity of reading-glasses. At that age he would require $+1$ D for reading, and at fifty-five $+1.50$ D, and at sixty, possibly $+2$ D, depending upon his visual acuity. A myope of 2 D could dispense with reading-glasses until the age of fifty-five (often until a later period); then he would require $+0.50$ D; at sixty, possibly $+1$ D. A myope of 3 or 4 D never becomes presbyopic in the ordinary sense; he can read at any age without glasses. In early life he may wear his correction for distance and reading; later on it is better for him to read without glasses.

In higher degrees of myopia it is necessary to order a concave glass from 2 to 5 D less than the full correction. The age has little influence on the amount of reduction; myopes practically do not accommodate; the degree of myopia and the visual acuity are the two important factors. A concave glass is given which will extend the far point to a comfortable distance. A myope of 6 D would probably require from -3 to -4 D for reading; a myope of 10 D, about -6 D, and a myope of 15 or 20 D would require a reduction of 5 or 6 D from the full correction. In these high grades vision is much

reduced, print cannot be seen unless held close to the eye, so that extension of the reading distance is out of the question. The farthest point at which a book can be read should be determined, and a glass given of the same length of focus. Prisms are often necessary. When the vision is much reduced, myopes will sometimes read best with one eye without the aid of any glass.

A patient with simple myopic astigmatism usually reads best with a convex cylinder of the same number, its axis being reversed. Thus, a patient whose myopic astigmatism is corrected by -2 D cyl., axis 180° , will be comfortable with a $+2$ D cyl., axis 90° . This glass with the myopic astigmatism produces a myopia of 2 D in all meridians, and because the patient has been accustomed to see through a myopic meridian, he prefers this glass to the concave cylinder which makes him accommodate. As a rule, simple myopic astigmatism may be utilized to determine the reading-glass in patients who have reached the age of thirty-five, provided its degree is not too high. A convex cylinder of a strength equal to the concave cylinder with its axis reversed will be sufficient.

If the degree of myopia thus produced is too great for comfortable reading, a concave spheric lens may be added to the convex cylinder. Thus, an astigmatic eye corrected by a -4 D cyl., axis 180° , would probably require -1.50 D sph. $\ominus + 4$ D cyl., axis 90° .

If the degree of astigmatism is unequal in the two eyes, a spheric lens is required over one eye to equalize the refraction. For example:

1. R. E. -5 D cyl., axis 180° . L. E. -3 D cyl., axis 180° . This case requires a -2 spheric lens to be added to the right eye—viz., -2 D sph. $\ominus + 5$ D cyl., axis 90° , to make its refractive power equal to that of the left, $+3$ D cyl., axis 90° .
2. R. E. -1 D cyl., axis 180° . L. E. -2.50 D cyl., axis 180° . In this instance, according to the circumstances, age, etc., one of the following combinations may be ordered: R. E. $+1$ D cyl., axis 90° ; L. E. -1.50 D sph. $\ominus + 2.50$ D cyl., axis 90° ; or R. E. $+1.50$ D sph. $\ominus + 1$ D cyl., axis 90° ,

L. E. + 2.50 D cyl., axis 90° . Both of these combinations equalize the refraction of the two eyes, the first by producing in each eye a myopia of 1 D, the second a myopia of 2.50 D.

When, in cases of compound myopic astigmatism, the myopia amounts to several diopters, the reading-glass is secured by a sufficient reduction of the strength of the spheric without change of the cylindric lens.

When, in lower degrees of compound myopic astigmatism, it is desirable to increase the refraction one or more diopters, the procedure is somewhat different. Thus, if the combination is -0.50 D sph. $\ominus -1$ D cyl., axis 180° , and the spheric lens is omitted, $+0.50$ D is gained; by substituting for the concave cylinder a convex cylinder with its axis reversed, an additional gain of 1 D is secured; $+1$ D cyl., axis 90° , in this case is equivalent to adding $+1.50$ D sph. to the original combination. If still more refractive power is desirable,—*e. g.*, $+2$ D, $+0.50$ D sph. $\ominus +1$ D cyl., axis 90° , gives the additional amount.

In another combination, -0.75 D sph. $\ominus -4$ D cyl., axis 180° , it is desired to add $+2.50$ D for reading. Dropping the -0.75 D spheric lens, $+0.75$ D of refractive power is obtained; substituting for the concave cylinder, convex 4 D cyl., axis 90° , $+4$ D more are gained, making $+4.75$ D. This is too high, hence it would be necessary to combine -2.25 D sph. $\ominus +4$ D cyl., axis 90° , in order to obtain the desired $+2.50$ D. A simpler method of procedure in this case would be to drop the -0.75 D spheric lens; the uncorrected myopia would then furnish 0.75 D of the requisite 2.50 D, leaving 1.75 to be obtained. A $+1.75$ D added to the -4 D cyl., axis 180° , would make the proper combination.

In mixed astigmatism, a combination of spheric lens and cylinder is usually employed, and by using a concave spheric and convex cylinder the combination necessary to produce any additional refractive power can easily be found.

If the myopia produced by the convex cylinder alone is greater than the power of the lens it is desired to add, a concave spheric lens equal to the difference is given, thus: To the combination -3 D sph. $\ominus +5$ D cyl., axis 90° , it is desirable

to add + 2 D. $-3 + 2 = -1$, hence - 1 D sph. $\ominus + 5$ D cyl., axis 90° , is the glass required. Again, to - 1 D sph. $\ominus + 3$ D cyl., axis 90° , it is desirable to add + 2.50 D. $-1 + 2.50 = +1.50$, hence + 1.50 D sph. $\ominus + 3$ D cyl., axis 90° , is the necessary glass. The myopia is in this case insufficient.

It is a point of some importance, in ordering reading-glasses containing cylindric lenses, to give attention to the relation of the axes of the cylindric lenses. It has been assumed, for the sake of simplicity, that the axes of convex cylinders are placed at 90° and the axes of concave cylinders at 180° ; this is commonly so, but the exceptions are numerous. It is a frequent condition in astigmatism to have one principal meridian inclined 15° to the right of the vertical in one eye, while the meridian of the same refraction in the other eye is inclined the same amount to the left of the vertical. This produces no serious disturbance in wearing the glasses if they are properly centered, although at first a rectangular figure appears like a rhombus. In a little time the eyes adapt themselves to the glasses, and this appearance is lost.

When the meridians of similar refraction are at greater angles than this, especially if the cylindric lenses are strong, there is often inconvenience in wearing them on account of the prismatic deviation and the unequal distortion of objects which cylindric lenses produce. Occasionally the axes are as much as 90° apart, one at 45° and the other at 135° , or one at 90° and the other at 180° . The glasses now deviate rays from an object in different directions, according as the eye looks through the glasses above or below the optical centers, or to the right or left of them. Such a case would be represented by + 3 D cyl., axis 180° , in right eye, and + 3 D cyl., axis 90° , in left eye. The difficulty is not obviated by ordering a formula like the following: R. + 3 D cyl., axis 180° , L. + 3 D sph. $\ominus - 3$ D cyl., axis 180° , because the same displacement results. It will be found that the best solution of this difficulty is to ascertain the distance from the eye at which the person usually holds the book, and the relative position it occupies to the eye. The direction of the visual lines may thus be determined, and the optical centers of the

glasses should be so placed that the visual lines will pass through them. There is then no deviation. Of course, this renders necessary a separate pair of glasses for reading. When cylindric lenses with axes in unusual directions are required for distance, the optical centers should bear the same relation

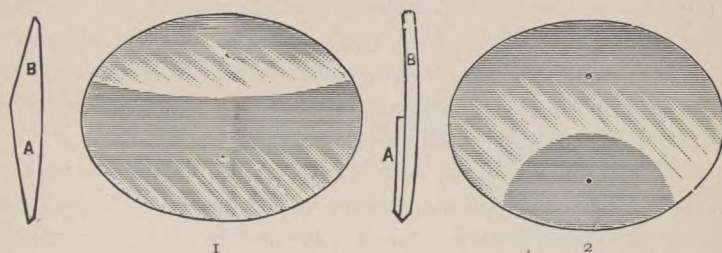

FIG. 72.—Bifocal lenses: 1, Solid bifocal lenses; 2, cemented bifocal lenses.

to the visual lines in distant fixation. These disturbances are aggravated by removing the glass farther from the eye, and conversely the trouble diminishes as the glass is brought nearer to the eye.¹

Bifocal Lenses.—When presbyopic patients require two

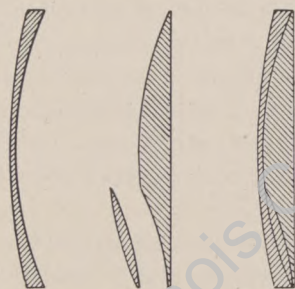

FIG. 73.—Borsch's bifocal lenses.

sets of glasses, one for distance and one for reading and close work, it is the custom, instead of providing them with separate

¹ Consult interesting papers in the *Archives of Ophthalmology*, vol. xviii., by Dr. J. A. Lippincott; in the *Ophthalmic Record*, vol. i., No. 1, by Dr. G. C. Savage; and Dr. R. J. Phillips in the *Annals of Ophthalmology*, vol. ii., p. 31.

sets of glasses, prescribed according to the rules set forth in the preceding paragraphs, to order *bifocal lenses*. By means of such glasses the inconvenience of changing spectacles is avoided, and, moreover, the patient's eyes are constantly adapted by proper lenses to close and long ranges. A spheric lens, suited to needs of accommodation, ground very thin, is cemented on the lower portion of the distance glass, usually upon its inner side. The size of the additional segment varies. Generally one $12\frac{1}{2}$ mm. in height and 22 mm. in length is sufficient. The shape of the supplementary lens varies. Commonly it is an oval; sometimes it is made in the form of a circle, and sometimes it is dome-shaped. Solid bifocal lenses are also manufactured. A particularly graceful form of bifocal lens has been designed by J. L. Borsch, of Philadelphia. In this, for the usual presbyopic segment, there is substituted a small lens 15 mm. in diameter, made of flint glass and sunk into the distance lens, which is made of crown glass. The increased refraction of the small lens depends upon the higher index of the flint glass. Its exposed surface is ground to the same curvature as that of the larger lens.

SPECTACLES AND THEIR ADJUSTMENT.

After the refraction of the eye has been determined and the proper combination of lenses selected, the glasses should be properly ground, mounted in spectacle-frames, and correctly adjusted to the patient's eyes. Patients should not be allowed to wear glasses until the surgeon has satisfied himself that the formula for the lenses has been faithfully followed by the manufacturing optician.

In order to do this he proceeds as follows: If a simple spheric lens has been ordered, this and a spheric lens from the trial-case, of the same number but opposite refractive character, are placed in close contact and some distant object observed through the combination, while the glasses at the same time are gently moved up and down and to and fro. If the glass is correct, this manœuvre has no influence upon the size or position of the object, which appears exactly as it would if it had been looked at through a piece of plane glass. The

glasses are then said to neutralize each other. If the lens ordered does not neutralize the test-glass from the trial-box, a weaker or stronger number is tried until the glass is found which produces complete or nearly complete neutralization. Thick bispheric lenses of different refractive character will not neutralize each other entirely even if they are of the same number. The convex lens always preponderates. With a suitable "lens-measure" the character of a lens can be quickly determined.

If a cylindric lens has been ordered and has been correctly ground, it will be neutralized by a cylinder of the same number but of opposite refraction, with its axis turned to the same angle as that of the lens ordered. On shaking these two lenses, which are placed in contact, there should be no motion of the object viewed through them. The direction of the axis of a cylinder may be determined by finding the position in which the lens may be shaken without producing any motion of the object. For example, if the axis of the cylinder is vertical, no motion in the object looked at would occur when the spectacle lens is moved up and down. A line drawn on the glass with a pen marks this, and by placing the lens thus marked on a *protractor*, the degree of the angle may be read off.

A combination of spheric and cylindric lenses is to be tested by a spheric lens held on the spheric surface of the spectacle lens, and a cylindric lens held on the cylindric surface of the spectacle lens, and proceeding in the manner just described.

The *optical center* is ascertained as follows: The lens is held by its edges between the finger and thumb, and, care being taken not to hold it obliquely, it is passed from right to left until the test-object (edge of a door or vertical line) forms a continuous line above the lens, through the lens, and below the lens. If the axis of the lens is not exactly in line with the edge of the door, the part seen above and below the lens will not coincide with the part seen through the lens. When a continuous line is obtained through the lens with the object above and below, the lens should be marked with a line drawn across its surface over the part where the edge of the door or line is seen, just as the outline of a figure is traced on a transparent plate. The glass is now turned around so that the line is at right angles

to its former position; another portion of the lens is found through which the edge of a door is also seen in a continuous line with the part above and below. This is traced on the glass with ink, and the intersection of the two lines thus traced marks one extremity of the axis of the lens. In most lenses the distance from the surface to the center is so slight that we may consider this point on the surface as the center, and each lens should have its center marked by a dot of ink. Strong lenses may be centered more easily by using the window-bars, while the glass is held close to them, or the edge of a card or sheet of paper, which is laid on the desk. Still greater accuracy may be obtained by using a card, on which two lines are drawn, crossing each other at right angles; both principal meridians may in this way be found at once; the optical center then lies over the intersection of the lines.

The spectacles should now be placed on the patient, and the position of these centers in relation to the pupil carefully noted. The patient is first asked to look across the room; the centers of the pupils should correspond with the dots on the glasses. Next, the patient is required to look at the finger of the surgeon held at 40 cm. distance, and it will be noticed that the centers of the pupils and the dots no longer coincide, but that the former have passed to the inner side of the latter. If the glasses are for distance or for constant wear, the space between the centers of the lenses should be the same as the interpupillary distance; if the glasses are for reading alone, the distance between the centers must be lessened. The ordinary reading distance being 40 cm., the visual lines converge to this point, and the farther the glasses are from the center of rotation, the nearer the centers should come to each other; therefore, it is necessary to make the distance between the centers of the reading-glasses from 2 to 4 mm. less as compared with those of distance glasses, so that the visual lines may pass through these centers. Thus: The center of the pupil deviates inward about 1 mm. in fixing at a point 40 cm. distant, as the pupil is 11 mm. in front of the center of rotation; a glass placed 13 mm. in front of this would require its optical center to be 1 mm. farther inward than the pupil—2

mm. in all. The two centers should thus be 4 mm. nearer together in reading-glasses than in those for distance.

When glasses are ground with badly placed centers,—that is, too far apart or too close together,—the most unpleasant consequences may arise: obstinate diplopia, severe neuralgia, headache, and tendency to squint.

The patient should observe some distant object while the interpupillary distance is measured during distant fixation, and then fix his eyes on the finger-tip of the observer, held about 30 cm. from his eyes while the measurement is noted during convergence. There should be a variation of 2 mm. between these two measurements. If the difference is greater than this, there is a probability that the patient has an insufficiency of convergence, and, in this case, the centers of convex glasses should be brought closer together; those of concave glasses placed farther apart. In order to ascertain the amount of deviation which is produced by decentering a spheric lens, see page 21.

Reading-glasses should be tilted forward and placed about 5 mm. lower than those for distance, in order to conform with the depression of the visual line in reading. Spectacles are always to be preferred; but the prejudice of many patients in regard to spectacles will often have to be respected. The tilting forward of eye-glasses is rather an advantage in reading, and in myopia the effect of this tilting is equivalent to a cylindric lens with a horizontal axis. This fact accounts for the preference shown by some patients for a simple concave spheric uncombined with a cylindric lens, in spite of the existence of a slight degree of astigmatism.

When separate glasses are required for distance and reading, it is often very inconvenient to make the change from one to the other. The two glasses may be combined in the same frame by making the lower half suitable for reading and the upper half for distant vision. *Bifocal lenses*, as already described, constitute a more suitable arrangement. "Hook fronts" are very convenient for making a rapid change from reading to distant vision, or "half-hook fronts" may be employed.

CHAPTER V.

DISEASES OF THE EYELIDS.

Congenital Anomalies.—Complete absence of the lids (*ablepharia totalis*), or their partial development (*ablepharia partialis*), is a rare anomaly. If the defect is of such a nature that the lids are wanting and the orbit divested of any covering for the globe, the condition is designated *lagophthalmos*, a name which also, and perhaps more properly, has been given to a contracted state of the eyelids preventing their closure, independent of any muscular paralysis.

Cryptophthalmos is a condition in which neither eyelid nor



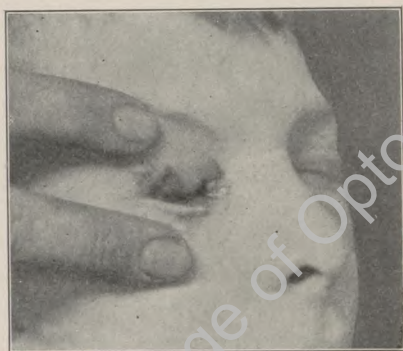

FIG. 74.—Coloboma palpebræ and anophthalmos.

conjunctival sac is present, but the exterior integument passes in front of, and buries an eye more or less developed.

Cleft eyelid (coloboma palpebræ) is a fissure, in appearance not unlike a harelip, which may be confined to the upper lid (its most common situation), but which also has been noted in the lower lids, and even in the upper and lower lids on each side. The center of the cleft contains an intervening membranous portion, either movable or pressed against the cornea (Fig. 74).

Coloboma of the eyelids is most frequently associated with

harelip; rarely with other congenital anomalies in the eye-ball. The deficiency may be remedied by a plastic operation.

Symblepharon, or a cohesion, either partial or complete, between the eyelid and the ball, and *ankyloblepharon*, or a union between the margins of the lids, are unusual congenital anomalies. Sometimes only the middle portions of the lid-borders are attached by a filamentous band, or the outer angles of the lids adhere, and produce the defect known as *blepharophimosis*.

Ectropion, or eversion of the edges of the eyelids, is a rare condition usually accompanied by increased size of the eye-ball. *Entropion*, or inversion of the edges of the lids, which in slight degree is said to be normal before birth, has been



FIG. 75.—Congenital distichiasis (from a patient in the Philadelphia Hospital).

found associated with *distichiasis*, or the development of supplementary incurved eyelashes.

In congenital distichiasis, Kuhnt has demonstrated that the second row of lashes consists of fine hairs springing from the posterior part of the intermarginal area. Meibomian glands are wanting, and their places are taken by the abnormal cilia. Occasionally the condition appears to be hereditary.

The operations which are employed to rectify these conditions when of pathologic origin (see page 754) are also applicable here.

Epicanthus is a striking congenital anomaly giving rise to an apparent convergent strabismus, owing to the passage of a fold of skin from the inner end of the brow to the side of the

nose, covering the internal canthus, its free concave border stretching outward. Thus the caruncle, lacrimal punctum, and, in aggravated forms, a considerable portion of the area of the lids, are hidden. Epicanthus generally is bilateral and is usually associated with ptosis (Fig. 76). The same condition in

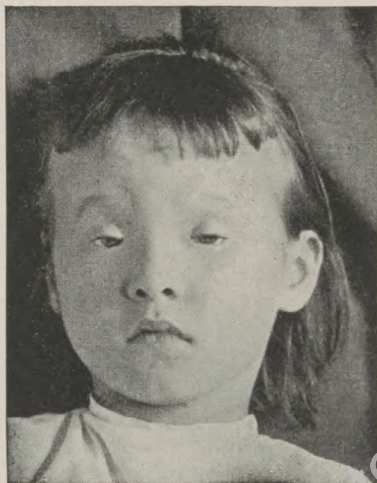

FIG. 76.—Epicanthus and congenital ptosis (from a patient in the Children's Hospital).

minor degrees is often seen in new-born children, and disappears with the subsequent development of the face and nose. A similar fold of skin at the outer commissure of the lids has been described, the so-called *external epicanthus*. True epicanthus may be hereditary, and the defect has been noted in several generations (von Hippel).

Epicanthus may be remedied by excising a portion of the redundant integument from the bridge of the nose, and stitching together the opposed surfaces.

Congenital ptosis consists in a drooping of the upper lid over the eyeball. It may be single or double, but never amounts to complete closure. In one variety there is an actual redundancy of the lid tissue; in the other the lid is thin and the skin stretched, owing to imperfect development or absence of the levator palpebræ.

This anomaly is often associated with other vices of conformation, especially epicanthus, and with paralysis of the external ocular muscles. It may be corrected by one of the operations described on page 748.

Congenital *fistula* of the upper lid has been reported.

Edema of the lids not the result of an injury is seen with severe inflammations of the conjunctiva, as part of a general condition (renal or cardiac), with purulent disease of the sinuses, especially of the ethmoid and antrum, and sometimes in a fugitive, and not infrequently recurrent, form. The last variety has been observed with migraine, at the time of the establishment of menstruation, and spontaneously without apparent cause. Some cases are analogous to urticaria. The eyelid is a common seat of *angioneurotic edema*. Some types of edema, non-traumatic in origin, have been called *essential edemas*. According to Trousseau, they are often *arthritic* in origin.

A condition has been described characterized by great symmetrical swelling of both eyelids which present the usual appearances of chronic edema, and to which Sir Anderson Critchett has given the name *solid edema of the eyelids*. The affection has been regarded as a recurrent lymphangitis of lupoid origin (Morris). Not infrequently the patients have a history of repeated attacks of erysipelas (Eyre).

Erythema of the lids appears in the form of a hyperemia, more or less diffused, under the influence of heat (sunburn), traumatism, and irritating poisons, or as symptomatic of a systemic disturbance.

A *passive hyperemia*, in which the superficial veins of the lids are dilated and the tissue red and slightly swollen, commonly is the result of prolonged bandaging of the eye, and is seen in an *active* state associated with most of the inflammatory diseases of the cornea and conjunctiva.

Urticaria, or hives, appears in the form of characteristic wheals associated with much tingling and burning sensation.

Treatment.—This consists in removal of the cause and the application of a soothing lotion—lead-water or extract of hamamelis.

Erysipelas rarely attacks the eyelids as a primary affection, but spreads to them from the contiguous facial area. The chief danger of the affection in this region is its liability to infect the tissues of the orbit, producing compression of the central vessels of the retina and consequent blindness. It may spread to the membranes of the brain and be fatal. The characteristic red, shining, and later brawny swelling, and the formation of cutaneous vesicles and small abscesses, are the symptoms which establish a diagnosis.

The **treatment**, both local and general, demands the same procedures which are applied to the disease when located elsewhere in the body.

Abscess of the lid (phlegmon) appears as a localized red elevation, while the entire lid is hyperemic and the conjunctiva injected and often edematous. There is much pain, headache, and fever. This affection is provoked by injury, exposure, and disease of the orbit, and sometimes arises without ascertainable cause, especially in debilitated people and children.

Treatment.—Pointing should be favored by hot, slightly carbolized fomentations or compresses soaked in boric acid solution. As soon as fluctuation is detected, or even earlier, a sharp knife may be thrust through the swelling, parallel to the muscle-fibers, and the contents evacuated; the cavity is to be kept clean with an antiseptic fluid.

Furuncle of the lid is a localized inflammation of the skin and subcutaneous tissue, presenting symptoms analogous to abscess, which goes on to the formation of a central slough or "core." The surrounding and overlying tissue may become gangrenous in subjects of poor nutrition.

Malignant pustule, or specific anthrax, caused by the entrance of the *bacillus anthracis*, and *malignant edema*, or a form of *spreading gangrene*, are affections rarely seen upon the eyelids. The former usually arises among people whose occupation brings them in contact with diseased animals or decayed animal matter; the latter may follow an injury, but has also been described as an idiopathic affection. *Noma of the eyelids*—that is, a symmetrical gangrene of the lids and region of the lacrimal sac has been described.

Treatment.—According to the condition present, this should include incision, promotion of the separation of the sloughs by hot compresses steeped in boric acid solution, the use of the actual cautery to check the destructive tendency, and antiseptic lotions.

In some of these gangrenous processes diphtheritic bacilli have been found, and under such conditions serum therapy would be strongly indicated.

Blastomycosis of the Eyelids.—Blastomycotic dermatitis, which may affect any portion of the body, has involved the eyelids in about one-fourth of the cases thus far reported (Casey Wood). The affection begins as a red papule and gradually extends until it forms a flat, wart-like growth with a red elevated margin. Dry crusts are apt to cover its surface, and on their removal a bleeding rough surface is evident. Miliary abscesses are seen in the softened edges, from which and from the surface of the growth a muco-purulent discharge exudes. Although the conjunctiva may be injected, swollen, and granular, it is not involved further in the pathologic process. The disease is caused by an organism belonging to the genus "*oidium*," the spores of the fungus finding entrance owing to the injury of the skin surface. The affection may be mistaken for epithelioma, tuberculosis, or syphilis, and is differentiated by the clinical appearances and by an examination of the secretion from the miliary abscesses which will reveal the organisms. From the ocular standpoint the disease has been well described in this country by Casey A. Wood and W. H. Wilder.

Treatment.—This should consist of excision of the diseased areas, the application of the X-rays, and the internal administration of large doses of iodid of potassium. Ectropion may occur and may need a plastic operation for its relief (Wilder).

Hordeolum, or sty, consists of a localized, suppurating inflammation of the connective tissue in the margin of the lid or of one of the glands of the follicles of the cilia (Zeiss's glands). This may remain a tender, circumscribed swelling, which becomes invested with a yellow cap, indicating suppura-

tion, or it may cause considerable pain, with edematous swelling of the entire lid and chemosis of the conjunctiva. It is known by the name *hordeolum externum*, to distinguish it from a *hordeolum internum*, which is the result of suppuration of a Meibomian gland. Some people are subject to a mild type of styes which appear in the form of superficial pustules along the margin of the lid. A characteristic feature of hordeolum is its tendency to recur, and a single stye, or several at a time, may appear again and again for many weeks. Driving in the cold or dust and the strain of uncorrected ametropia predispose to this disorder. Frequent "attacks" of styes indicate derangement of health, and are especially associated with constipation and menstrual irregularities. Girls about the age of puberty are commonly affected.

Treatment.—A stye sometimes may be aborted by the vigorous application of a hot boric acid lotion or an ointment of the red or yellow oxid of mercury; the same end is obtained by painting the inflamed surface with collodion. In the event of failure, suppuration should be encouraged by repeated applications of small compresses steeped in hot water, and on the earliest appearance of pus a deep incision should be made through the base of the swelling, parallel to the edge of the lid.

Exanthematous eruptions on the eyelid are found during the course of various of the eruptive fevers. The pustules of small-pox, if they appear upon the eyelids, form by preference at the commissures, and in connection with the follicles of the eyelashes. The subsequent pitting from loss of tissue may cause considerable disfigurement.

Sometimes a pustule declines to heal and forms a chronic *post-variolous ulcer*. *Vaccine vesicles* (vaccine blepharitis) may form on the lid-margins from accidental inoculation—*e. g.*, with the finger-nail previously in contact with a vaccine-pox or vaccine virus. The vesicles may develop into a severe ulcer, and the bulbar conjunctiva may be involved.

Eczema of the lids, independently of that variety which is located upon the ciliary margin and which is one of the forms of blepharitis, may appear upon the general cutaneous surface of these structures, usually in association with its pres-

ence elsewhere on the face and scalp, and is seen in the *erythematous*, *vesicular*, and *pustular* varieties.

Eczematous eruptions upon the lids are also associated with inflammations of the cornea and conjunctiva, and arise under the influence of prolonged bandaging. Atropin, when it produces conjunctivitis (see page 293), may cause an eczema of the lids and surrounding face.

Treatment.—This depends upon the character of the eruption. If this is vesicular, a useful application is a drying powder composed of starch, oxid of zinc, and camphor; if crusts have formed, these should be removed with as little bleeding as possible and with the aid of an alkaline solution, maceration of the epidermis being avoided, and one of the following ointments employed: Plain oxid of zinc, or equal parts of oxid of zinc and vaselin to which 20 grains of calomel have been added; or subnitrate of bismuth in an ointment. Itching is relieved by the application of *lotio nigra* followed by zinc ointment. If the disease assumes a chronic type, some preparation of tar (*pix liquida* or *oil of cade*) may be used. Good results follow the use of aristol ointment, both in subacute and chronic cases.

As constitutional remedies, quinin, iron, and strychnin are recommended, and arsenic if the type is chronic. Proper regulation of diet, an occasional saline laxative, and good hygiene are important measures.

Herpes zoster ophthalmicus is a specific infectious, and possibly contagious, exanthem (Van Harlingen) characterized by an eruption of vesicles, situated upon inflamed bases, over the area supplied by two of the three branches of the ophthalmic, or first division of the trigeminus—viz., the frontal, through its supra-orbital and supratrochlear branches, and more rarely the nasal nerve.

Neuralgic pain, heat, and redness of the skin precede the vesicles, which, varying in size from a pin's head to a split pea, appear in distinct crops or coalesce in irregular patches. At first they contain a clear yellow fluid, later becoming turbid, until at the end of a week or more they dry up, and the brown scabs drop off, leaving beneath decided and often disfiguring scars.

The disease may be mistaken for erysipelas, from which it should be distinguished by the acute neuralgic pain and the formation of the vesicles in the course of a given set of nerves.

Serious involvement of the eye itself, by the formation of blebs upon the cornea, and by inflammation of the iris and ciliary body, is often associated with the disorder. More or less conjunctivitis is always present. The blebs on the cornea rupture and form ulcers, which leave permanent scars, and the iritis and cyclitis may pass on to a destructive inflammation of the deeper coats of the eye (ophthalmitis). Atrophy of the optic nerves and paralysis of the oculomotor and of the superior oblique have followed ophthalmic herpes; a form of parenchymatous keratitis which precedes by several days the cutaneous lesions of herpes has been reported (Terrien).

Inflammation of the tissues of the eye is most apt to occur when the nasal branch is affected, and the vesicles extend to the tip of the nose, because from this branch, through the lenticular ganglion, arise the nerves supplying the iris, ciliary body, and choroid. This is not an invariable rule, and destructive disease of the eyeball may appear even when the nasal branch is not involved. A severe and most intractable neuralgia often remains after the subsidence of the eruption.

Herpes zoster ophthalmicus is more frequently seen among elderly people of feeble nutrition than among adults and young children, but the latter may be attacked even in the absence of constitutional depression.

Treatment.—The disease runs an acute course and tends to spontaneous recovery in two or three weeks. Locally, anodynes are useful—lead-water and laudanum, weak carbolic acid lotions, and preparations of belladonna. Ichthyol ointment is valuable. Severe pain must be mitigated by opiates and morphin hypodermically, while the best constitutional remedies are full doses of quinin and iron, and later arsenic. The postneuralgic pain may be relieved by croton chloral hydrate in doses of 5 to 10 grains every four hours, and by the use of a mild galvanic current. If conjunctivitis, keratitis, iritis, or cyclitis arises, this requires the treatment directed

to the relief of such conditions, which is detailed in the special sections devoted to their consideration.

Herpes Facialis of the Lids.—Occasionally one or several groups of herpes vesicles develop upon the eyelids. The lesions usually appear in the form of a small cluster or a coalescent patch. The lid is swollen, reddened, and the disease gives rise to a burning and itching sensation. The lower, more commonly than the upper, lid is affected.

Treatment.—The best application is ichthyol ointment, and under its influences the lesions rapidly disappear. The associated conjunctivitis should be treated with the usual applications—boric acid and argyrol.

Blepharitis is the term applied to the various grades of subacute and chronic inflammation of the border of the eyelid, which, for clinical purposes, may be gathered into two groups—*non-ulcerative* and *ulcerative blepharitis*. The former may be studied under several subdivisions:

1. **Hyperemia of the Lid-border** (*Hyperæmia Marginalis*; *Vasomotor Blepharitis*).—The margins of the lids have an unpleasant, slightly swollen, red appearance. Exposure to cold wind or any strain upon the accommodation causes a feeling of heat, followed by burning and lacrimation. The redness is caused by the passive congestion of the superficial blood-vessels. Scales or crusts are absent or but sparingly present.

2. **Simple Blepharitis** (*Seborrhea of the Lid-border*; *Blepharitis Ciliaris*; *Squamous Blepharitis*).—This variety depends upon an abnormal secretion of the sebaceous glands, and results in the formation of scales and crusts situated on the margin of the lids at the bases of the eyelashes, or adhering to them, and may appear in either a dry or a moist form. Removal of the hardened sebum exposes the skin, shining, red, and occasionally abraded. There is usually slight conjunctivitis. An accompanying seborrhea of the eyebrows and scalp may be present; both lids are invariably affected, and the patients complain of burning, inability to perform close work, and some dread of light.

Exposure to cold and dust and the use of the eyes quickly increase the congestion of the lids. If the disease is of long

duration or is subject to frequent relapses, considerable thickening of the lid-margins is evident, due to the inflammation surrounding the glands in the skin and tarsus.

The second, or *ulcerative*, form of blepharitis appears in several grades of severity as a special localization of—

Eczema upon the Lid-border (*Blepharitis Ciliaris* ; *Blepharitis Ulcerosa* ; *Psorophthalmia* ; *Lippitudo Ulcerosa* ; *Tinea Tarsi* ; *Sycosis Tarsi* ; *Ophthalmia Tarsi*, etc.).

(a) *Superficial Form (Marginal Eczema)*.—This resembles in general that variety which has been described as hyperemia of the ciliary margin. The patient suffers from “weak eyes” and from frequent attacks of redness and soreness of the borders of the lids, associated with the formation of crusts, small pustules, and ulcers at the roots of the lashes, without, however, seriously interfering with their nutrition or growth.

(b) *Solitary Form (Blepharo-adenitis Ciliaris, a name given by Arlt)*.—This is characterized by the appearance of a circumscribed area of thickening and redness of the lid-margin, upon which the cilia are matted together at their bases by the formation of thick yellow crusts. A single tuft of this kind may be present, or several on one lid-border ; the process is frequently unilateral, in this respect being unlike the squamous forms, which are bilateral. Removal of the crusts evacuates a few drops of thin pus from the surface of the ulcer which lies beneath, and the cilia, which usually come away with the scab, have swollen and thickened roots. Spots of eczema at the nares and in the hair of the scalp may be present at the same time, as well as disease of the lacrimal passages.

(c) *Pustular Form (Blepharitis Ciliaris Ulcerosa)*.—This manifests itself as an eczema of the lid-margins, in its worst types involving the four ciliary borders. Thick yellow crusts, which mat the eyelashes, form along the palpebral margins, covering deep ulcers which readily bleed, and which, often crater-shaped, pass inward to the tarsus.

The inflammatory process, if unchecked, seriously interferes with the nutrition of the lashes and the edges of the eyelid. The former become stunted, curled, misplaced (*trichiasis*), or

drop out, and may be entirely absent (*madarosis*, *tylosis*). The latter assume a rounded shape, are swollen, reddened, thickened, slightly everted, and deprived of cilia (*lippitudo*, or "blear eye," *hypertrophic blepharitis*), and if the punctum lachrymale is displaced or closed, an overflow of tears adds to the discomfort of the patient.

It is not always possible thus sharply to separate the various types of blepharitis, as they often shade one into the other; nor is it always safe to decide between those which arise from glandular hypersecretion and those which are due to eczema. After the cure of an ulcerative variety, small scales may form resembling the simple or squamous type, while the latter may also lead to, or be associated with, ulcerations.

Terson suggests a classification of affections of the lid-margins from the dermatologic standpoint. He would distinguish two main groups, the suppurative and the squamous. The former, for the most part, includes affections of the hair-follicles and of the surrounding tissue—that is to say, either a *folliculitis* or a *parafolliculitis*. He regards ulcerative blepharitis as a process analogous to sycosis. The squamous form of blepharitis he classifies with seborrhea.

Etiology.—In the majority of instances blepharitis is a disease of childhood, and is common near the age of puberty; the aggravated forms, especially those resulting in chronic changes in the ciliary margins, are frequently seen in adults as the result of neglect. The malady may follow in the wake of an exanthem, particularly measles, and finds many subjects among children of strumous habit, with blond hair and pale complexion. The usual presence of considerable degrees of ametropia has led to the belief that this causes blepharitis (Roosa). There is no doubt that it aggravates and fosters the condition.

Of considerable importance in the origin of this affection are inflammations of the tear-sac, stricture of the nasal duct, and obstructive disease of the posterior nares, although it may be difficult, in individual cases, to decide whether the blepharitis has caused the closure of the lacrimal passages, or whether this has developed the blepharitis. Finally, some instances

appear to arise from an abnormal and probably congenital shortness of the lids (microblepharon), resulting in their insufficient closure during sleep (Fuchs).

Staphylococci are found in the pustules. Stubborn varieties may depend upon eczema seborrhoicum of the face; rarely the trichophyton fungus is found (*blepharitis trichophytica* of Mibelli). According to Raehlmann, the demodex folliculorum may cause the disease (*blepharitis acaria*). It is, however, a not uncommon inhabitant of the normal eyelid. *Favus*, in the form of dirty, yellowish-white crusts, occasionally appears upon the eyelids, and may be mistaken for blepharitis. Microscopic examination of the crusts would reveal the mycelium and the conidia.

Treatment.—This differs with the type of the disease, but in all cases the refraction of the eye should be ascertained and any anomalous condition corrected with suitable glasses. This will often cure an ordinary hyperemia of the lid-margin, but if it is not sufficient, in addition to soothing lotions, the daily use of an eye-douche is most serviceable, employed as follows:

A suitable vessel, to which is attached a rubber tube having at the lower end a small tin arrangement, containing many perforations like the rose of a watering-can, is filled with water of a temperature of 68° F., and held a short distance above the head, the water being allowed to play for several minutes upon the closed eyelids. The douche may be made more acceptable by the addition of a little *eau de cologne* or alcohol. This method, recommended by Koenigstein, is most efficacious. Stimulating salves do not yield good results in this variety, but the edges of the lids may be anointed with almond oil or vaselin.

In the cases classified among the seborrheas all crusts and scales should be removed by means of alkaline solutions (bicarbonate or baborate of soda, gr. viij-f $\overline{3}$ j) or with a 5 per cent. solution of chloral (Gradle), and one of the following ointments applied once or twice daily: yellow oxid of mercury (gr. j- $\overline{5}$ j), zinc ointment, or the salve advised by Gradle (milk of sulphur and resorcin, 3 per cent.).

Great care must be exercised to remove the crusts from all

the ulcerated varieties, either with the lotions which have been mentioned or, after softening, with forceps, before the application of any salve. Red or yellow oxid of mercury or dilute citrine ointment is suitable; ichthyol (2-10 per cent. of the ammoniacal salt) is also advised.

In chronic cases all loose cilia should be extracted with epilating forceps, and any deep ulcers should be touched with the point of a crayon of nitrate of silver, or penciled with a solution of the same drug, or treated with a mixture of corrosive sublimate in glycerin (1 : 100 to 1 : 30—Despagnet). In severe forms, or when it is desirable to try other remedies, diachylon ointment (15-240 grains of vaselin), boric acid ointment (10-100 grains), or aristol ointment (15-150 grains) will be found useful. Fridenberg recommends expression of the lid-margins in order to remove the pathologic secretion from the glands and ducts. Picric acid (0.8-1 per cent.) in glycerin has been advised (Fage).

If the lacrimal passages are obstructed, they must be rendered patulous, and in all cases the anterior and posterior nares should be explored for disease.

The constitutional remedies include iron, quinin, and, if struma is present, cod-liver oil and lactophosphate of lime, with iodid of iron or syrup of hydriodic acid.

Blepharitis may be a mild affection and yield readily to treatment; or it may be stubborn, and require constant attention and frequent change in local measures to prevent deformities in the lid-margins.

Phthiriasis (blepharitis pediculosa) occurs when the pediculus pubis or crab-loose forsakes its seat of predilection and finds a habitat among the eyelashes. The cilia appear sprinkled with a fine dark powder—the eggs of the parasites—which are usually found partially buried, head foremost, in the hair-follicles. There are some itching and redness. The affection in most instances has been observed in children. The lice may be removed by the application of blue ointment or a careful penciling with a strong bichlorid solution.

Syphilis of the Eyelids.—Syphilitic affections of the eyelids exist either as the primary sore or as secondary or

hereditary manifestations. A chancre usually appears on the area included by the lid-borders and inner canthus, the tarsal conjunctiva and the cul-de-sacs (deBeck). The lesion begins as a pimple which gradually develops into a characteristic, somewhat saucer-shaped ulceration, with rather rounded edges and indurated base. The lymph-glands in front of the ear and at the angle of the jaw are enlarged. Contagion has often occurred by the application of the lips or tongue of an individual suffering from mucous patches in the mouth—as, for instance, in the act of kissing; or by the filthy practice of attempting to remove a foreign body with the tip of the tongue. Soiled fingers have also carried the contagion.

It is possible to mistake the affection for a sty, suppurating chalazion, ulcerated tear-sac, vaccine ulcer, or small rodent ulcer.

Treatment.—Locally, the ulcer may be dressed with black or yellow wash. As soon as positive secondary manifestations are sufficiently evident to settle the diagnosis, the ordinary antisiphilitic remedies should be exhibited.

The lesions of *secondary syphilis* upon the eyelids require no special description.

Among the later manifestations *gummas* of the skin of the lid, which break down into ulcers,—so-called *tertiary ulcers*,—are described.

A papular eruption may appear upon the eyelids of children, the subjects of hereditary syphilis, shortly after birth. A form of blepharitis, characterized by sharply ulcerated spots, has been described as the result of hereditary syphilis, and in subjects of this dyscrasia absence and falling-out of the eyelashes have been seen. The latter condition also arises during secondary syphilis.

Tumors and Hypertrophies.—A variety of growths, cystic and solid, are found upon the eyelid and its border. Along the latter, *warts* or *papillomas* are common. These are benign, except when in elderly persons, through irritation, they may take on an epitheliomatous nature. They should be cut off and their bases should be cauterized. In place of the ordinary elevated wart (*verruca*) a flat variety of the growth,

which in elderly persons may be pigmented, often develops (*keratosis senilis pigmentosa*). Superficial, wart-like processes situated upon the intermarginal area of the lids have been described by Birch-Hirschfeld (*acanthosis nigricans*).

Small clear *cysts* are common along the ciliary margin, often giving rise to considerable irritation. They should be punctured.

A reddish, wart-like mass may occur at the mouth of a Meibomian gland-duct. This is to be treated like an ordinary wart.

Angiomas (nevi) are congenital growths, and exist either as bright-red spots or in the form of elevated bluish, somewhat lobulated, *cavernous* growths, which may assume large proportions and extend from the lid to the forehead and temple. These cavernomas become turgid, purplish in color, and

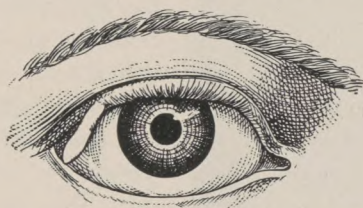

FIG. 77.—Cornu cutaneum of the upper eyelid (from a patient in the Jefferson Medical College Hospital).

apparently increase in size if the child cries. They should be dealt with early in their existence, lest they spread into the orbit. In a patient under the author's care a tumor of this character extended to the apex of the orbit and involved the lacrimal gland. A tumor occupying the upper surface of the tarsus, soft in consistence and bluish in color, has been noted in the eyelid of babies. Clinically it may be mistaken for a cavernoma, but examination after removal, which is usually accomplished without difficulty by an ordinary dissection, shows, as in Arnold Knapp's specimen, that it is composed of open spaces containing blood, which are lined with large endothelial cells, similar cells occupying the intervening regions.

That operative interference should be practised which prom-

ises the least subsequent deformity to the lid. When small, they may be excised or cauterized with nitric acid; if of a larger variety, their blood-vessel structure may be destroyed with galvanocautery needles; or *electrolysis* may be tried, three gold-plated needles attached to the negative pole being inserted in various positions in the nevoid tissue, while the positive pole is attached to some distant point—for example, the arm. The *séance* should last from ten minutes to half an hour, according to circumstances. Injections of liquor ferri subsulphatis are not to be recommended. It is possible some-



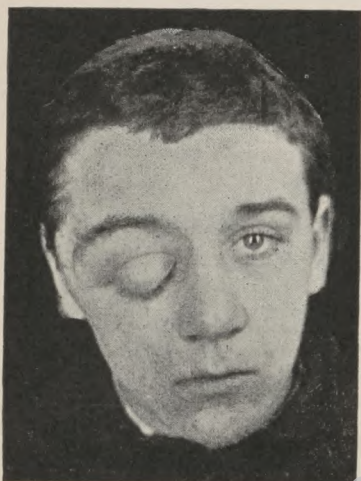

FIG. 78.—Neuroma of the right upper eyelid and adjacent temporal region (from a patient in the Philadelphia Hospital).

times to excise large cavernous angiomas, and if there is not sufficient skin to cover the defect immediately, to accomplish this subsequently by skin-grafting. Indeed, excision by an ordinary dissection, if it can be accomplished without too great loss of tissue, is a desirable method of treatment. In infants, however, the danger of shock and hemorrhage is great.

Occasionally ulceration occurs in an angioma and is followed by serious hemorrhage.

A disease characterized by an increase in the volume of the skin of the lid, which becomes folded and falls over its margin, but appears atrophic and may be transiently red, like the color of the cheek, has been described by Rohmer and others, and to it the name *angiomegaly* has been given. It symmetrically affects the upper lids, and has been attributed to a structural or functional anomaly of the vascular system.

Cutaneous horns (fibroma; molluscum fibrosum) occur as connective-tissue new growths, either sessile or pedunculated,

sometimes associated with numerous similar tumors elsewhere on the body.

Neuromas, of the plexiform variety, and *lipomas* are benign growths which should be removed by careful dissection. The latter growth sometimes appears in the form of an extensive accumulation of fat in the connective tissue of the lid, causing it to droop over the cornea, and produces the condition to which the name *ptosis lipomatosis* has been given. The mass should be dissected out, but complete mobility of the lid is not always regained, owing to failure in the power of the levator palpebræ. *Fat hernias* of the upper lid have been described by Schmidt-Rimpler, as the result of a congenital extension of the orbital fat through a defect in the orbicularis muscle.

Rare forms of benign tumors are *adenoma* of the sweat-glands and their follicles, *adenoma* of the Meibomian glands (Knapp), *papilloma* of the ciliary border, and *enchondroma* of the tarsus.

Xanthelasma (*xanthoma*) is a connective-tissue new growth, with fatty degeneration, usually seen in the form of narrow, semicircular patches, most common upon the upper eyelids, although all four lids may be affected. The patches are yellow or buff-colored, and on a level with the surrounding skin, or slightly raised above it.

Excision, if this may be performed without producing ectropion, is the simplest method of treatment, but often yields unsatisfactory results, inasmuch as the xanthelasma reappears in the region of the excision. Electrolysis has also been recommended and often produces good results. The application of trichloroacetic acid to small xanthelasma patches has been commended. The growth produces no irritation.

Chalazion (*Meibomian Cyst; Tarsal Tumor*).—This is a small tumor due to a chronic inflammation of a Meibomian gland and the tissue which surrounds it. The growth begins by retention of the secretion of the Meibomian gland, followed by a peri-adenitis and destruction of the tarsal cartilage, with passage of the tumor toward the conjunctiva (*internal chalazion*) or to the skin (*external chalazion*). Usually the

process is a *chronic* one; sometimes it assumes an *acute* nature, and there is moderate inflammatory reaction. A chalazion may form in the excretory duct of a Meibomian gland, and then projects in a nipple-like body from the edge of the lid. Chalazia may be single or multiple, and in severe cases recurrences may be frequent until a chronic infection of the Meibomian glands and alteration of the tarsal cartilages take place. To this condition Weymann has given the name *tarsadenitis Meibomica*. In association with nasal ozena an affection of the Meibomian glands has been described in which they become chronically inflamed and pus, containing the ozena bacillus, exudes from their ducts.

Cause.—The cause of chalazia is not known, although Deyl and Hála maintain that they represent an infectious, bacterial process, the active bacilli being identical with xerosis bacilli. They may be associated with inflammation of the border of the lid and stoppage of the duct of the gland. Individuals affected with these growths not infrequently have ametropic eyes, especially when there is a tendency to recurrence in crops, like stytes. They are more common in adolescence than in youth, childhood, or in old age.

Symptoms.—The tumor grows slowly, unless it is of the acute type, and forms a firm swelling attached to the tarsus. The skin usually is freely movable over it; on the conjunctival surface a discolored patch marks its position. Suppuration may take place in the growth.

A so-called acute chalazion may be mistaken for a styte, from which it is to be distinguished by the more circumscribed character of the inflammation, and by the fact that the styte points in the edge of the lid; and a chronic chalazion for a sebaceous cyst from which it may be differentiated by the firmness of its attachment to the tarsus. A chalazion, a small sarcoma of the lid, and even a beginning glandular carcinoma have been confounded.

Pathologic Anatomy.—A microscopic examination reveals a collection of cells, the majority of which are of the small round variety, having their origin in the acini of the Meibomian glands. Sometimes large multinuclear (giant-) cells are

evident, though inoculation experiments have shown that these are not tubercular in type. The central part of the growth later undergoes a mucoid or colloid degeneration, and a cavity appears, which is filled with a cloudy fluid. There is no true capsule, and there are consequently no characteristics of a true cyst.

Treatment.—It is sometimes attempted to produce resolution by the inunction over the swelling of a resolvent ointment (yellow oxid of mercury, 2 grains to 1 dram of vaselin or lanolin).

The skin should first be prepared by frequent applications of hot water.

The only radical measure is removal by means of an incision, according to the method described on page 746. The eyes of patients who suffer from chalazia are usually ametropic and suitable glasses should be adjusted.

The malignant growths which appear upon the eyelids are *sarcoma*, *carcinoma*, in the form of *epithelioma* or of *rodent ulcer*, and *lupus*.

Sarcoma occurs as a primary tumor in both upper and lower lids, about 50 cases being on record, and usually is seen in children. According to Veasey, who, with Wilmer, has analyzed the literature, the youngest subject was seven months old and the oldest seventy-six years. At first the growth is slightly elastic, and the skin moves over it freely, but the tendency is to rapid growth, ulceration, and involvement of the orbit. The various types of sarcoma have been seen in this region, both pigmented and non-pigmented, and the tumor has been known to follow a contusion.

An early removal of the growth is urgently indicated, but even then there may be local return or metastasis.

Carcinoma of the eyelid often appears in the form of *rodent ulcer* (Jacob's ulcer), which is a type of epithelial cancer, being, according to F. H. Montgomery, practically a superficial carcinoma of the tubular variety. It is characterized by slow ulceration and non-involvement of the neighboring lymph-glands, and is usually seen in elderly people.

The growth begins as a pimple, over which a crust appears.

Gradually an ulcer forms, which slowly spreads with indurated and elevated edges, and, if unchecked, involves all the tissues and destroys the eyeball. Often many years elapse before the ulcer attains any considerable size. The most common point of origin is the inner end of the lower lid.

The slow growth and absence of lymphatic involvement, together with the age of the patient, suffice to distinguish rodent ulcer from a tertiary syphilitic sore.

It may be confounded with lupus, but the latter occurs in younger subjects, is more inflamed and less indurated, the

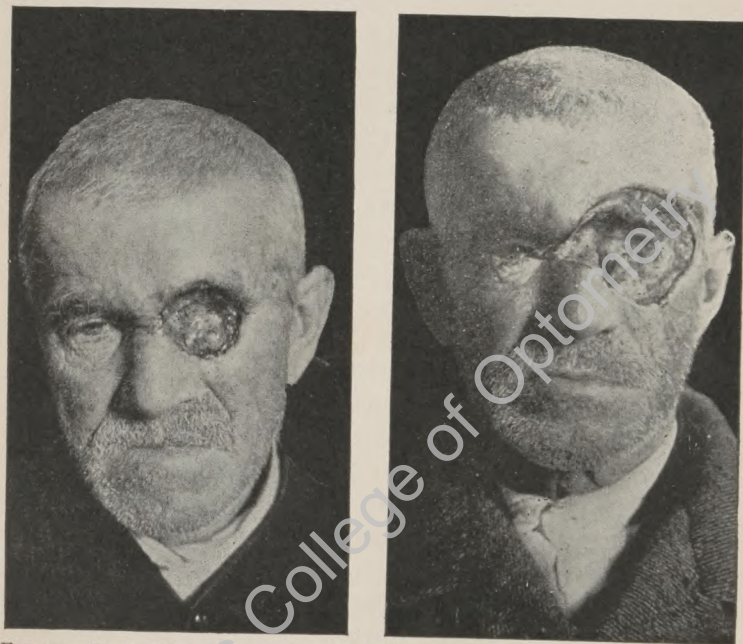

FIG. 79.—Destruction of eyeball and orbital tissues by a rodent ulcer: five years between the two stages (from a patient in the Philadelphia Hospital).

ulcerations proceed from many points, and are generally associated with lupus elsewhere in the body.

Instead of rodent cancer, an *epithelioma* with the ordinary clinical characteristics may attack the eyelid (Fig. 82). *Glandular carcinoma*, having its point of origin either in the Meibomian or in Krause's glands, is a rare form of cancer.

Treatment.—Certain local remedies, as aristol, chlorate of potassium, and injections of pyoktanin, have been recommended. If the disease is advanced, Canquoin's paste, chloroacetic acid, scraping, and the actual cautery have been employed to check the ulceration.

In recent years great advances in the treatment of the various malignant growths of the eyelids have been made, especially in the application of the X-rays.

At the author's request, Dr. Henry Pancoast, Chief of the X-ray Department of the Hospital of the University of Penn-

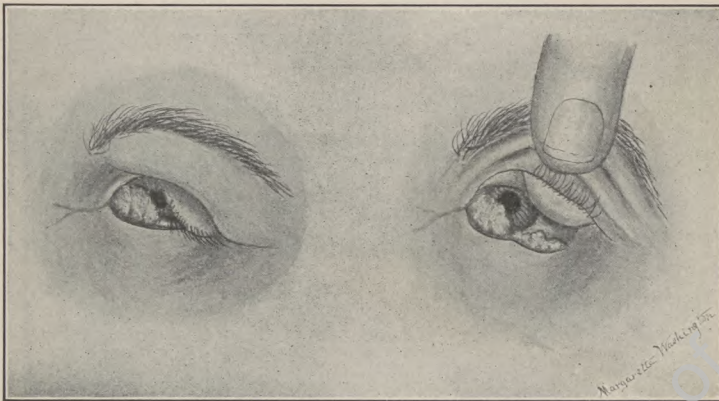

FIG. 80.—Epithelioma of eyelid encroaching on eyeball (from a patient in the Philadelphia Hospital).

sylvania, has prepared the following directions, which will be found useful:

An important consideration in X-ray applications in the neighborhood of the orbit is the possible injury to the eye that may result from the exposures. Ulceration and opacity of the cornea, severe conjunctivitis, edema of the conjunctiva and lids, and optic neuritis have been noted. The eye should always be carefully protected.

Epitheliomas involving the lids are frequently troublesome and obstinate, because there is a tendency to allow too little exposure to the rays lest the eye be damaged, or sufficient treatment cannot be given on account of the danger of injuring

the ocular coats. If the growth overlies the eyeball, cocaine may be introduced, and then a hard-rubber, ivory, or metal eye spatula may be inserted under the lid. All the surrounding healthy parts should be covered by an impenetrable protective. The quality and quantity of rays used are most important. The tube should be soft, such as one which has a resistance equal to 1 or $1\frac{1}{2}$ inches of spark-gap, and it should be placed as near to the area as possible. A current of 1-3 milliamperes may be used in the secondary. With the aid of a mechanical spring-interrupter, the average duration of each exposure should be from five to ten minutes. On account of the latency of X-ray effects, many operators advise giving the exposures in series. Four or more applications are made on successive days, and then an interval of several days follows before the next set of exposures is given. With such a technique, the necessary number of applications does not entail much danger to the eye. At the same time it should be borne in mind that preliminary partial or complete excision should be performed whenever possible, and not inconsistent with good cosmetic results.

Lupus vulgaris is a cellular new growth composed of variously shaped, reddish tubercles, which usually terminate in ulceration and extensive cicatrization. As this disease commonly appears on the face, it may also involve the eyelids.

The process begins in youth, often before puberty, and is slow in its course. The ulcers are apt to start from a number of points which coalesce; their edges are soft, and the discharge is offensive. *Syphilitic ulcers*, on the other hand, are deeper, more excavated, with harder margins, and their course is more rapid.

Treatment.—Local application of caustic paste, erosion with a curet, and the actual cautery have been employed, and, at one time, injections of tuberculin.

Lepra.—Leprosy attacks the eyelids very frequently. According to Lopez, two-thirds of those affected with this disease suffer from lesions in this region. These consist of anesthetic patches of color slightly different from that of the surrounding integument, tubercles, loss of the eyelashes and

eyebrows, and ectropion and entropion, the former occurring with extraordinary frequency.

Xeroderma Pigmentosum.—According to Greeff, the ocular affections in this disease are found both on the skin of the lids and the mucous membrane of the eye. The earliest evidences of the disease appear on the face, and particularly on the lids. After certain irritative symptoms, an atrophic process develops with areas of pigmentation, and even in the early stage of the disease the cilia fall out and disappear. Later, elevations of a warty appearance develop, the epithelial processes of which extend inward and become true carcinomas. The disease may occur in childhood as well as in adult age, and it is interesting that even in youth carcinoma may develop. Ordinary therapeutics is unavailing. The carcinomatous tumors may be removed if they are not too numerous.

Elephantiasis Arabum, a chronic hypertrophic disease of the skin and subcutaneous tissue, has appeared in the upper eyelid in consequence of an injury, but may also be congenital. According to Cirincione, a distinguishing feature of true elephantiasis of the lids is that at least two lids are involved, and generally four of them. Repeated attacks of erysipelas have etiologic importance. *Elephantiasis telangiectodes*, or that disease which consists in a hypertrophy of the skin and connective tissue, together with fatty tissue and distended vessels, occurs in the upper eyelid as a congenital affection.

Tarsitis, or inflammation of the tarsus, is usually syphilitic in origin, and presents great thickening of the tarsus, owing to diffuse gummatous infiltrations (Fig. 81). As a rule, it is chronic in course; in rare instances an acute form has been described. As an idiopathic affection, the disease resembles a chronic marginal blepharitis, with the formation of crusts and ulcers at the mouths of the hair-follicles, but differs from the latter condition by the presence of considerable thickening and induration of the tarsus. Alteration of the tarsus, owing to chronic infection of the Meibomian glands, may arise and has been referred to. Suppurative tarsitis has occurred.

Treatment.—If syphilitic, tarsitis is amenable to the ordinary remedies; if idiopathic, much the same treatment described in connection with chronic blepharitis is applicable, especially the use of resolvent ointments.

Blepharospasm, or an involuntary contraction of a por-

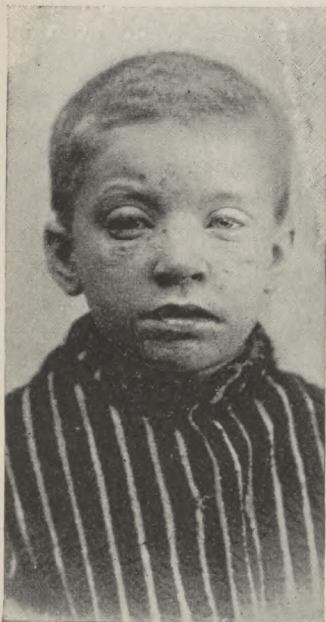

FIG. 81.—From a photograph of a patient with syphilitic tarsitis under the care of Dr. Randall, in the Children's Hospital.

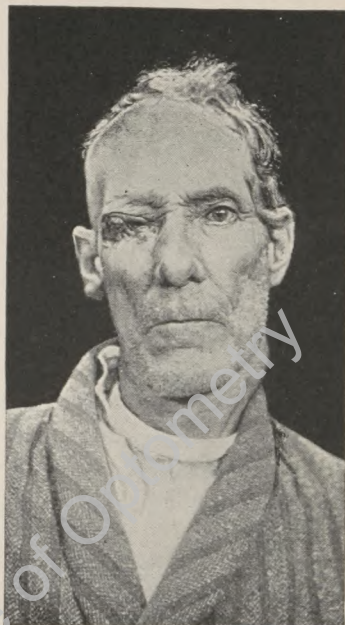

FIG. 82.—Epithelioma of the eyelid (from a patient in the Jefferson Medical College Hospital).

tion or the whole of the orbicularis palpebrarum, appears as either a *clonic* or a *tonic* cramp.

The former variety, in its simplest forms, consists in a twitching of a few fibers of the muscle, most commonly in the lower lid, very annoying, and often the cause of undue alarm. It arises from the strain of ametropia, prolonged eye use, and deficient amplitude of accommodation.

The *treatment* comprises the prescription of glasses and a general tonic, a very suitable one being an elixir of quinin,

iron, and strychnin, provided the last remedy does not aggravate the affection, in which case it may be omitted from the combination. In stubborn cases fluid extract of gelsemium will afford relief. Conium internally, and the extract locally, have been recommended.

Children are often affected, especially during their early school years, with undue winking of the eyelids, associated, at times, with jerky movements of the facial and other muscles. This form of nervous disorder is designated by Weir Mitchell "*habit chorea*."¹ Almost invariably blepharitis, follicular conjunctivitis, and errors of refraction and heterophoria will be found as exciting causes. Suitable glasses and appropriate local remedies, together with the exhibition of Fowler's solution, will usually bring about a cure.

Tonic cramp of the orbicularis follows the introduction of foreign bodies into the eye, the presence of inflammations of the cornea and conjunctiva, and fissures at the angles of the lids.

More rarely a persistent lid cramp occurs, without obvious cause, and is unrelieved for weeks and even months. When the eyes are finally opened, there may be temporary blindness, without corresponding ophthalmoscopic changes; or permanent loss of vision, with gross lesions in the eye-ground.

Tonic cramp appears to be a form of reflex action, arising through irritation of the peripheral trigeminal filaments. The blindness which has been observed in certain instances has been explained as cortical in nature, owing to the long absence of peripheral stimulation, or as an example of the "forgetting volition" of the sensory perceptions, analogous to the suppression of the image in alternating strabismus (Samelsohn). If gross changes appear, these have been explained by pressure of the closed lids upon the ball.

The *treatment* demands the removal of any peripherally exciting cause—fissure, foreign bodies, phlyctenules, etc. Hypodermic injections of morphin have been used to control the trigeminal irritation, and in severe cases section of the supra-orbital nerve has been performed. Conium and gelse-

¹ Gowers gives the name "*habit-spasm*" to the same affection.

mium in the form of the fluid extract may be tried. They should be pushed to the point of tolerance.

Ptosis (*blepharoptosis*) is that condition in which the upper lid droops entirely or partially over the eyeball, and cannot be voluntarily raised. It is either congenital (page 204) or acquired by reason of the development of fatty or other accumulations in the connective tissue of the lid (page 219), or it arises from paralysis of the oculomotor nerve; in rare instances from lesion of its cortical center. Ptosis also occurs



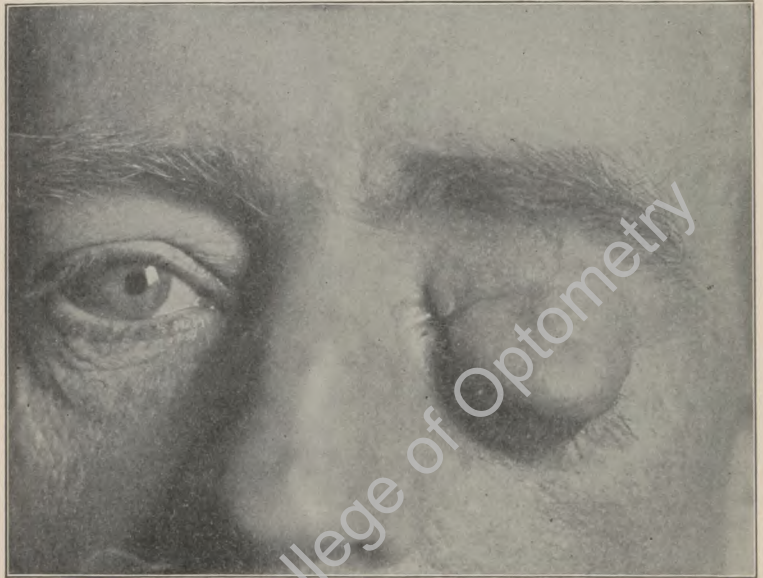

FIG. 83.—Ptosis with edema of tissues, the result of laceration of the lid.

as the result of injury of the levator. In some cases of unilateral congenital ptosis, usually on the left side, while the eyelid cannot be voluntarily raised, it is elevated when the jaw is moved during eating (contraction of the levator in association with the external pterygoid) (see also Ocular Palsies).

Treatment.—The medicinal treatment calls for the exhibition of those remedies which control the supposed cause of the palsy—mercury and iodids in syphilis, salicylic acid in rheumatism.

The surgical treatment will be found on page 748.

Blepharochalasis, or relaxation of the skin of the lid, due to atrophy of the intercellular tissue, has been described by Fuchs and other writers, and may be remedied by excising appropriate portions of the relaxed tissue and uniting the cut edges with sutures.

Lagophthalmos, or an inability to close the eyelids, is either paralytic or non-paralytic, and usually results from paralysis of the facial nerve, as in Bell's palsy, but also occurs in tumors of the orbit, exophthalmic goiter, and staphyloma. The highest grade of lagophthalmos appears as a congenital defect (page 202).

The chief danger of the affection is ulceration of the cornea from exposure, rendered all the more certain should disease of the trigeminus also exist.

Treatment.—In paralytic lagophthalmos the primary cause of the affection must be treated: in the non-paralytic varieties, and in any form in which the vitality of the cornea is threatened by its exposure, the operation of tarsorrhaphy may be employed (see page 752).

Symblepharon,¹ or a cohesion between the eyelid and the ball, may be complete or partial, acquired or congenital (page 203). The most usual causes are injuries, especially burns with acids or lime. Symblepharon also follows diphtheritic conjunctivitis, trachoma, pemphigus, and occasionally purulent conjunctivitis; but the shortening of the conjunctival sulcus, which occurs by a species of drying of the conjunctiva, presently to be described, must not be confounded with a true symblepharon. The attachment may be merely slight bands between the conjunctival surface of the lid and ball, or, in the more complete cases, the cornea may also be involved in the cicatricial union, and vision be seriously disturbed. The lower lid is most usually involved in the process; the upper may also participate (Fig. 84).

Ankyloblepharon, or that condition in which the borders of the two lids have grown together, may be congenital or

¹ Symblepharon really belongs to diseases of the conjunctiva, but is conveniently inserted in this place.

acquired, and, like the preceding affection, partial or complete.

The same causes which originate symblepharon are here active, and varieties are described in which the union takes place, not by a growing together of the lids, but by the organization of a membrane, the result of croupous conjunctivitis.

Blepharophimosis is the name given to that condition which arises through a contraction of the outer commissure of the lids, and results in shortening of the palpebral fissure.

It is commonly seen in cases of long-standing conjunctivitis with irritating secretions; for instance, in chronic conjunctivitis and in some of the forms of granular lids.

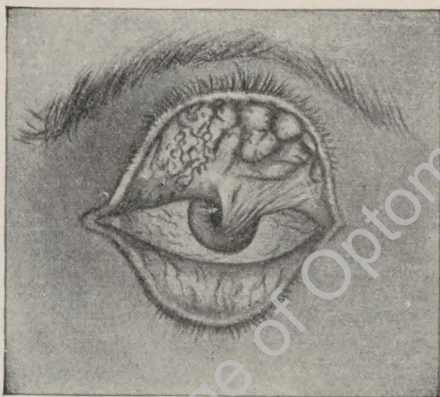

FIG. 84.—Symblepharon, the sequel of purulent conjunctivitis (from a patient in the Philadelphia Hospital).

Treatment.—After an injury, or during the course of a local disease, likely to result in one of these complications, scrupulous care must be exercised to avoid it. The formation of granulation tissue may be broken up with a probe, and it has been advised to place a piece of gold-beater's skin or the thin skin from the inner surface of an egg-shell (Coover) between the lid and the ball to prevent adhesions.

The surgical treatment of these affections is described on page 753.

Trichiasis; Distichiasis.—*Trichiasis* is that affection in

which the lashes are misplaced and turn inward against the eyeball; *distichiasis* is that condition in which incurved rows of supplementary cilia are developed from the intermarginal part, close to the opening of the tarsal glands.

The most usual causes of trichiasis are chronic inflammations of the lid-borders—blepharitis and granular conjunctivitis. Distichiasis, in rare instances, is congenital, or develops about the age of puberty, but occurs also as the result of the diseases named.¹ The cilia rubbing against the cornea produce constant irritation, and may lead to ulceration.

Treatment.—If not too numerous, the lashes having a faulty direction should be removed with cilium forceps, and when they grow again, the procedure repeated; their reappearance may sometimes be prevented by destruction of the hair-follicles by galvanopuncture. Other operations consist of strangulation of the roots of the incurved lashes by a subcutaneous ligature, excision, and the various modifications of single and double transplantation of the entire ciliary border (see chapter on Operation).

Alopecia of the eyelids, the loss of the lashes depending upon the fact that the patient, usually a hysterical girl, systematically pulls out the cilia, has been described by H. Gifford. The author has seen several cases. Sudden *turning gray of the eyelashes* has been recorded by Hirschberg after phlyctenular disease. The author has seen one case. *Premature grayness* of the cilia, sometimes temporary, has also been reported.

Entropion, or inversion of the lid, like trichiasis, is most commonly caused in an *organic* form by granular lids, and also follows essential shrinking of the conjunctiva and diphtheritic conjunctivitis. Entropion and trichiasis are often associated.

Two other varieties of entropion are described—*muscular* and *bulbar*. The former is sometimes present at birth from undue development of the orbicularis, and also occurs in a

¹ Raehlmann believes that trichiasis hairs, or "false cilia," are developed from the epithelial covering of the lid-margin in consequence of marginal blepharitis, the result of granular conjunctivitis.

spasmodic type, under the influence of conjunctivitis, keratitis, and foreign bodies; the latter is a falling-in of the lids when the eyeball is shrunken or absent.

Treatment.—The spasmodic varieties will usually subside if the exciting cause can be removed. Painting the lid with flexible collodion, which, by its contraction, draws out the inverted border, or fastening this with a strip of adhesive plaster, or pinching up a longitudinal fold of skin and muscle with a *serre-fine* and keeping it in place, occasionally changing the position of the instrument to avoid irritation, are methods advocated in the treatment of temporary entropion. The organic varieties of the disorder require one or other of the operations described on page 756.

Ectropion, or eversion of the lid with exposure of the con-

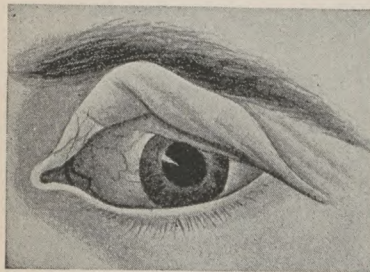

FIG. 85.—Ectropion of the upper lid, the result of an injury to the brow and subsequent caries of the margin of the orbit (from a patient in the Philadelphia Hospital).

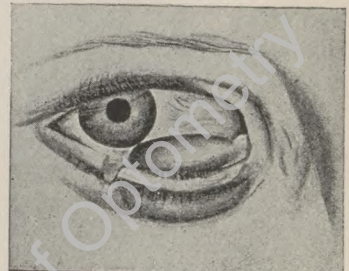

FIG. 86.—Ectropion of the lower lid, the result of a wound from the tine of a fork (from a patient in the Children's Hospital).

junctival surface, is either partial or complete. The disorder is divided into the *acute* or *muscular* and the *chronic* form, or that which results from organic changes.

Acute ectropion usually occurs in children with conjunctivitis and in diseases of the cornea with blepharospasm, when the lids, during examination, become everted and remain so until replaced. One form of partial muscular ectropion is produced by facial palsy.

The common causes of the second, or chronic, form of ectropion are wounds, especially such as are caused by dog-



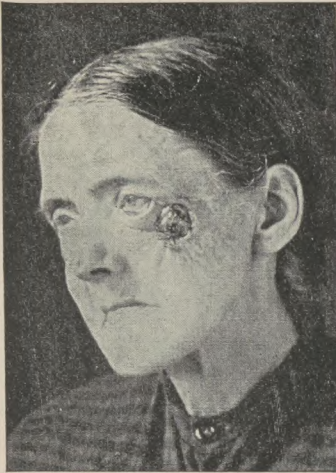

FIG. 87.—Ectropion of the lower lid, caused by caries of the malar bone (from a patient in the Philadelphia Hospital).

FIG. 88.—Ectropion of the upper lid from syphilitic periostitis of the orbit (from a patient in the Philadelphia Hospital).

bites, by laceration of the lid by a sharp instrument, by burns and subsequent cicatricial contraction, by chronic inflammatory conditions of the ciliary margin, by ulceration of the lids as in lupus, and by caries of the orbital border and malar bone. The lower lid is more frequently involved than the upper, but ectropion is also seen in the latter.

Treatment.—This varies with the type and degree of the ectropion. In the spasmodic forms simple replacement of the everted lids suffices; in slightly marked grades, with some eversion of the lacrimal punctum, the canaliculus should be partly slit, and, if necessary, the nasal duct should be probed. The organic

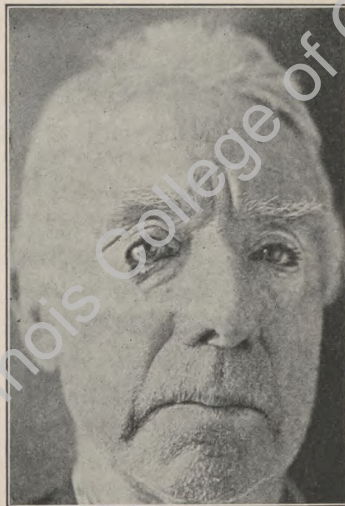

FIG. 89.—Ectropion of the lower lid with chronic conjunctivitis and blepharitis (from a patient in the Philadelphia Hospital).

types of the disorder require a plastic operation for the relief of the deformity (see chapter on Operation).

Certain diseases of the eyelids are comprised in a group of functional disorders of the sebaceous and sweat-glands.

Seborrhea, or that functional disorder of the sebaceous glands during which their secretion is altered and forms an oily coating on the skin, sometimes accompanied with crusts and epithelial scales, is also seen upon the eyelids. It is usually associated with a similar process in the scalp and eyebrow, and when specially localized upon the ciliary margins, creates one of the forms of blepharitis already described.

Treatment.—Proper hygiene, cod-liver oil, iron, and arsenic, removal of the accumulated sebum by frequent washings, and the application of sulphur and mercurial ointments comprise the most efficient methods of treatment.

Milium.—Milia, or small yellowish elevations, consisting of an accumulation of sebum within the distended but closed sebaceous glands, are common upon the eyelids. They often develop about the age of puberty.

They are caused by improper care of the skin, and may be connected with general constitutional disturbances, dyspepsia, and constipation. They should be opened with a knife or needle, and the contents evacuated.

Molluscum contagiosum (molluscum sebaceum) is a disease of the sebaceous glands (according to some authors, of the rete mucosum), characterized by the appearance of rounded papules, about the size of a pea, and of a waxy color. The eyelids are a favorite situation.

The disorder occurs chiefly among ill-nourished children, is believed by many to be contagious, and may arise as an epidemic in homes and asylums. According to some observers, the affection is caused by a parasite belonging to the class *coccidia*, and really is a form of contagious epithelioma. Muetze's investigations indicate that the "molluscum corpuscles" are the result of a degeneration of the epithelial cells caused by the contagion, the nature of which is uncertain.

Treatment.—Each molluscum should be incised and its contents forced out.

Ephidrosis (*hyperidrosis*), or an increased flow of sweat, has in rare instances been observed as a local disorder of the sweat-glands of the eyelids. In cases of unilateral sweating of the face the lids necessarily participate. *Retention cysts* of the sweat-glands, in the form of round, sharply circumscribed elevations, have been observed by von Michel.

Chromidrosis (*seborrhœa nigricans*), or the formation of a variously colored secretion from functionally disordered sweat-glands, is sometimes located upon the eyelids. It then receives the name of *palpebral chromidrosis*, and consists of a bluish-black discoloration, usually upon the lower lid, which is somewhat oleaginous and can be wiped away.

It is probably genuine in rare instances; in others it is believed to be either a fraud practised by hysterical subjects or due to the deposit of dust upon the surface of the skin affected with seborrhea. Young women are usually those affected.

The *treatment* should consist in general invigorating methods calculated to remove anemia, debility, or nervous disturbances. Locally, lead-water and glycerin are recommended.

Sebaceous cysts occur in the eyelids, most frequently in the outer part, and also in the eyebrow. In the latter situation they sometimes are deeply seated, tightly adherent to the periosteum, and may extend some distance into the orbit. *Dermoid cysts* are also found in this region. Their removal by an ordinary dissection is usually unattended with difficulty.

Injuries of the Eyelids.—Incised, lacerated, and contused wounds, edema, emphysema, and ecchymosis are the ordinary results of accidents and injuries to the eyelids.

Wounds.—The type of a wound depends largely upon the character of the implement which has inflicted it, and may vary from a simple and superficial incision to a deep cut which penetrates the tissues of the lid and injures the structures of the eyeball lying beneath. In like manner a laceration may be small and unimportant, or may be so extensive as to tear the eyelid from its attachments. Incised wounds in the line

of the direction of the fibers of the orbicularis result in the least visible scar, owing to the absence of gaping.

Treatment.—Accurate approximation of the edges of the wound should be secured with catgut or silk sutures, and scrupulous antisepsis should be followed. Even considerable laceration may heal with very little deformity if neat adjustment is secured.

Edema usually occurs as the sequel of a blow, owing to the loose connective tissue of the eyelids, which readily admits of distention.

Treatment.—The application of evaporating lotions, like dilute lead-water and laudanum, associated, if the swelling is great, with a pressure bandage, is a measure which will afford relief. If a general cause is at the root of the trouble, this must receive appropriate treatment.

Emphysema of the lids is observed when a fracture of the orbit permits air to escape into the cellular tissue, through a communication thus produced with the ethmoidal or frontal sinus. A soft swelling, crackling to the touch, is the result, which increases in degree when the patient blows his nose and forces the air through the fissured bone. The eyelids may participate in the emphysema of the neck and face sometimes seen after tracheotomy or after stab-wounds of the chest.

Ecchymosis of the lids, or a collection of blood in the connective tissue, in its simplest variety constitutes the familiar "black eye," the common result of a blow. A gradual absorption of the effused blood takes place, requiring a week or longer for its completion, but the skin may retain its black and blue stain for a greater period of time.

Ecchymosis results also in some cases of fracture of the base of the skull, and may be associated with emphysema if a fracture has involved the frontal or ethmoidal cells.

Treatment.—Emphysema will gradually subside without local treatment; if the swelling is severe, it has been recommended to prick the tissues and allow the air to escape.

Ecchymosis should be treated with frequent applications of cold water, arnica, lead-water and laudanum, or diluted white extract of hamamelis. If discoloration remains for a long

time, the "eye may be painted." The practice of applying leeches or incising the swollen lid and sucking out the contained blood is to be condemned.

Burns of the eyelids are commonly inflicted with hot water, caustics (lye and lime), acids, or are caused by the explosion of powder.

The first agent produces the ordinary vesication, and the treatment should consist in the application of oil, while the pain may be materially relieved by using locally a lotion of carbonate of soda, or, better, the moistened powder itself.

Burns caused by the other materials are especially dangerous on account of the almost invariable involvement of the cornea and conjunctiva (see page 306). Immediately after a powder burn all loose powder should be removed, and, if possible, each grain picked out of the skin with a fine needle, or, according to Edward Jackson, destroyed by touching it with a fine electrocautery needle. The application for ordinary burns may then be used. Peroxid of hydrogen has also been employed to remove powder grains.

CHAPTER VI.

DISEASES OF THE CONJUNCTIVA.

Congenital Anomalies of the Conjunctiva.—In addition to dermoid tumors (page 299) certain thickenings of the conjunctiva of congenital origin have been reported. The latter resemble pterygia and extend between the fissures of the lid (Strawbridge). If necessary, excision could be performed.

Hyperemia of the conjunctiva (*dry catarrh; hyperæmia palpebraris*) is characterized by an injection of the vessels, chiefly of the palpebral conjunctiva, but rarely affecting the ocular expansion of the membrane. The posterior conjunctival vessels (System I.) are involved, but not to the same extent that they are in conjunctivitis. Both an acute and a chronic form exist.

Causes.—The strain of ametropia furnishes a large contingent of these cases, while others arise when the refraction error is insufficiently or improperly corrected. Beginning presbyopia, especially in those people who are disinclined to use glasses, and hyperemia of the conjunctiva are often associated; it also occurs with incipient cataract and slight opacities of the cornea, as the result of the effort to obtain clear images.

Local irritants, as dust, foreign bodies, misplaced cilia, calcareous concretions, tobacco-smoke, cold winds, etc., are common causes, and the abuse of alcohol originates many cases. The condition may also arise in the eyes of those much exposed to bright light, to great heat—for example, in iron foundries, and among workers in X-ray rooms. Patients with prominent eyeballs are more liable to hyperemia than those whose eyes are more deeply placed.

Nasal catarrh, lacrimal obstruction, and marginal blepharitis are frequently accompanied by chronic hyperemia of the con-

junctiva, which is much aggravated by the establishment of an acute coryza or "hay-fever."

Finally, certain acute hyperemias, which may be recurrent, appear in the form of vasomotor disturbances, and are seen under the influences of general diseases, especially gout. Hyperemia of the conjunctiva also occasionally occurs in anemia and chlorosis in place of a pallid membrane, and may be associated with trigeminal neuralgia and migraine.

Symptoms.—Direct inspection reveals the congestion of the vessels, not sufficient to produce the velvety appearance seen in conjunctivitis, and unaccompanied by any discharge. Swelling of the conjunctival follicles may be present, especially if the hyperemia is of long standing. There are photophobia, some lacrimation, a hot, stinging sensation, aggravated by use of the eyes, which readily "water" and grow uncomfortable, especially by artificial light.

Treatment.—This calls for the correction of any refractive error and careful examination into the accuracy of glasses, provided they are worn by the affected individual.

Removal of exciting local causes and attention to the anterior and posterior nares are necessary. Patency of the canaliculi and of the lacrimal passages should be secured.

Locally, boric acid (gr. x-fʒj) or biborate of soda (gr. v), camphor water (fʒj), and distilled water (fʒj), may be applied. More active astringents, as alum, tannin, and zinc, are sometimes employed, and stimulating drops, as equal parts of tincture of opium and water or boric acid solution, to which a few drops of alcohol have been added, are useful. Nitrate of silver is not advisable; argyrol (10 per cent.) is sometimes useful. Douching the eyes with hot or cold water is a valuable adjuvant. Temporary blanching of the conjunctiva may be secured with adrenalin (1:10,000) and preparations of suprarenal extract, but they are not advisable as a frequent or constant applications.

If there is reason to suspect any general trouble,—for example, gout,—this must receive attention, and in those varieties believed to be of vasomotor origin a mixture of tincture of nux vomica and fluid extract of ergot may be exhibited.

Conjunctivitis.—The conjunctiva is liable to various grades and types of *inflammation* which have certain symptoms in common: (1) Photophobia, not constantly present in all varieties, but commonly seen at some time during the course of the complaint; (2) increased and usually altered secretion; (3) a changed appearance in the membrane, varying from a general injection of the blood-vessels and slight velvety opacity to the development of special pathologic products or the formation of false membrane.

The generic term "*conjunctivitis*" ("*ophthalmia*" of the older writers) is applicable to this entire group of diseases. Although bacteriologic examinations have given rise to a classification of conjunctivitis which has been recommended in place of the older arrangement, our knowledge is not yet sufficiently exact to make it expedient to banish entirely descriptions based upon clinical appearances. It should be remembered that the normal conjunctiva always contains bacteria, a number of varieties having been isolated. Comparatively few of them should be classified as at all pathogenic (Weeks); but non-pathogenic bacteria may become harmful if the tissues in which they exist are bruised or irritated (Randolph). Among the micro-organisms commonly found may be mentioned the various *staphylococci*, *pneumococci*, *xerosis bacilli*, *sarcinæ*, and even *streptococci*.

Simple Conjunctivitis (*Catarrhal Conjunctivitis*, or *Ophthalmia*).—This is an inflammatory disease of the conjunctiva, characterized by congestion, loss in the transparency of the palpebral conjunctiva, some dread of light and spasm of the lids, and a discharge sufficient only to glue the lids in the morning, or freer and mucopurulent.

Causes.—The etiology is made evident by observing certain varieties:

Associated conjunctivitis is seen with eczema, facial erysipelas, impetigo contagiosa, nasal catarrh, bronchitis, and constitutional disorders like typhoid fever and rheumatism. *Exanthematous conjunctivitis*, which accompanies or follows measles, scarlet fever, and small-pox, may be included.

Mechanical conjunctivitis results from exposure to wind, dust, and traumatism (*toxic conjunctivitis*, see page 293).

Symptomatic conjunctivitis may arise from the strain of ametropia, and is analogous to ordinary hyperemia.

Micro-organisms (staphylococci, streptococci, pneumococci) are present in severe types and explain the contagion; neglected hyperemias and the presence of follicular granulations increase the susceptibility to infection, and scrofulous subjects are peculiarly liable to the disease. Occasionally a stubborn conjunctivitis is encountered from the secretion of which pure cultures of staphylococci may be obtained, and which, therefore, has been called *staphylococcus conjunctivitis*.

Symptoms.—The secretion is at first watery, and, by running over the edge of the lids, may excoriate the surrounding skin, which shows injection of its superficial veins. In certain individuals the lids, especially along their palpebral margins, are slightly edematous.

The secretion soon becomes mucous or mucopurulent, and, according to the grade of the inflammation, gathers in a slightly frothy material only at the commissural angles, or is more freely secreted.

There are a general hyperemia and loss in the transparency of the tarsal conjunctiva, in which the posterior conjunctival vessels (System I.) are concerned, and later of the fornix, caruncle, and semilunar folds.

Although vision is not usually affected, some secretion may be adherent to the cornea and produce the same haziness in sight that would be present on looking through a dirty glass; and artificial lights, which are most uncomfortable at all times, appear fringed with colored borders.

Photophobia may be entirely absent, or exist in marked degree in those varieties which complicate measles, or which are associated with the development of small superficial ulcers on the cornea. All ages of life are liable to catarrhal conjunctivitis, but the majority of cases are seen in children and young people.

Prognosis and Duration.—The prognosis is perfectly good, and the process will usually subside in a few days. One or both eyes may be affected.

Acute Contagious Conjunctivitis (*Acute Mucopurulent*

Conjunctivitis; Epidemic Conjunctival Catarrh; "Pink Eye"; Koch-Weeks' Bacillus Conjunctivitis).—This form of conjunctivitis may be classified as the severe and epidemic type of the variety of conjunctival affection just described. By some writers it is considered as a distinct disease.

Etiology.—The majority of cases are caused by a small bacillus discovered independently by Koch in the acute conjunctivitis of Egypt, and by Dr. John E. Weeks in New York, and studied by Morax and others in Europe. This bacillus resembles that of mouse-septicemia, and measures 1 to 2 μ in length and about 0.25 μ in breadth. It is often associated with a clubbed bacillus (xerosis bacillus). It stains readily with ordinary anilin dyes. Some observers have maintained, but have not demonstrated, that the Koch-Weeks bacillus and the influenza bacillus are identical, and that acute contagious conjunctivitis is a manifestation of influenza. The disease may occur at any age, except perhaps during the first few days of life. It is commonest in warm and changeable weather (the fall and spring), is markedly contagious, and will pass rapidly from one member of a household to another.

Symptoms.—The period of incubation is about thirty-six hours, and the disease begins with the symptoms of a mild catarrhal conjunctivitis, but usually on the third day develops into a severe form of conjunctivitis, in which the entire conjunctiva is deeply injected and small hemorrhages may be observed (*hemorrhagic catarrhal conjunctivitis*), the swelling of the conjunctival membrane being noticeable in opaque velvety layers, especially in the region of the retrotarsal fold. Sometimes the bulbar conjunctiva is chemotic, sometimes brightly injected. The lids are glued together in the morning, and occasionally they are decidedly swollen and edematous; the eyes are hot and heavy, and feel as though they contained sand. The secretion is at first thick and ropy, and may be gathered into long strings of mucopus. Later, in some cases, the discharge becomes distinctly purulent. The acute stage lasts from four to ten days, and recovery may be expected in about two weeks. Toward the end of the disease, or in what

may be known as the subacute stage, the retrotarsal folds are swollen and the papillary body is enlarged. Follicular hypertrophy is at times also observed, and if care is not taken, the affection may last for a long time. Both eyes are almost always affected, sometimes simultaneously and sometimes one a day or two in advance of its fellow. Corneal complications are rare, but occasionally occur (Morax, Shumway). Hypopyon has been seen once (Morax).

Diagnosis and Prognosis.—The actual diagnosis depends upon microscopic examination and the finding of the specific micro-organism, but the clinical signs are very striking, particularly the character of the secretion, with its tendency to gather in yellowish masses toward the inner canthus. If the disease is known to be epidemic at the time, or if it is shown to have passed from one member of the family to another, the diagnosis becomes still more certain.

The prognosis is good in the majority of the cases, although relapses and recurrences are common, and one attack does not create immunity. The affection, through neglect, however, may prove exceedingly troublesome, and tends to attack all members of a household, a fact which, in asylums and similar institutions, may prove of serious import.

Pneumococcus Conjunctivitis.—This form of conjunctivitis, due to the Fraenkel-Weichselbaum diplococcus (pneumococcus), was originally described by Parinaud and Morax, and was supposed by them to be an affection of early childhood; indeed, it is more common in children than in adults, but no age of life is exempt. While it is not as contagious as the Koch-Weeks bacillus conjunctivitis, its contagious nature is well established, and it may be transferred from one eye to another, from one person to a second, and as Gasparrini, Harold Gifford, Veasey, the author, and a number of other observers have noted, may appear in epidemic form.

Symptoms.—Usually it begins as an ordinary conjunctivitis, the conjunctiva being reddened and secreting a rather thin mucopurulent discharge, in which small flocculent masses float. The upper lid is edematous, the lashes lightly matted, and later the discharge becomes thicker and more purulent, and

sometimes resembles, in severe cases, that found in purulent conjunctivitis. Small subconjunctival hemorrhages may appear. The clinical manifestations of this form of conjunctivitis are often difficult to distinguish from Koch-Weeks' bacillus conjunctivitis. According to Gasparrini, in pneumococcus conjunctivitis a fine pedicle of fibrin can be wiped from the everted upper tarsus, which is not met with in Weeks' bacillus conjunctivitis. Generally the disease lasts from six to ten days, and the prognosis is favorable; rarely corneal complications have been noted.

Influenza Bacillus Conjunctivitis.—This form of conjunctivitis, due to the influenza bacillus (Pfeiffer's bacillus), has been especially studied by Zur Nedden, Morax, Jundell, and, in this country, by Arnold Knapp. Clinically the manifestations of the disease are not severe; it is characterized by a copious, thin discharge, and affects chiefly the conjunctiva of the lids and retrotarsal folds. The majority of cases have occurred in young children and infants, in whom it is more severe than in adults, who are rarely attacked. Although the local disease presents a favorable prognosis, and usually disappears in from ten to fourteen days, it may be associated with rhinotracheitis, dacryocystitis, and inflammation of the middle ear. Arnold Knapp has described a *pseudomembranous form* of influenza bacillus conjunctivitis of great severity, which may cause perforation of the cornea.

Diplobacillus Conjunctivitis (*Morax-Axenfeld Bacillus Conjunctivitis, Angular Conjunctivitis, Subacute Conjunctivitis*).—This form of conjunctivitis, due to a diplobacillus, 2 to 3 μ in breadth, often occurring in chains, was originally described by Morax and by Axenfeld abroad, and later was studied by Harold Gifford in this country.

Symptoms.—The disease in general is insidious in character, and runs a rather tedious course, during which the main symptoms are redness and slight induration of the edges of the lids, particularly of the commissural angles, and congestion of the neighboring conjunctiva. In other words, the signs are those of a *blepharo-conjunctivitis*. The abnormal secretion is grayish-white and not abundant, and has a tendency to adhere

to the reddened lid margins and to gather in small masses at the angles, especially the inner one. This clinical manifestation is so constant that it is well-nigh characteristic, and if there is any doubt, the diagnosis is readily established by finding the bacillus in the secretion. Occasionally these manifestations give place to an acute form, or the inflammation may be confined to the conjunctiva, without special participation of the lid angle, or the disease may resemble an acute conjunctival catarrh with swelling. This variety of conjunctivitis may attack persons of all ages, but is more common in adults than

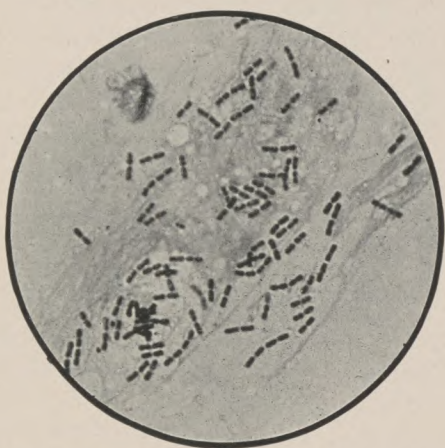

FIG. 90.—The diplobacillus of Morax and Axenfeld (from a preparation by Dr. Harold Gifford).

in young persons. It may arise at any season, but is more frequent in summer than during cold weather.

Ordinarily the disease lasts from six weeks to six months, but if improperly treated may remain for much longer periods of time. It may be associated with follicular and phlyctenular conjunctivitis, and *corneal complications* may arise, either in the form of superficial infiltrations or deep ulcers, from which the bacillus may be cultivated. Occasionally these ulcers are complicated with hypopyon and iritis (L. Paul).

Treatment of Conjunctivitis.—(a) *Simple Conjunctivitis.*—This consists, first, in search for the cause and the alleviation

of associated conditions. The patient must be removed from the influence of dust, cold winds, tobacco-smoke, and the like; the under surfaces of the lids should be examined for foreign bodies, and their borders for misplaced cilia. In the earlier stages cold compresses are agreeable and suitable, but, later, frequent bathings with hot water are more acceptable. At first a solution of boric acid (as collyrium or spray—gr. x- $\bar{f}\bar{3}$ j) is useful. The eyelids and ciliary margins should be frequently washed with water and Castile soap.

As soon as the discharge becomes mucous or mucopurulent and the velvety opacity of the conjunctiva forms, a stronger solution of boric acid, to which a few grains of common salt may be added, is advisable; and the everted lids may be painted with a weak solution of nitrate of silver (gr. ij-v- $\bar{f}\bar{3}$ j). In place of nitrate of silver, protargol (5-20 per cent.) and argyrol (10-25 per cent.) are much more agreeable and equally efficacious. In mild cases, one or two applications a day are sufficient, the drug being dropped into the conjunctival sac and allowed to spread freely over the inflamed membrane. Argentamin (2-5 per cent.) and largin (10 per cent.) are also recommended. In severe types, with a considerable discharge, bichlorid of mercury (1 : 8000-10,000) and cyanid of mercury (1 : 2000) are valuable collyria.

Other preparations which have found favor are alum (gr. iv-vij- $\bar{f}\bar{3}$ j), sulphate of zinc (gr. ij- $\bar{f}\bar{3}$ j), which may be suitably combined with boric acid, biborate of sodium (gr. iv-vij : $\bar{f}\bar{3}$ j), peroxid of hydrogen, Panas's fluid, creolin (1 per cent.), and other antiseptic collyria. Should the thickening of the retrotarsal folds prove stubborn, after the acute symptoms have subsided, these may be touched with an alum crystal or a solution of tannin or glycerin. Atropin is not usually necessary unless a corneal ulcer complicates the affection.

The eyes may be protected with smoked glasses, but under no circumstances should they be bandaged or be covered with poultices of tea-leaves (which of themselves may produce conjunctivitis—"tea-leaf conjunctivitis"), bread and milk, scraped potatoes, and the like. It should be remembered that meddlesome domestic medication of this sort

may change a simple conjunctivitis into a serious and purulent inflammation.

At the outset a laxative, followed by full doses of quinin, is indicated; any associated disease of which the conjunctivitis may be a symptom—*e. g.*, rhinitis—requires the usual treatment. Proper hygiene, fresh air, strict cleanliness, and protection from contaminated towels, etc., are evident indications.

(b) *Acute Contagious Conjunctivitis*.—The treatment does not differ from that which has already been described in connection with simple conjunctivitis. Weeks recommends bichlorid of mercury (1 : 10,000) as a collyrium. Usually argyrol and protargol act efficiently; if they fail, as occasionally they do, an application of nitrate of silver to the everted lids is useful. The author has found great relief follow iced compresses during the height of the affection. In place of the ordinary collyria, chlorid of zinc, one grain to the ounce, is highly commended; sulphate of zinc (gr. ij–f3j) is also useful.

(c) *Pneumococcus Conjunctivitis*.—In this affection the treatment already described in the preceding paragraphs is efficient. Sulphate of zinc drops are especially useful.

(d) *Influenza-bacillus Conjunctivitis*.—The usual collyria and antiseptics are advisable. Zur Nedden recommends nitrate of silver (1.5 to 2 per cent.), and oxycyanide of mercury (1 : 1500), and iced compresses.

(e) *Diplobacillus Conjunctivitis*.—In this disease the preparations of zinc are practically specifics. They may be employed in the form of the sulphate (0.5 to 2.5 per cent.), or the chlorid (0.2 per cent.). Nitrate of silver, argyrol, and protargol, in contradistinction to their valuable action in other varieties of conjunctivitis, are of little use.

Catarrhal Epidemic Conjunctivitis (*Catarrh with Swelling; Epidemic Catarrh*).—Certain systematic writers, notably Saemisch and Schmidt-Rimpler, although they consider this disease to be a form of acute conjunctival catarrh, give it a separate description on account of certain distinguishing features, namely, swelling, not only of the lid margin, but of the entire lid itself, which seems to be increased in volume and is reddened, together with tumefaction, infiltration, and marked

hyperemia of the retrotarsal folds. The secretion is considerable in quantity, mucopurulent in character, and often mixed with small fibrinous masses. Both eyes are usually affected, and persons of any age may be attacked. It has appeared with especial frequency among scrofulous children, especially if they are also the subjects of exanthematous disease of the face. The secretion should be considered as distinctly contagious, and the disease has appeared in the form of small epidemics. Sometimes it has been the sequel of influenza. In the secretion, pneumococci, staphylococci, and streptococci have been found. The treatment should include thorough irrigation of the conjunctival sac with bichlorid of mercury (1 : 8000), cyanide of mercury (1 : 1500), or a saturated solution of boric acid. The swollen and inflamed retrotarsal folds may be treated with applications of 1 to 2 per cent. solutions of nitrate of silver in the usual manner, or in their place protargol and argyrol may be employed.

Exanthematous Conjunctivitis.—This form of conjunctivitis has been briefly referred to in connection with catarrhs of the conjunctiva, and is particularly noteworthy as part of the manifestations of measles, scarlet fever, and small-pox. The disease may not only accompany these exanthems, but often arises prior to their eruption. Small-pox pustules sometimes develop on the conjunctiva. Occasionally the conjunctivitis of measles assumes a very severe type, so severe that it may resemble a blennorrhoea, and Fuchs has noted under these conditions a suppurative inflammation of the Meibomian glands. The investigations of Schottelius indicated that staphylococci and streptococci are active in the conjunctivitis of measles, streptococci being especially common in fatal cases.

Among the chronic exanthemata of the conjunctiva, acne rosacea is important, and in this disease minute nodules may form with marked irritation near the limbus. The conjunctiva may also be implicated in pityriasis, psoriasis, and herpes iris. Its involvement in syphilis, pemphigus, lupus, and lepra is elsewhere described.

Treatment.—The treatment of exanthematous conjunctivitis

does not differ from that of the catarrhal form of the affection and its varieties. Fuchs recommends the local application of calomel as especially valuable in acne rosacea of the conjunctiva.

Purulent conjunctivitis (*acute blennorrhea of the conjunctiva*) occurs in three specific forms: in the new-born (*ophthalmia neonatorum*), in young girls (occasionally boys), and in adults (*gonorrheal conjunctivitis* or *ophthalmia*).

Conjunctivitis Neonatorum (*Ophthalmia Neonatorum*).—This is an inflammation of the conjunctiva, characterized, in its usual form, by great swelling of the lids, serous infiltration of the bulbar conjunctiva, and the free secretion of contagious pus.

Causes.—The affection is caused by the introduction into the eye of the infecting material from some portion of the genito-urinary tract of the mother at the time of or shortly after birth. The majority of cases, and all severe forms, are associated with a special micro-organism—the *gonococcus* of Neisser. Exceptionally, inoculation occurs *in utero*, owing to the penetrating power of the gonococcus or to infection after rupture of the membranes (*ante partum conjunctivitis*). In some instances streptococci and Loeffler's bacilli have been found with the gonococci (Chartres).

Groenouw has shown that *ophthalmia neonatorum* is not always a true blennorrhea, but may appear as an ordinary catarrh, and may be produced by various kinds of micro-organisms—pneumococcus, streptococcus, diplobacillus, bacterium coli, and perhaps staphylococcus. It is possible that some forms of conjunctivitis neonatorum are really types of influenza bacillus conjunctivitis.

Inasmuch as the gonococcus is not invariably present, two forms of the disease have been distinguished—a severe type, caused by the gonococcus, with a tendency to increase in severity and invade the cornea; and a milder type, non-specific, with a tendency to recover. Hence a virulent vaginal discharge is not necessary to produce this condition, except in intense degree, and it probably may arise from the contamination of any mucopurulent discharge during birth, and from

injudicious intravaginal antiseptics with strong solutions of mercuric chlorid. Careless bathing of the child after birth and the use of soiled towels and sponges are fruitful sources of infection. Contact with the lochial discharge may originate the disorder, although inoculation with healthy lochia has failed to produce the disease.

The exact time of inoculation has not been determined. Infection is more likely to occur in face presentations and during retarded labors. Boys are attacked more frequently than girls. The disease is said to be more common during summer months in cold climates; in hot countries, during the spring and autumn.

Symptoms.—Conjunctivitis neonatorum usually begins on the third day after birth, but may set in as early as from twelve to forty-eight hours after inoculation, or, when it is the result of a secondary infection from soiled fingers, sponges, or clothes, be delayed to a much later date. Almost always both eyes suffer, the one being earlier and frequently more decidedly affected than its fellow.

Four stages of the disease are common, but as these vary in different cases, and more or less rapidly shade one into the other, no very sharp lines need be drawn.

A slight redness of the conjunctiva, with a trifling discharge in the corner of the eye, is rapidly succeeded by great, cushion-like swelling of the lids, with intense chemosis and congestion of the conjunctiva, accompanied by severe pain and discharge. The surface of the swollen lid is hot, dusky red, and tense; the upper lid overhangs the lower, and at first can be everted only with difficulty. The discharge, which in the beginning is slightly turbid, soon changes to a yellow or greenish-yellow pus, and is secreted in great quantities.

If the lids are everted during the first day or two of the disease, the conjunctiva will be found to be swollen, red, and velvety, and that upon the eyeball intensely injected; upon the surface easily detached flakes of lymph are found; later, the conjunctiva becomes rough and of a dark-red color, spots of ecchymosis appear, or it is succulent and bleeds easily. Marked chemosis and infiltration of the ocular conjunctiva

succeed, forming a hard rim; at the bottom of the crater-like pit thus produced the cornea may be seen. The thick, cream-like discharge increases, and either flows out from beneath the overhanging upper lid on to the cheek or is packed up in the conjunctival cul-de-sac (Fig. 91). Sometimes false membrane forms and covers the tarsal conjunctiva; indeed, the appearances may be exactly like those of a *membranous conjunctivitis*.



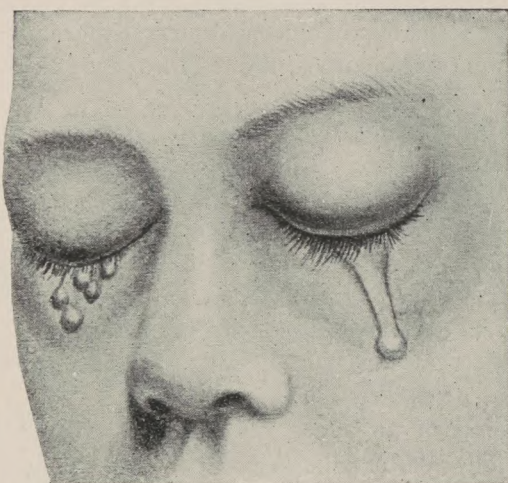

FIG. 91.—Conjunctivitis neonatorum (from a patient in the Philadelphia Hospital).

The lids now may lose much of their tense character, and can be more easily everted; the conjunctiva is puckered into folds and papilla-like elevations, and the discharge contains an admixture of blood and serum. Gradually the disease declines, and in from six to eight weeks the discharge ceases. The relaxed palpebral conjunctiva is thick and granular, looking like the granulation tissue which surrounds wounds. The ocular conjunctiva is also thickened, and positive cicatricial changes may remain.

The chief risk is destruction of the vitality of the cornea, the danger of which is materially increased if this membrane becomes lusterless, dull, and hazy within the first day or two of the disease, and the gonococcus is freely present in the

discharge. Frequently small oval ulcers form near the limbus, either transparent or surrounded by an area of cloudy infiltration, which rapidly increase in size; or larger areas of ulceration develop in a more central situation. In many mild cases the cornea escapes without harm. The changes which take place in the cornea are due in part to strangulation of its nutrient vessels by the swollen tissue, but largely to direct infection by the discharge. Corneal lesions do not usually occur in eyes when the discharge is free from gonococci.

After the formation of a corneal ulcer, either its healing and regeneration of the corneal tissue takes place or else perforation occurs.

The result of perforation will depend upon the amount and character of the destruction of the corneal tissue. When the ulcer is central and perforates, the aqueous humor escapes, the lens is pressed forward against the posterior surface of the cornea, and the opening becomes closed with lymph. Restoration of the anterior chamber follows, and the lens returns to its proper position, carrying with it upon the anterior capsule a little mass of lymph. Thus the formation of a *pyramidal cataract* results (see page 507).

Perforation of an ulcer peripherally situated, especially below, is followed by adhesion of the iris to the opening. The aqueous escapes, and, as the iris and the lens fall forward, the former becomes entangled in the perforation, and is fixed by inflammatory exudation. The adhesion is either on the posterior surface or in the cicatrix, and the resulting dense white scar receives the name, *adherent leukoma*.

If the region of the scar is bulged forward because it is unable to resist the intra-ocular tension, *anterior staphyloma* results. Extensive sloughing of the corneal tissue, with total prolapse of the iris, matting together of the parts by exudation, and protrusion of the cicatrix constitute a *total anterior staphyloma*.

Finally, perforation may be followed by inflammatory involvement of the ciliary body and choroid, and the rapid destruction of the eye through *panophthalmitis*, or a slower shrinking of the tissues, with *atrophy* of the *bulb*. Dense

opacity occasionally appears in the cornea during convalescence, and may go on to ulceration, or clear up perfectly. It may arise with great suddenness, and, when it occurs in the lower half of the cornea, a deep indentation, owing to the pressure of the margin of the lid, is likely to occur.

The appearance of the conjunctiva differs materially in different cases. Its surface may be covered over, not merely with easily detached flakes of lymph, but with a gray, false membrane. More rarely a deep infiltration develops, like that seen in diphtheritic conjunctivitis.

Restlessness, fever, and other constitutional disturbances are sometimes present, and synovitis of the knee and wrists may arise, of the same character as similar complications occurring in adults during gonorrhea.

Conjunctivitis neonatorum does not always follow this course, because the term is made to include affections of the conjunctiva in the new-born other than the types just described—mild catarrhal conjunctivitis, hyperemias, and that variety which, according to Noyes, presents the character of a granular, rather than of a purulent, conjunctivitis, and which may continue for weeks without danger of corneal complication. Occasionally a gonococcal conjunctivitis pursues the course of a simple conjunctival catarrh (Groenouw). Furthermore, as Saemisch has said, purulent conjunctivitis may develop in new-born children not due to the gonococcus (see also page 249), but caused either by other virulent bacteria or by non-bacterial agents. Necessarily the manifestations are less violent than those of gonococcal origin, and for these varieties the name *acute blennorrhagic conjunctivitis neonatorum* has been suggested.

Some hyperemia of the conjunctiva, with a little yellowish discharge in the corners of the eye and slight swelling of the lower lid, is common in babies for a few days after birth, and may be attributed either to uncleanness or to change of temperature.

Diagnosis.—The onset and character of the typical disease, its symptoms and course, render a mistake in regard to its nature practically impossible. Close attention should be given

to what at first appears to be a trivial inflammation in the eyes of a new-born child, because a virulent and destructive inflammation may follow with great rapidity. Bacteriologic examination of the secretion is essential, and the findings will determine the true nature of the disease.

Prognosis.—This is always grave in gonorrheal cases, but with competent medical attendance, *if the eye is seen while the cornea is still clear*, except in diphtheritic types, in those with inherent malignancy (Randall), or where depreciation of nutrition or intercurrent illness diminish the resisting power of the child, the majority of cases should be brought to a successful termination. Hence the attendants of new-born children should be compelled to seek medical advice as soon as conjunctival trouble appears, for delayed or improper treatment means sloughing of the cornea, when no form of medication can do more than relieve the violence of the inflammation, which, after it subsides, leaves the child with sight hopelessly marred, perhaps destroyed. The prognosis of the mild types is favorable.

Prophylaxis.—The present high standard of scientific midwifery includes such cautious antisepsis during labor that the risk of contamination is distinctly less than in former times, but still some preventive method should be employed.

The eyes of those children who have passed through a birth-canal known to be infected, or from which the suspicion of infection cannot positively be eliminated prior to birth, should be treated according to the method of Credé, which is as follows: As soon as the head is born, the lids are carefully cleansed, parted, and two drops of a 2 per cent. solution of nitrate of silver are instilled into each conjunctival sac. Small cold compresses are then laid upon the lids and renewed at suitable intervals. Occasionally severe reaction follows—conjunctival hyperemia or catarrh (the so-called “silver catarrh”), and even hemorrhage from the conjunctiva and corneal haze. Hence it is not necessary to employ this method in all cases. Whenever infection, or the suspicion of infection, can be excluded, milder measures—for example, washing the eyes and flushing them with a saturated boric acid solution—are suffi-

cient. In place of a 2 per cent. solution of nitrate of silver a 1 : 500 solution may be used. Other materials recommended are aqua chlorini (Schmidt-Rimpler), bichlorid of mercury (1 : 5000), carbolic acid (1 per cent.), and the newer silver salts. In recent times a number of obstetricians have utilized protargol and argyrol in place of nitrate of silver for the prevention of ophthalmia neonatorum, using them in the same strength as those which have been recommended in conjunctivitis (10 to 25 per cent.) and have reported satisfactory results. While they may take the place of nitrate of silver in non-infected cases, the value of Credé's method is so firmly established that it should not be neglected if the birth canal is known to be infected with gonorrhea, or if the suspicion of infection cannot be excluded. The hands of the mother, nurse, and child should be searched for sources of infection, and, if gonorrhea is known to exist in the mother, the child should be isolated.

Treatment.—If the type is mild, the applications described under simple conjunctivitis are indicated; if severe, three conditions demand attention: the inflammatory swelling of the lids, the state of the conjunctiva, and the corneal complications.

1. During the earlier stages, when the lids are tense and the secretion lacking in its later creamy character, in addition to absolute cleanliness, local application of cold is a useful agent.

This should be applied in the following manner: Upon a block of ice, square compresses of gauze are laid, which, in turn, are placed upon the swollen lids and as frequently changed as may be needful to keep up a uniform cold impression. This is far preferable to the use of small bladders containing crushed ice; indeed, the use of ice is not advisable. The length of time occupied with these cold applications must vary according to the severity of the case. Sometimes they may be used almost continuously, and sometimes every three or four hours for twenty minutes at a time. Standish and other surgeons deny the value of the use of cold in this manner, believing that it adds to the danger of corneal complications. This is entirely contrary to the author's experience.

It must be admitted, however, that it requires a good deal of experience to know when to use and when not to use cold, and not all cases are suited to its application. Hot fomentations are occasionally better than cold, especially when corneal complications exist, or the surface of the conjunctiva is covered with a gray film. These are applied with squares of antiseptic gauze wrung out in carbolic water of a temperature of 120° F., and frequently changed.

2. Constant removal of the discharge must be practised.

The lids are to be gently separated, the tenacious secretion wiped away with bits of moistened lint or absorbent cotton, and the conjunctival sac gently but freely irrigated with an antiseptic fluid. For this purpose a saturated solution of boric acid (which is feebly antiseptic, but very cleansing and slightly astringent), or one of corrosive sublimate, a grain to a pint (strong solutions should not be used, because they may injure the corneal epithelium and cause ulceration), may be employed. Special and ingenious forms of lid irrigators have been devised, but are unnecessary and often are harmful. The cleansing process must be repeated at least every hour, day and night, and, if necessary, much more frequently; but all manipulations must be most gentle and all caution not to injure the delicate structures of the eye must be maintained.

3. The application of one of the salts of silver.

Until comparatively recent times, nitrate of silver was almost universally employed, inasmuch as in excellent degree it combines the properties of an astringent, superficial caustic, and germicide. The directions which follow should be regarded whenever its use is contemplated or whenever it is employed. Nitrate of silver should not be applied to the conjunctiva in the early stage of the disease before free discharge is established, nor in those cases, no matter what the stage, in which the lids are tense and board-like and the surface of the conjunctiva covered with a gray film or false membrane.

When the secretion is free and creamy; when the lids are relaxed; when the conjunctiva is dark red and puckered into papilla-like excrescences, the time for its application has come. Once a day the palpebral conjunctiva and retrotarsal folds

should be brushed over with a solution, 10 or 20 grains to the ounce, its surface first having been carefully freed from any adherent discharge, and afterward all excess of the drug washed away with a solution of common salt, and this washing continued until a clean red surface is secured, when the lids may be returned to their proper position, their margins greased with vaselin, and some of the lubricant introduced within the conjunctival cul-de-sac. Ulceration of the cornea does not alter the treatment described, except that pressure upon the globe while manipulating the eye is to be avoided. So long as the discharge is abundant the use of the caustic is indicated.

Within the last few years protargol and argyrol have largely replaced nitrate of silver in the treatment of ophthalmia neonatorum in the practice of many surgeons, and for noteworthy reports on their efficiency we are largely indebted to Myles Standish. His routine treatment is as follows: The edges of the lids are washed with a solution of boric acid once in half an hour, and they are anointed with vaselin to prevent them from sticking together. A solution of protargol or argyrol is instilled freely between the lids at intervals of from every hour to once in four hours. This fluid sinks to the bottom of the cul-de-sac and floats to the surface the pus and mucus, which can readily be removed with a very slight amount of manipulation. Protargol has been used in strengths varying from 10 to 40 per cent., the 10 per cent. solution yielding the best results. Of argyrol, a 25 per cent. solution proved to be satisfactory. Henry D. Bruns recommends a 10 per cent. solution of argyrol to be used freely every half hour until pus secretion is checked. Then he applies in the usual manner nitrate of silver (0.2 to 1 per cent.) once a day. Many other surgeons, both here and abroad, employ these drugs in similar manner. According to Stephenson, in gonorrheal ophthalmia neonatorum, a 25 per cent. solution of argyrol painted once or twice a day over the conjunctiva, exposed for that purpose by eversion of the lids and carefully dried from adherent discharge, with the frequent use by instillation of the 25 per cent. or of a weaker solution, represents a method of treat-

ment more promptly efficacious than any other with which he is acquainted.

The author's experience is in accord with the good results ascribed to the methods of using argyrol and protargol just described, only in so far as the majority of cases of ophthalmia neonatorum are concerned. During the last year argyrol has been used in 25 per cent. solution by frequent instillations in the manner already recorded—that is, the conjunctival sac is kept constantly bathed in the fluid. Formerly a 10 to 25 per cent. solution of protargol was employed. This treatment of conjunctivitis neonatorum usually achieves better results than nitrate of silver, not because the physiological action of the drug, its penetrating powers, or its bactericidal properties are more efficient in controlling the disease than those of nitrate of silver, but because it is more easily applied and is a less irritating remedy, and hence in inexperienced hands a safer one. In a certain number of cases the argyrol and protargol treatment will not be sufficient, and nitrate of silver must be used, especially, as Bruns recommends, in addition to or after the use of these silver salts.

At the first appearance of corneal haze, one drop of a 0.5 per cent. solution of atropin is to be dropped into the eye two or three times daily. If, however, a marginal ulcer forms, and danger of perforation is imminent, or even if this has occurred, eserine or pilocarpin has been recommended. The use of these drugs requires considerable care, lest any coexisting hyperemia of the iris be aggravated by the drug and iritis ensue. For this reason the author prefers not to employ them. During corneal complications Darier recommends a collyrium containing dionin, pilocarpin, and cyanid of mercury.

Persistent swelling of the conjunctiva is sometimes treated by scarification. Division of the outer commissure to relieve pressure, leeching, and, indeed, any form of treatment followed by decided loss of blood, are hardly suited to young infants, although they may be indicated in adults.

If one eye alone is affected, suitable protection for the sound eye should be provided. This may be accomplished by anti-

septic bandaging of the uninflamed organ (Buller's shield is difficult of application in infants). The daily use in the unaffected eye of a drop of a 0.2 per cent. solution of lunar caustic has been suggested.

The attendants must be impressed with the fact that upon their faithful carrying out of directions, and upon their unremitting care, much, if not all, of the hope of bringing the case to a successful termination depends. The attendants must further be impressed with the contagious nature of the pus; all bits of rag and pledgets of lint used in the treatment must be destroyed, and after each treatment the hands of those engaged must be thoroughly washed and then disinfected with a solution of bichlorid of mercury.

Many other remedies have been used in the treatment of conjunctivitis neonatorum; for example, those mentioned on page 246: carbolic acid (0.5 to 2 per cent.), iodoform and iodoform ointment (4 per cent.), aqua chlorini, cyanid of mercury (1 : 1500), permanganate of potassium (1 : 5000), used in copious irrigations, formaldehyd (1 : 3000), and argentamin (2 per cent.). Darier suggests a 3 per cent. solution of ichtargan if protargol loses its effect. These remedies do not seem to possess virtues which should make them replace those which have been more fully described.

Purulent Conjunctivitis in Young Girls.—Occasionally young girls are the subjects of vaginitis, which in severe forms is associated with a purulent discharge, and in hospitals and asylums has occasionally assumed the form of an epidemic among the inmates. In a certain percentage of these cases gonococci are present in the discharge, and the disease may be conveyed to the eye by the fingers, or gain entrance into the conjunctival sac from discharge adherent to bed-linen, sponges, etc. There results a purulent conjunctivitis, with symptoms closely resembling those of ophthalmia neonatorum, although usually the manifestations are less violent, and the corneal complications less likely to occur than in the gonorrheal conjunctivitis of adults. To this disease the name *ophthalmo-blennorrhæa*, or *gono-blennorrhæa*, of young girls has been given. The treatment should in all respects conform to

that which has been described in connection with ophthalmia neonatorum. If properly treated the prognosis is good. The author has seen a number of these cases in the children brought to the wards of the Philadelphia Hospital.¹

Gonorrheal Conjunctivitis (*purulent ophthalmia; acute blennorrhoea in adults*) usually can be traced to its source of contagion from an acute gonorrhea or a gleet, by contact with soiled fingers or linen, or from an eye similarly affected.

The same micro-organism described in connection with ophthalmia neonatorum is active in gonorrheal conjunctivitis, the diplococci being found within the cells; later they penetrate the epithelium and enter the lymph-spaces in the subconjunctival tissue.

Symptoms.—The first symptoms appear from twelve to forty-eight hours after inoculation, and resemble those already recited in connection with the same disease occurring in the newly born.

The vitality of the cornea is in constant danger, and complications in this membrane may arise during the height of the attack, or later, and when convalescence apparently is established. These consist in ulcers, small and large, either central or peripheral; in the latter position they often exist as grooved rings or small clean-cut lesions without infiltration, hidden by the swelling of the surrounding conjunctiva, and very prone to perforate. A more or less dense opacity may follow ulceration or arise independently of this condition.

If perforation occurs, all the phenomena described on page 252 will ensue, and even without perforation, iritis, cyclitis, and disease of the deeper structures of the eye may develop and defeat the possibility of obtaining good vision.

Gonorrheal conjunctivitis reaches its climax in about ten days and then gradually subsides in from one to two months; or it may pass into a chronic type and be one of the forms of *chronic blennorrhoea*, which then consists of a general redness of the

¹ This subject has been thoroughly considered in an excellent article by Dr. Sara Welt-Kakels, *New York Medical Journal and Philadelphia Medical Journal*, October 8, 1904.

palpebral conjunctiva, with hypertrophy of its superficial layers and some thickening of the papillæ.

Diagnosis.—This is readily made from the history of the case, and, above all, by an examination of the secretion for the gonococci, which is imperative.

Prognosis.—The prognosis is *always* grave, even more so than in conjunctivitis neonatorum. A fully developed case of gonorrheal conjunctivitis rarely recovers without some corneal involvement, and only too often the eye is hopelessly marred.

Treatment.—This includes the same principles and practice described in connection with ophthalmia neonatorum (page 255), but requires certain modifications suggested by the adult age of the majority of the cases.

It is the practice of some surgeons, when the inflammatory action is of high degree, to apply leeches to the temple. The author has never been impressed with the value of this treatment. If the swelling of the lids is so great that their pressure threatens to destroy the cornea, the outer canthus may be divided (canthotomy). This acts in a twofold manner, by relieving pressure and by depleting the engorgement through the loss of blood occasioned by the incision, which should be made with a scalpel, cutting the tissues from without down to the bone, as far as the margin of the orbit, but leaving the conjunctiva uninjured. Repeated incisions of the hard rim of chemotic conjunctiva which surrounds the cornea will also relieve pressure, and under some circumstances is a most useful procedure. In desperate cases some operators (Critchett, Fuchs) have not hesitated to split the lid vertically and stitch the divided portions to the brow, restoring them by a plastic operation after the disease has subsided. Cold may be applied with compresses in the manner already described, or continuously, with Leiter's tubes. Under the circumstances already mentioned (page 256) hot applications should be substituted for the cold.

Certain experienced surgeons, as has already been mentioned in connection with ophthalmia neonatorum, doubt the value of cold applications, and believe that they tend to in-

crease the danger of corneal complications. The author believes that in a certain number of cases of gonorrheal conjunctivitis in adults, during the early stage, cold is not only most agreeable to the patient, relieving pain and irritation, but of distinct value in checking the inflammatory process and the movement of the bacteria. Not all cases are suited to cold, and it is not always right to use the cold continuously; but, as is well maintained by Weeks, it may be used for periods of twenty minutes to half an hour, every three or four hours, thus obtaining the therapeutic value of the cold and avoiding the danger of depressing the nutrition of the cornea.

Local applications include the antiseptic lotions previously given (page 259), in addition to which may be mentioned a drug which the author can highly recommend, namely, permanganate of potassium, 1 : 2000-5000, used copiously, a pint at a time, in continuous irrigation after the manner of Kalt. These irrigations should be performed three or four times a day, according to the severity of the case and the quantity of the discharge. Formerly at the proper stage nitrate of silver was considered the best remedy, employed in the manner described on page 256. But in recent times, as in the treatment of ophthalmia neonatorum, this drug has largely been replaced with argyrol and protargol. According to Standish, protargol seems to act somewhat better in the gonorrheal conjunctivitis of adults than argyrol. Either of these drugs must be used in the manner already described (page 257)—that is, they should be instilled with a sufficient frequency to keep the tissues of the conjunctiva flooded. The author, while convinced of the value of the argyrol and protargol treatment of gonorrheal conjunctivitis of adults, has not found it as satisfactory as in conjunctivitis neonatorum, and in a number of cases that have been under his care has found it necessary to stop these remedies and return to the use of nitrate of silver, or, at least, to use nitrate of silver in conjunction with them, and he is satisfied that nitrate of silver will always hold a high position in the therapeutics of gonorrheal conjunctivitis in adults. With subconjunctival injections in the treatment of serious cases of gonorrheal ophthalmia,

as, for example, they have been recommended by Hirsch, who uses a solution of oxycyanide of mercury, 1 : 5000, to which acoin is added, the author has had no experience. Neither has he faith in the value of peroxid of hydrogen diluted to 3 per cent., which has recently again been recommended in the treatment of this disease.

On the appearance of any of the types of *corneal ulceration* atropin drops should be instilled with sufficient frequency to maintain mydriasis and subdue ciliary hyperemia. Eserin has also been recommended, or the combined action of eserin and atropin, obtained by using the former drug during the day-time, and the latter at night. In the majority of instances atropin will secure the best results. Iodoform freely dusted upon the ulcer is of service, and other measures mentioned on page 325 must be considered. Dionin is recommended by Darier.

If an ulcer threatens to perforate, paracentesis (page 771) through its floor will diminish the intra-ocular pressure, and may prevent or lessen the extent of prolapse of the iris. A substitute for this operation is the use of the actual cautery, and should be preferred. If perforation has taken place, excision of the prolapsed iris, sometimes recommended, is not without danger, as this procedure may open a way for the entrance of infecting material to the deeper structures of the eye. Hence in a small prolapse, peripherally situated, the vigorous application of eserin (if it does not cause ciliary congestion), or, in one centrally placed, the use of atropin, may secure better results. The final outcome of the case will depend upon the extent of corneal involvement and the ultimate treatment of the remaining leukoma, staphylema, or shrunken ball will require, according to circumstances, iridectomy, abscission, evisceration, or enucleation.

If the subject of gonorrheal conjunctivitis is a vigorous individual, it has been recommended on good authority to bring the constitution under the influence of mercury, preferably by inunctions, early in the disease when there is high-grade inflammatory swelling. This recommendation seems to the author of doubtful value.

More often the patients are debilitated, and supporting treatment is indicated, namely, quinin, iron, strychnin, and milk-punch, the last especially if there is a tendency to sloughing of the cornea. Any evidences of poor circulation call for digitalis and nux vomica, and these drugs modify favorably the failing nutrition of the cornea. If there is constipation, calomel should be given, and saline laxatives in the morning. The pain, which is often severe, may be allayed with morphin or opium; indeed, the latter drug has a good influence on the sloughing process. In place of morphin, codeia may be employed. It is a mistake, in the serious forms of this disease, to depend alone upon local measures.

The treatment of a *chronic conjunctivitis*, the sequel of an acute attack, depends upon the degree of thickening in the mucous membrane, but is usually best managed by careful exposure of the thickened conjunctiva and applications of nitrate of silver, tannin and glycerin, and the occasional use of the alum or sulphate of copper stick. As a collyrium, boric acid or bichlorid of mercury may be used, or these substituted with sulphate of zinc. Acetate of lead, provided there is no corneal ulceration, has been recommended.

Prophylaxis.—Patients suffering from gonorrhea should be warned not only of the great danger of infecting their own eyes, but the eyes of those around them. Inasmuch as a very minute quantity of urethral discharge, and even when this is the product of a chronic disease,—gleet, for example,—may produce acute conjunctivitis, these precautions become the more necessary.

As usually one eye alone is affected, it is a matter of great importance to secure the other eye from contact with the secretions. This may be done by sealing it with an antiseptic bandage, the edges of which are made tight by fastening along them strips of gauze painted with flexible collodion, or by the application of Buller's shield. The latter consists of a watch-glass fitted in a square piece of rubber adhesive plaster, which is carefully applied to the brow, temple, lower margin of the orbit and nose, and should be secured with additional strips to

prevent the entrance of discharge.¹ The inner margin should be sealed with collodion, as contamination is most likely to occur at this point, and inefficient application increases, rather than diminishes, the danger.

All the precautions which have been stated in regard to the care of conjunctivitis neonatorum apply with equal and even greater force to the present disease. In a number of instances the surgeon in attendance has been contaminated.

Metastatic Gonorrheal Conjunctivitis.—There is one form of conjunctivitis, occasionally seen during gonorrhea or



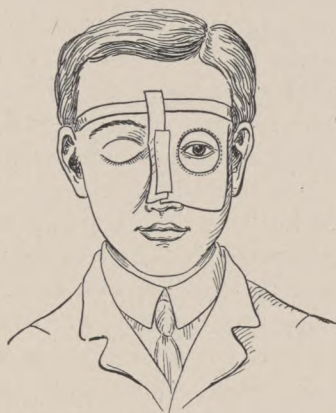

FIG. 92.—Application of Buller's shield.

gleet, which occurs in patients who at the same time have articular affections.

The disease is bilateral, mild in character, and resembles a moderate catarrhal conjunctivitis with some swelling of the mucous membrane. Small ulcers of the cornea may form. Iritis has occasionally followed this inflammation, just as it is seen associated with gonorrheal rheumatism.²

The treatment of this affection calls for the same remedies useful in ordinary conjunctivitis.

¹ Care should be taken to provide a watch-glass of the ordinary form, not one with a concave center.

² Some surgeons apply the name "*gonorrheal ophthalmia*" to this affection, and reserve the term "*gonorrheal conjunctivitis*" for the disease which is caused by a specific urethral discharge.

Non-specific Purulent Conjunctivitis.—Purulent conjunctivitis, not gonorrheal in origin, may be caused by the secretion of diphtheritic conjunctivitis, and occasionally by granular lids. As has been noted, the manifestations of Koch-Weeks' bacillus conjunctivitis and pneumococcus conjunctivitis are not infrequently so violent and the secretion so profuse and purulent that they might be classified among purulent inflammations of the conjunctiva. (See also page 248. It should further be remembered that a catarrhal conjunctivitis, by neglect or injudicious external applications—for example, poultices—may be aggravated into an inflammation in all particulars resembling gonorrheal conjunctivitis. A few instances of purulent conjunctivitis are on record in which the source of contagion could not be found and the origin has seemed to be spontaneous. Infection from the nares and pneumatic sinuses can also cause severe inflammation of the conjunctiva, associated with much purulent discharge. The treatment is exactly that which has been described in connection with other forms of acute conjunctivitis. The best results follow the free irrigation of the conjunctival sac with a saturated solution of boric acid or bichlorid of mercury, 1 : 10,000, and the use of argyrol, protargol, and nitrate of silver in the usual manner. If properly treated, corneal complications are uncommon.

Croupous or Pseudomembranous Conjunctivitis (*Plastic, Membranous Conjunctivitis*).—Of this disease, two varieties may be considered. The *first* is an inflammation of the conjunctiva, characterized by a soft, usually painless swelling of the lids, a membranous exudation upon the conjunctiva, and a scanty, seropurulent discharge.

Causes.—The affection in its pure form is rare. It is never found among the new-born, and rarely among grown-up people, the majority of cases occurring in early life—*i. e.*, between first half year and the seventh year.

The contagiousness of the disease has not been established; no definite cause is known, although some relation exists between this disorder, scrofula, and eczema. Patients affected may at the same time be suffering from a croupous inflammation of the respiratory tract. Some authors regard the affec-

Croupous or Pseudomembranous Conjunctivitis 267

tion as a mild diphtheria. Non-virulent Loeffler bacilli, staphylococci, and diplococci have been found in the secretion. Croupous conjunctivitis may also be due to the pneumococcus, the diplobacillus, the bacterium coli, and the Koch-Weeks bacillus. Influenzal bacillus membranous conjunctivitis has been described (page 244).

Symptoms.—These begin with an acute conjunctivitis, succeeded by swelling of the lids, which remain soft and pliant, and usually not painful to the touch. In a few days there is a deposit of a characteristic false membrane composed of coagulated fibrin, rather translucent and porcelain-like in appearance, beginning upon the retrotarsal folds, coating the inner surfaces of the lids, but not invading the bulbar conjunctiva. It may readily be removed, without loss of the conjunctival tissue, and shows beneath a granular and somewhat bleeding surface. It is quickly reproduced. The cornea, except in severe cases, escapes.

Healing takes place in from ten to thirty days, except in those instances where the membrane is formed again and again, and the course of the disease may continue for months and even years, constituting the *recurring form* of pseudomembranous conjunctivitis.

Diagnosis.—The disease may be confounded with conjunctivitis neonatorum and diphtheritic conjunctivitis. From the former it is distinguished by the absence of profuse purulent discharge and the age of the patient; from the latter, by the soft swelling of the lids, the superficial character of the membrane, and absence of virulent Klebs-Loeffler bacilli.

Treatment.—This should include the application of ice compresses, frequent removal of the discharge with a solution of chlorid of sodium or chlorate of potash, and later the cautious use of nitrate of silver (Knapp), or of argyrol and protargol. As in many instances it is difficult to exclude diphtheritic infection, the administration of diphtheria antitoxin should be ordered in doubtful cases.

The *second* variety of membranous conjunctivitis is due to streptococci, is rapid in development, and is associated with swelling of the lids and much discharge, and may quickly

destroy the cornea. It occurs in children in connection with measles, scarlet fever, and influenza; but, according to Morax, may appear independently of febrile complications and may accompany impetigo. The prognosis is most unfavorable not only to eyesight, but also to life. The disease is often mistaken for diphtheritic conjunctivitis (it is sometimes called *streptococcus diphtheria of the conjunctiva*). Microscopic examination will decide the diagnosis. The treatment already detailed is indicated.

Membrane-forming conjunctivitis, not strictly to be classified with either of the foregoing types, has several times been referred to. Thus membrane formation may be noted as an intercurrent condition in several varieties of conjunctivitis—for example, in gonorrheal conjunctivitis, pneumococcus and Weeks' bacillus conjunctivitis, trachoma, and exanthematous conjunctivitis. Membranes may also form in the conjunctiva as the result of chemical, mechanical, and thermic irritants. It is especially noteworthy after certain injuries of the conjunctiva—for instance, lime-burns.

Diphtheritic Conjunctivitis.—The deep-seated or necrotic variety of this disease is characterized by a board-like, very painful swelling of the lids, a scanty seropurulent or sanious discharge, and exudation within the layers of the tarsal conjunctiva, which spreads to the ocular conjunctiva, and by pressure destroys the nutrition of the cornea.

Causes.—In addition to the Klebs-Loeffler bacilli, which cause the disease, other micro-organisms, for example, streptococci, staphylococci, and non-virulent xerosis bacilli, are usually present in the discharge (Uhthoff). The disease, which is contagious, may originate from a similar case, or arise in the course of a purulent conjunctivitis. It has occurred, though rarely, with conjunctivitis neonatorum. At times it appears in connection with eczema of the face and borders of the lid, and is an occasional accompaniment of some acute illness, like scarlet fever or measles, when the diphtheritic type of the inflammation becomes ingrafted upon the conjunctiva. The disease has been seen during epidemics of diphtheria, and may be part of a process which passes from the nose to the con-

junctiva, or may be due to direct inoculation with the diphtheritic poison.

It is commonest between the ages of two and eight, and is unusual in young infants. In certain localities in the south of France and the north of Germany the disease was formerly frequent. It is usually stated that the disease is comparatively rare in America and England; but Sydney Stephenson records a percentage of 1.25. This author regards conjunctival diphtheria and croupous conjunctivitis as one and the same disease.

Symptoms.—The patches appear in a *discrete* or *confluent* form; the lids are swollen with a characteristic, painful, board-like hardness. The false membrane is of a dull, grayish appearance, and is torn off with difficulty, and carries with it parts of the conjunctiva. If the process is deep, the subjacent structure is pale, infiltrated, and when cut into may be anemic and lardaceous. If the diphtheric inflammation has been ingrafted upon a case of purulent conjunctivitis, the abundant secretion ceases, or becomes irritating and sanious.

Sloughing of the cornea is almost inevitable in severe cases, and rapid destruction of this membrane may take place in twenty-four hours; even in mild cases ulcers may be expected.

Restlessness, fever, alimentary derangements, and nervous phenomena are usual constitutional disturbances, and the disease may be followed by loss of knee-jerk and paresis of various parts of the body. Albumin may be present in the urine, and occasionally diphtheritic conjunctivitis proves to be fatal (Stephenson).

Diagnosis and Prognosis.—This disorder is distinguished from the previous disease by the characteristic board-like infiltration of the lids and the bacteriologic examination, and has nothing in common with the flakes of false membrane sometimes seen in purulent conjunctivitis, from which it is further separated by the character of the discharge and by bacteriologic examination. The prognosis, as may have been inferred, is unfavorable, although with modern treatment more cases are cured without impairment of vision than formerly was

possible. Occasionally, even if the diphtheritic membrane is only slightly developed, rapid necrosis of the cornea ensues.

Treatment.—During the earlier stages cold compresses applied in the manner already described are of doubtful value, because, as corneal involvement is likely, *hot* affusions are more suitable. The eyes should be frequently cleansed with warm boric acid solution or bichlorid of mercury and atropin drops should be instilled. Iodoform salve (or powder) may be freely applied within the conjunctival sac; indeed, vaselin itself is efficient under these circumstances.

Internally, quinin, iron, and mercury have been recommended; the first in suppositories, and the last either as calomel or as the bichlorid; of the latter, $\frac{1}{60}$ to $\frac{1}{40}$ of a grain may be given hourly to a child from three to six years of age. Of all the remedies named, however, the greatest reliance should be placed upon diphtheria antitoxin, which should be promptly administered exactly as it is in ordinary faucial diphtheria. At the first dose, 1500 to 2000 units of antitoxic serum may be injected into the lateral abdominal wall, and repeated in ten or twelve hours, according to the severity of the symptoms.

The sound eye should be guarded by a bandage or by Buller's shield. Isolation of the patient is necessary, especially if the disease appears in the neighborhood of children who suffer from facial eczema or any form of catarrhal conjunctivitis.

In addition to the deep-seated, necrotic variety of diphtheria of the conjunctiva, the disease, according to Uhthoff, Sourdille, Elschmig, and Morax, may assume a benign aspect and a superficial pseudomembranous form. Why virulent diphtheritic bacilli sometimes cause a superficial and sometimes a deep interstitial type of the affection has not, according to Uhthoff and Coppez, been determined. The former author also describes a simple catarrhal conjunctivitis in association with diphtheritic bacilli.

Phlyctenular Conjunctivitis (*Phlyctenular Ophthalmia*; *Scrofulous Ophthalmia*; *Eczema of the Conjunctiva*).—This is a form of inflammation of the conjunctiva, characterized by

the appearance of one or more grayish elevations, situated chiefly upon its bulbar portion in the immediate vicinity of the cornea. Less frequently the phlyctenules appear upon the tarsal conjunctiva, those on the lower lid being of firmer consistence than those on the bulbus (Schiele).

Causes.—The disease is believed to be of constitutional origin, and its subjects are often strumous and badly nourished children. Errors of diet, unwholesome foods, and the abuse of tea and coffee act as predisposing causes. It often follows the exanthemata, especially measles. Infectious rhinitis is always present, and usually the submaxillary and cervical glands are swollen, and there is eczema of the lip and nares. There is a distinct clinical association between this disease and eczema. It is probable that the active micro-

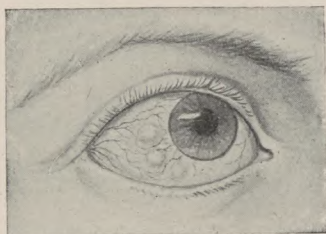

FIG. 93.—Phlyctenular conjunctivitis (Children's Hospital).

organism is the *staphylococcus pyogenes aureus* or *albus*, which is found beneath the epithelium of the affected conjunctiva.

Symptoms.—The disease occurs in a single and a multiple form; the pimples or phlyctenulæ lie near the corneal margin or directly upon it, and are usually from 1 to 3 mm. in diameter.

If the elevations are large, yellow, and contain purulent material, the disease has been called *pustular ophthalmia*.

Under any circumstances it is accompanied by pain, dread of light, injected blood-vessels, and increased lacrimation. The conjunctiva may be transparent, or the disorder associated with a mucopurulent conjunctivitis. After the exanthemata, this association is common.

In the multiple form, numerous minute phlyctenulæ may be scattered over the entire conjunctiva, and are accompanied by

decided general red injection, irritation, and photophobia. The disorder subsides in from ten days to two weeks.

Treatment.—Locally, mild antiseptic collyria, especially a lotion of boric acid, are applicable. Much irritation calls for the use of atropin drops and the *occasional* instillation of cocain to relieve the photophobia. The eyes may be protected by colored glasses.

After the acute symptoms have subsided, the best results are obtained with the yellow oxid of mercury (one grain to the dram) or with calomel, provided the patient is not taking iodid of potassium, otherwise a reaction between the potassium iodid in the tears and the calomel occurs, with the ultimate formation of double iodids, which are caustics (*calomel conjunctivitis*). Applications of borobismuth ointment to the nasal eczema are recommended by Schiele, who also speaks favorably of such antiseptic powders as gallicin, iodogallicin, and bismuth oxyiodid tannate. Linear cauterization of the fornix has been advised in severe cases.

An excellent regulation treatment is a mild course of mercurial laxatives. Simple diet, good air, exercise, and internally quinin, iron, arsenic, and cod-liver oil, complete the therapeutic measures.

Phlyctenular conjunctivitis is so closely allied to phlyctenular keratitis that the separation of the two affections is purely artificial, and this account is a preface to the description of the more exact disposition and relation of the phlyctenulæ, which appears on page 310.

Vernal Conjunctivitis (*Fruehjahr's Catarrh*, Saemisch; *Phlyctæna Pallida*, Hirschberg; *Periodic Hyperplastic Conjunctivitis*, Wicherkiewicz; *Fibroma of the Limbus*; *Spring Conjunctivitis*).—This form of conjunctival disease is characterized by photophobia, stinging pain, considerable mucous secretion, the formation of flat granulations in the palpebral conjunctiva, and a hypertrophy of the conjunctiva surrounding the limbus of the cornea.

Causes.—Definite information in regard to the cause of this disease is lacking. It is possible that some specific micro-organism exists which has not yet been isolated. Although

frequently the disorder returns in the early spring and subsides in the fall and winter, cases may occur in any month of the year, and its designation, *spring catarrh*, is not a good one, because the affection is in no sense a catarrhal one, and it does not necessarily occur in the spring. It is most frequent between the ages of five and fifteen, but occasionally occurs in advanced adult life and in very young children, even those but a few months of age. According to Posey's investigations, it is more frequent in males in the proportion of 85 to 15 per cent. It may accompany the disease known as hay fever. Some writers decline to consider vernal conjunctivitis a distinct disease, but look upon it as a hypertrophic form of chronic conjunctivitis. In a few instances it appears to be hereditary.

Symptoms.—The affection begins like an ordinary conjunctivitis, and is almost always bilateral; a few unilateral cases are on record. There are photophobia, more or less mucous secretion, circumscribed pericorneal injection, and the formation at the limbus of small, gray, semitransparent nodules, which swell up and overlap the edge of the cornea.

Three varieties of the disease are described—the limbus, palpebral, and mixed forms. The conjunctiva of the bulb is injected, that of the lids is slightly thickened and of a dull, pale color, as if brushed over with a thin layer of milk. This milky film seems to be the most constant symptom of the disease, and is to be observed before the granulations appear on the inner surface of the lids. When they appear in typical form, these granulations cover the tarsal conjunctiva, are flattened, and contain deep furrows between them. In the colored race there is a brownish pigmentation of the scleral base of the hypertrophied masses (Burnett).

The disease may be distinguished from trachoma by the flattened appearance of the granulations, the absence of infiltration and pannus, and the history of recurrence at special seasons of the year. Mixed forms of spring catarrh and trachoma have been described (May).

The *pathologic histology* of the lesions has attracted much attention in recent years. According to Schieck, the essential

character of the process is a great increase of the fixed connective-tissue cells of the subconjunctival tissue and a hyperplasia of the fibers. Elastic tissue is abundant in the new growth. The investigations of the tarsal variety of this affection by the author and Shumway show that it is composed of fibrous connective tissue, which forms the main body of the growth and of much round-celled infiltration. The thickened surface epithelium may form invaginations, and sometimes cavities are evident. There is no essential difference between the tarsal and palpebral manifestations of the affection.

The *prognosis* of the disorder is not unfavorable, except in so far as relapses are concerned, which make its course a long one, sometimes lasting from eight to ten years, or even longer. Usually the activity of the process begins to subside after it has existed for six or seven years. Slight opacity of the cornea may result.

Treatment.—During the height of the attack the eyes may be protected with dark glasses. Weak astringents and antiseptic lotions, such as have been recommended for ordinary conjunctivitis, are useful. The application of boroglycerid to the everted lid is sometimes valuable, and the systematic use of a preparation of suprarenal extract, or of adrenalin chloride, 1 : 10,000, is said to be of service, but has proved of no value in the author's practice. Electrolysis has been employed, and brossage has been advised. According to Wicherkiewicz, a collyrium of antipyrin, 10 per cent., and instillations of 2 or 3 per cent. of protargol are efficient. Starr in Buffalo, and recently Allport in Chicago, have recommended the X-rays in the same manner as they are applied in trachoma, and have reported favorable results. There is some evidence to show that the internal administration of arsenic is of advantage.

Follicular Conjunctivitis (*Follicular Ophthalmia*; *Conjunctivitis Follicularis Simplex*; *Trachoma Folliculare*; *Folliculosis*).—This affection is characterized by the presence of small pinkish prominences in the conjunctiva, for the most part in the retrotarsal folds, and usually arranged in parallel rows. The descriptive term conjunctivitis may be applied to the affection if associated with it are the signs of inflammation; if

the latter are absent, the term *folliculosis of the conjunctiva* is more appropriate.

Causes.—The disease arises under the influence of bad hygienic surroundings, especially in pauper schools, where it may appear as an aggravated epidemic, but it is frequently seen in mild form, especially among children during their school years, particularly if they are the subjects of anemia and chlorosis. Indeed, in so large a percentage of school children can tumefaction of the conjunctival lymph-follicles be found that the name *school-folliculosis* has been suggested by Greeff. Evidently refractive errors are the exciting cause of many of these cases. Enlargement of the follicles may also be caused by local irritants and some medicaments—for example, atropin (see page 293).

Much difference of opinion exists as to whether folliculosis should be placed in a separate category from granular conjunctivitis, or whether it should be regarded as an early stage of the latter disease. Although transitional forms apparently exist, the evidence, clinically at least, warrants the belief that this affection is distinct from granular lids, because folliculosis occurs where trachoma is unknown, and because the follicles disappear without leaving a trace of their existence or producing scar tissue in the conjunctiva. Histologically, however, there is no decisive difference between fresh follicles and fresh trachoma bodies. It would seem, as Greeff insists, that folliculosis may arise under the influence of various excitants, and in this sense is a symptom and not a distinct disease.

Symptoms.—The children—for it mostly occurs in children and young people—complain of slight dread of light and inability to continue at close work, and inspection reveals numerous round elevations in the conjunctiva, chiefly along the fornix, which are tumefied lymphatic follicles. The color of the follicles varies from nearly white to a decided pink. After their disappearance the conjunctiva regains its natural state.

If with the enlarged follicles inflammatory symptoms are combined, then the disease is a true *follicular conjunctivitis*; the lids are swollen, reddened, and their margins streaked with secretion, which, at first thin, may become more purulent and

quite abundant. Under certain circumstances the disease resembles the condition termed "swelling with catarrh" (page 247), except that the development of the follicles is much more evident. The inflammatory form of the affection may assume a more *chronic type*, with special development of the follicles in the fornices, and only secretion enough to stick together the lids in the morning.

The disorder is to be distinguished from granular lids by observing that the small bodies are neither so large as true granulations nor so highly colored as hypertrophied papillæ; that the mucous membrane is not affected more deeply than the lymphatic follicles; and that cicatricial changes are not present.

The *prognosis* is good in so far as the fate of the mucous membrane is concerned, but the disorder is troublesome and will often last for months, and, under imperfect hygienic surroundings and in crowded asylums, may prove to be a stubborn affection.

Treatment.—Locally, boric acid, either alone or made up with a few minims of alcohol to one ounce of water, weak bichlorid solutions, and occasional applications of boroglycerid or tannin and glycerin are useful. A salve of one-half grain of sulphate of copper to the dram of vaselin has been highly extolled. If there is much secretion, the usual treatment of conjunctivitis is required, especially silver and its various salts.

Refractive error, if it exists, should be corrected with appropriate glasses, because ametropia aggravates the disorder. In stubborn cases, especially in asylums, expression of the swollen follicles with suitable forceps should be performed (see page 768).

Granular Conjunctivitis (*Granular Lids; Trachoma; Egyptian Ophthalmia; Military Ophthalmia*).—This is a disease of the conjunctiva in which this membrane loses its smooth surface, owing, in the language of Saemisch, to an inflammatory infiltration of its adenoid layer, associated with the development of follicles ("granulations") and enlargement of the so-called papillary layer. After absorption and metamorphosis of the inflammatory material, cicatricial changes are found.

Causes.—Formerly it was the custom to separate this disease into two forms—*acute granulations*, or *acute granular conjunctivitis*, and *chronic granulations*, or *chronic granular conjunctivitis*, and certain systematic writers—for example, Saemisch—continue this distinction. In so far as the author's observations are concerned, they lead him to agree with those who maintain that the so-called acute trachoma, at least in the majority of cases, represents an admixture of ordinary granular lids and acute conjunctival catarrh.

Granular conjunctivitis may arise apparently under the influence of bad hygienic surroundings, and in institutions where the inmates are crowded together the disease may readily spread.

Certain individuals, especially of lymphatic constitution, are supposed to be predisposed to granular lids, and although its subjects are often pale and anemic, because they live in badly ventilated homes, there is no known constitutional disorder which causes the disease, as it may attack those who are in perfect health. This predisposition is not confined to individuals, but includes races, the Mongolian race being especially liable to the affection. It is exceedingly common among certain poorer classes in Ireland and Russia, and Jews of the same social grade are very prone to be affected. The Indians of our own country are frequently attacked, while pure negroes are almost exempt. Boldt, however, doubts the potent influence of race. A few observers believe that there must exist in the form of a dyscrasia a predisposition to this disease (Burnett).

Among the immigrants to our country—Poles, Jews, Russians, and Italians—the disease is common, and occasions much anxiety among those whose duty is concerned with the inspection of these foreigners. The determining factor, however, is not so much connected with racial predisposition as with the uncleanly habits and unhygienic surroundings of those who are the subjects of the affection. The geographic distribution of trachoma has attracted much attention, and it has been found that the dwellers in certain regions of the earth where the climate is damp are readily affected, while an

altitude of 1000 feet confers comparative immunity from the disease and facilitates its cure.¹

Bacteriology of Trachoma.—Transference of the morbid material from a trachomatous conjunctiva to another eye, particularly if its conjunctiva is inflamed, may result not only in a purulent conjunctivitis, but in a disease like the one from which it came. In this sense the secretion is specifically contagious. Hence it seems likely that granular conjunctivitis results from the action of a special micro-organism or its toxin, but as yet it has not been isolated. The diplococcus (*trachoma coccus*) described by Michel, Sattler, and other authors has not been proved to be a cause of the disease, and the *trachoma bacillus*, recently isolated by L. Müller, has been shown by a number of authors (Zur Nedden, Arnold Knapp) to be identical with the influenza bacillus, to be an accidental association with trachoma, and not a cause of the disease.

A fungus, resembling *microsporion furfur*, active in rabbits, has been described by Noiszewski; parasitic protozoa have been found by Pfeiffer and suspected by Ridley, and Leber has observed peculiarly formed bodies, but the bacterial or protozoal origin of the disease has not been proved, although its contagious nature is undoubted, especially when the eruption of the granulations is associated with free discharge.

Pathology and Varieties of Trachoma.—The pathognomonic appearance and essential element of the disease trachoma are the "granulations,"² or "trachoma bodies," or follicles, but the life history and pathologic histology of these bodies and the identity or non-identity of folliculosis and granular lids have not been entirely settled.

Two views have been held—the one that the trachoma bodies have a special pathologic character; the other that they are derived from the lymphatic follicles, which, although poorly developed, are probably present in the natural human conjunctiva, and some authors declare that these follicles and

¹ According to Burnett, trachoma occurs at an altitude of 4700 feet. Van Müllingen denies the influence of altitude and an immunity for certain races.

² It should be remembered that the word "granulations" refers to the characteristic feature of trachoma, and not to surface granulations which may form during the course of the disease.

their changes originate all the anatomic and clinical qualities of trachoma. Although it may not be possible to distinguish in the early stages trachoma bodies from enlarged lymphatic follicles, there is certainly a difference in the nature of the two conditions.

Mutermilch doubts the contagious and infectious nature of trachoma, and asserts that any form of conjunctival inflammation may develop into granular disease and that the follicles simply depend upon degrees of lymphoid infiltration.

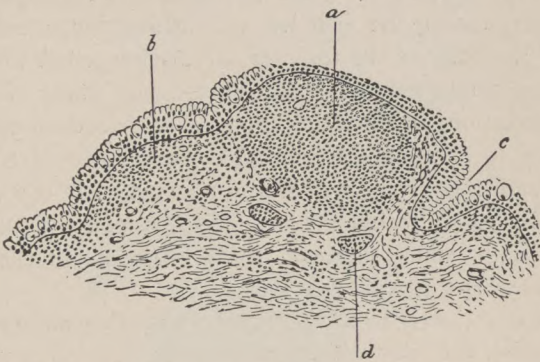

FIG. 94.—Trachoma of the retrotarsal fold: *a*, Follicle; *b*, diffuse infiltration; *c*, Henle's gland with goblet-cells; *d*, lymph-vessel filled with leukocytes ($\times 30$) (Holden).

The following varieties of chronic trachoma have been recognized by systematic writers:

1. *Papillary trachoma*, in which the trachoma bodies or follicles are sparsely present and hidden from view by hypertrophied conjunctival papillæ, or, more accurately, pseudo-papillæ. The blood-vessels are enlarged, and there is marked increase in the number of lymphoid cells. The development of the follicles in the adenoid layer lifts above them the thickened epithelium. This form is sometimes spoken of as *chronic trachoma*.

2. *Follicular trachoma*, in which the presence of the "follicles" or trachoma bodies is the chief characteristic. These bodies are round collections of lymphoid cells which may possess an incomplete capsule, and which, as before stated, are

elaborately developed in the adenoid layer of the conjunctiva. Some authors consider follicular conjunctivitis (page 274) a variety of this type. Systematic writers have differentiated the following cellular elements in the trachoma follicle: lymphocytes, which form the chief constituent of the peripheral zone; mononuclear leukocytes, which compose the chief portion of the follicle; phagocytes, which are found among the leukocytes; and certain accessory elements—for example, multinuclear cells, etc. Beneath the follicles are dilated lymph-vessels, and blood-vessels may extend into the follicles. The lymphadenoid tissue surrounding the follicles is infiltrated with leukocytes. Some of the cells of the follicles are discharged or absorbed; others are converted into connective-tissue fibers, which, by their contraction, produce the changes described on page 283. According to Parsons, the invariable termination of trachoma in cicatrization is brought about by absorption of the contents of the follicles and proliferation of the connective tissue of the conjunctiva, it being doubtful if the elements of the follicle can themselves form fibrous tissue.

In one form, designated by Knapp *non-inflammatory follicular trachoma*, the spawn-like granulations develop in the conjunctiva without evidence of inflammation, and have been regarded as analogous to nasopharyngeal adenoid hypertrophies.

3. *Mixed trachoma*, in which the follicles or bodies lie among hypertrophied and inflamed papillæ, but are not hidden by them. This type is sometimes described as *diffuse* or *complicated trachoma*.

4. *Sclerosing trachoma* (Knapp), in which, after an initial stage of ordinary granulations, leathery (fibrous), flattened excrescences develop in the upper tarsal and retrotarsal conjunctiva.

5. *Cicatricial trachoma*, in which atrophy and scar tissue are manifest—"the end stage of uncured cases" (Knapp).

Although the separation of granular lids into these varieties is convenient from the clinical standpoint, such a separation cannot be maintained on histologic grounds. Indeed, Saemisch maintains that the terms papillary and follicular trachoma

should be avoided, as the first corresponds with blennorrhea, and the second with follicular conjunctivitis. He also deprecates the name "mixed trachoma," and believes the disease should be divided into *simple granular conjunctivitis* and *granular conjunctivitis in the stage of cicatrization*.

Symptoms.—The "granulations or follicles" often appear without antecedent inflammation, and so insidiously that their real nature is for a time unknown to the patient. They usually develop in the form of grayish-white, semitransparent bodies, which vary in size according to their stage of development, and which, from fancied resemblances, have been called "sago-grain" or "vesicular" granulations. They may be disseminated or arranged in parallel rows, and have sometimes

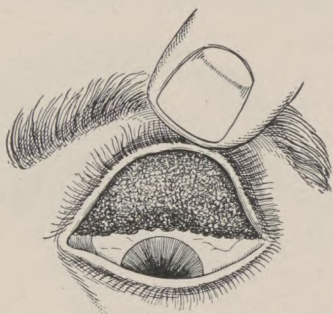

FIG. 95.—Follicular trachoma (Johnson).

been likened to the appearance of frog's spawn (follicular trachoma). The granulations are, for the most part, confined to the palpebral conjunctiva, and the upper retrotarsal fold, which is a favorite location, should be well exposed during the examination. Occasionally granulations are found upon the caruncle and semilunar folds.

The mucous membrane is pale or yellowish-red, unevenly rough, and contains the trachoma bodies, or follicles, which have a more or less deep situation and fill up the tissue. If they have not followed an acute process, there are few or no irritative manifestations and little discharge—perhaps only sufficient to glue together the lids. As time goes on the closely packed masses compress the true conjunctival tissue and its

circulation, and a superficial vascularity of the cornea may appear. This stage may last for months and be subject to numerous variations.

In the next stage vascularity is increased, the follicles grow larger, soften, and their contents are forced out by the pressure of the surrounding infiltrations, forming, in association with the hypertrophied conjunctival papillæ, red protuberances (hypertrophied pseudopapillæ). This period is associated with strong irritation and mucopurulent or purulent secretion, photophobia, local pain, and corneal complications.

During the time of fatty degeneration and softening, which by some authorities is deemed a process of ulceration, fresh follicular (granular) eruptions take place, in turn to go through the same changes which their forerunners have undergone.

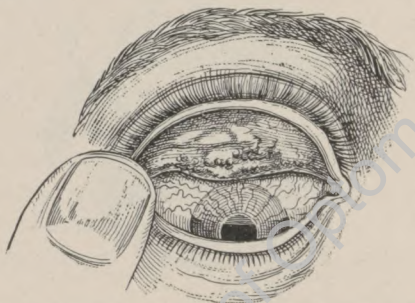

FIG. 96.—Typical granular lid and beginning cicatrization, with pannus (Berry).

The mucous membrane now has a flesh-red appearance; it is with difficulty that the "granulations" are distinguished from the papillæ, and indeed they are united with them, forming variously shaped diffuse or isolated protuberances. Sometimes resorption of the follicles, which can take place at any stage, appears to occur by retrogression without softening. Usually degenerative changes in the cells take place. Fusion and softening of the closely packed follicles may be followed by hyaline degeneration, giving rise to a gelatinous appearance, which is sometimes designated *gelatinous trachoma*.

In the final stage cicatrization begins, and gray-white scar-lines appear, intersecting the remains of the old "granulations." When these cicatrices lie parallel to the ciliary bor-

ders, they present, on eversion of the lid, a typical appearance¹ (Fig. 96).

By a gradual process of cicatrization of the old "granulations" and successive new crops, a chronic induration and diffuse scar tissue results (cicatricial trachoma). This being firmly attached to the tarsus, which itself has undergone softening through a lymphoid infiltration, contracts, and the deformities of the lid and its border, so common in this disease, result. The fibroid induration of the mucous membrane affects all portions, and there may be almost entire obliteration of the conjunctival sulcus, or the membrane may undergo a species of drying up, to which the name *xerosis* has been applied. Individuals with granular lids, in the stage of thickening of the mucous membrane, have an almost characteristic sleepy look, peering uncertainly through narrowed palpebral fissures, caused by the ptosis-like droop of their indurated eyelids.

In so-called *acute granular conjunctivitis* the lids are swollen, the conjunctiva reddened, the conjunctival pseudopapillæ hypertrophied and elevated by the underlying lymphoid infiltration, while between are found the yellowish, round "granulations." The dread of light is intense, and in forcible separation of the lids scalding tears gush out, and later mucopurulent discharge appears. Still later, vascularization and ulceration of the cornea may appear. As before stated, many authors are disinclined to regard these manifestations as a special form of trachoma, but consider them to be a mixture of granular lids and catarrh; acute exacerbations of chronic trachoma are common.

Sequelæ of Granular Lids.—The most important results of long-standing granular lids are trichiasis, distichiasis, and entropion, conditions already described (page 231), atrophy and shrinking of the conjunctiva from cicatricial changes (page 294), cloudiness and ulceration of the cornea, and *pannus*.

Pannus may be looked upon as a form of *vascular keratitis*, which always begins in that portion of the cornea covered by

¹ It is convenient thus to divide the disease into three stages, as Raehlmann has done, but it is not always possible to separate sharply each stage by symptoms or appearances peculiar to itself.

the upper lid, but which, in severe cases, may involve its entire surface. It depends upon the formation of new blood-vessels between the corneal epithelium and Bowman's membrane, associated with collections of round cells. It may be composed of only a few vessels (*pannus tenuis*), or be thick, fleshy (*pannus crassus*), and bulging in appearance. If softening and ulceration occur, the true corneal tissue is invaded.

It is usually taught that pannus is mechanical in origin and is caused by the friction of the granulations. According to Raehlmann, however, it should not be considered as a simple traumatic irritation, but as a follicular process, with the formation of lymphoid infiltration, analogous to the same pathologic condition in the conjunctiva; in short, pannus is to be regarded as a special implantation of the trachoma process in the layers of the cornea. Mutermilch believes that pannus does not depend upon roughness of the conjunctiva, but upon the destruction of living epithelium, and when this is regenerated, the pannus subsides. Extensive and deep ulceration may complicate pannus, which in turn may lead to the development of iritis; or the cornea may become entirely opaque; or, finally, the ulceration may be followed by perforation of this membrane and staphylomatous bulging.

Diagnosis.—This usually presents no difficulties. The disease is made evident by direct inspection of the everted lids, unless the associated swelling of the papillæ is so great as to obscure the "granulations," especially in the forms of papillary trachoma. Hypertrophied conjunctival papillæ, chronic blennorrhea, and surface granulations must not be mistaken for trachoma. The clinical distinctions existing between trachoma and follicular conjunctivitis have been pointed out. Great care should be exercised in the inspection of immigrants, and those undoubtedly trachomatous should be deported. All suspected persons, and all those in whom the diagnosis is uncertain, should be isolated and detained until the exact nature of their conjunctival trouble is ascertained.

Prognosis.—Under the best circumstances, granular lids, when well established, is a tedious disease, and greatly endangers the vision of the patient. Relapses are frequent, and at

any time the disorder is likely to assume an intense inflammatory action. Its contagious character renders the affection especially dangerous in schools, and in any institution where large numbers of inmates are gathered together. The discharge, even when present in slight degree, is readily conveyed from one subject to another by the careless use of towels and common utensils. Great caution is necessary under such circumstances to prevent a disastrous epidemic.

Treatment.—The treatment of chronic granular lids includes the application of caustics, astringents, antiseptics, and certain so-called specific remedies; operative procedures; and general medication.

Local applications of astringent and caustic preparations are used to cause absorption of the "granulations," but these should not be of such strength as to produce cicatricial changes more harmful than the original malady.

A variety of substances have been employed; indeed, it is safe to assert that there is scarcely an antiseptic or caustic agent whose use is permissible in connection with ocular disorders that has not been used in the effort to alleviate the symptoms of this disease. If granular conjunctivitis is associated with much discharge in the sense of mucopurulent or purulent secretions, the ordinary antiseptic and slightly astringent lotions are useful, and should be freely employed to irrigate the conjunctival cul-de-sacs. Those which serve the best purpose are saturated solutions of boric acid, bichlorid of mercury (1 : 5000 or 1 : 10,000) and cyanid of mercury (1 : 1500).

Formerly, during the stage of conspicuous lymphoid infiltration and decided follicular eruption, without the presence of much discharge, the direct application to the everted lids of strong solutions of bichlorid of mercury (1 : 300 or 1 : 500) were much employed, and at one time the author was impressed with their value, but in recent years has practically discontinued them.

In the stage of softening of the granulations and swelling of the conjunctival pseudopapillæ, associated with mucopurulent and purulent discharge, in addition to flushings with the antiseptic solutions already mentioned, nitrate of silver is of

value, employed in the manner already described (page 256). Generally it is not necessary to use a solution stronger than 2 per cent. Instead of nitrate of silver, argyrol and protargol in the usual strengths may be employed, and certainly have a favorable action, although not more favorable than nitrate of silver. In this stage solutions of permanganate of potassium, 1 : 3000 and 1 : 5000, have been advocated, while stronger solutions, 1 : 1000, have been applied directly to the everted lid.

At one time sulphate of copper was almost universally employed in the treatment of trachoma, and the author is convinced that it still occupies a useful place in the management of this affection. When the eruption of new granulations is associated with beginning cicatricial metamorphoses of old crops and their surrounding tissue, this remedy is of value. The crystal of sulphate of copper should be smooth and carefully applied to all portions of the affected areas, especially to the retrotarsal folds, and the treatment followed by washing the surface with cold water. It is a painful remedy, and in sensitive patients there is no objection to cocainizing the eye. In order to render sulphate of copper painless, it has been suggested to fuse it into a crayon composed of this drug, orthoform, holocain, and gum tragacanth.

In place of sulphate of copper, copper citrate (cuprocitrol), originally recommended by F. R. Von Arlt, has found favor with some surgeons. It may be employed in a 5 or 10 per cent. ointment, which is introduced well in the conjunctival sac, and gentle but thorough massage used immediately afterward.

During the later stages of trachoma, in order to hasten the absorption of remaining granulations and perhaps to prevent the tendency to xerosis, boroglycerid (30-50 per cent.) is a useful remedy, applied in the usual manner with a cotton mop. In mild cases, or after an impression has been made with stronger caustics, a favorite astringent is tannin and glycerin (30 to 60 grains to 1 ounce), or the everted lids may be touched with an alum crystal. Among the many additional remedies which have been tried in this affection, the following may be mentioned: Liquid carbolic acid, liquor potassa, beta-

naphthol, hydrastin, iodoform, or aristol (in powder or salve), an ointment of the yellow oxid of mercury, calomel, iodid of silver, ichthargan (2 to 3 per cent.), itrol in powder, ichthyol, and cyanid of mercury (1 : 500), which is energetically rubbed by means of a tampon of cotton wool over the granular surface.

Granular lids are liable at any time to take on acute symptoms: increased discharge; exacerbation of pannus, with clouding and ulceration of the cornea; hyperemia of the iris; and acute pain in the brow and temple. Usually severe local applications must be discontinued, and the treatment instituted which is applicable to acute conjunctivitis, and which need not be here repeated. Hot compresses are often agreeable, and the pupils should be dilated with a solution of atropin or scopolamin. In this stage, and, indeed, in other stages, especially if pannus is present, it would seem that dionin is of some value.

The X-ray treatment of trachoma has occupied a very large share of attention within the last year or two, and is especially recommended by Mayou, Stephenson, Walsh, and other surgeons. According to Mayou, the patient should be seated, with the lids everted and properly protected, at a distance of nine inches from the anode. A self-regulating tube, having a spark-gap of 4 inches and a current of 6 amperes, is employed. Four minutes' exposure is given for six successive days, and after a week's rest, if the reaction is not too severe, the lids are exposed three to five times a week, until a slight reaction begins to be apparent. At about this period the granules are said to disappear, and when they have all been absorbed the treatment must stop, as it requires some weeks for the infiltration set up by the X-rays to subside.

Stephenson and Walsh recommend a tube having a resistance equal to a 7- or 8-inch spark, with a current of 5 amperes and 20 to 25 volts. The eye is placed 8 inches from the anode, and the exposure continued from ten to fifteen minutes. In order to avoid X-ray dermatitis, a lead mask may be required.

The author's experience with this method of treatment is too limited to render an expression of opinion from him of value.

In the few cases in which he has used it and seen it employed the results were fairly good, but not any better than those obtained by ordinary therapeutic agents or operative procedure. With improved technique, and particularly with the ability to measure the exact dosage of the rays, it would seem that the method offers a fair prospect of success, and should be given the fullest trial. Radium has also been used in the treatment of trachoma.

Stephenson and Walsh also recommend the application of the *high-frequency current* through a vulcanite electrode applied to the upper lid in the treatment of severe trachoma.

Operative Procedures.—These include the various methods for removing the granulations: Scarification of the conjunctiva; abscission of the granulation; excision of the retrotarsal fold or of a strip of the infiltrated fornix; removal of a part of the tarsal conjunctiva at the same time that the strip of infiltrated fornix is excised (the so-called combined excision); extirpation of the tarsus (Kuhnt's extirpation) and squeezing or rolling out the trachoma follicles with suitable instruments, especially with Noyes's, Knapp's, or Kuhnt's forceps. Removal of the granulations by means of a curet or stiff brush, and then rubbing into them strong solutions of bichlorid of mercury or cyanid of mercury (*grattage, brossage*), are measures that have been much employed. The methods of applying the various operative procedures are described on page 768.

Of the methods just enumerated, expression of the follicles with suitable forceps, particularly in the so-called follicular forms of trachoma, is the most satisfactory, although both simple and combined excision of the infiltrated fornix sometimes yields exceedingly satisfactory results. Some surgeons, notably Mr. George Lindsay Johnson, recommend electrolysis in the treatment of trachoma.

Treatment of Trachoma with Pannus.—If the pannus is limited in degree, it requires no special treatment, as it will disappear with the absorption of the granulations; but if it is extensive, and especially if associated with ulceration, special treatment should be directed toward its cure. This includes

the local remedies which are appropriate for a vascular keratitis, namely, an antiseptic lotion, the various mydriatics, and occasionally dionin.

Inveterate pannus, without ulceration of the cornea, at one time was treated by the production of a violent conjunctivitis, characterized by the formation of a somewhat clinging false membrane, with a 3 per cent. infusion of *jequirity*, painted upon the everted lids. This method was introduced by de Wecker to substitute the old-fashioned inoculation of the conjunctiva with blennorrhic pus. It has also been advised to apply the same drug in fine powder, a little at a time, exactly upon the portions of the granulations to be absorbed. The author has not been favorably impressed with *jequirity*, but Masselon and others continue to use it in selected cases, and think it has fallen into undeserved disuse. It has been especially recommended in this country by Cheatham and Sweet in recent years.

Since the introduction into ophthalmic practice of *jequiritol* and *jequiritol serum* by Roemer, these substances have been much employed in the treatment of trachoma. *Jequiritol* is an extract made from the seed of the *abrus precatorius*. It is used in a sterile solution mixed with 50 per cent. glycerin, so that an exact dose can be given without evil effects, which was not possible with abrin or the old infusion. According to Casey A. Wood, who has published directions for its application according to Roemer's method, it should be used as follows: The drug comes in four different degrees of strength. A single drop of No. 1 is instilled into the conjunctival sac by means of a capillary tube. If no severe reaction follows, the dose must be daily increased until a typical *jequiritol* inflammation develops. Occasionally no reaction occurs until No. 2 is used, when the acute inflammation is finally induced, and subsides in a few days. Subsequently the eye will endure a still stronger dose. Immunity is obtained after a number of inflammatory attacks, and at last the strongest dose produces no effect. If twenty-four hours after the employment of a dose the inflammation appears to be too severe, several drops of the *jequiritol serum* should be instilled into the eye frequently

during the day. According to Hoor, who has had an extended experience with the drug, jequiritol is indicated in old trachomatous pannus with cicatrized and degenerated conjunctiva. It is contraindicated in purulent processes of the cornea, in recent opacities, and in fresh trachomatous pannus. In spite of all care, certain complications may arise—for example, edema of the lids, pain, facial eczema, and suppuration of the lacrimal sac. Evidently jequiritol is not without danger, and should be restricted to the cases already described.

The operation of *peritomy*, which consists of an excision of a ring of conjunctival tissue surrounding the cornea, has been much practised for the relief of severe pannus. Another method is to scrape away the opaque and vascular areas in the cornea with a small knife (Gruening). If the palpebral fissure becomes contracted by cicatricial changes, or if during inflammatory periods in trachoma the lids dangerously compress the cornea, the operation of *canthoplasty* affords relief.

General Medication.—It is a mistake to depend solely upon local measures for the relief of granular conjunctivitis for, although the disease has no proved constitutional origin, its subjects give frequent evidence of malnutrition, and are sometimes affected with tuberculosis. Hence, in addition to every advantage that fresh air,—if possible, at a high elevation,—good food, and pleasant hygienic surroundings can give them, iron, cod-liver oil, hypophosphite of lime, arsenic, and, in short, a general tonic regimen should be ordered. Suitable attention to the alimentary tract is important.

Parinaud's Conjunctivitis (*Infectious Conjunctivitis; Septic Conjunctivitis; Lymphoma of the Conjunctiva* [Goldzieher]).—This rather rare form of conjunctival affection was first accurately described by Parinaud in 1889, and has in recent times been the subject of very extended researches, particularly by Chaillous in France, and Gifford, Verhoeff, and G. S. Derby in this country. According to the last-named authors, the disease has been observed only in the temperate zone, and occurs a little more frequently in the autumn than at other seasons. The sexes are about equally affected, and all ages seem liable to it, the youngest patient recorded being

two years of age and the oldest fifty-nine. More commonly it is a unilateral than a bilateral disease; indeed, only a very few times have both eyes been affected.

The chief symptoms are the following: Swelling of the lid, usually most marked in the upper lid, hyperemia and edema of the bulbar conjunctiva, and a moderate mucopurulent discharge. The characteristic conjunctival lesions consist of large, reddish, semitransparent polypoid vegetations, small yellowish granules, erosions, and superficial ulcers. Sometimes the conjunctival growths are pedunculated. Very rarely corneal changes in the form of keratitis have been described. Glandular involvement usually takes place simultaneously with or very soon after the development of the ocular disease. In a few instances it has preceded them. Most often the preauricular glands are affected; more rarely the retromaxillary, the parotid, the submaxillary, and the cervical. Occasionally acute tonsillitis has been noted. The disease may last from one to five months.

So far, investigations have failed to isolate any of the known micro-organisms as a causative agent of this disease, although McCrae found in one case a bacillus which resembled the Klebs-Loeffler bacillus, which he regarded as the probable excitant of the ocular inflammation. Parinaud believed that the disease was of animal origin, but Verhoeff and Derby regard this theory, at present at least, unsubstantiated. Microscopic examination of the excised tissue reveals cellular infiltration, consisting of lymphoid and phagocytic cells and marked cellular necrosis.

The *treatment* recommended includes the ordinary antiseptic collyria, nitrate of silver, or the newer silver salts, applications of sulphate of copper, and excision of the granulations. The injection of antidiphtheritic serum has been tried.

Chronic conjunctivitis (*chronic ophthalmia*), the result of an acute blennorrhoea, has been referred to on page 264.

As an independent disorder, and assuming more the type of a hyperemia, it is a common disease in elderly persons. There are hyperemia, thickening of the papillary layer of the tarsal conjunctiva, swelling of the caruncle,

soreness of the edges of the lids, and slight mucopurulent discharge.

Treatment.—Cleanliness, with antiseptic lotions, the application of “lapis divinus,” an alum crystal, or glycerol of tannin (gr. x-f ʒj), are useful local measures. Aqueous solutions of suprarenal extract (8 per cent.) or adrenalin chlorid (1 : 10,000) will temporarily dissipate the congestion, but the author has not been able to persuade himself that they are curative in their action. The puncta lachrymalia should be examined, and if they are closed, they should be dilated and the lacrimal passages irrigated with an Anel syringe, and the nasal chambers should be carefully treated. Refractive error, which may keep up congestion, requires correction.

Egyptian and military conjunctivitis are terms which have at different times been loosely used to describe all forms of conjunctival inflammations occurring in crowded barracks and similar institutions, which assumed an epidemic tendency, pursued a more or less chronic course, and hence included varieties of acute and chronic blennorrhœa and mucopurulent conjunctivitis, in addition to those cases which possessed as a fundamental diagnostic symptom “granulations” of the conjunctiva, and which eventuated in the formation of cicatrices.

Lacrimal conjunctivitis is really a form of chronic conjunctivitis depending upon obstruction of the lacrimal passages and the frequently associated blepharitis, and in the discharge of which *streptococci* are found. The eyelids are inflamed upon their borders, the cilia gathered in little tufts by the formation of small pustules at their bases, the conjunctiva is injected and tear-soaked, and there is a somewhat gummy discharge. This form of conjunctivitis may be complicated, according to Parinaud, with hypopyon and iridocyclitis.

The *treatment* requires that the lacrimal passages shall be rendered patulous, in addition to the ordinary remedies suitable for chronic conjunctivitis and ulcerated blepharitis.

Lithiasis conjunctivæ is a troublesome condition caused by a calcareous degeneration of inspissated secretion in the acini of Meibomian glands. It is more commonly seen in elderly people than in young subjects, especially in such as

are rheumatic. On everting the lids, numerous small, yellowish-white concretions will be seen, distinctly gritty to the touch. These act like so many foreign bodies, and produce considerable irritation and pain.

Each concretion should be removed with a fine needle, the conjunctiva having first been rendered insensitive with cocain.

Toxic conjunctivitis is a name suited to those forms of conjunctival inflammation caused by certain chemicals, by insects, and by the prolonged use of the mydriatics (notably atropin) and the myotics.

Atropin conjunctivitis occurs at all ages, but is commonest in old people. Sometimes it will appear after only a few drops of the solution have been used, but usually not until the drug has been employed for a long time. It has been attributed to impurities in the drug, to the existence of free acid, to the presence of a fungoid growth, and to idiosyncrasy. In a number of instances arthritic history has been obtained (Collins). The disease usually appears in the form of follicular granulations, sometimes associated with much swelling of the lid and eczema of the surrounding tissue. (See also page 275.)

Eserin, hyoscyamin, duboisin, and homatropin less commonly cause this affection, and the same disorder has been reported as the result of the prolonged use of cocain.

Conjunctivitis occurs among those who work in anilin dyes, and from chrysophanic acid, when this has been used as an ointment in skin affections. Anilin not only causes conjunctivitis, but may strain the conjunctiva and cornea.

Conjunctivitis caused by caustics, acids, and other strong irritants is elsewhere considered. Conjunctivitis may follow the sting of flies and other insects, and has been described as due to the presence of larvæ in the conjunctival sac (*larval conjunctivitis*).

The *treatment* in general demands the removal of the cause, and in atropin conjunctivitis applications of tannin and glycerin and of an alum crystal are useful. In some instances the author has found a 1 per cent. solution of creolin of

service. A bland ointment for the irritated cutaneous surface and the ordinary antiseptic lotions are indicated.

Conjunctivitis Nodosa (*Ophthalmia Nodosa*; *Pseudo-tuberculosis of the Conjunctiva* [Wangenmann]).—This disease is caused by the irritation of caterpillar hairs which have lodged in the conjunctiva, cornea, or iris, and was first described in 1883 by Pagenstecher. In addition to conjunctival congestion and pericorneal injection, the disease is characterized by a number of grayish or yellowish semitransparent nodules, which are located in the conjunctiva and episclera, the most usual situation being the ocular conjunctiva between the lower border of the cornea and the fornix. In a case studied by the author and E. A. Shumway, twenty-seven such nodules could be differentiated, those directly in the center of the collection being somewhat confluent, and assuming a crescentic and circular appearance. The lesions strongly suggest tubercle of the conjunctiva; and, indeed, the disease is called pseudo-tuberculosis of the conjunctiva by some authors. The center of each nodule usually contains a caterpillar hair, and is surrounded by round cells, giant cells, and externally by spindle cells and a capsule. It is not definitely decided whether the irritation is a mechanical one, or whether it is due to some constituent of the hairs. Not only is the conjunctiva affected, but the hairs may penetrate the cornea, enter the iris, and there form the nodules which have been described. It is probable that they may even reach the choroid. The disease is generally caused by certain species of caterpillar, particularly *Lasiocampa*, or *Bombyx* (*B. rubi*, *B. pini*), *Liparis* (*L. monacha*, *L. dispar*), etc. In the case studied by the author and Dr. Shumway, the hairs of the *Spilosoma virginica* were identified. The treatment should consist in excision of the conjunctival nodules and the ordinary remedies for conjunctivitis. A somewhat similar disease, clinically resembling trachoma, has been described by Markus as the result of the implantation of plant hairs.

Xerophthalmos (*atrophy of the conjunctiva*; *xerosis*) is the name employed by systematic writers to describe a dry, lusterless, and shrunken appearance of the conjunctiva,

and is recognized under two forms—*parenchymatous* and *epithelial*.

The former type results from cicatricial changes which involve the deep layers of the conjunctiva; the sulcus is obliterated, and the lids, in severe cases, are attached to the eyeball, while the cornea is opaque. The surface of the conjunctiva of the lids is smooth, dry, and almost leathery to the touch. Granular lids, diphtheritic conjunctivitis, pemphigus, and essential shrinking of the conjunctiva are the causes of the disorder.

Treatment is of no avail, but some comfort may ensue by instilling glycerin and water or by the local use of an emulsion of cod-liver oil.

In the *epithelial type* the exposed ocular conjunctiva becomes dry and has a lack-luster appearance; cheesy flakes form, and the membrane is greasy and thrown into folds. A short bacillus (*xerosis bacillus*) has been found in the secretion of these cases, but its pathogenic character is doubtful. This form of xerosis sometimes occurs in epidemics, associated with night-blindness, and is seen among people of poor nutrition—for instance, during prolonged fasts—or among those whose eyes have long been exposed to sunlight. It is also one of the symptoms of keratomalacia in infants. According to Stephenson, the disease is not rare. Night-blindness is not always present, but usually there are signs of torpor of the retina, with contraction of the visual fields and reversal of the red and green fields (see also page 627).

The *treatment* demands a nutritious diet, a soothing collyrium, dark glasses, and removal from the surroundings which have caused the difficulty.

Amyloid disease of the conjunctiva is a rare disorder in which pale, yellowish masses appear chiefly in its palpebral portion. It has been supposed to arise from granular conjunctivitis, but, according to Raehlmann, the growths are independent of trachoma.

Extirpation is the proper mode of treatment. Their structure is analogous to lymphoid tumors in which a hyaline degeneration may be found, and which in all probability is an

antecedent condition (Raehlmann, Kubli). The diagnosis can be made with certainty only by submitting the tissue to the iodine test. Herbert has described hyaline, or, as he prefers to call it, *colloid* degeneration of the conjunctiva.

Conjunctivitis Petrificans.—In this rare disease, described by Leber in 1895, a number of irregular white, opaque spots appear in the conjunctiva, which are slightly elevated above the surface and covered by epithelium. The surrounding conjunctiva is reddened and somewhat inflamed, and any portion of it may be affected, and in advanced stages the disease may spread to the bulbar conjunctiva and the tissue of the lids. The disease may assume a recurring as well as a spreading nature, and in any event is a chronic one, and may last for months or even years. Nothing is known of the etiology of the disease, the white spots consisting of deposits of lime associated with an organic base. All cases thus far reported have occurred in young females.

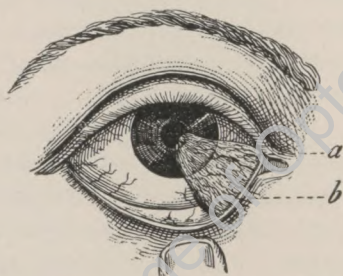

FIG. 97.—Large pseudo-pterygium, the result of a lime-burn.

Pterygium is a peculiar, fleshy growth, consisting of hypertrophy of the conjunctiva and subconjunctival tissue. One or both eyes may be affected. Its most usual situation is at the inner side of the eyeball, corresponding to the course of the internal rectus muscle; more rarely it develops at the outer, and very exceptionally at the upper or lower, part. When the fan-shaped expansion arises from the semilunar fold and caruncle, it converges as it approaches the cornea, the center of which it rarely passes.

The growth is rare in young subjects, and practically never

occurs in children, the average age, according to Fuchs, being about forty-eight, although it often develops at a much earlier period of life. The theory, advanced by Arlt, that ulceration at the margin of the cornea should be regarded as the primary cause of the affection, is no longer tenable. According to Fuchs, pterygium is a development of a pinguecula, and like it, save in exceptional cases, belongs to the so-called senile changes in the eye. As the pterygium develops, the characters of the pinguecula disappear. Individuals exposed to dust, smoke, wind, and heat are predisposed to the formation of pterygia. *Pseudo-ptyerygia* may result from blennorrhea, burns, or erosions of the corneal surface, the thickened conjunctiva becoming attached to the corneal lesion.

The *treatment* consists in excision, transplantation, strangulation by means of ligatures, or evulsion (page 765).

Pinguecula is a small, yellowish elevation situated in the conjunctiva near the margin of the cornea, and usually at the inner side. It has the appearance of fatty tissue, but is a hyaline degeneration of the connective-tissue fibers of the subconjunctival tissue, and should be regarded, according to Fuchs, as the first stage in the development of a pterygium. It may be excised or destroyed with the actual cautery.

Abscess of the conjunctiva is a rare condition, in which a localized area of suppuration appears in the subconjunctival tissues. It may develop in children of greatly depressed nutrition, and is sometimes the sequel of a wound. *Ulcers of the conjunctiva* are occasionally seen.

Ecchymosis of the Conjunctiva.—This is an extravasation of blood beneath the conjunctiva scleræ, the meshes of the connective tissue being filled with blood-clot, and occurs as the result of an injury, or from some violent, straining effort—*e. g.*, during a paroxysm of whooping-cough or a convulsive seizure. It may arise without obvious cause, especially in elderly people, and has been seen in young girls at the time of the menstrual epoch. Its occurrence during severe conjunctival inflammations has been described. *Recurring subconjunctival hemorrhages* are important indications of chronic nephritis and arteriosclerosis. They also occur in diabetes.

Ordinarily, subconjunctival hemorrhage will subside by absorption and requires no treatment.

Chemosis (*edema*) of the conjunctiva occurs when the connective-tissue layer is distended with serum, and is often associated with an inflammatory exudate. It is generally a symptom of some other disease—for example, acute conjunctivitis, choroiditis, iritis, or orbital cellulitis. *Angioneurotic edema* of the conjunctiva, with swelling and hyperemia, may appear without any apparent cause, and with marked suddenness. In paralysis of the external straight muscles the overlying conjunctiva is often decidedly edematous, and may be an early symptom of such an accident. Chemosis of the conjunctiva following the use of iodid of potassium has been reported by the author, and it may succeed a general outbreak of urticaria.

Treatment.—The swollen tissues may be incised, and an astringent lotion, like alum, prescribed.

Emphysema of the conjunctiva consists in a distention of the connective-tissue spaces with air, and occurs under the same circumstances which occasion this accident when it involves the eyelids.

Lymphangiectasis of the conjunctiva is a development of small blisters in the conjunctiva, filled with semitransparent fluid, and usually gathered together in masses. These are situated superficially, and readily move with the conjunctiva over the subjacent tissue. An interference with the natural lymph flow and consequent distention of the lymph-spaces is the probable explanation of their appearance. The affection is said to be most frequent in children, but may occur at any age. Spontaneous disappearance is the common outcome, but, if need be, the small blisters may be incised.

Syphilis of the Conjunctiva.—Chancres may develop on the upper or lower cul-de-sac, and even upon the ocular conjunctiva, as primary affections, and not only as extensions from the lids. A few instances of soft chancre have been described.

As manifestations of general syphilis, ulcerated papular syphilids and gumma of the conjunctiva have been recorded. Mucous patches occasionally develop on the conjunctiva.

Finally, there is a type of inflammation called *syphilitic conjunctivitis*, which appears as a stubborn catarrh, or in the form of granulations similar to trachoma follicles, in an anemic and rather colloid-looking conjunctiva. Its subjects have been cases of pronounced syphilis, and the disease is not amenable to local treatment, but disappears under antisyphilitic remedies. Conjunctival lesions in hereditary syphilis are uncommon; papular syphilids and gummas have been described.

Tumors and Cysts of the Conjunctiva.—As congenital forms, translucent cysts, angiomas, cavernous angiomas, lymphangiomas, dermoid growths (see page 362), and pigment spots have been described. Angiomas may be situated on the palpebral conjunctiva, the bulbar conjunctiva, the fornix, or the plica. Usually congenital in origin, they may arise in later life. A nevus may be the starting-point of a sarcoma. Pigment spots, after healing of variolous pustules, have been described. *Nævus pigmentosus* also occurs (Wintersteiner) and may give rise to sarcoma.

Cysts of the conjunctiva may appear in the bulbar conjunctiva, in the palpebral conjunctiva, and in the fornix. Parsons describes the following varieties: Retention, lymphatic, traumatic, parasitic, and congenital cysts. This materially simplifies Cirincione's recently published elaborate classification. Retention cysts, often seen in the region of the retrotarsal folds, are small, oval, clear bodies. They develop in new-formed glands as the result of inflammation, in the so-called Henle's glands, and more rarely in Krause's gland. They may also arise from the accessory lacrimal gland. Lymphatic cysts appear in the bulbar conjunctiva, and represent dilations of lymphatic vessels (lymphangiectasis and lymphangioma, see page 298). Usually multiple, they occasionally appear as isolated, yellowish cysts. Traumatic cysts arise as the result of a conjunctival wound or injury, and sometimes are *implantation cysts*—that is, through the wound epithelium from the skin, cilia, etc., gains entrance, degenerates, and produces the cyst. Parasitic cysts are usually due to the presence of a cysticercus, and appear as large, yellowish vesicles. A white spot in the wall may indicate

the situation of the embryo. *Filariæ* may also cause conjunctival cysts. To a growth situated near the corneal margin, semitranslucent in color, and often of congenital origin, Parinaud gave the name *dermo-epithelioma*. For this title Oatman prefers the name "epithelial cystoma of the conjunctiva," as he believes it represents a transitional stage in the development of the epithelial cyst.

Among the benign tumors, dermoids (see page 362), lipoma, fibroma, osteoma, granuloma, adenoma, hemangioma, and papilloma have their habitat upon the conjunctiva. Lipomas and lipomatous dermoids are found (Fig. 101) between the

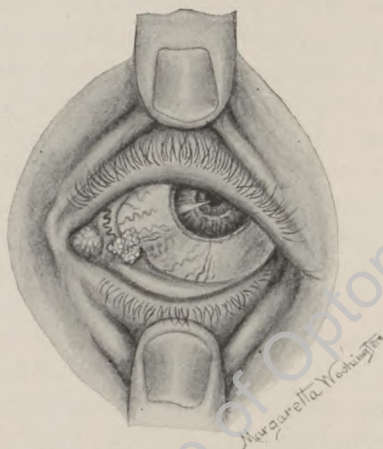

FIG. 98.—Papilloma of the conjunctiva (from a patient in the Philadelphia Hospital).

superior and the external rectus. Fibromas are either hard or soft, and appear in the form of polypi. Soft fibromas occur chiefly in the fornix or palpebral conjunctiva, and are often highly vascular. Hard fibromas are less common, and arise from the palpebral conjunctiva or caruncle. Papillomas are either pediculated or sessile, and histologically resemble the structure of the papillæ. They may arise from the conjunctiva or plica, and are often multiple. Ordinarily benign, they may undergo carcinomatous degeneration and infiltrate the eyelids (Risley and Shumway). Papillomas have been confounded with bunches of granulation tissue arising from

wounds—*e. g.*, after strabismus operations, and with angiosarcomas. Adenomas may originate on the conjunctival surface of the lids from Krause's and Moll's glands, and from the Meibomian glands. They may develop into malignant growths—*adenocarcinomas*.

Treatment.—Usually the growths described can be readily excised, and the edges of the wound may be united with fine sutures. In simple cysts, cutting away the anterior wall is generally sufficient to cause a cure. Nevi have been treated with applications of ethylate of sodium (Snell). The removal

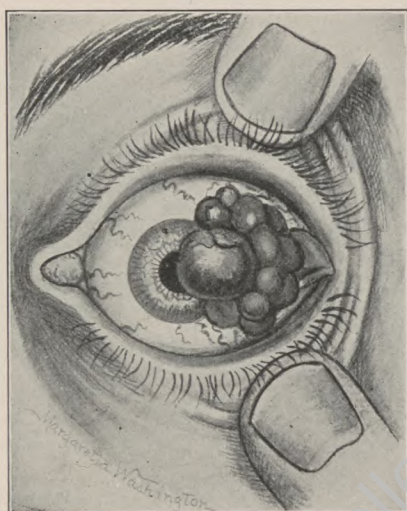

FIG. 99.—Sarcoma of corneoscleral junction (from a patient in the Jefferson College Hospital).

of papillomas should be thorough, as they have a tendency to undergo carcinomatous degeneration.

The malignant growths include epithelioma and sarcoma.

Epithelioma may occur as a primary growth upon the ocular conjunctiva, especially at the limbus corneæ, and rarely appears before the fortieth year of life. Commonly situated at the outer side, it may also appear on the nasal side, and in rare instances has surrounded the entire cornea (*peribulbar epithelioma*).

The epitheliomatous or carcinomatous growth usually first manifests itself as a small, reddish elevation surrounded by injection. Generally the growth is slow; its base is broad and attached to the underlying tissue; rarely a large fungous mass is formed. The tumor is composed of proliferating masses of epithelium which proceed from the surface epithelium, and are separated into alveoli by a connective-tissue stroma. As a rule the substantia propria of the cornea is infiltrated, and if the growth involves the eyeball, it does so along the perivascular and perineural lymph-sheaths. Conjunctival epithelioma may be pigmented (*melanocarcinoma*).

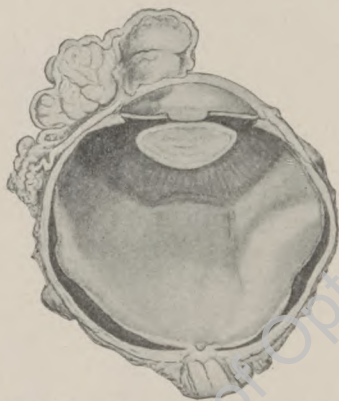

FIG. 100.—Section of eyeball (see Fig. 99) with sarcoma of corneoscleral junction.

Sarcoma of the conjunctiva arises at the limbus (*epibulbar sarcoma*), its subjects generally being past middle life, in the form of a reddish-white or brownish-black growth, usually overlapping the cornea, but not often involving its structure. Both pigmented and unpigmented varieties occur, the former being the more frequent. The tumors may grow rapidly and reach a large size. They are composed of round and spindle cells, and may have a markedly alveolar arrangement (*alveolar sarcoma*); sometimes the cells are distinctly epithelioid in type (*endothelioma*). Epibulbar sarcomas develop from collections of pigmented cells on the conjunctiva (*pigment spots, melanomas*). Rarely they invade the interior of the eye. Sometimes they are multiple. Sarcomas of the palpebral

conjunctiva and fornix have been recorded. *Angiosarcomas of the conjunctiva* arise from a proliferation of the adventitia of the blood-vessels, and in their growth, like fibromas, they thrust the epithelial covering in front of them. They have been mistaken for papillomas.

Prognosis and Treatment.—Epitheliomas vary in malignancy; but they tend to recur even when superficial. Occasionally it may be proper to remove the growth, with the expectation of saving the eyeball; but if it is involved, complete removal of the globe is indicated. Epibulbar sarcomas have been removed and the eyeball preserved; but Verhoeff and Loring regard them as highly malignant, inasmuch as



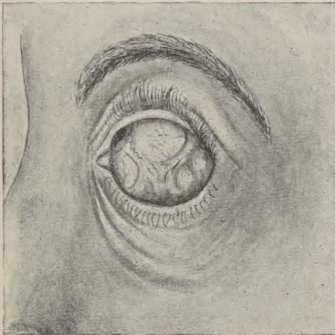

FIG. 101.—Lipomatous dermoid of the conjunctiva: eye turned up and in.

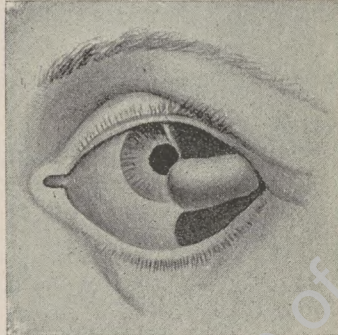

FIG. 102.—Sarcoma of the conjunctiva (from a patient in the Philadelphia Hospital).

there is a history of recurrence in fully 80 per cent. of the cases, and recommend that the eyeball should be removed at once. Excision of these growths is sometimes practicable in the early stages without sacrificing the eyeball.

Lepra.—According to Lopez, the chief alterations in the conjunctiva produced by leprosy are anesthesia, inflammation, pterygia, and tubercles. The anesthesia of the conjunctiva probably determines the chronic conjunctivitis, which is common. Pterygia are frequently observed, and are caused by the action of external irritants upon the ocular conjunctiva, which has become insensitive under the influence of the disease.

It is convenient in this place to refer to the effect of *leprosy upon the cornea*, in which the lesions are frequent and varied. The tubercles which form in the conjunctiva are apt to attack the corneoscleral margin, but may involve the cornea exclusively. A late manifestation of the disease is an inflammation of the cornea known as *leprous keratitis*, which somewhat resembles interstitial keratitis.

Lupus occurs as a primary disease, or extends to the conjunctiva from the surrounding integument. It appears in the form of red, granular patches placed upon an ulcerated base. As the same microbe is the cause of lupus and tuberculosis, any difference existing in the two diseases when occurring in this situation must rest upon the clinical appearances, the lupus spot showing healing in one direction and active ulceration in another. Those cases in which the disease has spread from the lid to the conjunctiva have especially been classified as lupus.

Tubercle of the conjunctiva occurs as a *primary* and as a *secondary* affection.

Primary tuberculosis of the conjunctiva is rare, but a certain number of undoubted instances are upon record in which there was an absence of evidence of tuberculosis elsewhere, and in which there was no reappearance of the disease locally, or in distant organs, after its removal.

As a secondary affection it has usually appeared in association with nasal and laryngeal tuberculosis.

According to Eyre, who adopts Sadtler's classification, the disease may appear in one or other of the following manifestations: (1) One or more miliary ulcers which usually caseate; (2) grayish or yellowish subconjunctival nodules which resemble the sago granules of trachoma; (3) florid hypertrophied papillæ and rounded, flattened outgrowths of granulation tissue; (4) numerous pedunculated cock's-comb excrescences; (5) a distinctly pediculated tumor. The ulcers have uneven and slightly raised edges, and their floors have yellow or sometimes a lardaceous appearance.

There are thickening of the lids, dark-red swelling of the conjunctiva, considerable discharge, and occasionally tume-

fection of the tear-sac. The preauricular and submaxillary lymphatic glands of the same side are enlarged. Pain is not considerable unless the ulceration involves the bulbar conjunctiva and cornea or extends to the lids.

The disease should be distinguished from trachoma, epithelioma, and syphilitic ulceration.

Diagnosis.—In any suspected case the real nature of the affection may be decided at once by excising a portion of the diseased tissue, submitting it to microscopic and bacteriologic examination. It is not always possible to demonstrate the presence of tubercle bacilli.

In trachoma the lymph-glands are not involved, and the follicles in acute cases will yield to treatment with sulphate of copper, while in tuberculosis this is ineffectual (Knapp). In the stages of the follicular formation of this disease, the discovery of the bacilli is the only positive differential diagnostic point.

Epithelioma is excluded by the age of the subjects, tuberculosis almost invariably occurring in young people.

Prognosis.—This depends upon whether the disease is primary or secondary. In order to prevent general infection, it is important to eradicate the local lesion. Sight may be destroyed by involvement of the cornea.

Treatment.—The diseased tissue should be removed with a knife, curet; the galvanocautery has been recommended. The subsequent treatment should include the use of a collyrium of bichlorid of mercury, and iodoform or aristol powder. Injections of *tuberculin* T. R. have been advised (von Hippel), and Stephenson suggests the trial of the X-rays.

Pemphigus of the conjunctiva is a rare affection, characterized by the formation of bullæ, associated with pain and lacrimation, and after succeeding attacks, degeneration and cicatrization of the conjunctiva. Instead of vesicles on the inflamed area, membranous exudates, grayish-white in color, may form. According to Michel, the disease may be confined to the conjunctiva, or it may attack not only the conjunctiva, but also the mucous membrane of the nose, mouth, and pharynx, and the skin.

The course of the disease, which tends to recur from time to time, is destructive to the nutrition of the conjunctiva, and later to the cornea. The former undergoes cicatricial change, and may grow fast to the ball; the latter becomes opaque and staphylomatous.

Under the name *essential shrinking of the conjunctiva*, a condition of atrophy, contraction, and gradual disappearance of the conjunctival cul-de-sac has been described, during which the free borders of the lids become fixed to the ball and the cornea becomes dry and opaque. This probably is a form of pemphigus, but has also been recorded as an essentially distinct process. According to Pergens, essential shrinking of the conjunctiva may be produced by trachoma, psoriasis, xeroderma pigmentosum, ichthyosis, and lupus.

Treatment.—This is practically unavailing. Applications of glycerin and water and other emollients have been employed with the hope of keeping the conjunctiva moist. Rabbit's conjunctiva has been transplanted, but without results. The internal administration of arsenic has been recommended.

Injuries of the Conjunctiva.—(a) **Foreign Bodies.**—A small particle of coal, ash, or dust is easily removed if lodged upon the lower portion of the conjunctiva; but if it finds its way beneath the upper lid, and is situated far back under the retrotarsal fold, it may not come into view when the lid is everted, unless the fold is pushed into prominence. If the foreign body is attached to the tissues, it may be necessary to dislodge it with the point of a needle or with a spud. Cocain or holocain will render this operation painless.

(b) **Wounds.**—These may be part of a serious injury involving the lid or deeper structures of the eye; more rarely they occur as simple lacerations, confined usually to the bulbar portion. In suitable cases, after proper cleansing, the lips of the wound should be drawn together with a few sutures.

(c) **Burns.**—These are commonly inflicted with lime (mortar or quicklime), molten metals, powder, and acids, and are especially serious because of the deformity which the subsequent contraction is likely to produce, or on account of the development of a symblepharon (page 229). Ulceration of

the cornea, hypopyon, and even panophthalmitis may result. The prognosis of such injuries is always grave.

All foreign substances must be removed at once, and if lime has been the injuring agent, this is best accomplished by forcible irrigation of the conjunctival sac with clean water. Schmidt-Rimpler, however, prefers, under these circumstances, thorough cleansing of the eye with oil introduced with a syringe into the cul-de-sac. For acid burns an alkaline lotion is usually recommended. The subsequent treatment calls for the instillation of olive or castor oil, and atropin drops, to prevent secondary iritis if the cornea is much inflamed; atropin may be incorporated with liquid vaselin and placed in the cul-de-sac.

Affections of the Caruncle.—The caruncle and semilunar fold may be swollen in conjunction with a general inflammation of the conjunctiva, but also may undergo localized enlargement and inflammation, to which the name *encanthis* has been applied, and which is subdivided by systematic writers into an *acute*, or *inflammatory*, and a *chronic* variety. The process may go on to the formation of a minute abscess.

Swollen caruncles are commonly found in patients with eye-strain, especially with imperfect amplitude of convergence. The small body is red, elevated, and angry-looking, and injected vessels run from it toward the cornea in the interpalpebral space. This condition might be designated *symptomatic* or *functional encanthis*.

In like manner temporary irritation of the structure is caused by the lodgment upon it of a foreign body, or by the presence of misplaced cilia which rub against it. The caruncle should be carefully examined when patients complain of irritation, lachrymation, and inability to use their eyes with comfort.

The excessive development of the hairs normally placed upon the caruncle is called *trichosis carunculæ*.

A number of tumors situated upon and growing from the caruncle have been recorded; in two instances the growth proved to be an adenoma (Prudden and Schirmer). Primary sarcoma (Veasey, Snell) and carcinoma of the caruncle (*malignant encanthis*) have been described. Papilloma, dermoids, fibroma, lymphangioma, epithelioma, cylindroma,

angiosarcoma, and lymphosarcoma have also been reported (V. Berl).

Treatment.—Local irritations of this body may be relieved by the direct application of a mild astringent like alum, or soothed by touching it with tincture of opium. Foreign bodies, stiff hairs, and misplaced cilia must be extracted. A tumor is to be removed by the ordinary method of excision.

Argyria Conjunctivæ (*Argyrosis*).—Long-continued application of solutions of nitrate of silver to the conjunctiva may be followed by a brownish discoloration of this membrane. For this reason it is inadvisable to allow patients to use at home even a weak collyrium of this drug. The same discoloration follows the injudicious use of protargol, argyrol, and largin; indeed, these drugs produce the stain more quickly than nitrate of silver, even, it is said, after a few weeks of their employment. The coloration is due to staining of the elastic fibers; the epithelium is free from pigment. Argyrosis is irremediable. A yellowish-brown discoloration of the conjunctiva, known as *siderosis conjunctivæ*, due to the prolonged use of sulphate of iron, has been reported.

CHAPTER VII.

DISEASES OF THE CORNEA.

UNDER the general term *keratitis* are included the divers forms of inflammatory affections of the cornea, to which, according to the type, certain well-marked stages belong; cellular *infiltration* in the layers of the cornea going on either to absorption or to the formation of pus; loss of the substance of the cornea lying over the infiltrated area, and the development of an *ulcer*; loss of the transparency of the superficial corneal layers over an infiltrated area, which has been converted into pus and created an *abscess*, with the final destruction of these layers by future development of the abscess; the appearance of *vessels in the cornea*; and the process of *repair* after loss of substance, or the period of *cicatrizization*.

Certain associated and subjective symptoms may be present in all forms of corneal inflammation. Among the former the most notable are the congestion of the vessels of the circumcorneal area; involvement of the iris and ciliary body in the severe types of the affection, with the added signs of iritis and the development of exudate in the anterior chamber. The subjective symptoms include diminution of vision, pain, photophobia, excessive lacrimation, and blepharospasm.

Although it is customary to divide the many types of corneal inflammation into suitable groups, it is by no means possible to refer the disease in each instance to one or other of these divisions.

Phlyctenular Keratitis or Keratoconjunctivitis (*Eczema of the Cornea*).—This disease is characterized by the formation of single or multiple phlyctenules on some portion of the cornea, and is accompanied by dread of light, excessive lacrimation, and blepharospasm.

Causes.—The disease is commonly seen in scrofulous subjects, rarely before the first year of life, most frequently in

children before the age of puberty, and less commonly in adults. It often is secondary to phlyctenular conjunctivitis, or is associated with it (page 270). The ordinary symptoms of struma may be present—enlarged lymphatic glands, prominent and swollen lips, and diseases of the joints and bones.

This form of keratitis is in close connection with obstructive (adenoid vegetations) and inflammatory diseases of the nasal passages, and an infectious rhinitis is a constantly associated disorder, which in turn determines an eczema about the nares. Indeed, the clinical association between this disease and eczema is intimate, and eczema of the face and scalp is a frequently accompanying condition. The affection often follows in the wake of measles or other acute exanthemata, and is distinctly under the influence of climate, being aggravated in warm and moist weather. Although scrofulosis can be determined in fully one-half of the cases, phlyctenular keratoconjunctivitis cannot be unconditionally considered as a symptom of struma, because in a certain percentage of its subjects this diathesis apparently does not exist.

Staphylococcus pyogenes aureus and *albus* is present in the epithelium of the affected regions.

In the belief of some authors, astigmatism bears a relation to its development.

Symptoms.—The phlyctenules, which consist in the early stage of minute subepithelial collections of round cells, appear upon the cornea usually at or near the corneoscleral junction. They vary in size from a poppy-seed to a millet-seed; their tops, at first gray, speedily grow yellow, break down, and form superficial ulcers. They are accompanied by decided local congestion, increased lachrimation, and photophobia.

The palpebral conjunctiva, always hyperemic, may remain translucent and bathed in tears, or the disorder is not infrequently accompanied by mucopurulent conjunctivitis.

When the photophobia is severe, the child buries its head deeply in the bed-clothes; the lids are spasmodically closed, rendering inspection of the eye difficult, at times well-nigh impossible. The dread of light and the blepharospasm are probably due to direct irritation of the corneal nerves, as Iwanoff

Phlyctenular Keratitis or Keratoconjunctivitis 311

found the cellular infiltration situated along the course of the nerves.

The pustule, when it breaks down, forms the *phlyctenular ulcer*.

This may remain at its original seat near the margin, or creep toward the center of the cornea (*migratory pustule*), followed by a bundle of thickly crowded blood-vessels, and form a special type of corneal inflammation, known as *fascicular keratitis*. The blood-vessels, when the ulcer heals, disappear, but a stripe of opacity remains.

Under the name *phlyctenular marginal keratitis* a variety of this disorder exists, characterized by the development of numerous phlyctenules along the rim of the cornea, giving rise to a process which may cease here, or which, by further invasions, may produce vascular ulcers.

More dangerous than any of the other varieties is the formation of a *single pustule*, just at the corneal border, which speedily ulcerates and is surrounded by a yellow area of infiltration, with a strong tendency to perforate.

If these inflammations recur constantly, the cornea becomes clouded, uneven from loss of epithelium, and covered by numerous superficial vessels, the whole forming the so-called *phlyctenular pannus*.

Sometimes in the middle and deep layers of the cornea extensive gray or yellow opacities may form, which may suppurate with large loss of tissue or go on to resorption. These are the so-called *deep scrofulous infiltrates*.

Pathology.—The efflorescence or phlyctenule consists of a collection of lymphoid cells, lying between Bowman's membrane and the epithelium, by the softening of which, as before described, the superficial cells are discharged, and an open, ulcerating surface is left exposed. By further degeneration the entire nodule disappears, and the loss of substance is rapidly replaced with epithelium.

Diagnosis.—This presents no difficulties, direct inspection rendering the nature of the disease evident.

Prognosis.—The course varies greatly; in mild cases healing takes place with only a slight loss of substance, and the resulting scar is scarcely discernible.

Not so with the severe forms, in which there has been decided loss of substance and a distinct scar tissue remains, or in which deep ulceration with perforation occurs, or where constantly recurring vascular ulceration leaves an uneven and roughened surface. In children of the strumous type, especially if their surroundings are unfavorable, phlyctenular keratitis is exceedingly intractable.

Treatment.—In order to make a thorough application of the local remedies the child's head should be taken between the surgeon's knees and the lids separated, while the attendant holds the hands and body; the cornea will usually roll out of sight, but gradually may be coaxed into view. Sometimes a lid-elevator is useful, and a few whiffs of ether or of chloroform may be necessary.

If much secretion is present, boric acid solution is to be employed, and the use of a 10 per cent. solution of argyrol is of signal service. Atropin drops should be instilled with sufficient frequency to maintain mydriasis. Cocain, judiciously used, will allay the photophobia, but its continuous application when corneal ulcers exist is to be deprecated. Holocain is sometimes useful, but dionin appears often to act unfavorably in phlyctenular keratitis. Later, an ointment of the yellow oxid of mercury (gr. j-3j), either with or without the addition of atropin, may be employed, or calomel may be dusted into the conjunctival sac, provided no form of iodine is being exhibited (see page 272). The eyes should be protected with goggles, and the child encouraged not to bury its head in the bed-clothes (see also page 323).

Douching the eyes with cold water will subdue the dread of light, and touching the ulcerated external commissure, which almost invariably exists in these cases, with a crystal of blue-stone, as Koller has suggested, helps to relieve the blepharospasm. In severe cases the ulcerated fissure may be incised, or the lids may be forcibly separated. No doubt this acts by stretching or rupturing a few fibers at the commissural angle, and relieves the spasm in the same manner as a similar manipulation is efficacious in fissure of the anus.

The best possible hygienic surroundings must be obtained,

Phlyctenular Keratitis or Keratoconjunctivitis 313

with fresh air and wholesome food. Cod-liver oil, iron, especially syrup of the iodid of iron, syrup of hydriodic acid, quinin, often suitably given with pepsin, and arsenic, are the most acceptable internal remedies.

The urine should be examined in all these cases; and scrupulous attention to the condition of the alimentary canal is an important factor in the treatment.

If rhinitis is present, a powder composed of equal parts of pulverized camphor, boric acid, and subnitrate of bismuth is useful (Augagneur), especially if the parts are thoroughly cleansed with Dobell's solution before its insufflation into the nasal chambers; powdered iodoform may be used in like manner, but its odor is objectionable, hence nosophen is preferred by many surgeons, and borobismuth ointment is recommended. The affected mucous membrane may be painted with compound tincture of benzoin or sprayed with permanganate of potassium (1 : 5000). In obstructive postpharyngeal and nasal affections (hypertrophies, adenoid vegetations) the diseased areas must be treated according to the methods of intranasal surgery. A patulous condition of the lacrimal passages should be secured.

In stubborn forms of recurring vascular ulcer and deep ulceration, especially in the fascicular type, the use of the actual cautery in the manner later described is productive of excellent results, or the ulcer may be touched with the mitigated stick or with chloracetic acid. In general terms the treatment of severe types of phlyctenular ulcer is the same as that recorded on pages 324-327. In phlyctenular pannus *peritomy* is sometimes a useful procedure.

After healing, provided the condition of the cornea permits it, any refractive error should be corrected. There is reason to believe that astigmatism may be very potent in the production of keratitis in children; hence its correction in patients constitutionally predisposed to this disease, even at a very early age, is a suitable prophylactic measure.

In general terms phlyctenular inflammation of the cornea, which has just been described, is a circumscribed, usually superficial keratitis, and is known under a variety of synonyms,

—lymphatic, scrofulous, vesicular, fascicular, and pustular,—and when it appears in adults, assumes the form of a simple corneal infiltration. It furnishes the greatest number of ulcers of the cornea which are found in early life, and also a large group of those ulcers which are of *primary* origin—*i. e.*, where the disease starts in the cornea, the remainder of the group being caused by injury, abscess, depressed nutrition, etc. The entire series is in contrast to *secondary* ulcers—*i. e.*, where the disease follows as the result of a severe inflammation of the conjunctiva—*e. g.*, purulent, diphtheritic, or granular conjunctivitis.

The remaining inflammations of the cornea are divided by systematic writers into *ulcerative* and *non-ulcerative* inflammations.

Ulcers of the Cornea.—If the stage of infiltration fails to terminate in absorption and there is destruction of the overlying corneal tissue, an ulcer results. Surrounding the area of necrotic tissue is a clear space, and beyond this a ring of infiltrating leukocytes which come from the vessels at the edge of the cornea. In favorable cases this necrotic tissue is thrown off, the surrounding cornea clears, the ulcer is covered by a proliferation of the epithelium, and the loss of substance is replaced by connective tissue derived from the fixed cells of the cornea. When the process is progressive, successive layers of the cornea become involved, the iris and ciliary bodies are infiltrated, and hypopyon forms (see page 317). If the ulceration is not checked, the cornea perforates, and inclusion of the iris may result in *staphyloma* (page 331). If the iris does not prolapse, the perforation may be closed by a tissue produced by proliferation of the posterior lining endothelium. Bowman's and Descemet's membranes are never reproduced.

In addition to those which have been described with phlyctenular keratitis, corneal ulcers may be gathered into several groups:

1. **Simple ulcer** appears in the form of a small, superficial, gray lesion, associated with slight pericorneal vascularity, and results from the rupture of a phlyctenule ("pimple ulcer") or from trauma.

An ulcer, which, from its situation, is called *small central ulcer*, appears as a gray or gray-white opacity in the center of the cornea, and is not accompanied with much vascularity or dread of light. The elevation is slightly cone-shaped until the whitish top breaks down into a shallow depression.

Usually single, this form of ulcer may be multiple, and under any circumstances tends to recur. It is seen in young children who have been poorly nourished and are of a strumous habit. While healing generally occurs with promptness,



FIG. 103.—Perforating ulcer of the cornea with incarceration of iris (from a photomicrograph).

the tendency to recurrence leaves permanent opacity, which, from its central situation, may seriously impair vision. If neglected, and in patients of poor nutrition, this ulcer occasionally forms an abscess of the cornea, or changes its type and develops into the following variety:

2. **Purulent or deep ulcer** consists of an area of yellowish (purulent) infiltration, surrounded by a zone of hazy cornea, round or irregular in shape, centrally excavated, and with a

tendency to travel inward toward perforation, but not to extend in a lateral direction. Like all severe types of corneal ulceration, it may be associated with inflammation of the iris and the formation of pus in the anterior chamber; if perforation takes place, an adherent scar or leukoma results.

This ulcer is either *primary* from injury, and sometimes contains a foreign body as its nucleus, or it may be *secondary* to a violent grade of conjunctival inflammation. The subjective symptoms are pain, brow-ache, congestion, and sometimes, though not necessarily, photophobia.

3. **Indolent ulcer** (*absorption ulcer*) occurs under several forms :

(a) *Shallow central ulcer*, with slightly turbid base, unattended with any considerable pain or photophobia, essentially chronic in its course, and healing finally with a faintly opaque remaining facet (*faceted ulcer*).

(b) *Excavated or gouged-out ulcer*, often seen in children, most troublesome because it is so rebellious to treatment, has its seat near the corneal margin. It may be entirely overlooked on account of the absence of congestion, and because in appearance it is a small, punched-out excavation with transparent bottom, and free from any opaque surrounding. The floor of the ulcer loses its translucency when healing is about to take place, and a few vessels of repair pass to its margin.

(c) *Reparative ulcers* are seen when, as occasionally occurs, in the course of the healing of an ordinary corneal ulcer this loses its turbidity and assumes a clear, facet-like appearance. These are similar to the absorption ulcers which occur primarily, and which, unattended with injection and with local symptoms, may none the less extend inward and perforate the cornea.

Indolent ulcers, in general terms, depend upon some failure in the nutrition of the cornea, due to nervous disturbance. They are found in anemic and scrofulous subjects, and are seen in cases of chronic trachoma.

4. **Infected or Sloughing Ulcer** (*Purulent Keratitis*).—Ulcers unattended by vessels of repair, which spread widely from one border and readily become complicated with hypopyon and iritis, and which are often the result of a trifling injury,

usually affect elderly persons and those whose nutrition is depressed.

The most important type of these is the *acute serpiginous or creeping ulcer* of Saemisch. In the beginning a nearly central gray area forms, which ulcerates; its margins are sharp, and one, assuming the form of an elevated curve, is more decidedly opaque or yellow than the others, and is known as the *arc of propagation*. Immediately behind it, the ulcer with its gray floor seems deeper than the portion next to the corneal margin.

The surrounding cornea is opaque, and the lesion spreads rapidly, at the same time growing deeper; iritis, iridocyclitis, and hypopyon ensue, and perforation and extensive sloughing of the cornea are likely to occur. Usually the patient complains of severe brow pain, and the eye is intensely tender. Vision is reduced to mere light perception. In other cases, while the local lesion is severe, the subjective symptoms of inflammation are almost absent. Kipp calls attention to certain types of infected ulcer from the margin of which straight, or nearly straight, lines diverge in all directions obliquely through the parenchyma of the deepest layers, their ends being connected by intermediate striæ. They may be due to folds in Descemet's membrane or to cell-infiltration. Their presence indicates a favorable prognosis.

Hypopyon, to which reference has just been made, may be seen with both small and large ulcers, and consists of a collection of pus in the anterior chamber, varying in extent from a mere line to a quantity which well-nigh fills the chamber.

This appears as a yellow mass at the bottom of the anterior chamber, and is bounded above by a horizontal margin. If the collection is fluid, its position will shift with movements of the head; if it is tenacious, no movement can be observed. The pus is caused by an aggregation of leukocytes derived from the vessels about the periphery of the cornea and from those in the inflamed ciliary body and iris, the endothelium of which is cast off. In other words, the pus in hypopyon does not come from the cornea. Sometimes Descemet's membrane is ruptured, without perforation of the cornea, and then the

pus in the cornea and in the anterior chamber are in direct connection.

The combination of ulcer of the cornea and pus in the anterior chamber has received the name *hypopyon-keratitis*, which generally is limited to the type described as infective or creeping ulcer.

Causes of Infected or Sloughing Ulcers.—The investigations of Uhthoff and Axenfeld have demonstrated that—(1) Typical serpiginous ulcer of the cornea with hypopyon is practically always caused by the *pneumococcus* (Fraenkel-Weichselbaum capsulated diplococcus); this micro-organism may frequently be found in these ulcers in almost pure cultures. (2) Slough-

ing ulcers not typically serpiginous are caused by infection with *staphylococci*, *streptococci*, and by *mixed infection*. Occasionally pneumococci originate ulcers which are not characteristically creeping. (3) In addition to the micro-organisms mentioned, the following bacteria, according to Uhthoff, have been found to be the cause of various forms of infected ulcer: Pfeiffer's capsulated bacillus, bacillus pyogenes foetidus, bacterium coli, bacillus pyocyaneus, diplobacillus, ozena bacillus, tubercle, and lepra bacillus. Other unidentified varieties have also been found, and corneal ulceration has also been

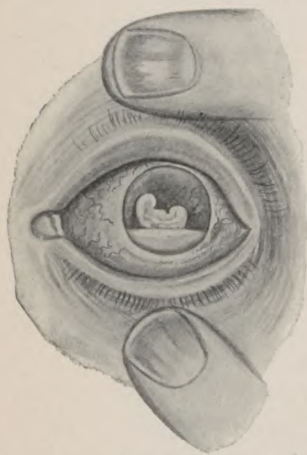

FIG. 104.—Infected ulcer of the cornea, with hypopyon—hypopyon-keratitis (modified from Haab).

ascribed to *streptothrix* (De Bernardinis).

5. Mycotic Keratitis (*Keratomycosis aspergillina*).—In a small percentage of cases of sloughing keratitis the infection is due to a mould—*aspergillus fumigatus*, the fungus as a rule finding entrance through a corneal abrasion from injury. The ulcer has a dry appearance, and has been compared to a grease-spot; it is surrounded by a gray or yellow line, and the enclosed area ultimately exfoliates. Hypopyon and iritis

may be present; sometimes the lesions assume the form of a simple corneal infiltration resembling fascicular keratitis. Ellett has reported a corneal ulcer in which he found *aspergillus nigricans*.

The various micro-organisms come from the conjunctiva, the ciliary borders, the nares, the lacrimal passages, and from external contaminated surroundings. An injury to the cornea from a chip of stone, a chestnut-burr, beard of wheat, or the like, may become infected, and is the starting-point of these dangerous forms of corneal ulceration. Typical serpent ulcer is rare in children, whose corneas appear to withstand pneumococcal infection.

6. **Abscess of the cornea** consists of a purulent infiltration in the deeper layers of this membrane, over the center of which, in the early stages, the epithelium is unbroken and prominent, but later, discolored and slightly sunken.

The corneal zone immediately surrounding it is hazy. The margins of the collection are thicker and more prominent than its middle; pus is seen in the anterior chamber; the aqueous humor is turbid and the iris inflamed.

The subjective symptoms of severe corneal disease are commonly present, but, as with sloughing ulcers, these indications may be absent.

Generally the lesion grows more yellow, notches laterally, bulges forward, and finally bursts, leaving a more or less ragged ulcer covered with tenacious pus, and pursuing a course similar to or identical with that described under sloughing or infected ulcer, of which, indeed, abscess is the first stage. The causes are identical with those described in connection with infected ulcer; occasionally a definite cause cannot be ascertained.

7. **Infected Marginal Ulcer.**—According to Zur Nedden, this form of corneal disease consists of a 1 to 2 mm. long oval ulcer, running parallel to the limbus, with only a slight diffuse infiltration in its vicinity, the rest of the cornea being normal. Sometimes several superficial infiltrates develop, which may unite with the original ulcer and form a sickle-shaped lesion; exceptionally the cornea is completely surrounded. In other

cases the multiple infiltrates do not coalesce. The infection is believed to be due to a specific micro-organism, to which Zur Nedden gives the name "bacillus of infected marginal ulcer." The prognosis is good; hypopyon rarely forms.

8. **Exanthematous Keratitis.**—Most violent forms of *suppurative keratitis* occur during the convalescent stages of small-pox, though pustules rarely form upon the cornea. Abscess of the cornea occasionally accompanies scarlet fever, measles, typhoid fever, typhus fever, and pyemia, and in these cases has been regarded as a metastatic, the pathogenic material having been conveyed through the blood, and not as coming from without, as in the more usual examples. Recent investigations by Schirmer indicate, however, that the so-called *variolar abscess of the cornea*, which has hitherto been considered an endogenous infection, arises by penetration of the virus from without.

9. **Ulcus rodens** is the name applied by Mooren to a *creeping ulcer* which begins at the upper edge of the cornea as a superficial lesion, separated from the healthy portion by a gray, opaque rim, which is undermined. Although vessels may pass to it and cicatrization apparently begin, it relapses quickly and progresses forward, until the whole cornea has been traversed and sight is destroyed. The cornea is not perforated in this disease, which is a rare form, sometimes bilateral, attacking adult and depressed subjects. It is called by Nettle-ship *chronic serpiginous ulcer* and *Mooren's ulcer*.

Fuchs has described with the name *keratitis marginalis superficialis* a superficial variety of ulceration, which he has encountered in middle-aged persons, and which proceeds somewhat unevenly from the corneal border, so that the margin is indented toward the corneal center and framed in a gray line. The conjunctiva may be attached to it in the form of a pseudopterygium. It differs from *ulcus rodens* in its more superficial and less undermined character. It may last for long periods and is subject to relapse.

10. **Circular ulcer** (*marginal ring ulcer, annular ulcer*) occurs in the form of a deep groove at the corneal margin, unaccompanied by much infiltration, which gradually progresses until

it may entirely girdle the cornea and cut it off from its nutrition. Photophobia, injection, lachrimation, and other irritative symptoms are not prominent, but perforation of the cornea and prolapse of the iris are common. The disease is seen in debilitated subjects.

Another variety of *ring ulcer* is formed as the result of a *marginal phlyctenular keratitis* (page 311), probably by the coalescence of a number of small foci. Ring ulcers are also seen in catarrhal and purulent conjunctivitis, and in the latter condition may prove especially dangerous if they are hidden by the chemotic conjunctiva.

11. Dendriform ulcers (*keratitis dendritica* ; *ulcerans mycotica* ; *furrow-keratitis* ; *kératite ulcéreuse en sillons étoilés*) are a form of keratitis probably dependent upon a special micro-organism, and appear in branch-like ramifications, having a superficial situation, with slight knob-like swellings at the end of the branches. The inflammation manifests itself in two forms.

In one, from the beginning, the symptoms include photophobia, lachrimation, strong bulbar injection, swelling of the upper lids, and absence of the epithelium over the furrow-formed ramifications—an implantation of the process in the deeper corneal layers.

In the other, the disease assumes a subacute or torpid character, with practical absence of severe irritative symptoms and loss of the covering epithelium—a limitation of the lesion to the superficial layer. In the first form the opacity is confined to the axis of the furrows ; in the second, to the border. After healing, the scars have the same general configuration which was present during the stage of ulceration. The disease is rare and occurs in both sexes, and occasionally is seen in children.

The *cause*, further than its probable mycotic nature, is unknown. The disease is attributed by C. J. Charles to a terminal-nerve lesion. Fuchs thinks some cases may arise from febrile herpes of the cornea (page 337), by the increase and coalescence of the small blebs.

Malaria originates a keratitis in which the lesion consists of

a peculiar, narrow, serpiginous, superficial ulcer, with lateral offshoots, like the skeleton of veins in a lanceolate leaf, usually accompanied with photophobia and lachrimation, and sometimes ushered in with severe supra-orbital neuralgia. It has been well studied by Kipp and by Ellett.

12. Exhaustion ulcer (*keratomalacia*) may appear as an extensive ulceration in the center of the cornea, or as a ring abscess at its circumference. The tissue speedily is converted into a slough, which drops out, and an extensive perforation results.

In other instances the sequel is described as a species of *atrophy of the cornea*, which is converted into a whitish, flattened plate (Schmidt-Rimpler).

One or both corneæ may be affected, and the usual cause is exhaustion after acute illness or after prolonged diarrhea or dysentery. A similar softening and sloughing of the cornea may be the result of ophthalmia neonatorum (page 252), or cataract operations which have become septic, and xerotic keratitis (page 335).

13. Tubercular Ulcer (*Tuberculosis of the Cornea*).—Tubercular lesions of the cornea almost always arise by reason of an extension of this disease from the uveal tract. Primary tubercular ulceration (Greeff) and tubercular nodes in the corneal periphery (Bach) have been described. A variety of abscess of the cornea, without any healing tendency, which by some authorities has been regarded as a tuberculous process, has been observed in scrofulous children.

Prognosis of Ulcers of the Cornea.—This necessarily depends upon the character and situation of the corneal lesion, but even in the mildest forms some corneal opacity or irregularity of the corneal epithelium will remain (see page 330). If bacteriologic investigation should reveal the presence in the ulcerated area of pneumococci or of a mixed infection, the prognosis is serious, and at once the measures described in paragraph (b), page 325, should be instituted in the hope that the spread of infection may be prevented. In severe forms of suppurative keratitis the prognosis is most unfavorable, although active treatment will sometimes be followed by surprisingly good results.

Treatment of Ulcers of the Cornea.—It is not possible to lay down definite rules for the treatment of all forms of corneal ulceration—this must be governed by the exigencies of each case; but certain principles are common to the various types.

Acute Stage: Pain and Photophobia.—These should be relieved by the plans already suggested in the treatment of phlyctenular keratitis. In simple ulcers, atropin, a lotion of boric acid, and dark glasses will usually suffice, and prompt cure often follows an application directly to the ulcer of nitrate of silver (1 per cent.).

Cocain will relieve photophobia temporarily, but its *continuous use in corneal ulceration is positively harmful*. Holocain, on the other hand, is of distinct value, as pointed out by Hasket Derby, especially when applied directly to the ulcerated surface. If a corneal ulcer is accompanied by much dread of light, the methods described under phlyctenular keratitis may be employed. In some cases dionin is of marked service.

Whenever corneal ulceration is accompanied by conjunctivitis, the inner surfaces of the lids may be brushed over with a solution of nitrate of silver (gr. ij-5 to 3j), or protargol (5-20 per cent.), or argyrol (10-25 per cent.) may be freely instilled. The cul-de-sac should be carefully cleansed with a boric acid solution, a collyrium of bichlorid of mercury (1:8000), or cyanid of mercury (1:2000), as often as necessary to free the eye from accumulated secretion.

Subacute and Torpid Stage.—After the subsidence of the acute symptoms, or when the ulcer from the beginning is unaccompanied by these, local stimulation should be practised. This is best done with an ointment of the yellow oxid of mercury (gr. j-3j).

Finely powdered calomel dusted into the eye is also of excellent repute. In like manner iodoform or aristol, in salve or powder, may be tried. Eserin has been recommended instead of atropin, in small sluggish ulcers unattended by active symptoms.

Deep and Sloughing Ulcers.—It was a universal and is still a common practice to instil a solution of *atropin*, because of

its anodyne effect and because it lessens the liability to iritis. The solution should be sterile, as otherwise a simple ulcer may be infected and pass into a sloughing condition.

In some cases *eserin* is employed, because it stops the migration of white blood-corpuscles, or promotes absorption through dilatation of the ciliary vessels, or limits the sloughing process. Furthermore, abnormal intra-ocular tension is lowered by the action of the drug. The strength of the solution may be from $\frac{1}{4}$ to 1 grain to the ounce, the latter being unnecessarily active in most cases. One or two drops of the *eserin* solution should be instilled from three to six times daily; and as, under its influence, congestion of the ciliary body and iris may ensue, as well as brow-pain, these complications should be counteracted by using a few drops of the atropin lotion at night. Deep ulcers near the margin are those most suited for the *eserin* treatment. The author, after considerable experience, is persuaded that *eserin* in corneal ulceration has a very limited sphere, and that atropin is almost invariably the better drug. Atropin, *eserin* or pilocarpin may be used in conjunction with dionin, if this drug is indicated to produce an analgesic or lymphagogue action.

Pain is relieved and the process of repair encouraged by the frequent application of *hot compresses* (see page 256). Hot water (150° F.) dropped directly upon the ulcer is recommended by Lippincott. The cul-de-sac and lacrimal passages must be irrigated frequently with *antiseptic collyria*—a saturated solution of boric acid, bichlorid of mercury (1 : 10,000), aqua chlorini, or cyanid of mercury (1 : 2000). Protargol and argyrol are also useful under these conditions.

1. *Impending Perforation*.—When perforation of the cornea is liable to occur by extension of the ulcer, a *dry antiseptic compressing bandage* should be applied, removed when the necessary local applications are made, and again reapplied. Long-continued use of the bandage may be followed by eczema of the lids. This should be treated by dusting the parts with calomel or nosophen. Catarrh of the conjunctiva and dacryocystitis contraindicate the use of the bandage unless the danger of perforation is imminent.

If bulging forward of the floor of the ulcer indicates that perforation threatens, the intra-ocular tension should be lessened by *paracentesis of the cornea*. This operation is described on page 771. It may be necessary to repeat the operation on several days. Intense pain will often be thus speedily relieved and healing rapidly result.

2. *The Spread of Local Infection*.—If, in spite of such treatment, the corneal ulcer continues to spread, either in the form of a lesion creeping across the face of the cornea or by passing inward through its layers, the process must be stopped by one of several means: (1) Scraping with a curet; (2) the direct application of a suitable chemical which combines the properties of a germicide and a caustic; (3) the actual cautery.

(a) The ulcer may be curetted with a sharp spoon (under a boric-acid spray—de Wecker), all the sloughed material removed, the edges penciled with a sublimate solution (1:2000), iodoform dusted upon its surface, and a dry sterile bandage applied. Mules advised softened iodoform wafers.

(b) The chemical substances commonly employed are nitrate of silver, carbolic acid, nitric acid, trichloroacetic acid, tincture of iodine, and formaldehyd. The first, in the strength of 10 to 20 grains to the ounce, is applied directly to the seat of ulceration (care being taken to avoid the surrounding cornea) by means of a probe on which has been twisted a thin band of absorbing cotton, or the point of a pencil of lunar caustic may be gently pressed against the sloughing tissue. Carbolic acid (liquid) may be employed in the same manner as the silver solution; or tincture of iodine, or a caustic solution of formaldehyd (1:50), or trichloroacetic or nitric acid. Of these substances, iodine has given the author the greatest satisfaction, if the infection is not too active; otherwise he prefers carbolic or trichloroacetic acid. Absolute alcohol applied directly to the ulcerated surface is sometimes of great value.

(c) The actual cautery may be either a small Paquelin or galvanocautery; when neither of these is at hand, a knitting-needle or platinum probe, heated red hot in the flame of a Bunsen burner, will suffice. The edge and floor of the ulcer should be gently but thoroughly burned. Usually one cauteri-

zation is sufficient, but in the event of failure to destroy all the sloughing material, the operation should be repeated on the following day (see also page 771). Cocain renders the operation painless, but there is no objection to general anesthesia in nervous patients.

If the surgeon is careful to touch only those portions involved in the ulcerated process, the resulting scar will not be greater than would have been the case had the ulcer secured cicatrization without such treatment. Fluorescein will show the extent of the ulcer and mark out the area to be cauterized.

The actual cautery is indicated in all sloughing ulcers which fail to show improvement after milder measures have been tried. In certain types of infecting ulcers, of serpiginous character, typified by Saemisch's ulcer, and also in annular ulcer and furrow keratitis, where the apparent local infection is less marked, the actual cautery is the most potent agent to arrest the process. In rodent ulcer it is one of the few means that are at all efficacious, and is indicated in cases of fascicular keratitis.

Abscess and Hypopyon.—The pus should be evacuated. If the abscess is unbroken, its anterior wall may be incised with a delicate knife, and the subsequent treatment conducted on the principles laid down for sloughing ulcers. If there is hypopyon, paracentesis of the cornea or Saemisch's section (page 772) may be practised. Subsequently iodoform may be dusted upon the cornea and a bandage applied, to be renewed at suitable intervals. The free use of argyrol (10–20 per cent.) is a valuable adjuvant to the treatment.

The use of the actual cautery and the antiseptic treatment of ulcers have to a great degree replaced the operation of Saemisch, and in many instances absorption of the products of a hypopyon-keratitis will follow the non-operative treatment already described.

Perforation.—If perforation of the cornea and prolapse of the iris occur, the vigorous use of atropin or eserine, according as the lesion has a central or peripheral situation, aided by gentle effort at *reposition* with a probe, a compressing bandage,

and rest in the recumbent posture represent measures which are sometimes followed by success.

In the event of failure, or, in any event, if the prolapse is a large one, the iris may be drawn forward through the aperture and excised close to the cornea. After excision the aperture may be covered with a conjunctival flap taken from the bulbar conjunctiva, twice as large as the original opening, into which it is gently inserted with a probe. A firm compressing bandage, not to be disturbed for three days, is then applied. This method, which can be recommended, is said by its author, Gamo Pinto, to secure a flat cicatrix, often without any attachment of the iris, although anterior synechia usually results even from the smallest perforation. Sometimes after excision of a prolapsed iris the wound may be closed with a delicate corneal suture. If the prolapse has been large, a more or less complete staphyloma will follow in spite of vigorous bandaging and the use of eserine or atropine.

Other Methods of Treating Corneal Ulcers.—(a) *Dionin.*—The value of dionin in the treatment of corneal ulcer has been referred to, and it would seem that occasionally, in addition to its lymphagogue and analgesic action, it has a positive effect in stimulating corneal regeneration. Immunity is quickly established, and therefore, as a rule, it should be used for three days and then discontinued for two or three days, or until its application is again followed by the dionin reaction. The strength of the solution may vary from 1 to 10 per cent, according to the indications, a good average general strength being 5 per cent. Dionin may be combined with atropine, eserine, and even cocaine, according to the indications, but in the experience of the author, furnishes better results when employed by itself. Occasionally its action seems to be enhanced by the use of adrenalin, although adrenalin itself is not a remedial agent of satisfaction. With the use of powdered dionin or dionin in salve, or by subconjunctival injection, as has been recommended by some surgeons, the author has no experience.

(b) *Serum Treatment.*—Römer, believing that 95 per cent. of infected so-called serpent ulcers are caused by the Fraenkel-Weichselbaum diplococcus, has, with the aid of the

chemist Merck, developed a serum (*pneumococcus* or *anti-pneumococcus serum*), which he advises in the treatment of this form of corneal disease. The serum may be used subcutaneously and also subconjunctivally, and may be instilled into the conjunctival sac. Römer himself doubts the value of the subconjunctival injections. Subcutaneously from 3 to 5 c.c. of the serum may be employed, and the results thus far reported indicate that occasionally it seems to facilitate the cure of beginning ulcers, but in large, well-developed ulcers it is ineffectual (Zur Nedden). Complications have been reported—for example, myocarditis and decided febrile reaction are said to have followed the injections (Zeller). With this method of treating corneal ulcers the author has had no experience.

The antistreptococcus serum has also been employed in streptococcal infections, but experience is as yet too limited to indicate the probable value of the treatment.

(c) *Subconjunctival Injections*.—Naturally, subconjunctival injections, so satisfactory in certain diseases of the eye, have been tried in corneal ulcers. At one time bichlorid of mercury was chiefly employed, but, largely owing to Mellinger's investigations, this gave place to physiologic salt solution, which seemed to act equally well. There is a certain amount of evidence, however, that in infected corneal ulcers cyanid of mercury is the better agent. Of this drug, 10 to 15 minims of a 1 : 5000 solution may be injected beneath the conjunctiva. There is no objection, but, on the whole, rather advantage, in adding chlorid of sodium to the solution. Of the bichlorid of mercury solution, Dufour has recently recommended injections of 1 : 2000 if the ulceration is active, and 1 : 3 to 1 : 10,000 if the infection is not very robust. Acoin added to the solutions employed in subconjunctival injections materially diminishes the pain. It should be used in a 1 per cent. solution, one-third of which is added to two-thirds of the solution employed.

(d) *Additional Local Measures*.—Reference to the value of iodoform directly dusted upon corneal ulcers has already been made, and certainly it is a most valuable remedy. In the opinion of some surgeons it may be replaced with xeroform,

or nosophen. Sometimes these remedies are used in the form of an ointment, as are also iodid of potassium, iodol, and europen. Iodoform introduced into the anterior chamber after paracentesis in the form of rods, which is so highly recommended in infected wounds of the cornea by some surgeons, is not a useful procedure in hypopyon-keratitis. Absolute alcohol applied directly to an ulcerated surface is occasionally of great value. The anilin dyes, in the form of blue and yellow pyoktanin, at one time regarded with favor, in the opinion of the author are valueless. Iodin-vasogen is recommended in infiltrated and spreading ulcers in 0.6 per cent. solution.

(e) *Associated Conditions*.—The treatment of conjunctivitis complicating ulcer of the cornea in no wise differs from that suited to ordinary cases. An ulcer should always be carefully examined for the presence of a *foreign body*, which may be covered by a small slough, while *misplaced cilia* are fruitful sources of corneal irritation and may hinder the prompt healing of ulcers. They should be removed with epilating forceps or destroyed by galvanopuncture.

The *lacrimal passages* should be explored and, if strictured, rendered patent, while irrigation of the lacrimal canal with a 4 per cent. solution of boric acid, or 1 : 8000 solution of bichlorid of mercury, or 10–20 per cent. solution of protargol or argyrol, is of material aid in the treatment of infected ulcers, because this passage is commonly the seat of unhealthy secretion. If the tear-sac contains pus it should be excised. At the same time the nasopharynx needs exploration and treatment of diseased conditions.

The *teeth* should always be examined, and if faulty, the case turned over to a competent dentist. The frequent relation of carious teeth to corneal ulceration is well established, and the irritation of a new dentition in young children has been found to be the cause of abscess or ulcer of the cornea. In brief, the entire *cephalic mucous membrane* (Harrison Allen) should be explored, because, in one or other of its component parts, it may be the seat of disease, which, even if it is not the cause of the coexisting corneal ulceration, is none the less responsible for retardation in the healing process.

Constitutional Treatment.—Hygiene, diet, and judicious internal medication are of paramount importance. The patient should not be secluded in a dark room, but, with eyes properly protected with goggles, go out into the fresh air every day. The diet must be nutritious and easily digested; tea, coffee, candies, and pastries are to be forbidden.

If struma is present, cod-liver oil, lactophosphate of lime, and iodid of iron or syrup of hydriodic acid are indicated; anemia is best treated with the tincture of the chlorid of iron or with the carbonate of iron; any suspicion of malaria requires the use of quinin and arsenic. The syphilitic taint, which may be present without being the direct cause of the ulcer, indicates the iodids, and mercury, especially in the form of the bichlorid. As gout has been shown to be the cause of some corneal ulcers, this, as well as the rheumatic dyscrasia, must be searched for, not alone as an active manifestation, but also as a hereditary disease, and suitable remedies exhibited: citrate of lithium, mineral waters, iodids, colchicum, salicylic acid, salol, etc.

A very strict inquiry into the condition of the alimentary canal should never be forgotten, as this may not be in a condition properly to receive the tonics which are indicated. In children, calomel is a useful laxative; in older patients, the salines and saline waters are often necessary.

The urine should be carefully examined for albumin and sugar, and for the products which indicate imperfect assimilation.

A very important element in the successful management of cases of sloughing ulcers, especially in subjects of depressed nutrition, is the maintenance of proper circulation. This is best secured by the exhibition of brandy or whisky in milk, and of strychnin or digitalis as a vasomotor or cardiac tonic. Severe pain may be alleviated by opium or morphin in suitable cases; the drug also has a favorable influence upon the ulceration. Codeia also serves a useful purpose.

Results of Corneal Ulceration.—Opacities more or less permanent follow all ulcerations of the cornea. If the opacity is slight, it is spoken of as a *nebula* or *macula*; if dense, as a

leukoma. An old corneal macula possesses a good reflecting surface, which serves to distinguish it, as Haab points out, from a recent inflammatory infiltration, which has a dull surface.

It is evident that upon the position of the opacity in the cornea depends its influence upon vision. The more central it is, or, rather, the more directly it encroaches upon the pupillary region, the greater will be the disturbance of direct vision. Inequalities in the curvature of the cornea distort the retinal images and are fruitful sources of irregular astigmatism.

When perforation has followed ulceration and the iris has remained entangled in the aperture, the attachment is called an *anterior synechia*; the corneal scar to which the iris is fastened receives the name *adherent leukoma* (Fig. 105). An

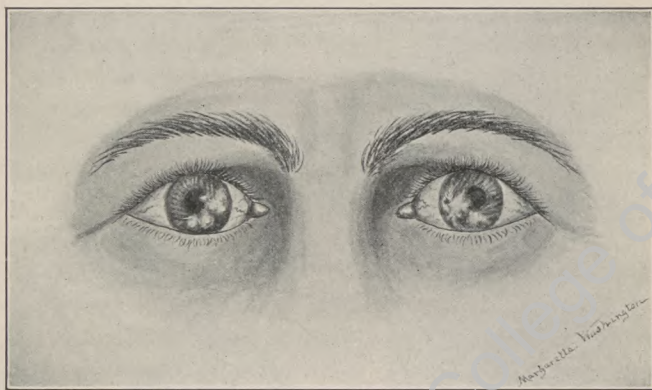

FIG. 105.—Adherent leukomas, the result of perforating corneal ulcers (from a patient in the Philadelphia Hospital).

eye thus afflicted may become quiet and retain, either with or without operative interference, useful vision; but may also be a continual source of annoyance, subject to recurring attacks of inflammation, and may originate sympathetic irritation in the fellow eye.

The distention of a cicatrix, to whose inner surface the iris is attached, constitutes a *corneal staphyloma*, which is called *total* when the entire cornea is involved, *partial* when only a

portion is included, and *racemose* when perforations have occurred at various points.

The mechanism of the development of staphyloma is, briefly, as follows: A perforation takes place, and the iris falls

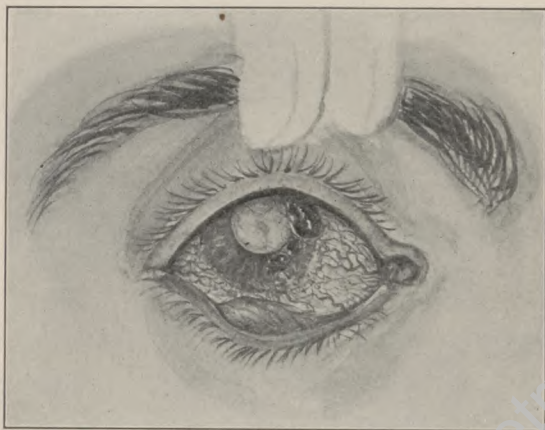

FIG. 106.—Beginning staphyloma of cornea following perforation of infected ulcer.

forward and attaches itself to the opening, or protrudes through it, becoming fixed there by the lymph thrown out in the process of repair. The scar tissue which remains fails to with-



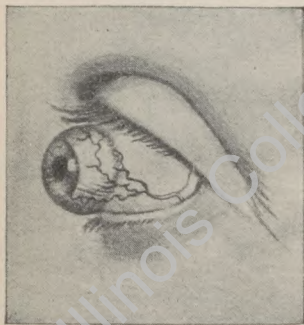

FIG. 107.—Complete staphyloma of the cornea.



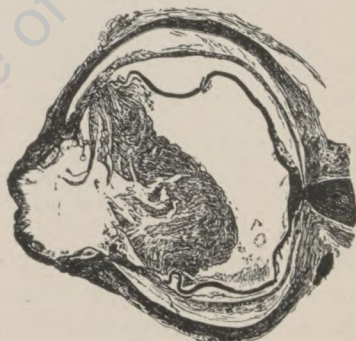

FIG. 108.—Section of an eyeball with complete staphyloma of the cornea.

stand the intra-ocular tension, and that portion of the cornea is pushed forward beyond its normal limits, forming a pouch-like deformity.

The protrusion may flatten down, and under the influence of fresh inflammation bulge forward again, or may extend between the palpebral fissures and prevent the lids from closing (consult Fig. 107). Staphylomas, the result of ulceration, are more or less opaque, because they represent the scar tissue which has formed after the rupture of the membrane. Corneal staphylomas, which are not opaque and have not formed under the influence of an inflammation, also occur, and will presently be described. Thick corneal scars and staphylomas may undergo retrogressive metamorphosis with the deposition of hyaline masses and lime particles in them. Purulent ulcers may form, which go on to perforation and may even cause panophthalmitis and subsequent atrophy of the eyeball. Ulcers thus formed were named by Arlt *atheromatous ulcers*. The condition is also called *scar keratitis*, and, according to Fuchs, is due to entrance of bacteria through the diseased and feebly resisting epithelium (see also page 520).

If after inflammation of the cornea, with loss of its superficial layers, the intra-ocular pressure bulges forward the remaining lamina into an opaque elevation, the condition is called *kerectasia*. This differs from an ordinary partial staphyloma because there has been no perforation, and the iris tissue is not involved in the process.

If all the layers of the cornea down to the posterior elastic lamina are destroyed, and this protrudes through the opening in a small, translucent, hernia-like pouch, surrounded by a rim of opaque cornea, it is known as a *keratocle*.

An orifice remaining after a wound, or more commonly because of the failure of an ulcer to heal, is designated *fistula of the cornea*. It may last for a long period and stubbornly

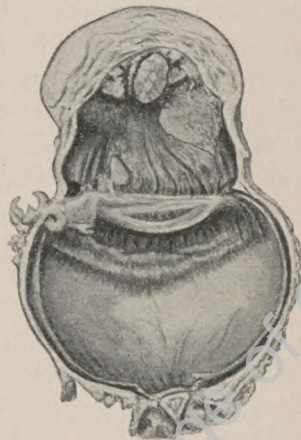

FIG. 109.—Staphyloma of cornea, with hypertrophy of the cicatricial tissue.

resist efforts at cure. It has been recommended to touch the mouth of the fistula with a point of lunar caustic, and even to pare the edges and introduce a corneal suture. A cicatrix of horny nature growing from the cornea has been reported by Arnold Lawson, and he thinks the epithelium covering cicatrices may not infrequently become cornified.

Treatment of the Results of Corneal Ulceration.—Satisfactory results follow *massage of the cornea*. The massage movements should be made in a circular and radial manner, over the cornea, through the closed lids, after the introduction of a small piece of the yellow oxid of mercury salve into the conjunctival cul-de-sac. Some irritation accompanies the method, but may be allayed by the occasional use of a collyrium of boric acid and cocain. In place of finger massage *vibration massage*, introduced by Maklakow, may be employed. An Edison electric pen, the point being armed with a small ivory ball, is employed. The vibration rate varies from 200 to several thousand a minute. Subconjunctival injections of physiologic salt solution may aid in the absorption of corneal opacities following keratitis. Thiosinamin in $\frac{1}{2}$ -grain doses and gradually increased has been recommended in the treatment of opacities of the cornea. The author has tried the remedy, and is convinced that it is of no value.

Alleman has revived the use of *galvanism* for the removal of corneal scars, and has reported favorable results. A suitably prepared electrode is connected with a battery, the cathode being applied directly to the anesthetized surface of the cornea, and the anode to the soft tissues of the cheek. Usually a current of from 1 to $1\frac{1}{4}$ milliampères gives the best results. The *séance* lasts at the beginning of the treatment for one minute, and is gradually increased to three or four minutes. Great care should be taken not to produce too much reaction.

Dense leukomas cannot be influenced by the practice of massage. A sufficient number of cases treated by galvanism have not been reported to determine its value. Vision may be improved by an iridectomy for new pupil, and the appearance

of the eye by tattooing the cornea with India ink. Attempts have been made at transplantation of rabbit's cornea for the relief of dense central opacities, but, although von Hippel has reported some instances in which he was encouraged, the method does not seem likely to meet with sufficient success to warrant its adoption.

The treatment of staphyloma in the first place is preventive, and those measures already described in connection with impending perforation of the cornea, and perforation after its establishment, are indicated—namely, a compressing bandage and the use of eserine or, under some circumstances, atropine. If, in spite of this, the bulging continues, paracentesis of the anterior chamber or an iridectomy opposite the clearest part of the cornea may be performed. If the disease has been so extensive that a complete and unsightly staphyloma has formed, which is the seat of pain and a source of danger to the fellow eye, excision of the globe is indicated, or one of the various substitutes for the operation of enucleation (page 781).

Xerotic Keratitis (*Keratomalacia*; *Necrosis Corneæ*; *Infantile Ulceration of the Cornea, with Xerosis of the Conjunctiva*).—This disease is characterized by a dryness of the conjunctiva and a destructive ulceration of the cornea, and usually appears in infants during the first year of life.

Cause.—Formerly the disease was believed to be dependent upon encephalitis, a theory no longer tenable. It occurs only in anemic, badly nourished individuals. It has been seen accompanying meningitis, measles, and variola, and among children with diarrhea, and those who are inmates of homes whose surroundings are bad. Bacilli have been found, but the special microbe, if it exists, has not been certainly isolated. The disease is not a common one. A somewhat similar condition has been described in the eyes of negro children in the South (Kollock).

Symptoms.—In the beginning there are conjunctival congestion and lacrimation, but the peculiarity of the disorder is the development of the appearances described under epithelial xerosis (page 267), in connection with the corneal lesions. A gray haze, rapidly turning into ulceration, appears in the

cornea, followed by inflammation of the iris and the formation of hypopyon. Perforation of the cornea and destruction of the eyeball may result. Both eyes, as a rule, are affected, one earlier than the other.

The *prognosis* is very unfavorable; the patients usually die of the wasting disease which has occasioned the trouble, or of an intercurrent pneumonia. In some cases streptococci have been found in the local lesions, and foci of these micrococci scattered throughout the body.

Treatment.—This resolves itself, besides the ordinary treatment of severe corneal ulceration, into the administration of the internal remedies which are indicated by the general state of the patient.

Neuroparalytic keratitis is the name applied to an ulceration of the cornea which arises when this structure becomes anesthetic, because it is severed from the influence of the trigeminus.

Cause.—The corneal lesion has been ascribed to a trophic change; to the lessened power of resistance which the cornea in its insensitive condition presents to external injuries; to the irritation of the fifth nerve by the lesion; to micro-organisms; and to increased evaporation from the surface of the cornea.

Disease of the Gasserian ganglion, or its removal for trifacial neuralgia, disease of the nuclei of the fifth pair, periostitis of the orbit, syphilitic deposits, and fracture of the skull may cut off the trigeminal influence and cause the affection. A combination of the trophic and traumatic theory is usually advanced to explain the disorder; foreign substances remain undetected upon the insensitive cornea, whose resisting power is weakened through loss of trophic influence. Leber, however, doubts if the fifth nerve has a direct trophic influence on the cornea. He believes that the loss of sensibility and the lessened moistening of the cornea are the essential factors in the production of neuro-paralytic keratitis.

Symptoms.—The keratitis begins in the true corneal tissue, and rapidly spreads forward until the central necrosis or slough separates, and perforation of the cornea with prolapse of the iris occurs. The anterior chamber may contain pus, or pus

mixed with blood. Beyond and around the central abscess the corneal tissue is comparatively clear, but in the periphery there are secondary foci of infiltration, closely connected with inflammation of the neighboring conjunctiva. The surface of the cornea and conjunctiva is anesthetic. The intra-ocular tension is diminished. There may be considerable pain and irritation or these symptoms may be absent.

The *prognosis* is unfavorable, and in spite of treatment destructive inflammation often results.

Treatment.—The usual treatment of corneal ulcers is necessary, and the affected eye should be excluded from the influence of external irritants, either by a carefully applied antiseptic bandage or by a Buller's shield, or, better, by stitching together the lids. The same operation is indicated as a prophylactic measure preceding removal of the Gasserian ganglion. At least, the eye should be covered with a protect-



FIG. 110.—Showing various shapes and positions of herpes ulcers (Haab).

ing shield, such as has been devised by W. W. Keen. Experimental evidence indicates the propriety of preventing evaporation by keeping the eye in a moist atmosphere.

Herpetic Keratitis (*Herpes of the Cornea*).¹—The corneal lesions associated with herpes zoster ophthalmicus have been described on page 209. The present disease consists of a vesicular eruption upon the cornea, which breaks down and forms an ulcer, characterized by a denudation of epithelium not unlike that produced by injury.

Causes.—Horner has described herpes of the cornea with whooping-cough, intermittent and typhoid fever, and, in general terms, with those affections in which herpes of the lips and nose is found. It is seen in acute and subacute disease of

¹ This term, as Horner observes, is often incorrectly used as synonymous with phlyctenular keratitis.

the posterior nares and pharynx, and also in affections of the respiratory apparatus generally (pneumonia; bronchitis), and may follow or be associated with influenza.

Symptoms.—The disease begins with a series of transparent vesicles upon the cornea, which have been compared to a string of small beads. The vesicles are placed in a circle, or run in a diagonal or irregular line across the cornea. They speedily rupture and leave an open patch, deprived of epithelium, which is anesthetic and has irregularly serrated margins, upon which the remains of vesicles may be seen. It is well shown by fluorescein staining.

The progress of repair is slow, and is often interrupted by the reappearance of fresh vesicles. The disease may be complicated with pus in the anterior chamber and iritis. Pain in the eye and brow, photophobia, lacrimation, and a gritty sensation are the subjective symptoms.

Treatment.—This consists in relieving the general condition; usually quinin in full doses is indicated, and salicylate of sodium is a most valuable remedy. During the stage of irritation, atropin and cocain, or, better, holocain, warm compresses, and dark glasses are needed. After the formation of the ulcer the treatment is conducted on general principles. A pressure bandage is of advantage, and in many cases an application of tincture of iodine is promptly successful. It may be repeated as often as required. Occasionally the actual cautery may be needed to subdue stubborn ulcers of this character.

Keratitis bullosa in many instances is a symptom and not a separate disease, inasmuch as it consists of the formation of one or more small blebs of short duration (*keratitis vesiculosa*), or of larger blebs of more enduring existence (*keratitis bullosa*), upon the cornea of an eye the subject of iridocyclitis, interstitial keratitis, or glaucoma.

Cause.—This affection formerly was attributed to a mechanical effect due to increased intra-ocular tension. Probably under the pathologic conditions existing an interepithelial edema takes place, the fluid penetrating from the anterior chamber through the changed and unresisting endothelial cells,

or coming from the capillary network of the corneal limbus. This edema causes the epithelial cells to degenerate and loosen their hold on Bowman's membrane, and they are raised in the form of bullæ. Sometimes, in addition to epithelium, the walls of the bullæ are composed of a homogeneous membrane. Sometimes moderately large vesicles form upon a cornea otherwise normal, and in one reported case malaria was believed to be the chief factor in their causation.

Symptoms.—In addition to the formation of the blebs, there are burning pain, photophobia, injection of the bulbar conjunctiva, and rupture of the vesicles, leaving an abrasion which may go on to ulceration, and its infection may produce sloughing of the cornea, and even panophthalmitis. There is a strong tendency to recurrence, and with each new formation of vesicles the violent inflammatory symptoms are repeated.

Treatment.—This consists in puncture of the blebs and suitable local measures, according to the causative disease. In severe cases iridectomy and even enucleation may be needed. The recurrent character and the remissions which have been described have suggested the use of antiperiodic doses of quinin; and these have been given with good results.

The second group of corneal inflammations, a description of which follows, is the *non-ulcerative*, and includes a variety of affections usually unattended by the development of ulcers, but among which some are described that occasionally present the lesions seen with ulcers in the course of their development.

Vascular keratitis is a superficial vascularity and opacity of the cornea, and is seen in pannus caused by granular lids (page 283) and in phlyctenular pannus, the result of many relapses of phlyctenular keratitis (page 311).

Another form of vascular keratitis is characterized by the formation of two opposite vascular areas at the upper and lower margins of the cornea, which approach each other until the vascularization is complete. The disease is met with in young adults and in unhealthy, scrofulous, and underfed children. The second eye usually is attacked, and, as has been pointed out by Carter, the character of the disorder indicates

a perverted action of the nerves which govern the areas affected, and places it in analogy with herpes.

Symptoms.—These begin insidiously with slight intolerance of light, preceding the appearance at the upper margin of the cornea of a crescent of closely arranged blood-vessels, which, as they advance, push before them a border of corneal opacity. Simultaneously the same appearances become manifest at the lower margin. Between the vascular areas the cornea is grayish white in color, or it may assume an appearance which suggests a purulent infiltration of the layers. Clearing begins at the borders, and the whitish opacity which remains leaves the center last of all. In the early stages the disease may be mistaken for conjunctivitis. All cases must be regarded with anxiety, and some do not clear up entirely (compare page 342).

Treatment.—Local irritants are contraindicated. Atropin, dionin, and warm fomentations in the early stages, and later a salve of the yellow oxid of mercury, or calomel, are useful. The best internal treatment is a prolonged course of iron and bichlorid of mercury. Iridectomy for new pupil may be necessary, and the convex side of the vascular crescent may be touched with the galvanocautery or a free *peritomy* may be performed. The last-named procedure has proved very efficient.

Interstitial Keratitis. (*Syphilitic, Inherited, Specific, Parenchymatous, Strumous, and Diffuse Interstitial Keratitis*).—This is a diffuse keratitis in which a chronic inflammation of the whole thickness of the cornea takes place, until, usually without ulceration, but always with superficial or deep vascularization, the cornea passes into a condition of universal thick haziness.

Causes.—The majority of cases of interstitial keratitis are due to syphilis, usually *inherited syphilis*. Evidence of inherited syphilis is present in 60 per cent. of the cases, and it is probable that this percentage would rise higher if the separation of typical cases was made from such as are only similar in appearance to the true disease. In a comparatively small percentage of cases (2 to 10 per cent., according to Stephenson's

investigations) *acquired syphilis* is the etiologic factor. Next to syphilis, tuberculosis furnishes the largest contingent of cases of interstitial keratitis. This disease may also be caused by rachitis, scrofula, malaria, rheumatism, the climacteric, and depressed nutrition. It is occasionally seen in animals.

It is most frequently observed between the ages of five and fifteen years, occasionally as early as three, but rarely after thirty. A few cases are on record as late as the sixtieth year of life. Some statistics show that interstitial keratitis is more frequent in females than in males. The average age for males to be attacked is about seventeen years, while women are affected a year and a half earlier, because a large number of cases occur about the supervention of menstruation. The greater immunity of the male sex from this disease does not, however, always appear; some statistics indicate an equal susceptibility, and still others a greater liability on the part of males.

Interstitial keratitis appears to have been aggravated by the development of menstruation, and also to have undergone improvement by establishment of the menstrual molimen. It is probable that the affection occasionally arises *in utero*, and a congenital form of interstitial keratitis, not differing in appearance from the ordinary or postnatal form of the disease, has been described (Randolph).

Symptoms.—After a few days of slight ciliary congestion and watering a faint cloudiness appears, usually, but not always, near the center of the cornea. The spots of haze, if carefully examined, will be found to be interstitial opacities, composed of round cells—that is, within the structure of the cornea itself, and not on either surface.

In two or three weeks they spread until the whole cornea is invested with a diffuse haziness, veiling or completely hiding the iris, except, perhaps, through a narrow rim at the margin of the cornea. The steamy surface has often been compared to ground glass. Careful inspection will reveal that the opacity is not uniform, but contains saturated whiter spots scattered through it, which have been described as “centers of the disease.” There are always at this stage ciliary congestion and some pain and dread of light. Blood-vessels derived from

the ciliary vessels are thickly set in the layers of the cornea and produce a dull red color—"the salmon patch of Hutchinson." These patches may be small and crescent-shaped, or large and sector-like. In one type (referred to on page 339) the vascularity creeps from above and below until the entire cornea is cherry red.

The subjective symptoms of irritability and photophobia are more pronounced in strumous children who are at the same time syphilitic. Ulceration rarely occurs, but none the less ulcers of discoverable size are sometimes present, and hypopyon and an appearance resembling an accumulation of pus in the layers of the cornea have been reported. Iritis and the formation of posterior synechiæ are not uncommon, in one form the iritis being associated with deposits on the posterior layer of the cornea and the formation of anterior synechiæ. Inflammation of the ciliary region is occasionally encountered; secondary glaucoma and shrinking of the eyeball may follow.

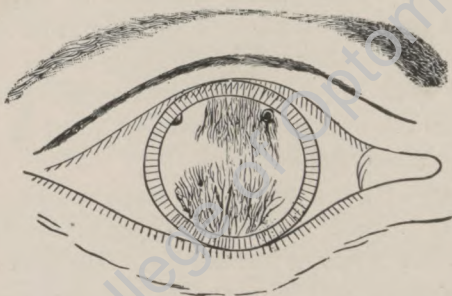

FIG. III.—Vessel formation in the cornea after interstitial keratitis (Hirschberg).

In the course of time, varying in accordance with the treatment, the eye begins to clear, usually from the periphery. Perfect recovery of the transparency must be rare, although the remaining haze may be slight. Years after an attack of interstitial keratitis minute vessels, nearly straight, branching at acute angles and short bends, may be detected in the cornea. These appearances have been especially described by Nettleship and Hirschberg, the latter observer stating that the vessel formation never subsides entirely, and he has seen

this condition, with the aid of a corneal loup, thirteen years after an attack.

In addition to the complication of iritis and inflammation of the ciliary body, more or less retinitis is very apt to be pres-



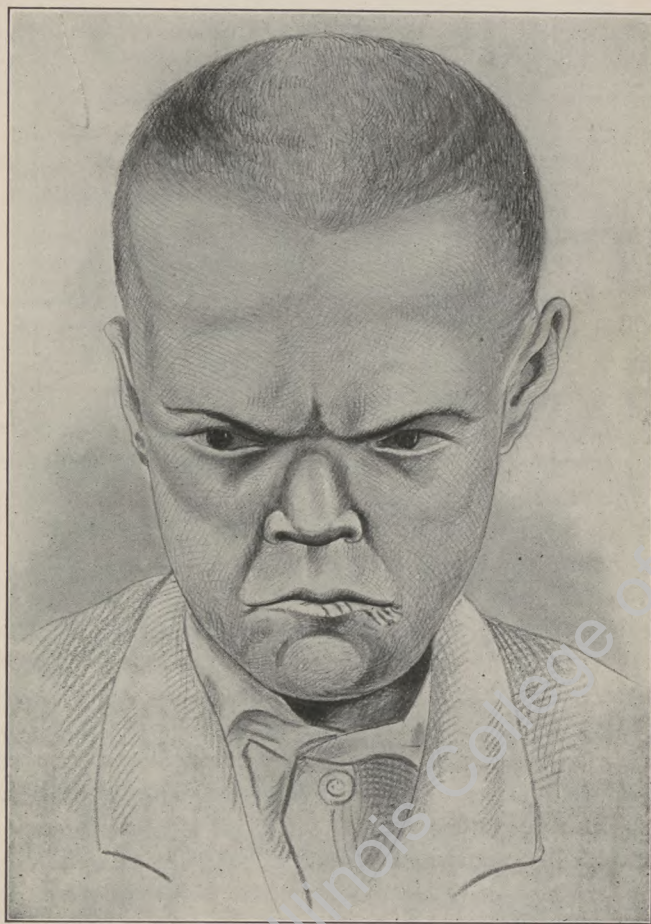

FIG. 112.—From a photograph of a patient in the Children's Hospital, the subject of inherited syphilis and interstitial keratitis.

ent, sometimes not detected until after the clearing up of the cornea. Disseminated choroiditis, and even optic neuritis and retinal hemorrhage, have also been reported. The presence

of the vessels and the deposits in the retina and choroid after the disease has subsided may be utilized for the diagnosis of inherited syphilis. Secondary glaucoma may develop.

The subjects of typical forms of this disease often present a remarkable combination of physical defects. The dwarfed stature, the coarse, flabby skin, the sunken nasal bridge, the scars at the angle of the mouth and also of the nose, the malformed permanent teeth, in which the central incisors have vertically notched edges (Hutchinson's teeth), indelibly stamp the inheritance of the patient. This character of teeth is present in between 20 and 30 per cent. of the cases. Indeed, it has been seen as frequently as 31 times in 48 cases. The presence of deafness, cicatrices in the pharynx, chronic periostitis of the tibia, synovitis of the knee-joint (symmetric or unilateral), and indurated lymphatic glands further emphasizes the syphilitic taint.

The interstitial keratitis of *acquired syphilis* is usually a late secondary or a tertiary event (Stephenson). It may be circumscribed or diffuse, and is more apt to be unilateral than the variety due to inherited syphilis. Its evolution is relatively more rapid, and it is more promptly amenable to treatment. Usually it appears in adults between the twentieth and fiftieth year of life; exceptionally it has been seen in children.

Diagnosis.—The course is usually quite typical, and the associated symptoms characteristic. The tension of the eyeball and the age of the patient in most instances help to exclude primary glaucoma, while the history and character of the inflammation differentiate it from old corneal maculas and from the diffuse infiltration of the cornea which is sometimes seen as the result of injury.

The presence of the minute straight vessels is good evidence of former interstitial keratitis. These vessels must be distinguished from those which remain after pannus from granular lids. According to Hirschberg, in the latter condition they are more superficial and pass into anterior conjunctival vessels. There are well-formed anastomoses, the broader veins are accompanied by finer arteries, and there are peculiar ramifications of the small deep vessels. The vessels seen in corneal scars

after ulceration are confined to these cicatrices. The rest of the cornea is free.

Certain atypical cases of interstitial keratitis have been described, namely, forms in which the opacities are *stripe-like*; others in which they are *ring-like*; others presenting the appearance of pus in the layers of the cornea, the so-called *abscess forms*; others in which there is a combination of *interstitial keratitis* and *keratitis punctata*, and that form which is spoken of as *central annular interstitial keratitis*, especially described by Vossius, and usually seen in individuals under the age of twenty, and for which a definite cause has not been found. The variety which begins as a *marginal vascular keratitis* has been described.

Prognosis.—From six to eighteen months are usually consumed in the development of the various stages of the disease. The second eye is almost certain to be attacked in from a few weeks to two months. In rare instances the interval is many months, even a year; it may be delayed from five to six years. The patient or his friends must be warned of this fact.

A return to perfect transparency is unusual. The vessel formation in the cornea probably never subsides entirely, but even long-continued opacity in the course of time may markedly lessen, and reasonable vision be restored. The occasional onset of deep-seated inflammation of the ciliary region, and the fact that after the cornea has cleared evidences of former choroiditis, retinitis, or disease of the optic disc, with glaucomatous cupping, may be discovered, must not be forgotten in rendering a prognosis.

Relapses are frequent, not only of the corneal disease, but of the complications found in the iris and retina. It has been taught by some observers that the disorder is more severe now than in former times.

Pathology.—The principal changes occur in the deeper layers of the substantia propria of the cornea, and consist essentially of dense infiltrations of these areas. Newly formed blood-vessels are seen in the posterior and middle layers, and there may be nodular collections of lymphocytes (Fuchs). Some authorities distinguish between *primary* and *secondary*

interstitial keratitis, the latter being associated with inflammation of the uveal tract. Leber regards the disease as always secondary to a uveitis, and this view is strengthened, according to Parsons, by reason of the frequency with which anterior choroiditis can be found ophthalmoscopically in the less affected eye, and by such microscopical examinations which have been made. Von Hippel, in some histologic investigations, found nodules in the cornea containing epithelioid and giant cells. Injections of *tuberculin T.* cause a local reaction in some of the cases, which suggests a tubercular nature of the process.

Treatment.—All irritating applications are harmful. Atropin to maintain mydriasis, prevent iritis, and allay inflammation should be systematically employed. If the irritation is great, this drug may be cautiously combined with cocain. Any high grade of inflammation calls for the frequent use of hot fomentations, and tenderness in the ciliary region will be relieved by a leech applied to the temple. The eyes may be protected from dust and light by goggles or a dark shade.

The best general medication is a long-continued course of mercury. Certainly in children, and probably in all instances, the most satisfactory method of administration in the earlier stages is by inunctions, 1 dram of the ointment rubbed into the skin once or twice a day according to circumstances. It is a good plan to order the mercurial ointment to be put up in 1 dram masses, thus securing the inunction of a definite quantity. The usual precautions in regard to changing the spots for the rubbings are to be observed. Whenever slight tenderness of the gums is apparent, the remedy should be discontinued, a chlorate of potash mouth-wash should be ordered, and the patient put upon a course of iodid of potassium. Subconjunctival injections of bichlorid of mercury have been advocated, but in the author's experience have proved an unsatisfactory method of administering mercury in this disease. Similar injections of cyanid of mercury have been employed. Injections of saline solutions are often of decided advantage. L. Webster Fox recommends subconjunctival injections of sodium saccharinate (1-3 per cent.). Some surgeons recom-

mend that mercury be given in the form of hypodermic injections. An experience with this plan of treatment has not caused the author to abandon the usual methods of administration.

During the time the inunctions are being employed, cod-liver oil may be exhibited; later, bichlorid of mercury is a valuable remedy, and, as many of the patients are anemic, this is advantageously combined with the tincture of the chlorid of iron. Suspicion of malaria calls for quinin and arsenic, and in any event they are useful adjuvants. If rheumatism or rachitis is present, the salicylates and phosphates are worthy of trial. A course of tonic treatment, nourishing diet, exercise, and healthful surroundings are necessary; in short, all measures are indicated which elevate the standard of the patient's general health. Injections of *tuberculin T.* in those cases probably depending upon tuberculosis give rise to a general as well as a local reaction, and are said to be efficacious in facilitating the disappearance of the corneal infiltrates.

When all irritation has subsided, clearing of the remaining opacity is facilitated by the use of a salve of the yellow oxid of mercury, together with massage of the cornea, or by the local use of a solution of iodid of potassium. Subconjunctival saline injections may facilitate the absorption of the corneal opacities. Iridectomy, if the tension rises and glaucoma threatens, may be necessary; it is evident that it should be employed for new pupil if a stubborn central opacity remains.

Keratitis Punctata Syphilitica (*Keratitis Punctata Vera* (Mauthner); *Keratitis Interstitialis Punctiformis Specifica* (Hock); *Keratitis Punctata Profunda* (Fuchs).—This form of keratitis was originally described by Mauthner, and is characterized by the appearance of circumscribed, pin-head sized grayish spots in the parenchyma of the cornea; episcleral injection is usually wanting. The iris is not involved, the overlying cornea appears transparent, and the dots may arise quickly and disappear rapidly without leaving a trace. They probably indicate a gummatous infiltration of the cornea. This disease is a rare manifestation of syphilis in its later stages, and should be treated with the usual antisyphilitic remedies.

Keratitis punctata is characterized by a precipitate of opaque dots, generally arranged in a triangular manner, upon the posterior elastic lamina of the cornea (Descemet's membrane—hence also called *descemetitis*). The overlying cornea is hazy, its surface at times slightly uneven. This affection is always secondary to disease of the iris, ciliary body, choroid, or vitreous, and hence is a symptom and not a specific disease. It will be fully considered elsewhere (see page 408).

Keratitis Profunda (*Central Parenchymatous Infiltration; Circumscribed Parenchymatous Keratitis*).—This form of keratitis is characterized by the formation of a grayish opacity in the deeper layers of the cornea, sometimes without severe irritative symptoms and unassociated with ulceration.

The *cause* is not always discoverable; sometimes alcoholic excess, cold, rheumatism, and malaria may originate the disorder; it undoubtedly may develop from an injury. W. T. Holmes Spicer believes that overeating and drinking, and their results in the individuals or in their descendants, in the form of gout and rheumatism, with defective intestinal functions, are responsible for the majority of the cases.

The following is Fuchs's description of this disease: The gray opacity, usually in the center, is covered by the superficial corneal layers, which are hazy and stippled, but not absorbed. Close examination (with a loupe) of the corneal opacity resolves this into individual points, spots, or gray interlacing stripes. The deposit slowly absorbs without ulceration, and commonly with only slight vesicle formation, and leaves the cornea clear, or permanent opacity may remain. Symptoms of inflammation may or may not be present; there is hyperemia of the iris. The duration of the disease is from one to twelve months, the average duration being about three months. Spicer thus summarizes the symptoms of *deep keratitis*: Moderate ciliary congestion, moderate vascularization but no salmon patch, opacification of the cornea, either as a central disc or a peripheral cone, an appearance under loupe examination of fine striated lines, and edema of the cornea. Fluorescein causes the deepest parts of the cornea to take on

a stain. He believes that the true seat of the disease is in the nutrient blood-vessels.

The *treatment* requires atropin, dark glasses, and, later, yellow oxid or similar salve to aid resolution. Dionin and subconjunctival injections of salt or cyanid of mercury may be tried. The constitutional treatment is most important, and is governed by the probable cause.

Among the more uncommon forms of corneal inflammation the following may be mentioned:

Keratitis Superficialis Punctata (*Keratitis Subepithelialis Centralis*; *Keratitis Maculosa*; *Noduli Corneæ*; *Relapsing Herpes Corneæ*).—This disease, which probably is akin to the herpes-like corneal inflammations, appears under several forms, just as it has been described under several names, either different types of the same disorder or closely analogous manifestations.

Generally it begins with the symptoms of a sharp conjunctivitis in which the secretion is watery, while at the same time there is catarrhal disease of the respiratory tract. In two or three days numerous small punctiform or linear spots appear, not immediately beneath the epithelium, but below Bowman's membrane. The overlying cornea is slightly hazy, and the epithelium above the spots a little elevated, the foci being more numerous near the center of the cornea than at the periphery. The cornea intervening between the spots is somewhat hazy, and contains small points and gray lines radiating hither and thither, comparable to the fine fissures in ice. The disease is tedious and may last for months. It occurs in young individuals, usually is bilateral, and is unaccompanied by loss of epithelium, ulcers, iritis, or hypopyon.

Stellwag finds the foci of large size, most commonly in the periphery, that the disease always begins with pain in the brow, and that the iris may be involved (*nummular keratitis*). It is analogous to interstitial forms of keratitis. In his cases the duration was much shorter, cure having been effected in two weeks.

The anatomic nature of the spots is uncertain; probably they are enlarged and opaque corneal corpuscles, or lymph-

spaces filled with opaque matter. The cause of the disorder is unknown (trophoneurosis is suggested), except that it is connected with catarrhal affections of the upper air-passages. It is analogous to herpes, but differs from it in the absence of vesicle formation and herpes of the face, its bilateral character, and the great number of corneal spots or foci.

The *treatment* should be directed to the mucous membrane of the nasopharynx. Locally, during the state of irritation, atropin is indicated, and later yellow oxid salve. Full doses of quinin would seem to be called for, and it has been recommended to use the constant current along the region of the distribution of the supra-orbital nerve.

Keratitis Marginalis Profunda.—Under this name, which is here used in a sense quite different from that employed on page 311, Fuchs has described a rare form of keratitis in which a yellowish-gray zone of opacity, immediately joining the sclera, pushes into the clear cornea, accompanied by severe inflammatory symptoms, and occupies about one-half of the corneal circumference. The vessels of the limbus cover the opacity; in several weeks these and the inflammatory symptoms subside, leaving a rim of infiltration somewhat like an *arcus senilis*, save only that it joins the sclera directly and is not separated from it by a stripe of clear cornea. The disorder is unaccompanied by ulceration.

It should not be mistaken for the angular corneal opacity, which appears in connection with scleritis, and which is known as *sclerotizing keratitis* (see page 368): it differs from it in the absence of any preceding scleritis. The disorder occurs in elderly subjects.

Keratitis Disciformis (*Keratitis Annularis et Disciformis*).—According to Fuchs, this is an individual type of ring-like or disc-like keratitis. It has also been described by Grunert. It should be distinguished from the annular keratitis of Vossius (page 345). The disease is found in persons in middle life, and appears frequently after slight epithelial defects, whether these are caused by injury or by herpes of the cornea. It is characterized by a delicate gray disc which occupies nearly the middle of the cornea, and which is separated from its

transparent margin by an intensely gray, sharply marked border. The superficial layers of the cornea are smooth and unirritated. In the course of the disease, which lasts usually for several months, small ulcers may appear, and under most circumstances there is a decided opacity after the subsidence of the disease. Fuchs thinks that this disease has a position between serpiginous ulceration and the flat, disc-shaped ulceration after herpes of the cornea. All three depend upon an infection of the cornea which gains entrance through a breach in the epithelium. The difference depends upon whether there is a deep or a superficial involvement of the tissue, which in its turn depends probably upon the character of the bacteria. Peters emphasizes the connection between this form of keratitis, corneal erosions, and serpent ulcer, and believes that all three depend upon a nervous lesion affecting the corneal epithelium, followed by edema of the tissue. Schirmer has described circumscribed parenchymatous keratitis, exactly resembling keratitis disciformis, due to infection with vaccine virus. The *treatment* may include atropin, hot compresses, and the local application of absolute alcohol, but it has not been followed by encouraging success. Dionin might be tried.

Grill-like Keratitis or Corneal Opacity (*"Gittrige Keratitis,"* Biber, Haab); **Nodular or Guttate Opacities of the Cornea** (Groenouw, Fuchs); **Family Punctate Degeneration of the Cornea** (Fehr).—Grill-like corneal opacity, known also under the name of *trellised and lattice-form opacity of the cornea*, was first described by Biber and Haab, and has been well investigated by Freund. The last-named author gives to these opacities the following characteristics: They constitute an hereditary disease which appears first after the age of puberty, in the form of gray, superficially placed spots in and around the center of the cornea, which lie beneath the epithelium and lift it into a position of distinct unevenness on the superficial layers of the cornea, and by diffuse corneal opacity which, examined with a loupe, is seen to be composed of a grill-like network with radial opacities. The peripheral borders of the cornea are free from disease.

Nodular or guttate opacities of the cornea were first de-

scribed by Groenouw and later investigated by Fuchs. According to these authors, the disease consists in the development of numerous small, rounded, or irregular gray opacities in the cornea, especially within the pupillary area. Between the larger opacities lie much smaller, dust-like gray points. The epithelium is slightly raised by the larger nodes, and, therefore, there is a certain slight irregularity of the corneal surface. Almost all of the cases have occurred in men, and they were not found to be associated with any constitutional disease. In some of the patients a history of previous corneal inflammation was obtained. *Reticular opacities* and *interstitial punctate opacities* are names also suggested for this disease.

With the name "family punctate degeneration of the cornea," Fehr has described a punctate opacity of the cornea which may affect several members of one family, and which begins about the tenth or twelfth year of life, progressing steadily until toward middle life. The cornea presents a diffuse gray appearance, and is strewn with white spots and dots of various shapes in the center, while the periphery remains comparatively clear. With a strong lens the diffuse opacity is seen to be composed of minute points, by the condensation of which the larger opacities are formed. The corneal surface is smooth, reflects evenly, and has normal sensibility. Although this corneal condition differs somewhat from the two previous ones just described, it evidently is analogous, as Fehr points out, to them, and he suggests that these lesions probably represent three different types of the same affection, for which he proposes the name "family punctate or spotted degeneration of the cornea."

These various processes represent a degeneration rather than an inflammation, and the opacities are probably due to deposits of hyalin material in the deeper layers of the corneal epithelium and in Bowman's membrane. There may also be a mucoid substance produced by degeneration of the corneal lamellæ. Nodular opacities of the cornea (Groenouw) are regarded by Wehrli as a form of chronic tubercular disease of the anterior layers of the cornea (*lupus of the cornea*). Treatment is absolutely unavailing.

Filamentous Keratitis—Riband-like Keratitis 353

Filamentous Keratitis.—This somewhat unusual condition is characterized by the development of small threads or filaments of tissue on the cornea, which usually appear after abrasions or wounds (*traumatic filamentous keratitis*), or herpes, or occasionally without apparent cause (*spontaneous filamentous keratitis*). The tags have a bulbous extremity and are often twisted like a rope. They start from small vesicles by the formation of a slender pedicle, and are composed of epithelial cells, more or less degenerated, and sometimes especially elongated. Torsion of the filaments is due to the movement of the eyelids. A number of them may be found on a single cornea; thus, in a case reported by Zentmayer, fifteen to twenty of these filaments in various stages, some as clear vesicles attached to the cornea by a short pedicle, others as filaments 5 mm. in length with a bulbous extremity, were noted. They may speedily disappear, or persist, or recur after removal.

Riband-like keratitis (*primary opacity of the cornea; transverse calcareous film of the cornea; keratitis trophica; keratitis petrificans* (Suker)) appears, as pointed out by Nettleship, in two forms.

In the one, usually in elderly people, the exposed part of the cornea is invaded in a transverse direction by a *smooth subepithelial* opacity, oval in shape, which can be chipped off, and is composed of an incrustation of lime-salts. Hyaline deposits also appear in the cornea. There is no ulceration and no change in the overlying epithelium. The opacity is sharply limited, and the remainder of the cornea is clear. The disorder almost invariably is symmetric, and is situated upon the exposed cornea, although deposits like the transverse band may also be found in other parts of the cornea. A margin of the cornea at each end is free. Goit and excess of uric acid in the blood have been suggested as constitutional causes, a suggestion strengthened by the occasional occurrence of insidious iritis, glaucoma, and hemorrhagic retinitis. It may be mistaken for the opacity which occurs from the injudicious use of salts of lead.

In the other type of the affection a horizontal band of opacity, grayish-brown in color, crosses the corneæ of eyes

which have long been blind from iridocyclitis, sympathetic ophthalmia, and glaucoma. Here the stripe is less uniform, less sharply defined, and consists of a *roughened*, transverse opacity. The calcareous nature of the other type may be wanting. As it occurs in the lower third of the cornea, or that part exposed when the eye is rolled up, and in an eye with impaired nutrition, the affection has been considered trophic in its nature. According to Best, the deposits are composed of lime and connective tissue. Hyalin globules are often present.

Blood-staining of the Cornea.—This phenomenon has been observed in cases of hyphemia and increased intra-ocular tension. The cornea assumes a smoky or rust-colored tint, except at its periphery, the clear portion being sharply separated from the cloudy area, which, however, is usually more pronounced in its center. The appearances closely resemble those of an amber-colored lens dislocated into the anterior chamber. With the microscope numerous granules (probably hematin) are found deposited in the substantia propria, which, according to Griffith, have entered the corneal tissues by endosmosis in a state of solution. The lesions have been studied by T. Collins, Vossius, Weeks, and J. Griffith; according to the observations of Collins and the author, it requires at least two years for the stains to disappear.

Arcus senilis (*gerontoxon*), or a circle of fatty degeneration of the substantia propria just within the margin of the cornea, is, as its name implies, almost invariably found in old persons. A true arcus is always separated from the adjacent sclera by a thin stripe of clear cornea. Occasionally a genuine example of this affection appears to have been noted in children (Hansell). Instances which have been reported at birth must not be confounded with an arciform opacity, the result of ulceration. The nature of the fatty material in arcus senilis has not been determined (Parsons).

The affection requires no treatment, and its presence appears not to interfere with the healing of wounds; for example, in cataract incision.

A senile degeneration in the form of *sclerosis* and *atrophy* of

the corneal margin, according to Fuchs, may arise in connection with arcus senilis. A furrow forms just within the corneal margin without ulceration.

Conical Cornea (*Keratoconus*).—This consists of a cone-shaped bulging forward of the cornea, and is rarely congenital. It is mostly seen in women, and usually does not develop until after the age of fifteen. Exhausting illness, menstrual disturbance, and especially chronic dyspepsia, have been observed to be associated with the development of conical cornea, the immediate cause being a disturbance in the relation of the intra-ocular pressure to the resistance of the cornea.

The cone is transparent in most instances; occasionally its apex is slightly opaque. The bulging slowly progresses, but does not rupture nor ulcerate. After years it comes to a standstill. One or both eyes may be involved, commonly the latter, the second eye being affected some time after its fellow. The eye becomes myopic and highly astigmatic. Slight forms of conical cornea may be overlooked, unless the shadow-test is employed and the characteristic reflections observed.

Treatment.—Although no form of glass or no optical apparatus may avail in advanced cases, a careful trial should always



FIG. 113.—Conical cornea.

be made with spherocylindric lenses, and frequently their employment in unusual combinations will markedly improve visual acuity. The refraction should be frequently investigated and the lenses changed according to existing conditions. The tendency for the cone to alter and increase in size seems to be lessened by the persistent use of eserine or pilocarpine. The strength of the solution need not be greater than $\frac{1}{12}$ to $\frac{1}{6}$ of a grain to the ounce.

Properly perforated black discs—that is, forms of artificial

iris—are recommended by L. Webster Fox for the relief of conical cornea.

If the apex of the cone appears to be thinning, a weak solution of sulphate of eserine and a compressing bandage are indicated.

In advanced cases an operation is advisable, having for its object the substitution of a contracting cicatrix for the tissue at the apex of the cone, which shall diminish the excessive curvature. Several plans are suggested: (1) Cutting off a small, superficial flap and subsequently cauterizing the surface, associated with repeated paracentesis of the cornea, and later a small iridectomy for optical purposes; (2) cutting off the flap and drawing the edges of the wound together with delicate sutures; (3) cutting from the apex of the cone a small disc with a trephine; (4) multiple punctures with fine needles; (5) obtaining the desired loss of substance by the application of a galvano-cautery. If the resulting scar is directly central, an iridectomy for optical purposes will usually be required; but if the apex of the cone is eccentric, as it often is, iridectomy will not be required. Elschnig advises that the galvano-cautery shall be applied at a dull-red heat to the apex of the cone, and this area connected with the nearest point of the corneal limbus by a superficially cauterized band. Optical iridectomy, according to this author, is not necessary.

Hydrophthalmos (*Hydrophthalmos congenitus; Keratoglobus; Megalocornea; Buphthalmos; Glaucoma congenitum*).—In this affection there is slow but progressive enlargement of the eye in all its diameters; the cornea is flattened, the pupil dilated and sluggish, the iris atrophic and sometimes tremulous, the sclera thinned and of a bluish color, and the anterior chamber deepened; the tension is raised. In the course of time the cornea may become cloudy (*keratoglobus turbidus*), although this is not always the case (*keratoglobus pellucidus*). The papilla may be deeply cupped.

The affection appears at birth or shortly afterward, and its incipient stages are believed to be intra-uterine. The precise cause is not accurately determined. It has been ascribed to an intra-uterine iridokeratitis with increased intra-ocular ten-

sion; in other words, a form of congenital glaucoma. Pyle divides the disease into two classes: true hydrophthalmos, depending upon congenital defective development of the cornea, iris, or filtration channels, and hydrophthalmos secondary to fetal intra-ocular inflammation.

The *prognosis* is unfavorable; the affection usually progresses to blindness. Iridectomy has been practised with poor success; some favorable results with repeated sclerotomies have been reported; indeed, Haab states that if these procedures are begun early enough, infantile glaucoma can be cured. Eserin or pilocarpin should be tried. Sympathectomy has been suggested.

Injuries of the Cornea.—Traumatic Keratitis.—These comprise—(1) Foreign bodies; (2) erosions; (3) wounds; and (4) burns and scalds.

Foreign bodies, as particles of sand, cinders, fine splinters of iron, and bits of emery, may either lodge upon the epithelium or become imbedded in the substance of the cornea. If they are sharp, like a splinter of iron or small thorn from a chestnut-burr, they may partially penetrate the membrane.

The pain of even a minute foreign body is considerable; the eye waters and grows red, and the source of irritation is commonly referred to the under surface of the upper lid, although the intruder may be directly upon the center of the cornea.

To remove an imbedded foreign body a drop of a 4 per cent. solution of cocain or a 2 per cent. solution of holocain is instilled, the upper and lower lids are held apart with the thumb and forefinger of the surgeon's left hand, while with the right hand he takes a carefully sterilized needle, or a spud, and lifts the body from its position with as little injury as possible to the cornea. Sometimes, if the situation is deep, several digging motions with the instrument will be required to dislodge the substance. The area should afterward be inspected by means of a 2-inch lens and oblique illumination. In any case in which the operator is not sure that he has removed the foreign substance he may resort to the fluorescein method described on page 60. If the substance has been iron or emery, a small, rust-like spot will often remain. *Powder*

grains may be removed by touching them with a fine galvanocautery point (E. Jackson).

If the spicule has partially penetrated, it may be necessary to pass a broad needle through the cornea behind it to secure a surface against which to work, and to prevent the manipulations from pushing it entirely through the cornea and into the anterior chamber.

After the removal of the foreign body, the resulting irritation may be allayed by a drop of atropin; the use of a bandage for a few days will facilitate the healing of the ulcer. Disinfection of the conjunctival cul-de-sac with a bichlorid lotion (1 : 8000) or one composed of cyanid of mercury (1 : 2000) is important. If in the attempt to remove the foreign body much abrasion of the cornea has occurred, great care should be exercised to prevent infection. Darier recommends a collyrium of cyanid of mercury which contains dionin.

Among oyster-shuckers a form of keratitis is prevalent (*oyster-shuckers' keratitis*), caused by small particles of oyster shells striking the cornea and producing ulcers. Randolph has shown that the disease depends upon the irritating chemical ingredients in the shell, and not upon micro-organisms. It is best treated by atropin and mild antiseptic lotions. Kerato-iritis, the result of a bee-sting, has been reported (Huwald).

Erosions.—A superficial loss of epithelium caused by the contact of a sharp body, like a finger-nail, in itself may be insignificant, but may lead, through septic infection, to a severe ulceration, particularly if the injured eye is exposed to the discharge from an inflamed lacrimonasal duct.

The *treatment* consists of the instillation of an antiseptic lotion—for example, bichlorid of mercury (1 : 8000), and the use of atropin, with a compressing bandage to immobilize the lids until healing takes place, provided no septic discharge is present.

Relapsing Traumatic Keratitis Bullosa (*Relapsing Erosion of the Cornea ; Traumatic Keratalgia*).—In general terms the symptoms of this affection are these: Some time—several weeks or several months—after an abrasion of the cornea by a finger-nail, a twig, or similar object, the patient experiences,

almost always on awakening in the morning, some difficulty in opening the eye, followed, when the lid is raised, by marked foreign-body sensation, decided epiphora, flushing of the eyeball, and sharp neuralgic pain. Each movement of the lid is painful, and the "attack" continues from one-half to several hours, when, usually by afternoon, the symptoms subside and the eye is again apparently normal. Careful examination during the continuance of the irritative signs just described will reveal on the cornea a small ruptured vesicle, or a larger blister or bulla, or sometimes simply an erosion of the superficial epithelium, without indications of vesicle or bulla. Occasionally the only lesion to be detected is the scar or macula caused by the original injury, without loss of epithelium. These attacks may recur at short or long intervals, for weeks, months, and even years.

Treatment.—The ordinary treatment of corneal ulcer is indicated, and of especial advantage are a pressure bandage and massage with the yellow oxid of mercury.

Wounds of the cornea naturally divide themselves into *non-penetrating* and *penetrating*, and differ in character according to the instrument which has inflicted them.

Non-penetrating wounds partake of the nature of erosions, and, like them, may be in themselves of minor importance, but may result in sloughing ulcers through microbic infection.

The treatment already described is applicable.

A *penetrating* wound allows the escape of the aqueous and renders incarceration and prolapse of the iris liable, with all the possibilities described in connection with perforating ulcers. The wound may injure the lens and cause traumatic cataract, or involve the ciliary region and cause sympathetic inflammation, or become infected and originate a sloughing keratitis or a panophthalmitis.

After a perforating wound of the cornea the eye should be thoroughly disinfected, the iris, if prolapsed, replaced if possible, and eserine or atropine instilled according to the situation of the injury. If replacement is not possible, and usually it is not, the prolapsed portion should be seized with iris forceps and excised, after the manner of performing an iridectomy.

In either event the subsequent treatment requires rest, disinfection of the conjunctival cul-de-sac, and a carefully applied antiseptic compressing bandage.

The tendency to *traumatic iritis* may be combated by the frequent use of cold compresses; occasionally bloodletting from the temple is of value. In severe corneal wounds, involving the iris, lens, and ciliary body, the question of enucleation or evisceration must be decided. Gaping wounds of the cornea may be closed with fine silk sutures. To protect the cornea when extensively wounded de Wecker covers it with conjunctiva, which is dissected loose in such a manner that it may be united over the cornea by a purse-string suture. When the cornea is healed, the conjunctival covering is removed and restored to its original position.

Burns and scalds are produced by the contact of acids, lime, molten metal, and hot water or steam, and the general management of such cases does not differ from that of similar accidents to the conjunctiva, which necessarily is involved (page 306).

Sometimes the burn may be superficial and the whole surface epithelium be changed into a white scum, which presents a most alarming appearance. The destroyed tissue, however, is speedily replaced by a new layer of epithelium. Burns with slaking lime and molten metal are liable to result in disastrous consequences, and may be followed by sloughing keratitis and even panophthalmitis. *Ammonia burns* of the eye are of serious import, and even when the injury originally seems to be comparatively slight, there may develop later rapid necrosis of the cornea, with exudate in the anterior chamber, followed by blindness. There is a certain similarity between *carbolic acid burns* and those caused by ammonia, but the ultimate prognosis is, according to Stieren, less gloomy. The *treatment* of these cases has already been described (page 307).

All the various forms of corneal injury cause more or less severe inflammation, properly classed under the general term *traumatic keratitis*, and possess in greater or less degree the cardinal symptoms of keratitis—pain, lacrimation, photophobia, and disturbance of vision.

Peripheral Annular Infiltration of the Cornea (*Ring Abscess of the Cornea*).—This condition is characterized by an infiltration of the cornea, the exudate being distributed in a zone concentric with the corneal margin. At first the ring is gray, but rapidly becomes yellow, its inner edges being somewhat less well defined than its outer; in almost all cases panophthalmitis is the ultimate result. The condition most commonly follows perforating wounds of the cornea, especially if caused by chips of metal, and operations—for example, cataract extraction. Rarely is it seen after perforating corneal ulcers and in metastatic ophthalmitis. It has been well studied by Fuchs, and recently by Morax. Bacteria enter the anterior chamber through a wound and there proliferate, and by their products give rise to an infected iridocyclitis and keratitis, by which the cornea is attacked from the rear. Leukocytic infiltration in the form of a ring follows, which is itself amicrobic. Hanke believes he has found the specific bacillus, but Morax maintains that so-called ring abscess cannot be explained by the presence of any one specially determined microbe, but by the proliferation of certain microbes in the anterior chamber, among which he is willing to admit Hanke's bacillus.

Traumatic Striped Keratitis (*Keratitis Striata*).—This condition may arise after incised wounds of the cornea, and in its most perfect manifestation, after cataract extraction (page 812). The gray striæ, which should be studied with a loupe, are disposed perpendicularly to the wound, and stretch toward the opposite margin of the cornea. They cause no irritation, and the appearance does not materially complicate the treating of the wound which gives rise to them. These stripes do not represent a cellular infiltration, but depend upon folds in Descemet's membrane. Usually they disappear within a week of their development.

Tumors and Cysts of the Cornea.—Tumors of the cornea are rare. The following have been described: fibroma, papilloma, myxoma, dermoids, sarcoma, epithelioma, and endothelioma. True fibromas have been reported, but usually they are *scar-fibromas*—that is, they are hyperplastic scars. A myxomatous degeneration of such a scar is the probable

origin of the so-called corneal myxomas. The papillomas, which have been examined, in most instances have arisen at the limbus and invaded the cornea. A few primary sarcomas have been described, and Parsons has investigated one endothelioma. According to this authority, nearly all of the cases of so-called epithelioma of the cornea are growths beginning in the limbus at the position where the conjunctival changes into corneal epithelium. This was the condition of affairs in several specimens examined by the author.

Dermoid tumor is a congenital growth, and sometimes is associated with other anomalies of the lid and eyes. Strictly limited to the cornea, it is most uncommon; generally it occurs as a firm, hemispheric, yellowish-white growth, lying partly upon the cornea and partly upon the conjunctiva. The

FIG. 114.—Dermoid of the cornea (from a patient in the Philadelphia Hospital).

apex, often paler than the rest of the growth, is covered with short hairs. These, however, occasionally grow to an unusual length, and have been seen protruding through the fissure of the lids and hanging down upon the cheeks. If undisturbed, the tumor may slowly enlarge, and has been reported to have attained the size of a walnut. Bilateral dermoids have been recorded.

These dermoids have been ascribed by Van Duyse to the remains of amniotic adhesions and by Remak to invagination of the ectoderm. Microscopically, the growth represents the structure of the skin and its appendages. The presence of striped muscle-fiber and acinous glands, analogous to those in the conjunctiva, has been described in dermoid of the caruncle.

Corneal cysts, according to Oatman, who has recently well studied them, occur in two principal forms—*epithelial* and *lymphatic*. The first variety is the more common; it usually arises from the epithelial layer of the conjunctiva, which is engrafted on the cornea. Cysts following injury of the cornea have been ascribed to the proliferation of surface epithelium which has been carried into the corneal stroma. They are, therefore, *implantation cysts*. Oatman doubts this pathogenesis, and explains them by assuming that a proliferation of superficial epithelium lines the wound with epithelial cells, and the mass thus produced, separated from connections with the surface, takes on an active growth and forms the cyst. *True lymphatic retention cysts* may result from dilatation of the corneal canals and spaces. Corneal cysts may be cured by excising a piece of their walls.

Congenital Anomalies of the Cornea.—*Microphthalmos* is that condition in which the entire eye remains in a more or less rudimentary state, and in which the cornea is too small in all its diameters. Pure cases of microphthalmos, according to Manz, are very rare; usually one or other of the component portions of the globe is wanting. Numerous theories have been expressed in regard to the etiology—incomplete closure of the fetal ocular cleft (Arlt), fetal illness *in orbita* (Wedl and Boch), intra-uterine sclerochorioretinitis (Deutschmann). The affection has also been ascribed to the influence of heredity.

Megalophthalmos has been described on page 356.

Sclerophthalmia or *sclerosis* is that condition in which the opacity of the sclerotic encroaches upon the cornea in such a manner that only the central portion remains transparent. It is due to an imperfect differentiation of the cornea and sclera at an early period of fetal life. It may be symmetric, and affect only the upper half of the cornea.

Congenital opacities of the cornea are seen in the form of milky spots which may clear up in later life, or as leukomas. Usually the iris is dimly visible through the clouded tissue. These opacities are due either to intra-uterine inflammation or to an arrest of development.

Congenital anterior staphyloma of the cornea appears in the form of a true staphyloma, and is a rare affection. The abnormality depends not so much upon a malformation or an arrest of development as upon a fetal inflammation, which, according to Pincus, takes place in the second half of fetal life. They have recently been well studied by J. Herbert Parsons, who holds that the lesions develop in exactly the same manner as they do when they take place after birth. Treacher Collins, however, thinks failure of the development of the anterior chamber may be the original cause in some cases. Heredity probably plays some rôle in this and similar affections of the cornea. Congenital staphyloma of the cornea associated with dermoid formation has been reported.

Congenital melanosis of the cornea may appear in the form of a vertically oval area of brownish color in the center of this membrane. It has been ascribed to an abnormal development of the uveal tract (Kukenberg).

CHAPTER VIII.

DISEASES OF THE SCLERA.

THE sclera, constituting four-fifths of the covering of the globe of the eye, and being in intimate relationship by its under surface with the choroid and ciliary body, is subject to inflammations peculiar to itself, and to changes indicative of disease of these subjacent structures. Its close connection with the cornea associates the latter membrane in some phases of its diseases, and its union with the iris through the pectinate ligament establishes an anatomic connection, just as there often is a pathologic relation. The overlying bulbar conjunctiva necessarily participates in scleral inflammation.

The inflammations affect—(1) The episcleral tissue (*episcleritis*); and (2) the sclera itself (*scleritis*), and hence are *superficial* or *deep*. They further are *acute* or *chronic*, *diffuse* or *circumscribed*.

Episcleritis occurs in the form of small, dusky red, subconjunctival swellings or nodes, which usually appear in the ciliary region on the temporal side of the cornea, though patches may occur in any portion of the zone.

The conjunctival vessels over the patch are coarsely injected, and movable with the somewhat edematous conjunctiva. The episcleral vessels show a dusky congestion which is immovable. The elevation is back-shaped; sometimes tender to pressure and sometimes not, and there may or may not be much irritation and pain. In some cases of thickened phlyctenular disease of the corneal margin it is difficult to decide between this affection and episcleritis; what appears to be a patch of the latter may develop into the former.

The disease runs a subacute course, reaching its height in about three weeks, then gradually disappears, and leaves a somewhat dull area of discoloration marking its former posi-

tion. Relapses are frequent, both at the original seat or in new spots on the sclera, and these recurrences may happen again and again for months and even years. The cornea and uveal tract easily participate in the inflammation.

Cause.—It is said to be more common in men than in women (Nettleship). Patches of episcleritis of the character described occur in the eyes of those who are much exposed to the weather. In other cases superficial scleritis is caused by rheumatism, gout, scrofula, menstrual derangements, and also appears without cause. It is probable that a patch of episcleral congestion may be maintained by insufficiency of the ocular muscle inserted in the neighborhood of its location.

In this form of superficial scleritis the *prognosis* is good so far as sight is concerned, because deeper and adjacent structures are uninvolved, but unfavorable on account of the recurrences.

Treatment.—This consists in the use of atropin to allay pain and prevent any tendency to iritis, warm antiseptic collyria, and hot compresses. Dionin is of distinct service. In the chronic types eserin and pilocarpin have a beneficial influence, provided no iritis is present. Eserin may be employed in the strength of $\frac{1}{4}$ — $\frac{1}{2}$ of a grain to the ounce; several drops three times a day—stronger solutions give rise to pain. Subconjunctival injections of salt solution are useful, and similar injections of salicylate of sodium (2 per cent.) and of hetol (cinnamate of sodium) have been recommended (Pflüger). Massage with a salve of the yellow oxid of mercury is indicated in chronic cases, and it has been recommended to scarify the tumefaction, scrape it away with a sharp curet, or cauterize it repeatedly, in a superficial manner, with the actual cautery. These cauterizations are often followed by excellent results. Internally, salicylic acid and iodid of potassium are needed in rheumatic cases, and good results follow diaphoresis with either pilocarpin or the Turkish bath. Menstrual and uterine disorders must be rectified. Any error of refraction or anomaly of the external eye muscles should be corrected.

Fugacious Periodic Episcleritis.—This name has recently been applied by Fuchs to a variety of relapsing episcler-

itis characterized by the appearance of one or more patches of episcleral injection or edema, of violaceous hue, lasting from two to eight days, and reappearing again at intervals of several weeks or even months, to go through the same course. The duration of the affection is usually about one year; it occurs most frequently in adults. Gout and rheumatism are associated dyscrasias. The same affection was described some years ago by Swan M. Burnett under the name of "Vasomotor Dilatation of the Vessels," and by Jonathan Hutchinson with the title, "Hot Eye." The treatment is the same as that already recommended for episcleritis.

Scleritis may appear in the form of a *diffuse*, bluish-red injection, occupying the entire exposed portion of the sclera, very painful, unattended with secretion, save some increase in lachrimation, and liable to be mistaken for conjunctivitis or iritis; or in the form of *circumscribed* patches, of violaceous tint, situated in the ciliary region, and somewhat resembling in appearance the forms of superficial or episcleral elevations just described, being, however, less sharply defined, so that the whole zone may be involved, but in unequal degree. In many cases of diffuse deep scleritis hard, whitish nodules develop in the inflamed tissue (*nodular scleritis*). Overgrowth of the infiltrated tissue may produce diffuse or circumscribed areas, which are called *hyperplastic scleritis*. The chief distinction between the *superficial* and *deep* forms of scleral inflammation is the almost invariable tendency of the latter to affect other portions of the eye—the cornea and uveal tract.

Pathology.—In episcleritis the infiltrating cells are found either in the superficial layers around the conjunctival vessels or in the deepest layers. The vessels are dilated, extravasations of blood are found, and often spots of necrosis and giant cells. Usually the choroid and sclera are infiltrated and edematous.

Cause.—The *causes* of deep scleritis are exposure to cold, rheumatism, gout, scrofula, vasomotor changes, and disturbances of the sexual apparatus, especially anomalies of menstruation. Young adults are most frequently attacked. Syphilis may form the so-called *gummatous scleritis*, in which the

patches are yellowish-brown and translucent; and gonorrhea, when this is associated with synovitis, may also cause the disorder. Deep scleritis is also seen in the subjects of congenital syphilis and tuberculosis. Finally, types of scleritis (sclerokeratitis) unassociated with any definite cause or diathesis are seen in young and middle-aged subjects, most commonly women, whose nutrition is depressed, and who may or may not have a scrofulous disposition or inheritance.

Deep scleritis usually attacks both eyes, runs a chronic course, and may affect the iris (leading to closure of the pupil), ciliary body, choroid, vitreous (causing opacities), and the cornea. In prolonged cases of the disease dark scars remain after absorption of the products of the inflammation, which are unable to resist the intra-ocular pressure, and form elevations (ectasia scleræ). Sometimes the whole anterior portion of the sclera becomes bluish or slaty-colored, is misshapen and elongated, and the cornea, which appears small, is poorly differentiated from it on account of the haziness of its margins.

Sclerokerato-iritis (*Scrofulous Scleritis; Anterior Choroiditis*).—This name is applied to the complicated scleritis referred to in the previous paragraph, and is characterized by chronicity, relapses, and involvement of the cornea and iris.

Beginning with a deep scleritis of the ciliary zone, the adjacent cornea becomes opaque and sometimes ulcerates; the iris is inflamed, posterior synechiæ form, and pain and congestion may be severe. After weeks the symptoms subside, the characteristic discolored area marks the former scleral disease, and haziness in the cornea indicates the seat of previous inflammation in this membrane. Then relapse takes place, with fresh scleritis, new corneal involvement, renewed iritis, or irido-choroiditis, and vitreous changes, and so on, until after many months, it may be, the disease comes to an end, leaving the sclera discolored and bulged, the cornea covered with patch-like opacities, the iris bound down with adhesions, the vitreous filled with opacities, and the eye practically deprived of vision.

Sclerotizing keratitis, referred to on page 350, is the name applied to a patch of opacity in the deeper corneal layers, usually triangular in shape, with its base toward the patch of

scleritis which is its origin. After the cure of the scleritis, a white or yellowish-white opacity remains directly in contact with the sclera by its margin. Instead of a single patch of this character, several small triangular areas may arise in the circumference of the cornea as the result of scleritis.

Treatment.—The treatment of scleritis and sclerokeratitis depends upon the type and stage of the disease and the presence or absence of definite cause. It resembles that already described with episcleritis. Locally, atropin, hot compresses, cocain, dionin, and boric acid lotion, and in painful cases, leeches to the temple, are suitable. Pilocarpin is valuable if iritis is not present. The eyes should be carefully protected with goggles. After the subsidence of acute symptoms massage may be tried. The use of the actual cautery has been mentioned. Subconjunctival saline injections are useful.

In rheumatic cases salol, the salicylates, the alkalis, and iodid of potassium are the most available remedies; in gout, carefully regulated diet, mineral waters,—Buffalo, Poland, etc.,—citrate of lithium, colchicum, especially in the form of colchicin, and change of climate are useful. In scrofulous cases, cod-liver oil, iodin, iron, and sweats with pilocarpin (gr. $\frac{1}{10}$ hypodermically) are indicated. The diaphoretic measures are proper in any case, other things being equal. In syphilis, bichlorid of mercury, and, if the nutrition permits,unctions of mercurial ointment, are efficacious. Indeed, mercury is generally advantageous as a means of altering the nutrition of the part and preventing exudation into the uveal tract. Disorders of menstruation should always be corrected. Finally, in subjects with depressed nutrition, quinin, arsenic, and a general tonic regimen are required.

It is not always possible to distinguish between episcleritis and scleritis, unless the latter term be applied solely to those cases which involve structures other than the sclera itself; neither is it always possible in the early stages to say whether or not a patch of episcleral inflammation will develop into a serious type of the malady, or be temporary and abortive.

Annular Scleritis (*Brawny Infiltration of the Sclera*).—To this severe form of scleritis, which invariably affects the

whole region around the cornea, J. Herbert Parsons has recently called renewed attention. According to this author, unlike ordinary scleritis, which usually attacks young adults, this affection is a disease of advanced age, all cases thus far recorded having occurred in patients more than sixty years of age, most of whom were women. Both eyes are usually affected, though not to an equal extent. The disease is essentially chronic, and subject to periodic exacerbations and remissions. The prognosis is most unfavorable, many of the eyes having been lost. The corneal margin is the essential site of the infiltration, from which region it spreads on both sides into the surrounding tissues, overlapping the cornea on the one side and extending as far as the equator of the eyeball posteriorly on the other. The swelling is usually gelatinous and succulent and has a brownish-red color. In addition to the involvement of the cornea, the uveal tract, especially the anterior part of the choroid and the ciliary body, are inflamed.

Staphyloma of the sclera has been divided by systematic writers into *anterior*, *equatorial*, and *posterior* staphyloma, according to the situation of the lesion. The last is not visible to the naked eye, but, by the findings of the ophthalmoscope, may be inferred to exist in a highly myopic eye (see page 168).

It is evident that all bulging of the sclera depends upon a disturbance between the resistance of the sclera and the intra-ocular tension, but it is not evident in all cases whether the process which originated the trouble began in the underlying tissue or in the scleral structure itself. There may be a general enlargement of the scleral coat, as is seen in hydrophthalmos (page 356); or one or more darkly tinted swellings in the ciliary region may arise, one sometimes occurring in advance of each rectus tendon; or, finally, the staphylomatous swelling may exist at the equator in the region of the vena vorticiosa.

The following *causes* may originate scleral staphyloma: Chronic glaucoma, old kerato-iritis and closure of the pupil, inflammation of the ciliary body, thinning of the scleral coat by repeated attacks of inflammation, tumors, and wounds closed by non-resisting scars.

Treatment.—A single scleral staphyloma may not destroy

vision. If the intra-ocular tension is increased, an iridectomy is indicated. If the eye is useless, enucleation or one of its substitutes may be necessary.

Abscess and ulcers of the sclera are exceedingly uncommon, as the products of scleral inflammation rarely go on to suppuration or ulceration. Abscess in the scleral tissue may result from an infected wound and has been seen in connection with certain specific and contagious diseases—*e. g.*, glanders.

Ulcer of the episcleral tissue has been described with scrofula. A tumor, gumma, or tubercle of another region of the eye may break down and ulcerate into the sclera.

Tumors of the sclera are rare growths. The following have been seen: Fibroma, fibrochondroma, enchondroma, and osteoma.

Primary sarcoma probably does not exist; secondary sarcoma, carcinoma, and glioma have been reported. Gumma of the sclera has been described, and tubercle may invade it from the uveal tract. A few *scleral cysts* have been recorded. Small primary scleral growths may be dissected from their beds, and the wounds closed with conjunctival sutures.

Injuries of the Sclera.—Wounds of the sclera may be inflicted with a sharp implement (knife, scissors, broken glass, etc.) or foreign body (chip of iron or steel, bullet, etc.), or they may result from a blow on the bulbus on the inner side and above, rarely downward and out, causing *rupture of the sclera*, usually found 3 mm. from, and concentric with, the corneal margin (T. Collins). The rupture may be exposed through a rent in the conjunctiva, and is then said to be "compound," or it may be concealed by the conjunctiva, which is untornd. A blow may also *rupture the cornea*. Corneal tears, according to L. Müller, are more common in young people than scleral ruptures.

If the wound has *perforated* the sclera, two dangers at once present themselves: loss of a portion of the contents of the globe, with injury to the inner coats, and the introduction into the eye of septic material which will cause destructive inflammation.

Symptoms.—A perforating wound of the sclera, if sufficiently large, causes loss in the tension of the globe, hemorrhage into the vitreous, or, it may be, into the anterior chamber, and the appearance of dark tissue in the wound, representing, according to its situation, portions of the choroid, ciliary body, or iris, between which a bead of vitreous is likely to present. The diminution of intra-ocular tension may lead to the discovery of a small perforating scleral wound where the rent is obscured by the overlying contused and swollen conjunctiva. Rupture of the sclera is commonly associated with grave lesions in other portions of the eye—separation of the retina and extensive tears in the choroid and iris.

Prognosis.—This depends upon (1) the extent and situation of the wound and amount of escape of vitreous; (2) the presence or absence of septic material upon the implement or body which inflicted the injury; (3) whether a foreign body has remained within the globe; and (4) the character of the foreign body which may have entered. It is evident that even a trifling perforating wound, unattended with loss of vitreous or prolapse of the inner coats, may be a point of entrance of infection.

Treatment.—Having carefully ascertained that no foreign body is within the globe, the eye should be disinfected with a solution of bichlorid of mercury (1 : 5000), and the edges of the wound, after all foreign substances have been removed, penciled with a stronger solution of the same drug (1 : 2000). The overlying conjunctiva is then drawn together with several fine sutures. The eye is closed with an antiseptic compressing bandage, and the patient is put to bed. Iced compresses are an advantage during the early stages of the treatment. At the end of forty-eight hours the wound may be inspected and the dressings renewed. In larger wounds the sutures (sterile silk or catgut) are passed directly through the sclera by some surgeons, care being taken to avoid the choroid, but the author agrees with Snell that scleral sutures are not necessary, conjunctival sutures being sufficient; usually the sutures may be removed at the end of a week, if the healing has progressed favorably. Some surgeons advise the intro-

duction of iodoform before the application of the bandage. In some instances, in spite of kind healing of the scleral wound, there are subsequent detachment of the retina, vitreous change, and shrinking of the eyeball, but apparently hopeless cases may be saved by careful antiseptic surgery.

In the event of a scleral wound being extensive, with much loss of vitreous and collapse of the coats, especially if the ciliary body is involved and sight practically gone, or if the endeavors to remove the foreign body have been unsuccessful, enucleation should be performed to avoid the dangers of sympathetic inflammation in the fellow eye.

Foreign Bodies.—If the wounding substance has been small,—*e. g.*, a chip of steel, a splinter of glass, or a bullet,—endeavor should be made to ascertain whether this has penetrated the globe and remained within it, or, has passed entirely through the eyeball and buried itself in the tissues of the orbit. Foreign bodies may be imbedded in any of the structures of the eye and are frequently found in the vitreous. If loose, they tend to gravitate to the lowest part of the vitreous and rest upon the posterior part of the ciliary body (T. Collins). According to Leber, perforating injuries of the eye with pieces of copper may result in purulent inflammation merely by the chemical action of the metal; if microbes are proved to be absent by culture experiments, an attempt to remove the body may be made, and, if successful, the eye saved, even if inflammation has begun. Foreign bodies may be tolerated for long periods of time, with good vision, in the background of the eye, but, according to Knapp, can never be trusted, unless they are small and the accompanying changes trifling; under other circumstances they are liable to cause degenerative inflammation.

Unfortunately, blood in the vitreous and anterior chamber, or opacity of the lens, is apt to obscure the media to such a degree that ophthalmoscopic examination is not of much service; but if the media are clear, this method may be the means of detecting the foreign body. Air bubbles in the vitreous are suggestive, but not pathognomonic of a foreign body in the globe. An attempt at locating the body may be made by

observing the situation of the wound, the condition of the capsule of the lens, the probable direction which the foreign substance took on making its entrance, by a search for points of tenderness and for a scotoma in the field of vision. If there is any doubt, a skiagraphic examination should be undertaken, and in the majority of instances (pieces of wood excepted) the Roentgen rays will readily reveal the presence and position of the foreign body. Of the various methods devised for this purpose, the one elaborated by W. M. Sweet,



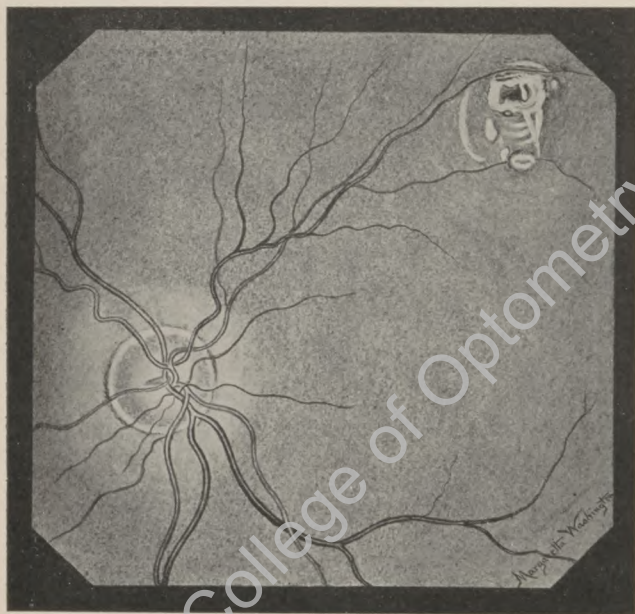

FIG. 115.—Foreign body in the vitreous.

in the opinion of the author, is most satisfactory. The method of McKenzie Davidson and Dixon's modification of the Sweet method are also excellent.

Having satisfied himself of the presence and position of a non-metallic foreign body within the globe, the surgeon may attempt to extract it through the original wound with delicate, carefully disinfected forceps, or through a new wound made in the most favorable situation. But in some instances a small

fragment of sterile glass, for example, difficult or almost impossible to reach had better be allowed to remain rather than to make matters worse by the frequent introduction of instruments into the vitreous chamber in the effort to extract it.

If the foreign body is composed of iron or steel and its presence cannot be detected on account of opacities in the media, a diagnosis may be made, as was first suggested by T. R. Pooley, with the magnetic needle. Useful instruments have been constructed on this principle by Asmus and Hirschberg, and are known as *sideroscopes*, with which a properly protected magnetic needle is brought near different portions of the eye in succession, and any deviation of the needle carefully noted. Where the deviation is greatest there is reason to suspect the foreign body exists. A large magnet may also be employed for diagnostic purposes, the dislodgment of the foreign particle giving rise to a localized spot of pain or point of bulging, but great care must be exercised in attempting this procedure, as sudden movement of the body may cause serious intra-ocular lesions, hemorrhage, tearing of the iris, etc. Moreover, as has been pointed out by Hirschberg, the absence of pain when the eye is approached by the magnet does not surely exclude the presence of a foreign body.

The most satisfactory method in a doubtful case, and where the media are so obscured that ophthalmoscopic examination is impossible, is the employment of the X-rays, which when properly employed according to Sweet's method, have, in the author's experience, never failed to give exact information of the position of the foreign substance. When this has been determined, the body should be extracted with the electro-magnet. In former times it was much the practice to introduce the extension point of a magnet, for example, the Hirschberg model, either through the original entrance-wound, or through one made for that purpose, as far into the vitreous as was necessary to attract the splinter of iron or steel from its position. Naturally the disadvantage of this procedure is the introduction of an instrument into the vitreous chamber, and hence the value of the so-called *giant magnets*, notable

among which is the Haab model. If, however, a perfectly accurate localization has been made, for example, by the Sweet method, there is usually very little difficulty in making a very small incision with a Graefe knife through the sclera at that point which nearest approaches to the position occupied by the particle of metal. To the lips of this wound the extension point of a magnet of sufficient power may be applied, which almost invariably attracts the body to its point. It is to be noted that the instrument is not introduced within the vitreous, but only against the lips of the wound, which afterward is closed in the usual manner and the treatment already recommended in connection with scleral wounds instituted. Instead of this procedure, the various giant magnets may be employed to draw the body from its position in the posterior portion of the eye, around the lens into the anterior chamber, from which it is readily removed by a small hand magnet through a suitably placed corneal incision. This is the method especially advocated by Haab, and which is fully described on page 788. Of the great value of this method there can be no doubt, especially if it is not possible to utilize the X-rays for diagnostic purposes, when, indeed, it is the only proper procedure, but if the foreign body can be accurately localized by the Roentgen rays, according to Sweet's method or any other satisfactory method, and the position of the body found to be such that a small incision may be made directly over it, or in its immediate neighborhood, through which it is drawn by a magnet (the Sweet model has proved most satisfactory), without the introduction of the instrument into the vitreous, the results are just as good as when the attraction of a giant magnet conducts the body from its place in the posterior part of the eye, around the lens into the anterior chamber. Direct extraction under these circumstances presents no greater danger than the other method and in many instances a danger not so great, and such accidents (and there are now many of them on record) of intra-ocular hemorrhage, sudden tearing of surrounding tissues, especially of the iris, and the like, are avoided. Modifications of the Haab magnet, less powerful but also less bulky, have been devised by Lippincott, Johnson,

Sweet, and others. Other giant magnets are those, for example, devised by Volkmann and Hirschberg.

If infection has already begun when the patient is seen, and yet the case not considered hopeless enough to demand immediate enucleation, various methods have been tried to check the purulent process. If, for example, the wound of entrance has been through the cornea, and the anterior chamber contains pus, this may be evacuated, and, as Haab recommends, small rods of sterilized iodoform, one or two, according to circumstances, may be introduced within this chamber. He has also, in like manner, introduced these rods directly into the vitreous when infection has begun in that region, and reports successes. Recently, however, this method of intra-ocular disinfection has been sharply criticised—Krause, for example, believing that iodoform, either in the form of powder or rods, is unable to influence favorably beginning infection, but that, on the contrary, of itself it may produce pathologic changes, and represents a method inferior to other well-known procedures for the relief of infected wounds—for example, that of Schirmer, who brings the patient under the influence of mercury by inunctions. The author has tried the iodoform method in a number of cases with indifferent success, and prefers the use of mercury, especially calomel, in repeated, properly guarded, doses. Van Millingen has suggested the trial of endocular cauterization under these circumstances—that is, the introduction into an infected scleral wound of a galvano-cautery point, if necessary, even into the vitreous, and the cauterization of all surrounding tissue.

Prognosis.—This is always grave, but with the methods just detailed many eyes have been saved, and some with useful vision. The important point is to operate as soon as possible after the accident—*i. e.*, before the foreign substance has become incarcerated in the tissues and covered with lymph. As Coppez and Gunsberg point out, the prognosis is more favorable with those bodies which are situated in the vitreous than with those entangled in the ciliary body or choroid. If judicious efforts have failed to extract a foreign body from the interior of the eye, or if infection has proceeded

beyond the reasonable hope of recovery, enucleation or evisceration usually is necessary.

When a particle of iron remains for some time in the eye, there is a deposit of iron pigment in its tissues which gives rise to a condition known as *siderosis bulbi*, characterized by a peculiar greenish discoloration of the iris and lens.

Congenital pigmentation of the sclera (*melanosis scleræ*) occurs both in spots and as a more diffuse discoloration. The spots are more common in the upper portion, and may be associated with pigment changes in the iris and choroid. Pigment spots in the sclera have been observed in certain diseases—*e. g.*, Addison's disease, and sometimes are exactly symmetric, situated near the margin of the cornea.

CHAPTER IX

DISEASES OF THE IRIS.

Congenital Anomalies.—*Heterophthalmos*, or the condition in which the color of one iris is different from that of the other, is a peculiarity in most instances without pathologic significance. It has been referred to on page 63.

Corectopia, a term applied to an eccentric position of the pupil, is not to be confounded with cases of true coloboma of the iris, presently to be described. The grade of corectopia may vary from a slight increase of the normal eccentric position of the pupil below and to the inner side, to those cases in which the whole pupil is displaced toward the border of the cornea. The latter variety is a very unusual phenomenon. This complete shifting of the normal position of the pupil has been ascribed either to an essential malformation or to the result of a fetal iritis. Both eyes may be affected symmetrically, and several members of the same family may present the defect.

Polycoria, or a multiplicity of pupils, is a rare anomaly. The abnormal pupil or pupils may be situated in the immediate neighborhood of the normal pupil, separated from one another by a narrow band of iris tissue, or the increased number of pupils may be the result of crossing strands of persisting pupillary membrane (Fig. 117). An opening which exists at the ciliary margin of the iris has been described, and is probably due to a *congenital iridodialysis*.

Persistent pupillary membrane results from an incomplete resolution of the membrane which covers the anterior surface of the lens during fetal life, and which usually disappears in the seventh month, although it may remain as late as the end of intra-uterine life, and even in the first month after birth.

Accurately speaking, it is more proper to regard the pupillary

membrane as a specialized portion of the *capsulopupillary* covering. The name of pupillary membrane alone is applicable to those cases in which threads attached to the small circle of the iris pass diametrically or cord-wise across the pupil, to be inserted elsewhere in the *corona* (Fig. 116). Usually the fibers proceed from the anterior surface of the iris across the pupil, either singly or in groups of three or more strands. Sometimes the fibers remain separated; sometimes they grow together in front of the anterior capsule or unite in the form of a variously colored plaque, adherent to the capsule of the lens (capsulopupillary membrane). Persistent pupillary membrane is more common in one than in both eyes; of 68 cases observed by Stephenson, 13 were bilateral and 55 unilateral.

Capsulopupillary tags are not infrequently mistaken for the

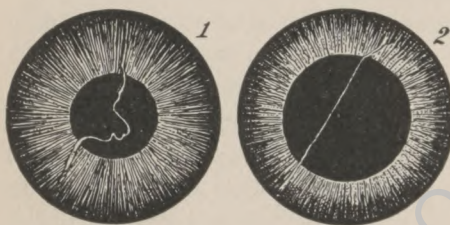

FIG. 116.—Persisting pupillary membrane: (1) Pupil contracted; (2) pupil dilated (Wickerkiewicz).



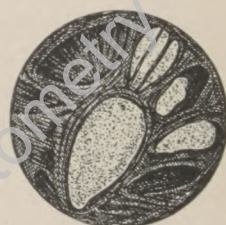

FIG. 117.—Polycoria.

synechiæ due to iritis; indeed, the association of the two has been observed. No difficulty, however, should arise, because the normal action of the pupil is not impeded by the presence of these vestigial anomalies. The appearance is not often detected until some other disorder calls for an ophthalmoscopic examination, because vision is not seriously or at all impaired. Oblique illumination will readily demonstrate the remains of pupillary membrane, and, indeed, is the best method with which to study this phenomenon.

Coloboma of the iris is a fissure of this membrane which in a general way resembles an artificial pupil made by iridectomy. The anomaly is more frequent in both eyes than in a single eye. When the defect is unilateral, the anomaly is usually found on the left side. The situation of the fissure is usually

downward or downward and inward. Exceptions to this rule have been observed; indeed, numerous atypical forms have been recorded, the defect being placed outward, inward, upward, down-and-out, up-and-in, and up-and-out.

The coloboma may extend across the whole iris (*complete coloboma*), or stop at a certain distance from the ciliary margin (*incomplete coloboma*). In addition, the so-called *pseudocoloboma* is described, which may be looked upon as a form of heterochromia of the iris, or indicates the last remains of the ocular fissure which is tending toward closure, and which appears as a small stripe, somewhat granular, and differentiated from the rest of the iris by its brighter color. In "bridge coloboma" the borders of the cleft are united by a narrow pigmented or colorless band of fibers.

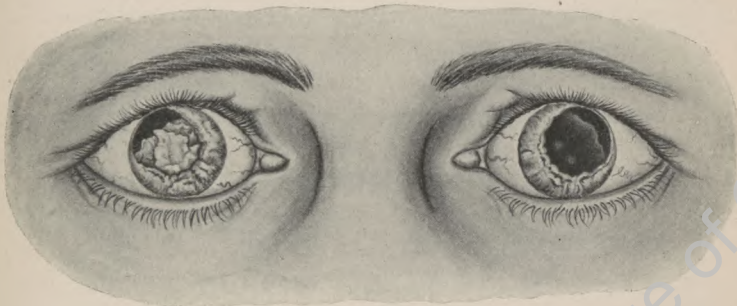

FIG. 118.—Bilateral coloboma of iris, upward and outward.

Coloboma of the iris is frequently associated with similar defects in the choroid, and also with microphthalmos, congenital cataract, fissure of the eyelids, lips, and palate. It has been attributed to an arrest of development, the result of incomplete closure of the *choroidal fissure*; but Lang and Treacher Collins do not accept this explanation. They believe the defect is caused by a partial abnormal adhesion or late separation of the lens and cornea, the iris failing to develop in that portion of the area which is involved. If the abnormal adhesion or late separation is complete, then the following condition, *irideremia*, results. Much evidence has been brought to show hereditary tendency in this defect.

Irideremia, or congenital absence of the iris, occurs both in a *partial* and a *complete* form.

Total congenital irideremia is almost invariably bilateral. It is frequently associated with other anomalies of the globe—partial or complete cataract, dislocation of the lens, nystagmus, strabismus, departures from the normal curvature of the cornea, or annular opacities in its periphery and atrophy of the optic nerve. In a majority of instances there is a marked hereditary tendency.

Congenital ectropion of the uvea consists in a round mass of dark color projecting from the margin of the pupil, bending around to the anterior border of the iris. A similar formation is proper to the eye of the horse and is frequently seen in the cow. This appearance has sometimes been described as a *papilloma of the iris*; it is not, however, a neoplasm, but a congenital ectropion of the uvea.

Cysts, nevi, and atrophies of the iris occur as congenital defects.

Functional Motor Disorders of the Iris.—Under this heading may be mentioned *mydriasis*, or dilatation of the pupil; *myosis*, or contraction of the pupil; *happus*, or alternate contraction and dilatation of the pupil (see also page 76). *Iridodonesis*, or tremulous iris, or an oscillation of the iris depending upon want of support, as, for instance, in dislocation of the lens, although not a functional motor disturbance of the iris, is conveniently mentioned in this connection.

Hyperemia of the iris is associated with several acute affections of the eye, for example, acute trachoma, purulent conjunctivitis, keratitis, scleritis, inflammations of the uveal tract, and traumas, and is a precursor of inflammation. Hence it is a symptom and not a disease of the iris.

Hyperemia of the iris is recognized by change in color, a blue iris becoming greenish; a brown iris, reddish-brown; by contraction of the pupil, which dilates sluggishly or not at all, to the changes of shade and light, and is slowly affected by a mydriatic, the effects of which are much less permanent than in the healthy iris; and by slight pericorneal injection.

The *treatment* consists in the management of the disease

which has caused the hyperemia, and especially in the instillation of atropin.

Iritis.—Under the general term *iritis* are included various types of inflammation of the iris.

Causes.—Iritis may depend upon constitutional disorders, infections, toxins, and traumatism, or upon disease in other portions of the eye—that is, iritis is either *primary* or *secondary*. To those cases of iritis which apparently originate independently of injury, ocular or constitutional disorder, the name *idiopathic* was formerly applied, a term which should be eliminated, although, unfortunately, we are unable always to decide what exactly is the causative factor in each case of iritis. Iritis is also divided, according to its supposed etiology, into *syphilitic*, *rheumatic*, *gouty*, *gonorrheal*, *diabetic*, *tubercular*, *scrofulous*, *cachectic*, *traumatic*, and *sympathetic* iritis.

Symptoms.—1. *Change in the color* of the iris, in addition to loss of its natural luster and obscuration of the characteristic striated appearance.

2. *Pericorneal injection*, due to congestion of the non-perforating branches of the ciliary vessels (System II.), producing the fine pink zone surrounding the cornea known as “ciliary congestion,” or the “circumcorneal zone.” In severe cases there may be distention of the posterior conjunctival vessels, and slight chemosis of the conjunctiva (see also page 58).

3. *Myosis*, or contraction of the pupil, due partly to hyperemia and spasm of the sphincter, and partly to irritation of the peripheral nerve filaments. The reaction of the pupil to the influence of light and mydriatics is diminished or lost. In a certain number of cases, according to Herbert, there is slight dilatation of the pupil as compared with the unaffected eye.

4. *The formation of posterior synechiæ*, or inflammatory attachments between the iris and the capsule of the lens. They are demonstrable by the instillation of a mydriatic, which will produce an irregular dilatation of the pupil, certain portions of the pupillary margin of the iris being held back by somewhat tongue-shaped projections attached to the lens-capsule, and may be readily studied by oblique illumination.

The attachments may vary in size, firmness, and number; being either narrow and thread-like, broad and dense, single or multiple, or even extending all around and pinning down

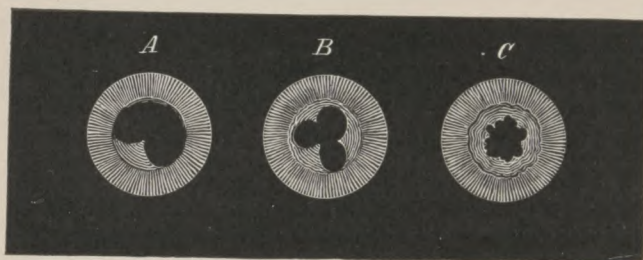

FIG. 119.—Various forms of posterior synechiæ: *A*, Single attachment; *B*, multiple attachment forming the so-called "ace-of-clubs" pupil; *C*, irregular annular attachments (Sichel).

the margin of the iris in an annular manner. In association with the synechiæ there may be an exudate of false membrane covering the whole pupillary space.

5. *Irregularities in the surface of the iris*, due to local swellings, accumulations of exudate, or the formation of nodules.

6. *Haziness of the cornea* or deposits upon its posterior surface. According to Friedenwald, the cornea is affected in every case of iritis, either with deposits on Descemet's membrane or infiltrations in the substantia propria. The former are constant, the latter occasional.

7. *Change in the character of the aqueous humor*—(1) Slight or considerable turbidity; (2) pus; (3) blood; and (4) occasionally exudate.

In addition to the symptoms just detailed there are *subjective* signs more or less peculiar to iritis.

1. *Pain*.—This is situated first in the eyeball, and is known as "ciliary pain," and second in the brow and temple, sometimes quite sharply defined in the distribution of the supra-orbital nerve, very severe, throbbing and stabbing in character, and with marked increase in severity during the night. Occasionally the nasal and infra-orbital regions are the painful areas.

2. *Disturbance of Vision*.—This is in direct proportion

to the amount of cloudiness which has occurred in the media. Very great impairment of visual acuity denotes extension of the disease to the ciliary body or deeper structures.

During iritis, *transient myopia and astigmatism* are commonly present. Especially in the plastic types of the disease, even after full pupillary dilatation, an increase in the refractive power is demonstrable. Although there are changes in the corneal curvature, according to Oliver the bulk of the ametropic change in such cases is due to perversion of the lens action from *spastic accommodation* (Koller) as the result of ciliary irritation.

3. *Tenderness of the Globe*.—This occurs even in uncomplicated iritis, especially of rheumatic origin, but if severe, suggests inflammation of the ciliary body.

4. *Photophobia and Lacrimation*.—These symptoms vary considerably in degree, being almost or quite absent in some varieties, and severe in those of acute and violent onset.

5. *Malaise*, fever, nausea, and marked depression occasionally are experienced by the patient, the last often being the result of prolonged pain and insomnia.

Diagnosis.—The salient symptoms of iritis just detailed are sufficient for the purpose of diagnosis; nevertheless, it is not uncommon to find a case of iritis mistaken for some other external inflammation, and valuable time is lost by the useless application of astringent remedies. Most commonly, cases of simple iritis have been mistaken for one or the other types of conjunctivitis, and the table on the following page may be found useful.

Many variations in the types of iritis make it impossible to formulate unvarying rules for the establishment of a differential diagnosis, but attention to the tables may prevent mistakes.

A diffuse scleritis somewhat resembles in its color the zone of pericorneal injection more or less characteristic of iritis, which, indeed, may be a complicating symptom of this disease. Acute glaucoma bears some resemblance to acute iritis (for the distinguishing points see page 482).

IRITIS.	SIMPLE CONJUNCTIVITIS.	PHLYCTENULAR CONJUNCTIVITIS.
1. Severe brow pain, worse at night.	Feeling of foreign body in the eye.	Acute general irritation.
2. Dim vision.	Vision usually unimpaired, unless secretion is very abundant.	Vision impaired by corneal involvement.
3. Fine pericorneal injection.	Coarse conjunctival injection.	Diffuse injection, with special lines of vessels running to phlyctenules.
4. Absence of secretion; some abnormal lacrimation.	Mucopurulent discharge; flakes of lymph.	Free lacrimation.
5. Sluggish or immobile pupil.	Pupil unaffected.	Pupil unaffected.
6. Iris discolored.	Iris unchanged in color.	Iris unchanged in color.
7. Abnormal reaction to mydriatic.	Normal reaction to mydriatic.	Normal reaction to mydriatic.
8. Severe photophobia exceptional.	Severe photophobia absent in simple cases.	Severe photophobia and blepharospasm.
9. Conjunctiva usually translucent; occasionally chemotic.	Conjunctiva opaque, velvety, and at times chemotic.	Conjunctiva translucent, bathed in tears.
10. Slight tenderness on pressure.	Tenderness not marked.	Tenderness not marked.
11. Posterior synechiæ.	No synechiæ.	No synechiæ.

Course, Complications, and Prognosis.—An iritis may pursue an acute course, reaching its termination in four to eight weeks, or be chronic from its onset and last, in a slow and insidious inflammation, for long periods of time. The termination of an iritis may be entirely favorable. The inflammatory adhesions disappear, and the iris regains complete mobility, only a few traces of iris pigment being seen on the capsule of the lens. On the other hand, more or less complete attachment causing distortion and inequality of the pupil (consult Fig. 119) may remain; or deposits of exudate may directly occlude the pupil and lie upon the capsule of the lens; or the tissue of the iris may show areas of atrophy.

The binding down of the iris throughout the whole extent of its pupillary edge, although the pupil itself remains clear, is denominated *exclusion* or *seclusion of the pupil*; if the pupil is filled in with opaque inflammatory deposit, the term *occlusion*

of the pupil is applied. With extensive or annular synechiæ the angle of the anterior chamber becomes obliterated, the iris is bulged forward except around its pupillary margin, which is bound down, so that a crater-like depression is evident, and the appearance denominated "*iris bombé*" is developed. This leads to increased tension, secondary glaucoma, and even detachment of the retina, unless the communication between the anterior and posterior chambers of the eye is restored by operative measures (Figs. 120 and 121).

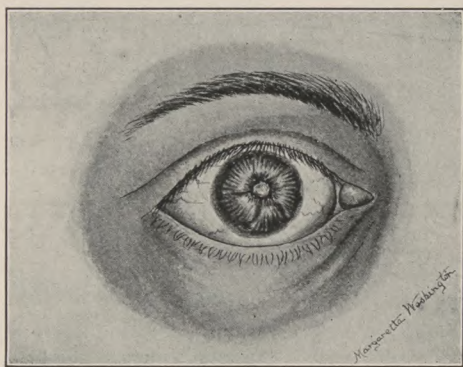

FIG. 120.—Exclusion and occlusion of pupil with exudate behind iris, following gummatous iritis; compare with Fig. 121 (from a patient in the Philadelphia Hospital).

The following tissues of the eyes may become involved during the course of an iritis: The cornea (*keratitis punctata*); the ciliary body (*iridocyclitis*); the choroid (*iridochoroiditis*); the vitreous (*hyalitis*); and the optic nerve and retina (*hyperemia* or *neuroretinitis*). With these facts in mind, and with the tendency of certain types of the disease to relapse, a prognosis must be guarded, but in uncomplicated iritis, seen early and properly treated, a perfect result may be obtained in the large majority of cases.

Pathology.—Systematic writers at one time were accustomed to divide iritis into three varieties: *plastic*, *parenchymatous*, and *serous* iritis. A more accurate classification from the pathologic standpoint is *acute*, *chronic*, *purulent*, and *nodular* iritis. In general terms, in iritis, it may be said that the iris is

thickened and infiltrated with round cells, which are collected either along the line of the vessels or in circumscribed nodules. The vessel-walls are thickened, and small hemorrhages occur

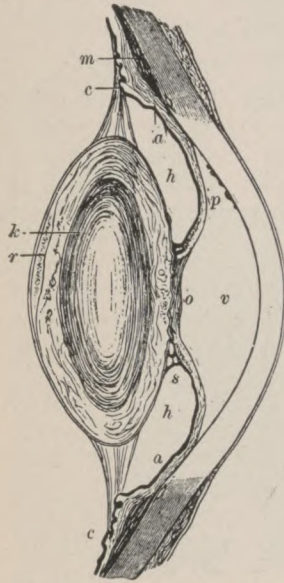

FIG. 121.—Exclusion and occlusion of the pupil. The iris is adherent by its entire pupillary margin to the lens. The posterior chamber (*h*) is thus made deeper, the anterior chamber (*v*) shallower, especially where the root of the iris (*a*) is pressed against the cornea. The retinal pigment is beginning to separate at *s*. The pupil is closed by an exudate membrane, *o*. In the lower part of the anterior chamber there is matter (*p*) precipitated upon the posterior surface of the cornea. The cortex of the lens has become cataractous (*r*); the nucleus (*k*) is unaltered (Fuchs).

in the tissue. The exudate in the anterior chamber consists of round cells, mixed with fibrin and pigment granules. In light cases the inflammatory products are completely absorbed, but when more abundant they organize, forming a layer of connective tissue which covers the iris and binds it to the lens, occluding the pupil in the manner already described. The exudate in the iris likewise organizes, and the atrophic iris shows obliterated and thickened vessels, clumping of pigment granules, and an entire absence of iris-stroma. *Purulent* iritis due to infection with micro-organisms is followed by panophthalmitis. In *nodular* iritis the nodes are formed of aggregations of lymphocytes. It is often difficult to distinguish between the varieties of iritis from the histologic standpoint, as they merge one into the other. If the exudate is poor in cells and fibrin, and the iris tissue shows cellular infiltration, there is serous iritis (not to be confounded with the cyclitis clinically called serous iritis); if the exudate is rich in fibrin but poor in cells, and the iritis tissue markedly infiltrated, there is *fibrinous iritis*; if with an exudate rich in cells and

fibrin there is extensive infiltration of the iris tissue, with mononuclear and multinuclear leukocytes, there is *purulent iritis* (Ginsberg).

Treatment.—This depends upon several indications: (1) The suppression of pain by warm fomentations or dry heat, local blood-letting, and the internal administration of analgesics. (2) The maintenance of mydriasis by atropin or other mydriatics. (3) The recognition of the cause and the exhibition of suitable internal medication, as well as the administration of remedies having the general physiologic action of alteratives, even if the exact cause cannot be ascertained. (4) The use of surgical interference according to the indications. The description of the treatment in detail is reserved for the subsequent sections devoted to the particular consideration of the various types of iritis which follow.

Primary Iritis.—In the acute form of the disease the salient symptoms of iritis are present: discoloration of the iris, pericorneal injection, and posterior synechiæ. Not only may the ordinary attachments form between the iris and the capsule of the lens, but a plastic exudate may cover the pupil-space with a false membrane, and the adhesions between the iris and the lens-capsule may be unusually firm and unyielding. To this form of iritis the descriptive term *plastic* is sometimes applied. In some cases a gelatine-like mass is deposited in the anterior chamber, and when this material consolidates, its appearance has been compared to that of a dislocated lens in the same position (*fibrinous* or *spongy iritis*). In various forms iritis is seen in syphilis in—

1. *Syphilis—Syphilitic Iritis.*—The percentage of cases of syphilis which acquire iritis during the course of the disease varies from 0.42 to 5.37, according to the different authorities, but among cases of iritis, syphilis has been found to be the cause in from 30 to 60 per cent. (Alexander). In other words, syphilis is one of the most, if not the most, common cause of iritis. It may appear between the second and the ninth month after the initial lesion, but may be delayed until the eighteenth month. Occasionally it arises at a very late period in syphilis—that is to say, during the period of so-called tertiary manifestations, either as a primary iritis, or else as a relapse.

The clinical manifestations of syphilitic iritis vary. They may be those of ordinary acute iritis, unaccompanied by

characteristic signs which of themselves justify the diagnosis of syphilis, and syphilis as the etiologic factor can be established only by the history of the case, and particularly by the therapeutic test. There is, however, a form of syphilitic iritis which yields characteristic, if not pathognomonic, signs of its origin. In the inflamed iris there appear one or more yellowish, reddish-yellow, or reddish-brown nodules, varying in size from a hemp seed to a small pea, situated at the pupillary or ciliary border, or occasionally between the two in the iris tissue. They vary in number from one to four, the intervening tissue being comparatively unaffected, and belong, in spite of their resemblance to gummas, with which at one time they were confused, to a comparatively early period of syphilis—that is, to the period indicated in the previous



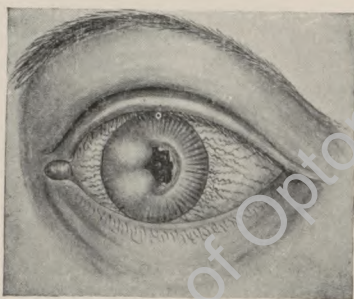

FIG. 122.—Condylomatous iritis (from a patient in the Philadelphia Hospital).

paragraph. Under the influence of treatment, they are gradually absorbed without leaving very marked scars, although a certain amount of atrophy of the iris tissue on close examination will be found marking their former situation. This form of iritis is sometimes called *true syphilitic iritis*, or *syphilitic parenchymatous iritis*. It is also known under the terms *iritis papulosa*, or *condylomatosa*. These names have originated because the small nodules in the iris have been compared to papular syphilids and condylomata, inasmuch as they belong in the same stage of syphilis with these manifestations. They clearly differentiate themselves from gumma, not only by the date of their appearance, but because they do not caseate or break down and suppurate. Even when these dis-

tinct nodules are not present in syphilitic iritis, careful examination of the iris will frequently show localized discolored swellings in the iris tissue, and usually broad and thick synechiæ, and, as Fuchs has shown, microscopic investigation indicates that these nodules are always present, but are sometimes so small that they have not sufficiently elevated the iris tissue to demonstrate their presence to ordinary clinical methods of examination.

Gummatous iritis, or, more properly, *gumma of the iris*, occurs, appearing, according to Alexander, almost constantly at the ciliary border. The lesion is solitary, of the size of a pea or small nut, and grows toward the ciliary body, disappearing through fatty degeneration, leaving behind a permanent scar, or atrophy of the iris. Such a manifestation, strictly localized in the iris, is extremely rare. It appears, if at all, in the so-called tertiary period of syphilis, or that period in which gummas in other organs are found.

In syphilitic iritis both eyes are attacked, one a little later than its fellow; occasionally the onset is simultaneous. The course usually is acute, and after thorough cure relapses are not common. Sometimes the disease assumes a subacute type, or may be so prolonged in its course and complications as to justify the term *chronic iritis*.

Acute iritis of the so-called plastic type is rare in newborn infants of syphilitic heritage, but has been described in children with *inherited syphilis*, from the second to the fifteenth month. Acute iritis in children in the first months of life, and also in later childhood years, usually is the result of hereditary syphilis. A late manifestation appears in the form of an iridocyclitis of the so-called serous type, the involvement of the entire uveal tract being evident by the manifestations of the signs of uveitis, which are elsewhere described.

Treatment.—The most important local drug in this as in other forms of iritis is atropin (gr. iv-f3j), several drops to be instilled in the conjunctival cul-de-sac every three or four hours. Mydriasis should be maintained until all ciliary irritation has subsided and during the period of changes in the refractive power of the eye (see page 385).

Pain is relieved and at the same time congestion is diminished, thus rendering the mydriatic action of the atropin more certain, by leeching the temple—one to three Swedish leeches being applied near the line of the hair, or blood is drawn by an artificial leech. In the absence of a regular Heurteloup this may be accomplished by making an incision in the temple with a scalpel and using a small cupping-glass, to which a piston is attached for exhausting the air. Should atropin not be tolerated, hyoscyamin, scopolamin, or duboisin may be substituted.

The constant use of atropin leads to disagreeable dryness of the throat. This may be obviated in part by compressing the tear-duct after each application. It may be relieved by giving the patient a gargle made of equal parts of iced water and a strong decoction of coffee. Pilocarpin and pellitory lozenges are said to be useful.

Pain is further relieved by the application of moist or dry heat; the latter is best made by means of cotton batting which is held before a fire and then laid upon the affected eye, to be replaced by a freshly heated mass as soon as cooling occurs, or with a Japanese stove or hot box. Moist hot applications are more efficient if a pad of surgical gauze is steeped in the following solution: Acetate of lead, ʒj; powdered opium, ʒss; boiling water, Oj (Randolph). Dionin in 5 to 10 per cent. solution is valuable on account of its lymphagogue and analgesic action. It may be combined with atropin or used separately.

The best constitutional treatment is some form of mercury, either the protiodid, blue mass, or calomel, given, as in syphilis generally, just short of the point of salivation, and continued for many weeks even after all acute symptoms have subsided. When it is important to obtain rapid mercurial action, inunctions are advantageously employed. Hypodermic or rather intramuscular injections of mercury, particularly mercuric chlorid, are strongly advocated by some surgeons. During the time that mercury is being pushed to the point of tolerance, the gums must be carefully watched for signs of sponginess, and the patient should frequently use a chlorate of potassium mouth-wash.

After the course of mercury, iodid of potassium is indicated, for its own effect and for eliminating the mercury; later this may be combined with the bichlorid of mercury.

In old syphilitics, with much cachexia, in whom a plastic iritis improperly treated in the early period has relapsed, it is not always wise or possible to induce active mercurialization. For them bichlorid combined with the tincture of iron is a suitable remedy. Subconjunctival injections of bichlorid of mercury (2 to 4 drops of a 1:2000 solution) are efficient, but painful. Aconin added to the injection relieves the pain. In place of the bichlorid solution one of cyanid of mercury (1:5000) is now advised by Darier. Equally good results are obtained with 5- to 15-minim injections of physiologic salt solution, and, if there is not too much circulatory stasis, represent a most efficient therapeutic measure. The injections may be given every second or third day, and should be followed by light massage of the eyeball.

2. *Rheumatism—Rheumatic Iritis.*—This disease occasions iritis of a plastic form, or rather, rheumatism is a predisposing cause of many cases of iritis, in the opinion of some authors (Berry) the rheumatic form being the most common of all the types. The association of iritis with acute rheumatism (acute rheumatic fever), however, must be exceedingly uncommon, although its association with joint affections is not unusual. Paine and Poyton have isolated a diplococcus which they regard as the specific cause of rheumatic fever, and with which experimentally they were able to produce an iridocyclitis which was regarded as a true rheumatic iridocyclitis.

This form of iritis occurs between the ages of twenty and fifty, either with or without coincident rheumatic affections, and varies considerably in the aggressiveness of its symptoms. Not uncommonly these are severe, with much pericorneal injection, acute pain, greater usually than in syphilitic cases, and tenderness of the globe. Most frequently one eye is affected; the inflammation rarely is simultaneously symmetric. The second iris becomes inflamed after a longer or shorter interval.

Relapses are frequent, in this particular differing from syph-

ilitic plastic iritis, and a patient once having had an attack of rheumatic iritis is liable at intervals of months or even years again to be attacked. If treatment is begun early, even in recurring attacks, perfect cure may be expected, as extensive exudation of lymph is uncommon.

The frequent relapses of rheumatic cases have given rise to the term *recurrent iritis*, applicable to some varieties.

A form of plastic iritis exists, aptly called "*quiet iritis*" (Hutchinson), in which there is no pain nor ciliary congestion, the only symptom being the progressive dimness of vision which leads to its discovery, and which is caused by rheumatism or inherited arthritic tendency in a majority of cases, but which may also depend upon syphilis. A form of quiet iritis in which the lesions are said to be confined to the posterior layer of the iris has been described by Grandclément under the name "*Uvéite irienne*."

Treatment.—The use of atropin in the manner already described is of paramount importance. Leeches and moist and dry heat will help to relieve the pain, and, at the proper stage, subconjunctival injections of salt solution. Salicylates in subconjunctival injections have also been suggested. Frequently these measures will not be sufficient, and morphin or codein may be administered. Much comfort often results from the administration at night of $\frac{1}{100}$ of a grain of hyoscin. Rubbing the brow with an ointment of mercury and belladonna is of some service. Dionin acts well in relieving the pain of many of these cases.

Antirheumatic remedies are of great importance, and much reliance may be placed upon salicylic acid, salicylate of sodium, oil of gaultheria, and the alkalis, the last, in the form of the *mistura potassii citratis*, being advantageously combined with tincture of aconite if restlessness and fever are associated symptoms. Of these remedies salicylate of sodium is the best; indeed, it relieves the pain of any form of iritis. It should be exhibited in full doses, 60 to 80 grains during the first twenty-four hours, and then the amount gradually lessened.

The tendency of rheumatic iritis to recur requires preventive treatment in the form of regulated diet, the use of mineral

waters, and proper attention to change of clothing according to the vicissitudes of the climate.

In rheumatic iritis which has assumed a chronic type, or if there has been exudation of lymph or involvement of the ciliary body, mercury may be exhibited to obtain its alterative effect; for the same reason iodid of potassium is required. After the inflammatory signs of iritis have thoroughly subsided and the eye is quiet, the refractive error should be thoroughly corrected and the glasses worn constantly, because there is no doubt that this plan of treatment distinctly checks the tendency to relapse.

3. *Gout—Gouty Iritis.*—This resembles rheumatic iritis in its tendency to relapse and to attack one eye at a time. An iritis may reveal a gouty diathesis previously latent and unsuspected, and may appear as the first symptom of this affection, to be followed by an outbreak of gout elsewhere in the body.

A form of iritis, insidious in character and destructive in tendency, almost invariably associated with disease of the vitreous, occasionally occurs in children of gouty parents. These children, according to Mr. Hutchinson, have a peculiar squareness of build, heavy features, florid complexions, and feebleness of circulation in the extremities.

Treatment.—The usual measures to relieve pain and maintain mydriasis are indicated, together with appropriate anti-gout diet, citrate of lithium, salicylate of lithium, colchicum, iodid of potassium, and hypodermics of pilocarpin. Change of climate may be necessary. In the chronic cases tonics are suitable remedies.

4. *Gonorrhea—Gonorrheal Iritis.*—This is a form of iritis, chiefly plastic in character, which usually does not coincide with nor immediately follow the gonorrheal attack; an arthritis of the knee, or sometimes of the ankle, intervenes. Sometimes it occurs with the gonorrhea, and Brailey has seen it assume a gelatinous type. In the author's experience gonorrheal iritis is more common than has usually been supposed. It has been explained by the influence of the gonococci on the iris, although their presence in the iris tissue or the anterior chamber has not been demonstrated. Like the rheumatic types,

it is attended with severe pain, in addition to the usual symptoms of iritis. It may relapse with each new attack of gonorrhoea.

Treatment.—The local use of atropin, etc., is indicated. If the urethra is inflamed, this must receive attention. Iodid of potassium may be tried, and mercury, if there is much exudate. Relief will follow profuse sweats by means of pilocarpin given hypodermically or with the aid of an ordinary hot chamber or cabinet; indeed, these remedies are of great value in other varieties of stubborn iritis. Subconjunctival injections of salt and cyanid of mercury are useful, and dionin in the usual manner may be employed.

5. *Diabetes—Diabetes Iritis.*—The subjects of diabetes may develop a plastic iritis, not only after an operation involving mutilation of the iris, but independently of any exciting cause. The disease is intractable and sometimes is complicated with hemorrhage into the anterior chamber. On account of the occasional association of diabetes and iritis, an examination of the urine is advisable in all cases of stubborn iritis.

Treatment.—This requires the usual local remedies for iritis and the treatment suited to diabetes.

Scrofulous iritis occurs usually in children and young persons of scrofulous habit. In some respects it resembles inherited syphilitic iritis. Nodules of lardaceous appearance may also form. *Tubercular iritis* is described on page 400.

Infectious disease iritis is seen in association with recurrent fever, pneumonia, cerebrospinal meningitis, influenza, typhus and typhoid fever, and a *purulent iritis*, as the result of embolism, occurs in the course of septicemia after puerperal fever, and in pyemia.

In malaria a *periodic iritis* with hypopyon has been described, and somewhat analogous to this is another periodic iritis, or iridocyclitis, which has been seen before each menstrual period (*iritis catamenalis*), perhaps due to abnormalities in the uterine discharge. Iritis due to *dental irritation* has been described by B. L. Millikin, and to nasal suppuration by Ziem.

The management of such cases depends upon general principles, the free use of quinin and stimulants being appropriate in purulent iritis.

Idiopathic iritis is a term applied to that form of the disease in which no local injury or constitutional disease can be accredited with its origin. One variety occurs in elderly persons, and also in adults, chiefly men, and another has been described in children in a slight plastic form, especially in girls nearing puberty.

Idiopathic iritis has been ascribed to cold, but often no cause can be given; it usually is unilateral.

Traumatic iritis occurs as the result of an injury, either accidentally inflicted or made in the course of an operation—*e. g.*, cataract extraction.¹ In this category are placed, also, those cases of iritis which follow dissection of the lens and which depend upon swelling of the cortical material or upon infection conveyed through the wound. Parenchymatous iritis will follow injections of *staphylococcus aureus* into the anterior chambers of rabbits.

Treatment.—The usual local measures are advisable, and if the inflammation is seen in the first stage of its development, iced compresses are suitable, for the same reason that they are applicable in wounds of the eyeball generally. These must not be used late in the disorder, nor in any other form of iritis.

Sympathetic iritis (see page 420).

Secondary iritis, or that form which appears with other diseases of the eye by the spread of the inflammation, is most commonly seen in association with diseases of the cornea which present themselves in the form of sloughing or perforating ulcers, and has been described in this connection. Scleritis of the deep variety is often associated with iritis.

More rarely the primary disease begins deep in the eye—*e. g.*, by detachment of the retina. The pressure of intra-ocular tumors or vitreous exudates may occasion a secondary iritis.

Serous Iritis.—At one time it was the custom to describe a form of iritis characterized by a serous, or more commonly a sero-plastic, exudate, deepening of the anterior chamber, slight

¹ Spongy iritis (page 389) is occasionally seen after cataract extraction (Knapp). Strong solutions of eserine may produce plastic iritis (*eserine iritis*).

dilatation of the pupil, haziness of the cornea and aqueous humor, and a precipitate of opaque dots upon the posterior surface of the cornea, generally arranged in a triangular manner, with the apex pointing upward, with the term *serous iritis*, or *serous iritis and keratitis punctata* (see page 408). Both of these terms are inappropriate, the one indicating purely a symptom of a disease, and the other an unproven pathologic condition. For a full consideration of this matter, see page 408.

Chronic Iritis.—Any type of iritis may assume an acute, subacute, or chronic course; if the last, no additional symptoms occur, but those ordinarily present are modified by the chronicity of the stages.

In addition to the chronic type of an ordinary iritis there remains to be described one which has received the name *plastic iridochoroiditis*, because of co-existing disease of the choroid and vitreous, leading to the formation of a secondary cataract. This disease occurs in adults, usually without assignable cause, is symmetric, and proceeds steadily in a tendency destructive to the nutrition of the eye (see also page 412).

The *treatment* of the latter condition is unsatisfactory, alteratives, tonics, and operative measures often meeting with indifferent success.

Operative Treatment in Iritis.—Paracentesis of the cornea, may be needed to reduce continued elevation of tension in some forms of iritis. Should inflammation of the iris and hypopyon exist, the treatment already described (page 326) is required.

An iridectomy may be needed in recurrent iritis, or in an iritis which refuses to heal completely, some ciliary injection and irritability remaining. Those cases which present the least change in the iris, in which the aqueous humor is clear and the tension is not subnormal, are most likely to yield a good result. Iridectomy in recurrent iritis of rheumatic type does not insure the patient against future attacks, and represents a method of treatment which usually is most unsatisfactory. The value of thorough correction of refractive errors

as a means of preventing relapses has been referred to; the glasses should be changed in accordance with the changing condition of the refraction of the eye.

In chronic iritis circular posterior synechiæ and bulging of the iris are the most important indications for the operation. Determined rise of tension and threatening glaucoma, under any circumstances, furnish reasons for its performance. According to Nettleship, keratitis punctata, chronic thickening of the iris with very extensive attachments, the existence of myopia, a tendency to spontaneous bleeding, and hypopyon render the operation less desirable; if the tension is below the normal, the operation may be followed by bleeding and shrinking of the eyeball.

An iridectomy is performed to secure one or all of three ends: (1) Prevention of recurring attacks; (2) reestablishment of the communication between the anterior and posterior chambers of the eye, and thereby improvement in nutrition and aversion of threatened glaucoma; (3) improvement in vision by the substitution of an artificial pupil for one that has been occluded or excluded.

The point for the operation must be determined in large measure by the condition of the iris, that portion being selected for excision which is least changed and least bound down by adhesions.

Before operating great care should be exercised to note the tension, the state of the iris, and, if possible, of the deeper structures, and to obtain a map of the field of vision. If these examinations indicate much deep disease, strong reasons are present for declining to operate.

Posterior synechiæ remaining after the acute symptoms of iritis have subsided have been regarded as a cause of relapse or recurrence, and, although this has not been proved, several operations have been devised for severing such attachments, to which the general term *corelysis* has been applied.

Tumors of the Iris.—Cysts.—Cysts having transparent, delicate walls lined with pavement epithelium (*serous cysts*; *retention cysts*) may be congenital or may develop in the iris as the result of an injury. They are due to closure of the mouth.

of an iris crypt and its distention with the retained fluid. Cysts formed by a separation of the two layers of the pigmented retinal epithelium at the back of the iris (*cysts of the retinal epithelium*) are due, according to Treacher Collins, to interference with the lymph-current of the iris. A *parasitic cyst*—that is, one due to *cysticercus* in the iris—has been reported. Implantation of a cilium, or of superficial epithelium, in the anterior chamber may be the starting-point of an *epithelial, pearl-like tumor* (*pearl-cysts* or *cholesteatoma*), essentially cystic, with a lining of laminated epithelium and semisolid contents of degenerated epithelial cells and fat-globules (F. R. Cross and E. T. Collins). Traumatic cysts, which owe their origin to the intrusion through a wound of corneconjunctival epithelium, which proliferates, are divided by J. Meller into *iris-cysts proper*, which are situated entirely within the iris tissue, *iris-chamber cysts*, which are situated partly in the iris and partly in the anterior chamber, and *wall-chamber cysts*, which are so situated that the iris forms only part of their boundary wall.

A cyst may be minute, or grow and fill the anterior chamber; both eyes may be affected, and some instances of multiple iris-cysts are on record. A cyst may cause iridochoroiditis and sympathetic ophthalmitis by pressure. An attempt should be made to remove it through an incision, the growth and surrounding iris being seized, drawn out, and excised.

Tubercle of the Iris (*Tubercular Iritis*).—In a certain number of cases, usually between the ages of five and twenty-five (Pechin), small, grayish-red nodules develop at the margin of the pupil, bearing great similarity in their external appearance to miliary growths (*miliary tubercle of the iris*). Two terminations have been observed: the growths may grow slowly and finally be absorbed and disappear, posterior synechiæ remaining at their points of origin (*attenuated tubercle of iris*, Leber); or successive developments of new nodules may lead to a plastic inflammation of the iris and ciliary body, involvement of the cornea, perforation at the corneoscleral junction, and shrinking of the eyeball. Under these circumstances tubercle of the iris appears in the form of an iritis.

Tubercle of the iris also occurs in a *confluent* or *conglomerate* form, a yellowish nodule growing from the periphery of the iris, covered, it may be, with smaller bodies. The tendency of this growth is to increase, to perforate the eye, and to cause a general dissemination of tubercle.

The average age of persons affected with primary tuberculosis of the iris is twelve years; one or both eyes may be affected, more commonly the former. Although the patients may present no other signs of tuberculosis, this, and in a fatal form, may become a sequence. Sometimes the affection of the iris is secondary to the general disease. Bacilli and giant-cells may be found in these growths, proving their true nature, or the diagnosis must rest upon the results of inoculation of a rabbit's or guinea-pig's anterior chamber.

Treatment.—Removal of a tubercle of the iris is almost always unsuccessful, except in some varieties of attenuated tuberculosis. Hence, if the disease is attacked from the operative standpoint, enucleation has been recommended. It would seem, however, that von Hippel's results with injections of *tuberculin T. R.* demand the thorough trial of this remedy before radical surgical procedures are adopted. He begins with the doses of $\frac{1}{500}$ mg., and gradually increases to $\frac{1}{50}$ mg., and even as high as $\frac{1}{5}$ mg. The introduction of iodoform into the anterior chamber has been tried.

Sarcoma of the iris is rare as a primary growth. It has been well studied in this country by Veasey, and more recently by C. A. Wood and Brown Pusey. Iris sarcoma is more common in the latter half of life—that is, after thirty years—than at an earlier period, although a few cases have been reported in the first decade of life. Females are more often affected than males; the lower half of the iris is the primary seat of the growth in a large percentage of the cases. A few instances of bilateral iris sarcomas are on record. The first stage of the tumor's growth is slow, and may last for months and even years; in the second and later stages there is rapid increase in size, with pain, hemorrhage, etc., and, finally, rupture of the globe. Usually the tumor is pigmented; rarely a leukosarcoma of the iris develops. Histologically,

small round and small spindle cells are the predominating forms. The growth must be differentiated from melanoma, tubercle, and gumma. A few iris sarcomas have been successfully removed by iridectomy; but Wood and Pusey are emphatic in their advice that the globe should be removed as soon as the diagnosis is certainly established.

Melanoma of the iris is a dark tumor, developed from the pigment stroma of the iris, and although commonly passive and innocuous, is occasionally the precursor of sarcoma. Melanomas also occur at the pupillary margin of the iris, where they develop from the retinal pigmented cells.

Rare forms of iris tumor are vascular growths (nevi), leprosy nodules, and myomas. It is more than doubtful if primary carcinoma of the iris occurs; it may develop as a secondary growth, as also may glioma.

Injuries to the Iris.—Wounds.—An incised wound limited to the iris does not necessarily produce serious results. It will be followed by blood in the anterior chamber, which in course of time is absorbed. Wounds, however, are rarely limited to the iris, but having penetrated the ball through the cornea or ciliary region, lead to the danger of sympathetic irritation, or injure the lens and produce traumatic cataract.

In the first instance atropin, to secure physiologic rest of the iris, and a compressing bandage, will lead to a speedy cure; in the other instances the extent and position of the wound will determine the necessity for enucleation or for the treatment applicable to traumatic iritis.

Foreign Bodies.—A foreign body may penetrate the cornea and lodge upon the iris, or, having partially penetrated the cornea, may be pushed through it in the efforts at dislodgment and become entangled in the iris. In either event it should be removed.

An opening is made with a broad needle or narrow keratome, at the corneoscleral junction, eserine having been previously instilled, and a pair of forceps passed into the wound with which the body is seized. If this is not possible, the piece of iris upon which the substance lies may be drawn through the

wound and excised. If the body is composed of steel or iron, it can be dislodged with a powerful magnet—for example, Haab's.

Certain injuries to the iris are produced by the effects of blows upon the eye, and are described under the following names:

Iridodialysis is a rupture of the ciliary attachment of the iris (ligamentum pectinatum). By this means an opening is produced, comparable to a false pupil; it may be detected by the red reflex which shines through the artificial aperture, usually somewhat semi-lunar-shaped, situated in the periphery of the iris at the corneoscleral margin (Fig. 123). This may be quite small or involve more than half the circumference. The injury may produce other lesions—for example, cataract.

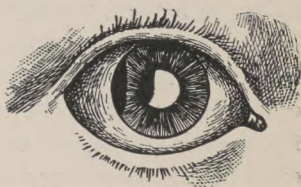

FIG. 123.—Iridodialysis.



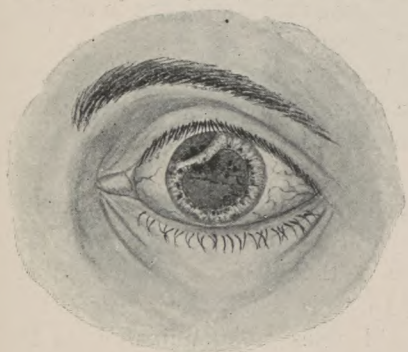

FIG. 124.—Iridodialysis and partial cataract; pupil dilated.

In a few instances reattachment of the ruptured fibers has taken place under the favoring influence of atropin, which should be vigorously instilled. Ordinarily the lesion is permanent, and, if small, occasions little trouble, although there may be diplopia. Pain, some dread of light, and hemorrhage into the anterior chamber are the immediate sequences of such an accident.

Rupture of the sphincter produces mydriasis and minute notchings of the pupil border. According to some authorities, the not uncommon dilatation of the pupil (*traumatic mydri-*

asis) which follows a blow is always accompanied by such a lesion. The condition is not altered by treatment. Rupture of the continuity of the iris membrane by concussion is very rare (Harlan).

Displacement of the iris occurs under three forms: (1) *Retroflexion*, or a folding back of a portion of the iris upon the ciliary processes, usually accompanied by a partial dislocation of the lens; (2) *anteversion*, or turning upon itself of the detached portion of the iris, so that the under or uveal surface is exposed; and (3) *aniridia*, or complete detachment of the iris from its insertion, so that it lies in the anterior chamber, or even under the conjunctiva. An injury severe enough to produce this condition will usually be attended by other serious lesions of the remaining structures of the eye.

ANOMALIES OF THE ANTERIOR CHAMBER.

1. Alterations in its Depth.—These are seen under a variety of conditions. Physiologically the anterior chamber is shallower in infancy and old age, and diminishes in its middle depth during the act of accommodation.

Pathologic **deepening** of the anterior chamber occurs in luxation or absence of the lens, in some cases of cyclitis, and is present in conical cornea and certain forms of staphyloma.

Pathologic **shallowing** of the anterior chamber occurs in chronic iritis with bulging forward of the iris, in glaucoma, and in the later stages of growths of the interior of the eye. Its depth is also lessened when there is diminution of the secretion of aqueous humor, in old cases of inflammation of the uveal tract with detachment of the retina.

2. Alterations in its Contents.—These may consist in mere turbidity of the aqueous, as in iritis, keratitis punctata, and glaucoma, or there may be a positive collection of pus, several times referred to under the name of *hypopyon*, and commonly seen in sloughing ulcers of the cornea and purulent inflammations of the iris and ciliary body.

Finally blood collects in the anterior chamber, a condition which receives the name *hyphema*. This follows injury to the

iris, accidentally or designedly induced, and occurs in tumors of the eye, hemorrhagic glaucoma, and in severe forms of iritis and cyclitis. It is also seen in hemophilia and splenic leukocythemia (Sörger). Blood-staining of the cornea may cause a peculiar smoky hue, resembling a lens luxated into the anterior chamber.

3. Foreign Bodies and Parasites.—A foreign body penetrating the cornea may lodge upon the iris or fall into the anterior chamber. This may be a fragment of iron or steel or a particle of glass. Sometimes a cilium passing through a wound obtains entrance into the anterior chamber; if it remains long enough, it causes a cystic tumor (*implantation cyst*).

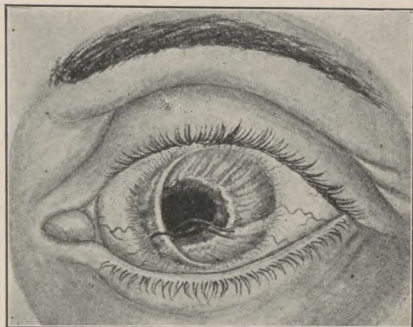

FIG. 125.—Cilium in the anterior chamber after wound of corneoscleral junction.

The two parasites described in this situation are *cysticercus* and *filaria sanguinis hominis*. In all these instances the intruder should be removed by an operation.

4. Tumors of the Angle of the Anterior Chamber.—According to Parsons, endothelioma is the only primary growth of the angle of the anterior chamber. A tumor of this character, its cells being derived from the pectinate ligament, has been described by Hanke. Tubercle, gumma, sarcoma, and glioma occur as secondary deposits in this region.

CHAPTER X.

DISEASES OF THE CILIARY BODY AND SYMPATHETIC IRRITATION AND INFLAMMATION.

Cyclitis.—Under the general term *cyclitis* are included various types of inflammation of the ciliary body. The close anatomic connection of the iris, choroid, and ciliary body makes diseases limited strictly to the last structure exceedingly uncommon, just as in many instances inflammations primary in the iris or choroid also involve the ciliary body.

Hence when the iris and ciliary body are associated in pathologic changes, the term *iridocyclitis* is applicable.

Symptoms.—The symptoms which in general lead to the diagnosis of cyclitis or iridocyclitis are the following: Edema of the lid, injection of the circumcorneal or ciliary zone, neuralgic pain, and tenderness on pressure in this region; change in the aqueous humor, which grows turbid; precipitates of exudation in grayish-brown points upon the posterior layer of the cornea, and at times hypopyon; exudation in the posterior chamber, attaching the under surface of the iris to the lens-capsule in a complete posterior synechia, the retraction thus produced causing a deepening of the anterior chamber; exudation into the vitreous causing opacities, especially in its anterior layers; and alterations in the tension of the globe, which may be increased or decreased.

The *general symptoms* of pain, photophobia, lacrimation, etc., are present in the acute types of the disease, and vision is seriously impaired according to the amount of the exudation in the pupillary space and vitreous.

To those cases characterized by especially severe ciliary pain and marked pericorneal injection, dilatation of the veins of the iris and decided retraction of its periphery by reason

of the plastic nature of the exudate in the ciliary body, the descriptive name *plastic cyclitis* is often given. The tension may be high or low, according to the grade of the inflammation and the character of the process. The disease may involve the choroid, and the vitreous may be filled with opacities. When the pain is comparatively slight and the pericorneal injection less marked, while deepening of the anterior chamber, primary slight dilatation of the pupil, turbidity of the aqueous, and decided precipitation of dots on the posterior surface of the cornea ("keratitis punctata") are conspicuous features, the descriptive name *serous cyclitis* is sometimes applied. With these phenomena fine vitreous opacities, inflammation of the iris and choroid, narrowing of the anterior chamber, increased tension, and secondary glaucoma may be associated.

Purulent cyclitis is characterized by intense ciliary pain, great pericorneal injection, and edema of the conjunctiva and the upper lid. The vitreous contains large opacities, and a noteworthy feature is the formation of hypopyon, which may disappear and reappear again in a few days, its reappearance sometimes being signaled by a fresh exacerbation of intense pain. The iris and choroid commonly are included in the inflammation.

Pathology.—As already noted, systematic writers at one time were accustomed to divide cyclitis into *plastic*, *serous*, and *purulent* cyclitis. The objections to a classification of this character have been recorded in connection with iritis (page 387). In general terms, inflammation of the ciliary body may be *acute*, *suppurative* or *purulent*, and *chronic*. In addition to the infiltration of the iris and exudation in the anterior chamber, there are round-cell infiltration of the ciliary bodies, much more intense in the vascular ciliary processes than in the ciliary muscle, and lines of exudation into the posterior chamber and the vitreous. The retina, choroid, and nerve are also involved in a varying degree. Later the exudates organize and contract, producing atrophy of the ciliary bodies, proliferation of the pigment layers, and stretching of the processes toward the posterior pole of the lens. The exudates contain

newly formed vessels, the lens becomes cataractous, and if the inflammation has been intense, the retina is detached and *atrophy* of the entire *eyeball* results. If the ultimate result of cyclitis is *phthisis bulbi*, the pathologic process has been a *chronic plastic cyclitis*, with an exudate rich in fibrin which has gradually changed into fibrous tissue.

Prognosis.—Any form of cyclitis under vigorous treatment, begun early, may subside and leave a useful eye. But the prognosis is always grave, because the disease is liable to originate glaucoma, and in the purulent type, or in the plastic variety which has become purulent, tends to produce atrophy of the iris and choroid and, as described above, *phthisis bulbi*.

Shrunk balls of this character are often tender, readily become inflamed, and may produce sympathetic ophthalmitis; this is particularly true if the original inflammation has been a cyclitis of the plastic type, which probably remains in a *chronic* state.

Causes.—As already stated, primary and uncomplicated disease of the ciliary body is rare. The affection usually is part of a process which involves the choroid or iris, and therefore the same conditions and affections which cause iritis (page 383) may originate cyclitis. A full consideration of the factors concerned with disease of this region will be found on pages 408, 409.

Injuries are common causes of cyclitis, and the inflammation may follow operations upon the globe—*e. g.*, cataract extraction.

Treatment.—The treatment of cyclitis is practically identical with that of iritis, and therefore the directions need not be repeated.

Uveitis, or Serous Cyclitis (*Desceminitis; Aquo-capsulitis; Keratitis Punctata; Serous Iritis*).—In this disease the clinical as well as the pathologic manifestations are chiefly concerned with the uveal tract, and interpret themselves by certain symptoms indicating involvement of the ciliary body, and in most instances of the choroid.

Causes.—In general terms, the causes of uveitis may be dietetic, toxic, or infectious. A certain number of cases de-

pend upon constitutional diseases—for example, rheumatism, gout, and diabetes; on specific infectious diseases—influenza, syphilis, gonorrhea, tuberculosis, scrofula, and specific fevers; on diseases of the blood—for instance, anemia; on anomalies of the urinary secretion—for example, lithemia; on local diseases, especially diseases of the pelvic region, and of the rhinopharynx and accessory sinuses. In what manner these various ailments and conditions cause an inflammation of the uveal tract has not been positively determined, but it is not unreasonable to assume that the disease manifestations represent an effort on the part of the uveal tract to expel from its tissues some toxin of bacterial or other origin, precisely as certain forms of dermatitis originate in an effort of the skin to eliminate a poisonous agent. Sydney Stephenson maintains that inasmuch as many inflammatory affections of the iris and ciliary body are due to microbic infection, there exist good grounds for believing that the proximate cause of all cases of endogenous iridocyclitis is the excretion by the ciliary body of the micro-organisms and their products.

H. M. Fish is of the opinion that accessory sinus disease is very frequently the etiologic factor in uveitis, and adopts Ziem's view that the passive orbital hyperemia causes venous stasis and an edematous condition of the uveal tract.

Symptoms.—In large measure the symptoms of this condition have been described on pages 348 and 397, and in the paragraphs relating to the various types of cyclitis. In other words, the manifestations vary considerably, and one description does not apply to all types.

The following symptoms are often present, and when grouped together are characteristic: There are moderate deepening of the anterior chamber, at the beginning slight dilatation of the pupil (or, at least, an uncontracted pupil), haziness of the cornea and aqueous humor, and a precipitate of opaque dots upon the posterior elastic lamina of the cornea, generally arranged in a triangular manner with the apex pointing upward. There is slight pericorneal injection, and at first no great tendency to form synechiæ. It is not uncommon to find the tension somewhat higher than normal, at least in the

earlier stages of the disease; later it diminishes. With the formation of posterior synechiæ, if they are at all extensive, secondary glaucoma may develop. The one fairly constant clinical sign, which in a certain sense is characteristic, is the

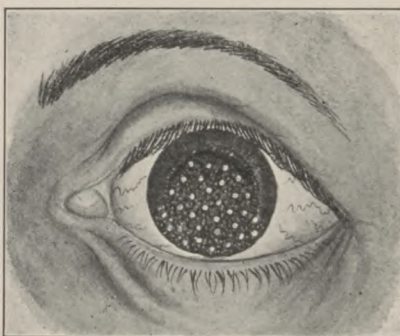

FIG. 126.—Uveitis, early stage; large dots irregularly placed (magnified).

manifestation which gave rise to the name “punctate keratitis”—namely, a deposit of variously sized and colored dots, arranged usually in a triangular manner on the posterior layer of the cornea. In this connection, however, it should not be

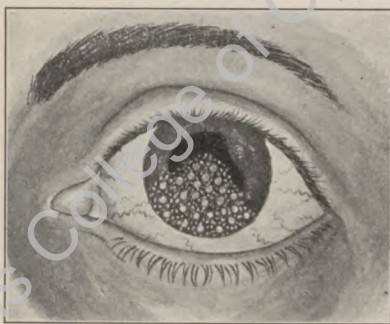

FIG. 127.—Uveitis; large dots on corneal surface (magnified).

forgotten that this so-called descemetitis, in some form or other at least, is practically always present in all varieties of iridocyclitis, although not necessarily in the triangular-like manner which has just been described.

Not only are the evidences of involvement of the iris and

ciliary body present, but in most cases careful examination of the choroid will reveal lesions in its tissues. They may be vague, and comprise only the so-called choroidal congestion, or appear far out in the periphery in the form of areas and patches of *acute choroiditis*, sometimes in large zonular areas of *acute plastic choroiditis*, and sometimes in patches so far forward that ophthalmoscopic examination does not reveal their presence. The vitreous usually contains fine, floating opacities, or, in severe cases, coarse, web-like opacities, and occasionally hemorrhages. The visual field examination of cases of uveitis will often reveal, even in the absence of rise of tension, irregular contractions, and, not uncommonly in the earlier stages of the disease, scotomas. The visual acuity may be

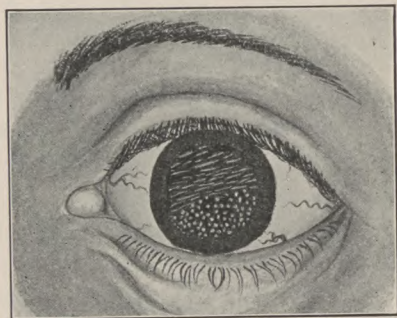

FIG. 128.—Uveitis, showing punctate deposits on cornea and cross-hatching (magnified).

greatly decreased, owing to exudates in the vitreous and the deposits on the cornea, while in some of the milder cases it is scarcely reduced below the normal, and the patients are conscious only of disease, because of slight local discomfort and *muscæ* in their field of vision.

There are so many manifestations of this disease that it is not practicable to attempt an exact classification. In general terms, it may be said that sometimes the signs are chiefly those of punctate keratitis or descemetitis, the other symptoms being either wanting or not discoverable; that a senile form of the disease is not uncommon, unassociated with acute symptoms or involvement of the iris, with only a few spots

on the posterior surface of the cornea, and with a certain amount of flaky vitreous opacity, choroiditis in active manifestation being absent, although there may be a certain amount of irregularity of the retinal circulation; that occasionally a marked descemetitis is the chief sign of a decided choroiditis, or choroido-retinitis, often of obscure origin; and that, finally, the disease may be recurrent and assume a type to which the author has ventured to give the name *malignant uveitis*, and which terminates in secondary glaucoma, cataract, and often in blindness.

With these cases of malignant uveitis may be described those to which the names *iridochoroiditis*, *cyclitis with disease of the vitreous and keratitis punctata*, and *chronic serous iridochoroiditis* have been given. They have been divided into two forms, according as the affection is primary in the iris or in the choroid. In the first instance, there are mild iritis, insignificant pain, and ciliary congestion, deepening of the anterior chamber, and spots in the posterior layer of the cornea; inflammation continues, relapses take place, exudation occurs behind the iris, while its pupillary margin is bound down so that the surface is irregularly or entirely bulged forward, and if the pupil is not too much occluded, the ophthalmoscope will reveal many flocculi in the vitreous. The tension may now rise and the eye pass into secondary glaucoma.

In the other type the process passes from behind forward, beginning with patches of choroiditis, which increase in extent and depth; the nutrition of the vitreous is impaired and opacities form, the lens is altered and pushed forward, the iris becomes embodied in a plastic inflammation, with narrowing of the anterior chamber and loss of vision. As the disease of the uveal tract continues, the lens becomes opaque, the eyeball softens, the retina may be detached, and, finally, shrinking or phthisis bulbi occurs. In addition to the causes already mentioned, the affection, which is common in young adults, and usually symmetric, has been attributed to prolonged work, associated with loss of sleep and defective nutrition.

Pathology.—The deposits on the posterior surface of the cornea, which are so conspicuous a symptom of this disease,

and which have given rise to the name punctate keratitis, may be very fine or of medium size, and sometimes large and greasy-looking, under which circumstances they are known in England as "mutton-fat deposits." They are derived chiefly from the ciliary body, as Fuchs originally demonstrated, and also, in lesser degree, from the iris. Their cyclitic origin has been strongly maintained by E. Treacher Collins, especially after his discovery of the so-called glands of the ciliary body. In other words, according to him, this disease may be regarded as primarily a catarrhal inflammation of these glands. Their secretion, he maintains, becomes augmented, causing increase in the aqueous humor and deepening of the anterior chamber. The aqueous is altered in character, contains leucocytes, pigment cells, and fibrin, and these formed elements gravitate and are deposited upon the lower portion of the posterior face of the cornea. Some authors—for example, Hill Griffith—have asserted that the dots on Descemet's membrane are formed in the choroid and set free in the vitreous, are carried by the nutrient currents of the eye and deposited on the back of the cornea. His view, as he himself points out, would necessitate the admission that the suspensory ligament is permeable to solid particles. Histologic investigation of the eyes affected with this disease indicate that in general terms there is a chronic cyclitis, in which the anatomic changes do not materially differ from those found in ordinary types of cyclitis. Groenouw has demonstrated round-celled infiltration of the iris, of the deeper layers of the corneal border and the ciliary body, with collections of round cells on the posterior layer of the cornea and on the ciliary processes. In his investigations the choroid, retina, and optic nerve were normal, but other observers have found them affected, as necessarily would be the case in so far as the choroid is concerned, when the ophthalmoscopic evidences of choroiditis are present. Harms' recent investigation of the pathologic anatomy of chronic iridocyclitis with deposits on Descemet's membrane indicates that the inflammation of the uveal tract is limited largely to the anterior segment of the eyeball, the deeper parts being much less affected. The pig-

ment found in the deposits on the posterior surface of the cornea arises probably in part from degenerated red corpuscles, and largely from the uveal tract.

Treatment.—This depends in great measure upon the character of the disease or the type which it assumes. In the absence of increased intra-ocular tension, mydriatics are indicated, either atropin or scopolamin. With increased tension pilocarpin or eserin might be tried, provided the iris was not specially inflamed or their action did not aggravate existing conditions. There can be no question that dionin has a distinct advantage, and it may be combined with the atropin or eserin, according to indications. Usually myotics do not act well, and their field of usefulness in this disease must be exceedingly limited. By far the best results follow general measures. Pilocarpin diaphoresis is admirable in its effects. If for any reason the drug is not well borne, a similar, although in the judgment of the author not an equal, physiologic action may be obtained by sweats induced in a Turkish bath, or with the aid of an ordinary cabinet. Subconjunctival injections are exceedingly valuable—either ordinary physiologic salt solution or cyanid of mercury. Mercury, preferably by inunction, even in non-specific cases, should be exhibited. It may also be given by the mouth in the form of the protiodid. Iodid of potassium, iodid of sodium, and iodid of lithium are important alterative remedies, and in acute cases, especially those associated with great pain and decided cyclitis, full doses of salicylate of sodium render signal service. Naturally the indications furnished by the probable etiologic factors must be given due consideration, and, therefore, iron, arsenic, bichlorid of mercury, syrup of hydriodic acid, and similar remedies, should be administered. The important relation of disease of the rhinopharynx and accessory sinuses to this affection has been several times referred to, and these regions should be thoroughly explored and the treatment ordered according to the findings. When the acute symptoms have subsided, in the opinion of some authors massage of the eyeball is desirable, and galvanism has been advocated.

If as the result of this disease firm posterior synechiæ

block the communication between the anterior and posterior chambers, this should be reopened by a broad peripheral iridectomy, which, if the lens is opaque, may be combined with its extraction. Even in eyes in which softening has begun, provided the field of vision still remains intact, good results will sometimes follow a successful iridectomy. If at any time during the course of the disease rise of tension should develop and iridectomy should not be admissible, either paracentesis of the anterior chamber or posterior sclerotomy may be tried.

In recent times a few reports indicate that *radium* has served a useful purpose in relieving the pain and facilitating the absorption of inflammatory products in chronic uveitis (C. H. Williams).

Injuries of the Ciliary Body.—The danger attending perforating wounds of the sclera has been described on page 371; this danger is doubly increased if the wound occurs in any portion of a zone, $\frac{1}{4}$ of an inch wide, surrounding the cornea, a region commonly called the "dangerous zone," after Mr. Nettleship's apt description. In addition to the damage inflicted by the wound the risk of acute and suppurative cyclitis and of sympathetic inflammation is present.

Treatment.—After a penetrating wound in this region two courses are open to the surgeon—an attempt to save the eye, or immediate enucleation. If an attempt be made on the side of conservatism, the plan discussed under scleral wounds (page 372) should be followed; if not, enucleation or one of its substitutes will be required (see page 781).

Syphilis of the Ciliary Body.—Syphilitic affections of the ciliary body may exist either in a diffuse infiltration of granulation tissue and inflammatory exudates or in tumor formation—that is, in *syphiloma of the ciliary body*, to adopt the term advised by Ewetzky, who has recently most thoroughly studied this subject. According to him, the symptoms of syphiloma of the ciliary body manifest themselves chiefly in the form of a severe iridocyclitis, with hazy cornea, or an intense parenchymatous vascular opacity of this structure. Keratitis punctata may be a prominent symptom, and sometimes hypopyon is present. The tumor formation in the

ciliary region may extend completely around the cornea, and perforation usually takes place through the sclerotic or into the anterior chamber. The color of the tumor is often yellow, and when caseous degeneration sets in there may appear in the anterior chamber the products of the degeneration of the tumor, which give rise to the appearance of hypopyon. The largest number of cases occur between the twentieth and the fortieth years of life, and more men than women are affected. Only rarely is inherited syphilis a cause of this condition. In those cases due to acquired syphilis, a large percentage has appeared in the early stage of the systemic affection.

A number of cases of *gumma of the ciliary body* have been



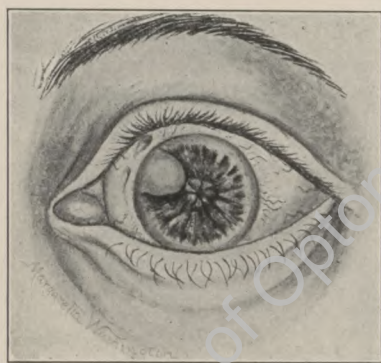

FIG. 129.—Gumma of iris and ciliary body.

recorded, but on pathologic grounds it is probably impossible to distinguish between papules and gummas, and, therefore, Ewetzky's term *syphiloma* is appropriate. Some writers describe *precocious gummas of the ciliary body* as early tertiary lesions, but Ewetzky does not believe that they should be separated into a special group. The condition must be differentiated from syphilitic growths of the conjunctiva which are movable; from syphiloma of the sclerotic, which is usually unassociated with iridocyclitis, and from melanotic sarcoma and tuberculosis of this region. The *treatment* does not differ from that which has been advised in connection with syphilitic diseases of the iris, and full doses of mercury

and iodid of potassium are the most important therapeutic agents.

Tumors of the Ciliary Body.—**Primary sarcoma of the ciliary body** is a rare disease. Usually the growth is pigmented, although a few cases of leukosarcoma have been described. The sarcoma may not seriously impair the function of the eye in its earlier stages, when the tumor appears as a brown mass behind the iris, rarely in the angle of the anterior chamber. Later the growth exhibits the four stages which

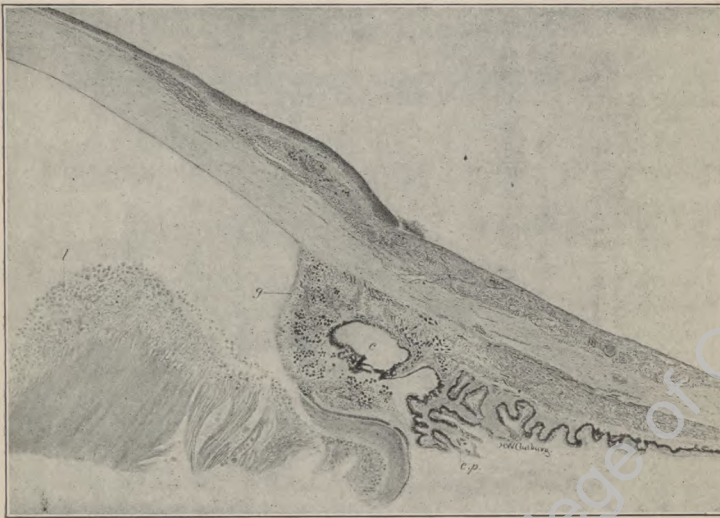

FIG. 130.—Microscopic section of gumma of iris and ciliary body (Fig. 129): *l*, Remains of lens; *c. p.*, atrophied ciliary processes; *g*, gummatous growth involving base of iris and ciliary body, containing in its center a cyst, *c*.

are common to all intra-ocular tumors. It may be composed of round, spindle, or mixed cells, and, according to Groenouw, the prognosis is better than in sarcoma of the choroid. Sometimes sarcoma of the ciliary body assumes a flat and infiltrated character, to which the name *ring* or *annular sarcoma* has been given. The ciliary body may also be invaded by sarcoma from the choroid or iris.

Other tumor formations which have been noted in this region are *epithelial hyperplasias* and *adenomas*, very rarely

primary carcinoma, myoma and myosarcoma, and neuro-epithelioma, which starts in the pars ciliaris retinae. *Metastatic carcinoma* and *secondary glioma* have been recorded.

As an extension of the disease from the iris or choroid, *tubercle of the ciliary body* may appear, and *leprosy nodules* have been reported, as have also a few *cysts*.

Senile degeneration of the ciliary body occurs, and *atrophic changes* in this structure are met with after cyclitis. According to Parsons, *calcification* and *ossification* of the ciliary body itself is rare. Nearly always it is a sequel of ossification in the choroid.

SYMPATHETIC IRRITATION AND SYMPATHETIC INFLAMMATION OR OPHTHALMITIS.

These terms are applied to affections in which one eye is implicated in a morbid process as the result of disease or injury to the other. For a long time it was taught that they represented two essentially different conditions; but in recent years a number of authorities have concluded that this distinction should no longer be maintained—that, in other words, sympathetic irritation should be regarded simply a moderate degree of sympathetic inflammation. Schirmer, however, continues to insist on the essential difference of the two affections, and, on clinical grounds at least, and in the light of present knowledge, it seems wise to agree with his contention.

It is customary to describe the eye which is implicated as the result of disease or injury of its fellow as the *sympathizing* eye, and the one affected by the disease or injury which causes the irritation or inflammation the *exciting* eye.

Conditions Producing Sympathetic Affections.—Generally one or other of the following conditions is present:

(1) Wounds of the ciliary region which set up a traumatic iridocyclitis or uveitis. The ciliary region is the zone previously described by the term borrowed from Mr. Nettleship, "dangerous zone." Traumatisms probably cause over 80 per cent. of the cases of sympathetic inflammation. (2) Foreign bodies in the eye. (3) Perforating wounds or ulcers of the cornea in which the iris has become incarcerated, or scars in-

volving the ciliary body. (4) Operations upon the eye—extraction of cataract, sclerotomy, iridodesis, iridectomy, dissection, and reclinatio. (5) Luxation, wounds, and calcification of the lens. (6) Intra-ocular tumors only when associated with iridocyclitis (Schirmer). (7) Ossification and calcification of the choroid and ciliary body. (8) Pressure of an artificial eye or incarceration of the stump of the optic nerve in scar tissue, after the operation of enucleation, and, in rare instances, implantation of an artificial vitreous in Tenon's capsule and Mules's operation.

According to O. Schirmer, there is no sound evidence that herpes zoster ophthalmicus, glaucoma, symblepharon, intra-ocular cysticercus, subconjunctival rupture of the globe (without associated iridocyclitis), or spontaneous inflammation of one eye can cause sympathetic ophthalmitis, although sympathetic irritation may, no doubt, arise in consequence of any of these conditions. Whether eyes which are, or have been, the subjects of purulent panophthalmitis can produce sympathetic inflammation is disputed. This relationship has been recorded (Alt,¹ Schirmer, Ahlström, Zentmayer), but it is probable that even in these eyes the real exciting cause was a fibrinoplastic inflammation (Ruge).

Sympathetic irritation, according to some authors, should be regarded as a functional disturbance—that is, a *sympathetic neurosis*. It presents a series of symptoms, comprising photophobia, lacrimation, blepharospasm, defective or impaired accommodation, lessened visual acuity, or amblyopia, inability to perform close work, neuralgic pain through the distribution of the supra-orbital nerve, tenderness on pressure over the ciliary region, photopsia, contraction of the field of vision (fatigued visual field), and hyperemia of the eye-ground.

The tendency of this condition is to recur, and in this sense it may last for weeks, or even for months and years. It disappears entirely with the removal of the exciting eye or of

¹ It is stated that eyes which are, or have been, the subjects of purulent panophthalmitis do not produce sympathetic ophthalmitis. Alt, however, in his analysis of more than 100 cases, found 13 eyes enucleated for sympathetic iridochoroiditis, the other having been lost by purulent panophthalmitis.

the exciting cause. Those authors who decline to regard this affection as one to be separated from sympathetic inflammation believe that its origin is infective, and that the character of its manifestations is due to a small or intermittent dose of the toxin.

Symptoms in the Eye Exciting Sympathetic Irritation.—

An eye so injured or diseased that it is liable to produce the condition described in the preceding paragraph is liable, during the course of the irritation, to attacks of congestion in the ciliary region, photophobia, tenderness on pressure, lacrimation, and neuralgic pain. Sympathetic irritation may also be induced by minor lesions—for example, retained foreign bodies in the conjunctival cul-de-sac.

Sympathetic inflammation (*sympathetic ophthalmitis*; *infective cyclitis*) occurs in several forms, sometimes arising in the wake of an attack of irritation, sometimes coexisting with it, but frequently without any premonition or association of this character. On the authority of Mr. Gunn, it is stated by Nettleship that marked oscillation of the iris often occurs when a sympathetic irritation is about to give place to an inflammation.

With or without warning, sympathetic ophthalmitis, or, as it should be called, *sympathetic* or *infective uveitis*, because the uveal tract is especially involved, presents itself:

1. As an *iridocyclitis* (*uveitis fibrinosa sympathetica*, Schirmer), plastic or malignant—i. e., an inflammation characterized by pain, photophobia, pericorneal congestion, discoloration of the iris, closure of the pupil by exudation around its margin and behind the iris, which is plastered to the capsule of the lens, cyclitis, narrowing of the anterior chamber, effusion into the vitreous, involvement of the choroid, opacity of the lens, detachment of the retina, and finally shrinking of the eyeball.

According to Schirmer, ophthalmoscopic changes are frequent in the early stages of sympathetic uveitis, in the form of a choroidoretinitis, in which the outlines of the papilla are hazy, the retina edematous, and the retinal veins dilated and tortuous.

2. As a *serous iritis*, more accurately a *serous iridocyclitis*

(Panas), or *serous iridochoroiditis* (de Wecker), or *serous sympathetic uveitis* (Schirmer), causing turbidity of the aqueous, deepening of the anterior chamber, punctate opacities on the posterior layer of the cornea, slight rise in tension, moderate ciliary injection, opacity in the anterior layers of the vitreous, some involvement of the ciliary body and choroid. Not infrequently, if not in all the cases, there is *papilloretinitis* coexisting with the uveitis. This process under proper treatment may cease and recovery result; but often it may pass into, or be the forerunner of, a malignant uveitis, with all its evil consequences.

3. As a *papilloretinitis* (*sympathetic papilloretinitis*, Schirmer), which as a coexisting condition in uveitis has been noted. Sometimes, however, according to Schirmer, it constitutes the primary affection; that is, the uvea is not associated in the inflammation. This neuritis is of moderate grade, the disc is not prominent, its borders are veiled and surrounded by grayish retinal opacity; the veins are swollen and tortuous, and occasionally small hemorrhages are present.

A *choroiditis* caused by sympathetic inflammation has been described a number of times, notably by Hirschberg, Caspar, Haab, and recently by A. Dalén. The lesions somewhat resemble the spots of disseminated choroiditis due to syphilis, and appear, especially in the periphery of the eye-ground, in the form of small yellowish-red areas, with central pigment dots. According to Dalén, the disease is a *chorioretinitis*, and not a pure *choroiditis*.

4. Other manifestations of sympathetic ophthalmitis have been reported, for example, a *simple atrophy of the optic nerve*, but the exact relationship of such a condition to a sympathetic affection has not been proven. In this connection reference should be made to the so-called *sympathetic amblyopia* described by Nuel, which, according to this author, begins at a much later period than true sympathetic ophthalmia—that is, at a period later than one or two months after the traumatic iridocyclitis has occurred. At first there is only a vague amblyopia, with obscurations; later visual acuity is much reduced and the field of vision contracted, and should the amblyopia

attain a decided degree, there may be a slight neuritis or pallor of the papillo-macular bundle, or a perivasculitis. The affection may continue for months or even years, with alternate improvements and aggravations. Nuel explains it by assuming the presence of a neuritis caused by a hyperplasia of the interstitial tissues.

There is no good evidence to show that cataract, conjunctivitis, keratitis, or scleritis are manifestations of that affection to which the name "sympathetic" is ordinarily applied.

A premonitory symptom of great importance, and one which should always be searched for in cases in which sympathetic irritation or inflammation is likely to take place, is an almost characteristic tenderness in the ciliary region, frequently in a circumscribed spot, which may be picked out with the end of a probe. When this is pressed upon, the patient shrinks from the touch in a peculiar and striking manner. Sometimes an exactly similar tender spot is found in the ciliary region of the exciting eye. Biehler and von Hippel have demonstrated that fluorescein will color the endothelium of the cornea in certain uveitic inflammations when the superficial layers of the cornea are still intact and when ordinary examination fails to reveal these early changes. Alberti suggests the use of this test in cases of suspected but not yet manifest sympathetic inflammation.

In view of the prominence which the metastasis theory of sympathetic ophthalmitis has attained in recent times, and to which reference is made on page 426, the *general symptoms* of this condition, if such exist, are of importance. The presence of meningitis has been suspected but never demonstrated. Severe headache, however, rise of temperature, delirium, and deafness have been reported, and, as Leber has again recently urged, it is of the utmost importance to submit patients who are suffering from sympathetic ophthalmitis to the fullest investigation from the general standpoint, and the author himself has urged long ago the value of investigations of the temperature, the blood, and the secretions under these conditions.

Symptoms in the Eye Exciting Sympathetic Ophthalmitis.—Preceding the development of any of the types of sym-

pathetic ophthalmitis, the exciting eye usually presents obvious iritis or iridocyclitis, congestion, and alteration in the tension; but the local manifestations in the exciting eye may not be characterized by pain, and consequently may escape attention, and although necessarily the vision is disturbed, the eye need not be a blind one. Indeed, there are no phenomena in the exciting eye which may be designated as characteristic. Schweigger is unwilling to recognize a clinical picture peculiar to the sympathizing eye.

The Period of Incubation.—The period of incubation, or that period of time between the reception of the injury or disease in the exciting eye and the development of *inflammation* in the sympathizing eye, varies considerably, in the majority of cases being from three to six weeks. Exceptionally the disease begins as early as the fourteenth day and has been postponed as late as twenty years, in Alt's collection one case being stated to have occurred as late as sixty years after the exciting disease. The maximum interval is, however, difficult to state with accuracy.

Sympathetic irritation may arise within a very few days after the reception of an injury. It has occurred within the first forty-eight hours.

Pathology.—In so far as sympathetic irritation is concerned, if this is to be considered as a condition distinct from sympathetic inflammation, no information in regard to pathologic changes can be given, because to all intents and purposes they do not exist, or, if they exist, opportunity to detect them has not been afforded. It is usually considered to represent a neurosis, and the exciting eye to have conveyed through the medium of the ciliary nerves the irritation-phenomena which are manifest in the sympathizing eye. It is to be noted, however, that the exciting eye, under these circumstances, very often presents exactly the pathologic changes, which under other circumstances produce a true ophthalmitis in the fellow eye, and, therefore, the belief of many authors that the two are identical is not to be disregarded.

The pathologic anatomy of eyes which produce sympathetic ophthalmitis, that is to say, exciting eyes, has been

thoroughly investigated, while that of the eyes which have become inflamed as the result of an infective cyclitis of the fellow eye, that is, sympathizing eyes, has not received much attention, for the simple reason that the opportunities of examination are rare. In so far, however, as they have gone, in general terms it may be stated that the lesions are identical; in other words, that the same conditions are present in the exciting and the sympathizing eye.

Schirmer has summarized the lesions in uveitis which produce sympathetic ophthalmitis somewhat as follows: All three

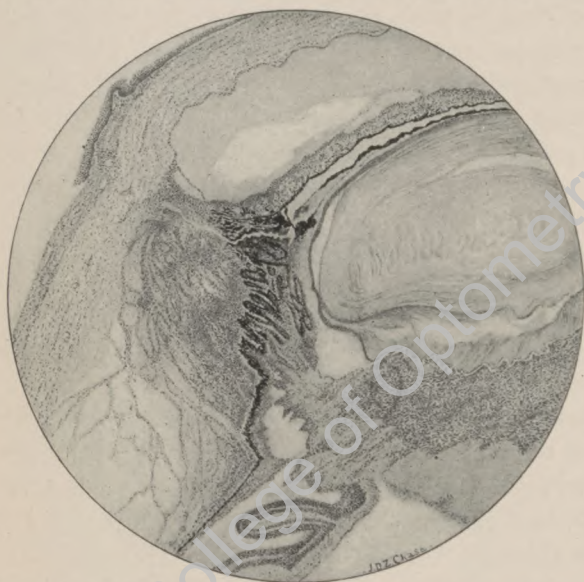

FIG. 131.—Traumatic iridocyclitis. Diffuse infiltration of the iris and ciliary body.

portions of the uvea contain disseminated foci of small round cells, associated with a high grade of inflammation, characterized by a diffuse infiltration of the entire tissue with similar small cells. After the disappearance of the inflammation, the uveal structure is destroyed and atrophied and substituted by a pigmented connective tissue, poor in vessels. Upon the surface of the iris and ciliary body there is a rich fibrinous exudate, with a strong tendency to organization, but the choroid fails to exhibit a similar exudative process.

A very interesting pathologic condition in these eyes is the presence of giant cells, which do not contain tubercle bacilli, and which may possibly be regarded as belonging to the typical picture of sympathetic ophthalmitis. Recent investigations, especially by Ruge, indicate that the type of inflammation which creates sympathetic ophthalmitis is always fibrinoplastic, and even in such eyes in which the sympathetic ophthalmitis has followed, apparently at least a purulent inflammation, it will be found that a fibrinoplastic uveitis was the real etiologic factor. It is probably not possible to distinguish this form of uveitis histologically from one which has not caused sympathetic ophthalmitis, except that in the non-traumatic iridocyclitis the inflammatory signs are less pronounced, and the involvement of the choroid and exudation over the ciliary processes are less evident, also the giant-cell system, previously described, is less apt to be present.

Pathogenesis of Sympathetic Ophthalmitis.—Formerly it was almost universally thought that this disease was due to a reflex action through the ciliary nerves, and on this theory the name "sympathetic" was applied. The exact nature of this grave malady is not perfectly known, nor is the path of the morbid changes which precede the inflammation fully mapped out, although the older hypotheses have largely been abandoned for the *theory of infection*.

According to Deutschmann, the inflammation is a progressive process in the continuity of the tissue of one eye to the other by way of the optic nerve apparatus, and is of bacterial origin; hence, a *migratory ophthalmitis*. Deutschmann's researches have, however, not always been confirmed (Gifford, Mazza, Randolph, Limbourg, Levy, and Greeff), and "the migration theory is still a hypothesis" (Greeff). The ciliary-nerve theory, in a modified form—*i. e.*, that disturbances of nutrition and in the circulation, caused by irritation of the ciliary nerves in the "exciter," create the inflammation in the "sympathizer," is maintained by Schmidt-Rimpler. Römer's investigations, however, have utterly set aside the possibility of accepting the ciliary-nerve theory in any form. Bellarminoff and Selenowsky believe that all cases of sympathetic disease may be

explained by the action of a toxin which is produced by the bacteria which have entered the primarily affected eye, and which reach the other eye by means of the lymph and diffusion streams. Römer regards sympathetic ophthalmitis as a *metastasis*, the metastatic infection proceeding by way of the blood-stream, and thus brings himself in accord with views originally expressed by Berlin. This infection is ascribed to some form of micro-organism, which is pathogenic for the eye alone, and does not affect the body generally. The metastasis theory, according to Römer, most satisfactorily explains all of the phenomena of so-called sympathetic ophthalmia, and, moreover, it is entirely consistent with the results of modern bacteriologic research.

The micro-organisms which are potent in this respect have not been isolated; indeed, they have not been seen, and, therefore, it must be assumed that they are distributed in invisible form by the intra-ocular fluids throughout the eye, and the condition represents, as Parsons puts it, a generalized endogenous infection by invisible organisms. Recently, attempts have been made by Raehlmann with the "ultramicroscope" to detect these bodies, and, according to his report, he has met with success. It would seem, however, that his researches require considerable confirmation.

Brown Pusey suggests as an explanation of sympathetic ophthalmitis that the cells of the injured eye, probably those of the ciliary body and iris, give rise to a cytotoxin, which, having a selective affinity for corresponding cells in the other eye, there sets up an inflammation. Finally, Motais, although frankly stating that he has no clinical evidence to support him, and that as yet no experimental researches are at hand to lend aid to his hypothesis, maintains that the anastomoses between the veins of exit of the eyes constitute the most probable paths for the transmission of sympathetic ophthalmitis; and even so great an authority as Leber believes that inasmuch as neither the migration theory nor the metastatic theory has been proved, this view should receive consideration. Even those who have failed to confirm Deutschmann's conclusions are unwilling to deny the parasitic origin of the

disease, but believe that neither the micro-organism (perhaps its metabolic products) nor the route of transmission has been discovered. Certainly in man the ordinary pus-organisms have not been proved to produce the disease.

Treatment.—The most important consideration is *prophylaxis*, or, in other words, the management of the eye originally affected. This depends upon the character and situation of the wound or upon the stage of the disease, and upon the amount of vision possessed by the injured or diseased organ.

In the section devoted to treatment of wounds of the sclera (page 372) the method was pointed out by which eyes seriously wounded might be saved. Schirmer believes that the treatment of injured eyes should include full doses of mercury.

It may sometimes happen, especially in private practice, when every advantage of nursing and careful watching is at hand, that eyes may be saved which would be sacrificed in the working-classes. The attempt requires the gravest thought before it is undertaken, because the onset of a sympathetic ophthalmitis may be insidious, and when once begun treatment rarely fully removes the structural changes which have taken place. The propriety of operating must be determined by regarding the following rules, which are modified from those given by Schirmer and Swanzy, and represent the published experiences of the best authorities.

Enucleation, or one of its substitutes, should be performed on—

1. An eye with a wound so situated as to involve the ciliary region, and so extensive as to destroy sight immediately, or to make its ultimate destruction by inflammation of the iris and ciliary body reasonably certain.

2. An eye with a wound in this region already complicated by severe inflammation of the iris or ciliary body, even if sight is not destroyed; or an eye containing a foreign body which judicious efforts have failed to extract, and in which severe iritis is present, even if sight is not destroyed.

3. An eye the vision of which has been destroyed by plastic iridocyclitis, or one which has atrophied or shrunk, provided there are tenderness on pressure in the ciliary region and at-

tacks of recurring irritation; or without waiting for signs of irritation.

4. An eye the sight of which has been destroyed, even though sympathetic inflammation has begun in the sympathizing eye, in the hope of removing a source of irritation, and thus rendering treatment to the second eye more effectual.¹

5. An eye in which the wound has involved the cornea, iris, or ciliary region, either with or without injury to the lens, and in which persistent sympathetic irritation in the fellow eye has occurred, or in which there have been repeated relapses of sympathetic irritation.

6. An eye either primarily lost by injury or in a state of atrophy, associated with signs of sympathetic irritation in the fellow eye.

It is universally conceded that the enucleation of an eye (*preventive enucleation*) primarily injured, the visual function of which cannot be restored, is the surest way of preventing sympathetic ophthalmitis. It is to be remembered, however, that even a very early enucleation does not necessarily prevent sympathy in the fellow eye, because the infective process may have begun before the operation, and may not develop for several weeks. It has occurred fifty-three days after the enucleation of an eye injured twenty days prior to its removal (Stephenson). In place of enucleation, evisceration has been practised, but this operation has been followed by sympathetic inflammation. Resection of the optic nerve (neurectomy) does not provide absolute security, but if the patient declines enucleation it may be used as a substitute.

If sympathetic inflammation has begun, the rules just quoted are not applicable, and *enucleation must not be performed if there is any vision in the exciting eye*, which in the end may prove to be the more useful organ. The treatment already recommended for iritis and iridocyclitis is applicable.

In the treatment of the sympathetically affected eye, operation usually has no place. Both iridectomy and sclerotomy have been advised, but it is better to await the subsidence of

¹ This rule is not adhered to by some surgeons, because it is believed by them that no good results will follow, but there is no proof that the practice is harmful.

acute symptoms before attempting any surgical interference unless the intra-ocular tension is inordinately raised, and then scleral incision may be practised or iridectomy with or without the removal of the lens.

The *general treatment* consists in confinement in a darkened room (moderate exercise with eyes well protected is permissible in subjects failing for lack of it); complete functional rest of the eyes, and atropin locally, provided there is no rise of tension and no atropin irritation; and leeches to the temple, if the inflammation is florid. Mercurial inunctions are important, and free diaphoresis, either with pilocarpin or by vapor baths, has been advised; in debilitated cases a course of tonics and alteratives is advisable. The value of sodium salicylate in the treatment of sympathetic ophthalmitis is great, at least 60 to 100 grains a day should be exhibited, and even larger doses are sometimes well borne; but, inasmuch as the treatment must continue for long periods of time, the doses must be regulated strictly according to the results achieved. While this drug cannot prevent sympathetic uveitis, its use during traumatic iridocyclitis seems to render the sympathetic affection less virulent than otherwise would be the case, and in this respect is the superior of mercury. Intra-ocular injections of bichlorid of mercury should not be employed. Subconjunctival injections have been recommended. The author's experience with them in this disease has not been encouraging.

Under such treatment the affected eye will recover with useful sight, pass into atrophy or phthisis bulbi, or grow quiet, with the formation of complete annular adhesions of the iris to the capsule of the lens, which has become cataractous.

To improve vision under the last-named condition, iridectomy and iridotomy have been tried, but the results are usually unfavorable. Extraction of the cataractous lens, with iridectomy, also presents serious difficulties. For those cases in which a transformation of the iris, lens, and capsule into a tough, opaque, and inelastic tissue has occurred, Mr. George Critchett practised the following operation: The patient is placed under the influence of an anesthetic, a speculum is introduced, the globe is fixed, and a fine cutting needle is

introduced through the cornea, its point being directed to the center of the capsule. This structure is penetrated by making a rapid rotary movement, on the principle of a gimlet. A second needle is introduced from the opposite side and the points separated from each other, the result being a rent in the center of the capsule and the escape of the soft lens matter. The operation must be repeated at proper intervals until a clear pupil has been obtained. It is suited to young eyes, although it may succeed in adults, as in one case in the author's practice. Care should be taken to avoid wounding the iris. With this operation the author has achieved gratifying success.

Prognosis.—The prognosis of sympathetic ophthalmitis is essentially grave, although Alberti's statistics indicate that it is not so bad as in former times, probably owing to modern antiseptic methods, and also that its manifestations are not so malignant. Complete and permanent recovery may sometimes occur; but the patient cannot be considered cured until at least a year has elapsed. Cases in which papillitis is the manifestation of the sympathetic disease, and which, according to Schirmer, never begins after removal of the exciting eye, are cured by enucleation of the originally injured eye, not immediately, like sympathetic irritation, but in the course of several days.

More frequently, especially in the forms which appear as an iridocyclitis or iridochoroiditis, the sight of the eye is lost and the organ shrinks. Excepting the cases of pure papillitis, those varieties which appear as a serous uveitis, and which retain this character of inflammation, afford the most favorable prognosis. It is extremely important to warn patients of the grave nature of this malady, and if an attempt is made to save an eye injured in the way already described, it must be done with the full understanding of the serious risks which are undertaken, and the patient kept under constant observation.

CHAPTER XI.

DISEASES OF THE CHOROID.

Congenital Anomalies.—Two striking congenital anomalies occur in connection with the choroid :

1. *Coloboma of the choroid* is a large defect in the choroid, almost always in its lower part, and often associated with a similar vice of conformation in the iris.

Examined with the ophthalmoscope the deficient area appears as a glistening, pearl-colored patch; often irregular on its surface, owing to the development of several protrusions and corresponding intervening depressions, and bordered by an irregular pigment line. In some cases the retina may be recognized as a translucent veil covering the defect, and the retinal vessels occasionally pass into the depression; in others the retina is absent, and the defect will be represented in the visual field by a scotoma. The coloboma may include the optic-nerve entrance, either partially or completely, or may be separated from it by a bridge of healthy choroid. It may be confined to the area around the disc, or pass downward as far as it can be followed, and be connected with a similar defect in the iris, from which it is separated by a band of choroid tissue. Coloboma of the choroid is seen also without coloboma of the iris. Sometimes several defects are present in the same eye-ground. Imperfect closure of the fetal cleft (choroidal fissure) explains some cases; others have arisen from intra-uterine inflammation. According to E. T. Collins and W. Lang all colobomas of the choroid may be explained by assuming that they are due to an abnormal adhesion of the retina to the mesoblast, which may take place either before or after the closure of the fetal cleft.

In addition to coloboma in the usual situations, similar defects have been described in the macular region (*macular coloboma*, Fig. 137) and the nasal half of the eye-ground (B. A. Randall and the author), and for these defects, which do

not involve the optic disc, Lindsay Johnson has proposed the name *extra-papillary coloboma*. Macular colobomas have been explained on the theory of intra-uterine choroiditis, but Johnson thinks they present many points in common with cutaneous nevi, and may be looked upon as the atrophied remains of nevoid growths in the choroid.

2. *Albinism*, or a congenital want of pigment in the choroid



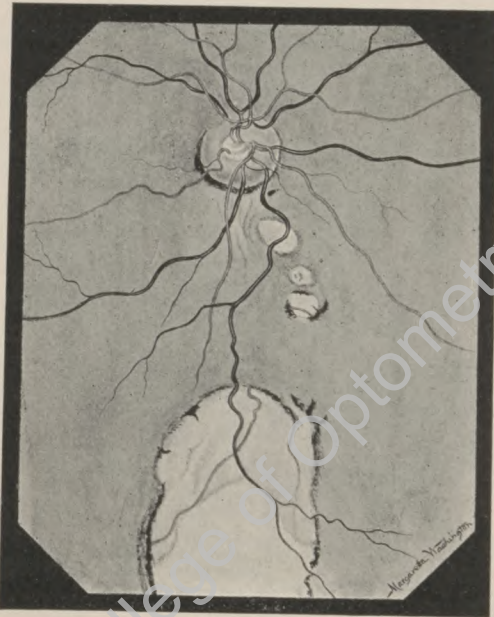

FIG. 132.—Congenital defects in the choroid; one large coloboma in the usual situation with two smaller areas between it and the disc.

and iris, is a deformity met with both in a *complete* and *incomplete* form.

The iris has a pink or pink and yellow appearance, due to the reflection of light from its own blood-vessels and from those of the choroid, which, in the most pronounced forms of the defect, can be seen with the ophthalmoscope down to their finer branches. The anomaly is most marked in early childhood, is almost invariably associated with lack of pigmentation in the hair, and is accompanied by nystagmus, am-

blyopia, and high grades of refractive defects. In many instances albinism has been observed in several members of the same family, and seems to be hereditary. The influence of heredity is denied by Gould.

Hyperemia of the Choroid.—It is extremely doubtful whether an ophthalmoscopic examination can demonstrate hyperemia of the choroid, just as later we shall see that such a condition of the retina is difficult to determine. An actual hyperemia could fairly be shown to exist, only by finding a real distention of the vessels of the choroid, which usually are invisible, and the *congestion of the choroid*, described with myopic or asthenopic eyes, and as the result of exposure to bright light and heat, is more often a figure of speech than a proved pathologic condition. The student should be on his guard not to mistake an exposure of the choroidal vessels by absorption of the pigment epithelium for a condition of hyperemia.

Nevertheless, in eyes subjected to prolonged strain, the result of uncorrected ametropia, certain changes in the normal appearance of the fundus arise, which are usually described under the vague term "choroidal disturbance." We may assume hyperemia when the nerve-head presents distinct redness, which is imperfectly differentiated from the unduly flannel-red appearance of the surrounding choroid, or when the choroid, instead of exhibiting its usual uniform red color, has changed into what has been denominated a "woolly choroid," with faint dark areas in the periphery, indicating the interspaces between the choroidal vessels, and more or less pronounced retinal striation surrounds the disc. This is a familiar picture in many cases of "eye-strain." A similar appearance may follow exposure to great heat and light, and may be seen in the eyes of puddlers, etc.

Treatment.—In this condition, often associated with the subjective symptoms of aching eyes, some intolerance of artificial light and distinct asthenopia, the eye should be atropinized, dark glasses should be worn, and when the irritable condition of the fundus has sufficiently subsided, a proper correction of the refractive error is needed. Internally,

small doses of iodid of sodium, bromid of potassium, and fluid extract of ergot serve a useful purpose.

Choroiditis.—Under the general term *choroiditis* are included various types of inflammation of the choroid.

Causes.—Choroiditis, like iritis, may depend upon constitutional disorders, infections, toxins, and traumatisms, or upon disease in other portions of the eye—that is, choroiditis is either *primary* or *secondary*. To those cases which apparently arise independently of any of the etiologic factors just named, the term *idiopathic* is still occasionally applied. Choroiditis is often classified according to the probable etiology—for example, *syphilitic*, *tubercular*, *traumatic*, etc., choroiditis.

Symptoms.—Certain symptoms, for the most part revealed only by the ophthalmoscope, are present:

1. Alteration in the uniform dull-red surface of the eye-ground caused by (*a*) the absorption of the pigment epithelium; (*b*) patches of pale-yellow color with ill-defined boundaries due to exudate (*recent choroiditis*); (*c*) patches of white color due to exposure of the underlying sclerotic (*atrophic choroiditis*); and (*d*) patches of black pigment, variously shaped, scattered over the fundus, and usually bounding the spots of atrophy (*pigment heaping*).
2. Absence of external manifestations indicative of the deep-seated disease, except when acute and purulent forms, in which the diseased process is not localized in the choroid, are accompanied by injection, chemosis of the conjunctiva, etc.
3. Changes in the transparent media (lens, vitreous) by the formation of opacities, as a secondary result of the choroidal disease.

Subjective symptoms peculiar to choroiditis do not exist.

Pain usually is not present except in purulent forms, and in such varieties as may be complicated with iritis.

Disturbance of vision is in direct relation to the situation of the lesions and the amount of atrophy. If the choroidal disease is peripheral, visual acuity may be unaffected; if atrophic patches occupy the macular region, sight may be greatly diminished or practically obliterated. It is remarkable, however, that even in extensive diffuse choroiditis good vision may

still be present. If the disease has caused secondary changes in the vitreous or lens, these add to the depreciation of visual acuity.

Scotomas, both positive and negative, may be present. Contraction of the field of vision is found in certain types of choroiditis, and especially if secondary atrophy of the optic nerve has occurred.

Diagnosis.—This is readily made by observing with the ophthalmoscope the appearances briefly summarized in paragraph 1 of the general symptoms.

Inasmuch as choroiditis, in the large majority of cases, is complicated with retinitis, it is difficult to decide whether the pigment lies in the choroid or retina. If the pigment mass is covered by a retinal vessel, and at the same time is situated in a deeper layer than this, its position is judged to be in the choroid; if the retinal vessel is covered by the pigment mass, and the latter is situated more anteriorly, its position is assumed to be in the inner surface of the retina, to which spot it has wandered through secondary involvement of the retina. Pigment characterized by a "lace-like pattern," or resembling bone-corpuses, is always in the retina (Nettleship). A commingling of these positions in the same eyeground is common.

Course, Complications, and Prognosis.—A choroiditis may be sudden in onset and pursue an acute course; for example, an acute choroiditis at the posterior pole of the eye resulting in a permanent myopia or in the purulent forms of the disease.

More commonly the course of choroiditis is slow and chronic. Beginning with exudation or hemorrhage, it passes by slow stages through the period of absorption, atrophy, and pigment accumulation. It is by the last signs that a former choroiditis is recognized, and the changes are called "old choroiditis," or "choroidoretinitis."

The following structures are liable to become involved during the course of a choroiditis: The retina, which from its intimate association with the choroid through the pigment epithelium probably does not escape in any instance, and in

many the association of disease is so close that we apply the term *choroidoretinitis* or *retinochoroiditis*; the optic nerve (*choroiditic atrophy*); the vitreous (*vitreous opacities*); the crystalline lens (*posterior polar cataract*); the iris (*iridochoroiditis*); and the sclerotic (*scleroticochoroiditis*).

The *prognosis* in choroiditis is always grave, and although careful treatment may preserve sight, in many instances great loss of vision and entire blindness may ensue. Necessarily the prognosis as to vision depends upon the position of the disease and its relation to the macula.

Pathologic Anatomy.—In non-purulent forms of choroiditis collections of round cells are gathered in the choroid, especially along the vessels between this membrane and the retina, and hemorrhagic extravasations may be seen. Organization of this round-cell exudate causes atrophy of corresponding portions of both choroid and retina, union of the two membranes, disappearance of the pigment layer of the retina, except at the edges of the lesions, where it is proliferated, and wandering of the pigment cells into the retina along the lines of the vessels. In purulent choroiditis there is a dense cellular infiltration of the choroid, rapid involvement of retina and vitreous, panophthalmitis, and subsequent phthisis bulbi.

As already stated, choroiditis may be *acute* or *chronic*, and at one time was classified, according to the pathologic conditions, into plastic, serous, and purulent forms.

For the present purpose choroiditis may be divided into *superficial* and *deep* choroiditis, and a well-recognized classification may be adopted, which places all forms under one of two heads: (1) *Non-suppurative exudative choroiditis* and (2) *suppurative choroiditis* and *iridochoroiditis*.

Treatment.—This in general terms demands perfect rest for the affected eye, blood-letting from the temple in the early stages, protection from glaring light, and the administration of alteratives, the iodids and mercurials, especially if there is any reason to suspect syphilis. Further details will be reserved for the sections devoted to the several varieties of choroiditis.

Superficial Choroiditis (*Epithelial Choroiditis*).—Instead

of the general dull-red appearance of the eye-ground, the larger vessels may be manifest as rather broad, reddish, or yellowish-red stripes, which traverse the fundus in an interlacing manner, and between which are the dark intervascular spaces, many of them having a lozenge-shaped appearance. This is due to the absorption of the pigment epithelium and the capillary layer which lies just beneath it.

In certain instances it is physiologic, and is commonly seen in the periphery of eye-grounds, often by preference occupying a space down and in from the disc.

It may be universal, the only portion of the eye-ground escaping being the region directly confined to the macula, and it then presents a striking picture to the ophthalmoscope. The larger vessels of the choroid-stroma pass in a sinuous manner across the eye-ground, bringing out into distinct relief the pigmented connective-tissue cells of the choroid proper, which lie between them (consult Fig. 138, page 446). The atrophy is superficial, and of itself does not disturb vision. Such appearances are seen in myopia; in "stretching eyes," when hyperopic refraction is diminishing or passing into myopic refraction; in glaucoma; and sometimes are associated with retinal conditions—for example, pigmentary degeneration.

Treatment.—An eye thus affected should be put at rest, its refractive error corrected after the use of atropin or similar mydriatic, and the patient be given an alterative. If this is an associated symptom in a glaucomatous eye, or one with pigmentary retinitis, the present directions do not apply.

Deep Choroiditis.—1. Diffuse Exudative Choroiditis.—

This occurs in an *acute* and in a *chronic* form—*i. e.*, the chronic form represents the ophthalmoscopic appearances commonly observed after subsidence of the acute process.

In the early stages of *acute choroiditis* the diseased areas are represented by yellowish-white, sometimes greenish-gray, exudates, which may be diffuse, circumscribed, or disseminated, and which shade gradually into the surrounding eye-ground, or which may be fringed with pigment, small eroded areas, and hemorrhages.

Later these areas of exudate undergo absorption and meta-

morphosis, and some of the following conditions are present, which may be named *chronic choroiditis*: Instead of the normal red of the eye-ground the ophthalmoscope reveals white or yellowish-white plaques, sometimes separated by partly normal choroid, more often running into one another until a huge expanse of exposed sclera is seen throughout the fundus.

The white patches appear speckled because numerous pigment masses of black color are collected upon them, irregular in form, sometimes gathered in lumps, sometimes assuming variously shaped groups. They lie beneath the retinal vessels for the most part, although usually pigment will be found collected upon these retinal vessels showing the participation of the retina in the process (*choroidoretinitis*) (Fig. 133). In



FIG. 133.—Diffuse exudative choroiditis with choroidoretinitis (E. von Jaeger).

other patches the atrophy has not been sufficient to expose the glistening white sclera, and here will be found the appearances described in superficial choroiditis, namely, band-like, orange-yellow, or light red vessels, freely anastomosing with each other, and, between them, the pigmented epithelium. In still other spots yellowish exudates are evident, which represent the earlier stages of the process already described. In cases like this all the stages from yellowish extravasation to complete atrophy are visible.

2. Disseminated Choroiditis.—Another form, which may be looked upon, according to a classification adopted by some authors, as the circumscribed variety of the type just described, is that which is known as *disseminated choroiditis*.

In this type, usually beginning in the periphery, but gradually approaching the center of the eye-ground, numerous round or oval spots surrounded by black margins are found. The white center of the spot is the exposed sclera; the black margin, the altered pigment. Again, instead of a white center there may be a single black mass, in its turn encircled by a yellowish ring. A very characteristic appearance arises when the spots assume a punched-out look, as if a sharp instrument had cut out the tissue down to the sclera, the margins of the incision being bordered with pigment.



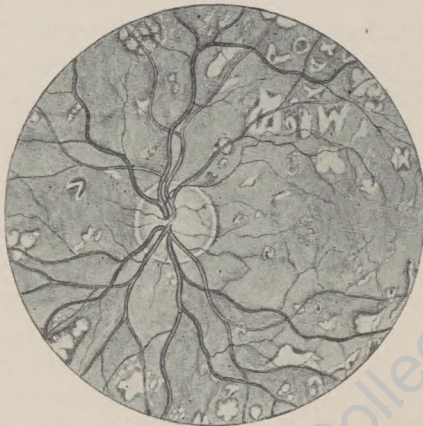

FIG. 134.—Disseminated choroiditis (de Wecker).

These spots of disseminated choroiditis vary greatly in number. There may be only one or two, or the eye-ground may be dotted over with them. Between the spots the choroidal tissue is comparatively healthy. The earlier stages of such spots consist in small, yellowish or greenish-gray exudations, which gradually absorb, leaving the atrophic marks which have just been described. The relation of the retinal vessels to the pigment epithelium is the same as in the previous variety (Fig. 134).

Vitreous opacities are often present, either faint and floating, or large, string-like, and membranous. There may also be cataract at the posterior pole of the lens.

The optic nerve may become affected in the later stages of deep choroiditis and undergo a species of atrophy to which the name *choroiditic atrophy* has been applied. The edges of the disc are slightly hazy, the color a reddish-yellow, and there is contraction of the retinal vessels. Disseminated and other forms of choroiditis are often associated with *secondary pigmentation of the retina*, and the pigment patches not uncommonly resemble those seen in pigmentary degeneration of the retina. These pigmentations are especially noteworthy in forms of disseminated choroiditis due to syphilis.

3. Circumscribed Plastic Choroiditis.—Areas of choroiditis are not infrequently encountered in young persons and young adults—that is, from fifteen to thirty years of age, which ophthalmoscopically do not differ materially from those types already described, except in their circumscribed character. The early exudative stage is followed by erosion and atrophy, but the course is comparatively benign, and, unless the macular region is involved, there is no distinct depreciation of central vision. Not uncommonly keratitis punctata (descemetitis) and vitreous opacities accompany the condition (see also page 411).

Causes.—The cause of deep choroiditis, either diffuse or disseminated, is acquired syphilis in a great number of cases, and the disease appears from six months to two years after the initial infection. Sometimes it is postponed to a much later period (tertiary period). Opacities in the vitreous increase the probability of syphilis, and although certain types have been looked upon as especially characteristic of this disease, it is not safe to attempt to make a diagnosis of syphilis simply by the appearances of any of the varieties of choroiditis. Disseminated choroiditis, choroidoretinitis, and secondary pigment degeneration of the retina are seen in children the subjects of hereditary syphilis. Choroiditis due to acquired syphilis usually affects both eyes.

A disseminated choroiditis (*hereditary choroiditis*) affecting both eyes is occasionally encountered as a family disease independently of syphilis and associated with disorders of the central nervous system (Hutchinson).

A choroiditis quite indistinguishable from the forms described may result from an injury. Patches of choroiditis are found in the eyes of children born with cataract.

There is no doubt that more cases of choroiditis, especially of the disseminated variety, are due to tuberculosis than was formerly believed. This can be demonstrated by tuberculin injections, which are followed in the tubercular cases by local reaction.

Choroiditis has also been ascribed to disturbances of nutrition, anemia, chlorosis, and to acute infectious diseases. In acute plastic choroiditis the following etiologic factors have been reported: acute tonsillitis, intestinal toxemia, and typhoid fever. (For additional probable causes see page 409.)

Prognosis.—The prognosis is always grave if the process is an extended one and the macula involved; it is best in the syphilitic cases, and in some forms of acute plastic choroiditis, in which the results of treatment are most satisfactory.

Treatment.—This depends upon the cause. If it is syphilis, inunctions of mercurial ointment should be prescribed, to be followed by iodid of potassium. Later, a prolonged course of bichlorid of mercury combined with tincture of iron is advisable. Subconjunctival injections have been recommended. They may be composed of bichlorid of mercury (1:2000–4000); cyanid of mercury (1:5000), or physiologic salt solution. Pilocarpin sweats may be tried, and in non-syphilitic cases their effect is sometimes strikingly favorable; in old cases strychnin and the galvanic current have been advised. All close work must be forbidden; the eyes should be protected with dark glasses. Naturally, general medication should be largely governed by the probable etiologic factors, and what has been written on page 414 applies to the disease now under discussion.

Central choroiditis is the name applied to choroiditis

confined to the region of the macula ; its manifestations are numerous.

There may be an irregular patch of exudation, semi- or completely atrophic, and bounded by pigment. This is recognized objectively by the ophthalmoscope, and subjectively by a scotoma in the field of vision. Occasionally the area consists of an epithelial atrophy, either with a well-marked border, somewhat irregular in outline, or with a border less sharply marked, and with pigment distributed over the surface of the

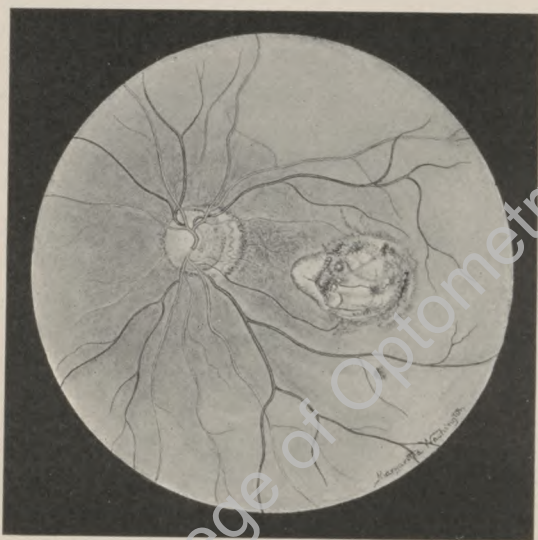

FIG. 135.—Central atrophic choroiditis; on the temporal side of the disc there is a semiatrophic area—the so-called conus (from a patient in the Philadelphia Hospital).

defect. Sometimes the lesions consist of areas of yellowish exudate, interspersed with small round and linear pigment masses and dot-like hemorrhages.

Again, the macula may be occupied or surrounded by a large white patch, the rest of the eye-ground being normal. Occasionally the area is entirely circular and the deep vessels exposed, or they may be atrophied and converted into white lines (*sclerosis of the choroidal vessels*). Pigment is usually absent. To these types of choroidal change the name *senile*

areolar atrophy of the choroid is usually applied. A form of choroiditis especially described by Förster is known as *choroiditis areolata*, and affects the region of the disc and the macula. The spots are numerous, but larger than those in disseminated choroiditis. Their centers may be white, and are usually black-rimmed and sometimes undermined.

In the same region there is observed another variety of the disease, first described by Tay and Hutchinson as central *senile guttate choroiditis*, marked by the appearance of numerous, white, glistening dots, somewhat resembling the earlier

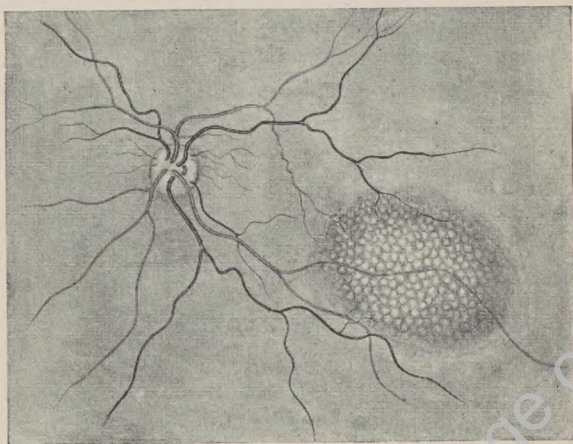

FIG. 136.—Colloid change in the macular region.

stages of albuminuric retinitis (Nettleship) and always symmetric, though sometimes an interval of time elapses before the implication of the second eye. The white spots are due to colloid degeneration and calcareous formations in the choroid, and are associated with secondary involvement of the retina. Occasionally the macular region contains an oval or circular patch of dense grayish-white or yellowish-white tissue, which lies beneath the retina and seems to be in the choroid, and which, according to Nettleship, belongs to this group of central senile choroidoretinitis. Usually there are contraction of the field of vision and negative scotoma. Large areas of

colloid change may also occur without disturbance of vision (*verrucosities of the choroid*), Fig. 136.

It is important, if possible, to recognize all forms of central choroiditis before a cataract operation is performed. They may be suspected if there is imperfect central fixation for light, but really can be positively determined only when the cataract is still incipient and the ophthalmoscopic examination is possible.

Causes.—Central choroiditis of inflammatory type may be caused by syphilis and also by blows upon the eye. Chronic atrophic choroiditis in this region is seen in myopia, and Gould has described macular choroiditis as the result of uncorrected ametropia and insufficiency of the internal recti muscles, even in non-stretching eyes ("*ametropic choroiditis*"). Nettleship believes that central senile choroidoretinitis, in its various manifestations, depends chiefly upon disease of the posterior ciliary arteries, either the trunks themselves, or the branches which perforate the sclerotic near the optic nerve, and that any affection of the retina itself is secondary.

Treatment.—In the syphilitic variety the usual remedies are indicated. In types connected with refractive error, the best possible correction should be given and absolute eye-rest enjoined. In the senile varieties, both the ordinary and the guttate types, treatment appears to have no influence.

Unclassified Forms of Choroiditis.—Besides the diseases of the choroid which have been described, others appear which cannot be definitely classified:

Large patches of atrophy not located in special portions of the choroid, resulting probably from the absorption of former hemorrhages, or, perhaps, tuberculous areas; *hemorrhagic choroiditis* occurring, as pointed out by Hutchinson, especially in young men, and resulting in numerous spots of atrophy which are not readily distinguished from those of the syphilitic variety; yellowish or other spots of choroidal disease, which have been attributed to the action of intense light or the glare of heat; slight macular changes in the form of small yellowish or maroon-colored spots, sometimes with a few scattered pigment granules in the immediate vicinity of the fovea, which do not affect vision and are unnoted by the

patient. These have been attributed by some authors to the influence of abnormal refraction, but are sometimes seen in association with transient albuminuria, and probably represent small spots of degeneration, due to vascular disease, perhaps of the short posterior ciliary arteries which supply the region of the macula.

Myopic Choroiditis.—Atrophy of the choroid, commonly of a local character, occurs in severe, or, as it has sometimes been called, malignant myopia, and is observed either in connection with, or surrounding, the nerve-head. It is caused by the elongation which occurs at the posterior pole of the eye, and receives the name *posterior staphyloma*.

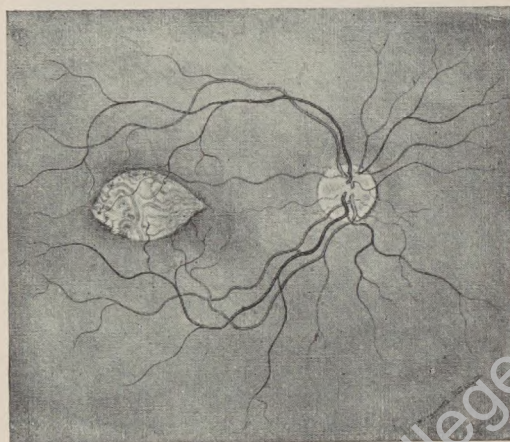

FIG. 137.—Macular coloboma (compare with Fig. 135.).

The term *scleroticchoroiditis posterior* is also applied to this variety of choroidal change, just as *anterior scleroticchoroiditis* is the name given to the inflammatory affection which attacks circumscribed portions of the anterior part of the choroid, with corresponding portions of the sclerotic, and which, in aggravated instances, may give rise to staphylomatous bulging and gradual loss of vision by opacity of the vitreous and cornea (see page 370).

Semiatrophic and *atrophic crescents* (often inaccurately called "conus") also appear at the outer margin of the disc in astig-

matic eyes, and in eyes undergoing change owing to the distention of their coats from too close work, aggravated by imperfectly or improperly corrected errors of refraction.

In the macular region in myopia there may be very decided semi-atrophic or atrophic patches having the general characteristics of the spots already described, and greatly interfering with vision. The process begins in the form of small rents which gradually coalesce into an atrophic patch. In like manner this area may be involved by a hemorrhage in progressive myopia, which after absorption leaves impaired vision, owing to the damage to the overlying retina. The vessels of the

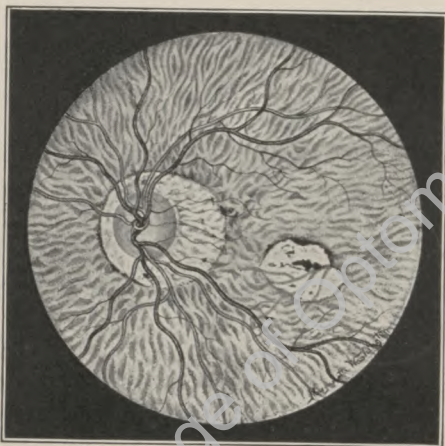

FIG. 138.—Myopic choroiditis. The cut illustrates posterior staphyloma—the white area surrounding the nerve; atrophic choroiditis in the macula—the white patch bordered by pigment in the central part; and general exposure of the choroidal vessels by absorption of the retinal pigment epithelium.

choroid are exposed by maceration and absorption of the retinal pigment epithelium, causing the appearance described under superficial choroiditis (Fig. 138). (See also page 436).

Suppurative Choroiditis and Iridochoroiditis.—Acute iritis occasionally becomes complicated with inflammation of the choroid (page 387), and a chronic type of iridochoroiditis, which tends to loss of vision and shrinking of the eyeball, has been described (pages 398 and 412).

The present disease, however, is distinguished by a suppur-

Suppurative Choroiditis and Iridochoroiditis 447

ative process between the retina and choroid, which extends into the vitreous, and spreads into the entire uveal tract.

Symptoms.—There are edema of the lids, chemosis of the conjunctiva, haziness of the cornea, inflammation of the iris and ciliary body, and, it may be, hypopyon. If there is sufficient transparency of the media, a mass of exudation may be seen behind the lens in the vitreous, giving rise to a yellowish reflection, when viewed by transmitted light (*pseudoglioma*, *destructive ophthalmitis*, see also page 521). At first the tension may be raised and the anterior chamber is shallow; later the tension is lowered.

In addition to these objective symptoms there are severe brow-pain, tenderness of the globe, loss of vision, and constitutional symptoms, as chill and fever.

The ultimate result depends upon whether the disease remains localized in the uveal tract and vitreous, or spreads to all the tissues of the eyeball. In the former case the inflammatory symptoms subside, the pain lessens, the intraocular tension is lowered, and the eyeball gradually shrinks.

In the latter case the inflammation spreads, the edema of the lids and chemosis of the conjunctiva are intense, the pain severe, and the constitutional symptoms—fever, chills, nausea, and vomiting—are very marked. The inflammation involves Tenon's capsule, and causes protrusion of the globe, which is pressed against the swollen lids until these can scarcely be separated on account of the swelling and edema. Finally, rupture of the sclera or sloughing of the cornea occurs, the purulent matter finds a vent, the pain subsides, and in about six weeks the ball is soft, sightless, shrunken, and free from pain. The second outcome of purulent choroiditis is known as *panophthalmitis*, and the ultimate result is *phthisis bulbi*.

Causes.—*Suppurative choroiditis*, or *iridochoroiditis*, may be caused by the introduction of pathogenic microbes in the same manner as in purulent cyclitis—that is, the infection comes from the outside. It is, in short, an ectogenous infection. Under these circumstances, it may arise as the result of perforating wounds and injuries; operative wounds which have become infected—for example, cataract extraction;

sloughing ulcers and abscesses of the cornea, and prolapse of the iris and thinned cystoid corneal cicatrices.

Suppurative choroiditis may also be caused by embolism from a microbic area, and produces the condition which is known as *metastatic ophthalmitis*. From the etiologic standpoint, following Axenfeld's classification, metastatic ophthalmitis may result from puerperal pyemia, which is its most frequent cause; from surgical pyemia, which includes all cases which arise from injury, operations, and local purulent areas, even when the last-named conditions are non-traumatic, but have an internal origin, and have their situation in the mucous membrane of the digestive, pulmonary, and urinary organs (Groenouw); from cryptogenetic septicopyemia—that is, the point of entrance of the infection has not definitely been determined, and, finally, from infectious diseases, particularly pneumonia, influenza, measles, scarlet fever, diphtheria, and small-pox. The disease may also result from cerebrospinal meningitis, basic meningitis, dysentery, bronchitis, whooping-cough, inflammation of the umbilical vein, and thrombosis of the orbital veins. It may be bilateral or unilateral, and the puerperal cases usually develop during the first two weeks of the disease, but may be detained until the seventh week. Ulcerative endocarditis is a frequent complicating factor.

Pathology.—Examination of eyes in which suppurative choroiditis has occurred shows the presence of a thick purulent infiltration of the choroid, involvement of the overlying retina, and sometimes conversion of the entire vitreous into a purulent material. In the metastatic variety of the affection the septic masses enter into the capillaries of the eye. Sometimes the retina is exclusively, or, at least, first affected; later, the uveal tract is also involved.

Fuchs's investigations of the anatomic changes in inflammation of the choroid and those which result from infection of the vitreous indicate that the inflammation spreads to the inner lining of the vitreous, especially to the *pars ciliaris retinae* and to the retina itself. Purulent retinitis results, and the choroid is seriously involved where the inflamed retina re-

Suppurative Choroiditis and Iridochoroiditis 449

mains in contact with it. To this process he gives the name *endophthalmitis septica*.

Streptococci, staphylococci, and sometimes Fraenkel-Weichselbaum pneumococci have been found, and in many cases of panophthalmitis, not necessarily metastatic in origin, special bacilli are present, some of which have been determined to have pathogenic significance. This is particularly true after injuries of the eye, and in a number of instances those organisms have been found to which Haab has given the name *panophthalmitis bacilli*, and which belong to the group of the "hay bacilli."

Prognosis.—This is most unfavorable, and almost invariably blindness with shrunken eyeball is the result of the inflammation. A few cases of recovery from suppurative iridochoroiditis following cerebrospinal meningitis have been recorded. The termination of destructive ophthalmitis in children is usually not fatal, but a few deaths have occurred, generally from meningitis (see also page 521). In bilateral cases of puerperal metastatic ophthalmitis the mortality is exceedingly high, only a few authentic cases of recovery being on record.

Treatment.—In the early stages antiphlogistic treatment may be of service in robust cases—blood-letting from the temple, a sedative fever mixture, with sufficient morphia to relieve pain, and locally, frequently changed ice compresses. In later stages hot fomentations are better, a square of lint, soaked in heated bichlorid solution, being applied to the eye; and internally, opium and quinin in full doses are indicated. If there is much pain before spontaneous rupture has occurred, a free incision into the sclerotic will bring relief. The methods of treatment to prevent the spread of septic processes after injury have been described on page 377.

Surgeons differ in regard to the advisability of enucleating the globe during the acute stages of panophthalmitis, some operators declining to perform excision under such circumstances, in the belief that meningitis is liable to follow, while others do not recognize this danger.

The author does not hesitate to enucleate an eyeball in which there is suppuration if the surrounding orbital tissues are not yet involved in the process; but agrees with Pooley

that where the process has reached a great height, where there is purulent infiltration of the orbital tissues, and where the affection has begun posteriorly, as in some varieties of septic iridochoroiditis, the operation of enucleation is surrounded by dangers. In a certain number of cases it has been



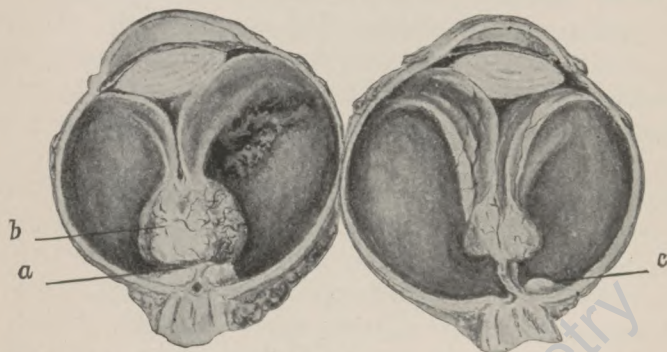

FIG. 139.—Leukosarcoma of choroid, showing at (a) constriction which marks where choroidal capsule was ruptured and where retina became adherent, being pushed forward with growth of upper part of tumor (b), which assumes a mushroom shape. At (c) choroidal origin of growth is seen.

followed by meningitis. Therefore under these conditions evisceration is preferred. But even after evisceration there may be a great accumulation of inflammatory products behind the scleral cup, and to these a vent must be given.

Tumors of the Choroid.—The most frequent neoplasm of the uveal tract, and, for the present purposes of description, of the choroid, is *sarcoma*. Most commonly it appears as a pigmented growth (*melanosarcoma*); more rarely (one in eight, according to W. C. Rockliffe) without pigment (*leukosarcoma*).

Sarcoma of the choroid, according to E. Pawel, is most frequent between the ages of fifty and sixty. A good many cases, however, occur at an earlier period than this, but the disease is rare under the twentieth year. Men are more frequently affected than women, and the left eye, according to some statistics, is more apt to be involved than its fellow.

Pathology.—The growth usually is circumscribed, and has a spheroid form as long as the choroidal capsule remains unbroken. Sometimes it assumes a cake-like shape, and occa-

sionally the form of a mushroom. Rarely, there is diffuse sarcomatous infiltration of the choroid.

Sarcoma of the choroid is almost invariably a primary

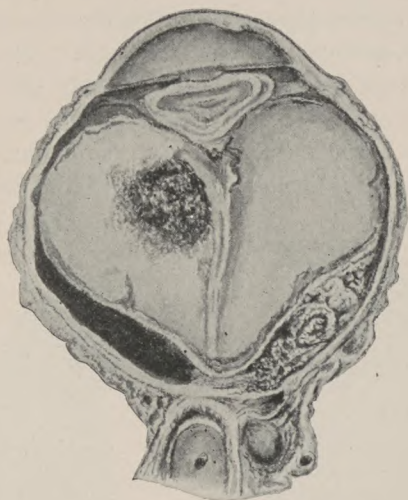

FIG. 140.—Macroscopic appearance of a pigmented choroidal sarcoma—flattened growth or so-called cake-like form. One extrascleral nodule.

growth; but the choroidal coat may be, though very rarely, affected by a metastasis occurring from a tumor in some other portion of the body—for example, the mediastinum (A. V. Meigs and the author).

The tumor develops from the outer layers of the choroid, and grows inward, detaching the retina. The cells are round or spindle formed, or occasionally of a large endothelioid type, when they develop from the endothelial linings of the lymph-spaces. They are usually pigmented, the density of the pigmentation depending upon the participation of the choroidal stroma cells in the proliferative process. Usually there are many broad vessels, around which the cells may be grouped. In the second stage secondary glaucoma occurs, and occasionally plastic iridocyclitis appears and results in atrophy of the globe. A tumor may grow in a phthisical eye, and, as Leber has pointed out, an eye which is the seat of a

growth may become phthisical and the tumor itself cease to grow for a time. Coppez divides the primary new growths of the choroid into—(1) *Interfascicular endotheliomas* which develop from the *endothelial* cells of the lymph-spaces; (2) *peritheliomas* (angiosarcomas) which arise from the perithelial cells of the blood-vessels; (3) *sarcomas* of various characters which grow from the proper cells of the choroid and the adventitia of the blood-vessels. *Alveolar sarcomas*, also called endotheliomas or intravascular angiosarcomas, are rare as compared with perivascular sarcomas of the choroid. It is

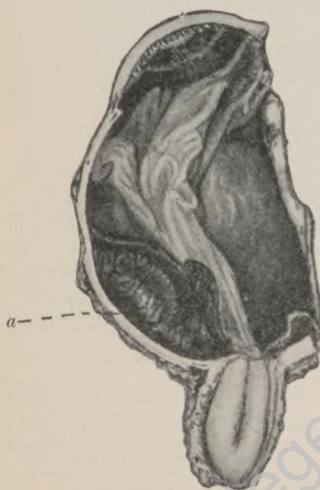

FIG. 141.—Pigmented sarcoma at (a); retina detached and folded.

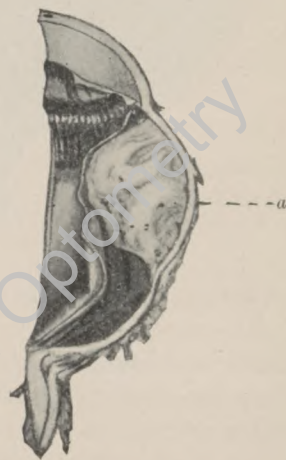

FIG. 142.—Lencosarcoma at (a); retina detached.

probable that in these alveolar forms the greater mass of the tumor is formed by the proliferation of endothelial cells.

Diffuse sarcomas of the choroid are classified by Parsons into two subgroups—*flat sarcomas* and *ring sarcomas*. They are characterized by an infiltrating tendency, as opposed to the formation of a definite tumor. They exhibit large round or polygonal cells, alveolar or plexiform arrangement, hyaline and myxomatous degeneration, and extension along the perivascular lymph-spaces. According to Parsons, they should be considered as endotheliomas, and they spring from the

lining cells and proliferate in the spaces which they line. The onset of glaucoma is early in diffuse sarcoma.

Parsons has also called attention to certain *anomalous sarcomas of the choroid* which bear a microscopic similarity to organizing blood-clot and are of comparatively low malignancy. According to him, if they are not excised, they shrink, and represent the tumors before referred to which have been found in phthisical eyes. Destructive hemorrhage may occur in choroidal sarcomas, as has been specially pointed out recently by Verhoeff. Hemorrhages of this character may be responsible for the sudden attacks of glaucoma which are often seen in choroidal sarcoma. Occasionally sarcomas of the choroid may take their origin in *melanomas*, just as they do in the iris and ciliary body. A good example of such an origin has recently been reported by the author and E. A. Shumway.

Symptoms.—The life history of a sarcoma of the choroid has been divided by systematic writers into four periods: The first, the quiet period; the second, the inflammatory period; the third, the extra-ocular period, or that stage when the growth bursts through the scleral boundary; and fourth, the period of metastasis.

In the *first stage* the disease resembles a detachment of the retina, this membrane being pushed forward by the underlying elevation, the whole being surrounded by a serous effusion. Beneath this retinal covering the brownish mass may sometimes be recognized, covered by irregular choroidal vessels, a point, however, not always ascertainable if the original growth is of the non-pigmented variety. If the growth is situated far forward, it is sometimes possible to examine it by means of oblique illumination through a dilated pupil. There is a corresponding defect in the field of vision, and the sight of the affected eye is diminished in accordance with the situation of the tumor. Should this be peripheral, the central vision at this stage may not be seriously affected. The first stage usually lasts from six to twelve months, but rarely may be prolonged to five years.

In the next period of the history of this growth, or the *inflammatory or glaucomatous stage*, symptoms of increased

tension which depend upon alterations in the angle of the anterior chamber arise: pain in the brow, anesthesia of the cornea, shallowing of the anterior chamber, and dilatation and tortuosity of the perforating episcleral vessels. Ophthalmoscopic examination is no longer possible, the localized detachment of the retina becomes general by increased serous effusion, the lens may become cataractous, and a severe iridocyclitis may be set up.

As the growth continues, the sclera becomes ruptured and the surrounding tissues are involved (*fungus state* or *stage of episcleral tumors*). It may pass backward into the brain, or secondarily affect the optic nerve, but more commonly the last, or *metastatic stage* (*stage of generalization*) develops, when distant organs are attacked by growths of similar histologic character, the liver far more frequently than other organs, but also the spleen, intestines, and even the lungs. Metastasis to the liver need not necessarily be delayed until the tumor has burst, at least visibly, through the scleral boundary. One of the most extensive cases of secondary sarcoma of the liver which has come under the writer's notice was in connection with a small sarcoma of the choroid, in which there was no external manifestation, but in which a few fragments in the orbital tissues appeared to be of suspicious nature after the removal of the eye.

Diagnosis.—It is necessary to differentiate sarcoma of the choroid from glioma of the retina. To this reference will be made in a future section.

In the early stages choroidal sarcoma may be mistaken for idiopathic detachment of the retina and detachment of the choroid. In retinal detachment there is usually a history of sudden onset, and the ophthalmoscope may reveal undulations of the folds of the detached retina with the movements of the eye, vitreous opacities, and signs of choroiditis. Moreover, the field is frequently less sharply defective than in choroidal sarcoma. Parsons, impressed with the fact that early detachment of the retina occurs in many cases of sarcoma of the choroid, urges in all instances of apparently simple detachment of the retina that a most careful search for tumor should

be made by the methods already described, and especially by transillumination of the sclerotic, which Swanzy insists to be a method of diagnosis worthy of more attention than it has received. He advocates the instrument designed by Professor Leber. In general terms, this instrument consists of a small electric lamp enclosed in a metal capsule. The light of the lamp is transmitted along a glass rod, the exposed end of which is placed on the sclerotic of the cocainized eye. If the eye is normal, or even if a ripe cataract is present, the pupil lights with the red glow from the choroid, but if an intra-ocular new growth is present, internal to the spot on which the glass rod is applied, the pupil does not light up, but remains dark. The Sachs lamp may also be employed for transillumination of the eye.

Choroidal detachment is rare, the history is different from that of sarcoma, and the characteristic vessels of the choroid can usually be recognized beneath the vessels of the retina.

Too much reliance cannot be placed upon the tension of the eyeball as a distinguishing sign between sarcoma and retinal detachment, because intra-ocular tension may be unaltered in each instance, although, as C. Devereux Marshall has shown, it is probably never diminished (as it often is in retinal detachment) in undoubted cases of choroidal sarcoma, while it may be reduced in cases of sarcoma of the ciliary body.

In the stage of increased pressure the disease is to be distinguished from glaucoma by observing the suddenness of the onset of inflammatory symptoms—in the latter disease without antecedent history of poor vision—and the fact that in the glaucomatous eye there are remissions in the acute symptoms, and that the tension is somewhat amenable to the myotics.

Prognosis.—Removal of an eye for choroidal sarcoma results in a cure in from 25 to 30 per cent. of the cases, although statistics on this point vary greatly. Hirschberg's recently published statistics may be briefly summarized as follows: Local recurrence, 2.5 per cent.; metastasis, 41.5 per cent.; cure, 56 per cent. He points out that statistics show a steady improvement in so far as permanent recovery after

enucleation for sarcoma of the choroid is concerned. His own earlier operations yielded only 25 per cent. of recoveries. Metastasis to internal organs is the most usual cause of death and generally takes place within two years after operation. The stage at which enucleation is performed does not certainly influence the occurrence of metastasis; indeed, Pawel declares that metastases are relatively more frequent after early enucleations. Nevertheless, as Hirschberg maintains, operation at the very earliest stage should be urged. It is usually stated that very vascular and round-celled sarcomas are more fatal than other varieties. Prognosis is better in young, than in aged, subjects. Local recurrence is much less frequent than metastasis; it is prevented by prompt removal of the eye. If there is no recurrence or metastasis within four years after enucleation of the eye, this complication becomes unlikely, although exceptions to this rule have occurred, and metastasis has been noted even after seven years.

Treatment.—From what has been said it is evident that the only treatment is prompt enucleation. The optic nerve should be severed as far back in the orbit as is possible. It may be necessary to remove the entire contents of the orbit.

Rare forms of tumor of the choroid are the following: *Cavernous angioma*, *telangiectatic sarcoma*, *adenoma*, and *enchondroma*.

Carcinoma of the Choroid.—About 50 cases have been reported, 7 being bilateral. Of the unilateral cases, 13 were of the left eye. The tumor is of rapid development and generally appears as a flat growth in the neighborhood of the macula. In the majority of instances it represents a metastasis from a carcinoma of the mammary gland; the primary neoplasm has also been situated in the lungs, pleura, stomach, liver and thyroid.

Tubercle of the Choroid.—Tubercles appear in the choroid as yellowish-white spots, varying in size from 1 to 1.5 mm., occasionally larger, and usually, though not necessarily, associated with similar growths in the meninges. Repeated examination is required for their detection, and even then they

may escape observation, owing to their diminutive size ("choroidal dust"). They have been frequently found in post-mortem examinations.

Tubercles, known as miliary tubercles, are distinguished chiefly by their color, which has been described as of a dull, yellowish-white in the center, encircled by an ill-defined rose-colored area (Horner). Usually there are no pigmentary changes in the immediate neighborhood, but pigment bodies may surround the nodules, if they are prominent (Bach). They are situated usually near the optic disc or in the macular region, and vary in number from three to six, or many more.

Instead of the miliary growth, a single large *tubercular tumor* may appear and progress, producing the same destructive changes as a sarcoma. It may be associated with a similar one in the brain.¹ According to Zur Nedden, the age of patients suffering from tubercular tumor of the choroid has varied between one and a half and sixty-two years, although the age of childhood has furnished by far the greatest percentage. The condition must be differentiated from glioma of the retina in the young and sarcoma of the choroid in adults. The evolution of conglomerate tubercle of the choroid is usually more rapid than that of tumor. Scleral involvement and perforation generally occur early in the disease. Choroidal tuberculosis is rarely primary. Other signs of tuberculosis will usually be found in the general system.

Treatment.—Miliary tubercles of the choroid do not require any treatment directed to the eye itself, the vision of which may not be seriously affected. If a single large choroidal tumor were recognized, and the patient's general condition permitted it, enucleation to avert general tuberculosis would seem to be a proper procedure. Instead of surgical procedures, injections of tuberculin (T. R.) have been employed by von Hippel and others with encouraging results.

¹ *Chronic choroidal tuberculosis* is characterized by optic neuritis, optic atrophy, hemorrhages (tuberculous inflammation), and a diffuse, yellowish-white discoloration, occupying a considerable area of the eye-ground, within which are round, yellowish-white spots. Michel describes tuberculous granulation tumors of the choroid, which begin with the appearance of retinal detachment, and later cause abscess in the vitreous and shrinking of the eye.

Injuries of the Choroid.—Wounds of the Choroid.—

Necessarily in a perforating wound of the sclera, the choroid is also lacerated or incised, and no description other than that already given in this connection is required.

Foreign Bodies in the Choroid.—A penetrating foreign



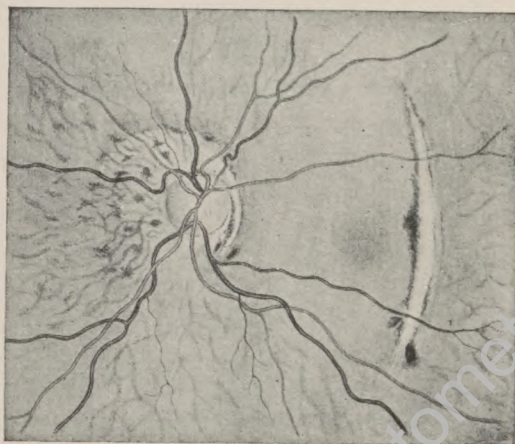

FIG. 143.—Rupture of the choroid (from a patient under the care of Dr. Randall in the Children's Hospital).

body may lodge in the choroid, and then the treatment described on page 373 is applicable.

Rupture of the Choroid.—The most important injury to which the choroid is subject, and which follows a blow upon the eye, is rupture. This generally manifests itself in a sickle-shaped crescent, commonly on the temporal side of the disc, rarely on the nasal side, and which very seldom extends in a horizontal direction. The rupture may be single or multiple, and sometimes is composed of several branches. The immediate effect of the blow is a hemorrhage preventing distinct observation. When this has disappeared, the fissure is evident to the ophthalmoscope as a yellowish-white stripe bordered with some disturbed pigment (Fig. 143).

The ruptures usually run concentrically with the papilla.

They may be either complete or incomplete, and may, or may not, be associated with breakage of the overlying retina. In rupture confined to the choroid, the retinal vessels pass

over it. If the retina has also given way there is apt to be more hemorrhage than without such accident, and no retinal vessels are observed crossing the choroidal separation. Associated with choroidal rupture there may be a rupture of the sphincter of the iris (Duane and the author).

The ultimate effect on vision depends upon the size and situation of the rupture. At first there is very considerable disturbance of sight, partly due to effusion, and partly to injury of the iris, sometimes associated with blood in the anterior chamber. This slowly clears away, and very good vision may result, provided the change in the eye-ground has not been extensive. A deterioration of vision may occur a long time after such an injury, owing to secondary changes in the optic nerve.

Treatment.—The pupil should be dilated with atropin; if there is much pain, a leech or two should be applied to the temple, a pressure bandage adjusted, and the patient put to bed. These measures suffice to encourage the absorption both of the blood and of the serous effusion.

Hemorrhage into the Choroid.—In the section on unclassified forms of choroidal disease, variously shaped hemorrhages which appear in this membrane, and which by absorption give rise to atrophic spots, have been described. In like manner there may be hemorrhage from the choroid, the result of a blow. A choroidal hemorrhage may be distinguished from one situated in the retina by noticing the more diffuse character of the extravasation and the fact that the retinal vessels pass over it, but the diagnosis is difficult.

Detachment of the Choroid.—This is a rare condition. It may be idiopathic or traumatic, partial or complete. The detachment may be caused by blood, serum, a layer of lymph, or a new growth. Cases following cataract extraction have been reported.

Ossification of the Choroid.—This is occasionally found in eyes long blind and shrunk from destructive iridochoroiditis. The formation of bone occurs in the inflammatory tissue, and may be recognized by palpation in the form of an irregu-

lar plate, spicule, or complete shell. Calcareous degeneration is common in eyes of this character. The eyeball should be enucleated.

Atrophy of the eyeball is a condition characterized by diminution in the size of, and alteration of the shape of, the globe, caused by contraction of inflammatory exudates—for example, those formed in the uveal tract. It should be sharply distinguished, according to Fuchs, from *phthisis bulbi*, which results from a suppurative inflammation (see page 447) and is associated with rupture of the sclera and partial evacuation of the ocular contents. The former may give rise to sympathetic irritation; the latter usually, but not always, is harmless.

Essential phthisis bulbi (*ophthalmomalacia*) is the name applied to a condition of the eye characterized by hypotony (softening) and diminution in its size which is unrelated to inflammation. There may be photophobia, pain, myosis, and partial ptosis. An intermittent variety has been described. It may follow injury and be connected with disease of the sympathetic.

CHAPTER XII.

GLAUCOMA.

Glaucoma is the name applied to several varieties of a disease of which increased intra-ocular tension is the most characteristic sign.

Varieties of Glaucoma.—Systematic writers are accustomed to divide glaucoma into (1) *primary glaucoma*, or that form which arises independently of clinically evident antecedent disease of the eye, and (2) *secondary glaucoma*, or that form which occurs as the sequel of a pre-existing ocular disease, often an inflammation of the uveal tract.

The primary variety of this disease has been divided into (1) *acute congestive glaucoma* (acute inflammatory glaucoma); (2) *subacute congestive glaucoma* ("glaucoma irritatif," chronic inflammatory or congestive glaucoma); (3) *chronic non-congestive glaucoma* (simple glaucoma, glaucoma simplex, chronic non-inflammatory glaucoma).

For clinical purposes it is convenient to retain these varieties of glaucoma and their descriptive names, but it should be distinctly remembered that in a certain sense the divisions are artificial, because an acute glaucoma may cease to have its congestive character and take on the signs which are ordinarily supposed to indicate the chronic variety of the disease, and the so-called glaucoma simplex may at any stage of its career develop symptoms of an acute progress, and lose its non-inflammatory or, more accurately, non-congestive character.

Symptoms.—The following is a syllabus of the symptoms common to the disease glaucoma, although all of these symptoms are not constantly present in each variety.

1. *Rise in intra-ocular tension*, or increased hardness of the eyeball, varying from T? ("stiffened sclera") to T + 3 ("stony hardness"). In the former a positive rise of tension may be

doubtful, the sclera simply presenting more than the usual resistance to the palpating finger; in the latter, firm pressure fails to produce impression. Intermediate degrees are $T + 1$ and $T + 2$.

This increased hardness of the eyeball may be measured by an instrument known as a *tonometer*, but in practice is estimated by palpating the globe with the finger-tips in the manner described on page 107.

2. *Change in the Size and Shape of the Pupil and Mobility of the Iris.*—The pupil may be round, oval, or egg-shaped, semi-dilated, or expanded to its fullest limit; the iris sluggish in movement, or entirely inactive. In simple glaucoma abnormal pupillary symptoms may be absent.

The pupillary space sometimes transmits a greenish reflex (hence the name given by the older writers) from the surface of the lens. The dilatation of the pupil is explained by paresis of the ciliary nerves or by constriction of the vessels of the iris.

3. *Loss of the Transparency of the Cornea.*—The cornea somewhat resembles the appearance of glass, the surface of which has been dulled by being breathed upon. This haziness is marked in the congestive types of glaucoma, but is absent or only slightly present in the simple varieties. If the cornea is carefully examined, the cloudiness will be found more decided in the center, and will resolve itself into very numerous closely aggregated points, the whole presenting a stippled or "needle-stuck" appearance. Iritis and iridochoroiditis may produce a similar appearance (Schweigger). The condition has been attributed to an edema of the cornea. Loss of corneal transparency with increased intra-ocular tension, such as may be caused, for example, by external pressure on the eye, may be due, according to v. Fleishl, to the corneal fibers becoming doubly refracting.

4. *Change in the Depth of the Anterior Chamber.*—This symptom varies from an almost imperceptible shallowing to a complete obliteration. While it is not customary to divide the various grades of narrowing of the anterior chamber into degrees, as has been done with tension, such a division might

include doubtful loss of depth, moderate loss, great narrowing, and complete obliteration. During the course of glaucoma the lens system and peripheral portion of the iris are pushed forward, and this causes the depreciation in the depth of the anterior chamber.

5. *Change in the Normal Appearance of the Iris and Turbidity of the Aqueous and Vitreous.*—The same edema which affects the cornea may also cause loss in the characteristic markings of the iris, so that its pattern becomes indistinct, especially in congestive forms of glaucoma. The veins of the iris may be dilated and tortuous; small hemorrhages are sometimes visible. Opacities in the media also are liable to form, and the lens itself may become cataractous.

6. *Alterations in the Conjunctival and Episcleral Vessels.*—In acute glaucoma there are usually general hyperemia and often edema of the conjunctiva, but in chronic inflammatory and sometimes even in simple glaucoma, there are marked enlargement and tortuosity of the episcleral venous branches (System II., page 58).

7. *The Excavation of the Nerve-head and the Surrounding Yellowish "Halo," or "Glaucomatous Ring."*—Under the influence of the increased intra-ocular pressure, the most impressionable portion of the eye—the intra-ocular end of the optic nerve—gives way, and the glaucomatous cup is produced. According to Knies, congestion and edema of the nerve-head precede cupping, and according to Brailey and Edmunds, actual neuritis appears in advance of increased tension. The author and Gasparini have seen glaucomatous excavation of the papilla follow retrobulbar neuritis. Wahlfors denies that increased intra-ocular tension alone is sufficient to cause cupping of the nerve-head, inasmuch as it requires a pressure of 135 mm. of mercury to produce such an excavation, and in glaucoma the rise rarely exceeds 100 mm. According to him, atrophy of the choroid is an important factor in this respect, because the resistance of the lamina cribrosa is thus reduced, owing to interference with the vessel-bearing tracts which pass from the surrounding choroid into the nerve-trunk and branch in the anterior layers of the lamina.

The cupping of the optic disc is seen with the ophthalmoscope, and its depth is measured according to the directions given on page 133. It is also recognized by employing the *parallax test* with the indirect method as follows: The optic nerve is found in the usual manner by the inverted image, and the object lens moved from side to side. The entire eyeground apparently moves with the motions of the lens, and the bottom of the excavation also seems to move in the same direction, but at a much slower rate. The contrast in the rate

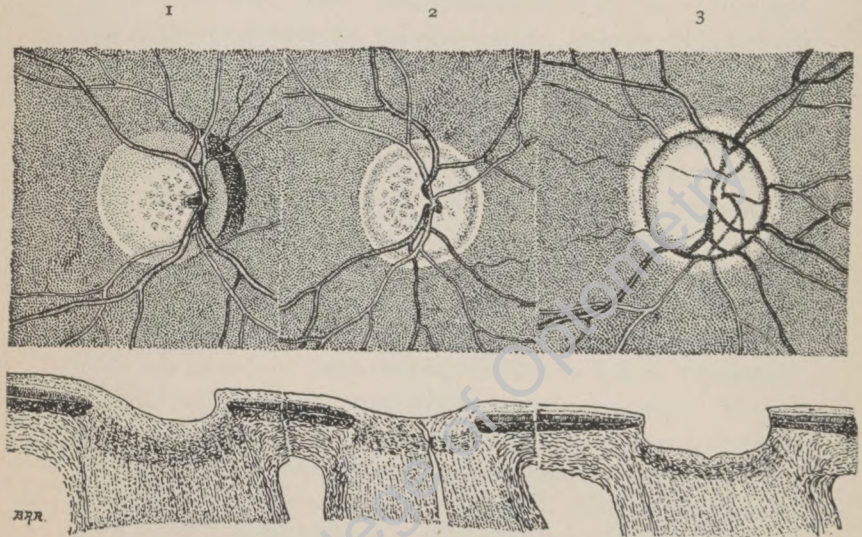

FIG. 144.—Excavations in nerve-head: (1) Physiologic, (2) atrophic, and (3) glaucomatous excavations (Randall).

of the two movements is in a direct ratio with the depth of the excavation.

The cup varies from one beginning to be pathologic to a fully formed excavation. In the latter instance the excavation is complete to the scleral margin, and its edges are abrupt; the vessels are crowded to the nasal side, bend sharply over the margin, and are lost to view behind the border of the cup, reappearing in fainter color at its bottom.

The papilla is encircled by a yellowish ring due to atrophy of the surrounding choroid.

It is important to distinguish between a large physiologic cup, an excavation due to atrophy of the optic nerve, and the glaucomatous cup. A physiologic excavation is partial and formed in a normally tinted nerve-head; an atrophic excavation is complete, shallow, and formed in a nerve-head of abnormal whiteness, owing to its loss of capillarity; and a glaucomatous excavation is complete, deep, and often of greenish hue. The microscopic appearances of a nerve-head containing a deep glaucoma cup are shown in Fig. 145 (consult also Fig. 144).

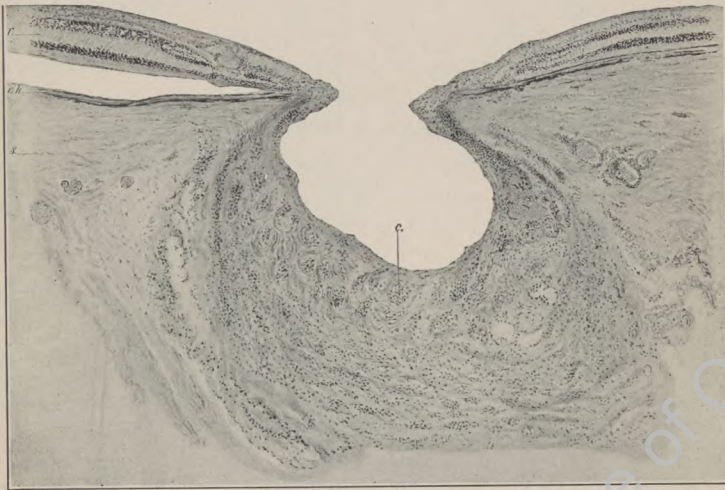

FIG. 145.—Section of optic nerve-head containing a deep glaucomatous excavation, the so-called kettle-shaped excavation: *r*, Retina; *ch*, choroid; *s*, sclera; *c*, cup, or excavation, pushing back lamina cribrosa.

The descriptions thus far given apply to typical forms of each variety of excavation. Sometimes it is a matter of considerable difficulty to decide between them, especially between an atrophic and a glaucomatous excavation when the latter is shallow; or between a physiologic excavation and glaucoma, when the former is associated with primary optic nerve atrophy (Schweigger). A diagnosis must then be based upon an examination of the other symptoms, particularly the field of vision.

8. *Vessel Pulsation on the Surface of the Disc.*—(a) The

Veins.—There is often marked venous pulse, especially at the dark knuckles of the veins as they bend over the margin of the excavation, but this is a common ophthalmoscopic appearance in healthy eyes (page 126), and hence cannot be utilized as a diagnostic symptom.

(*b*) *The Arteries.*—Pulsation of the arteries is a rare appearance except in aortic regurgitation, and therefore may be regarded as an important indication of increased intra-ocular tension, in high degrees of which it is a striking symptom, the arterial trunks on the surface of the disc showing rapid alternate filling and collapse. It is usually, but not always, confined to the disc. The cause of spontaneous arterial pulsation resides in the resistance to the passage of the blood through the vessels, a resistance which in turn depends partly upon increased tension and partly upon spasmodic contraction of the vessels themselves. In cases of glaucoma in which this pulse is not spontaneously visible, it may be induced by slight pressure upon the globe.

In addition to the *objective* signs of glaucoma just described, certain *subjective* symptoms are more or less constantly present.

1. *Pain.*—In acute attacks the pain is a severe neuralgia of the trigeminal distribution, and often, in violent congestive cases, an intense agony associated with great depression, pallor of the countenance, nausea and vomiting. In subacute attacks there is a less marked similarly located pain. In chronic cases there may be only a general feeling of discomfort, a sense of fullness, occasional shoots of neuralgia, or attacks described by the patient as headache.

2. *Alteration in the Sensibility of the Cornea.*—Anesthesia of the cornea, when present, varies from a slight depreciation in its sensitiveness to an entire loss of sensation, as complete as that produced by cocain. Sometimes the anesthesia is not uniform over the surface of the cornea, but exists in spots or segments. It is due to the edema of the structure, which presses upon the filaments of the corneal nerves.

3. *Alterations in Central Visual Acuity.*—This symptom varies considerably, and in chronic cases excellent sharpness of sight may be preserved for a long time. It is important to

PLATE II.



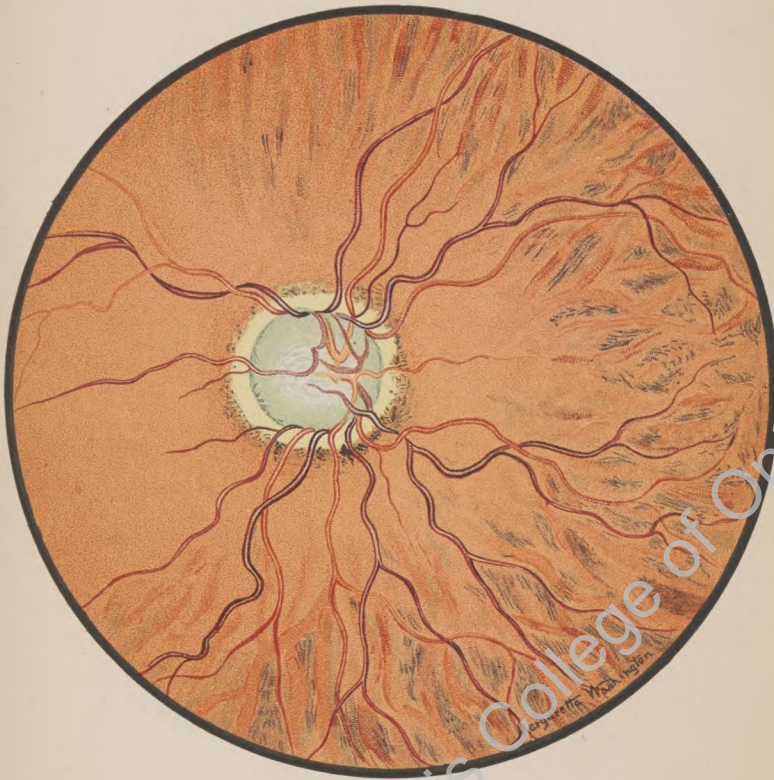

The fundus of an eye with chronic glaucoma.

Digitized by Illinois College of Optometry

remember this, because it is not safe to depend upon central vision as a guide of the rate of progress of a chronic glaucoma. In each attack of subacute glaucoma the vision quickly fails, and gradually is recovered as the attack passes away. Each recurrence leaves a more permanent impression. In acute glaucoma, a characteristic symptom is the sudden loss of vision, which in a few hours may be reduced to a light perception, and in certain malignant types rapidly becomes absolute.

4. *Alteration of the Refractive Power of the Eye and Diminution of the Amplitude of Accommodation.*—The former depends upon the change in the shape of the cornea, and

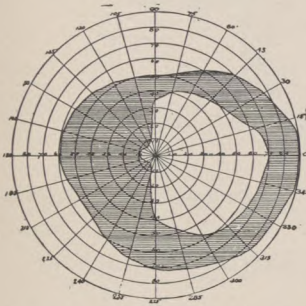

FIG. 146.—Field of vision of right eye in a case of subacute glaucoma. Loss of the nasal half and concentric restriction of the preserved field.

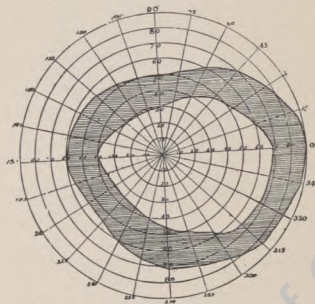

FIG. 147.—Field of vision of right eye in a case of chronic glaucoma, showing concentric restriction of the field.

the latter upon the effect of pressure upon the ciliary nerves. Alterations in the curvature of the cornea tend to produce an astigmatism "contrary to the rule," hence this is an important event in chronic glaucoma and in periods preceding its development. Diminished power of accommodation is evidenced by the desire of patients to change their reading-glasses to such as are stronger than the degree of refractive error or age of life would warrant.

5. *Alteration in Peripheral Vision, or the Field of Vision.*—A careful map of the field of vision in glaucoma is indispensable, and the restrictions present themselves in several forms: (a) The most usual and typical variety is partial or complete loss

of the nasal field or of the upper or lower quadrant of the nasal side; (*b*) concentric restriction of the entire field; (*c*) restriction so constituted that the remaining field assumes an oval or trowel shape; (*d*) sectional defects, often of the supero-

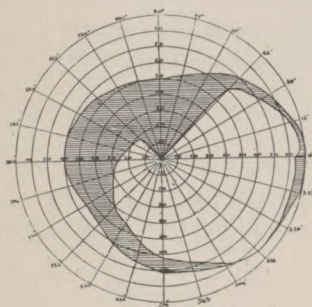

FIG. 148.—Field of vision in right eye in case of chronic glaucoma, showing sectional defect (supero-nasal quadrant).

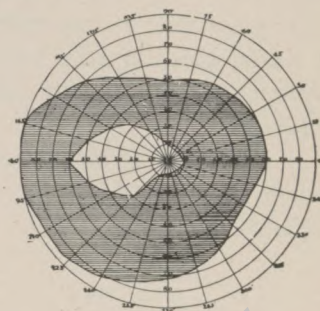

FIG. 149.—Field of vision of left eye in chronic glaucoma. Trowel-shaped patch preserved chiefly on the temporal side.

nasal area; (*e*) loss of the entire field except a patch on the temporal side; (*f*) the formation of scotomas, which may be central, paracentral, annular, or peripheral (Figs. 146–154).

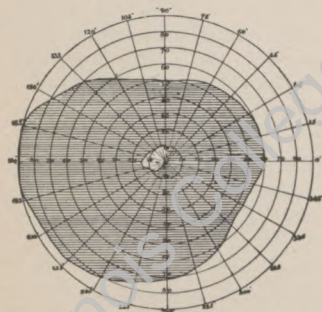

FIG. 150.—From the same case as Fig. 149, six months later; only a small patch of preserved field on the temporal side.

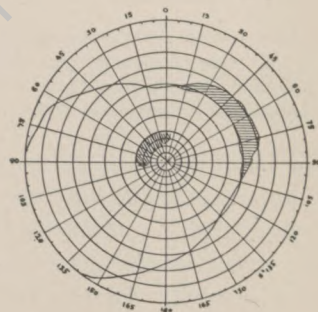

FIG. 151.—Just beginning contraction of nasal field; scotoma extending from blind spot in a semi-circular manner upward and inward.

The contraction of the color-fields is usually proportionate to that of the form-field, but this rule meets with exceptions. Under the influence of operative measures or myotics very

decided improvement in the extent of the visual field may take place.

The tendency of the visual field is to contract progressively as the disease advances, and finally all portions are obliterated except a small part upon the temporal side, which also disappears in the ultimate blindness (consult Fig. 150).

The contraction of the field of vision is an important index of the rate of progress in glaucoma, more important than de-

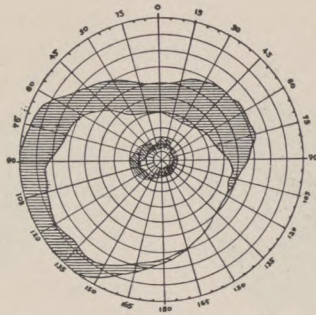

FIG. 152.—Annular scotoma in chronic glaucoma; moderate contraction of the peripheral field.

preciation of central vision; but it is not sufficient to trust to the periphery of the field for information. A search for *scotomas* is imperative. There is no difficulty in finding them, either by the method suggested by Bjerrum (page 101) or by ordinary perimetric methods, when care is taken to investigate each meridian and suitable test-objects are employed under varying degrees of illumination. Doubtless, as Bjerrum has pointed out, these scotomas are the result of the destruction of the fibers of the papilla at the margin or sides of the excavation, but sometimes they are to be accounted for by alterations in the inner retinal layers. They are topographically different from those which occur in simple optic nerve atrophy, and may be utilized as a differential test between the two conditions, as Bjerrum has already suggested. This writer believes, and his observations have been confirmed by Meisling, that these scotomas are peculiar in that they spread over the periphery in all directions, sometimes more in one

direction than in another, except outward, where they never pass beyond the blind spot. In other words, the defective area, wherever situated, is in direct continuity with the blind spot. The author has not always found this direct continuity, but the scotomas are certainly very commonly present. They are often the forerunners of subsequent defects in the peripheral visual field (Figs. 153, 154). The field of vision is not normal because its periphery has its full extent. No field is mapped until each meridian has been examined from fixation

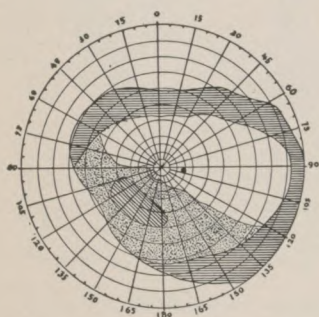

FIG. 153.—Visual field of right eye in chronic glaucoma, showing the mechanism of the loss of the lower and inner portion of the field, preceded by a scotoma, which gradually extends. Scotoma represented by parallel lines; area of dull vision which subsequently is completely lost, by dots.

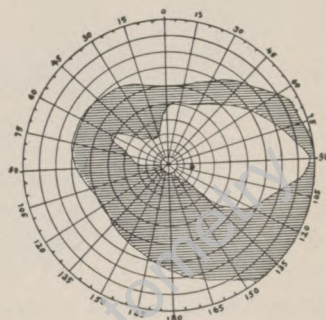

FIG. 154.—Later stage of Fig. 153. The scotoma has extended, and the area of the visual field in which sight was only dulled, and which is represented by dots in the preceding figure, has become completely dark.

point to periphery when dealing with cases of chronic glaucoma.

6. *Iridescent Vision*.—This consists of a definite ring surrounding artificial lights, which thus become invested with a colored halo ("halo vision"). First there is a dark band, followed by a concentric zone of prismatic colors, violet within and red without.

This phenomenon has been attributed to various causes depending upon physiologic or physical effects. Experimental evidence tends to support the opinion that the cause resides

in the cornea, and depends on alterations in its epithelium, the result of exaggerated pressure.¹

Subjective sensations of light are experienced at times by totally blind glaucomatous patients. The explanation is probably a mechanical one, and the sensation depends upon a dragging on the retina. In one case noted by the writer, both eyes being blind from glaucoma, the patient declared "all things seemed to be a sea of red fire."

The clinical varieties of glaucoma may now be described.

1. Acute Glaucoma (*Inflammatory or Congestive Glaucoma*).—This type of the disease is suitably divided into two stages:

(a) **Period of Incubation, or Prodromal Stage.**—This is characterized by sudden failure in the amplitude of accommodation, with a desire to resort to stronger reading-glasses; temporary obscurations of vision, either dim vision or quite complete loss of sight, lasting for many minutes; attacks of foggy vision, due to increased intra-ocular tension, all things apparently being invested with a haze; and the phenomena of colored halos around artificial lights. There may be some periorbital pain, the pupil is slightly dilated, and the cornea and the aqueous humor faintly turbid. The appearance of the optic nerve at this stage is not characteristic.

These prodromes bear some relation to emotional excitement and insomnia, and may occur when the head is congested, or after a full meal. After the eye regains its natural state, in a week or two the symptoms may reappear, again to subside and to be replaced by a fresh exacerbation or a true "glaucomatous attack." The incipient period of glaucoma may last one or more years.

(b) **Period of Attack, or the "Glaucomatous Attack."**—This commonly begins during the latter part of the night, sometimes having been preceded by prodromes, but some-

¹ According to Schweigger, halo vision occurs in mild attacks of iritis with slight deterioration of vision. It may also be caused by a layer of mucus overspreading the cornea during chronic conjunctivitis. According to Myles Standish, the halo due to mucus has only the outer or red and yellow bands. The presence of blue in the halo may, therefore, be regarded as indicating increased intra-ocular tension.

times without previous warning, and is characterized by violent pain in the head, so severe that it may induce nausea and vomiting. The face may be pallid, the extremities cold, or there may be flushing and general fever. The eyelids are swollen, the conjunctiva injected and sometimes chemotic, the cornea steamy and anesthetic, the pupil semidilated and motionless, the aqueous turbid, and the iris discolored. The tension rises very high, $T + 2$ or $+ 3$, and vision is rapidly lost, often only light-perception remaining, and even this may be abolished. Sometimes the attack is bilateral, or only a few hours elapse before the second eye is attacked. Again the interval between the two eyes may last weeks, months, or even years.

Gradually the symptoms pass away, with the exception of slight impairment in the mobility of the iris, some limitation of the field, and a little rise in tension. Blindness almost never occurs in the first onset. At this time characteristic ophthalmoscopic appearances are not present. After some weeks or months these phenomena reappear. After a number of attacks, examination of the eye-ground during a remission (the fundus is not visible during an attack) may reveal the characteristic cupping, the halo, and the arterial pulse.

If the disease is unchecked, the eye passes into a *glaucomatous state*, with fixed and dilated pupil, discolored iris, greenish reflex from the lens, vitreous opacities, shallow anterior chamber, and hazy cornea. Vision is now gradually destroyed and the eye reaches the *state of absolute glaucoma*, when the ball is stony hard, the iris atrophic, the lens cataractous and pushed forward, the anterior chamber obliterated, the sclera discolored, the episcleral vessels coarsely injected, the cornea opaque, or perhaps ulcerated. Finally, there is disorganization of all the structures of the eyeball, and the sclera gives way with the formation of staphylomas, or the eyeball slowly atrophies as the result of choroiditis, change in the vitreous, and detachment of the retina. Acute glaucoma, instead of pursuing this course, occasionally passes into a chronic inflammatory type.

Glaucoma fulminans is the name applied to an aggravated,

rare form of the acute disease, in which the symptoms may be fully developed in a few hours without a prodromal stage. There is no remission, and the destruction of vision is swift and permanent.

2. Subacute or Chronic Congestive Glaucoma.—

This type may or may not begin with certain prodromal signs already described, or may be the sequel of repeated acute attacks. The eye gradually passes into a stage characterized by the constant presence of a series of symptoms which are often described under the title *chronic inflammatory* or *chronic congestive glaucoma*.

The cornea is deficient in transparency or positively steamy; there are marked tortuosity of the episcleral veins and some discoloration of the scleral tissue; the aqueous humor is turbid and the deeper media present opacities; ophthalmoscopic examination, when it is possible, reveals the cupped disc and pulsating vessels; the tension of the eye is raised; the pupil is semidilated, and the iris sometimes atrophic and sometimes not. Hence two types of chronic inflammatory glaucoma are described, one associated with degenerative changes in the iris and one without such association.

The field of vision is either contracted upon the nasal side or a quadrant of the field is darkened.

During the course of the disease acute or subacute attacks supervene; that is, there are sharp ciliary pain, increased steamingness of the cornea, increased injection of the eyeball, sinking of the vision, exaggeration of the tension, and marked anesthesia of the cornea. The attack then passes away and in a few days or weeks repeats itself. Sometimes instead of a subacute attack of this character, an acute congestive exacerbation occurs, in all respects resembling the disease just described, and like it ending in absolute glaucoma or in degeneration of the tissues of the eye. This disease may last from several months to a year.

3. Chronic Glaucoma or Non-inflammatory Glaucoma (Usually Known as Simple Chronic Glaucoma or Glaucoma Simplex).—

This type of the disease is characterized by an absence of the signs of glaucoma in the anterior aspect of

the eye, at least on ordinary inspection. By careful examination, slight steaminess of the cornea may sometimes be detected, with a little lack of transparency in the aqueous humor. So, too, there may be some undue tortuosity of the perforating branches of the episcleral plexus. In general terms, however, there is an absence of congestive symptoms and there is no pain. The tension of the eyeball is always increased at some period of the disease, but this symptom is not constantly present, or it may be present at one portion of the day and not at another. The depth of the anterior chamber is not materially altered. The chronic simple variety of glaucoma sometimes resembles chronic congestive glaucoma and vice versa. If, according to de Wecker, in the affected eye corneal involvement is made evident by nebulous vision, halos, etc., or, in other words, by irritative attacks, the case ceases to be one of simple glaucoma, and is to be grouped with the chronic congestive types.

Almost without exception both eyes are affected simultaneously or successively; but it is difficult to fix the exact date of the onset of this variety of glaucoma, because of the absence of pronounced prodromal symptoms which precede the other types of this disease.

If both eyes are affected, the one is usually more advanced than the other, and then the pupil will generally be slightly larger on the side of the greater disease. In the later stages a greenish sheen from the pupil is often distinct. The central vision may be good, and in the earlier stages of the disease, after the correction of any refractive error, may reach nearly the normal standard.

The media are clear, and the disease is detected with the ophthalmoscope, by observing the characteristic cup in the nerve-head, the halo surrounding it, and the spontaneous arterial pulse, or its ready development by slight pressure.

The field of vision gives important information, and it assumes one or other of the characteristics described on page 467 (Figs. 146-154). The central color perception is good, and the contraction of the peripheral color perception corresponds with that of the form-field.

Simple chronic glaucoma sometimes assumes a subacute or an acute nature like that already described, but often continues throughout its course without aggressive symptoms, having simply the characters of *optic nerve atrophy with excavation*, from which it should be distinguished by the presence of increased tension. Some authorities—for example, Horstmann—believe that the term “glaucoma simplex” should be rejected, because if the signs of increased intra-ocular tension and even trivial indications of congestion are absent the disease is no longer glaucoma, but a form of optic nerve atrophy with cupping of the disc. If, on the other hand, these symptoms are present, although only in moderate degree, the affection should be classified as a type of chronic congestive glaucoma (see also page 473).

Causes.—(a) *Predisposing Causes.*—Primary glaucoma is rare before the fortieth year; not 1 per cent., according to Priestley Smith, begins earlier than the twentieth year. Of these a few, generally monolateral, are seen in children. Jews and Egyptians are said to be peculiarly liable to the disease. The glaucomatous eye is usually hyperopic, although Priestley Smith's statistics do not indicate a striking preponderance of this refractive state. There is a relation between smallness of the cornea and glaucoma. The average horizontal diameter of the normal cornea is 11.6 mm., of the glaucomatous cornea 11.1 mm. (P. Smith). Story's measurements yield an average of 11.9 mm. A large lens is a predisposing factor, and small eyes, in which the lens may be disproportionately large, are more liable to the disease than normal globes.

(b) *Exciting Causes.*—Glaucoma may be excited in eyes predisposed to the disease by worry, insomnia, bronchitis, arterial sclerosis, heart disease, syphilis, gout, influenza, and neuralgia of the fifth nerve. Sometimes it follows injury and hemorrhage into the uveal tract. Overuse of ametropic or improperly corrected eyes, by causing uveal congestion, may bring on glaucoma in an eye predisposed to the disorder. The influence of strain upon the accommodation is explained by Snellen as follows: In the young eye, during accommodation for a near point, the diameter of the lens is reduced to about

the same extent as that of the contracting ciliary muscle. The circumlental space remains about as wide as it was before, and the zonula remains tense as before. But the conditions are quite different in advanced life, when the elasticity of the lens is lost; the ciliary muscle contracts, but the form and size of the lens remain unchanged. The ciliary process is thereby pressed against the lens and the zonula slackened; hence the necessity of correction of refractive errors as a preventive measure. In a number of instances instillation of mydriatics has caused glaucoma. Acute glaucoma appears to be more frequent in winter than at other seasons of the year (Geisler).

Should a patient between his fiftieth and sixtieth year desire to change his reading-glass frequently, or use one stronger than is suited to his age or the condition of the refraction of his eye, there is reason to apprehend the onset of glaucoma. On the whole, the disease is slightly more common in women than in men. Those symptoms which have been described as prodromes are distinctive in themselves, and acquire an importance greater than any probable predisposition.

Pathogenesis and Pathology.—Three kinds of fluid are recognized within the eyeball: the blood within the blood-vessels, the lymph within the perivascular lymph-channels and the spaces in the uveal tract, and the intra-ocular fluid which is concerned with the nourishment of the vitreous and lens, supplies the aqueous chamber, and which, as was proved by Leber, is secreted by the epithelium of the ciliary body.

The chief stream of the intra-ocular fluid thus secreted proceeds over the lens and through the pupil into the anterior chamber, traverses the latter to reach the angle formed by the junction of the iris and cornea, passes through the meshes of the ligamentum pectinatum, and by diffusion and filtration is taken up by Schlemm's canal. From this canal the greater quantity of the fluid passes into the anterior ciliary veins, a part of it being absorbed and eliminated by the iris (Nuel, Benoit). Only a very small portion of the fluid flows backward through the vitreous and escapes by way of the perivascular lymph-channels in the optic nerve. According to Priestley Smith, it is doubtful if there is any continuous

stream from the vitreous into the aqueous chamber, but the anterior hyaloid membrane and suspensory ligament are easily permeated by it, and in health any excess of fluid in the vitreous chamber escapes by the filtration angle in the manner already described. As Snellen puts it, the pressure of the fluid regulates the outflow, so that when the afflux is increased a compensating increase of the efflux occurs.

The fluids of the aqueous and vitreous chambers are nearly identical in composition and contain about 95 per cent. of water, 1 per cent. of extractives and salts, and a minute quantity of albumin. The intra-ocular pressure, which is equivalent to that of a column of mercury 25 mm. in height, is the same in the vitreous and the aqueous chambers, and preserves the shape and tension of the eyeball. If anything occurs to disturb its regulation, to quote the words of Priestley Smith, "the pressure in the ocular chambers rises above the physiologic limits and we have the complex disturbance of function and structure called glaucoma."

What exactly are the factors potent in disturbing the regulation of pressure has never been satisfactorily determined, and numerous theories have been advanced. The older hypothesis of Von Graefe, who assumed a serous choroiditis, and of Donders, who ascribed the phenomena of increased tension to a hypersecretion, have been abandoned, because it is known that if there is increased secretion of fluid, there is also a compensating outflow.

The theory which has been and is still widely maintained is that one which assumes a diminution in the outflow and, therefore, a retention of fluid (*retention theory*). It obtained proper recognition when Knies and Weber demonstrated that in glaucomatous eyes, with shallow anterior chambers, there is an adhesion of the iris base to the periphery of the cornea, which prevents filtration at the angle of the anterior chamber and causes retention of the intra-ocular fluid (Figs. 155 and 156). This adhesion Knies regarded as an inflammatory process—that is, as a species of anterior iridocyclitis, while Weber considered it to be secondary to the pressure induced by an abnormally swollen ciliary body. The fact that a mydriatic

does harm to an eye predisposed to glaucoma by dilating the pupil, rolling back the iris, and partly closing the filtration angle, and that eserine does good by contracting the pupil and drawing away the iris from this angle, indicates, as Snellen has pointed out, that the explanation of glaucoma is to be found, not in an increase of secretion, but in a disturbance of excretion.

According to Priestley Smith, obstruction of the circumlental space—*i. e.*, the space between the margin of the lens and the surrounding structures—and consequent rise of pressure may follow increased size of the lens due to advancing years, unusual smallness of the ciliary area in hyperopia, or abnormal enlargement of the ciliary processes, and vascular disturbance which congests the uveal tract. It is possible that hypersecretion is sometimes concerned in the onset of glaucoma, and that serosity of the fluids plays a rôle in those forms which present a deep anterior chamber and wide filtration angle; but obstruction at this angle is part of the glaucomatous attack in the vast majority of cases.

Laqueur and other observers think that glaucoma depends upon obstruction of the intra-ocular lymphatics, which find their way out with the vasa vorticosa, owing to rigidity of the sclerotic coat. Brailey describes a chronic inflammation of the ciliary processes and iris periphery, with distention of the vessels, as the earliest lesion in glaucoma. Stilling believes that a hardening of the sclerotic surrounding the papilla, through which he thinks the waste fluid escapes, leads to glaucoma.

Evidently all retention theories assume that the cause of glaucoma depends upon an obstruction to the outflow of liquids from the eye occasioned by an interference with their escape through Fontana's spaces at the filtration angle, or through the perivascular lymph-channels in the posterior part of the eye, or through both of these exits; hence the fluid accumulates, the intra-ocular tension rises, and glaucoma results. In other words, upon the increased tension depend all the disturbances in the eye in this disease.

But this explanation is far from satisfactory to many observers, and certain objections have been advanced. For ex-

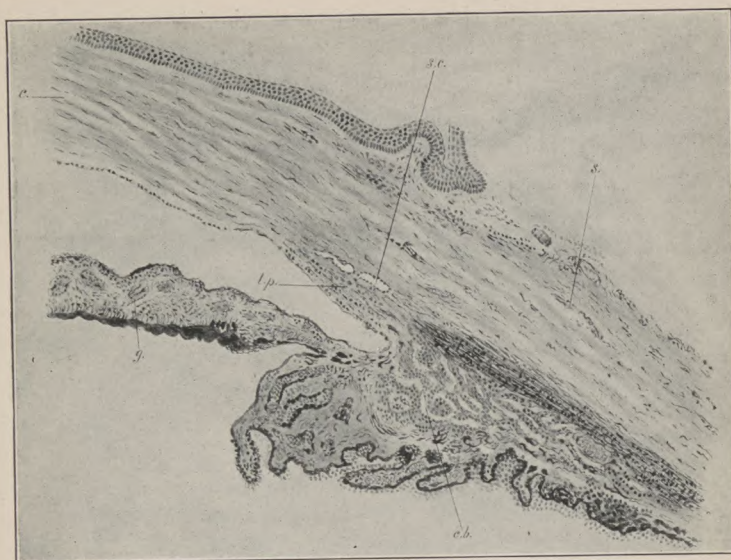

FIG. 155.—Angle of the anterior chamber in a normal eye: *c*, Cornea; *s*, sclera; *i*, iris; *c. b.*, ciliary body; *l. p.*, ligamentum pectinatum; *s. c.*, Schlemm's canal.



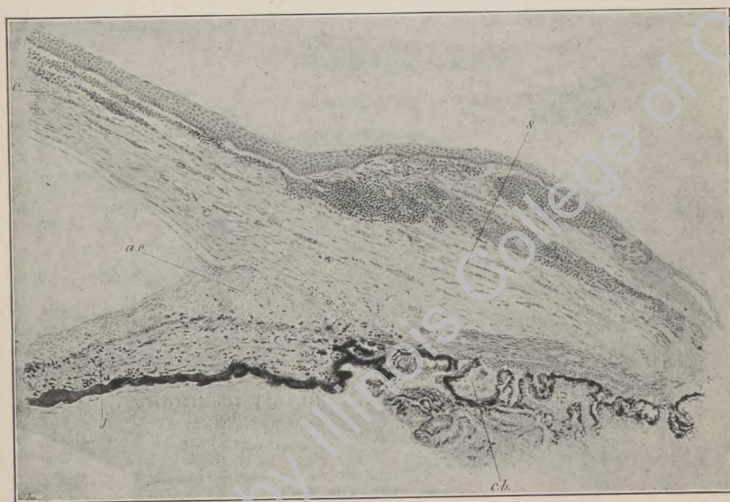

FIG. 156.—Angle of the anterior chamber in long-standing absolute glaucoma: *c*, Cornea; *s*, sclera; *i*, iris; *c. b.*, ciliary body; *a. c.*, angle of chamber closed by adhesive inflammation of the iris base to periphery of cornea, obliterating filtration area.

ample, although adhesion of the root of the iris and blocking of Fontana's spaces is usually present in congestive glaucoma, it does not follow that this condition is the cause of the glaucomatous process; it may as well be, indeed, it is more likely to be, a result of it. Moreover, while it is practically always present in eyes with long-standing glaucoma, it may be absent in fresh cases. But especially is it true that this theory does not satisfactorily explain the mechanism of so-called simple glaucoma, in which increased tension plays an unimportant rôle.

Wahlfors believes that the search for the cause of simple glaucoma must be made in the choroid, and maintains that the primary lesion is an atrophic process in the choriocapillaris, leading to nutritional disturbances in the layer of the rods and cones, whereby the important symptoms of this variety of the disease, diminution of light-sense, defects in the field of vision, and excavation of the nerve-head (see page 463) can be explained. He explains glaucomatous increase of tension by assuming that paralysis of the muscular network of the choroid causes a slowing of the intra-ocular liquids, that the retarded flow permits the deposition of formed elements in the channels of exit, and that, therefore, there is a retention of the liquid; finally, the *venæ vorticosæ* are compressed by reason of the increased tension, and venous stasis is the result. According to the manner and activity with which these factors influence the eye, the various types of glaucoma are produced.

Knies and other writers (page 475), unable to reconcile any of the theories of glaucoma with the so-called simple variety of the disease, incline to separate it from the glaucoma class and place it among diseases of the optic nerve. In the present state of our knowledge, and keeping clearly in view the presence of increased tension, this does not seem advisable. Some authors explain this form of glaucoma by assuming a neuritis which blocks the lymph-channels in the optic nerve and its sheath, and which prevents the removal of effete matters which normally, to slight degree, occurs through these pathways, and thus causes increased tension and excavation. Hence the disease is sometimes called *posterior glaucoma*, to distinguish it from the other variety, *anterior glaucoma*.

W. Zimmerman believes that the primary cause of glaucoma depends upon a difference between the general blood-pressure and that of the eye. Parsons' experiments indicate that intra-ocular tension may *passively* respond to variations in the general blood-pressure, probably due to alterations in the volume of the intra-ocular blood-vessels, but it is uncertain that such passive changes are sufficient to account for glaucomatous attacks when these are apparently produced by excitement or emotion.

The notable increase of the amount of albumin which Uribe Troncoso has found in the aqueous humor of glaucomatous eyes induces him to advance the theory that the symptoms which characterize glaucoma are best explained by its presence. The lesions in the blood-vessels which are found in glaucoma permit the passage of the albumin from the blood, and pathologic variations in the vitreous have also an important bearing on the glaucomatous process. Leber, however, who has recently reviewed Troncoso's work, has been unable to persuade himself that this author's views are correct.

Brown Pusey, experimenting with the increase and decrease of intra-ocular tension which may be induced by varying osmotic pressures, believes that in them resides the explanation of the primary cause of glaucoma.

The *pathogenesis of secondary glaucoma* is easily understood as the conditions which give rise to it—anterior and posterior synechiæ, swelling and dislocation of the crystalline lens, tumors and cysts at the angle of the anterior chamber—readily obstruct the outflow of the intra-ocular fluid and occasion its retention. Moreover, in serous cyclitis (uveitis), in addition to the accumulation of inflammatory cells in Fontana's spaces, there is an excess of secretion, highly charged with albumin, from the inflamed ciliary body. Intra-ocular tumors and hemorrhagic retinitis (thrombosis of the central retinal veins) tend to increase the pressure in the vitreous and thus cause secondary glaucoma.

As already pointed out, the apposition of the periphery of the iris to the cornea in primary glaucoma may at first be unassociated with inflammation; but if the apposition is long

continued, proliferation of the endothelium of Descemet's membrane and the iris takes place and these two layers become adherent. Later the endothelium in large measure disappears, there is a round-celled infiltration of the deeper corneal layers and around Schlemm's canal, the tissue cells proliferate, and the iris becomes firmly bound down at its new position at the corneoscleral junction. In the early stages of acute primary glaucoma the ciliary body and processes are engorged and swollen; later, and in long-standing cases, atrophy and shrinking occur. The changes in the choroid and their relation to the pathogenesis of the disease and the development of the excavation have been described. While there are no characteristic changes, as a rule, in the retina, in advanced cases atrophy of its elements are visible, and endo- and perivascular changes are evident, which may lead to hemorrhage. As already noted, edematous swelling and sometimes actual neuritis precede cupping of the nerve-head. Later there is backward depression of the lamina cribrosa and atrophy of the optic nerve-fibers. Alterations in the intra-scleral passage of the venæ vorticosæ are sometimes discoverable, which depend upon proliferation of the endothelium in this position.

Diagnosis.—It is of the utmost importance that glaucoma should be recognized, if possible, in its very incipency. The most usual prodromal symptoms are a frequent desire to change the reading-glasses, periods of obscuration of vision, and the halos surrounding the lamp-lights.

The glaucomatous attack itself has frequently been mistaken for a "cold in the eye," for iritis,—when the disease has been aggravated by the instillation of atropin, which under almost all circumstances is contraindicated,—for neuralgia and for reflex ocular pain. The condition of the pupil, the diminished depth of the anterior chamber, and the increased tension of the globe are the symptoms which should prevent so fatal an error. As pointed out by Parisotti and Trousseau, *ophthalmic migraine* sometimes simulates glaucoma, inasmuch as it may be associated with increased intra-ocular tension, arterial pulsation in the fundus, and contraction of the visual field.

The differential diagnosis of simple chronic glaucoma and atrophy of the optic nerve has been referred to and presents considerable difficulty. The absence of constant increased tension in the simple form of the disease, or at least its doubtful presence, removes an important diagnostic point. Help may be obtained by observing the visual fields. In glaucoma the color-fields present a restriction corresponding with that of the form fields, while in atrophy the peripheral color vision, especially for red and green, is markedly deficient. The diagnostic value of the shape of the field, and especially of the scotomas, has been described (page 467).

Examination of the light-sense may be made and, if carefully investigated, is important. In glaucoma the "light minimum" is said to be deficient, but the "light difference" not far from normal; in pure optic nerve atrophy there is imperfect ability to distinguish between different intensities of illumination ("light difference"). In other words, according to Samelsohn, the light-perception power in glaucoma is much lessened, while the light-difference power is relatively not greatly interfered with; in optic nerve atrophy the reverse is usually the case. Wahlfors, confirming observations made long ago by Mauthner and Förster, insists that reduction of the light-sense is one of the most frequent symptoms of simple glaucoma, and that night-blindness may first call the patient's attention to his eyes. Moreover, this reduced light-sense may exist for years before the real nature of the disease is evident.

It is an inexcusable error to confound the failing vision of chronic glaucoma with that of cataract, the greenish reflex of the lens, which may be seen in the pupillary space, being mistaken for an opacity of the lens. Eyes have been permitted to pass into blindness, and their possessors deluded with the hope that they were waiting for the ripening of a cataract which never existed. An ophthalmoscopic examination would settle the diagnosis at once.

Prognosis.—Glaucoma does not tend to spontaneous cure, but, if unchecked, to blindness; hence the prognosis is unfavorable if proper treatment cannot be applied. Prognosis also depends upon the type of the disease and the stage of its

development. Other things being equal, uncomplicated acute cases furnish the most reasonable hope of complete cure, and if a technically correct operation can be performed *early*, the result is usually satisfactory. In chronic cases much depends upon the amount of degenerative change in the tissues, and the prognosis must be guided by the state of vision, the extent of the field, and the condition of the iris. The effect of treatment upon the progress of glaucoma is included in the following section:

Treatment.—In most of the cases of glaucoma an operation—by preference, in the opinion of the author, iridectomy—is needed to check the disease.

It may happen, however, that an operation is not at once possible or advisable, and hence the myotics should be quickly and thoroughly used. In the prodromal stage eserin salicylate or sulphate should be employed and will usually relieve the symptoms. In acute cases eserin, in a strength of from $\frac{1}{2}$ to 2 grains to the ounce, acts favorably, and often with surprising rapidity, provided the pupil will contract under its influence. Pilocarpin hydrochlorate in twice this strength may be substituted. Myotics act by drawing the iris away from the filtration angle, and, by contracting the pupil, cause widening of the spaces of Fontana and absorption of the fluid. A drop or two of the selected solution should be instilled every hour or two until relief is obtained; if this does not occur promptly, iridectomy should be performed. Arecolin in 0.5 per cent. solution has also been used; with this drug the author has had no experience. Dionin and adrenalin chlorid have been much used in the treatment of acute glaucoma. The former (in 5 per cent. solution) often acts efficiently as a lymphagogue and analgesic; the latter (1 : 10,000) must be used with caution, as occasionally it increases the intra-ocular tension. It may be added to the solution containing the myotic.

In addition to the use of eserin or pilocarpin during an acute attack the temple may be leeches, warm fomentation applied, and rest and relief from pain secured by the exhibition of morphin and chloral, the latter drug having some

influence in reducing tension. Full doses of salicylate of sodium, however, act more favorably than any other constitutional remedy (Sutphen, Friedenwald); indeed, they are most useful in any form of glaucoma associated with pain.

In chronic inflammatory (subacute) glaucoma eserine (the sulphate or salicylate) or pilocarpin should be employed until it is decided what operation shall be done and when it shall be performed. The other remedies advised in the preceding paragraphs are also useful and should be employed.

In the chronic simple variety of the disease the indications for myotics are not so clear and their action is not so beneficial; nevertheless they should always be used—indeed, in the opinion of some surgeons who deprecate operation in this form of glaucoma, they represent the chief therapeutic measure. The energetic use of eserine causes some irritation of the ciliary body and spasm of accommodation, and, as has been stated, strain upon accommodation predisposes to glaucoma. Hence, if eserine is to be used continuously, it is better not to employ it in a too strong solution—gr. $\frac{1}{24}$ — $\frac{1}{6}$ to fʒj will suffice; pilocarpin in twice this strength is equally efficient and less irritating. *Massage of the eyeball* has been recommended by several authors, and is said to have been followed by improvement in vision and deepening of the anterior chamber.

Iridectomy is the best method of treating acute glaucoma. It should be performed *early*, in the prodromal stage if possible, while the excretory apparatus is still intact and *before the root of the iris is welded to the cornea*. General anesthesia should be induced before its performance, because the high tension of the eyeball somewhat nullifies the action of cocaine. Much depends upon the exact position of the iridectomy, which is difficult of performance on account of the narrow anterior chamber, and no caution should be omitted which will secure perfect quiet on the part of the patient.

In performing iridectomy for the relief of acute glaucoma the following directions should be borne in mind: If a keratome (Fig. 257) is employed, it should be entered through the sclerotic coat 2 mm. from the apparent border of the cornea, and, after the completion of the incision (page 775),

should be slowly withdrawn in order to prevent a sudden gush of aqueous humor, and a too rapid reduction of tension, which might be followed by intra-ocular hemorrhage. If the anterior chamber is shallow the iridectomy is usually more easily performed, and with better results, if a Graefe cataract knife (Fig. 285) is employed in the usual manner (page 801). The excision of the piece of iris should be complete up to the periphery—*i. e.*, up to the ciliary border—and no portion of the excised iris must remain in the angles of the wound. This is a much more important matter than the excision of a large piece of the iris—for example, one-fifth of it—as is usually advised. A comparatively narrow technically correct iridectomy yields much better results than a broad one badly placed and performed. If the tension is very high, preliminary scleral puncture, as advised by Priestley Smith and Gifford, is a useful procedure.

A favorable result may be expected from iridectomy if the tension is lowered; an unfavorable one if this remains high. If there is a sudden rise of tension a short time after the operation, accompanied by severe pain, there is reason to suspect intra-ocular hemorrhage.

The cutting of the iris is often followed by an extensive hemorrhage into the anterior chamber. A prolonged effort to get rid of this blood should not be made lest the trituration produce cataract. The blood will absorb, although it may take many days and even weeks before this is entirely accomplished.

The reforming of the anterior chamber is sometimes delayed as long as a week. Occasionally, a day or two after the operation there is some slight rise of tension in the eye, which is of temporary character.

There is difference of opinion in regard to whether the eye should be bandaged or not, after operations of this character. The author believes that not only should a bandage be applied, for the first few days, to the eye upon which the operation has been done, but also to the fellow eye; and that the one placed upon the affected organ should remain there until complete restoration of the anterior chamber has taken place by

healing of the wound. In most instances it is best to perform the iridectomy directly upward, so that the overhanging upper lid may cover the coloboma. It may be necessary, in the event of one iridectomy failing, to repeat the operation or else to perform a sclerotomy. The eye which has not been operated upon should be kept thoroughly under the influence of eserine or pilocarpin during the course of the treatment, because it is well known, in acute glaucoma, that iridectomy may be followed by a speedy outbreak of the same disease in the opposite eye.

If this eye has a decidedly shallow anterior chamber, and if there is a history of prodromal glaucomatous phenomena, it should be submitted to operation as soon as the iridectomy wound in the opposite eye has firmly healed, certainly before the patient passes from skilled observation, because it is practically certain that it will be attacked like its fellow. If the signs of impending glaucoma are not clear and the eye is nevertheless suspected, the mydriatic test suggested by Edward Jackson, Harlan, and Brailey, which consists of the instillation of a solution of homatropin and noting whether it produces any rise in intra-ocular tension or pulsation of the vessels of the fundus, may be employed. Should the test be positive, it would seem proper to perform at once what Treacher Collins has called a *preventive iridectomy*. If this is declined or deemed inadvisable, the patient should use daily a weak solution of a myotic (enough to keep the pupil moderately contracted), and be provided with a strong solution to be used in an emergency—*i. e.*, during a sudden attack. If both eyes are affected, both should be operated upon, provided the conditions are suitable, at proper intervals; sometimes in acute cases operation on one eye must immediately be followed by operation on the other.

One of the complications which may follow the operation of iridectomy in glaucoma is the formation of a bulging scar at the seat of the incision, sometimes called a *cystoid cicatrix*. This is especially true if due care has not been taken to free the angles of the wound from adherent iris. On the other hand, in severe cases, this very cystoid cicatrix, by permitting

a filtering of the liquids, has been regarded as a favorable condition. To this view of a cystoid scar the author cannot subscribe.

The treatment of chronic inflammatory (subacute) glaucoma is less likely to be followed by the brilliant results seen in acute cases; and many instances are on record in which after the performance of an operation, entirely correct in its technic, the disease has not been stayed, or malignant glaucoma (page 489) has resulted. This is particularly true if degenerative changes have occurred in the iris (Gruening). Nevertheless, iridectomy, preceded, if necessary, by sclerotomy, will more often yield a satisfactory result than if medicinal measures are alone relied upon, and should be performed as early as possible if the surroundings are suitable.

There is much difference of opinion in regard to the value of iridectomy in simple glaucoma (chronic non-inflammatory glaucoma), and some surgeons doubt the propriety of its performance in this disease, and depend upon myotics and certain internal remedies—for example, strychnin and nitroglycerin. Statistical information indicates that in a limited number of the cases of simple glaucoma submitted to iridectomy the results are immediately unfavorable—that is, the disease is not only not checked, but rapidly progresses to blindness; in a fair percentage of cases (15 to 45 per cent.) the disease remains stationary—that is, the iridectomy maintains the condition of vision which was present before the operation; in a certain number of cases there is temporary amelioration, but later slow advance of the disease—a rate of advance, however, that is slower than if operation had not been performed; in a comparatively small percentage of cases the operation is followed by perceptible and permanent improvement in vision. If an iridectomy is decided upon, it should be done before much contraction of the field has occurred. Nettleship believes that the state of the pupil and its reaction to eserine furnish a good prognostic guide for operative interference in chronic glaucoma.

Even if there is a good deal of contraction of the field, and

the optic disc quite pale (provided the patient is not too far advanced in life), it is proper to attempt an operation, especially if both eyes are affected. Bull's advice, after all the chances of success and failure have been fairly stated, is "to operate in cases of chronic progressive glaucoma, and the earlier the better," and with this advice the author is in full accord. He agrees with de Wecker that the many disastrous results which have been credited to operative interference in this disease are largely due to a failure properly to distinguish optic nerve atrophy with excavation from chronic simple glaucoma and to an unreasonable delay in operating.

In a certain number of cases (Friedenwald has collected 24, 18 of them being women) a perfectly smooth iridectomy is followed by *malignant glaucoma*. The symptoms which usually appear one or two days after the iridectomy are: marked increase in tension, obliteration of the anterior chamber, fixation of the coloboma, ciliary tenderness, chemosis of the conjunctiva, swelling of the lids, and rapid loss of vision. Hence the importance of following Schweigger's advice to operate in chronic glaucoma affecting both eyes, first upon the worse one, even if it is blind. If no complication arises, in the majority of cases iridectomy on the fellow eye will be followed by a normal healing process. Some surgeons, however, for example Nettleship, Knapp, and Gruening, proceed at once to operation on the better eye if the fellow eye is blind or nearly blind. The treatment of malignant glaucoma consists in the instillation of eserine, or posterior sclerotomy, and the administration of large doses of salicylate of sodium (Friedenwald).

The operation of *sclerotomy* has been used as a substitute for iridectomy, but the weight of testimony in favor of the latter operation is sufficiently great not to make it a more desirable mode of procedure than iridectomy except in selected cases. Every iridectomy which is peripherally situated, and in which the knife enters through the sclera some distance from the apparent border of the cornea, is in itself a sclerotomy. It is useful as a supplement to iridectomy if the tension is not reduced, and may be employed in old blind glaucomatous eyes to relieve pain. According to de Wecker,

sclerotomy, followed later by iridectomy, which can then be performed more correctly owing to the improved state of the eye, is preferable to a primary iridectomy.

It is not entirely certain how iridectomy cures glaucoma. It has been suggested that this is accomplished by the removal of the portion of tissue which closes the angle at the anterior chamber; by the moderation of the blood pressure in the iris (Exner); or by the filtration of the fluids of the eye, through the line of healing, which, for this reason, has been called the *filtration scar*. The details of performing iridectomy and sclerotomy will be described in the chapter devoted to operations.

Abadie, believing that the symptoms of glaucoma can be explained by an excitation, sometimes transitory and sometimes persistent, of the vasodilator fibers of the ocular blood-vessels, suggested in 1898 that relief from this disease might be obtained by section of the sympathetic in the neck, and soon afterward the first operation of resection of the cervical sympathetic was performed by Jonnesco. Since that time the operation of *sympathectomy*, or excision of the superior cervical ganglion of the sympathetic, has been performed a number of times. Certainly the operation should not replace iridectomy or sclerotomy and should never be used in acute cases (Axenfeld), but if employed at all, it is advised that it should be reserved for the relief of cases of glaucoma after other therapeutic measures have failed, and for certain cases of advanced glaucoma with extremely poor vision, and a condition of the ocular tissues which would render it almost certain that iridectomy would be followed by disastrous results. It has also been tried in hemorrhagic glaucoma. The author is not convinced that this operation will secure a permanent place in ophthalmic surgery, although R. G. Loring, Cutler, Wilder, and other surgeons are persuaded that the operation is a valuable one, and ought to be more often performed in simple glaucoma, especially if other measures have proved unavailing. A few brilliant results have been reported.

For the relief of the pain of absolute glaucoma *opticociliary neurotomy* has been performed, and is still advocated by some

Secondary Glaucoma—Hemorrhagic Glaucoma 491

surgeons. In the opinion of the author, enucleation, or one of its substitutes, is a better operation. Under these circumstances, if the other eye shows any prodromal signs of glaucoma, it would seem proper that an iridectomy should be performed in anticipation of the glaucomatous attack.

Secondary glaucoma, or that form which arises in consequence of some pre-existing disease of the eye, may, like the primary variety, assume an acute or chronic type.

It may follow inflammation of the iris and ciliary body with the production of extensive synechiæ; serous cyclitis, ulcers of the cornea which have perforated and produced considerable anterior synechiæ or staphylomatous bulging; swelling of the crystalline lens after needling; discission of after-cataract and, occasionally, primary extraction of cataract; dislocation of the lens; detachment of the retina, associated with severe hemorrhage; the growth of a choroidal sarcoma or other intra-ocular tumor; and choroidoretinitis or disease of the retinal vessels.

In most of the instances mentioned there is no difficulty in diagnosing secondary glaucoma by the history of the case and the knowledge of the pre-existing disease. This is not so easy if the original trouble has been deep in the eye, like a sarcoma. In these cases the glaucoma is usually absolute.

Treatment.—Secondary glaucoma, in general terms, requires the same treatment as the primary form of the disease, which must be modified according to the surrounding ocular conditions. A dislocated lens, or a lens swollen after discission for cataract, should be removed. Absolute glaucoma associated with great pain, if there is any suspicion of intra-ocular growth, indicates excision of the globe.

Hemorrhagic glaucoma is one type of secondary glaucoma in which numerous retinal hemorrhages appear as the result of thrombosis of the retinal vessels, or hyaline degeneration of their walls, or other causes likely to produce extravasation of blood (albuminuric retinitis). The tension rises and the character of the disease may be acute, subacute, or chronic. This condition should be sharply differentiated from

primary glaucoma associated with retinal hemorrhages, although sometimes it is exceedingly difficult to decide whether the glaucoma is secondary to the hemorrhages, or whether the hemorrhages have been produced by alterations in the tension of a glaucomatous eye. With the ophthalmoscope one may see the ordinary appearances of glaucoma and numerous retinal hemorrhages; or, in addition, there may be the lesions of the disease which has caused the hemorrhages and the glaucoma which followed them. Hemorrhage into the vitreous may occur, obliterating the fundus reflex, and then the cornea is steamy, the anterior chamber obliterated, the iris discolored, and the eyeball intensely injected and very hard.

Iridectomy is not usually followed by good results in hemorrhagic glaucoma. It may lead to permanent blindness by fresh hemorrhagic exacerbations. If attempted it should be preceded by posterior sclerotomy. The results of anterior sclerotomy are more favorable than those of simple iridectomy. Tapping the vitreous alone may be followed by relief. Sympathectomy has been suggested. If the pain becomes intense and blindness ensues, enucleation is required. General treatment is of importance, as the patients are usually the subjects of general vascular disease: ergot, the cautious use of cardiac sedatives, and strict regulation of the diet and mode of life. Locally, measures to relieve ocular congestion and the myotics may be employed.

Complicated Glaucoma.—Two kinds of complicated glaucoma are described which may be looked upon as varieties of the secondary form of the disease, namely, *cataract with glaucoma*, and *high myopia with glaucoma*. In the former condition one eye alone is usually affected. It is to be distinguished from the lenticular opacity produced by absolute glaucoma. During the formation of cataract glaucoma may occur, due probably to swelling of the lens and lessening of the circumlental space.

In high myopia with glaucoma, the usual changes in the field of vision and the papilla are present. In addition to this there is more or less choroidal disturbance, which may itself

be the cause of the glaucomatous condition. According to Hotta, the first change produced by the increased tension is an excavation of the nerve-head, and subsequently an ectasia into the intervaginal space of the immediately surrounding sclera.

Hydrophthalmos, or that disease of the eye which has been looked upon as a congenital glaucoma, has been described on page 356.

CHAPTER XIII.

DISEASES OF THE CRYSTALLINE LENS.

Congenital Anomalies.—In addition to congenital cataract and congenital displacement of the lens, which are described on pages 504 and 517, two anomalies require mention.

1. Coloboma of the Lens.—This defect occurs usually with a similar defect in the iris and choroid. The normal, rounded margin of the lens is replaced by a straight margin in a horizontal direction or incurved. The amount of the defect varies from a slight indentation to about one-quarter of the lens-substance. It is always situated in the inferior half of the lens (Heyl).

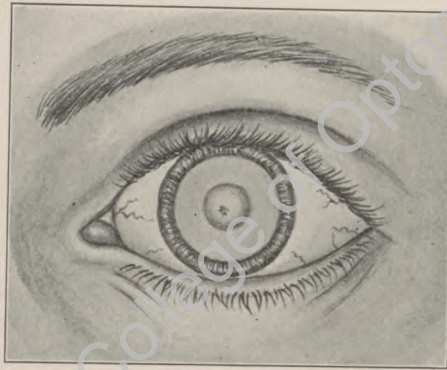

FIG. 157.—Posterior lenticonus (from a patient in the University Hospital).

2. Lenticonus.—This is an abnormal curvature of the posterior surface of the lens or an anomaly of the nucleus (L. Müller), either unilateral and associated with lenticular opacities, or without such association, and then usually bilateral. Anterior lenticonus also occurs. With the plane mirror a sharp red disc, surrounded by dark shadows, like an oil-globule in water, may be seen (Knapp). *Congenital aphakia*, in association with faulty development of the anterior part of the

globe, has been reported; it may also result from the absorption and degeneration of a previously formed lens.

Cataract.—Under the term *cataract* are included several types of an opaque condition of the crystalline lens, of its capsule, or of both these structures, which anatomically are distinguished by the titles *lenticular*, *capsular*, and *capsulolenticular*.

Varieties of Cataract.—(1) *Primary*; (2) *secondary* to disorders in other portions of the eye; (3) *symptomatic* of a general malady or local injury.

A cataract is either *partial* and stationary, or progressive and becomes *complete*, and clinically is classified as *senile*, subdivided into *nuclear* and *cortical*; *congenital* or *juvenile*, subdivided into *complete* or *partial*; *secondary*, or *complicated*; *traumatic*; and *after-cataract*.

Cataracts are also classified according to their consistence as *hard*, *soft*, or *fluid*, and sometimes are designated by their color as *black*, *white*, *amber*, etc. Although in many instances the precise division of cataract into special varieties may be unimportant, the following table, compiled from the classifications employed in various standard works, may be useful to the student as a résumé of what has gone before :

Anatomically	{	1. Lenticular.	
		2. Capsular.	
		3. Capsulolenticular.	
Clinically	{	1. Senile	{ (a) cortical } general.
			{ (b) nuclear }
		2. Juvenile or congenital	{ (a) complete } complete.
			{ (b) partial } congenital.
			{ lamellar, or zonular.
			{ pyramidal, or polar.
		3. Complicated or secondary	{ anterior polar cataract.
			{ posterior polar cataract.
			{ complete cataract.
		4. Traumatic.	
		5. After-cataract.	

Symptoms.—The following symptoms are present with more or less constancy in cataract, exemplified by the senile form of this disease.

1. *Change in Visual Acuity.*—The amount of depreciation of sight depends upon the situation and extent of the opacity, and sometimes upon alterations in the refractive power of the lens. Thus there may be an increased refraction at the nucleus, causing myopia, often called *prodromal myopia*. Under these circumstances distant vision is improved by concave lenses and reading becomes possible without the aid of convex glasses. This is the so-called "second sight," which in itself is strong presumptive evidence of the existence of cataract. In like manner the change in the lens may produce an irregular astigmatism, or an astigmatism "against the rule" may be developed.

2. *Hyperemia of the Conjunctiva.*—This is caused by the strain which the effort to see through a somewhat clouded lens produces.

3. *Pain and Photophobia.*—These symptoms are not prominent; but sometimes, owing to the condition of disturbed choroid which commonly is associated with cataract, patients complain of dull, aching pain or other asthenopic symptoms. Tinted glasses relieve the photophobia and permit slight dilatation of the pupil, which sometimes improves vision if the opacity is central. Pain, with rise of tension on account of swelling of the lens, occasionally occurs.

4. *Polyopia and monocular diplopia* are occasionally the result of incipient cataract, and are due to the irregular astigmatism which the alterations in the lens have produced.

5. *The Anterior Chamber.*—This may be normal in depth—the usual condition; shallower than normal—indicating a swollen lens; or abnormally deep—a symptom of a small lens.

6. *The Pupil.*—This may be natural in appearance and the mobility of the iris entirely normal; but sometimes the effect of exclusion of light or of a mydriatic fails to induce a dilatation of the pupil.

We speak of the "color of the pupil," and this varies in cataract according to the degree of maturity and the hue of the opacity. Hence in the unilluminated pupil no change is seen in its color in incipient cataract; but in a ripe cataract the pupillary space may appear dull, gray, and even white,

according to circumstances. In examples of so-called "black cataract" the pupil is dark. The mere inspection of the pupil, however, without optical aid, is not sufficient to ascertain the condition of the lens, which continues to increase in size even with advancing years, if it remains clear (Priestley Smith). But it becomes firmer, straw-colored, and reflects more light. This creates a dull sheen in the pupil which may be mistaken for cataract.

Diagnosis.—From what has been said, it is apparent that the absolute diagnosis of cataract depends upon the use of the ophthalmoscope. Since the introduction of the ophthalmoscope, the *catoptric test* has fallen into disuse, although it may be employed to determine the presence of the lens and in the diagnosis of black cataract.

This test is performed as follows: If, in a dark room, a lighted candle be moved before a healthy eye with dilated pupil, three images of the flame will be seen: two erect, formed by reflection from the convex cornea and anterior surface of the lens, the former producing the bright image and the latter the more diffuse; and one inverted, relatively clearer, from the posterior surface of the lens. If, now, the lens be opaque, the inverted image will be wanting, the deeper erect image also disappearing when the opacity involves the capsule, the corneal image being then alone visible.

Before using the ophthalmoscope for the detection of cataract the pupil should be dilated, preferably with homatropin, cocaine, or euphthalmin. The examiner then proceeds in the manner described on page 122, and will detect in incipient cataract spots or streaks of opacity, often radiating from the periphery toward the center, which appear black from the interference with the reflection of light from the choroid. In like manner the nucleus may be seen to be hazy and the periphery clear, or the sectors of the lens are strongly marked. The beginning of cataract is also made evident by flaws in the lens, which have been compared to cracks in glass, and are known as "striæ of refraction." If the entire lens is opaque, no portion of the pupillary space exhibits any red reflex from the fundus, although a lens which appears completely cataractous

through the undilated pupil may exhibit spots of incomplete opacification in the periphery recognized by the transmitted red glare when the pupil is dilated. The final examination with transmitted light should be made with a + 16 D lens.

With *oblique illumination* (page 61) the opacities, if incipient, appear as white or gray streaks and dots.

When a progressive senile cataract is fully matured, its presence may often be detected without any special examination, except in the instances already mentioned, but it is a matter of the utmost importance to ascertain when this full maturity has been reached, or, in other words, whether the cataract is "*ripe*." This is determined in the following manner:

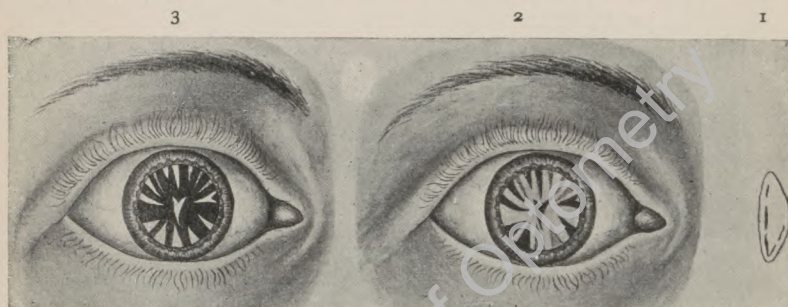

FIG. 158.—Cortical cataract: 1, Section of lens, opacities beneath the capsule; 2, opacities seen by transmitted light (ophthalmoscope mirror); 3, opacities seen by reflected light (oblique illumination) (modified from Nettleship).

The patient being placed in the proper position, the pupillary space is illuminated. If the opacity is complete, the opaque lens, covered by its capsule, is level with the margin of the pupil, and there is no shadow; if not, the major portion of the opacity is at a level posterior to the plane of the pupil, or in other words, a clear or partly clear space is present between the iris and the opaque portion, and a dark semicircle appears upon the opacity at the side from which the light comes. This is the shadow of the iris. Shining sectors or the transmission of a red glare indicate immaturity, even if the shadow is absent. In hypermature cataract the shadow is visible, but the surface of the lens is flat.

Development, Course, and Pathology of Cataract.—In

progressive *senile* or, as it is sometimes called, *simple* cataract there is a period of growth from incipency to full maturity which varies considerably, and ordinarily consumes from one to three years. Often the rate of increase is very slow, and immature cataract, especially of the cortical variety, may remain unchanged for many years. At other times the development of the disease is comparatively rapid. This slow progress of cortical senile cataract should be remembered, and the discovery of *striæ* in the lens need not condemn the patient to rapid deterioration of vision. Indeed, certain lenticular opacities are practically stationary for years.

The opacities begin either *equatorially*—*i. e.*, at the edge of

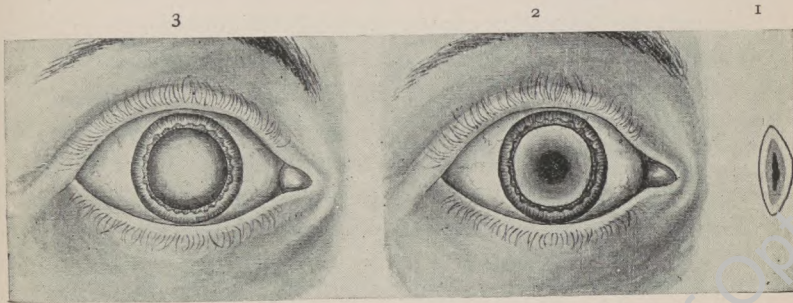

FIG. 159.—Nuclear cataract: 1, Section of lens, central position of opacity; 2, appearance by transmitted light; 3, appearance by oblique illumination (modified from Nettleship).

the lens—or *centrally*—*i. e.*, at the nucleus. In the former case the *striæ* begin just beneath the capsule and are seen both in the anterior and posterior portions. They gradually radiate toward the center (encroach on the pupil space), the nucleus becomes hazy and sclerosed, the cortical layers become opaque, and finally the cataract is complete.

The participation of the nucleus and the cortex is sometimes spoken of as *mixed cataract*.

In the second variety the nucleus becomes hazy and the surrounding cloudiness always remains the most opaque portion of the cataract, which gradually spreads to the cortex (Fig. 159).

According to Schoen, senile cataract invariably begins as

equatorial cataract, with fine white dots and streaks, while the nuclear sclerosis never appears without equatorial cataract, being secondary to it, the association occurring first after the sixtieth year.

Cataract may also begin as a more or less diffuse clouding or in the form of small dots, or blister-like bodies, scattered through the cortex, or located at either pole, or in opacities which, with transmitted light, resemble dark flocculent precipitates. Under the last circumstances the advance is more rapid than when the striæ are the first manifestation (Swanzy). Instead of going on to maturity, a nuclear haze or a spear of opacity may remain stationary, or at least show no practical change for years.

During the formation of cataract the following changes occur in the lens: First, there is a separation of the lens-fibers with a collection of fluid between them, which coagulates into drops—the spheres of Morgagni. Later there are swelling, clouding, and fatty degeneration of the cortical fibers and the formation in them of nucleated vesicular bodies. Ultimately there is disorganization of the fibers, and the lenticular tissue is changed into fat-drops, spheres of Morgagni, and albuminous liquid, and the cortex separates from the capsule, the liquor Morgagni collecting between them. The lens nucleus becomes sclerosed, but in other respects is not greatly altered. Paul Römer has studied the pathogenesis of cataract from the point of view of serum investigations, and believes it is possible that, as a result of the degenerative processes of old age, antibodies are liberated in the blood which possess a definite affinity for certain parts of the lens protoplasm. They, by uniting with corresponding receptors of the lens protoplasm, are able to damage the lenticular cells, just as blood-corpuscles are destroyed by the union with them of specific cytotoxins.

Maturity may be succeeded by the stage of "overripeness" and the cataract gradually shrinks to a flat disc, or the liquefaction of the cortical matter permits displacement of the nucleus, a type which is known as *Morgagnian cataract*. Tremulousness of the iris is seen in overripe cataracts. Some-

times calcareous degeneration in the lens or its capsule may take place.

The cataract, the development of which has just been described, is for the most part "*hard*"—*i. e.*, the nucleus of the lens is large. Under the age of thirty-five all cataracts are "*soft*"—*i. e.*, the nuclei are small or wanting, just as the lenses in which they develop have failed to attain the density which later they assume.

Causes of Cataract.—*1. Age of Life.*—Cataract which becomes complete is especially frequent after fifty years; but, as Fuchs remarks, it cannot be regarded as a physiologic attribute of old age. It is a pathologic process, and age, while it is an important factor in its development, must often be regarded only as a predisposing cause. Occasionally total cataract without apparent constitutional disease is found in adolescents. The very beginnings of cataract, according to one observer, are not peculiar to old age, but appear between the twentieth and the thirtieth year as an equatorial cataract.

2. Sex.—This appears to have no decided influence, the sexes being about equally affected, unless it be in the zonular variety, in which the greater liability of females has been recorded.

3. Disease.—Sugar has been found in the urine of about 1 per cent. of cataract cases, and the cataractous lenses of patients the subjects of diabetes mellitus at times contain sugar. An examination of the urine should always be made in cataract cases, especially when developed in young subjects, and sugar carefully sought for. According to Klein, posterior polar, combined with posterior cortical, cataract, unassociated with choroiditis, is significant of diabetes. Albumin is present in about 6 per cent. of the cases, but the etiologic relation of nephritis to cataract has not been proved. Grilli's researches lead him to believe that cataract is caused by a species of dehydration of the lens, brought about by an insufficient elimination of solids by the kidneys, and a consequent rise of osmotic tension in the blood and aqueous humor. Doubtless changes in the osmotic pressure of the fluids circulating

around the lens, whether they are due to toxic causes or local disease, contribute to the formation of cataract, although Römer has shown that they may vary greatly without affecting the lens.

Cataract has also been noted in connection with idiopathic fevers and allied diseases, with gout, malaria, influenza, rachitis, syphilis (Bos), angiosclerosis, and especially atheroma of the carotid (Michel), epilepsy, and other convulsive seizures, meningitis (Bock), certain cutaneous affections (Mooren, Rothmund), with bronchocele, and with hook-worm disease (Calhoun). As Becker has stated, however, a connecting link between constitutional maladies and opacities of the crystalline lens has not been established. It is possible that sclerotic changes in the nutrient vessels of the anterior uveal tract may aid in the development of lenticular degeneration.

4. *Occupation*.—Cataract is especially frequent among glassblowers, and is attributed to the effect of the radiated heat and excessive perspiration. It is not improbable that investigations would show the same liability in puddlers and others exposed to intense heat.

5. *Heredity*.—Remarkable examples of the influence of heredity in the formation of cataract have been published. It has been noted that the tendency is more marked in the child-bearing period, and that the transmission is through the female line; transmission through the male line only, however, has been recorded.

6. *Toxic Agents*.—Cataract has been produced artificially by poisoning rabbits with naphthalin (*naphthalin cataract*). In addition to the cataract, there are changes in the retina and vitreous and also general disturbances.

During epidemics of *ergotism* patients are at times affected with cataract (*raphanic cataract*), the appearance having been noted almost exclusively in the convulsive type of this toxemia; hence it is not certain whether the lenticular opacity results from the poisoning by the ergot or on account of the convulsions.

7. *Traumatism*.—This may produce cataract by a *direct* injury to the lens, or in an *indirect* method—for example, by

a concussion (*concussion cataract*). To this category belong those cataracts which have followed a *lightning-stroke*. A number of examples are recorded, both double and single, partial and complete. In addition to the cataract, optic neuritis, optic atrophy, rupture of the choroid, iritis, iridocyclitis, myosis, mydriasis, and palsy of accommodation have been observed.

8. *Diseases of the Eye*.—Cataract may be secondary to numerous acute and chronic affections of the eye—viz., iritis, iridocyclitis, iridochoroiditis, choroiditis, detachment of the retina, glaucoma, and diseases of the cornea, especially sloughing ulcers. The frequent coexistence of disturbance of the choroidal coat and incipient cataract has led to the opinion that while opacity of the lens (so-called senile) is a condition commonly seen in advanced life, it does not, in all probability, depend upon senile changes, but is originated in local pathologic states involving the nutrition of the eye itself (Risley).

9. *Accommodative Strain*.—Investigations show that a large majority of cataractous eyes are hyperopic and astigmatic, and that the danger of cataract is said to be increased when the astigmatism is against the rule and remains uncorrected. The evident prophylactic measure is the use of proper glasses.

The etiology of cataract is by no means always clear, and often several factors are necessary to explain it; sometimes no direct cause can be assigned; frequently there are extra-ocular causes and the cataract results from nutritive disturbances.

The following additional facts in regard to the clinical varieties deserve attention:

I. **Senile Cataract** (*Simple Cataract; Gray Cataract*).—This, representing the type of general cataract, is nuclear, cortical, or mixed in its origin, and is rare before the forty-fifth year. It may not appear before the sixtieth year. Its course from incipency to full maturity has been described.

The color usually is gray, and the nucleus, which itself does not become cataractous, but is hardened, may be recognized by its yellowish or brownish hue and its waxy appearance.

If the nucleus is small and the surrounding cortex uniformly white, the cataract is comparatively *soft*; if the nucleus is large

and the color of the cataract distinctly gray, or yellowish or brownish, it is *hard*.

Instead of a gray or grayish-white color, the cataract may be yellow or amber, or the sclerosis of the nucleus extends to the cortical substance so that the whole lens is brownish and the pupil black (*black cataract*). Sometimes there is opacity of the hyaloid membrane, which Fink calls *hyaloid cataract*. Occasionally *cholesterin crystals* may be found in cataracts, not only in the senile, but also in the juvenile variety.

Senile cataract generally is bilateral, one eye being more affected than its fellow; but a ripe cataract may occur upon one side only, the other lens being not at all or only slightly affected.

II. Juvenile or congenital cataract appears in the form of a complete or partial opacity of the lens, and is comparatively a rare affection.¹

In the complete form the lens usually is white or bluish-white in color, densely opaque, and *soft*. The eye may be otherwise healthy, or there may be changes in the choroid, retina, optic nerve (congenital amblyopia), and sometimes vices of conformation, as coloboma, microphthalmos, and hydrophthalmos. Disturbances of nutrition during intra-uterine life, changes in the choroid, arrest of development, and heredity, have been invoked to explain its existence.

In forms of cataract developed in early life the evidence of the influence of heredity is often strong; more usually this is lacking in the congenital types.

General cataracts in young people (*complete cataract of young people*) may arise without known cause. These are bluish-white, often have a sheen like pearl, and are soft.

Diabetic cataract is also complete, and may be soft or hard, according to the age at which it develops.

There are several varieties of *partial* congenital cataract:

(a) *Zonular or lamellar cataract* appears, as its name implies, in the form of an opaque layer surrounding the clear, but sometimes cloudy, center of the lens, and is the most frequent

¹ In the tables of de Wecker, among 40,000 cases of various forms of eye disease, 36 total congenital cataracts are enumerated.

form of partial congenital cataract. Usually it is double, but may be unilateral, and is either congenital or forms in early infancy. The cataract is stationary in most instances, but occasionally becomes complete.

If the center of the pupil is examined, a reddish point surrounded by a grayish halo will be observed. When the pupil is dilated with atropin and examined with the ophthalmoscopic mirror, the central dark zone will be apparent, surrounded by a reddish circle, due to the reflection from the fundus passing

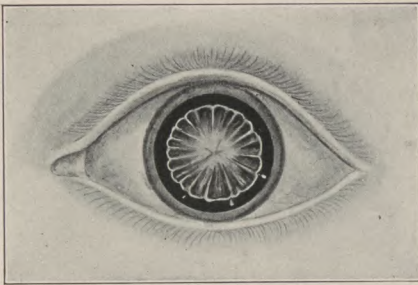

FIG. 160.—Zonular cataract (after Spicer).

through the peripheral part of the lens, which remains clear. With oblique light the appearances may be as in Fig. 160. A rare type is several zones of opacity separated by zones of transparency. Patients with zonular cataract act like myopes, and the refraction of the eye may be myopic. Macular changes are not infrequent.

The cause of lamellar cataract is not certainly known. In the congenital variety it is probably due to some developmental defect; in the variety arising in early infancy some fault in nutrition has occurred. Most often the subjects are rachitic, and present the teeth and cranial asymmetry peculiar to this affection. Peters considers tetany a more common cause than rachitis. A history of convulsions is common, and dental defects, which are present in the form of lines, furrows, or terraces, may lie transversely across the incisors or canines. Anatomically, lamellar cataract consists of a narrow zone of degenerative change in the lens-fibers, situated between the nuclear and cortical areas (Lawford).

(b) *Central cataract* (*central lental cataract*) consists of a white opacity in the central part of the lens, due probably to faulty development at an early stage of intra-uterine existence. Sometimes vision is surprisingly good; at other times it may be poor, and defects of development in the eye may be present and nystagmus may develop.

(c) *Pyramidal Cataract*.—This is also known as *anterior capsular* or *polar cataract*, and consists of a small, well-defined, pyramidal-shaped or circular opacity due to hyperplasia of the

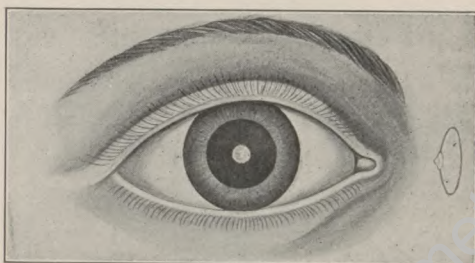

FIG. 161.—Anterior polar cataract (after Nettleship).

capsular epithelium and degeneration of the lens-fibers in that position. It probably arises in consequence of contact of the lens and cornea in fetal life, which causes an arrest of osmose of nutritional fluid (E. T. Collins). Mules suggests that these cataracts may be cretified remains of the pupillary membrane.

At the posterior pole of the lens an opacity similar to the one described may be found, known as a *posterior polar or pyramidal congenital cataract*. It is caused by vestigial remains of the hyaloid artery at its lenticular attachment. These opacities are sometimes separated into those which lie beneath the capsule and those which exist upon its surface. A small dot-like opacity of this origin, and which does not disturb vision, is quite common.

(d) *Punctate cataract* is an unusual form of congenital lenticular change in which the opacities present themselves in the form of more or less fine points, occupying the center of the pupillary space. The cataract remains stationary for a long time.

(e) *Fusiform cataract* is a rare variety characterized by an

opaque stripe passing from the anterior to the posterior pole of the lens. It may be combined with zonular cataract.

III. Complicated or Secondary Cataract.—This may be *complete* and arise in consequence of the various diseases of the eye enumerated on page 503. In iritis, for example, fibrinous exudates are attached to the lens-capsule, contraction occurs, the capsule is disturbed in its relation to the underlying lens-fibers, which are separated, and cataract forms. If this process is a limited one, the lenticular opacity may remain circumscribed. It may also be *incomplete*, and then appears in the following varieties:

(a) *Anterior Polar Cataract.*—In addition to the congenital

FIG. 162.—Posterior polar cataract seen by transmitted light (from a case of pigmentary degeneration of the retina).

variety of this opacity there is an acquired type, which arises in consequence of a perforating ulcer of the cornea—for example, in ophthalmia neonatorum (see page 252). In infants' eyes it may follow ulceration of the cornea without perforation.

(b) *Posterior polar cataract*, as a congenital variety, has been described; but another form is the more or less star-shaped opacity sometimes seen at the posterior pole of the lens in high myopia, vitreous disease, disseminated choroiditis, and pigmentary degeneration of the retina. It may remain stationary for a long time, disturbing vision in proportion to its density, or it may progress and become complete. Other forms of posterior polar-lenticular opacity, unconnected with evident disease of the ocular coats, are not infrequent. The

opacity may be circular, irregularly star-shaped, and appear like a small meshwork interspersed with dots and blebs. It may remain unchanged for long periods of time, or the remaining part of the lens may gradually become opaque. A similar appearance toward the anterior pole of the lens is sometimes visible; occasionally the opacity exists in both positions at the same time.

IV. Traumatic Cataract.—This is caused by *direct* injury to the lens by some penetrating substance which lacerates the capsule and then permits the entrance of the aqueous humor. The lens-substance swells up, becomes opaque, and some of it may escape into the anterior chamber. Absorption takes place in about six weeks. This course represents the most favorable outcome of such an accident. In other cases there may be iritis, cyclitis, and secondary glaucoma, owing to the swelling of the lens.

Instead of going on to complete opacity, an injured lens, in some instances, presents a limited opacity, which remains stationary; in other instances this disappears, and in still others there is slow advance of the opacity.

The opacity is explained by the action of the sodium chlorid of the aqueous humor upon the globulin of the lens-substance.

A more *indirect* mechanism of traumatic cataract is *concussion* (*concussion cataract*)—a blow upon the eye causing a slight rupture of the anterior or posterior capsule, followed by opacity, which may become general or retain a limited size for a long time. According to Nettleship, absorption of a complete concussion cataract is more uncommon than when the lenticular opacity has followed a direct trauma, although the lens may gradually shrink in size.

V. After-cataract.—This name has been applied to those changes which occur in the capsule of the lens remaining after the extraction of cataract. It is usually called *secondary cataract*.

These changes may depend on proliferation and thickening of the capsular epithelium; on agglutination of the two layers of the capsule, the anterior part being so folded over that it

has retained cortical material, which has thus been shut off from the dissolving action of the aqueous and remains as a membranous opacity; or upon new-formed tissue between the capsule layers or thickened elements from the anterior part of the vitreous. If there has been post-operative reaction fibrinous exudation from the iris adds to the opacity. The name has also been given to the dense white membrane (*membranous cataract*) which is composed of deposits of lymph, and fibrinous and plastic exudate, and to which the iris, and even the ciliary processes, are adherent, and which follows post-operative iridocyclitis.

VI. Capsular Cataract.—The name *capsular cataract* is applied to thickenings and proliferations of the capsular epithelium, and sometimes to subcapsular degeneration of the lens-fibers, which may be congenital, may follow inflammatory processes of the eye (corneal ulcer), and may occur in connection with other degenerations in overripe cataract.

VII. Capsulolenticular cataract is the name applied to opacity of the lens associated with thickening of the surrounding capsule, most commonly in the center of its anterior portion.

Prognosis.—Incipient cataract in the form of striae in the anterior cortex need not doom the patient to rapid deterioration of sight, because the existing vision is often maintained for long periods of time. *Spontaneous disappearance of senile cataract* has been reported. According to Pyle, this may occur on account of ruptured capsule, dislocation, or degenerative changes; rarely the phenomenon has been observed when the history of such etiologic relationship could not be obtained.

Operation is generally deferred until the cataract is "*ripe*," but even then it must be ascertained whether the eye itself is in a healthy condition by attention to the following considerations:

(a) *The probable condition of the interior of the eye*, if no data of ophthalmoscopic examinations during the incipency of the cataract are at hand. This is ascertained as follows:

Place the patient before a lighted candle about 4 meters distant—the flame should be distinctly recognized. This gives

evidence that the macular region is free from extensive disease, but does not exclude a small lesion. Next cause the eye under examination to fix the flame attentively, and move a second lighted candle radially through the field of vision. The flame should be recognized as soon as the rays strike the edge of the cornea, and the patient should be able to indicate the direction in which it is coming. Thus the "light-field," or the "projection of light," is tested, and, if the answers have been accurate, "projection of light is good in all parts of the field."

If the patient fails to appreciate the candle-flame in any portion of the field, coarse changes may be suspected—*e. g.*, extensive choroiditis, detachment of the retina, glaucoma, etc.; but it is not possible to detect a small area of central choroiditis by this means (see also page 444). The macular region should be investigated by requiring the patient to note the separation of two small centrally placed flames, or by causing him to look at the light through a small aperture in the center of a disc. Fluid vitreous, indicated by tremulousness of the iris, is an unfavorable sign. Should there be no light-perception, the case is an unsuitable one for operation.

(b) *The Probable Condition of the Refraction.*—It may be impossible to ascertain this unless some record is at hand of an examination when the media were still clear. Some idea of the refraction is obtainable by examining the glasses which the patient may have used during his reading days. High myopia renders the prognosis less favorable; indeed, the vision after operation in myopic cases, other things being equal, is not so good as that in hyperopes.

(c) *The Mobility of the Iris; its Reaction to a Mydriatic.*—This should be prompt and normal. Failure of iris reaction in either case may indicate imperfect conductive power in the optic nerve, or atrophy or other change in the iris.

(d) *The Age and General Condition of the Patient.*—Advanced age alone does not militate, as much as it would seem likely to do, against successful cataract extraction. So, too, the extraction of diabetic cataract is often followed by good results; and even the presence of chronic Bright's disease,

while a complicating circumstance, does not forbid the operation. Great feebleness, dementia likely to become worse with confinement, nasopharyngitis, advanced arteriosclerosis, and chronic bronchitis are unfavorable conditions. According to Hansell, syphilis should be regarded as a dangerous complication.

(e) *The Condition of the Area of Future Operation and of its Surroundings.*—Disease of the lacrimonasal channels, trachoma, chronic conjunctivitis, and blepharitis contraindicate cataract extraction, because the wound is almost certain to become infected by the unhealthy discharges. Under such circumstances a line of treatment later described must be instituted before operation. A matter of importance, not always attended to, is the state of the rhinopharynx. This should be reasonably healthy to secure the highest type of success. Eczema of the face or other regions of the body is a source of danger.

(f) *The Type and Condition of the Cataract.*—In making a prognosis the size of the nucleus and its position, the probable consistence of the cortex, the primary or secondary nature of the cataract, and its stage of maturity must be considered. Certain conditions (amblyopia) influence the prognosis in complete congenital cataract, and in the partial varieties, like the lamellar form, the eye may be defective in construction. In traumatic cataract the extent of injury to parts other than the lens must be regarded.

Treatment.—This may be divided into the treatment of *immature* and of *mature* cataract.

Drugs do not exist which can dissolve a growing cataract; and the use of electricity, which has been recommended, is of no value. Massage of the eyeball associated with the instillation of a mixture of glycerin and boric acid solution has been commended (Kalish). The author has failed to observe the slightest benefit from such treatment. In cases of traumatism of the lens, when the processes of absorption have already begun, they may be stimulated by the massage movements. None the less much comfort can be given to a patient with incipient cataract by attending to the following directions:

1. The refraction should be carefully tested and that glass ordered which gives the most accurate vision. It may be necessary to make frequent changes in the correcting lenses, to conform with the alterations in refraction brought about by the swelling of the lens.

2. Congestion of the choroidal coat may be relieved by the exhibition of certain alteratives, among which the iodids of sodium and potassium are the most suitable. These may be combined with small doses of bromid of potassium or bromid of sodium. Subconjunctival injections of iodid of potassium have been recommended; of their value the author has no knowledge. Tonic doses of strychnin or tincture of nuxvomica likewise serve a useful purpose. If by these means the asthenopic symptoms are relieved, the moderate use of the eyes may be permitted without danger of hastening the process of maturation. If the patient suffers from diabetes, nephritis, lithemia, or arteriosclerosis, suitable dietetic and medicinal measures should be employed. Drinking water freely is advised by Edward Jackson.

3. Often comfort may be given and vision improved by keeping the pupil dilated with a weak mydriatic (if the opacity is central). Tinted lenses giving the best visual acuity should be worn. In other cases a myotic is useful.

If the vision of eyes suffering from cataract of the nuclear type is improved by mydriasis, this has been given as an indication for *optical iridectomy*, but it is not a sufficient one unless the patient finds by observation that the increased visual acuity, as noted by test-type examination, is also advantageous in pursuing his ordinary occupation.

Artificial Ripening.—The exceeding slowness with which a senile cataract may progress often leaves the patient in a state of semiblindness. To remedy this, several methods have been proposed for hastening the process of ripening:

Simple division of the anterior capsule; division combined with iridectomy (Mooren); division and external massage (Rohmer); iridectomy and triturating the lens-fibers by rubbing the cornea over the coloboma with a horn spoon (Förster's method); paracentesis of the cornea, and internal massage

directly on the anterior capsule with a small spatula (Sasso and Ricaldi and B. Bettmann, of Chicago); and simple paracentesis of the cornea with external massage (T. R. Pooley, of New York, and J. A. White, of Richmond, an operation practised by the latter surgeon with much success).

A dissection, after the manner of Graefe, carried deep into the lens-substance, is recommended by some surgeons (Schweigger) as the only satisfactory method, especially before the fortieth year.

Treatment of Immature Cataract.—Some operators of extensive experience (Schweigger) hold that the usual criteria of ripeness are erroneous in that period when accommodation is annulled by physiologic changes in the lens—that is, about the sixtieth year—and the lens may be extracted safely even if it is in part unclouded. It may also be done successfully at an earlier age.

Many operators, following McKeown's advice, after the extraction of immature cataract, resort to intracapsular irrigation and wash out tenacious cortical material with a suitably warmed physiologic salt solution. Indeed, irrigation of the anterior chamber forms part of the technic of all cataract operations in the hands of some surgeons. Suitable irrigation apparatus has been designed by McKeown and by J. A. Lippincott.

If the unripe material is not removed it may swell up and cause iritis. Therefore the safest plan is to wait for maturity; but if this is impossible or very undesirable, the author has been in the habit of extracting an unripe cataract in preference to performing a ripening operation. This formerly was also the practice of Knapp; but recently he has ripened immature cataracts in a certain number of cases by the method of internal trituration, as employed by Born, Bettmann, and others, and has been satisfied with his results. With irrigation of the anterior chamber the author's experience has been very limited, but the testimony, constantly increasing, of its value in removing cortical material and aiding in a restoration of tone to the eye tissues, especially the iris, is so clear that evidently it represents a procedure which should be considered in all suitable cases.

Treatment of Mature and Complete Cataract.—*Mature* cataract requires an operation for its removal, differing according to the age of the patient and the consistency of the cataract.

Hard cataracts, or those which occur after the thirty-fifth year, are suitably removed either by—(a) simple extraction (extraction without iridectomy) or (b) combined extraction (extraction with iridectomy).

Soft cataracts, or those which occur before the thirtieth year, are suitably removed by—(a) linear extraction; (b) the needle operation, or that of solution by discission; and (c) the suction method. A soft cataract before the twenty-fifth year may be removed through a linear incision into the cornea, and a semifluid one by suction. Complete cataract of young people and complete congenital cataract are generally removed by discission, the latter variety of cataract being ready for operation after the completion of dentition.

Treatment of Partial Congenital Cataracts.—Central, lental, and zonular cataracts are treated by iridectomy or by discission. The former procedure is better if, after dilatation with a mydriatic, there is sufficient improvement in vision to justify the manufacture of a new pupil or glasses do not improve vision. This should be made opposite to the clearest part of the lens. If this does not prove satisfactory, the lens may be needled, or, finally, the entire lens may be extracted.

Pyramidal, punctate, and fusiform cataracts are not generally amenable to operative treatment. Discission is the method of operating applied to after-cataracts.

Extraction of *monocular cataract* will not give the patient increased visual acuity, because, owing to the inequality of refraction, the eyes will not work together. The operation may be performed (simple extraction) for cosmetic reasons, to avoid overmaturity in the opaque lens, and to improve the field of vision upon the affected side. If there is divergence, a subsequent advancement of the internus may be necessary.

The technic of performing the various methods of cataract extraction, the dangers and accidents, will be described on pages 791-816.

After a successful extraction or solution, and after sufficient time has elapsed to secure firm healing, a suitable pair of lenses should be adjusted—one for distant vision and one for reading.

Removal of the crystalline lens produces the condition technically spoken of as *aphakia*, and causes a high degree of hyperopia, in the emmetropic eye corresponding to about 11 D. The degree of hyperopia will be diminished if the previous refraction has been myopic, and it is possible to produce emmetropia, provided the former near-sightedness has been of such degree that the removal of the lens exactly neutralizes it (see also page 173).

Under ordinary circumstances the correcting lens for distant vision is about +10 D. For reading and similar occupation a lens having a focal distance of 25–33 cm. is added to the distance glass.

In addition to the hyperopic refraction which follows cataract extraction a certain amount of regular astigmatism is the result of the operation, due probably to failure of the wound to heal evenly on account of inaccurate coaptation of its edges, caused by the character of the incision or by some condition—for example, badly applied dressings—during convalescence. This astigmatism is generally “contrary to the rule,” and is often higher during the first month or two after the extraction, or until cicatrization is complete, than it is at a later period. Usually not more than 3 D remain permanently, but even 1 D should be sought out and corrected. Naturally, prolapse or incarceration of the iris causes a very high degree of astigmatism.

Glasses should not be adjusted until all redness has disappeared from the eye, and they should not be worn constantly at first. It is wise to wait from six weeks to two months before ordering the glasses for constant use.

The amount of vision obtained after a cataract extraction varies considerably. Perfect acuity of sight is frequently secured—i. e., $\frac{6}{6} \left(\frac{20}{xx} \right)$, but more often patients must be content with lower degrees, $\frac{1}{8}$ or, according to some operators, $\frac{1}{10}$

of normal vision being considered sufficient to place the case within the category of successes.

Acuity of vision may usually be considerably raised by dividing the capsule of the lens which remains behind, and some surgeons perform this operation almost as the rule (see Operations).

Dislocation of the Crystalline Lens.—This may be congenital (*ectopia lentis*), and is then due to a relaxation or absence of the zonula. The displacement ordinarily is *incomplete*, and really consists in a decentration of the lens; but

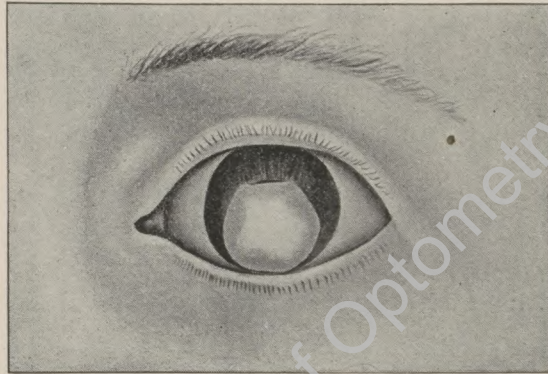

FIG. 163.—Spontaneous dislocation of lens into the anterior chamber of highly myopic eye (from a patient in the Philadelphia Hospital. Drawing by Dr. Randall).

complete congenital luxation is also described. Congenital cases are usually symmetric, and generally the displacement is lateral, upward, or upward and outward. But in the course of time the lens may leave this position, owing to elongation of the zonular fibers, and be displaced downward and outward. Several members of the same family may be affected; for example, G. Griffin Lewis has reported *hereditary ectopia lentis* extending through six generations and involving sixteen individuals. Unilateral cases are also described.

In addition to congenital dislocations there are those due to disease of the eye—*e. g.*, choroiditis, malignant myopia, etc.—and those caused by traumatism. Traumatic dislocation may also be *incomplete* or *complete*; if the latter, the lens may be

dislodged from its normal position backward into the vitreous, forward into the anterior chamber, or, through a wound, beneath the conjunctiva, and even under Tenon's capsule.

Symptoms.—If the dislocation is partial, the margin of the lens may be seen as a dark line with the ophthalmoscope, the refraction of the eye will vary according to the point through

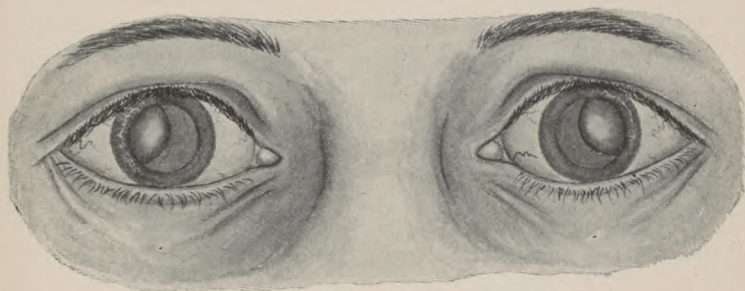

FIG. 164.—Congenital dislocation of the crystalline lenses, up and out (patient in the University Hospital).

which it is observed (*i. e.*, through the lens or beyond it), the iris is tremulous from loosening of the suspensory ligament and lack of the support of the lens, and monocular diplopia and impaired or absent power of accommodation are demon-

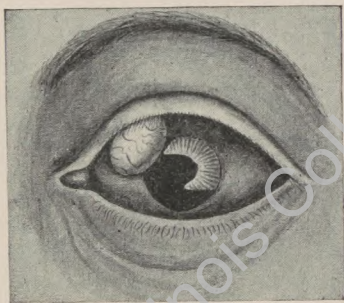

FIG. 165.—Subconjunctival dislocation of the lens (from a patient in the Chester County Hospital).

strable. If there is complete posterior luxation, the symptoms are much the same as when the lens has been removed by operation, and if the cause of the dislocation is trauma, the

symptoms of the injury—*e. g.*, hemorrhage, etc.—may be present.

A dislocated lens usually becomes cataractous, and often causes intense pain and frequent attacks of iritis, or, by occluding the angle of the anterior chamber, may give rise to glaucoma.

Treatment.—In partial dislocation an attempt should be made to secure the best vision with suitable glasses. Sometimes it is possible to remove an incompletely congenitally luxated lens by linear extraction following a discission.

In complete luxation into the anterior chamber the lens may be removed by a simple corneal incision. For removal of a lens dislocated into the vitreous humor, provided it is producing irritation, a scoop introduced through a peripheral corneal incision may be employed, or the operation devised by the late C. R. Agnew may be attempted. In the latter, a double needle or "bident" is thrust into the vitreous humor far enough back to avoid wounding the iris, the handle of the instrument is depressed, the lens is caught and brought forward through the pupil into the anterior chamber, and removed in the ordinary way. Knapp prefers, under these circumstances, after thorough local anesthesia, to expel the lens by methodical external pressure, through an upper corneal section, after removal of the speculum. He presses the edge of the under lid on the lower part of the sclera, directly toward the center of the eyeball. If this fails, he introduces a wire or metal spoon through the corneal section and the pupil, and extracts the lens in this way. The author has employed this method with satisfaction.

If the lens has been dislocated beneath the conjunctiva, it should be extracted through a small incision made directly over it.

After the successful removal of a dislocated lens the eye should be provided with cataract glasses.

Foreign Bodies in the Lens.—Foreign bodies lodged in the lens usually cause general opacity. Occasionally the body is surrounded by a small opacity which remains local-

ized, the remainder of the lens being clear. If a piece of steel or iron is embedded in the superficial layers it may be dislodged with the electromagnet, and even from the deeper layers by the powerful magnet of Haab. If the lens is opaque the whole crystalline lens, with the foreign body in it, should be extracted, lest the foreign body become displaced and disappear within the eye. If any difficulty is experienced in deciding the position of the foreign body, or whether a foreign body is really in an opaque lens, the Röntgen rays should be employed. A properly prepared series of skiagrams will practically always decide the question.

CHAPTER XIV.

DISEASES OF THE VITREOUS.

Hyalitis.—Under the general term *hyalitis*, provided this is understood to refer to the vitreous humor and not to its sheath (the hyaloid), may be included the two types of inflammation of this body—the one connected with *suppuration*, and the other with the *formation of opacities*. Under almost all circumstances the hyalitis arises in consequence of diseases of the uveal tract, retina, optic nerve, or from injury.

Purulent Inflammation of the Vitreous (*Suppurative Hyalitis*).—This condition is caused by a penetrating injury, a foreign body, or a purulent choroiditis, for instance, a metastatic choroiditis after inflammation of the cord in newly born children, or after scarlet fever, erysipelas, relapsing fever, basic meningitis, cerebrospinal meningitis, etc. (see also page 448).

There is also a good deal of evidence to show that there may be a *spontaneous inflammation* of the vitreous, which may manifest itself simply by opacity or go on to suppuration. Suppurative hyalitis may complicate the infectious diseases or may be caused by an infection which passes through an operation scar from a few months to many years after apparent healing. Cystoid cicatrices are particularly dangerous in this respect. The entrance of bacteria may be facilitated by the presence of prolapsed iris tissue, thinness of the scar, a fistula, and insufficient nourishment of the cicatricial tissue. On experimental grounds a defect in Descemet's membrane appears to be necessary to permit the microbes to pass into the deeper tissue of the eye. Even when the scar is dense and there is no fistula, bacteria may enter (Dolganoff and Sokoloff).

Symptoms.—If the cornea is clear, a yellowish reflex is seen shining through the pupillary space, there are retraction of the periphery of the iris and bulging of its pupillary border.

Usually, one or two synechiæ are present, and the tension is diminished. In addition to this there may be a pericorneal zone of congestion connected with the inflammation of the iris and ciliary body.

When the exudate in the vitreous is circumscribed, the symptoms at the first glance are not unlike those of glioma of the retina, and the name *pseudoglioma* has been given to this condition, especially as it is seen in children. It is, however, to be distinguished from a true glioma of the retina by the history of the case, the usual presence of the signs of iritis, the retraction of the periphery and bulging of the pupillary border of the iris, and the diminished tension of the globe.

These cases of *pseudoglioma* or *ophthalmitis* are especially noteworthy as they occur in children and young subjects suffering from meningitis. There is purulent inflammation of the uveal tract, with deposits of exudate in the vitreous which give rise to the yellowish appearance which can be seen through the pupil. The retina is detached, and the optic nerve inflamed. The affection has been attributed to an extension of inflammation from the meninges along the optic nerve, but Percy Flemming suggests that the meningitis and ophthalmitis is each the result of a pyemic process. The source of the pyemia may be middle-ear disease. Stephenson urges examination of the pus in the eye for the meningococcus (*diplococcus intracellularis meningitidis*). This micro-organism is also responsible for some cases of purulent conjunctivitis. Among 43 cases of ophthalmitis there have been 7 deaths, 6 from meningitis (see also page 447).

Treatment.—If pus has once formed in the vitreous, in the manner just described, no medicinal treatment is of avail; the ball will shrink, and enucleation is usually necessary. Intra-ocular injections of chlorin water have been recommended.

If, during the earlier stages of this affection—for instance, during the course of a low fever—the discovery is made that fine flakes of opacity are beginning to appear in the vitreous, it is possible that a vigorous supporting treatment may save the eye from destruction (Hansell). The possibility of the occur-

rence of such a condition during low fevers should lead the physician to frequent investigation of the eyes.

The second type of inflammation of the vitreous is that which is attended with the formation of opacities, and hence may be described under the most prominent symptom of the disorder:

Opacities in the Vitreous.—These are either *fixed* or *moving*, and vary considerably in shape, size, and somewhat in color. The opacities may appear in the form of membranes, bands, dots, threads, flakes, and strings; or, finally, the entire vitreous humor may give evidence of uniform loss of translucency, which on careful focusing resolves itself into a diffuse, dust-like opacity.

The fixed membranous opacities are usually adherent by two or more points to the choroid, retina, optic disc, and sometimes to the ciliary processes, and even to the posterior capsule of the lens. They may exist as a membrane which crosses the vitreous and covers the optic disc, or as membranous bands running from before backward, and may be coarse, dense, and organized, or fine and more like a cobweb in texture.

Method of Detection.—The examination of the vitreous is made after the manner described on page 122.

The rapidity with which the bodies move depends upon the consistency of the vitreous humor; if this is natural, the movement is slow; if it is fluid or semifluid, the movement is correspondingly rapid.

The different layers of the vitreous may also be examined for fixed opacities by means of the upright image in the ordinary way, by first finding the optic papilla, then gradually placing stronger and stronger convex lenses behind the sight-hole of the mirror until a + 16 D is in place, thus bringing everything into focus from behind forward. The observer's head must be close to the observed eye. In the same way Knapp has proposed to make use of the inverted image, gradually removing the convex lens from the eye and bringing into view the parts from behind forward until those which are anteriorly situated are in focus.

The *subjective* symptoms of vitreous opacities depend entirely upon their amount and density. There may be little or no depreciation of central vision, or this may be cut down and even entirely obliterated. Patients frequently complain of black and gray spots before their eyes; sometimes these assume fantastic shapes, and not infrequently these shapes repeat themselves so constantly that the patient is able accurately to describe them or even to draw them. The same symptoms may appear where there is no organic disease (page 525). Changes in the field of vision, pain, redness of the eye, or similar conditions will depend largely upon associated changes, and usually are absent if the vitreous alone is affected.

Cause.—1. *Refractive error*, generally high degrees of myopia associated with changes in the choroid and posterior staphyloma.

2. *Diseases of the eye*, chiefly cyclitis, iridocyclitis, uveitis, choroiditis, and retinitis.

The shape and character of the opacities vary with the condition which has caused them. In cyclitis and iridocyclitis inflammatory opacities are seen; in chronic and old-standing choroiditis flake-like or thread-like opacities are very common, especially in elderly people, and are probably due to hemorrhages having their origin in the choroid. In syphilitic choroiditis and retinitis, in addition to large, floating opacities, there may be a diffuse mist which resolves itself into the so-called *dust-like opacities* (*hyalitis punctata*), and is almost characteristic of the disease which has caused the original inflammation of the choroid and retina. The situation of these dust-like opacities is either diffuse through the entire vitreous chamber, or in its posterior layers, or anteriorly, in the neighborhood of the ciliary region.

3. *Injuries of the eye*, which have caused a hemorrhage from the choroid or ciliary region. The origin of the opacity is an extravasation of blood. In the latter case, as has already been mentioned, suppuration of the vitreous is likely to occur.

4. *Diseased Conditions of the System, Local or General.*—Exhaustion of infectious blood diseases or low fevers, widespread endarteritis, gout, syphilis, malaria, portal congestion,

constipation, anemia, and irregular or suppressed menstruation cause vitreous opacities; also the prolonged action of arsenic.

5. *Absence of Apparent Cause*.—Opacities of various shapes, often fine and thread-like, and commonly seen in old people, occur without evident disease of the uveal tract, retina, or optic nerve. Their presence in some instances is without serious import. Sometimes the vitreous is studded with minute light-colored spheres; probably a congenital condition, named *asteroid hyalitis* by Benson. White, glistening spots in the vitreous have also been described as evidences of *fatty degeneration*.

It will be seen, from what has been said, that the origin of vitreous opacities is from various morbid processes, and they may represent the result of an inflammation, a hemorrhage, or a degeneration of the vitreous cells or its constituent parts; that in most instances the opacities are secondary to changes in other portions of the eye; but that, both with and without suppuration, a primary inflammation may start in the vitreous body itself.

Prognosis.—This depends entirely upon the cause of the vitreous disease. If this has started in a purulent disease of the choroid or a purulent change in the vitreous has taken place, the prognosis is exceedingly unfavorable and the eye goes on to destruction.

If the cause of the disease is syphilis or other constitutional condition amenable to treatment, satisfactory clearing of the vitreous may be expected; even very dense opacities will disappear under proper treatment. When the opacities are due to hemorrhage, the absorption of the clot is not so likely to take place. Both hemorrhagic opacities and others are subject to relapses.

Treatment.—In any case of vitreous opacity, provided the general fundus of the eye-ground justifies this, and there is reason to believe that eye-strain in any sense is connected with its cause, suitable lenses should be ordered, but the use of the eyes at close ranges should be discouraged.

In syphilitic vitreous disease the usual remedies are applicable. When the vitreous change depends upon an

exhausted condition of the system, supportive measures are indicated.

If the patient is in condition to receive this, excellent results follow sweats with pilocarpin or jaborandi. The drug may also be used in small doses not sufficient to produce sweating, and seems to have an alterative effect. Iodid of potassium and sodium are useful. Diaphoresis induced by Turkish baths or in an ordinary cabinet are useful.

If vitreous disease depends upon constipation and portal congestion, in addition to a regulated diet, cholagogue laxatives should be administered. Anemia and menstrual irregularities are evident indications for treatment; in the former case the combination of bichlorid of mercury with iron is useful. If there is an active inflammatory condition, local blood-letting from the temple should be practised; in fact, the treatment then becomes that of the acute inflammation which has started the disorder. The use of the galvanic current has been warmly recommended by some surgeons in vitreous opacities.

A dense membranous opacity, more or less fixed and general, may be subjected to a needle operation. According to Bull, an ordinary discission needle should be inserted in front of the equator of the eyeball and just below the lower border of the external rectus muscle, and the membrane divided.

Muscæ volitantes (*myodesopsia*) are the black specks and motes often seen floating in the field of vision, especially if the eye is directed toward a bright surface. They follow the movements of the eye, and are especially annoying during the act of reading, as they float across the page. They do not interfere with vision.

There is no true opacity of the vitreous, and the ophthalmoscope fails to detect in these instances any floating opaque particles. They are probably due to the shadows thrown upon the retina by naturally formed elements in the vitreous bodies, perhaps the remains of embryonic tissue; or, according to Gould, to the débris of vitreous catabolic change. Corpuscles in the retinal vessels may be seen by looking

through a dark-blue glass at a white cloud. They appear as small oval bodies.

Although of no serious import so far as sight is concerned, they produce an amazing amount of annoyance in nervous and sensitive persons. Patients frequently complain that they obscure an object, floating directly in front of it, and assume exaggerated and fantastic shapes. They are often ascribed by the laity to disorders of digestion and torpidity of the liver, and are aggravated by the habit which their possessors form of searching for them.

Treatment.—Any cause of eye-strain should be removed, and a course of alterative tonics may be ordered. In short, in troublesome cases the treatment is much the same as would be applied to an ordinary case of asthenopia.

Hemorrhage into the Vitreous.—As has already been stated, many vitreous opacities result from hemorrhages from the vessels of the choroid, ciliary body, or retina. Hemorrhage into the vitreous may occur in anemia, nephritis, diabetes, arteriosclerosis, myopia, and glaucoma. According to Ridley, if the hemorrhage arises from the retinal vessels, the hyaloid is usually detached and the blood lies between this membrane and the vitreous. If the ciliary body is the source of the hemorrhage, it usually bursts through the hyaloid into the vitreous. Retinal detachment may occur. Injury is a common cause of hemorrhage in the vitreous, and under such circumstances the entire chamber may be so filled with blood that it is easily detected in its natural color as a dark-red clot, sometimes being so dense that no reflex comes from the fundus.

Finally, in certain cases, generally in young male adults, *spontaneous hemorrhage* into the vitreous occurs, together with hemorrhage in the retina. According to Eales, such patients are liable to constipation, irregularity of the circulation, and epistaxis. Hutchinson thinks that gout may be a cause in some cases. There is marked disturbance of vision depending on the density of the clot, which is likely to be imperfectly absorbed.

Treatment.—This consists in local depletion, cardiac seda-

tives, laxatives, and later the administration of small doses of iodid of potassium or sodium. As in other vitreous changes, if the general condition permits it, a sweat-cure may be tried, either by means of the Turkish bath or with pilocarpin.

Synchysis (*Fluidity of the Vitreous*).—This is a softened or fluid condition of the vitreous, which, as has already been implied, can be positively diagnosticated, or, rather, assumed to be present, only by noticing the rapid movement of particles of opacity contained within it during motions of the eye. Although tremulousness of the iris is sometimes seen when there is decided fluidity of the vitreous humor, this symptom does not prove its condition, but only a lack of support by the crystalline lens owing to relaxation of the zonula. The tension of the eyeball may be diminished.

It occurs in elderly people with disease of the choroidal coat and with staphyloma. A fluid vitreous may be a complicating circumstance in an eye in which an operation is performed; for instance, in a cataract extraction, sometimes causing excessive loss of the vitreous after the corneal incision.

Synchysis scintillans is a term applied to a fluid vitreous which holds in suspension numerous scales of cholesterin which move with great rapidity across the ophthalmoscopic field and produce a striking picture, resembling a shower of brilliant crystals. Poncet has reported in this connection tyrosin and crystallized phosphates, but recent investigations seem to show that the appearance is due solely to cholesterin.

The affection probably depends upon a choroiditis, and is said to be more common among alcoholic subjects and those with arthritic tendency or any serious disorder of nutrition. The affection is, however, clinically at least, seen in eyes which apparently are not diseased in other portions, especially in old people, and may be present in advanced degree without depreciation of visual acuity.

Treatment.—This does not appear to have any influence. Succinate of iron has been recommended. The condition is a distinct contraindication to operative measures upon the eye.

Blood-vessel Formation in the Vitreous.—Occasion-

ally cases are examined which present an entirely new blood-vessel formation in the vitreous in front of the entrance of the optic nerve (Fig. 166).

Only a few vessels may be present, or, in extreme cases, the entire disc is obscured by a congeries of contorted vessels, the whole forming an extensive vascular veil of anastomosing capillaries coming directly from the nerve-head and having no connection with the retinal vessels (Harlan). The vessels may owe their origin to vitreous hemorrhages; in other cases the origin probably is of a specific nature (Hirschberg).



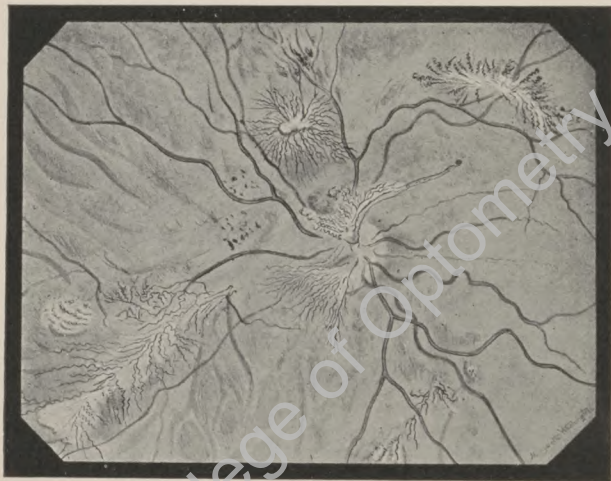

FIG. 166.—New blood-vessel formation in the vitreous.

Foreign Bodies in the Vitreous.—These are usually chips of steel, splinters of glass, or small shot. They may reach the vitreous by penetrating the sclera directly or by passing through the cornea and lens. The foreign body, if unremoved, may cause suppurative hyalitis in the injured eye, or sympathetic ophthalmitis in the fellow eye. The symptoms, diagnosis, and treatment of foreign bodies in the vitreous have been included with injuries of the sclera on pages 371-377.

Entozoa in the Vitreous.—*Cysticerci* in the vitreous are

exceedingly rare, except in Northern Germany, and here also, according to Hirschberg, their frequency in recent years has much diminished.

Another parasite which has been seen in the vitreous, the removal of at least one specimen being on record, is the *filaria sanguinis hominis*.

Detachment of the vitreous is a condition which, of itself, would not create blindness; but because it produces detachment of the retina, it is a change of the gravest import.

Traumatism, choroiditis, hemorrhages, intra-ocular growths, and staphyloma may cause it. The vitreous humor is said to be occasionally detached without change in its translucency, although opacities are usually present. Shrinking of the vitreous after a blow on the eye causes its hyaloid to be detached from the retina. In eyes removed after injury, stretching across the globe behind the lens, the so-called *cyclitic membrane* may be seen.

Persistent Hyaloid Artery.—During fetal life the vitreous humor is traversed by the *hyaloid artery*, which is an extension of the central artery of the retina, and proceeds from the optic nerve to the posterior surface of the lens. The vessel passes through a channel, having a delicate membranous lining, known as the *canal of Cloquet*. Obliteration of this artery begins at the end of the fifth month of gestation.

Sometimes obliteration fails, and the most important congenital anomaly of the vitreous is evident—namely, the persistence of some vestige of the hyaloid artery. It may appear in the following forms:

A rudimentary strand attached to the disc; a strand attached to the disc and a vestige also at the posterior surface of the lens; a strand passing from the disc to the lens; a similar strand containing blood; a strand attached to the lens alone; and a persistent canal (canal of Cloquet) without any remnant of the vessel. These are the most ordinary and well-recognized forms.

In addition to this, shreds of tissue and membranes on the optic disc, masses resembling connective tissue, and small cystic bodies are probably remnants of this artery. Its rôle in pro-

ducing posterior capsular cataract has already been described. The appearances are readily recognized by the ophthalmoscope, and require no further description than the names already given.

This classification has been condensed from the admirable monograph of Dr. De Beck who has written a most complete account of the anomaly. According to Uribe Troncoso, a free cyst developed from the ciliary processes may give rise to the appearance of a vesicle floating in the vitreous.

CHAPTER XV.

DISEASES OF THE RETINA.

Hyperemia of the Retina.—This condition, independent of a true inflammation, is not readily demonstrable with the ophthalmoscope.

Although the capillary network of the retina, invisible under ordinary circumstances, may, under other conditions, become evident (*capillary congestion*), the presence of a congestion is inferred, not by any alteration in the appearance of the retina itself, but by changes in the surface of the optic disc, generally known by the terms "*increased redness*" or "*undue capillarity*," and is associated with increase in the amount of the retinal striation which surrounds the papilla, so that its edges are veiled or slightly blurred. Such appearances are common in asthenopic and ametropic eyes, and in persons whose occupations expose them to the glare of artificial heat—*e. g.*, puddlers.

It is possible to speak with more confidence of a change in the caliber, course, color, and general size of the retinal vessels, or, in other words, of a hyperemia of the central system. Under these circumstances more than the normal amount of blood finds its way into these vessels, which consequently are distended, tortuous, or positively lengthened. Gowers divides hyperemia into an *active* type, when the increased amount of blood is sent to the retina because the systemic circulation is unduly filled—*e. g.*, in rapid action of the heart with fever, pneumonia, etc.; and a *passive* type, when there is failure of the blood to be returned from the eye, for example, in compression of the retinal vein. Then the veins are large, filled with dark blood, and often tortuous, while the arteries are unaffected or are smaller than usual.

Among the *general causes* of a stasis hyperemia may be

mentioned mitral disease, emphysema, violent cough, convulsive seizures, or, in short, any cause which is likely to produce engorgement of the veins of the head and neck, and to prevent the emptying of their contents into the great venous channels of the chest. Increase in the diameter of the veins is much more frequent than increase in the diameter of the arteries, while, on the other hand, increase in the diameter of the arteries is uncommon as compared with a diminution of their caliber (Loring). Pathologic significance must not be ascribed to apparent changes in the diameter of the veins, because eye-grounds are often crossed by large dark veins, the arteries being small by contrast, without definite local or general cause for the phenomenon.

Ordinarily patients with hyperemia of the retina do not complain of characteristic symptoms, but when this condition is connected with ametropia there are ocular pain, photophobia, and lack of eye endurance.

Treatment.—In hyperemia dependent upon refractive asthenopia the evident treatment is physiologic rest under the influence of atropin, and later a suitable correction with glasses. If severe, blood may be abstracted from the temples or dry cupping may be employed, and internally, bromid of lithium or sodium, with or without ergot, acts well. When the condition depends upon general causes, these furnish the indications for treatment.

Anemia of the retina should be looked upon not as a disorder of this structure, but as a symptom of local pressure or of some cause situated within the general economy.

The highest type of anemia of the retinal vessels is seen with stoppage of the circulation by an embolus, and occurs in marked degree as the result of compression, in consecutive atrophy of the optic nerve. Other causes of anemia of the retina are general anemia, cerebral anemia, and syncope.

Extreme narrowing of the retinal arteries is occasionally seen as the result of a vasomotor spasm—for example, in “sick headaches” and in true migraine. In these cases there may be temporary complete or partial (hemianopic) blindness. If the blindness approaches from above downward, the ob-

struction is in the retinal circulation, but if it assumes a lateral form, the cortical visual centers are probably affected (Priestley Smith). Impeded retinal circulation may be attributed to the high arterial tension which is known to be present in some cases of migraine.

Under the name *ischemia of the retina* a condition is described in which, with complete blindness, there are pallor of the optic discs and extreme narrowing of the retinal blood-vessels. This has been seen in the collapse stage of cholera (Graefe), in whooping-cough (Knapp, Noyes), in erysipelas (Ayres), and under the influence of toxic doses of quinin and salicylic acid.

Treatment.—The flagging circulation should be stimulated by digitalis and strychnin. Nitrite of amyl has been employed in spasm of the retinal arteries. General anemia calls for its appropriate remedies.

Hyperesthesia of the Retina.—This is characterized chiefly by the *symptoms* which indicate a supersensitive state of the retina—dread of light, lacrimation, blepharospasm, neuralgic pain, and imperfect eye endurance.

Ophthalmoscopic changes may be practically absent, but in most instances those lesions will be detected which have been referred to under *congestion*, but which, adopting a name originally employed by Jaeger and used by Loring, may be described as *irritation of the retina*. These are: undue redness of the nerve-head, veiling of its nasal edges, from which, and from those above and below, distinct striation of the retinal fibers are evident, while streaks of light tissue can be followed along the course of the larger vessels. The margins of the disc are veiled by this retinal striation, and although the physiologic cup, if present, or the "light spot," may be unchanged, the general surface of the disc seems to be covered by a delicate layer of edematous tissue. At the same time the choroid reveals changes similar to those described on page 433, or else is distinctly granular and macerated. Often the entire fundus fails to present a distinct ophthalmoscopic picture, and may be described by saying that the details of the eye-ground are not sharply seen by the aid of any correcting glass.

Causes.—Hyperesthesia and irritation of the retina are usually caused by errors of refraction and anomalies of muscle balance, especially in neurasthenic and hysteric subjects. They also owe their origin to chronic headache, neuralgia, sexual abuses, prolonged fevers, pulmonary disorders, and exposure to bright light. In a series of cases which the author has reported, oxaluria appeared to be the source of trouble.

In some instances of retinal irritation the cause seems to be dependent upon changes in the nasopharynx; for example, engorgement of the septum, associated with myxomatous and hypersensitive spots, vasoparetic and infiltrated turbinates, and secondary changes in the pharynx and larynx. Just as areas of hyperesthesia in these regions may be part of a general neurosis, so, also, they may be both directly and indirectly connected with a hyperesthetic condition of the retina, and the eyes will not grow comfortable until the nasal disease is cured. It is probable that retinal irritation may sometimes be the forerunner of organic change in the optic nerve (Loring).

Treatment.—Spectacles are not a panacea, and although even slight errors of refraction should be neutralized, the correcting lenses alone do not suffice to relieve the symptoms. General tonics, rest, massage, and all measures calculated to overcome debility or existing neurosis are required. Although strychnin is usually indicated by the general conditions, it may aggravate an irritable retina precisely as it does irritations of nervous tissue elsewhere. The nasopharynx should be explored. The urine should always be examined, especially with reference to uric acid and oxalate of lime; in fact, a thorough examination of all organs should be instituted and treatment directed according to the findings. Retinal irritation is apt to be exceedingly stubborn.

Anesthesia of the retina (*neurasthenic or nervous asthenopia*), like several other disorders of the retina just considered, should be regarded not as an affection peculiar to the eye, but as one of the symptoms of a complicated neurosis. Very often the condition described in the preceding paragraph and the present affection are closely allied, and with neurasthenic

asthenopia there may be marked hyperesthesia and irritation of the retina. On the other hand, such appearances may be entirely absent.

The *subjective symptoms* of this condition have been arranged by Wilbrand and others as follows: Headache, particularly throbbing in the brow and temples, occipital distress, pain in the back of the neck and spine, vertigo, *muscæ volitantes*, defective accommodation, intolerance of light, and improvement in vision in the dusk and through tinted glasses. Any attempt at concentrated vision is followed by a rapid disappearance from view of the object which is to be fixed. There are diminution of central vision, sudden attacks of obscuration of vision, processions of scotomas, visual hallucinations, lack of fixation of the optical memory images, persistent and confusing after-images, colored vision—for example, erythropsia—and a red appearance of the pages of a book, the letters of which seem to be green.

In this affection peculiar alterations of the visual field, the so-called fatigue contractions, appear. The following forms have been described: The *shifting* or *displacement type*, originally investigated by Förster, in which the visual fields differ according as the examination is conducted from the temporal side to the nasal, or from the nasal side to the temporal, the contraction being pronounced on the nasal side in the former, and on the temporal side in the latter; the *exhaustion type* of Wilbrand, in which the test-object is moved from the temporal side to the nasal, and from the nasal side to the temporal, several times in succession, across the entire width of the perimeter—indeed, as often as the field continues to diminish; *unstable concentric limitation*—that is, a field which is constantly changing during the examination; the *exhaustion-spiral type*, in which the tracing of the visual field appears coiled like a watch-spring, in consequence of its limits, becoming concentrically smaller; and, finally, the *recuperation-extension type*, in which the restricted field may extend during rest or by a strong effort of will.

The "oscillating field" described by Wilbrand and O. Koenig may also be found, in which the object disappears

and reappears several times in the same meridian, and in which a similar oscillation occurs with colored test-objects. Such fields are not only encountered in so-called nervous asthenopia, but with the retinal exhaustion which is found in a variety of conditions.

Patients thus affected are for the most part women, often the subjects of ovarian and uterine diseases, neurasthenia, hysteria, and chlorosis. It is not an uncommon affection in children between the ages of nine and fifteen, in whom, in addition to reduction of central visual acuity, there is marked contraction of the visual field. Pure types of retinal asthenopia are also seen in men.

In addition to the local symptoms described in connection with the visual organ, these patients have a host of general disturbances indicative of their defective nutrition and nervous tone. In short, they complain of that series of symptoms which has been classified under the much-abused term neurasthenia, or increased excitability of the nervous system, with a tendency to rapid fatigue.

Treatment.—This is directed largely toward the general condition, and includes in the most advanced types all that is meant by the term "rest-cure," namely, rest with seclusion, forced feeding, massage, and electricity. Tonics of various kinds are indicated, and ascending doses of *nux vomica* and strychnin are especially valuable, provided the retinas are not distinctly congested. Under proper circumstances, other cases are suitably treated by graduated exercise.

Although tinted glasses are recommended, they are not always advisable lest the affected eyes becomes too much accustomed to the dull light afforded through such protection. Any error of refraction should be corrected, but spectacles of all types, and all treatment directed toward the ocular muscles, are not alone sufficient to cure these cases—cases, moreover, which are constantly subject to a relapse of their symptoms.

Retinitis.—Under the general term *retinitis* are included the various types of inflammation of the retina.

Varieties and Causes.—Retinitis, like iritis and choroiditis,

may depend upon constitutional disorders, altered states of the blood and blood-vessels, infections, toxins, and traumatisms, or be due to an extension of a diseased process from an inflamed iris, ciliary body, or choroid—that is, the retinitis is either *primary* or *secondary*. Retinitis is often classified according to the probable etiology—for example, *syphilitic*, *renal*, *diabetic*, *hemorrhagic*, etc., retinitis. It is further divided, according to its character, into *circumscribed* and *diffuse*, and was formerly separated, according to its supposed pathologic nature, into *serous* and *parenchymatous* retinitis.

Pathology.—In the acute stage of retinitis the retina shows edema and infiltration with leukocytes and red blood-corpuscles. White areas are visible, due to fatty degeneration of both nervous and supporting tissues, varicosity and swelling of the nerve-fiber, and to masses of fibrinous exudate in the granular and nuclear layers. The blood-vessels are thickened, often obliterated, and the supporting tissue hypertrophies. In the later stages of atrophy the retina consists of a connective-tissue network which contains many pigment cells; the nervous elements disappear, and the blood-vessels are converted into solid cords. In brief, as Ginsberg summarizes the matter, the changes which present themselves for consideration include edema and exudation, hemorrhage, and small-celled infiltration; proliferation of the neuroglia and the vessel-wall connective tissue; degeneration of the retinal elements, the vessels, and the neuroglial tissue; and pigmentation.

Symptoms.—Certain *objective* and *subjective* symptoms are present in most of the forms of retinitis.

1. *Loss in the Transparency of the Retina.*—This may manifest itself as a faint, diffuse haze, a circumscribed opacity and swelling, or as streaks of white infiltration, especially along the lines of the larger vessels.

2. *Areas of Exudation.*—These are an advanced stage of the condition just described. They appear as white spots, sometimes discrete, sometimes confluent, or as patches of bluish-gray, buff, or yellowish color. They should be differentiated from the shining white plaques due to atrophy of the choroid by their softer tone, their situation, and because there

is an absence of accumulation of choroidal pigment. They may be present anywhere in the retina, or localized in the macular region.

3. *Tortuosity of the Vessels and Change in their Caliber.*—The veins are darker than normal, unduly wavy in outline, or positively lengthened in their course. The arteries may not be materially changed, but the finer transverse branches are often very tortuous, and both sets of vessels are liable to displacement from their normal level as they cross areas of thickening, or to partial obscuration by the puffy and infiltrated retina. Many vessels invisible in health become injected in retinitis and form a fine red striation, passing from the nerve-head. Pulsation of the vessels is readily induced by pressure.

4. *Hemorrhages.*—These occur either in the fiber-layer or the deeper portions of the retina. The presence of retinal hemorrhage alone, however, does not indicate the existence of inflammation, as it may occur quite independently of retinitis.

When the hemorrhage is placed in the nerve-fiber layer, it usually assumes a *flame-shape*, with frayed or feathery edges; when its situation is in the deeper layers, it has a cleaner-cut border and more rounded shape.

5. *Changes in the Nerve-head.*—More or less change in the optic papilla is present: undue redness, loss of the distinctness of its margins, obscuration by the swollen and puffy retinal fibers, or finally positive inflammation or neuritis. Atrophy of the disc is commonly present after severe retinitis.

6. *Pigmentation.*—Black spots of pigment mark the situation of former retinal hemorrhages. Pigment in the retina, like hemorrhages, although in many instances a sequence of retinitis, is of itself not necessarily a symptom of inflammation of this membrane.

The difference between pigment in the retina and in the choroid has been described on page 435.

7. *Atrophy of the Retina.*—This, like atrophy of the choroid, may indicate a former hemorrhage or an area of inflammation. All the retinal layers, as well as the choroid, may be

involved, exposing a white patch of sclera (*atrophic choroido-retinitis*) or only the superficial layers may be affected, and the spot may be marked by a permanent whitish or yellowish opacity. Contraction of the vessels and white tissue along their coats are often seen after retinitis.

In addition to the ophthalmoscopic signs there are:

1. *Change in Visual Acuity*.—Central vision is *diminished* in direct proportion to the severity of the case and the situation of the inflammatory action. In the early stages of simple retinitis there may be *increased* visual acuity, although this is more common with retinal irritation than with inflammation.

2. *Change in the Field of Vision*.—This may be irregularly or concentrically contracted, or scotomas may appear in its center.

3. *Distortion of Vision*.—This occurs under two forms: (*a*) Objects appear to be reduced in size (*micropsia*); (*b*) objects appear to undergo change in their contour or shape (*metamorphopsia*). Vertically placed parallel lines, on the one hand, appear to be bulged outward, and on the other to be bent inward. Fine parallel lines may appear *wavy* to a normal eye.

4. *Pain and Photophobia*.—Acute pain is almost always absent, even in violent forms of retinal inflammation; indeed, it is much more likely to be present in the less pronounced grades.

Usually the sensation is one of discomfort rather than of actual pain. Photophobia may or may not be present. It is never a marked sign, although comfort ensues from the use of tinted glasses.

Diagnosis.—The diagnosis of retinitis depends upon the essential symptom of the disease—opacity or loss of transparency in the retina. All the other symptoms which may be present—exudation, hemorrhages, pigmentation, and atrophy—help to make up the clinical characteristics of the various types, but in themselves are not diagnostic of inflammation of this membrane.

Much diagnostic aid is obtained by noting the effect of the disease upon vision, especially under the influence of diminished illumination, and when acuity of sight fails quite out of proportion to the amount of the light reduction, the student should

at once be upon his guard. Investigation of the light-sense in the manner already described (page 78) is important. If the coarse changes detailed in the general symptom-grouping are present, the picture is readily interpreted.

Course, Complications, and Prognosis.—The course of a retinitis, like any other inflammation, may be *acute* or *chronic*, and its progress of long or short duration. When the retina and choroid are simultaneously inflamed, a common complication is change in the vitreous (*vitreous opacities*), and an almost constant association is inflammation of the optic papilla, leading to atrophy in prolonged cases (*retinitic atrophy*).

The *prognosis* may be favorable, grave, or positively fatal, depending upon the extent of the inflammation, its situation in the inner or outer layers of the retina, and the cause. Before giving a prognosis the surgeon must always attempt to estimate the extent of the permanent disability which is likely to remain in the form of atrophy of the membrane or secondary changes in the papilla. Other things being equal, the prognosis of syphilitic retinitis is the most favorable.

Treatment.—This, in general terms, demands perfect rest for the inflamed organ. In sthenic cases, in the early stages, blood-letting from the temple is indicated.

The remedies most likely to afford relief are the various forms of mercury, iodid and bromid of potassium, ergot, and pilocarpin diaphoresis and Turkish baths. Special methods of treatment are reserved for the sections devoted to the several clinical varieties.

Types of Retinitis.—As an introduction to the special varieties of retinitis which will presently be considered, it serves a useful clinical purpose to refer to two types of retinitis formerly described under the names *serous* and *parenchymatous retinitis*. The first type, also called *retinitis simplex*, *diffuse retinitis*, and *edema of the retina*, is a condition characterized by an infiltration, especially of the nerve-fiber and ganglionic layer of the retina, causing opacity and edema, together with hyperemia, most marked in the veins.

The opacity varies from a delicate veiling to a decided gray-white opacity, most noticeable around the nerve-head, the

margins of which are veiled or hidden. From this point the grayish opacity shades out into the surrounding retina. The disc is not swollen: it is simply hidden by the edematous infiltration, or, if the edema is not marked, it is very red and its margins obscured by the radiation of finely injected capillaries from its margins. The veins are dark, fuller than normal, tortuous, and often partly covered by the swollen tissue; the arteries are not much changed in size, unless perchance they may be reduced in caliber by compression. Hemorrhages are rare, and exudations in the macular region are uncommon.

There are no external signs of this form of inflammation. Both direct and indirect vision are affected, the former being "foggy"; the latter concentrically contracted.

The second type, also called *deep retinitis*, includes those forms of retinitis in which, in addition to edematous infiltration, opacity of the retina and venous hyperemia, there are pronounced cellular infiltration and structural change, leading finally to atrophy of the elements.

Exudations of yellowish or gray color are visible, occurring in patches throughout the eye-ground, and often localized in a characteristic manner in the macula. Small hemorrhages are commonly present, and the morbid processes may attack the sheaths of the vessels, causing thickening and hypertrophy.

There are no diagnostic external manifestations. Deeply seated pain of a dull, aching character may be present. Vision is often much disturbed, varying from a mere fogginess in the outlines of objects to an almost absolute loss of sight. Contraction of the field of vision and positive scotomas are demonstrable, and the phenomena of distortion of objects are apparent. The disease may be circumscribed or diffuse, and localized in the external or internal layers, or affect both of these and also involve the choroid.

The **prognosis** of the second variety is always grave, and although in certain cases absorption of the products is possible, compression and atrophy of the nervous elements must result in most instances. Independently of the fact that so-called serous retinitis may be the initial change of other forms presently to be described, it has been ascribed to cold, to undue

light and heat, and to the influence of refractive error in eyes worked under the disadvantage of imperfect illumination. The other type depends, as a rule, upon various constitutional disorders, or occurs in association with other diseases of the eye.

Partaking of the nature of one or the other of these forms there are certain clinical types:

Syphilitic Retinitis.—The syphilitic forms of retinal inflammation have been divided by Alexander into: (1) *Cho-*

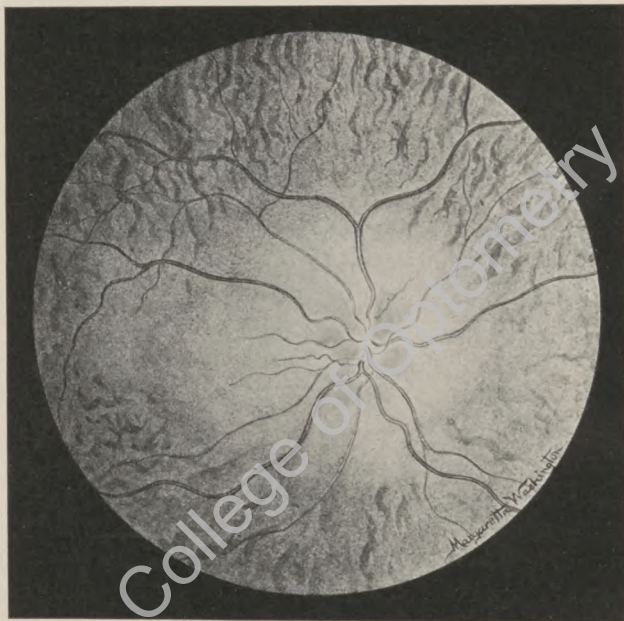

FIG. 167.—Syphilitic retinitis.

roidoretinitis; (2) *simple syphilitic retinitis*; (3) *retinitis with exudations*; (4) *retinitis with hemorrhages*; and (5) *central relapsing retinitis*.

The *first form* in the opinion of many authors is really a disease of the choroid, and the pathologic changes of cellular infiltration, exudation, atrophy, and proliferation of the pigment epithelium are found in the choroid, between the choroid and retina, and in the adjacent retinal layers. G. Nagel, how-

ever, points out that in specific *retinochoroiditis* there are changes in the retinal vessels—that is, a *syphilitic endarteritis*. The pigment changes are produced by wandering and proliferation of the retinal pigment. The choroid is markedly altered; sometimes the choriocapillaris completely disappears. In other words, the retinitis does not depend exclusively upon a choroiditis, nor does the contrary relationship hold good.

The following signs are visible: Opacity of the vitreous, especially in the posterior portion, which resolves itself into fine points or dust-like particles, and stretches out to the periphery like a cloud; loss of transparency of the retina surrounding the nerve-head, which may be unduly hyperemic, and on account of the fine opacity in the vitreous, may give the impression that it is swollen; numerous yellowish or white spots of exudation bounded by pigment beneath the vessels of the retina in the periphery of the eye-grounds, and white spots in the macula; and, finally, occasional participation of the iris and posterior layer of the cornea.

The *subjective* symptoms are: Depreciation of central vision, very marked in the later stages; night-blindness and great lessening of visual acuity under weak illumination; irregular and concentric contraction of the visual field and the formation of ring scotomas as well as positive scotomas in the center of the field; and shimmerings, dancing spots and circles (photopsias), and distortion of objects in the form of micropsia and metamorphopsia due to separation of the rods and cones by the effusion.

In the *second form* there appears to be a localization of the disease in the retina, particularly its inner layers, and this tissue is, as Schöbl expresses it, first, and often alone, selected by the syphilitic poison. The ophthalmoscope reveals a gray opacity surrounding the nerve-entrance, and stretching out in lines along the vessels; the papilla is discolored, cloudy, and has been compared to a yellowish-red, oval body seen through a covering of fog. The veins are darker than normal; the arteries usually are not materially changed.

Other objective symptoms in syphilitic retinal disease are

floating vitreous opacities, exudations along the lines of the vessels (*retinitis with exudations, perivasculitis*), and extravasations of blood, usually round in shape, attributed to disease of the vessel-walls (*endarteritis*) or to the formation of thrombi (*retinitis with hemorrhage*). Hemorrhages in syphilitic retinitis, however, are of comparatively rare occurrence.

According to Haab, *syphilitic endarteritis* is a comparatively rare disease, and may present the following lesions: Visible opacity of the walls of the arteries and rarely of the veins, so that the blood-columns of the diseased vessels are accompanied with lateral white lines; almost invisible disease of the vessel-walls, manifesting itself, as in senile sclerosis, by a narrowing of the blood-columns, and sometimes associated with extravasations of blood; an opacity corresponding to that caused by an obstruction of the central artery or one of its branches, and appearing as a gray-white or a milky area, with ill-defined edges, in which at times considerable hemorrhage may take place; and groups of circumscribed white patches, somewhat resembling those seen in albuminuria.

Date of Occurrence.—Diffuse syphilitic retinitis may occur in congenital and acquired syphilis. In the acquired form of the disease it appears from one to two years after infection, sometimes as early as the sixth month, and is found in about 8 per cent. of the cases (Alexander). One eye alone may be affected, but usually after several months the second eye is also involved.

True retinitis must not be confounded with the so-called "retinal irritation" commonly seen in association with iritis, and the symptoms of which have been described under hyperemia. Retinitis, however, may accompany or follow iritis.

Course and Prognosis.—Although the onset of syphilitic retinitis may be sudden, the course is essentially chronic.

The *prognosis* largely depends upon the stage at which treatment is begun and the vigor of the measures employed. Delayed or neglected treatment may lead to the grave consequences of extensive choroiditis, pigmentary degeneration in the retina, and atrophy of the optic disc. Even under favorable circumstances improvement may be temporary and many stubborn relapses occur.

Treatment.—The same constitutional measures recommended in the treatment of syphilitic iritis (page 391) are applicable and should be vigorously employed. Usually a mydriatic is advisable, and in any event dark glasses may be worn.

Central relapsing retinitis (retinitis macularis) belongs to the late manifestations of syphilis, and appears in the form of a gray or yellow area in the macula, or as numerous small, yellow or yellowish-white spots and pigment dots, or as a diffuse

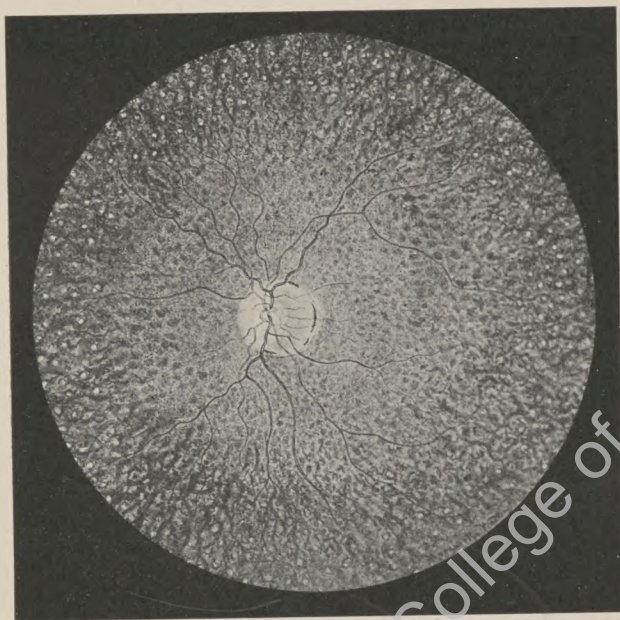

FIG. 168.—Appearances of the eye-ground in hereditary syphilis (from a patient in the University Hospital).

opacity of this region. The papilla and its surroundings are unaffected. It is a rare form of syphilitic retinitis, stubborn in its character, and prone to relapse.

Hereditary Syphilitic Choroidoretinitis.—Various types of hereditary syphilitic affections of the retina and choroid occur, and they have been particularly well described and depicted by Haab and Sidler-Huguenin. Whether the primary

seat of the disease in these cases is in the retina or in the choroid has not, in Haab's opinion, been definitely settled. According to these authors, some of the following types may be encountered: (1) The periphery of the eye-ground presents a somewhat leaden color and contains black circular and triangular patches of pigment. The remainder of the fundus is thickly covered with reddish-yellow spots placed upon a dotted brownish-black surface. Occasionally these lesions are not extensive and cover only certain portions of the fundus, especially the periphery. (2) Chiefly in the periphery of the eye-ground roundish black foci of pigment, discrete and confluent, are evident, interspersed with linear and circular yellowish patches. The lesions are not infrequently seen after the subsidence of interstitial keratitis. (3) In place of gray and black lesions, whitish circular or confluent patches may be found in the periphery of the fundus. Sometimes these types are mixed, and in some severe cases there are coarse choroidoretinitis, diseased retinal vessels, and atrophy of the optic nerve. There may be diminution of central vision, contraction of the field of vision, and night-blindness, symptoms which are absent in mild manifestations of the disease.

Metastatic Retinitis (*Septic Retinitis*).—This term has been applied to an affection especially seen in surgical pyemia and puerperal septicemia, and is characterized by small, circumscribed white spots near the papilla and in the macular region. Usually both eyes are involved, and numerous small hemorrhages may be seen. These spots are due to fatty degeneration of the capillaries and infiltration of the retinal fibers, caused by the infectious emboli in the vessels.

The spread of the inflammation to the choroid and the relation of this condition to purulent *metastatic ophthalmitis* (choroiditis) has been described on page 448). This condition is also sometimes called *embolic panophthalmitis*.

An independent or *primary suppurative retinitis* may be caused by injury—that is, by a penetrating foreign body (see also page 373).

Treatment.—The prognosis and treatment of suppurative retinitis does not materially differ from that recorded in con-

nection with metastatic ophthalmitis. Occasional recoveries are recorded, with preservation of eye-sight.

Hemorrhagic Retinitis.—Although the mere presence of hemorrhages in the retina does not necessarily mean the coexistence of retinitis, if signs of inflammation are added, the term hemorrhagic retinitis is suitable.

In a typical case the appearances are as follows: Swelling of the papilla, its edges being clouded or hidden by an opaque infiltration of the surrounding retina; darkly tortuous and distended veins, but small arteries; and numerous hemorrhages, linear, flame-shaped, irregular, or round in shape.

The size, number, diffusion, and localization of the hemorrhages vary. Thus, they may be everywhere throughout the eye-ground, or grouped especially in the macular region or around the papilla. If white spots are present as the result of degeneration after absorption of the blood, the appearances may closely resemble those seen in so-called renal retinitis, which, indeed, may be one of the types of hemorrhagic retinitis.

Causes.—Hemorrhagic retinitis occurs with diseases of the heart and of the blood-vessels—*e. g.*; hypertrophy, aneurysm, and endarteritis; in suppressed menstruation; at the climacteric; and in a variety of general and local diseases, sometimes presenting types presently to be described under special clinical designations. More rarely, retinitis with hemorrhages is caused by secondary syphilis.

The hemorrhages may be due to rupture of retinal vessels, whose coats have become degenerated—in other words, they depend upon endarteritis; but recent investigations show that in many cases, although the arteries may be diseased, there is even more extensive change in venous coats, and there may be thrombosis of the central vein. The disease is often monocular. No doubt in many cases the presence of the hemorrhages determines the retinitis by causing irritation of the retinal fibers, and in this sense both the extravasation and the inflammation are symptoms of the vascular disease, which is the primary affection.

Prognosis.—This is unfavorable because the ocular condi-

tion may indicate a grave vascular or cardiac malady, and may be the forerunner of extravasations in vital centers. Sight may be seriously impaired. Secondary changes in the retina and optic nerve are likely to follow; sometimes glaucoma results.

Treatment.—The therapeutic measures must be governed by the general condition. F. R. Cross recommends subconjunctival blood-letting, and wet-cupping the temple has been advised. Often iodid of potassium and iodid of sodium are indicated, with or without cardiac sedatives. Ergot has been recommended, and also small, not diaphoretic, doses of pilocarpin. Any congestion of the portal circulation, which in itself may originate the disorder, should be regulated by suitable laxatives. Various subconjunctival injections have been tried; the author has had no experience with them in this disease.

Albuminuric Retinitis (*Renal Retinitis*; *Papilloretinitis*; *Retinitis of Bright's Disease*).—**Symptoms.**—In a typical case, beginning in the macula or its immediate neighborhood, and continuing to be most numerous in this region, variously shaped and placed white spots appear. These at first may be small, discrete, and sharply separated, but later, or under other conditions, they form a somewhat star-shaped figure, the rays of which surround the fovea, but for the most part do not involve it. Occasionally, instead of a stellate arrangement, the white spots and lines, somewhat radially placed like spokes in a wheel, affect this neighborhood in part, but do not completely encircle it.

At some distance from the papilla, and often surrounding it, larger yellowish-white or white spots are seen, which may coalesce and form a ring-shaped zone around the nerve-head, broader than its own diameter. This striking, wide, white area has been compared to snow, and designated "the snow-bank appearance of the retina."

Another feature, but unlike the white spots having no pathognomonic appearances, are the *hemorrhages*. They may be linear, flame-shaped, or round, or mere flecks scattered here and there, and found with difficulty, or they constitute large, dark-red extravasations. Moreover, they are not constant,

PLATE III.



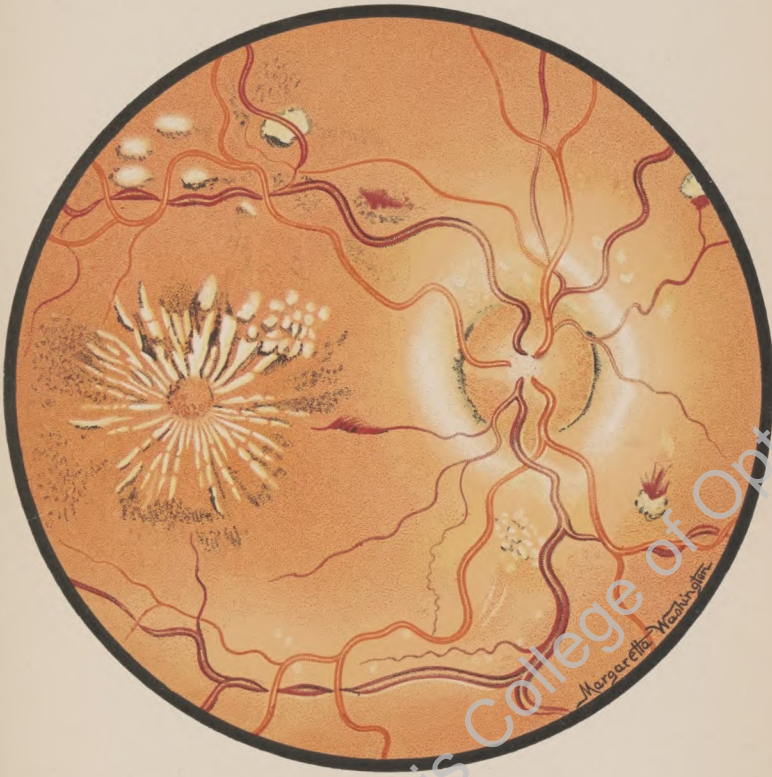

Albuminuric retinitis; star-shaped figure in the macula; the circulation in the distended veins impeded where the latter are crossed by the arteries which are undergoing sclerotic changes.

Digitized by Illinois College of Optometry

like the white spots, but at times disappear, leaving white marks which denote their former situation. Sometimes they occur in great numbers, like fresh explosions. To a certain extent they are indications of the violence of the disease.

The blood-vessels may run over the white plaques, or may be buried in the swollen retina. Sometimes a vessel disappears beneath the infiltration, to reappear at some distance beyond. The veins are dark and often tortuous; the arteries, as in other forms of retinitis, are not materially altered in size. In the later stages the vessels exhibit lack of transparency of their walls, in the form of white tissue along the sheaths, or they are actually converted into white strings.

Finally, the optic papilla and its immediate surroundings may be intensely hyperemic, or a swelling of the nerve-head occurs, quite indistinguishable from that of *optic neuritis*, as it is seen in tumor of the brain. Under any circumstances the edge of the papilla is clouded, but not necessarily swollen, the surrounding retina finely clouded, and traversed with numerous radiating injected lines, like those described in other types of retinitis. Quite commonly the changes in the papilla directly join the band of fatty infiltration already described, surrounding the end of the optic nerve.

The chief, in fact the only, *subjective* symptom is depreciation of vision, which may vary from a slight and gradual impairment to complete blindness. It is a well-known fact that Bright's disease is often discovered by an ophthalmoscopic examination, the patient being ignorant of the fact that he is the subject of serious organic malady. The visual field may be altered according to the situation of the retinal lesions, and may contain blue-blind areas. According to Gerhardt, blue-blindness may be a sign of contracted kidney.

Forms of the Disease.—Two varieties have been recognized—an *inflammatory* or *exudative* and a *degenerative* type. Often the two are combined.

The former may be present as violent *neuroretinitis* from the beginning, or it may start as a degenerative type and assume inflammatory action. The latter begins without inflammatory changes, the white spots are small, often quite

minute, and separated by comparatively normal areas, and the hemorrhages, if present, are inconspicuous, being confined largely to the nerve-fiber layer. The arteries are sclerotic, the veins dark, and the disc, in the early stages, blurred and indistinct, but there is no peripapillary zones of white exudate and no macules figure. If hemorrhages are the most conspicuous feature of the disease, the term *hemorrhagic* is applied; if the changes are almost wholly confined to the optic papilla, the *neuritic* or *papillitic* type is developed. Samuel West draws a sharp distinction between degenerative and exudative albuminuric retinitis, and associates the former with granular kidney and the latter with parenchymatous nephritis. The exudative variety is inflammatory and probably toxic in origin; the degenerative depends on vascular changes.

Often small hemorrhages and comparatively insignificant dots in the macula may be the signs of renal retinitis, and consequently of renal disease. Among early signs of renal retinitis are changes in the capillary circulation, and dilatation and tortuosity of the small vessels around the macula, while the nerve-head assumes a congested, brick-red color. In every case of retinal disease the urine should be frequently and thoroughly examined.

Causes and Date of Occurrence.—While in general terms Bright's disease is the cause of the retinitis which bears its name, it most frequently occurs with chronic interstitial nephritis. It may also be caused by chronic parenchymatous nephritis, especially in the so-called inflammatory form. The retinitis seen with pregnancy is most commonly due to albuminuria, and the disorder is also found with scarlatinal nephritis. Usually both eyes are involved, but unilateral albuminuric retinitis is not a rarity (Knies), a certain percentage of cases maintaining monocular retinal lesions until death. In another large percentage of cases the unilateral character of the affection is temporary, both eyes ultimately becoming affected. In general terms it is probable that the renal disease must be present for some months before retinal lesions appear. The age at which patients are attacked is usually stated to

vary from thirty to sixty, the most prolific single decade, according to Nettleship, being from fifty to sixty. Children and young persons are, however, not exempt.

Course, Pathology, and Prognosis.—The course of typical renal retinitis has been divided into the stage of hyperemia of the papilla, opacity of the retina, and hemorrhages; the stage of fatty degeneration; and the stage of retrograde metamorphosis and atrophy.

The white spots may subside, but rarely disappear entirely, the macular changes being most permanent. Discoloration and atrophy of the papilla, contraction of the vessels and the formation of white tissue along their walls, and pigment changes in the retina finally result.

The *pathologic changes* are found chiefly in the macular region and in a zone surrounding the nerve. The retina is thickened by the presence of the so-called inflammatory edema and by hypertrophy of its nervous and supporting tissue. The glistening spots in the macular region are due to a fatty degeneration of the exudate and of the retinal elements. Their star-shaped arrangement depends upon the oblique direction of the fibers of Müller in this position. Many fatty granular cells and deposits of coagulated fibrin are seen, particularly in the nuclear layers. Hemorrhages are present, but not necessarily a pronounced feature. In the early stages the vessels show thickening of the adventitia, and later pronounced hyaline change and proliferation of the lining endothelium. The nerve in many cases is swollen by the inflammatory edema. The same causes which originate disease of the blood-vessels of the kidney originate also the alterations in the retinal vessels, and to these alterations the chief rôle must be ascribed in causing the various types of retinal lesions. Indeed, some authorities maintain that so-called albuminuric retinitis is entirely the outcome of disturbances in the circulation—that is, depends on arterio- and phlebosclerosis and their sequels. Sclerotic changes in the choroid vessels are also present.

Detachment of the retina, hemorrhage into the vitreous, embolism and thrombosis of the vessels, extravasations into

the choroid, and more rarely glaucoma, have been described as *complications* of this affection.

The *prognosis*, so far as vision is concerned, depends upon the extent of the lesions and of the involvement of the macula. In general terms it is unfavorable, although fair vision is often retained. Sometimes the exudate practically disappears. In so far as the life of the patient is concerned, albuminuric retinitis is a most unfavorable symptom, and the majority of patients die within two years after its detection, and a considerable percentage within the first year of its development. There are, however, many exceptions to the rule, and the records show that patients have lived five, seven, and even a greater number of years after the retinal lesions have appeared. Improved methods in therapeutics may in future show an improvement in prognosis.

In the albuminuric retinitis of pregnancy the prognosis, in so far as it concerns the vision and the life of the patient, depends upon the duration of gestation. With the termination of pregnancy the inflammatory deposits (the type most often is inflammatory) may subside, and good vision may be restored, provided the process has not continued so long that the secondary changes already described have taken place. For this reason the induction of premature labor has been recommended as a therapeutic measure, and if the visual disturbances appear during the first six months of gestation usually the pregnancy should be terminated if sight is to be saved.

Diagnosis.—In wide-spread albuminuric retinitis the changes detailed in the symptom-grouping are quite characteristic, and may be said to be well-nigh pathognomonic of kidney disease, but the so-called typical cases are not as frequent as those in which the lesions are not so evident, and the significance of the retinal disease must be decided by general examination.

Neuroretinitis from intracranial disease may simulate this affection, and often only a careful study of the urine and the general symptoms will establish the diagnosis (see also page 595). The question becomes still more complicated if albuminuria is associated with brain-tumor.

In glycosuria and leukocythemia somewhat analogous appearances are found, and again an examination of the urine, as well as that of the blood, may be necessary before reaching a diagnosis.

The white spots are distinguished from plaques of choroidal atrophy by the absence of pigment-heaping. The snow-bank appearances differ from retained marrow sheath (page 584) by the fact that the latter stretches away from the margin of the disc, usually ending in a fan-shaped border, and is unaccompanied by the changes in the macula or by retinal edema. Fine lesions of the choroid in the macular region may be mistaken for somewhat similar retinal changes; but they are more scattered, more yellow in color, usually unassociated with distinct loss of vision, and less liable to assume a stellate or radial appearance.

Treatment.—Local measures are practically of no avail. The case must be managed on the general principles suited to the form of kidney disease which is present. A proper remedy in most cases is iron, usually in the form of the tincture, and often advantageously combined with bichlorid of mercury.

Diabetic Retinitis.—This occurs in several forms. It is always bilateral, but both eyes may not be affected at the same time.

Hirschberg describes two varieties of diabetic retinitis—an *exudative* and a *hemorrhagic* form. They usually are late manifestations of diabetes, and are seen at a time when gangrene, carbuncle, hemiplegia, and other serious complications of this disorder arise. In any case of diabetes of long duration retinitis is seldom absent, although it may sometimes be difficult to find the lesions, because they may exist in the periphery of the eye-ground. This is especially true if the complication of high myopia, or cataractous lens, is present.

More commonly than in the retinitis of albuminuria, opacities and hemorrhages occur in the vitreous humor, and a condition analogous to proliferating retinitis may arise. The student should never neglect to make an examination for sugar in the urine in any case in which he finds hemorrhagic retinitis or small hemorrhages associated with white spots of exuda-

tion, especially around the macula. To a collection of small white spots irregularly arranged in the macular region and between it and the disc, between which are numerous small hemorrhages, the name *central punctate diabetic retinitis* has been applied. By some authors this appearance is considered typical of diabetes. The vital prognosis is unfavorable, but not nearly so grave as in albuminuric retinitis.

Treatment.—There is no local treatment. The discovery of such a condition may lead to the finding of sugar in the urine, but more commonly the patient is already conscious of his disease and is under medicinal and dietetic treatment.

Leukocythemic Retinitis.—The retinal changes seen in splenic leukocythemia, to which variety of the disease they are almost exclusively confined, affect both eyes, usually one more than its fellow.

The most important ophthalmoscopic appearances are slight swelling of the papilla, pallor of its surface, veiling of its edges, and some opacity of the retina, especially along the lines of the vessels. The latter present a striking appearance. The veins are broad, distended, and of a somewhat rose-red color; the arteries, in contrast, narrow and orange-yellow, which color substitutes the ordinary fiery red of the choroid, the vessels of which, if they are visible, present a yellowish-red tint.

Very prominent lesions are white spots with red borders, especially near the equator and in the region of the macula lutea. The spots vary in size and are often somewhat elevated in appearance. They are due to a collection of lymph-corpuscles, and the red border to an extravasation of blood-corpuscles.

On the other hand, retinitis associated with leukocythemia may not present characteristic appearances, but may consist simply of a diffuse opacity of the retina, or appear in the form of hemorrhagic retinitis. When the yellow spots which have been described develop in the macula, it is sometimes difficult to distinguish the case from one produced by albuminuria. Indeed, albumin in the urine may be present with leukocythemia. In any doubtful case a careful blood examination will reveal the true nature of the disease.

Proliferating Retinitis.—This affection is characterized by dense masses of bluish-white or white color, which are developed from the retina and stretch out into the vitreous humor. They often cover a considerable portion of the fundus and hide the papilla, which may with difficulty be seen through the intervening spaces. Sometimes the masses follow the course of the blood-vessels, which in part may lie beneath them, and in part pass over them; those which lie above the masses are occasionally newly formed blood-vessels. As complicating circumstances, there may be detachment of the retina, opacity of, and hemorrhage into, the vitreous.

According to Weeks, the essential of this disease is the production of membranes which extend from the retina into the vitreous humor, and a fibrinous exudation or hemorrhage must first occur before these membranes can be formed. This process and that of vascular growths in the vitreous (page 527), as Marple has well shown, are identical. Three varieties of the affection have been described—idiopathic, syphilitic, and traumatic. The disease is more common in young than in elderly subjects. Vision is greatly impaired, sometimes totally lost.

Retinitis Circinata.—This name was applied by Fuchs to an affection characterized by a concentric aggregation of slightly raised white spots and lines around the macula. Sometimes the white spots surround the macula after the manner of a wreath; sometimes the arrangement is more like that of an ellipse, one end of which may touch the edge of the optic disc, while the other extends beyond the macular region (Lawford). Fuchs regarded the white patches as fibrinous exudates which had taken place into the deeper layers of the retina, while de Wecker denies the special character of the disease, which he attributes to fatty degeneration, the result of hemorrhages. Indeed, Amman has shown that the white spots are due to fatty cells clustered where hemorrhages have been. Hemorrhages may accompany the affection, and in one case (Fridenberg) there was a development of new-formed blood-vessels in the retina. The lesions have also been attributed to disease of the smallest macular vessels, especially the

arteries (Oeller), and also to the results of a long-standing edema, the size of the circle varying according to the extent of the previous affection (Gunn). Sometimes the disease is essentially chronic and the appearance remains unchanged for years; sometimes it is slowly but surely progressive, and rarely the ring of exudate may partly or entirely disappear.

Central Punctate Retinitis (*Retinitis Punctata Albescens*).—This type of retinal affection was originally described by Mooren, and, according to him, is characterized by a great



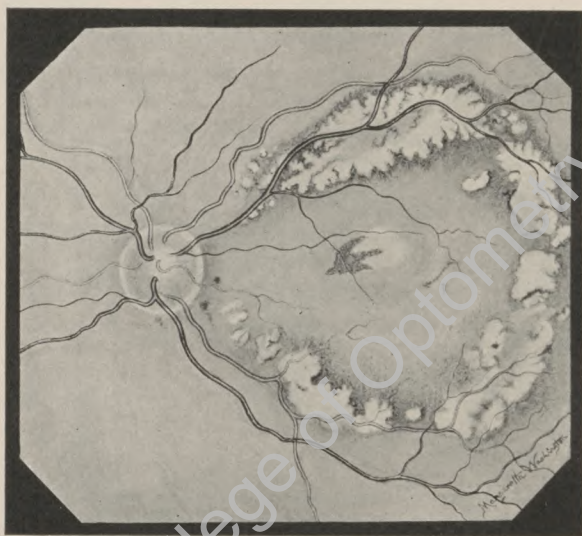

FIG. 169.—Circinate retinitis (from a patient in the Jefferson Hospital).

number of striæ or spots scattered over the fundus, resembling in color the reflex of the sclera. The retinal vessels are not covered by the spots. The papilla is decidedly gray. While the peripheral field of vision is unaffected, in its center there may be either a relative or a positive scotoma. Vitreous hemorrhages have also been described, and in Hirschberg's cases, who calls the disease *central punctate and striated retinitis*, atheromatous changes in the vessels elsewhere in the body were found. Recently Fuchs has called attention to the similarity of this disease to retinitis pigmentosa, inasmuch as it is

either congenital or starts in infancy, affects several members of the same family, and may occur in the children of blood relations. Also, there may be night-blindness and contraction of the visual field. As John Griffith has pointed out, it should be regarded as a primary degeneration of the retina and choroid allied to pigmentary degeneration of the retina, and should not be classified as an inflammatory disease. Another type of chronic retinal degeneration is that to which Fuchs gives the name *atrophia gyrata choroideæ et retinæ*, also seen in the children of consanguineous marriages and associated with night-blindness.

Treatment.—This consists in depletion from the temple, and iodid of potassium or other alterative of similar physiologic action.

Retinitis Striata.—Occasionally light or yellowish-white stripes extending from the periphery toward the disc, and sometimes bordered by lines of pigment, lying beneath the retinal vessels, are apparent to the ophthalmoscope. To this appearance the name retinitis striata has been given, and while the origin of the affection is not positively known, it is probable, as Holden contends, that the stripes are the result of the metamorphosis of retinal hemorrhages, and in this respect are analogous to angioid streaks. On the other hand, it has been contended by L. Caspar that these retinal striations represent the final stages of spontaneously cured detachments of the retina.

Pigmentary Degeneration of the Retina (*Retinitis Pigmentosa*).—Although this affection is usually entitled *retinitis pigmentosa*, the phenomena of inflammation are absent, and it consists of a degeneration of the nerve tissue, associated with great contraction of the blood-vessels and the accumulation and deposition of pigment of well-nigh characteristic form in the substance of the retina.

Symptoms.—The ophthalmoscopic appearances of a typical case are as follows:

(a) *Pigmentation.*—The pigment-masses assume an appearance resembling bone-corpuscles, and by the frequent union of their processes simulate the Haversian canals. By prefer-

ence, the pigmentary depositions are more marked on the temporal side. They begin far out in the periphery of the eye-ground, often lying along the course of the main vessels, and gradually approach the papilla, the macular region remaining for a long time unaffected. A zone midway between the center and far periphery is the favorite seat of pigmentation.

(b) "*Wainscotted Fundus*."—A perfect picture of the appearance already described in connection with superficial choroiditis is visible on account of the absorption of the retinal pigment epithelium and the exposure of the larger vessels of the choroid. The overlying retina is distinctly gray.

(c) *Contraction of the Vessels*.—This is present in both systems. The vessels may be as thin as threads. Often their walls exhibit patches of opacity, and they are accompanied by fine white lines. Not only are they greatly contracted, but they are apparently diminished in number.

(d) *The Changed Nerve-head*.—The color of the papilla, according to the stage of the disease, is of a yellowish-gray, yellowish-red, or waxy tint. It finally becomes dull white and atrophic. Except a slight veiling, its edges are plainly marked.

(e) *Opacities of the Media*.—Posterior polar cataract is frequently present. Opacities in the vitreous are uncommon.

(f) *Nystagmus*.—Quite frequently a quick lateral oscillation of the eyeballs, or nystagmus, is present, especially in congenital cases.

The subjective symptoms are:

(a) *Depreciation of Central Vision*.—Visual acuity may be but slightly affected in the earlier stages, although usually the perception of green and red is below the normal (Oliver). Indeed, reasonably good central vision may remain, even when the disease is very wide-spread, but it finally sinks with the progress of the affection.

(b) *Contraction of the Field of Vision*.—This is concentrically contracted according to the amount of degeneration, and the contraction may be so excessive that only a very small area of the field remains. In rare instances, even with extreme narrowing of the visual field, there is still moderately good

central vision, and the patient may read by fixing a single word at a time. Finally, the contraction goes on to complete blindness. The defect in the field may also be irregular, according to the position of the areas of degeneration, and it sometimes assumes the form of a broad, ring scotoma.

(c) *Night-blindness*.—Often this is the first symptom which

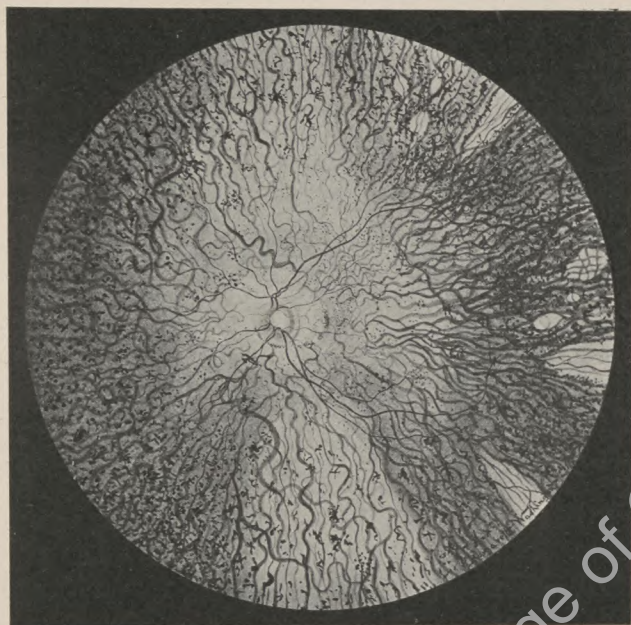

FIG. 170.—Pigmentary degeneration of the retina; marked exposure of vessels of choroid (from a patient in the University Hospital).

calls attention to the case. The patient is uncertain in his movements and stumbles as soon as twilight begins, becoming quite helpless in the dark. Night-blindness is not always present, and in rare instances diminished light is a relief to the patient. Such a condition is due to retinal hyperesthesia.

Atypical Varieties.—The pigment may be massed in the macular region. Then the central vision is much affected, and a scotoma appears around the point of fixation. In other instances the pigment-masses are scattered all over the fundus in irregular masses, and are associated with clear, shining

spots lying beneath the retinal vessels. Cases occur presenting the usual subjective symptoms, but without the accumulation of pigment—really forms of *sclerosis of the retina without the formation of pigment*—and a few instances, associated with a broad peripheral zone of choroidal atrophy, have been described. Finally, in rare instances, retinitis pigmentosa may be complicated with chronic glaucoma, the retinal affection probably antedating the glaucoma (Bellarmino, Mandelstamm).

Causes.—The disease is markedly hereditary. Simeon Snell has reported the history of this affection in five generations, 28 of the 67 descendants being affected. Consanguinity of the parents of the patient has been found in a certain number of the cases; indeed, the disease has been attributed to this alone. Often, however, there is an absence of any history of consanguinity. Hereditary syphilis has been suggested as a possible cause of retinitis pigmentosa, but this etiology has not been proved. The affection is found among deaf mutes, idiots, and epileptics, and in this sense is connected with morbid states of the nervous system. Very often no cause can be assigned. The disease is either congenital or begins in childhood.

Pathology.—The degenerative process begins in the outer layers of the retina, which becomes adherent to the choroid. The rods and cones disappear, the blood-vessels are sclerosed, and their lumens contracted. Later the sclerotic process reaches the layer of ganglion-cells and the nerve-fibers. There is a marked infiltration of pigment-cells along the thickened vessels. The optic nerve atrophies and may show hyaline masses similar to those in the lamina vitrea of the choroid. Wagenmann believes that the primary lesion is a sclerosis of the vessels of the choroid. The beginning of the disease has also been placed in the pigment epithelium. The affection is always bilateral.

Diagnosis.—A fully formed and typical case of retinitis pigmentosa presents no difficulties in diagnosis. It may be distinguished from disseminated choroiditis by the difference in the pigmentation of the two diseases.

Its differential diagnosis from certain types of retinochoroiditis seen in acquired syphilis is difficult, especially when the latter manifest themselves in the form of atrophy of the retina and a gathering of pigment spots, beneath which the exposed choroidal vessels are visible. In retinochoroiditis, however, the pigment spots do not have the characteristic form; they are much scattered, and do not follow the blood-vessels; besides, vitreous opacities, which are comparatively rare in pigmentary degeneration of the retina, are usually present.

A patient complaining of night-blindness, or seen stumbling about during the twilight, should be subjected to a careful examination of the far periphery of the eye-ground, if necessary after dilatation of the pupil, because occasionally the pigment is confined to this region and might be overlooked by a careless observer.

Course and Prognosis.—Pigmentary degeneration of the retina having begun in childhood, progresses steadily onward with ever-increasing contraction of the field of vision, until finally, usually by middle life, sight has been obliterated, with, perhaps, the exception of a slight eccentric preservation of the field. The prognosis is, hence, nearly always unfavorable under all circumstances and in spite of all known endeavors to modify the course of the disease. Occasionally, when the pigment accumulation has advanced far over the retina, but the macula is still free, the disease remains stationary for long periods of time, and good vision within the narrow field continues.

Treatment.—This is of little avail. Strychnin in full doses, especially by the hypodermic method, has been recommended. If there is any suspicion of syphilitic taint, the usual remedies are applicable. Galvanism has been tried, and under its influence, it is stated, the progressive contraction of the field of vision has been stayed, although no improvement in the acuity of central sight was obtained. It certainly should be given a trial in every case.

Detachment of the Retina (*Ablatio Retinæ*; *Amotio Retinæ*).—Idiopathic separation of the retina from the under-

lying choroid is due to an accumulation of a serous fluid between these membranes.

Symptoms.—The student will observe, as he examines the various portions of the fundus with the ophthalmoscope (direct method), an alteration of refraction at the area of sepa-



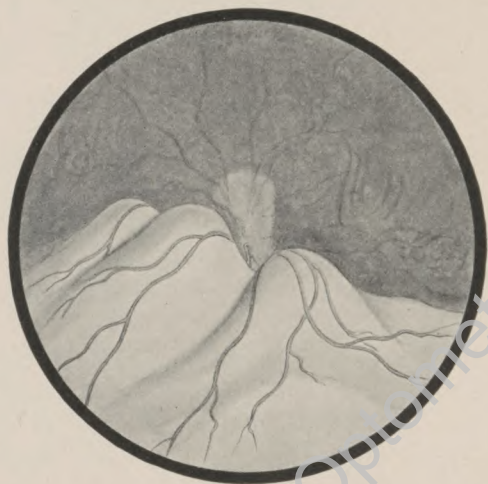

FIG. 171.—Detachment of lower half of retina, which has floated forward. Disc and upper half of fundus dimly seen.

ration, the surface of the elevation thus produced being out of focus as compared with the rest of the eye-ground. Thus, if the general fundus is hyperopic, the detached portion will be more hyperopic, and require a stronger convex glass for the study of its surface; if it is highly myopic, a weaker concave glass, or, it may be, a convex lens.

The normal color of the fundus is lost as the detached retina is approached, which appears as a gray or bluish-gray membrane stretching forward into the vitreous, containing folds which give rise to a sheen. The intervening furrows present a greenish-gray reflex, and the whole oscillates with the movements of the eye when the underlying substance is fluid; if it is a solid, neither folds nor tremulousness are present. Rents in the detached retina, through which the choroid is visible, are often demonstrable.

The retinal vessels rise over the separated portion, first lose the light-streak, and finally appear as dark, tortuous cords. They apparently are of smaller size than normal, and when followed backward they pass out of focus at the edge of the detachment, which is usually sharply marked from the normal fundus; indeed, there may be a yellowish border and occasionally accumulated pigment. The amount of discoloration of the detached area depends upon whether the case is recent or not, and upon the character of the underlying substance. In the earlier stages transparency is not lost, and the gray color, previously described, may not be present.

The detachment, either *partial* or *complete*, may occupy any portion of the fundus, but most commonly is found below, even when it has begun in the upper part. Sometimes the detachments are quite small, like a series of furrows, and at other times an almost circular circumscribed separation occurs. Finally, the subjective signs of detachment may be present without discoverable elevation of the retina, but over the area (which subsequently separates) there is complete loss of the light reflex from the retinal vessels (Loring).

Unless the macular region is directly involved, vision is not obliterated, but there is always interference with sight. This may develop suddenly. The field of vision is lost in an area corresponding to the detached retina, and the completely darkened portion is usually bordered by a zone of imperfect vision corresponding to an area of retina not yet separated, but elevated above its normal plane. If the retina is detached below, the upper portion of the visual field is obliterated; if above, the lower portion, and so on (Fig. 172). A retinal detachment just beginning may not be detected by a visual-field examination with a white test-object, but may be represented by a relative scotoma if the test-object is blue.

The patients complain of distortion of objects (metamorphopsia); of floating spots before the eyes, due to the frequent presence of vitreous opacities; of an appearance like a cloud, due to the scotoma produced by the separated area; and of phosphenes, although the last cannot be elicited by pressure on the eyeball over the separated area.

Causes.—The causes of retinal separation are : High (malignant) myopia ; traumatisms ; effusion of blood, preceded usually by hemorrhages into the vitreous or retina ; intra-ocular tumors (sarcoma of the choroid) or subretinal parasites (cysticercus) ; tumors and abscesses in the orbit, and diseased conditions of the eye, as retinitis, cyclitis, iridocyclitis, etc. In the last in-

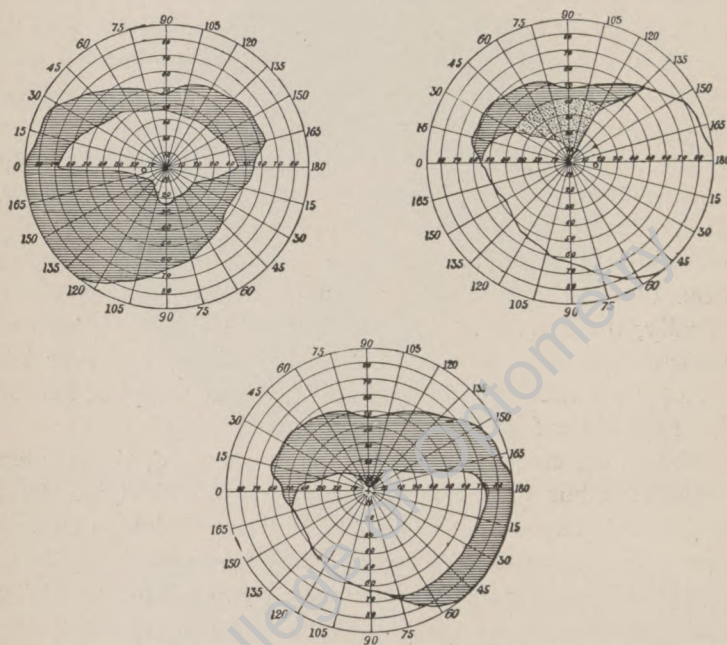

FIG. 172.—Various types of fields of vision in detachment of the retina.

stances the detachment is found after removal of the shrunken globe. More men than women are affected, myopic refraction most frequently is present, and the separation is more apt to occur in an eye in which the visual disturbance has rapidly developed. The condition may become apparent suddenly, especially after sudden effort, or arise slowly.

Mechanism.—Leber and Nordenson hold that the first process is a fibrillar change in the vitreous, which shrinks and occasions traction. This ruptures the retina, and the fluid from the vitreous cavity passes beneath it through the open-

ing. The primary cause of the pathologic alteration in the vitreous is believed to be disease of the choroid and ciliary body. Raehlmann explains the detachment by a diffusion theory, the conditions being analogous to transudations in other parts of the body. In some instances retinal detachment must be explained by the presence of exudation or hemorrhagic extravasation.

Diagnosis.—No difficulty arises in detecting a large detachment of the retina by attending to the symptoms already detailed. An extensive or complete detachment which floats far forward may be examined by oblique illumination. When the vitreous is full of opacities, a study of the field of vision is useful. When the substance underlying the detached portion is *fluid*, there are usually diminished tension of the eyeball and the appearance of furrows in the separated tissue, which trembles with the movements of the eye, symptoms which are absent when a *solid growth* has caused the separation. Important diagnostic signs are the loss of the light-reflex of the vessels, and their dark color over the area of separation. They can be seen to regain the light-reflex in passing over the normal retina.

Prognosis.—This is very unfavorable, and many of the suggested means of treatment have proved unsatisfactory. In rare instances there is spontaneous reattachment of the retina.

Treatment.—This should include rest in the prone position, a light pressure bandage, and pilocarpin sweats, the pupil of the affected eye being dilated with atropin. The iodids and mercuric bichlorid may be tried, and improvement after instillations of eserine has been reported. Repeated small doses of salicylic acid appear to act favorably in some cases.

Various forms of operative procedure have been attempted: sclerotomy and iridectomy—the latter should not be practised; evacuation of the subretinal fluid by puncture and aspiration, and drainage by means of a gold wire; the intraocular injection of iodine and the production of sufficient inflammation to reunite the choroid with the separated retina, a method to be condemned, according to Bull; electrolytic puncture; incision of the fibrous bands in the vitreous, followed

by the injection of the vitreous humor of a rabbit (Deutschmann). Evacuation of the subretinal fluid by means of scleral puncture is occasionally efficacious. Subconjunctival injections are also valuable. For this purpose de Wecker employs a solution composed of $3\frac{1}{2}$ parts of gelatin with 100 parts of physiologic salt solution. Jocqs advocates injections of a saturated solution of salt in conjunction with scleral puncture, while Bourgeois recommends a 30 per cent. salt solution to which a few drops of a 5 per cent. solution of cocain are added, 1 c.c. of the fluid being injected. Subconjunctival injections of cyanid of mercury and of sodium chlorid are also advocated; they may be rendered painless by adding acoin to the solution. The author has had good results with scleral puncture, followed by large (30-minim) injections of physiologic salt solution, and has not found it necessary to increase the strength of the salt solution beyond 4 or 5 per cent. During the treatment the patient should remain in bed. Scleral cauterization, followed by subconjunctival saline injections, has been employed by Dor. Dionin has been advocated. If the detachment is due to a tumor, the eye should be enucleated.

Hemorrhages in the Retina (*Apoplexy of the Retina*).—

The appearances of retinal hemorrhage have been described in the general symptom-grouping, and as they occur with so-called hemorrhagic retinitis.

Hemorrhages (unassociated with inflammation) may be in any of the layers of the retina, or, bursting through the limiting membrane, they may occupy the vitreous humor. By preference they are found along the course of the larger vessels; a favorite site is the macula. Hemorrhages originating in the outer sheath of the optic nerve may appear at its margin and spread into the surrounding retina.

Hemorrhages of large dimensions and drop-like form usually mean an extravasation between the internal limiting membrane of the retina and the hyaloid membrane of the vitreous, and they come from a retinal vessel. These *subhyaloid hemorrhages* tend to occur at the yellow spot more than at other parts of the fundus. According to J. Herbert Fisher, the

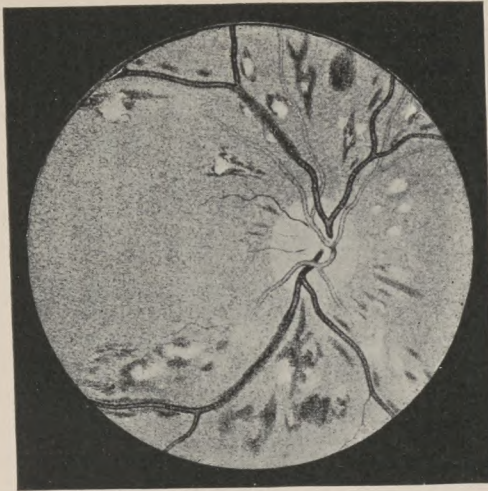

FIG. 173.—Retinal hemorrhages (de Wecker and Masselon).

hemorrhage detaches the internal limiting membrane from the retinal layers, which are not invaded, and occupies the space thus formed. It may break into the vitreous.

Causes.—Some of these have already been enumerated.

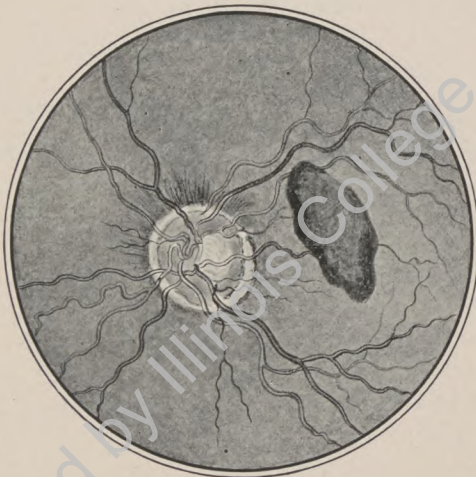

FIG. 174.—Subhyaloid hemorrhage.

The following résumé, based upon the classification of Dimmer, may be added:

(a) Hemorrhages caused by changes in the composition of the blood and the tissues of the blood-vessel walls: Pyemia, septicemia, ulcerating endocarditis; diseases of the liver, spleen, kidney, and atheroma of the vessels; loss of blood (menorrhagia, hematemeses); anemia (simple and pernicious); hemophilia, purpura, and scurvy; diabetes and gout; malaria and recurrent fever.

(b) Hemorrhages caused by disturbances in the circulation: Hypertrophy of the heart and stenosis of the valves; thrombosis of the central vein of the retina, and embolism of the central artery; suffocation, compression of the carotid, and hemorrhages in the newly born, which are not infrequent; and the menstrual disturbances.

(c) Hemorrhages caused by sudden alterations of the intra-ocular tension—*e. g.*, after iridectomy in glaucoma—and by traumas. Among the latter may be classed retinal hemorrhages after large cutaneous burns, and those which have followed compression of the thorax and neck and fracture of the skull.

(d) Hemorrhages caused by certain toxic agents—*e. g.*, phosphorus, chlorate of potassium, serpent virus.

Prognosis.—This depends upon the extent and situation of the hemorrhages. They form an important prognostic guide of the disease which has caused them, and in elderly people may be an indication of future hemorrhages into the brain. Glaucoma, detachment of the retina, and the formation of dense opacities in the vitreous humor may be complications.

Treatment.—All use of the eyes must be forbidden. Locally, a weak solution of sulphate of eserine may be employed, especially in elderly people. Internally, the medication must be governed by the probable cause. Frequently, cardiac sedatives, small doses of pilocarpin, and later, alteratives, such as iodid of potassium and bichlorid of mercury, will be required.

Changes in the Retinal Vessels and their Walls.—Certain changes in the retinal vessels due to *vasculitis* and *perivasculitis*, are often seen. These are characterized by the appearance of white stripes along the vessels, or, rather, the vessel-walls become apparent by their conversion into whitish

PLATE IV.



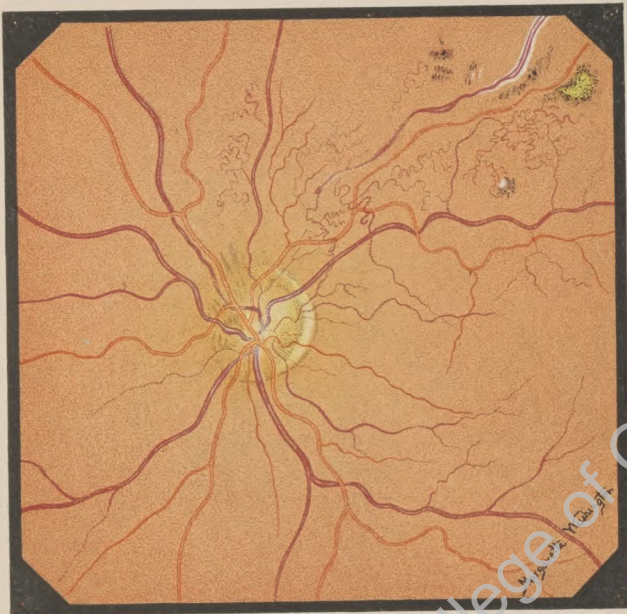

Changes in the fundus in arteriosclerosis.

ILLINOIS COLLEGE OF OPTOMETRY

Digitized by Illinois College of Optometry

Changes in the Retinal Vessels and their Walls 569

tissue, due probably to an infiltration of the adventitia with lymph-corpuscles. This may be so extensive that the entire set of vessels is converted into a series of branching white lines.

Such conditions may be due to various inflammatory diseases of the retina and optic nerve. Alterations in the retinal vessels are also caused by *chronic nephritis* and *general arteriosclerosis*, and present the following ophthalmoscopic appearances :

1. Alterations in the course and caliber of the retinal arteries, manifesting themselves as (*a*) undue tortuosity, which is not significant unless, to quote the words of Mr. Gunn, whose classification is followed, it is associated with other evidence of disease ; (*b*) alterations in the size and breadth of the retinal arteries, presenting, as it were, a beaded appearance.

2. Alterations in the reflections from, and the translucency of, the walls of the retinal arteries, manifesting themselves (*a*) in increased distinctness of the central light-streak on the retinal vessel and an unusually light color of the entire breadth of the artery ; (*b*) loss of translucency, so that it is impossible to see, as is possible in the normal state, through the artery an underlying vein at the point of crossing ; (*c*) positive changes in the arterial walls, consisting of whitish stripes, indicating degeneration of the walls or infiltration of the perivascular lymph-sheaths (*perivasculitis*).

3. Alterations in the course and caliber of the veins, together with signs of mechanical pressure, manifesting themselves (*a*) in undue tortuosity, which, as in the case of the arteries, is not significant except in the presence of other disease ; (*b*) alternate contractions and dilatations ; (*c*) an impeded venous circulation where a diseased artery crosses it. The last is a sign of the utmost importance. Ordinarily, as an artery crosses the vein, as it may be seen by an examination of the normal eye-ground, there is no sign of pressure, and the translucent vein permits a view of the artery beneath it. If the walls of the artery are thickened by disease, then it presses upon the vein, pushes it aside, or directly contracts its caliber, so that beyond the point of crossing there is an

ampulliform dilatation. (*d*) Changes in the venous walls, precisely as they occur in the arteries, so that whitish stripes border the vessel, and are indications of degeneration in its walls. Often associated with this one may see varicosities. (See Plate IV.)

4. Edema of the retina, manifesting itself (*a*) as a grayish opacity, which may be present in the immediate neighborhood of the papilla, or in spots over the eye-ground and along the course of the vessels, looking like a fine gray haze, or in little fluffy islands far out in the periphery.

5. Hemorrhages, manifesting themselves as linear extravasations along the course of the vessels, roundish infiltrations scattered over the fundus, or sometimes in a drop-like form. All these changes have been described by Raehlmann, Friedenwald, Hirschberg, the author, and other observers, and have recently been accurately recorded and classified as given above by Marcus Gunn.

Angioid Streaks in the Retina (*Retinal Pigment Striæ*).

—These occur as dark, reddish-brown, sometimes almost black striæ lying beneath the retinal vessels. They give the impression of a system of obliterated vessels, but are caused, according to Ward Holden, by the metamorphosis of hemorrhages, diffused in a linear manner through the deep layers of the retina. Lister thinks they represent newly formed vessels, which have penetrated inflamed tissue, and along which pigment deposits and other exudates are arranged.

Aneurysms.—Aneurysm of the central retinal artery is an extreme rarity. It has been seen as a spindle-shaped sac, pulsating synchronously with the heart. Miliary aneurysms, usually spindle-shaped, have been noted in the small arterial twigs, and may be looked upon as significant of a similar condition of the vessels in other organs, especially the brain. The student should not mistake varicosities in the veins for aneurysms. Arteriovenous aneurysm of the retina has been described as the result of injury (Fuchs).

Embolism of the Central Artery of the Retina.—

An embolus probably may lodge in the central artery of the retina or in one of its branches; usually the symptoms recorded

Embolism of the Central Artery of the Retina 571

in the following paragraphs are caused by thrombosis or by obliterating endarteritis.

Symptoms.—The main branches of the *artery* are thin, and can be followed only a short distance over the edge of the papilla into the retina, and there is a diminution in the number of ramifications. The *veins* are also contracted, and very often they present unequal distention. They may present ampulliform broadening, alternate contractions and swellings, and especially a contraction at the disc, succeeded by broadening in the periphery, where they assume almost their natural breadth. There is no change of diagnostic significance in the color of the blood. Pressure from before backward, so as to increase the intra-ocular tension, causes a regular current to flow through the vessels. This consists of broken cylinders of blood, separated by clear spaces, which move sluggishly along. In the veins, without such pressure, and, it may be, directly after the accident, an *intermittent blood-stream* is often visible. The appearance is not unlike that produced when air is allowed to mix with a fluid in a tube. Occasionally a few hemorrhages are seen along the course of the vessels.

The *papilla* assumes a pallid, grayish-white appearance, owing to the lack of blood in its capillaries. An *opacity in the retina* develops in the form of a grayish-white, *fog-like edema*, sometimes permitting the reddish tint of the normal eye-ground to shine through it, and sometimes being so opaque that it is quite milk-like in its density. This occurs especially in the neighborhood of the papilla and in the macular region, the space between the two often being free, although gradually the areas meet. The opacity comes on within a few hours after the accident, or may be delayed for a day or two. The author has watched it form within twenty minutes after sudden stoppage of the central retinal circulation.

Characteristic of sudden obstruction of the arterial circulation is the formation in the macula lutea (corresponding to the position of the fovea) of a central red spot, which resembles a round hemorrhage in the midst of the milky-white edematous area. It is known as the *cherry-red spot* of the macula

lutea, and is caused by the red color of the choroid appearing through the much-thinned retina, and changes in the pigment epithelium. As a rare complication, at least in the dark-skinned races, the usual cherry-red spot has been replaced by a coal-black one. The spot appears at the same time with the opacity in the macula lutea. It is less likely to form where there is a stoppage of a branch of the retinal artery instead of one of the main trunks.

In the course of several weeks there is a gradual subsidence of the retinal edema, the optic disc undergoes atrophy, and the retinal vessels are shrunk or even converted into white cords; if there have been hemorrhages, spots of degeneration appear at their positions, and not infrequently cholesterol crystals and pigment markings may be seen around the disc and in the macula lutea.

Instead of the *main trunk*, a *branch* may receive the embolus, or at least be obstructed, and this obstruction is sometimes visible to the ophthalmoscope as a yellowish body, but, more frequently, is assumed to be present because at one point of the artery there is a swelling, while beyond it there is complete obliteration of the vessel, or its reduction to an extremely thin caliber. The secondary retinal changes are then confined to the area supplied by this vessel.

Vision is lost with characteristic suddenness. Occasionally, preceding the blindness, there is some uncertainty in vision, or a little headache and giddiness, with flashes of light, representing a species of aura. In obstruction of a branch by an embolus, on the other hand, there may be very good acuity of vision. Indeed, in some instances, even in embolism of the upper branch of the central artery, this has been normal. The presence of a *cilioretinal vessel* may be the means of preserving good acuity of vision.

The *field of vision* varies according to the extent of the blocking of the circulation. In cases where the obstruction is complete, even light perception is absent. If only a branch has been occluded, that portion of the retina which receives its blood-supply from this source will be paralyzed, and the opposite area of the field will be darkened. The presence of

Embolism of the Central Artery of the Retina 573

a cilioretinal vessel permits, as a rule, an oval portion of the field of vision to remain in the neighborhood of the fixation-point, but, according to C. F. Clark, the evidence is not sufficient to warrant the conclusion that such a vessel is the means of preserving the integrity of the papillomacular region of the retina. Even if the main stem of the artery is obstructed, a portion of the nasal retina may retain its functional activity. An uncommon effect is a central scotoma.

The intra-ocular tension is sometimes raised, sometimes lowered, and sometimes unaffected. The pupil may be large and irresponsive to light if the case is one of complete stoppage of the central artery.¹

Causes.—The most frequent cause of embolism of the central artery of the retina is valvular disease of the heart, especially if complicated by a fresh endocarditis. It also occurs with general arterial sclerosis, aneurysm of the aorta or of the carotid, and with Bright's disease and pregnancy; in a few instances it has been noted with chorea. It may occur at almost any age of life, and has been recorded from the fifteenth to the eightieth year. The accident usually is unilateral, simultaneous obstruction of the central artery of each eye being very rare.²

Diagnosis.—The ophthalmoscopic picture just detailed indicates that there has been an interruption in the retinal circulation, but does not prove that the stoppage has been due to embolism. Similar appearances occur with thrombosis of the central artery from endarteritis, with proliferating endarteritis (Reimar), with hemorrhage into the sheath of the optic nerve, and, according to A. Hugh Thompson, with spasm of the muscular walls of the central artery. Thrombosis of the central vein, moreover, may be so situated as to press upon and occlude the lumen of the artery lying beside it. This still further complicates the diagnosis. Certain points of difference

¹ The symptoms which have been described refer to typical cases; a variety of exceptions occur.

² In a certain number of cases, although all the ordinary ophthalmoscopic appearances of embolism of the central artery of the retina have been present, it has been impossible to assign a cause.

will presently be mentioned. Schweigger thinks true embolic plugging of the central artery is exceedingly rare, and that most of the cases so diagnosticated are due to endarteritis. Emptiness of the arteries is an important sign of embolism. Cloudiness of the retina and the cherry-red spot in the macula, according to him, are not early symptoms, but appear a week or more after the lodgment of the embolus. Some cases appear to be due to collapse of the arterial walls, so that they come in contact (Hoppe). Cases of this character may recover spontaneously or yield to treatment.

Prognosis.—This is exceedingly unfavorable, and in most instances blindness is the result. Even when temporary improvement occurs, subsequent atrophy of the nerve is likely to ensue. In obstruction of a branch the prognosis is more favorable, and, as has been stated, normal central vision may be present. The presence of a cilioretinal vessel improves the prognosis.

Treatment.—This does not often prove of avail. In the hope of restoring the circulation by reducing the intra-ocular tension, sclerotomy, iridectomy, and repeated paracentesis of the anterior chamber have been practised, but without success. Vigorous kneading or massage of the eyeball has been recommended, and in some cases has been followed by good results. It should be given a faithful trial. With the massage, inhalations of nitrite of amyl may be given (Gifford).

Thrombosis of the Retinal Artery.—This may occur in heart disease, disease of the blood-vessels, and alteration of the composition of the blood. The ophthalmoscopic picture does not differ from that described under embolism, and, according to Weit, the thrombosis may take place from endarterial changes, and independently of them when the blood pressure is reduced and there is a tendency to coagulation of the blood and fatty degeneration of the intima. The symptoms upon which a differential diagnosis may be attempted are stated by Priestley Smith to be: Previous attacks of temporary blindness in the affected eye, a simultaneous attack of temporary blindness in the unaffected eye, and giddiness, faintness, and headaches—symptoms which are absent in embolism.

Treatment.—This is the same as that recommended for embolism.

Thrombosis of the Central Vein.—This has been observed a number of times as the result of a phlebitis, and also with heart disease when embolism might have been suspected.

In some instances, the appearances have been closely similar to those of embolism; in others they have assumed an inflammatory character similar to that described under hemorrhagic retinitis, of which it may be a cause (page 547). Several grades of this condition have been recorded. If the ophthal-

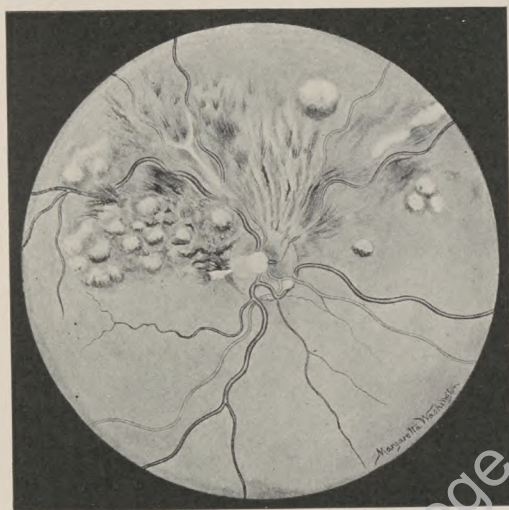

FIG. 175.—Thrombosis of a retinal vein.

moscope reveals tortuosity of the vessels, engorgement of veins, and normal or contracted caliber of the arteries, venous pulse, and interrupted venous circulation and extensive retinal hemorrhages, thrombosis of the central vein may be suspected (Angelucci). There may be complete obscuration of the disc, which is hidden by infiltrated retina, and surrounded by large flame-shaped and sometimes sheet-like hemorrhages, which extend widely over the fundus. Instead of the main trunk, one of its branches may be thrombosed, and the ophthalmoscopic appearances confined to the area which it drains.

Traumatisms of the Retina.—Under this general term may be included traumatic anesthesia, traumatic amblyopia, traumatic perforations of the macula lutea, detachment, and rupture. There are no characteristic symptoms common to all varieties, but pain and disturbance of vision, in part due to the direct injury and in part to a transient astigmatism, are likely to be present.

1. *Traumatic anesthesia of the retina* is the name proposed by Leber to describe effects of a blow upon the eye without discoverable ophthalmoscopic changes, but with considerable defect in vision and contraction of the visual field—results, moreover, which may remain unchanged for a long time, or, indeed, never entirely pass away.

The *treatment* is rest and the use of strychnin internally, or by hypodermic medication.

2. *Traumatic amblyopia (commotio retinae; edema of the retina)* is a condition also arising from an injury, especially a blow from a ball, cork, or similar body, and is attended by the following symptoms: Hyperemia of the globe marking the position of contact of the missile; clear media; and gray opalescence of the retina, especially in the macular region, but also around the papilla, which may be somewhat hyperemic. If the retina under the point of contact is visible, this also may exhibit the white infiltration. In addition, several pale yellowish spots, and, occasionally, small hemorrhages, may be present. The vessels are unchanged, or, in some instances, are contracted (arteries) or distended (veins) and pass over the gray area. A central scotoma may exist.

An interesting complication is the development of a transitory astigmatism, which helps to reduce the visual acuity.

The gray infiltration forms quickly and is also absorbed with rapidity, usually having subsided at the end of two or three days, although the visual defect may last for longer periods. Decided retinochoroiditis, the result of concussion, may occur, and this fact should be remembered in investigating old cases of choroidal disease presenting themselves with meager history. According to Fuchs, changes in the macula after contusion may be due to inflammatory edema

as the result of a low-grade inflammation of the ciliary region.

The *treatment* consists in keeping the pupil dilated with atropin and covering the injured eye with a shade or dark glass, all use of the uninjured organ being forbidden.

3. *Traumatic Perforations of the Macula Lutea*.—Haab has called attention to the fact that a contusion or concussion injury of the eye may cause a round hole in the macula,

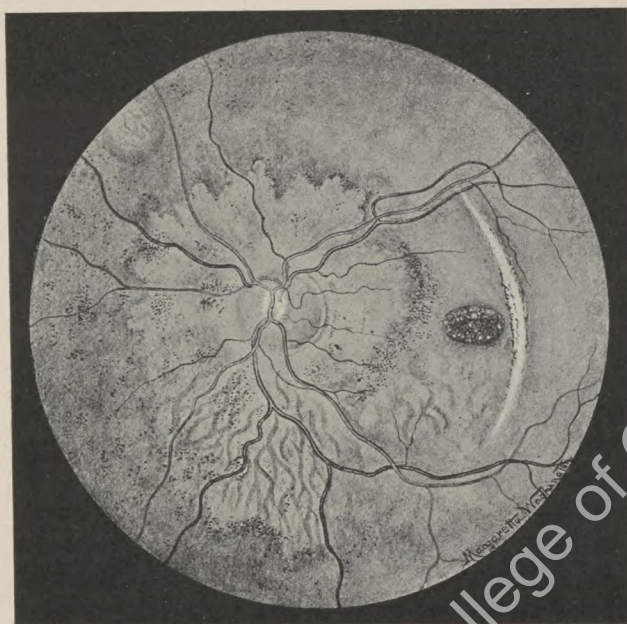

FIG. 176.—Hole in macula and rupture of choroid after a blow on eye (patient in the University Hospital).

about half the size of the surface of the optic disc, surrounded by a gray ring. The bottom of the hole is of reddish color, with a stippling of white and red. F. M. Ogilvie, who calls the affection "holes in the macula," points out that these perforations are the immediate and direct result of the injury. In his observations these were represented by areas depressed below the level of the surrounding retina, of a deep-red color,

and sharply margined by clean-cut edges. In some cases the retina is detached; in others it is not. A central scotoma may be present. Other signs of injury may be present in the eye-ground—for example, rupture of the choroid—as in a case observed by the author.

4. *Detachment of the retina* after injury has been mentioned.

Rupture of the Retina.—Rupture, uncomplicated by choroidal fissure, the result of injury, is a rare accident, and might be recognized by observing the frayed edges of the tear and seeing the exposed choroidal tissue. Long describes such an occurrence following a fall upon the back of the head.

Retinal Changes from the Effect of Sunlight (*Solar Retinitis*) and **Electric Light** (*Electric Retinitis*).—It has been experimentally proved that retinal changes can be produced in animals' eyes by concentrating upon them the rays of the sun. Clinically, analogous disturbances have been found in the human retina after exposure to intense light, most frequently in those who, with unprotected eyes, have watched an eclipse of the sun. Analogous conditions are caused by intense electric light, especially among those engaged in electric welding.

The *symptoms* are: Persistence of an after-image, or, later, a dark spot in the field of vision (positive scotoma); distortion of objects, and evidences of slight retinitis or retinochoroiditis in the macular region. Thus, there may be a maroon-colored area with a central gray patch, and numerous faintly marked yellowish-white dots.

Decided improvement is not infrequent, but complete recovery is exceptional (Mackay); hence prognosis must be guarded. The scotoma may be permanent (Duane). Degeneration of the papillomacular bundle may occur (E. T. Collins).

The *treatment* is that suited to retinochoroiditis. The preventive treatment consists in wearing suitable colored glasses—yellow glass, or a combination of blue and red, or, as in Sheffield, several layers of ruby glass.

Glioma of the Retina.—This is a soft, vascular tumor,

made up of small round, deeply staining cells, many of them containing long protoplasmic processes. They form thick mantles of well-preserved cells around the thickened blood-vessels, the cells between the mantles staining poorly and undergoing calcareous degeneration. In many of these neoplasms peculiar *rosettes* have been described by Flexner, Wintersteiner and others, which are composed of elements resembling the rod and cone visual cells, and for these growths the name *neuro-epithelioma* has been suggested. Alt thinks the rosette formation is due to the growing of tumor-cells around a tissue-enclosure, and not to rudimentary rods and cones, and Ginsberg believes they correspond to cells of the rudimentary retina, which are not differentiated into spongioblasts and neuroblasts. The Golgi-Cajal silver-impregnation method has shown that a majority of the cells are neuroglial in type. Further confirmation of these results may place the growth definitely in this class.

According to the surface of the retina from which the growth takes its origin it has been described by systematic writers as *glioma endophytum* and *glioma exophytum*. In

the former, the vitreous chamber is occupied by the growth; in the latter, it lies between the retina and choroid.

The tumor is usually of a light-gray or grayish-red color. It is subject to various degenerative changes—fatty, cheesy, and calcareous—and tends, on the one hand, to invade the orbit, involve the optic nerve, and travel by the way of its sheath to the brain, and, on the other, to pass forward, bursting through the sclerotic and cornea. Recurrence *in loco* after extirpation may occur, and metastases, especially in the cranial and facial bones, and the brain may take place. They also occur, according to F. M. Wilson and E. S. Thomson, in the lymph-glands, parotid, liver, ovaries, kidneys, spleen, lungs, and spine.



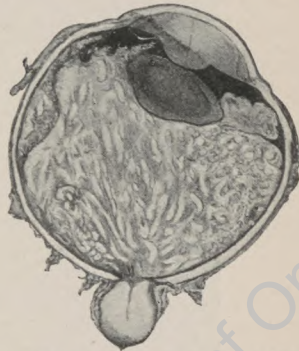

FIG. 177.—Glioma of retina (patient in the University Hospital).

Like sarcoma of the choroid, glioma passes through several stages. In the first, there are no signs of irritation, the media are clear, the pupil is dilated, and often the growth produces a whitish reflection which has given rise to the designation *amaurotic cat's eye*. As the disease progresses symptoms of irritation and increase in the size and tension of the globe become manifest, and the process begins to involve the optic



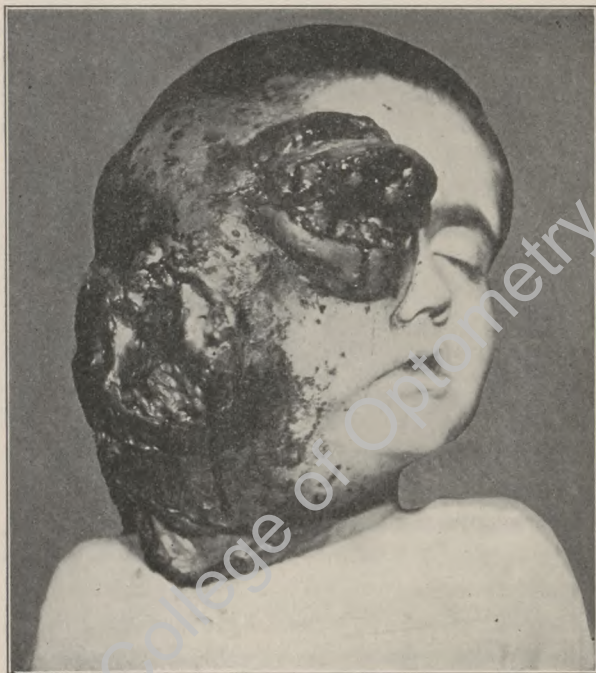

FIG. 178.—Recurrence of glioma, forming the so-called fungus hematodes (from a patient in the Philadelphia Hospital under the care of Dr. Hearn. Photograph by Dr. Pfahler).

nerve. Finally, the tumor bursts from its bounds, perforates the globe at its corneoscleral junction, grows rapidly, involving the orbit and neighboring temporal regions, and presents a huge vascular mass, to which, in former times, the name *fungus hematodes* was applied.

Glioma of the retina is either congenital or occurs in infancy. It may occur as late as the eleventh year. It is not a common

affection. Hereditary predisposition has not been established. Several members of the same family may be affected. One or both eyes may be involved.

Diagnosis.—The following conditions, according to E. T. Collins, may be mistaken for glioma: Persistence of the posterior part of the fetal fibrovascular sheath of the lens; masses of tubercle in the choroid; inflammatory or purulent effusion into the vitreous following retinitis or cyclitis, usually with detachment of the retina (see also Pseudoglioma, page 521). Circinate retinitis (white degeneration of the retina), according to de Wecker, has been mistaken for glioma. The author and E. A. Shumway have recorded a case of detachment of the retina with extensive dropsical degeneration of the rod and cone visual cells which exactly simulated glioma. In glioma the anterior chamber is uniformly shallow; in inflammatory exudates into the vitreous the chamber is deepened at its periphery (retraction of iris) and shallow at its center (bulging of pupillary border). Synechiæ are occasionally present in glioma. Tension is usually increased in glioma, but may be minus; rarely, the tension is elevated in pseudoglioma. In case of doubt the eye should be enucleated.

Sarcoma of the choroid is differentiated from glioma by the fact that the former usually occurs at a later period of life, and that in the earlier stages of each affection the ophthalmoscopic findings are different. In glioma the tumor is seen to *involve* the retinal structure, which does not, as in sarcoma, merely act as a covering to the growth.

Prognosis.—This is most unfavorable, and if the disease has involved the optic nerve or bursts from its bounds, it is fatal. Spontaneous cure has not been observed, and hence unmolested glioma causes death. Still, numbers of recoveries after proper enucleation are on record, and an opinion must be based on the extent of the disease, the condition of the optic nerve being the most important element in the prognosis. According to Hirschberg, a favorable prognosis may be given if the tumor has not passed the limits of the retina, and if the time elapsing since the first appearance of the growth has not exceeded ten weeks. Recurrence is rare after three years of

immunity. In a number of fatal cases which have been analyzed (Lawford, Collins) the optic nerve was unaffected in only four. Under unfavorable circumstances recurrence in the orbit occurs, with extension to the brain, and, more rarely, metastasis to a distant organ.

Treatment.—Thorough enucleation, with division of the optic nerve as far back as possible, is the only treatment. Any suspicious tissue in the orbit is to be sacrificed. In several instances both eyes have been removed, and recovery after such procedure has been recorded—for example, by Simeon Snell.

Subretinal Cysticercus.—This, like the presence of the same parasite in the vitreous, is exceedingly uncommon in this country.

Symmetric Changes at the Macula Lutea in Infancy.—This disease, also known as “amaurotic family idiocy,” was first described by Warren Tay, and consists of a grayish-white zone about the size of the papilla in each macular region, with a cherry-red spot in the center, closely resembling the appearances seen in embolism of the central artery. Kingdon has thus summarized the general clinical signs: muscular enfeeblement, apathy, mental weakness, and gradual loss of sight. Death occurs in from one to two years. The autopsies show a change in the pyramid cells of the cortex and degeneration of the cord. According to Sachs, this is an arrest of development. Ward Holden, by Nissl's method, has shown that there is degeneration of the retinal ganglion-cells, which explains the fundus picture, and his results have been confirmed by Shumway and others.

Macular Atrophy of the Retina.—Various types of central or macular retinochoroiditis have already been described, and it is not uncommon to find in eyes of old persons, in the macular regions, areas of yellow-white spots interspersed with pigment dots and small hemorrhages, or irregular areas of erosion which may go on to atrophy of the elements and pigment heaping. Haab, however, has called attention to a pure retinal senile affection consisting of yellowish-red or whitish, or else darkly pigmented spots, the rest of the eye-

ground being normal, and Harms, by microscopic investigation, has shown that the lesions depend upon an atrophy and disappearance of the involved tissues, affecting chiefly the neuro-epithelial layer. The pigment epithelium is much altered, but the choroid is practically not affected. Kuhnt, Haab, and

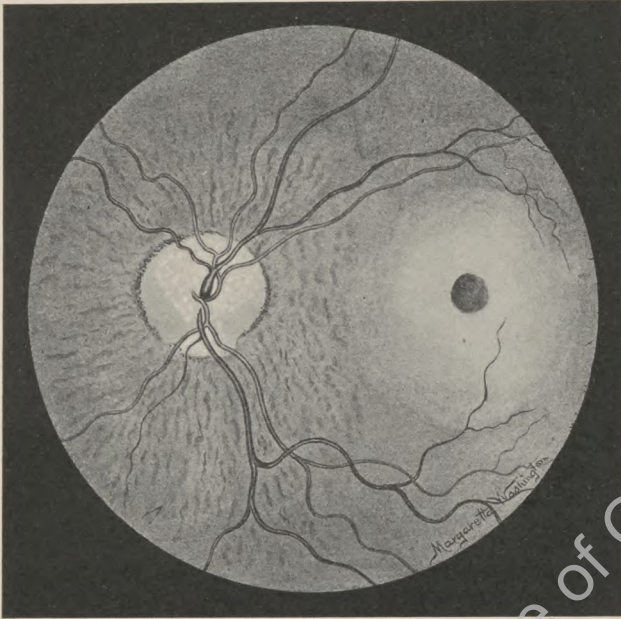

FIG. 179.—Changes at the macula lutea in amaurotic family idiocy (from a patient in the University Hospital).

the author have described a senile macular affection, probably belonging to the class which in all particulars in its ophthalmoscopic appearances resembles the lesion known as traumatic perforation, or "hole" of the macula (page 577).

These macular changes do not respond to treatment.

CHAPTER XVI.

DISEASES OF THE OPTIC NERVE.

Congenital Anomalies.—Opaque or Medullated Nerve-fibers.—In the normal eye the fibers of the optic nerve cease to be invested with a medullary sheath at the lamina cribrosa, and consequently the axis-cylinders, which are distributed to the retina, are transparent. As an anomalous condition, sometimes bilateral, but more frequently only in one eye, the medullary sheaths reappear at the upper or lower margin of the disc as a dull or glistening bluish-white patch, which extends for a variable distance out into the retina, and ends in a somewhat feathery or fan-shaped margin. Usually the retinal vessels are hidden by the patch, but reappear again on its distal side.

This plaque may be a single one above or below, or it may appear both above and below the disc, more rarely on the nasal side, and very exceptionally upon the temporal margin. The size varies from a small expansion to a huge sweep of white tissue, continuous above and below with margins of disc, and taking somewhat the general direction of the vessels, which are wholly or in part concealed. Opaque nerve-fibers of the retina at a considerable distance from the disc have been recorded by Randall, Nettleship, and other observers.

This condition produces no change in vision except an increase in the size of the normal blind spot, and should not be mistaken by the beginner for pathologic lesions—for example, an atrophy of the retina and choroid, or a bank of fatty degeneration as it occurs in retinitis albuminurica.

Coloboma of the Sheath of the Optic Nerve.—This congenital anomaly is characterized by an apparent augmentation of the surface of the disc and an excavation of the papilla backward and downward. The periphery is usually bounded

by pigment-massing. There is an unequal division of the retinal vessels, which are first seen as they bend over the margin of the excavation. It is a rare anomaly, and has been mistaken for posterior staphyloma. It depends upon imperfect closure of the fetal fissure.

Irregularities in the Disc.—Instead of its usual round or oval shape, the disc may be markedly irregular in outline, one side being occasionally at an apparently lower level than the other, or it may present a gibbous appearance. *Congenital pigmentation of the optic nerve-fibers*, most intense in the position of the physiologic excavation, has occasionally been described.

When the nerve-head fails to fit the choroidal aperture accurately, a space is sometimes formed, usually crescentic, known as a "cone" or "conus" (Loring). This generally is seen at the outer side of the papilla, but also inward, below, and very rarely above. It should not be confused with the cases of atrophy of the choroid seen in myopic eyes, to which the name *posterior staphyloma* is given (page 168), nor with the crescents of choroiditis seen in astigmatic and stretching eyes, in which the scleral ring broadens out into a semiatrophic area of disturbed choroid, usually bounded by an irregular pigment line, and most commonly developed at the temporal side of the disc.

Shreds of Tissue on the Disc.—These appear as glistening white patches of tissue, sometimes almost transparent, at other times thicker and more opaque, either completely or partially hiding the vessels (De Beck). Occasionally there is a white membrane more or less completely covering the disc.

Such appearances probably represent remains of the hyaloid artery or of its adventitious coat.

Hyperemia of the Nerve-head (*Congestion of the Disc*).—The color of the intra-ocular end of the optic nerve varies considerably, and it is not accurate to describe a nerve-head as congested if it simply is redder than usual.

As Gowers points out, the term *simple congestion* is applicable when the papilla presents a dull red or brick-dust hue, which shades almost imperceptibly, through a blurred margin, into the general red color of the fundus; when it is more

marked in one eye than in the other, the latter serving as a picture for comparison; when at some antecedent examination the same optic disc has presented a more natural color; and when its borders are obscured, but not hidden.

Under other circumstances—and the appearance is a frequent one—the surface of the nerve is covered by a semi-transparent or edematous layer, is unduly injected, and its margins, especially the nasal ones, are veiled by striations composed of fine grayish lines and minute capillaries ordinarily not visible. The perivascular lymph-sheaths at the same time are unduly prominent in the form of white lines along the central vessels, especially the veins. This appearance has received the name “hyperopic disc,” and has also been called “spurious optic neuritis” (Spicer) and “pseudo-neuritis” (Stephenson).

Causes.—(a) Refractive error, especially hyperopia and hyperopic astigmatism. In this connection, however, the caution of Loring should not be forgotten that the retinal striation and increased vascularity may be due to the presence of unusual amounts of connective tissue and the additional vascularity common to hyperopic eyes. (b) Prolonged exposure to glare and heat. (c) Certain toxic agents presently to be described, and inflammation of the iris, usually of the syphilitic type. (d) Certain disorders of the brain, especially various types of chronic insanity. It is extremely difficult, however, to decide whether congestion is caused by a cerebral condition, because under ordinary circumstances increased vascularity of the papilla is not an index of hyperemia of the cerebral vessels. Focal brain lesion—for example, cerebral embolism—may be associated with hyperemia of the nerve-head.

Treatment.—This depends entirely upon the cause. Refractive error should be corrected, if this is the apparent origin of the trouble. Constitutional measures will be required if there is reason to believe that some general cause is at work. Mild cholagogues or saline waters are excellent adjuvants under any circumstances.

Anemia of the Nerve-head.—This is not a disease peculiar to the optic nerve, but, like retinal anemia, occurs as

part of a general anemia, or because of obstruction to the central vessels—for example, in embolism.

It is most difficult to interpret the significance of pallor of the papilla. Usually it will require more than mere inspection to decide whether or not a pallid disc is pathologic.

1. Intra-ocular Optic Neuritis (*Papillitis, Neuritis, Choked Disc*).—Under the general term *papillitis* are included the various types of inflammation, either with or without the appearances of mechanical congestion, seen at the intra-ocular end of the optic nerve.

Symptoms.—Certain symptoms are common to all types of optic neuritis:

1. *Changes in the Nerve-head.*—(a) There are increased redness of the disc and obscuration of its borders, followed by swelling of the papilla, loss of the light-spot, and complete hiding of the margins, the center usually remaining redder than the periphery, which has a grayish tint and shades gradually in a descending slope into the surrounding retina. The swelling increases, assumes a mound shape of mixed grayish color, and finally the form of the disc is lost, and its position can be inferred only by the convergence of the vessels. The height of this swelling is measurable by the table given on page 133 and by the parallax test. White spots and patches are often seen in the elevation sometimes covering the retinal vessel.

2. *Changes in the Vessels.*—The *arteries*, smaller than normal, pursue a moderately straight course and are difficult of recognition, being always partly concealed by the swelling. Occasionally, spontaneous pulsation is visible. The *veins* are dark in color, distended and tortuous, and pass along the slope of the elevation, often dipping into the infiltrated tissue. The light-streak is not lost, at least not where the vessel is clearly visible. The tortuosity of the vessels is sometimes remarkable, and has been compared to the writhing snakes in the *Medusa-head*. The point of emergence and convergence of the vessels may be hidden by the infiltration, so that the center of a *papillitis* seems somewhat destitute of vessels. In some instances thickening of the adventitia of the ves-

sels gives rise to the appearance of white lines along their sides.

3. *Hemorrhages*.—In many cases hemorrhages are found upon the swollen papilla, or in its immediate neighborhood. They are in the form of narrow, flame-shaped extravasations if they lie in the fiber-layer, but may also assume other shapes if situated in a deeper plane. The number varies from a



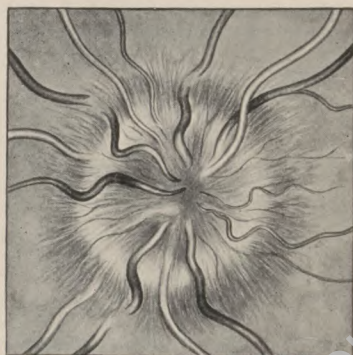

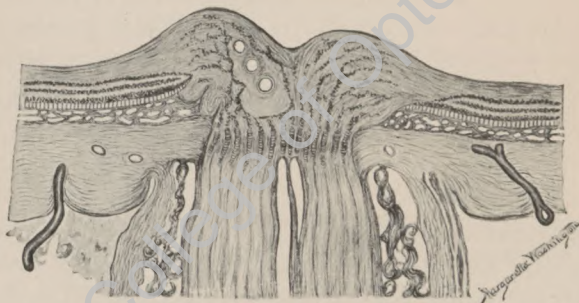

FIG. 180.—Ophthalmoscopic picture of papillitis and semidiagrammatic representation of a longitudinal section of the nerve-head.

single hemorrhage to so many that the swollen nerve-head assumes a hemorrhagic form, or the surrounding retina may be freely occupied by elongated or other-shaped patches of blood.

In addition to the ophthalmoscopic changes just detailed, the following points deserve notice:

1. *The vision* in papillitis may be entirely unaffected. This is an important fact, and the mere presence of good central

PLATE V.



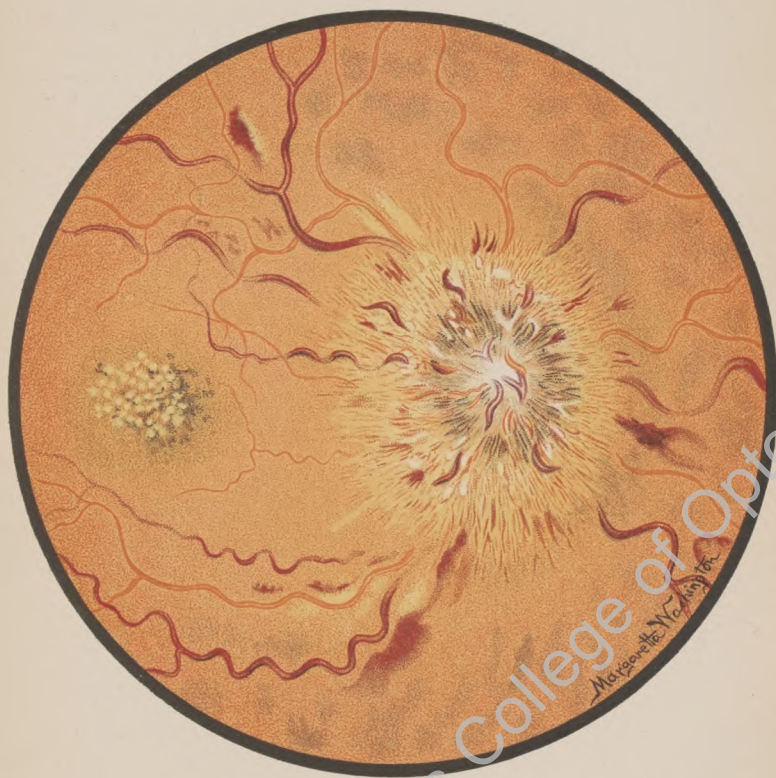

The fundus of the right eye of a patient with tumor of the brain, showing optic neuritis, or so-called choked disc.

ILLINOIS COLLEGE OF OPTOMETRY

Digitized by Illinois College of Optometry

sight should never be considered cause to omit ophthalmoscopic examination. Usually one eye is more affected than its fellow. Impairment of sight may come on rapidly or slowly. Occasionally vision is lost with great suddenness, but this is rare. Photometric examination will usually reveal disturbance of the *light-sense* (page 78).

2. *The Field of Vision*.—The field of vision presents for consideration its periphery, which may at first be unaffected and later show irregular and concentric contraction; the increase in the size of the normal blind spot, which becomes correspondingly great in comparison with the amount of swelling; the formation of an abnormal blind spot or scotoma

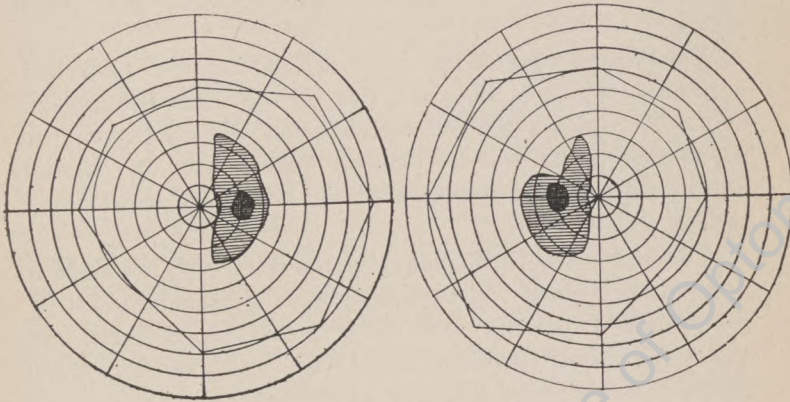

FIG. 181.—Abnormal size of the blind spot in papillitis. The central darker area represents the normal blind spot (reduced about .10) placed there for comparison.

due to involvement of the axial fibers and sometimes to destruction of the ganglion-cells; the absence of half of the visual field (hemianopsia) when the intracranial mischief which may have been the cause of the papillitis is so situated as to produce this phenomenon; and finally, defective color-perception, which may exist when there is no change in central vision and no limitation of the form-field. As in other pathologic conditions, the perception of red and green is usually lost before that of other colors.

3. *External Appearances*.—There are no changes in the exterior of the eye indicative of swelling or inflammation in the

nerve-head. There are no characteristic *pupillary* phenomena. If blindness is complete, the iris is immobile.

Forms of Intra-ocular Neuritis.—Papillitis presents itself in different forms, and on this account, in former days, two chief types were described, *choked disc* and *descending neuritis*, to which a third, or rather a different form of the second type, namely, *neuroretinitis*, may be added.

When the symptoms were confined to the intra-ocular end of the optic nerve, and consisted of enormous swelling, giving the impression of mechanical compression, great distention of the retinal veins, and hemorrhages, the name *choked disc* was applied, and is constantly employed at the present day to describe that form of papillitis which is seen with brain-tumor.

When the symptoms consisted of a moderate swelling and no unusual filling of the veins, but, on the other hand, of an exudation which produced discoloration and opacity of the papilla, and which was not sharply limited to it, but passed into the surrounding retina—the term *descending neuritis* was applied.

If an extensive participation of the retina was found, with hemorrhages along the vessels, spots of degeneration in the eye-ground, sometimes collected in a star-shaped figure and analogous to the appearances described under renal retinitis, the condition received the name of *neuroretinitis*.

To avoid confusion of names, as well as to escape unproved theories in pathology, Leber proposed the general term *papillitis*.

In a certain number of instances papillitis is confined to a single eye.

Diagnosis.—The diagnosis of papillitis depends upon a direct ophthalmoscopic examination of the inflamed or edematous disc. The method of determining the height of the elevation has been explained.

The student should not mistake the slightly prominent discs that are occasionally seen in hyperopia for papillitis, which should produce, according to Uhthoff, an elevation of at least two-thirds of a millimeter to deserve this name. There may

be a superficial neuritis in hyperopia, and under these circumstances it is difficult at times to decide whether the disc has become inflamed under the influence of an intracranial disease or general trouble, or whether it is congested as the result of eye-strain. For this reason, one of the symptoms of intra-ocular neuritis, namely, redness of the disc, is not a sufficient one upon which to base a diagnosis.

Course, Complications, and Prognosis.—There are several grades of papillitis. The first stage usually is not, as might be expected, a simple congestion of the end of the optic nerve, although preceding an actual intra-ocular neuritis there may be very marked tortuosity of the retinal veins, even before any obscuration of the disc itself is observed.

Gowers has divided papillitis into the *first stage*, or the stage of *congestion with edema*, and the *second stage*, or that of *true neuritis*, or *papillitis*.

The most important symptoms of the first stage are indicated by the name which it has received. It presents different appearances, as Gowers has further pointed out, to the direct and indirect examination; in the former, the blurring of the edges of the disc is complete; in the latter it is not complete, and the margins may be seen through the cloudiness.

In the stage of true papillitis, the symptoms before mentioned in reviewing the general symptom-group occur.

The course of the disease is a very variable one. Occasionally swelling of the intra-ocular end of the nerve will come on with great rapidity; in other instances it is slow in its course and lasts for months and even years, with progressive failure of vision.

When the evidences of inflammation and edema begin to subside the veins grow less distended, no new hemorrhages appear, or at least rarely, vessels previously obscured by the swelling begin to reappear, especially in the center of the projection, which becomes depressed. The mixed grayish-red tint becomes more uniformly gray, and grows paler and paler, the borders of the disc begin to be visible, usually first upon the temporal side, until finally all margins again are apparent, at first a little mellowed, while the center is still covered

by the former inflammatory tissue. Finally, the edges of the disc are clear, its color is white and atrophic, and its center becomes apparent. Both sets of vessels are contracted, and may be streaked along their sides with whitish tissue. Areas of retinochoroiditis and elevated patches of degeneration, marking spots of former hemorrhages, are often apparent. Second attacks of neuritis may occur, as in a case observed by the author and A. G. Thomson.

Before a prognosis can be given the cause must be definitely ascertained. If this, as, for instance, in the neuritis which occurs as the result of removable syphilitic deposits, is amenable to treatment, excellent results may be obtained.

Causes.—The most frequent cause of papillitis is *tumor of the brain*, being, in the words of C. P. Knapp, its most common general symptom, inasmuch as it occurs in fully 80 per cent. of the cases. The development of papillitis does not necessarily depend upon the size of the growth nor upon its situation, except that tumors of the medulla are said not to originate optic neuritis. According to the researches of Edmunds and Lawford, tumors situated toward the convexity of the brain produce optic neuritis somewhat less frequently than those which develop toward the base. According to the tables prepared by John Weeks, tumor of the corpora quadrigemina gives the highest percentage of papillitis, and next tumors of the parieto-occipital region and of the cerebellum, which yield an almost exactly identical percentage. Growths of the cerebellum may cause a papillitis of an intense type—that is, one having the characteristics to which the term choked disc is applied, but may also originate a more moderate swelling of the nerve-head, somewhat condensed in appearance and comparatively free from undue capillarity. Marked optic neuritis, with swelling, often associated with great increase in capillarity and with hemorrhages, may be due to cerebral neoplasm. All types of morbid growth may originate papillitis—fibroma, sarcoma, glioma, carcinoma, solitary tubercle, and gummas. It also appears with echinococcus cysts, hematoma of the dura mater, abscess of the brain, and middle-ear disease when this has extended to the cerebrum.

Of the four varieties of meningitis—simple, tubercular, traumatic, and cerebrospinal—tubercular disease of the brain is the most frequent cause of optic neuritis, the percentage varying from 76 to 81 per cent. The appearances of the disc often are those which have been described in connection with descending neuritis and neuroretinitis. When there is direct pressure upon the tracts and chiasm, the swollen papilla has a peculiar gray-white color, without much vascularity.

Other intracranial causes are softening of the brain, hemorrhagic pachymeningitis, cerebritis, hemorrhage (very rare), thrombosis of the cavernous sinus, hydrocephalus, aneurysm, and enlarged pituitary body in acromegaly.

In rare instances myelitis, general paresis, epilepsy, and disseminated sclerosis are accompanied by optic neuritis.

In addition to the intracranial causes of papillitis, this phenomenon may arise from a general infection. To this form Uhthoff gives the name *infectious optic neuritis*. According to this observer, it should be differentiated from those cases which are caused by orbital, intra-ocular, or intracranial lesions, and may be originated by any of the following diseases placed in order of their frequency: Influenza, syphilis, rheumatism, malaria, typhus fever, measles, whooping-cough, diphtheria, polyneuritis, small-pox, beri-beri, erysipelas, scarlet fever, tuberculosis, typhoid fever, gonorrhea, and relapsing fever. The neuritis may manifest itself as a papillitis or as a retrobulbar neuritis, and Uhthoff thinks that the optic-nerve conditions are most apt to arise during the stage of convalescence and are probably due to the action of toxins, and not directly to the micro-organisms. Optic neuritis may also be caused by toxic agents like lead and alcohol, anemia, both when this is an essential process and when it is caused by excessive hemorrhage, by disturbances of menstruation, by lactation, by exposure to cold, by myxedema, by sunstroke and violent exertion, and by injuries.

Optic neuritis followed by atrophy may arise in association with *deformities of the skull*, and, according to Friedenwald's analysis, the patients for the most part have had oxycephalic

or steeple-shaped skulls ("tower skulls"). Blindness without changes in the intra-ocular end of the optic nerve due to cranial deformity has been reported by C. A. Oliver. Papillitis occasionally occurs as a congenital affection in several members of the same family and as an idiopathic disease without evident cause.

Finally, those cases of neuritis arise which depend upon disease of the orbital region—inflammation of its contained tissues, tumors, caries, and periostitis, especially around the optic foramen, purulent disease of the antrum of Highmore and the frontal sinus, and morbid processes of the upper posterior portion of the nose and of the sphenoid and ethmoid bone. In most of these instances, unless both orbits or the sinuses are affected, the papillitis is unilateral, and there are other symptoms around the eye which point to the local condition. Optic neuritis has also been ascribed to dental disease.

A rare form of optic neuritis is that described in association with persistent dropping of a watery fluid from the nose. Headache, vomiting, unconsciousness, and delirium are present. The fluid has been believed to be identical with the cerebrospinal fluid (Leber) or to be due to nasal disease in the form of small polypi (Nettleship and Priestley Smith).

Treatment.—This depends entirely upon the cause of the papillitis. In all syphilitic cases rapid mercurialization should be tried, followed later by the iodids. Indeed, in non-syphilitic cases these remedies are often indicated for their alterative action. In anemia iron and arsenic should be exhibited; in rheumatism, the salicylates, iodids, and pilocarpin; in menstrual disturbances, measures for the promotion of the catamenial flow, if this has been suppressed. Orbital disease calls for appropriate surgical measures, and in high grades of papillitis, with distention of the optic sheath, several surgeons have exposed this, slit it, and evacuated the contained fluid, in the hope that thus a cause of mechanical compression would be removed. It has also been proposed to trephine the skull and thus relieve the intracranial pressure and reduce the

engorgement of the nerve-head. Certainly in the choked disc caused by cerebellar tumor, which is almost sure to produce blindness, palliative trephining, which has been shown to be efficient in a certain number of cases, should be performed, and the earlier it is done the better are the results likely to be.

Significance of Optic Neuritis.—Double papillitis is highly significant of intracranial disease, especially tumor or basilar meningitis. Indeed, as before stated, it is the most important general symptom of this condition, but it is not a pathognomonic sign. The other causes of optic neuritis which have been mentioned must be excluded. Conversely brain-tumor, usually cerebellar, may cause choked disc, with a star-shaped figure of whitish color in the macular region, as was first pointed out by Herman Schmidt and Wegner, exactly simulating the appearances usually considered characteristic of albuminuric retinitis. Although the presence of papillitis is so highly significant of cerebral tumor, of itself it possesses no distinct localizing importance. Usually optic neuritis is bilateral, but in a certain number of instances unilateral, and there seems little doubt that under these conditions the neuritis is more apt to occur on the same side as the tumor. All kinds of tumors and tumors of all sizes may produce papillitis, but it is stated that the neuritis is most frequently absent in tubercular growths and most frequently present with sarcoma, glioma, and cysts.

Mechanism of Papillitis.—As is well known, von Graefe at one time sharply distinguished between *descending neuritis* and so-called *choked disc* ("*Stauungs-papille*"). The former term indicated a descent of inflammation from the seat of disease along the optic nerve to its intra-ocular tip. The latter was reserved for a state of the nerve-head supposed to indicate engorgement, edema, and mechanical obstruction, and believed to represent a mechanism and pathology quite different from those ascribed to the former.

Inasmuch as ophthalmoscopically it is frequently impossible to tell one from the other, and as the conditions may be mixed, Hughlings Jackson expressed the opinion that there

is one kind of optic neuritis from intracranial disease which may manifest itself under different appearances, sometimes with and sometimes without "swelling of the disc."

Numerous theories have been propounded to explain the *mechanism of papillitis*. Von Graefe believed that choked disc was due to a venous stasis occasioned by obstruction to the return of venous blood from the cavernous sinus. This theory ceased to be tenable when Sesemann demonstrated the anastomosis between the ophthalmic and the anterior facial veins. The *lymph-space theory* advocated by Schmidt-Rimpler and Manz ascribed to the dropsy of the intersheath space of the optic nerve, which is caused by the increased subarachnoid fluid being forced into this situation under the influence of elevated intracranial pressure, a mechanical or compressing action, or to the fluid which found its way into the lymphatic spaces of the optic nerve, an action causing edema, congestion, and inflammation. Parinaud contends that in choked disc there is an extension of the interstitial edema of the brain tissue through the optic nerve to its intra-ocular end, and Kamperstein believes that often this condition can be explained only by a preceding edema of the brain, extending through the optic nerve to the lamina cribrosa and thus causing choking of the nerve-head.

The *inflammatory theory*, with various modifications, assumes, as Leber suggested and Deutschmann afterward endeavored experimentally to show, that papillitis is not a product of edema, but an inflammatory affection, the fluid which distends the sheath of the nerve possessing an irritative quality; or, in other words, that the subarachnoid fluid is infected by products from the intracranial disease or lesion which is the prime cause of the trouble. Elschnig believes that the ophthalmoscopic picture to which the term choked disc is applicable is indicative of an inflammation of the optic papilla characterized by a high degree of inflammatory swelling of all its tissues.

Merz, based upon experimental evidence, declares that increased intracranial tension alone is sufficient to produce choked disc. It is only necessary that this tension shall be

maintained uninterruptedly for a certain time. In general terms microscopic examination would seem to indicate that in a certain number of cases papillitis represents a true *engorgement edema*, and that the evidence of inflammation, at least in any decided degree, is lacking, while in other cases the inflammatory signs are decided. When engorgement edema is the marked feature, the ophthalmoscope reveals the typical picture of choked disc. When, on the other hand, the inflammatory condition predominates, the elevation of the disc is less marked and the process is apt to extend to the retina, where exudates and hemorrhages are visible; in other words, an *inflammatory optic neuritis* is present.

Pathology.—Sections of choked disc examined with the microscope reveal the following lesions: Edema and swelling of the nerve-head, blood extravasations, swelling and varicosities of the nerve-fibers, and slight cellular exudation along the thickened and dilated vessels. In the interstitial form of neuritis the inflammation begins in the sheath and septa, with the formation, in addition to the edema, of an exudate rich in cells, which subsequently organizes. There follow thickening of the interfascicular septa, increase of the nuclei, and degeneration and atrophy of the nerve-fibers from pressure. In some cases degeneration of the ganglion-cells of the retina is evident, depending upon the fact that an arterial branch supplying that particular area has been occluded. Such degenerative areas may give rise to scotomas or sector-like defects in the visual field. An ampulliform dilatation of the optic-nerve sheath posterior to the eyeball is found in a certain number of cases, and in addition to distention of the intervaginal space there may be an infiltration of small cells in the sheath.

The many varieties of papillitis which occur independently of intracranial disease indicate that the optic papilla is a structure prone to be inflamed.

2. Optic-nerve Atrophy.—Under the general term *atrophy of the optic nerve* are included the various types of degeneration and shrinking of the fibers of the optic nerve, usually described under the subdivisions *primary, secondary, consecu-*

tive (neuritic or postpapillitic), and retinal and choroiditic atrophy. The last are really forms of consecutive atrophy.

Symptoms.—Certain general symptoms are common to optic-nerve atrophy, although these are subject to variations according to the clinical types.

1. *Changes in the Nerve-head.*—(a) *Alterations of the Normal Color of the Disc.*—The color of the disc varies from a slight gray pallor to a pure gray, greenish-gray, or entirely white hue. Many intermediate forms of discoloration occur; thus there may be a commingling of gray and red, producing the so-called "gray-red disc," and often there is a decided greenish tinge, rarely a blue one.

Much experience is required before deciding that change of color in the nerve-head is pathologic, and a careful consideration of the age of the patient, the general complexion, the probable richness of the blood, the extent of the physiologic cup, and the character of the illumination must be regarded. Grayness of the optic nerve will not always be apparent to ordinary methods of examination, especially when present in the deeper layers of the disc, but when examined by means of properly regulated illumination, and through a lens which neutralizes any existing error of refraction, this becomes manifest, and the appearance is then described as "a disc with superficial capillarity, but with gray deeper layers."

It is important to employ both the direct and indirect methods of examination, and the concave and plane ophthalmoscopic mirror.

(b) *Alteration in the Center of the Disc.*—Sinking of the surface of the disc, varying from a slight depression to a complete excavation (page 464), occurs according to the degree of degeneration which the nerve-fibers have experienced. The shape of the excavation depends somewhat upon that of the normal physiologic cup, if this has been present. At the bottom of the atrophic excavation the mottling of the lamina cribrosa is very distinct in some cases of atrophy; in others it is not apparent.

(c) *Alterations of the Margins of the Disc and of the Scleral Ring.*—In complete atrophy the margin of the optic disc is

unusually distinct. In the atrophy which follows a neuritis or retinitis, however, the margins are often slightly veiled for a long time.

Undue broadening of the scleral ring indicates shrinking of the disc. Even in the early stages of spinal atrophies the disc may be surrounded by a broad scleral ring, which, taken into consideration with alteration in the color of the papilla and contraction of the color-field (especially red and green), affords diagnostic aid in the study of gray degeneration of the optic nerve.

2. *Changes in the Vessels.*—In simple atrophy, while there may be narrowing of the vessels, this is not always the case, and certainly not in the manner seen in consecutive atrophies. Sometimes the arteries are narrowed and the veins unchanged.

In neuritic (consecutive) atrophy the arteries are much contracted and the veins in contrast are larger than usual, often retaining some of the tortuosity which was so marked a feature during the papillitic stage. By the contraction of the tissue these, too, may later become narrowed. Development of white tissue along the course of the vessels, due to thickening of the perivascular lymph-sheath, is common in this form of atrophy.

In retinitic and choroiditic atrophy there is marked contraction of both veins and arteries, which at the same time are diminished in number.

3. *Changes in the Surrounding Eye-ground.*—The presence of alterations in the general fundus depends entirely upon the cause of the atrophy. In simple gray and white atrophy such signs are absent; but in postpapillitic and retinitic atrophy, spots of degeneration, marking the places of former hemorrhages, and patches of pigment-heaping, are commonly seen.

In addition to these ophthalmoscopic changes the following symptoms occur:

1. *Change in Central Vision.*—This varies from a slight depreciation to blindness, and, if the atrophy is bilateral, is usually more marked upon one side than upon the other. In every case, where this is possible, especially in early cases

or cases of doubtful atrophy, a neutralization of any existing refractive error should be made before deciding the degree of depreciation of central sight.

2. *Change in Light-sense*.—Usually it has been found, in pure optic-nerve atrophy, that the light-difference is increased, but the light-minimum not much influenced. P. F. Hay, however, has also observed considerable increase in the light-minimum.

3. *Change in the Field of Vision for Form (White)*.—The following changes occur: Concentric contraction; very irreg-

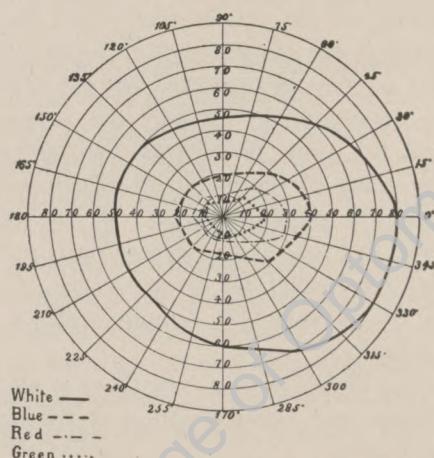

FIG. 182.—Field of vision of the right eye in a case of optic nerve atrophy. The form-field is slightly contracted, the color-fields markedly restricted (compare figure 41, page 103).

ular limitations presenting large reentering angles (peripheral scotomas); quadrant-shaped defects; complete loss of one-half of the visual field (hemianopsia); and an abnormal blind spot in the center of the field (central scotoma).

The field of vision, concentric restriction being most common, does not give evidence of the cause of the atrophy, although it may afford information of the localization of the defect; thus, an affection of the macular fibers will produce a central scotoma. In spinal atrophy the limitation more frequently begins at the outer side than in other situations.

4. *Change in the Field of Vision for Colors.*—There is always a defect in color vision. Usually there is first contraction of the green field, then of the red, and afterward of the blue and the yellow field. The confusion and complete loss of central color vision occurs in the same way. Exceptions to this statement are found, and the perception of red may first feel the influence of atrophy.

Generally the contraction of the color-field is much greater than that of the form-field (white) (compare page 483). Central vision may be good, the form-field but slightly or not at all affected, and yet the green and the red fields may be considerably contracted. Hence the importance of combining all these examinations before deciding whether discoloration of the papilla is pathologic or not.

4. *Changes in the Pupil.*—The relations of the pupil to the action of light depend upon the degree of atrophy. Hence, in the majority of cases there is more or less perfect paralytic mydriasis, and when the atrophy is complete, the pupil is dilated and the iris motionless. Even when the pupil fails to contract under the influence of light thrown upon the retina, it may do so in the act of convergence. (See also page 74.)

If the atrophy is confined to one side, no reaction will occur when the light falls upon the corresponding retina, but instant contraction takes place when this is directed upon the retina of the opposite (unaffected) side. In spinal disease (tabetic atrophy) certain changes in the pupil are seen, partly characteristic of this affection (page 74).

Varieties of Optic-nerve Atrophy.—1. *Primary Atrophy* (Sometimes called *Gray, Progressive, Spinal, or Tabetic Atrophy*).—The color of the disc is gray or white; sometimes it has a greenish or bluish tint; the discoloration is associated with translucency, and the stippling of the lamina is evident; the excavation, if it exists, is complete and saucer-like; the vessels either are smaller than normal, especially the arteries, or they are unaffected in size; the edge of the disc is sharply marked, and the scleral ring clean cut all around. These symptoms describe the fully formed atrophy.

In the earlier stages of the degeneration, according to W.

F. Norris, the discs are of a dull-red tint, their capillarity is superficial, and the deeper layers, in the neighborhood of the lamina cribrosa, are gray and wanting in circulation. There is often sufficient haze of the retinal fibers to veil the scleral ring. Later the nerves become pallid, are somewhat woolly superficially, and are surrounded on all sides by broad and sharply cut scleral rings. The larger retinal arteries and veins do not at this stage present any appreciable change in their caliber or appearance. Both eyes usually are affected, one showing a further advance of the degenerative process than its fellow.

2. *Secondary Atrophy*.—The color of the disc may be gray and assumes a tint not greatly dissimilar from the atrophy which has just been described. In other instances the color is more decidedly white. Both sets of vessels may be contracted, usually the veins being less affected than the arteries. In a certain number of cases of secondary atrophy it is probable that preceding the degenerative stage there is a transient congestion of the discs; certainly this is true in those cases where there has been a retro-ocular neuritis.

3. *Consecutive Atrophy*.—(a) *Postpapillitic Atrophy*.—The color of the disc is very gray or white, sometimes with a decidedly greenish tinge or even a blue tint. It is noticeable, however, that the translucency present in the primary form of atrophy is absent, and the stippling of the lamina cribrosa is not visible, owing to the existence of a non-transparent tissue which covers it. The borders of the disc are slightly veiled, and the perivascular lymph-sheaths are thickened. The arteries are contracted, the veins frequently exhibiting distinct tortuosity. Retinochoroidal changes are often evident.

(b) *Retinitic and Choroiditic Atrophy*.—This is in the form of atrophy of the nerve to which reference has already been made, and which follows severe forms of retinitis and choroiditis. The disc has a distinctly yellowish tinge, being somewhat waxy in appearance; its borders are not sharply marked, and the vessels are narrowed, often to a great degree.

Causes.—In addition to the forms of atrophy which follow

PLATE VI.



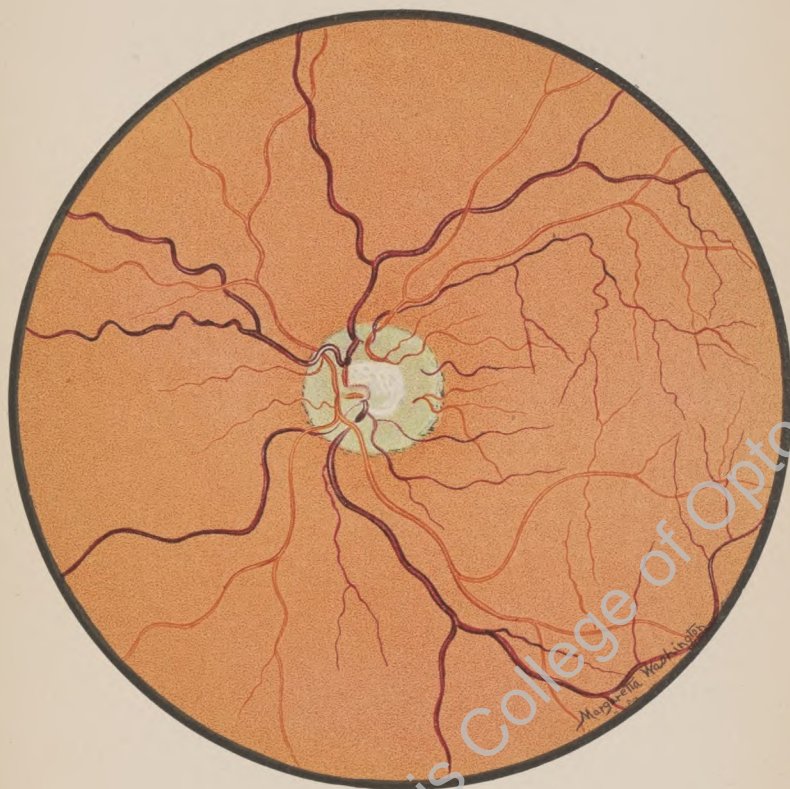

Primary atrophy of the optic nerve.

THE ILLINOIS COLLEGE OF OPTOMETRY

CHICAGO, ILL.

ILLINOIS COLLEGE OF OPTOMETRY

Digitized by Illinois College of Optometry

inflammation of the nerve (*postpapillitic atrophy*), inflammation of the choroid and retina (*choroiditic* and *retinitic atrophy*), embolism and thrombosis of the central artery and thrombosis of the central vein of the retina (*embolic* and *thrombotic atrophy*), the varieties which are gathered under the general terms *primary* and *secondary* atrophy require mention.

Gray degeneration of the optic nerve occurs, in the great majority of instances, under the influence of diseases of the spinal cord, and especially of locomotor ataxia. It is frequent in general paralysis of the insane and insular sclerosis, but less common in lateral sclerosis. There is some difference of opinion in regard to the frequency of optic-nerve atrophy in locomotor ataxia, but an average of a number of observations gives 33.7 per cent. of atrophies. In most instances it begins in the preataxic stage. Optic-nerve atrophy has also been seen with Friedreich's ataxia, amyotrophic lateral sclerosis, chronic myelitis, paralysis agitans, spastic spinal palsy, and bulbar palsy.

Primary atrophy has been ascribed to the influence of cold, imperfect nutrition, disturbed menstruation, and venereal excesses. There is no doubt that in certain instances it is due to chronic malaria, diabetes, syphilis, the toxic action of certain drugs, and to excessive hemorrhage (see also page 620). Its association with deformities of the skull has been described (page 593). Undoubtedly it may be due, as Bull has well shown, to arteriosclerosis, the thickening of the arterial wall closing the lumen of the vessels.

Hereditary Optic-nerve Atrophy.—A remarkable type of optic-nerve atrophy, first systematically described by Leber, is hereditary, and may appear for a number of generations usually, but not always, in the male members of the family, although it is often transmitted through the female line. The disease generally begins between the eighteenth and twenty-third year, but has been observed as early as the fifth year and delayed as late as the forty-third year. According to Norris, there are three stages of the affection: (1) Stage of edema and congestion of the disc; (2) stage of gray discoloration of the nerve-head; and (3) stage of pronounced atrophy. Central

scotomas are commonly present. In Arnold Knapp's cases the first generation presented central scotomas and peripheric contractions of the visual fields; but in the second and third generations no central scotomas developed. Gould suggests "homeochronous hereditary optic-nerve atrophy" as a suitable name for the disease.

Finally, there are instances of optic-nerve atrophy which can be ascribed to no very definite cause.

Secondary atrophy appears under the influence of compression of the optic tract and the optic fibers—for instance, by bulging of the lateral ventricles, pressure of a tumor, exostosis, or aneurysm (S. Weir Mitchell) upon the chiasm. It is also said to occur with meningitis without preceding neuritis. Any compression around the optic foramen is likely to produce secondary atrophy by direct injury to the fibers of the optic nerve, just as in other instances it may produce a neuritis.

Blows on the head may produce optic-nerve atrophy. This has been noted after injuries in the neighborhood of the supra-orbital foramen, and is due to fracture of the orbital plate or to periostitis.

Finally, there is a series of atrophies resulting from an inflammation of the axis of the nerve back of the ball.

Pathology.—In simple degeneration as it occurs in tabes of the cord the nerve-fibers lose their medullary sheaths and are converted into fine fibrillæ, between which are numerous fatty granular cells; no true inflammatory process appears. Later all nervous elements may disappear. Ward Holden has suggested that tabetic atrophy of the optic nerve depends upon a disease and disappearance of the retinal ganglion-cells. In postneuritic atrophy there is considerable new-formed connective tissue in the nerve-head and trunk, through which run the thickened vessels; the sheaths of the nerve-fibers degenerate, break down into fine drops, and the nerve-fibers become varicose and either shrink or disappear altogether. The septa become much thickened, and in advanced cases the nerve becomes a narrow, purely connective-tissue cord.

Diagnosis.—The diagnosis of optic-nerve atrophy rests upon a consideration of the symptoms already detailed. The

student is particularly warned not to mistake the pallor of age for the pallor of disease; not to mistake a large physiologic cup, with its margin shelving toward the temporal border of the disc, for an atrophy confined to half of the optic papilla; not to mistake a posterior staphyloma, which may surround the entire disc, for an atrophy; and not to mistake small patches of retained marrow-sheath for atrophic changes.

Not every gray disc, with an unusually marked scleral ring, is indicative of atrophy, and it is only when these appearances accord with the other manifestations of beginning degeneration that the diagnosis of incipient atrophy is justified.

The differential points between a chronic glaucoma and an optic-nerve atrophy have been described (page 483), and also the relation of light-sense to optic-nerve atrophy.

Course and Prognosis.—The course of optic-nerve atrophy is always a slow one, lasting for months and it may be years, depending to a certain extent upon the original cause of the atrophy.

The prognosis is unfavorable in primary or, as it is sometimes called, progressive atrophy, the tendency being to a gradual deterioration of sight with shrinkage of the field of vision, until complete blindness is the result. The prognosis of a consecutive atrophy depends entirely upon the amount of damage which is likely to ensue from the shrinking which follows during the subsidence of the neuritis. In the forms of atrophy which follow an inflammation of the axis of the nerve the prognosis is better.

In making up a prognosis it is necessary to examine not only central vision, but also the field of vision. Sometimes the former remains stationary while the latter progressively contracts, and under these circumstances false information would be given unless both examinations were undertaken.

Treatment.—This depends upon the cause. If syphilis is suspected, the usual remedies are indicated, especially mercuric chlorid; but mercury is useless in advanced cases, even in syphilitics. The most generally valuable remedy is strychnin, administered in full doses, preferably by the hypodermic method. It may be enforced by nitroglycerin. Other rem-

edies, according to the cause, are iodid of potassium, nitrate of silver, phosphorus, arsenic, iron, santonin, lactate of zinc, hypodermics of antipyrin (Valude), and injections of organic liquids. Galvanism has been advised, particularly voltaic alternatives (Riggs; L. W. Fox), and good results have been reported. In the author's experience galvanism has proved unavailing in true atrophy of the optic nerve. Indeed, of the remedies mentioned, none has afforded more satisfactory results than those usually employed—viz., mercury (in suitable cases), the alteratives, strychnin and nitroglycerin, and the value of these is limited. In a few instances suspension is said to have been followed by improvement of vision in tabetic atrophy. There is no satisfactory evidence that radium and the Roentgen rays are useful therapeutic agents in the treatment of optic-nerve atrophy.

Orbital Optic Neuritis (*Retrobulbar Neuritis; Central Amblyopia*).—In contradistinction to the optic neuritis which is specially localized at the intra-ocular end of the nerve, an inflammation occurs in the orbital part of the optic nerve, which is called *orbital optic neuritis*, or *retrobulbar neuritis*. It appears in an *acute* and a *chronic* type.

1. *Acute Retrobulbar Neuritis*.—The symptoms of this affection are the following: Obscuration of vision, beginning always in the center of the visual field, and rapidly progressing in from one to eight days to complete or nearly complete blindness; at first negative ophthalmoscopic appearances, later blurring of the margins of the disc, hyperemia of its surface, and sometimes, in severe cases, diminished caliber of the retinal arteries and fullness and pulsation of the retinal veins; distinct pain on movement of the eyeball, or when the globe is pressed backward into the orbit.

The affection appears to depend upon an interstitial neuritis, most severe in the optical canal, and at first chiefly located in the papillomacular tract, from which it may extend, however, until the whole diameter of the nerve is involved. If the process is unchecked, necessarily secondary degeneration of the nerve-fibers takes place. There is also degeneration in the ganglion-cells of the macula.

Cause.—The determining cause of the disease is the presence in the blood of an infecting agent existing in association with some disease—for example, rheumatism, gout, syphilis, influenza, diabetes, smallpox, and scarlet fever; or coming directly from a focus of infection in the mucous membrane of the nose, the ethmoid cells, and the sphenoid sinus; or arising as the direct result of an inflammatory process in the orbit—*e. g.*, cellulitis, or in the optic canal—for example, periostitis, gummatous deposits, etc. The disease has also been attributed to certain toxic agents, such as alcohol, lead, etc.; to menstrual disturbances, especially sudden suppression of the menses, and to overwork and prolonged eye-strain. A certain number of cases exist for which no cause can be ascertained. Nettleship divides cases of retrobulbar neuritis into two groups: the *idiopathic*, in which the disease starts in the nerve itself, and *symptomatic*, in which it is communicated to the nerve by the surrounding tissues.

A similar ocular disease is at times part of the symptomatology of an insular sclerosis and acute or subacute myelitis, and is then of most serious prognostic import.

The *course* of the disease may be rapid or fulminant, as it is called. It is sometimes bilateral, but more frequently unilateral, or a long interval may occur between the affection of the first and second eye. Relapses may occur, and the affection may alternate between the two eyes. As pointed out by Mr. Marcus Gunn, there is marked analogy between retro-ocular inflammation of the optic canal and paralysis of the facial nerve (Bell's palsy) when its trunk is involved in its tortuous course through the wall of the skull. Indeed, as the author has shown, retrobulbar inflammation may be preceded by an attack of peripheral facial palsy, either upon the same or the opposite side.

Although the *prognosis* must always be guarded, in the majority of instances the tendency is to recovery, and, under careful treatment, to perfect recovery. In severe cases, permanent pallor of all or part of the optic nerve, defective central vision for colors, central scotoma, and contraction of the peripheral field may remain. The fact that retrobulbar neuritis

may indicate the future onset of disseminated sclerosis should not be forgotten. There is also a variety of the disease due to exposure, menstrual disturbances, or rheumatism, in which the same symptoms appear as those previously described, but all of a milder type, and all more amenable to treatment.¹

Treatment.—In so far as possible the patient must be removed from the influence of the cause. If the affection has occurred during the course of an acute infectious disease, the treatment of this particular malady is indicated. Under other circumstances the best results follow pilocarpin sweats, vapor baths, full doses of salicylic acid, the free use of mercury, the iodids, and counterirritation on the temple. If there is an

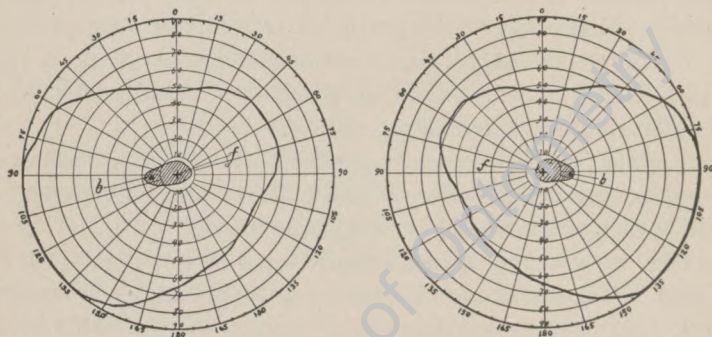

FIG. 183.—Central scotoma from a case of tobacco amblyopia: *f*, Fixation; *b*, blind spot.

affection of the accessory sinuses, this must receive suitable treatment.

2. *Chronic Retrobulbar Neuritis (Tobacco Amblyopia ; Toxic Amblyopia).*—The clinical symptoms of this affection are as follows: Diminution of sight, associated with foggy in the center of the field of vision, unimproved by glasses; reduced acuity of vision, which varies from $\frac{2}{30}$ to counting fingers; negative ophthalmoscopic appearances or pallor of the temporal half or of a quadrant-shaped portion of the papilla; normal peripheral boundaries of the field of vision; symmetric

¹ For excellent discussions of retro-ocular neuritis the reader is referred to the *Transactions of the Ophthalmological Society of the United Kingdom*, 1897, vol. xvii., to Nettleship's article in the *London Ophth. Hosp. Reports*, xv., I, p. I.

central color scotomas, especially for red and green, usually oval in shape, stretching from the fixing-point to the blind spot, and rarely passing much to the nasal side of the former; defective light-sense. The scotoma, which is the most important of the symptoms, represents a red-green blind area, and commonly the extent of green-blindness is greater than that of red, which, in its turn, may be surrounded by an area of imperfect color-sense. Sometimes its beginning is a small, easily overlooked scotoma exactly over the fixing-point (Groenouw). When the typical egg-shaped scotoma is developed, the process may cease, or there may be a stage of progression characterized by an increase in the size of the color defect, usually above, until it meets the limit of the red field; that is, the scotoma has "broken through." In severe cases there may be scotoma for blue and yellow. Finally, small absolute defects may be found, and in neglected cases, or in those not typically toxic, the entire scotoma may become absolute. The periphery of the visual field is not always intact, and contractions may be found if the tests are made under diminished illumination.

Causes.—The various drugs and toxic substances which may be responsible for the clinical symptoms which have just been detailed are tobacco and alcohol, either singly or combined, stramonium, cannabis indica, chloroform, chloral, opium, bisulphid of carbon, nitrobenzol, arsenic, lead, iodoform, and the toxin of diabetes. Of the substances mentioned, tobacco is the one most often responsible for this affection, but as the users of tobacco are also usually consumers of alcohol, it is difficult to separate the etiologic influence of these two drugs, and hence the name *intoxication* or *toxic—amblyopia* is used to describe a central amblyopia which may be due to either of these substances or to their combined influence. Although usually bilateral, a few instances have been recorded in which the symmetric development of tobacco amblyopia has been delayed. It is rare before the thirty-fifth year.

The pathologic lesion which causes this form of amblyopia, according to Uhthoff and other observers, is an interstitial inflammation of the *papillomacular* fibers of the optic nerve.

These fibers, traced by means of their degeneration, consist of a bundle shaped like a triangle near the eye, with its base in the lower and outer part of the nerve, and its apex at the central vessels. Gradually it passes to the center of the nerve, which it reaches in the optic canal. Finally it can be followed into the chiasm and tracts. Nuel and others believe that central toxic scotoma is not caused primarily by a neuritis of the macular bundle, but represents a disease of the macula lutea, causing degeneration of its cells, and that the optic nerve changes are secondary to destruction of the nerve-cells in the macula. The investigations of Birch-Hirschfeld lead him to doubt that the process depends upon a primary inter-



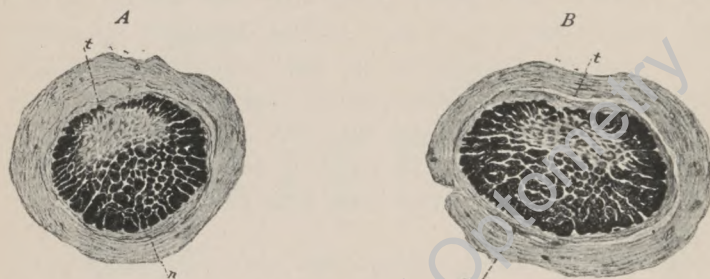

FIG. 184.—Sections of the right optic nerve in a case of toxic amblyopia, showing degeneration of the papillomacular bundle (Weigert's stain): *A*, Transverse section of the optic nerve, 13 mm. behind the globe; *B*, Transverse section of the optic nerve in the region of the optic foramen.

stitial inflammation of the optic nerve. He believes that there is a primary involvement of the nervous elements of the nerve and retina, with an accompanying proliferation of the glia and increase in the connective tissue. Shieck concludes that the disease begins with an alteration of the blood-vessels within the optic nerve, and, as the central fibers are less liberally supplied with blood, they are the first to be affected. While vessel disease may have an important bearing on this affection, a direct action of the toxin in the nervous element seems undoubted.

Course and Prognosis.—The course is, as its name indicates, a chronic one, but the prognosis of the tobacco and alcohol cases is good, provided the patients present themselves

at an early enough stage for treatment. In rare instances complete optic-nerve atrophy results.

Treatment.—This consists in total abstinence from the use of tobacco and alcohol, and in the earlier stages this alone will be sufficient to bring about a cure. Later, a remedy of value is strychnin, which, as in other instances of optic-nerve disease, should be pushed to its full physiologic limit. In order to help in the absorption of inflammatory products, iodid of potassium may be given. Regulation of diet and free diaphoresis are valuable measures. Examination of the urine, as the author and David Edsall have shown, is apt to reveal an excessive secretion of enterogenous decomposition products, and with its restoration to normal, under the influence of proper dietetic regimen, the eye conditions improve. Temporary improvement occurs under the influence of inhalations of nitrite of amyl, and the circulation of the optic nerve may be stimulated by the exhibition of digitalis and nux vomica.

Necessarily, if some poison other than alcohol or tobacco is active, the patient must be removed from its influence.

Injury of the Optic Nerve.—This may be produced by the entrance of a foreign body into the orbit, for example, the end of a sharp stick, or from a fracture involving the bony wall of the orbit or base of the skull. Atrophy of the optic nerve is the result. Indirect injury of the optic nerve may be caused, as Evans has shown, by a blow in the region of the external angular process of the frontal bone. The primary impairment of vision and loss of the temporal field may be followed by atrophy of the nerve.

Tumors of the Optic Nerve.—These may be divided into *intradural* and *extradural* tumors. Of the former 102 cases have been collected by W. G. M. Byers in his notable monograph on this subject, and they include fibroma, sarcoma, glioma, endothelioma, gumma, tubercle, and myxoma. They have also been investigated by Finlay, T. F. Bullar, and C. Devereaux Marshall. Of the latter (extradural tumors) Parsons has been able to find 12 undoubted cases, and of these 9 were almost certainly endotheliomas.

The *symptoms* are: Exophthalmos, the eye being pushed downward and forward, the motion of the globe being unaffected, and defective vision, which is an early manifestation. The growth is slow and painless, but sometimes a suppurative keratitis may result. The ophthalmoscope reveals distended veins, edema, and inflammation of the papilla, followed later by white atrophy and shrinking of the vessels. With intradural tumors the movement of the eye is usually restricted in



FIG. 185.—Microscopic section of a nerve-head containing hyaline bodies (from a photomicrograph).

the opposite direction to any modification of the proptosis directly forward (Parsons).

Treatment.—Finlay's analysis shows that in 11 instances the tumor has been excised without removal of the eyeball, with subsequent loss of the globe in 4 cases, but in most cases enucleation has been necessary, the nerve being severed far back so as to include the entire growth. Exenteration of the orbit has been performed in 4 cases. Among 68 operations, according to Finlay, there were 11 relapses and 11

deaths. He advises operative interference as soon as the diagnosis is made.

Hyaline Bodies (Drusen) in the Papilla.—This affection is characterized by the formation in the optic papilla of small excrescences or globular formations, which are sometimes described as colloid masses. The bodies are variously shaped, chiefly roundish, of a yellowish-white or bluish-gray color, forming a mulberry-like appearance and presenting a striking ophthalmoscopic picture. They may occur at any age of life, sometimes in association with choroidoretinitis, optic neuritis, and optic-nerve atrophy, but also in eyes free from other pathologic changes and with perfectly normal vision. Two views have been maintained in regard to the origin of the drusen: (1) That they are hyaline excrescences of the lamina vitrea of the choroid which become imbedded in the head of the optic nerve, and (2) that they have nothing in common with the choroidal excrescences, but are a special pathologic process confined to a small portion of the optic nerve. The microscopic studies of the author indicate that the latter view is the more nearly correct of the two. The exact nature of the material thus deposited has not been determined. One investigation by Hirschberg and Cirincione indicates that the bodies are amorphous and organic, and their composition appeared most to resemble that of elastin. They may undergo calcification, like the cheesy nodules in the lung. According to Parsons, "Drusenbildungen" upon the optic disc represent exudates which have been laid down in layers.

CHAPTER XVII.

AMBLYOPIA, AMAUROSIS, AND DISTURBANCES OF VISION WITHOUT OPHTHALMOSCOPIC CHANGES.

AMBLYOPIA and amaurosis are terms which signify *dimness of vision*, the former being used to describe *obscurity of sight*, and the latter the more advanced condition of *loss of vision*. Although these terms are usually applied to cases in which no changes are visible in the eye, this limitation is not strictly followed, and eyes blinded by inflammatory disease are sometimes described as *amaurotic*.¹

Modern methods of examination have greatly lessened the number of conditions to which the older writers applied the words "amblyopia" and "amaurosis." Amblyopia is a symptom and describes the defective vision from which the patient suffers. This may be due to functional disturbance or to disease of the visual apparatus (retina, optic nerve, or visual centers), and may be unassociated with changes in the eye-ground; or there may be atrophy of the optic nerve.

Amblyopia may be congenital or acquired; temporary or permanent; symmetric or non-symmetric.

Congenital Amblyopia.—This name is applied to instances of defective vision for the most part uncomplicated with fundus lesions, although sometimes the papilla is discolored and there is a scotoma, either small and absolute, or larger and for colors alone. The faulty vision has always existed, and often high grades of refractive error, especially hyperopia and astigmatism, are present, and clear images have never been focused upon the retina. Correction of the optical error fails to produce normal vision or even nearly normal

¹ The term amaurosis is also applied to certain cases of blindness in young children dependent upon hereditary influence, syphilis, tubercular disease, and meningitis. The eye-grounds may or may not be diseased.

vision; the retinal images continue to be defective. In young patients an eye of this character may occasionally be trained to more nearly perfect vision after a proper correction of the refractive error, and this attempt should always be made.¹

Defective vision, attributed to lack of use (*amblyopia ex anopsia*, *argamblyopia*, according to Gould), may occur on account of obstruction to the rays of light falling upon the retina—*e. g.*, congenital corneal opacities, congenital cataract, and impervious persisting pupillary membrane; or in an eye which from earliest infancy has squinted, and has, therefore, not been concerned in the visual act (compare with page 676). The amblyopia of a squinting eye may disappear if the seeing eye becomes blind or is removed, as in a remarkable case reported by W. B. Johnson.

Gould maintains that certain cases of amblyopia which have been attributed to disuse are really due to a low grade of choroidoretinitis affecting the macular region, brought into existence by an irritating stimulus with which a long-continued ametropia has supplied this area.

In this category of amblyopias are also placed certain congenital defects of structure—*e. g.*, coloboma of the iris and deficient development of the entire eye (microphthalmos). Retinal hemorrhages in the newly born explain some cases. Usually one eye is affected; if both are amblyopic, nystagmus commonly is present. Squint may be developed when a single eye is amblyopic.²

Congenital Amblyopia for Colors (*Color-blindness*).—
Congenital disturbance of the color-sense has been found in

¹ A form of amblyopia has been described by Martin and called *astigmatic amblyopia*, dependent upon an imperfect development of the functions of the finer anatomic elements of the retina. It has been attributed to the fact that at the time of the education of the sense of sight, owing to astigmatism the retina has been asymmetrically stimulated, and consequently there has been asymmetry of visual acuity.

² A persistent cramp of the lid, such as occurs in children, unrelieved for weeks at a time, may produce blindness, noticed when the eyes are finally opened, temporary in its character, with normal ophthalmoscopic appearances. In other cases the loss of vision, however, is permanent, with gross changes in the eye-ground. This condition has been referred to under blepharospasm (page 226).

about 3 per cent. of the examinations made for this purpose, but it is extremely rare in women (0.2 per cent.). Both eyes, except in rare instances, are affected, and a distinct hereditary tendency has been noted in many instances. In other respects the functions of eyes which are "color-blind" are normal, and the cause of the condition has not been determined.

Derangements of the perception of colors have been divided into two varieties: the one characterized by an absence of the power to perceive colors, or *achromatopsia*; and the other characterized by difficulty in distinguishing colors, or *dyschromatopsia*. The former condition, or color-blindness, is rarely *total* as a congenital defect (a condition which is not uncommon as the result of pathologic changes in the optic nerve, etc.); generally it is *partial*—i. e., one or more of the fundamental colors are not recognized.

According to Helmholtz's theory, three classes of *partial color-blindness* exist—blue-blindness (also called violet-blindness), green-blindness, and red-blindness.

A person afflicted with *blue-blindness* (*yellow-blue blindness*, according to Hering) sees only red and green. He usually confounds blue with green, purple with red, orange with yellow, and violet with yellow-green or gray.

A person afflicted with *green-blindness* (*red-green blindness*, according to Hering), to quote from Thomson, confounds light green with dark red, does not recognize a dark-green letter on black, but recognizes well a red one on the same background. Preyer states that the most frequent confusions are: brown with dark green, red with green, red with orange, red with yellow, red-yellow with green-yellow, bluish-green with purple.

A person afflicted with *red-blindness* (*red-green blindness*, according to Hering), again to quote from Thomson, confounds light-red colors with dark green, and cannot see a dark-red square on a black ground. According to Preyer, the most frequent confusions are: red with dark green, yellow with green, green with bright red, bluish-green with gray, orange with greenish-yellow or with red, orange with golden yellow, with grass-green, or with red, purple with blue.

Red- and green-blindness are the most usual manifestations of color-blindness; the other type—blue-blindness—is not common. Knies has described congenital violet-blindness; red and purple are not distinguished from each other, both being called red.

In the second variety, or imperfection in the color-sense (reduced color-sense), the individual may correctly recognize brightly marked colors, but becomes confused in colors closely allied and in the various shades. To him violet and blue and orange and red are difficult distinctions. Dyschromatopsia should be distinguished from partial color-blindness (Landolt). The methods of detecting color-blindness have been described on page 80. Congenital color-blindness must not be confounded with the various disturbances of the color-sense which result from diseases of the optic nerve and retina or with those which are seen in hysteria. Treatment is ordinarily unavailing, but recent investigations indicate that if the defect is ascertained early enough systematic training may succeed in developing the deficient color-sense; hence the importance of the examination of young children's eyes.

Congenital Total Color-blindness.—This rare affection has been particularly well studied by Grunert and Uthoff. To those affected (twice as many males as females) colors appear only as impressions of light and dark. According to Grunert, the colors at the red end of the spectrum seem lighter than to the normal eye, while those at the violet end seem darker. Total color-blindness is nearly always associated with defective central vision, nystagmus, and photophobia. The eye-ground may be normal; or there may be pallor of the disc and macular changes. A central scotoma is common. The eyes are more frequently myopic than hyperopic. Several members of the same family may be affected, and in some instances consanguinity of the parents has been determined.

Congenital Word-blindness.—In this condition the memory for the optic impression of words and letters is greatly deficient or wanting. The affection is more frequent in boys than in girls, although girls are by no means exempt, as has sometimes been stated. As C. J. Thomas points out, it may

assume a family type, and in a number of instances more than one member of a family has suffered. Examination reveals normal eyes, good vision after any refractive errors have been corrected, and either inability to learn to spell and to read, or else great difficulty in these respects. Sometimes figures are more readily acquired than letters. In other respects the subjects of this affection are normal and other forms of memory are good, indeed, not infrequently the auditory memory is more developed than in a normal child. The condition is probably due to a congenital defect in the visual memory center for words and letters. As Hinshelwood (to whom we are particularly indebted for early studies of this affection) and all those who have written on the subject since insist, great care should be exercised to detect this affection early in life, because it is much more common than is generally supposed. Its frequency is greater, in all probability, among the lower classes. Much can be done by systematic training—for example, with block letters—as Hinshelwood suggests, so that the child may assist the visual memory by the sense of touch. C. J. Thomas, discussing the treatment of this affection, suggests the phonic method as a suitable one to employ, because in it, at first at least, the visual word-images are ignored.

Reflex Amblyopia.—Certain cases of partial or complete loss of vision have been vaguely attributed to irritations in distant portions of the body—for instance, the presence of parasites in the intestinal canal. In many of these instances, however, a proper investigation has shown that other causes have been active in producing the defective sight.

A number of well-established cases are on record in which an irritation through the branches of the fifth nerve has produced an amblyopia, chiefly with disease of the teeth. At all events, in any case of amblyopia unattended with ophthalmoscopic changes, and not readily classified in any of the well-recognized groups, a thorough examination of the teeth is advisable.

Traumatic Amblyopia.—This may occur after severe injuries to the head, especially in the occipital region and the

region of the external angular process of the frontal bone; bruises along the course of the spinal cord after a railroad injury; and blows upon the brow in the region of the supra-orbital nerve.

In some of the cases there is either a fracture across the optic canal, a hemorrhage into the intracranial cavity, or some disorganization of the brain-contents, followed by secondary changes in the optic nerve. (See also page 611.) In other instances no ophthalmoscopic changes are discovered, and the defective vision may be temporary in character, or there may be effusion or hemorrhage into the intersheath of the optic nerve, edema of the retina, and neuritis. Amblyopia after railroad injuries is often exaggerated by patients in the hope of securing damages.

Amblyopia and amaurosis occur under the influence of disease and the toxic action of certain drugs, due either to a direct effect upon the retina and optic nerve, to an influence upon the visual centers, or to some change, perhaps of vaso-motor origin, affecting the blood-supply of these structures.

In this category may be noticed:

1. Uremic Amblyopia, or Amaurosis.—This may occur in any form of renal disease, but is more common in the acute nephritis of the eruptive fevers, especially scarlet fever, and of pregnancy than in other varieties of kidney affections. In scarlet fever it appears with albuminuria in the stage of desquamation, and is bilateral, the blindness in many cases being absolute and often associated with brain symptoms: convulsions, vomiting, stupor, coma, and hemiplegia. In spite of the blindness, the preservation of the pupillary reactions is the rule; sometimes the pupils are dilated and motionless.

The ophthalmoscope picture may be negative, or there is a slight neuritis, a little wooliness of the surface of the optic disc or delicate edema of the retina. The *prognosis*, as far as vision is concerned, is good.

The *treatment* does not differ from that which is applicable to the disease which produced it.

2. Glycosuric Amblyopia.—In addition to the affections of vision already described in connection with diabetes (paresis

of accommodation, premature presbyopia, alterations in refraction, cataract, and retinal hemorrhages), there occurs an amblyopia in this disease in which the visual field is sometimes peripherally intact, sometimes peripherally restricted, and occasionally hemianopic, but in which there is a central color scotoma. This amblyopia may be the only symptom of diabetes, and in any unexplained case of amblyopia the urine should be examined for sugar, a practice which is necessary if color scotomas are found, even if the history of the abuse of tobacco is obtainable.

The prognosis is unfavorable, and the treatment, which should include the usual measures suited to diabetics, is not very efficacious.

3. Malarial Amblyopia.—In addition to the amblyopia in malarial cachexia with lesions apparent in the fundus, are those cases, without such lesions, due to a special action of the malarial poison upon the optic nerve and the retina. These appear in the form of a transient loss of vision, or as complete blindness, lasting from several hours to some days or even months. The affection disappears under antiperiodic treatment. In most of the instances ophthalmoscopic findings are negative, or the descriptions are included in vague terms applied to the retina and optic nerve—"congestion," "hyperemia," and "redder than normal." The affection may be unilateral or bilateral.

4. Amblyopia from Loss of Blood.—Loss of sight often follows hemorrhage, more frequently when this is spontaneous than after a traumatism, and is said to be most complete after hemorrhage from the stomach. It also may follow epistaxis, hemoptysis, urethral and intestinal hemorrhage.

Two very different results may ensue: Either a temporary blindness, owing to the impoverished blood-supply of the visual centers or retina, or a permanent loss of sight and atrophy of the optic nerve. Ward Holden has shown that the amblyopia following hemorrhage is due to degeneration of the retinal ganglion-cells, together with their long processes, which make up the centripetal fibers of the optic nerve.

The ophthalmoscopic appearances vary from a slight pallor to complete atrophic whiteness of the papilla, with contraction of the arteries. The lesions in the unfavorable cases usually do not appear until a week or more after the hemorrhage has taken place. Neuritis and hemorrhages into the retina may also arise. The prognosis is most favorable in uterine cases.

The *treatment* consists in the use of iron, arsenic, and strychnin, complete rest, and an easily assimilated diet. Intravenous saline injections are also recommended as remedial agents (Elschnig).¹

Amblyopia from the Abuse of Drugs.—A certain number of toxic agents (lead, tobacco, alcohol, etc.) produce an axial neuritis or a degeneration and destruction of the retinal ganglion-cells, with great loss of vision, and these have been described under the general term *orbital optic neuritis* (page 608).

Amblyopia, more or less complete, may arise under the toxic influence of nitrate of silver, chlorate of potassium, mercury, bisulphid of carbon, nitrobenzol, salicylic acid, oil of wintergreen, cannabis indica, coffee, stramonium, male fern, iodoform, osmic acid, chloral, antipyrin, and lead. The last agent may produce a neuritis, but also an amblyopia without ophthalmoscopic changes. It is usually transient, occurs in acute cases, and has been compared by Gowers to the temporary amaurosis of uremia.

Some of these toxic agents may cause, in addition to the loss of vision, a central scotoma—for example, bisulphid of carbon, stramonium, and iodoform; complete blindness and atrophy of the optic nerve may be the result of the action of others—for instance, male fern and iodoform.

The loss of vision which occurs under the influence of two substances—quinin and methyl-alcohol—deserves special

¹ In addition to the amblyopias without ophthalmoscopic changes, seen with the diseases already mentioned, others, less commonly observed, could be included. For example, sudden blindness with preserved pupillary reaction and without ophthalmoscopic changes has been noted with whooping-cough, and is probably due to central edema between the corpora quadrigemina and occipital lobes.

mention. Although in most instances *quinin amblyopia*, or *amaurosis*, follows the ingestion of a large quantity of the drug, occasionally the symptoms are caused by moderate doses. The author has seen 12 grains produce decided temporary amblyopia in a susceptible and neurotic woman.

The characteristic clinical features of quinin amaurosis are total blindness subsequent to taking large doses of the drug, extreme pallor of the optic discs, marked diminution of the retinal blood-vessels in number and caliber, and contraction of the field of vision. Other symptoms which have been noted are: diminution of the color- and light-sense, dilated pupils, and immobile iris during the blind stage, and occasionally anesthesia of the cornea. Usually the effect of quinin upon the ear is manifested by deafness and tinnitus.

The restoration of central vision may be perfect or incomplete. The contracted field of vision gradually widens out, but does not regain its normal limits. The disc may remain pallid and quite atrophic looking years after the poisoning; in other instances it resumes its normal tint. In one case (Gruening) a cherry-colored spot was noted in the macula, in another a scotoma in the visual field. Occasionally the blindness is permanent.

The first effect of the toxic influence of quinin is to lessen, through spasm of the vessels, the blood-supply of the retina and optic nerve, and later, as the author has experimentally shown in dogs, permanent optic-nerve atrophy ensues. De Bono believes that quinin intoxicates the protoplasmic elements of the retina, acting as a depressant poison on the rods and cones; but Ward Holden has shown, and his results have been fully confirmed by Drualt and Birch-Hirschfeld, that the effect of the diminished blood-supply is a degeneration of the ganglion-cells and nerve-fibers of the retina, followed by an ascending degeneration of the optic nerve. It is possible that there may be a direct action of the quinin on the nervous elements.

The *treatment*, in addition to the discontinuance of the drug, consists in the administration of nitrate of amyl, which will cause temporary improvement and the exhibition of strychnin and digitalis.

Methyl-alcohol Blindness, or Amaurosis.—The amount of wood-alcohol which may cause blindness represents a varying quantity. Thus, blindness and atrophy of the disc have followed the ingestion of 2 to 5 drams, while recovery after drinking half a pint of this liquor has been observed (Moulton). In short, methyl-alcohol intoxication is an example of idiosyncrasy (F. Buller, C. A. Wood). The number of immune persons, however, cannot be great. Methyl-alcohol itself, Columbian spirits, other varieties of purified wood-alcohol, and the drug in the form of an adulterant for ethyl-alcohol in cheap whiskys and other alcoholic beverages, as well as in Jamaica ginger, certain essences, bay-rum, cologne water, etc., are capable of producing the most violent general toxemia and visual disturbance. Briefly, the symptoms are these: Intense gastro-intestinal disturbance if the dose is not too large, followed, if it is greater, by severe headache, giddiness, and coma; rapid failure of sight, which may improve, but soon relapses; contracted visual fields and usually absolute central scotomas; and, finally, total or nearly total blindness. Ophthalmoscopically, there have been noted blurring of the edges of the disc, positive neuritis (rare), and complete atrophy without signs of preceding inflammation. In many instances there is diminution in the size of the retinal vessels. Occasionally there is decided pain on movement of the eyes or on pressing them backward into the orbit. The *prognosis* of methyl-alcohol poisoning is most unfavorable, not only *quoad visam*, but *quoad vitam*. A number of fatal cases have been reported. Not only may the poison enter in the usual manner through the stomach, but blindness has resulted from inhalation, aided by absorption, as the author has shown, through the cutaneous surface. A very few examples of restoration to nearly normal vision have been reported. The blindness depends, as Holden and Birch-Hirschfeld have shown, upon nutritive changes in the ganglion-cells of the retina. It is possible that there may be a simultaneous action on the ganglion-cells and the tissues of the optic nerve (Gifford). The treatment of this form of amaurosis recom-

mended by F. Buller and C. A. Wood includes in the early stages pilocarpin and potassium iodid, later strychnin hypodermically and by the mouth.

Hysterical Visual Disturbances (*Amblyopia, Amaurosis, Asthenopia*).—Hysterical amaurosis is characterized by complete abeyance of the visual sensation. It occurs both as a unilateral and a bilateral affection, the former being far more frequent than the latter. The subjects of this condition are more frequently females than males. Occasionally the blindness lasts but a very brief period of time, and occurs during a crisis; at other times it lasts for weeks, months, and, it is said, for years. The eye-grounds are normal. Usually the pupils react to the influence of light. Sometimes only a feeble contraction follows the light stimulus; occasionally the pupils are dilated and insensitive to light (Kernéis). Generally it is possible to prove by ordinary prismatic, stereoscopic, and other tests that the supposed blind eye really sees.

In place of amaurosis, incomplete anesthesia of the visual sense, or hysterical amblyopia, may occur. This includes reduction of visual acuity, disturbances of the visual field for white and for colors, dischromatopsia, and achromatopsia. The essential characteristic of the visual field in hysteria is concentric contraction, and the amount of reduction varies from a slight contraction to such extreme restriction that the most peripheral circle is just beyond the fixing-point. Sometimes the field has a *tubular* character—that is, the contracted visual field maintains the same size, no matter at what distance from the examined eye the point of fixation is placed. Similar reductions take place in the field for colors. A somewhat characteristic variation is that the red field is the last to be affected, with the result that its extent may exceed that of blue, and become the most peripheral of the color circles. Occasionally it is the most peripheral circle for the entire field. This is the so-called *inversion of the color-field*. Occasionally there is an excessive extent of the color-circles. A rare hysterical phenomenon is central scotoma; zonular scotoma and the so-called oscillating field have been observed. *Crossed amblyopia*—that is, complete or partial blindness on the same

side as the hemianesthesia, and associated with some deficiency of acuity of vision upon the opposite side—is sometimes a hysteric manifestation. Hemianopsia in an enduring form is never a hysteric manifestation. As a temporary visual field phenomenon it has been observed.

Hysteria produces many other functional disturbances of the eye—monocular diplopia, ptosis, blepharospasm, conjugate deviation of the eyes, and the great symptom-group gathered under the term “retinal asthenopia”—which do not properly belong to this category.

The *prognosis* of these cases in the main is good, although the blindness may last for long periods of time.

The *treatment* consists of measures calculated to improve the condition of the patient—massage, rest, electricity, and tonics.

Pretended Amblyopia (*Malingering*).—For the purpose of escaping irksome duties—for example, in the army—or to excite sympathy patients will occasionally pretend to be blind in one eye. In order to detect the deception many plans have been originated. Three methods will be described:

1. The Diplopia Test.—This is performed in the same manner as the ordinary examinations of the external ocular muscles with prisms. The subject is seated before a lighted candle at 20 feet distance, and a 7° prism placed before the admittedly sound eye. If, now, superimposed double images are acknowledged, there is binocular vision, and the fraud is detected. The examiner may vary the test by placing the prism before the supposed blind eye, either base up or base down.

2. Harlan's Test.—This is an extremely useful and simple test, and is performed as follows: Place an ordinary trial-frame upon the subject's face and put before the admittedly sound eye a high convex glass (+ 16 D), and before the eye which is claimed to be blind a plain glass or a weak concave spheric (− 25 D), which will not interfere with vision. If letters placed at a distance of 6 meters are read, the act of reading must have been done by the eye which was claimed to be sightless, inasmuch as vision at that distance with the other

eye is excluded by the presence of the high convex lens. The test may be further elaborated by covering the pretended blind eye and requesting the patient to read the letters; if he is unable to do so, the fraud is at once exposed.

3. Tests with Colored Glasses and Letters.—These are numerous. The method generally employed, or some modification of it, is known as *Snellen's method*. The patient is required to look at alternate red and green letters. The admittedly sound eye is now covered with a red glass, and if the green letters are read, evidence of fraud is present. Instead of a red glass, a green glass may be used, through which the red letters will be invisible. Ingenious letters, based upon the fact that red upon a white background viewed through a red glass disappears, and viewed through a green glass appears black, have been designed. Tests with stereoscopes may also be made to detect malingerers.

If a malingerer claims to be blind in both eyes, these tests will not avail, and he can be detected by placing a careful watch over him. The fact that the pupil contracts on exposure to light does not prove that there is sight in the eye, because, as Swanzy points out, a lesion in the center of vision, or in the course of the fibers connecting this center with the corpora quadrigemina, producing absolute blindness, would still permit a perfect reaction of the pupil to light. Priestley Smith and E. Jackson suggest the following test for feigned *binocular blindness*: Place a lighted candle in front of the subject; now hold a 6° prism, base out, before one eye; if both eyes see, the one behind the prism will move inward, and on removing the prism, will move outward, the other eye remaining fixed.

Night-blindness (*Functional Night-blindness; often incorrectly termed Hemeralopia, but properly Nyctalopia*).—It has already been pointed out that night-blindness is one of the early symptoms of pigmentary degeneration of the retina. In the present condition, however, there are no retinal lesions.

It is a functional complaint, consisting in a diminished sensibility or imperfect adaptation power of the retina (Treitel), due, apparently, to exposure of the eye to strong light,

together with a debilitated and often scorbutic state of the system. It affects residents in tropical countries, often soldiers and sailors, and has been occasionally observed in large schools, usually in the early spring or summer (Nettleship, Snell). It prevails as an endemic in certain countries, especially in Russia during the Lenten fasts. Adamück disputes the influence of fasts and attributes the disease to miasmatic parasites.

Krienes divides the affection into *acute essential nyctalopia* (hemeralopia) and *chronic nyctalopia*, and he gives the following syllabus of symptoms: Decided dread of light, abnormal width of the pupil in the dark, depreciation of the central quantitative color-sense, particularly the blue sense in daylight, narrowing of the color-fields in daylight, particularly the blue field, abnormal shrinking of the visual field for white and colors in increasing twilight. Other not absolutely constant symptoms are loss of visual acuity by daylight, shrinking of the visual field for white in daylight, retinal tire field, paresis of accommodation, epithelial xerosis, erythropsia, and xanthopsia (see also page 295).

Treatment.—This includes the administration of iron, quinin, strychnin, and cod-liver oil, according to the indications. Dark-colored glasses should be worn. If scurvy is present, the diet and remedies suited to this condition should be prescribed.

Day-blindness (*Often incorrectly termed Nyctalopia, but properly named Hemeralopia*).—This is an affection, or rather a symptom, as the name implies, characterized by the fact that its subjects see better on dull days and in the dark than in a bright light. The visual field is not concentrically contracted.

This symptom occurs with the condition described by Arlt as *retinitis nyctalopia*, and with orbital optic neuritis of the chronic type (tobacco amblyopia, page 608). It also occurs in other affections of the optic nerve and in some diseases of the retina. The same condition may be present with certain congenital anomalies—albinism, coloboma of the iris, and iridemia. It also occurs as an idiopathic affection, and may develop in those who have long been excluded from the light.

It may also be congenital, and may be associated with an amblyopia of like origin.

A tonic *treatment* should be tried and the retina gradually educated to sustain bright light.

Snow-blindness.—As this ordinarily is seen in northern regions, it is an affection of the conjunctiva. There are burning pain, photophobia, blepharospasm, hyperemia of the conjunctiva, and chemosis. In severe cases there may be ulceration of the cornea. The pupils are small, and there is congestion of the retina. The visual acuity may be unaffected, or it may be distinctly lessened, especially if corneal complication or a scotoma coexists. The dazzling of the snow may cause restriction of the field of vision, scotoma, and night-blindness,¹ but when the sun shines, the heat reflected from the surface of the snow produces an erythema of the conjunctiva. If the sunshine is absent, a mechanical cause is found in small flying particles of snow and ice (A. Berlin). Prolonged exposure to powerful electric light may produce analogous symptoms—*electric ophthalmia*. Those much engaged in work with the Röntgen rays often suffer from decided conjunctival hyperemia or positive conjunctivitis.

Erythropsia, or Red Vision.—Colored vision in glaucoma (iridescent vision), in the form of variously tinted halos about the lamp-lights, has been described, and patients with blind eyes occasionally complain of being conscious of colored lights, owing probably to some irritation of the visual centers.

Erythropsia in most instances has been noted after cataract extraction. Visual acuity is not affected, but everything appears of a red or violet color. An uncommon phenomenon is *blue vision* or *kyanopsia*. Bromid of potassium is indicated, and is said to ameliorate these symptoms. *Green-vision* has been noted after cataract extraction and corneal wound, and in connection with diseases of the optic nerve and retina—for example, with tabetic optic-nerve atrophy (H. W. Dodd).

Micropsia and **megalopsia** have been described in connection with syphilitic retinitis. They may appear as functional disorders in hysteric cases.

¹ The opposite condition, day-blindness, has been reported.

CHAPTER XVIII.

AMBLYOPIA OF THE VISUAL FIELD, SCOTOMAS, AND HEMIANOPSIA.

THE importance of perimetric measurements in the study of various forms of ocular disease, especially in glaucoma and in affections of the retina, choroid, and optic nerve, has been noted (for the methods of examination consult Chapter II.). There remain to be considered certain conditions in which a defect in the field of vision constitutes one of the most prominent symptoms.

1. Partial Fugacious Amaurosis (*"Flimmer-scotom"*).

—The symptoms are: A sense of vertigo; a positive darkening of the field of vision of each eye, beginning at the center and widening out in a vibratory movement until it overspreads the field, with corresponding sinking of the central acuity of sight; and cessation of the amaurosis with the onset of headache and vomiting. It may then be a prodrome of hemi-crania, but is also seen without it, and may occur in syphilitic subjects. The condition probably depends upon circulatory disturbances in the occipital lobes.

The *treatment* is directed toward the headache, the partial amaurosis being exceedingly temporary in character, and includes the measures suited to migraine. Syphilis calls for the usual remedies.

2. Amblyopia of the Visual Field (*Anæsthesia Retinæ*).

—This functional disturbance as part of a general neurosis has been described on page 534. Because of the peculiar changes in the visual field many authors prefer the name "amblyopia of the visual field" to that of "anesthesia of the retina."

Fatigue restrictions of the visual field, in the form already described, are seen after injuries (*traumatic neurosis*), and sometimes with *traumatic anesthesia of the retina*. The element of hysteria cannot always be eliminated, and the phenomena described in connection with hysteric ocular manifestations may predominate.

3. Scotomas.—Any lesion which blots out the function of a portion of the retina produces a corresponding blind area in the field of vision, or a scotoma—for example, a hemorrhage, a patch of retinochoroiditis in the macular region, or spots of disseminated choroiditis in the periphery of the eye-ground. Papillitis causes an enlargement of the natural blind spot (consult Fig. 181), and retrobulbar neuritis a central scotoma. The different forms which scotomas assume are described on page 105. The scotomas associated with chronic glaucoma have been described on page 468. Unilateral scotomas may occur in hysteria, with menstrual disorders, in partial embolism of the central artery of the retina, and with

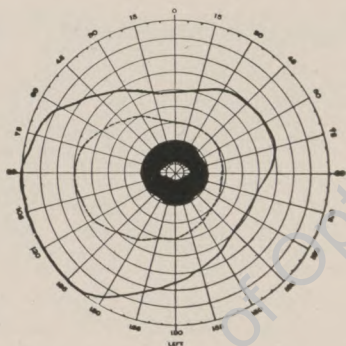

FIG. 186.—Ring-shaped scotoma from a case of interstitial neuritis.

disease of the macular cortical center. *Ring-shaped* scotomas have attracted much attention. Ordinarily they are to be explained by the presence of chorioretinitis. According to Burnett, circumscribed neuritis of the intermediate bundles of the optic nerve may explain some cases. They are seen in cases of chorioretinitis, pigmentary degeneration of the retina, and sometimes in interstitial neuritis and glaucomatous atrophy of the optic nerve. Under the last-named condition the author has suggested they may be due to degeneration of annular areas of ganglion-cells. They have also been observed in hysteric subjects.

In addition to these diseases certain affections of the optic nerve are accompanied by a scotoma.

Following the classification of Jensen, these may be described as:¹

(a) **Central Amblyopia with Scotoma** (*Toxic Amblyopia*).—This affection has been described on page 608.

(b) **Stationary Optic Atrophy, with Scotoma**.—This is characterized by a scotoma, similar to the one which occurs with toxic amblyopia, but much more decided. There are marked diminution of central vision, a depreciation of the color-sense, and ophthalmoscopically the appearances of optic-nerve atrophy. The process is stationary, and vision does not improve under treatment. Jensen finds this affection exclusively in men before their thirty-fourth year. It has a hereditary tendency, and is said to be caused by exhaustion and lack of sleep. Sometimes no cause can be demonstrated. Preceding the atrophy there may be slight neuritis.

In the cases of *hereditary atrophy* of the optic nerve recorded by W. F. Norris, the ophthalmoscopic changes commenced with a stage of cloudy swelling of the disc and passed on to a gradual death of the nerve. The disease began with a central scotoma, first for color, but gradually this became complete. Both the males and females of the family were affected (see also page 603).

(c) **Progressive Optic Atrophy with Scotoma**.—This includes the class of cases in which the optic-nerve atrophy of spinal disease (tabes dorsalis and disseminated sclerosis) is associated with a scotoma. The scotoma is central and shaped like the one in tobacco amblyopia, but as the disease progresses the peripheral field contracts, and finally it becomes difficult to detect the central defect. It is not common to find a central scotoma in tabetic atrophy of the optic nerve; it is more frequent in insular sclerosis.

(d) **Optic Neuritis with Scotoma**.—An unusual symptom of intra-ocular neuritis caused by meningitis is a central scotoma, either relative or absolute. The student should not

¹ A translation by Dr. G. A. Berry of a lengthy abstract of Jensen's article on "Diseases of the Eye Accompanied by a Central Scotoma" appears in the *Ophthalmic Review*, January, 1891.

confuse this with an enlargement of the natural blind spot due to the inflammatory swelling of the nerve-head.

As has already been pointed out, the cause of central scotoma in orbital optic neuritis (toxic amblyopia) is degeneration of the papillomacular bundle in the optic nerve or a destruction of the macular ganglion-cells. Whether a partial affection of the optic nerve will explain all cases of central scotoma remains to be seen, and Jensen suggests that a common central cause may be active.

Obscuration of One-half of the Visual Field, or Hemianopsia.¹—In diseases of the eye—*e. g.*, glaucoma—one-half of the visual field may be wanting, and also in cases of optic-nerve atrophy and neuritis, even when unconnected with disease of the visual pathway. These cases, however, are not included in the present account.

Hemianopsia is that defect of vision characterized by an obscuration, usually in each eye, of one-half of the field, which occurs under the influence of a lesion situated at the optic chiasm, in the optic tract, in the visual radiations, or at their ultimate destination in the brain (occipital lobe).

Visual Tract.—The visual tract, or visual conduction paths, may briefly be described as follows:

The retina is a highly evolved structure, which, from the histologic standpoint, may be divided into three layers: (1) The *layer of the neuro-epithelium*, composed of two strata, namely, the *layer of rods and cones* and the *external nuclear layer*, the former constituting the specialized outer portions and the latter the nucleated bodies of the *visual cells*; (2) the *layer of the bipolar cells*, which by some authorities are looked upon as the peripheral visual neurons; (3) the layer of the ganglion-cells.

The long processes, or axons, of the ganglion-cells pass into the *nerve-fiber layer of the retina*, reaching the *papilla* or *nerve-head*, and proceed to the *optic nerve*. Having reached the *optic chiasm*, a portion of the fibers of one optic nerve cross over and enter the *optic tract* of the opposite side, forming the *crossed fasciculus*, while a certain number of other fibers do not cross, but enter the optic tract of the same side, forming the *non-crossed fasciculus*. The non-

¹ The terms *hemiopia* and *hemianopsia* are often used synonymously. Really, *hemiopia* signifies loss in the perceptive power of one-half of the retina, while *hemianopsia* means obscuration of one-half of the visual field (Seguin). Other names which are used are *hemianopia* and *hemialepsia*.

crossed fasciculus arises chiefly from the temporal side of the retina, while the crossed fasciculus arises from the ganglion-cells of the nasal side of the retina. The bundle from the macula lutea, called the *macular fasciculus*, or *papillomacular bundle*, in general terms, is situated in the central part of the optic nerve and maintains its central position in the optic chiasm and in the optic tract, and is composed of crossing and direct fibers. The optic tract on each side behind the chiasm passes around the cerebral peduncle of the same side and arrives at the junction of the interbrain and midbrain, and divides into a lateral and a medial root. The fibers of the lateral root terminate in the *lateral geniculate body*, in the *pulvinar* of the *thalamus*, and in the *superior colliculus* of the *corpora quadrigemina*. These structures have been designated the *primary visual ganglia* or *primary optic centers*.¹ The *corpora quadrigemina* are not regarded as concerned in the act of vision, but in the activity of the pupil. The medial root of the optic tract has no connection either with the retina or with the optic centers of the interbrain and midbrain.

From the regions just described fibers proceed backward through the posterior part of the *internal capsule* to the cortex under the name of the *optic or visual radiations*, or *fibers of Gratiolet* or of *Wernicke*. Passing through the internal capsule, they cross the sensitive fibers coming down from the hemisphere, and then, spreading out like a fan, rise upward, wind outside of the tip of the lateral ventricle, to reach their destination at the lower part of the median surface of the *occipital lobe*—that is, the cortical termination of the visual tracts. The exact area occupied by the cortical center of vision has not been determined. In general terms it is situated about the *cuneus* and *calcarine fissure*, and does not comprise the whole of the occipital lobe.

By comparing the description of the varieties of hemianopsia which follow with the diagram on the opposite page, the student will understand the mechanism of their development.

The following from Seguin explains the lettering of the illustration :

L. T. F., left temporal half-field ; *R. N. F.*, right nasal half-field ; *O. S.*, left eye ; *O. D.*, right eye ; *N.*, nasal, and *T.*, temporal halves of the retinas ; *N. O. S.*, left optic nerve ; *N. O. D.*, right

¹ According to W. G. Spiller, the chief "primary" optic center is the external geniculate body. The pulvinar of the optic thalamus is also an important "primary" optic center. The anterior colliculus of the quadrigeminal body in man has an unimportant relation to vision. The hypothalamic body, the habenula, the internal geniculate body, probably are not part of the visual system (consult Spiller, "A Case of Complete Absence of the Visual System in an Adult," *Univ. of Penna. Medical Bulletin*, February, 1902).

optic nerve; *F. C. S.*, left crossed fasciculus; *F. L. D.*, right lateral or non-crossed fasciculus; *C.*, Chiasm or decussation of the fasciculi; *T. O. D.*, right optic tract; *T. O. S.*, left optic tract; *C. G. L.*, corpus geniculatum laterale (medial corpus geniculatum and its arms are omitted); *L. O.*, optic lobes (corpora quadrigemina); *P. O. C.*, primary optic centers (including corpora quadrigemina, corpora geniculata, and pulvinar of the optic thalamus); *F. O.*, optic fasciculus, radiating visual fibers of Gratiolet in the internal capsule; *C. P.*, posterior horn of the lateral ventricle; *G. A.*, region of the gyrus angularis; *L. O. S.*, left occipital lobe; *L. O. D.*, right occipital lobe; *Ch.*, cuneus and subjacent gyri constituting the cortical

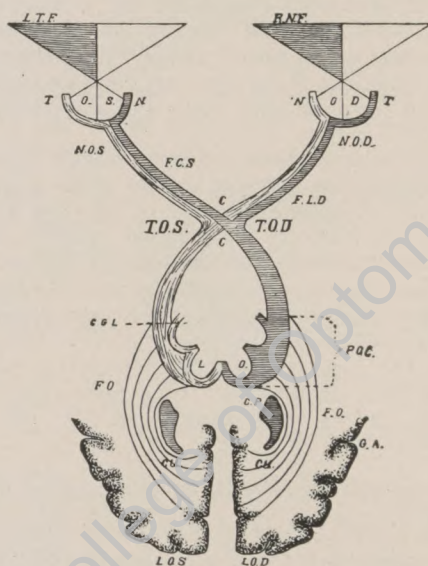

FIG. 187.—Diagram illustrating the visual path and its relation to the visual field, left lateral hemianopsia being shown (Seguin).

visual center in man. The shaded lines represent the parts connected with the right halves of the retinas.

Varieties of Hemianopsia.—Hemianopsia is divided into *horizontal*, in which the dividing-line between the darkened and preserved field is horizontal; and *vertical*, in which the dividing-line is vertical.

1. *Horizontal hemianopsia* (altitudinal) may be inferior or superior, both lower or both upper half-fields being wanting. In addition to diseases of the eye, it is possible that such a

condition could arise under the influence of a lesion so situated as to press upon the upper or lower part of the chiasm, or downward upon one optic tract, or upon the lower or upper part of both optic nerves. A double lesion in front of the chiasm may produce loss of the upper half of the field in one eye and of the lower half of the field in the other eye.

2. *Vertical Hemianopsia*.—This is subdivided into several varieties:

(a) *Bitemporal hemianopsia* (peripheral), in which both temporal fields are wanting, is characteristic of lesion of the chiasm. The defect is not necessarily complete from the beginning. Color-sense at first may be alone affected, followed later by loss of form- and light-sense. In place of

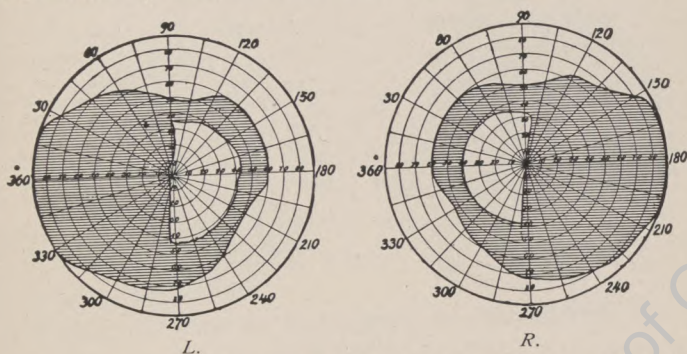

FIG. 188.—Bitemporal hemianopsia. The shaded areas represent the portions of the fields which are dark, and it is evident that there are entire loss of both temporal fields and some contraction of the preserved fields (from a case of acromegaly).

complete bitemporal hemianopsia, there may be paracentral or bitemporal hemiopic scotomas, which gradually broaden into bitemporal hemianopsia.

(b) *Binasal hemianopsia*, in which both nasal fields are wanting, is rare. Unilateral nasal hemianopsia also occurs.

(c) *Homonymous hemianopsia* (central), in which the corresponding half of the field in each eye is wanting: thus, both right or both left fields are darkened, in the former case indicating loss of function of the left half of each retina and designated *right homonymous lateral hemianopsia*, and in the latter case indicating loss of function of the right half of each

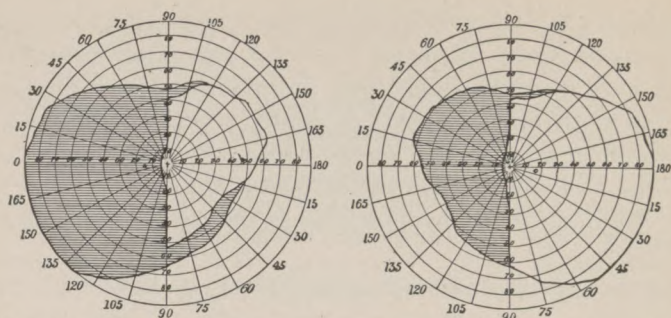

FIG. 189.—Left homonymous hemianopia, from a case of gunshot wound, with suspected lesion of the right cuneus. The shading shows where vision was lost (from a case under the care of Dr. S. Weir Mitchell in the Infirmary for Nervous Diseases).

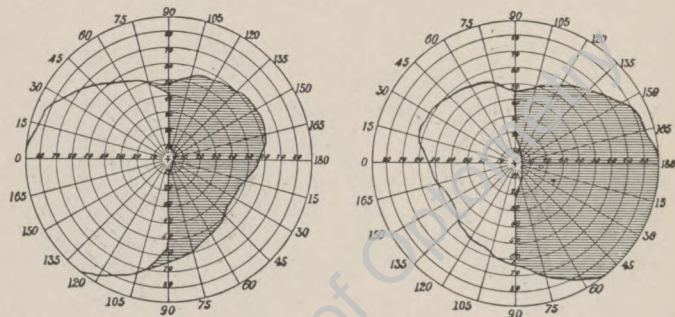

FIG. 190.—Right homonymous hemianopia (from a case under the care of Dr. Wharton Sinkler).

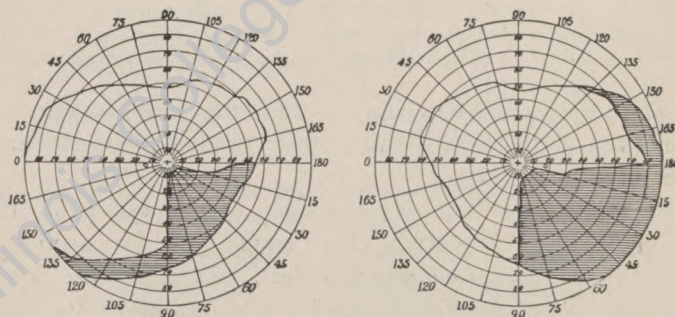

FIG. 191.—Quadrant homonymous anopia or tetranopia, shading as before. A quadrant of each field is wanting. The lesion is probably in the cuneus.

retina, and designated *left homonymous lateral hemianopia* (Fig. 189).

This is the commonest form of hemianopsia.

Hemianopsia may be *complete*—i. e., the entire half of each field is wanting, or *incomplete*—i. e., a portion of each half-field is wanting, the defect usually being in the form of a quadrant (Fig. 191). The preserved half-fields may be of their normal size, or they may exhibit concentric contraction.

Finally, the hemianopsia may be *absolute*—i. e., all the three functions of sight (perception of light, of form, and of color) are wanting, or it may be *relative*—i. e., perception of color only is lacking, light-sense and form-sense being preserved; or perception of color and form is wanting in the deficient area of the field, but the light-sense is preserved. Those cases in which the half-defect is present for colors alone are described under the name *homonymous hemiachromatopsia*. They probably represent a cortical lesion of less intensity than one which produces absolute hemianopsia. In a remarkable case of this kind which the author has seen with Dr. J. William White, at the onset the hemianopsia was absolute; later light-sense and form-sense returned. The obliteration of the color-sense remains, although in all other respects the patient has recovered. Non-cortical lesions may also produce hemiachromatopsia.

Peculiarities of the Dividing-line.—The dividing-line may exactly cut the fixing-point, or, as is usual, it may pass around this point and leave it within the region of preserved vision. The want of uniformity between the seeing and the blind areas may be manifested by the failure of the dividing-line to coincide with the vertical meridian for some distance, by its assuming an oblique or irregular direction, or by forming an open angle. A number of theories have been advanced to account for these peculiarities. They have been explained by Schmidt-Rimpler by assuming that there are anastomoses of the fibers from each optic tract in the retinas as well as in the optic nerves and chiasm.

A number of cases of *double homonymous hemianopsia* are recorded, in which there was preserved a small central field of each eye. This indicates that there is a region in the cortical visual centers which supplies the macula lutea, and that this

has not been destroyed. The author has studied one case with Dr. T. D. Dunn.

Significance of Hemianopsia.—Typical bitemporal hemianopsia of permanent character is caused by a lesion—tumor, aneurysm, exostosis, arterial disease, etc.—which destroys the conductivity of both crossed fasciculi, leaving the non-crossed fasciculi unaffected (page 635).

A true chiasmal variety of binasal hemianopsia probably does not occur, although the affection has been attributed to disease of the lateral angles of the chiasm. Most of the cases seem best explained by a bilateral inflammation of the trunks of the optic nerves in front of the chiasm. Unilateral hemianopsia, if not caused by disease within the eye, could originate from injury or lesion in one optic nerve. A nasal hemianopsia on one side could be produced by a lesion affecting the lateral portion of the chiasm involving the non-crossing fibers of one eye.

Homonymous lateral hemianopsia is caused by a lesion situated in the occipital lobe, the optic radiations, the internal capsule, the primary optic centers, or the optic tract (Fig. 187).

(a) The lesion in hemianopsia is on the opposite side of the dark fields.

(b) If the preserved fields are accompanied by concentric contraction, the smaller half-field will be in the eye opposite to the lesion; contraction of the preserved half-field is most common with lesions of the cortex, but also may occur in lesions of the tractus.

(c) If the hemianopsia is relative, the lesion is probably in the cortex; but cortical lesions are not excluded by absolute hemianopsia.

(d) A lesion confined to the cuneus, or to it and the gray matter immediately surrounding it, on the mesial surface of the occipital lobe, produces homonymous lateral hemianopsia without motor or sensory symptoms, at least without these as a direct consequence of the lesion, although they may appear as *indirect*, or, as they are sometimes called, *distant symptoms*.

(e) A lesion producing typical hemiplegia, aphasia, if the right side is paralyzed, little or no anesthesia and lateral hemianopsia, is probably due to disease in the area supplied by the middle cerebral artery.

(f) A lesion causing hemiplegia, hemianesthesia, and lateral hemianopsia is probably situated in the posterior portion of the internal capsule.

(g) A lesion causing hemianesthesia, ataxic movements of one half of the body, no distinct hemiplegia, and lateral hemianopsia could be situated in the posterior lateral part of the optic thalamus.

(h) A lesion causing the symptoms of disease of the base of the brain, associated at the same time with changes in the pupil, changes in the nerve-head, and lateral hemianopsia, could be situated in one optic tract or in the primary optic centers on one side.¹

(i) Incomplete hemianopsia, assuming usually a quadrant-shaped defect, may be present on account of a lesion confined to the lower half of the cuneus. It may also occur with less definite limitations in lesions of the subcortical substance of the occipital lobe and then may be associated with other symptoms, as hemiplegia and hemianesthesia. Finally, it may occur from a lesion of the tract, but then will be accompanied by other symptoms indicating basal disease or from a lesion of the external geniculate body.

(j) A hemianopsia in which there is preservation of the light-sense, but loss of either the color-sense or the form-sense indicates that the lesion is in the cortex of the visual center.

The Pupil in Hemianopsia.—One of the most important localizing symptoms is obtained by carefully observing the reaction of the pupil in cases of hemianopsia.

The examination should be made as follows: The patient being seated in a dark room with the source of light somewhat behind him, the eye under examination is illuminated by weak light reflected from a plane mirror—as, for instance, the one used in the shadow-test. With the other hand the observer reflects a more intense beam of light by means of the concave mirror of the ophthalmoscope in various directions into the pupillary space, care being taken that the light falls obliquely and is not diffused over the entire retina.

If, in hemianopsia, the light thus thrown upon either the blind or the seeing side of the retina causes contraction of the pupil, the lesion is back of the primary optic centers.

If there is no contraction of the pupil when the ray of light falls upon the blind side of the retina, but there is contraction when it falls upon the seeing side, the lesion is in front of the primary optic centers.

In the former instance the lesion is so situated that there is no disturbance of the sensorimotor arc of the pupils; in the

¹ The preceding paragraphs have for the most part been condensed from the rules given by Dr. Seguin for the diagnosis of the seat of lesion in cases of hemianopsia.

latter the lesion interferes with this arc, and the pupillary change receives the name *hemiopic* or *hemianopic pupillary inaction*. It is often called *Wernicke's symptom*.¹

¹ Henschen (*Klin. med. anat. Beiträge zur Pathologie des Gehirns*, Th. iii.) concludes that the hemiopic pupillary inaction (abbreviated H. R.) is present in tract lesions, even when minute or merely caused by pressure; lesions of the posterior segment of the thalamus and pulvinar—perhaps from pressure on the tract, or by destroying the brachium anterius; lesions of the chiasm (occasionally absent from unknown reasons); and in lesions of the nerve, with unilateral hemianopsia. It is a difficult symptom to demonstrate (Henschen uses a special lamp). The iris reaction may not be entirely absent when the ray falls on the blind side of the retina, but it is much less marked than the one which follows light stimulus of the opposite side.

CHAPTER XIX.

MOVEMENTS OF THE EYEBALLS AND THEIR ANOMALIES.

Anatomy and Physiologic Action of the Ocular Muscles.—The movements of the eye are controlled by the action of six muscles, four straight and two oblique, in general terms situated in the orbital region.

1. The *external rectus* arises by two heads, respectively from the outer margin of the optic foramen and the common tendon of the inferior and internal recti, and in part from a process of bone on the lower margin of the sphenoid fissure. Its tendon is inserted into the sclera 7 mm. from the margin of the cornea. It is supplied by the *sixth* or *abducens nerve*. Its preeminent¹ muscular action is *abduction*—that is, it rotates the eye directly outward.

2. The *internal rectus* arises from the optic foramen by a tendon common to it and the inferior rectus, and passes forward to be inserted by a tendinous expansion into the sclerotic coat 5 mm. from the margin of the cornea. It is supplied by one of the three branches of the inferior division of the *third* or *oculomotor nerve*. Its preeminent muscular action is *adduction*—that is, it rotates the eye directly inward.

3. The *superior rectus* arises from the upper margin of the optic foramen and from the fibrous sheath of the optic nerve, and is inserted by a tendinous expansion into the sclerotic coat 8 mm. from the margin of the cornea. It is supplied by the superior division of the *third* or *oculomotor nerve*. Its preeminent muscular action is *elevation* or *superduction*—that is, it rotates the eye upward. It also adducts it and rotates the upper end of the vertical meridian of the cornea inward (*inward torsion* or *intorsion*).

4. The *inferior rectus* arises from the optic foramen by a

¹ This term is borrowed from Maddox.

tendon common to it and the internal rectus and passes forward to be inserted by a tendinous expansion into the sclerotic coat, 6 mm. from the margin of the cornea. It is supplied by one of the three branches of the inferior division of the *third* or *oculomotor nerve*. Its preeminent muscular action is *depression*, or *subduction*—that is, it rotates the eye downward. It also adducts it and rotates the vertical meridian of the cornea outward (*outward torsion*, *extorsion*).

5. The *superior oblique* (trochlear) is situated at the upper and inner side of the orbit, and arises above the inner margin of the optic foramen. It proceeds to the inner angle of the orbit, at which point its rounded tendon passes through a fibrocartilaginous pulley occupying a fossa just within the supra-orbital margin of the frontal bone, and is then reflected backward, outward, and downward, to be inserted about 18 mm. from the edge of the cornea between the superior and external recti. It is supplied by the *fourth* or *trochlear nerve*. Its preeminent muscular action is *intorsion*—that is, it rotates the vertical meridian inward. It also depresses the eye and abducts it.

6. The *inferior oblique* is situated at the bottom of the orbit and arises from a depression in the orbital plate of the superior maxillary bone. Passing beneath the inferior rectus, it is directed outward, backward, and upward, and reaches its insertion into the sclera by means of a thin tendon about 19 mm. from the corneal margin, within the position of the external rectus. It is supplied by the largest branch of the superior division of the *third* or *oculomotor nerve*. Its preeminent muscular action is *extorsion*—that is, it rotates the vertical meridian outward. It also elevates the eye and abducts it.

The starting-point from which the actions of the muscles are reckoned is the *primary position* of the globe, defined by Mauthner as that position of the eyes from which the visual lines can be moved without the eyes being revolved around their axes. The eyes occupy about this position when they are directed straight forward, the head being held erect, and a distant object, situated in the median line of the visual plane, is observed with practically parallel visual lines. Posi-

Rotation of the Eyeball around the Visual Line 643

tions of the eyes other than this are called *secondary positions*.

Rotation of the Eyeball around the Visual Line.—

The movements of the eyeball directly upward (combined action of superior rectus and inferior oblique), or downward (inferior rectus and superior oblique), or inward (internal rectus alone), or outward (external rectus alone), are around axes which are perpendicular to the visual line; consequently, if a vertical plane is passed through the visual line, its direction will not be deviated from the perpendicular in movements of the eyeball directly upward, downward, inward, or outward.

In *oblique* movements of the eyeball, upward and inward (superior and internal rectus, with inferior oblique); downward and inward (inferior and internal rectus, with superior oblique); upward and outward (superior and external rectus with inferior oblique); or downward and outward (inferior and external rectus with superior oblique), the eyeball is rotated around an axis which is situated obliquely to the visual line; the vertical plane of the eye is deviated in consequence to the right or left of the perpendicular.

The *vertical plane* is denoted by the term *vertical meridian*, and may be described as a line passing through the center of either pupil perpendicular to the line joining the centers of the two pupils in the primary position of the eyeballs; this line joins two opposite points of the corneal margin.

In any extreme movement in a diagonal direction this line will be observed to rotate like the spokes of a wheel (*wheel-movement* or *torsion*). The eyeball appears to rotate around the visual line; this is effected by the superior and inferior recti and the superior and inferior oblique muscles. The upper extremity of the vertical meridian of the cornea is deviated outward (toward the temple) by the inferior recti and inferior oblique muscles; and inward (toward the nose) by the superior recti and superior oblique muscles. The deviation of the vertical meridian is greatest when the axis of rotation coincides with the visual line.

The superior and inferior recti exercise the greatest degree

644 Movements of the Eyeballs and their Anomalies

of torsion when the eyeball is drawn toward the nose, and either upward or downward.

The oblique muscles, on the contrary, exercise their maximum amount of torsion when the eyeball is drawn toward the temple, and either upward or downward. The inferior oblique, while it aids the superior rectus in upward movements, antagonizes it in the rotation of the vertical meridian and the movement of the eyeball inward.

The visual line coincides most nearly with the axis of rotation of the superior and inferior recti, when the eyeball is drawn toward the nose; and most nearly with that of the superior and inferior oblique muscles, when the eyeball is

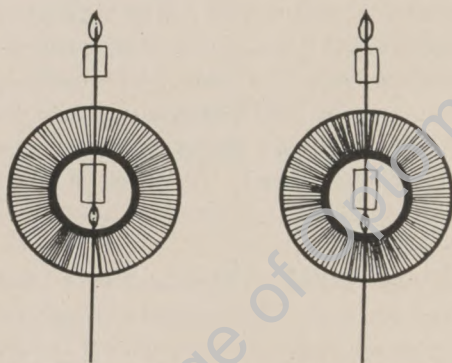

FIG. 192.—Normal position of eyes (Wallace).

turned toward the temple. The superior oblique aids the inferior rectus in drawing the eye downward, but antagonizes it in the rotation of the vertical meridian and in the movement of the eyeball inward.

When the muscles are evenly balanced, the eyes in the extreme diagonal movements undergo a symmetric deviation of the vertical meridians. The effect of this on the projection of the retinal images is not disturbing, the obliquity being corrected by the judgment or by a countermovement of the head (Fig. 192).

In cases of paralysis of one or more of the eye muscles, this harmony no longer exists, and the resulting diplopia

Rotation of the Eyeball around the Visual Line 645

from unequal movements of the eyes is associated with obliquity of the double images toward each other.

This obliquity can be simplified for study by dividing it into two kinds: either the vertical meridians incline toward each other by their upper extremities; or else they diverge from each other.

The meridians *diverge* from each other when the upper extremity of one vertical meridian is directed toward the temple, while the vertical meridian of the other eye remains perpendicular. An object extending in a vertical direction—for example, a candle—would form an inverted image on the retina of the eye whose vertical meridian is tilted toward the temple by its upper extremity, in which the flame of the candle would occupy the lowest portion of the image lying somewhat on the temporal half of the retina, while the lower portion of the candle would occupy the highest portion of the image, somewhere on the nasal half of the retina (Fig. 193). In accordance with the law of projection, images on the nasal half of the retina are referred to the temporal portion of the field, and images on the temporal half of the retina are referred to the nasal portion of the field. With the vertical meridian tilted toward the temple the candle forms an image on the retina which is projected outward, so that it seems to converge by its upper extremity toward that of the other eye when the diplopia is homonymous; when crossed diplopia exists, it seems to diverge.

The meridians *converge* toward each other when the upper extremity of one vertical meridian is tilted toward the nose, while the vertical meridian of the other eye remains perpendicular.

When the vertical meridian is tilted toward the nose by its upper extremity, the image of the candle occupies, with its lower portion, a point in the nasal half of the retina, and with its upper portion a point in the temporal half of the retina. It is projected outward in such a manner that it seems to lean away from the image of the other eye when the diplopia is homonymous; when crossed diplopia exists, it seems to lean toward the image of the other eye (Figs. 193 and 194). The eye in

646 Movements of the Eyeballs and their Anomalies

which the vertical meridian tilts, or the eye in which the vertical meridian does not tilt, may be the defective one. The

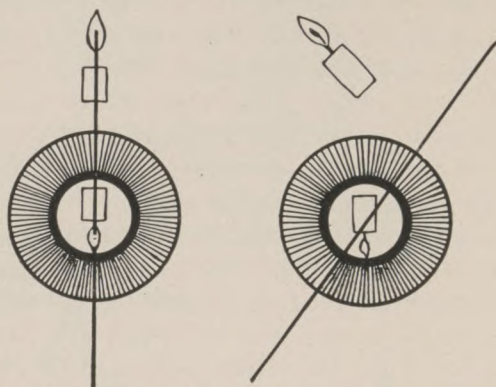

FIG. 193.—Vertical meridian of left eye diverging by its upper extremity (Wallace).

image of the paralytic eye is always the one which appears to be oblique (see pp. 576–582).

Associated Movements.—Except under pathologic circumstances, there is coordination in the movements of the eyes, and the movement of one eyeball is associated with that

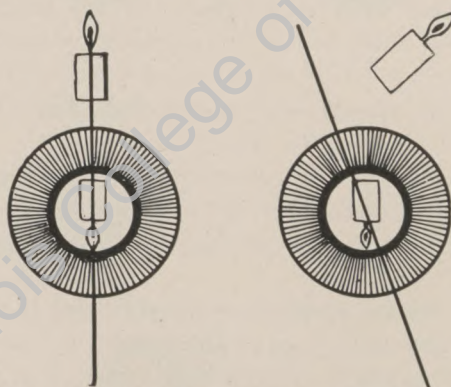

FIG. 194.—Vertical meridian of left eye converging by its upper extremity (Wallace).

of its fellow. In other words, both eyes are used for seeing (*binocular vision*), and are so adjusted that the image of the object regarded falls simultaneously on both maculas (*binocular*

fixation). If a distant object is to be looked at and the right eye is turned to the right, the left eye is also turned to the right and to the same extent as its fellow, because of the associated action of the external rectus of the right eye and the internal rectus of the left eye under the same innervation-impulse. If one eye is elevated, the other is also elevated; if one is depressed, the other is also depressed. These are associated movements in the same direction.

If a near object is to be looked at, the visual axes converge for the point at which it is situated, because of the associated action of the internal recti of the two eyes (*convergence* or *accommodative* movement); if the eyes are removed from this point and directed to a distant object, the visual axes tend to parallelism, because of the action of both external recti.

If the associated movements of the eyes were not thus regulated by equal impulses from the coordinating center, single vision would not be possible, because the images of any object would not fall upon *corresponding points* of the two retinas. Inasmuch as every normal individual has two normally constructed eyes, he must receive from every object two sets of sensations, which are blended into one when the movements of the eyes are so arranged that the images fall upon corresponding retinal areas.

A point situated anywhere upon the right side of one retina has its corresponding point upon the right side of the other retina, and points on the left side of one correspond with points on the left side of the other. The upper half of the retina of the right eye corresponds to the upper half of the retina of the left eye, and the lower half of the right to the lower half of the left; the nasal side of the right eye corresponds with the malar side of the left, and the malar of the right with the nasal of the left. If, for any reason, the movements of the eyes become disarranged so that the images do not fall upon corresponding or identical retinal areas, the images become double.

The desire for *binocular single vision*, or single vision with the two eyes, which depends upon the blending of the two sets of sensations, or, as it is also called, *fusion*, is believed to

be the origin of the impulse which directs the movements of the eyeballs, especially in association in the same direction.

In addition to this desire for blending the two sets of sensations into one, seen in the associated movements of the eyes in the same direction, there is also another regulating factor—*i. e.*, the connection between convergence and accommodation (see page 50).

Overcoming Prisms.—The power which the eyes have of producing fusion of the retinal images is represented by the value, in degrees, of the prism which they can overcome. As has been explained on page 80, this value for the external recti is equal to about 8° ; for the internal recti, from 30° to 60° ; and for the vertical muscles, about 3° to 4° . When a prism is placed before one eye with its base inward and diplopia is produced, an outward rotation of the eye occurs, and when the prism is placed with its base outward, an inward rotation of the eye takes place, and the influence of the prism is overcome, so that single vision again is possible within the limitations just stated.

Field of Fixation.—This includes all points which the eye under observation can successively fix, the head being perfectly stationary. The field of fixation of an amblyopic eye may be determined by watching the image of a candle-flame on the center of the cornea as the eye follows the test-light moved along the perimeter arc until the limit of movement is reached. Ordinarily the patient should be seated in the position for testing the visual field before the perimeter, with the semicircle horizontal, and the eye (the head being rigid) made to follow a word composed of small test-letters, and the point where vision ceases to be distinct marked on successive meridians. In place of letters, two fine dots set close together on a card may be employed, and the point noted where the dots cease to appear as two.

Landolt's measurements of the field of fixation under normal conditions are as follows: Outward, 45–50; inward, 45; upward, 35–40; downward, 60. Duane's average measurements are: Outward, 51; inward, 53; upward, 43; downward, 63.

G. T. Stevens determines the rotations of the eyes with a special instrument called a *tropometer*. According to him, the most favorable rotations are: Outward, 50; inward, 55; upward, 33; downward, 50.

Strabismus, Squint, or Heterotropia.—Under the gen-

FIG. 195.—Convergent strabismus. Position and projection of the images. An object situated at the intersection of the visual lines would produce single vision (James Wallace).

eral term *strabismus* or *squint* are included those conditions which occur when the visual axis of one eye is deviated from the point of fixation. The eye the visual axis of which is directed to the object fixed is termed the *fixing eye*; the other eye is termed the *squinting* or *deviating* eye. The deviation may be inward (*strabismus convergens*), outward (*strabis-*

mus divergens), upward (*strabismus sursum vergens*), or downward (*strabismus deorsum vergens*).

1. Convergent Strabismus, or Esotropia.—In this form of squint the visual line of one eye is directed to the object fixed. The visual line of the other eye is deviated inward, and intersects that of the sound eye at some point nearer than the object fixed. The image of an object situated on the visual line of this eye would be formed on the fovea, and projected to the same point in the field of fixation.

Figure 195 represents a convergent squint of the left eye, and serves to explain the results of an inward deviation of one eye from any cause.

The center of rotation is seen at r . The arrow is the object fixed; its image is formed on the fovea of the right eye F_1 , and its position in the field is denoted by f_1 . The candle forms its image on the retina of the right eye to the left of the fovea at H ; its image is properly projected to the right, and its position in the field is denoted by h . The visual axis of the left eye is directed to the candle; its image is formed on the fovea at F_2 , and its position in the field is denoted by f_2 , identical with that of f_1 , because formed on an identical point of the retina. The arrow forms an image on the retina of the left eye at G , to the right of the fovea; it is consequently projected to the left of that of F_2 , and its position in the field is denoted by g .

The right eye projects the images correctly; the left eye makes a false projection of the images to the left side—*i. e.*, to the side of the squinting eye. The diplopia is *simple* or *homonymous*.

2. Divergent Strabismus, or Exotropia.—In this form of squint the visual line of one eye fixes the object, while the visual line of the other eye lacks the necessary movement inward to intersect that of its fellow at the point of fixation.

As long as the visual axis of the affected eye intersects that of the sound eye in its anterior extremity, the affection may be denominated *insufficiency of convergence*. When the visual axes no longer intersect anteriorly, but diverge from each other so that their posterior extremities intersect, the affection may be denominated *divergent squint*.

Fig. 196 represents a divergent squint of the left eye, and explains the effects of an outward deviation of one eye from

any cause, upon the position of the images of an object which is fixed.

The center of rotation is at r . The arrow is the object fixed; its image is formed on the fovea of the right eye at F_1 , and its position in the field is denoted by f_1 . The candle forms its image on the retina of the right eye to the right of the fovea at H ; its image is prop-

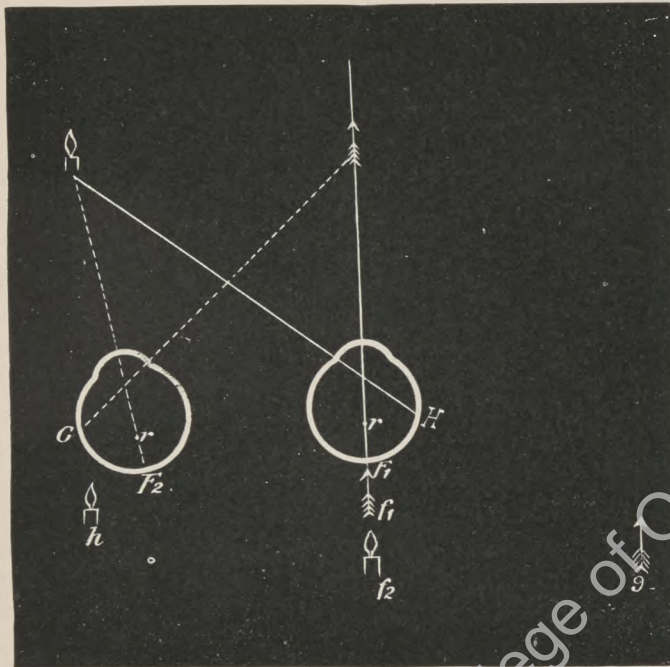

FIG. 196.—Divergent strabismus. Position and projection of the images. An object at the intersection of the lines H and G would produce single vision (James Wallace).

erly projected to the left and its position in the field is denoted by h . The visual axis of the left eye is directed to the candle; its image is formed on the fovea at F_2 , and its position in the field denoted by f_2 , identical with that of f_1 because formed on identical points of the retina. The arrow forms an image on the retina of the left eye at G , to the left of the fovea; it is consequently projected to the right of that of F_2 , and its position in the field is denoted by g .

The right eye projects the images properly; the left eye makes a false projection toward the right side—*i. e.*, the side

opposite to the squinting eye. The diplopia is *crossed* or *heteronymous*.

3. Upward and Downward Squint, or Hypertropia.—If vertical deviation (upward or downward) causes diplopia, it is crossed, the upper image corresponding with the lower eye. Simple vertical deviation without lateral is rare. Generally

FIG. 197.—Convergent strabismus with decided upward deviation (from a patient in the Philadelphia Hospital).

in lateral strabismus the squinting eye deviates upward, but may also turn downward (Schweigger). According to Hansell, functional internal squint (*esotropia*) is always associated with upward deviation (*hypertropia*).

Paralysis of the External Ocular Muscles (*Paralytic Strabismus*).—This may be *complete* (the muscle is entirely paralyzed) or *incomplete* (the muscle is partially paralyzed).

A. General Symptoms.—Certain symptoms are common to paralysis of the external eye muscles.

1. *Loss of Binocular Single Vision, or Diplopia.*—The cause of this, evident from the previous explanations, depends upon the deviation of the affected eye so that the images from an object are no longer fused, owing to their failure to fall upon "identical points" in the two retinas. Diplopia increases as the object is moved to the side of the paralyzed muscle. In slight cases it amounts only to indistinct vision.

2. *Non-Correspondence of the Direction of the Two Eyes, or Strabismus.*—This depends upon the deviation to which the affected eye is subjected by the tone of the unresisted action of the muscle which is the antagonist of the paralyzed muscle, and also, in part, in old cases, upon the effect of secondary contractures. Squint is not always plainly manifest and may appear only if an attempt is made to move the eye in the direction of the action of the palsied muscle.

3. *Loss or Limitation of Movement ("Primary Deviation").*—The limitation of movement is always in the direction of the action of the affected muscle; consequently the deviation of the eye is in a direction opposite to the action of the muscle.

4. *Deviation of the Sound Eye, while the Affected Eye Fixes ("Secondary Deviation").*—During the act of fixation by the affected eye the same degree of nervous impulse passes from the center to the muscles of the affected eye and to those of its non-affected associate; the former requires an abnormally great impulse to stimulate its movement, and hence the latter is overexcited, and the resulting movement is excessive. The secondary deviation, therefore, is greater than the primary deviation.

In order to demonstrate this the sound eye is covered with the hand, while the affected eye is directed toward an object held at a distance of about one foot. The covering hand is then moved from the sound to the affected eye. In order to fix the object, the sound eye must now move in a direction opposite to that toward which the paralyzed muscle rotates the ball. This backward movement represents the degree of previous excess called into existence by the undue amount of

654 Movements of the Eyeballs and their Anomalies

nerve-force which the normal muscle originally received. Thus primary and secondary deviations are in opposite directions, but both in the line of action of the affected muscle.

5. *False Projection of the Field of Vision.*—This depends upon an inaccurate estimation of the position of an object situated in such a portion of the visual field that it requires an effort on the part of the affected muscle to turn the eye toward it. A normal individual (his head being stationary, and one eye being closed, *e. g.*, the right) can readily and accurately touch an object lying within his reach to the left of the median line, because the degree of innervation required to make the lateral movement of the eye in order to see the object gives the necessary information, based on experience, how far to the left the object lies. Under the same circumstances an individual with a paretic left external rectus, instead of touching the object, would pass his hand beyond it—*i. e.*, to the left of it, because the excessive innervation which is now necessary to make the lateral turn gives the impression that the object lies farther to the left. In other words, the object is projected to a position in the visual field which it does not have.

6. *Vertigo.*—This depends, both eyes being open, upon the diplopia and the confusion arising from trying to distinguish between the real and the false image. If one eye (the unaffected eye) is closed, it depends upon the condition described in the preceding paragraph.

In a paretic condition of the muscles which rotate the eye downward vertigo may result from an erroneous localization of objects in the lower field, as they seem to lie in a plane deeper than they really are. For these reasons patients with ocular palsies commonly close the affected eye, although closure of either eye would remove the diplopia.

7. *Altered Position of the Carriage of the Head.*—This depends upon the impulse of the patient to carry his head in that direction in which he is least troubled by the double images, and this is usually in the direction toward which the affected muscle moves the eye.

B. Varieties of Diplopia.—There are two varieties of diplopia, according to the relation which the double images

bear to the eyes. If the right image pertains to the right eye, and the left image to the left eye, the diplopia is designated "*simple*" or "*homonymous*"; if the right image pertains to the left eye, and the left image to the right eye, the diplopia is named "*crossed*" or "*heteronymous*." The explanation of these conditions has been given (consult Figs. 195 and 196).

If the two images are on a horizontal line, the phenomenon is called *horizontal diplopia*. Vertical displacement of the double images constitutes *vertical diplopia*.

C. Special Symptoms.—The following paragraphs contain the most important symptoms peculiar to paralysis of individual muscles. For convenience it is supposed that the *right* eye is affected.

1. External Rectus.—The following phenomena may be present:

(a) *Horizontal homonymous diplopia*, the images being side by side and parallel, if the eyes are directed on a horizontal level, the distance between them widening as the test-object is moved to the right—that is, the maximum diplopia is to the right.

If the test-object is moved to the right and above, and the eyes are directed toward it, the false image (image of the right or affected eye) diverges from the real image (image of the left or unaffected eye). This occurs because, under these circumstances, the movement of the right eyeball toward the temple is limited by the feeble external rectus, and the eyeball fails to come into the position where the inferior oblique has its favorable condition for rotating the vertical meridian outward; hence the vertical meridian remains near to a perpendicular, while that of the sound eye is tilted toward it. There is divergence of the vertical meridians (the false image converges toward the real one) when the eyes are directed downward and toward the right, because the eyeball fails to come into a favorable position to have its vertical meridian tilted toward the nose by the superior oblique, while that of the other eye is tilted toward the temple by the inferior rectus.

(b) *Convergent strabismus*, which increases as the eye

attempts to follow an object which is moved toward the right, during which it will be noticed that there is *limitation of movement* in this direction.

(c) The *secondary deviation* of the sound eye is inward; the *false projection of the field of vision* is to the right side, and



FIG. 198.—*A*, Position of images in paralysis of left external rectus, and *B*, in paralysis of right externus. The false image is drawn in outline (after Fuchs).

the face is turned to the right—i. e., to the side of the affected muscle.

2. Internal Rectus.—There are present :

(a) *Horizontal crossed diplopia*, the images being side by side and parallel, if the eyes are directed along a horizontal level, the distance between them widening as the test-object is moved to the left, or if the eyes are directed upward—that is, the maximum diplopia is to the left (Fig. 199).

If the test-object is moved to the left and above, and the



FIG. 199.—*A*, Position of images in paralysis of left internal rectus, and *B*, in paralysis of right internus. The false image is drawn in outline (after Fuchs).

eyes are directed toward it, the image of the affected eye is lower than that of the unaffected eye, and its upper extremity inclines toward it; if the test-object is moved to the left and downward, the false image is higher and its lower extremity inclines away from that of the real image. These inclinations occur because, under these circumstances, the left eyeball is placed in a favorable position for one of the oblique muscles,

to rotate it, while the right eye is not brought in sufficiently for the superior or inferior rectus to exercise its torsion effect; consequently, the vertical meridians diverge on looking upward and converge on looking downward toward the left side.

(b) *Divergent strabismus*, which increases when the eye attempts to follow an object moved to the left, during which it will be noticed that there is *limitation of movement* in this direction.

(c) The *secondary deviation* of the sound eye is outward, the *false projection of the visual field* is to the left side, and the *face is turned to the left*—i. e., to the side of the affected muscle.

3. **Superior Rectus.**—There are present:

(a) *Vertical crossed diplopia* in the upper field, the images

FIG. 200.—A, Position of images in paralysis of left superior rectus, and B, in paralysis of right superior rectus (Fuchs).

being one above the other, the image of the affected eye being higher than its fellow and inclined to the left (healthy side), and the vertical distance between them (difference in height) widening as the test-object is moved upward and to the right—that is, there is maximum diplopia in looking up and to the right (Fig. 200).

If the test-object is moved upward and to the left, and the eyes are directed toward it, the obliquity of the images increases—i. e., the false image is still more inclined toward the sound side, away from that of the other. This occurs because, under these circumstances, the inferior oblique rotates the vertical meridian of the sound eye to the left, while the affected eye, owing to the loss of power in the superior rectus,

658 Movements of the Eyeballs and their Anomalies

is unable to deviate its vertical meridian from the perpendicular; therefore the two meridians diverge, but the diplopia being crossed, the images also diverge.

(b) *Downward strabismus*, which increases when the eye attempts to follow an object moved upward, during which it will be noticed that there is *limitation of movement* in this direction.

(c) The *secondary deviation* of the sound eye is upward, the *false projection of the visual field* is too high, and the *face* is directed upward and to the right.

4. Inferior Oblique.—There are present :

(a) *Vertical homonymous diplopia (sometimes crossed)* in the upper field, the images being one above the other, the image of the affected eye being higher than its fellow and inclined to the right,—i. e., to the affected side,—the vertical distance be-



FIG. 201.—A, Position of images in paralysis of left inferior oblique, and B, in paralysis of right inferior oblique (after Fuchs).

tween them (difference in height) widening as the test-object is moved upward and to the left—that is, there is maximum diplopia on looking up and to the left.

If the test-object is moved upward and to the right and the eyes are directed toward it, the obliquity of the images increases—i. e., the false image is still more inclined away from the sound side. This occurs because, under these circumstances, the vertical meridian of the right eye is not tilted toward the temple, owing to loss of power in the inferior oblique, while that of the left eye is tilted toward the nose by the superior rectus, now in its best position for tilting the vertical meridian inward; therefore the two meridians incline toward each other by their upper extremities.

(b) The *direction of the affected eye* is downward and inward, which is more noticeable when the eye attempts to follow an object moved upward and outward, during which it will be noticed that there is *limitation of movement* in this direction.

(c) The *secondary deviation* of the sound eye is upward and inward, the *false projection of the visual field* is too far upward, and the *face is directed upward and toward the left*.

5. Inferior Rectus.—There are present:

(a) *Vertical crossed diplopia* in the lower field, the images being one above the other, the image of the affected eye being lower than its fellow and inclined to the right,—*i. e.*, to the affected side,—and the vertical distance between them (difference in height) widening as the test-object is moved downward

FIG. 202.—A, Position of images in paralysis of left inferior rectus, and B, in paralysis of right inferior rectus (after Fuchs).

and to the right—that is, there is maximum diplopia on looking down and to the right.

If the test-object is moved downward and to the left, and the eyes are directed toward it, the obliquity of the images increases—*i. e.*, the false image inclines still more toward the affected side. This occurs because, under these circumstances, the superior oblique of the left eye is in its best position for rotating the vertical meridian toward the nose; but the right eye, by reason of its paralyzed inferior rectus, is unable to tilt its vertical meridian to correspond; therefore, the vertical meridian of the right eye remains perpendicular, while that of the left eye inclines toward it. The image of the right eye seems to be the oblique one; the images diverge, but the diplopia being crossed, they seem to converge.

(b) *Upward strabismus*, which increases when the eye at-

tempts to follow an object moved downward, during which it will be noticed that there is *limitation of movement* in this direction.

(c) The *secondary deviation* of the sound eye is downward and outward, the *false projection of the visual field* is too far downward, and the *face is directed downward* and to the *right*.

6. Superior Oblique.—There are present:

(a) *Vertical homonymous diplopia (sometimes crossed)* in the lower field, the images being one above the other, the image of the affected eye being lower than its fellow, and inclined to the left,—*i. e.*, to the sound side,—the vertical distance between them (difference in height) widening as the test-object is moved downward and to the left—that is, there is maximum diplopia downward and to the left.

FIG. 203.—*A*, Position of images in paralysis of left superior oblique, and *B*, in paralysis of right superior oblique (after Fuchs).

If the test-object is moved downward and to the right, and the eyes are directed toward it, the obliquity of the images increases—*i. e.*, the false image inclines still more toward the sound side. This occurs because, under these circumstances, the vertical meridian of the left eye is inclined toward the left by the inferior rectus, while that of the right eye is not rotated, owing to the feeble superior oblique; consequently, the meridians diverge.¹

¹ In paralysis of the inferior rectus the diplopia is usually crossed; this feature helps to distinguish it from paralysis of the superior oblique. In both, the image of the affected eye sometimes seems to stand nearer to the patient than the other image. It should be remembered, however, as Maddox insists, that in paralysis of any one of the obliques a preexisting exophoria may complicate the case to such an extent as to change "homonymous" into "crossed" diplopia, while in paralysis of the superior and inferior recti preexisting esophoria may convert "crossed" into "homonymous" diplopia.

Examination and Diagnosis of Affected Eye 661

(b) The *direction of the affected eye is upward and inward*, and is more noticeable when the eye attempts to follow an object moved downward and outward, during which it will be noticed that there is *limitation of movement* in this direction.

(c) The *secondary deviation* of the sound eye is downward and inward, the *false projection of the visual field* is too far downward, and the *face is inclined downward* and to the left.

7. Oculomotor Paralysis.—There are present :

(a) *Complete crossed diplopia*, the image of the affected eye being higher than its fellow, and its upper extremity inclined to the right,—*i. e.*, to the affected side,—the distance between them—*i. e.*, the lateral distance—widening as the test-object is moved to the left. If the test-object is moved upward, the difference in height and the inclination of the false image increase.

(b) *Divergent strabismus* and *limitation of movement* in all directions, except outward and slightly downward.



FIG. 204.—Double oculomotor palsy (from a patient in the Philadelphia Hospital).

(c) The *secondary deviation* of the sound eye is outward, the *false projection of the field of vision* is to the inner side, and the *face is inclined toward the right*, the chin being tipped *upward*. In addition, there are ptosis, medium dilatation of the pupil which fails to contract to light, and paralysis of accommodation.

Method of Examination and Diagnosis of the Affected Eye.—If the paralysis is complete, there is little difficulty

662 Movements of the Eyeballs and their Anomalies

in making a diagnosis by attention to the prominent symptoms which have been detailed. When the condition is one of partial paralysis (paresis), the diagnosis must be based upon an investigation of the double images.

The patient is seated with the head and eyes in the primary position, four meters from the test-object (a candle-flame), and a trial-frame one side of which carries a red glass is placed in position. Hence if diplopia is developed, one image will be yellow and the other red. The lighted candle is then moved from the median line to the right, to the left, upward and down, while the patient follows these movements with his eyes, the head being stationary. By these manœuvres the following facts will be ascertained :

(1) Double images are chiefly seen when the eyes are turned in a direction requiring an action of the affected muscle. (2) The image of the affected eye (false image) is projected in a direction toward which the paralyzed muscle normally rotates the eye. (3) That image is false (image of the affected eye) which travels farther away from the true image (image of the sound eye) when the test-object is moved in the direction of the paralyzed muscle—*i. e.*, the relative distance of the double images increases under these circumstances.

The effect upon the obliquity of the images and their relation to each other of moving the test-object in oblique directions above and below the horizontal plane must next be studied; also whether the images are present in all portions of the field of fixation, or confined to a certain area of it.

Many tables have been prepared to aid in the diagnosis of the affected muscle. The following is one, slightly modified, from the arrangement published by Dr. F. C. Hotz:¹

1. Paralysis of an *internal* or an *external rectus* produces *horizontal diplopia*.

(a) If the diplopia is *homonymous*, paralysis of an *external rectus* is indicated: the external rectus of the right eye if the images separate to the right, and the external rectus of the left eye if they separate to the left.

¹ *International Clinics*, vol. iii., fourth series.

Examination and Diagnosis of Affected Eye 663

(b) If the diplopia is *crossed*, paralysis of an *internal rectus* is indicated: the internal rectus of the left eye if the images separate to the right, and the internal rectus of the right eye if they separate to the left.

2. Paralysis of a *superior rectus* or an *inferior oblique* produces *vertical diplopia* in the upper field.

(a) If the diplopia is *homonymous*, paralysis of an *inferior oblique* is indicated: the right inferior oblique if the image of the right eye is higher, the left inferior oblique if the image of the right eye is lower.

(b) If the diplopia is *crossed*, paralysis of a *superior rectus* is indicated: the right superior rectus if the image of the right eye is higher, the left superior rectus if the image of the right eye is lower.

3. Paralysis of an *inferior rectus* or *superior oblique* produces *vertical diplopia* in the lower field.

(a) If the diplopia is *homonymous*, paralysis of a *superior oblique* is indicated: the right superior oblique if the image of the right eye is lower, paralysis of the left superior oblique if the image of the right eye is higher.

(b) If the diplopia is *crossed*, paralysis of an *inferior rectus* is indicated: the right inferior rectus if the image of the right eye is lower, the left inferior rectus if the image of the right eye is higher.

This table would be entirely satisfactory if paralysis of the oblique muscles always produced homonymous or simple diplopia, and paralysis of the superior and inferior rectus muscles always caused heteronymous or crossed diplopia. This, however, is not the case, and it is well known, as has already been pointed out, that the diplopia from paresis of the obliques may be crossed, and that from paresis of the superior and inferior recti homonymous. Hence Duane insists that paralysis of the obliques and of the superior and inferior recti should be diagnosticated from the behavior of the vertical diplopia.

This author divides the twelve muscles moving the two eyes into *three groups* of four each: four moving the eye laterally, four moving them up (elevators), and four moving them down. Each group is divided into *two pairs*. Thus, the

four *laterally acting muscles* are divided into (a) a pair of *right turners* (right externus and left internus), and (b) a pair of *left turners* (right internus and left externus). The four *elevators* are divided into (a) a pair of *right-hand elevators* (right superior rectus and left inferior oblique) and (b) a pair of *left-hand elevators* (right inferior oblique and left superior rectus). The four *depressors* are divided into (a) a pair of *right-hand depressors* (right inferior rectus and left superior oblique) and (b) a pair of *left-hand depressors* (right superior oblique and left inferior rectus).

In order to assist in the diagnosis of the affected muscle the following table has been constructed by Dr. Duane, which he permits the author to insert:

TABLE OF DIPLOPIA IN OCULAR MUSCLE PARALYSIS, ACCORDING TO DUANE.

A. There is a lateral (*i. e.*, a homonymous or crossed) diplopia which increases markedly as eyes are carried laterally (to right or left). A laterally acting muscle is paralyzed.

(a) Diplopia increases in looking to the right (= paralysis of a right turner).

Diplopia homonymous: Paralysis of right externus.

Diplopia crossed: Paralysis of left internus.

(b) Diplopia increases in looking to the left (= paralysis of a left turner).

Diplopia crossed: Paralysis of right internus.

Diplopia homonymous: Paralysis of left externus.

B. There is a vertical diplopia which increases in looking up. An elevator is paralyzed.

(a) Vertical diplopia increases in looking up and to the right (= paralysis of a right-hand elevator).

Diplopia left (*i. e.*, image of right eye above): Paralysis of right superior rectus.

Diplopia right (*i. e.*, image of left eye above): Paralysis of left inferior oblique.

(b) Vertical diplopia increases in looking up and to the left (= paralysis of a left-hand elevator).

Diplopia left (*i. e.*, image of right eye above): Paralysis of right inferior oblique.

Diplopia right (*i. e.*, image of left eye above): Paralysis of left superior rectus.

C. There is a vertical diplopia which increases in looking down. A depressor is paralyzed.

(a) Vertical diplopia increases in looking down and to the right (= paralysis of a right-hand depressor).

Diplopia right (*i. e.*, image of right eye below) : Paralysis of right inferior rectus.

Diplopia left (*i. e.*, image of left eye below) : Paralysis of left superior oblique.

(*b*) Vertical diplopia increases in looking down and to the left (= paralysis of a left-hand depressor).

Diplopia right (*i. e.*, image of right eye below) : Paralysis of right superior oblique.

Diplopia left (*i. e.*, image of left eye below) : Paralysis of left inferior rectus.

To illustrate the practical working of the table the following example is quoted: The patient with a red glass before the right eye is directed to observe a candle which is moved in all directions in his field of fixation. If the patient has single vision when he looks down, but has vertical diplopia when he looks up, paralysis of an elevator is inferred. The vertical diplopia increases greatly when he looks up and to the right, and diminishes to almost nothing when he looks up and to the left. The paralysis must affect a right-hand elevator (right superior rectus or left inferior oblique). The red image is higher (left diplopia = right eye below). The paralysis must affect the right superior rectus. If it had been the left inferior oblique, the red image would have been the lower; and if it had been either the right inferior oblique or the left superior rectus, the vertical diplopia would have increased not when the patient looked up and to the right, but when he looked up and to the left.

Causes.—The lesion which causes paralysis of an ocular muscle may have an *intracranial*, *orbital*, or *peripheral* situation. If intracranial, it may be *cerebral*—that is, *cortical*, *nuclear*, or *fascicular* in situation, or else *basal*.

Among the conditions residing in the orbit which produce paralysis of the extra-ocular muscles, the so-called *orbital palsies* are cellulitis, tenonitis, periostitis, tumors, metastatic carcinomatous nodules (Elschnig), hemorrhage, fracture, and affections of the sinuses.

Syphilis is the most frequent cause of extra-ocular muscle palsies, constituting about one-half of the cases—according to Alexander, 59.4 per cent. The resulting paralysis may be due to an inflammation or gummatous change affecting the nerves at the base of the brain or in the orbit, or it may be central in origin from disease of the nuclei of the nerves or of the brain in their immediate vicinity, or from lesions in the third ventricle, the aqueduct of Sylvius, or the fourth ventricle.

Syphilitic paralysis is generally one of the later manifestations, but it has been noted as early as the sixth month after the primary infection, particularly in the form of ptosis. In rare instances paralysis of the ocular muscles results from inherited syphilis (Graefe, Nettleship, Lawford).

Other causes, some of which at times occasion *central*—that is, *nuclear*—lesions, and at other times act *peripherally*, are rheumatism, gout, diabetes, whooping-cough, influenza, herpes zoster, and certain toxic agents—for example, lead, alcohol, tobacco, gelsemium, conium, chloral, carbonic acid, and fish- and meat-poisoning (ptomain-poisoning, toxalbumins, botulism, and allantiasis).

The external rectus is the muscle most frequently affected by rheumatism and diabetes and often by influenza. So-called rheumatic palsies, as Mauthner has pointed out, may be followed years after by tabes of the cord, disseminated sclerosis, or paralytic dementia. Although diphtheria usually affects the ciliary muscle, it may attack one or more of the external muscles, generally the external rectus. The condition may be bilateral. Rarely complete ophthalmoplegia occurs.

The ocular manifestations of fish- and meat-poisoning are usually paresis or paralysis of accommodation and paralytic ptosis. The external muscles may be affected. The lesions are probably usually nuclear.

The diseases and lesions which attack the nerves at the base of the brain, and thus occasion the so-called *basal palsies*, are hemorrhage, meningitis, both simple and tubercular, particularly the latter, abscess—for example, in connection with middle-ear disease, aneurysm, diseases of the cavernous sinus, syphilis, and tumors.

A number of paralyzes of the external ocular muscles are seen in connection with locomotor ataxia, paretic dementia, disseminated sclerosis, and bulbar paralysis. Tabetic paralysis is often transitory in its nature; it may be associated with the pupillary changes characteristic of this affection. Relapses are frequent. Paralyzes of the orbital muscles of *cerebral* origin may result from degenerative, hemorrhagic, or neoplastic lesions affecting the cortex of the brain, the cortico-

peduncular region, the nuclei of the nerves, or the nuclear fibers.

Injuries may cause ocular muscle palsy—for example, the muscle may be torn or the nerve-trunk divided, or there may be paralysis owing to periostitis of the orbit, fracture of the orbital walls or base of the skull. The palsy may develop secondarily from basal meningitis, abscess, or nuclear degeneration.

A number of cases of *congenital palsy*, especially of the external rectus, have been observed, which in some instances may have been due to a lesion affecting the nucleus of the implicated nerve during intra-uterine life. In addition to this there are anomalies of the external muscles depending upon their abnormal insertion. Entire absence of a muscle has been noted. Occasionally cases of orbital muscle palsy have been attributed to various so-called *reflex disturbances*.

Recurrent Oculomotor Paralysis (*Ophthalmoplegic Migraine*—Charcot).—The symptoms of this comparatively rare affection are violent unilateral headache, nausea, vomiting, slight fever, and usually paralysis of the third nerve on the same side as the pain. The attacks come in periodic crises, and the disease may last from several days to long periods of time. Occasionally the paralysis remains permanent. The lesion is probably one involving the root of the third nerve. Recurrent paralysis of the abducens has been observed.

Retraction Movement of the Eyeball, Associated with Congenital Deficiency of Abduction.—Certain cases of congenital deficiency of movement of the eyeball are characterized by all or some of the following symptoms, which have been thus summarized by Duane: Usually complete, occasionally partial, absence of outward movement of the affected eye; partial defect of inward movement of the affected eye; retraction of the affected eye into the orbit when it is adducted; a sharp, oblique movement of the affected eye up and in or down and in, when it is adducted; partial closure of the eyelids of the affected eye when it is adducted; and paresis, or, at least, marked deficiency of convergence, the

affected eye remaining fixed in the primary position, while the sound eye is converging.

The affection is undoubtedly congenital. Females are more usually affected than males. The affection has been explained by assuming that the externus is replaced by an elastic or inelastic strand of connective tissue, or that a faulty insertion of the internus causes it to act as a retractor. The oblique upward and downward movements of the eye observed in many of these cases during adduction is attributed by Duane to a spasmodic action of one of the obliques. Operative procedures have been suggested for cosmetic purposes—namely, tenotomy of the retracted muscle and fixation of the globe in the opposite position (Wolff).

Divergence Paralysis.—This condition manifests itself by homonymous diplopia and convergent strabismus when the eyes are fixed upon a distant point. As the test-object approaches the patient, and especially on lateral fixation, there is diminution of the convergent strabismus and the diplopia, and finally a point may be reached where there are single vision and orthophoria, while within this limit there may be exophoria. Cases of this character have been described as secondary to an abducens paralysis, and also ascribed to spasm of convergence and to paralysis of a supposed divergence center. Berry believes the correct diagnosis of this condition to be *spasm of convergence* and not paresis of divergence. Duane, however, maintains that the only satisfactory explanation of the phenomenon is that it is due to a *paralysis of divergence*. It occurs at all ages, and more often in conjunction with hyperopia than myopia. He suggests that a lesion near the two abducens nuclei would cause this condition.

It is often difficult to ascertain whether the paralysis is *central* or *peripheral* in its origin. The differential diagnosis must be made by examining into the completeness of the paralysis and the existence of complications or associated symptoms. Peripheral palsies are more apt to be isolated and complete; those of central origin are often associated with other symptoms indicative of intracranial mischief. Some information is obtainable by noting the effect of prisms upon

the double images. Graefe pointed out that it is almost impossible to fuse the images when the palsy which originated them is of central origin.

Relative Frequency of Paralysis of the Orbital Muscles.—

Paralysis of the abducens (external rectus) is met with most frequently, the next in order of frequency being unilateral paralysis of the oculomotor. After these come paralysis of the superior oblique, inferior rectus, superior rectus, internal rectus, and inferior oblique. However, statisticians differ exceedingly on these points—*e.g.*, Duane ranks the superior rectus next to the external rectus.

Prognosis.—The prognosis depends upon the cause of the palsy. Some cases of peripheral paralysis, especially those depending upon syphilis and rheumatism, are readily amenable to treatment; in others, not only is the paralysis incurable, but the lesion which creates it may be a fatal one. Hence the importance of trying to ascertain the character and situation of the lesion which produces the palsy.

Treatment.—In syphilis the usual remedies are applicable, and in many instances the best results follow very large doses of iodid of potassium. Massive doses are often tolerated, and even if the paralysis has existed for a long time, cure may result. In rheumatism, in addition to iodid of potassium, salicylic acid is useful, especially in the earlier stages. It may be given, not in combination, but at the same time as the iodid. The various causes which have been mentioned furnish the indications for other treatment. In suitable cases strychnin seems to do good, or ascending doses of tincture of nuxvomica.

The great annoyance which is produced by the double images may be remedied by covering the affected eye with a piece of ground glass, which is mounted in a spectacle-frame. If the patient is ametropic, his correcting lens for the opposite eye may be placed in the same frame.

Sometimes prisms may be worn which fuse the double images. The rules for adjusting prisms are given on page 699.

Mechanical treatment has been suggested by Michel, and

has been very extensively tried in this country by Bull. The conjunctiva is seized near the insertion of the affected muscle with forceps, and the eyeball is drawn forcibly, as far as possible, beyond the ordinary limit of contraction, and then back again. The eye is first cocainized. The movements are made daily, and continued for about a minute at a time.

Electricity may be tried, the great difficulty being in passing the current through the muscle. Ordinarily one pole—the cathode—is placed upon the closed lid, while the other is put upon the temple. Usually a current of more than 3 milliamperes is unbearable. This is especially true if the pole is placed directly upon the sclera, the eye first having been cocainized. Very disagreeable flashes of light will usually take place if a current of more than 1 or $1\frac{1}{2}$ milliamperes is employed. If faradism is tried, a very weak current should be selected.

Finally, after all other means have failed, tenotomy has been resorted to, or else advancement of the paralyzed muscle. In many cases advancement of the paralyzed muscle and tenotomy of the antagonist are necessary. The best results are obtained in the lateral muscles. In case an injured muscle—that is, one torn from its insertion—should be seen soon after the accident, it would be proper to find the ends of the divided muscle and stitch them together.

Ophthalmoplegia.—Although the term ophthalmoplegia might with perfect propriety be used to describe all the ocular muscle palsies, it is generally reserved for that class of paralyses of the orbital muscles due to disease of the nuclei of the third, fourth, and sixth nerves. Ophthalmoplegia may be divided into *acute ophthalmoplegia* or *acute nuclear palsy*, and into *chronic ophthalmoplegia* or *chronic nuclear palsy*. When it so happens that the intra-ocular muscles alone are affected, the term *ophthalmoplegia interna* is sometimes employed, and when the external muscles alone are affected, the term *external ophthalmoplegia*. When both sets of muscles are involved, the term *total ophthalmoplegia* is appropriate.

Acute ophthalmoplegia is characterized by a rapid paralysis of all ocular muscles, often associated with fever and convul-

sions. Many of the cases have proved to be fatal. They occur with hemorrhage in the region of the nuclei, or as an acute hemorrhagic polio-encephalitis, the primary cause being tuberculosis, syphilis, ptomain-toxemia, or poisoning from alcohol or sulphuric acid. Acute ophthalmoplegia may be associated with acute poliomyelitis, with bulbar palsy, or with facial palsy, and has been confounded with an acute peripheral neuritis of the orbital nerves. Certain poisons—for example, nicotin, lead, and carbonic acid—may cause an ophthalmoplegia which is not fatal, or, at least, not necessarily fatal, and the same is true of one type which is seen with certain constitutional diseases—for instance, diabetes, syphilis, and influenza. *Transient bilateral ophthalmoplegia* has been described, the symptoms developing rapidly and disappearing completely after one or two months.

Chronic ophthalmoplegia is characterized by loss of power in one or more eye muscles, which may gradually increase until every muscle is paralyzed. Sometimes the levator escapes; indeed, ptosis may be absent. The disease may be *stationary* or *progressive*. It is not always symmetric; it may be unilateral. Chronic ophthalmoplegia may follow an acute palsy, the lesions of which have started chronic degenerative changes; it may appear as a *congenital* and occasionally *hereditary* affection, usually in the form of bilateral ptosis, and it is seen in association with locomotor ataxia, parietic dementia, progressive muscular atrophy, chronic bulbar paralysis, and disseminated sclerosis. The underlying constitutional condition may be syphilis and sometimes tuberculosis. The disease is essentially chronic, and may last for years. It is more common in males than in females, and is more serious in children than in adults.

If the intra-ocular muscles escape, which is not always the case, there is strong presumptive evidence that the origin of the trouble is nuclear, but, as Mauthner has pointed out, it is not a characteristic sign. Siemerling concludes that nuclear disease may be inferred from external ophthalmoplegia, if it is not maintained that nuclear palsy must manifest itself as an external ophthalmoplegia. In general terms the lesions are

degenerative, inflammatory, or hemorrhagic. According to Siemerling, the pathologic states underlying progressive paralysis of the ocular muscles may reside in nuclear disease, in degeneration of the muscles and of the nerve-trunks, the nuclei being intact, and in interruption of the conducting power of the intramedullary roots, muscles, nerve-trunks, and nuclei being uninvolved.

Treatment.—In many instances this is wholly without result. If syphilis is present, the usual remedies are applicable, especially iodid of potassium in massive doses.

Associated Ocular Paralysis.—Sometimes the eyes cannot make certain movements in which they are usually associated, although the directing power of the muscles may be unimpaired when they exercise their function in a different association. In other words, there is paralysis of movement and not of the muscles supplied by a given nerve. Thus the internal recti may be unable to draw the eyes together in the act of convergence, although they may act normally in helping to move the eyes from side to side; or there may be loss of the synchronous lateral movement of the external rectus of one eye and the internal rectus of the other (*conjugate lateral paralysis*) although convergence is normal; or the upward or downward movements of the eye may be lost. Lesions affecting the centers for combined movements may produce such phenomena; symmetric disease of the nuclei of the affected nerve explains some cases in which the upward and the downward movement are lost. But probably the lesion is most frequently in the corpora quadrigemina. Typical spasmodic conjugate deviation may be caused by hysteria, and this neurosis may also originate palsy of associated parallel movements.

In apoplexy, if the head is drawn from the paralyzed side and the eyes are also turned to the sound side, the condition is called "*conjugate deviation of the head and eyes.*" The rule is, according to Prevost, that in lesions of the hemisphere the eyes are turned toward the lesion and away from the paralyzed side, but in lesions of the mesencephalon they are turned away from the lesion and toward the paralyzed side.

Should there be unilateral convulsions, with the eyes turned toward the convulsed side, there is an irritative lesion in the hemisphere, but if the head and eyes are turned away from the convulsed side, there is an irritative lesion in the mesencephalon (Landouzy).

Paralysis of the Internal Ocular Muscles.—Under the general term *cycloplegia* are included the cases of paralysis of the ciliary muscle. These may or may not be accompanied with dilatation of the pupil.

If the ciliary muscle is paralyzed, the chief symptom is loss of accommodation, precisely as it occurs after the instillation of a mydriatic. The loss of accommodation may be *complete* or it may be *partial*; that is, one or more diopters of the entire amount which is normal at the patient's time of life may still remain. After the fiftieth year it is difficult to detect cycloplegia.

It occurs from a lesion in the trunk of the oculomotor nerve or in the anterior part of its nucleus (consult also oculomotor palsy and ophthalmoplegia). Unilateral cycloplegia is said to be possible under the influence of disease of the ciliary ganglion. Paralysis of accommodation may be caused by affections of the nervous system, infectious diseases, and by intoxications. A very common cause of double paralysis of the ciliary muscle is diphtheria. Cycloplegia is also occasioned by spinal disease, by diabetes, by mumps, by tonsillitis, and frequently by acquired syphilis, and is often associated with paralysis of the sphincter of the iris. Inherited syphilis is a rare cause of paralysis of accommodation. Paresis of the ciliary muscle is common after certain fevers—for example, typhoid fever. Various ptomains, toxins, fish, and meat-poisonings may cause both paresis and paralysis of the ciliary muscle.

Under the general term *iridoplegia* are included the conditions which occur when there is loss either of the direct or of the associated action of the iris, due to paralysis of its sphincter. The chief symptom is connected with changes in the action of the pupil. The condition may or may not be accompanied with paralysis of the ciliary muscle. The various

pupillary changes have been discussed in Chapter II., page 63. Consult also page 670.

Concomitant Strabismus or Squint: Heterotropia.—

This form of strabismus is characterized by the power of the squinting eye to follow the movements of the other eye in all directions, the angle of squint always maintaining the same size.

Varieties of Concomitant Strabismus.—The chief deviations of squinting eyes, as already given, are: *convergent strabismus*, or *esotropia*; *divergent strabismus*, or *exotropia*; and *vertical strabismus*, or *hypertropia*. Concomitant squint may be *periodic* or *constant*. The latter variety is divided into *monocular squint*—that is, under ordinary circumstances the same eye always deviates when the other eye is used for fixation, and *alternating squint*—that is, either eye is used indifferently for fixation. Lateral squint is usually associated with upward deviation. It is probable that at first squint is generally periodic, but with repeated recurrences, as Priestley Smith expresses it, the suppression of the deviating image becomes confirmed, and the squint becomes continuous. The average age for squint to begin is three and four-tenth years, although it is often noticeable during the first year of life. Squints occurring after five years are apt to be alternating, in which case excellent vision exists in each eye.

Causes of Concomitant Strabismus.—The etiology of strabismus has occasioned much discussion, and even at this time is not a settled question. In general terms, the factors which have been considered important in the causation of squints may be summarized as follows:

1. Disturbance of the relation between accommodation and convergence by errors of refraction.
2. Disparity in the length, thickness, and tension of opposing muscles.
3. Inequality in the vision of the two eyes, or amblyopia of one eye, which removes the natural stimulus of diplopia to exact convergence.
4. Disturbances of innervation and defective development of the fusion faculty.

These causes of squint are somewhat elaborated in the succeeding paragraphs.

1. *Disturbances in the Relations of the Functions of Accommodation and Convergence.*—The relation between these two functions has been previously described (page 51). Some latitude of movement is possessed by each function separately; but a limit to the independent exercise of either function exists, beyond which neither function can operate alone. Thus, a hyperopia of 6 D would require an accommodation of 6 D to neutralize it, the visual lines being parallel. This is rarely possible; some meter-angles of convergence will usually accompany the accommodative effort. The point of convergence is then nearer than the point accommodated for, constituting a convergent squint. Hyperopia is, therefore, frequently accompanied by convergent squint.

In contrast to this, a myope of 10 D requires 10 meter-angles of convergence to see at his far point of vision—that is, the point at which he can see with relaxed accommodation. This is not usually possible, because the enormous convergence necessary to see at this point is too severe a strain; consequently, the visual lines intersect at a greater distance than the point for which they are accommodated, and binocular vision is abandoned. The eyes, left to the preponderating forces, assume the direction seen during sleep and deep anesthesia—viz., divergence. Myopia is therefore frequently accompanied by divergent squint.

Sometimes individuals possess or acquire unusual power in developing one or other of these two functions. Thus, the hyperope may develop his accommodation sufficiently to equalize the disparity in the refraction and thus avoid squinting. The myope may also develop his convergence beyond the usual amount so as to prevent divergence. Hence all hyperopes do not have convergent squint; neither do all myopes have divergent squint.

2. *Disparity in the Length, Thickness, or Tension of Opposing Muscles.*—The four rectus muscles are arranged in two pairs, and each muscle of a pair is antagonistic to the other. When one muscle contracts its opponent should relax, and the degree of traction in the muscles of each pair should be equal. The same equality should exist between the corresponding muscles of the two eyes.

A longer or thinner muscle in the corresponding members of each pair would result in a limitation of the movement of the ball in the direction of these muscles, and a tendency in the passive condition for the eyeballs to deviate in the direction of the opponents. The opponents under these circumstances are shorter or thicker, or both. After the equilibrium has been disturbed, the eyeballs, yielding to the stronger muscles, deviate in the direction of the stronger muscles, which become still stronger by their tonic contraction, while their antagonists become weaker by being elongated. The internal recti in convergent squint are often found broad and fleshy, while in divergent squint the external recti are hypertrophied in a similar manner. According to Schweigger, the tension relation of the muscles gives in most cases the impetus for the development of strabismus. In hyperopia there is frequently a preponderance or strong tension of the interni; in myopia, of the externi; therefore convergent strabismus is common in hyperopia, divergent strabismus in myopia.

3. *Inequality in the Vision of the Two Eyes, or Amblyopia of One Eye, Which Removes the Natural Stimulus of Diplopia to Exact Convergence.*—Amblyopia of the squinting eye is present in a large proportion of the cases of concomitant convergent strabismus, or, more accurately, the amblyopia of the squinting eye exceeds that of the other. Whether this amblyopia is a cause or a consequence of the squint has given rise to two theories. According to one theory, advocated by Donders and others, the squint causes the amblyopia which depends upon a loss of vision due to habitual suppression or to lack of use of the squinting eye—*amblyopia ex-anopsia*—or, according to Hirschberg's terminology, *amblyopia exalepsia*. According to the other theory, advanced by Schweigger, and which is the more satisfactory of the two, the amblyopia is a congenital defect which precedes and causes the squint. Priestley Smith points out that all eyes are amblyopic at birth, and reach the normal standard of vision only after several years. If strabismus is established before this standard is attained, further visual progress of the squinting eye is likely to be hindered or even arrested.

Ophthalmoscopically these amblyopic or so-called "neglected eyes" may be entirely normal, or, as Noyes has stated, there may be at times distinct changes in and around the nerve-head and in the macula. Central scotomas and contraction of the visual field are sometimes demonstrable, as the author has shown, and under such circumstances these eyes are not susceptible of improvement in visual acuity.

An amblyopia which removes the stimulus of diplopia to exact convergence may also include cases in which the visual acuity is diminished by refractive differences in the two eyes, one eye being greatly inferior to its fellow by reason of a high degree of hyperopia or myopia, with or without astigmatism, by opacities in the media of one eye (especially corneal opacities), by congenital cataract, and by complete blindness. The failure to recognize diplopia causes the visual axes to vary considerably either toward convergence or divergence, without appreciation of this on the part of the patient. If the eyes are hyperopic, they are apt to converge; if myopic, to diverge. Numerous cases of squint exist without amblyopia, and the refraction of both eyes may be equal.

4. *Disturbances of Innervation and Defective Development of the Fusion Faculty.*—According to Hansen Grut, "convergent strabismus originates and continues as the result of an *innervation* which effects in the interni a shortening exceeding in amount that which is desirable. Divergent strabismus is the expression for a relaxation of convergence-innervation, which permits the eye to take up its anatomic position of rest." According to Priestley Smith, "convergent strabismus is a disorder of innervation in which the visual centers fail to control the act of convergence, which is degraded and becomes automatic. It is excited by the act of accommodation and is excessive because uncontrolled. The failure of control depends largely upon faulty development of the visual apparatus. Hyperopia, when of considerable degree, predisposes to strabismus by demanding an abnormal effort of control. The disorder is confirmed and perpetuated by suppression of the function of the squinting eye."

According to Claud Worth, "when the fusion faculty is fairly well developed, neither hyperopia, anisometropia, nor heterophoria can cause squint. In fact, then, nothing but an actual muscular paralysis can cause an eye to deviate, in which case the resulting diplopia is intolerable. Sometimes, however, owing to a congenital defect, the fusion faculty develops later than it should, or it develops very imperfectly, or it may never develop at all. Then, in this case, there is nothing but the motor co-ordinations to preserve the normal relative directions of the eyes, and anything which disturbs the balance of these co-ordinations will cause a permanent squint. Thus, the essential cause of squint is a defect of the fusion faculty." The provocation in the presence of this fundamental cause to squint may be supplied, he believes, by various conditions—for example, hyperopia, anisometropia, heterophoria, amblyopia of one eye, certain eruptive fevers and infections (whooping-cough, especially if hyperopia in any degree is present), violent mental disturbance, and hereditary influence. The influence of heredity in squint is an important matter, and Mr. Worth believes, and this certainly is in accord with the author's experience, that a history of heredity can be obtained in fully 50 per cent. of the cases. Therefore, it is important carefully to investigate early in life the eyes of children whose parents or grandparents have squinted.

A predisposition to strabismus may arise on account of the size and shape of the eyeball and orbit. A narrow, horizontal diameter of the face might predispose to convergent strabismus, or an unusually broad diameter to divergent strabismus. These conditions may coexist with hyperopia and myopia. A very short eyeball, flattened in its anteroposterior direction, by its greater facility of movement would render convergence easier; the opposite condition—namely, elongation of the anteroposterior axis of the eyeball—would render this movement more difficult. An unusual value of the *angle gamma* might create a disposition to squint by disturbing the relation between convergence and accommodation.

Single Vision in Concomitant Strabismus.—Diplopia is rarely noticed in concomitant convergent strabismus, because

the deviating eye involuntarily suppresses the image, or else has learned to disregard it.

Suppression of the image is not, however, habitually permanent, or suppression does not extend over the whole visual field, and many patients can be made conscious of diplopia if a red glass or cobalt glass is placed before one eye and a prism before the other. When the squint is very large it may be necessary to correct the greater part of it with prisms before diplopia is manifest. If prisms and the red glass fail, Schweigger's test is as follows: A flame is placed to one side of, and behind, the squinting eye, and its image is thrown into this eye with a plane glass held close to it. When the reflex reaches the center of the pupil, the patient sees it and can describe its relation to the image of another flame observed by the fixing eye at a distant point. With high degrees of amblyopia it may be impossible to produce diplopia.

In concomitant divergent squint, especially of low degree, and in the convergent strabismus of myopes diplopia is not uncommon; also in moderate degrees of convergent strabismus and in the residual squint after tenotomy. Referring to the nature of diplopia in concomitant strabismus Claud Worth thus expresses himself: The subject of squint with diplopia sees with his deviating eye a faint eccentrically-placed image of the object to which the fixing eye is directed, and suppresses the image of the object which lies in the axis of the deviating eye—*i. e.*, he sees two images of the same object, but not two different objects.

Sometimes after operation, as was first noticed by Von Graefe, the *diplopia* is anomalous or *paradoxical*, as it is called—that is, there is crossed diplopia with convergent squint. Javal has observed and studied the same phenomenon in strabismic patients upon whom no operation has been performed. It has been explained on the theory that there has been developed in the squinting eye a spot identical with the macula lutea of the straight eye, or that there has been developed what has been named a *vicarious fovea*. According to Tscherning, in certain cases of strabismus a period may be reached after operation when the patient localizes with reference both to the new

and the old fovea, the result being *binocular triplopia*, a name given by Javal to the phenomenon. Verhoeff thinks paradoxical diplopia "is due, not to the development of a new system of corresponding points, but to an absence of any such system whatever, so that when diplopia is produced, each eye localizes its image with regard to itself alone and hence more or less correctly."

Measurement of Strabismus.—1. Squint may be measured approximately by the deviation inward of the pupil of one eye while the other eye fixes an object. The pupil being situated 10.5 mm. in advance of the center of rotation, its deviation inward or outward, measured on a rule, represents the tangent of the angle of the squint. A deviation of 1 mm. represents a squint of 5° . For this purpose an ordinary rule divided into millimeters may be employed, or a specially devised instrument curved to adapt itself to the curve of the eyeball and known as a *strabisometer*.

If diplopia is present, the extent of a squint may be determined by what Swanzy calls the "Method by Tangents," and which he describes as follows:

Upon a wall of the consulting-room, in a horizontal line, and so as to be on a level with the eyes of the patient, who is about 3 meters from the wall, are permanently marked out tangents of angles of 5° each, as seen from the place where the squinting eye is. Exactly opposite to the squinting eye is 0° , while toward the right and left the points are marked up to 45° or more. The flame of a candle being held at 0° , and one eye of the patient being covered with a red glass, he is called on to indicate the position of the image belonging to the squinting eye, and the number on the wall which corresponds to this gives the angle of the strabismus.

Under these circumstances the degree of prism necessary to fuse the double images may be used to measure the squint.

2. *Angular Method.*—The perimeter may be employed to measure squint with reasonable accuracy, although Worth condemns the method because it takes no account of the angle gamma. Landolt thus describes the method:

The deviating eye *R* is placed at the center of the graduated arc of the perimeter *PP*, the arc lying on the plane of the deviation. The patient is then required to fix with *his two eyes* a distant object, *A*, situated at the central radius *RoA*. This is the direction which

the deviating eye should have in the normal condition. The point n , to which the eye in reality is directed, should now be determined; the angle ORn , formed by the deviating visual line n , with the normal line of fixation AoR , is the *angle of the strabismus*. In order to obtain this direction (*i. e.*, the point n at which the eye is directed), it would be necessary only to determine the visual axis. As this is not an easy matter, it is sufficient in practice to be contented with the optical axis; this differs from the former only by the angle gamma, which, in comparison with the large angle of the strabismus, may be neglected. The flame of a candle is moved along the arc of the perimeter until its reflexion is in the center of the pupil. This will occur when the flame is at n . The optical axis has now been found, and the size of the angle of strabismus may be read off.

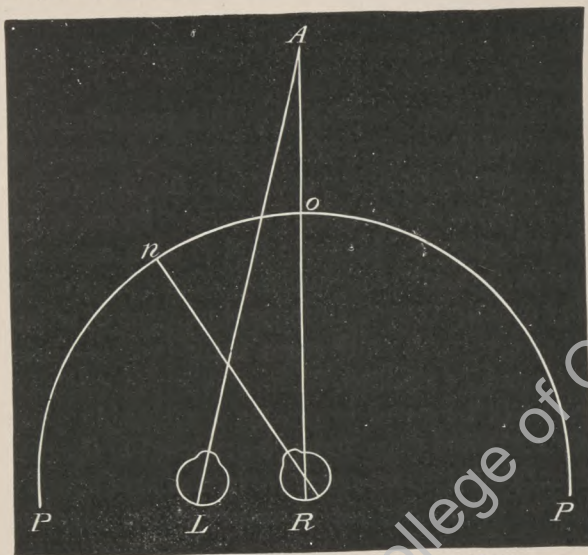

FIG. 205.—Measurement of squint with a perimeter.

Priestley Smith's Tape Method.—This is a very good method, although it is not very readily applied to young children. Worth describes it as follows: "A string 1 meter long has a ring at one end. To the ring is attached a graduated tape. The tape has a weight at its other end. The patient holds the free end of the string against his temple. The surgeon puts the ring on a finger of one of his hands, in which he holds an ophthalmoscope mirror. The tape is allowed to slide between the fingers of the other hand, the weight keeping the tape taut. The patient is first told to fix the mirror, while the light of a lamp is reflected into the fixing eye. The

position of the image of the mirror on the cornea of the fixing eye, is noted. The light from the mirror is now thrown on to the deviating eye, and the patient is directed to look at the surgeon's tape hand. This is moved horizontally till the position of the image of the mirror on the cornea of the squinting eye is similar to that which it formerly occupied on the cornea of the fixing eye. The string keeps the ophthalmoscope hand at 1 meter from the patient's eye. The observer keeps the tape hand as nearly as possible at the same distance from the patient's eye. The graduated scale on the tape, where it slides through the tape hand, shows approximately the angle of the deviation in degrees."

Various forms of "deviometers" have been devised for measuring strabismus, especially by Nelson Black and by C. Worth.

Treatment of Concomitant Strabismus.—*A. Convergent Concomitant Strabismus.*

1. *Spectacle Treatment.*—Glasses which neutralize the refractive error should be ordered for every case of convergent concomitant squint after the use of atropin has thoroughly paralyzed the functions of the ciliary muscle. In the majority of cases the refraction is hyperopic and is often associated with considerable degrees of astigmatism. There is no difficulty in estimating exactly the proper lenses by means of retinoscopy, and if they are persistently worn early enough—before the fifth year—and, in addition, fusion-training is carried on, the strabismus will be cured in a very considerable percentage (variously estimated from 30 to 70 per cent.) of the cases. It is important that this non-operative treatment of squint should be begun as soon after the discovery of the condition as is possible, and glasses may usually be adjusted when the child is three years old; sometimes even earlier.

Prolonged atropinization of both eyes of very young children with squint, in order to remove the abnormal stimulus to convergence which results from overaction of the ciliary muscle, was at one time a much recommended method of treatment. As Worth points out, while it may produce temporary improvement, or even disappearance of the strabismus, it tends to increase the ambyopia of the deviating eye, and is therefore a therapeutic measure to be condemned. He properly recommends atropinization of the fixing eye only, so that

the child shall acquire the habit of using the better (atropinized) eye for distant vision, and the poorer (unatropinized) eye for close vision, and thus avoid amblyopia from disuse. Suitable glasses should be worn. If the visual acuity rises sufficiently, so that the originally deviating eye becomes the squinting eye, the drug must be discontinued, and, if the original condition repeats itself, be used carefully and intermittingly; for example, for a few days during each month (Worth).

2. *Educative Treatment*.—This includes occlusion of the eye by means of a *shade* or *pad*, *bar reading*, *orthoptic training*, and *development of the fusion-sense*.

(a) *Occlusion of the Fixing Eye*.—The sound eye should be covered with a shade or bandage, not so much with the hope of improving the acuity of vision of the deviating eye, but, as Priestley Smith has said, to compel it to use such vision as it has to promote fixation, and to prevent or stop the habit of suppression. If the child wears spectacles, as it should, a blinder of gutta-percha may readily be adjusted on the lens in front of the fixing eye. If the vision of the squinting eye is very imperfect, it is permissible during this treatment to wear the patch on this eye instead of the sound one for a few hours each day, but both eyes should not be allowed to be uncovered at the same time.

(b) *Orthoptic Training*.—This consists of the establishment of diplopia and training the eyes to fuse the double images, and is a method of treatment of squint especially advocated by Javal. It is particularly suited to moderate degrees of strabismus and to instances of residual squint after operation. It requires considerable care and patience properly to carry out the details. In order to educate the fusion faculty the *stereoscope* should be employed. The patient's ametropia having been fully corrected, the exercises may be performed, according to the method given by Landolt, as follows:

In an ordinary box-stereoscope, in the place of "views," two objects of some very simple shape are introduced—for instance, two vertical lines, one above and the other below the same horizontal line. These two lines, which may be brought toward, or

removed farther from, each other at will, are placed at a distance about equal to that between the two eyes. Under such circumstances their fusion into a single vertical line necessitates parallelism of the lines of fixation. This parallelism is generally possible only in the absence of any accommodative effect. Hence the sight-holes of the stereoscope are provided with + 6 D lenses (the length of the ordinary stereoscope being 16 cm.), which permit the subject to see at the distance of the objects without exercise of the accommodation.

The majority of patient's do not succeed in fusing the images when their eyes are directed in a parallel direction. These latter generally show a certain convergence. The patient is then taught to find the distance between the two objects, which is requisite for the fusion of their images. When this is accomplished, the two objects are gradually separated more and more in successive sittings, until fusion is effected without the least convergence.

When binocular vision is obtained, with parallelism of the lines of fixation, which is equivalent to binocular vision at a distance, an attempt should be made to realize it for a point which requires a certain degree of convergence. To provoke a convergence of one meter-angle, the objects are brought together through a distance varying with the base line, the average being about one centimeter. In order to make the patient furnish an amount of accommodation equivalent to this amount of convergence, the strength of the convex lens is diminished one diopter. The trials are continued in this way until the two objects are brought on a vertical line. At this moment they require, for their binocular fixation, a convergence of 6 meter-angles and an accommodation of 6 D. An emmetrope would, therefore, have to remove the glasses from the stereoscope and see with the naked eye; an ametrope would require simply the correction of his refractive defect.

The illumination of the object looked at by the deviating eye may be increased in order to reinforce its visual impressions, as in Landolt's new stereoscope.

If the angle of squint is very great, both eyes cannot look at the same time into an ordinary stereoscope, and therefore a number of excellent instruments have been devised which can be adapted to the angle of squint. Kroll's orthoptic exercises, arranged by Perlia, which consist of colored plates placed in a suitable stereoscope, are useful. In many respects with the instrument devised by Claud Worth, to which he has given the name *amblyoscope*, the most satisfactory results are achieved, and, as this accomplished surgeon's method is now so much employed, the following directions have been written, at the author's request, by Dr. H. Maxwell Langdon, who has devoted much attention to these exercises:

The amblyoscope consists of two tubes, one for either eye, each having its own illumination, which can be increased or lessened so as to equalize the visual impressions in case one eye is amblyopic. An object-slide is placed in the objective end of each tube, and is reflected in a mirror at the bend of the tubes, which is placed at the focal distance of convex lenses fitted in the proximal ends of the tubes, so that no accommodation is necessary. The proximal ends of the tubes are hinged in such a manner that they may be adapted to a convergent strabismus of 60° or a divergent strabismus of 30° .

The child's vision should be tested, if types or other signs cannot be utilized, with small, white ivory balls, each with a diameter varying from $\frac{1}{2}$ inch to $1\frac{1}{2}$ inches. Each eye is tried separately, and the child is required to pick up the ball, which is rolled with a twisting movement. If this test reveals that one eye is amblyopic and possesses one-sixth or less of visual acuity, some form of blinder exercise should be instituted to improve the defective visual acuity (page 683). Preceding the exercises with the amblyoscope, the angle of strabismus should be measured according to the methods elsewhere described, the refractive error having been carefully and fully corrected, and the glasses being in position, and during all of these exercises the glasses must be worn. Amblyoscope training should be begun as soon as the child is old enough to look at ordinary pictures and to talk about them, because deviation yields far more readily to these exercises in young children than in older ones, and, moreover, after the sixth year it is usually practically impossible to make any satisfactory impression upon the defective fusion-faculty. A child of three years is well able to take part in these exercises, especially if they are so conducted that they represent to him a game in which he may readily be interested. Usually one or two sittings a week, each occupying half an hour, are sufficient. The child should be seated on a chair between the surgeon's knees, and the angle of the tubes approximated to the angle of strabismus. Next, the illumination, which may consist of two electric-light bulbs, two lamps, or two candles, equally distant from each tube, are arranged, and an object-slide is placed in each holder. These object-slides should consist of pictures familiar to young children, but the ones used at first should be quite dissimilar; for example, the picture of a bird and the picture of a cage. The child is now required to look into the tubes, and is asked what he sees. If one eye is amblyopic to any considerable degree, it is probable that the image of the object before the better or fixing eye will be the only one which is visible. Hence, the illumination must be altered before the other object-slide can be seen by diminishing the light before the fixing or better eye, and increasing that before the amblyopic or squinting eye, continuing with this regulation of lights until both objects are visible and can be described by the child. This alteration in the lights can be accomplished in various ways; for example, by changing the distance of the lights, as Mr. Worth

686 Movements of the Eyeballs and their Anomalies

suggests, or by adapting to the amblyoscope, as the writer has done, a revolving wheel, which contains smoked lenses of different densities, and which can be turned before the non-amblyopic eye. Each object should be seen clearly, and the exercise should be varied with several pairs of object-slides. Next, the child is required to place one hand on each of the surgeon's knees and to tap that knee on the side on which the picture of the bird is seen. If the angle of the tubes is rapidly altered a position will be found where the slightest movement of the tubes causes the picture of the bird to pass directly through from one side of the picture of the cage to the other. But, after continuing the exercises, the bird apparently will go directly into the cage, indicating that the child is acquiring a certain amount of fusing power. If one object is above the other, this vertical deviation must be overcome by means of prisms suitably

FIG. 206.—The Worth-Black amblyoscope.

placed in the grooved slides back of the focussing lenses. Dr. Nelson M. Black has added a vertical adjustment to the Worth amblyoscope,¹ which simplifies the correction of this deviation (Fig. 206). As soon as the child can easily merge the two objects,

¹ The author uses, with much satisfaction, Dr. A. Maitland Ramsay's (*The Ophthalmoscope*, January, 1905) modification of Worth's amblyoscope, in which totally reflecting prisms are employed instead of mirrors. Back of each picture is placed a small electric lamp, the relative brightness of which can be varied to any desired extent by a shifting key, which increases the resistance for one of the lamps while it diminishes it for the other. The author has slightly modified this instrument by adding to it an arrangement by which prisms to correct vertical deviations may be inserted, and scales which indicate the exact separation of the tubes to suit the interpupillary distance and the degree to which the tubes must be converged or diverged, according to the character and angle of the squint.

more difficult tasks are set, with slides demanding accurate and complete fusion, and by gradually widening the angle of the tube, a range of fusion which varies from 5° to 15° may be acquired by the patient.

Finally, a series of stereoscopic pictures, intended to teach the child the sense of perspective, are employed. During these exercises, by which the fusion-faculty is stimulated and developed, the strabismus may do one of three things: it may disappear after a few days of training; it may gradually lessen; or it may not alter at all, and operative procedures are required to produce parallelism of the visual axes.

These methods to overcome the defective development of the fusion-faculty should be faithfully tried in spite of the trouble which their use entails. Certainly the reestablishment of binocular vision under these circumstances is worth every effort.

(c) *Bar Reading (Controlled Reading of Javal)*.—A pencil, or, as Priestley Smith suggests, a thin strip of metal, is held midway between the eyes and the book which they regard. Reading can then take place without interruption only if both eyes are employed. Priestley Smith describes the exercises as follows: "When the patient's fixing eye reaches that portion of the line which is hidden from it by the bar, he must use his other eye. Then the fixing eye is covered for a moment with a screen. Next, the patient is taught to occlude it for himself by a momentary closure of the lids. Soon he will be able to travel along the line with only a slight hitch where he closes the better eye, and at last he will read smoothly, keeping both eyes open." The method is chiefly effective when practised in conjunction with the use of the shade—that is, the shade covers the fixing eye and it is uncovered only for the purpose of bar reading; and this should be practised as much as possible. Indeed, according to Javal, the exercises must be continued for months, but there seems no doubt that they are efficient aids in the recovery of binocular vision. It need hardly be stated that the exercises are not suited to very young children. They are valuable in the residual squints after operation.

3. *Operative treatment* consists of tenotomy of one or both internal recti, with or without advancement of the externi, or

of bilateral advancement of the externi without tenotomy of the interni (page 817). If possible, operation should not be undertaken until the fusion-faculty has been developed by the exercises already described, and under no circumstances until the refractive error has been fully corrected and glasses have been worn for at least six months. If, in spite of such treatment, the deviation remains constant, operation is necessary, and may be performed if the child has passed the sixth or seventh year. If the exercises have failed to develop the power of binocular fusion, or if these exercises have begun at a time too late to expect this result, it would seem wise, under most circumstances, as E. Jackson insists, to wait until the patient has reached an age when the operation can be performed under local anesthesia and intelligent co-operation secured, to wait, in short, until after the period of rapid growth and development.

Schweigger advises gymnastic exercise of the muscles by alternately turning the eyes to the right and left before operating for squint.

There is much difference of opinion in regard to the operations which should be practised for the relief of convergent strabismus, and each case must be carefully studied before a correct decision can be reached. In general terms the author has secured satisfactory results by proceeding as follows: In small squints (15° to 20°) tenotomy of the internal rectus of the deviating eye, especially if this eye is not seriously amblyopic, will frequently suffice. It is proper to allow a squint of from 3° to 5° to remain after the tenotomy, otherwise divergence may be the ultimate result. If the deviation is greater than 20° , a single tenotomy is rarely sufficient, and what the procedure should be depends upon whether the surgeon deals with a case of *alternating* or *monocular* strabismus. In alternating strabismus, with good vision of each eye, satisfactory results may follow careful tenotomy of each internus. Should this not prove sufficient and should a deviation remain in excess of that which is controlled by glasses and exercises, and should one eye now be constantly preferred for fixation, as sometimes happens, the externus of the deviating eye may

be advanced. If the squint is unilateral, the angle exceeds 30° , and the deviating eye is amblyopic, it is practically always necessary to combine tenotomy with advancement of the external rectus, and sometimes necessary, in addition to the advancement of the external rectus of the deviating eye and tenotomy of its internus, to make a small tenotomy of the internus of the opposite eye. A subsequent tenotomy of the superior rectus is occasionally needed to correct an upward deviation. In marked cases it may be necessary to advance both externi and divide both interni. With Dr. Landolt's method of bilateral free advancement of the external recti to the exclusion of tenotomy of the internal recti the author's experience has as yet been too limited to speak with authority. Certainly it would seem to be an ideal operation, because the rotations of the globe are not limited, and he has seen in Dr. Landolt's clinic the most admirable results achieved by this distinguished surgeon, and is each year more inclined to perform advancements to the exclusion of tenotomies. Free division of the tendinous insertion of the interni and the surrounding capsular attachments is *never advisable*, and almost sure in subsequent years to lead to divergence; indeed, this may be the result of bilateral tenotomies of the interni, even if they are carefully performed. After operation either both eyes should be bandaged, as they must be after advancement until the sutures are removed, or both eyes should be unbandaged and the patient from the first directed to wear his correcting glasses. (For the methods of performing tenotomy and advancement, see page 817).

B. Divergent Concomitant Strabismus.—The treatment of this form of concomitant squint includes the correction of the error of refraction with suitable glasses, training convergence, and operative measures.

(a) *Glasses* which neutralize the refractive error (most commonly myopia or myopic astigmatism) should be adjusted according to the rules which are given in the chapter devoted to the measurement of abnormal refraction. Moderate degrees of divergent deviation may often be favorably influenced by prismatic exercises (see page 698).

(b) *Operative measures* depend entirely upon the degree of the deviation, the vision in the diverging eye, and the cause of the difficulty. When true divergent strabismus exists, it is usually necessary to perform an operation to correct it. This may be either tenotomy of one or both externi, or this operation may be combined with advancement of the internal rectus. Usually advancement of the interni, one or both, according to circumstances, is preferable to tenotomy of the externi; but the latter operation may be needed to secure parallelism of the visual axes. A coexisting vertical deviation should be remedied, and some operators (Hansell and Reber) prefer to make the vertical adjustment before attacking the lateral deviation.

Results of Tenotomy in Convergent Strabismus.—The effect of the operation, if well performed, is to produce parallel visual axes, and thus remove the disfigurement. Properly speaking, a *cure* is obtained only when there is improvement in the vision of the squinting eye and binocular vision is secured. There has been much difference of opinion on this subject, and some authors—for example, Lang and Barrett—have questioned if valuable improvement in the vision of the amblyopic eye ever takes place. Noyes believed that binocular vision was secured in less than 20 per cent. of the cases, even after the most perfectly performed operations and after the patients' eyes had been carefully corrected with glasses and trained by orthoptic exercises. If careful training of the fusion-faculty is begun early and the exercises already described systematically carried out, a far greater success than the one just stated will be obtained. Indeed, as may have been inferred, the necessity for operation, if only the educative treatment of strabismus is begun soon enough, is sure to diminish, but an operation, it is also sure to be followed by far better results than can be achieved in the absence of such training.

It is often difficult to ascertain whether true binocular vision exists, especially in young children, and successful bar reading, usually quoted as a sufficient test, is, according to Priestley Smith, not without its fallacies. This author tests as follows:

Abnormal Balance of the Ocular Muscles 691

A reversible frame carrying red and blue glasses is placed in front of the patient's spectacles, and he is shown, at the reading distance, a card with three discs on a black ground, a white one in the middle, a red one above, and a blue one below. If he can see all three at once and in a line, he is probably using both eyes and fusing the two images of the white disc. If with each eye alone he sees two, but with both eyes three, the proof is fairly positive. The test may be improved by placing a black letter on each disc, which, if the patient has sufficient vision, he should read. The same test with larger objects may be used at longer ranges. The light should be good, but not too strong, and not artificial. Hering's drop-test may also be employed.

Dr. J. A. Lippincott, of Pittsburg, has suggested that the binocular metamorphopsia produced by correcting lenses, and referred to on page 197, may be utilized for testing binocular vision, which is necessarily present if this phenomenon takes place. His method is as follows:

A + 2 cylinder, vertical, is held before one eye, while a 12-inch-square card is placed at the ordinary reading distance and the patient asked to describe which of the two sides is higher. As a control-test the cylinder is now turned with its axis horizontal and the card again viewed. That side which in the first place appeared higher, now seems to be lower than the other.

Spastic Strabismus.—This condition, more properly characterized by the term *convergence cramp*, or *spasm*, is seen in hysteria, and is characterized by convergent squint, limitation of the motility of the external recti, and by homonymous diplopia. It somewhat resembles paralysis of the abducens, for which it may be mistaken, but from which it should be differentiated by a study of the double images. Sometimes this form of strabismus, or rather, convergence spasm, is accompanied with other hysteric manifestations—blepharospasm and ptosis—and may be a symptom of meningitis.

Abnormal Balance of the Ocular Muscles, or Heterophoria (*Latent Deviation*).—This is, as already defined, a dis-

turbance of the normal balance of the external eye muscles, which creates a tendency for the visual lines to depart from parallelism, a tendency which is checked by the habitual desire for binocular vision, or that vision in which the images of an object formed on the retinas of the two eyes make but a single mental impression.

Heterophoria (imbalance, according to Gould) differs from *squint* or *heterotropia* because in the latter the fusion of the images is usually impossible—*i. e.*, binocular single vision is absent—and there is an evident departure of the visual lines from parallelism, which gives rise to the term which designates the condition.

Causes.—Imbalance of the ocular muscles may be due to: (a) weakness of the muscles (properly called insufficiency) of congenital origin, or depending upon a general lack in muscular tone, the result of anemia, nervous exhaustion, pelvic disorders, etc., or malaria, rheumatism, uric acid diathesis, etc., diseases which, however, may also be potent by affecting not the muscles themselves, but their innervation; (b) errors of refraction and disturbance of accommodative efforts (*accommodative heterophoria*); (c) the anatomic arrangement of the parts—for example, faulty attachment of the muscle (*concomitant heterophoria*); (d) excessive action or spasm of opposing and dominating muscles (*spasmodic heterophoria*); (e) disturbances of innervation (*central heterophoria*); and (f) a paretic condition of the muscle (*paretic heterophoria* of Duane).

Varieties.—According to Stevens's nomenclature, if there is a tending of the visual lines in parallelism, the term *orthophoria* is applied; if there is a tending of these lines in some other direction, the term *heterophoria*. *Heterophoria* is divided into: *esophoria*, a tending of the visual lines inward; *exophoria*, a tending of the visual lines outward; *hyperphoria* (right or left), a tending of the right or left visual line in a direction above its fellow. *Cyclophoria*, according to Savage, is a want of equilibrium on the part of the oblique muscles (see also page 77).

Abnormal inward tending of the visual lines may depend upon excessive convergence or deficient divergence, or upon

these conditions combined. Duane¹ describes the signs as follows: If *esophoria* for distance is less than for near, abduction (prism-divergence) not disproportionately low; adduction (prism-convergence) readily performed, *esophoria* marked at the near point and the convergence near point excessive, *convergence-excess* is present. If *esophoria* for distance is much greater than for near, abduction (prism-divergence) disproportionately low or absent, adduction (prism-convergence) normal or subnormal, *esophoria* slight, absent, or replaced by *exophoria* at the near point, and the convergence near point not abnormally close to the nose, *divergence-insufficiency* is present.

Convergence-excess is followed, if of long standing, by divergence-insufficiency, and similarly divergence-insufficiency by convergence-excess. In the *mixed form* thus produced there are marked *esophoria* for near and far, excessive approximation of the convergence near point, and limited, absent, or negative abduction (prism-divergence). Finally, the deviation ceases to be latent, binocular vision is lost, and *esophoria* passes into *esotropia*.

Abnormal outward tending of the visual lines may depend upon deficient convergence or excessive divergence, or upon these conditions combined. Duane records the symptoms as follows: If *exophoria* for distance is slight or absent, abduction (prism-divergence) not very great or even subnormal, adduction (prism-convergence) exceedingly difficult, *exophoria* marked at the near point, and the convergence near point less than three inches and maintained only for a moment, there is *convergence-insufficiency*. Sometimes this may be so great as to constitute a *convergence-paralysis*. If *exophoria* for distance is marked, abduction (prism-divergence) is high, adduction (prism-convergence) normal or not greatly subnormal, and the convergence near point normal, there is *divergence-excess*.

Convergence-insufficiency is followed, if of long standing,

¹ *American Text-book of Diseases of the Eye, Ear, Nose, and Throat*, edited by de Schweinitz and Randall, page 515. The descriptions which follow are condensed from Duane's article.

by divergence-excess, and similarly divergence-excess by convergence-insufficiency. In the *mixed form* thus produced there are marked exophoria for near and far, excessive abduction (prism-divergence), and marked retreat of the convergence near point. Finally, the deviation ceases to be latent, binocular vision is abandoned, and *exophoria* passes into *exotropia*.

If hyperphoria, again to quote Duane, varies noticeably in different directions of the gaze, it is *non-comitant* and is due to underaction or overaction of one or more of the elevators or depressors; it may be due to spasmodic action of these muscles and may spontaneously disappear. If hyperphoria remains the same in all directions of the gaze, it is *comitant*, and may be due to excessive sursumvergence, or more frequently to the same agencies which produce non-comitant hyperphoria which has become comitant.

Whether the hyperphoria is due to overaction or underaction of one or other set of muscles may be determined by examining the rotations of the eyes (page 648). Excessive upward rotation would naturally indicate overaction of the elevators of the hyperphoric eye, and excessive downward rotation overaction of the depressors. Deficient upward or downward rotation would indicate underaction of the vertical muscles, and under these circumstances diplopia is readily elicited, as it is in paretic conditions, by carrying the test-light in the direction of the action of the affected muscle. Hyperphoria usually does not tend to increase, and therefore binocular fixation is usually retained, and it is comparatively rare for *hyperphoria* to pass into *hypertropia*.

Full correction of hyperopia disturbs the relative range of accommodation and convergence and may cause exophoria (convergence-insufficiency—relative insufficiency of the interni, according to Risley). The same condition is seen in myopes who do not use glasses at close ranges and in presbyopes whose reading-glasses are too strong. Suitable glasses, or a modification of the glasses, and sometimes exercises with prisms, will relieve the condition.

Relative Frequency of Heterophoria.—Faulty directing power of the vertical muscles (hyperphoria) is usually stated

to be the least common of these anomalies, but is much more frequent than was once supposed, and, according to Hansell and Reber, will be found in one-third of the cases of refractive anomalies. Many of these hyperphorias, however, are temporary in character and require no treatment except correction of the refraction and any underlying constitutional condition. The power of hyperphoria in causing asthenopic symptoms is of paramount importance, and, according to Stevens, its rôle in disturbing the action of the lateral muscles is significant.

Exophoria is usually stated to be the most common type of muscular imbalance, but Dr. Noyes considers esophoria more frequent than exophoria, the preponderance being 3 to 1, and this certainly is in accord with common experience. Heterophoria may be associated with any type of refractive error.

Difference Between Heterophoria and Heterotropia (Squint).—The essential difference between these two conditions has already been several times defined, and the passage of a heterophoria into a heterotropia has been described. The differential diagnosis should depend upon the results obtained from the application of certain tests. Duane describes these as follows:

"If there is any noticeable deflection behind the screen (page 87), the *screen-test is applied in a second way* or by *binocular uncovering*. This procedure consists in covering the left eye and then uncovering both eyes and noticing the movement that takes place. If, on thus uncovering the left eye, the right eye remains steady and the left moves into position, the patient has binocular fixation, and the deflection was a heterophoria and not a squint. If, however, the right eye should move out of its position and the left eye should move into place, there is a squint and the left is the fixing eye. If neither eye moves, there is a squint and the right is the fixing eye. By repeating this experiment with each eye alternately the examiner can tell whether there is a habitual binocular fixation, an alternating fixation, or a unioocular squint. The diagnosis between the three may be conveniently formulated as follows:

696 Movements of the Eyeballs and their Anomalies

"1. If in binocular uncovering *but one eye moves*, heterophoria and not squint exists.

"2. If either *both eyes move* or, in spite of there being an evident deviation, *both eyes remain steady*, squint exists.

"3. In the latter case, if, when the left eye is uncovered, the eyes behave in the same way as they do when the right eye is uncovered (both alike moving or both alike remaining steady, no matter which eye is uncovered), the squint is *alternating*.

"4. If, when one eye—for instance, the right—is uncovered, both eyes move, and when the other eye (in this case the left) is uncovered both eyes remain steady, the squint is *uniocular* (confined in this case to the left eye)."

Symptoms.—These are usually classified under the general term *muscular asthenopia*, and may be divided into the *ocular* and the *general* symptoms.

To the *first group* belong pain, often over the insertion of the insufficient muscle, and especially marked when the eye is suddenly moved in the direction of its action; blurred vision and imperfect power of working at close ranges; inability to gaze attentively at a stationary object or person even at long ranges, and great discomfort when attempting to watch moving objects; dread of light and blepharospasm, often confined to a few fibers of the orbicularis; and local congestions of the conjunctiva, especially over the affected muscle, and on the margins of the lids. Often there are eccentric poses of the head, distortions of the features, especially wrinkling of the forehead, contractions of the sternocleidomastoid, and tilting of one or other shoulder.

In the *second group* the prominent symptom is *headache*, which may be situated in any portion of the cranium, but which is common in the occiput. The pain may immediately follow the use of the eyes, or be delayed, or come on at a certain hour of the day, or even night. The headache may assume the migrainous type.

Pain in the back, especially between the shoulder-blades, or

precordial pain, is common. Vertigo, generally subjective, is frequent, one variety being characterized by a sense of falling forward when walking in a crowd, associated with confusion of ideas. Drowsiness and, on the other hand, insomnia, may be present, and a variety of general or so-called reflex neuroses.

Chorea, epilepsy, pseudochorea, night-terrors, melancholia, neurasthenia, hysteria, palpitation of the heart, indigestion, constipation, flatulent dyspepsia, and a host of other complaints have been attributed to muscular imbalance, and also to accommodative strain, and under these conditions the eyes should always be examined and the ocular defects corrected. Many instances of remarkable nervous disturbances are associated with heterophoria, especially hyperphoria (as well as with refractive error), and cure will often follow the relief of the ocular difficulty. Unfortunately, the whole matter has not always escaped exaggeration.

Method of Examination.—The method of examining the ocular muscles has been fully described in pages 87-96. Two points deserve reiteration—viz., that a measurement of the relative weakness and power of the muscles is inexact unless this has been made after the refractive error has been corrected, and the muscles have been tested through the correcting lenses; and that the examinations of the muscles should be made both for the *near* and the *far* point,—i. e., at 30 cm. and 6 meters,—the latter being the more important determination.

Treatment.—As Duane has well said, "There must be no attempt to treat an insufficiency simply as an insufficiency, but account must be taken of the complex causes which lie at the root of it."

Strict orthophoria is rare. Small errors of the lateral muscles are often unimportant.

If there is a constitutional disorder or an insufficient nervous tone, this must be treated on general principles. Strychnin or ascending doses of tincture of nux vomica are often efficient. Galvanism may be tried, but it is doubtful if the current reaches the muscle. Large doses of tincture of

hyoscyamin are of distinct advantage in cases of spasmodic heterophoria.

In every case of heterophoria the refractive error should be corrected, according to the rules already laid down. In many instances this alone will suffice to restore the balance and cure the asthenopia. In esophoria of accommodative origin the total amount of the hyperopia and astigmatism should be neutralized with suitable glasses, which are to be worn constantly; in exophoria, especially with insufficiency of convergence, the full correction of the myopia should be ordered. When esophoria exists with myopia and exophoria with hyperopia, this plan must be modified, and an undercorrection of the refractive error prescribed. Convergence-insufficiency caused by glasses of improper strength has been described on page 694.

If the symptoms continue, recourse should be had to *gymnastic exercises with prisms*. The object is to strengthen abduction and adduction. A number of methods are in common use:

1. The patient is instructed to practise fusing the double images produced by viewing a candle-flame situated 6 meters away. Abduction (prism-divergence) and adduction (prism-convergence) are exercised, beginning with the weakest prisms and gradually increasing to the strongest. This plan probably acts, as Maddox suggests, by training the efforts of accommodation and convergence to assume broader relations to each other in their work. It is efficient in selected cases.

2. Rhythmic exercises, contraction and relaxation of the muscle being secured by causing the patient to view a small gas-jet 20 feet distant through *adverse prisms*,¹ which are lowered and raised at regular intervals of five seconds, beginning with weak and gradually going to stronger numbers. This is the method of Dr. G. C. Savage. This author also recommends rhythmic exercises by rotating convex cylinders before the eye for the relief of *cyclophoria*.

¹ "Adverse prisms" is a term used by Maddox, and means one with its apex set in the opposite direction from a "relieving prism"; for example, base out if the interni are to be affected, base in if the externi are to be exercised.

3. The patient is provided with prisms double the primary distant adduction-power. The candle-flame is then slowly carried, while he regards it fixedly and continuously from the near point to the distant point. This is repeated until, without difficulty, he can, through the prisms, secure a single image in all parts of the room. The strength of the "handicap-prisms" should be gradually increased. For esophoria the reverse of the plan is pursued. This is the method advocated by Dr. Gould.

Referring to muscle exercises, Duane states that he regularly employs four, namely : distant exercise with prisms, bases out ; exercise with prisms, bases out, at near points ; exercise with prisms, bases in, at near points, and exercises in converging on a pencil-point (see also page 89). Exercises with prisms, bases out, are followed by most satisfactory results in exophoria, especially in convergence insufficiency, and should always be practised not only at the distance, but, as Duane insists, at the near point. Exercises with prisms, bases in, in esophoria at the distant point, in the author's practice, have not been of any value, but recent experience, based on Duane's advice to use diverging prisms at near points in cases of convergence-excess, indicates that the method may produce good results. The author has failed to observe relief in hyperphoria from prismatic exercises, but Savage's method has received the commendation of many competent observers, and should certainly be tried.

The next method of treatment is the *prescription of prisms*. The action of prisms has been explained (p. 19). Much difference of opinion exists in regard to their therapeutic value. The author believes with Duane that "the employment of prisms in lateral deviations is to be avoided, except as a temporary measure, since prisms, base in, tend to produce convergence-insufficiency, and prisms, base out, convergence-excess, so that in both cases they ultimately increase the deviation which they are designed to correct." Prisms may be ordered when the range of movement is perfect but in an unavailable position. The base of the prism should be placed toward the muscle which is to be aided, and the apex toward the muscle which is to be weakened.

It is usually uncomfortable for the patient to wear more than 4° or 5° constantly—*i. e.*, 2 or $2\frac{1}{2}$ over each eye. This statement, however, admits of many modifications, and often the strength of the prism may be increased much beyond this limit.

In permanent latent deviations of the vertical muscles (right or left hyperphoria) the defect is often quite small, and usually not above 4° or 5° ; hence prisms may readily be ordered for continuous use, and combined with the lenses which correct the refractive error, forming a *prismosphere*. If, for example, there is right hyperphoria of 2° , a 2° prism base down before the right eye corrects the difficulty, or, what is equivalent, the prism may be divided between the two eyes—*i. e.*, 1° base down before the right, and 1° base up before the left. It is safe to correct very trifling errors in the vertical muscles either with prisms or by decentering the correcting lens to an equivalent degree (see page 21), providing these errors are still maintained after continuous use of glasses which neutralize the refractive error.

In esophoria, which is a frequent cause of muscular asthenopia (according to Noyes, the most frequent cause), prisms are often combined with the correcting lenses and worn constantly. For the reasons before stated, the author doubts the value of constant prisms, with rare exceptions, under these conditions.

In exophoria the constant use of prisms is not advisable. On the other hand, they may be a great help in relieving the strain upon convergence by removing the point of intersection of the visual axes farther from the eyes, and for this purpose they are combined with reading-glasses. In high degrees of exophoria, or if there is actual divergence, abductive prisms are of little use; if the deficiency of the directing power is determined to be equivalent to 10° , one-half of this may be corrected—*i. e.*, $2\frac{1}{2}^\circ$ base in over each eye; if it is desired to remove all effort, the faulty tendency is measured in the usual way, and if it is within suitable limits, prisms are ordered, combined with the correcting glasses which neutralize the defect.¹

¹ When a spheric lens is combined with a prism, the deviating effect of the combination is different from that of the prism alone. Mr. Archibald Percival

It has also been suggested to strengthen the muscles by means of *orthoptic exercises*—*i. e.*, by causing them to make forced movement in different directions; by making forced movements of convergence, the patient being required to look at near objects—"thumb exercises"; by requiring the eyes to unite the images of two slightly separated objects. Stereoscopic exercises are also of advantage.

In the event of failure to relieve asthenopic symptoms by the methods thus far described operative procedure may be necessary. This consists of partial, complete, or graduated tenotomy of the antagonistic muscle, or of advancement of the feeble muscle (see chapter on Operation). Whether advancement or tenotomy should be performed depends upon the conditions. Advancement is indicated when it is desired to strengthen a weak muscle, and tenotomy when an over-strong muscle is to be weakened. For example, in exophoria due to convergence-insufficiency advancement of the internus is a more rational procedure than tenotomy of the externus, but if the exophoria depends upon divergence-excess, then tenotomy of the externus is the better operation. The same advice applies to esophoria, convergence-excess indicating tenotomy of the internus, and divergence-insufficiency advancement of the externus. According to circumstances, one or both externi or interni may need readjustment or division. Operations on the vertical muscles must be governed by similar rules. Surgical interference is required only when all other measures have been long and faithfully tried and have failed to give relief. While cases of muscular imbalance, best treated by operative interference, are encountered (aptly called by Risley "absolute insufficiencies," equivalent to the structural and insertional anomalies of Duane), in the opinion of the author they represent a limited proportion of the whole number. Moreover, as our knowledge of the etiology of abnormalities of muscular balance increases and our methods of non-surgical treatment improve, this number grows steadily smaller.

(*Ophthalmic Review*, October, 1891) has constructed elaborate tables which give the deviating effect.

So-called graduated tenotomies and partial tenotomies are performed by some surgeons, and it is asserted that adjustments are exactly made, but in them the author has no faith. It is true that brilliant results have been made and described by experienced operators, but there is no doubt that a good deal of injudicious "snipping of the tendons of the ocular muscles" has been practised.

Nystagmus.—This term is applied to a condition characterized by an involuntary, rapid movement of the eyeballs. The movement may be lateral, vertical, rotary, or mixed—*i. e.*, a compound of two varieties.

The condition may be *congenital* or *acquired*, and is bilateral in the vast majority of cases, although a few instances of unilateral nystagmus have been reported, with the movements usually in the vertical direction. It is possible, however, inasmuch as slight forms of nystagmus are detected only by using the ophthalmoscope and watching the fundus, that some of these supposed unilateral cases have actually been bilateral.

The movement is nearly always in the lateral direction. According to Gowers, the extent varies from 1 to 10 mm., and the frequency from 60 to 200 separate oscillations a minute.

Congenital nystagmus is seen with cases of defective construction of the eyeball—coloboma, microphthalmos, etc. It is also common in albinism. Nystagmus also occurs with opacities of the media, especially when such obstruction to the rays of light has been caused by diseases occurring early in life and in blind eyes.

Hereditary nystagmus, extending through a number of generations, has been described.

Nystagmus may be acquired by the pursuit of certain occupations, especially mining, and is commonly known as *miner's nystagmus*. It generally occurs among those who use a dim light, and whose work necessitates keeping the eyes in an unusual position for many hours together (Snell).

Finally, nystagmus is exceedingly common in diseases of the nervous system, particularly disseminated sclerosis and Friedreich's ataxia. It occurs in many diseases of the brain, and has been noted with great frequency in tumors of the

cerebellum. Head-jerkings, associated with nystagmus, may occur in young children, constituting the so-called spasmus nutans.

Nystagmus has been ascribed to chronic fatigue of the muscles and oscillation of the globe consequent upon the muscular atony, and also to a central origin. In some cases it is probable that both explanations are correct.

Treatment.—If practicable, in cases of nystagmus where there is interference with the reception of perfect retinal images, the best possible vision should be restored by correction of refractive error, by tenotomy, or by iridectomy for new pupil, according to the indications. Very often good results have been noted. If nystagmus is brought about by any occupation, the evident indication is to remove the patient from his surroundings. For central nystagmus from brain or cord disease there is practically no remedy. In some instances of acquired nystagmus benefit has been reported from the local use of eserine and the internal administration of strychnine.

Monocular Diplopia.—This character of diplopia has been explained by one of several conditions: (1) By anomalies of refraction, particularly astigmatism; (2) by opacities in the cornea or lens (see also page 496); (3) by irregular cramp of the ciliary muscle; (4) by complete or partial constriction of the eyelids, by which they are made to impinge on the cornea (G. J. Bull); (5) by hysteria or allied functional nervous disturbance; (6) by organic disease of the brain or its membranes, associated with abducens paralysis (Gunn and Anderson); (7) by simulation, the symptom being an invention of the patient for the purpose of magnifying the result of injuries.

CHAPTER XX.

DISEASES OF THE LACRIMAL APPARATUS.

DISEASES of the lacrimal structures naturally divide themselves into those which have their seat in the lacrimal glands and those which affect the drainage system—*i. e.*, the puncta, canaliculi, lacrimal sac, and nasal duct.

Dacryo-adenitis.—This is an inflammation of the lacrimal gland, a comparatively rare affection, which may be *acute* or *chronic*, *suppurative* or *non-suppurative*.

Non-suppurative dacryo-adenitis, on account of its analogy to bilateral parotitis, has been called *mumps of the lacrimal gland* (Hirschberg). It may be caused by influenza, small-pox, leukocythemia, and mumps. Tubercular dacryo-adenitis is rare, according to Stieren, who reports an example of this affection, only 12 cases being on record. The unilateral chronic form of inflammation of the lacrimal gland is more common, and has been observed in scrofulous subjects, and may be caused by an injury or follow diseases of the conjunctiva and cornea.

If the gland is chronically enlarged, palpation will reveal its lobulated border; if the inflammation is acute, there are pain, tenderness, and swelling at the upper and outer part of the eyelid, with chemosis of the conjunctiva. This may go on to suppuration, and the abscess usually points upon the skin, but occasionally through the conjunctiva. Acute dacryocystitis may result from infections from the conjunctiva, from infectious diseases, and from injury. *Metastatic dacryocystitis* in the subjects of gonorrhea has been described.

Treatment.—Warm applications and poultices to relieve pain are needed, and at the first appearance of pus an incision should be made either through the integument parallel to the eyebrow, or through the conjunctiva. If induration of the gland occurs, this is to be treated locally with iodine or iodide of cadmium ointment.

Spontaneous Prolapse of the Lacrimal Gland 705

Hypertrophy of the lacrimal gland has been observed at birth, but usually is seen in later years, and consists in an indurated lobulated tumor having its situation in the upper and outer part of the orbit.

Atrophy of the lacrimal gland, as the result of xerophthalmos, has been described.

Spontaneous prolapse of the lacrimal gland appears in the form of a soft movable tumor under the upper eyelid, and has been several times reported. Hypertrophy and prolapse or prominence of the palpebral portion of the lacrimal gland may occur in various corneal and conjunctival inflammations, and is evident on everting the upper lid.

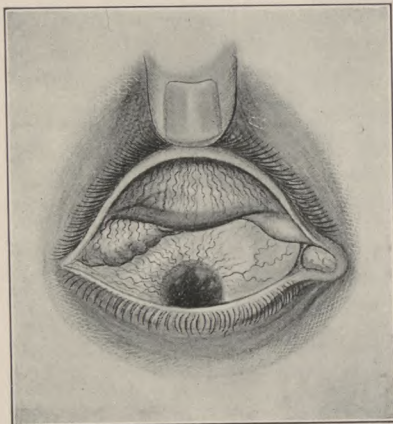

FIG. 207.—Enlargement and prolapse of the palpebral portion of the lacrimal gland in an eye with kerato-iritis.

The **treatment** consists of extirpation of the prolapsed organ.

Traumatic Dislocation of the Lacrimal Gland.—

This is a rare accident, and occurs most frequently in young children (Villard), but also in adults (E. Jackson). Usually the gland prolapses through a wound in the upper lid, inflicted with some sharp implement. If the gland can be returned to its place and the wound sutured, this procedure is preferable to excision, which, however, may be necessary if infection occurs.

Fistula of the Lacrimal Gland.—This may remain on account of the rupture of an abscess, but has also been recorded as a congenital defect. When it is the latter, the orifice has been seen at the outer third of the upper lid, and in one case was surrounded by a tuft of hair.

The fistula may be closed by repeated cauterization or by a plastic operation; in the event of the failure of these measures, extirpation of the gland is indicated.

Syphilis of the Lacrimal Gland.—The lacrimal gland is singularly free from syphilitic affections, but specific induration and inflammation have been described, and in any instance of unaccounted hypertrophy of this gland, careful antisyphilitic treatment should be undertaken before resorting to surgical measures.

Dacryops.—This affection, often classified with diseases of the conjunctiva, is caused by a cystic distention of one of the gland-ducts, and appears in the form of a bluish, translucent swelling beneath the conjunctiva at its upper and outer part. If the mouth of the excretory duct is not occluded, pressure upon the tumor causes a few drops of liquid to escape.

Treatment.—Incision of the walls of the cyst causes it to collapse. The wound should be opened from time to time in order to prevent too rapid cicatrization.

Tumors of the Lacrimal Gland.—Adenoma, fibroma, myxoma, adeno-angioma, epithelioma, carcinoma, osteochondroma, lymphoma, cylindroma, and sarcoma occur. Tubercle, in the form of a small almond-shaped tumor, has also been reported in this region. Cysts and concretions (dacryoliths) occur. The concretions are contained in the excretory ducts, and are composed of concentric, chalky masses (Levi). According to Warthin, the majority of lacrimal tumors are, most probably, mixed tumors of endothelial origin, similar to those of the parotid and submaxillary glands. They tend to form cartilaginous, hyaline, and myxomatous tissue, and their malignancy is relatively slight. F. H. Verhoeff believes, however, that mixed tumors of the lacrimal gland are essentially epiblastic in origin, that they are dangerous to sight and to life, and that they should be extirpated as soon as possible.

Anomalies of the Puncta Lachrymalia and Canaliculi.—1. **Congenital Anomalies.**—Double puncta lachrymalia and canaliculi have been observed as congenital anomalies. There may be congenital absence of these structures, or the lacrimal points may be wanting and the canals may be represented by furrows along the edge of the lid.

2. **Acquired Anomalies.**—The slightest change in the natural relation of the lower punctum to the eye, against which it is directed backward, causes *epiphora*, or an overflow of tears.

The most fruitful sources of such abnormal relationship are the various chronic inflammations of the lid and conjunctiva—blepharitis, granular conjunctivitis, and ectropion—and facial palsy and wounds of this region. In facial palsy, watering of the eye is sometimes an early symptom, and is caused partly by the loss of the compressing power of the lid, especially in the fibers of Horner's muscle, and partly by the falling away of the punctum. An overflow of tears may follow an abnormal position or enlargement of the caruncle. All these conditions, then, cause a *malposition* of the *punctum lachrymale*.

Epiphora is also caused by a sty or tumor of the lid near the punctum, or, if the canaliculus is closed, by the presence of a foreign body, usually a cilium; by a mass of fungus (*leptothrix*) which, by becoming calcified, may form a so-called *tear-stone*, or even by a *polyp*. In like manner chronic conjunctivitis and marginal blepharitis may close either the lacrimal point or the canaliculus. These affections, then, are included under the terms *stenosis* of the *punctum lachrymale* and *obstruction* of the *canaliculus*.

Treatment.—In cases of epiphora without disease of the lacrimal sac or stricture of the nasal duct a simple slitting of the canaliculus is usually sufficient. If a foreign body is present, this should be removed.

In some cases of epiphora which seem to depend simply upon closure of the lacrimal point this may be opened by means of a gold or silver pin or a *dilator*, which is pushed along the canaliculus. Afterward the permeability of the lacrimal duct may be tested by inserting the point of an

Anel syringe and injecting boric acid solution and observing whether it passes freely into the nose. This very simple procedure will often afford great relief without the necessity of either slitting the canaliculus or dilating the duct. If the epiphora has been caused by facial palsy, the treatment advised does not apply.

Anomalies of the Lacrimal Sac and Nasal Duct.—

1. **Dacryocystitis.**—The symptom in affections of the lacrimal sac and nasal duct which is always present is epiphora; the eye swims in tears, and these are excited to overflow by exposure to dust, cold, or wind; the caruncle and plica are swollen; the neighboring conjunctiva is hyperemic and injected (*lacrima conjunctivitis*); the skin is macerated, and the margins of the lid, especially toward the nose, show signs of blepharitis.



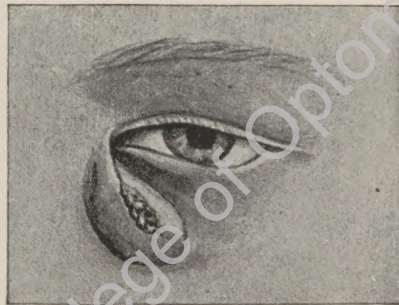

FIG. 208.—Phlegmonous dacryocystitis; pouting granulations surround the fistulous orifice (from a patient in the Children's Hospital).

Usually there is slight distention over the region of the lacrimal sac (*mucocoele*, *lacrima tumor*), and pressure upon this expresses through the puncta the retained fluid, which is a clear or semitransparent viscid mucus (*dacryocystitis catarhalis*), or turbid from mixture with purulent material (*dacryocystitis blennorrhoea*).

This *chronic* distention of the lacrimal sac is liable to develop into a suppurative inflammation producing *acute dacryocystitis*, which may be preceded by fever and chill; the lids and region of the nose become tense and tender to the touch, and a red

and brawny swelling resembling erysipelas, for which it not infrequently has been mistaken, overspreads the region.

When there is added to disease of the sac a phlegmonous inflammation of the cellular tissue (*dacryocystitis phlegmonosa*) which surrounds it, the pus burrows in front of the sac, forms pouches in the connective tissue, and in most instances the *lacrimal abscess* thus formed points below the *tendo oculi*. If unmolested, the abscess ruptures externally with the formation of a fistulous opening into the sac, the mouth of which is surrounded by pouting granulations (Fig. 208).

2. Prelacrimal Sac Abscess.—This consists of a swelling above the internal palpebral ligament and a little external to the region of the lacrimal sac, associated with a fistulous opening, from which pus flows, having no connection with the sac itself. It may be caused by a blow at the inner angle of the eye and may be associated with caries and perforation of the lacrimal bone (Bull). The same condition appears without injury in children who are the subjects of hereditary syphilis.

The condition is to be distinguished from a true lacrimal abscess by the fact that there is no interference with the passage of tears from the conjunctiva into the sac, and by the absence of acute inflammation. *Prelacrimal sac cysts* are described, and small tumors may appear in this region. One removed and examined by the author had all the histologic appearances of tubercle.

The *treatment* is that of an abscess, together with such constitutional measures as may be indicated by the dyscrasia of which the patient is the subject.

3. Fistula of the Lacrimal Sac.—This occasionally has been observed as a congenital anomaly, and may be present on only one side or on both sides. The opening is usually directly under the internal palpebral ligament.

Generally a fistulous opening into the sac is caused by the *rupture of a lacrimal abscess*, but it may result from a carious condition of the upper canine teeth. The opening may appear about one centimeter below the punctum, but also in various spots along a line which runs outward, parallel to the lower orbital border.

It usually communicates with the sac, but in rare instances the opening may lead into the lower canal only, the sac above being shrunken. Pus and mucopus, and later tears, which should descend into the duct, exude from the opening, which for a long time persists as a fine orifice, at the mouth of which appears a drop of clear fluid. This is the so-called *capillary fistula*.

The condition is to be differentiated from a *buccal fistula* below the margin of the orbit, by observing that in the latter the situation is never accurately at the orbital margin, that a sound never passes upward but only downward, laterally, or posteriorly, and that the secretion is always purulent.

4. Obstruction of the Nasal Duct.—This generally antedates the affection of the sac. It may be situated at any part, but selects by preference the point at which the nasal duct enters into the sac, or the lower end where it passes into the nasal chamber.

In the early stages of catarrhal dacryocystitis there probably is no true stricture of the duct, but the flow from the sac into the nose is prevented by swelling of the mucous tissue; later, and in other instances, dense cicatricial strictures occur.

Cause of Disease of the Lacrimal Sac and Nasal Duct.—

Disease of the lacrimal sac is rarely primary. In young infants dacryocystitis, often double, is not infrequently seen—*lacrimal blennorrhoea of infants*. Donald Gunn thinks that the cause of mucocele found at birth of children, becoming afterward dacryocystitis, depends upon a dilated duct, the dilatation being brought about during fetal life by obstruction at the lower end, depending, for example, upon some developmental fault. Rochon-Duvignaud has shown microscopically that there may be an occasional congenital obstruction at the lower end of the nasal duct.

Both a local and a general disposition to tear-duct troubles has been assumed by some authors, and by others, for example, Haab, hereditary predisposition has been given etiologic prominence. The female sex suffers more frequently than the male, and the left tear-duct is more often diseased than the right (Cahn).

Cause of Disease of Lacrimal Sac and Nasal Duct 711

In the majority of cases blennorrhea of the sac is caused by a retention of the secretion from stricture or obstruction in the nasal duct, and the participation of the lining of the sac in an inflammation of the nasopharynx. In other instances strictures result from, rather than cause, the blennorrhea. A proper appreciation of the pathologic conditions of the nasal mucous membrane in relation to diseases of the lacrimal apparatus is of the utmost importance, and in nearly every case of disease of the lacrimal sac and of the lacrimonasal duct morbid conditions of the nasal chambers and of the nasopharynx are present, especially tumefaction of the mucous membrane, hypertrophy, and abnormal position of the turbinate bones, strictures after nasal ulcers, and caries of the nasal bones.

Although it might seem natural that conjunctivitis, and especially purulent conjunctivitis, should cause lacrimal disease, this is by no means frequently the case. Conjunctivitis and blepharitis, so often accompanying disorders, follow, rather than cause, the lacrimal affection.

Obstruction of the duct and disease of the sac are sequels of measles, scarlet fever, and especially small-pox, because these exanthems are accompanied by inflammation of the nasal mucous membrane.

Periostitis and caries of the lacrimal bone, the result of syphilis, are important causes. Gummy growths may block the sac and go on to rapid suppuration.

The relation between asymmetry of the face and disease of the lacrimonasal duct deserves mention; indeed, Hasner assumed that a local disposition to these disorders depended upon this asymmetry. Traumatism accounts for certain cases. Most impermeable obstructions follow injuries and the rough use of bougies. Stoppage of the lacrimonasal duct may be caused by pressure from neighboring tumors—for example, in the antrum of Highmore, and by foreign bodies lodged in the lower lacrimal canal and in the nasal chambers. *Actinomyces* of this region has been reported (von Schroeder).

Fistulas, especially those seen in infants, often arise from disease of the bone, which in turn is the result of inherited syphilis.

Prognosis in Lacrimal Disease.—The well-known fact that under the most skilful treatment affections of the tear-passages often resist healing, renders a guarded prognosis necessary. This depends entirely upon the condition of the nasal chambers, the duration of the malady, the permeability of the stricture, and the cause of the trouble. When the latter is the result of injury, the prognosis becomes especially grave, and the malady may be irremediable.

Character of the Lacrimal Secretion under Pathologic Conditions.—The lacrimal sac is a reservoir for the fluid secreted by the conjunctiva, and this fluid is more or less loaded with micro-organisms. The streptococcus pyogenes, pneumococcus, and other pathogenic organisms are always present in dacryocystitis. If the cornea is abraded, or if a solution of continuity in this membrane is necessitated by an operation, the presence of these organisms in the fluid becomes a serious complication. They may turn a simple abrasion into a sloughing ulcer or an aggravated hypopyonkeratitis. They may prevent the healing of an ordinary keratitis, and finally they may inoculate an operative wound and defeat the object of the operation. For this reason it is most important that in any of the three conditions just quoted the permeability of the nasal duct should be ascertained. If it is strictured, it should be opened, and the walls of the lacrimal sac, if inflamed, brought to a healthy condition as speedily as possible, or the sac should be extirpated. The importance of this relation of the lacrimal apparatus to diseases of the cornea and to the prognosis of cataract operations has been elsewhere described.

Treatment of Diseases of the Lacrimal Sac and Duct.—Conservative measures should always be tried first—viz., intranasal treatment, massage over the sac while the inner canthus is kept filled with an antiseptic liquid, and dilatation of the punctum and irrigation of the sac. Many cases of simple epiphora are due to ametropia and heterophoria and even to various nervous diseases,—for example, tabes dorsalis and neurasthenia,—hence operative interference is to be deprecated unless the exact cause of the condition is ascertained. Epiph-

Treatment of Diseases of Lacrimal Sac and Duct 713

ora may be an early sign of exophthalmic goiter (Berger, J. T. Carpenter).

In organic cases, usually, the following procedures are recommended: slitting the canaliculus, introducing a probe into the nasal duct, and syringing the sac and nasolacrimal duct; or, in the presence of proper indications, excision of the lacrimal sac. The method of slitting the canaliculus and the introduction of a probe are described on page 826.

After the canaliculus has been dilated or incised, the duct and the sac should be washed out thoroughly with some antiseptic fluid—a saturated solution of boric acid or a 1 : 5000 solution of bichlorid of mercury, or formaldehyd 1 : 3000, or permanganate of potassium 1 : 5000, or protargol or argyrol, 5 to 10 per cent. Argonin, 2 to 4 per cent., has been recommended.

Some surgeons, as a rule, split the upper canaliculus, although the usual practice is to approach by means of the lower passage. If there is much distention of the sac, it has been suggested to enter the upper passage and incise both this and the wall of the sac.

In making use of probes, it is advisable to begin the first trial with a No. 1 conical probe (Bowman's or Williams'); if this fails, a smaller one may be tried. Either rapid or gradual dilatation is employed, the latter being the preferable method. Undue efforts should never be used, as it is extremely easy to make a false passage and perforate the delicate structure of the lacrimal bone, while roughness in the use of probes, by scraping off the mucous membrane, may cause the most impermeable type of stricture. Often it is not necessary to use probes at all, but simply by means of a syringe introduced into the mouth of the sac to medicate the inflamed tissue, which, as before stated, sometimes causes occlusion by swelling, without the actual presence of a cicatricial stricture.

Sounds should be used at first every second or third day, but as the case progresses longer intervals may elapse. Large probes (4 mm. in diameter) are advocated by Theobald and Snell, but, in the author's experience, are not only unnecessary, but often harmful.

If a lacrimal abscess supervenes and is seen early, the canaliculus should at once be slit and, if possible, the secretion evacuated with retention of the passage into the nose. Frequently the pain and swelling are such as to render this impossible, and the opening must be made upon the face, about 1 cm. below the palpebral tendon, cutting downward and outward. The cavity should then be thoroughly cureted, packed with gauze, and allowed to heal gradually from the bottom.

An excellent practice is to use hot compresses over the swelling, preferably of carbolized water, at a temperature of 120° F., frequently changed and applied for five or ten minutes at a time. Later the passage into the nose may be rendered patulous with probes, in the manner already described. The practice of introducing a lead or silver style the author has abandoned. The passage of bougies of gelatin impregnated with 30 to 50 per cent. of protargol has been recommended (Antonelli).

Swelling over and around the lacrimal sac, together with fistulous communication into it, occasionally will subside under the judicious use of a compressing bandage.

The great difficulty that is sometimes experienced in keeping the canaliculus open has led to the employment of *electrolysis*. This is applied to the canaliculus by means of a probe fitted in a handle and connected with the negative pole of a battery, the positive electrode being placed on the back of the neck. The *séance* should last about half a minute with a current of 2 milliamperes.

In addition to the local measures already mentioned for the purpose of producing healing in cases of lacrimal disease associated with a catarrhal condition of the passages, solutions of nitrate of silver, salicylic acid, iodoform, aristol, creolin (1 per cent.), and blue pyoktanin (1 : 1000) have been advocated.

In acute inflammation with abscess formation, quinin, and iron in the form of Basham's mixture, are indicated; in syphilis, with disease of the bone and gummy deposit, the usual drugs should be exhibited; in struma, cod-liver oil, hypophosphites,

Treatment of Diseases of Lacrimal Sac and Duct 715

and iron, in the form of the syrup of the iodid, are the most trustworthy remedies.

Scrupulous attention to the nose and the nasopharynx is necessary, and any local lesions which present themselves must be treated. In the absence of a special line of practice for this region excellent results follow a simple spraying of the parts with Dobell's solution or peroxid of hydrogen, one-third, water, two-thirds, while carrying on the regulation measures for the relief of the lacrimal disorder. If there is decided disease of the region, the proper treatment of the part with the view to removing diseased structures should be undertaken.

Occasionally it will happen that although a duct has been thoroughly opened, the probe passes readily and the liquid used in the syringe flows freely from the nose, the epiphora continues, and the eye fairly swims in tears. Under such circumstances a probe should be passed into the nose and the entrance of the duct into the inferior meatus properly exposed by means of a nasal speculum. Quite often it will be seen that a thickening of the duct-entrance, or perhaps a valve-like flap of mucous membrane, occludes the passage. This is pushed aside by the probe or forced aside by the liquid when it is injected, but entirely stops the flow of the tears. This simple precaution will sometimes lead to the discovery of the cause of failure to relieve cases which have stubbornly resisted treatment.

If a fistula remains, this may sometimes be healed, as already stated, by compression. In the event of failure, freshening of the edges and the galvanocautery may be tried, the surrounding pouting granulations being removed by scraping. The capillary fistulas are productive of no inconvenience and may be allowed to remain undisturbed.

Extirpation of the lacrimal sac is indicated, and usually yields good results in many cases of chronic dacryocystitis. It may be employed if conservative and ordinary surgical measures have failed, if the patient cannot or will not devote sufficient time to treatment, if there is an impassible stricture, if an operation on the eyeball is speedily necessary, if there is a

serpiginous ulcer of the cornea (Kuhnt), and in cases of caries of the lacrimal bone. The operation is further indicated in those whose occupation exposes them to corneal injury (Axenfeld), and in insane patients. The operation is so satisfactory in its results that, in the author's opinion, it should in large measure replace the use of probes and the other measures which have been described. If, subsequently, the epiphora is annoying, *extirpation of the lacrimal gland* has been performed, and is especially advocated by C. R. Holmes. In place of complete excision, removal of the palpebral gland may be tried. (For methods of operating, see page 828.) Usually, however, as the conjunctiva resumes its normal condition, the epiphora, under ordinary conditions at least, ceases to be annoying, and often disappears.

CHAPTER XXI.

DISEASES OF THE ORBIT.

Congenital Anomalies.—*Anophthalmos*, or complete absence of one or both eyes, is an affection which, like the other congenital anomalies, is more frequently observed to be double than one-sided. A child born without eyes may be healthy and well developed in other respects, or may be the subject of additional congenital deformities. The palpebral fissures are small, the lids usually deficient in size, sunken, and upon their separation the empty orbit without trace of the globe is revealed. Sometimes, however, careful dissection will reveal a rudimentary eyeball at the apex of the orbit.

The most reasonable explanation of this anomaly is that no primary optic vesicle has budded out from the anterior primary encephalic vesicle, or that, having budded out, it has failed to form a secondary optic vesicle.

Microphthalmos and *megalophthalmos* are anomalies of the globe to which reference has been made. Sometimes *cysts* of bluish hue are connected with rudimentary eyes, the cyst being evident in the lower part of the orbit or the lower lid—*orbito-palpebral cyst*. Zentmayer and Goldberg have found retinal elements in a cyst of this character.

Cyclopia is a congenital malformation characterized by a fusion of the orbits and the two eyes in the middle of the face, so that there is only one eye situated in the place normally occupied by the root of the nose.

General Symptoms of Orbital Disease.—Two symptoms are so constantly present that they may be said to be essential to the clinical picture of most of the affections of the orbit:

1. *Proptosis* or *Exophthalmos*.—This consists of more or less protrusion and displacement of the globe.

2. *Immobility of the Eyeball*.—This may be complete or partial, and, if vision is unaffected, the limitation of the movements of the eye is associated with diplopia. Complete im-

mobility may be differentiated from a similar condition due to palsy of all external ocular muscles (ophthalmoplegia externa) by the absence of ptosis (Noyes).

The following signs may also be associated with orbital disease :

(a) *Chemosis of the conjunctiva*, either universal or else localized upon a special portion of the globe, indicating the neighborhood of the diseased area.

(b) *Redness, swelling, and edema* of the eyelids, especially in the inflammatory affection of the cellular tissue of the orbit.

(c) *Pain*, most noticeable when the patient attempts to move the eye, or when the surgeon palpates the globe and presses it inward. In addition to the pain in the orbit itself, *frontal headache* is a common symptom, especially when the frontal sinus is involved, and *tenderness on pressure* along the margin of the orbit and accessible portions of its walls is one sign of disease of the periosteum.

(d) *Fluctuation* occurs, but not constantly, when an abscess of the orbit has formed.

(e) *Disturbance of Vision*.—In some cases of orbital diseases there is no disturbance of vision; in others there may be marked changes in the eye-ground—papillitis, atrophy, hemorrhages, and vasculitis.

Periostitis.—Periostitis of the orbit is both *acute* and *chronic*, and in the acute type appears either as a *localized* affection or as a *diffuse* suppurative process.

The **symptoms** of acute localized periostitis are pain, tenderness over the seat of the disease, usually the margin of the orbit, injection and chemosis of the conjunctiva, and some swelling of the lids and protrusion of the ball. In the diffuse variety of the disease all the foregoing symptoms are much aggravated, and there may be, in addition, fever, general headache, delirium, and stupor. In such a case the differential diagnosis between it and an orbital cellulitis becomes extremely difficult. In fact, the cellular tissue is associated with the periosteum in the inflammation.

In chronic periostitis there are deep-seated pain, often worse

at night, tenderness on pressing the eyeball backward, thickening of the tissue beneath the orbital margin, and swelling of the lids and conjunctiva, although the latter symptoms, together with proptosis, may be absent.

According to Mracek, syphilitic periostitis most frequently attacks the orbital margins, and may occur in a *gummatous* or a *sclerosing* form. It less commonly involves the orbital walls behind Tenon's capsule, and is then generally gummatous in type. The site is usually in the upper or outer wall, and the disease causes trigeminal neuralgia, worse at night, and restriction in the mobility of the globe, with squint and diplopia. Optic neuritis may occur.

Causes.—The causes of periostitis, especially of the chronic form, in addition to syphilis, in which disease it is sometimes a secondary, but more often a late, manifestation, are rheumatism, scrofula, and injuries.

The **prognosis** depends upon the type of the disease. If localized, this is favorable; if diffuse and suppurative, not only may extensive implication of the tissues surrounding the globe leave permanent disabilities and deformities (exophthalmos, muscle palsy, optic-nerve atrophy, necrosis), but the inflammation may extend to the meninges of the brain and cause death.

Chronic periostitis may last for months, and in any type fistulas, necrosis, and caries of the bone are the common result. Periostitis due to syphilis presents the most favorable prognosis.

Treatment.—The constitutional treatment depends upon the cause, and includes the iodids and salicylates in rheumatic cases, and the free use of mercurials and iodid of potassium in syphilitic cases. Scrofulous patients should be given suitable remedies.

The surgical treatment of acute periostitis consists in an incision into the affected area and evacuation of the pus; in short, the treatment is the same as that applied to acute periosteal disease elsewhere located.

Caries and Necrosis.—Caries is prone to attack the margin of the orbit, especially the lower and outer part, and

may be due to syphilis or scrofula. An injury often is the exciting cause in scrofulous cases.

The **symptoms** of periostitis are present, suppuration develops, the abscess comes to the surface through the lid over the diseased area, rupture occurs, with the discharge of pus, a fistula forms, surrounded by granulations, and through this a probe will detect the softened bone. Very decided deformity of the lid may be occasioned, most commonly in the form of an ectropion (compare Figs. 85 and 88).

Caries of the orbit is most common in children, and, as has been pointed out, selects the margin of the orbit for its site, although it may occur in the roof, in which case it becomes a complication endangering life, owing to the proximity of the brain. The inflammation may spread to the orbital tissues and cause exophthalmos and neuroretinitis.

Necrosis of the orbit is much less common, and its immediate cause is an osteitis occurring as a consequence of acute periostitis. A fragment of bone completely separated by a fracture from the periosteal surroundings would probably undergo necrosis, and the rough use of probes may cause mortification of the delicate lacrimal bone. Necrosis, unlike caries, is more common in adults.

Treatment.—This consists of the remedies recommended in the treatment of periostitis, and, as caries is a very chronic affection and most common in strumous subjects, cod-liver oil, phosphates, and iodid of iron should be included in the constitutional measures, and should be exhibited for long periods of time.

The local treatment during the early ulcerative stage of caries consists of evacuation of foci of suppuration, careful cleansing with antiseptic solutions, and drainage. Considerable caution is necessary before resorting to the removal of the diseased bone with a gouge, because the process is essentially chronic and may be aggravated by the manipulations of the instrument; but roughened bone should be scraped with a sharp spoon and the diseased portions thoroughly removed. If the roof of the orbit is affected, great care is necessary lest the cranial cavity be penetrated. If a piece of

the orbital wall has undergone necrosis, this should be removed when it has become loose or detached.

Cellulitis (*Phlegmon of the Orbit*).—Under this term are included several varieties of inflammations of the cellulofatty tissue of the orbit. Thus the inflammation may be acute, subacute, or chronic, unilateral or bilateral, and finally it may undergo resolution, or, as more commonly is the case, terminate in suppuration.

In the *mild* form, the *symptoms* are dull pain, swelling of the lids, slight exophthalmos and diplopia, without inflammatory symptoms and without constitutional disturbance.

In the *acute* phlegmonous variety of the disease there are chills, fever, deep-seated pain, most marked upon attempting to move the eyes, general headache, exophthalmos, limitation in the movements of the eye (which may become entirely fixed), and swelling and edema of the lids, together with hyperemia and chemosis of the conjunctiva. The last two symptoms are so severe at times as to give at first sight the general impression of a violent attack of purulent conjunctivitis (Fig. 209).

In the earlier stages vision is not usually affected, but later there may be optic neuritis followed by atrophy, dilatation of the pupil, anesthesia, and even ulceration of the cornea, and, indeed, in severe cases the eyeball may suppurate. In certain types of orbital cellulitis, extensive intra-ocular changes occur, with hemorrhages and vascular alterations, due to compression of the central vessels of the retina producing stoppage of the circulation and edema and exudation into the retina (Knapp). Fluctuation finally develops, and pointing usually occurs below the inner portion of the supra-orbital ridge.

The symptoms of *chronic* abscess are much less violent and distinctive than those just described. They may, indeed, be mistaken for other morbid conditions, especially as the abscess is commonly associated with diseased bone or periosteum in scrofulous subjects, or may occur in them from an injury or the presence of a foreign body.

Causes.—The causes of orbital cellulitis are various. It may be traumatic or idiopathic in origin and may be due to

exposure to cold ; it may follow in the wake of scarlatina, typhoid fever, or influenza ; or it may be the result of a meningitis. The most violent types of orbital cellulitis occur with facial erysipelas. In these instances the affection is usually double. The extension of inflammation from diseased teeth or suppuration in the ethmoid cells, sphenoid or antrum of Highmore may cause the affection. Finally, a certain number of cases are



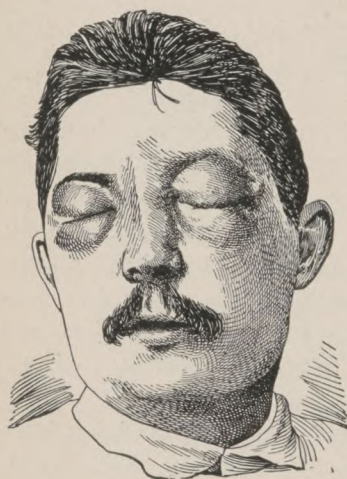

FIG. 209.—From a photograph of a patient in the Philadelphia Hospital suffering from double orbital cellulitis the result of erysipelas.

metastatic, and develop in the course of pyemia, especially puerperal septicemia. The association of orbital cellulitis with periostitis has already been referred to, and a certain amount of cellulitis occurs whenever there is a general inflammation of the globe.

Progress and Prognosis.—

In mild cases the prognosis is favorable ; in severe cases, very unfavorable ; and in double cases, especially those which have originated under the influence of erysipelas, usually fatal. Although the pus may make its exit through the conjunctiva, it may also pass backward through the sphenoid fissure. In pyemic cases, and, indeed, in the course of any severe inflammation of the cellulofatty tissue of the orbit, *phlebitis of the orbital veins* may become a complication and extend to the cavernous sinus, leading to a fatal termination. If the disease passes to the cavernous sinus upon the opposite side, the other eye also becomes involved and exophthalmos is evident.

In making up a prognosis it is necessary to consider the effect of the disease upon the eye-sight and upon the life of the patient. Sight may be impaired or destroyed by the development of neuritis, atrophy, and exudation and hemorrhages into the retina, or by suppuration of the cornea ; life may be en-

dangered by an extension of the suppurative process into the cranial cavity, or by the original malady which caused the cellulitis.

Treatment.—The general treatment should include supporting measures and iron and quinin. Locally, frequently changed hot compresses are proper, and in the early inflammatory stages, bleeding from the temple. As soon as there is the slightest suspicion of pus, incisions should be made, multiple if necessary, and preferably from the conjunctiva. Proper drainage having been secured, the discharging passage should be frequently syringed with an antiseptic solution.

It is not necessary to wait for an actual pointing before making use of a knife to evacuate pus, lest the delay cause serious complications from the compression of the tissues within the orbit. If the abscess has manifested itself by pointing, the incision is made with the knife introduced flatwise at the point of greatest fluctuation. A sinus may persist after the evacuation of an orbital abscess, especially one of the chronic type. This may be stimulated to heal by the use of astringent and antiseptic injections.

Inflammation of the Oculo-orbital Fascia (*Tenonitis*).

—This affection is characterized by swelling of the upper lid, pain on the slightest movement of the eye, some proptosis and limitation of movement, together with the appearance of a watery nodule or vesicle situated over one of the recti muscles; in other cases the chemosis may be more general. The affection may be idiopathic, or may follow an injury or an operation—for instance, tenotomy; in some instances it is due to rheumatism, and it has been noted as a sequel of diphtheria, typhoid fever, and epidemic influenza.

The treatment should consist of warm fomentations and, according to the indications, iodid of potassium or the salicylates.

Thrombosis of the Cavernous Sinus.—During phlegmonous inflammation of the orbit there may be thrombosis of the orbital veins, and extension from them to the cavernous sinus or to the other sinuses of the brain. Primary traumatic

non-infective thrombosis of the cavernous sinus has been described by Knapp.

Thrombosis of the cavernous sinus itself, however, as the result of some intracranial lesion, produces symptoms which are very like those of cellulitis of the orbit. This disease belongs more truly to the domain of neurology, but is extremely interesting on account of the ocular symptoms which accompany it—proptosis, edema of the eyelids and chemosis of the conjunctiva, haziness, anesthesia of the cornea, and partial or complete ophthalmoplegia—that is, gradual involvement of the third, fourth, and sixth nerves, venous engorgement of the retinal veins, and neuroretinitis. Septic thrombosis of the cavernous sinus may arise as the result of any infected lesion in the area drained by the ophthalmic vein or its branches, for example, pustules on the face, nostrils, or eyelids, purulent affections of the accessory sinuses, erysipelas, and wounds (Ellett). As the prognosis is extremely unfavorable, an operation designed to expose the sinus and remove the thrombus, the feasibility of which has been demonstrated (Hartley, Knapp), would seem to be proper.

Tumors of the Orbit.—These have been divided by systematic writers into those which originate in the orbit, but are unconnected with the globe of the eye; those which arise from the periosteum or bony walls of the orbit; those which commence in the cavities close to the orbit; and those which originate in some vascular disease within the cavity of the orbit or the neighboring portions of the cranial cavity, and which usually lead to the symptom of *pulsating exophthalmos*.

Two classes of tumors, namely, those which arise from the optic nerve and those which arise from the lacrimal gland, are sometimes included among the orbital growths. They have already been discussed in another section.

The *nature* of orbital tumors is either benign or malignant, and they may be congenital or acquired, primary or metastatic.

Symptoms.—These vary according to the position, size and density of the tumor, but in general terms are those which

Extirpation of osteomas in the sinuses is attended with considerable risk, and a number of fatal cases are upon record.

4. Tumors which Originate in some Vascular Disease within the Cavity of the Orbit or in the Neighboring Portions of the Cranial Cavity (Pulsating Exophthalmos).—Under the name pulsating exophthalmos a number of conditions of diverse origin have been recorded. In typical cases the symptoms are: protrusion of the eyeball, with pulsation (vascular protrusion of Nunneley) which may be bilateral, a distinct bruit over the eye and forehead, passive hyperemia of the veins of the eyelids and subconjunctival tissue, as well as those of the retina, the latter often being unusually distended and tortuous; occasionally optic neuritis and retinal hemorrhages. Stooping forward increases the protrusion, the fulness of the vessels, and the pulsation. The subjective symptoms are tinnitus aurium, noises in the head, and pain, all of which may be modified and sometimes checked by pressure upon the carotid artery.

Formerly such symptoms were regarded as evidence of true aneurysm of the ophthalmic artery, but pulsating exophthalmos may also be due to a vascular tumor or an intracranial affection. As Rivington demonstrated, the affection may be caused by an extra-orbital aneurysm of the ophthalmic artery, aneurysm of the internal carotid, or an aneurysmal varix involving the internal carotid and the cavernous sinus. The last-named lesion—arteriovenous communication—is the one most frequently responsible for these phenomena. Dilatation from obstruction of the ophthalmic vein may cause the condition, but aneurysm by anastomosis, which may involve the orbit by spreading from neighboring parts, is not accompanied by exophthalmos. Traumatism is responsible for the majority of the cases, being the essential cause in about 60 per cent.

Treatment.—Compression of the common carotid, with or without the administration of iodid of potassium, may be tried. In the event of failure, the common carotid should be ligated, and a favorable result may be expected in the majority of cases. It may be necessary to ligate both carotids. In a few

instances electrolysis has yielded good results, and in one or two instances spontaneous cure is said to have occurred.

Exophthalmic Goiter (*Graves's Disease ; Basedow's Disease*).—This disease, when it is perfectly developed, is characterized by three cardinal symptoms—enlargement of the thyroid gland, palpitation of the heart, and prominence of the eyeballs. As the affection should be classified with diseases of the ductless glands, the student is referred for a full consideration of the subject to treatises upon the practice of medicine.

Inasmuch, however, as one of the cardinal symptoms—prominence of the eyeballs—is a very marked one, and as there are certain changes seen especially in and around the eyes, a few words may be added. Exophthalmos varies from a mere prominence of the eyeballs, such, for instance, as is noticeable in a highly myopic globe, to a degree of protrusion so great that the eyelids are unable to close. Excessive epiphora may be present as an early symptom—*i. e.*, before exophthalmos appears (Berger). Four symptoms should be searched for:

1. *Von Graefe's sign*, which is very important in the early recognition of the disease. Normally, when the globe is turned downward, the upper lid moves in perfect accord with it; in this disease, on rolling the eyeball downward, the upper lid follows tardily, or does not move at all. The symptom is not always present, but it may be noted prior to any exophthalmos or at least when there is only a very trifling degree of this, and it persists after the protrusion of the eye has subsided.

2. *Stellwag's Sign*.—This consists of imperfect power of winking or diminished frequency in the act; thus, there may be a number of rapid winks, succeeded by a long pause in which there is no movement of the lids, or each time that nictitation occurs, it is not complete and the margins of the lids do not, as in the normal eye, come together.

3. *Dalrymple's Sign* (Cooper-Swanzy).—This consists of retraction of the upper eyelid so that there is an unnatural degree of separation between the margins of the two lids. The widening of the palpebral fissure produces the peculiar stare

celes and *true cysts*. Cephaloceles are located at the root of the nose, and extend to the brow, nasal cavities, or orbit. Characteristic of cephaloceles and meningoceles is the fact that they present at the inner side of the orbit, that they fluctuate and are transparent. True cysts should be divided, according to Klingelhoffer, into (*a*) true cysts from constriction, which are derived from congenital meningoceles; (*b*) extravasation-cysts—that is to say, blood-cysts, hematomas, etc.; (*c*) exudation-cysts, which are very rare; (*a*) dermoids, which are the most frequent cystic tumors growing in the orbit; (*e*) mucous cysts, which may communicate with the nose, and (*f*) echinococcus cysts. Extravasated blood in the retrobulbar tissue may become encapsulated and simulate a blood-cyst.

Occasionally a simple incision suffices to cure a cyst if the cavity is afterward frequently syringed with an astringent or antiseptic lotion. After the evacuation of a dermoid cyst, Buller recommends the introduction of a crystal of nitrate of silver or tincture of iodine to destroy the cyst-wall. If semi-solid or solid contents are present, entire removal is necessary. Care must be taken not to confound a cephalocele with an orbital cyst.

2. Tumors which Arise from the Periosteum or Bony Walls of the Orbit.—These include:

- (*a*) *Sarcomas*, which arise from the periosteum.
- (*b*) *Thickening of the periosteum*, which may simulate a true tumor, especially if the underlying bone is hypertrophied (hyperostoses: these may be multiple or diffuse), and—
- (*c*) *Exostoses*.—The latter are very hard tumors having an ivory-like shell and a nucleus of spongy bone, their anatomic structure in general being like that of the osteomas proceeding from adjacent cavities.¹ All orbital osteomas grow slowly—the external exostoses more slowly than the bony tumors which originate from the frontal and ethmoid sinuses. They spring from the periosteum, and are generally found at the upper border of the orbit, although they may occur at any

¹ For a valuable paper by J. A. Andrews, on "Osteomas of Orbit," see *Medical Record*, September 3, 1887.

portion of the orbital border, and are recognized by their dense hardness and evident connection with the bone.

They may arise from injury; sometimes they are congenital, and often their origin is obscure.

The operation for the removal of an exostosis, after its exposure by suitable incisions of the soft parts and periosteal covering, consists in drilling it away at the base and completing the separation by means of a hammer and chisel. The operation is attended with considerable risk.

3. Tumors which Arise in Cavities or Tissues Close to the Orbit.—These include:

(a) *Encephalocele*, a rare condition, which appears in the form of a somewhat pulsating, fluctuating protrusion at the inner angle of the orbit; it is of congenital origin (see also page 726).

(b) *Nevi*, *epithelioma*, and *lupus*, which may extend from the skin of the face into the orbit.

(c) *Polypi* from the nasal chambers and surrounding sinuses, and—

(d) *Osteomas* of the frontal and ethmoid sinuses.

An *osteoma* consists of a dense growth, with predominance of the ivory-shell, and only a trace of spongy tissue (occasionally the reverse occurs). Generally the surface is covered with a delicate connective-tissue envelop, and part of this may be the seat of polypoid growths coming from the remains of the mucous membrane which atrophies under pressure of the tumor.

According to Andrews, osteoma of the frontal sinus first makes its appearance by a tumor at the upper inner angle of the orbit, and may be associated with the formation of polypi and suppuration of the sinus.

One which grows from the ethmoid sinus first appears at the inner angle of the orbit, and the eyeball is displaced laterally.

If an osteoma springs from the antrum of Highmore, the tumor appears behind the lower eyelid, and the eyeball is displaced upward; if it arises in the sphenoid fissure, sight is affected by compression of the optic nerve.

have been narrated as more or less common to all diseases of the orbit. With regard to the protrusion it may be said that a tumor within the cone of the recti muscles is apt to cause a forward displacement of the globe, while one situated outside of this cone may displace the eyeball in some particular direction (Berry).

Considerable proptosis may occur under the influence of an orbital tumor without causing the globe to protrude between the fissure of the lids. This is due to the fact that the lids are extensible and accommodate themselves to the increasing volume behind them; finally, however, in bad cases the protrusion is so great that the lids can no longer close over the prominent ball.

Prognosis.—This depends upon the nature of the tumor, the density of its tissue, the rate of its growth, and the availability of surgical interference.

Treatment.—Morbid growths of the orbit, except some of those which originate in vascular disease, usually must be managed according to the rules of general surgical practice. In dealing with benign tumors, and some encapsulated sar-



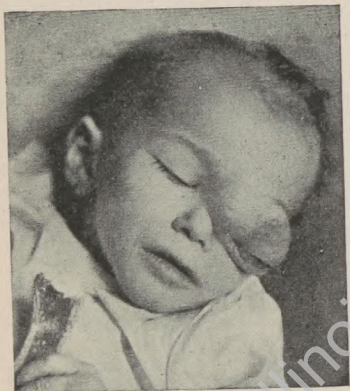

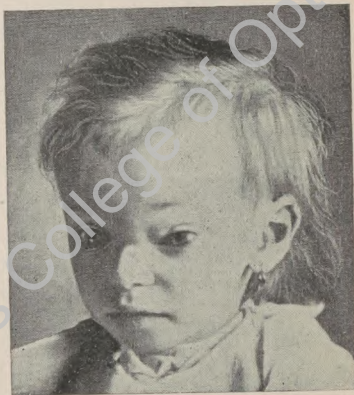

FIG. 210.—Metastatic sarcoma of the orbit (from a patient under the care of Dr. Wharton in the Children's Hospital).

comas, the eyeball, if uninvolved, should be allowed to remain, if possible; but if the tumor is malignant, the eye should be excised, in most instances, with the entire contents of the orbit

(see chapter on Operations). According to C. S. Bull, encapsulated tumors of the orbit may be removed with the almost certain hope of favorable result, while non-encapsulated tumors present a most unfavorable prognosis. After removal or in the event of a return, the X-rays should be employed. As has been pointed out by Panas, Snell, and others, certain apparently organic tumors of the orbit, probably lymphomas, occasionally disappear under medicinal treatment—for example, iodid of potassium, arsenic, etc. Hence the necessity of careful medication before surgical measures are tried.

1. **Tumors which Originate in the Tissues of the Orbit.**—These include cysts, fibromas, cavernous and simple angiomas, lymphangiomas, lipomas, enchondromas, lymphomas, and various types of sarcoma. Carcinoma, except in connection with the lacrimal gland, does not occur in this situation as a primary tumor; it may, arising from the lids or conjunctiva, grow inward and involve the orbit.

Sarcomas of the orbit may be primary or metastatic and may present the various types of cellular structure characteristic of these tumors. Some sarcomas of the orbit should be classified with the *endotheliomas*. If the morbid process is an extensive one, radical removal of the entire contents of the orbit is the only procedure, and subsequently the X-rays should be employed. According to Loenard, the virulence of the disease will thus be lessened and the danger of metastasis decreased. Even in inoperable malignant disease of the orbit pain is lessened by the application of the X-rays, and the complete disappearance of sarcoma of the orbit, without operation, under the influence of repeated applications of Röntgen rays has been reported (L. W. Fox), and represents a therapeutic measure deserving of the most thorough trial. Encapsulated sarcomas may occasionally be removed with preservation of the eyeball. *Traumatic sarcomas* offer a most unfavorable prognosis, and operation hastens, rather than retards, the fatal issue. Sarcomas of the orbit should not be confounded with those which arise within the eyeball and have burst their boundaries (page 454).

Berlin divides *orbital cysts* into two principal groups, *cephalo-*

which is present in the subjects of exophthalmic goiter, and which has been compared to a similar appearance produced by the action of cocaine.

4. *Moebius' Sign.*—This consists in an imperfect power, or in an entire absence, of convergence, and may be sought for the usual manner (page 89). A decided pigmentation of the skin of the eyelids is seen in some patients with exophthalmic goiter.

Changes in the Cornea.—The exposure to which the eye is subject and also the paralysis of the nervous supply may cause drying of the epithelium of the cornea, and ulceration of so violent a type as to produce destruction of the eye. New vessels may develop in the lower part of the cornea on account of its exposure through the widened palpebral fissure. These corneal changes necessarily occur in severe types of the disease where the protrusion of the eyeballs has been considerable.

Ophthalmoscopic Changes.—These are not commonly present to any great degree except in so far as a change in the size of the retinal vessels is concerned. The arteries may be dilated and assume a caliber larger than normal and equal to that of the veins. Spontaneous arterial pulsation is frequently present (Becker). Alterations in the optic nerve and in the general fundus are not usually found, and there are no changes in the eye-grounds characteristic of the disease.

Nature of the Disease.—The theory which has ascribed Graves's disease to a lesion of the cervical sympathetic causing paralysis of the vasomotor nerves, does not at the present time receive the support that it formerly enjoyed. By some authors the affection is attributed to a central lesion in the medulla oblongata, by others to disturbed function of the thyroid gland.

Treatment.—For the general treatment of exophthalmic goiter the student is referred to the text-books on general medicine and neurology. Sympathectomy has been practised for the relief of exophthalmos. Partial thyroidectomy is also performed. If ulceration of the cornea occurs the usual treatment is applicable. To prevent exposure of the cornea, the

widened palpebral fissure may be narrowed by the operation of tarsorrhaphy (see Fig. 752).

Affections or Diseases of the Sinuses.—In discussing tumors of the orbit, it was noted that growths from the frontal sinuses, the sphenoid fissure, the ethmoid cells, and the antrum may encroach upon the orbit. In addition to the morbid growths there remain to be briefly considered:

1. Diseases of the Frontal Sinus.—This is most often a distention of the frontal sinus by mucus (*mucocoele*) or pus (*empyema*). Abscess has been attributed to postnasal catarrh, syphilis, tuberculosis, and periostitis, and is due to the stoppage of the normal outlet, thus causing the accumulation of secretion until the sinus becomes filled, its walls distended and thin, and a tumor presents, usually at the upper and inner angle of the orbit. It may occur under the influence of erysipelas, acute infectious diseases, and epidemic influenza. Sensitiveness on pressure over the frontal bones and frontal headache or supra-orbital pain are common and somewhat characteristic symptoms. The protrusion may cause displacement of the eyeball downward and outward and diplopia, and the pressure upon the lacrimal sac, epiphora. Coryza and purulent discharge from the nostril may be present. According to Bull, if a dense, hard swelling appears at the upper and inner angle of the orbit, which is slow in growth and painless, an osteoma of the sinus is almost certainly present. In rare instances the abscess in the sinus is bilateral. The X-rays may be used to establish a diagnosis between osteoma and mucocoele of the sinus (Axenfeld).

It is a chronic disease and occurs at any age except before the sixth year, because the sinus is not much developed until after that time of life. It is most frequent between twenty-five and thirty, and commoner in men than in women.

The treatment consists in opening the abscess and washing out the sinus with a bichlorid solution. The incision may be made immediately beneath the superior orbital arch, directly outward, so that the bony wall of the sinus, which is here very thin, may be easily opened, if it has not already perforated (Bull). The contents of the cavity should be carefully

removed. The communication between the sinus and the nose should then be re-established, and a drainage-tube passed from the orbit, through the opening, into the nose. This tube must be worn until the cavity has sufficiently contracted to justify its removal. Frequent antiseptic irrigations through the tube should be practised.

2. Disease of the Ethmoid.—A common disease of the ethmoid cells is caused by a retention of secretion in them—that is, adopting Knapp's phraseology, a *retention-cyst* develops. Under these circumstances the growth appears at the upper and inner angle of the orbit, above and behind the internal canthal ligament, and displaces the eyeball downward and outward. It may not be possible to differentiate this *mucocoele*



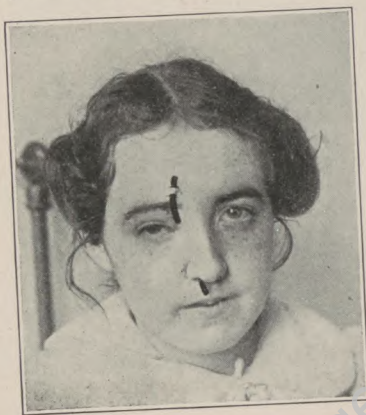

FIG. 211.—Introduction of drainage-tube after evacuation of abscess caused by ethmoiditis.

from an exostosis until an exploratory incision is made. With ethmoiditis there may also be tumefaction, especially of the inner third of the lid, imperfect movement of the eyeball with diplopia, severe neuralgic pain, and profuse lachrimation. The last-named symptom may cause the affection to be mistaken for dacryocystitis. In purulent disease of the ethmoid cells the natural escape for the pus is into the nasal cavity, where it can be seen beneath the middle turbinated body, or between this structure and the septa; but, as Bosworth remarks, this is by no means its invariable course. In a large

number of cases pus escapes through the os planum into the orbital cavity, giving rise to exophthalmos and *orbital abscess*. The purulent collection should be evacuated by a free incision, so placed as to expose the os planum of the ethmoid. After all necrotic and carious tissue is removed, an opening should be forced into the nose. Through it a drainage-tube should be passed, by means of which the cavities can be frequently cleansed with a bichlorid or other antiseptic solution.

Fistula of the orbit, presenting above the internal canthal ligament, may be due to disease of the frontal sinus or of the ethmoid, and particularly to disease of the lacrimal division of the anterior ethmoid cells. Cases of this character are often mistaken for lacrimal disease, and, in fact, they present some of the characteristics of the so-called prelacrimal sac abscess. A cure may be effected by forcing with a strong probe, as Gruening has suggested, and opening through the base of the fistula into the nasal cavity, thus facilitating drainage through the nose.

3. Disease of the Sphenoid Sinus.—Empyema of the sphenoid sinus may exist alone, or more often in association with suppuration in the ethmoid cells, and may appear in an *acute* or *chronic* form. It is of particular ophthalmologic interest on account of the intimate relation between the walls of the sphenoid cavity and the optic nerve, and an almost necessary symptom is some form of optic neuritis, either retrobulbar or localized in the nerve-head itself. As Gifford has remarked, obscure optic-nerve disease should lead the surgeon to take the sphenoid sinus into serious account.

Other diseases of this region are *polypi*, *osteomas*, and *hyperostoses*.

4. Disease of the Antrum.—Empyema of the antrum is not an uncommon affection, and although it does not belong to the domain of ophthalmology, it is sometimes accompanied by marked ocular signs. In addition to the pain located in the cheek, frequently periodic in character, together with the escape of pus from the antrum, there may be a marked edema of the lids, which, if the disease is of long standing, assumes a positively brawny consistency. Dr. Walter Freeman

informs the author that he has seen this edema of the lids when only a few drops of pus have been present in the cavity of the antrum. There may also be chemosis of the conjunctiva and some edema of the optic nerve and overfilling of the retinal veins. A persistent edema of the eyelids not otherwise explained should lead the surgeon to make a thorough examination of the antral cavity. A certain number of cases



FIG. 212.—Exophthalmos from tumor of antrum which involved the orbit (from a patient in the Jefferson Hospital under the care of Dr. J. Chalmers DaCosta).

of lacrimal disease presenting in the ordinary forms of dacryocystitis are connected with antral affections.

Growths in the antrum—*sarcoma*, *fibroma*, and *polypi*—may involve the orbit and produce exophthalmos, or more often displacement of the eyeball upward and outward.

Although the ocular manifestations of sinus disease are often marked, it should be remembered, as Sattler points out, that excessive dilatation of the pneumatic sinuses of the skull may pursue an entirely latent course and cause no very decided eye symptoms.

Injuries to the Orbit.—These include fracture of its bony walls, penetrating wounds, the lodgement of foreign bodies, and contusions. The effects of an injury to the orbit depend very much upon the character of the wound and missile which has produced it. The injury may lead to a phlegmonous inflammation, to hemorrhage within the tissues, and to loss of sight by rupture of the eyeball or injury to the optic nerve. There are likely to be, according to the circumstances, exophthalmos, displacement of the eyeball, and diplopia.

Hemorrhage in the orbit, especially beneath Tenon's capsule, will be referred to again as an accident which complicates strabismus operations. It may also occur in the course of certain diseases—*e. g.*, scorbutus and hemophilia, and has been noted in a *recurring form* in arteriorenal disease.

Treatment.—After a penetrating wound a careful search for a foreign body should be made. In a number of instances extraordinary foreign bodies have been found in the orbit, and, curiously enough, very remarkable toleration of the presence of such bodies. If the penetrating wound has cut off the attachment of one of the ocular muscles and the case is seen soon enough, an endeavor should be made to suture the detached ends. In cases of excessive hemorrhage within the orbit it may be necessary to make an incision and remove the escaped blood.

Dislocation of the Eyeball.—The eyeball may be luxated from between the lids, which are then contracted behind it. It is a rare form of injury. The result of such an accident may be laceration of the optic nerve and destruction of sight. In other instances the vision has remained unaffected. In certain cases of exophthalmos it is possible to produce this dislocation by pressure upon the globe with the thumbs, the relaxed muscles permitting the eyeball to protrude between the lids. The eye should be replaced and bandaged, preceded, if necessary, by division of the external commissure.

Enophthalmos, or retraction of the eyeball, occurs both as an idiopathic and a traumatic affection. Enophthalmos the result of exhausting diseases is more apparent than real, but a true sinking of the globe, producing an appearance not un-

like that caused by a badly fitting artificial eye (Nieden), may follow a traumatism in the neighborhood of the orbit.

This retraction of the eyeball may immediately follow the injury, or be delayed for days or even months. According to the conditions which are present, it has been ascribed to paralysis of Müller's orbital muscle from lesion



FIG. 213.—Traumatic enophthalmos, patient looking straight forward; sunken appearance, resembling a badly fitting artificial eye, well shown.

of the sympathetic (Schapringer); to atrophy of the retrobulbar cellular tissue caused by trophic nerve disturbance (Beer); to fracture and depression of the orbital bones with cicatricial adhesion or contraction; and to injury of Tenon's capsule and the check ligaments (W. J. Shoemaker). It may be associated with palsy of the inferior oblique (Fuchs, Sachs).

CHAPTER XXII.

OPERATIONS.

OPHTHALMIC surgeons, in so far as the preparation of their hands, gowns, operating-rooms, and surroundings are concerned, naturally follow the strict rules of modern surgery, but as the character of the tissues involved in many operations precludes the propriety of employing aseptic methods in the manner of general surgeons, certain definite directions are recorded.

Preparation of the Skin of the Region of Operation.

—The skin should be treated first with soap and water, then with alcohol, and finally with corrosive sublimate (1 : 2000). The irritating substances must not enter the conjunctival sac, but the face, surface of the closed lids, eyebrows, brow, and scalp should be thus prepared. The ciliary margins should be carefully cleansed with soap and water, followed by bichlorid of mercury (1 : 5000). The parts should be kept covered with a compress of lint soaked in the bichlorid solution until the operation begins.

The preparation of the conjunctival sac depends upon the nature of the operation, if this, for example, is an enucleation, the ordinary rules of antiseptic surgery are applicable, and the same is true, for instance, in an advancement, save only that the strength of the bichlorid solution commonly employed by general surgeons must be decreased. A solution of 1 grain to the pint will suffice. The preparation of the conjunctiva preparatory to cataract extraction is described on page 797.

Preparation of the Instruments.—All coarse instruments, such as hooks, scissors, etc., should be boiled for at least ten minutes in the usual manner in a sterilizer. Next, they may be transferred to a bath of absolute alcohol, where they may remain for five minutes before they are placed in

a tray filled with sterile water, where they remain until the operation begins.

Sharp instruments—cataract knives, keratomes, cystotomes, etc.—must be cleansed with great caution lest damage be done to their edges. First the edge of the instrument is inspected with a magnifying-glass, then the instrument, wrapped in cotton, is put into boiling water for five minutes, and from this transferred to a dish containing absolute alcohol, and finally to a vessel of sterile water, where it remains until the operator is ready to use it. As boiling is likely to spoil the edges of sharp instruments, Stroschein believes that it is sufficient to rub them with cotton-wool soaked in a mixture of equal

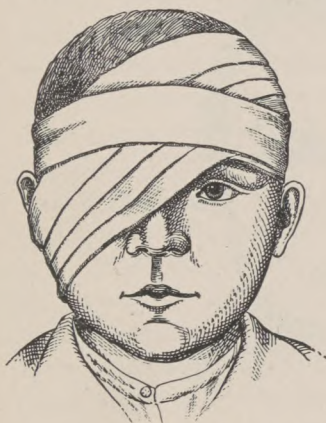

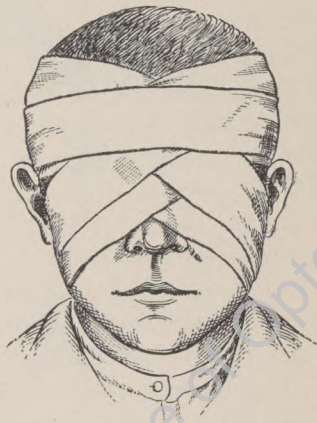

FIG. 214.—Figure-of-eight of one eye. FIG. 215.—Figure-of-eight of both eyes.

parts of alcohol and ether, and subsequently to wash them in a 5 per cent. solution of carbolic acid. Instead of transferring the instruments after boiling them to absolute alcohol or carbolic acid, they may be placed directly in a bath of sterile physiologic salt solution, or simply sterile water, until they are needed for the operation. Perfect sterilization of non-cutting instruments may be obtained by having them made of platinum and bringing them to a white heat in the flame of a lamp just before the operation (Gruening). Investigations by E. A. de Schweinitz, H. O. Reik, and W. J. Watson indicate that the vapor of formaldehyd is of practical value for disinfecting small instruments.

Dressings.—These must be modified according to circumstances. In plastic operations about the lids the ordinary dressing—that is to say, steam- or heat-sterilized gauze—may be applied, held in place with a sterile gauze roller. Iodoform gauze is occasionally useful in packing the orbit after evisceration, although ordinary sterile gauze yields equally satisfactory results.

If a wet dressing is desired, the fabric may be soaked in bichlorid solution, 1 : 5000, saturated boric acid solution, or in a physiologic salt solution which has been sterilized by boiling, the last preparation being especially valuable if skin-



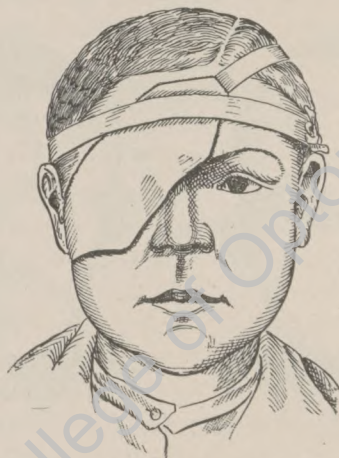

FIG. 216.—Modified Liebreich's bandage.

grafting has been employed. Bits of gauze prepared by sterilization with steam are much more desirable than cotton for removing blood, etc., from the area of operation. The various dressings used after cataract extraction, iridectomy, etc., will be described in another section (see page 805).

When the eye is bandaged, either the single or double gauze bandage is employed, or a modification of Liebreich's bandage.

Sutures.—These may be of catgut or of silk. Black silk sutures are often useful, as they are more easily seen when the time comes for their removal; in other respects, however, they

possess no advantage over white silk, of which, indeed, better and stronger qualities can usually be obtained. It stands to reason that all sutures before their use should be properly sterilized.

General Anesthesia.—The indications for general anesthesia in ophthalmic surgery are limited. In children or in nervous adults, and for enucleations, eviscerations, etc., blepharoplastic operations, occasionally in advancements of the muscles, and in most cases of glaucoma, general anesthesia is necessary. The surgeon must decide between ether and chloroform.

The author prefers to use the former, as it is safer than chloroform or the mixture of chloroform, ether, and alcohol. Bromid of ethyl has been recommended. The author has not been favorably impressed with this anesthetic. The practice of beginning an anesthesia with nitrous oxid, which is to be continued with ether or chloroform, obviously possesses many advantages. Primary inhalation of ethyl-chlorid is commended by some surgeons. Indeed, ethyl-chlorid is an anesthetic worth consideration in ophthalmic surgery on account of the brevity of its action and the absence of unpleasant after-effects. With scopolamin-morphia anesthesia, recently employed in surgical operations, the author has had no experience.

Local Anesthesia and Analgesia.—1. **Cocain.**—Hydrochlorate of cocain is usually employed in a 2 or 4 per cent. solution. A 10 per cent. solution has been advised in the operation of curetting lupus and similar growths. General anesthesia is more satisfactory. Cocain causes drying and roughening of the corneal epithelium. This may be partly avoided by keeping the lids closed after each instillation. The drug should not be used too freely, or it may, according to Mellinger, prevent closure of the corneal wound. Gelatin discs impregnated with cocain, as recommended by some surgeons, have no advantage over a solution of the drug. For thorough local anesthesia Haab recommends the application of a thin layer of cocain in crystals. Various fungi grow readily in solutions of this alkaloid, and, indeed, in solutions of any of the alkaloids commonly used in ophthalmic practice.

A number of methods of sterilization are employed—namely, sterilization by heat, by the addition of an antiseptic (a 1 : 5000 solution of bichlorid of mercury, 4 per cent. of boric acid, formic aldehyd, as recommended by Valude, or trikresol, 1 : 1000, as was suggested by Dr. E. A. de Schweinitz, or by the combination of these two methods. The best method, however, is to boil the solution. A number of convenient flasks



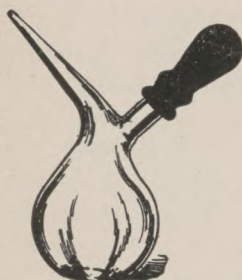

FIG. 217.—Flask for sterilizing collyria.

designed for this purpose are on the market, among the best being those introduced by Dr. Stroschein, of Würzburg (since improved and modified by Sidler-Huguenin), and the one devised by Llewellyn, of Philadelphia (Fig. 217). The solution is placed in the latter flask and boiled. After the liquid is cool and ready for use, the warmth of the hand causes the fluid to drop from the end of the pipet. If it is desired to

preserve the solution after boiling, a portion of one of the antiseptic substances previously mentioned may be added. Boiling is apt to decompose cocain and destroy its anesthetic value.

2. Eucain may be obtained in the form of hydrochlorate of eucain "A," which in 2 per cent. solution is an efficient anesthetic, but produces disagreeable congestion of the conjunctiva, and in the form of hydrochlorate of eucain "B," which is related to eucain "A," and also to cocain and tropacocain. It is not decomposed by boiling, and in 2 per cent. solution is an active anesthetic which does not dilate the pupil and is said not to cause clouding of the corneal epithelium.

3. Holocain.—A 1 per cent. solution of this drug causes anesthesia in from fifteen seconds to one minute, which lasts for about ten minutes, preceded by a moderate burning sensation. It is an admirable local anesthetic, and its solution does not enlarge the pupil, does not affect accommodation nor increase intra-ocular tension, and is said to possess bactericidal properties (Randolph). It is preferred by many surgeons to cocain in operations on the eyeball—for example, cataract extraction. Its value as an application to corneal ulceration has been described.

4. **Acain.**—This drug is related to caffein and theobromin, and, according to Randolph's experiments, is an active local anesthetic in unirritated eyes in solutions of 1 : 100 and 1 : 300. It has no effect upon accommodation, the size of the pupil, and does not increase intra-ocular tension or cloud the corneal epithelium. In congested eyes even repeated instillations of acain do not produce satisfactory anesthesia. By some Continental observers it has been advocated as an anesthetic to prevent the pain of subconjunctival injections.

5. **Stovain.**—This drug in 4 per cent. solution, dropped on the conjunctiva, causes smarting, burning, and lacrimation, followed by anesthesia, which lasts for about five minutes. It has little or no influence on the pupil and does not cause paresis of accommodation. In aqueous solution it is not altered by boiling, which renders its sterilization convenient. It has also been used as an injection into the tissues to produce local anesthesia. The author has had no experience with the drug.

6. **Alypin.**—This synthetic compound is a glycerin derivative. A 2 per cent. solution instilled into the conjunctival sac causes slight smarting, some dilatation of the superficial vessels, especially those around the cornea, and anesthesia, which is evident in about one minute (Stephenson). It apparently does not dilate the pupil, and is said to have no influence on accommodation.

7. **Dionin.**—This is a morphin derivative, which produces, a few seconds after its instillation into the conjunctival sac, smarting, burning, stinging, and marked edema of the conjunctiva, especially of that of the bulbar expansion. Occasionally the lid participates in the swelling, and not rarely the "dionin reaction" is severe. Soon the eye establishes immunity, and after a few applications on succeeding days the reaction is little marked and sometimes does not take place. Within twenty minutes the edema of the primary reaction subsides and analgesia appears, which may last from a few hours to twenty-four hours. The drug is a lymphagogue, an analgesic, and probably has some influence in altering and conserving the nutrition of certain tissues—for example, the cornea. Its lym-

phagogue action is the important therapeutic one. Its indications have been described with the various diseases, and it is especially valuable in the treatment of certain types of ulcerative and parenchymatous keratitis, iridocyclitis, and glaucoma. The author employs the drug in a solution varying in strength from 1 to 5 per cent., according to the indications, from once to four times per diem until immunity is established; the drug is now discontinued for three days, at which time a modified reaction will again usually appear. If it is urgent that the drug shall be continued after immunity is established, the strength of the drug is increased, but never beyond 10 per cent. With its employment in salve or in powder the author has no experience. It is an exceedingly valuable remedy under certain circumstances; occasionally it produces serious reaction; not rarely it aggravates existing conditions, especially if the patients are the subjects of arteriosclerosis and renal disease. Sometimes, according to methods already described, the value of the drug may be enhanced by preceding its application with cocain and following it with adrenalin-chlorid.

With **peronin**, which is related to benzol and morphin, and has an anesthetic, as well as a myotic, action, and which has been advocated abroad in glaucoma, and with **yohimbin**, which is a local anesthetic and which has been investigated in this country by Claiborne, the author has had no experience.

Infiltration Anesthesia.—In lid-operations cocain solution (2 to 4 per cent.) or eucain "B" solution may be injected beneath the skin (holocain cannot be used for this purpose), but probably a more efficacious and safer procedure is the so-called infiltration anesthesia introduced by C. L. Schleich. This consists of an *intracutaneous* (not subcutaneous) injection with a hypodermic syringe, or with one specially devised for the purpose, of a 0.2 per cent. solution of sodium chlorid, which is reinforced by the addition of from $\frac{1}{100}$ to $\frac{1}{50}$ of 1 per cent. of cocain. The fluid injected produces edema, and the anesthesia is strictly limited to the edematous area.

A mixture of eucain-beta and cocain may be employed for local anesthesia, and very satisfactory results can be produced

with beta-eucain and adrenalin-chlorid, Arthur E. J. Barker's recently recommended solution is as follows :

Pure chlorid of sodium	0.8 gm.
Beta-eucain	0.2 "
Adrenalin-chlorid	0.001 "
Distilled water	100.00 "

The efficiency of this solution can be still further enhanced by adding cocain (H. C. Wood).

Local Hemostasis.—For the purpose of producing a hemostatic and astringent action the surgeon may employ various preparations of the *suprarenal capsule*, as originally suggested by Dr. Bates, of New York. A mixture containing one part of the dried and powdered gland and 10 parts of sterile water, which should be filtered before it is employed and freshly prepared for each occasion, is satisfactory. A few seconds after its use a congested mucous membrane is blanched almost to whiteness.

Other preparations of the suprarenal gland have been used—for example, *atrabilin* and *suprarenin*; but the most elegant one is the principle which has been isolated by Dr. Takamine, and which can be obtained in the form of *adrenalin-chlorid*. It is efficacious in a solution of 1 : 10,000, and is active in even weaker solutions. This preparation is used for controlling hemorrhage during slight operations on the eye—for example, tenotomies, excision of pterygia, etc.; for temporarily blanching a congested conjunctiva, and specially, if it is desired to differentiate the types of injection in the different sets of vessels (see page 58); as an adjuvant to the physiologic action of certain remedies—for example, eserine in glaucoma, atropine in iritis, etc.; to enhance the value of certain subcutaneous injections for the purpose of producing local anesthesia and controlling hemorrhage (see page 744); and, finally, as a therapeutic agent, the indications for which have already been given. It may be repeated that, in the author's opinion, the therapeutic value of adrenalin-chlorid, except as an adjuvant under conditions already named, is extremely limited, and its use simply for the purpose of blanching congested

eyes in various inflammatory conditions, hyperemias, etc., especially for cosmetic purposes, should be severely condemned.

OPERATIONS UPON THE EYELIDS.

Epilation of the Eyelashes.—Removal of the lashes is performed with forceps known as *cilium forceps* (Fig. 218).



FIG. 218.—Cilium forceps.

The patient being seated in good light, the operator with the fingers of one hand puts the lid upon a stretch, at the same time slightly everting its border. The faulty cilia are firmly seized and pulled out with a quick motion. After those which are readily seen have been removed, search should be made (with a loupe) for others which may have been broken off, leaving small but irritating ends, and for very fine white hairs which, owing to their lack of color, may escape detection with the unaided eye.

Removal of a Meibomian Cyst.—This may be removed by a conjunctival incision. A sharp scalpel and small curet are required.

The lid is everted, and the discolored patch marking the position of the chalazion is made prominent. This is then incised, and the

FIG. 219.—Chalazion curet.

contents are scraped out with the curet. The cavity thus formed fills with blood, the absorption of which may be hastened by the use of hot compresses. This operation may leave a slight linear scar in the conjunctiva (Fig. 220).

To avoid this the lid may be grasped between the thumb and forefinger, and by pressure a drop of the jelly-like contents made to appear at the mouth of the Meibomian duct. A few drops of cocaine solution are injected by means of a hypodermic syringe the needle of which is pushed into the tumor along the duct. An incision is now made with a Graefe knife, following the course of the needle.

A small curet is introduced, and the contents of the cyst are removed (Agnew-Ray). The subsequent blood-clot is absorbed.

Although it is usually advised to remove ordinary chalazia from the conjunctival side, a certain number of *external* chalazia are more effectually treated by incision through the skin.

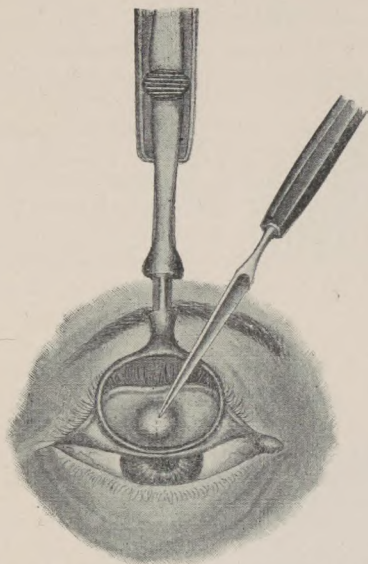

FIG. 220.—Incision of a chalazion (Czermak).

The lid is secured in a clamp (Fig. 221), an incision is made over the tumor along the line of the muscle-fibers and in the natural crease of the lid, and the growth is thoroughly but gently detached from its surroundings on each side, and then, being lifted by means

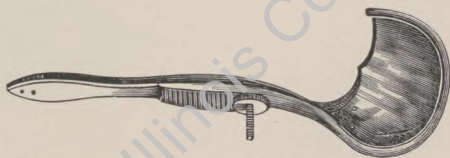

FIG. 221.—Knapp's lid clamp.

of a small hook, it is separated from its base, care being taken not to perforate the conjunctiva. One or two silk sutures are used to close the wound, and a compress bandage is applied. The sutures may be removed at the end of three days.

Operations for Ptosis.—The simplest operation for ptosis consists in removing an elliptic portion of the skin of the drooping lid, together with the hypertrophied subcutaneous fat and connective tissue, and, as Graefe suggested, the subjacent muscle of the lid. The effect of this operation is usually slight and disappointing.

In congenital or acquired ptosis, when the levator is deficient or entirely paralyzed, the operation of Panas may be practised. A description of this operation follows:

Panas's Operation.—The upper lid being steadied by a horn shield, an assistant applies his hand to the brow of the patient to prevent the integument from being drawn down by the surgeon and thus disturbing the relation of the different layers. An incision is made from one canthus to the other, interrupted in its middle to the extent of 8 mm. This incision follows the furrow of separation between the tarsus and the orbital portion of the eyelid. A second horizontal

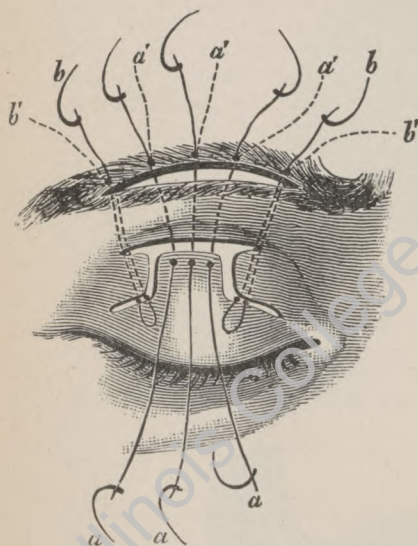

FIG. 222.—Panas's operation for ptosis.

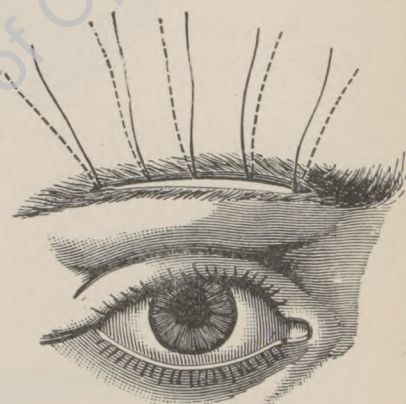

FIG. 223.—Appearance after the operation is completed.

incision, having its convexity upward and about 2.5 cm. in length, is made just over the orbital margin, and cuts through all the tissues down to the periosteum. Two vertical incisions join this, with the inner extremity of the external portion and the outer extremity of the internal portion of the lower incision. A final

incision is then made immediately above the eyebrow, the upper edge of which it follows to the extent of about 2 cm. This incision must cut through all the tissues down to the periosteum. The small cutaneous flap which has been included in the incisions on the lid, and which is evident by a glance at the picture, is dissected free down to the ciliary border. The bridge of tissue between the middle and the upper incisions is then undermined, care being taken not to injure either the suspensory ligament or the periosteum. The dissected flap is then pressed underneath this bridge of tissue and attached by three sutures to the upper edge of the upper incision and the divided fibers of the occipitofrontalis muscle. Two additional lateral sutures are applied in the manner shown in the cut (Figs. 222, 223). These lateral sutures are placed to prevent the dragging which the middle flap might exercise, and thus produce ectropion. These sutures are passed through the suspensory ligament and the conjunctiva, and are attached to the upper margin of the upper incision; they must not pass through the skin of the lid. The wound should be dressed with full antiseptic dressing, and

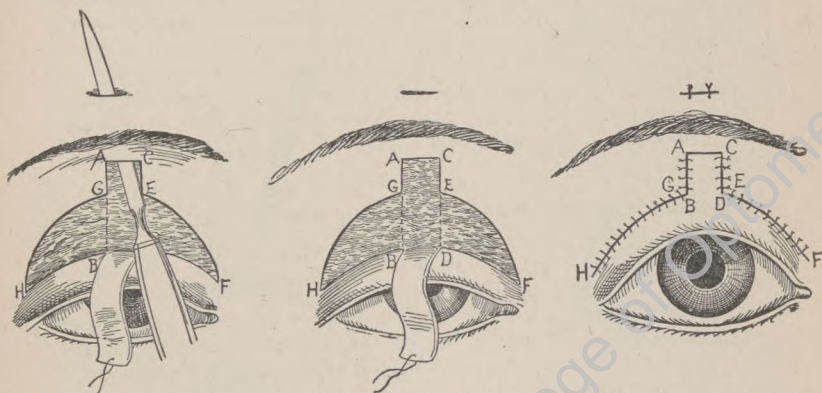

FIG. 224.—Tansley-Hunt operation for congenital ptosis.¹

the sutures may be removed from the fourth to the seventh day, according to the firmness of the union.

Van Fleet has modified Panas's operation in the size and location of the median flap.

J. O. Tansley has designed a combination of the Panas and von Graefe operation, or, rather, according to M. L. Foster, a modification and improvement of Hunt's operation, which the author has followed in several instances with gratifying success.

¹ *Trans. Am. Ophth. Soc.*, 1895.

"Two perpendicular and parallel cuts, A, B, C, D (Fig. 224), one-quarter of an inch apart, are made, and extend from the upper orbital margin to within two lines of the upper edge of the lid. These cuts are united at the upper extremity by a horizontal incision, A, C, and the ribbon of tissue is dissected up and permitted to drop down upon a wad of cotton lying on the cheek, which is kept moistened with a warm antiseptic solution. Next, a curved cut is made from H to G and from E to F, following the crease which shows the upper limit of the tarsal cartilage, and a straight cut is made from H to B and from D to F, parallel to and about two lines distant from the lower border of the lid. The skin and the orbicularis embraced within these cuts are now carefully dissected off, leaving the whole tarsal cartilage denuded of tissue. The cut edges H G and E F are united to the cut edges H B and D F, respectively, by interrupted sutures. Next, a narrow Graefe knife is entered at A C, and passed beneath and brought out upon the forehead just above the eyebrow, and slight lateral cuttings are made so as to give room for the passage of the ribbon of skin which has been dissected up at the first stage of the operation. A strong suture placed in the upper edge of this ribbon of skin is used to draw it up into the cut made beneath the eyebrow and bring it out upon the forehead. When it is drawn up sufficiently tight, it is cut off smooth with the forehead and fastened there by two small sutures. Then several sutures are placed from A to G and C to E, uniting the edges of the ribbon to the bordering derma." The operation can be readily understood by reference to the figure.

Motais's Operation.—In this operation the superior rectus is utilized to assist in the elevation of the upper lid. It is thus described by Haab:

The eyeball is rotated downward in order to secure good access to the operative field, and a horizontal incision is made in the bulbar conjunctiva, and the tendon of the superior rectus exposed and raised upon a strabismus hook, which is pulled forward to the insertion of the tendon on the sclera, and pushed backward toward the equator of the eyeball, so as to free the tendon as much as possible. A tongue is next cut from the middle of the tendon (comprising about its middle third in width), and made as long as is possible without disturbing the muscle-fibers. A suture with two needles is next passed through this tongue (Fig. 226) and firmly knotted upon it. By means of this suture thus applied the tendinous slip is inserted between the tarsus and the skin of the upper lid. In order to accomplish this an opening is made with the scissors in the conjunctiva and in the levator tendon at the posterior extremity of the everted lid—that is to say, at the upper border of the tarsus (Fig. 227). Through this opening a pouch is made between the edge of the tarsus and the orbicularis muscle, extending to within 2 mm. of the edge of the lid, into which the suture with the two needles (bringing

with it the tongue-like piece of tendon from the superior rectus) is introduced (Fig. 228). The two needles are next brought out through the tarsus and the skin at a distance of 4 mm. from one another,

FIG. 225.

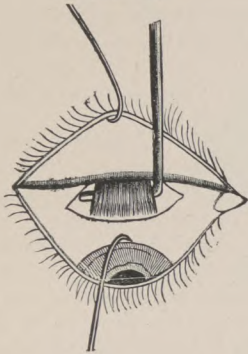

FIG. 227.

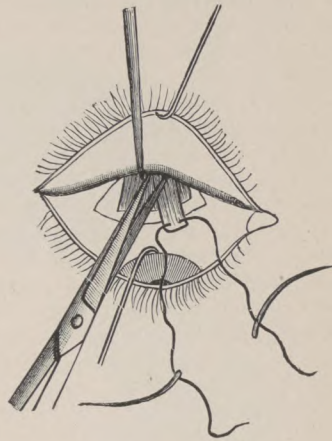

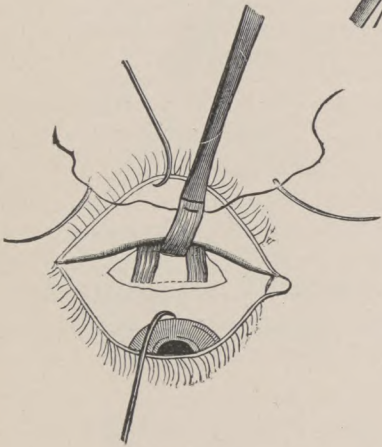

FIG. 226.

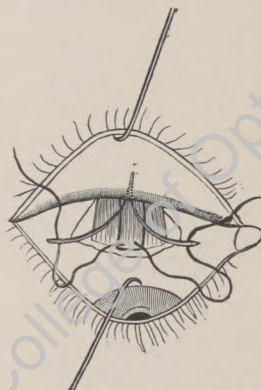

FIG. 228.

FIGS. 225-228.—Motais' pto-sis operation (Haab).

and the sutures tied at the outer side of the lid. The tongue of tendon therefore lies on the outer side of the upper tarsus. The postoperative depression of the eyeball and vertical diplopia which may appear after operation usually disappear within a few weeks.

Numerous other operations for ptosis have been devised, among which may be mentioned :

Pagenstecher's Subcutaneous Thread Operation.—A silk suture armed with two needles is provided. One needle is introduced close to the ciliary border and passed subcutaneously for 2 mm. parallel to the ciliary margin. Next the same needle is reentered at the point of exit and passed between the tarsus and skin and brought out above the brow. The second needle is introduced at the point of entrance of the first and passed upward beneath the skin to the point of exit of the first above the brow. Finally the sutures are tied. This method establishes a contracting cicatrix and is suited to cases of incomplete ptosis.

Everbusch's operation is applicable to cases of imperfect action of the levator, and is designed to advance its insertion. The lid is drawn downward and fastened with a Knapp's clamp. An incision is now made throughout the entire width of the lid midway between its margin and the eyebrow, which divides the skin and orbicularis muscle. The edges of the wound are separated for 4 mm. from the underlying tissue above and below, and the tendon, which is thus well exposed, is then included in a loop, with the aid of three double-armed threads passed respectively at the center, the nasal, and the temporal margins. Each needle is now thrust vertically downward between the tarsus and orbicularis, brought out at the free margin of the lid, and securely tied after the wound on the surface of the lid has been closed in the usual manner.

Gillet de Grandmont operates for ptosis by taking out a piece of the cartilage. The lid is grasped in Snellen's clamp, and the amount of elevation needed measured while the patient is looking forward. Next, a semilunar piece of cartilage is removed, the edges brought together, and the skin closed over it. The width of the piece removed corresponds at the highest point of its convexity to the amount of elevation required. This operation receives the commendation of Dr. G. C. Harlan.

Dr. W. H. Wilder, of Chicago, has designed an operation for ptosis which consists in folding upon itself the tarso-orbital fascia, and by establishing a firm adhesion between the fascia and the frontalis muscle.

Tarsorrhaphy.—This operation is performed to shorten an abnormally wide palpebral fissure. The steps are as follows:

The external commissure is taken between the thumb and index-finger, the fissure of the lids closed to the required amount, and the line of incision marked with an anilin pencil. A horn spatula or shield is now introduced between the lids, and a flap removed from the free margin of each lid near the external commissure; this must contain all the hair-follicles. The breadth of the flap is 1 mm. and the length about 4 mm. To obtain still firmer union the ciliary

margin may be denuded for several millimeters beyond the point of removal of the flap, but in this incision the cilia must not be injured. The edges are approximated by silk sutures. The accompanying figure (Fig. 229) explains the steps: *a* indicates the point of union of the two flap wounds behind the commissure; *b, b*, the termination of the flap wounds in the lid-margins; and *c, c*, the end of the denudation of the ciliary margins.

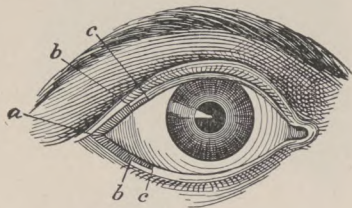

FIG. 229.—Tarsorrhaphy (Meyer).

Canthoplasty (*Blepharotomy*).—This operation is performed to enlarge an abnormally short palpebral fissure.

One blade of a pair of probe-pointed scissors is introduced behind the external commissure, and the entire thickness of the tissues is divided, making the wound in the skin a little longer than that in the conjunctiva. The wound margins are now separated, and the surgeon loosens the conjunctiva at the apex of the incision and frees it from the underlying tissue. Three sutures are passed, one uniting the extremity of the conjunctival flap to the center of the skin incision, and one suture above and one below near the angles of the wound. Division of the external canthus without subsequent introduction of sutures is known as *canthotomy*.

Operations for Trichiasis.—If only a few hairs are involved, the offending lashes should be extracted with cillum forceps in the manner already described.

Electrolysis, as originally suggested by Michel, of St. Louis, may be performed as follows:

A platinum or iridium needle attached to the negative pole of a constant battery is inserted into the follicle of the lash which is to be removed. A sponge electrode attached to the positive pole is applied to the cheek and the current closed. A drop of froth appears around the needle, which should be kept in place for a few seconds and then withdrawn. The lash will be easily removed.

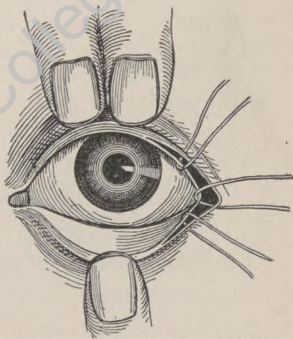

FIG. 230.—Canthoplasty (Meyer).

For complete distichiasis some form of transplantation should be employed.

The Jaesche-Arlt operation is performed as follows:

FIG. 231.—Jaesche-Arlt operation for trichiasis: 1, Intermarginal incision; 2, 3, positions of the second and third incisions, between which the integument is removed (Czermak).

Jaesche-Arlt Operation.—The lid is fixed with a Knapp's or Snellen's clamp, or steadied upon an ivory shield placed beneath it (Fig. 231), and its intermarginal portion is split by a first incision into two layers (Fig. 232), the anterior containing all the hair-bulbs. A second incision is made 5 mm. from the margin of the lid, while a third is carried in a curve from one end of the second incision to the other end, and the intervening integument is dissected away. The margins of the gap are drawn together with fine sutures, and the bridge of tissue containing the hair-follicles is thus shifted away from the cornea. The second incision should go down to the tarsal cartilage, but should not cut through it. In dissecting away the flap of integument the fibers of the orbicularis should not be disturbed. If the flaps, after completion of the operation, look blue and danger of sloughing is apprehended, the parts should be dressed with frequently changed compresses soaked in hot bichlorid solution (1 : 8000); otherwise an ordinary antiseptic dressing may be applied. The stitches should be removed at the end of the third day, when union is usually complete.

This operation is often disappointing in its results, and is not nearly so satisfactory—as, for example, the Hotz-Anagnostakis operation (page 757).

Double-transplantation operations, or, in other words, the manufacture of an artificial lid-border by transplanting a strip of skin to the intermarginal space, have been practised, especially since Spencer Watson's suggestion.

F. C. Hotz, of Chicago, suggests the following valuable method:

The lid-border is split by the well-known intermarginal incision (Fig. 232), after which a transverse incision is made through the lid-skin and the orbicularis muscle just below and parallel with the upper line of the tarsal cartilage. The strip of muscular fibers which covers the upper portion of the cartilage is excised, and the lid-skin is united with the upper border of the cartilage by three sutures. Each suture passes through the edge of the lid-skin, then through the upper border of the cartilage, and finally through the upper edge of the cutaneous wound (see Fig. 235). When the sutures are tied, the skin of



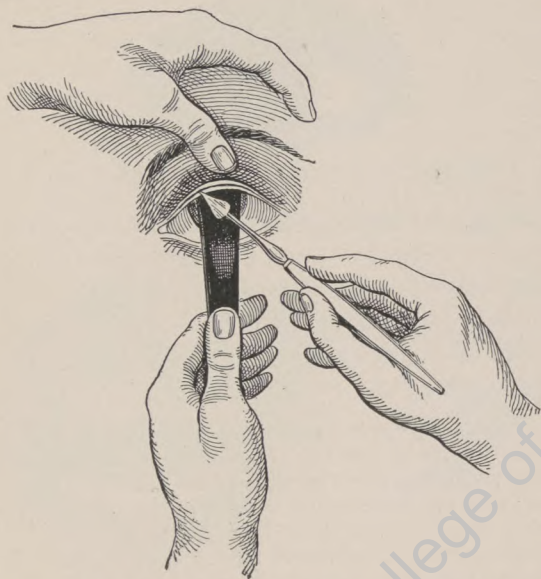

FIG. 232.—Method of making the intermarginal incision (Czermak).

the lid is drawn upward and fastened to the upper border of the tarsus. By this means a thorough eversion of the anterior edge of the split lid-border is effected, and the intermarginal incision is converted into a gaping wound several millimeters in depth. This groove is filled by a skin-graft, long and narrow and somewhat wedge-shaped, which preferably is removed from the integument behind the ear. It should be from $1\frac{1}{2}$ to 2 mm. in width, and of a proper length to fill the opening. The graft is spread out, gently pressed into the groove, and after thorough irrigation with a saline solution both eyes are covered with a compress bandage. During the first two weeks the epidermis of the graft is repeatedly shed,

and it is advisable to keep the new lid-border well lubricated with vaselin.

The fine cutaneous hairs in the transplanted flap often irritate the cornea (although Hotz has not experienced this difficulty), and thus vitiate the value of some of these operations. In order to obviate this difficulty Van Millingen proposed his *tarsocheiloplastic operation*, in which the intermarginal gap is covered with a strip of mucous membrane taken from the inner surface of the under lip.

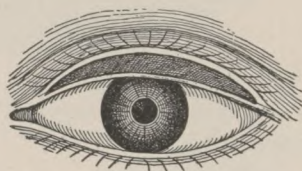

FIG. 233.—Reconstruction of the lid-border (Hotz).

Operations for Entropion.—Several methods of correcting spasmodic entropion have been referred to on page 232. **Gaillard's suture** is also useful; the skin of the lid is temporarily shortened by means of a fold caught in one or two sutures. In the *spasmodic entropion* of elderly people the following operation may be performed:

With entropion forceps a strip of skin of suitable width, parallel to the ciliary border of the lid, is pinched up and excised, together with the subjacent fibers of the orbicularis muscle. The wound is then closed with silk sutures and dressed in the ordinary way. The sutures are removed on the third day.

Instead of excising a horizontal fold of skin, excision of a triangular portion may be performed (Von Graefe). The base of the triangle is placed 3 mm. from the ciliary margin, and the width and length are according to the looseness of the tissues. After the



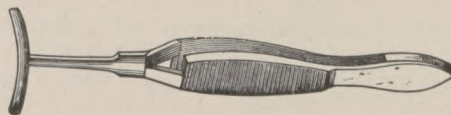

FIG. 234.—Cross-bar entropion forceps.

flap is excised the margins are freed and brought together with sutures, but no sutures are applied to the horizontal incision. If necessary, the subjacent tarsal cartilage may be removed.

In organic entropion an operation must be performed which will not merely evert the misplaced border, but also alter the curve of the tarsal cartilage, which usually has become thickened. Two operations will be described:

Burow's Operation.—This operation is designed to relieve entropion of the upper lid following trachoma. It is performed as follows:

The upper lid is thoroughly everted, and the gray-white scar-line (see page 282) which runs parallel with the margin of the lid is exposed. At the temporal end of this line an incision is made sufficiently large to admit a fine grooved director, which is now pushed to the nasal side of the lid between the skin and the conjunctiva, care being taken that the point of the director is kept well beneath the cicatricial tissue. The tissue thus elevated is divided in its whole length, either with a sharp scalpel or with narrow scissors. When the operation is completed a blue line equal in length to the line of incision should appear upon the cutaneous surface of the lid. No dressing is required, or, at most, cold compresses to allay the irritation. The cicatricial contraction which ensues everts the incurved border of the lid.

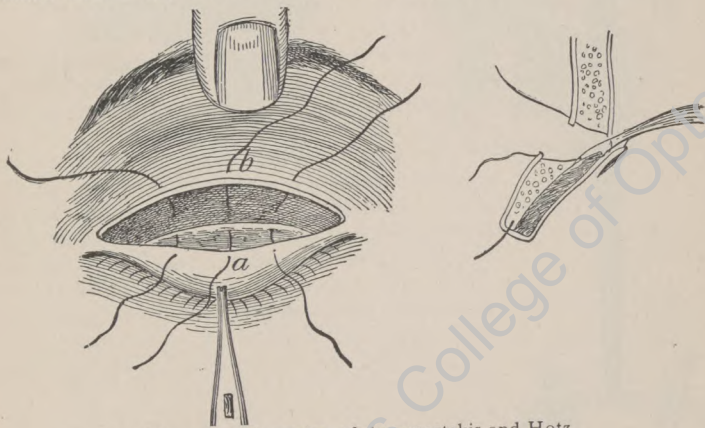

FIG. 235.—Operation of Anagnostakis and Hotz.

Although the operation is usually primarily successful this success generally does not long remain, and recurrence takes place. The operation may be repeated several times.

Hotz-Anagnostakis Operation.—This procedure, as now practised by Dr. Hotz, is described in his own words, as follows:

“A transverse incision from canthus to canthus is made through skin and subjacent tissues, but instead of being made near and

parallel with the free border (as in the former methods), the incision in this operation is to follow the *upper* border of the tarsus. It therefore describes a slight curve beginning and ending at a point about 2 mm. above the canthus, but being 6 to 8 mm. distant from the free border in the center of the lid. While an assistant is holding the edges of the wound well separated, the surgeon lifts up with forceps and excises with scissors a narrow bundle of the muscular fibers which run transversely along the upper border of the tarsus. Now the sutures, which are to include nothing but the cutaneous

wound borders and the upper border of the tarsus, are inserted. The first suture is placed in the center of the lid; the curved needle, armed with fine black aseptic silk, is passed through the lower wound border; there taken again in the needle-holder, it is boldly thrust through the upper border of the tarsus, and returned through the tarso-orbital fascia just above this border; and finally it is carried through the upper wound border (Fig. 235, *a, b*). One similar suture is placed at each side of the central one, and these three stitches are usually sufficient for our purpose—to wit, to draw the skin of the eyelid up toward the upper border of the tarsus and establish a firm union between these parts. This artificial union produces a slight tension of the tarsal skin, which, however, is sufficient to relieve any ordinary degree of entropion.

But when the lids have been badly contracted—when the palpebral aperture has become unnaturally narrow, or the free border of the lid has become entirely merged into the plane of the conjunctiva—these complicated cases require, in addition to the above operation, such surgical measures as canthotomy, the restoration of the free border either by grooving the tarsus or by grafting" (see description, p. 756, Fig. 233).

This is a most satisfactory operation, and the results in the author's experience have been excellent. If grooving the cartilage—that is, cutting a groove or narrow gutter down the center of the tarsus from one end to the other—is combined with the Hotz-

FIG. 236.—Wilder's double knife.

Anagnostakis operation the double knife and clamp devised by W. H. Wilder may be employed (Fig. 236). This knife is

also most useful for cutting the narrow graft of skin which may be required to restore the lid-border and which is applied in the manner already described (page 755).

Although the operations for trichiasis and entropion have been separated in the descriptions, it must be remembered that these two conditions are constantly associated, and hence their surgical treatment in most particulars is identical. Many other operations for the relief of these and other lid-affections have been devised, but necessarily the author is limited to a few standard methods, and especially to those which have given him personal satisfaction.

Operations for Ectropion.—If ectropion is associated with relaxation of the tissues, as is often seen in old people,

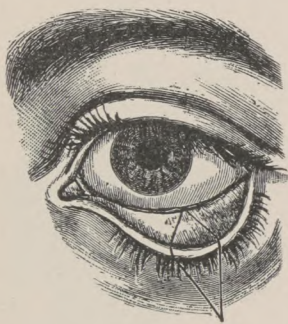

FIG. 237.

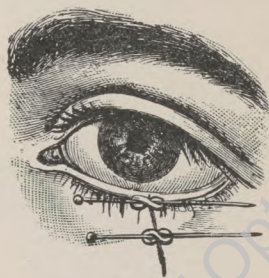

FIG. 238.

FIGS. 237, 238.—Adams's operation for ectropion by excision of a V-shaped piece of the lid (Lawson).

excision of a V-shaped piece of the whole thickness of the lid may be practised. This procedure may be understood by a reference to figures 237 and 238. Instead of making the triangular excision, as it is in the illustration, it may be placed at the external canthus, and thus disfiguring scars are avoided.

In place of Adams' operation for shortening the lid-border Müller's modification of Kuhnt's operation may be practised and can be commended.

Kuhnt-Müller Operation.—With a broad, triangular knife, a deep incision is made into the center of the lid-margin, which divides the lid-substance into two portions, the one containing the conjunctiva

and the tarsus, and the other the soft tissues and the skin. From the first portion a triangular piece is removed by the aid of two incisions which should converge toward the fornix (Fig. 239, *A*, *ac*, and *bc*.) The two portions of the lid are next separated toward the external canthus by carrying the knife from under the margin *bc* toward *d*. Next, the V-shaped wound of the tarsus is closed

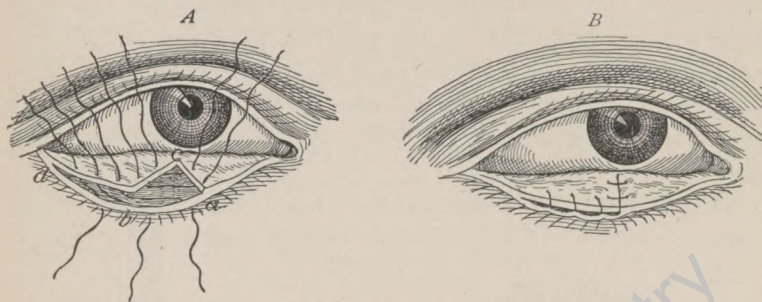

FIG. 239.—*A*, Shortening of lid-border after manner of Kuhnt and Müller;
B, Kuhnt-Müller operation, final stage (Hotz).

with sutures, and the long stretch of the skin margin, *da*, is united with the shorter margin, *db*, of the tarsus by means of sutures. Their method of application may be understood by examining Fig. 239, *B*. The puckering which occurs after these sutures are tied disappears and the lid margin becomes smooth.

Snellen's Suture Operation.—A suture armed with a needle at each end is provided. One needle is entered at the junction of the external and middle third close to the posterior border of the tarsus, and is passed down beneath the skin of the lid to a point at the summit of the lower margin of the orbit, and is there brought out. The second needle is entered at a point 5 mm. from the first, and with the other end of the thread is carried down close to the first and parallel with it. The two extremities of the suture are tied upon the cheek over a piece of drainage-tube. The same procedure is repeated with a second double-armed suture, the points of entrance being at the junction of the middle and inner third of the conjunctival surface. This operation is suited to cases of spastic ectropion. It has been employed in senile ectropion, but has under these circumstances no valuable permanent effect.

Ectropion from the contraction of cicatrices, abscesses, etc., usually requires a plastic operation (*blepharoplasty*) in which the vicious cicatrix is embraced in an incision. If the scar is small, the operation may be done in the manner indicated in Figs. 240, 241—a method which is known as Wharton Jones's operation.

A horn spatula is put into position to protect the eye, and a V-shaped incision is made. The flap is then separated sufficiently to enable the lid to be pushed up into place. The lower part of the wound is drawn together with sutures, thus converting the V into a



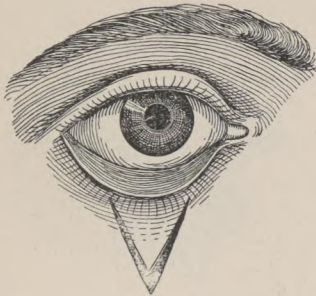

FIG. 240.

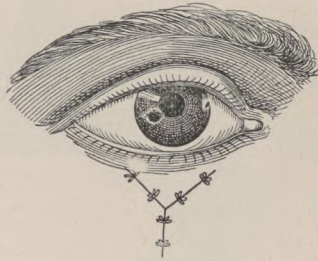

FIG. 241.

FIGS. 240, 241.—Wharton Jones's operation for ectropion.

Y. If possible, the triangular flaps must include the cicatrix which has produced the original trouble.

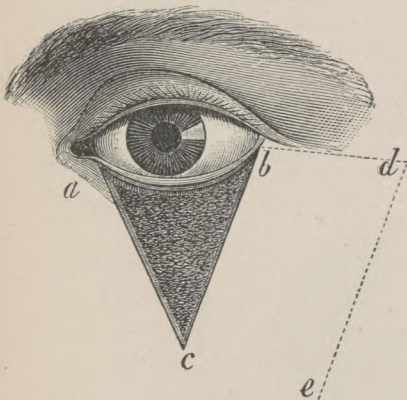

FIG. 242.

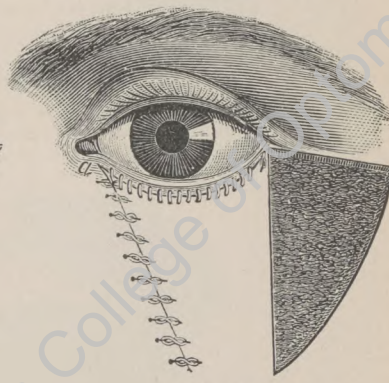

FIG. 243.

FIGS. 242, 243.—Restoration of the lower lid by Dieffenbach's method. The diseased tissue has been removed in a triangular flap, *a, b, c*. This defect is covered by a flap taken from the cheek, indicated by the dotted lines, *b-d, d-e*, with the result shown in Fig. 243. The remaining gap may be covered with Thiersch grafts.

If the cicatrix is extensive, the operation consists in dissecting out the scar, and filling the gap by transplanting a flap of skin from the forehead, temple, or cheek. Many

operations of this kind have been devised. The site and character of the lesion will in each instance determine the best method of procedure, and it would not be possible in a chap-

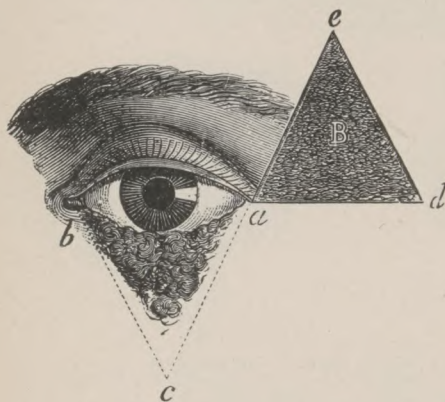

FIG. 244.



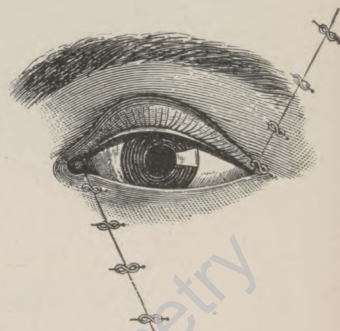

FIG. 245.

FIGS. 246, 247.—Restoration of lower lid by Burow's method. The diseased tissue is removed with the flap *a, b, c*. The horizontal incision is prolonged upon the temple and forms the basis of the triangle *a, d, e*. This flap (*B*) being removed, the cutaneous flap *a, c, d* is dissected up and drawn inward so that the angle *a* is sutured at the point *b*, and *a-d* forms the free border of the lid. *c-a* is now united with *c-b*, and *d-e* with *a-e*, with the result shown in Fig. 245.

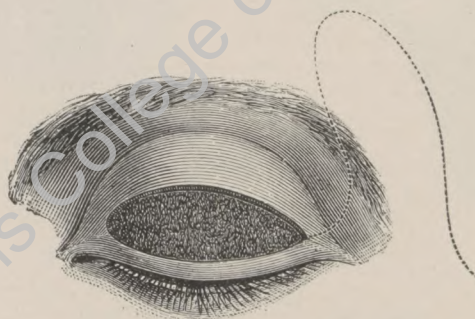

FIG. 246.—Restoration of the upper lid by Fricke's method. The diseased tissue has been removed in an oval flap. The resulting gap is covered by a similarly shaped flap taken from the temple, indicated by the dotted line.

ter of the present scope to indicate in detail the numerous ingenious methods which has been devised for the correction of cicatricial ectropion by these blepharoplastic operations, or for

the formation of an entirely new lid to replace one that has been eaten away by some disease, such as lupus.

But in order that the student may have an idea of the formation of the flaps for the relief of the deformities just referred to, Figs. 242-248, taken from Meyer's excellent treatise, are introduced, and reference to them will explain the essential features of these operations.

During blepharoplastic operations the author is accustomed to irrigate the field of operation frequently with a tepid solution of bichlorid of mercury, 1 : 10,000. When the flaps are in place and the sutures, preferably of silk, are adjusted, the whole area is thoroughly flooded with a sterilized physiologic

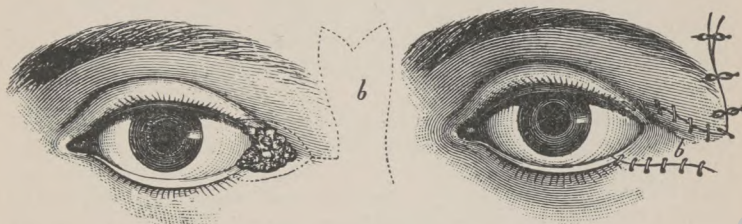

FIG. 247.

FIG. 248.

FIGS. 247, 248.—Restoration of the external angle of the lids by Hasner d'Artha's method. The diseased tissue is removed by two elliptic incisions, and the defect covered with a flap taken from the temporal region at *b*, cut in the manner indicated by the dotted line, with the result shown in Fig. 248. The same operation applies to the inner angle, the flap being taken from the nose.

salt solution. The flaps are now covered with protective, over which several layers of aseptic gauze are placed, care being taken that the gauze itself does not come in contact with the flaps, and the whole is secured with several turns of a sterile bandage. This dressing is undisturbed if there are no signs of reaction for seventy-two hours. At the end of this time it is removed, any exfoliated epithelium trimmed away, and the edges of the flaps anointed with boric acid ointment. Any gap which remains after the flaps are cut and put in position is subsequently covered with Thiersch grafts, and the same method is practised if any portion of the flap of skin should slough. If there is breaking down of the epithelium of the flaps, indicating necrosis of the upper layers, the suggestion of Gifford to scrape

the area until healthy bleeding tissue is reached, and then apply a large Thiersch graft, may be followed with advantage, although the necessity for this procedure is more likely to occur in cases in which a flap without a pedicle has been transplanted than when the flaps still retain living connection with the surrounding tissues. Sloughing of the flaps should not occur if care is taken to make them large enough to secure them in position without undue tension, and to prepare them in such a manner that they receive a sufficient vascular supply through their pedicles.

Many disadvantages are associated with blepharoplastic operations, not the least being the extensive scar which may ultimately develop in the position from which the flap was removed. To obviate these a plan originally introduced by Lefort and Wolfe has been practised with success.

Transplantation without a Pedicle.—This operation consists in transplanting skin without a pedicle from a distant part, preferably the inner side of the arm or the inner side of the thigh. The flap must be about one-third larger than the spot which it is intended to cover, to compensate for subsequent shrinking. It should be shaved down, so as to be as free as possible from subcutaneous connective tissue and fat, and may be held in place by interrupted sutures. The dressing is exactly the same as that previously described.

The primary effect of these operations is sometimes strikingly good, although as time goes on the transplanted tissue is apt to shrink and is said to disappear altogether. The author has been very much gratified with the operation of transplanting skin without a pedicle in selected cases, particularly after removal of small growths from the lower lid, and after burns causing extensive ectropion of the upper lid.

Thiersch's Method of Skin-grafting.—This consists in removing only the upper layer of the skin with a long, wide razor, which is applied flatwise to the inner side of the arm or thigh, and the desired tissue separated by to-and-fro movements with the knife, which is kept flooded with a sterile salt solution. The grafts are transferred directly from the razor to the area which they are to cover. All bleeding must be stopped before they are put in place. They may be dressed in the manner already described, or, better, surrounded with a lattice-work of protective strips covered with a compress moistened with salt solution. Thiersch grafts, as already stated, are useful as adjuncts to plastic operations. They may be utilized, however, to supply small defects in the lids and to conceal the deformity of burns around the eyes and face. They have been employed after exenteration of the orbit.

OPERATIONS ON THE CONJUNCTIVA.

Operations for Pterygium.—(a) *Excision.*—The pterygium is seized with a toothed forceps, raised from the surface of the eye, and shaved off with a Beer's knife from its corneal attachment. It is then turned backward, carefully dissected from the underlying tissues, and excised, together with a triangular piece of conjunctiva. This leaves a somewhat diamond-shaped gaping wound in the conjunctiva, which is drawn together with several sutures. If the conjunctiva overlap the corneal margin, two small vertical cuts should be made in it at right angles to the line of excision. After the apex of the pterygium has been separated from the cornea, the vascular subconjunctival tissue must be scraped away down to the sclera; otherwise there will be reattachment. The suggestion of Prince to tear loose the pterygium with a strabismus hook instead of separating the point with a knife is a very good one. Complete excision is not applicable to large nor to fleshy pterygia.

(b) *Transplantation (Knapp's Method).*—This consists in dividing the corneal attachment, turning the pterygium back, and splitting it from apex to base. The ends are then cut off, and each flap is transplanted into its corresponding upper and lower conjunctival wound, and fixed in position with fine sutures. The exposed surface of the sclerotic is covered by first dissecting up and then drawing together the conjunctiva.

McReynolds's Operation.—This operation, which is a modification of Desmarres's method, gives admirable results, and in the majority of cases, so far as the author's experience is concerned, has proved by far the most satisfactory in this affection. Dr. McReynolds describes his operation in the following words:

"Grasp completely the neck of the pterygium with strong but narrow fixation forceps. Pass a Graefe knife through the constriction and as close to the globe as possible, and then, with the cutting edge turned toward the cornea, smoothly shave off every particle of the growth from the cornea. With the fixation forceps still hold the pterygium, and with slender straight scissors divide the conjunctiva and subconjunctival tissue along the lower margin of the pterygium, commencing at its neck and extending toward the canthus, a distance of $\frac{1}{4}$ to $\frac{1}{2}$ of an inch. Still hold the pterygium with the forceps, and separate the body of the growth from the sclera with any small, non-cutting instrument. Now separate well from the sclera the conjunctiva lying below the oblique incision made with scissors. Take a black-silk thread, armed at each end with small curved needles, and carry both of these needles through the apex of the pterygium from without inward and separated from each other by a sufficient amount of the growth to secure a firm hold. Then carry these cutting needles downward beneath the loosened conjunctiva lying below the oblique incision made by the scissors. The needles, after passing in parallel directions beneath the loosened lower segment of the conjunctiva until they reach the region of the lower fornix, should emerge

from beneath the conjunctiva at a distance of about $\frac{1}{8}$ to $\frac{1}{4}$ of an inch from each other. Next, with the forceps, lift up the loosened lower segment of the conjunctiva and gently exert traction upon the free ends of the threads, which have emerged from below, and the pterygium will glide beneath the loosened lower segment of the conjunctiva, and the threads may now be tightened and tied and the surplus portion of the thread cut off, leaving enough to facilitate the removal of the threads after proper union has occurred. It is extremely important that no incision be made along the upper border of the pterygium; otherwise it would gape and would leave a denuded space when downward traction is made upon the pterygium."

The return of a pterygium after excision is not uncommon; occasionally the second growth is thicker than the primary one, and may exceptionally assume a species of keloid formation. After McReynolds's transplantation operation the author has seen no recurrences, nor has he observed the formation of cysts.

Operations for Symblepharon.—An attempt may be made to remedy this condition by dividing the adhesion and

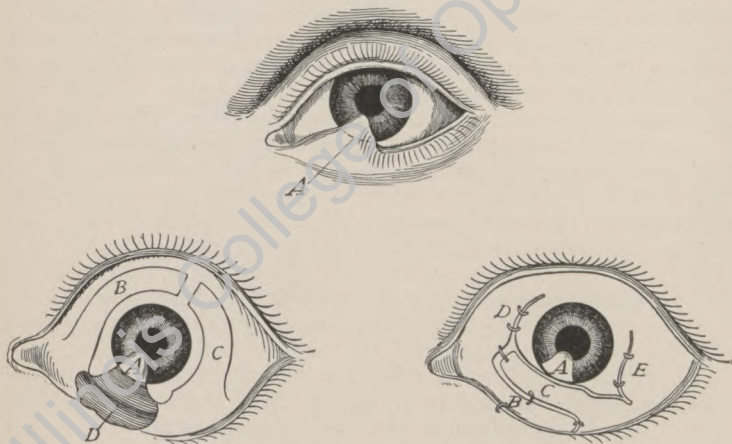

FIG. 249.—Teale's operation for symblepharon (figures from Swanzy). The symblepharon is detached at *A* and removed. Two conjunctival flaps, *B* and *C*, are formed and turned to cover the denuded surface of the eyeball and of the inner side of the lid. The conjunctival gaps are closed by sutures, *D* and *E*.

uniting the cut edges of the conjunctiva with sutures, or covering the raw surface left after severing the adhesions with flaps of healthy conjunctiva taken from the unaffected parts

of the eyeball (Teale's operation, or by dissecting back the symblepharon as far as the retrotarsal fold, doubling it upon itself so as to oppose a mucous surface to the globe, and fixing it in this position by means of a ligature which is armed by two needles and passed through the lid from the conjunctiva outward.

Dr. G. C. Harlan has devised an operation which is applicable to cases in which the whole lid is firmly and closely adherent to the ball, and is thus described by its author :

The adhesion is freely dissected until the upward movement of the ball is entirely unimpaired, and an external incision, represented at *A B* in the accompanying cut (Fig. 250), along the margin of the orbit, is carried through the whole thickness of the lid, which is thus separated from its connections except at the extremity. A thin flap, *C D*, is then formed from the skin below the lid, care being taken to leave it attached at its base line by the tissue just beneath *A B*,

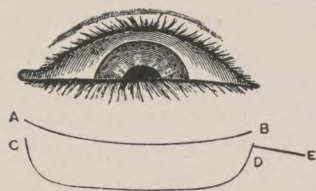

FIG. 250.—Lines of incision in Harlan's operation for symblepharon.

as well as at the extremities. On this attachment it is turned upward as on a hinge, bringing its raw surface into contact with the inner surface of the lid, and its sound surface presenting toward the ball, and held in this position by suturing its edge to the margin of the lid. In dissecting up the flap the incisions are carried more deeply into the orbicularis muscle, when the base line *A B* is nearly reached, to enable it to turn more readily. The bare space left by the removal of the strip of skin is nearly covered without strain by making a small horizontal incision, *D E*, at its outer extremity, and forming a sliding flap.

Transplantation of Rabbit's Conjunctiva and of Thiersch's Grafts.—In cases of extensive adhesion between the ball and the lids—such, for instance, as may be remedied by Dr. Harlan's operation—the transplantation of rabbit's conjunctiva has been attempted.

In this operation, after the adhesions have been severed, the raw surfaces are covered by a flap of conjunctiva taken

from a rabbit's eye, so removed as to be free from all sub-mucous tissue, and somewhat larger than the defect which it is expected to cover. It is better to insert the sutures, with which it is afterward put in place, before its removal, as they mark the position of the flap, and at the same time give a means by which it may be transferred from the eye of the rabbit to the eye of the patient. It must be kept warm and moist during the process of transferring it. All bleeding must be stopped before the attachment is made. Instead of utilizing the conjunctiva from a rabbit's eye, mucous membrane may be taken from the lip of the patient. In the experience of the author transplantation of mucous membrane is usually an unsatisfactory procedure. A much better method is to utilize Thiersch grafts for this purpose, which are cut in the manner already described on page 764, and which are especially recommended by Hotz, and which the author has used with the greatest satisfaction. The adhesions between the lid and globe are separated in the usual manner, and after all bleeding has stopped the Thiersch graft is put into position. One difficulty is encountered, namely, the movement of the lid is apt to displace the graft, especially if the denuded area is a large one, and therefore the suggestion of Hotz and May that the transplanted skin should be secured by means of a rigid support—for example, a thin piece of lead or a suitable glass prosthesis—is an important one and should be utilized whenever possible.

Operations for Trachoma.—On page 288 the operative procedures suited to cases of trachoma are briefly described. Two methods require more extended notice :

Expression (*Knapp's Operation*).—After the patient is etherized the upper lid is everted, seized at the convex border of the tarsus with a pair of fixation forceps, and drawn away from the eye so as to expose thoroughly the whole palpebrobulbar conjunctiva. If the tissue is infiltrated, it may be superficially scarified, preferably with a

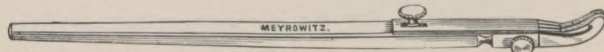

FIG. 251.—Three-bladed scarifier.

three-bladed scarifier (Fig. 251). One blade of the roller forceps (Fig. 252) is pushed deeply between the ocular and palpebral con-

junctiva, and the other is applied to the everted surface of the tarsus. The forceps are compressed with some force, drawn forward, and the infiltrated soft substance squeezed out as the cylinders roll over the surfaces of the fold held between them. This manoeuvre is repeated until all the morbid material has been ex-



FIG. 252.—Knapp's trachoma forceps.

pressed—in other words, to use Knapp's expression, until the conjunctiva has been thoroughly milked. The lower lid is treated in the same way. During the operation the surfaces should be frequently flooded with a tepid solution of bichlorid of mercury, 1 : 8000, and after the operation cold compresses may be laid on the lid for twenty-four hours.

The following day the lids should be everted, and usually a delicate grayish layer of lymph will be found covering the entire area of operation. This should be removed, the swollen mucous membrane exposed, and touched in the ordinary way with a solution of nitrate of silver, 5 or 10 grains to the ounce. Each day this treatment should be repeated until the swelling has subsided, when the daily application of a crystal of sulphate of copper is advisable.

The operation should be done thoroughly, care being taken to include the commissural portions of the conjunctiva, and the subsequent local treatment of the case must not be neglected. Expression is especially valuable in cases of spawn-like granulations (follicular trachoma) and diffuse hyaline infiltration. It may be used in cicatricial trachoma when patches of hyaline degeneration are present. If the patient suffers a relapse, as he may, the operation should be repeated. In a somewhat extended experience the author has never seen any save good results from this method of treating granular conjunctivitis. It should never be used in acute trachoma; indeed, usually no form of operative interference is permissible under these circumstances. Some surgeons consider the operation more effective if after the expression a germicide is brushed into the tissues (Weeks).

Grattage.—After the patient is anesthetized the conjunctival surface is exposed in the manner already described. The trachomatous tissue is then deeply scarified, the incisions running parallel to the margin of the lid. The surface is next rubbed with the back of the scalpel, and the conjunctiva vigorously scrubbed with an

ordinary tooth-brush carrying a solution of bichlorid of mercury, 1 : 2000. If the palpebral fissure is very narrow, canthotomy should precede the operation. The after-treatment consists in measures to prevent adhesions between the folds of conjunctiva and the conjunctival cul-de-sac, and the daily application of a sublimate solution of the same strength as that originally used for at least a week following grattage. The subsequent treatment comprises the usual antiseptic lotions and applications until cure is effected.

This operation is applicable to cicatricial trachoma and cases in the second stage of the disease characterized by sclerotic masses of trachomatous tissue. The reaction is sometimes very severe, and the author has not found this method more efficacious than expression preceded by thorough scarification.

Excision of a strip of conjunctiva containing the trachoma granules or of the exposed fornix and afterward closing the wound with sutures is practised by some surgeons and highly commended.

Another method is the so-called *combined excision*, which includes the removal of a part of the tarsal conjunctiva at the same time that the strip of infiltrated fornix is excised. In cases of chronic trachoma, associated with great infiltration and thickening of the tarsus, Kuhnt recommends *extirpation of the tarsus*. With this operation the author has had no experience.

Subconjunctival Injections.—The eye is thoroughly cleansed and anesthetized by the instillation of a 4 per cent. solution of cocaine. The patient is required to look strongly downward and inward in order to expose the supero-external portion of the eyeball. Next, the needle of a hypodermic or Pravaz syringe, properly sterilized and charged with the fluid, is introduced very much in the same manner as when an ordinary hypodermic injection is given, well beneath the conjunctiva and away from the cornea. The quantity to be injected depends upon the nature of the case and the character of the fluid employed. If, for example, bichlorid of mercury is used in a strength of 1 : 1000, each division of a Pravaz syringe would contain $\frac{1}{20}$ of a milligram of the drug. Ordinarily, a solution of bichlorid of mercury, 1 : 2000 or 1 : 4000, may be used, and from 4 to 8 minims injected. Generally, as Darier maintains, cyanid of mercury is the preferable drug, and may be used in a strength of 1 : 1500 to 1 : 5000. The injection may be rendered practically painless by adding a few drops of a 1 per cent. acoin solution to the fluid. Darier's directions are to add $\frac{1}{3}$ of a syringe-ful of a 1 per cent. solution of acoin to $\frac{2}{3}$ of a syringe-ful of cyanid of mercury, 1 : 1000, and therefore obtain a solution of

1 : 1500. Physiologic salt solution is efficient and much less painful. From 15 to 25 minims may be injected. If stronger solutions of salt are used, acoin may be added. Solutions of hetol (cyanic acid) in 1 per cent. strength have been advised by Pflueger.

The indications for these injections have been given in connection with the diseases for the relief of which they have been recommended, and, in the experience of the author, they are exceedingly useful, particularly in various inflammations of the uveal tract, the sclera, and some types of parenchymatous, as well as ulcerated, keratitis. Their value in detachment of the retina, especially solutions of salt, has been described (page 566).

OPERATIONS ON THE CORNEA.

Paracentesis Corneæ.—The local application of cocaine is usually sufficient, but in nervous subjects and young children general anesthesia may be necessary. The operation is performed as follows :

The cornea is punctured near its lower margin, or, in the case of an ulcer, through its floor, with a paracentesis needle constructed with a shoulder to prevent an undue depth of entrance, and inserted at an angle of 45° with the point of contact ; or with a broad needle held flatwise, the point being kept well forward so as to avoid wounding the lens. By rotating the needle slightly on its long axis the lips of the opening are separated and the contents of the aqueous chamber more readily escape. The needle must be



FIG. 253.—Paracentesis needle.

withdrawn slowly, lest a sudden gush of aqueous cause prolapse of the iris. The eyeball may be steadied with a spring speculum (see Fig. 255) or fixation forceps (see Fig. 256), provided the former does not put too much pressure on the globe, or the lids may be separated by the surgeon's fingers. If it is necessary to reopen the wound, the probe end of the instrument should be used.

Application of the Actual Cautery.—The indications for this application in corneal disease are given on page 325. If possible, a suitable galvanocautery should be employed. If this is not at hand, a platinum probe held by a handle similar to the one which is attached to a laryngoscope mirror will suffice. The operation is done as follows :

A few drops of cocain solution are instilled to produce anesthesia, and the probe or the point of the cautery is brought to a red heat, transferred to the area of disease, and all the sloughing material, and particularly the edge of the ulcer, is gently but thoroughly cauterized. It is not necessary to burn beyond the edge of the ulcer into sound tissue. The extent of the ulcerated area, even to the finest spot characterized by loss of epithelium, may be ascertained by the use of fluorescein, but it should be remembered that this drug also colors, but less vividly, diseased epithelium, and hence is apt to stain the epithelium for some distance surrounding the ulcer. Ulcers with much necrotic tissue on them stain yellow. The separation of the lids with a stop speculum is needless; in fact, this is disadvantageous on account of the pressure it exerts upon the eyeball. They may be parted by the hands of the operator himself. After the operation the eye may be washed out with boric acid solution, a drop of atropin instilled, and a bandage applied.

Operation of Saemisch: Saemisch's Section.—The upper lid being raised on an elevator by an assistant, the surgeon proceeds as follows:

The conjunctiva below the cornea is seized with fixation forceps, a cataract knife is entered on one side of the cornea, with its cutting-edge forward, carried across the anterior chamber to the other side of the ulcer, and the section made directly through the diseased area, evacuating the collection of pus in the layers of the cornea and at the bottom of the anterior chamber. If the hypopyon is tenacious, this may be removed by inserting a delicate pair of forceps through the incision and seizing the slough, or it may be washed out with a specially devised syringe. If the pus reaccumulates, the wound should be reopened with a probe and the contents of the anterior chamber again evacuated.

A great objection to this operation is the danger of prolapse of the iris.

Operations for Staphyloma.—If the measures used to prevent the formation of staphyloma have been unsuccessful (pages 324 and 335), an operation must be done for its relief. In partial staphyloma vision may sometimes be improved by iridectomy, and even by a double excision of the iris, but very often these measures fail, and then its removal may be necessary.

A useful operation for the reduction of the size of a partial staphyloma is recommended by Berry:

A cataract needle is introduced through the base of the staphyloma and held in one hand. An elliptic piece of the cicatricial tissue of which the staphyloma is composed is then cut out by making one incision at the one side of the needle with a cataract knife,

and another from the other side, converging toward the first, and in such a manner that the portion held by the needle, and consequently the needle itself, is cut out. The dressing consists of a firmly applied antiseptic bandage, and usually it is necessary to continue the bandage for some time until flattening of the mass has been secured.

After excision of a small staphyloma it is sometimes possible to promote healing by uniting the resulting wound margins with fine silk sutures.

De Wecker's Method.—This is suited to complete staphyloma limited to the cornea, and is thus described by its author:

Four sutures should be inserted in the conjunctiva after it has first been carefully detached from the corneal margin almost as far as the equator of the eye. In order to avoid confusion at the moment of tightening the threads, the precaution should be taken of having them of different colors. The removal of the staphyloma is performed by transfixing it through the middle and cutting outward, then seizing the end of the flap thus formed, and removing the rest with scissors. Care must be taken that the lens escapes from the eye. When this is ascertained, the sutures in the conjunctiva are tightened and the conjunctiva drawn over the wound.

In most instances of complete staphyloma, with participation of the sclerotic, the best operation is enucleation or one of its substitutes.

Tattooing the Cornea.—In order to conceal the disfigurement of a dense leukoma it has been suggested to tattoo the white tissue. This is done as follows:

India-ink rubbed up with water into a fine paste is placed close at hand. After the cornea is rendered anesthetic with cocain, the eye is steadied with the fingers, and a drop of the pigment is applied to the surface of the leukoma, and the ink pricked into place with the needles. These needles may be fixed exactly at the same level, precisely as if they were all fastened into a small circular piece of cork, or they may be placed side by side (Fig. 254). Finally a



FIG. 254.—Tattooing needle.

single needle, somewhat of the type of an ordinary cataract needle, may be employed, and the pigment pricked into the tissue with little stabs made in an oblique direction. According to Dr. Noyes, the pigment should be prepared by allowing the India-ink stick to soak for several hours in water until it becomes of the consistence of thick paste. A piece of paste equal to the size of the spot to be

colored is then placed upon the leukomatous area and pricked into position with the needles. The tattooing should proceed until a uniform black surface is secured. The excess of pigment can be flooded away with a saturated solution of boric acid. It has been suggested by some surgeons to use variously colored pigments in order to attempt to reproduce the colors of the iris.

The principal operations for *conical cornea*, the method of removing a foreign body imbedded in the cornea, and the manipulations necessary for closing *scleral wounds* have been described (see pages 355, 357, 372).

OPERATIONS UPON THE IRIS.

Iridectomy.—The following instruments are necessary: Stop speculum, fixation forceps, bent keratome, iris forceps,



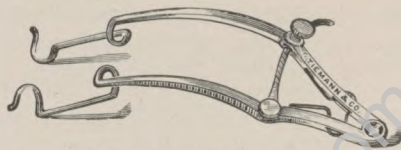

FIG. 255.—Eye speculum.

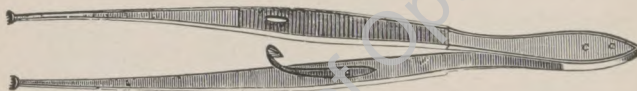

FIG. 256.—Fixing forceps.



FIG. 257.—Keratome.



FIG. 258.—Curved iris forceps.

blunt hook, iris scissors, and horn spatula. The preparation of the patient is described on pages 738, 797, 798. The operation is performed thus:

The patient being in a recumbent position and the eye being under the influence of cocain, unless the case is one of glaucoma, when a general anesthetic is preferable, the surgeon separates the lids by means of a speculum, fixes the eye by seizing with forceps the conjunctiva and subconjunctival tissue at a point directly

opposite to that of the proposed section, and introduces the lance-shaped keratome in the following manner: The point of the knife is brought into contact with the apparent corneo-scleral margin, or, in some instances, about a millimeter from the junction of the sclera with the cornea, and in a direction at right angles to the cornea, which direction it keeps until the point just penetrates the anterior chamber. The handle is then well depressed, so that the point of the knife shall not wound the iris or lens, while the blade is slowly thrust onward until the section is of the desired extent (Fig. 262). The knife is then slowly and cautiously withdrawn, with its point well forward toward the posterior surface of the cornea, so as to allow a slow escape of the aqueous humor and to avoid scratching the capsule of the lens.

The *first stage* being completed, the fixation forceps is handed to an assistant, who rotates the globe a little downward, if the section has been made upward, and the surgeon introduces the curved iris forceps, expanding the blades so as to grasp the pupillary margin, cautiously withdrawing the forceps with the included portion of the iris, and snipping off the latter close to the wound by one or two cuts with a delicate pair of curved scissors (Fig. 260).

If the anterior chamber is very shallow, it is safer to substitute for the lance-shaped instrument a Graefe cataract knife, making a puncture and counterpuncture, and then cutting in the same manner as when the corneal section in cataract extraction is made (see page 801).

If the section of the iris should cause hemorrhage into the anterior chamber, an attempt may be made to remove the blood by separating the lips of the wound with a metal spatula (Fig. 261) and making very cautious pressure on the cornea, but tritulating movements carried on to any great extent are done



FIG. 259.—Blunt hook.

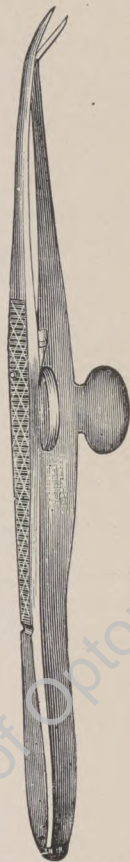

FIG. 260.—Iris scissors.

FIG. 261.—Spatula and probe.

at the risk of bruising the lens and causing cataract. The conjunctival cul-de-sac is disinfected with a warm saturated boric acid solution, and the length of the wound, and especially its angles, are

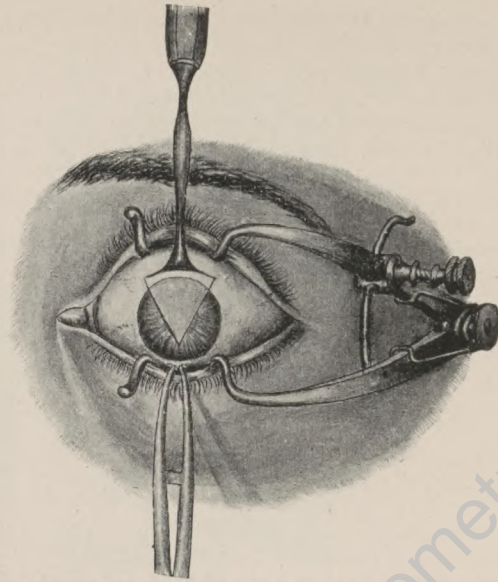

FIG. 262.—Operation of iridectomy; keratome within the anterior chamber.

inspected to see that the iris is not entangled. Should there be any entanglement of the iris, this must be carefully disengaged with the spatula or olive-pointed probe until the angles of the wound are en-

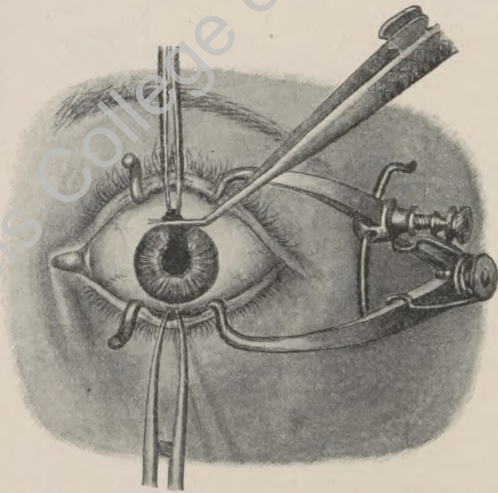

FIG. 263.—Operation of iridectomy; excision of the piece of iris.

tirely clear of iris tissue and the pillars of the coloboma perfectly in place. If the wound appears clear, the eye is dressed in the same manner as after cataract extraction (page 805). One or both eyes may be bandaged. The author prefers to bandage both of them for the first forty-eight hours. Usually the healing is kind, the anterior chamber is quickly restored, and the bandage may be removed at the end of forty-eight hours, and the patient directed to wear a shade or dark glass.

This, in general terms, describes the method of performing an iridectomy, which, however, may require certain modifications according to the indications and according to the judgment of the operator.

1. *Position of the Operator.*—The operator may stand behind the patient's head and push the knife from him if he is making an upward section, or he may stand in front of the patient and push the knife toward him in a similarly made section. The latter procedure has been recommended if the anterior chamber is shallow, as the operator can more readily watch the point of the knife. This direction refers to the lance-shaped keratome. The author prefers to stand behind the patient's head.

2. *Point of Entrance of the Keratome.*—This depends upon whether the iridectomy is for optical purposes or for the relief of increased intra-ocular tension. If for the former, its position should be exactly at the apparent corneoscleral border; if for the latter, farther back, about 2 mm. from this position, passing through the sclera.

3. *Position of the Iridectomy.*—If the iridectomy is for optical purposes, the point of selection is governed by the condition of the cornea. The best position for an artificial pupil is inward or inward and downward, other things being equal. In optical iridectomy good results are obtained and pain lessened by drawing out that portion of iris which is to be excised with a small blunt hook.

If the operation is to restore a pupil to an iris which has been bound down by extensive synechiæ, that portion of the iris is excised which is least attached. Generally it is best to perform the section upward and make a broad iridectomy. The same is true if the operation is performed for a partial

cataract, although its exact position must be governed by the condition of the lens.

4. *The Width and Depth of the Coloboma*.—A glance at the accompanying figures explains three forms of iridectomy—namely, a broad peripheral iridectomy, as in glaucoma; a small iridectomy, with preservation of the ciliary border; and a narrow iridectomy—for instance, for optical purposes.

Iridotomy (*Irotomy*).—This operation, which is designed to manufacture an artificial pupil, is commonly selected for cases in which the lens is absent, as after cataract extraction, and in which the pupil has become entirely occluded on account of iritis. It may be performed by simply splitting the fibers of the iris with a broad needle, the retraction usually affording a sufficient pupil; or a blunt hook (see Fig. 259) may be introduced and the operation converted into a small iridectomy; or a triangular-shaped piece of the iris may be excised with delicate scissors introduced through a corneal wound. Ordinarily the method of de Wecker is the one which is employed. This is performed as follows:

A small triangular keratome, preferably fitted with a shoulder, is entered below into the apparent corneoscleral margin, if the iris is drawn upward, and pushed on until an incision of about 5 mm. is



FIG. 264.

FIG. 265.

FIG. 266.

FIGS. 264-266.—Fig. 264, broad peripheral iridectomy. Fig. 265, small iridectomy with ciliary border preserved. Fig. 266, narrow iridectomy for optical purposes (modified from Swanzy).

made. It is then slightly withdrawn and again reinserted, this time causing the point to pierce the iris or the membrane which it is desired to divide. The instrument is now withdrawn, and the delicate forceps scissors of de Wecker are introduced as follows: The instrument is inserted flatwise with closed blades through the wound. One blade is now made to pass through the opening in the iris or

membrane and the other in front of it. The blades are now pushed onward as far as necessary, closed after the manner of a pair of scissors, and withdrawn. The cut thus being made across the line in

FIG. 267.—DeWecker's pince-ciseaux.

which there is the greatest tension, retraction takes place, and if the operation is successful, a useful pupil results. Sometimes, instead of a single cut, two cuts are made, slightly diverging from the entrance point in the iris or membrane, thus loosening a narrow, tongue-shaped portion, which afterward curls up toward its base.

Dr. Lewis S. Ziegler, of Philadelphia, for cases of membranous occlusion of the pupil following cataract extraction makes a V-shaped iridotomy, or capsulotomy with a Hays knife-needle.

Iridocystectomy, designed by Dr. Knapp, is performed by this surgeon as follows:

A Beer's knife is made to pierce the cornea 3 or 4 mm. above the lower corneal border, opposite the scar from extraction, and to transfix the iris or pseudopupillary membrane by an opening 3 or 4 mm. long. The knife is now withdrawn, and with a blunt hook the lower lip of the incision in the iris or membrane is seized, drawn out of the wound of entrance, and abscised close to the cornea. The subsequent treatment is the same as that which is suited to iridectomy. This operation the author has practised with satisfaction.

Division of Anterior Synechiæ (*W. Lang's Operation*).—This operation is performed with a pair of knives closely resembling Knapp's discission knife-needle. The one is sharp- and the other blunt-pointed. First, the sharp-pointed instrument is entered through the corneal tissue at a point favorably located for giving a fair lateral movement. It is then withdrawn, and the blunt-pointed knife passed through the same opening across the anterior chamber, with its cutting-edge in contact with the synechiæ. Then by a slight sweeping movement these are divided. Occasionally the iris stretches so freely that it is difficult to sever it. Practically no reaction follows the operation, and the subsequent treatment consists in the use of atropin and a compress bandage. If it has been successful, the iris may be dilated and the distorted pupil become round.

This operation, according to Lang, is suited to adhesion of the iris or capsule to the wound after cataract extraction, to traumatic

prolapses where a broad width of iris is clamped in the scar, to small adhesions due to perforating wounds or ulcers, and, finally, to large adherent leukomas. In the last group the effects are the least satisfactory.

OPERATIONS UPON THE SCLERA.

Sclerotomy (*Anterior Sclerotomy*).—This is an operation first performed by Quaglino, and improved and advocated by de Wecker, which is practised for the relief of glaucoma, and in the hands of some surgeons is made to substitute the operation of iridectomy (see page 489). It is especially recommended in glaucoma simplex with deep anterior chamber, in inflammatory glaucoma with atrophy of the iris, and when iridectomy fails to reduce tension or to relieve the pain of old, blind glaucomatous eyes. It is performed as follows:

A narrow Graefe's cataract knife, or a specially constructed knife known as a *sclerotome*, is passed through the sclerotic, 1 mm. from the margin of the clear cornea in front of the iris, and brought out at a corresponding point on the other side—i. e., the puncture and counterpuncture are placed as if the surgeon intended to form a flap 2 to 2.5 mm. in height out of the upper (or lower) part of the cornea. The puncture and counterpuncture are enlarged with a slight sawing movement of the knife, which is slowly withdrawn before the section is complete, leaving the central quarter of the sclerotic

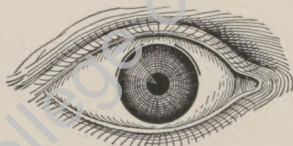

FIG. 263.—Lines of incision in sclerotomy.

flap, and as much of the conjunctiva as possible, except where punctured, undivided. Thus, at the upper (or lower) margin of the cornea there remains a bridge formed of sclera which connects the parts below it. If prolapse of the iris occurs, replacement should be attempted with a horn spatula. In the event of failure the prolapsed iris must be excised and the sclerotomy converted into an iridectomy. Preceding the operation, eserine should be used to contract the pupil, and this drug must be continued during the process of healing.

Posterior Sclerotomy.—This is performed by entering a Graefe cataract knife at a point between the external and inferior recti muscles, 8 mm. from the corneal margin, and passing the blade through the sclera toward the center of the eyeball to a depth of

4 to 6 mm. As the knife is slowly withdrawn it is made to execute a quarter turn, the effect being the formation of a slight triangular wound, which, according to Parinaud, favors filtration. This operation is employed in hemorrhagic glaucoma, preliminary to iridectomy (see page 486), especially when the anterior chamber is very shallow, and in retinal detachment (see page 565).

Internal sclerotomy is practised by de Wecker and by de Vincentiis under the name of incision of the tissue of the angle of the iris. The incision is similar to anterior sclerotomy, with omission of the counterpuncture, in place of which the arches of the pectinate ligament are incised.

OPERATIONS ON THE GLOBE AND REMOVAL OF FOREIGN BODIES.

Enucleation of the Eyeball.—The following instruments are necessary: A stop speculum, fixation forceps, dissecting forceps, strabismus hook, and a pair of scissors curved on the flat (enucleation scissors).

The patient, being fully etherized, the lids are held apart with a stop speculum while the surgeon divides the conjunctiva and adjacent fascia with scissors in a circle as close as possible to the margin of the cornea. This is sometimes called "circumcising the cornea." The tendons of the ocular muscles, beginning with the superior rectus, are then successively raised upon a strabismus hook and divided. The eye being made to start forward by inserting the stop speculum somewhat more deeply, the eye is drawn forward, the face of the patient being turned toward the operator, and the curved scissors are introduced between the severed conjunctiva and the freed eyeball, and made to follow the curve of the latter until the optic nerve is reached, when the blades are expanded and the nerve seized and cut squarely off. The attachments of the oblique muscles and the remaining tissue which may cling to the eyeball are then severed. Subsequently the conjunctival wound is closed with a few interrupted sutures.

Hemorrhage is usually not severe, and is readily controlled by pressure. After freely irrigating the socket with a bichlorid solution, it may be dusted with iodoform and a full antiseptic dressing should be applied.

The operation just described is sometimes known as Bonnet's method. The eye may also be removed by what is known as the Vienna method, as follows:

The only instruments necessary are a pair of strong scissors and toothed forceps. The tendon of the internal rectus, together with the overlying conjunctiva, is seized in one grasp with the forceps. It is then divided and the stump retained in the grasp of the instru-

ment. With the scissors the inferior rectus and superior rectus are now divided, together with the overlying conjunctiva. The globe is drawn forward, rotated outward, and the optic nerve divided. The operation is concluded by cutting the external rectus and the two oblique muscles close to the globe. This operation can be rapidly performed. It, however, does not always yield as good a stump as the more slowly performed procedure previously described.

The methods of enucleation just described were almost universally employed until recent years. The technic, however, has been materially improved, chiefly by the various methods of suturing the tendons to the conjunctival bed to prevent their retraction. Suker sutures the severed ends of the recti muscles one to the other, after which the conjunctiva from above and below is brought over the muscle-stump and fastened with a continuous suture, which also attaches the conjunctival covering to the muscle-stump. H. Schmidt secures each rectus tendon with a catgut suture and makes a slit in the conjunctiva over each muscle, in which then the divided conjunctiva is fastened. The conjunctiva is brought together with a continuous suture. Priestley Smith pinches up a narrow horizontal fold of the conjunctiva over the internal rectus, so as to include the subjacent connective tissue and muscle, and carries a black silk suture through these structures with a curved needle, the suture being tied firmly but not too tightly. In a similar manner the other straight muscles are attached, after which the enucleation is carried out in the usual manner and the conjunctival aperture closed with one or more vertical sutures. The author has operated in the following manner with satisfactory results:

The conjunctiva is divided as close as possible to the corneal margin; each rectus tendon is next exposed and caught upon a hook, precisely as in the operation for strabismus, and is secured with a double-armed black silk suture, which is knotted upon it. The eyeball is now enucleated with the least possible disturbance of the relations between the conjunctiva and the underlying structures, and a small ball of sterilized gauze is inserted into the capsule of Tenon, precisely in the manner in which a Mules's sphere would be so placed in the operation of implantation. Each rectus tendon is now drawn forward to the edge of the cut conjunctiva, and securely fastened with the ends of the same suture which had originally secured the tendon and which have been left long; that is to say, the tendon is brought forward somewhat as it would be in the opera-

tion of advancement. The wad of sterilized gauze, which has served its purpose of checking entirely the hemorrhage and keeping, for the time being, the cavity bulged out as it was when occupied by the globe, and therefore facilitating the advancement of the tendons, is now removed, and the edges of the conjunctiva and capsule of Tenon are united with interrupted vertical sutures. The usual dressing is applied, both eyes being bandaged for twenty-four hours.

The effect of these operations is to give a movement to the conjunctival bed very much greater than that which is secured after the ordinary enucleation.

Accidents.—(a) *Hemorrhage.*—Occasionally severe hemorrhage occurs during the enucleation of an eyeball, sometimes caused by an anomalous distribution of the vessels. If necessary, the orbit can be packed with antiseptic gauze. The tissues of the orbit may become very much infiltrated with blood and puff out in an alarming manner. The blood-clot, however, will gradually be absorbed, and usually no harm results.

(b) *Perforation of the Sclera.*—Sometimes, especially in a ball having very thin walls, the sclera is punctured in the endeavor to cut the optic nerve. This simply complicates the operation, because it is more difficult to remove a collapsed ball than one which is distended. Should the operator be so unfortunate as to cut through the sclera and leave a portion of it remaining behind, he must proceed to search for the fragment, which can be picked up with forceps, and cut it off, together with the nerve.

(c) *Consecutive or Secondary Hemorrhage.*—Occasionally a consecutive or secondary hemorrhage occurs after enucleation. The bandages should be removed, the lids separated, the blood-clot removed, the orbit irrigated with an antiseptic fluid, and, if pressure fails to stop the hemorrhage, a packing of antiseptic gauze should be inserted.

The *after-treatment* of an enucleation consists in placing the patient in bed, certainly for the first few days. No severe pain ought to follow an enucleation, and decided headache, elevation of temperature, and restlessness may indicate meningeal complication. In a certain number of instances meningitis has followed the operation, especially when it has been

performed on an eye within which suppuration is taking place. Under modern methods of operating and with antiseptic precautions this accident is fortunately a rare one.

Insertion of Artificial Eyes.—An artificial eye may be inserted as early as the second or third week after an enucleation of the eye; indeed, some operators insert it at a much earlier date. For the first week or two the artificial eye should be smaller than that which is a perfect match for the opposite side. The eye may then be exchanged for one which in size is as nearly as possible a match for the fellow-eye. At first the eye may be worn for several hours at a time. Soon it can be worn all day, but it never should be allowed to remain in the socket during the night. It is not necessary to keep an artificial eye in water during the night. It should be washed with a little alcohol and water, and allowed to dry. The wearer of an artificial eye must be cautious that the enamel is always smooth.

In order to insert an artificial eye, the upper eyelid is seized between the fingers of the left hand and drawn gently down and out, and the larger end of the shell is inserted vertically beneath it, then brought to a horizontal direction, while at the same time the lower lid is pulled down, when the shell slips into place. In order to remove an artificial eye, the head of a large pin is inserted beneath its lower margin, the lower lid



FIG. 269.—Average artificial eye or shell.



FIG. 270.—Solid artificial eye.

being at the same time depressed, while the eye is tipped upward and forward, when the pressure of the upper lid will force it out. Very soon patients become exceedingly expert in taking out and introducing artificial eyes, and do not require the aid of a pin in making the manipulation just described.

One of the chief objections to the shell-shaped prosthesis, or artificial eye, is the fact that in its hollow undersurface tears

and mucus may accumulate, while its thin edges may bruise the conjunctival bed. To obviate this difficulty the so-called "reformed artificial eye" has been introduced, largely through the efforts of Professor Snellen, which consists of a double-walled shell, or sometimes of a solid eye, the smooth rounded contour of which neutralizes the objections to the thin edges of the old-fashioned shells. When an eye of this character is placed in the socket after a properly performed enucleation with suture of the tendons, the movements are nearly as good as those which follow Mules's operation.

Instead of the operation of enucleation, certain substitutes have been proposed, the most important of which are:

Evisceration of the Eyeball.—This consists in an evacuation of the contents of the eye, the sclerotic being unmolested, and closure of the scleroconjunctival wound with sutures, thus forming a movable stump for the artificial eye.

The instruments required for the operation are a speculum, fixation forceps, a narrow knife, a pair of scissors, and an evisceration spoon. It is performed as follows:

The speculum being introduced, the conjunctiva is loosened around the cornea; the anterior chamber is transfixated with the knife on a level with the horizontal meridian, the lower portion of the cornea separated, the flap seized with forceps, and the remainder of the cornea cut away at the corneoscleral margin. With the evisceration scoop the contents of the globe are thoroughly evacuated, care being taken that nothing is left behind, especially none of the choroidal tissue. The cavity of the globe is thoroughly wiped out with sterilized cotton-wool, and all bleeding is stopped. The edges of the conjunctiva are united by means of a suture similar to the string which draws shut a tobacco-pouch—a suture sometimes called the "*tobacco-pouch suture*," or by interrupted sutures. These may include the conjunctiva alone, unless this is very much macerated, when it may be necessary to include the sclera. The author is accustomed to suture both the sclera and the conjunctiva.

Considerable pain may follow the operation, together with edema and swelling of the surrounding tissues. In order to avoid this, it has been recommended to introduce a horse-hair drain, and Prince has suggested wiping out the cavity with carbolic acid in order to allay the pain.

The chief indication for evisceration is panophthalmitis (see also page 449), although it may also meet the indications

which are mentioned below in connection with Mules's operation. Evisceration is contraindicated by sympathetic inflammation or irritation, malignant disease, and much shrunken eyeballs. Although the stump after evisceration is primarily more voluminous than that which is secured after an enucleation, subsequent shrinking of this stump ultimately renders the cosmetic effect of the operation no better than that which is secured by a properly performed enucleation, while its inconveniences are much greater.

Evisceration of the Eyeball, with Insertion of an Artificial Vitreous.—Mules's Operation.—Mr. Mules has modified the operation of evisceration by the introduction of a glass ball into the cavity of the sclera. The operation is performed as follows :

After general anesthesia a stop speculum is introduced, and the conjunctiva dissected from the corneoscleral attachment in all directions to the equator of the ball without disturbing the muscles. The cornea and 1 mm. of the scleral margin are removed in the manner described under evisceration. Next the contents of the globe are emptied by any convenient method, a small evisceration scoop being a satisfactory instrument. Great care must be taken to remove the entire contents, leaving a perfectly clean, white sclera. Hemorrhage is controlled by packing the scleral cavity with sterilized gauze, and by frequently irrigating it with a tepid solution of bichlorid of mercury, 1 : 5000. A glass or gold sphere of such size that it may be introduced within the scleral cup without difficulty is selected, its introduction being facilitated by slitting the sclera vertically for about 4 mm. at the upper and lower margins of the opening. The introduction of the glass sphere is further facilitated by the use of an instrument specially devised by Mr. Mules for this purpose. The concluding steps of the operation consist in stitching the sclera vertically, the conjunctiva horizontally, and applying a full antiseptic dressing. The greatest care should be exercised to secure absolute asepsis during the operation and at the subsequent dressings. The patient should be confined to bed for at least four or five days. Considerable reaction may follow, and marked chemosis of the conjunctiva. This may be controlled by the continuous application of cold, and probably be avoided by not removing the bandage for forty-eight or even seventy-two hours. Mr. Mules recommends that the sutures should be of catgut ; the author prefers silk sutures.

The chief *indications* for this operation are ruptured or injured eyeballs, when the sclera is not too much lacerated, and

when the accident is of recent date; staphyloma of the cornea and sclera, or complete leukoma; absolute glaucoma; buphthalmos; and non-traumatic iridocyclitis. The chief *contraindications* are suppuration of the eyeball; morbid growths; much shrunken eyeballs, the contents of which have undergone bony or calcareous change; sympathetic ophthalmitis, sympathetic irritation, and pathologic conditions of the eyeball which are likely to produce either of the last-named affections; extensive injuries of the eyeball, with much bruising and laceration of the sclera; dacryocystitis; and ocular conditions demanding enucleation or its equivalent in very old persons.

Implantation of an Artificial Globe in Tenon's Capsule After Removal of the Eyeball (*Frost-Lang Operation*).—The eyeball is enucleated in the ordinary manner, and, after all bleeding has been checked, a gold or glass sphere is inserted within Tenon's capsule. The capsule and conjunctiva are next sutured over the artificial globe with silk sutures, the tendons of the ocular muscles having previously been secured by one of the methods described under enucleation. The subsequent treatment is the same as that suited to Mules's operation.

Several modifications of this operation have been suggested—for example, by H. McI. Morton and C. A. Oliver. The former surgeon endeavors to suture the opposing recti muscles so that they shall maintain as nearly as possible the same relationship to the implanted ball which they did to the eye; the latter surgeon secures the lateral and vertical recti by long, continuous catgut sutures, and after enucleation and implantation, sutures the divided recti together, thus inclosing the sphere within the capsule.

Sponge-grafting into the orbit for the support of an artificial eye has been suggested by Claiborne and Belt, and Suker wraps the glass sphere in a layer of sponge before its implantation.

Recently, a number of surgeons have recommended, in place of the insertion of a glass or gold sphere within Tenon's capsule, the use of paraffin spheres, and admirable results have been reported, especially by Charles Nelson Spratt. He uses a suitably sized paraffin sphere and places it within Tenon's

capsule. Following this, the superior rectus is sutured to the inferior by a mattress suture, and the two lateral recti by a similar suture. Tenon's capsule is closed over the globe by a cat-gut purse-string suture. Finally, the conjunctiva is closed with a similar suture.

Dr. L. Webster Fox has devised an operation which consists of *implantation of a glass or gold ball into the orbit after remote enucleation of an eyeball*. It is performed as follows:

"If the operation is to be performed on the right orbit, the eyelids are separated by a speculum, the conjunctiva is grasped up and in above the inner canthus, and the tissues are well pulled out. Next, a Beer's knife, or curved keratome, is passed through the tissues somewhat obliquely and well down into the orbit, and an opening made large enough for the insertion of the globe behind the tissues. This opening may be enlarged with curved scissors to the desired size. When ready, a gold ball is inserted through the opening, which is closed with two stitches and over which a shell is placed, modeled after an artificial eye. The eyelids are then closed over this shell, which is left in place for twenty-four hours. The stitches are taken out on the third day. If the operation is to be performed on the left orbit, the incision is made up and out above the external rectus muscle and the dissection carried out as above described."

Opticociliary neurotomy and neurectomy have been employed as substitutes for enucleation, and are still performed by some surgeons, but in the opinion of the author they are rarely to be recommended.

Removal of Metallic Foreign Bodies from the Interior of the Eye.—For this purpose, as has already been noted on page 375, a giant magnet may be employed (the Haab pattern), and the body drawn into the anterior chamber, or, having been properly localized by means of the X-rays, it is removed by means of a large magnet or one of more moderate size (the Sweet model), through a suitably placed scleral incision which directly overlies the position of the metal. The extension-point of the magnet, however, does not enter the sclera.

Haab's Operation.—This may be performed as follows, according to this distinguished operator's directions:

After the usual aseptic preparations and thorough cocain anes-

thesia of the eye, the operator assumes one of the two positions shown in the accompanying figures.



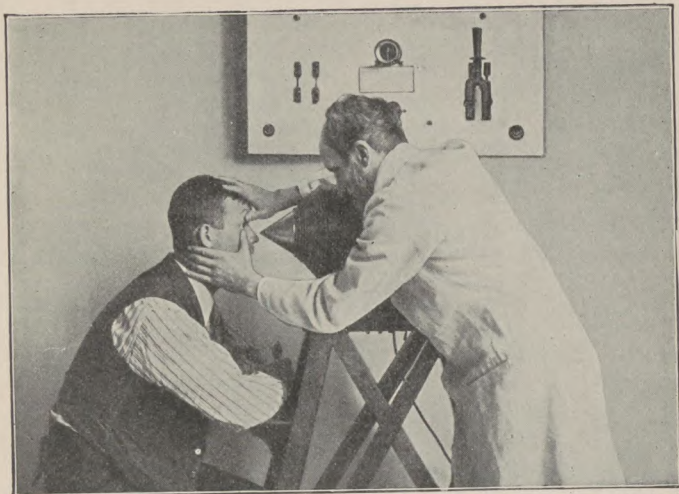

FIG. 271.—Showing the use of the large magnet in extracting an iron spicule from the eye (Haab).

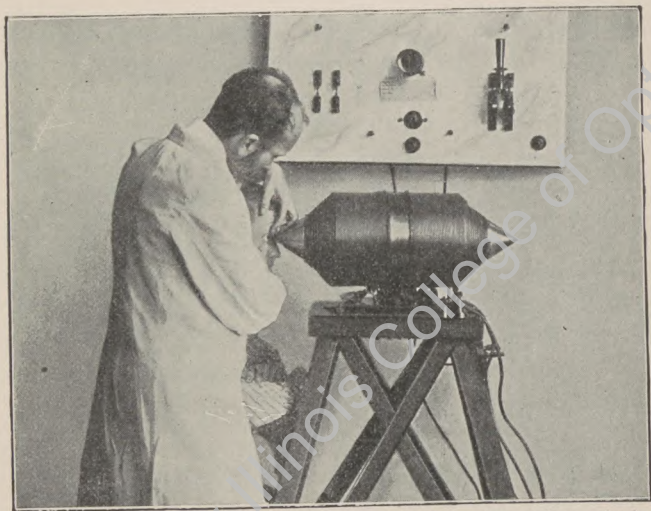

FIG. 272.—Showing the use of the large magnet in extracting an iron spicule from the eye (Haab).

In the majority of cases—that is, in all those in which a small- to a medium-sized splinter is probably present—the center of the cornea

should be placed exactly opposite the pole of the magnet. If the presence of a large splinter is suspected the pole of the magnet should first be allowed to act at some distance from the eye. The patient is told to look in the direction of the pole of the magnet. The first closure of the current may bring the foreign body behind the iris. If it does not, the current must be repeatedly opened and closed. If now there is no bulging of the iris, more lateral portions of the cornea are successively brought opposite the pole, but the region of the ciliary body must be scrupulously avoided. To draw the splinter forward, from behind the iris, through the pupil into the anterior chamber is not always an easy matter, although, if it is smooth, it usually comes without difficulty. Occasionally, iridectomy is necessary, although Haab has not found this requisite in his personal experience. According to Lang's suggestion, a smooth steel spatula, attached to the magnet, may be carried through a corneal incision behind the iris where the splinter is lodged. In uncomplicated cases, after the splinter reaches the anterior chamber it may be removed through a suitable corneal incision by introducing the extension point of a small magnet, although Haab himself finishes the operation with the large magnet. Each case must be carefully considered and the technic varied according to the conditions.

The author's views in regard to the method of removing foreign bodies have already been given on page 376.

Extirpation of the Whole Contents of the Orbit (*Exenteration*).—This is the operation necessary in certain cases of malignant disease.

The eyeball having been removed in the ordinary way, an incision is made through the outer commissure to the edge of the orbit. The lids having been widely separated, the tissues back of them and the periosteum within the orbital margin are divided with a scalpel. Next, the periosteum is separated to the apex of the orbital cavity, where the entire mass of tissue is detached with strong curved scissors or other suitable instrument. Bleeding, which is sometimes considerable, may be checked by pressure, or, if necessary, by the actual cautery. The cavity is packed with iodoform gauze and an ordinary antiseptic dressing applied, which should remain for several days. It may happen that the eyeball is so involved with the malignant disease which is present that its extirpation as the first step of the operation is not feasible. The operator then proceeds as before described, removing the eyeball with the entire mass of tissue.

Removal of Tumors of the Orbit.—In a certain number of instances tumors of the orbit can be removed without sacrificing the globe. If, for example, the tumor arises from the optic nerve, or, in other words, is within the cone of the

muscles, it may be reached by an incision of the conjunctiva on the inner side of the eyeball, followed by detachment of the internal rectus tendon, which is secured by a silk ligature and held out of the way while the tissues are separated and the growth exposed, which is brought forward, isolated, and excised. Bleeding is arrested by pressure, the eyeball replaced, and the severed tendon and conjunctiva sutured into place.

When the tumor is outside of the cone of the muscles, it may be reached by an incision along the orbital margin, and gradually exposed by separating it from its surroundings with the handle of a scalpel or similar instrument. After removal, all bleeding must be carefully stopped, drainage is usually required, and the wound is closed with silk sutures.

Krönlein has devised an operation by means of which orbital tumors may be exposed and removed by a temporary resection of a wedge-shaped portion of the orbital wall. In general terms, the operation may be performed as follows; according to Arnold Knapp's description :

Krönlein's Operation.—A curved vertical incision is made along the outer bony margin of the orbit, dividing the periosteum. The periosteal lining and the inner side of the lateral wall of the orbit are retracted together with the soft orbital contents, and the inferior orbital fissure localized. At the anterior end of this fissure the bony wall of the orbit is cut through with a chisel up and out to the external angular process of the frontal, practically in the suture between the great wing of the sphenoid and the malar bone, and outward and forward on the external surface of the malar bone in a line directly above the zygomatic arch. This wedge-shaped piece of bone with its muscular and cutaneous attachments is strongly forced backward, giving free access to the orbit. After removal of the tumor and checking of hemorrhage the osteoplastic flap is replaced and the wound closed with deep and superficial sutures.

OPERATIONS FOR CATARACT.

The following methods constitute the most important varieties of operation which are practised for the cure of cataract :

Extraction without iridectomy, so-called simple extraction; extraction with iridectomy, so-called combined extraction; linear extraction; the needle operation, or discission; and the suction method. The old operation of *reclination*, *depressing*, or *couching*, as it has been variously called, by

which the lens was forcibly thrust down into the vitreous, is rarely practised at the present time, although recently some surgeons—for example, Mr. Henry Power—have suggested that the operation is advisable in patients greatly enfeebled by age or other infirmities, when chronic conjunctivitis or dacryocystitis fails to yield to treatment, in lunatics, imbeciles, and others whose actions cannot be controlled, and particularly if one eye has been lost by intra-ocular hemorrhage. Similar recommendations have been made in France and in America by F. T. Rogers.

I. Needle Operation (*Discission—Operation for Solution*).—By this operation the capsule of the lens is opened, the aqueous humor admitted to the lens-matter, and absorption thus promoted. It is applicable to congenital and juvenile cataracts, and to some traumatic cataracts, and is rarely employed after the fifteenth year.

The instruments required are two cataract needles (lance-headed or knife-needle according to the fancy of the operator), a stop speculum, and fixation forceps. The eye in this and all operations of similar character should be prepared in the manner described in page 797.

After the induction of general anesthesia in young children, or the use of cocain in older subjects, and full dilatation of the pupil, the operation is thus performed:

The lids being separated by the stop speculum, the surgeon fixes the eye with forceps, and enters the cataract needle through the cornea at its outer margin or at the limbus and carries it across to the center of the pupil, where the point is turned to the lens, the



FIG. 273.—Bowman's stop needle.

FIG. 274.—Knife-needle.

shaft caused to enter the cornea a little more deeply, and a laceration made in the capsule by depressing the handle of the instrument with a lever-like movement. Two cuts are made at right angles with each other, and the lens-matter may then be slightly broken up with the point of the needle. Care must be taken not to use so much force as to dislocate the lens, and not to lacerate too freely in the first operation, lest the lens-substance, swelling up from contact with the aqueous humor, should produce injurious pressure on the iris and ciliary body. The operation usually has to be re-

peated at intervals, the second operation being done after the swollen lens-matter caused by the first incision has disappeared by absorption, and the eye has become perfectly quiet.

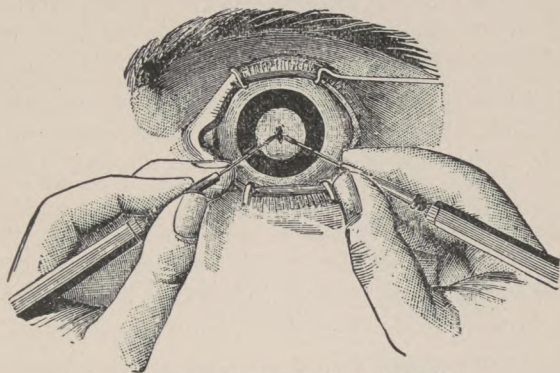

FIG. 275.—Discission with two needles.

At the second operation the needle may be used more freely, or two needles may be used in the manner shown in the figure (Fig. 275). The points enter the lens-substance and the handles are approximated, thus making a decided separation in the remaining opaque matter. The use of two needles is applicable to cases where not much lens-tissue remains. In order to prevent too deep entrance of the needle it is sometimes constructed with a shoulder (stop needle; see Fig. 273).

After-treatment.—The conjunctival sac should be irrigated with boric acid or physiologic salt solution, atropin freely instilled, and pupillary dilatation maintained during the entire treatment. Cold compresses are recommended by some surgeons for the first twenty-four hours. Both eyes should be lightly bandaged.

Decided reaction, with hyperemia of the iris, pain, and ciliary congestion, indicates a more frequent use of atropin, and if the age of the patient permits it, the use of leeches to the temple. Great swelling of the lens-matter, in addition to the symptoms of iritis, may give rise to a glaucomatous state. Then the lens-matter which has escaped into the anterior chamber must be evacuated by a *linear extraction*, or, what is practically the same thing, by a free paracentesis of the cornea. The *suction method* may also be employed under these circum-

stances. Some operators invariably extract the lens a few days after needling—a practice which certainly hastens the restoration of vision, but which is not so safe as repeated discissions. The student should remember that even in the hands of the most skilful surgeons the operation of needling a cataract is surrounded with dangers, and sometimes has resulted in a general inflammation of the globe and loss of the eye—dangers which are lessened by strict asepsis, proper laceration of the capsule, and care not to undertake too much at the first operation.

2. The Suction Method.—This operation is specially adapted to cases of completely soft or fluid cataracts, and is also used, as has been stated, to remove lens-matter which has been broken up by discission. It is done as follows:

The pupil being dilated with atropin, the anterior capsule of the lens is freely lacerated with two needles. A small wound is made with a keratome passed obliquely through the cornea between its center and periphery. Through this opening and into the lens-matter the "suction curet" is passed. This consists of a curet roofed in to within 2 mm. of its extremity, with a handle and a piece of India-rubber tubing furnished with a mouth-piece, which the operator applies to his lips and gently sucks out the lens-matter into the syringe. This is Teale's method.

The same may be accomplished by using the syringe of Bowman, in which a sliding piston is worked by the hand. The point of the syringe must not penetrate too deeply, must be behind the lens-matter which is to be removed, and must not be pushed back of the iris.

The after-treatment consists of rest, bandage, and the local use of atropin.

3. Linear Extraction.—This operation is designed for the removal of soft cataracts or those with a very small nucleus, and may be employed to remove lens-matter after discission. Although any lens, the substance of which is liquid enough to pass through a small corneal wound, may be removed by this method, it is better, if possible, to restrict the operation to cases of soft cataract occurring in patients under thirty years of age.

The following instruments are necessary: A narrow keratome or lance-shaped knife, fixation forceps, cystotome, curet, and stop speculum. The operation is as follows:

The surgeon fixes the eye with forceps, after the introduction of the stop speculum, wide dilatation of the pupil having previously been obtained, introduces the keratome about 1 mm. within the margin of the cornea, and makes a wound 5 mm. wide. The instrument is now carefully withdrawn, with a slight lateral motion to make the wound a little larger if necessary, and a sharp cystotome is introduced and the capsule of the lens is freely lacerated. The soft lens-matter is now caused to extrude by counterpressure on the cornea with a metal spud, the outer lip of the corneal wound at the same time being depressed with a curet. This is a *simple linear extraction*.

The same manipulations may be performed, assisted by an iridectomy after the corneal section, a small segment of the iris being withdrawn with either hook or forceps and excised. Instead of using the cystotome to open the capsule of the lens, some operators do this with the keratome after making the incision in the cornea by causing the instrument to dip directly into the lens.

The after-treatment consists of bandage, atropin, and rest in bed until the eye is quiet.

4. Extraction of Hard Cataract.—It would be impracticable to indicate the numerous modifications which have been employed in this operation, than which, as Dr. Noyes says, no surgical procedure has been more carefully studied and elaborated in every detail. Hence only those methods which the author is accustomed to employ will be described.

(a) **Extraction without iridectomy**, often called *simple extraction*. This method of operating is much employed at the present time—in fact, in a certain sense it is a return to the old-fashioned flap extraction in vogue many years ago, although the method has been materially modified. The author is accustomed, following Dr. Knapp, to proceed as follows: The corneal section for full-sized cataracts comprises exactly the upper half of the cornea; for smaller, Morgagnian, and soft cataracts somewhat less. A perfect section passes in its whole extent exactly through the transparent margin of the cornea, the knife (Fig. 285) remaining in the same plane throughout, particular care being taken that in completing the section the blade of the knife is not turned forward nor backward. In many cases a small central conjunctival flap is formed, which, if anything, is an advantage. (For steps of operation see pages 800-805.)

(b) **Extraction with iridectomy**, often called *combined extraction*. The peripheral linear extraction of von Graefe, by means of which the extreme periphery of the anterior chamber was opened by an incision 10 mm. long, through the sclerotic, 1 mm. external to the margin of the cornea and 2 mm. below the tangent of its summit, has been abandoned by almost all operators owing to its dangers—hemorrhage from the conjunctiva, loss of vitreous favored by the peripheral position of the wound, and cyclitis and consequently danger of sympathetic involvement of the other eye, and in its place one or other of the various so-called short flap operations is performed.

A useful method is the following: A Graefe cataract knife is entered exactly at the corneoscleral junction at the outer extremity of a horizontal line which would pass 3 or 4 mm., according to the size of the cataract, below the summit of the cornea. Counterpuncture is made at a similar point directly opposite, and a flap is cut which embraces one-fourth or one-third of the cornea. A small conjunctival flap may be made or not. Iridectomy is performed. (For steps of operation see pages 800–805.)

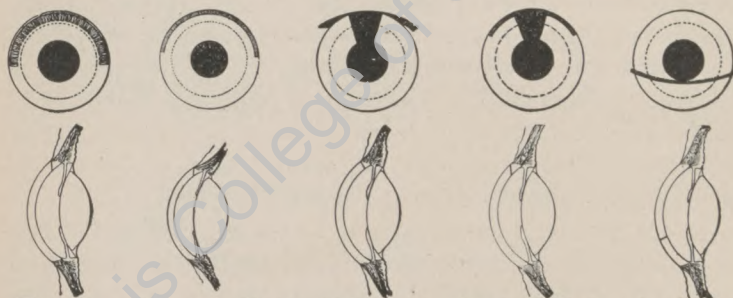

FIG. 276.—
Flap ex-
traction.

FIG. 277.—Modi-
fied flap extrac-
tion (Knapp's
section).

FIG. 278.—
Modified
peripheral
linear.

FIG. 279.—Short
3 mm. flap with
iridectomy.

FIG. 280.—
Corneal
incision.

With the various *corneal incisions* which have from time to time been practised for the removal of cataract the author has no experience. Liebreich made an incision in the form of a curved section through the lower portion of the cornea, puncture and counterpuncture being effected in the sclerotic, while

Lebrun caused the corneal flap to occupy the upper portion of the cornea and to be 3 mm. high, puncture and counter-puncture being made 2 mm. below the extremities of the transverse diameter of the cornea. In these operations iridectomy was usually omitted.

(c) **Extraction without capsulotomy** is performed by some surgeons—that is to say, the lens is delivered without opening the capsule. The operation finds its chief indications in cases of overripe cataract and of high myopia with vitreous changes. Pagenstecher under these circumstances makes his section in the lower half of the cornea by an incision placed in the sclerotic, 1 mm. from the corneal edge. Iridectomy is performed and the lens is delivered in its capsule with the loupe or a specially devised curet. The chief danger of the operation is the risk of extensive loss of vitreous. The visual results are very good in successful cases. In the few cases in which the author has performed this operation he has delivered the lens with a loupe after iridectomy through a section made in the corneoscleral junction.

Many ophthalmic surgeons of great experience in India believe that extraction in the capsule should be the operation of election [Major Henry Smith].

Preparation of the Patient and the Eye.—This should include a thorough examination of the physical condition of the patient; the removal of the conditions, already named (page 511), which contraindicate the operation; and surgically clean surroundings.

For some days previous to the operation, as Knapp insists, the eye should be protected from anything which may produce congestion, and the patient should remain in the hospital, perfectly resting his eye and body, and frequently washing his face and the surface and margin of the eyelids with soap and water. This simple regimen will frequently change a congested and irritated conjunctiva into a pale and shining membrane. If there is any abnormal conjunctival discharge a few drops of a solution of argyrol (25 per cent.) should be instilled several times a day. Bacteriologic examination should always be made, and if pathogenic organisms are present the

operation should be postponed until they have been made to disappear by suitable treatment. During these days scrupulous attention should be given to the nasopharynx. In recent years the author, following a suggestion of J. A. Lippincott, of Pittsburg, has been accustomed to spray the nasopharynx three times daily with a solution of permanganate of potassium, 1 : 5000, with gratifying results. Dr. J. A. White recommends that the conjunctival sac be filled with bichlorid-vaselin (1 : 3000) on the night prior to the operation, where it remains until the next day.

The preparation of the skin of the region of operation, and particularly the ciliary margins, has been described on page 738. These preparations should be made at least two hours before the operation, and the eyes should then be covered with squares of lint soaked in a solution of bichlorid of mercury 1 : 5000, held in place with a gauze roller. Just preceding the operation, the preparatory bandage having been removed, the ciliary margins may again be washed with soap and water, followed by bichlorid of mercury, 1 : 5000, with the same precautions previously described. Next, the conjunctival cul-de-sac should be flushed with a tepid solution of boric acid applied with some force, or with a sterile physiologic salt solution. During these irrigations pressure should be made over the lacrimal sac in order to be sure that no deleterious secretion is contained within it. The lids are then everted, the tarsal conjunctiva and the region of the inner canthus wiped with a pledget of cotton moistened in the boric acid solution. The cornea should be anesthetized with three instillations of a sterile 4 per cent. solution of cocain, applied at intervals of five minutes, and the eye carefully closed and covered with the antiseptic pad after each instillation. In place of cocain some surgeons prefer holocain in 2 per cent. solution. Just before the knife is entered the surface of the cornea should be carefully wiped with a pledget of cotton soaked in boric acid solution. This same method of preparing an eye should be practised not only in cataract extraction and discission, but also prior to all operations requiring corneal incision—for example, iridectomy, etc.

Position of the Patient.—The patient during the operation should lie, according to the custom of the operator, upon an operating chair suitably inclined or upon a bed. If the latter, the head should rest on a moderately hard cushion or pillow, covered with a sterile sheet, another pillow at the same time supporting the shoulders, so that the position is as little strained as possible. The face must be turned so that a uniform light falls upon it.



FIG. 281.—
Lid-elevator.



FIG. 282.—
Metal spoon.



FIG. 283.—
Wire loop.



FIG. 284.—
Cystotome.



FIG. 285.—
Cataract
knife.



FIG. 286.—Capsule forceps.

Instruments, Solutions, and Dressings.—The instruments required are the following: A stop speculum, a lid-elevator, a spatula, a wire loop, a spoon, an olive-tipped probe, a curet, a cystotome, capsule forceps, a pair of scissors, iris forceps, iris scissors, and the cataract knife.

The following lotions and dressings should be at hand: Atropin drops (4 grains to the ounce), eserine drops ($\frac{1}{2}$ grain to the ounce), cocain solution (4 per cent.), saturated solution

of boric acid, two solutions of bichlorid of mercury (1 : 5000 and 1 : 10,000), and boiled distilled water containing 0.5 per cent. of chlorid of sodium. Suitable bulb syringes are to be provided.

For the purpose of dressings the following may be needed: Several rollers, two inches wide and five yards long, made of sterilized gauze, two or three flannel rollers of the same size as the antiseptic bandage; and sterilized oval pads of lint and absorbent cotton.

Everything being in readiness, the operation may be performed as follows:

The surgeon, if he is ambidextrous, may stand behind the patient, no matter which eye is to be operated upon; if he is not, he should take this position for the right eye only, standing at the patient's side and in front for an operation on the left eye. Again, if the surgeon is ambidextrous, he may stand in front and at the patient's right side for an operation upon the right eye, and at the patient's left side and in front for an operation on the left eye.

The speculum having been inserted, the surgeon steadies the eyeball and draws it downward with the fixation forceps (it is supposed that the section is being made upward), by taking firm hold of a fold of conjunctiva below the inferior border of the cornea, enters a Graefe cataract knife exactly at the corneoscleral junction, as before described, at the outer extremity of a horizontal line which would pass 3 or 4 mm., according to the size of the cataract, below the summit of the cornea, passes across the anterior chamber to a corresponding point upon the opposite side, and makes the counter-puncture. The knife is pushed steadily onward as far as possible, with an upward tendency, and the incision is completed by a free cutting, not a sawing or dragging movement, keeping the knife in the same plane throughout, and not turning its edge at the completion of the section either forward or backward. This manœuvre will create a small conjunctival flap. If this is not desired, when the summit of the cornea is reached the knife must be turned a little forward before the completion of the flap. This completes the *first stage* (Fig. 287).

In the *second stage*, or the stage of iridectomy, the fixation forceps are intrusted to the assistant (trained to handle the instruments in their proper order), who gently draws the eyeball downward, while the operator takes in his left hand the iris forceps and in his right the iris scissors. If the iris is already protruding in the wound, a small portion of it may be seized and snipped off with a single cut close to the border of the cornea. If not, the blades of the instrument must be introduced in the manner described under iridectomy,

- and the pupillary border of the iris seized, the tissue drawn out and toward the cornea, and cut off with two snips of the scissors close to the cornea. It is not necessary to make a large coloboma. If the patient is to be trusted, it is not necessary that the assistant shall

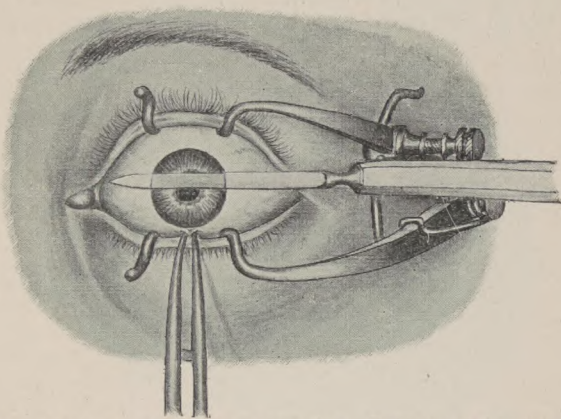

FIG. 287.—The incision in cataract extraction. Puncture and counterpuncture have been made. The section will pass in its whole extent exactly through the transparent margin of the cornea, the knife remaining in the same plane throughout.

draw the eyeball downward while iridectomy is being performed. The patient may simply be directed to look downward while the surgeon proceeds to remove a small portion of the iris in the manner already described. The pillars of the coloboma should now be carefully smoothed out with a delicate spatula. This completes the *second stage* (see Fig. 263).

In the *third stage*, or the stage of capsulotomy, the operator takes in one hand the fixation forceps and gently steadies the eyeball, while with the other he introduces the cystotome, held flatwise during its insertion, passes it to the bottom of the coloboma, and then turns its cutting-edge toward the capsule. From this point a vertical incision is traced until the upper portion of the coloboma is reached, where a transverse cut is made. Great care should be taken to cut, and not to tear, and the whole manoeuvre should be accomplished without undue pressure lest the lens be dislocated. Other methods of opening the capsule are the following: Two cuts inclined to each other are made like the limbs of the inverted letter V, together with a transverse cut at the periphery; or, as recommended by Knapp, the capsule may be opened in its extreme periphery, with the understanding that later on the necessity for the operation for after-cataract will arise. Some surgeons open the capsule with capsule forceps, as a rule; the author prefers to use this instrument only

in cases in which the anterior surface of the capsule is thickened. In withdrawing the cystotome the operator should again turn it flat-wise, and be careful not to drag any tags of capsule into the wound. This completes the *third stage*.

In the *fourth stage*, or that of delivery of the cataract, the operator draws the eye slightly downward, or, if he has a docile patient, causes him to look downward, while the assistant raises the specu-

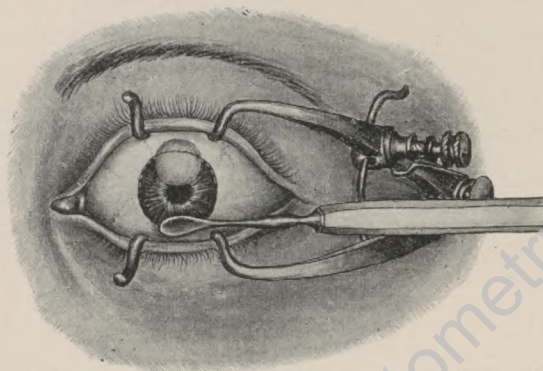

FIG. 288.—The delivery of the lens; the lens is presenting in the wound (capsulotomy has been performed).

lum so that its blades shall not press upon the eyeball and yet shall hold the lids away from the eye. The back of a curet or the convex surface of the metal spoon is now laid against the inferior portion of the cornea, and firm but at the same time gentle pressure is made, causing the upper margin of the lens to appear in the wound. The pressure is now exercised with an upward motion to coax out the cataract, but is relaxed as soon as the major portion has been expelled, in order that no undue tension be put upon the zonula. As the cataract slips through the wound the spoon is made to follow it and catch it, when it is lifted out with a little sweeping motion which may at the same time remove any small fragments of the cortex which have broken off and lie at the margins of the incision. The speculum is then removed. This completes the *fourth stage* (Fig. 288).

In the *fifth stage*, or that which is now called the "toilet of the wound," after the eye has been allowed to remain closed for a few moments the operator cautiously inspects the wound, after raising the upper lid with his fingers, or preferably with a lid-elevator, while the patient looks downward. In this inspection he should ascertain whether the pupil is clear or whether any cortical remnants are present or tags of capsule lie between the lips of the incision. If cortical matter remains, it should be removed as follows: The eye

being turned downward, the operator makes a gentle rubbing movement in an upward direction on the cornea with the convex surface of a horn spoon, great care being taken not to press too hard lest vitreous escape. By rubbing gently in a circular manner the cortical particles will gather in the upper part of the wound, and then, while the slight pressure continues, the lips of the wound may be gently separated with the metal spatula and the expulsion of the cortical remnants effected. Blood-clot, the result of hemorrhage from the iris, may be expelled in like manner. While these manipulations are being made, the author is accustomed to flood the surface of the eye and lips of the wound with a physiologic salt solution. After they are completed, a final inspection is made, and in order to be sure that no tag of capsule remains in the wound, or that no portion of the conjunctival flap has been caught between its lips, the olive-pointed probe is gently passed from one end of the incision to the other.

Some surgeons have advocated the procedure which is known as *irrigation of the anterior chamber*, which, as has already been stated, is used also in the operation of unripe cataract. In this manoeuvre the tip of a specially devised syringe is introduced between the lips of the wound, and the irrigating liquid injected, which then causes blood-clot or cortical matter to be washed out. If irrigation is employed, two cautions are necessary: (a) No strong antiseptic solution should be used, certainly never bichlorid of mercury, which is liable to produce indelible staining of the cornea. If any liquid which deserves the name of an antiseptic is employed, boric acid may be tried, but even this is better replaced by boiled distilled water containing 0.5 per cent. of the chlorid of sodium. (b) In passing the liquid from the syringe into the anterior chamber the direction of the flow should be over the wound from within outward, and not the reverse, lest particles of blood and cortex be driven inward. This caution Dr. Knapp especially dwells upon.

A general inspection of the conjunctival sac may now be made; sometimes a little blood-clot or a cilium may be present. In wiping away any clots, delicate pieces of sterilized gauze are very suitable, or the clots may be picked up with the iris forceps. If all these manipulations have been successfully performed, the conjunctival cul-de-sac will be free from foreign matters, the edges of the wound nicely coapted, the pillars of the coloboma as straight as possible, and the angles not caught in the margins of the wound, the pupil black, and the patient readily able to count fingers. This completes the *fifth stage*.

If the operator intends to perform *extraction without iridectomy*, the following additional directions will be found useful. As the author is accustomed to perform the operation according to Knapp's rules, the advice of this surgeon is quoted:

After performing the section according to the method already given (see page 796, also Fig. 287), the expulsion of the lens is effected by pressing the lower part of the cornea with a Daviel's spoon directly toward the center of the globe. When the lens presents in the gaping section, its exit is aided by slight strokes with the spoon on the outer surface of the cornea. If the sphincter proves to be rigid, it may be drawn backward with a wire loop or with a special iris retractor, and usually it is safer to remove both fixation forceps and speculum immediately after the corneal section and during the process of expelling the lens, or the speculum may be raised in the manner already described. If desirable, the upper lid may be elevated under these circumstances with a sterile strabismus hook in the ingenious manner advocated by Dr. Noyes, or with a lid-elevator. The pupillary space should be cleared by pressing on the cornea with the edge of the lower lid—care being taken that it does not come in contact with the lips of the wound—or, better, with the convex surface of a polished spoon. The cortical remnants are wiped away with a probe-pointed curet. During this operation the lips of the wound may be flooded with the boric acid or sterilized salt solution (Knapp uses a 1 : 10,000 solution of corrosive sublimate).



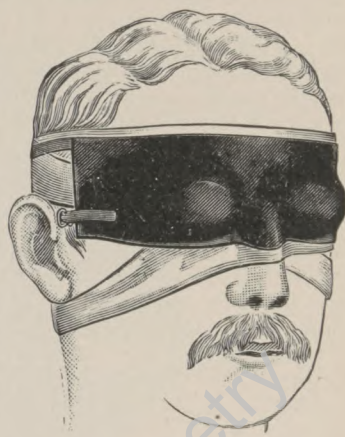

FIG. 289.—Ring's ocular mask.

The concluding steps of the operation are described in Knapp's own words: "The conjunctival flap, if there may be any, is smoothed out by introducing the end of a polished grooved spatula, previously sterilized, into the anterior chamber, and passing it through the wound from one end to the other, stroking from within outward, in order to remove particles of lens, redress a curved-in flap, and carefully adjust the edges of the wound. This is, however, not done before the iris has spontaneously or artificially recovered its natural position. Should the corneal section be too peripheric, the best thing is to make a small iridectomy at once, for peripheric (Graefe's) sections commonly lead to large and harmful prolapses. If the iris does not spontaneously resume its position, frequently it does so when the lower part of the cornea is pressed upon with the edge of the lid. This paradoxical phenomenon may thus be explained: The iris being pinched in the tightly closing wound, pressure on the part of the cornea raises the flap and disengages the iris, which then, by its natural elasticity and contraction of the sphincter pupillæ, can resume its natural position. If this procedure fails, the iris should be pushed back with a spatula into the

anterior chamber. When the periphery of the iris remains folded in the sinus of the anterior chamber, it is smoothed out with the olive-tipped point of a probe introduced into the iris angle behind the opaque corneal margin."

The final stage of all cataract operations is the application of the dressing. Much difference of opinion exists upon this subject. Some operators simply close the lids with a strip of isinglass plaster, while others place upon them an elaborate bandage.

The author is accustomed to use the following dressing: An oval piece of soft lint soaked in a solution of bichlorid of mercury, 1 : 5000, is laid upon each closed lid; over this is placed a similarly shaped piece of sterilized cotton, large enough to be flush with the eyebrow and lower margin of the orbit, and is held in place with three narrow strips of surgeon's isinglass plaster, passed from the inferior edge of the orbit to a point above the brow. The entire dressing is covered with the mask devised by Dr. Frank Ring, of New York (Fig. 289). The patient is then put to bed in a comfortable position in a slightly darkened room, although with the aid of the mask the latter precaution is unnecessary, and the case may remain in the open ward of the hospital or in an ordinary room without danger. If the caruncles are tumid, or if there has been any suspicious secretion from the lacrimal sac, the author is accustomed to fill the inner canthus with dry sterile iodoform powder, which forms a small cake and prevents access of infection to the wound.

After-treatment.—For the first few hours, the effects of the cocain having passed away, there are some smarting and burning, but severe pain should not occur. If at the end of twenty-four hours after a combined extraction there has been no discomfort, no headache, and nothing to indicate that any anomaly in the course of healing is going on, the bandages need not be removed; but if they have become disarranged or the patient has been uncomfortable, they should be taken off and the lids inspected. A little staining of the strip of lint is of no consequence, and if the eyelids are not swollen and there is no discharge, and the delicate veins in the skin of the lids show no distention, the eyelids need not be opened, and the dressing may be reapplied; or the lower lid may be gently drawn downward so as to permit the escape of tears which may have accumulated in the conjunctival cul-de-sac, or to liberate the eyelashes if they have become inverted. At the end of forty-eight or seventy-two hours the wound may be inspected by candle-light, a drop of sterile atropin solution in-

stilled, and each succeeding day the usual dressing reapplied; at the end of three days the dressing may be removed from the unoperated eye, and at the end of a week the patient needs only a shade and dark glasses. Although some operators do not require cataract patients to go to bed at all, it seems to the author that it is safer to keep them in bed for three or four days. The recumbent posture too long maintained may lead to hypostatic congestion of the lungs. Sometimes elderly patients are very uncomfortable when confined to bed, and become slightly delirious; under these circumstances they may be allowed to rest in an easy-chair. For a few days liquid food, or at least food which does not require much chewing, should be given; after this the ordinary diet suited to the patient is permissible.

If the operation has been an extraction without iridectomy, it is proper to inspect the eye at the first dressing, usually at the end of twenty-four hours, in order to ascertain whether there has been any prolapse of the iris. Should this accident have occurred, the treatment must be pursued according to the directions given elsewhere. If the iris is in place and the pupil circular, although it is proper to change the dressings once in twenty-four hours, it is unnecessary to inspect the line of incision. All that is required is to draw down the lower lid and permit the escape of any accumulated tears. If the wound is closed on the third day, a drop of a sterile atropin solution may be instilled and this instillation repeated at subsequent dressings.

Accidents.—The following accidents may occur during the performance of a cataract extraction:

1. The knife may be introduced with the cutting-edge turned in the wrong direction. If this somewhat inexcusable mistake should occur, the knife must be withdrawn and properly inserted. If this cannot be done, owing to the escape of the aqueous, postponement of the operation until the anterior chamber has refilled is necessary.
2. The conjunctiva in the neighborhood of the counter-puncture may become distended with aqueous humor. This produces an elevation resembling a bleb. The section should be completed as if the accident had not happened.

3. The iris may fall before the knife. The incision should be completed in the ordinary way. An irregular coloboma will result, which may be remedied by seizing the jagged edges with the iris forceps and trimming them with the scissors.

4. Free hemorrhage may occur if a conjunctival flap is made or in performing the iridectomy. Under pressure the bleeding will sometimes cease, and the operator should then endeavor to get rid of the blood in the manner already described. If success does not follow the manœuver, the cystotome must be introduced, even though everything is obscured by the blood, the capsule lacerated, and the lens expelled. During its expulsion sufficient blood will often come away to clear the pupillary space.

5. The wound may be too small. This is a very unfortunate occurrence, and can be remedied only by enlarging the incision, which is best done with a small pair of probe-pointed scissors.

6. Undue pressure of the cystotome may cause the lens to be partially or completely dislocated. If the dislocation is partial, the eyes should be closed and gentle pressure should be made with a bandage, when the lens probably will right itself and can be delivered. If the dislocation is complete and the lens slips back into the vitreous, it must be removed by means of the scoop or wire loop.

7. The vitreous may escape before or after the expulsion of the lens. If before the expulsion of the lens, the operator should at once remove the cataract with the wire loop, which is gently inserted behind the lens. At the same time all pressure upon the eye must be removed. If vitreous escapes after the lens has been extracted, the wound should be cleared of protruding vitreous as gently and rapidly as possible and a bandage applied. Although escape of vitreous is an undesirable accident, its consequences are not always serious and good visual results may be obtained. If the escape of vitreous has been great, particularly if the vitreous is thin and there is tendency for the eyeball to collapse, a tepid sterile physiologic salt solution should be injected into the vitreous chamber until the

globe assumes its proper contour, as has been recommended by J. A. Andrews and Herman Knapp.

8. Occasionally the corneal flap is everted because it has been caught by the margin of the lid, owing to a sudden movement of the patient. It must be replaced and a bandage quickly applied. Sometimes immediately at the conclusion of the section, or directly after the delivery of the lens, especially in old and feeble subjects, there is great collapse of the cornea, which, instead of keeping its proper curve, looks like a wrinkled membrane. Under these circumstances the anterior chamber should be filled with physiologic salt solution, which will not only aid in making proper coaptation of the lips of the wound, but will prevent the sucking in of the conjunctival juices which might lead to infection.

9. Capsulotomy may not have been sufficient and pressure upon the inferior half of the cornea fails to cause the lens to present. In such a case the cystotome must be reintroduced and the laceration enlarged, or if the obstruction is due to the presence of a tenacious center in the capsule, this may be excised with capsule forceps.

Anomalies in the Healing Process.—*Pain.*—Should pain occur and not be due to the circumstances already mentioned, but become violent in character, either in the earlier stages after the operation or some days afterward, one of three things may be apprehended: intra-ocular hemorrhage, suppuration of the wound, or iritis.

Intra-ocular Hemorrhage.—This is a most distressing accident, and presages loss of the eye. Usually, soon after the operation has been completed, the patient complains of very severe pain, or vomiting may occur and the dressings begin to be stained with blood. On removal of the bandage a clot of blood will be found protruding through the palpebral fissure, and on raising the lid the anterior chamber is seen to be full of blood and the corneal wound gaping widely. As soon as the symptoms of this accident are manifest, the patient should be placed in an upright position and a hypodermic injection of morphin administered, and, as Knapp advises, the blood should be carefully removed, the conjunctival sac washed out with a

weak bichlorid solution, the outside of the lid sterilized, and a full antiseptic dressing applied. The dressings should be changed once or twice daily. In this way it may be possible to avert suppuration, even though the eye remains blind. If the hemorrhage should continue and the pain become intense, enucleation is necessary.

Suppuration of the Wound.—Great care in antiseptic details has rendered this accident rare at the present time. According to Collins, it is more common in old people than in young, and the tendency is greater between sixty and seventy than between seventy and eighty, though it is certainly greater between eighty and ninety than between sixty and seventy. Suppuration has no relation to the time of year at which the operation is performed. It may be caused by lacrimal complication, inflammation of the upper respiratory tracts, conjunctivitis and blepharitis, by infection introduced at the time of the operation, and finally by want of sufficient nutrition in the cornea. Suppuration commences on the first, second, or third day, more rarely on or after the fifth day, but sometimes as late as the thirteenth day.

The symptoms are pain, swelling of the lids, chemosis of the conjunctiva with undue secretion, haziness of the cornea, turbidity of the aqueous, and the formation of a slough along the margins of the wound.

Two terminations are possible: The suppurative process may be limited, so that at the end of the inflammation the pupil is closed and the iris drawn upward, or the entire globe may participate in a general destructive inflammation (purulent panophthalmitis).

If the suppuration is limited to the margin of the wound, prompt treatment may be of avail. The conjunctival sac should be carefully disinfected, the lips of the wound gently parted after removal of the slough and irrigated with a bichlorid solution, and the whole line of incision freely cauterized with the actual cautery or with liquid carbolic acid. In other words, the treatment is practically that which has been advised for a sloughing ulcer. At each subsequent dressing the lips of the wound should be parted with a probe,

and the anterior chamber drained. Argyrol solution may be instilled into the conjunctival sac, and its introduction into the anterior chamber has been advised. Hansell recommends the injection into the anterior chamber of a few drops of a solution of bichlorid of mercury (1 : 1000). Internally, quinin, iron, and milk-punch may be administered, and opium at night. Subconjunctival injections of bichlorid of mercury or cyanid of mercury have been recommended under these circumstances, and recently the introduction of iodoform into the anterior chamber has been suggested, and successes have been reported.

If the infection manifests itself in the form of a *ring abscess*, treatment is usually unavailing, and the eye passes into a state of panophthalmitis and requires the treatment for that condition which has already been detailed. Suppuration, instead of beginning in the cornea, may sometimes commence in the iris and even in the vitreous, and the process go on to a rapid destructive panophthalmitis.

Iritis and Iridocyclitis.—It is not uncommon for attachments to form between the capsule of the lens and the margin of the pupil or of the coloboma. These may be regarded as non-inflammatory synechiæ and are not of serious consequence. Iritis itself, with the usual symptoms of this condition, generally sets in about the fifth day, but may be delayed to the tenth day. It may be caused by an imperfect toilet of the wound, with the retention of pieces of cortex, and sometimes by too early exposure of the eye, but usually should be regarded as a manifestation of infection. If the ciliary body becomes involved and an *iridocyclitis* is set up, the gravity of the situation increases and the process may terminate in distortion and closure of the pupil, with exuded lymph. These cases of iridocyclitis may extend over weeks, sometimes better and sometimes worse, but finally the iris becomes dull and discolored and there is grave danger of sympathetic trouble in the opposite eye. Indeed, sympathetic ophthalmitis under these circumstances has been reported a number of times. *Late cyclitis*—that is, an inflammation occurring after the first week, is sometimes seen in the form of some deep-seated circumcorneal injection, thickening and opacity of the capsule,

and posterior synechiæ. Under treatment the symptoms may subside, or they may give rise to secondary glaucoma.

The *treatment* of these conditions in general terms should include bleeding from the temple by means of leeches, the free use of atropin, hot fomentations, the internal administration of full doses of salicylate of sodium, and under some circumstances mercury and iodid of potassium. If the process closes the pupil, when the eye becomes quiet iridectomy, iridotomy, or iridocystectomy may be required.

A remarkable condition to which Knapp has called special attention is the formation of a *spongy* or *gelatinous exudate* into the anterior chamber, associated at first with considerable pain, congestion of the conjunctiva, and edema of the margins of the lid. The manifestations are those of spongy iritis without an inflammation of the iris. The author has seen this twice. On both occasions the exudate disappeared and the result was good, although at first the appearances were most alarming.

Bulging or Cystoid Cicatrix.—Instead of perfectly smooth healing, the cicatrix at the end of a week or two may begin to bulge, sometimes at one or other extremity of the wound, and sometimes through its entire length. The bulging consists in a vesicle-like, semitransparent elevation, and is generally associated with an entanglement of the iris in its margins, together with distortion of the coloboma. Eyes in which such entanglement of the iris has taken place are likely to develop iridokeratitis, and therefore it has been recommended, especially by Berry, that the cystoid cicatrix should be removed and the opening closed by the application of the electro- or thermocautery.

Glaucoma after Extraction.—This complication occurs after a severe iritis, with numerous posterior synechiæ, which has led to the formation of a membrane. It may occur after an iritis, which is characterized by a deep anterior chamber and dotted opacities on the cornea, or also when the iritis is only slight in character, but when there has been an adherence of the pillars of the coloboma to the cicatrix and also to the lens-capsule. This tends to obliterate the canal of Schlemm.

Glaucoma may be caused by imperfections in technic and by obstruction caused by remnants of capsule and iris. Elschnig's investigations show that this condition may arise by reason of a proliferation of epithelial cells within the anterior chamber—that is, by an abnormal ingrowth from the anterior corneoscleral surface. Glaucoma of similar origin also occurs after the operation of laceration of the capsule—*i. e.*, after discission. If uncontrolled by myotics, an iridectomy or sclerotomy should be performed.

Opacities of the Cornea and Keratitis.—Opacity in the cornea may be due to the injection of antiseptic fluid, especially strong solutions of bichlorid of mercury, into the anterior chamber. It has a peculiar, milky-white appearance, and is located chiefly at the posterior surface of the cornea, although the epithelium may also be rough. It does not disappear, and if sufficiently thick, entirely vitiates the effect of the operation.

This opacity must not be confounded with a very common type of keratitis occurring after cataract extractions, which has received the name *striated keratitis*, consisting of fine stripes of opacity radiating in several directions across the cornea. This entirely disappears in a few days, and need not give rise to apprehension. Occasionally at the end of a week or more *herpes of the cornea*, heralded by sharp pain and laceration, may develop, and from the herpetic spots small filaments may arise—*filamentous keratitis*. The lesions will subside under the influence of light bandages and antiseptic lotions.

Prolapse of the Iris.—This complication is the chief objection to the operation of simple extraction, and varies in frequency from 3 to 10 per cent., according to different statistics. The prolapse is usually heralded by a sudden sharp pain, which gradually passes away. It generally results from trauma—for example, striking the hand against the eye—or is due to a fit of coughing, violent exertion, straining effort, or similar cause. If the prolapse is discovered soon after its occurrence,—that is, at the first dressing,—it should be cut off and the edges of the iris reduced, exactly as after the operation of iridectomy. If the prolapse is not noted until the third or

fourth day, it is sometimes proper to allow it to remain. The eye should be firmly but gently bandaged and atropin may be instilled, although some surgeons prefer eserin. Small prolapses may disappear, others produce no irritation, while still others become larger, constricted at their bases, or cystoid. Knapp allows these to remain until the irritation has disappeared, and then amputates them in the same manner as a small staphyloma is abscised, and usually has found smooth and permanent recovery. Occasionally iridocyclitis occurs, and sympathetic ophthalmitis has been reported. In general terms the safest procedure is to excise the prolapsed iris as soon after its discovery as is possible.

Prolapse of the iris after combined extraction—*i. e.*, entanglement of the edge of the cut iris in the angle of the wound—is not uncommon.

Slow Closure of the Wound.—Often the wound after cataract extraction is closed at the end of twenty-four hours, usually not later than the third day. Occasionally, however, there is tardy closure, which in most instances is caused by some foreign substance—for example, a particle of capsule or conjunctiva between the lips of the wound. In other instances the failure to unite appears to be due to excessive secretion of aqueous humor or to lack of reparative power, depending upon some anomaly in the condition of the patient. A conservative treatment is generally indicated, and it is usually recommended that bandaging and rest in bed shall be continued until the wound closes, but the author agrees with Berry that if any dressing be applied at all when the wound does not close readily, it should be of the lightest character and should exert no pressure on the lids. If a piece of capsule or other foreign substance can be detected, it should, of course, be removed. In a few instances cauterization of the wound has been followed by good results. Associated with tardy or imperfect wound closure there may be a glossy edema of the conjunctiva in its lower part, which Knapp calls *filtration chemosis*. It will subside when the union of the incision is firm.

Post-operative Insanity.—Delirium after operation has been

referred to. Sometimes marked dementia or insanity follows cataract extraction. It has been ascribed to the use of the bandage, to the effect of atropin, to the exaggeration of an imperfect mental balance existing prior to the operation, and to auto-infection. If possible, the bandage should be removed, and the patient given various calamatives, *e. g.*, the bromids, according to the indications.

Choice of an Operation.—Obviously, the advantages of simple extraction are the absence of mutilation of the iris, and consequently the formation of a round pupil which reacts freely to the changes of light and shade and prevents the dazzling so often caused by the presence of a coloboma. Its disadvantages are the difficulty of expelling the lens, the increased difficulty of performing perfect toilet of the wound, and the danger of prolapse of the iris. In the hands of operators of great experience the first two objections have little weight, and the tendency is to return to this mode of operating, Dr. Knapp stating that he does not think he shall ever cease to practise this simple extraction. In the judgment of the author certain cases require iridectomy—namely, those in which the ball is hard, the lens is large, the anterior chamber is shallow, the iris is not readily dilatable, or there is ciliary irritation. The combined method is also preferred when the cataract is not ripe or when the patient's mental or physical condition tends to create restlessness. Under other circumstances simple extraction is performed. Cataract extraction without iridectomy may be performed according to *Chandler's method*, in which a small piece of iris, 1 mm. in diameter, is removed, making a round opening as near the root of the iris as possible. This facilitates drainage and prevents iris prolapse.

In Angelucci's modification of cataract extraction fixation is on the superior rectus muscle, and the entire operation is completed without speculum or aid of assistant.

Preliminary Iridectomy.—Some operators, almost as a rule, perform a preliminary iridectomy and extract the cataract several weeks later, because by this method the dangers of the final operation are lessened. It is to be recommended in any

case where serious complications are apprehended, where for any reason an extraction in one eye has terminated unfavorably, or where the cataract is not ripe.

Operations for After-cataract.—After-cataract—or, as it is usually called, *secondary cataract*—has been described.

FIG. 290.—Knapp's knife-needle.

If it is a delicate, web-like membrane which stretches across the pupil, and which is best seen by artificial illumination,—*i. e.*, by condensing with a large magnifying-glass a beam of light into the pupillary space,—the treatment may consist in the introduction of a cataract needle in the manner described under Discission, and making a laceration in the membrane. The author is accustomed to operate with Knapp's knife-needle (see Fig. 290) in the manner advised by this surgeon—namely:

The pupil being dilated *ad maximum*, and the area of the operation being perfectly illuminated, the knife-needle is thrust through the cornea 3 mm. from its margin in the horizontal meridian. Next, the knife-needle is advanced to a point close to the opposite margin of the iris, where the membrane is punctured, and a horizontal incision of 4 or 5 mm. is made. This being accomplished, the point of the needle is raised toward the cornea and passed upward in front of the membrane, which it transfixes at a point 2 mm. above the horizontal incision, and divides it by a cutting movement downward, as far as the horizontal incision. The same procedure is performed on the lower half of the membrane, cutting from below upward. Thus, a crucial incision is formed, and if successful, the retraction of the edges leaves a good central aperture in the membrane. It is essential to cut the after-cataract, and not to tear it, nor drag upon the ciliary body. Therefore, the instrument should avoid thickened portions of the capsule. It is also desirable that it should not enter deeply into the vitreous.

In place of entering the knife through the cornea in the manner already described, the puncture may be made through the conjunctiva at the corneoscleral border, after the manner recommended by Kuhnt, a method which the author is accustomed to follow.

When the membrane is a thick one and there has been

much proliferation of the epithelium, discission with a knife-needle, owing to the dense and resisting character of the tissues and the danger of dragging upon the ciliary body and iris, may not be sufficient, and, indeed, may be a dangerous operation. Under these circumstances iridotomy or iridocystectomy may be employed (page 778). Another plan is to introduce two needles at the opposite sides of the cornea, one serving to fix the membrane, while laceration is effected with the other. The needles may have a shoulder, and are known as stop needles, and the method as *Bowman's operation*. The method of the introduction of the needles and the manner of approximating their handles so as to cause a rent in the tissue are evident by an examination of Fig. 275.

Other plans are to divide the capsule with delicate cannula scissors, or to perforate the cornea and fix the membrane with a broad needle, and then, with a sharp hook introduced through a corneal opening at the opposite margin, to tear and roll up the membrane, which, if not too closely attached, may be drawn out with the instrument and cut away. The latter is the method of the late Dr. C. R. Agnew.

Discission is an operation invested with many dangers. Under no circumstances should there be rough handling; the discission instruments must be very sharp, and the operator must avoid dragging upon resisting bands. Preceding the operation and following it there should be the free use of atropin. If signs of reaction occur, leeches and the treatment of iritis are indicated.

Glaucoma after discission is an occasional complication, and is characterized by pain, steamy cornea, impaired vision, and increased tension. It should be treated by eserine locally, morphin and chloral internally, and, if these measures fail, by iridectomy.

In cases of occlusion of the pupil by a drawing up of the iris, or where there are bands of strong inflammatory lymph, to which also the name secondary cataract is sometimes applied, discission is not advisable. In most instances iridotomy or iridocystectomy is the best operation.

OPERATIONS UPON THE EYE-MUSCLES.

These consist of *complete* and *partial tenotomy* and *advance-ment* or *readjustment*. For the operation of tenotomy the following instruments are required: A stop speculum or lid-elevator, two strabismus hooks (Figs. 291, 292), fixation forceps, and a pair of probe-pointed scissors, the form devised by Dr. Jackson being particularly suitable. In young children general anesthesia may be necessary; but, if possible, cocain should be used. Usually the internal rectus is divided; quite frequently the external rectus; less commonly the other straight muscles.

Complete Tenotomy.—In a tenotomy on the internal rectus, for example, the operator proceeds as follows:



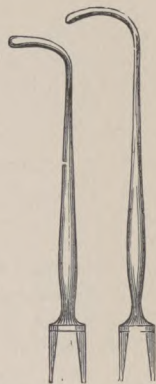

FIGS. 291, 292.—Strabismus hooks.

The eyelids being separated with a stop speculum, the surgeon catches with a fine-toothed forceps a fold of conjunctiva and subjacent fascia on a level with the lower border of the tendon, and with the probe-pointed scissors makes an opening just large enough to admit the strabismus hook. He may with one clip divide conjunctiva, subjacent fascia, and the capsule of Tenon; otherwise, after the division of the conjunctiva and subconjunctival tissue, Tenon's capsule must be picked up and incised in a length equal to the cut made in the overlying structures. The scissors are now laid down, and with his right hand the operator takes the strabismus hook and insinuates it behind the tendon, the wound at the same time being held open with the forceps. After insertion the hook is pressed firmly against the sclerotic, and pushed between this and the tendon as far as the elbow of the instrument will permit. The point is then turned upward, and made to appear at the upper border of the tendon beneath the conjunctiva. It is now drawn forward and outward toward the cornea, and will be stopped by the insertion of the tendon. The operator now dispenses with the forceps, takes the hook in his left hand, renders the tendon tense, introduces the scissors, with their blades slightly parted, into the wound between the hook and the eye, and divides the tendon close to its sclerotic attachment by a number of slight cuts. After the section has been performed the hook should be swept through the opening in order to catch any strands which may have escaped the scissors. These should then be divided. This is the *subconjunctival operation*, and was introduced by Critchett.

Instead, the subconjunctival method, especially in cases where there is a considerable squint, the open operation, or, as it is known, the Graefe method, may be performed as follows:

The stop speculum having been introduced, the operator seizes with fixation forceps a fold of conjunctiva and subconjunctival tissue parallel with the corneal margin over the insertion of the tendon—that is, about 5 mm. from the margin of the cornea—and divides the tissue raised by the forceps horizontally down to the sclera. Next the point of a strabismus hook is pressed firmly against the sclera below and behind the insertion of the tendon, under which it is passed until it reaches its upper margin. With the hook in position the exposed tendon is put slightly upon the stretch and separated from its attachment by means of blunt-pointed scissors. The hook is next passed with its point turned above and below and any tendinous fibers which may have escaped are divided. The hook should now pass readily to the corneal margin. The surgeon can increase the effect of the operation by incising more or less freely the subconjunctival fascia, and also by dividing the fascia above and below the tendon, cutting upward and downward after the tendon itself has been separated from the sclerotic. But as has been pointed out (page 689), this practice is not to be commended. On the other hand, he may diminish the effect of the operation, if it is necessary, by inserting horizontally one or more conjunctival stitches. Sutures used for closing the wound should be inserted vertically.

After tenotomy the conjunctival sac should be thoroughly irrigated with boric acid solution or bichlorid of mercury (1 : 10,000), and *both* eyes bandaged for a day or two. The conjunctival suture may then be removed and the patient wear his correcting glasses. If the patient is in suitable surroundings, a bandage may be dispensed with and the spectacles which correct the refractive error may be worn immediately after the operation. The latter procedure is followed by the best results. It is a mistake to bandage one eye.

Instead of using a hook to isolate the insertion of the tendon, this structure, after the conjunctival opening is made, may be seized and raised with forceps and divided in the usual manner, according to the method of Von Arlt.

Snellen's method of operating is satisfactory, and one which the author often employs. A small opening, about 4 mm. in width, is made through the conjunctiva over the insertion of the tendon, the center of which is then incised vertically. Through this opening the point of a strabismus hook is inserted and the upper and lower half of the tendon divided.

A suture closes the conjunctival wound. Stevens's method, described on page 820, is a modification of this operation and may be used for complete as well as for partial tenotomies.

Panas recommended that the tendon shall be stretched before its division, gradual traction being made with the hook after it is inserted beneath the tendon until the internal border of the cornea reaches without resistance the external commissure of the lids. Both interni are divided, one immediately after the other. Edward Jackson suggests that after the division of the internus, a partial tenotomy of the superior or inferior rectus may be performed,—*i. e.*, a division of the inner third of the tendon,—in order to eliminate the accessory adducting power which these muscles exert in cases of convergent squint.

Tenotomy of the other straight muscles may be performed according to the methods already described, the operator remembering the distance of the insertion of each tendon from the corneal margin (page 641).

Complications.—1. The operator may fail to have divided the capsule of Tenon. Under these circumstances he will also fail to introduce the hook beneath the tendon, and by such failure will recognize that he has not sufficiently incised the tissues.

2. *Hemorrhage.*—Occasionally severe hemorrhage follows a tenotomy, the blood rapidly pouring out beneath the capsule of Tenon and causing alarming proptosis. The pressure of the escaped blood may produce atrophy of the optic nerve. This accident is attributed to rupture of one of the ciliary arteries, and is less liable to occur in the Graefe method than in the subconjunctival operation. A firm pressure bandage should be applied, and gradually the proptosis will subside and the blood be absorbed.

3. *Orbital Cellulitis and Tenonitis.*—Cellulitis occurs from infection of the wound, the inflammation traveling back and causing an inflammation of the tissues of the orbit. Such an accident may be the result of an uncleanly operation. The treatment of orbital cellulitis, described in another section, is

applicable. Tenonitis, or inflammation of the orbito-ocular fascia, has followed squint operations.

4. *Perforation of the Sclera*.—Although this is a rare accident, it has happened to operators of considerable experience. It is difficult to understand why it should occur unless sharp-pointed scissors were used, and for this reason the probe-pointed instrument is always to be preferred.

5. *Retraction of the caruncle*, so that it sinks away from its normal position and gives a most disagreeable and peculiar stare to the eye, is a very unfortunate occurrence after a squint operation. A very slight degree of this is liable to occur even after the most careful tenotomy. According to Schweigger, the best means to obviate its occurrence is to divide the fibers passing from the internus to the caruncle. When it exists in great degree, it is due in part to excessive dissection of the tissues, and in part to retraction of the muscle. There are several methods of overcoming this defect, the essential character of which is the loosening up of the contracted tissues and stitching the caruncle into place.

Partial or Graduated Tenotomy.—Graduated tenotomies are performed for the purpose of correcting those conditions which are described under heterophoria, when it is not deemed wise to perform a complete section of the tendon. The operation has been especially elaborated by Dr. Stevens, of New York, and is done as follows:

With a pair of small, narrow-bladed scissors a transverse incision is made through the conjunctiva exactly corresponding to the line of insertion of the tendon. This is seized behind, but near its insertion, and a small opening is made dividing the center of the tendinous expansion exactly on the sclera. This opening is then enlarged by careful cuts with the scissors toward each edge, keeping carefully on the sclera as the border of the tendon is approached; the amount to be cut depends upon the judgment of the operator and the need of the case, and is further regulated by placing the patient before a lighted candle and testing the sufficiency of the muscle upon which the operation is made, in the manner already described in connection with the investigation of heterophoria. In extreme cases, like strabismus, the surgeon may determine to continue his section through the border, leaving uninjured, as far as possible, both the anterior and posterior lamellæ of the capsule, as well as the expansion at each border, to hold the muscle in relation

to the eye. Turning the scissors then in the direction of the other border, this portion is dissected with equal care.

The accompanying cuts illustrate the delicate instruments which are used in this operation. They may with equal pro-



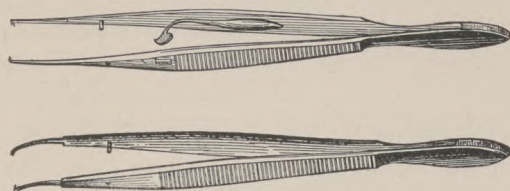

FIGS. 293, 294



FIG. 295.



FIGS. 293-298.—Stevens's instruments for tenotomy.

priety be employed in ordinary tenotomies, and are satisfactory for this purpose, inasmuch as the laceration of the tissues is less marked, while the effect is equally great if the incisions are carried sufficiently far according to the directions already given.

Advancement or readjustment is an operation in which the tendon of a rectus muscle is brought forward to a new attachment. The operation is applicable to cases in which the tendon has become weakened—as, for instance, in myopia, together with the production of divergent squint; to those cases of convergent strabismus in which it is desirable to combine advancement of the external rectus with tenotomy of the internus; and to cases in which an injudicious division of the

internal rectus, for instance, has converted a convergent into a divergent squint. For other indications see pages 689 and 690. General anesthesia may be necessary in young subjects and nervous patients.

The same instruments which are used in tenotomy are required, in addition to which suitable curved needles, a needle-holder, silk thread, fine catgut, and advancement forceps should be provided. Numerous methods of advancement have been designed: two will be described:

An opening is then made in the conjunctiva immediately over the insertion of the tendon which is to be advanced, twice the breadth of the tendon. A band of conjunctiva between the opening and the cornea is next separated with the scissors from the sclerotic. A strabismus hook is now passed under the tendon, which is freely separated from the sclera, and brought well up to its insertion, care being taken that the whole width of the tendon is held on the hook.

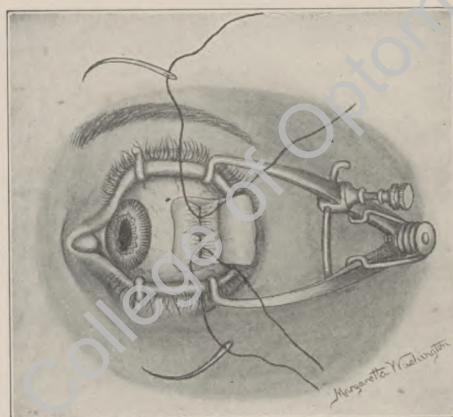

FIG. 299.—Advancement of the external rectus. The tendon has been exposed and the sutures tied upon it.

A curved needle carrying a strong silk suture is introduced from its upper margin between the tendon and sclerotic, and passed through the tendon at its middle line. In the same way another suture is passed behind the tendon from its lower margin, and through it close to the first suture. Each of these sutures is knotted firmly on the tendon, a long end being left to each. In place of silk, catgut may be employed. For the strabismus hook is now substituted Prince's advancement forceps, which firmly grasps the tendon, which is next separated with scissors from the sclerotic

close to its insertion, or the tendon may be held by means of the attached sutures. The needle on the end of each suture is now passed through the episcleral tissue and beneath the conjunctival flap to the margin of the cornea, and while an assistant rotates the eyeball toward the muscle which is to be advanced, each suture is tied with its own end. If there is redundant tissue, it is trimmed away and the conjunctiva sewed with three interrupted sutures over the advanced tendon. Naturally, a greater or less effect is produced according as the sutures are placed farther from or nearer to the insertion of the tendon, and according to the extent to which the

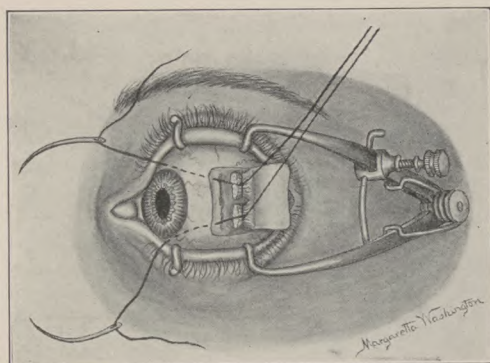

FIG. 300.—Advancement of the external rectus. The tendon has been separated from its scleral attachment, and the sutures will be passed through the episcleral tissue beneath the conjunctiva in the direction of the broken line.

loosened tendon is drawn toward the corneal margin. Both eyes are bandaged and should remain covered for at least four days, when the superficial sutures are removed. The deep sutures are allowed to remain, if they produce no irritation, from eight to ten days. If black silk is used, they can readily be seen through the conjunctival covering and removed through a very small opening in its surface.

Landolt's Method of Advancement.—"The speculum having been adjusted, a conjunctival flap the summit of which reaches the edge of the cornea is cut and folded back so as to expose the insertion of the muscle which is to be advanced. Next a flattened hook is passed beneath the tendon and a second one in the opposite direction. The first hook is then withdrawn and the second intrusted to an assistant. Two sutures are now introduced from without inward, about one-third of the width of the muscle from either edge. These sutures also include the surrounding tissues. In *simple advancement* the sutures are introduced immediately behind the hook, and the insertion of the muscle is detached from the ocular globe. In a *resection* the sutures are introduced further back and the muscle divided between them and the hook. In order to accomplish this the muscle is gently raised,—at one part by means of the four ends of the stitches, which the sur-

geon holds in his left hand, and at the other by the hook which the assistant holds,—and the tendinous end separated from the eyeball. One of the needles is next passed above, and the other below, the meridian, into the *episcleral tissue* close to the corneal margin (*a-b*, Fig. 301), to the extent of several millimeters. If the needle does not penetrate sufficiently deep, it should be guided farther underneath the conjunctiva, and if it is feared that it has not a thorough grasp, it may be passed once more through the conjunctiva. The assistant now seizes the ocular globe with a fixation forceps at the

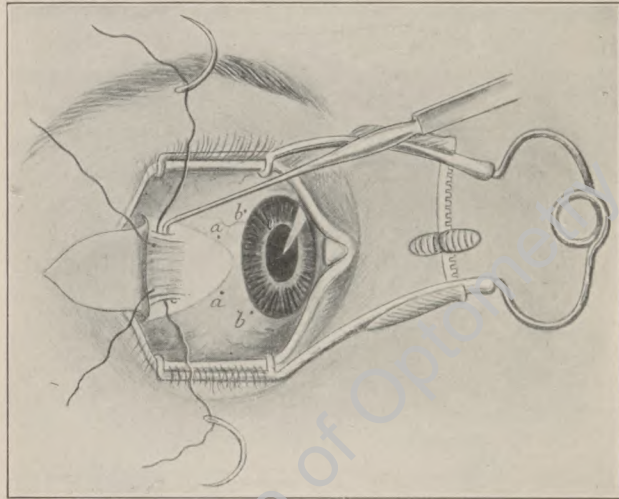

FIG. 301.—Landolt's method of advancement.

level of the antagonistic muscle, and rotates it toward the muscle which is to be advanced, while the surgeon ties the sutures, one of which is composed of white silk and the other of black silk. Both eyes are bandaged for five days in divergent and a week in convergent strabismus. The sutures are usually removed on the sixth day."

In A. E. Prince's method of advancement an unyielding fixation point is obtained by utilizing the dense episcleral tissue, severing the muscle, and regulating the effect by a "pulley-suture." In Schweigger's method a free exposure of the muscle is made, and after the tendon is divided, a portion of the end is resected; catgut sutures are employed to advance the muscle. Dr. H. D. Bruns, of New Orleans, has recently described an ingenious operation for advancement of the recti tendons, performed with the aid of a Clark hook and the for-

mation of a tuck in the tendon, which is firmly flattened down and drawn strongly forward, and held in place by a combination of pulley and guy suture.¹

Todd, after exposing a considerable portion of the tendon by means of a flap incision through the conjunctiva and capsule, forms, with the aid of an instrument known as the tendon folder, an actual folding, and fixes the duplicature with catgut sutures enforced with silk sutures, which include the conjunctival flap.

In Worth's method of advancement the portion of the suture with which the tendon is seized is secured by including the adjoining Tenon's capsule along with the tendon.

Of the methods of advancement which have been recorded, the author is in the habit of employing the one which is described first, and with it has had most gratifying results.

Commonly the advancement has been associated with a tenotomy of the antagonist, although recently the advice of Landolt to perform advancement alone has been adopted in a number of cases.

Operation for Shortening the Tendon.—G. C. Savage and Francis Valk secure the advantages of advancement by an operation in which the tendon is shortened. The last-named surgeon operates as follows:

"The conjunctiva is raised with forceps over the lower or upper point of the insertion, of the tendon, and a vertical incision followed by a horizontal one forming an L, is made. This is dissected loose from the underlying tissue, and then an opening is made in Tenon's capsule and a small hook is passed beneath the tendon. As the point of the hook comes out, another hook is inserted in an opposite direction, and the two hooks forcibly drawn apart, thus exposing the tendon and part of the muscle. Next a small instrument called a twin strabismus hook is passed beneath the muscle, and the hooks are allowed to separate by the action of a small spring in the joint and the two hooks are then removed. The muscle and the tendon are now fully exposed and ready for the suture. A needle threaded with catgut is passed first through the lower part of the tendon, then through the muscle as far backward as it is desired to make the 'tuck,' passing from within outward. It then goes across the belly of the muscle and is passed through, from without inward and back

¹ For the method of performing this operation, see *Ophthalmic Record*, June, 1904.

to the tendon, where it passes from within outward, at a point corresponding to its first insertion. As the ends are tied over the tendon at this point it is easy to see the 'tuck' formed as the muscle-belly is drawn forward and its long axis shortened."

Advancement of the Capsule of Tenon.—This operation is practised and recommended by several surgeons, notably by De Wecker and Knapp.

De Wecker operates as follows: A curved incision, 10 mm. in length, is made in the conjunctiva, parallel to the cornea, and a few millimeters from its margin. A vertical slit is next made in the capsule above and below the tendon, in the line of its insertion. Through these two openings the capsule, as well as the tendon, is undermined, and through them the sutures are introduced, one of two needles of a doubly armed suture being introduced in the upper, and one in the lower, opening, and brought out beneath the tendon about 5 mm. behind its insertion, transfixing the tendon and the conjunctiva. The two stitches should be 3 mm. from the edge of the tendon and 3 mm. apart. The other needle is introduced into the opening in the capsule and passed forward beneath the conjunctiva in the superficial tissue of the sclera, almost to the corneal edge. The upper and lower sutures are next tied, while, at the same time, that portion of the tendon which is transfixed by the two threads is drawn forward along with the capsule and the conjunctiva. Thus, a fold is made in the tendon, the original insertion of which is retained.

OPERATIONS UPON THE LACRIMAL APPARATUS.

Slitting the Canaliculus.—This is performed as follows:

The lid being drawn down and out with the thumb, and the canaliculus knife held vertically, the probe point is introduced into

FIG. 302.—Weber's canaliculus knife.

the punctum. The handle is now depressed into the horizontal position, and the instrument pushed along the canal until the probe point touches the inner wall of the lacrimal sac. It is then raised to the vertical line with the cutting blade turned slightly inward, and the roof of the canaliculus divided. Either the upper or the lower canaliculus may be slit.

Introduction of the Lacrimal Probe.—The probe (Bowman's or Williams's probes are commonly employed, though useful modifications have been devised by Theobald and Tansley) is introduced by passing it horizontally along the canalic-

ulus until its point touches the lacrimal bone. It is raised to the vertical position and pushed into the duct, remembering that the direction should be downward, slightly backward, and outward (Fig. 303).

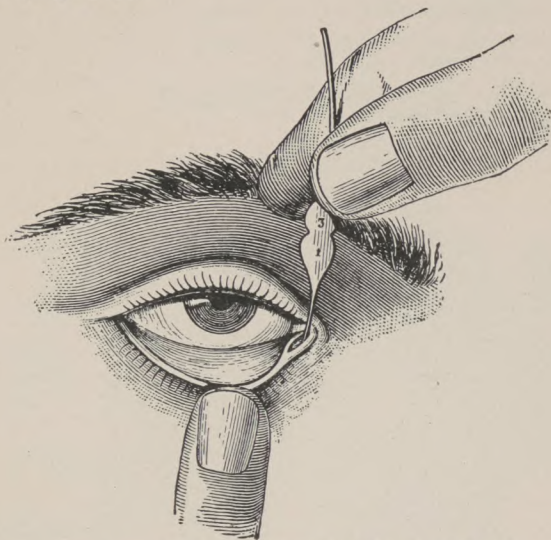

FIG. 303.—Introduction of a lacrimal probe (Meyer).

Incision of a Stricture.—If the stricture resists, it may be divided with a knife, either the one which has been employed in slitting the canaliculus, or, still better, with the instrument of Stilling. The knife is introduced in the same way

FIG. 304.—Lacrimal probes.

as the probe, pushed down into the duct, and the stricture incised. The knife is then partially withdrawn, turned slightly, and the maneuver repeated. Dr. Charles Hermon Thomas,

of Philadelphia, has devised a special knife, or *stricturotome*, which may be utilized for this purpose.

Introduction of the Lacrimal Syringe.—The nozzle of an Anel syringe can be introduced along the canaliculus without slitting it. The lid is drawn down and outward in the same manner as if the operation of slitting the canaliculus



FIG. 305.—Thomas's stricturotome.

were to be performed, and the point of the syringe introduced. Sometimes the punctum is swollen shut and the nozzle cannot be inserted. Under these circumstances the punctum may be dilated with a silver pin. Ordinarily a lacrimal syringe is furnished with a cannula probe. This is introduced into the duct in precisely the same manner as the solid probe; the syringe is filled with an antiseptic fluid, inserted into the mouth of the cannula, and the liquid injected into the duct.

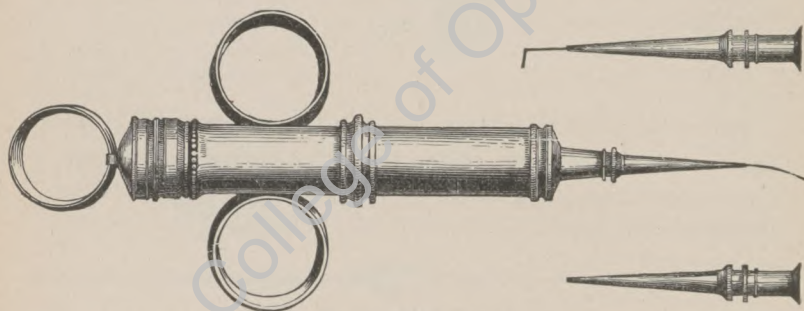

FIG. 306.—Anel syringe.

Excision of the Lacrimal Sac.—In order to meet the indications described on page 715, excision of the lacrimal sac may be performed as follows:

After thorough cleansing of the sac through the canaliculus with a 1:10,000 bichlorid of mercury solution, general anesthesia is induced. With the skin drawn toward the bridge of the nose, the surgeon makes a slightly curved incision down to the periosteum, which extends from 4 mm. above the internal palpebral ligament to 5 mm. below it, its length being $2\frac{1}{2}$ cm. The canthal ligament may be divided with scissors, and while the lips of the wound are sepa-

rated, the temporal lip being especially drawn outward, the fibrous expansion from the tendo oculi is divided through its whole length, exposing the sac, which usually can be recognized by its bluish color. The sac is next gradually separated from the periosteum, being dissected out very much in the manner of removing a cyst, care being taken not to rupture its walls. The internal surface, the upper end and the posterior surface of the sac having been freed, is cut through at the commencement of the nasal duct. Sometimes the field of observation is obscured by a smart hemorrhage, which usually can be controlled by pressure or by specially devised specula, those introduced by Axenfeld being especially useful. Should the operator experience any difficulty in outlining the sac, its position may be localized by inserting a probe.

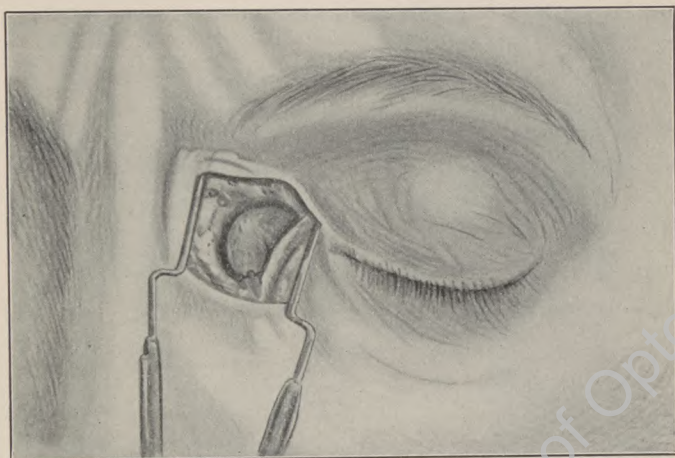

FIG. 307.—Extirpation of the lacrimal gland (Haab).

C. R. Holmes does not believe it necessary to divide the tendo oculi in order to expose the sac, but dissects out the sac from underneath the tendon. If the tendo oculi has been severed, it may be replaced or repaired by a strong suture. Great care must be taken that every portion of the sac is removed, and the operation may be terminated by thoroughly curetting the region and the ductus ad nasum, removing all traces of mucous membrane. Two sutures close the wound, which usually heals promptly. Holmes advises that the canaliculi should also be destroyed. Otherwise a blind pocket forms at the inner canthus. In order to accomplish this he splits the canaliculi through their entire length and destroys their lining membrane with the actual cautery. The dressing should consist of a pressure bandage placed over a light compress.

Extirpation of the Lacrimal Gland.—Following the direction of C. R. Holmes, this may be performed as follows:

An incision beginning near the center of the upper orbital arch and following the bony margin is carried to a point 3 mm. below the outer canthus. Next the fascia or septum orbitale is cut through along its attachment to the orbital margin. Should fatty tissue present in the wound, it must be held to one side with retractors and all bleeding from the edge of the wound must be controlled before the gland is separated from its surroundings, inasmuch as it is sometimes very difficult to distinguish the gland from the surrounding fatty tissue. By means of blunt-pointed scissors, fixation forceps, a small knife, and tenotomy hooks, the dissection of the gland can be accomplished and it may be removed without leaving any portion of it behind. Before the wound is closed all bleeding must be stopped. The lips of the wound are united with interrupted silk sutures, and the usual antiseptic dressing applied. As complications, hemorrhage into the orbit and atrophy of the optic nerve have been reported, and on a number of occasions a persisting conjunctivitis, and also, as, for example, in Veasey's case, a form of keratitis.

Extirpation of the Palpebral Portion of the Lacrimal Gland.—Instead of the removal of the orbital lacrimal gland, extirpation of the palpebral gland is often practised. It is a much simpler operation and may be performed as follows:

Thorough local anesthesia having been secured, the upper lid is everted and drawn upward from the eyeball while the patient looks strongly downward. This exposes the palpebral gland, which may be seized with toothed forceps and drawn outward. Its conjunctival covering is next incised, and the gland dissected from its surroundings. Hemorrhage having been controlled, the wound may be closed with one or two interrupted silk or catgut sutures, the upper lid replaced, and a light pressure bandage applied. The stitches are removed on the third day.

APPENDIX.

The Use of the Ophthalmometer.—Ophthalmometry, or, more properly, keratometry, has been briefly referred to on page 139. A number of new models of the Javal-Schiötz ophthalmometer are now obtainable, with variations in the disc, form of arm, and method of illumination, but they do not introduce radical changes. The following rules, pre-

FIG. 308.—Javal-Schiötz ophthalmometer.

pared by Dr. E. W. Stevens, formerly associated with the author in the Philadelphia Polyclinic, and now of Denver, Colorado, will enable the student to understand the proper method of using this instrument:

The first requisite is a good light, and on a clear day that from a window with a northern exposure is sufficient; but bright sunlight must not be utilized, as the reflection from the disc may cause reflex closure of the patient's lids. When available, artificial illumination

by electric light is equally satisfactory. The light must always be behind the patient, so that the disc and the mires (Fig. 309) of the instrument are fully illuminated; and, as the object is to study the reflection from the transparent cornea, there should be no source of light in front of the patient.

The examiner should first carefully adjust the telescope by looking through it and turning the eye-piece either to the right or the left until the cross-hairs are brought clearly into view. The telescope is then turned so that the long pointer is below and at zero. The stationary mire on the parallelogram (Fig. 309, *A*) should be examined to see that it is in proper position, which is at 20° on the graduated arc.

The patient is now seated before the instrument in an easy position, with his chin resting on the chin-rest and his forehead pressed against the forehead-rest. His eyes should be widely opened and exactly horizontal—points to be determined by sighting through

FIG. 309.—The mires.

the transverse slit above the telescope. One eye is now covered with a small shade, and the observer sights along the telescope, through the notch above it, at the patient's eyebrow; then sighting through the tube, he moves the instrument forward or backward and raises or lowers it by the thumb-screw until the eye is brought into the field of the telescope, and a distinct image of the disc and mires is seen on the cornea.

The images of the disc are doubled, and, overlapping each other, form an oval space in which are seen the two mires or targets, to which the beginner should confine his attention. The observer now slides the mire at his right along the arc until its reflection touches the reflection of the stationary mire, and notes whether the two lines bisecting the two mires are continuous. If these two lines are not continuous, the telescope is turned so that the long pointer will move from 0° toward 135° . If the transverse lines do not become continuous when 135° is reached, the rotation proceeds no farther

in this direction, but the long pointer is turned back to 0° and then toward 45° , but never beyond 45° . With regular astigmatism the lines always become continuous within 45° of 0° . When the lines are continuous the mires must be brought into perfect approximation (Fig. 309, 1). This is the *primary position*, which should be carefully recorded according to the position of the long pointer.

The telescope is now turned so that the long pointer moves 90° to the left of the primary position—*i. e.*, to a point which is known as the *second position*.

If the mires overlap (Fig. 309, 3),—for example, two steps in the second position with the long pointer at 90° ,—there is astigmatism of 2.00 D with the rule, because each step is equivalent to 1 diopter of corneal refraction, and this is recorded + 2.00 D cyl., axis 90° , or - 2.00 D cyl., axis 180° .

If, on the other hand, the mires separate (Fig. 309, 2) in the second position, there is astigmatism against the rule. For example, if the primary position is found at 0.30° , and when the tube is turned to the left until the long pointer reaches 120° a separation of one step has occurred, there is astigmatism of 1 diopter against the rule, which is recorded + 1.00 D cyl., axis 30° , or - 1.00 D cyl., axis 120° .

In order to ascertain the exact number of steps to which the separation of the mires in the second position is equivalent, they are approximated by moving the sliding mire until the reflections touch, and the telescope is then rotated back to the primary position. The mires will now overlap, and the amount of astigmatism can be read off just as in astigmatism with the rule. The observer should remember, when finding the primary position, not to turn the long pointer farther than 45° on each side of 0° at the lower margin of the disc, lest he record astigmatism against the rule when it is with the rule, and vice versa.

The upper surface of the arc carrying the mires is graduated on its outer circle to show diopters of refraction. It does not give the hyperopia or myopia of the eye, but indicates the corneal curvature. On the clamp of each mire there is a mark which enables one to read at a glance from this graduated arc the total refraction of each meridian of the cornea. The total refraction of at least one corneal meridian should be recorded, and preferably the one of least refraction. For example, if the examiner finds in the right eye 1 diopter of astigmatism with the rule, the long pointer being at 75° in the second position, and the right-hand mire at 23° on the graduated arc, the refraction may be recorded O. D. 43.00 D = 1.00 D cyl., axis 75° with the rule.

If so desired, the astigmatism can be read from the graduated arc by measuring alternately the meridians of greatest and least refraction of the cornea.

On the right of the inner circle of the arc there is a scale graduated from 6 to 10, each space being divided into ten equal parts. These spaces record the radius of curvature of the cornea in mil-

limeters, and the amount is indicated by a mark on the clamp of the traveling mire.

In some eyes it is impossible to bring into a continuous line the two lines bisecting the mires of the ophthalmometer, owing to irregular astigmatism or conical cornea. In these cases, however, the instrument is perhaps superior to all other methods of corneal measurement, as the overlapping or separation of the mires gives a clue to the axes of the meridians of least and greatest corneal curvature, as well as the amount of astigmatism.

Not infrequently the instrument indicates that the principal meridians of the cornea are not at right angles to each other—for example, it may record $+ 3.00$ D cyl., axis 80° , or $- 3.00$ cyl., axis 180° . In these cases, when there is hyperopia, the axis of the cylinder should be 80° , and when there is myopia, 180° .

In patients with heavy overhanging lids, deep-set eyes, or long lashes it is at times extremely difficult, or even impossible, to measure the vertical meridian of the cornea with the ophthalmometer.

Nothing is more common than to see the mires separate and overlap again, so that the apparent curvature of the cornea seems to change while under observation. This change is due to slight movements of the eye which bring different portions of the cornea into view. It is difficult for most patients to remain long in the required position before the instrument, and hence the readings should be rapid as well as accurate.

As to the correspondence between the amount of corneal astigmatism indicated by the ophthalmometer and the total astigmatism under a mydriatic, there is a difference of opinion among observers. Probably the rule formulated by Burnett is, in the main, correct: "For the total subjective astigmatism, subtract 0.50 D from the corneal astigmatism when it is according to the rule, and add 0.50 D if the corneal astigmatism is against the rule."

In addition to the Javal ophthalmometer, a number of excellent models may be obtained. To some of these brief reference has been made on page 139. In so far as the author's practice is concerned, his best results have been obtained with the Javal instrument. He has also used with satisfaction the ophthalmometer designed by E. A. Hardy & Co. This firm issues a pamphlet which fully describes the mechanism of their instrument and the proper method of its use.

The ophthalmometer is exceedingly useful, and one of the most important of all the instruments of precision we possess for the diagnosis of astigmatism of the cornea; but it should never be used for the prescription of glasses to the exclusion

of other methods—the trial-lenses after mydriasis, and retinoscopy.¹

The Use of the Tropometer.—Dr. G. T. Stevens² attaches special importance to the determinations, absolute as well as comparative, of the rotations of the eyes, since he believes that excessive tensions upon the vertically acting muscles of the eyes often induce converging or diverging strabismus, independently of any anomalous tension of the laterally

FIG. 310.—The tropometer.

acting muscles, and that many conditions of heterophoria may be explained in a like manner.

The most favorable rotations, according to Dr. Stevens, are—upward, 33° ; downward, 50° ; inward, 55° ; outward, 50° (compare with page 648).

He has devised an instrument, called the tropometer (Fig.

¹ For a thorough exposition of the principles of keratometry the student should consult Carl Weiland, *Archives of Ophthalmology*, vol. xxii., pp. 37–64; *Optique Physiologique*, by Tscherning, pp. 46–68.

² International Ophthalmological Congress, Edinburgh, August, 1894; *Annales d'Oculistique*, April and June, 1895.

310), for the determination of the various rotations, a description of which, kindly revised by Dr. Stevens, follows:

The instrument consists essentially of a telescope in which an inverted image of the eye is found at the eye-piece, where its movements can be observed upon a graduated scale, permitting rotations in any direction to be measured. A prism or a diagonal mirror at the objective end of the telescope permits the observer to sit at the side of the observed. By means of a head-rest and an adjustable stirrup with a wooden bar, which the observed holds closely between the teeth, the head may be held firmly in the primary position. This position is indicated by the two buttons at the extremities of the guiding rods.

Explanation of Figure 311.—The long line between and at right angles to the shorter lines divides two similarly graduated scales running in different directions.

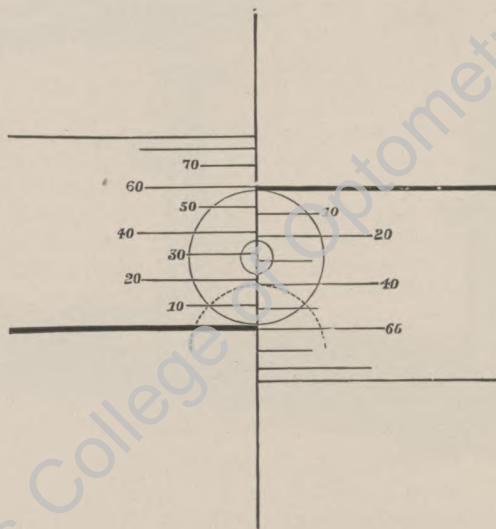

FIG. 311.

The larger circle represents the outer border of the cornea, the edges of which are in contact with the two strong lines. The interval between each pair of short lines of the scale is ten degrees of an arc, commencing at the strong line in each case. If, now, the head of the person examined is held firmly in the primary position, and the eye caused to rotate strongly in a given direction, the arc through which the border of the cornea passes may be accurately read upon the scale. In the figure the curved dotted line represents a new position of the border of the cornea. Suppose that the person examined has been directed to look strongly upward. Then the cornea has moved *down* the scale, and reaches the point in this example of 40°, that being the measure of this rotation.

By means of the small lever the scale can be placed horizontally, vertically, or obliquely, and by means of the two graduations measurements in opposite directions can be made.

If it is desired to determine the upward rotation, the border of the cornea is made to coincide with the strong line which appears in the upper part of the scale at the right hand. This adjustment is made by means of the milled head at the side of the standard. As the eye rotates up, the image moves apparently down. In determining the downward rotation the strong line at the lower left-hand side of the scale is taken as the point of departure. For lateral rotations the scale is turned to the horizontal position, and the corresponding strong lines used as before.

In order to adjust the upper border of the cornea to the line, it will generally be necessary for the examiner to place the left hand upon the forehead of the patient and make gentle traction of the upper eyelid by the thumb. An application of the hand to the head is advisable in all measurements, as by this means the examiner is able to detect even a slight movement of the head, which would vitiate any measurement of the rotation.

In adjusting the head to the head-rest the teeth should be closed upon the wooden bar of the stirrup with force; then, after adjusting the stirrup to the proper height, the two indicators should be adjusted, one touching the glabella or ridge just above the root of the nose, the other pressing the commissure of the upper lip close below the nose. By pushing the stirrup forward or backward the lower indicatory button should be at a distance from the bone equal to that of the upper indicator.

The hoop passing around the head is designed to indicate, when the knob presses against the occipital protuberance, that the head is in position for lateral measurements.

If the cornea is large, the telescope must be moved backward upon the base until the borders of the cornea just encroach upon the two strong lines of the scale. When the cornea is small the tube is moved forward.

The wooden bar of the stirrup may be thrown away after use and replaced by another.

For measuring declinations of the retinal meridians, Dr. Stevens has designed an instrument known as the *clinoscope*. For a full description of this instrument and the manner of using it the student should consult the *Medical Record*, February 16, 1901, where he will find Dr. Stevens's complete directions.

Localization of Foreign Bodies in the Eyeball with the Röntgen Rays.—The following paragraphs have been written by Dr. William M. Sweet, and, therefore, in his own words, describe the method which he has originated and which has proved to be most satisfactory:

The methods of locating foreign bodies in the eyeball by means of the Röntgen rays are all based upon the study of

the shadow of the foreign substance on the radiograph in its relation to the shadow of one or more known points in relation to the eyeball. These fixed points from which measurements are made may be situated on the skin of the eyelid or cheek, or suspended in front of the eyeball. If an apparatus is employed to fix the position of the X-ray tube at each exposure, only one indicating point will be required, but with two fixed points of measurement the position of the tube at the time the radiographs are made need not be known.

The present form of the Sweet localizing apparatus consists of a small platform upon the upper surface of which are two adjustable uprights (Fig. 312). One of the supports holds the plate and the

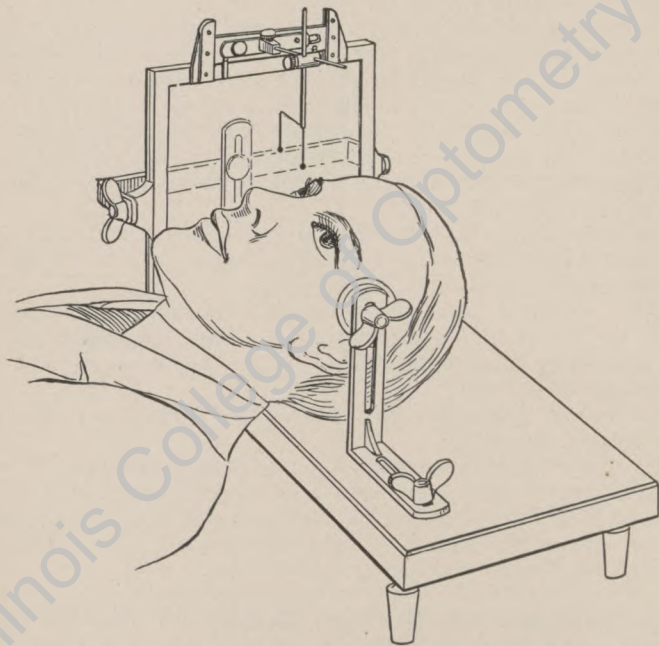

FIG. 312.—Sweet's apparatus for localizing foreign bodies in the eye.

indicators, and, in conjunction with the other upright, keeps the patient's head in position during the X-ray exposures. The back of the patient's head rests upon the platform, the plate-holder on the side of the injured eye, and the opposing upright supports the head. The indicator, consisting of two ball-pointed steel rods, is

then attached to the plate-holder, and the patient fixes an object several feet away, so that the visual axis of the injured eye is parallel with the plate. The indicator is then adjusted until one of the ball-pointed rods is directly over the center of the cornea, and the second rod lies to the temporal side of the head. The indicator rods, while freely adjustable, are always parallel to each other and to the plate, and the two balls are 15 mm. apart at their centers.

In employing the apparatus the distance of the center ball-pointed rod from the corneal summit is measured, and also the distance of the anode of the tube from the photographic plate. These are the only two measurements required, as the angle of the tube in respect to the indicators and the photographic plate is subsequently readily determined from a study of the relation of the shadows on the plate of the two ball-pointed rods.

In making the exposures the X-ray tube is placed from 12 to 15 inches toward the uninjured side of the head and anteriorly, so that the rays pass obliquely through the injured eye, and cast a shadow on the plate of the two ball-pointed rods and the foreign body in the eyeball or orbit. Since the tube is anterior to a plane touching the apex of the two corneæ, the shadow of the indicating ball nearest the tube (the one opposite the center of the cornea) will be thrown back of the shadow of the ball nearer the plate.

Two radiographs are made to give different relations of the shadows of the indicators and the foreign body, one with the tube slightly above or in the same plane with the indicating rods, and the other at any distance below this plane. The first plate will show the two indicating rods either as a single line or as two slightly separated lines, the lower line representing the indicator opposite the center of the cornea, while the second plate will show the two indicators as separate lines, the central indicator above that of the external.

The position of the foreign body in the eyeball is determined by triangulation of the planes of shadow at the two exposures, employing for this purpose a special chart constructed to represent vertical and horizontal sections of the adult eyeball. Upon this chart are indicated the situation of the indicating balls at the time the radiographs were made. Thus, in the diagram (Fig. 313), the spot "A" represents the center-indicating ball at the measured distance it occupied from the center of the cornea when the radiographs were made, and the spot "B" the position of the second ball, the distance of one from the other corresponding to the fixed separation of the two indicating rods on the apparatus (15 mm.). The spots "C" and "D" similarly represent the two indicating balls on the front view, or vertical section, of the eyeball, one at the center of the cornea and the other 15 mm. to the temporal side.

An examination of the two radiographs shows, as previously stated, that the shadow of the ball opposite the center of the cornea is posterior to that of the indicating ball close to the plate. The

position of the tube at the time of exposure is, therefore, readily determined by measuring the distance that the shadow of the center ball is posterior to the shadow of the ball to the temporal side, entering this measurement above the external ball "B" on the diagram, and drawing a line from this point, "K" through the center ball to the position the anode of the tube occupied at the time the exposure was made. Having thus determined the point on the anode from which the rays emanated, it is only necessary to measure the distance on the plate that the shadow of the foreign body is back

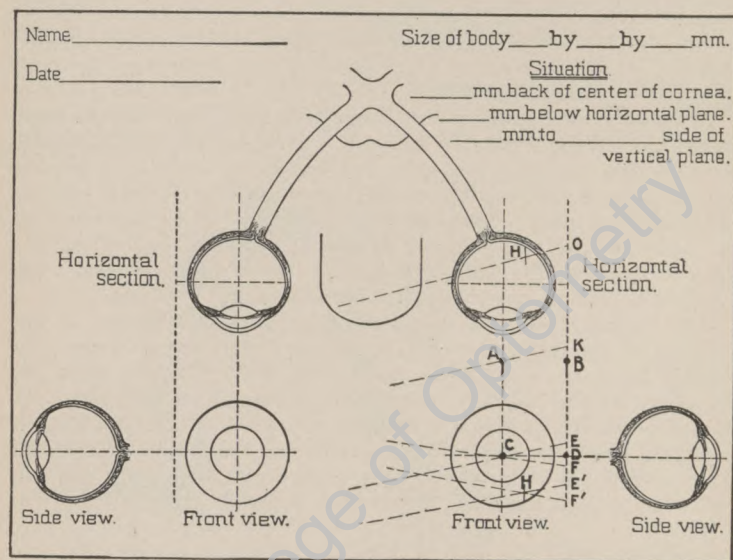

FIG. 313.—Reduced drawing of Dr. Sweet's localizing chart, illustrating method of plotting position of foreign body in the eyeball.

of the shadow of the external ball, enter this above the spot "B" representing the external ball, and draw a line from this point, "O" to the source of the rays. This line gives the plane of shadow of the foreign body at this exposure.

The same plan is followed in determining the planes of the shadow of the foreign body on the vertical section of the eyeball. Taking the first plate, if the shadow of the center indicator is below that of the external indicator, the tube must have been above the plane of the two indicators. A measurement of the distance that the shadow of the center indicating rod is below the shadow of the external rod is then entered below the spot "D" on the diagram" representing the external ball, and a line drawn from this point, "F"

through the center ball, "C" to the distance the tube was away, gives the spot on the anode from which the rays came. A line drawn from this point to a spot "F" below the external ball "D" which corresponds to the distance that the shadow of the body or the plate is below the shadow of the external indicator, gives the plane of shadow of the foreign body at one exposure.

In a like manner is found the plane of the shadow of the foreign body at the second exposure. The crossing of the lines from "E'" and "F'" which represent the two planes of shadow of the foreign body, gives the position ("H") of the foreign body in the eye as respects the location above or below the horizontal plane of the globe and to the nasal or temporal side of the corneal summit. The depth of the body in the eye is at the point "H" (horizontal section) where a vertical line from the point "H" (front view) intersects the line of shadow of the foreign body (from "O") previously determined. A side view of the eyeball is also shown on the chart, and the measurements of the position of the body on this circle is made from the other two diagrams.

Digitized by Illinois College of Optometry

INDEX

NOTE.—The **bold-face** folios indicate the pages on which the subjects are treated *in extenso*.

- ABDUCENS nerve, 641
 palsy of, 703
 Abduction, 90, 641
 deficiency of retraction of eyeball
 with, 667
 test for, 89, 90
 Aberration, 148
 Ablatio retinae, 561. See also *Retina*,
detachment of.
 Ablepharia, 202
 Abus præcatorius, 289
 Abscess, lacrimal, 709
 rupture of, 709
 treatment, 714
 of brain, 592
 of conjunctiva, 297
 of cornea, 319
 ring, 361
 treatment of, 326
 of eyelids, 206
 of sclera, 371
 orbital, 734
 prelacrimal sac, 709
 ring, after cataract extraction, 810
 Acanthosis nigricans, 217
 Accommodation, **41**, 84
 amplitude of, 44, 84
 in glaucoma, 467
 and convergence, disturbances of,
 strabismus and, 675
 convergence and, relations of, 51,
 54
 Grossmann's theory, 43
 Helmholtz's theory, 42
 mechanism of, 41
 paralysis of, 503
 paresis of, 619, 627
 phenomena of, 84
 power of, 44
 range of, 44, 47, 84
 formula for, 45
 table for, 47
 reaction of pupil, 66, 70
 relative, 54, 84
 range of, 161
 Accommodation, spasm of, 155, 160,
 165
 spastic, in iritis, 385
 strain and, 475
 cataract from, 503
 testing of, 84
 theories of, 42
 Tscherning's theory, 42, 43
 Accommodative asthenopia, 155
 Acetate of lead, 264
 Achromatopsia, 616
 Acoin, 328, 566, 743
 Acromegaly, 593
 Actinomycosis, lacrimal, 711
 Actual cautery, application of, 771
 in astigmatism, 188
 in corneal ulcers, 325
 Acuteness of vision, 40
 normal, 41
 Adams' operation for ectropion, 759
 Addison's disease, 375
 Adduction 89, 641
 associated, 89
 test for, 89
 Adenocarcinoma of conjunctiva, 301
 Adenoid vegetations, 310
 Adenoma of caruncle, 307
 of choroid, 456
 of ciliary body, 417
 of eyelid, 219
 of lacrimal glands, 706
 Adherent leukoma, 252
 Adrenalin, 239, 292
 chlorid, 274, 292, 484, 744, **745**
 Advancement, 821, 822
 in convergent squint, 821
 in divergent strabismus, 690
 in heterophoria, 701
 of capsule of Tenon, 826
 simple, 823
 Adverse prisms, 698
 After-cataract, 495, 507, **508**, 815
 anterior polar, 507
 discission for, 816
 operations for, 815

- After-cataract, posterior polar, 507
treatment, 514
- Agnew's operation for after-cataract, 816
for dislocation of lens, 518
- Albinism, 432
- Albumin in aqueous in glaucoma, 481
- Alcohol, 609
amblyopia, 621
poisoning, 671
- Allantiasis, 666
- Alopecia of eyelids, 231
- Alum, 246, 286, 292, 298
- Alypin, 743
- Amaurosis, 614. See also *Amblyopia*.
hereditary, 614
hysterical, 624
methyl-alcohol, 623
partial fugacious, 629
quinin, 622
uremic, 619
- Amaurotic cat's eye, 580
- family idiocy, 582
- Amblyopia, 614
acquired, 614
alcohol, 609, 621
antipyrin, 621
arsenic, 609
astigmatic, 615
cannabis indica, 621
carbon bisulphid, 621
central, 606. See also *Optic neuritis, orbital*.
with scotoma, 631
chloral, 609, 621
chlorate of potassium, 621
chloroform, 609
coffee, 621
congenital, 504, **614**
for colors, 615. See also *Color-blindness*.
crossed, 624
drug, 621
exablepsia, 676
exanopsia, 615, 676
from blepharospasm, 615
from congenital eye defects, 615
from dental disease, 617
from diabetes, 619
from disease, 619
from hemorrhage, 620
from loss of blood, 620
glycosuric, 619
hysterical, 624
intoxication, 609, 621
iodoform, 609, 621
lead, 609, 621
malarial, 620
male fern, 621
- Amblyopia, malingering, 625
mercury, 621
methyl-alcohol, 621, 623
nitrate of silver, 621
nitrobenzol, 609, 621
non-symmetric, 614
of squinting eyes, 676
of visual field, 629
osmic acid, 621
permanent, 614
pretended, 625
diplopia test for, 625
Harlan's test for, 625
quinin, 621, 622
reflex, 618
salicylic acid, 621
strabismus from, 676
stramonium, 609, 621
symmetric, 614
sympathetic, 421
temporary, 614
tobacco, 608, 621, 627
toxic, 608, 609, 619, 631, 632
traumatic, 576, 618
uremic, 619
wintergreen oil, 621
- Amblyoscope, 684, 685
- Ametropia, 153
axial, 153
curvature, 153
measurement of, 111
definition, 153
retinal image in, 40
- Ammonia burns of eye, 360
- Amotio retinae, 560. See also *Retina, detachment of*.
- Amyl nitrate, 622
nitrite, 533, 574, 611
- Amyloid disease of conjunctiva, 295
- Amyotrophic lateral sclerosis, 603
- Anæsthesia retinae, 629
- Anagnostakis-Hotz operation for entropion, 754, 757
- Analgesia, local, 741
- Anel syringe, 828
- Anemia, 72, 73, 275, 441, 524, 525, 532, 568, 586, 587, 692
- Anesthesia, general, 741
infiltration, 744
lacrimal reflex in, 60
local, 741
of retina, 534. See also *Retina, anesthesia of*.
- Aneurysm, 77, 547, 666
of retinal vessels, 570
- Angelucci's method of cataract extraction, 814
- Angioid streaks in retina, 570
- Angioma, cavernous, of choroid, 456

- Angioma, cavernous, of conjunctiva,
 299
 of eyelids, 217
 of conjunctiva, 299
 of eyelids, 217
 of orbit, 728
 Angiomegaly, 218
 Angioneurotic edema of conjunctiva,
 298
 Angiosarcoma of caruncle, 308
 of choroid, 452
 of conjunctiva, 303
 Angiosclerosis, 502
 Angle alpha, 47, 50, 165, 678
 gamma, 47, 49, 165, 678
 in emmetropia, 49
 in hyperopia, 49, 162
 in myopia, 167
 measuring of, 49
 strabismus and, 678
 meter, centrad and, relations of, 21
 prism-diopters and, relations of, 21
 of anterior chamber, 479
 tumors of, 405
 of convergence, 51
 of deviation, 19, 20
 of incidence, 19
 of iris, incision of, 781
 of prism, 19
 of strabismus, 681
 refracting, 19
 visual, 39
 Angular method of measuring squint,
 680
 Aniridia, 404
 Anisocoria, 76
 Anisometropia, 189
 Ankyloblepharon, 203, 229
 Annular scleritis, 369
 Anophoria, 86
 Anophthalmos, 717
 Anotropia, 86
 Anterior chamber, 476
 angle of, 479
 in glaucoma, 479
 tumors of, 405
 anomalies of, 404
 blood in, 404, 459
 cilium in, 405
 contents of, alterations in, 404
 cyst of, implantation, 405
 cysticercus in, 405
 depth of, 404
 filaria sanguinis hominis in, 405
 foreign bodies in, 405
 in cataract, 496
 in glaucoma, 462
 irrigation of, after cataract ex-
 traction, 803
 Anterior chamber, normal angle of, 479
 parasites in, 405
 pus in, 404
 shallowing of, 404
 turbidity in, 404
 colliculus of corpora quadrigemina,
 633
 hyaloid membrane, 477
 synechia, division of, 779
 Anthrax, 206
 Antidiphtheritic serum, 291
 Antimetropia, 189
 Antipneumococcus serum, 328
 Antipyrin, 274, 606
 amblyopia from, 621
 Antistreptococcus serum, 328
 Antrum, disease of, 734
 of Highmore, disease of, 594, 711,
 734
 empyema of, 734
 fibroma of, 735
 polypi of, 735
 sarcoma of, 735
 Aortic insufficiency, dilatation of
 pupil in, 72
 Apex of prism, 19
 Aphakia, 515
 congenital, 494
 glasses in, 515
 Apoplexy, conjugate deviation of
 head and eyes in, 672
 Aqua chlorini, 255, 324
 Aqueduct of Sylvius, 68
 Aqueous, albumin in, in glaucoma, 481
 fluid, 477
 humor, 152
 in glaucoma, 463
 Aquo-capsulitis, 408. See also *Uveitis*.
 Arcus senilis, 354
 Arecolin, 484
 Argamblyopia, 613
 Argentamin, 246, 259
 Argonin, 713
 Argyll-Robertson pupil, 74
 reverse of, 75
 Argyria conjunctiva, 308
 Argyrol, 239, 246, 247, 248, 255, 257,
 258, 262, 266, 267, 286,
 312, 323, 324, 326, 712,
 797, 810
 discoloration from, 308
 Argyrosis, 308
 Aristol, 287, 305, 323, 714
 Arsenic, 272, 274, 306, 414, 594, 606,
 609, 621
 in tumors of orbit, 726
 Arteriosclerosis, 297, 475, 569
 general, ophthalmoscopic signs of,
 569

- Artificial eye, insertion of, 784
 Aspergillus fumigatus, 318
 nigricans, 319
 Asthenopia 180
 accommodative, 155
 from astigmatism, 180
 hysterical, 624
 muscular, 696
 nervous, 534. See also *Retina*,
 anesthesia of.
 neurasthenic, 534. See also *Retina*,
 anesthesia of.
 retinal, 625
 Astigmatic chart, 183
 eye, focusing of vessels of meridians
 by, 135
 form of image of point focused
 by, 178
 Astigmatism, 134, 139, 153, 158, **175**
 according to rule, 177
 after cataract extraction, 515
 asthenopia from, 180
 atrophic crescents in, 445
 clock-dial chart in, 184, 186
 compound, 134
 hyperopic, 181, 185
 myopic, 182, 185
 contrary to rule, 177, 467, 515
 corneal, in myopia, 169
 incision for, 188
 correction of, 183, 186
 objective methods, 187
 cylindric lenses in, axes of, 196
 definition, 176
 determination of, Johnson's method,
 186
 eye-strain from, 180
 form of image in, 178
 galvanocautery for, 188
 glasses for, 186, 187
 headache in, 180
 hyperopic, compound, 181, 185
 simple, 181, 184
 in cataract, 496
 in glaucoma, 467
 in myopia, 166
 irregular, 177, 188
 iridectomy for, 188
 skiascopy in, 147
 measurement of, 134, 139, 183
 meridians of, 134, 176
 mixed, 182, 186
 reading-glasses for, 193, 195
 myopic, compound, 182, 185
 reading-glasses for, 193, 194, 195
 simple, 181, 184
 nervous disturbances in, 180
 oblique, 177
 operation for, 188
 Astigmatism, ophthalmoscope in as-
 certaining, 134
 ordinary glasses for, 186, 187
 reading-glasses in, 193, 194, 195
 axes of cylindric lenses and, 196
 recognition, 182
 regular, 177, **181**
 principal meridians of cornea in,
 177
 skiascopy in, 146
 seat of, 176
 semiatrophic crescents in, 445
 simple hyperopic, 181, 184
 myopic, 181, 184
 spinal curvature from, 180
 stenopaic slit in, 184
 surgical treatment, 188
 symptoms, 178, 182
 transient, 385
 treatment, surgical, 188
 Wallace's chart for, 184
 with hyperopia, 183
 with myopia, 183
 with rule, 177
 Astigmia. See *Astigmatism*.
 Atheromatous ulcers of cornea, 333
 Atrabalin, 745
 Atrophia gyrata choroideæ et retinae,
 557
 Atrophic crescents, 445
 Atrophy, choroiditic, 436, 440, 463
 senile areolar, 443
 of ciliary body, 418
 of conjunctiva, 294
 of cornea, 322
 of corneal margin, 354
 of eyeball, 460
 from cyclitis, 408
 of iris, 382
 of lacrimal gland, 705
 of optic nerve, 597. See also
 Optic nerve, atrophy of.
 Atropin, 149, 172, 258, 263, 270, 272,
 307, 312, 323, 324,
 338, 340, 346, 349,
 358, 366, 369, 389, 391,
 394, 396, 402, 403, 414,
 429, 433, 437, 459, 482,
 505, 532, 565, 577, 682,
 745, 793, 794, 795,
 799, 805, 806, 811,
 816
 conjunctivitis, 293
 Atroscin, 151
 Axes of eye, 176
 of lens, 28
 optic, 47
 secondary, 29
 visual, 47

- Axial ray, 28, 116
 Axons of retina, 632

 BACH's accommodation-reflex test, 66
 pupil-reflex test, 66
 Bacillus, Koch-Weeks, 242
 lepra, 318
 Morax-Axenfeld, 244
 of infected marginal ulcer, 320
 of influenza, 244
 of trachoma, 278
 ozena, 318
 pyocyaneus, 318
 pyogenes foetidus, 318
 tubercle, 318
 Bacterium coli, 267, 318
 Bandages, 739, 740
 Barker's solution, 745
 Bar-reading in strabismus, 687
 Basedow's disease, 730. See also
 Exophthalmic goiter.
 Basham's mixture, 714
 Berger's corneal loupe, 62
 Beri-beri, 593
 Berry's operation for staphyloma, 772
 test for scotomas, 106
 Betanaphthol, 287
 Biborate of sodium, 239, 246
 Bichlorid of mercury, 247, 248, 264,
 266, 270, 276, 285, 305,
 323, 324, 328, 340, 347,
 358, 360, 372, 414, 420,
 441, 449, 525, 553, 565,
 568, 713, 732, 798, 800,
 804, 809, 810, 812, 818,
 828
 Bichlorid-vaselin, 798
 Biconcave lens, 34
 Biconvex lens, 34
 Bifocal lenses, 197, 201
 Binocular field of vision, 102
 fixation, 647
 screen-test for, 695
 magnifying lens, 62
 metamorphopsia, 691
 single vision, 647
 loss of, in paralytic squint, 653
 triplopia, 680
 vision, 646
 single, 647
 tests for, 690, 691
 Bipolar cells, 632
 Bisulphid of carbon, 609
 amblyopia from, 621
 Bjerrum's test of vision, 100
 Black spot of macula in myopia, 169
 Blastomycosis of eyelid, 207
 Blennorrhea, acute, in adults, 260
 lacrimal, of infants, 710

 Blepharitis, 156, 211, 238, 292, 511,
 707
 acaria, 214
 ciliaris, 211, 212
 ulcerosa, 212
 etiology of, 213
 hypertrophic, 213
 in hyperopia, 156
 pediculosa, 215
 pustular form, 212
 simple, 211
 squamous, 211
 syphilitic, 215
 treatment of, 214
 trichophytica, 214
 ulcerative, 212
 ulcerosa, 212
 vaccine, 208
 vasomotor, 211
 Blepharo-adenitis ciliaris, 212
 Blepharochalasis, 229
 Blepharoconjunctivitis, 244
 Blepharophimosis, 203, 230
 congenital, 203
 Blepharoplasty, 763
 for ectropion, 760
 Blepharoptosis, 228. See also *Ptoxis*.
 Blepharospasm, 226, 232, 615, 626,
 696
 Blepharotomy, 753
 Blind spot, Mariotte's, 106
 Blindness, binocular feigned, 626
 color, 80. See also *Color-blindness*.
 feigned, 625, 626
 hysterical monocular, 624
 unilateral reflex, 75
 Blood-staining of cornea, 354
 Blood-vessels of eye, 124, 127
 Blue pyoktanin, 714
 vision, 628
 Blue-blindness, 616
 Blue-stone, 312
 Blunt hook, 775
 Bonnet's enucleation operation, 781
 Boric acid, 239, 246, 266, 270, 272,
 276, 285, 312, 323, 324,
 369, 511, 708, 713, 740,
 793, 798, 800, 803, 804,
 818
 Borobismuth ointment, 272, 313
 Boroglycerid, 274, 276, 286
 Borsch's bifocal lenses, 197
 Botulismus, 666
 Bowman's operation for after-cata-
 ract, 816
 stop needle, 792
 syringe, 794
 Brain abscess, 592
 tumor, 549, 592

- Bridge coloboma, 381
 Bright's disease. See *Nephritis*.
 Bromid of lithium, 532
 of potassium, 434, 512, 540, 628
 of sodium, 512, 532
 Bronchitis, 240, 338, 448, 475, 511
 Bronchocele, 502
 Brossage, 288
 Bruns' advancement method, 824
 Buccal fistula of lacrimal sac, 710
 Budge's ciliospinal center, 71
 Bulbar paralysis, 603
 Bulging cicatrix after cataract ex-
 traction, 811
 Buller's shield, 264, 270, 337
 Buphthalmos, 356
 Burchardt's international tests, 78
 Burnett's rule, 834
 Burns, cutaneous, retinal hemorrhage
 from, 568
 of conjunctiva, 306
 of cornea, 360
 of eyelids, 237
 Burow's method of blepharoplasty,
 762
 operation for entropion, 757

 CADMIUM iodid, 704
 Calcarine fissure, 633
 Calomel, 270, 272, 287, 312, 323, 340,
 392
 Campimeter, 98
 Canal of Cloquet, 529
 Canaliculi, anomalies of, 707
 leptothrix, 708
 obstruction of, 707
 polyp of, 708
 slitting of, 826
 Canaliculus knife, Weber's, 826
 Cannabis indica, 609
 amblyopia from, 621
 Canthoplasty, 290, 753
 Canthotomy, 261, 753
 Capillary fistula of lacrimal sac, 710
 Capsule forceps, 799
 of Tenon, advancement of, 826
 Capsulopupillary membrane, 380
 Capsulotomy, 779
 extraction of cataract without, 797
 Carbolic acid, 286, 325, 739, 809
 burns, 360
 in corneal ulcers, 325
 Carbon bisulphid, 609
 amblyopia from, 621
 Carbonate of iron, 330
 Carbonic acid, 666
 Carcinoma of brain, 592
 of caruncle, 307
 of choroid, 456

 Carcinoma of ciliary body, 418
 of eyelid, 221
 of iris, 402
 of lacrimal gland, 706
 of orbit, 726
 of sclera, 371
 Caries of orbit, 719
 Caruncle, abscess of, 307
 adenoma of, 307
 affections of, 307
 angiosarcoma of, 308
 carcinoma of, 307
 cylindroma of, 307
 dermoid of, 307
 diseases of, 307
 epithelioma of, 307
 fibroma of, 307
 lymphangioma of, 307
 lymphosarcoma of, 308
 papilloma of, 307
 retraction of, after tenotomy, 820
 sarcoma of, 307
 tumors of, 307
 Cataract, 63, 164, 495, 620
 accidents during extraction of, 806
 accommodative strain and, 503
 after-, 495, 508. See also *After-
 cataract*.
 age and, 501, 510
 amber, 495
 among glass-blowers, 502
 anterior capsular, 506
 chamber in, 496
 polar, 506, 507
 congenital, 506
 area of future operation and, 511
 artificial ripening of, 512
 astigmatism in, 496
 black, 495, 497, 504
 capsular, 495, 509
 capsulolenticular, 495, 509
 catoptric test for, 497
 causes, 501
 central, 499, 506
 lental, 506
 treatment, 514
 cholesterin crystals in, 504
 choroidal congestion in, 512
 chromatic asymmetry in, 63
 complete, 495, 507
 congenital, treatment, 514
 in young people, 504, 514
 treatment, 514
 complicated, 495, 507
 anterior polar, 507
 concussion, 503, 508
 condition of, in prognosis, 511
 of patient in prognosis, 510
 congenital, 495, 514

- Cataract, congenital, anterior capsular, 506
 polar, 506
 complete, treatment, 514
 partial, 504
 treatment, 514
 posterior polar, 506
 pyramidal, 506
 treatment, 514
 cortical, 495
 senile, 499
 couching for, 791
 course, 498
 depression for, 791
 development, 498
 diabetes and, 501
 diabetic, 504
 diagnosis, 497
 diplopia in, monocular, 496
 direct, 502
 discission for, 792
 disease and, 501, 503
 drugs for, 511
 electricity in, 511
 equatorial, 499, 500
 ergotism and, 502
 extraction of. *See Extraction of cataract.*
 eye diseases and, 503, 509
 fevers and, 502
 fluid, 495
 from iridodialysis, 403
 fusiform, 506
 treatment, 514
 glaucoma and, 483
 gray, 503. *See also Cataract, senile.*
 hard, 495, 501, 504
 extraction of, 795
 treatment, 514
 heredity and, 502, 504
 hyaloid, 504
 hyperemia of conjunctiva in, 496
 immature, 499, 503
 treatment, 511, 513
 in young people, 504
 treatment, 514
 incipient, 237, 509
 incomplete, 507
 indirect, 502
 iridectomy in, 512
 iris in, 500
 mobility of, in prognosis, 510
 iritis in, 397, 810
 juvenile, 495, 504
 knife, 799
 lamellar, 504, 505. *See also Cataract, zonular.*
 lens after extraction of, 515
 lenticular, 495
- Cataract, lenticular, treatment, 514
 light-field in, 510
 lightning-stroke, 503
 linear extraction for, 793, 794
 massage for, 511
 mature, treatment, 511, 514
 membranous, 509
 method of determining when ripe, 498
 mixed, 499
 monocular, treatment, 514
 Morgagnian, 500
 mydriatic action in prognosis, 510
 naphthalin, 502
 needle operation for, 792
 nephritic, 502
 nuclear, 495
 oblique illumination in, 498
 occupation and, 502
 opacities in, 499
 operations for, 791
 ophthalmoscopy in detecting, 497
 overripeness of, 500
 pain in, 496
 partial, 495
 congenital, 504
 treatment, 514
 pathology, 498
 photophobia in, 496
 polar, 506
 polyopia in, 496
 posterior capsular, 530
 polar, 436, 506, 507
 congenital, 506
 primary, 495
 prognosis, 509
 progression, 495
 senile, 499
 punctate, 506
 treatment, 514
 pupil in, 496
 pyramidal, 252, 506
 congenital, 506
 treatment, 514
 raphanic, 502
 reclination of, 791
 refraction in, 512
 prognosis, 510
 ripe, 498
 ripening of, artificial, 512
 secondary, 495, 507, 815. *See also After-cataract.*
 senile, 495, 499, 503
 spontaneous disappearance of, 509
 sex and, 501
 simple, 499, 503. *See also Cataract, senile.*
 soft, 495, 501, 503, 504
 extraction of, 794

- Cataract, soft, treatment, 514
 solution operation for, 792
 spontaneous disappearance of, 509
 stationary, 495
 suction method for, 793, **794**
 symptomatic, 495
 symptoms, 495
 toxic agents and, 502
 traumatic, 402, 495, 502, **508**
 treatment, 511
 type of, in prognosis, 511
 unripe, extraction of, 513
 urine in, 501
 varieties of, 495
 vision after extraction of, 515
 visual acuity in, 496
 white, 495
 with glaucoma, 492
 zonular, 504, 507
 treatment, 514
- Catarrh, 732
- Caterpillar hairs, conjunctivitis from, 294
- Catoptric test, 497
- Cat's eye, amaurotic, 580
- Cautery. See *Actual cautery*.
- Cavernous sinus, disease of, 666
 thrombosis of, 593, 723
- Cellulitis, orbital, 721
 after tenotomy, 819
 treatment, 723
- Center of rotation, 47
- Contrad, 20, 52
 meter angle and, relations of, 21, 52
 prism-diopters and, relative values, 21
- Centrifugal pathway, 69, 70
- Cephalocele, 727
- Cerebellum tumors, 592, 702, 703
- Cerebral cortex reflex of pupil, 67, 71
- Cerebritis, 593
- Cervical sympathetic, 69
 irritation of, dilatation of pupil from, 72
- Chalazion, 219
 cause, 220
 curet, 746
 pathologic anatomy, 220
 removal of, 746
 symptoms, 220
 treatment, 221, 746
- Chancre of eyelid, 216
- Chandler's method of cataract extraction, 814
- Chemosis, filtration, after cataract extraction, 813
 of conjunctiva, 298, 718
- Cherry-red spot of macula, 571
- Chiasm, 70, 632
- Chloracetic acid, 313
- Chloral, 484, 609, 816
 amblyopia from, 621
- Chlorate of potash, 267
 amblyopia from, 621
- Chlorid of iron, 330
 of mercury, 605, 738, 740
 of sodium, 267, 328, 744, 800, 803
 of zinc, 247
- Chlorin water, intra-ocular injections of, 521
- Chloroform, 312, 609
 as anesthetic, 741
- Chlorosis, 275, 441
- Choked disc, 587, 590, 595. See also *Optic neuritis*.
- Cholera, 533
- Cholesteatoma of iris, 400
- Cholesterin crystals in cataract, 504
 in vitreous, 527
- Chondroma of lacrimal gland, 706
- Chorea, 63, 697
- Chorioretinitis, 421, 630
- Choroid, 130
 absence of pigment in, 432
 adenoma of, 456
 angioma of, cavernous, 456
 angiosarcoma of, 452
 anomalies of, congenital, 431
 atrophy of, 463
 gyrate, 557
 senile areolar, 443
 blood-vessels of, 130
 calcification of, 459
 carcinoma of, 456
 colloid changes in, 444
 coloboma of, 431
 congenital anomalies of, 431
 congestion of, 433
 detachment of, 455, **459**
 diseases of, 431
 enchondroma of, 456
 endothelioma of, 452
 foreign bodies in, 334, 458
 gyrate atrophy of, 557
 hemorrhage into, 459
 hyperemia of, 433
 inflammation of, 434. See also *Choroiditis*.
 injuries of, 458
 involvement of, in uveitis, 411
 leukosarcoma of, 450
 macular coloboma of, 431
 melanoma of, 453
 melanosisarcoma of, 450
 miliary tubercles of, 457
 ossification of, 459
 perithelioma of, 452
 ring, 124

- Choroid, rupture of, 458, 459
 sarcoma of, 450, 452, 491, 564, 581
 alveolar, 452
 anomalous, 453
 diagnosis, 454
 diffuse, 452
 enucleation for, 455, 456
 episcleral tumor stage, 454
 first stage, 453
 flat, 452
 fungus stage, 454
 generalization stage, 454
 glaucomatous stage, 453
 glioma of retina and, 454
 inflammatory stage, 453
 liver sarcoma from, 454
 metastatic stage, 454
 pathology, 450
 prognosis, 455
 ring, 452
 symptoms, 453
 telangiectatic, 456
 transillumination in, 455
 treatment, 456
 sclerosis of vessels of, 442
 senile areolar atrophy of, 443
 tubercle of, 456, 457
 treatment, 457
 tumors of, 450
 diagnosis, 454
 pathology, 450
 prognosis, 455
 symptoms, 453
 treatment, 456
 tubercular, 457
 verrucosities of, 444
 vessels, sclerosis of, 442
 woolly, 433
 wounds of, 458
 Choroidal disturbance, 433
 dust, 457
 fissure, 431
 incomplete closure of, 381
 ring, 124
 Choroiditic atrophy, 436, 440
 Choroiditis, 298, **434**, 435, 441, 503,
 510, 516, 523
 acute, 435, 436, 437
 in uveitis, 411
 plastic, in uveitis, 411
 ametropic, 444
 anterior, 368
 areolata, 443
 atrophic, 434
 causes, 434
 central, 441
 causes, 444
 treatment, 444
 character of pigment in, 435
 Choroiditis, chronic, 435, 436, 438
 atrophic, 444
 circumscribed plastic, 440
 complications, 435
 course, 435
 deep, 436, **437**
 diagnosis, 435
 diffuse exudative, 437
 disseminated, 343, **439**, 440, 441,
 507, 630
 epithelial, 436
 exudative non-suppurative, 436
 from injury, 441
 guttate, 443
 hemorrhagic, 444
 hereditary, 441
 idiopathic, 434
 intra-uterine, 363, 431
 macular, 444
 metastatic, 546
 myopic, 445
 non-suppurative exudative, 436
 old, 435
 pain in, 434
 pathologic anatomy, 436
 pigment heaping in, 434
 plastic, 436
 primary, 434
 prognosis, 436
 purulent, 436, **446**. See also *Choroiditis, suppurative*.
 recent, 434
 retinal pigmentation with, 440
 retinitis and, 435
 scotomas in, 435
 secondary, 434
 senile guttate, 443
 treatment, 444
 serous, 436, 477
 structures involved, 435
 superficial, **436**, 446
 treatment, 437
 suppurative, 436, **446**
 causes, 447
 enucleation in, 449
 panophthalmitis from, 447
 pathology, 448
 phthisis bulbi from, 447
 prognosis, 449
 symptoms, 447
 treatment, 449
 sympathetic, 421
 symptoms, 434
 syphilitic, 434
 traumatic, 434
 treatment, 436, 441
 tubercular, 434, 441
 unclassified forms, 444
 Choroidoretinitis, 435, 436, 438, 542

- Choroidoretinitis, atrophic, 539
 central, from ametropia, 615
 sympathetic, 371
 symptoms, 543
 syphilitic, 440, 545, 561
 Chromatic asymmetry, 63
 Chromatometer, 84
 Chromidrosis, 235
 Cicatricial trachoma, 280
 Cicatrix, bulging, after cataract ex-
 traction, 811
 Cilia. See *Eyelashes*.
 Ciliary attachment, rupture of, 403
 body, adenoma of, 417
 atrophy of, 418
 blood-vessels of, 58
 calcification of, 418
 carcinoma of, 418
 cysts of, 418
 degeneration of, senile, 418
 diseases of, 406
 epithelial hyperplasia of, 417
 foreign bodies in, 373
 glands of, 413
 glioma of, 418
 gumma of, 416
 in myopia, 169
 inflammation of, 343, 406. See
 also *Cyclitis*.
 injuries of, 415
 leprosy nodules of, 418
 leukosarcoma of, 417
 myoma of, 418
 myosarcoma of, 418
 neuro-epithelioma of, 418
 ossification of, 418
 sarcoma of, 417, 455
 syphilis of, 415
 tubercle of, 418
 tumors of, 417
 wounds of, 415
 congestion, 58
 ganglion, 69
 muscle, 42
 irritability of, eserine for, 160
 paralysis of, 673
 nerves, 69
 pain, 384
 processes, 42
 veins, anterior, 476
 vessels, anterior, 58
 Cilioretinal vessels, 127
 in embolism, 572, 573, 574
 Ciliospinal center, Budge's, 71
 Cilium forceps, 746
 Cinnamate of sodium, 366
 Cinnamic acid, 771
 Circumcising cornea, 781
 Circumcorneal zone, 58
 Circumlental space, 478
 Cleft eyelid, 202
 Climacteric, 340, 547
 Clinoscope, 837
 Clock-dial chart in astigmatism, 184,
 186
 Cloquet's canal, 529
 Cobalt test, 92
 Cocain, 60, 151, 272, 312, 323, 338,
 369, 485, 497, 566, 670,
 741, 744, 798, 799, 805
 in corneal ulceration, 323
 solution, sterilization of, 741, 742
 Cod-liver oil, 272, 313, 330, 627, 714,
 720
 Coffee amblyopia, 621
 Colloid degeneration of conjunctiva,
 296
 Collyria, flask for sterilizing, 742
 Coloboma, bridge, 381
 extrapapillary, 432
 macular, 431
 of choroid, 431
 of iris, 380
 of lens, 494
 of sheath of optic nerve, 584
 palpebrae, 292
 width of, 778
 Color blindness, 80, 615
 chromatometric test for, 84
 congenital, 615
 partial, 616
 total, 616, 617
 Holmgren's test for, 80
 incomplete, 81
 lantern test for, 82
 pseudo-isochromatic plates for test-
 ing, 83
 special tests for, 84
 spectroscopic test for, 84
 Stilling's pseudo-isochromatic plates
 for testing, 83
 Thomson's test, 81
 Colored glass test for malingering, 626
 Color-field, 102
 in glaucoma, 468
 inversion of, 624
 Color-sense, 79
 direct, 84
 feeble, 81
 reduced, 616, 617
 Combined excision for trachoma, 770
 Commotio retinae, 576
 Concave lens, 25. See also *Lens*
 concave.
 mirror, 109, 110
 Concavoconvex lens, 34
 Cones of retina, 632
 Congenital ptosis, 204

- Conical cornea, 163, 355, 404
 operations for, 355, 356
 optical treatment, 355
- Conium, 227, 666
- Conjugate deviation of head and eyes, 672
 foci of concave lens, 28
 of convex lens, 26
 lateral paralysis, 672
- Conjunctiva, abscess of, 297
 acute blennorrhoea of, 249, 260
 adenocarcinoma of, 301
 adenoma of, 300
 amyloid disease of, 295
 angioma of, 299
 angioneurotic edema of, 298
 angiosarcoma of, 303
 argyria of, 308
 arteries of, 58
 atrophy of, 294
 blood-vessels of, 58
 burns of, 306
 cavernous angioma of, 299
 chancre of, 298
 chemosis of, 298, 718
 colloid disease of, 296
 congenital anomalies of, 238
 congestion of, 58
 cysts of, 299
 dermo-epithelioma of, 300
 dermoids of, 300
 diphtheria of, streptococcus, 268
 diseases of, 238
 ecchymosis of, 297
 eczema of, 270
 edema of, 298
 emphysema of, 298
 endothelioma of, 302
 epithelioma of, 301
 erythema of, 628
 essential shrinking of, 306
 fibroma of, 300
 folliculosis of, 274
 foreign bodies in, 306
 granuloma of, 300
 hemangioma of, 300
 hemorrhage beneath, 297
 hyaline degeneration of, 296
 hyperemia of, 238
 in cataract, 496
 symptoms, 239
 treatment, 239
 inflammation of, 240. See also
Conjunctivitis.
 injuries of, 306
 lepra of, 303
 lime-burns of, 306
 lipoma of, 300
 lithiasis of, 292
- Conjunctiva, lupus of, 304
 lymphangiectasis of, 298
 lymphangioma of, 299
 lymphatic follicles of, 278
 lymphoma of, 290
 melano-carcinoma of, 302
 melanoma of, 302
 nævus pigmentosus of, 299
 operations on, 765
 osteoma of, 300
 papilloma of, 300
 pemphigus of, 305
 pigment spots of, 299
 pseudo-tuberculosis of, 294
 rabbit's, transplantation of, 767
 sarcoma of, 302
 siderosis of, 308
 streptococcus diphtheria of, 268
 syphilis of, 298
 tuberculosis of, 304
 tumors of, 299
 ulcers of, 297
 vessels of, 58, 59
 in glaucoma, 463
 wounds of, 306
 xerosis of, 294, 335
- Conjunctival sac after cataract ex-
 traction, 803
 temperature of, 59
- Conjunctivitis, 156, **240**, 297, 349
 acute contagious, 241
 diagnosis, 243
 etiology of, 242
 prognosis, 243
 symptoms, 242
 treatment of, 247
 mucopurulent, 241
 angular, 244
 antepartum, 249
 associated, 240
 atropin, 293
 calomel, 272
 catarrhal, 240
 epidemic, 247
 chronic, 291
 complicating ulcer of cornea, 329
 croupous, 266
 causes, 266
 diagnosis of, 267
 symptoms of, 267
 treatment, 267
 diphtheritic, 229, 268, 295
 causes, 268
 diagnosis, 269
 prognosis, 269
 symptoms, 269
 treatment, 270
 diplobacillus, 244
 treatment of, 247

- Conjunctivitis, duboisin, 293
 Egyptian, 276, 292
 eserin, 293
 exanthematous, 240, 248
 follicular, 274, 276, 280
 causes of, 275
 simplex, 274
 symptoms of, 275
 treatment, 276
 from anilin dyes, 293
 from caterpillar hairs, 294
 from chrysophanic acid, 293
 from electric light, 628
 from plant hairs, 294
 from sting of insects, 293
 from X-rays, 628
 gonorrheal, 260
 diagnosis, 261
 prognosis, 261
 prophylaxis, 264
 symptoms of, 260
 treatment, 261
 granular, 276, 295, 511, 707
 bacteriology of, 278
 causes of, 277
 cicatrical, 280
 diagnosis of, 284
 expression for, 768, 769
 follicular, 279
 gelatinous, 282
 granulations of, 278
 grattage in, 769
 medication in, 290
 mixed, 280
 non-inflammatory follicular, 280
 operations for, 288, 767, 768
 papillary, 279
 pathology of, 278
 prognosis of, 284
 sclerosing, 280
 sequelæ, 283
 symptoms of, 281
 treatment of, 285
 varieties of, 278
 hemorrhagic catarrhal, 242
 homatropin, 243
 hyoscyamin, 293
 in hyperopia, 156
 indications of, 58
 infectious, 290
 influenza-bacillus, 244
 treatment, 247
 Koch-Weeks' bacillus, 242
 lacrimal, 292, 708
 larval, 293
 mechanical, 240
 membranous, 266, 268
 metastatic gonorrheal, 265
 military, 276, 292
- Conjunctivitis, Morax-Axenfeld bacillus, 244
 neonatorum, 247, 249, 322, 507
 acute blennorrhagic, 253
 causes of, 249
 diagnosis of, 253
 prognosis of, 254
 prophylaxis, 254
 symptoms of, 250
 treatment, 255
 nodosa, 294
 non-specific purulent, 266
 papilloma of, 300
 Parinaud's, 290
 periodic hyperplastic, 272
 petrificans, 296
 phlyctenular, 270, 386
 plastic, 266
 pneumococcus, 243
 treatment of, 247
 pseudomembranous, 266
 purulent, 249
 in young girls, 250
 recurring, 267
 septic, 290
 simple, 240, 386
 duration, 241
 prognosis, 241
 symptoms, 240
 treatment of, 245
 spring, 272
 subacute, 244
 symptomatic, 241
 syphilitic, 299
 tea-leaf, 246
 toxic, 293
 tuberculosis, 304
 vernal, 272, 273
 xerosis, 249, 335
- Connective-tissue ring, 124
 Consensual light-reflex of pupil, 70
 Constipation, 524
 Constrictor muscle, 71
 Contraction, fatigue, 535
 Conus, 126, 442, 445, 585
 in myopia, 167
 underlying, 126
 Convergence, 50, 51, 647
 accommodation and, disturbances of, strabismus and, 675
 relations of, 51, 54
 amplitude of, 53, 54
 angle, 51
 anomalies of pupils, 75
 cramp, 691
 excess in esophoria, 693
 far point of, 53
 insufficiency of, 650, 693
 from convex glasses, 694

- Convergence, meter angle of, 51, 52
 near point of, 53, 89, 96
 test for, 89
 paralysis, 693
 power of, 96
 reaction, neurotonic, 75
 paradoxical, 76
 pupil, 66, 70
 spasm of, 668, 691
 Convergent rays, 24
 strabismus, 49. See also *Strabismus, convergence*.
 Converging meridians, 645
 Convex lens, 25. See also *Lens, convex*.
 mirror, 109, 111
 Convexoconcave lens, 34
 Cooper-Swanzy sign, 730
 Copper in eye, 373
 sulphate, 264, 276, 286, 291
 Corectopia, 379
 Corelysis, 399
 Cornea, abrasions of, 60
 abscess of, 309, 319
 ring, 361
 treatment of, 326
 variolar, 320
 absorption ulcer of, 316
 anesthesia of, in glaucoma, 466
 annular ulcer of, 320
 as mirror, 111
 atheromatous ulcer of, 333
 atrophy of, 322
 of margin of, 354
 blood-staining of, 354
 blood-vessels of, 58
 burns of, 360
 circular ulcer of, 320
 circumcising, 781
 congenital anomalies of, 363
 melanosis of, 364
 opacities of, 363
 staphyloma of, 364
 conical, 355
 operations for, 355
 creeping ulcer of, 317
 cysts of, 361
 deep scrofulous infiltrates of, 311
 ulcer of, 315
 dendriform ulcer of, 321
 dermoid of, 362
 diameter of, in glaucoma, 475
 diseases of, 309
 dots on, in uveitis, 410, 412, 413
 eczema of, 309
 edema of, 462
 endothelioma of, 361
 epithelioma of, 361
 erosions of, 358
 Cornea, erosions of, relapsing, 358
 examination of, by transmitted light, 121
 excavated ulcer of, 316
 exhaustion ulcer of, 322
 faceted ulcer of, 316
 family punctate degeneration of, 351
 fibroma of, 361
 fistula of, 333
 foreign bodies in, 61, 357, 402
 gouged-ulcer of, 316
 haziness of, 384
 herpes of, 337
 after cataract extraction, 812
 image of, 111
 in exophthalmos, 731
 incision of, in astigmatism, 188
 indolent ulcer of, 316
 infantile ulceration of, with xerosis of conjunctiva, 335
 infected ulcer of, 316
 marginal, 319
 infiltration of, 309
 inflammation of, 309. See also *Keratitis*.
 injuries of, 357
 inspection of, 59
 irregularities of, 59
 leprosy of, 304
 leukoma of, 331
 loss of transparency of, in glaucoma, 462
 lupus of, 352
 macula of, 330
 marginal ring ulcer of, 320
 massage of, 334
 melanosis of, congenital, 364
 meridians of, 176, 177, 643
 migratory pustule of, 311
 Mooren's ulcer of, 320
 myxoma of, 361
 nebula of, 330
 necrosis of, 335
 normal diameter of, 475
 opacities of, after cataract extraction, 812
 congenital, 363
 grill-like, 351
 myopia from, 163
 primary, 353
 operations on, 771
 papilloma of, 361
 paracentesis of, 263, 323, 325, 398, 771, 793
 perforation of, 321
 treatment of, 326
 peripheral annular infiltration of, 361

- Cornea, phlyctenular ulcer of, 311
 powder grains in, 357
 principal meridians of, 177
 purulent ulcer of, 315
 refractive power of, 152
 relapsing erosion of, 358
 herpes of, 349
 reparative ulcer of, 316
 rodent ulcer of, 320
 rupture of, 371
 sarcoma of, 361
 scalds of, 360
 sclerosis of margin of, 363
 sensibility of, 60, 460
 serpiginous ulcer of, 317, 320
 acute, 317
 chronic, 320
 shallow central ulcer of, 316
 simple ulcer of, 314
 sloughing ulcer of, 316
 small central ulcer of, 315
 smallness of, glaucoma and, 475
 staphyloma of, 314, 331, 333
 congenital, 364
 tattooing of, 773
 temperature of, 59
 transverse calcareous film of, 353
 tubercular ulcer of, 322
 tuberculosis of, 322
 tumors of, 361
 ulcers of, 60, 252, 263, 265, 307, 309, **314**, 503, 507, 509, 721, 744
 absorption, 316
 annular, 320
 associated conditions, treatment, 329
 circular, 320
 creeping, 317
 deep, 315
 dentriform, 321
 excavation, 316
 exhaustion, 322
 faceted, 316
 gouged, 316
 indolent, 316
 infected, 316, 319
 marginal ring, 320
 Mooren's, 320
 phlyctenular, 311
 prognosis, 322
 purulent, 315
 reparative, 316
 results of, 330
 rodent, 320
 serpiginous, 317, 320
 shallow central, 316
 simple, 314
 sloughing, 316
- Cornea, ulcers of, small central, 315
 treatment, 323
 results of, 334
 tubercular, 322
 ulcus rodens of, 320
 variolar abscess of, 320
 vertical meridian of, 643
 width of, 60
 wounds of, 359
- Corneal incisions in extraction of cataract, 796
 loupe, 62
 microscope, 62
- Corneitis. See *Keratitis*.
- Corpora geniculata, 70, 633
 quadrigenina, 70, 633
 tumor of, 592
- Corresponding points of retina, 647
- Corrosive sublimate, 256, 738, 740
- Cortical center, 633
- Couching cataract, 791
- Cover test for ocular muscles, 87
- Cramp, convergence, 691
- Credé's method, 254
- Creolin, 293, 714
- Crescents, atrophic, 445
 semiatrophic, 445
- Critchett's operation for sympathetic ophthalmitis, 429
 tenotomy, 817
- Crossed fasciculus, 632
- Croton-chloral, 210
- Cryptophthalmos, 202
- Crystalline lens. See *Lens, crystalline*.
- Cuneus, 633
- Cupping of nerve-head in glaucoma, 463
- Cuprocitrol, 286
- Curet, chalazion, 746
- Cutaneous horns of lid, 218
 stimulation, dilatation of pupil from, 72
- Cyanid of mercury, 246, 248, 259, 285, 287, 323, 324, 328, 346, 393, 396, 414, 441, 566, 810
- Cyclitic membrane, 529
- Cyclitis, 59, 63, **406**, 508. See also *Iridocyclitis*.
 acute, 407
 after cataract extraction, 810
 atrophy of eyeball from, 408
 causes, 408
 chronic, 407
 plastic, 408
 from injuries, 408
 from operations, 408
 infective, 420. See also *Ophthalmitis, sympathetic*.

- Cyclitis, pain in, 406
 pathology, 407
 phthisis bulbi from, 408
 plastic, 407
 chronic, 408
 prognosis, 408
 purulent, 407
 serous, 407, 408.
 suppurative, 407
 sympathetic ophthalmitis from, 408
 symptoms, 59, 63, 406
 traumatic, 408
 treatment, 408
 varieties, 407
 with keratitis punctata, 412
 with vitreous disease, 412
 Cyclophoria, 86, 92, 93, 692
 Savage treatment, 698
 Cyclopia, 717
 Cycloplegia, 673
 complete, 673
 partial, 673
 unilateral, 673
 Cycloplegics, 148. See also *Mydriatics*.
 Cylindric lens, 34
 combination with spheric, 37
 concave, 35
 convex, 35
 Cylindroma of caruncle, 307
 of lacrimal gland, 706
 Cyst, Meibomian, 219
 removal of, 746
 of anterior chamber, implantation, 405
 of ciliary body, 418
 of conjunctiva, 299
 of cornea, 361
 of eyebrow, 236
 of eyelid, 217
 of iris, 382, 399
 of orbit, 717, 726, 727
 of sclera, 371
 orbitopalpebral, 717
 Cysticerci in anterior chamber, 405
 in iris, 400
 in vitreous, 528
 intra-ocular, 419
 of retina, 564, 582
 Cystoid cicatrix, 487, 520
 after cataract extraction, 811
 iridectomy for, 487
 Cystotome, 799
 DACRYO-ADENITIS, 324, 704
 acute, 704
 chronic, 704
 non-suppurative, 704
 suppurative, 704
 Dacryo-adenitis, tubercular, 704
 Dacryocystitis, 708
 acute, 708
 blennorrhic, 708
 catarrhalis, 708
 chronic, 708
 treatment, 715
 metastatic, 704
 of infants, 710
 phlegmonosa, 709
 Dacryoliths, 706
 Dacryops, 706
 Dalrymple's sign in goiter, 730
 Danger zone, 415, 418
 Day-blindness, 627
 de Grandmont's operation for ptosis, 752
 Dementia, 511
 Demodex folliculorum, 214
 Dennett's method of numbering prisms, 20
 Dentriform ulcer of cornea, 321
 Depression, 642
 for cataract, 791
 Dermo-epithelioma of conjunctiva, 300
 Dermoid of caruncle, 307
 of conjunctiva, 299
 of cornea, 362
 of eyelid, 235
 of orbit, 727
 Descemetitis, 348, 408
 Descemet's membrane in uveitis, 413
 Descending neuritis, 590
 modification of amblyoscope, 686
 test for binocular vision, 691
 Deviating eye, 649
 Deviation, angle of, 19, 20
 latent, 691
 Deviometers, 682
 de Wecker's advancement of Tenon's capsule, 826
 campimeter, 98
 iridotomy, 778
 operation for staphyloma, 773
 photometric types, 79
 pince-ciseaux, 779
 Diabetes, 164, 396, 501, 568, 619, 666, 671, 673
 Diachylon ointment, 315
 Dieffenbach's method of blepharoplasty, 761
 Digitalis, 533, 611, 622
 Dilatation-reflex of pupil, 68
 Dilatorator paralysis, 74
 pupillæ, 68
 contraction of, 71
 tract, 69

- Dionin, 263, 287, 312, 323, 324, 327, 340, 349, 366, 369, 414, 484, 566, **743**
- Diopter, 32
- Dioptric apparatus, 152
- Diphtheria, 593, 666, 673, 723
antitoxin, 207, 270
of conjunctiva, 268
- Diplobacillus, 267, 318
conjunctivitis, 244
of Morax and Axenfeld, 245
- Diplococcus, 267, 278
intracellularis meningitidis, 521
- Diplopia, 107, 189, 644, 650, 653, **654**, 678, 679
after operation, 679
anomalous, 679
binocular, 679
complete crossed, 661
crossed, 655
complete, 661
homonymous, 658, 660
horizontal, 656
vertical, 657, 659
heteronymous, 655
homonymous, 650, 655, 658, 660, 668
horizontal, 655
crossed, 656
homonymous, 655
in concomitant strabismus, 678
in convergent strabismus, 679
in ocular paralysis, 662
table of, 664
in paralytic strabismus, 653
monocular, 703
in cataract, 496
paradoxical, 679
Schweigger's test for, 679
simple, 650, 655
table of, in ocular paralysis, 664
test for malingering, 625
varieties of, 654
vertical, 655
crossed, 657, 659
homonymous, 658, 660
- Direct method of ophthalmoscopy, 113, 119. See also *Ophthalmoscopy*.
- Disc. See *Optic nerve, head of*.
- Dissection, 419
for after-cataract, 816
for cataract, 792
glaucoma after, 816
- Disseminated sclerosis, 76, 593, 666, 671, 702
- Distichiasis, 203, **230**, 283
- Divergence insufficiency, 693
paralysis, 668
- Divergence-excess, 693
- Divergent rays, 24
strabismus, 49
- Diverging meridians, 645
- Dobell's solution, 313, 715
- Double vision, 50
- Double-transplantation operations, 754
- Dressings, 740
- Drusen in optic nerve, 613
- Duane's diagnostic table of ocular paralysis, 664
- Duboisin, 150, 293
- Ductus ad nasum. See *Nasal duct*.
- Dyschromatopsia, 616, 617
- Dysentery, 448
- Dyspepsia, 355, 697
- EAR disease, 666
- Ecchymosis of conjunctiva, 297
of eyelids, 236
- Ectasia sclerae, 368
- Ectopia lentis, 516
- Ectropion, 203, **232**, 707
acute, 232
chronic, 232
congenital, 204
of uvea, 382
of uvea, 382
operations for, 759
- Eczema, 266, 268, 271, 310
of conjunctiva, 270
of cornea, 309
of eyelid, 208
of lid-border, 212
seborrhoic, 214
- Edema, angioneurotic, of eyelids, 205
engorgement, papillitis and, 597
of conjunctiva, 298
of eyelids, 205, 236
in orbital disease, 718
of retina, 540, 576
fog-like, 571
solid, of eyelids, 205
- Educative treatment of concomitant strabismus, 683
- Efferent path, 69, 70
- Egyptian ophthalmia, 276, 292. See also *Conjunctivitis, granular*.
- Electric light, retinal changes from, 578
ophthalmia, 628
- Electricity in cataract, 511
in paralytic strabismus, 670
- Electrolysis, 274
for trichiasis, 753
in angioma, 218
in lacrimal disease, 714

- Electromagnet, 375
 Elephantiasis Arabum of eyelid, 225
 telangiectodes of eyelid, 225
 Elevation, 641
 Embolism of central artery of retina,
 570. See also *Retina*,
 embolism of central ar-
 tery of.
 Emmetropia, 24, **152**
 angle gamma in, 49
 definition, 152
 nodal point in, 40
 retinal image in, 40
 skiascopy in, 145
 Emotion, dilatation of pupil from, 72
 Emphysema of conjunctiva, 298
 of eyelids, 236
 Empyema of antrum, 734
 of frontal sinus, 732
 of sphenoid sinus, 734
 Encanthis, 307
 Encephalocele, 728
 Enchondroma of choroid, 456
 of orbit, 726
 of sclera, 371
 of tarsus, 219
 Endarteritis, 544
 syphilitic, 543, 544
 Endocarditis, 543, 568
 Endophthalmitis septica, 449
 Endothelioma, interfascicular, of cho-
 roid, 452
 of angle of anterior chamber, 405
 of choroid, 452
 of conjunctiva, 302
 of cornea, 361
 of lacrimal gland, 706
 of optic nerve, 611
 of orbit, 726
 Enophthalmos, 108, **736**
 Entozoa in vitreous, 528
 Entropion, 203, 231
 congenital, 204
 forceps, 756
 operations for, 756
 organic, operations for, 757
 spasmodic, operations for, 756
 spastic, operations for, 756
 Enucleation for choroidal tumor, 455,
 456
 for tumors of optic nerve, 612
 in glaucoma, 491, 492
 in panophthalmitis, 449
 in suppurative choroiditis, 449
 iridochoroiditis, 449
 in sympathetic ophthalmitis, 427,
 428
 in wounds of ciliary body, 415
 of eyeball, 335, 371, 428, 456, **781**
 Enucleation of eyeball, accidents, 783
 after-treatment, 783
 implantation of artificial globe in
 Tenon's capsule after,
 787
 perforation of sclera in, 783
 remote implantation after 788
 preventive, 428
 scissors, 781
 Eosin, 60
 Ephedrin-homatropin, 151
 Ephidrosis, 235
 Epibulbar sarcoma, 302
 Epicanthus, 203
 Epidemic conjunctival catarrh, 242
 Epilation of eyelashes, 746
 Epilepsy, chromatic asymmetry in, 63
 Epiphora, 707, 712
 Episclera, vessels of, in glaucoma, 463
 Episcleral tissue, blood-vessels of, 58
 tumors, 454
 Episcleritis, 365
 fugaceous periodic, 366
 of caruncle, 307
 of conjunctiva, 301
 of cornea, 361
 of eyelid, 222
 of orbit, 728
 peribulbar, 301
 treatment, 366
 Epistaxis, 620
 Epithelioma of conjunctiva, 301
 of cornea, 361
 of eyelids, 221
 of lacrimal gland, 706
 of orbit, 728
 Equator of eye, 176
 Equilibrium test for ocular muscles,
 88
 Erect image, 113, 119. See also
 Ophthalmoscopy, direct
 method.
 Ergot, 434, 492, 532, 540, 548
 Ergotism, cataract and, 502
 Erysipelas, 206, 240, 593, 722, 723,
 732
 of eyelids, 206
 Erythema of eyelids, 205
 Erythroptosis, 628
 Eserin, 258, 263, 323, 324, 356, 366,
 402, 414, 478, 485, 488,
 489, 505, 703, 745, 799,
 816
 conjunctivitis, 293
 for irritability of ciliary muscle, 160
 in conical cornea, 355
 in corneal ulcers, 324
 in glaucoma, 484, 485
 in scleritis, 366, 369

- Eserin salicylate, 484
 sulphate, 568
 Esophoria, 86, 692, **693**, 695
 prisms in, 700
 tests for, 87
 treatment, 698, 701
 with convergence-excess, 693
 with divergence-insufficiency, 693
 with myopia, 175
 Esotropia, 86, 650. See also *Strabismus, convergent*.
 Ether, 17, 741
 Ethmoid, disease of, 733
 mucocele of, 733
 osteoma of, 728
 retention-cyst of, 733
 Ethmoiditis, 733
 Ethylate of sodium, 301
 Eucain, **742**, 744
 Euphthalmin, 151, 497
 Europhen, 329
 Everbusch's operation for ptosis, 752
 Eversion of eyelid, 203
 Evisceration, 428
 during panophthalmitis, 440
 for sympathetic ophthalmitis, 428
 of eyeball, 785
 with insertion of artificial vitreous, 786
 Exanthematous conjunctivitis, 248
 eruptions on eyelid, 208
 keratitis, 320
 Excision, combined, for trachoma, 770
 for pterygium, 765
 Exciting eye, 418, 423
 Exenteration of orbit, 790
 Exophoria, 86, 161, 165, 167, 692, **693**, 694, 695
 prisms in, 700
 tests for, 87
 treatment, 698, 701
 with convergence-insufficiency, 693
 with divergence-excess, 693
 Exophthalmic goiter, 713, 730
 corneal changes in, 731
 nature of, 731
 ophthalmoscopic changes in, 731
 treatment, 731
 Exophthalmos, 107, 108, 717
 pulsating, 724, 729
 Exostosis of orbit, 727
 Exotropia, 86, 650. See also *Strabismus, divergent*.
 Expression of trachoma, 768
 External eye muscles, balance of, 85
 rectus, 641
 paralysis of, 655
 diagnosis, 662
 frequency, 669
 External rectus, tenotomy of, 819
 in myopia, 172
 Extirpation of lacrimal gland, 829
 sac, 715, **828**
 of palpebral portion of lacrimal gland, 830
 of tarsus for trachoma, 770
 Extorsion, 642
 Extraction, linear, 793
 of cataract, 509, 510, 511, 513, 794, 795, 814
 accidents of, 806
 after sympathetic inflammation, 429
 after-treatment, 805
 bulging cicatrix after, 811
 chemosis after, filtration, 813
 choice of operation, 814
 closure of wound after, slow, 813
 combined, 796
 conjunctival sac after, 803
 corneal incisions in, 796
 opacities after, 812
 cortical matter after, 802
 cyclitis after, 408, 810
 cystoid cicatrix after, 811
 delirium after, 814
 delivery stage, 802
 dressings in, 799, 805
 fifth stage, 802
 filtration chemosis after, 813
 first stage, 800
 fourth stage, 802
 gelatinous exudate after, 811
 glaucoma after, 811
 healing after, 808
 hemorrhage after, 808
 herpes of cornea after, 812
 insanity after, 813
 instruments for, 799
 intraocular hemorrhage after, 808
 iridocyclitis after, 810
 iritis after, 810
 irrigation of anterior chamber after, 803
 keratitis after, 812
 lenses after, 515
 linear, 793, 794
 peripheral, 796
 pain in healing, 808
 peripheral linear, 796
 position of patient, 799
 preliminary iridectomy with, 814
 preparation of eye for, 797
 of patient, 797
 prolapse of iris after, 806, 812
 ring abscess after, 810
 second stage, 800
 simple, 795

- Extraction of cataract, slow closure
of wound after, 813
solutions for, 799
spongy exudate into anterior
chamber after, 811
stage of capsulotomy, 801
of iridectomy, 800
suppuration after, 809
technic, 800
third stage, 801
toilet of wound after, 802
vision after, 515
with iridectomy, 796
preliminary, 814
without capsulotomy, 797
without iridectomy, 795, 803, 806
wound of, slow closure of, 813
- Eye, aberration of, 148
artificial, insertion of, 784
associated movements of, 646
parallel, 89
axis of, 176
blood-vessels of, 124, 127
center of rotation of, 47
circulation of fluids in, 476
deviating, 649
emmetropic, 24
equator of, 176
examination of, external, 55
exciting, 418, 423
external muscles of, balance of, 85
far point of, 44, 45
fixing, 649
foreign bodies in, removal of, 375,
376, 788
hyperopic, 24
in apoplexy, 672
inspection of, direct, 56
interior of, prognosis of cataract
and, 509
lateral illumination of, 62
meridians of, 176, 177
motility of, 85
muscles. See *Ocular muscles*.
myopic, 24
near point of, 44, 45, 46
neglected, 677
nodal point of, 39
oblique illumination of, 61
poles of, 176
position of, 108
primary, 642
secondary, 643
preparation of, for cataract ex-
traction, 797
protrusion of, 107
speculum, 774
squinting, 649
sympathizing, 418, 424
- Eye, visual axis of, 153
- Eyeball, accommodative movements
of, 647
associated movements of, 646
atrophy of, 460
from cyclitis, 408
convergence movements of, 647
dislocation of, 736
elongation of, 164, 166
enucleation of, 781
accidents, 783
after-treatment, 783
implantation of artificial globe in
Tenon's capsule after,
787
perforation of sclera in, 783
evisceration of, 785. See also *Evis-
ceration*.
foreign bodies in, 373
prognosis, 377
Röntgen rays for, 837
treatment, 374, 375, 376, 377
fluids within, 476
glass in, 373
hardness of, in glaucoma, 461
immobility of, 717
massage of, in glaucoma, 485
movements of, 641
accommodative, 647
associated, 646
convergence, 647
oblique, 643
retraction, with congenital de-
ficiency of abduction,
667
torsion, 643
wheel-barrow, 643
muscles of, 641. See also *Ocular
muscles*.
oblique movements of, 643
operations on, 781
penetrating wounds of, 371
retraction of, 736
with congenital deficiency of ab-
duction, 667
rotation of, 51, 643
separation of, 51
shape of, strabismus from, 678
siderosis of, 378
steel in, 373, 375, 837
sunken, 108
tenderness of, 385
tension of, 106
torsion of, 51, 643
wheel-movement of, 643
wounds of, 220, 370, 371
- Eyebrow, cysts of, 235
- Eye-glasses, 201
- Eyelashes, epilation of, 746

- Eyelashes, grayness of, 231
 Eyelid, abscess of, 206
 absence of, 202
 adenoma of, 219
 alopecia of, 231
 angioma of, 217
 angioneurotic edema of, 205
 anthrax of, 206
 blastomycosis of, 207
 burns of, 237
 carcinoma of, 221
 chromidrosis of, 235
 cleft of, 202
 cohesion of, 203
 congenital anomalies of, 202
 cramp of, 227
 cutaneous horns of, 218
 cysts of, 217
 dermoid cysts of, 235
 diseases of, 202
 ecchymosis of, 236
 eczema of, 208
 border of, 212
 edema of, 205, 236
 elephantiasis of, 225
 emphysema of, 236
 ephidrosis of, 235
 epithelioma of, 222
 erysipelas of, 206
 erythema of, 205
 essential edema of, 205
 eversion of, 56, 57, 203
 examination of, 56
 exanthematous eruptions of, 208
 fat hernias of, 219
 favus of, 214
 fibroma of, 218
 fissure of, 202
 fistula of, 205
 furuncle of, 206
 gangrene of, spreading, 206
 glandular carcinoma of, 222
 gumma of, 216
 herpes facialis of, 211
 zoster of, 209
 hyperemia of, 205
 of border of, 211
 hyperidrosis of, 235
 hypertrophy of, 216
 in orbital disease, 718
 injuries of, 235
 lepra of, 224
 lipoma of, 219
 lupus vulgaris of, 221, 224
 malignant edema of, 206
 pustule of, 206
 marginal eczema of, 120
 milium of, 234
 molluscum contagiosum of, 234
 molluscum fibrosum of, 218
 neuroma of, 219
 noma of, 206
 operations upon, 746
 papilloma of, 219
 phthiriasis of, 215
 postvariola ulcer of, 208
 powder-burns of, 237
 ptosis of, 228
 retention cysts of, 235
 rodent ulcer of, 221
 sarcoma of, 221
 sebaceous cysts of, 235
 seborrhea of, 234
 nigricans of, 235
 of border of, 211
 spasm of, 226
 spreading gangrene of, 206
 syphilis of, 215
 tertiary ulcers of, 216
 tumor of, 216
 urticaria of, 205
 vaccine vesicles of, 208
 verruca of, 216
 warts of, 216
 wounds of, 235
 xanthelasma of, 219
 xeroderma pigmentosum of, 225
 Eye-lotions, sterilization of, 742
 Eye-muscles. See *Ocular muscles*.
 Eye-strain, 155, 180, 433
 FACIAL palsy, 229, 232, 707
 orbital optic neuritis and, 607
 Far point, 43, 45, 53, 84
 Far-sightedness, 153. See also *Hyperopia*.
 Fasciculi, 632
 Fat hernias of eyelid, 219
 Fatigue contraction, 535
 Favus of eyelids, 214
 Fetal cleft. See *Choroidal fissure*.
 Fibers of Gratiolet, 633
 of Wernicke, 633
 Fibrochondroma of sclera, 371
 Fibroma of antrum, 735
 of caruncle, 307
 of conjunctiva, 300
 of cornea, 361
 of eyelids, 218
 of lacrimal gland, 706
 of limbus, 272
 of optic nerve, 611
 of orbit, 726
 of sclera, 371
 Field of fixation, 648
 of vision, 97
 abnormalities of, 105
 amblyopia of, 629

- Field of vision, binocular, 102
 Bjerrum's test for, 100
 color, 102
 continuity of, 102
 displacement type, 535
 exhaustion type, 535
 exhaustion-spiral type, 535
 false projection of, in paralytic strabismus, 654
 fatigue restrictions of, 629
 in atrophy of optic nerve, 600, 601
 in glaucoma, 467, 469
 in hysteria, 624
 in optic-nerve atrophy, 600
 in papillitis, 589
 in paralytic strabismus, 654, 656, 657, 658, 659, 660, 661
 in retinal anesthesia, 535
 detachment, 563
 embolism, 572
 in retinitis, 539
 pigmentosa, 558
 limits of, 100
 map of, 98
 obscuration of one-half of, 632.
 See also *Hemianopsia*.
 oscillating, 535, 624
 recuperation-extension type, 535
 relative, 101
 scotomas and, 105
 shape of, 101
 shifting, 535
 tubular, 624
 unstable concentric, 535
 Filaria sanguinis hominis in anterior chamber, 405
 in vitreous, 529
 Filtration scar, 490
 Fistula of cornea, 333
 of eyelid, 205
 of lacrimal gland, 706
 sac, 709, 711, 714, 715
 buccal, 710
 capillary, 710
 of orbit, 734
 Fixation, binocular, 85, 646
 field, 648
 line of, 47
 Fixing eye, 649
 forceps, 774
 Flimmer-scotom, 629
 Fluorescein, 60, 422, 772
 to detect corneal abrasions, 60, 422
 Focal distance of lens, 31, 32
 Foci, conjugate, 26
 Focus of concave lens, 27
 conjugate, 28
 principal, 27
 of convex lens, 25
 Focus of convex lens, conjugate, 26
 principal, 25
 virtual, 27
 Folliculitis, 213
 Folliculosis, 274
 of conjunctiva, 275
 Fontana's spaces, 478, 480
 Forceps, capsule, 799
 cilium, 746
 entropion, 756
 fixing, 774
 iris, curved, 774
 trachoma, Knapp's, 769
 Foreign bodies in caruncle, 307
 in choroid, 458
 in conjunctiva, 306
 in cornea, 357
 in eyeball, 373
 in iris, 402
 in sclera, 373
 removal of, 373, 375, 376, 788
 Röntgen rays for, 837
 Formaldehyd, 325, 713, 739
 in corneal ulcers, 325
 Form-sense, 77, 78
 in glaucoma, 468
 Förster's method of ripening cataract, 512
 Fourth nerve, 642
 Fovea centralis, 49, 50, 128
 vicarious, 679
 Foveal reflex, 128
 Fox's operation of implantation, 782
 Fränkel-Weichselbaum diplococcus, 243
 Fricke's method of blepharoplasty, 762
 Friedreich's ataxia, 603, 702
 Fright, dilatation of pupil from, 72
 Frontal sinus, diseases of, 732
 empyema of, 732
 mucocoele of, 732
 osteoma of, 728
 Frost-Lang operation of implantation, 787
 Frühjahr's catarrh, 272
 Fuchs' examination for opacities, 122
 Functional testing, 55
 Fungus hematodes, 580
 Furrow-keratitis, 321
 Furuncle of eyelids, 206
 Fusion faculty, 647
 defective, from strabismus, 677
 GAILLARD's suture for entropion, 756
 Galvanism in choroiditis, 441
 in corneal scars, 334
 ulcers, 325
 in herpes zoster, 211

- Galvanism in heterophoria, 697
 in optic atrophy, 606
 in uveitis, 414
 Galvanocautery. *See Actual cautery.*
 Gamo Pinto's operation, 327
 Ganglion-cells, 632
 Gangrene of eyelids, 206
 Gasserian ganglion, 69, 336
 Gelatin, 566
 bougies in lacrimal disease, 714
 Gelatinous exudate after cataract extraction, 811
 trachoma, 282
 Gelsemium, 227, 666
 Geniculate bodies, 633
 Gerontoxon, 354
 Gifford-Galassi reflex, 68
 Glass in eyeball, 373
 Glaucoma, 58, 72, 169, 338, 347, 404, 408, 437, 453, 455, **461**, 503, 510, 526, 630, 744, 787
 absolute, 491
 optociliary neurotomy in, 490
 accommodation in, 467
 acute, **471**, 484
 absolute state of, 472
 congestive, 461
 glaucomatous attack, 471
 state of, 472
 incubation period, 471
 inflammatory, 461
 iridectomy for, 485, 487
 iris in, 472
 period of attack, 471
 prodromal stage, 471
 sclerotomy for, 487
 seasons and, 476
 symptoms, 471
 after cataract extraction, 811
 after discission, 816
 albumin in aqueous in, 481
 alteration of refraction in, 467
 amplitude of accommodation in, 407
 anesthesia of cornea in, 466
 anterior, 480
 chamber in, 462
 aqueous in, 463
 arteries in, 466
 astigmatism in, 467
 attack, 471
 blood-pressure and, 481
 causes, 475
 central visual acuity in, 466
 chronic, 461, 473, 475
 albumin in aqueous in, 481
 angle of anterior chamber in, 479
 atrophy of optic nerve and, 483
 Glaucoma, chronic, blood-pressure and, 481
 cataract and, 483
 causes, 475
 congestive, 461, **473**, **474**
 treatment, 488
 diagnosis, 482
 field of vision in, 474
 glaucomatous attack in, 482
 hypersecretion and, 478
 inflammatory, 461, 472, **473**, 485
 treatment, 485, 488
 intra-ocular tension and, 481
 iridectomy for, 484, 488
 iris adhesion in, 477, 481
 light-sense in, 483
 lymphatic obstruction and, 478
 massage of eyeball in, 485
 neuritis and, 480
 non-congestive, 461
 non-inflammatory, 461
 iridectomy for, 488
 of both eyes, 474
 operation for, 484
 ophthalmic migraine and, 482
 pathology, 476
 prognosis, 483
 retention theory, 477
 retina in, 482
 sex and, 476
 simple, 485
 theories of, 477
 treatment, 484
 visual field in, 474
 color-field in, 468
 complicated, 492
 congenital, 356, 493
 congestive, 471. *See also Glaucoma, acute.*
 conjunctival vessels in, 463
 corneal anesthesia in, 466
 edema in, 482
 sensibility in, 466
 smallness and, 475
 cupping of nerve-head in, 463
 dilatation of pupil in, 72
 enucleation in, 491
 episcleral vessels in, 463
 excavation, 463, 465
 field of vision in, 467
 form-field in, 468
 from injury, 475
 from mydriatics, 475
 fulminans, 472
 halo in, 463, 470
 hardness of eyeball in, 461
 hemorrhagic, 490, **491**,
 enucleation in, 492
 iridectomy in, 492

- Glaucoma, hemorrhagic, sympathec-
 tomy in, 492
 hypersecretion and, 478
 inflammatory, 471. See also *Glau-*
 coma, acute.
 intra-ocular tension in, 461, 481
 iridectomy for, 485, 490
 cystoid cicatrix after, 487
 filtration scar after, 491
 preventive, 487
 symptoms after, 489
 iridescent vision in, 470
 iris in, 462, 463
 adhesion of, 477, 481
 irritatif, 461
 light sensations in, 471
 loss of corneal transparency in, 462
 lymphatic obstruction and, 478
 malignant, 489
 massage of eyeball in, 485
 mydriatic test in, 487
 nerve-head in, 463
 neuritis and, 480
 non-inflammatory, 473. See also
 Glaucoma, chronic.
 pain in, 466
 parallax test in, 464
 pathogenesis of, 476
 peripheral vision in, 467
 posterior, 480
 primary, 461, 475
 prognosis, 483
 pulsation of vessels in, 465
 pupil in, 462
 refractive power in, 467
 retention theory, 477
 retina in, 482
 ring, 463
 rise of tension in, 461
 scleral puncture in, 461
 sclerotomy for, 487, 489
 scotomas in, 468, 469
 secondary, 412, 451, 461, 491, 508
 diagnosis, 491
 treatment, 491
 simple, 461, 490
 cause, 480
 chronic, 473. See also *Glaucoma,*
 chronic.
 iridectomy for, 488
 simplex, 461, 473, 475. See also
 Glaucoma, chronic.
 subacute, 473, 485
 congestive, 461
 treatment, 485, 488
 sympathectomy for, 490
 symptoms, 58, 461
 objective, 460
 subjective, 461
- Glaucoma, theories of, 477
 treatment, 484, 480, 490
 by excision of sympathetic gan-
 glion, 490
 varieties of, 461
 veins in, 466
 vessel pulsation on disc in, 465
 visual acuity in, 466, 469
 vitreous in, 463
 with cataract, 492
 with myopia, 492
 with retinitis pigmentosa, 560
 yellow halo in, 463
 Glaucomatous attack, 471, 482
 ring, 463
 state, 472, 482
 Glioma endophytum, 579
 exophytum, 579
 of angle of anterior chamber, 405
 of brain, 592
 of ciliary body, 418
 of iris, 402
 of optic nerve, 611
 of retina, 457, 578. See also *Ret-*
 ina, glioma of.
 of sclera, 371
 Globe. See *Eyeball.*
 Glycerin, 286, 511
 Glycerol of tannin, 292
 Goiter, exophthalmic. See *Exoph-*
 thalmic goiter.
 Gonoblenorrhoea of young girls, 259
 Gonococci, 249, 395
 Gonorrhea, 368, 395
 Gonorrheal conjunctivitis, 260
 iritis, 395
 Gould prism exercises in hetero-
 phoria, 699
 Gout, 239, 353, 366, 367, 395, 475,
 502, 523, 526, 568, 607,
 606
 Gouty iritis, 395
 Graefe. See *von Graefe.*
 Grandmont's operation for ptosis,
 752
 Granular lids, 276. See also *Con-*
 conjunctivitis, granular.
 Gratiolet's fibers, 633
 Grattage, 288, 769
 Graves' disease, 730. See also *Ex-*
 ophthalmic goiter.
 Gray-red disc, 598
 Green vision, 628
 Green-blindness, 81, 82, 616
 Grill-like keratitis, 351
 Grossmann's theory of accommoda-
 tion, 43
 Gruebler's fluorescein, 60
 Grut's theory of strabismus, 677

- Gumma of angle of anterior chamber, 405
 of brain, 592
 of ciliary body, 416
 of iris, 390, 391
 of lids, 216
 of optic nerve, 611
 Gunn's dots, 129
 Gymnastic exercises with prisms, 698
- HAAB's cerebral cortex reflex of pupil, 67
 magnet, 376, 493, 519, 788
 pupillometer, 64
 reflex, 71
 Habenula, 633
 Habit chorea, 227
 Halo, 129
 in glaucoma, 463, 470
 in iritis, 471
 Handicap prisms, 699
 Hanke's bacillus, 361
 Hardy's ophthalmometer, 140
 Harlan's operation for symblepharon, 767
 test for malingering, 625
 Hasner d'Artha's blepharoplastic operation, 763
 Hay fever, 273
 Head in apoplexy, 672
 Headache, 156, 166, 180, 534, 696, 718, 732
 Heart disease, 475, 547, 568
 Helmholtz's ophthalmoscope, 112
 theory of accommodation, 42
 of color-blindness, 616
 Hematoma of dura mater, 592
 of orbit, 727
 Hemeralopia, 626, 627
 Hemiablepsia, 632. See also *Hemianopsia*.
 Hemiachromatopsia, 637
 Hemianopia, 632. See also *Hemianopsia*.
 Hemianopic pupillary reaction, 640
 Hemianopsia, absolute, 637
 altitudinal, 634
 binasal, 635, 638
 bitemporal, 635, 638
 central, 635
 complete, 637
 dividing line in, 637
 homonymous, 635, 638
 double, 637
 horizontal, 634
 incomplete, 637
 iris reaction in, 640
 lateral homonymous, 635, 636, 638
 peripheral, 635
 Hemianopsia, pupil in, 639, 640
 relative, 637
 significance of, 638
 symptoms, 638
 unilateral, 638
 varieties of, 634
 vertical, 634, 635
 Wernicke's symptom in, 639, 640
 Hemipopia, 632. See also *Hemianopsia*.
 Hemipopic pupillary reaction, 76, 640
 Hemophilia, 405, 568
 Hemoptysis, 620
 Hemorrhage in enucleation of eyeball, 783
 in orbit, 736
 recurrent subconjunctival, 297
 Hemostasis, local, 745
 Hering's theory of color-blindness, 616
 Herpes corneæ, 337, 349, 812
 after cataract extraction, 812
 relapsing, 349
 facialis of eyelid, 211
 zoster ophthalmicus, 209, 419
 corneal lesions in, 210
 treatment of, 210
 Herschel prism, 91
 Heterophoria, 85, 86, 691
 accommodative, 692
 causes, 692
 central, 692
 classification of, 86
 cobalt glass test, 92
 comparative value of tests for, 95
 concomitant, 692
 correction of refractive errors for
 relief of, 698
 equilibrium test for, 88
 examination in, 697
 frequency of, relative, 694
 galvanism in, 697
 gymnastic exercises with prisms in, 698
 headache in, 696
 muscle exercises in, 699
 muscular asthenopia in, 696
 ocular symptoms, 696
 operation for, 701
 orthoptic exercises in, 701
 parallax test for, 87
 parietic, 692
 prescription of prisms in, 699
 prism test for, 87
 prisms in, 699
 rod-test for, 93
 screen-test for, 695
 spasmodic, 692
 strabismus and, differentiation, 692, 695
 symptoms, 696

- Heterophoria, tenotomy for, 701
 tests for, 87-96
 thumb exercises in, 701
 treatment, 697
 varieties, 692
 Heterophthalmos, 379
 Heterotropia, 85, 86, **649**. See also *Strabismus*.
 Hetol, 366, 771
 Heurteloup, 392
 High-frequency current in trachoma, 288
 Hippus, 76, 382
 Hirschberg's electromagnet, 375
 Hives of eyelids, 205
 Holden's test for light-sense, 104
 Hole of macula, 577, 583
 Holmes' method for extirpating lacrima gland, 829
 Holmgren's test for color-blindness, 80
 Holocain, 312, 323, 338, **742**, 744, 798
 in corneal ulceration, 323
 Homatropin, 150, 293, 487, 497
 ephedrin, 151
 Hook, blunt, 775
 Hook-front glasses, 201
 Hordeolum, 207
 treatment of, 208
 Horizontal meridian of lens, 37
 Hot eye, 368
 Hotz's operation for artificial lid-border, 755
 Hotz-Anagnostakis operation for entropion, 754, 757
 Hunt-Tansley operation for ptosis, 749
 Hutchinson's salmon patch, 342
 teeth, 344
 Hyaline bodies in optic nerve, 613
 Hyalitis, 387, **520**
 asteroid, 524
 punctata, 523
 purulent, **520**, 528
 spontaneous, 520
 suppurative, **520**, 528
 treatment, 521
 Hyaloid artery, 529
 persistent, 529
 membrane, hemorrhage under, 566
 Hydrastin, 287
 Hydriodic acid, syrup of, 414
 Hydrocephalus, 593
 Hydrochlorate of cocain, 151, **741**
 Hydrogen peroxid, 715
 Hydrophthalmos, **356**, 357, 493
 Hyoscine, 150, 394
 in iritis, 392
 Hyoscyamin, 149, 293, 698
 in iritis, 392
 Hyperæmia marginalis, 211
 palpebralis, 238
 Hyperemia, conjunctival, 238, 496
 in cataract, 496
 of choroid, 433. See also *Choroid, hyperemia of*.
 of eyelids, 205
 of iris, 382
 of lid-border, 211
 of nerve-head, 585. See also *Optic nerve, head of*.
 of retina, 531. See also *Retina, hyperemia of*.
 Hyperesophoria, 86
 Hyperesotropia, 86
 Hyperesthesia of retina, 533. See also *Retina, hyperesthesia of*.
 Hyperexophoria, 86
 Hyperexotropia, 86
 Hyperidrosis, 235
 Hypermetropia, 153. See also *Hyperopia*.
 Hyperopia, 24, 132, 133, **153**, 586, 677
 absolute, 154
 accommodation spasm in, 155
 angle gamma in, 49, 162
 aphakial, 154
 astigmatism with, 183
 axial, 154
 blepharitis in, 156
 causes, 154
 coats of eye in, 156
 congenital, 154
 conjunctivitis in, 156
 convergent strabismus in, 155, 675
 correction of, 156
 in children, 160
 ophthalmoscope for, 160
 skiascopy for, 160
 test-types for, 158
 trial-lenses for, 158
 curvature, 154
 definition, 153
 degree of, 159
 determination of, 156
 eye-strain in, 155
 facultative, 154
 far-point in, 156
 glasses for, 160
 headache in, 156
 hereditary, 154
 latent, 154
 lengthening of eye from, 133
 manifest, 154
 passing to myopia, 383
 retinal image in, 40
 shortening of eye from, 133
 skiascopy in, 144

- Hyperopia, strabismus in, convergent,
155
 styes in, 156
 symptoms, 155
 total, 154
 varieties, 154
Hyperopic disc, 586
Hyperostosis of sphenoid sinus, 734
Hyperphoria, 86, 692, **694**
 accommodative, 692
 central, 692
 comitant, 294
 concomitant, 692
 frequency, 694
 non-comitant, 694
 paretic, 692
 prisms for, 700
 spasmodic, 692
 varieties, 692
Hyperplasia, epithelial, of ciliary
 body, 417
Hypertrophy of eyelids, 216
 of lacrimal gland, 705
Hypertropia, 86, 652, 674, 694
Hyphema, 404
Hypophosphites, 714
Hypopyon, 292, 307, 314, **317**, 318,
 336, 404, 407
 treatment of, 326
Hypopyon-keratitis, 318
Hypothalamic body, 633
Hysteria, 619, 624, 630, 691, 624
Hysteric visual disturbances, 624
- ICHTHARGAN, 259, 287
Ichthyol, 210, 215, 287
Ichthyosis, 306
Identical points, 50
Idiocy, 560
Image, 116
 formation of, by lens, 28
 in direct method, 115
 in indirect method, 118
 in direct and indirect methods,
 comparison, 117
 inverted, 135. See also *Ophthalmoscopy, indirect method.*
 of concave lens, 31
 of convex lens, 30, 31
 position of, 29
 size of, 29
 in direct method, 116
 in indirect method, 118
Imagination reflex of pupil, 68
Imbalance, 692
Impetigo contagiosa, 240, 268
Implantation of artificial globe after
 remote enucleation, 788
Implantation of artificial globe in
 Tenon's capsule after
 enucleation, 787
Incidence, angle of, 19
Index of refraction, 18
Indirect method of ophthalmoscopy,
 116, 135. See also *Ophthalmoscopy, indirect method.*
Inferior oblique, 69, 642, 644
 paralysis of, 658
 diagnosis, 663, 669
 rectus, 641, 643
 paralysis of, 659, 660, 663, 669
 tenotomy of, 819
Inflammation of iris, 383. See also
 Iritis.
Influenza, 242, 268, 338, 475, 502,
 593, 607, 666, 671, 704,
 722, 723, 732
 bacillus conjunctivitis, 244
Inhibitory constrictor center, 71
 dilator center, 71
Injections, subconjunctival, 770
Injuries of eyelid, 235
 of sclera, 371
Innervation disturbances, strabismus
 from, 677
Insanity, 70, 586
 after cataract extraction, 813
Insomnia, 475, 697
Inspection of eye, direct, 56
Instruments, preparation of, 738
Insufficiencies, absolute, 701. See
 also *Heterophoria.*
Internal capsule, 633
 geniculate body, 633
 rectus, 51, 641
 paralysis of, 656, 662, 669
 tenotomy of, 817
Intestinal hemorrhage, 620
Intorsion, 641, 642
Intra-ocular fluid, 476
 injections, 429, 521
 in detachment of retina, 565
 tension in glaucoma, 461
Inverted image, 135. See also *Ophthalmoscopy, indirect method.*
Iodid of cadmium, 704
 of iron, 313, 330, 720
 of lithium, 414
 of potassium, 346, 366, 369, 393,
 396, 414, 417, 441, 512,
 525, 527, 540, 548, 557,
 568, 606, 611, 624, 669,
 672, 723, 729, 811
 chemosis of conjunctiva from,
 298

- Iodid of silver, 287
 of sodium, 414, 434, 512, 525, 527, 548
 syrup of, 715
 Iodids, 436, 565, 594, 608
 Iodin, 565, 704, 727
 in corneal ulcers, 325
 Iodoform, 263, 270, 305, 313, 323, 326, 328, 377, 401, 609, 714, 810
 amblyopia from, 621
 Iodol, 329
 in corneal ulcers, 325, 329
 in tubercular iritis, 401
 in sloughing ulcers in anterior chamber, 326
 Iridectomy, 188, 340, 347, 371, 398, 419, 574, 774
 broad peripheral, 778
 extraction of cataract with, 796
 extraction of cataract without, 795, 803, 806
 for retinal detachment, 565
 in glaucoma, 484, 490, 492
 cystoid cicatrix after, 487
 filtration scar after, 490
 symptoms after, 489
 in hemorrhagic glaucoma, 492
 in hydrophthalmos, 356
 in irregular astigmatism, 188
 in sympathetic ophthalmitis, 428, 429
 in uveitis, 415
 intra-ocular hemorrhage after, 568
 narrow, 778
 optical, 334
 in cataract, 512
 point of entrance of keratome, 777
 position of, 777
 of operator, 777
 preliminary, in cataract extraction, 814
 preventive, 487
 small, 778
 Irideremia, 382, 627
 Iridescent vision, 628
 in glaucoma, 470
 Iridochoroiditis, 387, 412, 436, 446, 462
 chronic serous, 412
 plastic, 398
 serous, sympathetic, 421
 suppurative, causes, 447
 enucleation in, 449
 pathology, 448
 prognosis, 449
 symptoms, 447
 treatment, 449
 sympathetic, 421
 Iridocyclitis, 292, 317, 338, 354, 387, 406, 503, 523, 564, 744, 787
 after cataract extraction, 810
 anterior, 477
 dots on cornea in, 410, 412, 413
 malignant, 420
 plastic, 420, 451
 serous, 420
 sympathetic, 420
 symptoms, 406
 traumatic, 418
 Iridocystectomy, 779, 816
 Iridodesis, 419
 Iridodialysis, 403
 cataract from, 403
 congenital, 379
 Iridodonesis, 382
 Iridoplegia, 72, 673
 Iridotomy, 778, 816
 in sympathetic ophthalmitis, 429
 V-shaped, 779
 Iris, 476
 adhesion of, 477, 481
 angle of, incision of, 781
 anteversion of, 404
 atrophy of, 382
 blood-vessels of, 58
 bombé, 387
 bridge coloboma of, 381
 carcinoma of, 402
 cholesteatoma of, 400
 chromatic asymmetry of, 163
 coloboma of, 380, 431, 432, 615, 627
 color of, 62
 congenital anomalies of, 379
 constriction of, 71
 continuity of, rupture of, 404
 cysticercus in, 400
 cysts of, 382, 399
 congenital, 382
 detachment of, 404
 discoloration of, 63
 diseases of, 379
 displacement of, 404
 forceps, curved, 774
 foreign bodies in, 402, 405
 functional motor disorders of, 382
 glioma of, 402
 gumma of, 391
 hyperemia, 382
 implantation cysts of, 401, 405
 in cataract, 500
 in glaucoma, 462, 463, 472
 inflammation of, 383. See also Iritis.
 injuries of, 402, 403
 innervation of, 68
 leprosy of, 402

- Iris, melanoma of, 402
 mobility of, 65, 122
 in cataract, 510
 muscular tissue of, 68
 myoma of, 402
 nevi of, 382, 402
 operations on, 773
 papilloma of, 382
 pearl cysts of, 400
 pearl-like tumor of, 400
 piebald, 63
 prolapse of, 321
 after cataract extraction, 806, 812
 treatment of, 326
 pseudocoloboma of, 381
 reaction, 640
 retention cysts of, 400
 retroflexion of, 404
 rupture of continuity of, 404
 of sphincter of, 403, 459
 sarcoma of, 401
 scissors, 775
 serous cysts of, 400
 sphincter of, paralysis of, 673
 rupture of, 403, 459
 tremulous, 382
 tubercle of, 400
 treatment, 401
 tumors of, 399
 wounds of, 402
- Iritis, 58, 63, 172, 225, 298, 317, 318,
 342, 343, 353, **383**, 462,
 463, 482, 503, 508
 after cataract extraction, 810
 cachectic, 383
 catamenalis, 396
 causes of, 383
 chronic, 391, 398
 complications of, 386
 condylomatosa, 390
 course of, 386
 diabetic, 383, 396
 diagnosis of, 385
 fibrinous, 388, 389
 from dental irritation, 396
 from eserine, 397
 from nasal suppuration, 396
 gonorrheal, 383, 395
 gouty, 383, 395
 gummatous, 391
 halo vision in, 471
 idiopathic, 383, 397
 infectious disease, 396
 iridectomy in, 398
 in chronic, 399
 in recurrent, 398
 nodular, 387
 operative treatment, 398
 papulosa, 390
- Iritis, parenchymatous, 387
 pathology of, 387
 periodic, 396
 plastic, 389
 primary, 383, 389
 prognosis of, 386
 purulent, 387, 396
 quiet, 394
 recurrent, 394
 rheumatic, 383, 393
 treatment, 394
 scrofulous, 383, 396
 secondary, 383, 397
 serous, 387, **397**, 408
 sympathetic, 420
 spongy, 389
 sympathetic, 383, 420
 serous, 420
 symptoms, 63, 383
 syphilitic, 383, 389
 treatment of, 391
 traumatic, 360, 383, 397
 treatment, 389
 operative, 398
 tubercular, 383, 400
- Iron, 270, 272, 313, 340, 414, 441, 525,
 527, 553, 594, 606, 621,
 627, 714, 715, 720, 723,
 810
 iodid, 720
 spicule in eye, 373, 789
- Iridotomy, 778. See also *Iridotomy*.
- Irrigation of anterior chamber after
 cataract extraction, 803
- Ischemia of retina, 533
- Itrol, 287
- JABORANDI, 525
- Jackson's binocular magnifying lens,
 62
 proptometer, 108
 tenotomy, 819
 test for malingering, 626
 for ocular muscles, 89
- Jacob's ulcer, 221
- Jaeger's type, 84
- Jaesche-Arlt operation for trichiasis,
 754
- Javal's controlled reading in squint,
 687
- Javal-Schiötz ophthalmometer, 139,
 140, 831
- Jequiritol, 289
 serum, 289
- Jequirity, 289
- Johnson's method to determine astig-
 matism, 186
- Jones (Wharton) operation for ectro-
 pion, 760, 761

- KALT's irrigations, 262
 Katoporia, 86
 Katotropia, 86
 Keratalgia, traumatic, 358
 Keratitis, **309**, 359
 after cataract extraction, 812
 annularis, 350
 et disciformis, 350
 bullosa, 338
 relapsing traumatic, 358
 circumscribed parenchymatous, 348
 deep, 348
 dendritica, 321
 diffuse interstitial, 340
 disciformis, 350
 exanthematous, 320
 fascicular, 311
 filamentous, 353
 after cataract extraction, 812
 furrow, 321
 grill-like, 351
 herpetic, 337
 hypopyon, 318
 inherited, 340
 interstitial, 59, 62, 338, **340**
 abscess forms of, 345
 atypical forms of, 345
 causes, 340
 central annular, 345
 congenital, 341
 diagnosis, 344
 pathology of, 345
 prognosis of, 345
 punctiformis specifica, 347
 symptoms of, 341
 treatment of, 346
 leptous, 304
 maculosa, 349
 malarial, 321
 marginalis, 311, 350
 phlyctenular, 321
 vascular, 345
 mycotic, 318
 neuroparalytic, 336
 nummular, 349
 oyster-shuckers', 358
 parenchymatous, 340
 petrificans, 353
 phlyctenular, 309
 causes, 309
 diagnosis, 311
 marginal, 311
 pathology of, 311
 prognosis of, 311
 symptoms of, 310
 treatment of, 312
 profunda, 348
 punctata, 345, **348**, 387, 398, 404,
 407, 408
 Keratitis punctata syphilitica, 347
 purulent, 316
 riband-like, 353
 scar, 333
 sclerosing, 350, 368
 specific, 340
 striated, 361
 after cataract extraction, 812
 strumous, 340
 subepithelialis centralis, 349
 superficialis punctata, 349
 suppurative, 320
 syphilitic, 340
 traumatic, 357
 striped, 361
 trophica, 353
 vascular, 284, **338**
 vesiculosa, 338, 339
 xerotic, 322, **335**
 Keratocele, 333
 Keratoconjunctivitis, 309
 Keratoconus, 355
 Keratoglobus, 356
 Kerato-iritis from bee-sting, 358
 Keratomalacia, 295, 322, **335**
 Keratome, 774
 Keratometer, 60, 64
 Keratometry, 139, **831**
 Keratomycosis aspergillina, 318
 Keratoscope, 59
 Keratotomy, 59
 Keratosis senilis pigmentosa, 217
 Kerectasia, 333
 Klebs-Löffler bacilli, 249, 268
 Knapp's iridocystectomy, 779
 knife-needle, 815
 lid clamp, 747
 operation for after-cataract, 815
 for dislocation of lens, 518
 for pterygium, 765
 for trachoma, 768
 trachoma forceps, 769
 Knife, cataract, 799
 double, 758
 Knife-needle, 792
 Knapp's, 815
 Koch-Weeks' bacillus, 242, 267
 conjunctivitis. See *Conjunctivitis*,
 acute contagious.
 Kroll's orthoptic exercises, 684
 Krönlein's operation for orbital tumors,
 791
 Kuhnt's operation for trachoma, 770
 Kuhnt-Müller operation for ectropion,
 759
 Kyanopsia, 628
 LACRIMAL abscess, 709
 rupture of, 709

- Lacrimal abscess, treatment, 714
 actinomycosis, 711
 operations upon, 826
 apparatus, diseases of, 704
 operations on, 826
 blennorrhea of infants, 710
 bone, caries of, 711
 periostitis of, 711
 conjunctivitis, 292
 diseases, 704
 causes, 710
 prognosis, 712
 treatment, 712
 duct, diseases of, 710
 electrolysis in, 714
 stricture of, incision of, 827
 treatment of diseases of, 712
 fistula, 715
 gland, adeno-angioma of, 706
 adenoma of, 706
 atrophy of, 705
 carcinoma of, 706
 cyclindroma of, 706
 cyst of, 706
 dislocation of, traumatic, 705
 epithelioma of, 706
 excision of, 829
 of palpebral portion of, 830
 extirpation of, 716, 819
 fibroma of, 706
 fistula of, 706
 hypertrophy of, 705
 lymphoma of, 706
 mucocoele of, 708
 mumps of, 704
 myxoma of, 706
 osteochondroma of, 706
 palpebral portion, extirpation of, 830
 prolapse of, 705
 sarcoma of, 706
 spontaneous prolapse of, 705
 syphilis of, 706
 treatment of diseases of, 712
 tubercle of, 706
 tumors of, 706, 708
 probe, 827
 introduction of, 826
 reflex, 60
 sac, anomalies of, 708
 capillary fistula of, 710
 diseases of, cause, 710, 712
 excision of, 715, 828
 extirpation of, 715, 828
 fistula of, 709, 711, 714
 buccal, 710
 capillary, 710
 secretion, pathologic, 712
 syringe, introduction of, 828
- Lacrimal tumor, 706, 708
 Lacrimation, 321, 322, 385
 Lacrimonasal duct, diseases of, asymmetry of face and, 711
 Lactate of zinc, 606
 Lactophosphate of lime, 330
 Lagophthalmos, 202, 229
 Lamina cribrosa, 124
 Lance-headed needle, 792
 Landolt's method of advancement, 823
 operation for strabismus, 683
 ophthalmodynamometer, 96
 optotypes, 78
 Lang's operation for dividing synechia, 779
 Lantern test for color-blindness, 82
 Lapis divinus, 292
 Largin, 246
 argyrosis from, 308
 Larval conjunctivitis, 293
 Latent deviation of eye muscles, 691
 strabismus, 85
 Lateral geniculate body, 633
 illumination, 62
 sclerosis, 603
 Lead, 609
 amblyopia from, 621
 ophthalmoplegia from, 671
 Lehen's transillumination instrument, 455
 Lebrun's method of extraction, 797
 Leeches, 237
 in iritis, 392
 Lefört-Wolfe transplantation operation, 764
 Leiter's tubes, 261
 Lens, 24
 as prisms, 25
 axis of, 28
 biconcave, 34
 biconvex, 34
 binocular magnifying, 62
 concave, 25
 combination of convex with, 36
 conjugate foci of, 28
 cyclindric, 35
 designation of, 35
 foci of, 27
 image of, 31
 concavoconvex, 34
 convex, 25
 combination of concave with, 36
 conjugate foci of, 26
 designation of, 35
 foci of, 25
 image of, 30, 31
 convexoconcave, 34
 crystalline, 42, 476
 anomalies of, 494

- Lens, crystalline, coloboma of, 494
 congenital anomalies of, 494
 diseases of, 494
 dislocation of, 491, 516
 into vitreous, 516
 treatment, 518
 under Tenon's capsule, 516
 examination of, by transmitted
 light, 121
 fetal fibrovascular sheath of, 581
 foreign bodies in, 518
 in cataract, 515
 increase in size of, 497
 removal of, 515
 in myopia, 172
 cylindric, 34
 combination of spheric with, 37
 concave, 35
 convex, 35
 decentered, prismatic deviation of, 21
 examination of, by transmitted
 light, 121
 focal distance of, 31, 32
 formation of images by, 28
 glass used in spectacles, 32
 horizontal meridian of, 37
 neutralization of, 198
 oblique illumination of, 61
 optical center of, 28
 planoconcave, 34
 planoconvex, 34
 refractive power of, 31
 secondary axes of, 29
 spectacle, optical center of, 199
 spheric, 34
 combination of cylindric with, 37
 with prism, deviating effect, 700
 star, 177
 tonic, 36
 trial-, for correcting hyperopia, 158
 vertical meridian of, 37
 Lenses, bifocal, 197, 201
 combination of, 35, 36
 convex and concave, 36
 cylindric with spheric, 37
 numeration of, 31
 Lens-measure, 199
 Lenticonus, 494
 posterior, 495
 Lepra, bacillus, 318
 of conjunctiva, 303
 of eyelid, 224
 of iris, 402
 Leprosy nodules of ciliary body, 418
 of iris, 402
 of cornea, 304
 Leprous keratitis, 304
 Leptothrix, epiphora from, 207
 in canaliculus, 707
 Leroy-Dubois ophthalmometer, 140
 Leukocythemia, 405, 554, 704
 Leukoma, 331
 adherent, 252, 331
 Leukosarcoma of choroid, 450
 of ciliary body, 417
 Levator palpebrae, contraction of, in
 association with external
 pterygoid, 228
 Lid clamp, Knapp's, 747
 Lid-border, artificial, 754
 Lid-closure reflex of pupil, 68
 retinal, 60
 Lid-elevator, 799
 Lids, granular, 276. See also *Con-*
 junctivitis, granular.
 Liebreich's method of extraction,
 796
 Ligamentum pectinatum, 476
 rupture of, 403
 Light, 17
 perception, 104
 qualitative, 78
 rays of, 17, 22
 reflex of retinal vessels, 125
 spot, 123
 transmission of, 17
 Light-difference, 79
 Light-field in cataract, 510
 Light-minimum, 79
 Lightning-stroke, cataract from, 503
 Light-reflex, 125
 of pupil, consensual, 66, 70
 direct, 65, 70
 indirect, 66, 70
 Light-sense, 78, 104, 166, 589, 600
 in glaucoma, 483
 of periphery of retina, 104
 test-types for, 79
 Limbus, fibroma of, 272
 Limit of perception, 40
 Line of fixation, 47
 Linear extraction of cataract, 793
 Lipoma of conjunctiva, 300
 of eyelid, 279
 of orbit, 726
 Lippincott's test for binocular vision,
 691
 Lippitudo, 213
 ulcerosa, 212
 Liquor potassa, 286
 Lithemia, 353
 Lithiasis conjunctivae, 292
 Lithium bromid, 532
 iodid, 414
 Liver, diseases of, 568
 sarcoma of, from choroidal sar-
 coma, 454
 Locomotor ataxia, 76, 603, 666, 671

- Löffler bacillus. See *Klebs-Löffler bacillus*.
- Loring ophthalmoscope, 112, 113
- Lunar caustic, 259
- Lupus, 306
 of conjunctiva, 304
 of cornea, 352
 of orbit, 728
 vulgaris of eyelid, 224
- Lymphangiectasis of conjunctiva, 298
- Lymphangioma of caruncle, 307
 of conjunctiva, 299
 of orbit, 726
- Lymphoma of conjunctiva, 290
 of iris, 402
 of orbit, 726
- Lymphosarcoma of caruncle, 308
- Lymph-space theory of papillitis, 596
- MACULA lutea, 47, **128**, 138, 330
 appearance of, 129
 black spot of, 128, 169
 cherry-red spot of, 571
 color of, 130
 halo of, 129
 holes in, 577, 583
 in retinal embolism, 571
 perforation of, traumatic, 576,
 577, 583
 symmetric changes in, 582
 vessels of, 129
 whitish ring of, 129
- Macular arteries, 125
 fasciculus, 633
 reflex, 129
 veins, 125
- Madarosis, 213
- Maddox obtuse-angled prism, 91
 rod test, 89, 91, 93
- Maebius sign, 731
- Magnet of Haab, 376, 403, 519, **788**
- Malaria, 321, 341, 348, 507, 523, 568,
 593, 620, 692
- Male fern, amblyopia from, 621
- Malignant edema of eyelid, 206
- Malingering, 625
 binocular, 626
- Manifest deviation of eye muscles, 85
- Manz's theory of papillitis, 596
- Mariotte's blind spot, 106
- Massage of cornea, 334
 of eyeball, 511
 in embolism, 574
 in glaucoma, 485
 vibratory, 334
- McKensie Davidson's method with
 X-rays, 374
- McReynolds' operation for pterygium,
 765
- Measles, 213, 240, 268, 271, 310, 320,
 335, 593, 711
- Media, transparent, location of opaci-
 ties in, 122
- Medullated fibers of optic nerve, 584
- Megalocornea, 356
- Megalopsia, 628
- Megaloophthalmos, 363, 717
- Meibomian cyst, 219. See also *Chalazion*.
 gland, 219, 292
- Melancholia, 171, 697
- Melanocarcinoma of conjunctiva, 302
- Melanoma of choroid, 453
 of conjunctiva, 302
 of iris, 402
- Melanosarcoma of choroid, 450
- Melanosis of cornea, congenital, 364
 sclerae, 378
- Meningitis, 335, 449, 450, 502, **593**,
 631, 666, 667, 691, 722
 cerebrospinal, 449, **593**
 ophthalmitis and, 521
 simple, 593
 traumatic, 593
 tubercular, 593
- Meningococcus, 521
- Menstrual disorders, 355, 366, 367,
 524, 547, 568, 593, 603,
 607
- Mercury, 270, 346, 392, 414, 416, 427,
 429, 436, 441, 463, 540,
 594, 606, 608, 811
 amblyopia from, 621
 bichlorid, 247, 248, 264, 266, 270,
 276, 285, 305, 323, 324,
 328, 340, 347, 358, 369,
 370, 414, 429, 441, 449,
 525, 553, 565, 568, 713,
 732, 798, 800, 804, 809,
 810, 812, 818, 828
 chlorid, 605, 738, 740
 cyanid, 246, 248, 259, 285, 287, 323,
 324, 328, 346, 393, 396,
 414, 441, 566, 810
 in iritis, 392
- Meridians, converging, 645
 diverging, 645
 of eye, 176, 177
 vertical, 643
 abnormal positions of, 645
- Metal spoon, 799
- Metallic foreign bodies, removal of,
 375, **788**
- Metamorphopsia, 539
 binocular, 691
 in retinal detachment, 563
 in retinitis, 539
- Meter angle, 21, 51, 52

- Meter angle, centrad and, relations of,
21, 52
prism-diopters and, relations of,
21
- Methyl-alcohol amblyopia, 621, **623**
- Methyl-atropin, 151
- Meynert's fibers, 363
- Microphthalmos, 363, 504, 615, 702,
717
- Micropsia, 628
in retinitis, 539
- Microscope, corneal, 62
- Microsporon furfur, 278
- Migraine, 205, 532
ophthalmic, glaucoma and, 482
ophthalmoplegic, 667
- Miliary tubercles of choroid, 457
of iris, 400
- Military conjunctivitis, 292
ophthalmia, 276. See also *Con-
junctivitis, granular.*
- Milium, 234
- Miner's nystagmus, 702
- Minimum stimulus, 79
- Mirror, 109
catoptric power of, 110
concave, 109, 110
convex, 109, 111
corneal, 111
plane, 109
- Molluscum contagiosum, 234
fibrosum of eyelid, 218
sebaceum, 234
- Monochromatic vision, 81
- Mooren's ulcer of cornea, 320
- Morax-Axenfeld bacillus, conjunctiv-
itis from, 244
- Morgagnian cataract, 500
- Morgagni's spheres, 500
- Morphin, 449, 484, 808, 816
- Morton's implantation operation, 787
- Motais' operation for ptosis, 750
- Mucocele, 708
of ethmoid, 733
of frontal sinus, 732
of lacrimal gland, 708
- Mules' operation, 786
- Müller-Kuhnt operation for ectopion,
759
- Mumps, 673, 704
- Muscae volitantes, **525**, 526
- Mycotic keratitis, 318
- Mydriasis, 382, 503
alternating, 76
drug, 73
irritation, 72
medicinal, 73
one-sided, 76
paralytic, 72
- Mydriasis, spastic, 72
springing, 76
traumatic, 403
- Mydriatic nerves, 68
test in glaucoma, 487
tract, 69
- Mydriatics, dilatation of pupil from, 72
reaction to, in cataract, 510
use of, 148
- Mydrol, 151
- Myelitis, 593, 603, 607
- Myodesopsia, 525
- Myoma of ciliary body, 418
of iris, 402
- Myopia, 24, 108, 120, 132, 139, 153,
162, 444, 446, 507, 526,
677, 688
age and, 168
angle gamma in, 167
astigmatism in, 166, 169, 183
atropic spots in, 446
atropin in, 172
axial, 163
black spot of macula in, 169
causes, 162
ciliary body, 169
congenital, 163
conus in, 167
correction of, 169
curvature, 163
definition, 162
degree of, 171
determination of, 169
diameter of orbit in, 164
divergent strabismus in, 166, 675
elongation of eyeball in, 164, 166
far-point in, 163, 170
from corneal opacities, 103
from scleroticocochoroiditis, 164, 165
glasses for, 173
hereditary, 164
in diabetes, 104
lengthening of eye from, 133
light-sense in, 166
malignant, 166, 168, 516, 564
near-point in, 169
operation for, 172
ophthalmoscopic appearances in,
167
pernicious, 166, 168
phakolysis in, 172
position of lens for, 174
posterior staphyloma and, 168
prevalence of, 163
prodromal, 496
progressive, 165, 169
prophylaxis for, 171
reading-glasses for, 193
removal of lens in, 172

- Myopia, retinal image in, 40
 school hygiene and, 172
 semiatrophic spots in, 446
 shortening of eye from, 133
 skiascopy in, 143
 strabismus in, divergent, 166
 strength of eyes in, 167
 symptoms, 166
 tenotomy of external rectus in, 172
 transient, 385
 treatment, 171
 varieties, 162
 with esophoria, 175
 with glaucoma, 492
 Myopic crescent, 167
 Myosarcoma of ciliary body, 418
 Myosis, 71, 73, 153, 162, 382, 383
 irritation, 73
 of cerebral origin, 73
 of spinal origin, 73
 paralytic, 73, 74
 spastic, 73
 spinal, 74
 traumatic, 73
 Myotic nerves, 68
 tract, 69, 70
 Myotonic pupil movement, 75
 Myxedema, 593
 Myxoma of cornea, 361
- NÆVUS pigmentosus of conjunctiva, 299
 Naphthalin cataract, 502
 Nasal arteries, 125
 catarrh, 213, 240
 duct, anomalies of, 708
 diseases of, cause, 710
 treatment, 712
 obstruction of, 710
 veins, 125
 Nasopharynx, diseases of, 711
 Near-point, 44, 45, 46, 84, 96
 of convergence, 53, 89
 Near-sightedness, 153, 162. See also *Myopia*.
 Nebula, 330
 Necrosis corneæ, 335
 of orbit, 719
 Needle, knife, 792
 Knapp's, 815
 lance-headed, 792
 operation for cataract, 792
 paracentesis, 771
 stop, Bowman's, 792
 tattooing, 773
 Neglected eyes, 677
 Nephritis, 207, 510, 549, 550, 560
 chronic, retinal vessels and, 569
 retinitis in, 548
 Nephritis, scarlatinal, 550
 Nerve, optic. See *Optic nerve*.
 Nerve-fiber layer of retina, 632
 Nerve-head. See *Optic nerve, head* of.
 Nerves, mydriatic, 69
 myotic, 69
 Nervous diseases, dilatation of pupil in, 72
 Neuralgia, 475, 534
 supra-orbital, 322
 Neurectomy for sympathetic ophthalmitis, 428
 opticociliary, 788
 Neuritis, descending, 590, 595
 glaucoma and, 480
 optic, 587. See also *Optic neuritis*.
 retrobulbar, 606. See also *Optic neuritis, orbital*.
 Neuro-epithelioma of ciliary body, 418
 of retina, 579
 Neuro-epithelium layer of retina, 632
 Neuroma of eyelid, 219
 Neuroretinitis, 387, 549, 552, 590
 Neurosis, reflex, 697
 sympathetic, 419
 traumatic, 629
 Neurotomy, opticociliary, 490, 788
 Neurotonic convergence reaction, 75
 Navi of iris, 382, 402
 of orbit, 728. See also *Angioma*.
 Nicotin, ophthalmoplegia from, 671
 Night-blindness, 295, 559, 626
 functional, 626
 in retinitis pigmentosa, 559
 Night-terrors, 180, 697
 Nitrate of amyl, 622
 of silver, 239, 246, 247, 248, 255, 256, 257, 262, 264, 266, 267, 285, 291, 323, 325, 606, 714, 727
 amblyopia from, 64
 argyrosis from, 308
 Nitric acid, 325
 Nitrite of amyl, 533, 574, 611
 Nitrobenzol, 609
 amblyopia from, 621
 Nitroglycerin, 488, 605, 606
 in optic-nerve atrophy, 606
 Nodal point, 39, 40
 Noduli corneæ, 349
 Noma of eyelids, 206
 Nose-glasses, 201
 Nosophen, 313, 329
 Nuclear layer of retina, external, 632
 palsy, acute, 670
 chronic, 670
 Numbering of prisms, 20
 Nux vomica, 512, 536, 611, 669, 697

- Nyctalopia, 626, 627
 acute essential, 627
 chronic, 627
 retinitis, 627
 Nystagmus, 558, 615, **702**
 acquired, 702
 congenital, 702
 miner's, 702
 nervous diseases and, 702
 treatment, 703
- OBLIQUE illumination, 61, 122
 in cataract, 498
 muscles, insufficiency of, 92, 93.
 See also *Cyclophoria*.
 Obtuse-angled prism test for ocular
 muscles, 91
 Occipital lobe, 633
 Occlusion treatment in concomitant
 squint, 683
 Ocular mask, Ring's, 804, 805
 muscles, anatomy of, 641
 associated paralysis of, 672
 balance of, 644
 abnormal, 691. See also *Heterophoria*.
 tests for, 85
 cobalt test for, 92
 cover test for, 87
 deviation of, 85, 88
 disparity in, strabismus from, 675
 equilibrium test for, 88
 external, paralysis of, 652. See
 also *Strabismus, paralytic*.
 horizontal deviation of, 93
 insufficiency of, 86. See also
 Heterophoria.
 internal, paralysis of, 673
 Jackson's test for, 89
 latent deviation of, 85
 lateral deviation of, 88
 Maddox rod test for, 89, 91
 manifest deviation of, 85
 obtuse-angled prism test for, 91
 operation for shortening tendons
 of, 825
 operations upon, 817
 parallax test for, 87
 paralysis of, associated, 672
 causes, 665
 conjugate lateral, 672
 Duane's diagnostic table, 664
 electricity in, 670
 frequency, 669
 prognosis, 669
 tenotomy in, 670
 treatment, 669
 physiologic action of, 641
- Ocular muscles, prism tests for, 87
 rod test for, 89, 93
 screen test for, 87
 testing of, 87
 vertical deviation of, 95
 von Graefe's test for, 88
 Oculomotor nerve, 68, 641, 642
 paralysis, 210, 228, 661
 recurrent, 667
 Oculo-orbital fascia, inflammation of,
 723
 Oil of wintergreen, amblyopia from,
 621
 Oliver's implantation operation, 787
 Opacities, corneal, after cataract ex-
 traction, 812
 grill-like, 351
 myopia from, 163
 primary, 353
 in cataract, 499, 812
 in retinitis pigmentosa, 558
 in transparent media, 122
 in vitreous, 122, 436, 522. See also
 Vitreous opacities.
- Operations, 738
 preparations for, 738
 Ophthalmia. See also *Conjunctivitis*.
 electric, 628
 follicular, 274
 military, 276. See also *Conjunctivitis, granular*.
 neonatorum. See *Conjunctivitis neonatorum*.
 nodosa, 294
 phlyctenular, 270
 purulent, 260
 pustular, 271
 scrofulous, 270
 sympathetic. See *Ophthalmitis, sympathetic*.
 tarsi, 212
 Ophthalmic artery, aneurysm of,
 729
 migraine, 482
 nerve, 69
 vein, obstruction of, 729
 Ophthalmitis, 210, 521
 destructive, 447, 449
 metastatic, 448, 449, 546
 migratory, 425
 sympathetic, 354, 359, 418, **420**, 528,
 787
 causes, 418
 ciliary-nerve theory, 425
 Critchett's operation for, 429
 cystotoxin theory, 426
 drugs in, 429
 enucleation to prevent, 427, 428
 evisceration for, 428

- Ophthalmitis, sympathetic, from cyclitis, 408
 from uveitis, 424
 giant-cells in, 425
 incubation period, 423
 infection theory, 425
 inflammations causing, 424, 425
 iridectomy for, 428, 429
 iridotomy for, 429
 metastasis theory, 422, 426
 migration theory, 425
 neurectomy for, 428
 operation for, 427, 429
 parasitic theory, 426
 pathogenesis, 425
 pathology, 423
 prognosis, 430
 prophylaxis, 427
 sclerotomy for, 428
 symptoms, 422
 treatment, 427
- Ophthalmoblennorrhea of young girls, 259
- Ophthalmodynamometer, 96
- Ophthalmomalacia, 460. See also *Phthisis bulbi*.
- Ophthalmometer, 139
 Javal-Schiötz, 139, 831
 use of, 831
- Ophthalmometry, 139, **831**
- Ophthalmoplegia, 670
 acute, 670
 chronic, 670, 671
 external, 670, 718
 internal, 670
 migraine, 667
 total, 670
 transient bilateral, 671
 treatment, 672
- Ophthalmoplegic migraine, 667
- Ophthalmoscope, 109, **112**. See also *Ophthalmoscopy*.
 electric, 113
 Loring, 112, 113
 methods of using, 113, 116, 119, 135
 refraction, 112
- Ophthalmoscopic changes in exophthalmos, 731
- Ophthalmoscopy, 109, **119**
 astigmatism ascertained by, 134, 139
 correction of hyperopia with, 160
 determination of refraction by, 131, 132, 138, 139
 direct method, 113, 119
 astigmatism estimation by, 134
 image in, 115, 116
 position of patient, 119
 in cataract detection, 497
- Ophthalmoscopy, indirect method, 116, 135
 astigmatism estimation by, 139
 details seen by, 137
 differentiation of objects, 138
 estimation of refraction by, 138
 field in, 137
 image in, 117, 118, 137
- Opium, 308, 449, 609, 810
- Optic axis, 47
 canal, fracture of, 619
 centers, primary, 633
 chiasm, 70, 632
 nerve, 70, 123, 632
 anemia of, 586
 anomalies of, 126
 congenital, 584
 of head of 585
 atrophy of, 210, 503, **597**, 611, 621
 causes, 602
 choroiditic, 598, 599, 602, 603
 consecutive, 597, 599, 602
 course, 605
 diagnosis, 604
 dilatation of pupil in, 72
 embolic, 603
 eye-ground in, 599
 field of vision in, 600, 601
 from skull deformity, 603
 galvanism in, 606
 glaucoma and, 483
 gray, 601, 603
 hereditary, 603
 scotoma with, 631
 homeochronous hereditary, 604
 light-sense in, 600
 nerve-head in, 598
 neuritic, 598, 599, 602
 pathology, 604
 postpapillitic, 598, 602, 603
 primary, 597, 601, 603
 prognosis, 605
 progressive, 601
 scotoma with, 631
 pupil in, 601
 radium in, 606
 retinal, 598, 599, 602, 603
 Röntgen rays in, 606
 scleral ring in, 598
 secondary, 597, 602, 603, 604
 spinal, 601
 stationary, with scotoma, 631
 sympathetic, 421
 symptoms, 598
 tabetic, 601
 thrombotic, 603
 treatment, 605
 varieties, 601
 vessel changes in, 599

Optic nerve, atrophy of, vision in, 599
 visual field in, 600, 601
 with excavation, 475
 central opening of, 125
 white patch of, 124
 choroiditic atrophy of, 598, 599,
 602, 603
 coloboma of sheath of, 584
 congenital anomalies of, 584
 congestion of, 585
 consecutive atrophy of, 597, 599,
 602
 degeneration of papillomacular
 bundle of, 609
 diseases of, 584
 Drusen in, 613
 engorgement edema of, 597
 fibers of, medullated, 584
 opaque, 584
 pigmentation of, 585
 gray atrophy of, 601, 603
 degeneration of, 603
 head of, 632
 anemia of, 586
 congestion of, 585
 gray-red, 598
 hyperemia of, 585
 hyperopic, 586
 in atrophy, 598
 in glaucoma, 463
 in papillitis, 587
 irregularities in, 585
 tissue shreds on, 585
 hemorrhage into sheath of, 573
 hereditary atrophy of, 603, 631
 homeochronous hereditary atro-
 phy of, 604
 hyaline bodies in, 613
 in head of, 613
 hyperemia of, 586
 in embolism of central retinal
 artery, 571
 injury of, 611
 light-spot of, 123
 medullated fibers of, 584
 opaque fibers of, 510
 papillomacular bundle of, 609
 perivascular lymph-channels in,
 476, 478
 physiologic excavations in, 124,
 133
 variations, 126
 pigmentation of fibers of, 585
 post papillitic atrophy of, 598,
 602, 603
 primary atrophy of, 597, 601,
 603
 progressive atrophy of, 601
 with scotoma, 631

Optic nerve, resection of, 428
 retinitic atrophy of, 598, 599,
 602, 603
 secondary atrophy of, 597, 602,
 603, 604
 rings of, 124
 sheath of, coloboma of, 584
 dilatation of, 597
 stationary atrophy of, with sco-
 toma, 631
 tumors of, 611, 612
 neuritis, 343, 503, 549, **587**, 590,
 595, 621, 606, 630, 719,
 721, 734
 causes, 592
 complications, 591
 course, 591
 diagnosis, 590
 engorgement edema and, 597
 external appearances, 589
 field of vision in, 589
 forms of, 590
 from brain disease, 593
 tumor, 592
 simulating retinitic albumin-
 uria, 595
 from cord disease, 593
 from general diseases, 593
 from general infection, 593
 from meningitis, 593
 from nasal disease, 594
 from skull deformities, 593
 from toxic agents, 593
 hemorrhages in, 588
 infectious, 593
 inflammatory, 597
 theory of, 596
 interstitial, 630
 intra-ocular, 587
 light-sense in, 589
 lymph-space theory, 596
 mechanism of, 595
 nerve-head in, 587
 orbital, **606**, 627
 acute, 606
 chronic, 608
 treatment, 611
 facial palsy and, 607
 idiopathic, 607
 symptomatic, 607
 pathology, 597
 prognosis, 592
 retrobulbar, 606
 acute, 606
 chronic, 608
 scotoma with, 631
 second attacks, 592
 significance, 595
 spurious, 586

- Optic neuritis, sympathetic, 422
 symptoms, 587, 591
 tower skull and, 594
 treatment, 594
 vessel changes in, 587
 vision in, 588, 589
 with dropping of fluid from nose, 594
 with scotoma, 631
 radiations, 633
 thalamus, pulvinar of, 633
 tract, 632, 633
 Optical center of lens, 28, 199, 201
 principles, general, 17
 Opticociliary neurectomy, 788
 neurotomy, 490, 788
 vessels, 128
 Optometer, 140
 Optometry, 140
 Optotypes, Landolt's, 78
 Orbicularis, cramp of, 227
 pupillary reaction, 68
 Orbit, abscess of, 734
 aneurysm by anastomosis in, 729
 angioma of, 726
 anomalies of, congenital, 717
 blood cysts of, 727
 carcinoma of, 726
 caries of, 719
 cellulitis of, 298, 665, 721
 in tenotomy, 819
 treatment, 723
 cephaloceles of, 727
 congenital anomalies of, 717
 contents of, extirpation of, 790
 cysts of, 717, 726, 727
 dermoid cyst of, 727
 diameter of, in myopia, 165
 diseases of, 72, 595, 717, 718
 echinococcus cyst of, 727
 encephalocele of, 728
 enchondroma of, 726
 endothelioma of, 726
 epithelioma of, 728
 exenteration of, 790
 exostoses of, 727
 extirpation of contents of, 790
 extravasation cyst of, 727
 fibroma of, 726
 fistula of, 734
 foreign bodies in, 736
 fracture of, 665, 667
 hematoma of, 727
 hemorrhage in, 736
 injuries of, 736
 lipoma of, 726
 lupus of, 728
 lymphangioma of, 726
 lymphoma of, 726
 Orbit, mucous cyst of, 727
 necrosis of, 719
 nevi of, 728
 osteoma of, 727, 728
 periosteum of, thickening of, 727
 periostitis of, 233, 665, 667, 718
 phlegmon of, 721
 polypi of, 728
 sarcoma of, 726, 727
 traumatic, 726
 sponge-grafting into, 787
 tumors of, 229, 614, 665, 724, 790
 originating in bony wall, 727
 in cavities, 728
 in cranial cavity, 729
 in periosteum, 727
 in tissue, 726
 in vascular disease in cavity, 729
 prognosis, 724
 removal of, 790
 Krönlein's operation for, 791
 symptoms, 724
 treatment, 724
 vascular protrusion of, 729
 veins of, phlebitis of, 722
 Orbital disease, symptoms of, 717
 palsies, 665
 veins, phlebitis of, 722
 thrombosis of, 448
 Orbitopalpebral cyst, 717
 Orthophoria, 86, 692, 697
 Orthoptic exercises in heterophoria, 701
 training in strabismus, 683
 treatment of concomitant squint, 683
 Osmic acid, amblyopia from, 621
 Osteoma of conjunctiva, 300
 of ethmoid, 727
 of frontal sinus, 727, 732
 of orbit, 727, 728
 of sclera, 371
 of sphenoid sinus, 734
 Oversightedness, 153. See also *Hyperopia*.
 Oxid of mercury, 287, 312, 323, 340, 347, 349, 359, 366
 Oxycyanid of mercury, 247, 263
 Oyster-shuckers' keratitis, 358
 Ozena bacillus, 318
 PACHYMENINGITIS, 593
 Pagenstecher's salve. See *Yellow oxid of mercury*.
 subcutaneous thread operation for ptosis, 752
 Pain-reaction of pupil, 67

- Palpebral gland, extirpation of, 716
 portion of lacrimal gland, extirpation of, 830
 reflex, 60, 68, 75
 Panas' fluid, 246
 operation for ptosis, 748
 tenotomy, 819
 Pannus, 62, 283, 339
 phlyctenular, 311
 Panophthalmitis, 252, 307, 333, 339,
 359, 419, 447, **449**
 bacilli, 449
 embolic, 546
 enucleation in, 440
 evisceration in, 785
 primary, 546
 Papilla. See *Optic nerve*.
 Papillary trachoma, 279
 Papillitis, 587. See also *Optic neuritis*.
 Papilloma of caruncle, 307
 of ciliary border, 219
 of cornea, 361
 of eyelid, 216
 of iris, 382
 Papillomacular bundle, 633
 degeneration of, 578
 fibers, 609, 610
 Papilloretinitis, 548
 sympathetic, 421
 Paracentesis corneæ, 263, 323, 398,
771, 793
 in uveitis, 415
 needle, 771
 Paraffin spheres in Tenon's capsule,
 787
 Parafolliculitis, 213
 Parallax test, 87, 464
 for ocular muscles, 87
 Parallel rays, 24
 Paralysis, acute nuclear, 670
 agitans, 603
 basal, 666
 chronic nuclear, 670, 671
 congenital, 667
 conjugate lateral, 672
 convergence, 693
 divergence, 668
 oculomotor, 661
 recurrent, 667
 of ciliary muscle, 673
 of external ocular muscles, 652
 rectus, 655
 diagnosis 662
 frequency, 669
 of inferior oblique, 653
 diagnosis, 663
 frequency, 669
 rectus, 659, 660
 diagnosis, 663
 56
 Paralysis of inferior rectus, frequency,
 666
 of internal rectus, 656
 diagnosis, 662
 frequency, 669
 of ocular muscles. See *Ocular
 muscles*.
 of sphincter of iris, 673
 of superior oblique, 660
 diagnosis, 663
 frequency, 669
 rectus, 657
 diagnosis, 663
 frequency, 669
 orbital, 665
 rheumatic, 666
 Parietic dementia, 76, 666, 671
 Parinaud's conjunctivitis, 290
 Patient, examination of, 55
 Pemphigus, 229, 295
 of conjunctiva, 305
 Pencil, 116
 Perception, limit of, 40
 Peribulbar epithelioma, 301
 Pericorneal injection, 383
 Perimeter, 99
 electric light, 100
 for measuring squint, 680
 hand, 100
 self-registering, 100
 Periosteum of orbit, thickening of, 727
 Periostitis of orbit, 718
 Perithelioma of choroid, 452
 Peritomy, 290, 313, 340
 Perivascularitis, 544, **568**, 569
 Permanganate of potassium, 259, 262,
 286, 313, 713, 798
 Peronin, 744
 Peroxid of hydrogen, 246, 715
 in powder-burns, 237
 Persistent hyaloid artery, 529
 pupillary membrane, 379
 Pfeiffer's capsulated bacillus, 318
 Phakolytic in myopia, 172
 Phlebitis of orbital veins, 722
 Phlegmon of eyelids, 206
 of orbit, 721
 Phlyctæna pallida, 272
 Phlyctenular conjunctivitis, 270
 keratitis, 309
 kerato-conjunctivitis, 309
 pannus, 311
 Photometer, Stevens', 91
 Phosphates, 720
 Phosphorus, 606
 Photometer, 79
 Photometric types, 79
 Photophobia, 316, 321, 322, 323, 339,
 385, 496, 539

- Phthiriasis, 215
 Phthisis bulbi, 412, 460
 essential, 460
 from choroiditis, 447
 from cyclitis, 408
 Physiologic cup, 124, 126
 excavations of optic nerve, 124
 salt solution, 414, 441, 513, 566, 621,
 740, 793, 798, 807, 808
 injections into vitreous, 807
 subconjunctival injections of,
 771
 Pigment heaping, 434
 Pigmentation of sclera, 378
 Pilocarpin, 258, 324, 366, 369, 414,
 429, 441, 485, 525, 527,
 540, 548, 565, 568, 594,
 608, 624
 diaphoresis, 366, 369, 441
 in iritis, 396
 hydrochlorate, 484
 in glaucoma, 484, 485
 in scleritis, 366, 369
 Pimple ulcer of cornea, 314
 Pince-ciseaux of de Wecker, 779
 Pinguecula, 297
 Pink eye, 242
 Placido's disc, 59
 Plane mirror, 109
 Planoconcave lens, 34
 Planoconvex lens, 34
 Pneumococcus, 243, 248, 267, 318
 conjunctivitis, 243
 in corneal ulcers, 318
 serum, 328
 Pneumonia, 338
 Point of reversal, 141, 143
 Poles of eye, 176
 Polio-encephalitis, 671
 Polycoria, 379
 Polyneuritis, 593
 Polyopia, 496
 Polypi of antrum, 735
 of orbit, 728
 of punctata lachrymalia, 707
 of sphenoid sinus, 734
 Porus opticus, 125
 Posterior staphyloma, 585
 Potassium bromid, 434, 512, 540, 628
 chlorate, amblyopia from, 621
 iodid, 346, 366, 369, 393, 396, 414,
 417, 441, 512, 525, 527,
 540, 548, 557, 568, 606,
 611, 624, 669, 672, 723,
 729, 810, 811
 permanganate, 259, 262, 286, 313,
 713, 798
 Pregnancy, 550
 Prelacrimal sac, abscess, 709
 Prentice's method of numbering
 prisms, 20
 Presbyopia, 47, 189, 238
 age and, 190
 bifocal lenses in, 197
 causes, 189
 correction of, 190
 glasses in, 190
 near point in, 191
 premature, from diabetes, 620
 reading-glasses in, 192
 Priestley Smith's enucleation method,
 782
 keratometer, 60, 64
 test for malingering, 626
 theory of strabismus, 678
 Primary deviation, 653
 in paralytic squint, 653
 position of eyes, 642
 visual ganglia, 633
 Prince's method of advancement, 824
 Prism-convergence, 89
 Prism-diopters, 20, 21
 centrad and, relative values of, 21
 meter angle and, relations of, 21
 Prism-divergence, 89, 90
 Prismosphere, 700
 Prisms, 10
 adverse, 698
 angle of deviation of, 19
 apex of, 19
 base of, 19
 deviation produced by, 20
 exercises with, 689, 698
 handicap, 699
 Herschel, 91
 in heterophoria, 698, 699
 numbering of, 20
 overcoming, 648
 prescription of, in heterophoria, 699
 refracting angle of, 19
 refraction through, 19
 relieving, 698
 revolving, 91
 rotary, Risley's, 90, 91
 spheric lens with, deviating effect,
 700
 testing with, in heterophoria, 87
 Prism-test for ocular muscles, 87
 Probe and spatula, 775
 in lacrimal disease, 713, 715
 lacrimal, 827
 introduction of, 826
 Proptometer, 108
 Proptosis, 107, 717. See also *Exophthalmos*.
 Protargol, 246, 247, 248, 255, 257, 258,
 262, 266, 267, 274, 286,
 323, 324, 713, 714

- Protargol, argyrosis from, 308
 Protodid of mercury, 414
 Protractor, 199
 Pseudochorea, 180
 Pseudocoloboma, 381
 Pseudoglioma, 447, 521, 581
 Pseudo-isochromatic plates of Stilling
 for testing color-blind-
 ness, 83
 Pseudoneuritis, 586
 Pseudopterygium, 297, 320
 Pseudotuberculosis of conjunctiva,
 294
 Psoriasis, 306,
 Psorophthalmia, 212
 Pterygium, 296
 congenital, 238
 excision of, 765
 keloid formation after removal of,
 766
 McReynolds' operation for, 765
 operations for, 765
 recurrent, 766
 transplantation of, 765
 Ptomain-poisoning, 666, 671
 Ptosis, 228, 625
 congenital, 204
 lipomatosis, 219
 operations for, 748
 partial, 460
 sympathetic, 74
 unilateral, 228
 Puerperal sepsis, 448
 Pulsating exophthalmos, 729
 Pulsation in retinal blood-vessels, 126
 Pulsatory locomotion, 126
 Pulvinar of thalamus, 633
 Puncta lachrymalia, anomalies of, 707
 malposition of, 707
 stenosis of, 707
 Punctum proximum, 44, 45, 46, 84, 96
 remotum, 44, 45, 84
 Pupil, 63, 476
 accommodation-reaction of, 66, 70
 age and, 63
 Argyll-Robertson, 74, 75
 associated action of, 66, 70
 cerebral cortex reflex of, 67, 71
 color of iris and, 63
 consensual light-reflex of, 70
 contraction of, 71, 73
 convergence action of, 66, 70
 anomalies of, 75
 dilatation of, 71, 72
 paradoxic, 76
 reflexes of, 68
 direct light reflex of, 65, 70
 exclusion of, 386
 Gifford-Galassi reflex of, 68
 Pupil, Haab's reflex of, 67, 71
 imagination reflex of, 68
 immobility of, reflex, 74
 in atrophy of optic nerve, 601
 in cataract, 496
 in glaucoma, 462
 in hemianopsia, 639
 indirect light reflex of, 66, 70
 inequality of, varying, 76
 lid-closure reflex of, 68
 light-reflex of, 71
 consensual, 66
 direct, 65, 70
 indirect, 66, 70
 measurement of, 64
 myotonic movement of, 75
 occlusion of, 386, 816
 orbicularis reaction of, 68
 pain-reaction of, 67, 70, 72
 palpebral reflex of, 68, 75
 position of, 64
 reflex immobility of, 74
 relaxation-reflexes of, 68
 retinal adaptation to light and,
 64
 seclusion of, 386
 sensory reflex of, 67, 70, 72
 sex and, 63
 size of, 63, 65
 skin-reflex of, 67, 70, 72
 special reaction of, 76
 unequal, 76
 varying inequality of, 76
 Westphal-Piltz reaction of, 68
 width of, 63, 64
 Pupil-dilating fibers, 71
 Pupillary dilatation, paradoxic, 76
 inaction, hemiopic, 76
 membrane, 506
 persistent, 379, 615
 movements, 65
 muscles, 68
 phenomena, 76
 reaction, hemianopic, 640
 hemiopic, 640
 paradoxic, 76
 rigidity, 72
 Pupillo-constrictor fibers, 70
 path, 70
 Pupillo-dilating fibers, 69
 Pupillometer, 64
 simple, 65
 Pupil-reactions, 65
 Pupil-reflex tract, 70
 Pupil-reflexes, 65
 cerebral cortex, 67, 71
 dilatation, 68
 explanation of, 68
 Gifford-Galassi, 68

- Pupil-reflexes, Haab's, 67, 71
 imagination, 68
 lid-closure, 68
 light, 65, 66, 70, 71
 pain, 67, 70, 72
 palpebral, 68, 75
 relaxation, 68
 sensory, 67, 70, 72
 skin, 67, 70, 72
 Westphal-Piltz, 68
 Purpura, 568
 Pyemia, 448, 568
 Pyoktanin, 223, 329, 714
 Pyramidal cataract, 252
- QUININ, 270, 272, 313, 338, 449, 533, 627, 714, 723, 810
 amaurosis from, 621
- RABBIT'S conjunctiva, transplantation of, 306, 767
 cornea, transplantation of, 335
 Rachitis, 341, 502
 Radian, 20
 Radium in optic atrophy, 606
 in uveitis, 415
 Ramsay's modification of Worth's amblyoscope, 686
- Rays, 22
 axial, 116
 convergent, 24
 divergence of, 22, 24
 of light, 17
 parallel, 24
 significance of kinds of, 24
- Readjustment in convergent squint, 821
 in divergent squint, 821
- Reclination for cataract, 701
- Rectus, external. See *External rectus*.
- Red vision, 628
 Red-blindness, 81, 82, 616
 Red-green blindness, 616
 Reflection, 109
- Refraction, 17
 abnormal, 152
 angle of, 19
 determination of, by indirect method, 138
 by ophthalmoscope, 131, 132, 138, 139
 errors of, vitreous opacities from, 523
 index of, 18
 normal, 152
 skiascopy for, 140. See also *Skiascopy*.
 striæ of, 497
 through prism, 19
- Refraction-ophthalmoscope, 112
- Refractometer, 140
 Reid ophthalmometer, 140
 Relapsing fever, 593
 Relative accommodation, 54, 84
 Relaxation-reflex of pupil, 68
 Relieving prism, 698
 Retention-cyst of ethmoid, 733
 of eyelid, 235
- Retina, 128
 acuity of vision of periphery of, 104
 adaptation of, 64, 105
 anemia of, 532
 anesthesia of, 534, 629
 traumatic, 576, 629
 treatment, 536
 aneurysms in, 570
 angioid streaks in, 570
 apoplexy of, 566. See also *Retina, hemorrhages in*.
 arteries of, 124, 127
 atrophy of, 537
 gyrate, 557
 in retinitis, 538, 540
 macular, 582
 blood-vessels of, 124, 127
 capillary congestion in, 531
 central artery of, embolism of, 570.
 See also *Retina, embolism of central artery of*.
 vein of, thrombosis of, 575
 changes in, from electric light, 578
 from sunlight, 578
 color of, 128
 congestion of, 156
 capillary, 531, 533
 corresponding points of, 647
 cysticercus of, 564, 582
 degeneration of ganglion-cells of, 582, 604, 610, 620, 623
 detachment of, 122, 172, 454, 455, 491, 503, 526, 557, 561, 562, 578
 causes, 564
 color of, 562
 complete, 563
 diagnosis, 565
 field of vision in, 563
 examination for, 122
 iridectomy for, 565
 mechanism of, 564
 metamorphopsia in, 563
 partial, 563
 prognosis, 565
 sclerotomy for, 565
 symptoms, 562
 traumatic, 576, 578
 treatment, 565
 vision in, 563
 diseases of, 532

- Retina, edema of, 540, 576
 fog-like, 571
 embolism of central artery of, 570
 causes, 573
 cilioretinal vessels in, 572,
 573, 574
 diagnosis, 573
 field of vision in, 572
 macula in, 571
 optic nerve in, 571
 prognosis, 574
 symptoms, 571
 treatment, 574
 vision in, 572
 glioma of, 457, 578
 diagnosis, 581
 endophytum, 579
 exophytum, 579
 fungus hematodes in, 580
 prognosis, 581
 recurrence of, 579, 581
 rosettes in, 579
 sarcoma of choroid and, 454
 stages of, 580
 treatment, 582
 gyrate atrophy of, 557
 hemorrhages in, 566
 causes, 567
 prognosis, 568
 subhyaloid, 566
 treatment, 568
 histology of, 632
 hyperemia of, 531
 hyperesthesia of, 533
 in glaucoma, 482
 increased redness of, 531
 irritation of, 533, 544
 ischemia of, 533
 light perception of, 104
 reflex of vessels of, 125
 light-sense of periphery of, 104
 macular atrophy of, 582
 neuro-epithelioma of, 579
 opacity in, in embolism, 571
 periphery of, acuity of vision of, 104
 functions of, 102
 light-sense of, 104
 pigment striæ in, 570
 pigmentary degeneration of, 557.
 See also *Retinitis pig-*
 mentosa.
 pigmentation of, in retinitis, 538
 pulsation of blood-vessels of, 126
 syphilis and, 440
 with choroiditis, 440
 rupture of, traumatic, 576, 578
 sclerosis of, without pigmentation,
 560
 shot-silk, 123
- Retina, snow-bank appearance of,
 548, 553
 spontaneous pulsation of veins of,
 126
 structure of, 632
 subhyaloid hemorrhage of, 566
 symmetric changes in macula of,
 582
 thrombosis of artery of, 574
 of central vein of, 575
 transparency of, in retinitis, 537
 traumatic amblyopia of, 576
 anesthesia of, 576, 629
 edema of, 576
 perforation of macula of, 576
 traumatism of, 576
 undue capillarity of, 531
 veins of, 124, 125, 127
 vessels of, changes in, 568, 569
 distribution of, 127
 walls of vessels of, changes in, 568
 Retinæ commotio, 576
 Retinal artery, central, embolism of,
 570
 end arteries of, 573
 spasm of wall of, 573
 thrombosis of, 574
 images, 50
 in ametropia, 40
 in emmetropia, 40
 in hyperopia, 40
 in myopia, 40
 lid-closure reflex, 60
 pigment striæ, 570
 vein, central, thrombosis of, 575
 vessels, aneurysm of, 570
 diseases of, 401, 563
 *endarteritis of, 543
 intermittent blood stream in, 571
 Retinitis, 523, 525, 564, 581
 acute, 540
 albuminuric, 491, 537, 548
 causes, 550
 complications, 552
 course, 551
 date of occurrence, 550
 degenerative, 549
 diagnosis, 552
 exudative, 549
 forms of, 549
 hemorrhages in, 548, 550
 inflammatory, 549
 neuritic, 550
 of pregnancy, 550, 552
 papillitic, 550
 pathology, 551
 prognosis, 552
 symptoms, 548, 550
 treatment 553

- Retinitis albuminuric, unilateral, 550
atrophy in, 538, 540
blood-vessels in, 538
causes, 536
central punctate, 556
 and striate, 556
 diabetic, 554
 relapsing, 542, 545
choroiditis and, 435
chronic, 540
circinata, 555
circumscribed, 537
complications, 540
course, 540
deep, 541
diabetic, 537, **553**
 central punctate, 554
 exudative, 553
 hemorrhagic, 553
 treatment, 554
diagnosis, 539
diffuse, 537, 540
edema of, 541
electric, 578
exudation areas in, 537
field of vision in, 539
hemorrhages in, 481, 537, 538, **547**
hemorrhagic, 553, 547
leukocythemic, 554
macularis, 545
metamorphopsia in, 539
metastatic, 546
micropsia in, 539
nerve-head in, 538
nyctalopia, 627
of Bright's disease, 548. See also
 Retinitis, albuminuric.
parenchymatous, 537, 540
pathology, 537
photophobia in, 539
pigment in, 538
pigmentosa, 437, 507, 538, 556, **557**,
 561, 630
 atypical, 559
 causes, 500
 course, 561
 diagnosis, 560
 field of vision in, 558
 glaucoma with, 560
 nerve-head in, 558
 night-blindness in, 559
 nystagmus in, 558
 opacities in, 558
 pathology, 560
 pigmentation in, 557
 prognosis, 561
 symptoms, 557
 treatment, 561
 varieties of, 559
- Retinitis pigmentosa, vessel contrac-
tion in, 558
vision in, 558
wainscotted fundus in, 558
primary purulent, 537
prognosis, 540
proliferating, 555
punctata albescens, 556
renal, 537, 548. See also *Retinitis,*
 albuminuric.
secondary, 537
septic, 546
serous, 537, 540
simplex, 540
solar, 578
striata, 557
suppurative, primary, 546
symptoms, 537
syphilitic, 540, **542**, 537
 course, 544
 date of occurrence, 544
 prognosis, 544
 simple, 542, 543
 symptoms, 543
 treatment, 545
transparency in, 537
treatment, 540
types of, 540
varieties of, 536
vision in, 539
visual acuity in, 539
vitreous opacities in, 540
with exudations, 542, 544
with hemorrhages, 542, 544
Retinochoroiditis, 436. See also *Cho-*
 roidoretinitis.
Retinoscopy, 140. See also *Skias-*
 copy.
Retrobulbar neuritis. See *Optic neu-*
 ritis, orbital.
Revolving prism, 91
Rheumatic iritis, 393
palsies, 666
Rheumatism, 341, 348, 366, 367, 393,
 593, 607, 666, 692, 723
Rhinitis, 271, 310, 313
 infectious, 310
Rhizopharynx, diseases of, 534, 732
Ring abscess after cataract extraction,
 810
Ring's ocular mask, 804, 805
Risley's rotary prism, 90, 91
Rod test of heterophoria, 89, 93
Rodent ulcer of eyelid, 221
Rods of retina, 632
Roemer's method of using jequiritol,
 289
Röntgen rays. See *X-rays.*
Rotary prism, Risley's, 90, 91

- SACHS transillumination lamp, 455
 Sæmisch's section, 326, 772
 ulcer of cornea, 317
 Sago-grain granulations, 281
 Salicylate of eserin, 484
 of sodium, 338, 366, 414, 429, 485,
 489, 811
 in glaucoma, 485
 Salicylates, 594, 723
 Salicylic acid, 366, 533, 565, 608, 669,
 714
 amblyopia from, 621
 in iritis, 394
 Salmon patch of Hutchinson, 342
 Salol, 369
 Salt solution, physiologic, 414, 441,
 513, 566, 621, 740, 793,
 798, 807, 808
 Santonin, 606
 Sarcoma of anterior chamber, 405
 of antrum, 735
 of brain, 592
 of caruncle, 307
 of choroid, 450, 491, 564, 581. See
 also *Choroid, sarcoma of*.
 of ciliary body, 417, 455
 of conjunctiva, 299, 302
 of cornea, 361
 of eyelid, 221
 of iris, 401
 of lacrimal gland, 706
 of liver from choroidal sarcoma, 454
 of orbit, 726, 727
 of sclera, 371
 Savage's method for shortening ten-
 dons, 825
 orthoptic exercises, 698
 Scar keratitis, 333
 Scarifier, three-blade, 768
 Scarlet fever, 249, 268, 320, 593, 607,
 711, 722
 Schlemm's canal, 476, 482
 Schmidt's enucleation method, 782
 Schmidt-Rimpler determination of re-
 fraction, 139
 theory of papillitis, 591
 School folliculosis, 275
 Schweigger's hand perimeter, 100
 method of advancement, 824
 test, 679
 Schweinitz's enucleation method, 782
 modification of amblyoscope, 636
 test for binocular vision, 631
 Scissors, enucleation, 781
 iris, 775
 Sclera, abscess of, 371
 blood-vessels of, 58
 brawny infiltration of, 369
 carcinoma of, 371
 congenital pigmentation of,
 378
 cysts of, 371
 diseases of, 365
 enchondroma of, 371
 fibrochondroma of, 371
 fibroma of, 371
 foreign bodies in, 373
 glioma of, 371
 inflammation of, 365
 injuries of, 371
 melanosis of, 378
 operations on, 780
 osteoma of, 371
 perforation of, 371
 in enucleation, 783
 in tenotomy, 820
 pigment spots in, 378
 rupture of, 371, 460
 sarcoma of, 371
 staphyloma of, 370
 stiffened, 461
 tumors of, 371
 ulcers of, 371
 vasomotor dilatation of, 367
 wounds of, 372
 Scleral ring, 124
 in atrophy of optic nerve, 598
 sutures, 372
 Scleritis, 59, 365, 367
 annular, 369
 gummatous, 367
 hyperplastic, 367
 nodular, 367
 scrofulous, 368
 symptoms, 59
 treatment, 369
 Sclerochorioretinitis, intra-uterine, 363
 Sclerokeratitis, 368
 Sclerokerato-iritis, 368
 Sclerophthalmia, 363
 Sclerosing trachoma, 280
 Sclerosis of choroidal vessels, 442
 of corneal margin, 354
 of retina without pigmentation,
 560
 Sclerotic-choroiditis, 164, 436
 anterior, 445
 myopia from, 164, 165
 posterior, 445
 Sclerotome, 780
 Sclerotomy, 419, 489, 574, 780
 anterior, 780
 for retinal detachment, 565
 for sympathetic ophthalmitis, 428
 in glaucoma, 489
 in hydrophthalmos, 356
 internal, 781
 posterior, 415, 780

- Scopolamin, 150, 414
 in iritis, 392
 Scotomas, **105**, 435, 442, 443, 576, 578,
 600, 620, 623, 628, **630**,
 677
 absolute, 105
 central, 105
 color, 105
 detection of, 106
 in choroiditis, 435
 in glaucoma, 468, 469
 in hysteria, 630
 negative, 105
 paracentral, 105
 peripheral, 105
 physiologic, 106
 positive, 105
 relative, 105
 ring, 105, 630
 unilateral, 630
 with central amblyopia, 631
 with optic atrophy, 631
 neuritis, 631
 Screen test for heterophoria, 87, 695
 Scrofula, 266, 341, 366, 367
 Scrofulosis, 310
 Scrofulous ophthalmia, 270
 Scurvy, 568, 627
 Sebaceous cysts of eyelid, 235
 Seborrhœa nigricans, 235
 of eyelid, 211, 234
 of lid-border, 211
 Second sight, 164, 496
 Secondary axes of lens, 29
 deviation, 653, 656, 657, 658, 659,
 660, 661
 position of eyes, 643
 Semiatrophic crescents, 445
 Sensory reflex of pupil, 67, 70, 72
 Serpiginous ulcer of cornea, 317
 Serum treatment of corneal ulcers, 327
 Sexual abuses, 534, 603
 Shadow-test, 140. See also *Skiascopy*.
 Short-sightedness, 153, 162. See also
 Myopia.
 Shot-silk retina, 128
 Sick headaches, 532
 Sideroscopes, 375
 Siderosis bulbi, 378
 conjunctivæ, 308
 Sight, 17. See also *Vision*.
 second, 164, 496
 Silver, 276
 catarrh, 354
 nitrate, 239, 246, 247, 248, 255, 256,
 257, 262, 264, 266, 267,
 285, 291, 323, 325, 606,
 714, 727
 amblyopia from, 621
 Silver nitrate, argyrosis from, 308
 Single vision, 50
 in concomitant strabismus, 678
 Sinuses, diseases of, 665, **732**
 Sixth nerve, 641. See also *Abducens*.
 Skiascopy, 109, **140**
 in astigmatism, 146, 147
 in emmetropia, 145
 in hyperopia, 144, 160
 in irregular astigmatism, 147
 in myopia, 143
 in regular astigmatism, 146
 with concave mirror, 142, 148
 with plane mirror, 142
 Skin grafting, Thiersch's method, 764
 without pedicle, 764
 preparation of, for operation, **238**,
 798
 Skin-reflex of pupil, 67, 70, 72
 Skull deformities, papillitis from, 593
 Slitting canaliculus, 826
 Small-pox, 208, 240, 320, 593, 704, 711
 Snellen's artificial eye, 785
 suture operation for ectropion, 760
 tenotomy, 818
 test for malingering, 626
 test-types, 41
 Snow-blindness, 628
 Sodium bromid, 512, 532
 chlorid, 508, 566, 800, 803
 hypodermic of, 744
 iodid, 414, 434, 512, 525, 527, 548
 saccharinate, 346
 salicylate, 338, 366, 414, 429, 485,
 489, 811
 Solution operation for cataract, 792
 Sounds in lacrimal disease, 713
 Spasm, convergence, 668, 691
 Spasmus nutans, 703
 Spatula and probe, 775
 Spectacles, 198
 adjustment of, 198, 200
 testing of lenses, 198
 treatment of strabismus by, 669, 682
 Spectroscope, 84
 Spectroscopic test for color-blindness,
 84
 Speculum, eye, 774
 Sphenoid sinus, disease of, 607, 734
 empyema of, 734
 hyperostosis of, 734
 osteoma of, 734
 polypi of, 734
 Spheres of Morgagni, 500
 Spheric lenses, 34
 combination with cylindric, 37
 with prism, deviating effect, 700
 Sphincter muscle of, 71
 paralysis, 72, 673

- Sphincter pupillæ, 68
 rupture of, 403, 459
 Spinal disease, 673
 myosis, 74
 Sponge grafting into orbit, 787
 Spongy exudate after cataract extraction, 811
 Spoon, metal, 799
 Squint. See *Strabismus*.
 Staphylococcus, 214, 241, 248, 249,
 267, 268, 271, 310, 318,
 397, 398
 aureus, 397
 in corneal ulcers, 318
 pyogenes, 271, 310
 Staphyloma, 107, 314
 anterior, 252
 corneal, 331
 of cornea, congenital, 364
 of sclera, 370
 operations for, 772
 posterior, 168, 445, 585
 treatment of, 335
 Stauungs-papille, 595
 Steel splinter in eyeball, 373, 375
 Stellwag's sign in goiter, 730
 Stenopaic slit, 184
 spectacles, 188
 Stenosis of punctum lachrymale, 707
 Stereoscope, 683, 687
 Stevens' classification of heterophorias, 86
 clinoscope, 837
 phorometer, 91
 tenotomy, 819, **820**
 instruments, 821
 tropometer, 835
 Stiffened sclera, 461
 Stilling's pseudo-isochromatic plates for
 testing color-blindness,
 83
 Stony hardness, 461
 Stop needle, Bowman's, 792
 Stovain, 743
 Strabismus, 85, 107, 189, **649**, 692, 694
 alternating, 696
 amblyopia in, 676
 amblyoscope in, 684, 685
 angle of, 681
 angular method of measuring, 681
 atropinization for, 682
 bar reading in, 687
 concomitant, 674
 causes, 674
 single vision in, 678
 treatment, 682
 varieties, 674
 congenital paralytic, 667
 constant, 674
 Strabismus, convergent, 49, 86, 649,
 650, 652, 655, 668, 674,
 693
 advancement in, 821
 cause, 677
 accommodation and conver-
 gence disturbances as
 cause, 675
 alternating, operation for, 688
 amblyopia as cause, 676
 amblyoscope in, 684, 685
 angle gamma in etiology, 678
 atropinization for, 682
 bar reading in, 687
 causes, 674
 constant, 674
 convergent, 683
 diplopia in, 678, 679
 educative treatment, 681
 fusion faculty and, 677
 in hyperopia, 155, 675
 innervation disturbances as
 cause, 677
 Javal's controlled reading in,
 687
 monocular, operation for, 688
 occlusion treatment, 683
 operative treatment, 687, 690
 opposing muscles in cause, 675
 orthoptic treatment, 683
 periodic, 674
 readjustment in, 821
 results of tenotomy in, 690
 shape of eyeball as cause, 678
 single vision in, 678
 spectacle treatment, 682, 689
 stereoscope in, 683
 tenotomy for, 687, 690
 treatment, 682
 unilateral, operation for, 689
 varieties, 674
 vision inequality as cause, 676
 Worth-Black amblyoscope in,
 684, 685
 deorsumvergens, 650, **652**
 divergent, 49, 86, **650**, 657, 661, 674,
 694
 concomitant, 689
 advancement in, 821
 cause, 677
 glasses in, 689
 myopia and, 166, 675
 operations for, 690
 readjustment in, 821
 tenotomy for, 690
 treatment, 690
 downward, 658
 dynamic, 86
 functional internal, 652

- Strabismus, heredity and, 678
 heterophoria and, differentiation, 692, 695
 hooks, 817
 in hysteria, 691
 internal, 54
 Javal's controlled reading in, 687
 latent, 85
 measurement of, 680, 681
 by tangent method, 680
 monocular, 674, 688
 operations for, 687, 690, **817**
 outward, 53
 paralytic, 652
 binocular single vision in, 653
 carriage of head in, 654
 causes, 665
 complete, 652
 diagnosis, 661
 diplopia in, 653
 examination of eye in, 661
 field of vision in, 654, 656, 657, 658, 659, 660, 661
 from injury, 667
 incomplete, 652
 of basal origin, 666
 of central origin, 666
 of cerebral origin, 666
 of congenital origin, 667
 orbital, 665
 position of head in, 654
 primary deviation in, 653
 prognosis, 660
 relative frequency of muscle affected in, 660
 secondary deviation in, 653, 656, 657, 658, 659, 660, 661
 symptoms, 653, 665
 table of diagnostic symptoms, 662
 treatment, 660, 670
 vertigo in, 654
 periodic, 674
 Priestley Smith's method of measuring, 681
 screen test for, 695, 696
 spastic, 691
 suppressed, 85
 sursumvergence, 650, **652**
 Swanzy's method of measuring, 680
 tangent method of measuring, 680
 tape method of measuring, 681
 tenotomy for, 687, 690
 uniocular, 690
 upward, 659
 and downward, 652
 vertical, 652, 674
 Strabisometer, 680
 Stramonium, 609
 amblyopia from, 621
 Streptococci, 241, 248, 249, 267, 268, 292, 318, 712
 in corneal ulcers, 318
 Streptococcus diphtheria of conjunctiva, 268
 Streptothrix, 318
 Striae of refraction, 497
 Stricture, incision of, 827
 Stricturotome, 828
 Stroschein flasks, 742
 Struma, 310
 Strychnin, 441, 448, 512, 533, 534, 536, 561, 576, 605, 606, 611, 621, 622, 624, 627, 669, 697, 703
 in heterophoria, 697
 in optic-nerve atrophy, 606
 Sty, 207
 in hyperopia, 156
 Subconjunctival hemorrhage, 297
 injections, 328, 346, 347, 366, 429, 441, **770**
 in corneal opacities, 334
 ulcers, 328
 in detachment of retina, 566
 in iritis, 393
 Subduction, 642
 Subhyaloid hemorrhage, 566
 Subretinal cysticercus, 582
 Suction method for cataract, 793, **794**
 Siker's enucleation method, 782
 Sulphate of copper, 264, 276, 286, 291
 of eserin, 568
 of zinc, 246, 247
 Sulphuric acid poisoning, 671
 Sunlight, retinal changes from, 578
 Sunstroke, 593
 Superduction, 641
 Superior colliculus of corpora quadrigemina, 633
 oblique, 642, 644
 paralysis of, 660
 diagnosis, 663
 frequency, 669
 rectus, 641, 643
 paralysis of, 657
 diagnosis, 663
 frequency, 669
 tenotomy of, 819
 Suprarenal extract, 239, 292, **745**
 Suprarenin, 745
 Sursumduction, 89, 90
 Sursumvergence, 89, 90
 Suspensory ligament, 477
 Sutures, 740
 tobacco-pouch, 785
 Swanzy's method for measuring squint, 680

- Sweet's Röntgen ray method for locating foreign bodies, 375, 837
- Sycosis tarsi, 212
- Symblepharon, 203, 229
congenital, 203
operations for, 766
- Sympathectomy, 357, 490, 492
- Sympathetic affections, conditions producing, 418
ganglion, superior cervical, excision of, 357, 490, 492
inflammation, 418. See also *Ophthalmitis, sympathetic.*
irritation, 73, 418, **419**, 787
causes, 418
incubation period, 423
pathology, 423
symptoms, 420, 422
neurosis, 419
ophthalmia, 418. See also *Ophthalmitis, sympathetic.*
ophthalmitis, 418. See also *Ophthalmitis, sympathetic.*
uveitis, 420
- Sympathizing eye, 418, 424
- Synchysis, 527
scintillans, 527
- Synechia, anterior, 331, 327, **331**, 491
division of, 779
posterior, 383, 491
- Syphilis, 215, 298, 340, 341, 367, 389, 391, 415, 440, 441, 475, 502, 511, 523, 542, 543, 544, 547, 593, 603, 607, 665, 671, 673, 706, 711, 719, 720, 732
choroiditis from, 440, 441
hereditary, 340, 440
in oculomotor palsies, 665
of ciliary body, 415. See also *Ciliary body, syphilis of.*
of conjunctiva, 298
of eyelid, 215
of lacrimal gland, 706
- Syphiloma of ciliary body, 415
- TABES. See *Locomotor ataxia.*
- Tachycardia, 180, 697
- Takamine's adrenalin-chlorid, 745
- Tangent method of measuring strabismus, 680
- Tannin, 286
- Tansley-Hunt operation for ptosis, 749
- Tape method of measuring squint, 681
- Tarsadenitis meibonica, 220
- Tarsal tumor, 219
- Tarsitis, 225
- Tarsocheiloplastic operation, 756
- Tarsorrhaphy, 752
- Tarsus, enchondroma of, 219
extirpation for trachoma, 770
inflammation of, 225
- Tattooing needle, 773
of cornea, 773
- Teale's operation for symblepharon, 766, 767
- Tear-duct, diseases of, 710
- Tear-stone, 707
- Temporal arteries, 125
veins, 125
- Tendo oculi, 709
abscess below, 709
- Tendons, shortening of, 825
- Tenonitis, 665, **723**
after tenotomy, 819
- Tenon's capsule, 447
advancement of, 826
artificial globe in, after enucleation, 787
- Tenotomy, 107, **817**
after-treatment, 818
complete, **817**, 819, 820
complications after, 819
for heterophoria, 701
graduated, 702, **820**
in heterophoria, 702
in heterophoria, 701
in ocular paralysis, 670
in strabismus, 687, 690
of external rectus in myopia, 172
open, 818
partial, 702, **820**
subconjunctival, 817
- Tension, intra-ocular, 106
- Tensor choroideæ, 42
- Test-types, 41, 77, 79, 158
- Thalamus, pulvinar of, 633
- Thiersch's skin-grafting method, 764, 767
- Thiosinamin, 334
- Third nerve, 641, 642. See also *Oculomotor nerve.*
- Thomas' stricturotome, 828
- Thomson's lantern test for color-blindness, 82, 83
method of detecting color-blindness, 81
- Thread operation for ptosis, subcutaneous, 752
- Three-blade scarifier, 768
- Thrombosis of cavernous sinus, 723
of central retinal artery, 574
of central vein of retina, 575
- Thumb exercises in heterophoria, 701
- Tincture of iodine, 338

- Tinea tarsi, 212
 Tobacco, 608, 609, 622, 627, 666, 671
 amblyopia, 608, 621, 622, 627
 Tobacco-pouch suture, 785
 Todd's method of advancement, 825
 Toilet of wound after extraction of
 cataract, 802
 Toluidin-blue, 60
 Tonic cramp of orbicularis, 227
 Tonometers, 107, 462
 Tonsillitis, 673
 Toric lenses, 36
 Torsion, inward, 641, 642
 outward, 642
 vertical, 643
 Toxalbumin, 666
 Toxic conjunctivitis, 293
 Trachoma, 276. See also *Conjunctivitis, granular*.
 bacillus, 278
 bodies, 278
 coccus, 278
 combined excision for, 770
 expression of, 768
 extirpation of tarsus for, 770
 follicular, 769
 folliculare, 274
 forceps, Knapp's, 769
 grattage in, 769
 operations for, 768
 Tractus. See *Optic tract*.
 Transillumination of sclerotic in sarcoma of choroid, 455
 Transmission of light, 17
 Transparent media, opacities in, 122
 Transplantation for pterygium, 765
 of rabbit's conjunctiva, 306, 767
 operations, double, 754
 without pedicle, 764
 Trial-lenses for correcting hyperopia, 158
 Trichiasis, 212, 230, 233
 double transplantation for, 754
 electrolysis for, 753
 operations for, 753
 Trichloroacetic acid, 325
 Trichosis carunculæ, 307
 Triptopia, binocular, 680
 Trochlear muscle, 642
 nerve, 642
 Tropacocain, 742
 Tropometer, 649, 835
 Tscherning's theory of accommodation, 42, 43
 Tubercle bacillus, 305
 Tubercular iritis, 400
 ulcer of cornea, 322
 Tuberculin, 305, 347, 401, 441, 457
 Tuberculosis, 276, 304, 322, 341, 400, 405, 418, 441, 456, 457, 593, 671, 732
 of angle of anterior chamber, 405
 of brain, 593
 of choroid, 456, 457
 of ciliary body, 418
 of conjunctiva, 304
 of cornea, 322
 of iris, 400. See also *Iris, tubercle of*.
 Tumors, intra-ocular, 419
 of brain, 592
 Tylosis, 213
 Typhoid fever, 320, 337, 441, 593, 673, 722, 723
 Typhus fever, 320, 593
 ULCERANS mycotica, 321
 Ulcers of conjunctiva, 297
 of cornea, 314, 319. See also *Cornea, ulcers of*.
 of sclera, 371
 tertiary, of eyelids, 216
 Ulcus rodens of cornea, 320
 Umbilical vein, inflammation of, 448
 Underlying conus, 126
 Upright image, 113, 119. See also *Ophthalmoscopy, direct method*.
 Urethral hemorrhage, 620
 Uric-acid diathesis, 692
 Urine in cataract, 501
 Urticaria of eyelids, 205
 Uterine disease, 536, 692
 Uvea, congenital ectropion of, 382
 Uvéite irienne, 394
 Uveitis, 348, 387, 397, 407, 408, 481
 causes, 408
 choroidal involvement in, 411
 choroiditis in, 411
 Descemet's membrane in, 413
 dots on cornea in, 410, 412, 413
 drugs in, 414
 fibrinosa sympathetica, 420
 galvanism in, 414
 infective, 420
 iridectomy in, 415
 malignant, 412
 massage in, 414
 mutton-fat deposits in, 413
 paracentesis in, 415
 pathology, 412
 punctate deposits on cornea in, 410, 412, 413
 radium in, 415
 recurrent, 412
 sclerotomy in, posterior, 415

- Uveitis, senile, 411
 serous sympathetic, 421
 sympathetic, 420, 421
 ophthalmitis from, 424
 symptoms, 469
 treatment, 414
- VACCINE blepharitis, 208
 vesicles in eyelids, 208
- Valk's method of shortening tendon, 825
- Van Fleet's operation for ptosis, 749
- Van Millingen's tarsocheiloplasty, 756
- Variola, 335
- Vascular keratitis, 339
 protrusion of orbit, 729
- Vasculitis, 568
- Vaselin, 270
 bichlorid, 798
- Vasomotor blepharitis, 211
- Vernal conjunctivitis, 272
- Vertical meridian, 643
 abnormal positions of, 645
 of lens, 37
 plane, 643
- Vertigo, 180, 654, 697
- Vibration massage, 334
- Vicarious fovea, 679
- Vienna enucleation operation, 781
- Violet-blindness, 81, 616
- Vision, acuteness of, 40, 78
 testing, 77
 binocular, 50, 646
 field of, 102
 single, 647
 loss of, in paralytic squint, 653
 tests for, 690, 691
 color field of, 102
 dimness of, 614
 direct, 97
 disturbances of, without ophthalmoscopic changes, 614
 field of. See *Field of vision*.
 for color, direct, test of, 84
 halo, in glaucoma, 469, 470
 in iritis, 471
 in atrophy of optic nerve, 599
 in cataract, 496
 in orbital disease, 718
 in papillitis, 588
 in retinitis, 539
 indirect, 97
 inequality of, strabismus from, 676
 iridescent, 470, 628
 loss of, 614
 monochromatic, 81
 normal acuteness of, 41
 obscurity of, 614
- Vision of periphery of retina, acuity of, 104
 peripheral, in glaucoma, 467
 relative field of, 101
 single, 50, 647
 in concomitant strabismus, 678
 testing acuteness of, 77
- Visual acuteness, 40, 41
 in cataract, 496
 in glaucoma, 466
 angle, 39
 axis, 47
 cells, 632
 conducting paths, 620
 disturbances, hysterical, 624
 ganglia, primary, 633
 line, 47
 rotation of eyeball around, 643
 neurons, peripheral, 632
 radiations, 633
 tract, 632
 zone, 147
- Vitreous, 476, 477
 blood-vessel formation in, 527
 cholesterin in, 527
 cysticerci in, 528
 detachment of, 529
 diseases of, 520
 cyclitis with, 412
 dust-like opacities of, 523
 entozoa in, 528
 examination of, 122
 fatty degeneration of, 524
 filaria sanguinis hominis in, 529
 fluidity of, 477, 527
 foreign bodies in, 528
 hemorrhage into, 526
 in glaucoma, 463
 inflammation of, 520. See also *Hyalitis*.
 opacities, 122, 436, 522
 absence of cause, 524
 causes, 523
 detection, 522
 dust-like, 523
 examination for, 122
 fixed, 522
 from eye diseases, 523
 from refractive error, 523
 in retinitis, 540, 558
 moving, 522
 prognosis, 524
 symptoms, 523
 systemic condition and, 523
 treatment, 524
 purulent inflammation of, 520
 spontaneous hemorrhage into, 526
 inflammation of, 520
- Von Arlt's tenotomy 818

- Von Graefe's dot and line test, 88
 method of extraction with iridec-
 tomy, 796
 operation for ptosis, 748
 sign in goiter, 730
 tenotomy, 818
- WAINSCOTTED fundus in retinitis
 pigmentosa, 558
- Wallace's astigmatic chart, 184
- Warts of eyelids, 216
- Weber's canaliculus knife, 826
- Weeks' bacillus, 242
- Wernicke's fibers, 633
 symptom, 76, 640
- Westphal-Piltz reaction, 68
- Wharton Jones' operation for ectro-
 pion, 760, 761
- Whooping-cough, 337, 448, 621, 666
- Wilbrand's test of retinal adaptation,
 105
- Wilder's double knife, 758
 operation for ptosis, 752
- Winking, 60
- Wintergreen oil, amblyopia from, 621
- Wire loop, 799
- Wolfe-Lefort transplantation opera-
 tion, 764
- Wolffberg's tests, 78
- Wood-alcohol, amaurosis from, 623
- Wood-blindness, congenital, 617
- Woolly choroid, 433
- Worth-Black amblyoscope, 684, 685
- Worth's method of advancement, 825
- XANTHELASMA, 219
- Xanthoma, 219
- Xanthopsia, 627
- Xeroderma pigmentosum, 225
- Xeroform, 328
- Xerophthalmos, 294
- Xerosis, 283, 294
 bacillus, 242, 268
 of conjunctiva, 294, 335, 627
- Xerotic keratitis, 335
- X-rays, 274, 287, 606
 for foreign bodies in eyeball, 375,
 837
- YELLOW halo in glaucoma, 463
 oxid of mercury, 214, 221, 272, 340,
 348, 350
 spot, 128. See also *Macula lutea*.
- Yellow-blue blindness, 611
- Yohimbin, 744
- ZEISS' glands, 207
- Ziegler's iridotomy, 779
- Zinc lactate, 606
 sulphate, 246, 247
- Zone, visual, 147
- Zonula of Zinn, 42

Digitized by Illinois College of Optometry

Digitized by Illinois College of Optometry

SAUNDERS' BOOKS

on

**Pathology, Physiology
Histology, Embryology
and Bacteriology**

W. B. SAUNDERS COMPANY

925 WALNUT STREET

PHILADELPHIA

9, HENRIETTA STREET

COVENT GARDEN, LONDON

LITERARY SUPERIORITY

THE excellent judgment displayed in the publications of the house at the very beginning of its career, and the success of the modern business methods employed by it, at once attracted the attention of leading men in the profession, and many of the most prominent writers of America offered their books for publication. Thus, there were produced in rapid succession a number of works that immediately placed the house in the front rank of Medical Publishers. One need only cite such instances as Keen's five-volume work on Surgery, Fowler's Surgery, Ashton's Gynecology, Moynihan's works on Abdominal Operations and on Gallstones, Sahli, Kinnicutt, and Potter's Diagnostic Methods, Stengel's Pathology, Hirst's Obstetrics, Anders' Practice, DaCosta's Surgery, Hektoen's Pathology, and the International Text-Book of Surgery, edited by Warren and Gould. These books have made for themselves a place among the best works on their several subjects for practitioners and students.

A Complete Catalogue of our Publications will be Sent upon Request

American Text-Book of Pathology

American Text-Book of Pathology. Edited by LUDVIG HEKTOEN, M. D., Professor of Pathology, Rush Medical College, in affiliation with the University of Chicago; and DAVID RIESMAN, M. D., Professor of Clinical Medicine, Philadelphia Polyclinic. Handsome imperial octavo, 1245 pages, 443 illustrations, 66 in colors. Cloth, \$7.50 net; Sheep or Half Morocco, \$8.50 net.

MOST SUMPTUOUSLY ILLUSTRATED PATHOLOGY IN ENGLISH

The present work is the most representative treatise on the subject that has appeared in English. It furnishes practitioners and students with a comprehensive text-book on the essential principles and facts in General Pathology and Pathologic Anatomy, with especial emphasis on the relations of the latter to practical medicine. The illustrations are nearly all original, and those in color are printed directly in the text. In fact, the pictorial feature of the work forms a complete atlas of pathologic anatomy and histology.

Quarterly Medical Journal, Sheffield, England

"As to the illustrations, we can only say that whilst all of them are good, most of them are really beautiful, and for them alone the book is worth having. Both colored and plain, they are distributed so profusely as to add very largely to the interest of the reader and to help the student.

McConnell's Pathology

A Manual of Pathology. By GUTHRIE MCCONNELL, M. D., Pathologist to the Skin and Cancer Hospital, St. Louis. 12mo of 523 pages, with 170 illustrations. Flexible leather, \$2.50 net.

JUST ISSUED

Dr. McConnell has discussed his subject with a clearness and precision of style that render the work of great assistance to both student and practitioner. The illustrations, many of them original, have been introduced for their practical value.

Wells' Chemical Pathology

Chemical Pathology. Being a Discussion of General Pathology from the Standpoint of the Chemical Processes Involved. By H. GIDEON WELLS, PH.D., M.D., Assistant Professor of Pathology in the University of Chicago. Octavo of 549 pages. Cloth, \$3.25 net.

JUST ISSUED

THE ONLY WORK ON THE SUBJECT

Dr. Wells here presents the only work systematically considering the subject of general pathology from the standpoint of the chemical processes involved. It is written for the physician, for those engaged in research in pathology and physiologic chemistry, and for the medical student. In the introductory chapter are discussed the chemistry and physics of the animal cell, giving the essential facts of the theories of the composition of proteids, and of ionization, diffusion, osmotic pressure, etc., and the relation of these facts to cellular activities. This chapter is of particular interest to the general physician. Special chapters are devoted to *Diabetes* and to *Uric-acid Metabolism and Gout*. An extensive bibliography adds much to the value of the book, especially for research work.

McFarland's Pathology

A Text-Book of Pathology. By JOSEPH MCFARLAND, M.D., Professor of Pathology and Bacteriology in the Medico-Chirurgical College of Philadelphia. Octavo of 818 pages, with 350 illustrations, many in colors. Cloth, \$5.00 net; Half Morocco, \$6.00 net.

RECENTLY ISSUED—BEAUTIFULLY ILLUSTRATED

Unlike most works on pathology, this work treats the subject, not from the professor's point of view, but from that of the student. The text is admirably elucidated by numerous excellent illustrations, many of them having been especially drawn.

American Medicine

"We feel confident in saying no other recent treatise, not encyclopedic in character on any subject, contains so much direct and correlated information on the branch with which it deals."

Dürck and Hektoen's General Pathologic Histology

Atlas and Epitome of General Pathologic Histology. By PR. DR. H. DÜRCK, of Munich. Edited, with additions, by LUDVIG HEKTOEN, M. D., Professor of Pathology in Rush Medical College, Chicago. 172 colored figures on 77 lithographic plates, 36 text-cuts, many in colors, and 353 pages. Cloth, \$5.00 net. *In Saunders' Hand-Atlas Series.*

A NEW VOLUME—RECENTLY ISSUED

This new Atlas will be found even more valuable than the two preceding volumes on Special Pathologic Histology, to which, in a manner, it is a companion work. The text gives the generally accepted views in regard to the significance of pathologic processes, explained in clear and easily understood language. The lithographs in some cases required as many as twenty-six colors to reproduce the original painting. Dr. Hektoen has made many additions of great value.

W. T. Councilman, M. D.,

Professor of Pathologic Anatomy, Harvard University.

"I have seen no plates which impress me as so truly representing histologic appearances as do these. The book is a valuable one."

Howell's Physiology

A Text-Book of Physiology. By WILLIAM H. HOWELL, PH.D., M. D., Professor of Physiology in the Johns Hopkins University, Baltimore, Md. Octavo of 904 pages, 272 illustrations. Cloth, \$4.00 net.

JUST READY—ENTIRELY NEW

Dr. Howell has had many years of experience as a teacher of physiology in several of the leading medical schools, and is therefore exceedingly well fitted to write a text-book on this subject. Main emphasis has been laid upon those facts and views which will be directly helpful in the practical branches of medicine. At the same time, however, sufficient consideration has been given to the experimental side of the science. The entire literature of physiology has been thoroughly digested by Dr. Howell, and the important views and conclusions introduced into his work. Illustrations have been most freely used.

The Lancet, London

"This is one of the best recent text-books on physiology, and we warmly commend it to the attention of students who desire to obtain by reading a general, all-round, yet concise survey of the scope, facts, theories, and speculations that make up its subject matter."

Stengel's Text-Book of Pathology

Just Issued—The New (5th) Edition

A Text-Book of Pathology. By ALFRED STENGEL, M. D., Professor of Clinical Medicine in the University of Pennsylvania. Octavo volume of 979 pages, with 400 text-illustrations, many in colors, and 7 full-page colored plates. Cloth, \$5.00 net; Sheep or Half Morocco, \$6.00 net.

WITH 400 TEXT-CUTS, MANY IN COLORS, AND 7 COLORED PLATES

In this work the practical application of pathologic facts to clinical medicine is considered more fully than is customary in works on pathology. While the subject of pathology is treated in the broadest way consistent with the size of the book, an effort has been made to present the subject from the point of view of the clinician. In the second part of the work the pathology of individual organs and tissues is treated systematically and quite fully under subheadings that clearly indicate the subject-matter to be found on each page. In this edition the section dealing with General Pathology has been most extensively revised, several of the important chapters having been practically rewritten. A very useful addition is an Appendix treating of the technic of pathologic methods, giving briefly the most important methods at present in use for the study of pathology, including, however, only those methods capable of giving satisfactory results. The book will be found to maintain fully its popularity.

PERSONAL AND PRESS OPINIONS

William H. Welch, M. D.,

Professor of Pathology, Johns Hopkins University, Baltimore, Md.

"I consider the work abreast of modern pathology, and useful to both students and practitioners. It presents in a concise and well-considered form the essential facts of general and special pathologic anatomy, with more than usual emphasis upon pathologic physiology."

Ludvig Hektoen, M. D.,

Professor of Pathology, Rush Medical College, Chicago.

"I regard it as the most serviceable text-book for students on this subject yet written by an American author."

The Lancet, London

"This volume is intended to present the subject of pathology in as practical a form as possible, and more especially from the point of view of the 'clinical pathologist.' These subjects have been faithfully carried out, and a valuable text-book is the result. We can most favorably recommend it to our readers as a thoroughly practical work on clinical pathology."

GET
THE BEST

THE NEW
STANDARD

American Illustrated Dictionary

Just Issued—New (4th) Edition

The American Illustrated Medical Dictionary. A new and complete dictionary of the terms used in Medicine, Surgery, Dentistry, Pharmacy, Chemistry, and kindred branches; with over 100 new and elaborate tables and many handsome illustrations. By W. A. NEWMAN DORLAND, M. D., Editor of "The American Pocket Medical Dictionary." Large octavo, nearly 850 pages, bound in full flexible leather. Price, \$4.50 net; with thumb index, \$5.00 net.

Gives a Maximum Amount of Matter in a Minimum Space, and at the Lowest Possible Cost

WITH 2000 NEW TERMS

The immediate success of this work is due to the special features that distinguish it from other books of its kind. It gives a maximum of matter in a minimum space and at the lowest possible cost. Though it is practically unabridged, yet by the use of thin bible paper and flexible morocco binding it is only $1\frac{3}{4}$ inches thick. The result is a truly luxurious specimen of book-making. In this new edition the book has been thoroughly revised, and upward of two thousand new terms that have appeared in recent medical literature have been added, thus bringing the book absolutely up to date. The book contains hundreds of terms not to be found in any other dictionary, over 100 original tables, and many handsome illustrations, a number in colors.

PERSONAL OPINIONS

Howard A. Kelly, M. D.,

Professor of Gynecology, Johns Hopkins University, Baltimore.

"Dr. Dorland's dictionary is admirable. It is so well gotten up and of such convenient size. No errors have been found in my use of it."

J. Collins Warren, M.D., LL.D., F.R.C.S. (Hon.)

Professor of Surgery, Harvard Medical School.

"I regard it as a valuable aid to my medical literary work. It is very complete and of convenient size to handle comfortably. I use it in preference to any other."

Heisler's Text-Book of Embryology

The New (3d) Edition, Preparing

A Text-Book of Embryology. By JOHN C. HEISLER, M. D., Professor of Anatomy in the Medico-Chirurgical College, Philadelphia. Octavo volume of 440 pages, with 200 illustrations, 32 of them in colors.

WITH 200 ILLUSTRATIONS, 32 IN COLORS

The fact of embryology having acquired in recent years such great interest in connection with the teaching and with the proper comprehension of human anatomy, it is of first importance to the student of medicine that a concise and yet sufficiently full text-book upon the subject be available. This new edition, when issued, will represent all the latest advances recently made in the science of embryology. Many portions will be entirely rewritten, and a great deal of new and important matter added. A number of new illustrations are being prepared which will prove valuable. The previous editions of this work filled a gap most admirably, and this new edition will undoubtedly prove even more valuable. Heisler's Embryology has become a standard work.

PERSONAL AND PRESS OPINIONS

G. Carl Huber, M. D.,

Professor of Histology and Embryology, University of Michigan, Ann Arbor.

"I find the second edition of 'A Text-Book of Embryology' by Dr. Heisler an improvement on the first. The figures added increase greatly the value of the work. I am again recommending it to our students."

William Wathen, M. D.,

Professor of Obstetrics, Abdominal Surgery, and Gynecology, and Dean, Kentucky School of Medicine, Louisville, Ky.

"It is systematic, scientific, full of simplicity, and just such a work as a medical student will be able to comprehend."

Birmingham Medical Review, England

"We can most confidently recommend Dr. Heisler's book to the student of biology or medicine for his careful study, if his aim be to acquire a sound and practical acquaintance with the subject of embryology."

Mallory and Wright's Pathologic Technique

Recently Issued—Third Edition, Revised and Enlarged

Pathologic Technique. A Practical Manual for Workers in Pathologic Histology, including Directions for the Performance of Autopsies and for Clinical Diagnosis by Laboratory Methods. By FRANK B. MALLORY, M. D., Associate Professor of Pathology, Harvard University; and JAMES H. WRIGHT, M. D., Director of the Clinico-Pathologic Laboratories, Massachusetts General Hospital. Octavo of 469 pages, with 138 illustrations. Cloth, \$3.00 net.

WITH CHAPTERS ON POST-MORTEM TECHNIQUE AND AUTOPSIES

In revising the book for the new edition the authors have kept in view the needs of the laboratory worker, whether student, practitioner, or pathologist, for a practical manual of histologic and bacteriologic methods in the study of pathologic material. Many parts have been rewritten, many new methods have been added, and the number of illustrations has been considerably increased. Among the many changes and additions may be mentioned the amplification of the description of the Parasite of Actinomycosis and the insertion of descriptions of the Bacillus of Bubonic Plague, of the Parasite of Mycetoma, and Wright's methods for the cultivation of Anaërobic Bacteria. There have also been added new staining methods for elastic tissue by Weigert, for bone by Schmorl, and for connective tissue by Mallory. The new edition of this valuable work keeps pace with the great advances made in pathology, and will continue to be a most useful laboratory and post-mortem guide, full of practical information.

PERSONAL AND PRESS OPINIONS

Wm. H. Welch, M. D.,

Professor of Pathology, Johns Hopkins University, Baltimore.

"I have been looking forward to the publication of this book, and I am glad to say that I find it a most useful laboratory and post-mortem guide, full of practical information and well up to date."

Boston Medical and Surgical Journal

"This manual, since its first appearance, has been recognized as the standard guide in pathological technique, and has become well-nigh indispensable to the laboratory worker."

Journal of the American Medical Association

"One of the most complete works on the subject, and one which should be in the library of every physician who hopes to keep pace with the great advances made in pathology."

Böhm, Davidoff, and Huber's Histology

A Text-Book of Human Histology. Including Microscopic Technic. By DR. A. A. BÖHM and DR. M. VON DAVIDOFF, of Munich, and G. GARL HUBER, M. D., Professor of Histology and Embryology in the University of Michigan, Ann Arbor. Handsome octavo of 528 pages, with 361 beautiful original illustrations. Flexible cloth, \$3.50 net.

RECENTLY ISSUED—NEW (2d) EDITION, ENLARGED

The work of Drs. Böhm and Davidoff is well known in the German edition, and has been considered one of the most practically useful books on the subject of Human Histology. The excellence of the text and illustrations, attested by all familiar with the work, and the cordial reception which it has received from both students and investigators, justify the belief that an English translation will meet with approval from American and English teachers and students. This second edition has been in great part rewritten and very much enlarged by Dr. Huber, who has also added over one hundred original illustrations. Dr. Huber's extensive additions have rendered the work the most complete students' text-book on Histology in existence. The book contains particularly full and explicit instructions in the matter of technic, and it will undoubtedly prove of the utmost value to students and practical workers in the Histologic Laboratory. Special attention is called to the fulness of the text, the large amount of matter on technic, and the numerous handsome illustrations. This edition is bound in flexible cloth.

OPINIONS OF THE MEDICAL PRESS

British Medical Journal

"The combined authorship of so many distinguished men has led to the production of a most valuable work. The illustrations are most beautiful, and beautifully executed, and their study will be an education in themselves."

Boston Medical and Surgical Journal

"Is unquestionably a text-book of the first rank, having been carefully written by thorough masters of the subject, and in certain directions it is much superior to any other histological manual."

American Medicine

"It is recognized as the highest authority in Germany. . . . A book on histology which surpasses anything of its kind now in print."

McFarland's Pathogenic Bacteria

The New (5th) Edition, Revised

A Text-Book Upon the Pathogenic Bacteria. By JOSEPH MCFARLAND, M. D., Professor of Pathology and Bacteriology in the Medico-Chirurgical College of Philadelphia, Pathologist to the Medico-Chirurgical Hospital, Philadelphia, etc. Octavo volume of 647 pages, finely illustrated. Cloth, \$3.50 net.

JUST ISSUED

This book gives a concise account of the technical procedures necessary in the study of bacteriology, a brief description of the life-history of the important pathogenic bacteria, and sufficient description of the pathologic lesions accompanying the micro-organismal invasions to give an idea of the origin of symptoms and the causes of death. The illustrations are mainly reproductions of the best the world affords, and are beautifully executed. In this edition the entire work has been practically rewritten, old matter eliminated, and much new matter inserted.

H. B. Anderson, M. D.,

Professor of Pathology and Bacteriology, Trinity Medical College, Toronto.

"The book is a satisfactory one, and I shall take pleasure in recommending it to the students of Trinity College."

The Lancet, London

"It is excellently adapted for the medical students and practitioners for whom it is avowedly written. . . . The descriptions given are accurate and readable."

Hill's Histology and Organography

A Manual of Histology and Organography. By CHARLES HILL, M. D., Professor of Histology and Embryology, Northwestern University, Chicago. 12mo of 463 pages, 313 illustrations. Flexible leather, \$2.00 net.

JUST READY

Dr. Hill's fifteen years' experience as a teacher of histology has enabled him to present a work characterized by clearness and brevity of style and a completeness of discussion rarely met in a book of its pretensions. Particular consideration is given the mouth and teeth; and illustrations are most freely used.

Eyre's Bacteriologic Technique

The Elements of Bacteriologic Technique. A Laboratory Guide for the Medical, Dental, and Technical Student. By J. W. H. EYRE, M. D., F. R. S. Edin., Bacteriologist to Guy's Hospital, London, and Lecturer on Bacteriology at the Medical and Dental Schools, etc. Octavo volume of 375 pages, with 170 illustrations. Cloth, \$2.50 net.

FOR MEDICAL, DENTAL, AND TECHNICAL STUDENTS

This book presents, concisely yet clearly, the various methods at present in use for the study of bacteria, and elucidates such points in their life-histories as are debatable or still undetermined. It includes only those methods that are capable of giving satisfactory results even in the hands of beginners. The illustrations are numerous and practical. The work is designed with the needs of the technical student generally constantly in view.

The Lancet, London

"Stamped throughout with evidence that the writer is a practical teacher, and the directions are more clearly given . . . than in any previous work."

Warren's Pathology and Therapeutics

Surgical Pathology and Therapeutics. By JOHN COLLINS WARREN, M. D., LL.D., F. R. C. S. (Hon.), Professor of Surgery, Harvard Medical School. Octavo, 873 pages, 136 relief and lithographic illustrations, 33 in colors. With an Appendix on Scientific Aids to Surgical Diagnosis and a series of articles on Regional Bacteriology. Cloth, \$5.00 net; Sheep or Half Morocco, \$6.00 net.

SECOND EDITION, WITH AN APPENDIX

In the second edition of this book all the important changes have been embodied in a new Appendix. In addition to an enumeration of the scientific aids to surgical diagnosis there is presented a series of sections on regional bacteriology, in which are given a description of the flora of the affected part, and the general principles of treating the affections they produce.

Roswell Park, M. D.,

In the Harvard Graduate Magazine.

"I think it is the most creditable book on surgical pathology, and the most beautiful medical illustration of the bookmakers' art that has ever been issued from the American press."

Dürck and Hektoen's Special Pathologic Histology

Atlas and Epitome of Special Pathologic Histology. By DR. H. DÜRCK, of Munich. Edited, with additions, by LUDVIG HEKTOEN, M. D., Professor of Pathology, Rush Medical College, Chicago. In two parts. Part I.—Circulatory, Respiratory, and Gastro-intestinal Tracts. 120 colored figures on 62 plates, and 158 pages of text. Part II.—Liver, Urinary and Sexual Organs, Nervous System, Skin, Muscles, and Bones. 123 colored figures on 60 plates, and 192 pages of text. Per part: Cloth, \$3.00 net. *In Saunders' Hand-Atlas Series.*

The great value of these plates is that they represent in the exact colors the effect of the stains, which is of such great importance for the differentiation of tissue. The text portion of the book is admirable, and, while brief, it is entirely satisfactory in that the leading facts are stated, and so stated that the reader feels he has grasped the subject extensively.

William H. Welch, M. D.,

Professor of Pathology, Johns Hopkins University, Baltimore.

"I consider Dürck's 'Atlas of Special Pathologic Histology,' edited by Hektoen, a very useful book for students and others. The plates are admirable."

Sobotta and Huber's Human Histology

Atlas and Epitome of Human Histology. By PRIVATDOCENT DR. J. SOBOTTA, of Würzburg. Edited, with additions, by G. CARL HUBER, M. D., Professor of Histology and Embryology in the University of Michigan, Ann Arbor. With 214 colored figures on 80 plates, 68 text-illustrations, and 248 pages of text. Cloth, \$4.50 net. *In Saunders' Hand-Atlas Series.*

INCLUDING MICROSCOPIC ANATOMY

The work combines an abundance of well-chosen and most accurate illustrations, with a concise text, and in such a manner as to make it both atlas and text-book. The great majority of the illustrations were made from sections prepared from human tissues, and always from fresh and in every respect normal specimens. The colored lithographic plates have been produced with the aid of over thirty colors.

Boston Medical and Surgical Journal

"In color and proportion they are characterized by gratifying accuracy and lithographic beauty."

American Text-Book of Physiology

American Text-Book of Physiology. In two volumes. Edited by WILLIAM H. HOWELL, PH.D., M.D., Professor of Physiology in the Johns Hopkins University, Baltimore, Md. Two royal octavo volumes of about 600 pages each, fully illustrated. Per volume: Cloth, \$3.00 net; Sheep or Half Morocco, \$3.75 net.

SECOND EDITION, REVISED AND ENLARGED

Even in the short time that has elapsed since the first edition of this work there has been much progress in Physiology, and in this edition the book has been thoroughly revised to keep pace with this progress. The chapter upon the Central Nervous System has been entirely rewritten. A section on Physical Chemistry forms a valuable addition, since these views are taking a large part in current discussion in physiologic and medical literature.

The Medical News

"The work will stand as a work of reference on physiology. To him who desires to know the status of modern physiology, who expects to obtain suggestions as to further physiologic inquiry, we know of none in English which so eminently meets such a demand."

Stewart's Physiology

A Manual of Physiology, with Practical Exercises. For Students and Practitioners. By G. N. STEWART, M. A., M. D., D. Sc., Professor of Physiology in the University of Chicago, Chicago. Octavo volume of 911 pages, with 395 text-illustrations and colored plates. Cloth, \$4.00 net.

RECENTLY ISSUED—NEW (5th) EDITION

This work is written in a plain and attractive style that renders it particularly suited to the needs of students. The systematic portion is so treated that it can be used independently of the practical exercises. In the present edition a considerable amount of new matter has been added, especially to the chapters on Blood, Digestion, and the Central Nervous System.

Philadelphia Medical Journal

"Those familiar with the attainments of Prof. Stewart as an original investigator, as a teacher and a writer, need no assurance that in this volume he has presented in a terse, concise, accurate manner the essential and best established facts of physiology in a most attractive manner."

Levy and Klemperer's Clinical Bacteriology

The Elements of Clinical Bacteriology. By DRS. ERNST LEVY and FELIX KLEMPERER, of the University of Strasburg. Translated and edited by AUGUSTUS A. ESHNER, M. D., Professor of Clinical Medicine, Philadelphia Polyclinic. Octavo volume of 440 pages, fully illustrated. Cloth, \$2.50 net.

S. Solis-Cohen, M. D.,

Professor of Clinical Medicine, Jefferson Medical College, Philadelphia.

"I consider it an excellent book. I have recommended it in speaking to my students."

Lehmann, Neumann, and Weaver's Bacteriology

Atlas and Epitome of Bacteriology: INCLUDING A TEXT-BOOK OF SPECIAL BACTERIOLOGIC DIAGNOSIS. By PROF. DR. K. B. LEHMANN and DR. R. O. NEUMANN, of Würzburg. *From the Second Revised and Enlarged German Edition.* Edited, with additions, by G. H. WEAVER, M. D., Assistant Professor of Pathology and Bacteriology, Rush Medical College, Chicago. In two parts. Part I.—632 colored figures on 69 lithographic plates. Part II.—511 pages of text, illustrated. Per part: Cloth, \$2.50 net. *In Saunders' Hand-Atlas Series.*

Lewis' Anatomy and Physiology for Nurses

Anatomy and Physiology for Nurses. By LEROY LEWIS, M. D., Surgeon to and Lecturer on Anatomy and Physiology for Nurses at the Lewis Hospital, Bay City, Michigan. 12mo of 317 pages, with 146 illustrations. Cloth, \$1.75 net.

JUST ISSUED

Nurses Journal of the Pacific Coast

"It is not in any sense rudimentary, but comprehensive in its treatment of the subjects in hand."

Senn's Tumors

Second Revised Edition

PATHOLOGY AND SURGICAL TREATMENT OF TUMORS. By NICHOLAS SENN, M. D., PH. D., LL. D., Professor of Surgery, Rush Medical College, Chicago. Handsome octavo, 718 pages, with 478 engravings, including 12 full-page colored plates. Cloth, \$5.00 net; Sheep or Half Morocco, \$6.00 net.

"The most exhaustive of any recent book in English on this subject. It is well illustrated, and will doubtless remain as the principal monograph on the subject in our language for some years."—*Journal of the American Medical Association*.

Stoney's Bacteriology and Technic

Recently Issued
New (2d) Edition

BACTERIOLOGY AND SURGICAL TECHNIC FOR NURSES. By EMILY M. A. STONEY, Superintendent, Carney Hospital, Mass. Revised by FREDERIC R. GRIFFITH, M. D., Surgeon, N. Y. 12mo of 278 pages, illustrated. \$1.50 net.

"These subjects are treated most accurately and up to date, without the superfluous reading which is so often employed. . . . Nurses will find this book of the greatest value."—*The Trained Nurse and Hospital Review*.

Clarkson's Histology

A TEXT-BOOK OF HISTOLOGY. Descriptive and Practical. For the Use of Students. By ARTHUR CLARKSON, M. B., C. M. Edin., formerly Demonstrator of Physiology in the Owen's College, Manchester, England. Octavo, 554 pages, with 174 colored original illustrations. Cloth, \$4.00 net.

"The volume in the hands of students will greatly aid in the comprehension of a subject which in most instances is found rather difficult. . . . The work must be considered a valuable addition to the list of available text-books, and is to be highly recommended."—*New York Medical Journal*.

Gorham's Bacteriology

A LABORATORY COURSE IN BACTERIOLOGY. For the Use of Medical, Agricultural, and Industrial Students. By FREDERIC P. GORHAM, A. M., Associate Professor of Biology in Brown University, Providence, R. I., etc. 12mo of 192 pages, with 97 illustrations. Cloth, \$1.25 net.

"One of the best students' laboratory guides to the study of bacteriology on the market. . . . The technic is thoroughly modern and amply sufficient for all practical purposes."—*American Journal of the Medical Sciences*.

Raymond's Physiology

Recently Issued
New (3d) Edition

HUMAN PHYSIOLOGY. By JOSEPH H. RAYMOND, A. M., M. D., Professor of Physiology and Hygiene, Long Island College Hospital, New York. Octavo of 685 pages, with 444 illustrations. Cloth, \$3.50 net.

"The book is well gotten up and well printed, and may be regarded as a trustworthy guide for the student and a useful work of reference for the general practitioner. The illustrations are numerous and are well executed."—*The Lancet*, London.

Ball's Bacteriology

Recently Issued—Fifth Edition, Revised

ESSENTIALS OF BACTERIOLOGY: being a concise and systematic introduction to the Study of Micro-organisms. By M. V. BALL, M. D., Late Bacteriologist to St. Agnes' Hospital, Philadelphia. 12mo of 236 pages, with 96 illustrations, some in colors, and 5 plates. Cloth, \$1.00 net. *In Saunders' Question-Compend Series.*

"The technic with regard to media, staining, mounting, and the like is culled from the latest authoritative works."—*The Medical Times*, New York.

Budgett's PhysiologyRecently Issued
New (2d) Edition

ESSENTIALS OF PHYSIOLOGY. Prepared especially for Students of Medicine, and arranged with questions following each chapter. By SIDNEY P. BUDGETT, M. D., Professor of Physiology, Medical Department of Washington University, St. Louis. 16mo volume of 233 pages, finely illustrated with many full-page half-tones. Cloth, \$1.00 net. *In Saunders' Question-Compend Series.*

"He has an excellent conception of his subject. . . It is one of the most satisfactory books of this class"—*University of Pennsylvania Medical Bulletin*.

Leroy's HistologyRecently Issued
New (3d) Edition

ESSENTIALS OF HISTOLOGY. By LOUIS LEROY, M. D., Professor of Histology and Pathology, Vanderbilt University, Nashville, Tennessee. 12mo, 263 pages, with 92 original illustrations. Cloth, \$1.00 net. *In Saunders' Question-Compend Series.*

"The work in its present form stands as a model of what a student's aid should be; and we unhesitatingly say that the practitioner as well would find a glance through the book of lasting benefit."—*The Medical World*, Philadelphia.

Bastin's Botany

LABORATORY EXERCISES IN BOTANY. By the late EDSON S. BASTIN, M. A. Octavo, 536 pages, with 87 plates. Cloth, \$2.00 net.

Barton and Wells' Medical Thesaurus

A THESAURUS OF MEDICAL WORDS AND PHRASES. By WILFRED M. BARTON, M. D., Assistant Professor of Materia Medica and Therapeutics, and WALTER A. WELLS, M. D., Demonstrator of Laryngology, Georgetown University, Washington, D. C. 12mo, 534 pages. Flexible leather, \$2.50 net; thumb indexed, \$3.00 net.

American Pocket DictionaryFourth Revised Edition,
Recently Issued

DORLAND'S POCKET MEDICAL DICTIONARY. Edited by W. A. NEWMAN DORLAND, M. D., Assistant Obstetrician to the Hospital of the University of Pennsylvania. Containing the pronunciation and definition of the principal words used in medicine and kindred sciences, with 64 extensive tables. Handsomely bound in flexible leather, with gold edges, \$1.00 net; with patent thumb index, \$1.25 net.

"I can recommend it to our students without reserve."—J. H. HOLLAND, M. D., of the Jefferson Medical College, Philadelphia.

Digitized by Illinois College of Optometry

THE ILLINOIS COLLEGE OF OPTOMETRY

Digitized by Illinois College of Optometry

Digitized by Illinois College of Optometry

Digitized by Illinois College of Optometry



107043

RE 46

.D48

1905

C.1

2832

HECKMAN
BINDERY

JUL 85

N. MANCHESTER,
INDIANA 46962

Digitized by Illinois College of Optometry